

Kidney involvement in myelodysplastic syndromes

Marie-Camille Lafargue, Jean-Paul Duong van Huyen, Helmut G Rennke, Marie Essig, Mickaël Bobot, Noémie Jourde-Chiche, Hamza Sakhi, Alexandre Karras, Idris Boudhabhay, Philippe Brunet, et al.

► To cite this version:

Marie-Camille Lafargue, Jean-Paul Duong van Huyen, Helmut G Rennke, Marie Essig, Mickaël Bobot, et al.. Kidney involvement in myelodysplastic syndromes. Clinical Kidney Journal, 2024, 17 (8), pp.sfae185. 10.1093/ckj/sfae185. hal-04870530

HAL Id: hal-04870530 https://hal.science/hal-04870530v1

Submitted on 7 Jan 2025

HAL is a multi-disciplinary open access archive for the deposit and dissemination of scientific research documents, whether they are published or not. The documents may come from teaching and research institutions in France or abroad, or from public or private research centers. L'archive ouverte pluridisciplinaire **HAL**, est destinée au dépôt et à la diffusion de documents scientifiques de niveau recherche, publiés ou non, émanant des établissements d'enseignement et de recherche français ou étrangers, des laboratoires publics ou privés.



Distributed under a Creative Commons Attribution 4.0 International License



https:/doi.org/10.1093/ckj/sfae185 Advance Access Publication Date: 19 June 2024 Original Article

ORIGINAL ARTICLE

Kidney involvement in myelodysplastic syndromes

Marie-Camille Lafargue¹, Jean-Paul Duong Van Huyen², Helmut G. Rennke³, Marie Essig ¹, Mickaël Bobot ⁵, Noémie Jourde-Chiche ⁵, Hamza Sakhi⁶, Alexandre KARRAS⁷, Idris Boudhabhay ⁶, Philippe Brunet⁵, Hugoline Boulay⁸, Vincent Grobost⁹, Carole Philipponnet ¹⁰, Juliette Jeannel¹¹, Jonathan Chemouny ¹², Jean-Jacques Boffa¹³, Dorra Braham-Stambouli¹⁴, Umut Selamet¹⁵, Leonardo V. Riella¹⁶, Olivier Fain¹⁷, Lionel Adès¹⁸, Pierre Fenaux¹⁸, Camille Cohen^{19,*} and Arsène Mekinian^{17,*}; On behalf of MINHEMON, GFM and French VEXAS group

¹Department of Nephrology, Tenon's Hospital, Assistance Publique-Hôpitaux de Paris, Université Paris Cité, Paris, France, ²Department of Pathology, Université Paris Cité, Necker's Hospital, Assistance Publique-Hôpitaux de Paris, Paris, France, ³Department of Pathology, Brigham and Women's Hospital, Harvard Medical School, Boston, MA, USA, ⁴Department of Nephrology, Assistance Publique-Hôpitaux de Paris, Hôpital Ambroise Paré, Boulogne-Billancourt, Université Paris-Saclay, Paris, France, ⁵Centre de Néphrologie et Transplantation Rénale, AP-HM, Hôpital de la Conception, CHU de la Conception, Marseille, France, ⁶Department of Nephrology, Necker's Hospital, Assistance Publique-Hôpitaux de Paris, Université Paris Cité, Paris, France, ⁷Department of Nephrology, CHU HEGP, Paris, France, ⁸University of Rennes, CHU Rennes, INSERM, EHESP, IRSET (Institut de recherche en santé, environnement et travail), UMR_S 1085, Rennes, France, ⁹CHU Estaing, Médecine interne, Clermont-Ferrand, France, ¹⁰Nephrology, Dialysis and Transplantation Department, University Hospital, Clermont-Ferrand, France, ¹¹Internal Medicine Department, Strasbourg University Hospital, Strasbourg, France, ¹²Transplant Unit, Department of Nephrology, University Hospital, Rennes, France, ¹³Department of Nephrology, Sorbonne University, Tenon's Hospital, Assistance Publique-Hôpitaux de Paris, Paris, France, ¹⁴Department of Hematology, University Hospital, Rennes, France, ¹⁵Division of Renal Medicine, Brigham and Women's Hospital, Boston, MA, USA, ¹⁶Center for Transplantation Sciences, Division of Nephrology, Massachusetts General Hospital, Harvard Medical School, Boston, MA, USA, ¹⁷Sorbonne Université, Hôpital Saint-Antoine, Service de Médecine Interne et de l'Inflammation-(DHU i2B), Assistance Publique-Hôpitaux de Paris, Paris, France, ¹⁸Hématologie, Hôpital Saint-Louis, Assistance Publique-Hôpitaux de Paris, Université Paris Cité, Paris, France and ¹⁹Service de Néphrologie Hémodialyse, Hôpital Bichat - Claude Bernard, Assistance Publique-Hôpitaux de Paris, Université Paris Cité, Paris, France

*Co-senior authors. Correspondence to: Arsène Mekinian; E-mail : arsene.mekinian@aphp.fr

Received: 19.3.2024; Editorial decision: 16.6.2024

[©] The Author(s) 2024. Published by Oxford University Press on behalf of the ERA. This is an Open Access article distributed under the terms of the Creative Commons Attribution License (https://creativecommons.org/licenses/by/4.0/), which permits unrestricted reuse, distribution, and reproduction in any medium, provided the original work is properly cited.

ABSTRACT

Introduction. The objective of this study was to describe kidney involvement in patients with myelodysplastic syndromes (MDS), their treatments, and outcomes.

Methods. We conducted a multicenter retrospective study in seven centers, identifying MDS patients with acute kidney injury (AKI), chronic kidney disease (CKD), and urine abnormalities.

Results. Fifteen patients developed a kidney disease 3 months after MDS diagnosis. Median urine protein-to-creatinine ratio was 1.9 g/g, and median serum creatinine was 3.2 mg/dL. Ten patients had AKI at presentation, and 12 had extra-renal symptoms. The renal diagnoses included anti-neutrophil cytoplasmic antibody (ANCA)-associated vasculitis (AAV), ANCA negative vasculitis, C3 glomerulonephritis, immune complex-mediated glomerulonephritis, polyarteritis nodosa, and IgA vasculitis. All patients but one received a specific treatment for the MDS-associated kidney injury. The effect of MDS treatment on kidney injury could be assessed in six patients treated with azacitidine, and renal function evolution was heterogenous. After a median follow-up of 14 months, four patients had CKD stage 3, five had CKD stage 4, and three had end stage kidney disease. On the other hand, three evolved to an acute myeloid leukemia and three died. Compared to 84 MDS controls, patients who had kidney involvement were younger, had a higher number of dysplasia lineages, and were more eligible to receive hypomethylating agents, but no survival difference was seen between the two groups. Compared to 265 AAV without MDS, the ten with MDS-associated pauci-immune vasculitis were older, ANCA serology was more frequently negative, and more cutaneous lesions were seen.

Conclusion. The spectrum of kidney injuries associated with MDS is mostly represented by vasculitis with glomerular involvement, and especially AAV.

Keywords: acute kidney injury, ANCA-associated vasculitis, auto-immunity, myelodysplastic syndromes, myeloid neoplasms

KEY LEARNING POINTS

What was known:

- Hematologic malignancies can be associated with renal complications.
- Renal complications associated with myeloid neoplasms are less described, which is why we studied the clinical and histological presentation of patients with renal impairment during myelodysplastic syndromes.

This study adds:

- The kidney, along with other organs, is target of auto-immunity in the setting of myelodysplastic syndromes.
- The spectrum of kidney injuries associated with myelodysplastic syndromes is mostly represented by vasculitis with glomerular involvement, and especially ANCA-associated vasculitis.

Potential impact:

• A diagnosis of ANCA-associated vasculitis, in a patient with cytopenias, other than inflammatory anemia, should lead to the research of a possible myelodysplastic syndrome.

INTRODUCTION

Hematologic malignancies can be associated with renal complications. In the last few years, the concept of monoclonal gammopathy of renal significance (MGRS) has allowed a better characterization of kidney diseases related to monoclonal gammopathies [1]. Nevertheless, renal complications associated with myeloid neoplasms are less described.

Myeloid neoplasms encompass myeloid leukemia, myeloproliferative neoplasms (MPN), myelodysplastic syndromes (MDS), and overlapping syndromes MPN/MDS [2]. MDS are characterized by clonal proliferation of hematopoietic stem cells, recurrent genetic abnormalities, ineffective hematopoiesis, and myelodysplastic features resulting in peripheral cytopenias [3].

MDS can be associated in 10%–25% with systemic inflammatory and auto-immune diseases, among them neutrophilic diseases, connective tissue disorders, arthritis, and vasculitis [4–7]. In two previously retrospective cohorts, the estimated prevalence of glomerulopathies during MDS was between 0.4% and 2.4% [8, 9]. Previous case reports published in the literature mentioned that membranous nephropathy, immunoglobulin-mediated membrano-proliferative glomerulonephritis, and anti-neutrophil cytoplasmic antibody (ANCA)associated vasculitis (AAV) could be observed among patients with MDS [10–14]. The predominant kidney pathological feature described in a recent series of 19 patients was tubulointerstitial nephritis, which was present in 37% of cases, followed by 16% of ANCA negative vasculitis and 10% of membranous nephropathies [15]. For the remaining patients, the diagnoses were IgA nephropathy, IgA vasculitis, immunoglobulinassociated membrano-proliferative glomerulonephritis type I, crescentic C3 glomerulopathy, fibrillary glomerulonephritis, minimal change disease, and polyarteritis nodosa [15].

The objective of this work was to study the clinical and histological presentation of patients with renal impairment during MDS, as well as their therapeutic management. Furthermore, two analyses were performed: (i) comparison of the hematological phenotype of patients with a kidney injury occurring during MDS with MDS control patients, and (ii) comparison of the renal phenotype of AAV associated with MDS with AAV without MDS.

MATERIALS AND METHODS

Patients' selection

We included patients from three different sources (Supplementary Fig. 1). The first group of patients were recruited at the Brigham and Women's Hospital, and the Massachusetts General Hospital, at Boston, where we screened-in all consecutive patients with a diagnosis of MDS with a kidney biopsy in the last 20 years. The second one included patients with a renal injury related with a diagnosis of vasculitis associated with MDS, from a French multicenter retrospective study by Roupie et al. who enrolled patients from different databases conducted by the "Groupe Francophone des Myélodysplasies" (GFM), and "French Network of Dysimmune Disorders Associated with Hemopathies" (MINHEMON) groups [16]. Finally, we reached out to various French scientific societies ("Société Nationale Française de Médecine Interne," and "Société Francophone de Néphrologie Dialyse et Transplantation") to do a retrospective collection of patients cases that fitted our inclusion criteria.

Controls with MDS without any kidney injury were extracted from GFM prospective nationwide database. Controls with AAV without any MDS diagnosis come from a French study who included patients with a kidney biopsy analyzed at the Paris Cité Nephropathology unit at Necker hospital [17].

MDS definitions

Diagnosis criteria for MDS were based on the WHO classification revised in 2016: MDS with single lineage dysplasia (MDS-SLD), MDS with multilineage dysplasia (MDS-MLD), MDS with ring sideroblasts (MDS-RS), MDS-RS with single lineage dysplasia (MDS-RS-SLD), MDS-RS with multilineage dysplasia (MDS-RS-MLD), MDS with isolated del(5q), MDS with excess of blasts (MDS-EB), and unclassifiable MDS (MDS-U) [2]. We excluded patients with MDS secondary to an immunosuppressive treatment or radiotherapy (therapy-related MDS), and MDS secondary to infections, and toxic causes. Cytogenetic analysis and molecular findings were collected when available.

Definition of kidney diseases

We included adult patients (>18 years old) diagnosed with MDS and a kidney disease. We excluded patients with kidney disease diagnosed before MDS, and remaining stable after the myeloid neoplasm diagnosis.

According to the National Kidney Foundation's Kidney Disease Outcome and Quality Initiative (KDOQI) guidelines, CKD (chronic kidney disease) is defined as either a decreased GFR (glomerular filtration rate <60 ml/min/1.73 m²), or markers of kidney damage: albuminuria with an albumin creatinine ratio \geq 30 mg/g, urine sediment abnormalities, electrolyte and other abnormalities due to tubular disorders and abnormalities detected by histology among other things [18]. eGFR (estimated glomerular filtration rate) was calculated according to the CKD-EPI formula [19]. Acute kidney injury (AKI) is defined according to the Kidney Disease: Improving Global Outcomes as follows: increase in serum creatinine by \geq 0.3 mg/dl (\geq 26.5 µmol/l) within 48 hours, or increase in serum creatinine to \geq 1.5 times baseline, or urine volume <0.5 ml/kg/hour for

6 hours. Kidney biopsies were locally reviewed in each pathology center.

Clinical data

Clinical and biological data were retrospectively collected from the patients' charts. Clinical data included were gender, age at the time of the hematological and renal diagnosis, history of hypertension, and diabetes mellitus. Extra-renal organ involvement was recorded if it was directly attributable to systemic manifestations of the MDS.

Biological data, at the time of hematological and renal diagnosis, included blood cell counts, serum creatinine, eGFR, urinary protein-to-creatinine ratio, and urine sediment.

Regarding underlying MDS, data collection included bone marrow cytology and cytogenetic analyses, revised-International Prognosis Scoring System-Revised (IPSS-R) scales and its components, treatments, and the evolution to acute myeloid leukemia (AML). The presence and the type of somatic mutations by next-generation sequencing were recorded when available.

At the time of the renal diagnosis, we collected: antinuclear antibodies and titer, ANCA testing by IF and/or enzyme-linked immunosorbent assay, serum albumin, C-reactive protein (CRP), C3/C4 levels, and the type of treatment.

Follow-up

During follow-up, events such as dialysis, kidney transplantation, occurrence of AML, or patient death were collected. Evaluation of renal function with proteinuria and serum creatinine was performed at the diagnosis of MDS, at the time of kidney disease, and at last follow-up.

Statistics

The descriptive data of the patients were expressed in number (frequency) for the binary variables and in median (interquartile range, IQR) for the continuous variables. Owing to non-normal distribution of the values, we used nonparametric tests. Comparisons of continuous variables between two groups were made using the Mann–Whitney test, and those of binary variables were made using the Chi-square test. A Kaplan–Meier method was used to estimate overall survival. The significance level was P < .05.

Statistical analyses were performed using GraphPad Prism v.8.00 for MacOS (GraphPad Software, La Jolla, CA, USA).

Ethics

This study was conducted according to the Declaration of Helsinki and fulfilled the recommendations of the French "Commission Nationale Informatique & Libertés" CNIL. According to its policy, this study was approved by the Institutional Review Board of the Brigham and Women's Hospital (protocol number 2019P003787), who validated a waiver of consent.

RESULTS

Characteristics of the patients

Overall, 15 patients [male gender, n = 9; median age 76 years 71–80)] with a kidney disease associated with MDS were included in this study.

Hematological characteristics

The MDS subtypes were MDS-MLD (n = 7, 50%), MDS-EB-2 (n = 4, 28%), MDS-SLD (n = 1, 7%), MDS with isolated del(5q) (n = 1, 7%), and MDS-U (n = 1, 7%) (Table 1). Median neutrophils count at admission to the renal unit was 2.3 G/l [1.8-3.2]. Median hemoglobin was 9.3 g/dl [7.5-9.8], and median platelets count was 90 G/l [44-219]. Karyotype was available in nine patients, and five had abnormalities including monosomy 7, trisomy 8, and 20q deletion in patient BWH-01; Y chromosome duplication and trisomy 8 in patient FRA-30; del(5q14q35), monosomy 12, add(16), add(17) in patient VAS-03; del(5q) in patient VAS-04; and del(7q) in patient VAS-07. Myeloid somatic mutation analysis was available for two patients: GATA2, DNMT3A, STAG2 (patient MGH-02), WT1 (patient VAS-07). There was no UBA1 mutation in our cohort. Eighty-six percent of the patients had an IPSS-R inferior or equal to 3.5, which was equivalent to very low or low for each of those patients.

Kidney and systemic presentations

Kidney disease was diagnosed following MDS in eight cases [median time 3 months (0–22)], and concomitantly in six cases. Patients mainly presented with a rapidly progressive glomerulonephritis (n = 10, 71.4%), a nephrotic syndrome (n = 2, 14.3%), isolated microscopic hematuria in one patient, acute kidney injury associated with proteinuria in one patient, and isolated proteinuria in one patient. Median urine protein-to-creatinine ratio was 1.88 g/g (0.6–3.1) (Table 1). Median serum albumin was 3.2 g/dl (2.7–3.6). Eleven patients presented with a microscopic hematuria. Median serum creatinine was 3.2 mg/dl (1.15–4.56). Ten (66.7%) patients presented with AKI, and three (17.6%) required hemodialysis at diagnosis. Three patients had a previous diagnosis of CKD of unspecified cause with an eGFR between 43 and 51 ml/min/1.73 m².

Auto-immunity was detected in 11 of the 14 tested patients (antinuclear antibodies n = 4, and ANCA n = 9 with antimyeloperoxydase (MPO) in five patients, anti-proteinase 3 (PR3) in three patients and no specificity in one case). Out of the six patients with an analysis of the complement, four (66.6%) had a normal serum complement C3, and five (83.3%) a normal serum C4. One patient had a type II cryoglobulinemia. Median CRP was 51 mg/l [15–73.5]. In 12 (80%) cases, extra-renal symptoms were associated; fever and altered condition (n = 5, 42%), cutaneous lesions (n = 6, 50%), and lung manifestations (n = 5, 42%) were the most prevalent.

Renal diagnoses and histological features of MDS patients

Kidney biopsy was performed in nine (60%) out of the 15 patients. For the other patients, the diagnosis was made according to the clinical and biological data, or based on another organ biopsy, because of kidney biopsy's contraindications (Supplementary Table S1).

For the nine patients who underwent a kidney biopsy, all patients displayed a glomerular involvement, the histological diagnoses were: C3 glomerulonephritis (n = 2), immune complexmediated glomerulonephritis (n = 1), microscopic polyangiitis (n = 3), pauci-immune necrotizing and crescentic glomerulonephritis (n = 1) (Fig. 1), granulomatosis with polyangiitis (n = 1), and IgA vasculitis (n = 1). The features of light microscopy and immunofluorescence analyses of the kidney biopsies are listed in Table 2. For the patients who did not have a kidney biopsy, two had a diagnosis of microscopic polyangiitis based on the clinical and biological data confirming the ANCA positivity with a MPO specificity, one had an ANCA negative vasculitis with a diagnosis based on an association between AKI, pulmonary involvement, and purpura lesions, one had a granulomatosis with polyangiitis with an ANCA positivity specific to PR3, and one a polyarteritis nodosa based on the imaging (Supplementary Table S1).

Regarding the three patients with a C3 glomerulonephritis, and an immune complex-mediated glomerulonephritis, serum complement C3 and C4 levels were normal. The only patient with a type II cryoglobulinemia had a granulomatosis with polyangiitis.

Outcomes

At admission, one out of the nine patients with a previous diagnosis of MDS was started on a hematological disease-modifying therapy (azacitidine) 2 months before the renal diagnosis was made. Following the identification of MDS-associated kidney disease, treatment was started or modified in five patients (33.3%), and consisted in azacitidine (n = 5), a switch for one patient from lenalidomide to azacitidine, and an allogenic stem cell transplantation (SCT) for another patient (Table 3). Among the six patients with a diagnosis of MDS concomitant or less than two months after renal involvement, three received azacitidine, one underwent an allogenic SCT and one had a withdrawal of azacitidine because of severe infections. After a median follow-up of 14 months (6.6–74.3), three evolved to AML. Hematologic malignancy was considered as stable in seven (46.7%) patients. Three patients died at last follow-up (survival rate 80%).

All patients but one received a specific treatment for the MDS-associated kidney injury including steroids. The immunosuppressive regimen details are listed in Table 3. Three patients received plasma exchanges, nine had an induction treatment with rituximab, whereas three had cyclophosphamide. After treatment, data on renal function was available for 13 patients. Renal function improved in eight patients (53%), and worsened in three (20%). Among the three patients who underwent renal replacement therapy (hemodialysis) at diagnosis, none recovered any renal function.

Comparison to AAV without MDS

MDS-associated AAV (n = 10) were compared with a cohort of AAV without MDS (n = 265) (Table 4). Patients with MDSassociated AAV were older than patients with AAV without MDS (76 vs 63 years old; P = .025). The serum creatinine at diagnosis was similar between the two groups (2.5 mg/dl in AAV patients without MDS, and 3.6 mg/dl with MDS; P = .781). According to the Berden classification, there was one sclerotic type in the MDS-associated AAV group compared to the AAV without MDS group (n = 107, 40.4%). There was no difference in the renal risk score between the two groups (P = .523). There is a tendency of a higher frequency of ANCA negative AAV in the MDS-associated AAV group (n = 2 vs 11, P = .075). Regarding organ involvement, skin was the most prevalent systemic manifestations in patients with MDS-associated AAV, compared with controls AAV (40% vs 9.1%; P = .012). In terms of induction regimen, MDS-associated AAV patients were more likely to be treated with rituximab than cyclophosphamide (60% vs 22.3%; P = .013 and 30% vs 74.7%; P = .005, respectively). It must be noted that the median year at AAV diagnosis was 2018 (2011-2020) for MDS-associated AAV and 2012 (2009-2016) for AAV. The median follow-up for

Pt	Gender Age (y)	MDS type Karyotype Mutations	Hb (g/dl) Plt (G/l) Neutrophils (G/l)	Delay (mo)	SCr (mg/dl)	UPCR (g/g)	Hu	Renal diagnosis	Extra-renal manifestations [*]
BWH-01	M, 63	MDS-U monosomy 7, trisomy 8 and 20q deletion	7.5 273 3.81	180	3.5	0.7	+	C3 GN	Hemoptysis
BWH-02	M, 70	MDS-MLD Normal	6.4 90 3	31	1.8	0	+	Immune complex-mediated GN	NA
FRA-07	F, 76	MDS-MLD Normal	9.6 386 8.4	0	4.6	11	+	MPA	Demineralization of both nasal turbinates and septum
FRA-10	M, 77	MDS-MLD	10.3 23 1.97	-1	5.5/HD	Ś	+	MPA	Alveolar hemorrhage
FRA-15	F, 79	MDS-EB	7.5 47 0.7	4	4.8	0.5	+	ANCA negative vasculitis	NA
FRA-29	M, 85	CTIM-SCIM	10.5 61 NA	0	5.2/HD	NA	+	GPA	Right lower limb purpura
FRA-30	M, 75	MDS-EB Y chromosome duplication and trisomy 8	7.4 40 2.7	14	4.6	2.14	+	MPA	NA
FRA-31	F, 59	MDS-EB Normal	9.7 107 NA	σ	0.6	0.15	+	MPA	Alveolar hemorrhage
FRA-33	F, 78	MDS-SLD	NA	30	ŝ	e	+	MPA	Lower limbs necrotic purpura
MGH-02	M, 28	Mono-MAC syndrome GATA2, DNMT3A, STAG2	9.3 165 1.36	0	0.8	3.43	I	ANCA negative vasculitis	Pancreatitis
VAS-01	M, 48	MDS-MLD	NA	47	ЦЦ	NA	+	PAN	Subcutaneous knots
VAS-03	M, 73	MDS-EB del5q14q35, monosomy 12, add(16), add(17)	NA	0	NA	Ś	+	C3 GN	NA
VAS-04	F, 82	MDS-del(5q) del5q	8.3 334 1.9	ω	NA	1.14	NA	IgA vasculitis	Purpura, gastric ulcer, and pericarditis
VAS-05	M, 69	MDS-MLD Normal	10 16 NA	Г	1.6	0.33	NA	GPA	Purpura, chondritis, scleritis, pericarditis and arthralgia
VAS-07	F, 85	MDS-MLD del7q WT1	NA	-100	2.1	1.61	NA	MPA	Cough

Downloaded from https://academic.oup.com/ckj/article/17/8/sfae185/7696344 by INRIA Rennes user on 07 January 2025

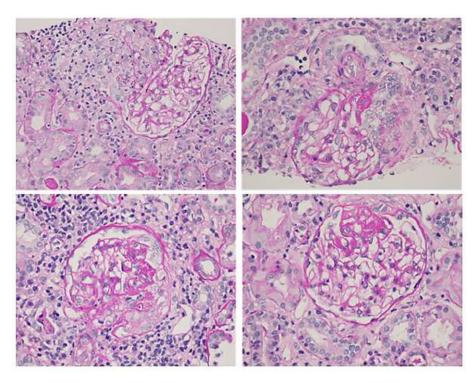

Figure 1: Kidney biopsy of a 28-year-old man with a history of mono-MAC syndrome (monocytopenia and mycobacterial infection syndrome) and MDS referred to renal clinic for evaluation of a nephrotic syndrome with hematuria. Focal proliferative and crescentic glomerulonephritis, pauci-immune cellular crescents and fibrocellular or fibrous crescents with segmental scarring (hematoxylin and eosin staining, magnification ×177). Courtesy of Helmut G Rennke.

MDS-associated with AAV was 8.5 months (4.8–22), and 46 months (18–98) in AAV controls (P < 0.001). Overall survival was significantly decreased in the MDS-associated AAV [median survival not reached in both groups, P = .019, odds ratio: 4.43 (95% CI 0.28–76)] (Fig. 2a). Median creatinine at last follow-up was 1.3 mg/dl in the AAV without MDS group, and 1.9 in the AAV with MDS (P = .191).

Comparison between MDS with and without kidney injuries

There were 84 MDS patients without a kidney injury. Compared to these controls, patients who had a kidney involvement were younger (78 vs 75 years, respectively, P = .048) (Table 5). Even if there was no difference in prognosis scores (IPSS-R > 3.5 14.3% and 14.3%, P = 1), MDS patients with kidney injury had a higher number of dysplastic lineages (two dysplasia, P = .044; three dysplasia, P = .005). MDS patients with kidney injury were more eligible to receive a specific hematologic treatment with hypomethylating agents (60% and 26.2% in the control MDS group, P = .003). The median follow-up from MDS diagnosis was 23 months (12-35) in patients without a kidney injury, and 8 months [3-39] in patients with a kidney injury (P = .277). Patients with MDS-associated kidney injury tended to progress more frequently to AML (8.3% and 30%, respectively, P = .071). The median survival was 66, and 225 months in MDS with and without kidney injury, respectively [P = 0.7309, odd ratio: 0.71 (95% CI 0.24-2.11)] (Fig. 2b).

DISCUSSION

Even if the knowledge about kidney injuries associated with hematological malignancies has increased recently with the

concept of MGRS, data about renal complications associated with myeloid neoplasms are scarce, especially in patients with MDS.

In our study, the development of kidney disease tended to be early after MDS diagnosis (3 months), and was concomitant in 40%. This was earlier than in previous large cohort [15]. We identified vasculitis as the most frequent kidney disease associated with MDS, with a high prevalence of AAV. Systemic vasculitis associated with MDS were already described in the literature. However, a recent study reported different patterns of kidney lesions: Schwotzer et al. documented the spectrum of kidney diseases from MDS patients with kidney biopsies, and reported that acute tubulointerstitial nephritis was the predominant kidney injury [15]. Yet, tubulointerstitial nephritis is mainly reported in chronic myelomonocytic leukemia, a hematological disorder at the frontier between MDS and myeloproliferative disorders. The fact that we have mostly identified glomerular diseases and systemic vasculitis can be explained by the recruitment of our patients. Indeed, some of our patients were included from a cohort of vasculitis associated with MDS/CMML [16]. Furthermore, in a large cohort studying 123 patients with systemic and auto-immune manifestations associated with MDS/CMML, 32% of the manifestations were systemic vasculitis [6]. Our analysis comparing AAV with and without MDS highlights the fact that we should look for MDS among elderly AAV patients, or with a cutaneous manifestation at AAV diagnosis. In such cases, a bone marrow biopsy should be performed if cytopenia is present.

Even if most of the cases published to date are from small series and case reports, it has also been described that extra-renal vasculitis can be associated with MDS, arguing for the association MDS-crescent glomerulonephritis that we observe here [16]. Whether the mechanisms of lesion development are shared

Patients BWH-01 37 (5 Rare	;					
	Glomeruli	Tubules	Interstitium	Vessels	IF	Diagnosis
Infl ^a Mes	37 (9 sclerotic) Rare double contours Inflammatory cells in capillary loops Mesangium hypercellularity	Tubular atrophy Epithelial cell vacuolization	Mild inflammation Infiltrate of mononuclear cells with rare eosinophils and plasma cells Fibrosis 30%	Severe arterial and hyaline arteriolar sclerosis	C3 (3+) in the mesangium Fine granular reactivity for IgA	C3 glomerulonephritis
BWH-02 30 (6 s Memb Diffus cresce injury Active in 10 d	30 (6 sclerotic). Membrano-proliferative Diffuse proliferative, and focal crescentic pattern of glomerular injury Active cellular crescents are present in 10 of 24 viable glomeruli	Acute tubular injury with focal tubular necrosis	Moderate interstitial inflammation Mild to moderate in areas of atrophy, composed of arterial and arteri mononuclear cells, few plasma sclerosis cells, and rare eosinophils Fibrosis 10–15%	Mild to moderate arterial and arteriolar sclerosis	Granular and smudgy reactivity for IgG (2+), IgA (3+), IgM (1+), C3 (2+), kappa LC (3+) and lambda LC (3+) both along the capillaries and in the mesangium	lmmune complex-mediated glomerulonephritis
FRA-07 11 (4 Mess Foca Proi Segr flocc Balon glon	11 (4 sclerotic) Mesangium hypercellularity Focal segmental extra-capillary proliferation in 1 glomerulus Segmental fibrous lesions with flocculo-capsular synechia in 4 glomeruli	Acute tubular injury with epithelial cell vacuolization	Mild to moderate fibrosis Infiltrate of mononuclear cells	Mild to moderate arterial and arteriolar sclerosis	IgG (3+) along capillary loops. IgG2 (2+), IgG4 (2+), kappa LC (2+) and lambda LC (2+)	Microscopic polyangiitis
FRA-29 18 (3 Celli Fibru Bow glom No g	18 (3 sclerotic) Cellular crescents in 4 glomeruli Fibrous crescents in 3 glomeruli Bowman's capsule rupture in 1 glomerulus No granuloma	Tubular atrophy 10%	Moderate interstitial inflammation, composed of lymphocytes, and few plasma cells Fibrosis 20%	Moderate arterial and arteriolar sclerosis	No significant deposits	Granulomatosis with polyangiitis

Table 2: Renal pathology description of nine patients with MDS-associated kidney injury.

Table 2	Table 2: Continued					
Patients	s Glomeruli	Tubules	Interstitium	Vessels	IF	Diagnosis
FRA-31	14 (1 sclerotic) Endo-capillary proliferation Thickening of Bowman's capsule in 1 glomerulus with a segmental lesion associated with a loss of capillary loop lumen	Normal epithelium	No inflammation Fibrosis 10%	Mild to moderate arterial and arteriolar sclerosis	Granular and segmental reactivity Microscopic polyangiitis for IgM (1+) on the Bowman's capsule	Microscopic polyangiitis
MGH-0	MGH-02 Focal proliferative and crescentic glomerulonephritis, pauci-immune cellular crescents are present in 2 of 35 viable glomeruli, and fibroellular or fibrous crescents are present in 4 glomeruli with segmental scarring	Acute tubular injury with focal tubular necrosis	Chronic-active interstitial nephritis, severe, most likely drug-induced (TMP-SMX) Fibrosis 30%	Mild arterial and arteriolar sclerosis	Fibrin deposits (3+) Pauci-immune IgG (2+), kappa LC (2+) and lambda necrotizing and LC (2+) along the capillaries glomeruloneph	Pauci-immune necrotizing and crescentic glomerulonephritis
VAS-03	NA	NA	NA	NA	NA	C3 glomerulonephritis
VAS-04	26 (0 sclerotic) Mostly segmental endocapillary proliferation in almost all the glomeruli No extra-capillary proliferation	NA	Moderate edema Mild fibrosis No inflammatory infiltrate	Important arterial and arteriolar sclerosis	Subendothelial reactivity for IgA (1+) and IgM (3+)	IgA vasculitis
VAS-07	VAS-07 8 (0 sclerotic) Cellular crescents in 6 glomeruli	Acute tubular injury	Mild fibrosis	Mild arterial and arteriolar sclerosis	No significant deposits	Microscopic polyangiitis
Abbrevia	Abbreviations: IF, immunofluorescence; LC, light chain; NA, Detailed report non-available; TMP-SMX, trimethoprim-sulfamethoxazole.	ain; NA, Detailed report non-a	available, TMP-SMX, trimethoprim-sulfam	ethoxazole.		

a a a a a a a a a a a a a a a a a a a		Hematologic treatments	reatments			Renal		Outcomes	mes	
NoNo45.4C3 GNSteroidsDNoNo2.7MPGNSteroids, rituxinab,DNoAzacitidine3.6MPASteroids, rituxinabDNoAzacitidine3.6MPAPLEX, steroids,DNoAzacitidine3.6MPAPLEX, steroids,DNoNo0.8CPAPLEX, steroids,DNoNo0.8CPAPLEX, steroids,NoNoNo0.8CPANone ⁹ DNoNo20.2MPASteroids, rituxinabNoNo9.3MPASteroids, rituxinabDNoNo9.3MPASteroids, rituxinabDNoNo9.3MPASteroids, rituxinabDNoAzacitidine18.19PANSteroids, rituxinabDNoAzacitidine18.19PANSteroids, rituxinab(5q)LenalidonideNo8.3C3 GNSteroids, rituxinabDAzacitidine14.4IgA vasculitisSteroids, rituxinabDAzacitidine45.6CPASteroids, rituxinabDAzacitidine10.1MPASteroids, rituxinabDAzacitidine14.4IgA vasculitisSteroids, rituxinabDAzacitidine10.110.1MPASteroids, rituxinab	Malignancy	At diagnosis of the kidney disease	After	Follow-up (months)	Diagnosis	Treatment	eGFR at last follow-up	GFR change	Malignancy	Overall
	MDS-U	No	No	45.4	C3 GN	Steroids	25	∞	AML	Death
D No 4.9 MPA Steroids, rituxinab D No Azacitidine 3.6 MPA Steroids, rituxinab D No Azacitidine 3.6 MPA Steroids, rituxinab D No No 0.8 GPA PLEX, steroids, rituxinab D No No 0.8 GPA PLEX, steroids, rituxinab No No 0.8 GPA PLEX, steroids, rituxinab No No 20.2 MPA Steroids, rituxinab No No 8.4 MPA Steroids, rituxinab No No 8 PINCG Steroids, rituxinab No No 9.3 MPA Steroids, rituxinab No No 9.3 MPA Steroids, rituxinab No No 9.3 PINCG Steroids, rituxinab No No 9.3 PA Steroids, rituxinab No No 8.3 C3 GN Steroids, rituxinab No No 8.3 C3 GN Steroids, rituxinab No Azacitidine 10.4 IgA vasculits Steroids, rituxinab No Azacitidine 14.4 IgA vasculits <t< td=""><td>MDS-MLD</td><td>No</td><td>No</td><td>2.7</td><td>MPGN</td><td>Steroids, rituximab,</td><td>30</td><td>-7</td><td>Stable</td><td>Alive</td></t<>	MDS-MLD	No	No	2.7	MPGN	Steroids, rituximab,	30	-7	Stable	Alive
DNoAzactidine3.6MPAPLEX, steroids, rituximabDAzactidineAzactidineNAPINCGNone ^b DNoNo0.8GPAPLEX, steroids, rituximabDNoNo0.8GPAPLEX, steroids, rituximabNoNo20.2MPASteroids, rituximabNoNo9.3MPASteroids, rituximabDNoNo9.3MPASteroids, rituximabDNoAllogeneic SCT8PINCGSteroids, rituximabDNoAllogeneic SCT8PANSteroids, rituximabGraditine181.9PANSteroids, rituximabSteroids, rituximab(5q)Lenalidomide8.3C3 GNSteroids, rituximabDAzactidine14.4IgA vasculitisSteroids, rituximabDAzactidine25.6GPASteroids, rituximabDAzactidine14.4IgA vasculitisSteroids, rituximabDAzactidine13.1MPAPLEX, steroids, rituximab	MDS-MLD	No	No	4.9	MPA	IVIg Steroids, rituximab	26	14	Stable	Alive
Azacitidine Azacitidine No No No D No No 0.8 GPA PLEX, steroids, rituximab No No 0.8 GPA PLEX, steroids, rituximab No No 20.2 MPA Steroids, rituximab D No 9.3 MPA Steroids, rituximab D No Allogeneic SCT 8 PINCG Steroids, rituximab D No Allogeneic SCT 8 PINCG Steroids, rituximab D No Azacitidine 181.9 PAN Steroids, rituximab (5q) Lenalidomide 8.3 C3 GN Steroids, rituximab D Azacitidine 14.4 IgA vasculitis Steroids, rituximab	MDS-MLD	No	Azacitidine	3.6	MPA	PLEX, steroids,	Dialysis	Dialysis	AML	Alive
DNoNo0.8GPAPLEX, steroids, ituximabNoNoNo20.2MPASteroids, rituximabDNoNo8.4MPASteroids, rituximabDNoNo9.3MPASteroids, rituximabDNoAllogeneic SCT8PILS, steroids, rituximabDNoAllogeneic SCT8PINCGSteroids, rituximabDNoAzacitidine181.9PANSteroids, rituximabDNoAzacitidine181.9PANSteroids, rituximabDNoAzacitidine181.9PANSteroids, rituximabDNoAzacitidine181.9PANSteroids, rituximabDAzacitidine181.9PANSteroids, rituximabCg0LenalidomideAzacitidine14.4IgA vasculitisSteroids, rituximabDAzacitidineAzacitidine15.6GPASteroids, rituximabDAzacitidineAzacitidine103.1MPAPLEX, steroids, rituximab	MDS-EB	Azacitidine	Azacitidine	NA	PiNCG	nuximad None ^b	27	16	NA	Alive
NoNo20.2MPAIntustmatoNNoNo8.4MPASteroids, cyclophosphamideDNoNo9.3MPASteroids, rituximabDNoAllogeneic SCT8PINCGSteroids, rituximabDNoAllogeneic SCT8PINCGSteroids, rituximabDNoAzacitidine181.9PANSteroids, rituximabDNoAzacitidine181.9PANSteroids, rituximab(5q)Lenalidomide8.3C3 GNSteroids, rituximabDAzacitidine14.4IgA vasculitisSteroids, rituximabDAzacitidine45.6GPASteroids, rituximabDAzacitidine103.1MPAPLEX, steroids, rituximab	MDS-MLD	No	No	0.8	GPA	PLEX, steroids,	Dialysis	Dialysis	Failure	Death
BNoNoNo8.4MPASteroids, rituximabSLDNoNo9.3MPASteroids, rituximabNoAllogeneic SCT8PiNCGSteroids, rituximabMLDNoAlacitidine181.9PANSteroids, rituximabMLDNoAzacitidine181.9PANSteroids, rituximabBAzacitidineNo8.3C3 GNSteroids, rituximabBAzacitidineNo8.3C3 GNSteroids, rituximabdel(5q)LenalidomideAzacitidine14.4IgA vasculitisSteroids, rituximabMLDAzacitidineAzacitidine45.6GPASteroids, rituximabMLDAzacitidine103.1MPAPLEX, steroids, rituximab	MDS-EB	No	No	20.2	MPA	rituximab Steroids,	27	14	Stable	Alive
SLDNoNoNo9.3MPASteroids, rituximabMLDNoAllogeneic SCT8PiNCGSteroids,MLDNoAzacitidine181.9PANSteroids,MLDNoAzacitidine181.9PANSteroids,BAzacitidineNo8.3C3 GNSteroids, rituximab,El(5q)LenalidomideAzacitidine14.4IgA vasculitisSteroids, rituximab,MLDAzacitidineAzacitidine14.4IgA vasculitisSteroids, rituximab,MLDAzacitidineAzacitidine103.1MPAPLEX, steroids, rituximab	MDS-EB	No	No	8.4	MPA	cycropriospriarinae Steroids, rituximab	47	-49	Stable	Death
NoAllogeneic SCT8PiNCGSteroidsMLDNoAzacitidine181.9PANSteroids,BAzacitidine181.9PANSteroids,BAzacitidineNo8.3C3 GNSteroids, rituximabBAzacitidineNo8.3C3 GNSteroids, rituximabBAzacitidine14.4IgA vasculitisSteroids, rituximabALDAzacitidine45.6GPASteroids, rituximabMLDAzacitidine103.1MPAPLEX, steroids,	MDS-SLD	No	No	9.3	MPA	Steroids, rituximab	40	26	Stable	Alive
NoAzacitidine181.9PANSteroids,Azacitidine18.118.1cyclophosphamide,AzacitidineNo8.3C3 GNSteroids, rituximab,LenalidomideAzacitidine14.4IgA vasculitisSteroids, mMFAzacitidineAzacitidine45.6GPASteroids, rituximabAzacitidineAzacitidine103.1MPAPLEX, steroids,	MDS ^a	No	Allogeneic SCT	00	PiNCG	Steroids	83	6	CR	Alive
AzacitidineNo8.3C3 GNSteroids, rituximabAzacitidineNo8.3C3 GNSteroids, rituximab,LenalidomideAzacitidine14.4IgA vasculitisSteroids, numbAzacitidine45.6GPASteroids, rituximabAzacitidineAzacitidine103.1MPAPLEX, steroids,	MDS-MLD	No	Azacitidine	181.9	PAN	Steroids,	Dialysis	Dialysis	Stable	Alive
Azacitation Azacitidine 14.4 IgA vasculitis Steroids, MMF Azacitidine Azacitidine 45.6 GPA Steroids, rituximab Azacitidine Azacitidine 103.1 MPA PLEX, steroids,		∆ varihidana	CN N	Ø	UN CO	cyclophosphamide, MMF, rituximab Staroide, rituvimab	MIA	MA	Н	Alitzo
Azacitidine Azacitidine 45.6 GPA Steroids, rituximab Azacitidine Azacitidine 103.1 MPA PLEX, steroids,	MDS-del(5a)	Lenalidomide	Azacitidine	14.4	IPA vasculitis	eculizumab Steroids. MMF	AN N	AN N	H H	Alive
Azacitidine Azacitidine 103.1 MPA PLEX, steroids,	MDS-MLD	Azacitidine	Azacitidine	45.6	GPA	Steroids, rituximab	44	-29	Stable	Alive
cyclophosphamide	DN-SDM	Azacitidine	Azacitidine	103.1	MPA	PLEX, steroids, cyclophosphamide	27	15	AML	Alive

Table 3: Treatments and outcomes of 15 patients with MDS and kidney involvement.

MPA, microscopic polyangitis; MPGN, membrano-proliferative glomerulonephritis; NA, not applicable; PAN, polyarteritis nodosa; PiNCG, pauci-immune necrotizing and crescentic glomerulonephritis; PLEX, plasma exchange; SCT, stem cell transplantation. ^a Mono-MAC syndrome. ^bNone: the patient only received azacitidine for the MDS-associated kidney injury.

Table 4: Characteristics of ANCA-associated vasculitis accordin	ng to the	presence/absence of MDS.
---	-----------	--------------------------

Variable	Total (n = 275)	ANCA-associated vasculitis without MDS (n = 265)	ANCA-associated vasculitis with MDS ($n = 10$)	Р
Age (years)	64 [53–74]	63 [53–73]	76 [67–80]	.025
Male	137 (50%)	131 (49.4)	6 (60)	.540
Hypertension	106 (38.8)	102 (38.5)	4 (50) ^a	.715
Diabetes	29 (10.3)	25 (9.4)	3 (37.5) ^a	.0382
ANCA specificity	25 (2013)	20 (512)	0 (07.0)	
Proteinase 3	85 (31)	83 (31.3)	2 (25)	1.000
Myeloperoxydase	177 (64.6)	172 (64.9)	5 (55.6)	.725
None	14 (4.7)	11 (4.2)	2 (20)	.075
CRP (mg/l)	46 [11–127]	46 [10–130]	51 [15–86.5] ^a	.969
Hemoglobin level (g/dl)	9.7 [8.8–11]	9.7 [8.8–11]	9.7 [9.3–10.3] ^a	.836
Serum albumin (g/dl)	3 [2.5–3.4]	2.9 [2.5–3.4]	3.2 [2.7–4] ^a	.24
Renal function	5 [2.5 5.1]	2.5 [2.5 5.1]	5.2 [2.7 1]	.21
Serum creatinine (mg/dl)	2.6 [1.4-4.5]	2.5 [1.4-4.5]	3.6 [1.2–4.8]	.781
eGFR (ml/min per 1.73 m ²)	23 [11-47]	24 [11–46]	14 [12–73]	.846
Dialysis	44 (16)	42 (15.8)	2 (20)	.664
UPCR (g/g)	1.5 [0.9–2.5]	1.5 [0.9–2.5]	2.1 [1.0–3.2]ª	.278
Positive hematuria	260 (94.5)	254 (95.8)	2.1 [1.0-3.2] 6 (85.7) ^a	.278
Renal pathology	200 (94.5)	254 (95.8)	0 (05.7)*	.2/4
Total number of glomeruli	20 [14–25]	20 [14–25]	14 [10, 27]a	242
Normal glomeruli <10%			14 [10–27]ª	.242
0	74 (27)	74 (27.9)	0 (0) ^a	.327
Normal glomeruli 10–25%	39 (14.2)	37 (14)	2 (40) ^a	.153
Normal glomeruli >25%	157 (57.1)	154 (58.1)	3 (37.5) ^a	.291
IF/TA ≥25%	107 (38.9)	105 (39.6)	2 (40) ^a	1.000
Berden classification	94 (34.2)	92 (34.7)	2 (40) ^a	.652
Focal	53 (19.3)	52 (19.6)	1 (20) ^a	
Crescentic	64 (23.3)	62 (23.4)	2 (40) ^a	
Mixed	59 (21.5)	59 (22.3)	0 (0) ^a	
Sclerotic	108 (39.3)	107 (40.4)	1 (20) ^a	
ANCA Renal Risk Score	84 (30.5)	81 (30.6)	3 (60) ^a	.523
Low	78 (28.4)	77 (29)	1 (20) ^a	
Moderate				
High				
Organ involvement				
Renal Limited Vasculitis	56 (20.4)	55 (20.8)	1 (10)	.693
Pulmonary involvement	140 (50.9)	136 (51.3)	4 (40)	.535
Cutaneous involvement	28 (10.2)	24 (9.1)	4 (40)	.012
Ophthalmologic involvement	20 (7.3)	19 (7.2)	1 (10)	.536
Ears, nose, and throat	84 (30.5)	82 (30.9)	2 (20)	.728
Cardiac involvement	12 (4.4)	11 (4.2)	1 (10)	.365
Gastrointestinal involvement	9 (3.2)	8 (3.0)	1 (10)	.287
Peripheral nervous system	44 (16)	43 (16.2)	1 (10)	1.000
Central nervous system	6 (2.2)	6 (2.3)	0 (0)	1.000
Induction therapy				
Cyclophosphamide	201 (73.1)	198 (74.7)	3 (30)	.005
Rituximab	65 (23.6)	59 (22.3)	6 (60)	.013
Plasma exchange	50 (18.2)	47 (17.7)	3 (30)	.396
Follow-up (months)	45 [17–94.5]	46 [18–98]	8.5 [4.8–22]	<.001
Relapse during follow-up	57 (20.7)	56 (32.6)	1 (10)	.693
Creatinine at last follow-up (mg/dl)	1.4 [1–2]	1.3 [1–2]	1.9 [1.5–2.3]	.191
Dialysis or kidney transplantation	64 (23.3)	62 (24.7)	2 (20)	1.000
Severe infection	60 (21.8)	58 (23.1)	2 (20)	1.000

Abbreviations: IF/TA, interstitial fibrosis/tubular atrophy; UPCR, urine protein-to-creatinine ratio; Quantitative data are presented as median [interquartile range] or mean (\pm SD) and qualitative data as *n* (%), as appropriate.

^aMissing data.

between MDS or classical crescent glomerulonephritis should be explored in a dedicated study.

Hence, auto-immunity seems to be a cornerstone in the setting of kidney injuries related to MDS. Extra-renal manifestations were almost systematically present when the renal disease occurred (80%). Skin (50%) and lungs (42%) were the most prevalent organs involved, with alveolar hemorrhage, purpura, and skin eruption, which was concordant with the Schwotzer *et al.* study in which half of the patients presented extra-renal manifestations [15].

In our study, auto-antibodies were detected in 11 patients, with nine patients having ANCA. Even if antinuclear

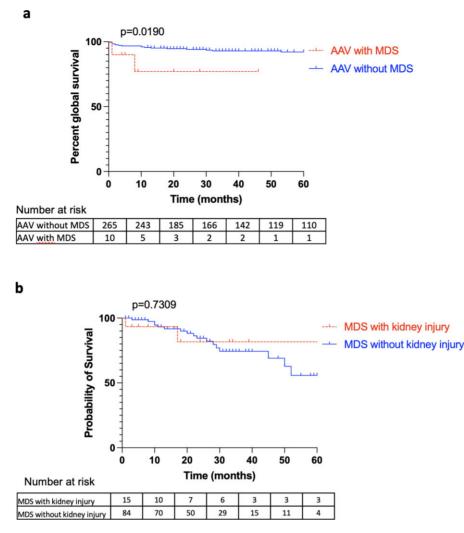

Figure 2: (a) Kaplan–Meier curve for the overall survival according to AAV with and without MDS. AAV with MDS group (n = 10). AAV without MDS group (n = 265). Last follow-up at 5 years. P = .0190, log rank test. (b) Kaplan–Meier curve for the overall survival according to MDS with and without kidney injury. MDS with kidney injury (n = 15). MDS without kidney injury (n = 84). Last follow-up at 5 years. P = .7309, log rank test.

antibodies were present in 23% of the patients with systemic and auto-immune manifestations related with MDS/CMML in the Mekinian *et al.* study, there was no statistically significant difference in the frequencies of various auto-antibodies in MDS/CMML patients with and without associated auto-immune disorders, except for anti-DNA antibodies [6, 20]. Contrary to CMML patients, MDS patients with auto-immune disorders did not have higher ANCA positivity [20].

In our study, the mortality rate was 20%, with three transformations toward AML, which was similar to another large cohort [15]. Among patients treated with azacitidine, two improved their renal function, and three worsened it, among whom two stayed on long-term hemodialysis. Overall, for the 13 patients with data after the renal treatment, renal function improved in eight patients (53%) and worsened in three (20%). Among the three patients who underwent renal replacement therapy (hemodialysis) at diagnosis, none recovered any renal function. Our results were similar to those of Schwotzer *et al.*, with 10 patients evolving to CKD 3 or 4, and 5 to end stage kidney disease at last follow-up. Thus, which patients with renal complications of MDS would benefit from hypomethylating agents remains to be determined. A prospective phase 2 study sponsored by the GFM assessed azacitidine efficacy and tolerance in patients with MDS and steroids dependent or refractory systemic inflammatory and auto-immune manifestations (SAID) [21]. In this prospective trial, 66% of MDS/CMML patients with SAID obtained SAID complete or partial response after six cycles of azacitidine. Thus, azacitidine may represent an interesting treatment for MDS/CMML patients with associated SAID, acting on both hematological disease and systemic inflammation.

The most represented subtypes of MDS were MDS-MLD and MDS-EB, two subgroups at high risk of transformation toward AML. Nevertheless, our analysis comparing MDS patients with and without kidney injury did not reveal a statistically significant difference in terms of prognosis and overall survival, this may be due to the difference of follow-up between the two groups. However, we noted that patients with a kidney injury tented to be more treated with a hypomethylating agent. Mekinian *et al.* showed in their study enrolling 123 patients, that MDS/CMML associated with systemic inflammatory and auto-immune disorders had worse baseline

Table 5: Characteristics of MDS according to t	he presence/absence of a kidney injury.
--	---

Variable	Total (n = 99)	MDS without kidney injury (n = 84)	MDS with kidney injury ($n = 15$) ^a	Р
Age (years)	78 [74–83]	78 [74–84]	75 [63–79]	.048
Male	61 (61.6%)	52 (61.9)	9 (60)	1.000
MDS type				
MDS-SLD	16 (16.2)	15 (17.9)	1 (7.1)	.455
MDS-MLD	39 (39.4)	32 (38.1)	7 (50)	.803
MDS-SLD-RS	8 (8.1)	8 (9.5)	0 (0)	.597
MDS-MLD-RS	5 (5)	5 (6)	0 (0)	1.000
MDS-EB	18 (18.2)	14 (16.7)	4 (28.6)	.282
MDS-5q-	5 (5)	4 (4.8)	1 (7.1)	.545
MDS-U	8 (8.1)	7 (8.3)	1 (7.1)	1.000
Dysplasia lineage number				
0	54 (58.1)	54 (64.3)	0 (0)	<.001
1	18 (19.4)	16 (19)	2 (22.2)	1.000
2	16 (17.2)	12 (14.3)	4 (44.4)	.044
3	5 (5.4)	2 (2.4)	3 (33.3)	.005
Blasts (%)	3 [1-4]	3 [1–4]	12 [0.5–17.5]	.111
Abnormal karyotype	36 (38.7)	32 (38.1)	4 (44.4)	.731
Neutrophils count (G/L)	2.5 [1.2–4.4]	2.6 [1.4-4.4]	2 [0.68–4.4]	.404
Hemoglobin (g/dL)	10 [9–11.7]	10.1 [9.2–11.8]	9.3 [7.8–10.4]	.044
Platelets (G/L)	139 [98–241]	137 [99–236]	184 [83–317]	.920
IPSS-R	2 [2–3]	2 [2–3]	2.3 [1.8–4]	.985
IPSS-R > 3.5	13 (14.3)	12 (14.3)	1 (14.3)	1.000
Specific hematologic treatment	28 (30)	22 (26.2)	6 (60)	.003
Transformation toward AML	10 (10.6)	7 (8.3)	3 (30)	.071
Time between MDS and AML (months)	10 [4.5–20.8]	10 [7–26]	0 [0–19]	.258
Follow-up (months)	23 [11–35]	23 [12–35]	8 [3–39]	.277

Abbreviations: AML, acute myeloid leukemia; IPSS-R, International Prognosis Scoring System-Revised; MDS-5q-, myelodysplastic syndrome with deletion 5q; MDS-EB, MDS with excess of blasts; MDS-MLD, multilineage dysplasia; MDS-RS, MDS with ring sideroblasts; MDS-SLD, single lineage dysplasia; MDS-U, undetermined. ^aMissing data.

prognostic factors than control MDS/CMML, but with a similar overall survival [6].

Limitations of this work are mainly due to its retrospective design and the small size of the cohort, even though this is the second largest published study to date. That is why it is not possible to completely rule out the hypothesis of a fortuitous association of renal diseases with MDS. To push the analysis further, the next objectives will be to collect kidney biopsies samples to characterize the pathological and molecular features of the kidney injuries associated with MDS.

The present study clearly indicates that the kidney, along with other organs, is target of auto-immunity in the setting of MDS. MDS are associated with systemic vasculitis, especially with a glomerular involvement such as AAV. A diagnosis of AAV in a patient with cytopenias, other than inflammatory anemia, should lead to research into a possible MDS.

SUPPLEMENTARY DATA

Supplementary data is available at Clinical Kidney Journal online.

FUNDING

None.

DATA AVAILABILITY STATEMENT

The data underlying this article will be shared on reasonable request to the corresponding author.

CONFLICT OF INTEREST STATEMENT

A.M. is investigator of CELGENE, ROCHE, CHUGAI funded trials with APHP, and Hôpital 15-20 promotion; A.M. received several fees for congress travels and expert use from LFB, SANOFI, SHIRE, and CELGENE.

REFERENCES

- Leung N, Bridoux F, Batuman V et al. The evaluation of monoclonal gammopathy of renal significance: a consensus report of the International Kidney and Monoclonal Gammopathy Research Group. Nat Rev Nephrol 2019;15:45–59.
- Arber DA, Orazi A, Hasserjian R et al. The 2016 revision to the World Health Organization classification of myeloid neoplasms and acute leukemia. Blood 2016;127:2391–405. https: //doi.org/10.1182/blood-2016-03-643544
- Cazzola M. Myelodysplastic syndromes. N Engl J Med 2020;383:1358–74. https://doi.org/10.1056/NEJMra1904794
- Fain O, Braun T, Stirnemann J et al. Manifestations systémiques et auto-immunes des syndromes myélodysplasiques. La Revue de Médecine Interne 2011;32:552–9. https: //doi.org/10.1016/j.revmed.2010.08.005
- Grignano E, Mekinian A, Braun T et al. Autoimmune and inflammatory diseases associated with chronic myelomonocytic leukemia: a series of 26 cases and literature review. Leuk Res 2016;47:136–41. https://doi.org/10.1016/j.leukres. 2016.05.013
- 6. Mekinian A, Grignano E, Braun T et al. Systemic inflammatory and autoimmune manifestations associated with

myelodysplastic syndromes and chronic myelomonocytic leukaemia: a French multicentre retrospective study. *Rheumatology (Oxford)* 2016;**55**:291–300. https://doi.org/10. 1093/rheumatology/kev294

- Wesner N, Drevon L, Guedon A et al. Gastrointestinal Behcet's-like disease with myelodysplastic neoplasms with trisomy 8: a French case series and literature review. *Leuk Lymphoma* 2019;60:1782–8.
- Morschhauser F, Wattel E, Pagniez D et al. Glomerular injury in chronic myelomonocytic leukemia. *Leuk Lymphoma* 1995;18:479–83.
- Saitoh T, Murakami H, Uchiumi H et al. Myelodysplastic syndromes with nephrotic syndrome. Am. J. Hematol 1999;60:200–4. https://doi.org/10.1002/(SICI) 1096-8652(199903)60:3%3c200::AID-AJH6%3e3.0.CO;2-0
- Paydas S, Paydas S, Tuncer I et al. A case with membranous glomerulonephritis and myelodysplastic syndrome. Nephron 1992;62:231–2.
- Enright H, Jacob HS, Vercellotti G et al. Paraneoplastic autoimmune phenomena in patients with myelodysplastic syndromes: response to immunosuppressive therapy. Br J Haematol 1995;91:403–8. https://doi.org/10.1111/j.1365-2141. 1995.tb05310.x
- Apostolou T, Sotsiou F, Pappas C et al. Atheroembolic renal disease and membranous nephropathy, in a patient with myelodysplastic syndrome, eosinophilia, and trisomy 8. Nephrol Dial Transplant 2002;17:1336–8. https://doi.org/10. 1093/ndt/17.7.1336
- Ko KI, Lee MJ, Doh FM et al. Membranous glomerulonephritis in a patient with myelodysplastic syndrome-refractory cytopenia with multilineage dysplasia. Kidney Res Clin Pract 2013;32:134–7. https://doi.org/10.1016/j.krcp.2013.06.001
- 14. Komatsuda A, Miura I, Ohtani H et al. Crescentic glomerulonephritis accompanied by myeloperoxidaseantineutrophil cytoplasmic antibodies in a patient having

myelodysplastic syndrome with trisomy 7. Am J Kidney Dis 1998;**31**:336–40. https://doi.org/10.1053/ajkd.1998.v31. pm9469507

- Schwotzer N, Provot F, Ville S et al. Spectrum of kidney involvement in patients with myelodysplastic syndromes. *Kidney Intl Rep* 2021;6:746–54. https://doi.org/10.1016/j.ekir. 2020.12.030
- Roupie AL, Guedon A, Terrier B et al. Vasculitis associated with myelodysplastic syndrome and chronic myelomonocytic leukemia: French multicenter case-control study. Semin Arthritis Rheum 2020;50:879–84. https://doi.org/10. 1016/j.semarthrit.2020.07.002
- Boudhabhay I, Delestre F, Coutance G et al. Reappraisal of renal arteritis in ANCA-associated Vasculitis: clinical characteristics, pathology, and outcome. JASN 2021;32:2362–74. https://doi.org/10.1681/ASN.2020071074
- Inker LA, Astor BC, Fox CH et al. KDOQI US commentary on the 2012 KDIGO clinical practice guideline for the evaluation and management of CKD. Am J Kidney Dis 2014;63:713–35. https://doi.org/10.1053/j.ajkd.2014.01 .416
- Levin A, Stevens PE. Summary of KDIGO 2012 CKD Guideline: behind the scenes, need for guidance, and a framework for moving forward. *Kidney Int* 2014;85:49–61. https://doi.org/10. 1038/ki.2013.444
- Fraison JB, Grignano E, Braun T et al. Autoantibodies in myelodysplastic syndromes and chronic myelomonocytic leukemia. Leuk Lymphoma 2019;60: 2594–6.
- Mekinian A, Zhao LP, Chevret S et al. A Phase II prospective trial of azacitidine in steroid-dependent or refractory systemic autoimmune/inflammatory disorders and VEXAS syndrome associated with MDS and CMML. Leukemia 2022;36:2739–42. https://doi.org/10.1038/ s41375-022-01698-8

Received: 19.3.2024; Editorial decision: 16.6.2024

[©] The Author(s) 2024. Published by Oxford University Press on behalf of the ERA. This is an Open Access article distributed under the terms of the Creative Commons Attribution License (https://creativecommons.org/licenses/by/4.0/), which permits unrestricted reuse, distribution, and reproduction in any medium, provided the original work is properly cited.