



## **Early Transcatheter Heart Valve Pannus Leading to Coronary Obstruction Managed With Orthotopic Chimney Stenting**

Mariama Akodad, Anthony Chuang, Abdul Ihdayhid, Andrew Chatfield, Jonathon Leipsic, Anson Cheung, David A. Wood, Anthony Della Siega, M. Bilal Iqbal, John Webb, et al.

### **► To cite this version:**

Mariama Akodad, Anthony Chuang, Abdul Ihdayhid, Andrew Chatfield, Jonathon Leipsic, et al.. Early Transcatheter Heart Valve Pannus Leading to Coronary Obstruction Managed With Orthotopic Chimney Stenting. Canadian Journal of Cardiology (CJC) : official journal of the Canadian Cardiovascular Society (CCS), 2022, 4 (5), pp.509-511. <10.1016/j.cjco.2022.01.008>. <hal-04547242>

**HAL Id: hal-04547242**

**<https://hal.science/hal-04547242v1>**

Submitted on 15 Apr 2024

**HAL** is a multi-disciplinary open access archive for the deposit and dissemination of scientific research documents, whether they are published or not. The documents may come from teaching and research institutions in France or abroad, or from public or private research centers.

L'archive ouverte pluridisciplinaire **HAL**, est destinée au dépôt et à la diffusion de documents scientifiques de niveau recherche, publiés ou non, émanant des établissements d'enseignement et de recherche français ou étrangers, des laboratoires publics ou privés.



Distributed under a Creative Commons CC BY 4.0 - Attribution - International License

## Images in Cardiology

# Early Transcatheter Heart Valve Pannus Leading to Coronary Obstruction Managed With Orthotopic Chimney Stenting

Mariam Akodad, MD, PhD,<sup>a</sup> Anthony Chuang, MD, MMed,<sup>a</sup> Abdul Idayhid, MD, PhD,<sup>a</sup>  
Andrew G. Chatfield, MBChB,<sup>a</sup> Jonathon Leipsic, MD,<sup>a</sup> Anson Cheung, MD,<sup>a</sup>  
David A. Wood, MD,<sup>a</sup> Anthony Della Siega, MD,<sup>b</sup> M. Bilal Iqbal, MD, PhD,<sup>b</sup>  
John G. Webb, MD,<sup>a</sup> and Janarthanan Sathananthan, MBChB, MPH<sup>a</sup>

<sup>a</sup> Centre for Heart Valve Innovation, Centre for Cardiovascular Innovation, St. Paul's Hospital, University of British Columbia, Vancouver, British Columbia, Canada

<sup>b</sup> Royal Jubilee Hospital, Victoria, British Columbia, Canada

A 78-year-old woman was admitted with acute coronary syndrome 6 months after transcatheter aortic valve replacement (TAVR) with a 26-mm Evolut R transcatheter heart valve (THV; Medtronic, Minneapolis, MN). Coronary angiography was challenging, and only nonselective images were obtained. She was treated with dual antiplatelet therapy and therapeutic anticoagulation. However, despite aggressive antithrombotic management for 1 week, she continued to deteriorate and was eventually referred to our centre with refractory angina and rising troponin up to 2432 ng/L (normal: < 14 ng/L).

An urgent cardiac computed tomography (CT) scan showed extensive pannus on the THV frame, expanding up to the level of the coronary arteries and the THV commissure posts positioned in front of both coronary artery ostia (Fig. 1, A and B). Thrombus was also highlighted in the sinuses of Valsalva, as a consequence of impaired flow caused by the tissue ingrowth. The patient was deemed to be at prohibitive risk for surgery, due to a porcelain aorta. Considering the critical presentation, with worsening symptoms and dynamic electrocardiogram changes in the anterior leads, she was referred for percutaneous coronary intervention to improve left main perfusion.

A 6 Fr Judkins Left (Cordis, FL) 3.0 guiding catheter was unable to cross the THV struts, with widespread ST depression on the electrocardiogram, while the guiding catheter was interacting with the THV frame (Fig. 2A). After wiring the left anterior descending artery, a Guideliner (Vascular Solutions, Morrisville, NC) was advanced over a 2.5 x 12-mm balloon (Fig. 2B; Video 1 , view video online). A first

## Novel Teaching Points

- CT scanning is key to guiding coronary access and understanding the mechanism of acute coronary syndrome in patients with previous TAVR.
- Guideliner may be of help in facilitating coronary access and stent delivery through the THV struts.
- Orthotopic chimney stenting may be an acceptable alternative to surgery in cases with coronary access impairment and prohibitive surgical risk.
- A double layer of stent may improve radial strength at the THV strut level.

3.5 x 28-mm drug-eluting stent was implanted from the left anterior descending artery back across the THV strut (Fig. 2C; Video 2 , view video online). Despite stent reinflation at high pressure, a significant waist at the level of the THV strut was noted, and the decision was made to implant a second overlapping stent to improve radial strength at this level. Intravascular imaging was not performed, as the stent under expansion was visible angiographically, and to avoid any potential for stent distortion. A second overlapping 4 x 12-mm stent then was inserted from the left main carina back into the THV frame, to improve radial strength, and post-dilated with a 4.5-mm noncompliant balloon with an excellent angiographic result and immediate resolution of chest pain and ST depression (Fig. 2D; Videos 3 and 4, , view videos online). Given the complete resolution of symptoms and right coronary artery small diameter, this was managed medically. The patient was discharged under oral anticoagulation (rivaroxaban) and clopidogrel. Follow-up with alternated CT scan and stress test was recommended. At 6-month follow-up, the patient was asymptomatic, and a CT scan confirmed stent patency.

Received for publication November 11, 2021. Accepted January 24, 2022.

**Ethics Statement:** The research reported has adhered to the relevant ethical guidelines.

Corresponding author: Janarthanan Sathananthan, St. Paul's Hospital, 1081 Burrard St, Vancouver, British Columbia V6Z 1Y6, Canada.

E-mail: [jsathananthan@providencehealth.bc.ca](mailto:jsathananthan@providencehealth.bc.ca)

See page 511 for disclosure information.

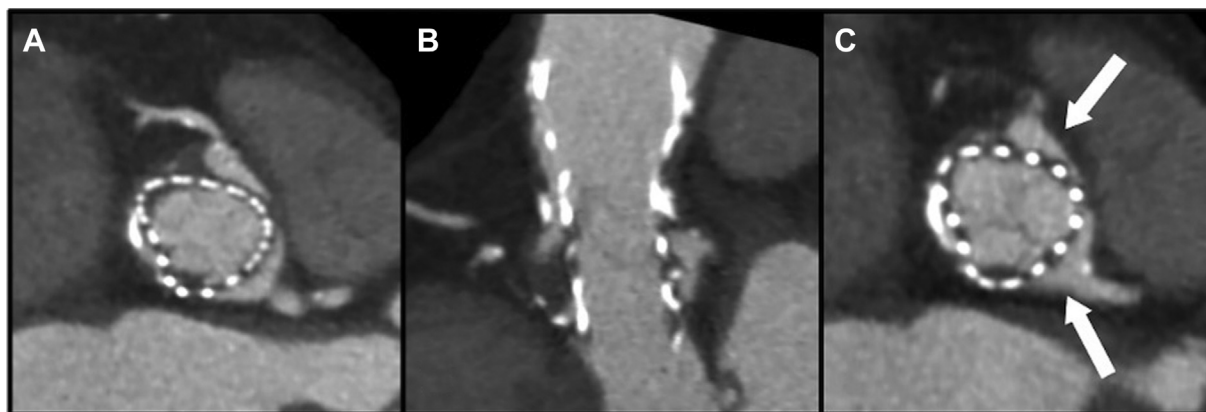

**Figure 1.** (A, B) Thrombus and pannus formation on the Evolut R transcatheter heart valve (Medtronic, Minneapolis, MN). (C) The transcatheter heart valve neo-commissure in front of the coronary ostia (**white arrows**).

Coronary access may be challenging after TAVR, with 16% of commissural misalignment reported with the Evolut R THV.<sup>1,2</sup> Commissural alignment may be improved with the Evolut platform, according to recent recommendations, including the positioning of the flush port at the “3 o’clock”

position and the use of the cusp-overlap view for THV positioning.<sup>3</sup> The CT scan may be useful to define the mechanism of post-TAVR angina and to guide subsequent coronary intervention.<sup>1,2</sup> The orthotopic chimney-stenting, allowing coronary stenting through the THV struts, has

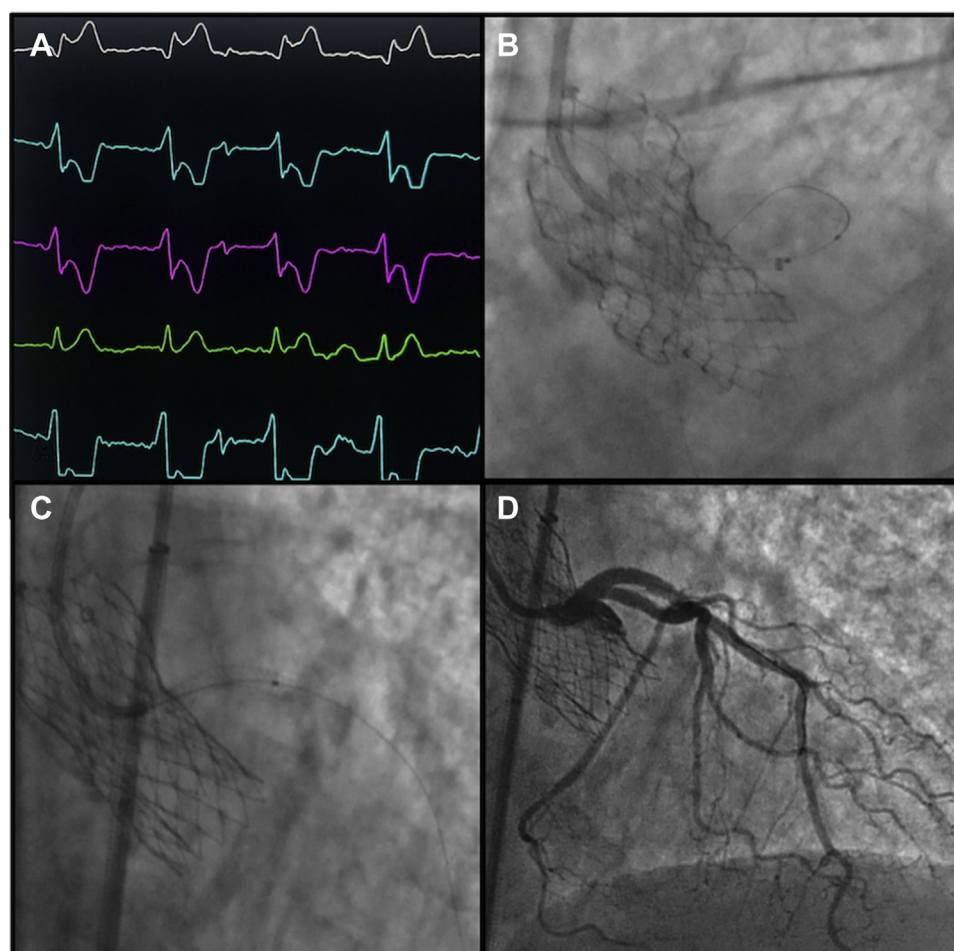

**Figure 2.** (A) Electrocardiogram changes during catheter interaction with the Evolut R transcatheter heart valve (Medtronic, Minneapolis, MN). (B) Guidewire (Vascular Solutions, Morrisville, NC) advanced into left main artery over coronary balloon. (C) Implantation of first stent. (D) Final angiographic result.

been described previously and may be facilitated using a shorter guiding catheter and a Guideliner.<sup>4,5</sup>

### Funding Sources

The authors have no funding sources to declare.

### Disclosures

A.G.C. is funded by the New Zealand Heart Foundation and the John Ormiston Scholarship. J.S. is a consultant to Edwards Lifesciences and Medtronic. M.A. received research grants from Fédération Française de Cardiologie, Biotronik, and Medtronic. J.L. holds institutional research core lab agreements with Medtronic, Edwards Lifesciences, Abbott, Boston Scientific, and Pi CARDIA. J.G.W. is a consultant to Edwards Lifesciences. The other authors have no conflicts of interest to disclose.

### References

1. Ochiai T, Chakravarty T, Yoon S-H, et al. Coronary access after TAVR. *JACC Cardiovasc Interv* 2020;13:693-705.

2. Abdelghani M, Landt M, Traboulsi H, Becker B, Richardt G. Coronary access after TAVR with a self-expanding bioprosthesis: insights from computed tomography. *JACC Cardiovasc Interv* 2020;13:709-22.
3. Tang GHL, Zaid S, Fuchs A, et al. Alignment of transcatheter aortic-valve neo-commissures (ALIGN TAVR): impact on final valve orientation and coronary artery overlap. *JACC Cardiovasc Interv* 2020;13:1030-42.
4. Yudi MB, Sharma SK, Tang GHL, Kini A. Coronary angiography and percutaneous coronary intervention after transcatheter aortic valve replacement. *J Am Coll Cardiol* 2018;71:1360-78.
5. Burzotta F, Kovacevic M, Aurigemma C, et al. An “orthotopic” snorkel-stenting technique to maintain coronary patency during transcatheter aortic valve replacement. *Cardiovasc Revasc Med* 2021;28:94-7.

### Supplementary Material

To access the supplementary material accompanying this article, visit *CJC Open* at <https://www.cjopen.ca/> and at <https://doi.org/10.1016/j.cjco.2022.01.008>.