

Quantitative dual isotope 123iodine/99mTc-MIBI scintigraphy: A new approach to rule out malignancy in thyroid nodules

Hamza Benderradji, Amandine Beron, Jean-Louis Wémeau, Bruno Carnaille, Laurent Delcroix, Christine Do Cao, Clio Baillet, Damien Huglo, Georges Lion, Samuel Boury, et al.

▶ To cite this version:

Hamza Benderradji, Amandine Beron, Jean-Louis Wémeau, Bruno Carnaille, Laurent Delcroix, et al.. Quantitative dual isotope 123iodine/99mTc-MIBI scintigraphy: A new approach to rule out malignancy in thyroid nodules. Annales d'Endocrinologie = Annals of Endocrinology, 2021, 82 (2), pp.83-91. 10.1016/j.ando.2021.03.003. hal-04525532

HAL Id: hal-04525532 https://hal.science/hal-04525532v1

Submitted on 22 Jul 2024

HAL is a multi-disciplinary open access archive for the deposit and dissemination of scientific research documents, whether they are published or not. The documents may come from teaching and research institutions in France or abroad, or from public or private research centers. L'archive ouverte pluridisciplinaire **HAL**, est destinée au dépôt et à la diffusion de documents scientifiques de niveau recherche, publiés ou non, émanant des établissements d'enseignement et de recherche français ou étrangers, des laboratoires publics ou privés.



Distributed under a Creative Commons Attribution - NonCommercial 4.0 International License

Quantitative dual isotope ¹²³iodine/^{99m}Tc-MIBI scintigraphy: a new approach to rule out malignancy in thyroid nodules

Scintigraphie au ^{99m}Tc-MIBI combinée à l'iode 123 : une nouvelle approche pour l'exclusion de malignité des nodules thyroïdiens

Authors:

Hamza Benderradji ^{1,2}, Amandine Beron ³, Jean-Louis Wémeau ¹, Bruno Carnaille ⁴, Laurent Delcroix³, Christine Do Cao ¹, Clio Baillet ³, Damien Huglo ^{3,5}, Georges Lion ³, Samuel Boury ⁶, Jean-Félix Cussac ⁶, Robert Caiazzo ^{4,7}, François Pattou ^{4,7}, Emmanuelle Leteurtre ^{8,9}, Marie-Christine Vantyghem ^{1,7}, Miriam Ladsous ^{1,10}

- (1) Department of Endocrinology, Diabetology, and Metabolism, Lille University Hospital, Lille, France.
- (2) Lille University, Inserm, U 1172, Lille, France.
- (3) Department of Nuclear Medicine, Lille University Hospital, Lille, France.
- (4) Department of General and Endocrine Surgery, Lille University Hospital, Lille, France.
- (5) Lille University, Inserm, U 1189, Lille, France.
- (6) Department of Radiology, Lille University Hospital, Lille, France.
- (7) Lille University, Inserm, U1190-EGID, Lille, France.
- (8) Department of Pathology, Lille University Hospital, Lille, France.
- (9) Lille University, CNRS, UMR9020, Inserm, U1277 CANTHER Cancer Heterogeneity, Plasticity and Resistance to Therapies, Lille, France.
- (10) Department of Endocrinology, Valenciennes General Hospital, France

Corresponding author:

- Dr. Hamza Benderradji
- Department of Endocrinology, Diabetology and Metabolism
- Lille University Hospital
- 1 Place de Verdun 59045 Lille Cedex, France
- hamza.benderradji@inserm.fr

+33 (0)6 13 18 50 31

1 Abstract

Background: The aim of this study was to evaluate the role of dual isotope
 ¹²³Iodine/^{99m}Tc-MIBI thyroid scintigraphy (IMS) in discriminating between malignant and
 benign suspect nodules using quantitative analysis methods.

5 **Methods:** 35 consecutive patients with thyroid nodules of indeterminate or non-6 diagnostic cytology and cold on ¹²³Iodine scintigraphy (10 Bethesda I, 24 Bethesda III-IV,

1 in which cytology was impossible) underwent IMS between 2017 and 2019 with uptake guantification at two time points ahead of thyroidectomy: early and late. Images were

quantification at two time points ahead of thyroidectomy: early and late. Image
 analyzed by two blinded physicians

10 **Results:** 12 nodules were malignant and 23 benign on histopathology. Mean uptake

values were lower in benign than in malignant nodules at both time points: early, 8.7 ± 4.1 versus 12.9 ±3.5 (p=0.005); and late, 5.3 ± 2.7 versus 7.7 ±1.1 (p=0.008). Inter-observer

reproducibility was excellent. The intraclass correlation coefficient was 0.86 in benign and rate = 0.0000

14 0.92 in malignant lesions on the early readings and 0.94 and 0.85 respectively on the late

- readings. The optimal cut-off to exclude malignancy on late reading was 5.9, with sensitivity, specificity, positive predictive value, negative predictive value and accuracy of respectively, 100%, 65.2%, 60%, 100% and 77.1%.
- 18 **Conclusion:** Despite some study limitations, quantitative analysis of ^{99m}Tc-MIBI thyroid
- 19 scintigraphy had a good reproducibility, which could help to rule out malignancy in non-

20 diagnostic or indeterminate thyroid nodules and thereby reducing the number of patients

21 undergoing unnecessary surgery when late uptake is below 5.9.

2223 Résumé

Contexte : L'objectif de cette étude est d'évaluer l'apport de la Scintigraphie au 99mTc MIBI combinée à l'Iode 123 (SMI) avec quantification de fixation, dans la discrimination
 bénin-malin des nodules thyroïdiens (NT) suspects.

Patients et méthodes : 35 patients consécutifs, porteurs d'un NT posant un problème diagnostique de malignité (10 NT Bethesda I, 24 NT Bethesda III-IV, 1 NT d'étude cytologique impossible) ont effectué une SMI avec mesure de la captation du traceur à deux temps d'acquisition précoce (TP) et tardif (TT) avant thyroïdectomie entre 2017 et 2019. L'analyse des images de SMI a été réalisée en aveugle par deux praticiens.

32 Résultats : 12 nodules étaient malins et 23 bénins en analyse histologique. La moyenne (écart-type) de la mesure de captation du ^{99m}Tc-MIBI était plus élevée dans les cancers 33 34 au TP (12,9 ± 3,5 vs. 8,7 ± 4,1 ; p=0,005) comme au TT (7,7 ± 1,1 vs. 5,3 ± 2,7 ; p=0,008). La reproductibilité inter-observateurs était parfaite. Le coefficient de 35 corrélation intra-classe était de 0.86 (lésions bénignes) et 0.92 (lésions malignes) pour le 36 37 TP, et de 0,94 (lésions bénignes) et 0,85 (lésions malignes) pour le TT. Le seuil optimal 38 de mesure de captation au TT pour l'exclusion de malignité a été fixé à 5.9. La sensibilité, spécificité, valeur prédictive positive, valeur prédictive négative, et précision 39 40 de ce seuil étaient respectivement de 100%, 65,2%, 60%, 100% et 77,1% pour différencier un NT bénin et malin. 41

42 **Conclusion :** Malgré certaines limites, l'analyse quantitative de la scintigraphie 43 thyroïdienne au ^{99m}Tc-MIBI est reproductible et pourrait contribuer à exclure la malignité 44 des nodules thyroïdiens suspects, réduisant ainsi le nombre de thyroïdectomies inutiles 45 lorsque la mesure de captation au TT est inférieure à 5,9.

46 47

48 **Keywords:** thyroid nodule, indeterminate or non-diagnostic cytology, ^{99m}Tc-MIBI 49 scintigraphy, malignancy, surgery

50 **Mots clés :** nodule thyroïdien, cytologies indéterminées ou non diagnostiquées, 51 scintigraphie au ^{99m}Tc-MIBI, malignité, chirurgie

53

54

55 Background

56 Thyroid nodules are a common clinical problem. Epidemiologic studies have shown that the 57 prevalence of palpable thyroid nodules is approximately 5% in women and 1% in men living in 58 iodine-sufficient parts of the world [1].

59 Both European and American guidelines suggest fine-needle aspiration cytology (FNAC) in combination with ultrasonography (US) for the evaluation of malignancy in thyroid nodules [2-60 61 4]. Published data suggest that FNAC has a sensitivity ranging from 65% to 98%, a specificity from 62 72% to 100%, and an overall accuracy of 75% to 90%. Nevertheless, like any other test, FNAC has 63 its limitations and diagnostic traps [5]. In 2–16% of cases, cytology is non-diagnostic and is 64 classified Bethesda category I, i.e., with insufficient material for diagnosis. Moreover, in 5–20% of 65 cases, it is not possible to discriminate between benign and malignant nodules because of an undetermined cytology, including atypia of undetermined significance/follicular lesion of 66 67 undetermined significance, i.e., Bethesda category III, or because of follicular 68 neoplasm/suspicious for follicular neoplasm, i.e., Bethesda category IV. The risk of malignancy 69 varies from 5% to 10% for non-diagnostic cytology and from 6% to 40% for indeterminate 70 cytology based on the 2017 revision of the Bethesda System for Reporting Thyroid Cytopathology 71 [6]. About 60–95% of patients who underwent thyroidectomy because of non-diagnostic 72 cytology or indeterminate cytology turned out to have a benign lesion at histological evaluation 73 [7,8]. Hence, the use of a non-invasive approach is necessary.

In the last two decades, other methods such as molecular testing, nuclear medicine scans, either alone or in combination (i.e. ¹³¹Iodine or ¹²³Iodine or Technetium-99mmethoxyisobutylisonitrile [^{99m}Tc-MIBI] scans combined with either ²⁰¹Thallium or ^{99m}Tcmethoxyisobutylisonitrile or ^{99m}Tc-tetrofosmin), have been used for that purpose.

^{99m}Tc-MIBI is a lipophilic cation that enters the cytoplasm via thermodynamic driving forces and penetrates the mitochondria using the electrical gradient generated by a high negative inner transmembrane mitochondrial potential. The mechanism of cellular ^{99m}Tc-MIBI accumulation has been reported to depend on the size of a tumor, cellular proliferation, the blood flow within it, and the richness of mitochondria in the tumor cells [9,10].

83 ^{99m}Tc-MIBI has been increasingly used to investigate thyroid nodules in order to differentiate 84 between benign and malignant nodules. However, to assess 99mTc-MIBI retention within the 85 nodules, a majority of authors chose a visual analysis method [11–13]. Two recent meta-analyses 86 with more than 20 studies and including nearly 2000 patients drew similar statements [12,13]. 87 They concluded that ^{99m}Tc-MIBI scintigraphy has good sensitivity (85.1 to 87%) but inconstancy 88 and often poor specificity (45.7 to 78%) for predicting the histological malignancy of thyroid 89 nodules. However, as reported in some prospective studies [14,15], adding a quantitative 90 analysis to assess the tracer kinetic by calculating the retention or washout index may increase 91 diagnostic accuracy.

In many published studies, ^{99m}Tc-MIBI scintigraphy was combined with ^{99m}Tc-pertechnetate,
 whereas ¹²³Iodine is more sensitive and allows better selection of cold thyroid nodules in
 comparison with 99mTc-pertechnetate [16].

The aim of this study was to evaluate the diagnostic performance of dual isotope ¹²³Iodine/^{99m}Tc-MIBI scintigraphy using quantitative analysis in discriminating malignant from benign nodules with indeterminate or non-diagnostic cytology, while verifying the inter-observer reproducibility of the technique.

99

100 Patients and methods

101 a) Study design

A retrospective study was conducted at Lille University Hospital, which recruited patients who had undergone exploration of a thyroid nodule that presented diagnostic difficulty. In cases of difficult diagnosis, patients were offered to undergo a dual isotope ¹²³lodine/^{99m}Tc-MIBI scintigraphy. All patients gave their written informed consent before this procedure. Such cases were discussed in dedicated multidisciplinary meetings. The best treatment option was chosen by the medical and surgical team based on the available guidelines [17] including age, nodule size and progression and the patient's final decision.

Only patients who had been operated were analyzed in this study; they were divided into two groups, benign or malignant thyroid nodules, according to the results of the final pathological analysis after surgery, to assess the performance of dual isotope ¹²³lodine/^{99m}Tc-MIBI thyroid scintigraphy in discriminating malignant from benign nodules using quantitative analysis.

113 This study followed the tenants of the Declaration of Helsinki and was approved by the Ethics

114 Committee (N°: DEC19-549) of the Lille University Hospital.

115 **b)** Patients

116 From May 2017 to December 2019, 71 patients were referred from the Endocrinology and

117 Metabolism Department to the Nuclear Medicine Department for thyroid nodule diagnosis with

118 dual isotope ¹²³Iodine/^{99m}Tc-MIBI scintigraphy (Figure 1).

- 119 **b.1)** Inclusion and exclusion criteria
- 120 Inclusion criteria

121 **A.** TSH levels: 0.4 - 4 mU/L.

B. Nodule > 10 mm in the largest diameter for a multinodular goiter, predominantly solid on
US.

124 C. A cytological diagnosis of class I, III or IV according to the Bethesda classification system; or
 125 FNAC impossible due to the position of the nodule.

127	Exclusion criteria
128	A. Indifferent and hot nodules at ¹²³ I evaluation on dual isotope scintigraphy.
129	B. Non-operated patients.
130	c) Study outcomes
131	All patients underwent physical examination, biological thyroid assays (TSH, FT4, FT3),
132	thyroid US, FNAC (except one patient with an inaccessible nodule) and dual isotope
133	¹²³ Iodine/ ^{99m} Tc-MIBI scintigraphy.
134	c.2.1) Ultrasonography
135	Ultrasound imaging of the thyroid gland and neck region was performed with a high
136	frequency linear ultrasound transducer (ATOSHIBA/Aplio XG™ SSA790A). Thyroid nodules were
137	assessed according to the European Thyroid Imaging Reporting and Data System (EU-TIRADS)
138	classification (EU-TIRADS 1: normal, EU-TIRADS 2: benign, EU-TIRADS 3: low risk of malignancy,
139	EU-TIRADS 4: intermediate risk of malignancy, EU-TIRADS 5: high risk of malignancy) [18].
140	c.2.2) Fine-needle aspiration cytology
141	Fine-needle aspiration cytology was indicated according to the criteria recommended by the
142	European and French Societies of Endocrinology [2,4]. FNAC was performed with US guidance.
143	Cytological results were classified according to the Bethesda system [6].
144	c.2.3) Dual isotope scintigraphy
145	Dual isotope scintigraphy was carried out in the same day. The total exam time was two and
146	half hours with a radiation dose of about 7.7 millisieverts (mSv) mSv, equivalent to the dose
147	received during a non-injected computed tomography of the abdomen.
148	Thyroid scintigraphy was carried out using a gamma camera equipped with a low-energy
149	pinhole collimator. Radioiodine (5.5 MBq of ¹²³ I) was injected first, and ^{99m} Tc-MIBI (555 MBq)

150 was injected 90 minutes later. Dual isotope static scans in the anterior projection of the neck

151 were performed 20 minutes (early scan) and 60 minutes (late scan) after ^{99m}Tc-MIBI injection.

152 The acquisition time was set at 600 seconds with a 15% window centered on the 140keV peak

and a second 15% window centered on the 163keV peak. The focal length (distance between

154 the collimator and the patient's neck) was constant (6 cm) and checked each time.

In ¹²³Iodine scintigraphy, thyroid nodules were assessed as being either 1) hyperfunctioning,
i.e., hot (uptake in the nodule is greater than uptake in normal thyroid tissue); 2) indifferent, i.e.,
warm (uptake in the nodule is equal to uptake in normal thyroid tissue); or 3) hypofunctioning,
i.e., cold (uptake in the nodule is less than uptake in normal thyroid tissue).

^{99m}Tc-MIBI scintigraphy was always interpreted comparatively with ¹²³Iodine scintigraphy to exclude indifferent and hot nodules. Scintigraphies were analyzed by two nuclear medicine physicians (AB & LD) who were blinded for clinical data and results of the cytological analysis.

162

163 Quantitative analysis

¹²³lodine and ^{99m}Tc-MIBI images (early and late) were displayed on the same screen for better precision in drawing the region of interest (ROI). A quantitative analysis was also performed by drawing the ROI around the nodule and then mirroring the ROI outside the thyroid to subtract the background activity (figure 1 in supplementary data). ROIs were created on early images and successively copied on delayed ones.

Parameters derived from ROI analysis were the mean ^{99m}Tc-MIBI nodular uptake, pixel
 nodular number, mean ^{99m}Tc-MIBI background uptake and pixel background number.

171 The mean count in each ROI was determined, and early and late uptake results (ER and LR) 172 were calculated as follows:

173

• Early uptake result (ER) = mean nodular ^{99m}Tc-MIBI uptake – mean background ^{99m}Tc-

- 174 MIBI uptake (early scans, 20 minutes after injection)
- Late uptake result (LR) = mean nodular ^{99m}Tc-MIBI uptake mean background ^{99m}Tc-MIBI
 uptake (late scans, 60 minutes after injection)
- The MIBI washout index (WOind) was calculated as a percentage reduction value of the mean ^{99m}Tc-MIBI nodular uptake between early (+ 20 minutes) and late (+ 60 minutes)
 scans. WOind = [(LR/ER) X 100) 100].
- 180
- 181 c.2.4) Surgery and pathology

Patients underwent total thyroidectomy on the basis of clinical, ultrasonographic and/or cytological criteria. A final histologic diagnosis was obtained after examination of permanent sections of the surgical specimens and served as the reference standard for establishing either the presence or the absence of thyroid malignant tumors.

186 d) Statistical analysis

Normality of distribution was assessed using histograms and the Shapiro-Wilk test. Quantitative variables were expressed as means (standard deviation) in the case of a normal distribution; otherwise, the median (interquartile range) was used. Categorical variables were expressed as numbers (percentage). Comparisons between the two groups were made using the Student's t-test for Gaussian continuous variables, the Mann-Whitney U test for non-Gaussian continuous variables and the Chi-squared test (or Fisher's exact test for expected cell frequency < 5) for categorical variables, as appropriate.

Receiver operating characteristic (ROC) analysis was also performed to determine the LR threshold below which malignant thyroid nodules could be ruled out. The area under the curve (AUC) was calculated to assess the overall accuracy of ^{99m}Tc-MIBI scintigraphy quantitative analysis.

We used the intraclass correlation coefficient (ICC) to assess inter-observer reproducibility of quantitative analysis; the ICC is rated good between 0.75 to 0.90 and excellent for values greater than 0.90.

201 Statistical analyses were performed using Graphpad-Prism 7.0 a software, and for ICC 202 analysis, SPSS Version 23 (IBM SPSS Inc., Chicago, IL, USA) using a two-way-random-model. A 203 two-sided p-value of <0.05 was considered statistically significant.

204

205 **Results**

The study design flow chart is presented in Figure 1. Seventy-one patients underwent a dual isotope scintigraphy. Of these patients, 5 were excluded because of the presence of a hot nodule, 16 because of indifferent nodules at ¹²³iodine scintigraphy, and 15 because no surgery was performed; therefore 35 patients were included in our study. Demographic, ultrasonographic, cytologic, scintigraphic and pathological data of the 35 patients were summarized in tables 1 and 2 in supplementary data.

212

a) Ultrasound

214 Most of the thyroid nodules were classified as EU-TIRADS 4 (n=18; 51.4%), ten (28.5%) were 215 EU-TIRADS 3, and seven (20%) were EU-TIRADS 5 (Table 1).

216

217 b) Fine-needle aspiration cytology

FNAC was available for 34 (96.5%) patients, since one patient had an inaccessible nodule. The
cytology results of 19 (55.8%) nodules were classified as Bethesda category IV, 5 (14.7%) were
Bethesda III, and 10 (29.4%) were Bethesda I (Table 1).

221

c) Final histological diagnosis
 The final histological diagnoses of the thyroidectomy specimens (our reference/gold standard)

were 23 (65.7%) benign nodules and 12 (34.2%) malignant nodules (Table 2).

225 The malignant nodules were predominantly papillary thyroid carcinomas (n=6; 50%) and

follicular variants of papillary thyroid carcinomas (n=3; 25%). Among the remaining malignant

nodules, two were a Hürthle cell carcinomas and one was follicular thyroid carcinoma.

228 Of the 23 patients with benign nodules, 10 had colloid nodular goiters, 10 follicular adenomas,

and 3 Hürthle cell adenomas.

230 d) Comparison between benign and malignant thyroid nodule groups

The mean age at nodule discovery was higher in the benign than in the malignant lesion group (mean age in years ±SD, respectively, 51.6 ±14.1 and 38.9 ± 15.7; p= 0.02). The mean TSH was not significantly different between the malignant and the benign nodule groups (mean of TSH in μ IU/mL ± SD, respectively, 1.01 ± 0.31 and 1.29 ± 0.50; p=0.05) (Table 1).

235

d.1) Ultrasound

The mean largest diameter of the thyroid nodules was not different between the benign and malignant lesions (32 ± 13.2 mm and 38.5 ± 12.9 mm, respectively; p = 0.16). The majority of malignant (8/12; 66.6%) and benign (10/23; 43.4%) nodules were classified EU-TIRADS 4.

240

241 d.2) Fine-needle aspiration cytology

The prevalence of malignancy was 42.1% (8/19) in nodules with a Bethesda category IV cytology, 20% (1/5) in nodules with a Bethesda category III cytology and 27.3 % (3/11) in a Bethesda category I cytology.

245 Most nodules with malignant histology had a Bethesda category IV cytology result (n=8; 66.6%),

246 25% (3/12) were Bethesda I and one nodule was Bethesda III. Of the 23 nodules with benign

histology, 11 (50%) had a Bethesda category IV cytology result, 4 (18.2%) were Bethesda III, and 7

248 (31.8%) were Bethesda I. FNAC had not been performed in one patient because of an

inaccessible nodule.

- 250
- 251

d.3) Quantitative analysis of ^{99m}Tc-MIBI scintigraphy

Quantitative analysis of ^{99m}Tc-MIBI scintigraphy data showed that early (ER) and late (LR) ^{99m}Tc-MIBI uptake results were significantly higher in malignant than in benign nodules for both physicians (Table 3, Figures 2A and B). The difference was highly significant for the two nuclear medicine physicians concerning ER in malignant versus benign lesions. The difference was also highly significant in LR between malignant and benign thyroid nodules. We found the same results when comparing the means of ER and LR measurements of both physicians.

Inter-observer reproducibility between the two physicians was assessed by ICC. The ICC of ER
was 0.86 (95% CI: [0.58-0.94]; p=0.0001) for benign nodules, and 0.92 (95% CI: [0.72-0.97];
p=0.0001) for malignant lesions. For LR, the ICC was 0.94 (95% CI: [0.85-0.97]; p=0.0001) for
benign nodules and 0.85 (95% CI: [0.48-0.95] for malignant nodules (Figure 3).

262 There was no difference in the wash-out index between malignant and benign nodules (Table263 3).

Using ROC curve analysis, the optimal cut-off for ER and LR corresponding to the highest accuracy for discriminating between benign and malignant thyroid lesions was set at 6.6 and 5.9, respectively. The AUC for ER was 0.78 (95% CI = 0.62 to 0.93; p= 0.006), and it was 0.78 (95% CI = 0.63 to 0.94; p= 0.005) for LR (Figures 2 D & E). Accordingly, 26 nodules had an ER greater than 6.6, of which 12 were histologically malignant and 14 had a benign histology. The remaining 9 nodules with an ER equal to or below this cut-off were all histologically benign. The sensitivity and specificity of ^{99m}Tc-MIBI quantitative analysis for this cut-off were 100% and 39.1%, respectively. Positive predictive value, negative predictive value and accuracy were 46.1%, 100% and 60%, respectively.

Of the 20 nodules with an LR over 5.9, 12 had a malignant histology, whereas 8 were histologically benign (5 follicular adenomas, 2 Hürthle cell adenomas and one colloid nodular goiter). The remaining 15 nodules with an LR equal to or below this cut-off were all histologically benign (11 colloid nodular goiters, 4 follicular adenomas and one Hürthle cell adenoma). The sensitivity and specificity of ^{99m}Tc-MIBI quantitative analysis for this cut-off were 100% and 65.2%, respectively. Positive and negative predictive values and accuracy were 60%, 100% and 77.1%, respectively.

Therefore, LR had higher accuracy as well as a higher specificity and positive predictive valuethan ER for discriminating between benign and malignant thyroid lesions.

282 **Discussion**

283 In our series, the use of dual isotope ¹²³iodine/^{99m}Tc-MIBI scintigraphy allowed to exclude 284 malignancy in euthyroid nodules with indeterminate or non-diagnostic cytology in a two steps 285 evaluation. First, hot and warm nodules at ¹²³iodine evaluation were excluded since the ¹²³iodine 286 uptake orientates in practice toward the benignity. Secondly, we used quantitative analysis of 287 ^{99m}Tc-MIBI scintigraphy to further characterize cold nodules, since only 16% of them are reported to be malignant [19]. We thus found that the means of ^{99m}Tc-MIBI ER and LR were 288 289 higher in malignant than in benign nodules. Moreover, LR had higher accuracy as well as a higher 290 specificity and positive predictive value than ER for discriminating between benign and malignant 291 thyroid lesions. Accordingly, using ROC curve the optimal LR cut-off that differentiated malignant 292 from benign lesions was set at 5.9, with a sensitivity, specificity, positive predictive value, 293 negative predictive value and accuracy of 100%, 65.2%, 60%, 100% and 77.1%, respectively. This

294 means that when the LR is < 5.9, benignity is certain. When the LR is >5.9, the risk of malignancy 295 reaches 60%, and surgical thyroidectomy should be considered.

To our knowledge, this is the first report to describe the usefulness of LR measurement in the quantitative analysis of ^{99m}Tc-MIBI scintigraphy for ruling out malignancy of thyroid nodules with excellent sensitivity. Only two previous studies reported the usefulness of LR in quantitative analysis of ^{99m}Tc-MIBI scintigraphy to discriminate between malignant and benign nodules, but with a sensitivity of 61% and 83.3%, respectively [20,21].

In our study, all malignant nodules were correctly detected, but eight benign nodules were falsely positive (40%), of which six were follicular adenomas and two were Hürthle cell adenomas. All thyroid nodules with LR equal to or below this cut-off were histologically benign (10 colloid nodular goiter, 4 follicular adenomas and one Hürthle cell adenoma). Contrary to follicular adenomas, there was no colloid nodular goiter with an LR over the cut-off of 5.9, probably because the cell abundance is greater in follicular adenomas than in colloid nodular goiters. Similar results were reported by other authors [22].

308 Indeed, ¹²³Iodine/^{99m}Tc-MIBI scintigraphy with additional quantitative analysis seems to be an 309 accurate method for evaluation of thyroid nodules with indeterminate or non-diagnostic 310 cytology.

Moreover, in addition to the already known data, we report for the first time a very good inter-observer reproducibility for the quantitative analysis of ^{99m}Tc-MIBI scintigraphy for both ER and LR in malignant and benign nodules.

Various methods of quantitative ^{99m}Tc-MIBI analysis have been proposed through many studies [15,23,24]. Recently, the implementation of the wash-out index was found to be more accurate than the retention index in discriminating malignant from benign cytological indeterminate thyroid nodules, with an overall accuracy of 100% versus 62.5%, respectively [25].

In contrast with our study, given that the kinetic decrease in ^{99m}Tc-MIBI uptake (at 60 minutes) was similar in both malignant and benign lesions, there was no difference in the wash-out index between the two groups (p=0.94), and ^{99m}Tc-MIBI uptake in malignant lesions remained greater than in benign lesions. Hence, the use of the ^{99m}Tc-MIBI washout index in our study was not useful for differentiating benign from malignant thyroid nodules, as previously reported in another study including 43 patients with a solitary cold thyroid nodule, 9 of which were malignant and 34 benign [26].

The disparity between the results of previous studies can be explained, on the one hand, by the difference between protocols that were used, including the image acquisition times, and, on the other hand, by the fact that quantitative analysis is at least partially an instrumentdependent technique [27]. For these reasons, it is important to acknowledge that our results are specific to our center and that each department of nuclear medicine needs to set its own LR cutoff. Multicenter studies with a standard protocol are needed before being able to generalize and integrate ^{99m}Tc-MIBI scintigraphy in the guidelines of thyroid nodule evaluation.

332 Among several radioisotope imaging techniques, some recent studies have explored the role of Fluorine-18-fluorodeoxyglucose (¹⁸F-FDG) positron emission tomography (PET)-computed 333 334 tomography (CT) in discriminating benign from malignant thyroid nodules [28]. It was reported 335 that ¹⁸F-FDG PET/CT had a higher diagnostic performance in discriminating between benign and malignant indeterminate thyroid nodules compared to visual analysis of ^{99m}Tc-MIBI scintigraphy 336 337 [29]. However, quantitative analysis of ^{99m}Tc-MIBI scintigraphy is more accurate than the visual 338 analysis approach [25]. Also, a recent meta-analysis of eight studies reported that ¹⁸F-FDG 339 PET/CT had a moderate ability to correctly discriminate malignant from benign lesions [28].

Despite our encouraging results, some other limitations should be acknowledged. One of the limitations of ^{99m}Tc-MIBI scintigraphy is the impossibility of discriminating between Hürthle cell adenomas and Hürthle cell carcinomas, which has already been reported by several authors

[15,25,26,30–32]. The high uptake of ^{99m}Tc-MIBI by Hürthle cells is likely related to the negative
 transmembrane mitochondrial electric potential [9,33].

Also, in our study only patients who had undergone surgery and had definitive histology of the indeterminate cold thyroid nodule were included. Ideally, histological classification of all nodules, from the initial cohort of 50 patients with a cold nodule, should be available to evaluate the validity of a diagnostic approach. However, the majority of non-operated cold nodules remained stable on US monitoring. Of these nodules, only one had an LR over the cut-off of 5.9, and surgery was delayed due to other health issues.

The low number of patients in our study cohort could also be a limiting factor. Nevertheless, similar results were reported by the same team in two series of 20 and 105 patients, respectively, using quantitative analysis of ^{99m}Tc-MIBI [22,25].

To sum up, in euthyroid patients, quantitative analysis of ^{99m}Tc-MIBI scintigraphy could be proposed as a second-line procedure for predicting malignant risk of solid thyroid nodules > 1cm, with indeterminate or non-diagnostic cytology and cold at ¹²³iodine scintigraphy.

Nodules with LR uptake below or equal to the cut-off of 5.9, in which malignancy can be excluded, support clinical and US follow-up. On the contrary, surgical treatment should be discussed for thyroid nodules with LR uptake over the cut-off of 5.9 because of their high risk of malignancy, reaching 60% in our study.

361

In conclusion, despite some limitations, our results suggest that dual isotope ¹²³lodine/^{99m}Tc-MIBI scintigraphy is an effective adjunctive pre-surgical method with a good interobserver reproducibility, in combination with both US and FNAC, for ruling out malignancy of thyroid nodules, thus reducing the number of unnecessary thyroidectomies. However, further multicenter trial in larger series of patients will be necessary before being able to generalize and

367	integrate quantitative	analysis	of ^{99m} Tc-MIBI	scintigraphy i	n the	guidelines	of thyroid	nodules
368	management.							

371	Availability of data and m	aterials: All data generated	or analysed during this	study are included
-----	----------------------------	------------------------------	-------------------------	--------------------

- in this published article (and its supplementary information files).
- 373 Acknowledgments: The authors would like to thank endocrinologists from the Nord and Pas-de-
- 374 Calais departments who participated in patient recruitment for the study. The authors also thank
- 375 Janet Ratiu for the English review of the manuscript.
- **Declaration of interest:** The authors declare that there is no conflict of interest that could be
- 377 perceived as prejudicing the impartiality of the research reported.
- **Funding:** This research did not receive any specific grant from any funding agency in the public,
- 379 commercial or nonprofit sector.

- - -

- 391
- 392
- 572
- 393
- 394

395 **References**:

396[1]Dean DS, Gharib H. Epidemiology of thyroid nodules. Best Pract Res Clin Endocrinol397Metab 2008;22:901–11. https://doi.org/10.1016/j.beem.2008.09.019.

Leenhardt L, Borson-Chazot F, Calzada M, Carnaille B, Charrié A, Cochand-Priollet B, et al.
Good practice guide for cervical ultrasound scan and echo-guided techniques in treating
differentiated thyroid cancer of vesicular origin. Ann Endocrinol 2011;72:173–97.
https://doi.org/10.1016/j.ando.2011.04.001.

Haugen BR, Alexander EK, Bible KC, Doherty GM, Mandel SJ, Nikiforov YE, et al. 2015 402 [3] 403 American Thyroid Association Management Guidelines for Adult Patients with Thyroid Nodules 404 and Differentiated Thyroid Cancer: The American Thyroid Association Guidelines Task Force on 405 Thyroid Nodules and Differentiated Thyroid Cancer. Thyroid 2016;26:1-133. 406 https://doi.org/10.1089/thy.2015.0020.

407 [4] Paschke R, Cantara S, Crescenzi A, Jarzab B, Musholt TJ, Sobrinho Simoes M. European
408 Thyroid Association Guidelines regarding Thyroid Nodule Molecular Fine-Needle Aspiration
409 Cytology Diagnostics. Eur Thyroid J 2017;6:115–29. https://doi.org/10.1159/000468519.

410 [5] Singh Ospina N, Iñiguez-Ariza NM, Castro MR. Thyroid nodules: diagnostic evaluation 411 based on thyroid cancer risk assessment. BMJ 2020:I6670. https://doi.org/10.1136/bmj.I6670.

412 [6] Cibas ES, Ali SZ. The 2017 Bethesda System for Reporting Thyroid Cytopathology. Thyroid
413 2017;27:1341–6. https://doi.org/10.1089/thy.2017.0500.

414 [7] Wang C-CC, Friedman L, Kennedy GC, Wang H, Kebebew E, Steward DL, et al. A Large
415 Multicenter Correlation Study of Thyroid Nodule Cytopathology and Histopathology. Thyroid
416 2011;21:243–51. https://doi.org/10.1089/thy.2010.0243.

417 [8] Bongiovanni M, Bellevicine C, Troncone G, Sykiotis GP. Approach to cytological
418 indeterminate thyroid nodules. Gland Surg 2019;8:S98–104.
419 https://doi.org/10.21037/gs.2018.12.06.

420 [9] Moretti J-L, Hauet N, Caglar M, Rebillard O, Burak Z. To use MIBI or not to use MIBI? That 421 is the question when assessing tumour cells. Eur J Nucl Med Mol Imaging 2005;32:836–42. 422 https://doi.org/10.1007/s00259-005-1840-x.

423 [10] Sarikaya A, Huseyinova G, Irfano??Lu ME, Erkmen N, Ermik TF, Berkarda S. The
424 relationship between 99Tcm-sestamibi uptake and ultrastructural cell types of thyroid tumours:
425 Nucl Med Commun 2001;22:39–44. https://doi.org/10.1097/00006231-200101000-00006.

426 [11] Hurtado-López L-M, Martínez-Duncker C. Negative MIBI thyroid scans exclude
427 differentiated and medullary thyroid cancer in 100% of patients with hypofunctioning thyroid
428 nodules. Eur J Nucl Med Mol Imaging 2007;34:1701–3. https://doi.org/10.1007/s00259-007429 0490-6.

430 [12] Treglia G, Caldarella C, Saggiorato E, Ceriani L, Orlandi F, Salvatori M, et al. Diagnostic 431 performance of 99mTc-MIBI scan in predicting the malignancy of thyroid nodules: a meta-432 analysis. Endocrine 2013;44:70–8. https://doi.org/10.1007/s12020-013-9932-z.

433 [13] Kim S-J, Lee S-W, Jeong SY, Pak K, Kim K. Diagnostic Performance of Technetium-99m 434 Methoxy-Isobutyl-Isonitrile for Differentiation of Malignant Thyroid Nodules: A Systematic 435 Review and Meta-Analysis. Thyroid 2018;28:1339–48. https://doi.org/10.1089/thy.2018.0072.

436 [14] Riazi A, Kalantarhormozi M, Nabipour I, Eghbali SS, Farzaneh M, Javadi H, et al.
437 Technetium-99m methoxyisobutylisonitrile scintigraphy in the assessment of cold thyroid
438 nodules: is it time to change the approach to the management of cold thyroid nodules? Nucl
439 Med Commun 2014;35:51–7. https://doi.org/10.1097/MNM.00000000000013.

440 [15] Saggiorato E, Angusti T, Rosas R, Martinese M, Finessi M, Arecco F, et al. 99mTc-MIBI
441 Imaging in the Presurgical Characterization of Thyroid Follicular Neoplasms: Relationship to
442 Multidrug Resistance Protein Expression. J Nucl Med 2009;50:1785–93.

443 [16] Huysmans DA, Hermus AR. Iodine and Technetium Scintigraphy of the Thyroid. In: de
444 Herder WW, editor. Funct. Morphol. Imaging Endocr. Syst., vol. 7, Boston, MA: Springer US;
445 2000, p. 103–24. https://doi.org/10.1007/978-1-4615-4341-1_6.

- 446 [17] Nabhan F, Ringel MD. Thyroid nodules and cancer management guidelines: comparisons
 447 and controversies. Endocr Relat Cancer 2017;24:R13–26. https://doi.org/10.1530/ERC-16-0432.
- 448 [18] Russ G, Bonnema SJ, Erdogan MF, Durante C, Ngu R, Leenhardt L. European Thyroid
 449 Association Guidelines for Ultrasound Malignancy Risk Stratification of Thyroid Nodules in Adults:
 450 The EU-TIRADS. Eur Thyroid J 2017;6:225–37. https://doi.org/10.1159/000478927.
- [19] Rager O, Radojewski P, Dumont RA, Treglia G, Giovanella L, Walter MA. Radioisotope
 imaging for discriminating benign from malignant cytologically indeterminate thyroid nodules.
 Gland Surg 2019;8:S118–25. https://doi.org/10.21037/gs.2019.03.06.
- 454 Erdil TY, Özker K, Kabasakal L, Kanmaz B, Sönmezoglu K, Atasoy KÇ, et al. Correlation of [20] 455 technetium-99m MIBI and thallium-201 retention in solitary cold thyroid nodules with 456 postoperative histopathology. Eur J Nucl Med Mol 2000;27:713-20. Imaging 457 https://doi.org/10.1007/s002590050567.
- 458 [21] Rafat AS, Sherin W, Azza S, Ashraf F. Evaluation of Solitary Thyroid Cold Nodules 459 withTechnetium-99m Sestamibi and Thallium-201. J Egypt Natl Cancer Inst 2001;13:147–55.
- 460 [22] Campennì A, Siracusa M, Ruggeri RM, Laudicella R, Pignata SA, Baldari S, et al.
 461 Differentiating malignant from benign thyroid nodules with indeterminate cytology by 99mTc462 MIBI scan: a new quantitative method for improving diagnostic accuracy. Sci Rep 2017;7:6147.
 463 https://doi.org/10.1038/s41598-017-06603-3.
- 464 [23] Giovanella L, Suriano S, Maffioli M, Ceriani L, Spriano G. ^{99m} Tc-sestamibi scanning in 465 thyroid nodules with nondiagnostic cytology. Head Neck 2009:NA-NA. 466 https://doi.org/10.1002/hed.21229.
- 467 [24] Theissen P, Schmidt M, Ivanova T, Dietlein M, Schicha H. MIBI scintigraphy in 468 hypofunctioning thyroid nodules: Can it predict the dignity of the lesion? Nuklearmedizin 469 2009;48:144–52. https://doi.org/10.3413/nukmed-0240.
- 470 [25] Campenni A, Giovanella L, Siracusa M, Alibrandi A, Pignata SA, Giovinazzo S, et al. 99mTc471 Methoxy-Isobutyl-Isonitrile Scintigraphy Is a Useful Tool for Assessing the Risk of Malignancy in
 472 Thyroid Nodules with Indeterminate Fine-Needle Cytology. Thyroid 2016;26:1101–9.
 473 https://doi.org/10.1089/thy.2016.0135.
- 474 [26] Demirel K, Kapucu Ö, Yücel C, Özdemir H, Ayvaz G, Taneri F. A comparison of radionuclide
 475 thyroid angiography, 99mTc-MIBI scintigraphy and power Doppler ultrasonography in the
 476 differential diagnosis of solitary cold thyroid nodules. Eur J Nucl Med Mol Imaging 2003;30:642–
 477 50. https://doi.org/10.1007/s00259-003-1124-2.
- 478 [27] Schenke S, Klett R, Acker P, Rink T, Kreissl MC, Zimny M. Interobserver Agreement of
 479 Planar and SPECT Tc99m-MIBI Scintigraphy for the Assessment of Hypofunctioning Thyroid
 480 Nodules. Nuklearmedizin 2019;58:258–64. https://doi.org/10.1055/a-0894-4843.
- 481 [28] Castellana, Trimboli, Piccardo, Giovanella, Treglia. Performance of 18F-FDG PET/CT in
 482 Selecting Thyroid Nodules with Indeterminate Fine-Needle Aspiration Cytology for Surgery. A
 483 Systematic Review and a Meta-Analysis. J Clin Med 2019;8:1333.

- 484 https://doi.org/10.3390/jcm8091333.
- Piccardo A, Puntoni M, Treglia G, Foppiani L, Bertagna F, Paparo F, et al. Thyroid nodules
 with indeterminate cytology: prospective comparison between 18F-FDG-PET/CT, multiparametric
 neck ultrasonography, 99mTc-MIBI scintigraphy and histology. Eur J Endocrinol 2016;174:693–
- 488 703. https://doi.org/10.1530/EJE-15-1199.

489 [30] Vattimo A, Bertelli P, Cintorino M, Burroni L, Volterrani D, Vella A. Identification of 490 Hürthle cell tumor by single-injection, double-phase scintigraphy with technetium-99m-491 sestamibi. J Nucl Med Off Publ Soc Nucl Med 1995;36:778–82.

492 [31] Boi F, Lai M, Deias C, Piga M, Serra A, Uccheddu A, et al. The usefulness of 99mTc493 SestaMIBI scan in the diagnostic evaluation of thyroid nodules with oncocytic cytology. Eur J
494 Endocrinol 2003:493–8.

- 495 [32] Chamnanrabiabkij E, Welch A, Jayapaul MK, Perros P. Detection of Hurthle Cell Carcinoma
 496 Using Sestamibi. Thyroid 2008;18:575–6.
- 497 [33] Piwnica-Worms D, Kronauge JF, LeFurgey A, Backus M, Hockett D, Ingram P, et al.
 498 Mitochondrial localization and characterization of 99Tc-SESTAMIBI in heart cells by electron
- 499 probe X-ray microanalysis and 99Tc-NMR spectroscopy. Magn Reson Imaging 1994;12:641–52.
- 500 https://doi.org/10.1016/0730-725X(94)92459-7.
- 501
- 502

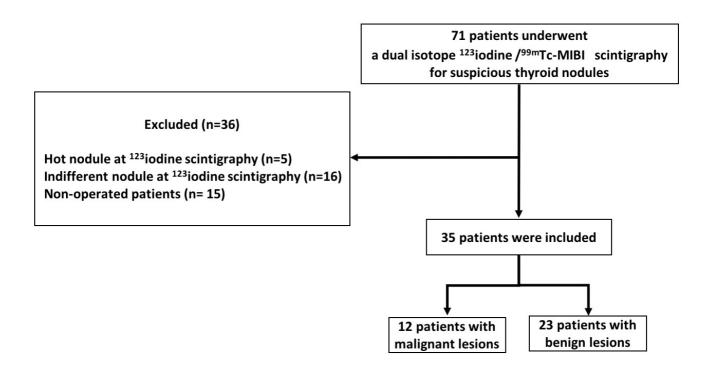

Figure 1. Flow chart of the study. 35 patients were operated and included

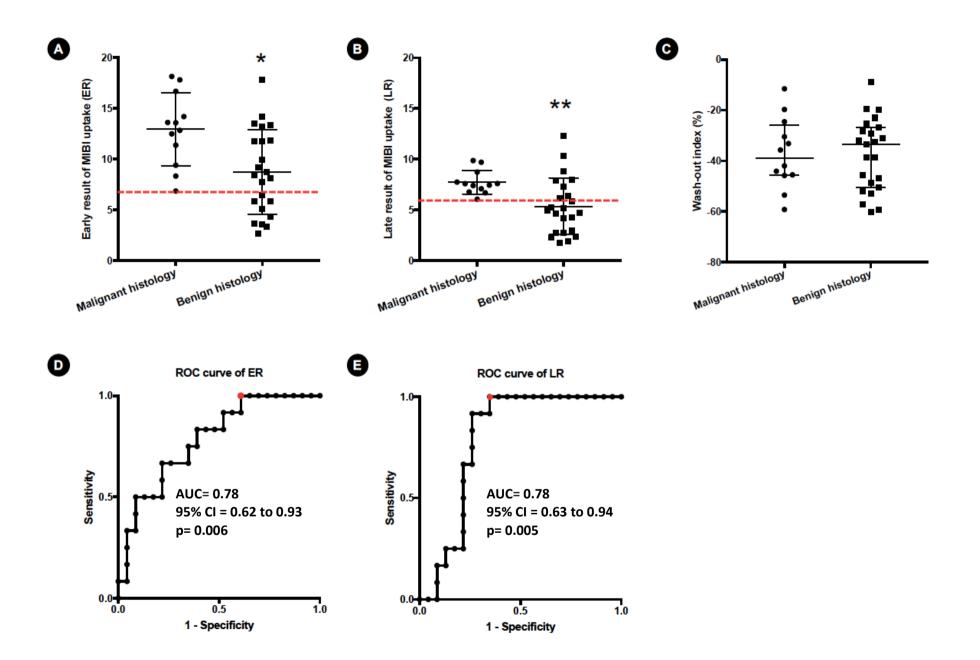

Figure 2. Average measurements of (A) ER, (B) LR, (C) wash-out index in both malignant and benign groups. Dot and square plots depict ER and LR values from the 12 patients with malignant lesions, and the 23 patients with benign lesions, respectively; horizontal bars detail median and interquartile values. Red dashed lines represent the ER (6.6) and LR cut-offs (5.9). *(p= 0.005), **(p=0.008).

(D), (E) Receiver operating characteristic (ROC) analysis of malignant versus benign lesions. Red dots depict optimal cut-off for ER (6.6) and LR (5.9). Area under the ROC curve (AUC) for ER = 0.78; (95% CI = 0.62 to 0.93; p= 0.006), and AUC for LR= 0.78; (95% CI = 0.63 to 0.94; p= 0.005). For the ER cut-off: Sensitivity, specificity, positive predictive value (PPV), negative predictive value (NPV) and accuracy: 100% (95% CI: [75.7-100]), 39.1% (95% CI: [22.1-59.2]), 46.1% (95% CI: [28.7-64.5]), 100% (95% CI: [70-100]) and 60%, respectively. For the LR cut-off: Sensitivity, specificity, positive predictive value (NPV) and accuracy: 100% (95% CI: [75.7-100]), 65.2% (95% CI: [44.8-81.1]), 60% (95% CI: [38.6-78.1]), 100% (95% CI: [79.6-100]) and 77.1%, respectively.

Abbreviations: AUC: Area Under the Curve, 95% CI: 95% Confidence Interval. ER & LR: Early and late result of ^{99m}Tc-MIBI uptake within nodules, respectively.

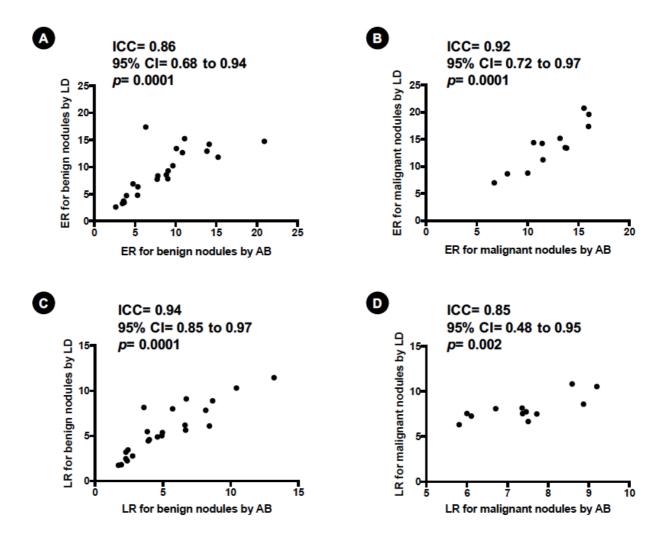

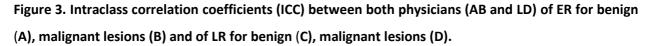

Abbreviations: 95% CI: 95% Confidence Interval, ER & LR: Early and late result of ^{99m}Tc-MIBI uptake within nodule, respectively.

	Malignant	Benign	nodules	p-value
Parameters	(N = 12)	(N = 23)	N = 35	
Age* (mean ± SD, years)	38.9 ± 15.7	51.6 ±14.1		0.02
Sex ratio	1:3	1:2.3		0.73
TSH (<i>mean ± SD;</i> μIU/mL)	1.29 ± 0.50	1.01 ± 0.31		0.05
Duration of follow-up since thyroid nodules discovery (median (IQR), months)	34.5 (25.7; 86.2)	23 (14; 56)		0.06
Duration of follow-up since MIBI scintigraphy <i>(median (IQR),</i> months)	6 (4; 9.2)	6 (5; 10)		0.52
Largest diameter of the nodule (mean ± SD, mm)	38.5 ± 12.9	32 ± 13.2		0.16
US classification				
EU-TIRADS 5 (n, %)	2 (16.6)	5 (21.7)	7 (20)	
EU-TIRADS 4 (n, %)	8 (66.6)	10 (43.4)	18 (51.4)	
EU-TIRADS 3 (n, %)	2 (16.6)	8 (34.7)	10 (28.5)	
FNAC				
Bethesda IV (n, %)	8 (66.6)	11 (50)	19 (55.9)	
Bethesda III (n, %)	1 (8.3)	4 (18.2)	5 (14.7)	
Bethesda I (n, %)	3 (25)	7 (31.8)	10 (29.4)	
Not done	0	1	1	

Table 1. Characteristics of patients (subdivided into those with benign and malignant histological findings after surgery).

Abbreviations: IQR Interquartile, SD standard deviation, MIBI ^{99m}Tc-MIBI, US Ultrasound, FNAC Fine needle aspiration cytology.

*Age of the patient when thyroid nodule was discovered.

		^{99m} Tc-MIBI scintigraphy Quantitative analysis n= 35		
	(n, %)			
Histology		LR cut-off > 5.9	LR cut-off ≤ 5.9	
Benign				
Hürthle cell adenoma	3 (13%)	2	1	
Follicular adenoma	10 (43.5%)	6	4	
Colloid nodular goiter	10 (43.5%)	0	10	
Total	23 (100%)	8	15	
Malignant				
Hürthle cell carcinoma	2 (16.6%)	2	0	
Papillary thyroid carcinoma	6 (50%)	6	0	
Follicular variant of papillary thyroid carcinoma	3 (25%)	3	0	
Follicular thyroid carcinoma	1 (8.3%)	1	0	
Total	12 (100%)	12	0	

Table 2. Summary of final histological diagnosis and ^{99m}Tc-MIBI scintigraphy findings.

Abbreviations: ER & LR: Early and late result of ^{99m}Tc-MIBI uptake within nodules,

respectively.

	Malignant	Benign	P-value
	N = 12	N = 23	
Parameters			
AIBI scintigraphy			
nalysis by AB R (Mean ± SD (median, IQR))	12.2 ± 3	8.4 ± 4.5	0.01
	12.2 1 5	7.8	0.01
	(10.1; 15.1)	(4.7; 10.8)	
P (Maan + SD (madian JOD))	7.4 ± 1.1	5.2 ± 3	0.007
R (Mean ± SD (median, IQR))	7.4 ± 1.1 7.4	5.2 ± 5 4.6	0.007
	(6.2; 8.3)	(2.4; 6.7)	
	(0.2, 0.3)	(2.4, 0.7)	
Vash-out index (Mean ± SD	-36 ± 12.4	-37.3 ± 13.2	0.77
median, IQR))	-35.3	-38	
	(-45.6; -25.3)	(-46.3; -26.1)	
/IBI scintigraphy nalysis by LD			
R (Mean ± SD (median, IQR))	13.6 ± 4.2	8.9 ± 4.3	0.004
	13.8	8.3	
	(9.4; 16.8)	(4.7; 12.9)	
R (Mean ± SD (median, IQR))	8±1.3	5.4 ± 2.7	0.004
	7.6	5	
	(7.3; 8.4)	(3.2; 7.8)	
Vash-out index (Mean ± SD	-37.1 ± 15.3	-36.6 ± 16.1	0.94
median, IQR))	40.1	-32.8	
	(-47.4; -25.7)	(-50.9; -27.4)	
ЛІВІ scintigraphy nalysis (average: AB & LD)			
R (Mean ± SD (median, IQR))	12.9 ± 3.5	8.7 ± 4.1	0.005
	13.2	8.4	
	(9.8; 16)	(5; 11.8)	
R (Mean ± SD (median, IQR))	7.7 ± 1.1	5.3 ± 2.7	0.008
	7.5	4.9	
	(6.8; 8.4)	(2.7;7.2)	
/ash-out index (Mean ± SD	-37 ± 13.9	-37.4 ± 14.2	0.95
median, IQR))	(-38.8)	-33.5	
	(-45.7; -26)	(-50.4; -26.8)	

Table 3. Summary of quantitative methods for ^{99m}Tc-MIBI scintigraphy findings.

Abbreviations: SD Standard deviation, IQR Interquartile, MIBI ^{99m}Tc-MIBI, ER & LR : Early and late result of

99mTc-MIBI uptake within nodules, respectively.