

Unraveling the Life History of Past Populations through Hypercementosis: Insights into Cementum Apposition Patterns and Possible Etiologies Using Micro-CT and Confocal Microscopy

Léa Massé, Emmanuel D'incau, Antoine Souron, Nicolas Vanderesse, Frédéric Santos, Bruno Maureille, Adeline Le Cabec

► To cite this version:

Léa Massé, Emmanuel D'incau, Antoine Souron, Nicolas Vanderesse, Frédéric Santos, et al.. Unraveling the Life History of Past Populations through Hypercementosis: Insights into Cementum Apposition Patterns and Possible Etiologies Using Micro-CT and Confocal Microscopy. Biology, 2024, 13 (1), pp.43. 10.3390/biology13010043. hal-04408002

HAL Id: hal-04408002 https://hal.science/hal-04408002v1

Submitted on 21 Jan 2024

HAL is a multi-disciplinary open access archive for the deposit and dissemination of scientific research documents, whether they are published or not. The documents may come from teaching and research institutions in France or abroad, or from public or private research centers. L'archive ouverte pluridisciplinaire **HAL**, est destinée au dépôt et à la diffusion de documents scientifiques de niveau recherche, publiés ou non, émanant des établissements d'enseignement et de recherche français ou étrangers, des laboratoires publics ou privés.



Article

Unraveling the Life History of Past Populations through Hypercementosis: Insights into Cementum Apposition Patterns and Possible Etiologies Using Micro-CT and Confocal Microscopy



Léa Massé ^{1,2,3,*}, Emmanuel d'Incau ^{2,3,4}, Antoine Souron ¹, Nicolas Vanderesse ¹, Frédéric Santos ¹, Bruno Maureille ¹, and Adeline Le Cabec ¹

- ¹ Univ. Bordeaux, CNRS, Ministère de la Culture, PACEA, UMR 5199, F-33600 Pessac, France; antoine.souron@u-bordeaux.fr (A.S.); nicolas.vanderesse@u-bordeaux.fr (N.V.); frederic.santos@u-bordeaux.fr (F.S.); bruno.maureille@u-bordeaux.fr (B.M.); adeline.le-cabec@u-bordeaux.fr (A.L.C.)
- ² UFR des Sciences Odontologiques de Bordeaux, Univ. Bordeaux, F-33076 Bordeaux, France; emmanuel.dincau@u-bordeaux.fr
- ³ University Hospital, F-33076 Bordeaux, France
- ⁴ Univ. Bordeaux, CNRS, SANPSY, UMR 6033, F-33000 Bordeaux, France
- Correspondence: lea.masse@u-bordeaux.fr

Simple Summary: In past populations, some individuals used their front teeth as tools for purposes other than eating, such as making tools or preparing food. These activities have an impact on both the visible part of the tooth (crown) through wear, as well as the part anchored deep in the gum (tooth root) by causing excessive production of a mineralized tissue called 'cementum'. Cementum surrounds the tooth root and forms throughout an individual's life. It records information about the individual's oral health, physiology, and chewing activities. Under certain conditions (e.g., significant mechanical stress or infection), cementum production becomes excessive and exceeds normal physiological limits, resulting in 'hypercementosis'. The present study aims to identify different patterns of cementum apposition and to propose probable causes. We examined a sample of 35 teeth (Sains-en-Gohelle, France, 7th–17th century) and identified four groups of cementum apposition: (i) impacted teeth that never erupted in the mouth, (ii) infected teeth, with caries or gum disease, (iii) hyperfunctional teeth subjected to high mechanical stress, and (iv) hypofunctional teeth that were not used in chewing due to the loss of opposing teeth. We conclude that hypercementosis could provide information on the life history of archeological specimens, even based on isolated teeth.

Abstract: The "teeth-as-tools" hypothesis posits that Neanderthals used their anterior teeth as a tool or a third hand for non-dietary purposes. These non- or para-masticatory activities (e.g., tool-making or food preparation prior to ingestion) have also been described in other past and extant human populations, and other Primates. Cementum is the mineralized tissue that covers the tooth root surface and anchors it to the alveolar bone. Under certain conditions (e.g., mechanical stress, infection), its production becomes excessive (i.e., beyond the physiological state) and is called 'hypercementosis'. Several studies in dental anthropology have established a correlation between the teeth-as-tools and hypercementosis. The present work aims to characterize the different patterns of cementum apposition on archeological teeth and discuss their supposed etiology. Using microtomography and confocal microscopy, the patterns of cementum apposition (i.e., thickness, location, and surface characteristics) were analyzed in 35 hypercementotic teeth (Sains-en-Gohelle, France; 7th-17th c. A.D.). Four groups were identified with distinct hypercementosis patterns: (1) impacted, (2) infected, (3) hypofunctional, and (4) hyperfunctional teeth. Characterizing hypercementosis can contribute to documenting the oral health status (paleopathology) and/or masticatory activity of individuals, even from isolated teeth. This has implications for the study of fossil hominins, particularly Neanderthals, known for their use of anterior teeth as tools and frequent and substantial occurrence of hypercementosis.



Citation: Massé, L.; d'Incau, E.; Souron, A.; Vanderesse, N.; Santos, F.; Maureille, B.; Le Cabec, A. Unraveling the Life History of Past Populations through Hypercementosis: Insights into Cementum Apposition Patterns and Possible Etiologies Using Micro-CT and Confocal Microscopy. *Biology* **2024**, *13*, 43. https://doi.org/ 10.3390/biology13010043

Academic Editor: Eugénia Cunha

Received: 26 October 2023 Revised: 9 January 2024 Accepted: 10 January 2024 Published: 13 January 2024



Copyright: © 2024 by the authors. Licensee MDPI, Basel, Switzerland. This article is an open access article distributed under the terms and conditions of the Creative Commons Attribution (CC BY) license (https:// creativecommons.org/licenses/by/ 4.0/). Keywords: dental root; paleopathology; teeth-as-tools; impacted teeth; super-erupted tooth; incisor

1. Introduction

The use of teeth for non- or para-masticatory purposes has been frequently described in ethnological and archeological reports (e.g., [1–3]). These non-masticatory behaviors involve the use of anterior teeth in the production of objects or tools, including activities such as weaving, tanning, and wood softening (e.g., [4–6]). Concerning para-masticatory activities, the anterior teeth are involved in food preparation before ingestion (e.g., [7,8]). The "stuffand-cut" hypothesis, for example, suggests that Neanderthals used their anterior teeth as a clamp to hold a piece of meat, while the other hand used a tool to cut a portion of the flesh [7,8]. This idea was derived from behaviors observed in Arctic populations using their anterior teeth in this manner [9,10]. Such behaviors have been observed in numerous huntergatherer societies (e.g., [11]). While the earliest evidence of para-masticatory activities has been documented on teeth of individuals belonging to the genus Homo dating from 2.1 to 1.7 million years ago [12], the most numerous examples concern the Neanderthal lineage (e.g., [13–16]) which gave rise to the "teeth-as-tools" hypothesis. According to this hypothesis, Neanderthals were using their anterior teeth as a third hand for nonor para-masticatory activities [8,17,18]. In these cases, repetitive movements also leave specific features on the teeth (i.e., macro- or micro-wear) different from those associated with "normal" tooth use [19].

Distinctive features, such as chipping, fractures, and grooves, have been described mostly on the enamel of the tooth crown (e.g., [20]). These markers can provide information about the activities and social roles of an individual, varying by age and sex (e.g., dental wear differences between men and women; [2,11,21]). Therefore, the analysis of these dental markers is essential for better understanding the daily life and social dynamics of past populations.

Dental cementum is a mineralized tissue that covers the tooth root. Different types of cementum exist, each with its distinct characteristics and specific roles (e.g., [22,23]). Acellular cementum forms during the tooth development period, continues throughout the life of the tooth, and plays a crucial role in anchoring periodontal ligament fibers to the root surface, ensuring the stability of the tooth in the alveolar bone. It is mainly located on the cervical half of the root and lacks cementocytes and fibrils (e.g., [22,24]). Cellular cementum forms after tooth eruption and throughout the lifespan of the tooth. It has a more complex structure, with specialized cells called cementoblasts (e.g., [22]), and is mostly located in the apical half of the root and in the furcation areas of multi-rooted teeth. It serves several functions, including root repair, protection of the underlying dentine against resorption, and maintenance of the tooth within its bony crypt [22,24–26]. Additionally, this cellular cementum can become a reactive cementum and its excessive apposition, exceeding its physiological limit, is called 'hypercementosis' (e.g., [27,28]). Its etiologies are still not fully understood, since excessive apposition of this cementum occurs in response to stimuli such as intensive masticatory efforts, dental carious lesions, periodontal disease, or impaction (e.g., review in [29]).

Several scholars also established a positive correlation between the aforementioned intense and repetitive masticatory efforts and excessive cementum apposition around the tooth root (e.g., [15,30,31]). This abnormal thickening of cementum—'hypercementosis'—leads to a modification of the natural morphology of the root (e.g., [30]). Such root shape alterations have even been described in Neanderthals as "club-shaped" or "drumstick-shaped" (e.g., La Quina 5, [32]; La Ferrassie 1, [33]; Regourdou, [34]; Shanidar 1 and 2, [35]; cited in [36]).

Some researchers have also observed significant cementum accumulation on the roots of carious teeth (e.g., [37,38]). Other studies have highlighted factors related to periodontal disease (e.g., [36,39]) or impacted teeth (e.g., [40,41]). Others have also observed hypercementosis on deciduous teeth (Maureille, Le Cabec, pers. obs.) Clinical cases involv-

ing unworn contemporary teeth have also documented the presence of hypercementosis (e.g., [42,43]). It appears that this manifestation can take different forms: (i) in terms of location, hypercementosis can be localized in a single root third (i.e., apical, middle, or cervical) or in several; (ii) in terms of extent, it can be diffuse and involve a large portion of the tooth root or rather be localized in a restricted location; (iii) in terms of form, hypercementosis can be strongly expressed and visible, and thus drastically modify the initial morphology of the root, or it can be moderate and respect the overall root morphology while altering its apical shape. Some patterns of apposition seem to be related to a specific etiology. On the one hand, in some teeth affected by heavy wear, the apposition of hypertrophic cementum appears to be localized on the apical root third with a preferential accumulation on the lingual aspect of the root, which would favor an etiology involving intense masticatory loads (e.g., [29,30,44]). On the other hand, the roots of impacted teeth or teeth with severe carious lesions (i.e., infected) show an apposition involving the whole root surface. The features of hypercementosis will appear milder in the case of impaction, while they will generally be much more accentuated in infected teeth (e.g., [29]).

Hypercementosis is a manifestation that takes on various forms, with a variable thickness of apposition, surface condition, and location on the dental root. Faced with different patterns of apposition and within the context of multiple etiologies, two research questions arise: (1) Can we characterize these different cementum appositions (i.e., thickness, location, and surface condition) and extract specific profiles unique to each supposed etiology of hypercementosis? (2) Could the hypercementosis of an isolated tooth provide information about para-masticatory activities and/or serve as a marker of oral health in a fossil/archeological individual?

In order to characterize different profiles of hypercementosis, the present study focuses on archeological teeth. By carefully analyzing the associated osteological context and examining the intrinsic history recorded in these teeth, we intend to link supposed etiologies with these different patterns of cementum apposition. This is carried out with two complementary imaging techniques: microtomography (i.e., 3D thickness maps of cementum) and confocal microscopy (i.e., high-resolution 3D topography maps of cementum surface). By investigating the connections between hypercementosis, dental health, cultural and environmental conditions, we strive to improve our understanding of living conditions, health, adaptations and life history in past human populations.

2. Materials and Methods

2.1. Sample

Our sample comprises specimens from an archeological collection dating from the Middle Ages to the early modern period, from Sains-en-Gohelle (Pas-de-Calais, Hautsde-France, France, 7th to 17th centuries; [45]). This population is of particular interest not only because of its high frequency of hypercementosis in comparison to other historical populations [28,46], but also because of its extreme periodontal damage and overall poor oral health. We selected 35 single-rooted human maxillary and mandibular permanent teeth coming from 23 individuals. Within the scope of this study, we have chosen to limit our analysis to single-rooted teeth due to the specific pattern of cementum apposition observed in multi-rooted teeth. In the latter, cellular cementum naturally forms at the root furcation level (i.e., at the junction of the roots), because of the biomechanical stimulations undergone by the multi-rooted teeth during mastication, and due to the location of the fulcrum of the tooth [47,48]. This would not allow for a precise characterization of the cementum deposition around each individual root due to multiple factors. By focusing on single-rooted teeth, we ensure a more representative characterization of the specific cementum features (especially thickness) for each specimen. The teeth were preserved in situ in the jawbone and, whenever possible, were gently removed from their bone sockets. These 23 individuals involve eight females, thirteen males, two indeterminates, and one individual for whom it was not possible to determine the sex due to missing data in the osteological collection [45]. All individuals in our sample were estimated to

be over 20 years of age (Table 1). The age-at-death estimation and sex assessment of the Sains-en-Gohelle specimens of our sample (See Table 1) were previously determined by Beauval et al. and reported in their excavation report (see [45] for methodological details). The selected teeth comprise four central incisors (I1), two lateral incisors (I2), nine canines (C), nine first premolars (P3) and 11 second premolars (P4) (See details in Table 1). To simplify the naming of teeth, in this manuscript, we use the specimen ID followed by an underscore and the tooth ID using the FDI convention (Fédération Dentaire Internationale, in French) (Figure 1), for instance: "Sp755_13" is the maxillary right canine (URC for dental anthropologists) of specimen Sp755.

Tooth Identification Individual Sex Age (yrs) FDI BA F Sp17 20-39 15 URP4 IND Sp20 >20 35 LLP4 35 Sp39 F 20 - 49LLP4 F Sp114 20-60 14 URP3 45 LRP4 Sp173 Μ >6011 URI1 Sp199 Μ >30 12 URI2 13 URC Sp335 М >18 23 ULC Sp479 Μ 20-60 11 URI1 Sp583 F 45 LRP4 >60 Sp591 Μ 20-39 12 URI2 Sp666 Μ >30 33 LLC 31 Sp709 T >20LLI1 45 LRP4 Sp735 Μ >2013 URC Sp755 F 20-39 23 ULC 13 URC Sp810 F >20 23 ULC 45 LRP4 Sp876 35 LLP4 Μ >30 44 LRP3 34 LLP3 Sp884 F >30 35 LLP4 33 LLC 34 LLP3 Sp914 Μ 20-39 35 LLP4 43 LRC Sp1010 Μ >30 44 LRP3 Sp1135 Μ >30 11 URI1 15 URP4 Sp1172 F >30 24 ULP3 34 LLP3 Sp1230 Μ >20 44 LRP4 Sp1300 MD MD 14 URP3

Table 1. Study sample of hypercementotic teeth from the French archeological site of Sains-en-Gohelle (7th to 17th centuries A.D.). Individuals were sexed according to the associated cranial and postcranial remains [45]. Tooth labeling is recalled following the convention of FDI and BA (See Figure 1).

Abbreviations stand as follows: Sp = burial ("sépulture" in French); F = female; M = male; I = indeterminate; MD = missing data (e.g., no skeletal parts preserved besides the teeth); yrs = years; FDI = Fédération Dentaire Internationale (World Dental Federation); BA = Biological Anthropology. Concerning the BA tooth identification, the code comprises three letters in upper case (since all teeth are permanent) and a numeral: for the first letter, 'U' stands for 'upper' (i.e., maxillary), while 'L' stands for 'Lower' (i.e., mandibular); for the second letter, 'L' stands for 'left', and 'R' for 'right'; the third indicates the tooth type ('I' for incisor, 'C' for canine', 'P' for premolar, and 'M' for molar), and the number indicates the tooth locus ('II' is a central incisor while 'P4' is a second premolar).

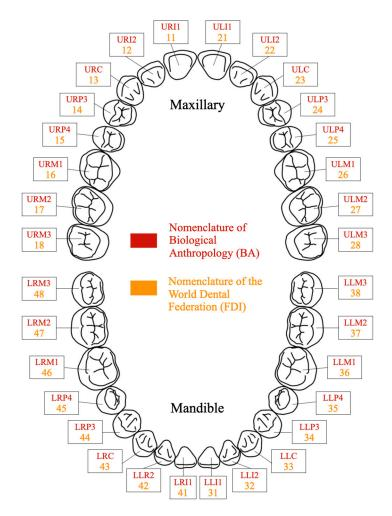

Figure 1. Numbering and labeling of teeth in accordance with the FDI World Dental Federation (FDI: Fédération Dentaire Internationale, in French) convention and the norms used in Biological Anthropology (BA).

2.2. Multi-Method Analysis: Visual Inspection, Microtomography, and Confocal Microscopy

In this study, the first step involved a visual examination of the teeth and their surrounding osteological context, followed by the evaluation of hypercementosis according to the classification established by Massé et al. [29]. Subsequently, hypercementosis was characterized in 2D and 3D, focusing on cementum distribution and thickness, as well as surface characterization. The detailed analyses are presented in Supplementary Information S1.

2.2.1. Visual Examination

A visual examination conducted by three observers of the selected teeth enabled the scoring of different features which are known to potentially influence cementum apposition—occlusal wear, carious lesions, pulp exposure, whether teeth were impacted or not—and score the presence of hypercementosis. An examination of the bone context completes the analysis.

Tooth wear is the deterioration of the occlusal or incisal crown surface produced by the dietary and possibly non-dietary use of the teeth ([49,50]). It is an indication of the function of a tooth and of the stresses it has undergone. Molnar 's classification [48] was used to evaluate occlusal wear using three criteria: (i) degree of wear: from 1 (no wear) to 8 (major wear, the tooth crown is totally worn away, and the chewing surface is on the root itself); (ii) direction of the worn surface: natural (1), oblique (2 to 5), horizontal (6) or rounded (7 and 8); and (iii) form of the worn surface: natural (1), flat (2), half or fully concave (3 and 4), notched (5) or rounded (6). Some types of atypical wear, with a particular

Buccal side \bigcirc $M \longrightarrow D$		S	5p39_35 LLP4	5
V	1		Wear	
А		Degree	Direction	Form
2 mm		8	4	2

form or direction, for example, may suggest some para-masticatory activities. All the teeth in the Sains-en-Gohelle sample were scored (See example in Figure 2).

Figure 2. Wear score (following Molnar, 1971 [50]) of the left lower second premolar of individual Sp39. The wear pattern in this tooth may suggest para-masticatory behaviors. Abbreviations stand as follows: O = occlusal; M = mesial; D = distal; A = apical.

The carious lesion may be more or less severe, and the tooth may present two types of condition: (i) inflammatory, if the decay is in an early stage of development and the bacterial contamination has not reached the pulp; (ii) infectious, if the decay has reached a significant stage and has led to pulp necrosis. The transition from one stage (i) to the next (ii) can sometimes only be hypothetical on an archeological sample. However, the stage and location can be determined macroscopically and radiographically. Figure 3 shows the Si/Sta classification [51], which was used in the present study. It relies on the description of two variables to characterize the carious lesions: the site ('Si", location) and the stage ("Sta", degree of severity) of the lesion.

	Classification Si/Sta								
Sites	Stages								
	• stage 0: initial lesion without cavitation, strictly enamel								
• site 1: occlusal location	• stage 1: lesions with surface microcavitations, outer 1/3 dentine								
• site 2: proximal location	• stage 2: moderate size cavitated lesions, medial 1/3 dentine								
• site 3: cervical location	• stage 3: extensive cavitary lesions, inner 1/3 dentine								
Site 1	• stage 4: cavitary lesions involving the dentinal parapulpal or pulpal areas								
Site 2									

Figure 3. Si/Sta classification describing the different locations (site) and severity (stage) of carious lesions (adapted from [51]).

Pulp exposure will also condition cementum apposition [52]. It can be due either to a major carious process destroying the crown, or to severe wear reaching the roof of the

pulp cavity. It is rated according to whether there is exposure (scored as '1') or not ('0'), and by "W" for wear, "C" for carious lesion or "M" for mixed to notify the cause of exposure. Apical periodontal disease is an infectious and inflammatory lesion of the periodontium. It is mainly found in the periapical area [53]. An advanced stage of the lesion results in a dental abscess, which often develops into pulp exposure due to severe caries. According to Pinheiro [54], this condition accounts for 15 to 25 % of hypercementosis. In fossil specimens, the presence of an *ante-mortem* abscess can be determined by resorption and fenestration (scored absent (0) or present (1)) of the peri-apical bone (Figure 4).

Bone fenestration

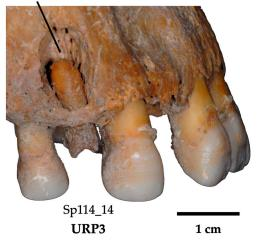

Figure 4. Bone fenestration in the upper left sector of individual Sp114. The destruction of the bone in the periapical area of this URP3 is caused by an infection (i.e., dental periapical abscess) due to a carious lesion with pulp exposure.

Impaction is the inability of a tooth to erupt fully and normally into the oral cavity. An impacted tooth remains trapped into the jawbone or retained against another tooth below the gum line [55]. To assess whether impaction and hypercementosis might be correlated, the presence of impacted teeth was systematically scored (impaction: 1; 0 otherwise).

Hypercementosis was visually scored according to type, stage, and extent (see scoring system in [29]). In addition, here, the associated osteological context was also scored as follows. The alveolar bone and neighboring teeth surrounding a tooth of interest may contain essential information to trace back the evolution of the teeth during an individual's life. This osteological context may, as well, enable to infer the supposed etiology causing hypercementosis. It is necessary to take into consideration the fact that in archeological specimens, some pieces of information, such as calculus accumulation or the presence of antagonistic bone with teeth, can be lost over time due to the process of fossilization (i.e., taphonomic history of the specimen). Wherever possible, each maxilla and mandible was inspected, and the following three features were scored. First of all, the periodontal status may be ascertained by scoring the presence of a significant amount of dental calculus as an indicator of possible periodontal disease (0: absence; 1: presence), and of an ante*mortem* abscess which results in the resorption or the fenestration of the peri-apical bone (0: absence; 1: presence). Second, the *ante-mortem* tooth loss of neighboring teeth may be identified when a tooth is surrounded by one or several empty bone sockets following the loss of adjacent teeth during life; the remaining tooth would thus theoretically be subjected to mechanical stress higher than in the case of an intact dentition in which mechanical loads are more evenly distributed. This excessive stress can lead to the development of hypercementosis [56]. The observation of missing neighboring teeth around an hypercementotic tooth of interest was scored so as to describe their anatomical location (0: tooth with no mesial and/or distal tooth loss; 1m: tooth with mesial tooth loss; 1d: tooth with distal tooth loss; 2: tooth loss on both sides). Third and last, the presence of antagonistic teeth was scored (1: presence; 2: ante-mortem loss) to discuss the possibility of super-eruption of a

hypercementotic tooth and/or the potential absence of masticatory stresses associated with this condition.

2.2.2. X-ray Microtomography

The teeth were scanned using the micro-CT scanner based at PLACAMAT (UAR 3626 CNRS, University of Bordeaux, France; equipment: GE phoenix[®] V/TOME/SX X-ray microtomograph, USA). Each tooth was individually wrapped in soft tissue and several of them were then positioned side by side and rolled in soft tissue altogether. This bundle of samples was then placed in a plastic tube. The following parameters were used: voltage 100 kV, intensity 200 μ A, 0.1 mm copper (Cu) filter, 2550 projections with 3 frames averaging over 360°. The final volume was reconstructed with the phoenix datos | ×2 rec program in 16-bit format with an isotropic voxel size of 19.00 μ m. The reconstruction software includes a ring artefact correction; no further image correction was used. The reconstructed data were opened in Avizo[®] 7.0.1 software (Visualization Sciences Group, FEI Corp., Hillsboro, OR, USA) and saved as an .am file. Since each scan contains between five and seven teeth, each tooth was isolated using the cropping tool in the segmentation editor.

For each tooth, the dental tissues were then segmented following two steps and by a single author, adhering to a consistent protocol that was controlled and validated by the same author and another one: (i) a semi-automatic segmentation using the markercontrolled watershed algorithm available in Avizo (based on [57]) was first carried out to discriminate the dental features with the strongest contrast (i.e., enamel, dentine and pulp cavity). Yet this does not enable one to distinguish cementum from dentine due to their similar density and grey values. (ii) The distinction between cementum and dentine was achieved by manually editing this preliminary segmentation mask.

The cementum and dentine surfaces, CementumSurf and DentineSurf, were separately extracted with the GenerateSurface module in Avizo. Cementum 3D thickness maps were computed with the SurfaceDistance module, performing a pointwise distance calculation from CementumSurf to DentineSurf. The cementum thickness values were represented on a 3D map using a colormap called "temperature", which is a linear scale. By employing a perceptually uniform sequence of colors, we ensured that the chosen colormap is both sequential and linear, thereby preserving the integrity of our results [58,59]. The color-coded cementum map was then overlaid onto the dentine surface (see Figure 5 in [30] for an example).

For each tooth, four parameters were then measured: (i) the maximum cementum thickness (MAX THI, in μ m); (ii) the location and the side of the root where the cementum thickness was the greatest (LOC MAX; location was scored as 1 for the apical third, 2 for the middle third, and 3 for the cervical root third; and in the sagittal direction: '<' stands for the buccal side while '>' stands for lingual; in the frontal direction: 'm' stands for mesial while 'd' stands for distal); (iii) the side where the cementum thickness was the smallest (LOC MIN; if no face could be identified, the mention "no" was used); and (iv) the pattern of apposition: preferential or non-preferential (PREF LOC; noted 'yes' for preferential and 'no' for non-preferential), where a cementum apposition is qualified as preferential if its distribution is not homogeneous around the long axis of the tooth root. When the apposition took an atypical appearance, it could take five different forms (Figure 5): a node (NOD) is a single and well-defined protuberance of cementum, greater than 2 mm, and which may resemble a hemisphere or be elongated. A nodule (Nds) is a well-defined cementum protuberance, less than 2 mm with an approximately hemispherical form, which systematically occurs in clusters. An atypical overgrowth (OG) is a very irregular and bulky apposition covering the root on two sides or more, and is greater than 3 mm in diameter. Ridges (RID) depict an apposition covering a surface wider than 4 mm, which can be compared to a mountain range. The cementum deposition represents a succession of elongated furrows and bumps (size of one ridge: width < 1 mm; length > 2 mm; height > 0.5 mm). Ridges lie obliquely to the long axis of the tooth root. A localized spike-

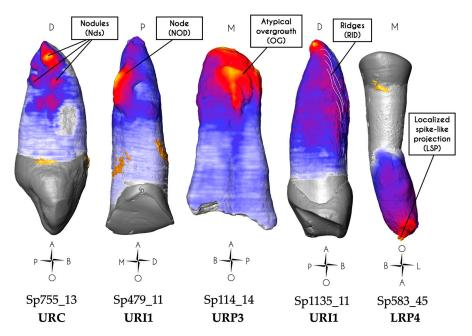

like projection (LSP) is defined as a single small apposition forming a sphere of cementum with spikes, smaller than 2 mm.

Figure 5. Three-dimensional thickness maps showing the five types of cementum apposition (from left to right): nodules (e.g., Sp755_13), node (e.g., Sp479_11), atypical overgrowth (e.g., Sp114_14), ridges (highlighted using thin undulating white lines; e.g., Sp1135_11) and localized spike-like projection (e.g., Sp583_45). Abbreviations stand as follows: O = occlusal; P = palatal; L = lingual; B = buccal; M = mesial; D = distal; A = apical. The orientation of the tooth Sp583_45 in the figure takes into account its rotated position within its bony socket with its actual buccal surface facing mesially (See Supplementary Information S1).

2.2.3. Confocal Microscopy

Each tooth was scanned in scanning confocal microscopy in order to characterize the surface texture of cementum apposition at greater resolution than microtomography. The microscope (S-Neox 3D optical Profiler, Sensofar[®] metrology, Barcelona, Spain) available at the PACEA laboratory (UMR 5199, Pessac, France) uses microdisplay scanning technology and has four objectives: $\times 5$, $\times 20$, $\times 50$ and $\times 100$. Confocal microscopy produces height maps that can be analyzed with a variety of descriptors for texture or roughness analysis. Each element of this microdisplay corresponds to a pixel on the color photographic sensor acting as a detector. The light source on this type of microscope is a monochromatic light-emitting diode in blue, green, red or white, each with a specific wavelength distribution [60]. The $\times 5$ objective was used to visualize and edit a preview of the area of interest (overview of the tooth). The fine characterization was carried out with the $\times 20$ objective in confocal fusion mode [61] with the following parameters: led color: blue (460 nm); gain (local variation in the sensitivity over the sensor area): 1.5; gamma (contrast factor can be described as the smoothness with which the image changes from black to white on a digital display): 1.7; factor (relates to the noise in an image; the noise is low if the factor is low, e.g., factor = 1): 2; and overlapping (limits of the registered fields of view straddling each other to avoid loss of information during the computation of the final 3D image): 10%. For each tooth and each acquisition session, all parameters were carefully recorded in an Excel sheet. The resulting surfaces had a lateral (x, y) spatial resolution of 0.65 μ m/pixel. The areas of interest were chosen based on the 3D thickness maps produced from the microtomographic scans. For each tooth, and to standardize the protocol, a measurement was made in the area of the root where the cementum thickness was the greatest (LOC MAX). Other regions of interest that presented an atypical visual aspect were sometimes recorded (i.e., areas with cementum ridges, different faces of impacted teeth).

Once the region of interest was fixed in x and y, the z-axis range was set in brightfield mode by determining the lowest and highest elevation points. In confocal mode, the light intensity is set before the beginning of the acquisition. The recorded topographic surface was considered as a raw surface that needed to be treated before extracting the 2D and 3D profiles using the SensoMap working software (version 8.2, Sensofar Group, Barcelona, Spain). SensoMap is a tool based on Digital Surf's Mountains technology, which is a surface analysis platform. It enables advanced analysis of surface data and generates customized reports, providing detailed insights into the characteristics of cementum surfaces. In a first step, the missing or unmeasured points were estimated using a specific algorithm (interpolation from surrounding points). A series of processing steps were recorded in a saved workflow (=template), which was applied the same way for each of the processed topographies. (i) Data acquisition—the process begins by capturing a layer of data from SensoScan, providing us with the initial 3D representation of the cementum surface. (ii) Surface levelling—in this stage, the acquired data are transferred to the SensoMap software (version 8.2, Sensor Group, Barcelona, Spain). The first task is to ensure that the surface is level. This is a crucial step to correct any irregularities in the original data, ensuring accuracy in subsequent analyses. (iii) Cropping and data enhancement—to focus our analysis on the relevant area, we cropped the data as needed. Additionally, any regions with nonmeasured points (NM) were filled in. This enhancement is vital for a comprehensive 3D model. (iv) Curvature removal-the cementum surface may have variations caused by the curvature related to the underlying root shape. To mitigate this, we applied a polynomial of degree 2, effectively removing these curvatures. This step resulted in a straightened 3D map, allowing for a clearer and more precise analysis. (v) Final 3D topography—once the curvature of the underlying dentine root surface was accounted for, we obtained the final 3D topography of the cementum surface. These data provide a detailed representation of the surface (Figure 6).

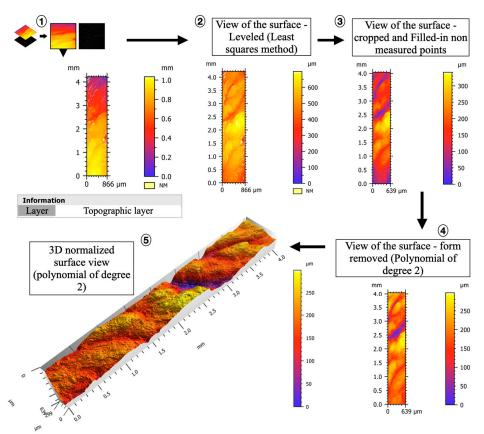

Figure 6. Workflow used to extract 3D surface topography (SensoMap software) from a cementum surface. Step 1: the topographic layer is extracted and processed in the SensoMap software; step 2: the

surface is leveled; step 3: the surface is cropped and non-measured points (NM) are filled in; step 4: the form (curvature related to root shape) is removed by applying a polynomial of degree 2, thus straightening the 3D map; step 5: the final 3D topography can be generated.

Once the 3D topography of the cementum surfaces was generated and post-processed, two parameters were collected: (i) the value of maximum vertical elevation (MAX VE, expressed in μ m) and (ii) the surface aspect. The evaluation of the surface aspect took into account three variables, based on qualitative visual inspection (see Figure 7 for guidelines): the vertical elevation: scored (+) if it was high (i.e., amplitude $\geq 200 \ \mu$ m), or (-) if it was low (i.e., amplitude < 200 μ m); the surface texture (ST): scored (S) for smooth or (R) for rough; the frequency of occurrence of the elevations (i.e., if the positive reliefs were close to each other), scored (1) if the frequency was high, or (2) if the frequency was low (Figure 7).

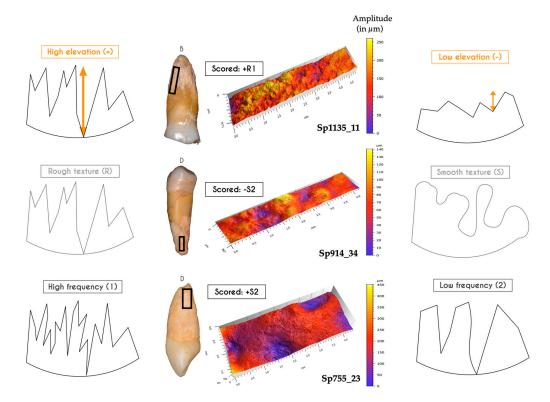

Figure 7. Surface aspect scoring system with examples from the study sample in the center. The sign (+ or -) represents the elevation, the letter (R or S) represents the texture, and the number (1 or 2) represents the frequency of relief. The schematized profiles of the cementum surfaces have been exaggerated for a better understanding of each of the studied variables. B = Buccal; D = Distal.

2.3. Statistical Analyses

The statistical analyses of the present study will enable (i) to identify trends, patterns, and concealed relationships among the variables we investigated; (ii) to assess the relevance of the groups we defined based on the observations and on the collection of qualitative and quantitative data; (iii) to identify the most influential factors among the measured features, thus providing insights into the underlying processes at play; and (iv) to bolster our interpretations and strengthen the reliability of our conclusions by minimizing potential biases.

The link between the etiologies and each explanatory variable was first investigated using appropriate graphical representations, depending on the type of the variable—violin plots and stripcharts for continuous variables, and barplots for ordinal and qualitative traits. Then, a Factor Analysis of Mixed Data, or FAMD [62], was performed on a subset of explanatory variables. This unsupervised (i.e., without a priori attribution of each tooth to an etiology) multivariate analysis aims to explore their relative strength and to identify and characterize their significant relationships. FAMD is a factorial method allowing for the analysis of datasets containing both continuous (i.e., quantitative) and categorical (i.e., qualitative) variables. It can thus be considered as a combination of Principal Component Analysis and Multiple Correspondence Analysis. The qualitative variables showing no variability (always absent or always present) or too little variability (only one presence or only one absence) were discarded upfront. In addition, an iterative algorithm for missing data imputation was applied to fill in the rare instances of missing values [63], for instance, due to the *ante-mortem* loss of the tooth crown in case of a carious lesion in an infected tooth. Biplots of specimens and factor levels were represented for the first three principal axes, and convex hulls were then drawn for each etiology group. In the end, FAMD enabled an efficient visualization of potential relationships among variables and associated groups, providing an overall perspective on how various dental features combine and distinguish themselves in comparison to the presumed etiologies.

Finally, a classification tree [64] was built to explain the etiology groups. A decision tree aims to create classes of specimens ("terminal leaves") using a combination of dichotomous splits on explanatory variables (the "nodes" of the tree), in such a way that the classes are optimally homogeneous relative to the etiologies. The algorithm utilizes all the quantitative and qualitative data collected on the sample to best classify the teeth in the etiology groups, based on thresholds of key features that will discriminate them from other groups (i.e., numerical threshold for a quantitative variable or the state 'presence' or 'absence' for an ordinal variable). A terminal group is considered as "pure" when specimens from only one etiological group have clustered together. Additional technical details about the criteria retained to grow the tree are available in Supplementary Information S2.

All analyses were performed using R 4.3.2 [65]. The entire R code written for this study, along with the description of the R packages used, is available online in Supplementary Information S2.

3. Results

From the micro-CT and confocal microscopy data of the archeological teeth investigated, several groups of cementum apposition patterns could be distinguished based on the 2D and 3D characterization of the dental tissues. All the results are summarized in Table 2. The macroscopic data and the set of 3D maps are presented in Supplementary Information S1.

3.1. Impacted Teeth

Impaction is the inability of a tooth to fully and normally erupt into the oral cavity due to various factors [66]. An impacted tooth does not fully emerge at the surface of the dental arch and is instead trapped within the jawbone. This condition can occur in both the maxillary and mandibular regions [55]. Two in situ maxillary contralateral canines (Supplementary Information S1, pp. 1–8) belonging to the same individual (Sp755) were completely retained in their bone sockets and therefore not worn (occlusal wear scored DEG: 1; DIR: 1; FOR: 1 [50].

		Visual Examination					Microtomography—3D Thickness Maps Confocal Microscopy—3D Topography Maps																			
	Specimens	Tooth	(Occlusal We		CAR	Pulp	IMP	нс		Bone	Context		MAX	MAX	MIN	PREF	Note	MAX	MAX	ST	Note	OF	MAX	ST	Note
			DEG	DIR	FOR	Si/Sta	EXP			FEN	CAL	NT	ANT	THI (μm)	LOC	LOC	LOC		LOC	VE(µm)				VE(µm)		
Group 1: Impacted teeth	Sp755_13 Sp755_23	URL ULC	1 1	1 1	1 1	-	0 0	1 1	3.3.m 3.3.m	0 0	0 0	-	-	1000 1070	2d 2d	< <	Yes Yes	Nds (d) NOD (d)	2d 2d	690 450	+S2 +S2	Nds IL	2m 2m	100 90	-R2 -R2	IL
Group 2: Infected teeth	Sp114_14 Sp335_23 Sp914_43 Sp1172_15	URP3 ULC LRC URP4	NA NA NA	NA NA NA	NA NA NA	1/4 1/4 1/4 1/4	M M M	0 0 0	3.4.M 1.4.M 1.4.m 1.4.M	1 1 0 0	0 0 0 0	0 2 0 1d	1 1 NA 1	1470 2160 1950 1380	m < d d	< > M No	No No No	OG RES (>) RES (d)	m < d d	475 250 450 110	+S2 +R2 +S2 -S2	AF	m	220	-S2	AF
Group 3: Hypo functional teeth	Sp17_15 Sp20_35 Sp173_45 Sp914_34 Sp1230_34 Sp1230_44 *	URP4 LLP4 LRP4 LLP3 LLP3 URP3	3 2 3 2 3 3	4 6 1 1 1	2 2 3 1 1		0 0 0 0 0 0	0 0 0 0 0	1.2.m 1.2.m 1.2.m 1.2.m 1.2.m	0 0 0 0 0	0 0 0 1 0	1d 0 0 0 0 0	1 2 NA 1 1	1640 1310 1470 1410 1240 1280	2m 1m 1> 1d 1m 1d	< < No Mo m	No No No No No	FR (2m) - SE - 2 roots	2m 1m 1> 1d 1m	160 180 170 140 110	-R2 -S2 -S1 -S2 -R2	FR IL CL	2d	150	+S2	CL
Group 4: Hyper functional teeth	Sp39_35 Sp199_11 Sp199_12 Sp335_13 Sp479_11 Sp591_12 Sp810_13 Sp876_35 Sp914_33 Sp10_44 * Sp1172_24 Sp1135_11	LLP4 UR11 UR2 URC UR12 URC ULC LLP4 LLC LRP3 ULP3 UR11	8 6 4 7 5 3 6 4 5 6 6	4 6 4 2 2 4 2 2 4 4 2 4 4 2 4	2 4 2 6 2 6 4 6 4 5		0 0 0 0 0 0 0 0 0 0 0 0 0 0 0	0 0 0 0 0 0 0 0 0 0 0 0 0 0 0	1.2.m 1.2.m 1.3.m 1.2.m 3.2.M 1.1.m 1.3.m 3.2.m 1.2.m 3.2.M 3.2.M 1.3.m	0 0 0 0 0 0 0 0 0 0 0 0 0	0 0 0 0 0 0 0 1 0 0 0 0 0	2 0 2 0 1d 0 2 0 1d 1d 1d 0	1 1 1 1 1 NA NA 2 NA NA 1 1	740 1380 900 1970 1480 1510 1030 790 1010 1270 2080 1200 1180	1m 1> 1d 1> 1> 2> 1> 1> 1> 1d 1>d 1>d 1>d 1>d	No < < < < < < < < < No m < 1<	Yes Yes Yes Yes Yes Yes Yes Yes Yes Yes	RES (1<) FR (1>m) NOD (m>) FR (1>) - Nds (>) - 2 troots NOD (d) RID (<)	1m 1> 1d 1m> 1d 1> 2> 1> 1> 1>	400 170 230 325 665 192 200 475 250 95 300	+R2 -R1 +R1 +S2 -R2 +R1 +S2 +R2 -R1 +S2 -R1	IL NOD FR Nds	1< 2 <d< td=""><td>350</td><td>+R1 +R1</td><td>RID</td></d<>	350	+R1 +R1	RID
Group 5: Mixed conditions	Sp583_45 Sp666_33 Sp709_31 Sp735_45 Sp876_44 Sp876_45 Sp884_34 Sp884_35 Sp914_35 Sp91300_14	LRP4 LLC LLI1 LRP4 LRP3 LLP4 LLP4 LLP4 URP3	6 7 4 NA 4 8 8 3 7	4 5 6 NA 6 3 7 3 4	2 6 4 3 NA 3 6 6 3 4	2/2 2/4 1/4 2/2 - 2/3 2/2	0 0 C M 0 0 W 0 0	0 0 0 0 0 0 0 0 0 0 0 0	3.2.M 3.2.M 3.1.m 1.2.M 1.4.m 1.2.M 3.4.M 3.4.M 1.2.m 1.2.M	0 0 0 0 0 0 0 0 0 0 0	1 1 0 1 1 0 0 0 0	1d 1m 0 1d 0 1m 1d 0 NA	2 NA 2 2 1 2 NA 2	2770 2350 1330 1230 1320 1670 1450 1590 1100 1440	1 1m 1< 1m 1d 1d d> 1d 1d 1m	<	Yes Yes Yes Yes No No Yes No No	LSP (1) NOD, CAR (m) LPS (<) CAR (m) RES (m<) FR (1>) W OG (>) CAR (d) CAR (m)	2> 1m 1d 2d 1d 2m	43 475 550 175 200 200 370 310 375 280	-S2 +S2 +R1 -R1 +R2 +R2 +R2 +R2 +R2 +R2 +R1	NOD LSP	d	118	-52	IL

Table 2. Detailed results of the hypercementosis characterization for each specimen investigated, with scoring of features from visual examination using macrophotographs, and inner dental tissues characterization using micro-CT scans.

DEG: degree; DIR: direction; FOR: form; CAR Si/Sta: carious lesion (Si/Sta classification); Pulp EXP: pulp exposure; IMP: impacted teeth; FEN: bone fenestration; CAL: calculus; NT: tooth loss in neighboring teeth; ANT: antagonist; C: pulp exposure due to carious lesion; W: pulp exposure due to occlusal wear; M: mixed context, pulp exposure due to carious lesion and/or occlusal wear; MAX THI: maximum thickness; MAX LOC: location of maximum cementum thickness (the number corresponds to the location on the root; when the cemento-enamel junction was not visible, the number was omitted); MIN LOC: location of minimum cementum thickness (if no side could be clearly identified, "No" was used); PREF LOC: preferential location; 1: apical root third; 2: middle root third; 3: cervical root third; m: mesial; d: distal; <: buccal; >: lingual; Nds: nodules; NOD: nodes; OG: atypical overgrowth; RID: ridges; LSP: localized spike-like projection; RES: resorption; FR: fracture; SE: super-erupted tooth; MAX VE: maximum vertical elevation; ST: surface texture; OF: other face; IL: irregular lacunae; CL: contained lacunae; AF: accessory foramen; *: teeth excluded from the sample following the inspection of the µCT data, which revealed that these teeth actually had two roots concealed by the overlaying cementum; NA: not available.

3.1.1. Visual Examination

Both canines showed a mixed form of hypercementosis, which combines a significant diffuse hypercementosis covering the whole root from the apical third to the cervical root third, and a particular focal apposition. In Sp755_13, this mixed hypercementosis was scored as 3.3.m (type 3: diffuse and local type; stage 3: covering all of the three root thirds; m: moderate form), which means that this tooth displays a focal hypercementosis with a nodular form, extending from the apical to the medial root third (Figure 8). In Sp755_23, the mixed hypercementosis was also scored as 3.3.m; the focal apposition is limited to the apical third and is similar to a node form.

3.1.2. Microtomography and 3D Thickness Maps

Both teeth are affected by hypercementosis covering the whole surface of their root, from cervix to apex, with a preferential apposition of cementum on the distal side of the root, with the maximum cementum thickness (n= 2; Sp755_13: 1000 µm; Sp755_23: 1070 µm) occurring under the form of nodes or nodules (Figure 8). For both canines, the thinnest cementum apposition was found on the buccal aspect of their root.

3.1.3. Confocal Microscopy and 3D Topography Maps

For each tooth, two acquisitions were made: one focusing on the most important cementum apposition (distal side) and a second on the opposite (mesial) side. These canines show the same surface condition according to the observed face (distal side scored +S2 (Figure 8); mesial side scored -R2). Note that Sp755_13 shows the highest vertical elevation of the whole study sample (690 μ m), higher than that of Sp755_23 (450 μ m).

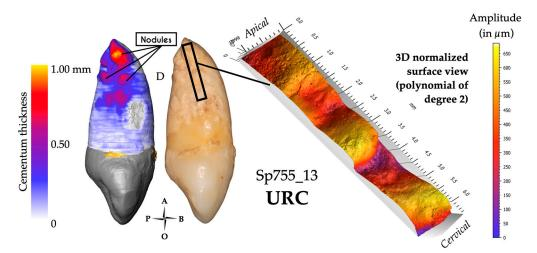

Figure 8. Results for specimen Sp755_13. The 3D thickness map (left), photograph (center) and 3D topography (right) of a region of interest (black frame on the photograph) show the very undulating surface of this atypical apposition displaying the maximum cementum thickness on this tooth (nodules). For this group, hypercementosis was scored 3.3.m, with an average of 1035 μ m of the maximum cementum thickness. This surface was scored +S2 (typical profile of these two impacted teeth).

3.2. Infected Teeth

This group concerns four teeth with no preserved crown (i.e., Sp114_14, Sp335_23, Sp914_43, and Sp1172_15; Supplementary Information S1 pp. 9–11, 12–14 and 18–21, respectively; Figure 8). Several factors may have induced tooth crown loss, such as a major carious process destroying the crown, or severe wear reaching the roof of the pulp cavity. These two processes may also be combined. Most of the time, when the crown breaks off, the pulp gets exposed, which is reported to affect cementum apposition [52]. We hypothesize that these teeth were infected because oral bacteria passed through the exposed pulp. At an advanced stage of infection, this may be expressed as a dental abscess [53].

3.2.1. Visual Examination

In archeological dental specimens, ascertaining tooth infection may be determined by the observation of resorption and fenestration of the alveolar bone. Since the integrity of the cemento-enamel junction may be affected when the crown breaks off, neither wear nor the condition of the cervical root third could be safely scored in these teeth. Occlusal wear was therefore scored as "NA". These teeth were assigned the highest carious stage because of the substantial damage only leaving a partial tooth root (Si/Sta classification: 1/4). Two teeth out of four (i.e., Sp114_14 and Sp335_23) showed fenestration in the bone socket, indicating a severe apical abscess. Hypercementosis was scored as stage 4 for all teeth. Three of these teeth have a diffuse form of hypercementosis (Sp_335_23, Sp914_43, and Sp1172_15; Figure 9) and three have the mixed form of Sp114_14. The form of hypercementosis is marked for Sp114_14, Sp335_23, and, Sp1172_15 (Figure 9) and moderate for Sp914_43.

3.2.2. Microtomography and 3D Thickness Maps

Overall, in this group of infected teeth, the maximum cementum thickness is on average 1740 μ m (n = 4; range: 1380–2160 μ m, SD: 375 μ m) and the apposition is non-preferential. Two teeth (Sp335_23 and Sp1172_15) show traces of cementum resorption at the root apex (Figure 9). Sp114_14 shows a particular aspect of its dentine on the apical root third in the 2D micro-CT slices, suggesting resorbed dentine had been replaced by the secretion of compensatory cementum (Supplementary Information S1 pp. 9–11). In the same tooth, the cementum shows an atypical overgrowth (see Methods for a definition). Except for Sp1172_15, the external aspect of the cementum in these infected teeth may suggest a continuous remodeling of this tissue (Figure 9).

3.2.3. Confocal Microscopy and 3D Topography Maps

On average, the vertical elevation of cementum reaches 320 μ m in these four infected teeth, with the lowest value at 110 μ m (Sp1172_15) and the highest value at 475 μ m (Sp114_14). Overall, the 3D topography of the cementum on these teeth shows a high amplitude and a smooth surface. The tooth Sp1172_15 is different in having a low vertical elevation with a relief of small amplitude, and its surface texture is smooth both distally and mesially (Figure 9). Smaller holes are visible on both surfaces, which may be interpreted as accessory foramina. This group has a high cementum thickness, and surface specificities (e.g., resorption, remodeling marker) that may suggest compensatory apposition in response to chronic infection.

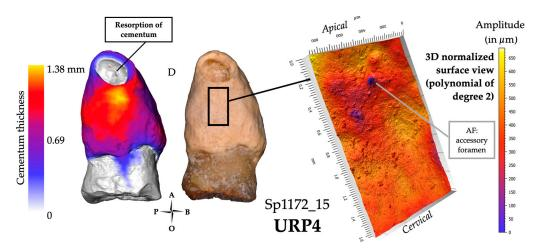

Figure 9. Results for specimen Sp1172_15, an example of the infected teeth profile. The 3D thickness map (left), photograph (center) and 3D topography of an area of interest (black frame on the photograph; right). For this group, the significant extent of the hypercementosis was mainly scored 1.4.m and the average of the maximum cementum thickness was 1740 µm.

3.3. Hypofunctional Teeth

The third group concerned hypofunctional teeth, which involves teeth with a minimal degree of wear (score 2 or 3 after [50]) or which had lost their antagonist teeth *ante-mortem*. This group comprised six teeth. The micro-CT scans revealed that Sp1230_44 had two co-alescent roots hidden under the cementum; therefore, this tooth was excluded from this sample of single-rooted teeth.

3.3.1. Visual Examination

Two teeth (Sp20_35 and Sp914_34) are slightly worn (score: 2; Figure 10), while the three others (Sp17_15, Sp173_45, and Sp1230_34) display a slightly more advanced stage of wear (score: 3). Only one tooth (Sp1230_34) presents some dental calculus on the root surface just below the cervical line. All specimens preserved their adjacent teeth, except for Sp17_15, which lacks its distal neighboring tooth. Sp173_45 does not have any antagonistic teeth and appears super-erupted (i.e., continued eruption of the tooth beyond the occlusal plane), which caught our attention. All the teeth have hypercementosis scored as 1.2.m.

3.3.2. Microtomography and 3D Thickness Maps

For this group of hypofunctional teeth, the maximum cementum thickness reached an average of 1410 μ m (n = 5; range: 1240–1640 μ m, SD: 154 μ m), with no consistent location on a preferential side of the tooth. The apposition is thus non-preferential, and the occurrences of maximum thickness of cementum are not restricted to a delimited area of the root surface (Figure 10).

3.3.3. Confocal Microscopy and 3D Topography Maps

The vertical elevation of the cementum has an average of 150 μ m, with the lowest value at 110 μ m (Sp1230_34) and the highest value at 180 μ m (Sp20_35; Figure 10). For Sp17_15, the data were acquired in an area of cementum fracture, so it was not considered in the group average. Most of the tooth roots show flat relief textures, with a low amplitude and a low frequency pattern. However, two teeth show a different cementum configuration: Sp173_45 is a super-erupted tooth with a root surface of relatively low amplitude, and smooth texture, but with numerous small-diameter depressions (i.e., 0.02–0.1 mm). The mesial side of the second tooth, Sp20_35, shows the typical surface of this group (i.e., scored -S2), yet with several small depressions (i.e., 0.01–0.03 mm) with an irregular outline, which we interpret as lacunae of resorption (Figure 10). The mesial side of the Sp20_35 root shows a stronger amplitude with larger and better-defined lacunae (i.e., 0.05–0.2 mm) with sharp borders, which could result from fibrous insertions.

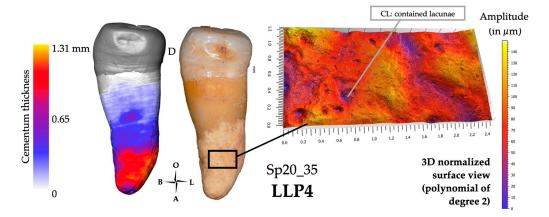

Figure 10. Results for individual Sp20_35, which may represent the group of hypofunctional teeth. The 3D thickness map (left), photograph (center) and 3D topography of a region of interest (black frame on the photograph; right) show the distribution of cementum, which is not preferential. For this group, hypercementosis was scored as 1.2.m or M, with an average maximum cementum thickness of 1410 μm.

3.4. Hyperfunctional Teeth

The last group comprises 12 teeth described as hyperfunctional because their wear is either substantially pronounced (e.g., DEG: 3–8) or shows an atypical aspect, such as spiral grooves (e.g., Sp591_12), oblique wear facets (e.g., Sp471_11), or other unusual configurations that do not correspond to regular wear patterns (e.g., Sp876_35). We consider these teeth to have been subjected to significant mechanical loads. Specimen Sp1010_44 was excluded from the sample following the inspection of the micro-CT data, which revealed that this tooth actually had two roots concealed by the overlaying cementum (similar to the case of Sp1230_44 mentioned above). Note that all the maxillary incisors of our sample were classified in this group (Figure 11).

3.4.1. Visual Examination

Most cases of cementum apposition are concentrated in the apical root third, but visual examination of hypercementosis does not give a consensus of classification [29]. One tooth was scored 1.1.m (i.e., Sp591_12), five teeth were scored 1.2.m (i.e., Sp39_35, Sp199_11, Sp335_13, Sp876_35, and Sp914_33), three teeth were scored 1.3.m (i.e., Sp199_12, Sp810_13, and Sp1135_11; Figure 11), three teeth have a mixed profile of hypercementosis and were scored 3.2, two with marked hypercementosis were scored "M" with node-like apposition (i.e., Sp479_11 and Sp1172_24) and one with moderate hypercementosis was scored "m" with nodular apposition (i.e., Sp810_23).

3.4.2. Microtomography and 3D Thickness Maps

The maximum cementum thickness is on average $1205 \ \mu m (n = 12; range: 740-1970 \ \mu m$, SD: 349 μm). The apposition is preferential, with an apico-lingual location for all maxillary incisors (Figure 11). In addition, 10 out of the 12 teeth have their smallest cementum apposition on the buccal surface of their root. Four teeth show specific shapes of cementum apposition: one nodule-like (Sp810_23), two node-like apposition (Sp479_11 and Sp1172_24), and a single tooth (Sp1135_11) displaying a ridge-like apposition on its buccal side. These types of hypercementosis are found on teeth with a high degree of wear (scores 6 and 7).

3.4.3. Confocal Microscopy and 3D Topography Maps

The vertical elevation of the cementum has an average of 300 μ m, with the highest value at 665 μ m in Sp479_11 with a characteristic node-shaped apposition. The data acquisition for Sp591_12 was performed in an area of cementum fracture, so it was not considered in the group average.

Among the 12 teeth of the hyperfunctional group, three profiles look similar and have already been encountered in the impacted group (i.e., Sp755_13 and Sp755_23). They are characterized by the nodule and node apposition types. The surface condition was scored +S2, indicating a surface with high amplitude, a smooth aspect with low frequency of patterns (e.g., Sp491_11 and Sp810_23). The other profiles have a rough surface texture, scored R (Figure 11).

After defining these groups and their specific patterns of cementum apposition (Figures 8–11), it appeared that several teeth displayed mixed features. Indeed, they could classify in several groups at the same time, which justified the establishment of a last group called "mixed condition".

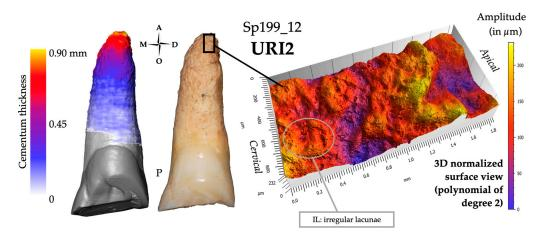

Figure 11. Results for individual Sp199_12, which may represent the group of hyperfunctional teeth. The 3D thickness map (left), photograph (center) and 3D topography of a region of interest black frame on the photograph; right) show the distribution of cementum, which is preferential for this group with an apical and lingual location. The average of the maximum cementum thickness is 1205 µm. The surface profiles have mainly a rough surface texture, scored R.

3.5. Mixed Condition

Ten teeth showed a mixed apposition profile and are characterized by the combined presence of severe wear (score > 5) and inflammatory or infectious phenomena. Six teeth present a degree of wear greater than or equal to 6 (i.e., Sp583_45, Sp666_33, Sp709_31, Sp884_34, Sp884_35, and Sp1300_14). Six teeth have a carious lesion (i.e., Sp666_33, Sp735_45, Sp876_44, Sp876_45, Sp914_35, and Sp1300_14). Sp666_33 shows a specific combination of node-type apposition, heavy wear (score: 7), a carious lesion (score: 2/2) and a calculus deposit (Supplementary Information S1, pp. 82-84). Two cases of localized spike-like projection are also present in this group (Sp583_45 and Sp709_31). These projections are positioned in the most apical part of the root, at the tip of the apex. They could be related to the fusion of the bone and cementum resulting in an ankylosis of the tooth onto the floor of the bony socket. These same teeth show calculus deposits, especially noticeable on Sp709_31. Six out of the ten teeth, among which was Sp583_45, have no antagonist. In our overall sample, there were only eight teeth without antagonists. Two teeth (Sp884_34 and Sp884_35) attributed to this group "mixed condition", and without antagonist belong to the same individual and show a very advanced wear stage (score: 8), which even resulted in pulp exposure in Sp884_35. In this tooth, cementum apposition takes the form of an atypical overgrowth (similar to Sp114_14, classified as an infected tooth).

Furthermore, specimens Sp583_45, Sp666_33, and Sp1300_14 (See Supplementary Information S1, pp. 79; pp. 82; pp. 107) have a significant number of missing teeth, suggesting poor oral health. All the studied teeth in these specimens were classified as 'mixed', likely indicating that the teeth of these individuals were subjected to various conditions successively or concurrently (e.g., wear, carious lesions, periodontal disease), ultimately resulting in a near-total loss of their dentition.

The maximum cementum thickness in this "mixed condition" group reached 1625 μ m on average (N = 10; range: 1100—2770 μ m; SD: 529 μ m), and is found on the distal side of the root for half of this group. The highest values were found in Sp583_45 at 2770 μ m with a localized spike-like projection, and in Sp666_33 at 2350 μ m with a node-like apposition (Supplementary Information S1, pp. 83). It can also be noted that, in carious teeth, the side of maximal apposition of cementum coincides with that of the carious lesions. The vertical elevation of cementum has an average value of 330 μ m (range: 175—550 μ m). The most common surface aspect of this group scores +R2. The tooth with node-like apposition (Sp666_33) also looks like impacted teeth or hyperfunctional teeth, which have the same focal hypercementosis profile (i.e., Sp479_11, Sp755_23). Its surface condition was noted as +S2.

Our results, thus, revealed different apposition patterns with several surface topographies that can be correlated with supposed etiological contexts (Figures 8–11).

3.6. Statistical Analyses

From the qualitative and quantitative data collected above, we assessed and identified statistically meaningful links between the various analyzed variables, and to test *a posteriori* the potential statistical definition of the five groups of supposed etiologies (i.e., impaction, infection, hypofunction, hyperfunction, and the mixed condition). Detailed results are presented in Supplementary Information S2.

The violin plots (Figure 12) revealed that two variables, the maximum thickness of cementum (MAX_THI; in μ m) and the maximum vertical elevation of cementum (MAX_MICRO; in μ m) allow for the clear distinction between impacted teeth (IMP) and hypofunctional teeth (HYPO) from the rest of the groups. Both IMP and HYPO exhibited narrower ranges of MAX_THI, with mean values approaching 1000 μ m for impacted teeth and around 1500 μ m for hypofunctional teeth. In contrast, the other groups (i.e., the hyperfunctional (HYPER), infected (INF), and mixed (MIX) groups) displayed a much broader range of variation, spanning from approximately 200 to 3000 μ m of maximum cementum thickness, with a considerable overlap. Concerning MAX_MICRO, the two IMP teeth showed again a narrower variability and high elevations around 600 μ m, while hypofunctional teeth exhibited a more restricted variability around 170 μ m, albeit in the lower range compared to other groups (approximatively 300 μ m). The hyperfunctional, infected, and mixed groups presented entirely overlapping vertical elevation distributions, with mean values around 300 μ m.

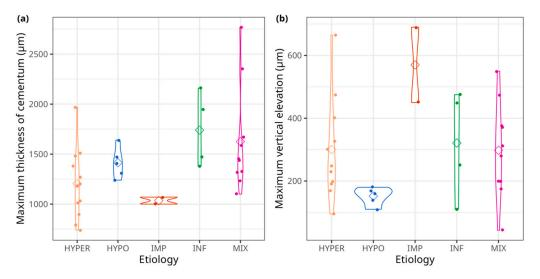

Figure 12. Individual specimen values and mean values of (**a**) maximum thickness of cementum (MAX_THI, in μ m) and (**b**) maximum vertical elevation of cementum (MAX_MICRO, in μ m) by etiology in the Sains-en-Gohelle sample. Mean values for each etiology are symbolized by diamonds. HYPER = hyperfunctional teeth; HYPO = hypofunctional teeth; IMP = impacted teeth; INF = infected teeth; MIX = mixed condition.

The barplots (Figure 13) highlight two main determining variables in the clear separation of groups. A preferential location of cementum apposition was only found in the HYPER, IMP, and MIX groups. In contrast, pulp exposure was observed only in the INF and MIX groups.

Following these univariate analyses, a Factor Analysis of Mixed Data (FAMD, [62]) was performed. In this analysis, two continuous variables, three ordinal traits related to dental wear, and a subset of qualitative traits were considered. Some non-polymorphic traits, meaning those that were consistently equal to 0 or 1 across the entire sample, and a trait observed in only one individual, were excluded from the analysis (Supplementary Information S2). The

etiological groups were identified after running the FAMD by displaying convex hulls on Figure 14a,c. Axis 1 explained 14.4% of the total variance, quite similar to Axis 2, which reached 11.6%, while Axis 3 only explained 8.1% of the total variance of the sample.

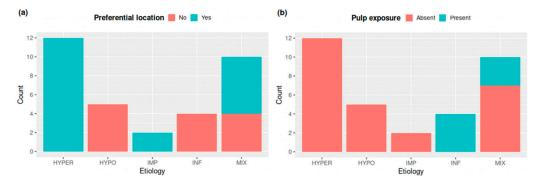

Figure 13. Barplots for (**a**) Preferential location and (**b**) Pulp exposure, depending on etiology. "Count" is for sample size and scores are as follows: 0 = absence or 1 = presence. HYPER = hyperfunctional teeth; HYPO = hypofunctional teeth; IMP = impacted teeth; INF = infected teeth; MIX = mixed condition.

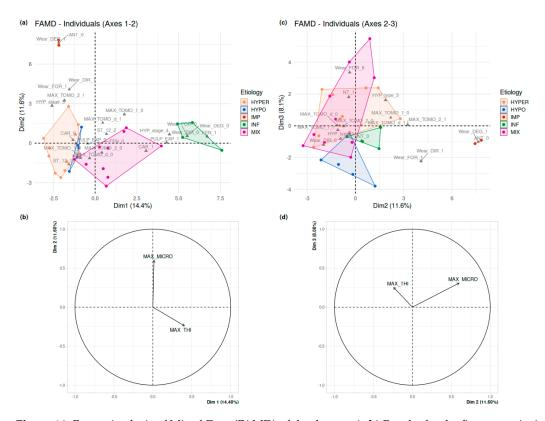

Figure 14. Factor Analysis of Mixed Data (FAMD) of the dataset. (**a**,**b**) Results for the first two principal axes; only those factor levels reaching a quality of representation (\cos^2) greater than 0.56 are represented on (**a**). (**c**,**d**) Results for the principal axes 2 and 3; only those factor levels reaching a quality of representation (\cos^2) greater than 0.45 are represented on (**c**). See Supplementary Information S2 for details. HYPER = hyperfunctional teeth; HYPO = hypofunctional teeth; IMP = impacted teeth; INF = infected teeth; MIX = mixed condition.

Axis 1 separated almost completely the teeth identified as HYPER (lower values) from the MIX (higher values). The HYPO teeth tightly clustered with the highest values of the HYPER group. The HYPER and the HYPO teeth are characterized by an absence of carious lesion or pulp exposure (CAR = 0; PULP_EXP = 0), and by a cementum apposition at the apical root third (MAX_TOMO_1 = 1). High values along Axis 2 separated the two IMP

21 of 32

teeth well from any other groups, while they all overlapped along Axes 1 and 3. They are characterized by an unworn tooth crown (Wear_DEG_ = 1) and the inability to score the feature "antagonist tooth" (ANT = 0). The INF teeth also represent an isolated cluster, with high values along Axis 1, while there was some overlap with HYPER, HYPO and MIX following Axes 2 and 3. As expected, the INF teeth were characterized not only by the inability to score the three features of wear (Wear_DEG, Wear_FOR, Wear_DIR) on their broken-off crown, but also by the presence of bone fenestration (FEN = 1), of pulp exposure (PULP_EXP = 1) and a partially or fully damaged cemento-enamel junction (HYP_Stage = 4). Axis 3 separated mostly the INF, IMP and HYPO teeth (lower values) from the clusters of HYPER and MIX teeth (higher values). As already shown in the barplots on wear (Figure S3 in Supplementary Information S2), the two later clusters involve the variables attesting of heavy wear stages.

As for continuous variables, the maximum vertical elevation of cementum (MAX_MICRO, in μ m) is the most contributive variable, which seems to separate the HYPER and HYPO from the MIX, INF and IMP (Figure 14b,d). The maximum thickness of cementum (MAX_THI, in μ m) has a weaker effect and seems to distinguish HYPER and IMP from MIX and INF.

The decision tree (Figure 15) exhibits a high level of terminal group purity (six out of seven), indicating that each etiology group was accurately classified based on the measured criteria. The entire sample is contained within the root of the tree (i.e., HYPER: n = 12; HYPO: n = 5; IMP: n = 2; INF: n = 4; MIX: n = 10).

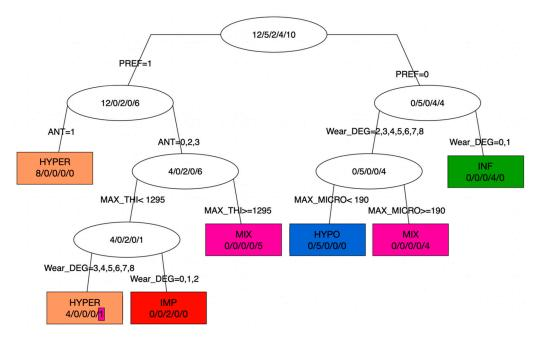

Figure 15. Decision tree for explaining the etiology using all covariates. Terminal leaves are represented as rectangles, while intermediate nodes are represented as ellipses. In each node, the majority class is displayed, along with the number of individuals in the classes HYPER/HYPO/IMP/INF/MIX, respectively. PREF: absence (0) or presence (1) of preferential location of cementum on the root surface; ANT: antagonist teeth (0: not relevant because the tooth of interest is impacted; 1: presence; 2: *ante-mortem* loss; 3: not applicable); MAX-THI: maximum thickness of cementum (in μ m), MAX_MICRO: maximum vertical elevation of the cementum surface (in μ m); Wear_DEG: wear scores following Molnar et al. [50]. HYPER = hyperfunctional teeth; HYPO = hypofunctional teeth; IMP = impacted teeth; INF = infected teeth; MIX = mixed condition.

The first node (i.e., branch bifurcation) is based on preferential cementum apposition (PREF: 0 for absence, 1 for presence), establishing a clear distinction between IMP/HYPER on one side (PREF = 1) and HYPO/INF (PREF = 0) on the other, while teeth from the

mixed condition (MIX) are found to be about equally distributed on either side. This initial dichotomy forms the foundation of this classification.

In cases of preferential location of cementum (PREF = 1), and of presence of the antagonist tooth (ANT = 1), the second node distinctly separated eight teeth clustering into a pure group, HYPER. Alternatively, at this second node, when the antagonist tooth was lost *ante-mortem* or could not be scored (ANT = 2, or 0, 3, respectively), the remaining teeth were classified as a group of hyperfunctional (HYPER), impacted (IMP) or mixed condition (MIX) teeth. From the third node, the maximum cementum thickness (MAX_THI in μ m) is the key discriminatory variable, with a threshold at 1295 μ m. This clearly distinguishes the IMP/HYPER groups which have a MAX_THI inferior to that threshold, while five MIX teeth cluster in a pure terminal group, with a MAX_THI equal to or greater than 1295 μ m. From the IMP-HYPER cluster, a fourth node was based on the degree of wear (Wear_DEG: 0: not applicable because crown not preserved; from 1: no wear to 8: heavy wear, where the tooth crown is totally worn away, and the chewing surface is on the root itself), modified after Molnar [50]'s classification. Two teeth cluster in a pure group of impacted teeth (IMP) for a score of 0, 1, or 2. The other terminal group involves teeth with a degree of wear greater than 3, and contains four hyperfunctional teeth and a MIX tooth (Sp735_45).

In the case of the non-preferential apposition of cementum (i.e., PREF = 0), the first node also involves the degree of wear, with a HYPO/MIX cluster on one side (Wear_DEG > 2) and, on the other side, a pure group of INF teeth for which wear could not be scored or was absent (Wear_DEG = 0 or 1). Finally, the HYPO and MIX teeth were distinguished as pure clusters by a threshold in maximum vertical elevation (MAX_MICRO, in μ m); all HYPO teeth had a value < 190 μ m.

Finally, each step of the classification process contributed to the overall purity of the groups, ensuring the precise identification of different etiologies and highlighting the case of a MIX tooth, Sp735_45, classified as HYPER.

4. Discussion

Using microtomography and confocal microscopy, the present work aimed to investigate whether different patterns of hypercementosis could be distinguished, and whether each of these patterns could be related to a specific etiology. The finer understanding of cementum apposition in our archeological sample could contribute to better characterize that of other archeological and fossil human groups, and thus to discuss oral health, and para- and non-masticatory activities.

The Sains-en-Gohelle series was chosen for its substantial number of individuals, for the quality of preservation of the skeletal remains, and particularly for the relatively poor oral health status documented in this sub-actual population (7th–17th century A.D.). d'Incau [46] has reported on the identification and the frequency (30.95%, i.e., 126 out of the 407 individuals studied) of hypercementosis in this series. This frequency seems high in comparison to what Kim et al. [43] documented in a contemporary population (Department of Oral Radiology, School of Dentistry, Kyung Hee University during January 1984 to December 1989), with only 8.2 % within 4236 individuals. A series from Clermont-Ferrand (Puy-de-Dôme, Amadeo street "Centre Hospitalier Sainte-Marie", France [67]), which dates from a period between the High Middle Ages and the early Classical Middle Ages (4th–10th century A.D.), shows a frequency of 16.83% for 101 individuals [46,67]. Besides these results, which concern sub-actual and present-day populations, Martin-Francés et al. [68] determined a much higher frequency of hypercementosis (61.57%) among a group of 242 teeth from European Middle Pleistocene hominin specimens from Sima de Los Huesos (Sierra de Atapuerca, Spain). Le Cabec et al. [30] reported that almost all of the Neanderthal specimens they investigated showed hypercementosis (n = 95anterior teeth). Other articles report the presence of hypercementosis on teeth from the past, including Neanderthal individuals (e.g., [69–72]), as well as individuals from earlier (e.g., Plio-Pleistocene, [73]; early Pleistocene, [68]; Late Pleistocene from South Africa, [74]) or more recent times (e.g., 8–3.5 ka B.P., [75]).

Hypercementosis is therefore very common in past populations. Our results revealed four distinct groups of types of cementum apposition in the Sains-en-Gohelle sample, with characteristic profiles of their assumed oral environment (i.e., impacted teeth, infected teeth, hypofunctional teeth, and hyperfunctional teeth).

4.1. Impacted Teeth Are Characterized by a Diffuse and Asymmetric Hypercementosis Distribution

The diffuse hypercementosis covering almost the entire root of these teeth (apposition from the apex to the cervical third) could be a marker of impaction. This type of hypercementosis, scored 3.3.m (type 3: diffuse and local type; stage 3: covering all of the three root thirds; and m: moderate form) and extending until the cemento-enamel junction, was not found in other teeth of the sample. Cementum apposition on impacted teeth has been described in the literature, the suggested cause being age [55,76]. In the present study, the average maximum cementum thickness of this impacted group is the lowest compared to the other groups (Table 2). However, the 3D thickness maps show preferential cementum apposition (especially on the distal side) as singular nodule or node shapes (Figure 8). In confocal microscopy, the surfaces showed a smooth aspect with a significant vertical elevation (Figure 8). These patterns seem to contradict the idea that an impacted tooth is passive and has a cementum layer that appends evenly and homogeneously throughout life along the length of the root and around the root axis. This profile of hypercementosis highlighted in our study confirms the hypothesis put forward by Massé et al. [29]. The impacted tooth has a normal periodontium; we could hypothesize that the eruption process was blocked, as malposition or an obstacle would prevent the proper eruption of these teeth to occur. We suggest that eruption events apply forces to the periodontal ligament. Compression zones could potentially result from blocked eruption. Azaz et al. [55] suggested that continuous altered eruptive forces may act as a factor stimulating apposition. The nodules and node appositions could be explained by these compression cycles; the apposition would be a compensatory response to these eruption events. Our results would be in agreement with the observations made by Zemsky [77] on histological sections, showing the preferential apposition of cementum on one side of the tooth root, predominantly located in the middle to apical root thirds, with a notable surface irregularity.

Though extremely rare, impacted canines have been observed in fossil individuals. López-Valverde et al. [78] and Dean et al. [79] described an impacted left permanent canine belonging to a Neanderthal from northern Spain (mandible SDR 7-8, Cueva de El Sidrón-Asturias, Spain, 90–40 ka). Bailey and Hublin [40] described an isolated left mandibular canine (canine Xb Z8, Grotte du Renne at Arcy-Sur-Cure, France) showing no trace of occlusal or proximal wear and suggested that it was an inclusion. This tooth shows a hypercementosis similar to the impacted canines in our sample (see Figure 4.4 in [40]). The hypercementosis is diffuse, covering almost the entire root, and cementum seems to be thicker on the distal side. This thickening is at the junction between the apical and middle root thirds. The presence of an impacted mandibular canine has also been described on the Le Moustier 1 Neanderthal adolescent [80]. It would be very interesting to look at micro-CT data of these teeth to further investigate their root morphology and to characterize their cementum distribution.

4.2. Infected Teeth Have an Extensive and Non-Preferential Hypercementosis Distribution

The second group identified concerned teeth that had lost their crowns as a result of a carious process and/or heavy wear. The maximum thickness of cementum shows the highest average in the sample. In response to an infectious process, cementum seems to deposit more extensively and would surround the root uniformly.

According to Beauval et al. [45], the overall frequency of carious lesions in the Sainsen-Gohelle series is 74.8 % for adults. These values are particularly high and exceed those found in other European medieval series (e.g., [81]). Expectedly, this high prevalence in carious lesions is to be correlated with a diet rich in cereals and carbohydrates [82]. Carious lesions form following a progressive process and are induced by the consumption of sugar-rich diet and poor oral hygiene. Early caries are limited to the enamel and may not cause any symptomatic manifestation. However, when the process becomes more extensive, the dental pulp is no longer protected from its external (oral) environment, leading to inflammation (e.g., [83]).

We propose that an initial compensatory response consists of forming hypercementosis. If the inflammation is left untreated, tooth decay continues its progression, and bacteria pass through the dentine to reach and contaminate the pulp, resulting in an infection. An abscess may form around the root, thus destroying the infected bone and even creating fenestration of the dental alveolus. A second episode of hypercementosis formation may occur in response to this infection. This hypothetical multiple apposition would explain the high cementum thickness in this group and could also explain the mixed patterns found in our sample where apposition is moderate and homogeneous on the root (e.g., Sp876_45 and Sp914_35) in response to inflammation due to early caries.

Caries are a marker of oral health but also provide information on the diet of past populations [84]. Carious lesions are more frequently described at the beginning of the Holocene, some 11,000 years ago, with the Neolithic revolution (e.g., [85]). Yet, among the Middle Paleolithic hominids, dental caries remain rare [36,80]. In fact, the Neolithic is marked by the increased use of animal husbandry and agriculture. This revolution saw a rapid and unprecedented increase in the quantity of carbohydrates in the diet, provided by cereals (e.g., [84,85]). However, some cases have caught our attention, suggesting that caries may be older than previously thought. Lacy et al. [86] described a case of hypercementosis on a mandibular molar dated to the Late Pleistocene (China-ca. 100 ka B.P.). The presence of hypercementosis was attributed to a major carious lesion resulting in pulp exposure. Similarly to Sp666_33 in our sample, the cementum seemed to be preferentially deposited on the same side as the caries (Supplementary Information S1, pp. 82–84). Tillier et al. [37] described a Neanderthal maxillary incisor exhibiting extensive decay (KMH27-ULI2, Kebara Cave, Israel, 60 ka B.P.; [87]), where an apposition of cementum was observed in the cervical half of the root. Micro-CT data would enable the assessment of whether the distribution and thickness of cementum in these teeth would match the same pattern as that found in our sample. Beauval et al. [45] also reported that approximately 86 % of adult individuals from Sains-en-Gohelle exhibited dental calculus, indicating poor oral hygiene within this population. However, it should be noted that the potential loss of information and the preservation of such remains make these results tentative in nature. The amount of calculus and its location below the cemento-enamel junction may be indicative of a periodontal disease, which is also known as a factor regulating cementum apposition. It should be noted that the frequency of dental calculus may be high in Paleolithic huntergatherer populations. However, in the context of archeological studies, it is important to consider biases and the loss of information that occur over time. These factors can have an impact on the actual frequency of observed dental calculus. The physico-chemical properties of saliva play a major role in calculus formation. If the saliva is not permanently acidic, as in the case of a protein-rich diet (e.g., raw meat and fish), then food deposits can mineralize and turn into calculus [88]. This may explain why calculus is found in such high quantities in these populations (e.g., [68]). Our results showed that in combination with other factors, cementum apposition appeared to be important (e.g., Sp_666_33; Supplementary Information S1 pp. 82–84). We suggest that periodontal disease causes deposition of compensatory cementum, in addition to an already-existing factor (e.g., [42]). This is possibly the case for the "Red Lady" (mandibular teeth of a Magdalenian human skeleton from the site of El Mirón cave, Spain; 18 ka B.P.) described by García-González et al. [39]. Based on micro-CT data, they described an extensive and generalized cementum apposition in this specimen, with cementum thickness ranging from 260 to 1380 μm [39]. More specifically, in the molars and premolars, the deposition affects the entire root height, but in the incisors, it only appears in the apical half of the root both on the mesio-distal and bucco-lingual sides [39]. Those instances of generalized hypercementosis can be found

in cases of the Paget's disease (e.g., [89]). Regarding the "Red Lady", the authors have nevertheless excluded this possibility after conducting bone analysis [39]. Nevertheless, they did not produce high-resolution hypercementosis profiles of these teeth. Considering the extensive wear present in this specimen, we propose that a combination of these two factors (e.g., periodontal disease and intensive masticatory effort) was at play. We hypothesize that the location of maximum cementum thickness would align with that observed in hyperfunctional teeth.

4.3. Hypofunctional Teeth Reveal a Moderate, Non-Preferential and Diffuse Pattern of Hypercementosis

The third group defined concerns hypofunctional teeth either because the degree of wear was minimal or because the antagonist tooth was lost *ante-mortem*. They all showed the same pattern of hypercementosis (i.e., hypercementosis scored at 1.2.m). These teeth had the lowest average maximum cementum thickness of our sample, with non-preferential apposition. In addition, the vertical elevation was always lower than 200 µm.

Two teeth are of particular interest since they seem to correspond to two distinct phenomena: (i) the first concerns mesial drift, i.e., the tendency of the teeth to move towards the anterior portion of the dental arcade with age, due to strong interproximal wear [90]. The origin of the physiological mesial drift in posterior teeth is not fully understood, yet cementum remodeling was suggested to result from these tooth movements (e.g., [91,92]). Specimen Sp20_35 (Figure 10) has a similar cementum thickness on its mesial and distal sides. However, it has a slightly different mesial surface topography, with small irregular lacunae in the cementum on the mesial side and more regular lacunae of larger diameter on the distal side. We hypothesize that this tooth was undergoing a mesial drift, with remodeling of its cementum with lacunae of resorption (mesial side) and fibrous insertions (i.e., Sharpey's fibers) in tension (distal side). The hypothesis of a fibrous tension creating regular lacunae on the surface of the cementum also applies to Sp173_45, and corresponds to the second phenomenon: super eruption (ii). Nasmyth [56] was one of the first to correlate the fact that teeth super-erupted as soon as they lost their antagonists, and that this phenomenon could lead to excessive cementum production. We propose that by supererupting the tooth initiates a tension of the Sharpey's fibers (i.e., fibers of the periodontal ligament holding the tooth root in its bone socket) and causes a compensatory cementum apposition to the space left empty.

4.4. Hyperfunctional Teeth Show a Preferential Hypercementosis with an Apical Localization

The last group comprised teeth described as hyperfunctional because they show either significant or atypical wear. The degree and/or orientation of wear would be correlated with cementum apposition.

Dental wear affects 91.4 % of the adults in the Sains-en-Gohelle series with conditions that are not a priori purely food-related. Differential wear between the maxillary and mandibular teeth led Beauval et al. [45] to consider para-masticatory activities.

Many authors have already suggested that intensive and repetitive masticatory efforts in past populations would lead to hypercementosis (e.g., [68,69,93,94]). Our micro-CT data showed that cementum apposition was preferential, with an apico-palatal location for maxillary incisors. These results are in line with those described by Le Cabec et al. [30] on a large series of Neanderthal anterior teeth. These authors correlated this cementum apposition with the teeth-as-tools hypothesis. Other para-masticatory (e.g., "right-handed stuff-and-cut actions" in D2735 and D211, Dmanisi hominins, Georgia, ~1.77 Ma B.P.; [73]) or non-masticatory (e.g., "tooth pick groove" on the M1 and M2 of Aubésier 10 dated to 300–100 Ka B.P.; [95]) activities in past populations have been described.

Hypercementosis apposition seems to correlate with wear, both in degree and orientation. For a few specimens, we could make assumptions regarding the direction of the slope of the wear facets, and the point where occlusal pressure was applied. For instance, for Sp39_35 (see in Supplementary Information S1, pp. 40–42), the wear extends from mesial to distal, and from the cuspal aspect of the mesio-occlusal side to the cervical aspect of the disto-occlusal side of the crown. The associated preferential cementum apposition was observed on the mesial and apical sides of the root in this tooth. The preferential cementum apposition appeared to be located on the side opposite to the point of application of occlusal stress. The repeated movement on the occlusal surface would cause a lever arm, whose center would be located between the cervical and middle root thirds ([96,97]). This lever arm would cause the root apex to have a compression zone (i.e., the apex would be pushed against its periodontium) and a tension zone (i.e., the apex would pull on its periodontal attachment) (see Figure 5 in [29]). Our results support the hypothesis of Le Cabec et al. [30], who proposed that cementum apposition would be more abundant in compression areas. Moreover, the surface topography of the teeth presently studied showed rough, ridge-shaped profiles (e.g., Sp1135_11, Supplementary Information S1, pp. 75–78), preferentially found on the buccal aspect and suggesting areas of fibrous tension (i.e., Sharpey's fibers).

4.5. Which Diagnostic Criteria for Hypercementosis in the Sains-en-Gohelle Sample?

Results from the statistical analyses highlight several criteria that accurately classify hypercementotic teeth according to a given etiology (see Section 3.6, and Supplementary Information S1). The decision tree (Figure 15) enabled to visualize this dichotomic classification with key criteria distinguishing groups that are almost consistently pure (six out of seven) based on these patterns of cementum apposition.

The quantitative analysis of the microtomographic data, corroborated by statistical analyses, revealed a clear distinction between two types of groups. On the one hand, hyperfunctional and impacted teeth are characterized by a preferential cementum apposition, suggesting a response to specific mechanical actions (e.g., hypotheses of para-masticatory activities for hyperfunctional teeth and eruption events for impacted teeth). On the other hand, infected and hypofunctional teeth exhibit a more homogeneous distribution of cementum around the root. As expected, some teeth from the mixed condition fell in various places on the tree (Figure 15), this is easily explained by the nature of this group, encompassing teeth that have changed their condition over time, and thus accumulated characteristics of cementum apposition that match with several of the pure and well-defined groups. This is the case of a mixed-condition tooth, Sp735_45, being classified as hyperfunctional. Similarly, in the FAMD analysis (Figure 14), the frequent overlap of the mixed condition teeth may be explained by multiple etiological episodes undergone by the same tooth over time, thus accumulating features from the other groups.

Importantly, this statistical approach allowed the identification of distinctive and dichotomic criteria for each etiological group. The summary of the most significant of them is listed in Table 3. This systematic and integrated approach represents a significant advancement in our understanding of the responses of cementum to various etiological factors. However, it is important to keep in mind that these criteria and classifications are based on a sample coming from a single population from France, and dated from the Middle Ages to the early modern period.

4.6. Future Directions of Research

In spite of using a new methodological approach to characterize hypercementosis in different etiological contexts, the current study involves several limitations (e.g., the sample size and the nature of the sample based on a single population). We propose several lines of future research, which could certainly enrich our understanding of the process at play in hypercementotic teeth. First, one should consider examining teeth from extant populations with well-documented ethnological contexts of para-masticatory use of their front teeth, such as Inuit communities from Greenland (e.g., see [30]). It would also be of great interest to investigate the patterns of hypercementosis in hunter-gatherer populations, such as the Hadza from Tanzania, since there are documented differences in diet and the use of teeth as tools between men and women [30]. Another line of research should obviously involve studying thin sections of hypercementotic teeth (for which permission would be

granted to perform a histological section) to better understand the biology and the fine microstructure of cementum. Last, an elemental mapping of key elements (e.g., Ca, Sr, Zn; see [98–100]) would provide further valuable information to characterize the deposition patterns of hypertrophic cementum, and about physiology and life history.

Table 3. Significant criteria extracted from the statistical results (See Section 3.6) enabling to characterize the five etiological groups.

Group	Decisive Criteria
Impacted teeth	 Preferential apposition of cementum No antagonist tooth No wear, no carious lesion, no pulp exposure Hypercementosis of Stage 3 (cementum apposition from apical to cervical root third) Maximum thickness of cementum < 1295 μm
Infected teeth	 No preferential apposition of cementum Pulp exposure/carious lesions
Hypofunctional teeth	 No preferential cementum apposition Wear degree of 2 or 3 Hypercementosis of Stage 2 (cementum apposition from apical to middle root third) Maximum vertical elevation of cementum < 190 μm
Hyperfunctional teeth	 Preferential apposition of cementum Hypercementosis of Stage 1 (cementum apposition at the apical root third) Wear degree ≥ 6 No carious lesion or pulp exposure Maximum thickness of cementum < 1295 μm
Mixed condition	 Overlapping characteristics in FDMA, indicating likely multiple etiological episodes on the same tooth 60% with and 40% without preferential apposition of cementum 40% with maximum elevation of cementum ≥ 190 µm if wear degree ≥ 2 and no preferential apposition 60% with preferential apposition of cementum and presence of antagonist teeth Among these 60%: 50% with maximum cementum thickness of ≥1295 µm, and 10% with maximum cementum thickness of <1295 µm, and wear degree ≥ 3

5. Conclusions

Hypercementosis is frequently found in past populations and may be a marker of non-dietary activities and oral health. The manifestations of hypercementosis are poorly defined in the literature, and overall, not yet well understood. Our findings indicate that factors others than those commonly invoked in the literature, such as age or occlusal stress, may contribute to this excessive growth of cementum. Hypercementosis can be related to impaction, peri-apical infection (i.e., dental abscess) following extensive caries or excessive wear leading to pulpal exposure and infectious contamination. It can also be caused by physiological phenomena such as continuous eruption or mesial drift, which will compensate for the loss of an antagonist tooth or for occlusal wear. We have shown that all these different etiologies may be characterized by specific cementum apposition profile. Our findings would enable us to reconstruct the life history of a past individual and provide insights into their para- or non-masticatory behavior through the study of hypercementosis. Due to this carious lesion, it is likely that the Neanderthal incisor described by Tillier et al. [37] has a completely different pattern from that found in the Neanderthal sample studied by Le Cabec et al. [30]. This marker of activity and health of the individual would give information even in the case of isolated teeth, frequent in the fossil record.

We also demonstrated that different local factors may be responsible for the formation of hypercementosis and could occur in succession on the same tooth ("mixed condition" group). They can induce different forms of cementum apposition and the most recent apposition can, in some cases, obliterate the previous. To some extent, our results could allow one, even on isolated teeth, to determine, at least partially, the oral condition or the masticatory activity of its owner.

Our work has shed light on the various manifestations of hypercementosis and their pattern of apposition, but it has also led to new research questions. The present sample should be extended to a larger sample, involving contemporary populations whose paramasticatory activities have been documented (e.g., Inuit population of Greenland; [9]) in order to validate our results. Furthermore, populations coming from different geographical regions would provide insights into population and dietary variations. Neanderthal specimens would considerably enrich this research and would allow not only the exploration of their non- and para- masticatory activities through the analysis of cementum apposition, but also the investigation of their oral condition. This approach would offer novel insights into their exceptional adaptive processes, encompassing both morphological and behavioral adaptations that unfolded over time to address shifting environments and diverse challenges. The investigation of dental cementum and its nuanced characteristics holds the potential to unveil how Neanderthals evolved to confront specific environmental conditions, dietary resources, and lifestyles, thereby providing a distinct perspective on the evolutionary history of this human lineage.

Supplementary Materials: The following supporting information can be downloaded at: https://www.mdpi.com/article/10.3390/biology13010043/s1, Supplementary Information S1: Photographs of each tooth, microtomography with 3D cementum thickness maps, and confocal microscopy with 3D topography maps are presented for the whole sample. References [50,62,64,65,101–103] are cited in the Supplementary Information. Supplementary Information S2: Statistical methods and results for the univariate and multivariate analyses to explore the link between the measured variables and the five proposed etiologies.

Author Contributions: Conceptualization, L.M., A.L.C. and E.d.I.; methodology, L.M., A.L.C., F.S. and E.d.I.; software, A.S., N.V., F.S. and A.L.C.; validation, L.M. and A.L.C.; formal analysis, L.M., F.S., A.S. and A.L.C.; investigation, L.M. and A.L.C.; resources, A.S., N.V., F.S., B.M. and A.L.C.; data curation, A.L.C.; writing—original draft preparation, L.M.; writing—review and editing, A.L.C., A.S., N.V., F.S. and B.M.; visualization, L.M.; supervision, A.L.C. and B.M.; project administration, A.L.C.; funding acquisition, L.M., A.L.C. and E.d.I. All authors have read and agreed to the published version of the manuscript.

Funding: This research was funded by the FSAB (Fédération des Sciences Archéologiques de Bordeaux), the French government in the framework of the University of Bordeaux's IdEx "Investments for the Future" program/GPR "Human Past", the Graduate Program ARCHEO (University of Bordeaux), PACEA laboratory, and the CNRS.

Institutional Review Board Statement: The study was conducted in accordance with the laboratory (PACEA, University of Bordeaux, France) steering committee.

Informed Consent Statement: Patient consent was waived due to the archeological/historical age of the specimens.

Data Availability Statement: The data used in this study are contained within the Supplementary Information S1 or referenced within the text. Raw data supporting the reported results are available on Zenodo (https://zenodo.org/records/10357391, accessed on 12 December 2023).

Acknowledgments: We thank Cédric Beauval and Armelle Masse for facilitating the access to the collection of dental remains from Sains-en-Gohelle. We would like to thank Ronan Ledevin for his technical assistance with the μCT acquisitions at PLACAMAT, University of Bordeaux, France. We are grateful to Christopher Dean for discussion about some aspects of the terminology. We thank Karine Poirier and Arjun Dutta from Globibo (ISO 17100—Quality Translation Services Management System—Certificate #: CCL/QMS/70821/GIPL) for their valuable contributions in proofreading and correcting the English language. Special thanks to Karine Beteille and Anna Gill, a dedicated US English professor, for their meticulous review and corrections. We thank the editor and three anonymous reviewers for their constructive comments.

Conflicts of Interest: The authors declare no conflicts of interest. The funders had no role in the design of the study; in the collection, analyses, or interpretation of data; in the writing of the manuscript; or in the decision to publish the results.

References

- 1. Hillson, S. Dental Anthropology; Cambridge University Press: Cambridge, UK, 1996.
- 2. Merbs, C.F. Patterns of Activity-Induced Pathology in a Canadian Inuit Population; University of Ottawa Press: Ottawa, ON, Canada, 1983.
- Molnar, S.; Barrett, M.J.; Brian, L.; Brace, C.L.; Brose, D.S.; Dewey, J.R.; Frisch, J.E.; Ganguly, P.; Gejvall, N.-G.; Greene, D.L.; et al. Tooth Wear and Culture: A Survey of Tooth Functions among Some Prehistoric Populations [and Comments and Reply]. *Curr. Anthropol.* 1972, 13, 511–526. [CrossRef]
- 4. Cybulski, J.S. Tooth Wear and Material Culture: Precontact Patterns in the Tsimshian Area, British Columbia. Syesis 1974, 7, 31–35.
- Hylander, W.L. The Adaptive Significance of Eskimo Craniofacial Morphology. In Orofacial Growth and Development; Dahlberg, A.A., Graber, T.M., Eds.; De Gruyter Mouton: Berlin, Germany, 1977; pp. 129–170. ISBN 978-90-279-7889-9.
- 6. Lukacs, J.R.; Pastor, R.F. Activity-Induced Patterns of Dental Abrasion in Prehistoric Pakistan: Evidence from Mehrgarh and Harappa. *Am. J. Phys. Anthropol.* **1988**, *76*, 377–398. [CrossRef] [PubMed]
- 7. Brace, C.L. Did La Ferrassie I Use His Teeth as a Tool? Curr. Anthropol. 1975, 16, 396–397.
- 8. Koby, F.-E. Une Incisive Néandertalienne Trouvée En Suisse. Verhandlungen Naturforschenden Ges. Basel 1956, 67, 1–15.
- 9. Pedersen, P.O. *The East Greenland Eskimo Dentition, Numerical Variations and Anatomy: A Contribution to Comparative Ethnic Odontography;* Kommissionen for Videnskabelige Undersogelser i Gronland; C.A. Reitzels Forlag: Copenhagen, Denmark, 1949.
- 10. Simpson, J. Observations on the Western Eskimo and the Country They Inhabit, from Notes Taken during Two Years at Point Barrow; Alaska Medical Library: Anchorage, AK, USA, 1855; pp. 917–942.
- 11. Berbesque, J.; Marlowe, F.; Pawn, I.; Thompson, P.; Johnson, G.; Mabulla, A.Z. Sex Differences in Hadza Dental Wear Patterns: A Preliminary Report. *Hum. Nat.* **2012**, *23*, 270–282. [CrossRef] [PubMed]
- 12. Ungar, P.S.; Grine, F.E.; Teaford, M.F.; Pérez-Pérez, A. A Review of Interproximal Wear Grooves on Fossil Hominin Teeth with New Evidence from Olduvai Gorge. *Arch. Oral Biol.* 2001, *46*, 285–292. [CrossRef]
- 13. Estalrrich, A.; Alarcón, J.A.; Rosas, A. Evidence of Toothpick Groove Formation in Neandertal Anterior and Posterior Teeth. *Am. J. Phys. Anthropol.* **2016**, *162*, 747–756. [CrossRef]
- 14. Frayer, D.W.; Russell, M.D. Artificial Grooves on the Krapina Neanderthal Teeth. *Am. J. Phys. Anthropol.* **1987**, *74*, 393–405. [CrossRef]
- Garralda, M.D.; Maureille, B.; Le Cabec, A.; Oxilia, G.; Benazzi, S.; Skinner, M.M.; Hublin, J.-J.; Vandermeersch, B. The Neanderthal Teeth from Marillac (Charente, Southwestern France): Morphology, Comparisons and Paleobiology. *J. Hum. Evol.* 2020, 138, 102683. [CrossRef]
- 16. Sun, C.; Xing, S.; Martín-Francés, L.; Bae, C.; Liu, L.; Wei, G.; Liu, W.; Liu, W. Interproximal Grooves on the Middle Pleistocene Hominin Teeth from Yiyuan, Shandong Province: New Evidence for Tooth-Picking Beh. *Quat. Int.* **2014**, *354*, 162–168. [CrossRef]
- 17. Brace, C.L. *Cultural Factors in the Evolution of the Human Dentition*, 2nd ed.; Montagu, M.F.A., Ed.; Culture and the Evolution of Man; Oxford University Press: Oxford, UK, 1962.
- 18. Wallace, J.A.; Barrett, M.J.; Brown, T.; Brace, C.L.; Howells, W.W.; Koritzer, R.T.; Sakura, H.; Stloukal, M.; Wolpoff, M.H.; Žlábek, K. Did La Ferrassie I Use His Teeth as a Tool? [And Comments and Reply]. *Curr. Anthropol.* **1975**, *16*, 393–401. [CrossRef]
- 19. Krueger, K.L.; Willman, J.C.; Matthews, G.J.; Hublin, J.-J.; Pérez-Pérez, A. Anterior Tooth-Use Behaviors among Early Modern Humans and Neandertals. *PLoS ONE* **2019**, *14*, e0224573. [CrossRef] [PubMed]
- 20. Gould, R.A. EXARC Experimental Archaeology Collection Manager Chipping Stones in the Outback. Nat. Hist. 1968, 77, 42–49.
- 21. Molnar, P. Extramasticatory Dental Wear Reflecting Habitual Behavior and Health in Past Populations. *Clin. Oral Investig.* **2011**, 15, 681–689. [CrossRef]
- 22. Goldberg, M. Histologie des céments : Structures et ultrastructures. EMC-Méd. Buccale 2015, 10, 1-9.
- 23. Ho, S.P.; Marshall, S.J.; Ryder, M.I.; Marshall, G.W. The Tooth Attachment Mechanism Defined by Structure, Chemical Composition and Mechanical Properties of Collagen Fibers in the Periodontium. *Biomaterials* **2007**, *28*, 5238–5245. [CrossRef]
- 24. Bosshardt, D.D.; Selvig, K.A. Dental Cementum: The Dynamic Tissue Covering of the Root. *Periodontol.* 2000 **1997**, *13*, 41–75. [CrossRef]
- 25. Gonçalves, P.; Sallum, E.; Sallum, A.; Casati, M.; Toledo, S.; Nociti, F. Dental Cementum Reviewed: Development, Structure, Composition, Regeneration and Potential Functions. *Braz. J. Oral Sci.* 2005, *4*, 651–658.
- Nanci, A. Chapter 1—Structure of the Oral Tissues. In *Ten Cate's Oral Histology*, 9th ed.; Elsevier Health Sciences: London, UK, 2017; pp. 1–13.
- Consolaro, A.; Consolaro, R.B.; Francischone, L.A. Cementum, Apical Morphology and Hypercementosis: A Probable Adaptive Response of the Periodontal Support Tissues and Potential Orthodontic Implications. *Dent. Press J. Orthod.* 2012, 17, 21–30. [CrossRef]
- d'Incau, E.; Couture, C.; Crépeau, N.; Chenal, F.; Beauval, C.; Vanderstraete, V.; Maureille, B. Determination and Validation of Criteria to Define Hypercementosis in Two Medieval Samples from France (Sains-En-Gohelle, AD 7th–17th Century; Jau-Dignacet-Loirac, AD 7th–8th Century). Arch. Oral Biol. 2015, 60, 293–303. [CrossRef] [PubMed]

- 29. Massé, L.; Garot, E.; Maureille, B.; Le Cabec, A. Insights into the Aetiologies of Hypercementosis: A Systematic Review and a Scoring System. *Arch. Oral Biol.* **2023**, *146*, 105599. [CrossRef] [PubMed]
- Le Cabec, A.; Gunz, P.; Kupczik, K.; Braga, J.; Hublin, J.-J. Anterior Tooth Root Morphology and Size in Neanderthals: Taxonomic and Functional Implications. J. Hum. Evol. 2013, 64, 169–193. [CrossRef]
- Martinón-Torres, M.; Martín-Francés, L.; Gracia, A.; Olejniczak, A.; Prado-Simón, L.; Gómez-Robles, A.; Lapresa, M.; Carbonell, E.; Arsuaga, J.L.; Bermúdez de Castro, J.M. Early Pleistocene Human Mandible from Sima Del Elefante (TE) Cave Site in Sierra de Atapuerca (Spain): A Palaeopathological Study. J. Hum. Evol. 2011, 61, 1–11. [CrossRef] [PubMed]
- 32. Martin, H. L'Homme Fossile de la Quina; Archives de morphologie générale et expérimentale; Gaston Doin, Ed.: Paris, France, 1923.
- 33. Brothwell, D.R. The Macroscopic Dental Pathology of Some Earlier Human Populations. In *Dental Anthropology: Society for the Study of Human Biology;* Elsevier: Amsterdam, The Netherlands, 1963; pp. 271–288. [CrossRef]
- 34. Piveteau, J. La Grotte de Regourdou (Dordogne). Paléontologie Humaine. Ann. Paléontol. 1966, LII, 163–194.
- 35. Trinkaus, E. *The Shanidar Neandertals*; Academic Press: New York, NY, USA, 1983; ISBN 978-0-12-700550-8.
- 36. Tillier, A.-M.; Arensburg, B.; Duday, H. La Mandibule et les dents du Néanderthalien de Kebara (Homo 2), Mont Carmel, Israël. *Paléorient* **1989**, *15*, 39–58. [CrossRef]
- Tillier, A.; Arensburg, B.; Rak, Y.; Vandermeersch, B. Middle Palaeolithic Dental Caries: New Evidence from Kebara (Mount Carmel, Israel). J. Hum. Evol. 1995, 29, 189. [CrossRef]
- 38. Trinkaus, E.; Pinilla, B. Dental Caries in the Qafzeh 3 Middle Paleolithic Modern Human. Paléorient 2009, 35, 69–76. [CrossRef]
- 39. García-González, R.; Sánchez-Puente, Z.; Rodríguez, L.; Quam, R.M.; Carretero, J.M. Hypercementosis of the Magdalenian Human Mandibular Teeth from El Mirón Cave, Cantabria (Spain). *Quat. Int.* **2019**, *515*, 150–158. [CrossRef]
- Bailey, S.; Hublin, J.-J. Dental Remains from the Grotte Du Renne at Arcy-Sur-Cure (Yonne). J. Hum. Evol. 2006, 50, 485–508. [CrossRef]
- 41. Leroi-Gourhan, A. Les fouilles d'Arcy-sur-Cure (Yonne). Gall. Préhistoire 1961, 4, 3–16. [CrossRef]
- Elsayed, S.A.; Ayed, Y.; Alolayan, A.B.; Farghal, L.M.; Kassim, S. Radiographic Evaluation and Determination of Hypercementosis Patterns in Al-Madinah Al-Munawwarah, Saudi Arabia: A Retrospective Cross-Sectional Study. *Niger. J. Clin. Pract.* 2019, 22, 957–960. [CrossRef] [PubMed]
- 43. Kim, S.H.; Hwang, E.H.; Lee, S.R. A Radiographic Study of Hypercementosis. J. Korean Acad. Maxillofac. Radiol. 1991, 21, 249–259.
- 44. d'Incau, E.; Maureille, B.; Couture-Veschambre, C. Pattern of Human Cementum Deposition with a Special Emphasis on Hypercementosis. In *Dental Cementum in Anthropology*; Gourichon, L., Naji, S., Rendu, W., Eds.; Cambridge University Press: Cambridge, UK, 2022; pp. 94–109. ISBN 978-1-108-47708-6.
- 45. Beauval, C.; Alonso, L.; Brunet, M.; Cabart, H.; Chenal, F.; Crépeau, N.; Daulny, L.; Doyen, J.-M.; Maury, M.; Fronteau, G.; et al. Rapport d'Opérations de Fouilles Archéologiques (Inédit). Sains-En-Gohelle «227 Rue Lamartine». Pas-de-Calais (62). Numéro Patriarche 4904. Etude Paléobiologique, Étude Des Modes d'Inhumation; Rapport d'opérations de fouilles archéologiques (inédit); Archéologie Médiévale: Caen, France, 2012.
- 46. d'Incau, E. Hypercémentose : Définition, Classification et Fréquence. Apport Des Résultats à La Lignée Néandertalienne. Ph.D. Thesis, Université de Bordeaux, Bordeaux, France, 2012.
- 47. Bosshardt, D.D.; Schroeder, H.E. Cementogenesis Reviewed: A Comparison between Human Premolars and Rodent Molars. *Anat. Rec.* **1996**, 245, 267–292. [CrossRef]
- Stamfelj, I.; Vidmar, G.; Cvetko, E.; Gaspersic, D. Cementum Thickness in Multirooted Human Molars: A Histometric Study by Light Microscopy. Ann. Anat. Anat. Anz. Off. Organ Anat. Ges. 2008, 190, 129–139. [CrossRef] [PubMed]
- d'Incau, E.; Couture, C.; Maureille, B. Human Tooth Wear in the Past and the Present: Tribological Mechanisms, Scoring Systems, Dental and Skeletal Compensations. Arch. Oral Biol. 2012, 57, 214–229. [CrossRef] [PubMed]
- 50. Molnar, S. Human Tooth Wear, Tooth Function and Cultural Variability. Am. J. Phys. Anthropol. 1971, 34, 175–189. [CrossRef]
- Lasfargues, J.; Louis, J.; Kaleka, R. Classifications des Lésions Carieuses. De Black Au Concept Actuel Par Sites et Stades; EMC Elsevier SAS Paris Odontol: Paris, France, 2006; pp. 1–16.
- 52. Consolaro, A.; de Oliveira, L.U.; Vasconcelos, M.H.F. Determinação da prevalência da hipercementose e suas implicações etiopatogênicas. *Odontólogo Mod.* **1987**, *14*, 6–14.
- 53. Piette, E.; Goldberg, M. Chapitre 5 Structure des dents (céments). In *La Dent Normale et Pathologique*; De Boeck Supérieur: Paris, France, 2001.
- 54. Pinheiro, B.C. Hipercementose: Estudo Macroscópico, Estereomicroscópico, Radiográfico e à Microscopia Eletrônica de Varredura. Ph.D. Thesis, Universidade de São Paulo, São Paulo, Brazil, 2005.
- Azaz, B.; Ulmansky, M.; Moshev, R.; Sela, J. Correlation between Age and Thickness of Cementum in Impacted Teeth. Oral Surg. Oral Med. Oral Pathol. 1974, 38, 691–694. [CrossRef]
- 56. Nasmyth, A. On the Structure, Physiology, and Pathology of the Persistent Capsular Investments and Pulp of the Tooth. *Medico-Chir. Trans.* **1839**, *22*, 310–328. [CrossRef]
- 57. Beucher, S.; Lantuéjoul, C. Use of Watersheds in Contour Detection. In Proceedings of the International Workshop on Image Processing, Rennes, France, 17–21 September 1979; Volume 132.
- 58. Crameri, F.; Shephard, G.E.; Heron, P.J. The Misuse of Colour in Science Communication. Nat. Commun. 2020, 11, 5444. [CrossRef]

- Moreland, K. Diverging Color Maps for Scientific Visualization. In Proceedings of the Advances in Visual Computing, Las Vegas, NV, USA, 30 November–2 December 2009; Bebis, G., Boyle, R., Parvin, B., Koracin, D., Kuno, Y., Wang, J., Pajarola, R., Lindstrom, P., Hinkenjann, A., Encarnação, M.L., et al., Eds.; Springer: Berlin/Heidelberg, Germany, 2009; pp. 92–103.
- Artigas, R. Imaging Confocal Microscopy. In Optical Measurement of Surface Topography; Leach, R., Ed.; Springer: Berlin/Heidelberg, Germany, 2011; pp. 237–286. ISBN 978-3-642-12012-1.
- 61. Bermudez, C.; Matilla, A.; Aguerri, A. Confocal Fusion: Towards the Universal Optical 3D Metrology Technology. In Proceedings of the Presented at the LAMDAMAP, 2017, Wotton-under-Edge, UK, 15–16 March 2017.
- 62. Pagès, J. Analyse factorielle de données mixtes. *Rev. Stat. Appliquée* 2023, *LII*, 93–111.
- 63. Josse, J.; Husson, F. missMDA: A Package for Handling Missing Values in Multivariate Data Analysis. J. Stat. Softw. 2016, 70, 1–31. [CrossRef]
- 64. Breiman, L.; Friedman, J.; Stone, C.J.; Olshen, R.A. *Classification and Regression Trees*; Taylor & Francis: Abingdon, UK, 1984; ISBN 978-0-412-04841-8.
- 65. R Core Team. R: A Language and Environment for Statistical Computing; R Foundation for Statistical Computing: Vienna, Austria, 2023.
- 66. Henner, N.; Pignoly, M.; Antezack, A.; Monnet-Corti, V. Periodontal Approach of Impacted and Retained Maxillary Anterior Teeth. J. Dentofac. Anom. Orthod. 2018, 21, 204. [CrossRef]
- 67. Eschbach, F. Rapport d'Opération d'Archéologie Préventive—Clermont-Ferrand—Rue Amadeo, « Centre Hospitalier Sainte Marie » Volume IIa/III; Rapport d'Opération d'Archéologie: D.R.A.C. Auvergne, France, 2011.
- Martín-Francés, L.; Martinón-Torres, M.; Gracia-Téllez, A.; Martínez, I.; Arsuaga, J.L.; Bermúdez De Castro, J.M. *Hypercementosis* Study in the Early and Middle Pleistocene Human Fossils from Atapuerca (Spain); First meeting of the ESHE: Leipzig, Germany, 23 September 2011; p. 65. Available online: https://www.eshe.eu/static/eshe/peshe/ESHE_2011_abstracts.pdf (accessed on 12 December 2023).
- 69. Antunes, M.T.; Cunha, A.S. Neanderthalian Remains from Figueira Brava Cave, Portugal. Geobios 1992, 25, 681–692. [CrossRef]
- Garralda, M.-D.; Vandermeersch, B. Les Néandertaliens de la grotte de Combe-Grenal (Domme, Dordogne, France)/The Neanderthals from Combe-Grenal cave (Domme, Dordogne, France). *Paléo Rev. Archéologie Préhistorique* 2000, 12, 213–259. [CrossRef]
- Maureille, B.; Djindjian, F.; Garralda, M.D.; Mann, A.E.; Vandermeersch, B. Les dents moustériennes de la grotte Boccard, lieu-dit Bas-de-Morant (commune de Créancey, Côte-d'Or, Bourgogne). *Bull. Mém. Société D'Anthropologie Paris BMSAP* 2008, 20, 59–78. [CrossRef]
- Scolan, H.; Santos, F.; Tillier, A.-M.; Maureille, B.; Quintard, A. Des nouveaux vestiges néanderthaliens à Las Pélénos (Monsempron-Libos, Lot-et-Garonne, France). Bull. Mém. Société Anthropol. Paris 2012, 24, 69–95. [CrossRef]
- Margvelashvili, A.; Zollikofer, C.P.E.; Lordkipanidze, D.; Tafforeau, P.; Ponce de León, M.S. Comparative Analysis of Dentognathic Pathologies in the Dmanisi Mandibles. *Am. J. Phys. Anthropol.* 2016, 160, 229–253. [CrossRef]
- 74. Grine, F.E.; Mongle, C.S.; Kollmer, W.; Romanos, G.; du Plessis, A.; Maureille, B.; Braga, J. Hypercementosis in Late Pleistocene *Homo sapiens* Fossils from Klasies River Main Site, South Africa. *Arch. Oral Biol.* **2023**, *149*, 105664. [CrossRef]
- 75. Waters-Rist, A.; Bazaliiskii, V.I.; Weber, A.; Goriunova, O.I.; Katzenberg, M.A. Activity-Induced Dental Modification in Holocene Siberian Hunter-Fisher-Gatherers. *Am. J. Phys. Anthropol.* **2010**, *143*, 266–278. [CrossRef] [PubMed]
- 76. Azaz, B.; Michaeli, Y.; Nitzan, D. Aging of Tissues of the Roots of Nonfunctional Human Teeth (Impacted Canines). *Oral. Surg. Oral. Med. Oral. Pathol.* **1977**, *43*, 572–578. [CrossRef] [PubMed]
- 77. Zemsky, J.L. Hypercementosis in Relation to Unerupted and Malposed Teeth a Preliminary Report. J. Dent. Res. **1931**, 11, 159–174. [CrossRef]
- López-Valverde, A.; López-Cristiá, M.; Prados-Frutos, J.C.; de Diego, R.G.; de Vicente, J.; Cutando, A. Oral Pathology in the Iberian Neanderthals. *Afr. J. Biotechnol.* 2012, *11*, 6359–6363. [CrossRef]
- Dean, M.C.; Rosas, A.; Estalrrich, A.; García-Tabernero, A.; Huguet, R.; Lalueza-Fox, C.; Bastir, M.; de la Rasilla, M. Longstanding Dental Pathology in Neandertals from El Sidrón (Asturias, Spain) with a Probable Familial Basis. *J. Hum. Evol.* 2013, 64, 678–686. [CrossRef] [PubMed]
- 80. Klaatsch, H.; Hauser, O. Homo mousteriensis Hauseri: Ein Altdiluvialer Skelettfund im Departement Dordogne und seine Zugehörigkeit zum Neandertaltypus; Vieweg, Braunschweig: Braunschweig, Germany, 1909.
- 81. Castex, D. Mortalité, Morbidité et Gestion de l'espace Funéraire Au Cours Du Haut Moyen-Age : Contribution Spécifique de l'anthropologie Biologique. Ph.D. Thesis, University of Bordeaux 1, Talence, France, 1994.
- 82. Nicklisch, N.; Oelze, V.M.; Schierz, O.; Meller, H.; Alt, K.W. A Healthier Smile in the Past? Dental Caries and Diet in Early Neolithic Farming Communities from Central Germany. *Nutrients* **2022**, *14*, 1831. [CrossRef]
- 83. Zohrabian, V.M.; Abrahams, J.J. Inflammatory Diseases of the Teeth and Jaws. *Semin. Ultrasound. CT MR* **2015**, *36*, 434–443. [CrossRef]
- Lanfranco, L.P.; Eggers, S.; Lanfranco, L.P.; Eggers, S. Caries through Time: An Anthropological Overview. In Contemporary Approach to Dental Caries; IntechOpen: London, UK, 2012; ISBN 978-953-51-0305-9.
- 85. Nicklisch, N.; Ganslmeier, R.; Siebert, A.; Friederich, S.; Meller, H.; Alt, K.W. Holes in Teeth—Dental Caries in Neolithic and Early Bronze Age Populations in Central Germany. *Ann. Anat. Anat. Anz. Off. Organ Anat. Ges.* **2016**, *203*, 90–99. [CrossRef]

- 86. Lacy, S.A.; Wu, X.-J.; Jin, C.-Z.; Qin, D.-G.; Cai, Y.-J.; Trinkaus, E. Dentoalveolar Paleopathology of the Early Modern Humans from Zhirendong, South China. *Int. J. Paleopathol.* **2012**, *2*, 10–18. [CrossRef]
- 87. Tillier, A.-M.; Arensburg, B.; Vandermeersch, B.; Chech, M. New Human Remains from Kebara Cave (Mount Carmel). The Place of the Kebara Hominids in the Levantine Mousterian Fossil Record. *Paléorient* **2003**, *29*, 35–62. [CrossRef]
- Polet, C.; Orban, R.; Noël, R. Les Dents et les Ossements Humains : Que Mangeait-on au Moyen Âge ? Brepols Publishers: Turnhout, Belgium, 2001; ISBN 978-2-503-51174-0.
- 89. Rao, V.M.; Karasick, D. Hypercementosis-An Important Clue to Paget Disease of the Maxilla. *Skeletal Radiol.* **1982**, *9*, 126–128. [CrossRef] [PubMed]
- Dastmalchi, R.; Poison, A.; Bouwsma, O.; Proskin, H. Cementum Thickness and Mesial Drift. J. Clin. Periodontol. 1990, 17, 709–713. [CrossRef] [PubMed]
- 91. Berkovitz, B.K.B.; Moxham, B.J.; Newman, H.N. *The Periodontal Ligament in Health and Disease*; Mosby-Wolfe: London, UK, 1995; ISBN 978-0-7234-1931-0.
- 92. Moss, J.P. A Review of the Theories of Approximal Migration of Teeth; Butterworths: London, UK, 1976; pp. 205–212.
- 93. Comuzzie, A.G.; Steele, D.G. Enlarged Occlusal Surfaces on First Molars Due to Severe Attrition and Hypercementosis: Examples from Prehistoric Coastal Populations of Texas. *Am. J. Phys. Anthropol.* **1989**, *78*, 9–15. [CrossRef]
- 94. Gilbert, J.-M., III. Étude odontologique. Gall. Préhistoire 1992, 34, 282–284. [CrossRef]
- 95. Lebel, S.; Trinkaus, E. New Discoveries of Middle Paleolithic Human Remains from the "Bau de l'Aubésier (Vaucluse, France). *Bull. Mém. Société D'Anthropologie Paris BMSAP* **2001**, *13*, 16–21. [CrossRef]
- 96. Kronfeld, R. Histologic Study of the Influence of Function on the Human Periodontal Membrane. J. Am. Dent. Assoc. 1922 1931, 18, 1242–1274. [CrossRef]
- 97. Kupczik, K. Tooth Root Morphology in Primates and Carnivores. Ph.D. Thesis, University College London, London, UK, 2003.
- 98. Dean, C.; Le Cabec, A.; Spiers, K.; Zhang, Y.; Garrevoet, J. Incremental Distribution of Strontium and Zinc in Great Ape and Fossil Hominin Cementum Using Synchrotron X-ray Fluorescence Mapping. J. R. Soc. Interface **2018**, 15, 20170626. [CrossRef]
- Dean, M.C.; Garrevoet, J.; Van Malderen, S.J.M.; Santos, F.; Mirazón Lahr, M.; Foley, R.; Le Cabec, A. The Distribution and Biogenic Origins of Zinc in the Mineralised Tooth Tissues of Modern and Fossil Hominoids: Implications for Life History, Diet and Taphonomy. *Biology* 2023, 12, 1455. [CrossRef]
- 100. Brozou, A.; Mannino, M.A.; Van Malderen, S.J.M.; Garrevoet, J.; Pubert, E.; Fuller, B.T.; Dean, M.C.; Colard, T.; Santos, F.; Lynnerup, N.; et al. Using SXRF and LA-ICP-TOFMS to Explore Evidence of Treatment and Physiological Responses to Leprosy in Medieval Denmark. *Biology* 2023, *12*, 184. [CrossRef]
- 101. Massé, L.; d'Incau, E.; Souron, A.; Vanderesse, N.; Santos, F.; Maureille, B.; Le Cabec, A. Data File for Massé et al.'s Article, "Unraveling the Life History of Past Populations through Hypercementosis: Insights into Cementum Apposition Patterns and Possible Etiologies Using Micro-CT and Confocal Microscopy". 2023. Available online: https://zenodo.org/records/10357391 (accessed on 14 December 2023).
- 102. Schulte, E.; Davison, D.; Dye, T.; Dominik, C. A Multi-Language Computing Environment for Literate Programming and Reproducible Research. J. Stat. Softw. 2012, 46, 1–24. [CrossRef]
- 103. Simonsohn, U.; Gruson, H. Groundhog: Reproducible Scripts via Version-Specific Package Loading. 2023. Available online: https://CRAN.R-project.org/package=groundhog (accessed on 12 December 2023).

Disclaimer/Publisher's Note: The statements, opinions and data contained in all publications are solely those of the individual author(s) and contributor(s) and not of MDPI and/or the editor(s). MDPI and/or the editor(s) disclaim responsibility for any injury to people or property resulting from any ideas, methods, instructions or products referred to in the content.