

# Bioglass 45S5, a relevant alternative to autogenous harvesting for secondary alveolar bone grafts in clefts? Retrospective study of one hundred surgeries

Emmanuelle F. Verdier, Apolline L. Saloux, Olivier M. Azzis, Ronan Lebullenger, Tiphaine A. Davit-Béal, Damien Brézulier

## ▶ To cite this version:

Emmanuelle F. Verdier, Apolline L. Saloux, Olivier M. Azzis, Ronan Lebullenger, Tiphaine A. Davit-Béal, et al.. Bioglass 45S5, a relevant alternative to autogenous harvesting for secondary alveolar bone grafts in clefts? Retrospective study of one hundred surgeries. Journal of Cranio-Maxillofacial Surgery, 2023, Journal of Cranio-Maxillofacial Surgery, 10.1016/j.jcms.2023.12.005. hal-04356125

# HAL Id: hal-04356125 https://hal.science/hal-04356125

Submitted on 20 Dec 2023

**HAL** is a multi-disciplinary open access archive for the deposit and dissemination of scientific research documents, whether they are published or not. The documents may come from teaching and research institutions in France or abroad, or from public or private research centers. L'archive ouverte pluridisciplinaire **HAL**, est destinée au dépôt et à la diffusion de documents scientifiques de niveau recherche, publiés ou non, émanant des établissements d'enseignement et de recherche français ou étrangers, des laboratoires publics ou privés. "Bioglass 45S5, a relevant alternative to autogenous harvesting for secondary alveolar bone grafts in clefts? Retrospective study of one hundred surgeries."

Author list: Emmanuelle F Verdier<sup>1</sup>, MSc MD; Apolline L Saloux<sup>2</sup>, MSc DDS; Olivier M Azzis<sup>1</sup>, MSc MD; Ronan M Lebullenger<sup>3</sup>, PhD; Tiphaine A Davit-Béal<sup>2</sup>, PhD DDS; Damien Y Brézulier, PhD DDS<sup>2,3</sup>

- 1. CHU Rennes, Univ Rennes, Service de chirurgie pédiatrique
- 2. CHU Rennes, Univ Rennes, Pôle odontologie
- 3. Univ Rennes, ISCR UMR 6226

#### **Corresponding author:**

Damien Y Brézulier, PhD DDS 2 avenue du Professeur Léon Bernard Rennes, France Damien.brezulier@univ-rennes1.fr

Financial Disclosure Statement: The authors have the following to disclose:

Each of the authors declares the absence of any link of interest with the content of this article. The commercial product used is the GlassBone marketed by the company Noraker (France). Bioglass 45S5, a relevant alternative to autogenous harvesting for secondary alveolar grafts in clefts? Retrospective study of one hundred surgeries.

# Summary

The secondary alveolar bone grafting (SABG) step restores the continuity of the alveolar bone necessary for dentition. Faced with the complications of autografts, synthetic biomaterials such as Bioglass (BG) 45S5 have been proposed. The objective was to evaluate the success rate of SABG with the addition of BG 45S5 and to highlight the prognostic factors. Patients operated on between 2015 and 2021 and had follow-up CBCT were analyzed. Multivariate analysis was performed to determine factors influencing radiographic success. 102 SABG were analyzed. They were unilateral total cleft lip and palate (49, 48.0%). The mean age of surgery was 9.32 ± 3.09 years. They were performed mainly outside a syndromic context and without a family history after orthodontic preparation. The radiographic success rate at 1 year was 80.4%. Mixed dentition stage (OR = 7.3, p = 0.024), absence of syndromic context (OR = 20.7, p = 0.024) and female sex (OR = 4.88, p = 0.021) were predictive factors for surgical success. The use of BG 45S5 instead of autograft is relevant for SABG with a one-year success rate of over 80%. The stage of mixed dentition, the absence of syndromic context and the female sex were factors of good prognosis.

Key-words: cleft palate, secondary alveolar bone graft, biomaterial, bioglass

# Introduction

Cleft lip and palate is the fourth most common congenital malformation and the first craniofacial anomaly (Ysunza, Pamplona, and Repetto 2015). Cleft lip and/or palate (CL/P) are divided into two groups: isolated cleft palate, and cleft lip without or with cleft palate (Merritt 2005; Shkoukani, Chen, and Vong 2013). In France, the incidence of CL/P in all clinical forms is 1 per 700 to 1000 births (CCMR MaFace and Filière de santé maladies rares TeteCou 2021). Cleft palate is characteristic of over 200 well-defined congenital malformation syndromes (Ysunza, Pamplona, and Repetto 2015). Nearly 70% of cases are considered non-syndromic (Stanier and Moore 2004). At present, the described etiologies are multifactorial and involve genetic and environmental factors (Dixon et al. 2011; Martinelli et al. 2020).

It is not yet possible to completely prevent the onset of these embryopathies which, if left untreated, have a considerable impact on the quality of life of children (Rando et al. 2018; Karki et al. 2021; Leopoldo-Rodado et al. 2021). In France, to optimize the care pathway, a national diagnosis and care protocol (PNDS) was published in November 2021 (CCMR MaFace and Filière de santé maladies rares TeteCou 2021). The goal of cleft lip and palate repair is to restore oral anatomy and velum function (L. Ma et al. 2021). It takes place through three surgical steps.

The first step is primary cheilo-rhinoplasty associated with intraveloplasty. It takes place between three and six months. The second step is the closure of the residual bone gap, scheduled between 12 and 18 months. The third step, called secondary alveolar bone grafting (SABG), takes place between 4 and 6 years of age after orthodontic preparation. This key step

3

provides support to the maxillary arch for dentition and mastication by preventing transverse collapse (Weissler et al. 2016; X.-L. Liu et al. 2017).

The use of bone grafts or synthetic substitutes is described. They can be of natural origin, such as autografts or allografts. Autogenous harvesting can come from different sites: the most common is the iliac crest, but the tibia, mandible or skull can also be used (Thuaksuban, Nuntanaranont, and Pripatnanont 2010). The inconvenience is due to the complications related to the harvesting: postoperative pain, difficulty in walking, nerve damage, hematoma and infections (Cricchio and Lundgren 2003; Sbitany et al. 2010; Hayes et al. 2011; Chang et al. 2017; Sequera-Ramos et al. 2019; Tache and Mommaerts 2021).

In this context, alternatives were sought (Liang et al. 2018; Wu et al. 2018). Researchers are proposing the use of various bone substitutes:  $\beta$ -tricalcium phosphate (TCP), bioactive silicates, calcium phosphate, recombinant human bone morphogenic proteins-2 and 7 (rhBMP-2 and rhBMP-7)<sup>4</sup> (Osorio et al. 2020; Brézulier et al. 2021). Among bioactive silicates, Bioglass<sup>®</sup> (BG) 45S5 provides promising results in a study of 58 cases (Graillon et al. 2018). However, literature is poor on its use in SABGs.

The primary aim of this study was to determine the success rate of SABG with BG supply. The secondary objectives were to test the predictive value of different parameters on the success of this approach by uni- and multivariate models.

# 1 Materials and methods

## 1.1 Study Design and Participants

A retrospective cross-sectional observational study was conducted according to the STROBE (Strengthening the Reporting of Observational Studies in Epidemiology) recommendations. The approval of the Ethics Committee of the Hospital of Rennes was obtained (opinion n°22.31). Data collection took place from November 2021 to July 2022.

Data from 124 SABG with BG 45S5 (GlassBone, Noraker, France), consecutively conducted in the pediatric surgery department of the South Hospital of the University Hospital of Rennes between July 2015 and 2021, by two surgeons, were used in the study. The surgical technique was always the same. First, a vestibular approach allows exposure of the bony cleft. The nasal mucosal plane is closed tightly in case of a fistula, whether it is known or discovered during surgery. The palatal fibromucosal plane is then closed tightly. The bone margins are then enhanced by corticotomies. Briefly, corticotomies are performed with the tip of an 11-blade scalpel on both bone margins, at a distance from the dental germs, until blood suffusion is obtained, but without bone avulsion. The bony cleft is filled with BG, followed by gingivoperiostoplasty to ensure tight closure.

Inclusion criteria were: (1) SABG of a facial cleft; (2) with a BG 45S5 bone substitute (GlassBone, Noraker, France); (3) performed in patients with a complete medical and radiographic record.

Exclusion criteria were: (1) absence of pre- or postoperative three-dimensional X-ray imaging at 1 year, (2) unreadable postoperative three-dimensional imaging at the six sites evaluated, (3) use of another type of graft, and (4) incomplete medical records.

## 1.2 Studied variables

The variables were divided into six blocks. The first described the sample: patient's age at SABG, gender, syndrome, history of familial clefts.

The second described the characteristics of the operated cleft: type, laterality.

The third described the dental data in relation to the cleft: orthodontics, formula (normal, lateral incisor agenesis, supernumerary tooth), stage of dentition at the time of SABG (temporary, mixed, adolescent), temporary teeth in the cleft and time of their extraction (preor per-operative), preoperative fistula.

The fourth one reported on the surgical procedure: fistula closure, operator, ambulatory character, anesthesia by supra-zygomatic block.

The fifth part consisted of postoperative data: residual fistula, antibiotics, infections.

The sixth section, which develops the radiographic data, is presented below.

#### 1.3 Radiographic evaluation and definition of the operative result

The last set of variables was composed by measurements on CBCTs at 1 year. The three planes, orthogonal, 2 mm thick, were selected as follows (Figure 1). A first plane connected the two

teeth adjacent to the cleft. A second described the long axis from the mesial tooth to the cleft. A third traveled the cleft path on an anteroposterior axis.

Scoring by thirds (apical, medial, cervical) was performed in the horizontal and vertical dimensions. Therefore 6 sites were evaluated. The score was a discrete variable with three modalities: "1" for the absence of detectable bone in the area of interest, "2" in the presence of bone not filling the area on either side, "3" in the presence of bone filling the area of interest. In case of artifacts or blurring making the area non-evaluable, the score "NA" was assigned.

Inter- and intra-examiner reproducibility was assessed on 11 CBCTs by 4 practitioners (OA, TDB, DB, and AS) using Fleiss kappa and Cohen's kappa. It was complemented by reproducibility analyses by pair of examiners. Postoperative CBCTs were then all read separately by the two practitioners with the highest inter-rater reproducibility. Examinations with score discrepancies were re-evaluated by the two examiners associated with a third in a joint reading.

From these measurements, the outcome of the surgical procedure was defined by a binary variable taking the modalities: "failure" if the number of sites with score "1" was greater than or equal to 3 out of 6; "success" in all other cases.

## 1.4 Statistical analysis

Data were compiled in a Microsoft Excel<sup>®</sup> spreadsheet. Statistical analysis was performed with RStudio<sup>®</sup> software v1.4.1103 (RStudioTeam) in R language v4.0.2 (RCore Team). Categorical

data were reported as proportions and counts.  $\chi^2$  tests were performed for comparison. Univariate and multivariate logistic regression analyses were performed. Covariates from the univariate analysis were entered into top-down stepwise multivariate regression analyses. A p value  $\leq 0.05$  was considered significant.

## 2 Results

## 2.1 Descriptive analysis of the sample

### 2.1.1 Characteristics of surgical procedures

The study included 124 SABG surgeries with BG 45S5 performed on 97 patients. 22 were excluded: 16 had no control CBCT at 1 year and for 6, it was unusable (6 of the 6 sites were "NA"). This left a sample of 102 procedures in 79 patients, performed by two experienced operators with a ratio of 3:7. Of this sample, 95 (93.1%) procedures were a primary SABG procedure and 7 (6.9%) were a revision. The procedures were performed at a mean age of 9.32 ± 3.09 years and carried out 34 times in girls and 68 times in boys, i.e., 33.3% and 66.7% respectively. In 96 (94.1%) procedures, the cleft was isolated and 85 (83.3%) had no family history. The majority of the procedures were performed under general anesthesia on an outpatient basis (96 cases; 94.1%) with suprazygomatic block for 82 cases (80.4%). The majority of cases received 1 cubic centimeter of bioglass (99 cases; 97.1%), the remaining cases required 2 cc. These procedures were almost all under antibiotic coverage (99 cases; 97.1%). Three procedures (2.9%) developed a postoperative infection. The mean age of the follow-up CBCT for this study was 1.58 ± 0.94 years.

#### 2.1.2 Characteristics of operated clefts

The majority of the surgeries involved unilateral clefts (57.8%) located on the left in 66 (64.7%) cases. They involved 49 (48.0%) unilateral CLP, 4 (3.9%) bilateral CL, 10 (9.8%) unilateral CL, 4 (3.9%) asymmetrical bilateral CLP and 35 (34.3%) symmetrical CLP.

An orthodontic preparation phase preceded 96 (94.1%) of the surgeries. For all of them and to avoid contraction of the fragments after the graft, the patients were fitted with a Hawley plate or a trans-palatal arch or quad'helix after the surgery. In 40 (39.2%) patients, the maxillary lateral incisor was agenesic. In contrast, 15 (14.7%) cases had supernumerary teeth or odontomas near the cleft. 36 (35.3%) cases had a primary tooth in the cleft path. Moreover, in 12 (11.8%) surgeries, a tooth near the cleft was extracted.

Oral-nasal fistulas were visible before the operation in 51 cases (50.0%). They were either closed before the procedure (3 cases; 5.9%) or during the procedure (48; 94.1%). Also, two fistulas (3.9%) of incidental discovery were closed during surgery, leading to 53 closure procedures.

#### 2.1.3 Assessment of surgical success rate

Firstly, each rater read 11 CBCTs twice, one month apart. Intra-rater reproducibility ranged from 0.77 to 0.89. Intra-group reproducibility by Fleiss kappa was 0.71. The pair with the best reproducibility (0.85) then evaluated all CBCTs.

At the end of the inter-examiner consensus, 9 (1.52%) evaluated sites had artifacts, 8 in the horizontal dimension (1 apical, 2 medial, 5 cervical) and 1 in the vertical (cervical). They were

10

found in 5 patients, respectively 2, 2 and 1 subject with 1, 2 or 3 missing values. For the further analysis, the score "1" was assigned to the artifactual sites.

Scores 2 and 3 were most often attained in both dimensions with one exception in the cervical third, with the minimum score (1) most present in the horizontal dimension (Table 1).

Using the definition of surgical outcome described previously, 82 (80.4%) procedures were successful and 20 (19.6%) were failures. More precisely, among the 95 first operative steps, 77 (81.1%) were successful and among the 7 revision surgeries, 5 (71.4%) were successful (p = 0.6).

Considering the orthodontic aspect and the possibility of moving teeth within the graft zone, only 59 of the patients in the cohort were now old enough to receive braces. Of these, 39 (66.1%) are currently being treated without any particular complication regarding tooth displacement.

## 2.2 Univariate analysis of factors impacting success

Initially and after exclusion of the only case with a median cleft (surgical success), a univariate analysis was conducted to explain a successful outcome of SABG using the factors: sex, laterality of the cleft, type of cleft (transformed into "cleft lip/alveolar" or "cleft palate"), syndromic context, surgical step, family history, number of teeth, extraction of teeth, repair of a fistula, and stage of dentition (Table 2). The univariate analysis approach reported no parameters affecting success.

## 2.3 Multivariate analysis of factors impacting success

Initially, a complete model was used to conduct the multivariate analysis (Figure 2). Factors predictive of radiographic success were (1) mixed dentition stage (OR = 7,30, IC = 1,67-42,5, p = 0,024); (2) non-syndromic status (OR = 20,7, IC = 1,48-393, p = 0,024); and (3) female gender (OR = 4,88, IC = 1,26-23,2, p = 0,021). The Hosmer-Lemeshow test concluded that the model had good predictive value ( $\chi^2$  = 10.55; p = .23).

In a second step, the stepwise top-down selection technique was used to simplify the explanatory model, generating a reduced model (p = 0.74). Only the factors: dentition stage, sex and syndrome were retained in this model. It had an Akaike Information Criterion (AIC) of 100.33 versus 112.32 for the full model. Pour ce modèle le test de Hosmer-Lemeshow reached ( $\chi^2 = 1.10$ ; p = .998).

## 3 Discussion

The anterior iliac crest is the preferred donor site for SABG (Schaaf et al. 2010; Gjerde et al. 2020). However, postoperative pain is reported in 38% of cases. Some patients report walking difficulties, haematomas, paresthesias and infections (Eufinger and Leppänen 2000; Nkenke et al. 2004; Swan and Goodacre 2006; Hernigou et al. 2014; Jessop et al. 2015; Brudnicki et al. 2019). This leads to 4.3  $\pm$  3.5 days of hospitalization and 20.2  $\pm$  18.5 days of work absence (Gjerde et al. 2020). Ultimately, it degrades patients' quality of life (Reissmann et al. 2013).

The benefits of using a biomaterial are multiple: no donor site, no limited quantity of material (Janssen et al. 2014), reduction in operating time and the ambulatory nature of general anesthesia. The use of BG 4555 makes the surgical protocol studied here completely innovative. This synthetic material is a silicate network (45 wt% SiO2) incorporating 24.5 wt% Na2O, 24.5 wt% CaO, and 6 wt% P2O5 (Hench 2006). It binds rapidly to bone and promotes osteoblasts differentiation. Its dissolution fluids is responsible for the creation of a suitable pH for the nucleation of hydroxyapatite (Sanders and Hench 1973). BG 45S5 also has an inhibitory effect on the activity of osteoclasts ("Abstracts of the 35th European Symposium on Calcified Tissues" 2008). This biochemistry makes it an excellent candidate for surgical applications with a limited cost (Graillon et al. 2018; Al Tamami et al. 2020). One of the problems with this type of substitute is its granular form, which does not ensure good mechanical properties. An orthodontic follow-up is therefore necessary.

The main objective of this study was to establish the success rate of SABG with BG 45S5. As this technique is not yet widely used, a retrospective analysis was chosen as it is faster, economic and easier to implement. This primary objective requires a reliable outcome

13

measure. Although the clinical criterion of success is the placement of teeth in the operated area, a radiographic evaluation is imperative, in particular to argue the need for a surgical revision. The evaluation of the success of the graft have been discussed for a long time, reflecting its complexity due to the radiographic technique and the growth of patients (Kamperos et al. 2020; Shaheen et al. n.d.; Stasiak, Wojtaszek-Słomińska, and Racka-Pilszak 2021; Chen et al. 2021). Bergland's two-dimensional classification method is historically the most widely used (Bergland, Semb, and Abyholm 1986; Witherow et al. 2002; Hynes and Earley 2003). It gives excellent results (majority of graft height > 50% of the cleft height) (Newlands 2000; Matic and Power 2008). However, it does not take into account the sagittal dimension where most of the resorption takes place (Dissaux et al. 2016). Three publications point out that 2D evaluation overestimates results (Van der Meij et al. 2001; Hamada et al. 2005; Feichtinger et al. 2008). These findings make 3D diagnostics an appropriate tool for this purpose. Specifically, cone-beam CT (CBCT) is preferred over CT because of its lower radiation dose (Amirlak et al. 2013). The evaluation of a percentage or volume of reconstruction during SABG remains extremely complex. First, because percentage ratios do not provide a spatial assessment of the architecture of the bone bridge (Zhang et al. 2012; Dissaux et al. 2016; Stasiak, Wojtaszek-Słomińska, and Racka-Pilszak 2019; B. Liu et al. 2020). Secondly, because this type of evaluation requires defining anatomical landmarks, which are non-standardized criteria and delicate to implement in a growing patient (Feng et al. 2017). Based on these findings, our study replicated the Suomalainen protocol (Suomalainen et al. 2014). It allows the precise localization of the graft in three dimensions. It has been used in a recent study (Padwa et al. 2022). The evaluation was conducted on CBCT taken on average 1 year after surgery as recommended in the literature (Stasiak, Wojtaszek-Słomińska, and Racka-Pilszak 2019).

Taking all of these elements into account, the success rate of SABG varies from 32% to 95%. This wide variability is due to the different definitions of success (Tan et al. 1996; Kumar et al. 2017). It is also due to the length of follow-up. Studies conducted in the short term, less than one year, show a higher success rate. A study using the same protocol showed a 94% success rate (Padwa et al. 2022). According to a 2022 meta-analysis, the total percentage of SABG success in the follow-up period of at least 1 year according to the Bergland index was 76.52% and the total percentage of bone filling after 1 year and according to CBCT was approximately 63.38% (Jahanbin et al. 2022).

The protocol with BG 45S5 led here to a success rate of 80%, higher than that found in the literature for this type of procedure with autogenous graft. Moreover, this score should be weighted by the fact that the artifactual sites were given a score of "1" by default, which leads to an underestimation of the success rate. In addition, the very low complication rate is significantly lower than reported with autografts. Only one other study used the same surgical protocol. In a smaller sample (58 patients) and with an assessment of bone continuity on CBCT at 1 year by linear measurements, the success rate was fewer than ours (Graillon et al. 2018). From an orthodontic point of view, the young age of the cohort meant that no reliable long-term conclusions could yet be drawn. However, the first 39 cases showed that it was possible to move teeth through the grafted area.

Secondly, we sought to establish the parameters influencing the outcome. A univariate and then multivariate approach was conducted. It is regularly used in medicine for these purposes (Bell et al. 2014; Mishra et al. 2021). Nevertheless, a preliminary description of the sample is essential. Concerning the gender of the patients, 66.7% of the interventions concerned boys, which is comparable to a systemic review (Li Ma et al. 2021). The mean age of 9.32 years at

15

the time of surgery has been found in another study (Chen et al. 2021). The majority of the clefts were located on the left, in agreement with the literature. One of the particularities here is the high proportion of bilateral clefts (42.2%), since the incidence of unilateral clefts is normally double that of bilateral ones (Martelli-Junior et al. 2007). As in the literature, clefts were associated with a syndrome in 5.9% of cases ("Prevalence at Birth of Cleft Lip with or without Cleft Palate: Data from the International Perinatal Database of Typical Oral Clefts (IPDTOC)" 2011). Van der Woude syndrome was the most common in this sample. It is the leading cause of syndromic cleft lip and palate. It associates clefts, fistulas of the lower lip and sometimes hypodontia (Ural et al. 2019).

The univariate analysis approach reported no parameters influencing surgical success. The data were then included in a multivariate model. The syndromic context was then shown to be an unfavorable element for the success of SABG. The literature on this subject is not abundant. The vast majority of studies exclude patients with syndromes (Chetpakdeechit et al. 2021; Thiruvenkatachari et al. 2021). Concerning the Van der Woude syndromes, a recurrent inflammatory context complicate the care (Dissemond et al. 2004; Etöz and Etöz 2009). Another parameter that emerged from this approach was the stage of dentition reached at the time of surgery. The stage of mixed dentition, i.e. after evolution of the permanent lateral incisor but before eruption of the canine, offered the best prognosis (Ozawa et al. 2007; Zhang et al. 2012; Borba et al. 2014). The eruption of the lateral incisor would initiate osteoinductive activities resulting in better bone formation and less resorption (Ozawa et al. 2007). In parallel, rapid closure of the space and eruption of the canine through the grafted area were associated with maintenance of the thickness and width of the bone volume (Feichtinger, Mossböck, and Kärcher 2006; 2007; Elhaddaoui et al. 2017; Miller et al. 2010). A 3D analysis showed a higher success rate of bone grafting around 5 years of age

16

(Dissaux et al. 2016). This age is younger than the study cohort. With the first ones dating back to 2015, orthodontic expansion was complex. The age of surgery is decreasing as advances in orthodontics make it easier to manage very young patients. The impact of the adjacent tooth is essential and directly influences the success rate of the bone graft, regardless of age (Feichtinger, Mossböck, and Kärcher 2006; 2007; Pinheiro et al. 2020). Finally, male sex was found to be a predictive factor for failure. Our hypothesis is that young boys have poorer oral hygiene control and inflammatory conditions around the graft. Girls brush their teeth more often and tend to have better oral hygiene and dental care (Vallejos-Sánchez et al. 2008; Angelopoulou et al. 2015; Costa et al. 2022). Although we did not collect this parameter from patients, several studies have associated poor hygiene with SABG failure (Jabbari et al. 2015; Lundberg, Levring Jäghagen, and Sjöström 2021; Chalien, Mark, and Rizell 2022).

Despite the reported success rate of about 80%, the limitations of this study should be noted. First of all, radiographic success does not predict clinical success, especially the good evolution of the teeth in the grafted areas with a healthy aspect of the periodontal mucosa. Secondly, the histo-physiology of the newly formed bone remains unknown. Further work in this area is required.

# Conclusion

We can affirm that the innovative approach to clefts using BG 45S5 substitute offers a very interesting success rate, greater than 80%. A multivariate analysis retained the following predictive factors for a favorable outcome: mixed dentition stage, absence of syndromic context and female gender. The earlier the SABG was performed, the more favorable the outcome, always before the evolution of the permanent canines. To reinforce these good results, we believe it is essential to implement appropriate oral hygiene measures.

# Bibliography

- "Abstracts of the 35th European Symposium on Calcified Tissues." 2008. Calcified Tissue International 82 (1): 13–254. https://doi.org/10.1007/s00223-008-9118-5.
- Al Tamami, Nasser, Naif Bawazeer, Maxime Fieux, Sandra Zaouche, and Stéphane Tringali. 2020. "Tolerance and Safety of 45S5 Bioactive Glass Used in Obliteration Procedures during Middle Ear Surgery: Preliminary Results." *American Journal of Otolaryngology* 41 (6): 102542. https://doi.org/10.1016/j.amjoto.2020.102542.
- Amirlak, Bardia, Cathy J. Tang, Devra Becker, J. Martin Palomo, and Arun K. Gosain. 2013.
   "Volumetric Analysis of Simulated Alveolar Cleft Defects and Bone Grafts Using Cone Beam Computed Tomography." *Plastic and Reconstructive Surgery* 131 (4): 854–59. https://doi.org/10.1097/PRS.0b013e3182818e4f.
- Angelopoulou, Matina, Katerina Kavvadia, Constantine Oulis, and Christina Reppa. 2015. "Oral Hygiene Facilitators and Barriers in Greek 10 Years Old Schoolchildren." *International Journal of Clinical Pediatric Dentistry* 8 (2): 87–93. https://doi.org/10.5005/jp-journals-10005-1290.
- Bell, Reginald C. W., Mark A. Fox, William E. Barnes, Peter G. Mavrelis, Robert W. Sewell, Bart J. Carter, Glenn M. Ihde, et al. 2014. "Univariate and Multivariate Analyses of Preoperative Factors Influencing Symptomatic Outcomes of Transoral Fundoplication." Surgical Endoscopy 28 (10): 2949-58. https://doi.org/10.1007/s00464-014-3557-z.
- Bergland, O., G. Semb, and F. E. Abyholm. 1986. "Elimination of the Residual Alveolar Cleft by Secondary Bone Grafting and Subsequent Orthodontic Treatment." *The Cleft Palate Journal* 23 (3): 175–205.
- Borba, Alexandre Meireles, Alvaro Henrique Borges, Carolina Silvano Vilarinho da Silva, Mariana Aparecida Brozoski, Maria da Graça Naclério-Homem, and Michael Miloro. 2014. "Predictors of Complication for Alveolar Cleft Bone Graft." *British Journal of Oral and Maxillofacial Surgery* 52 (2): 174–78. https://doi.org/10.1016/j.bjoms.2013.11.001.
- Brézulier, Damien, Louis Chaigneau, Sylvie Jeanne, and Ronan Lebullenger. 2021. "The Challenge of 3D Bioprinting of Composite Natural Polymers PLA/Bioglass: Trends and Benefits in Cleft Palate Surgery." *Biomedicines* 9 (11): 1553. https://doi.org/10.3390/biomedicines9111553.
- Brudnicki, Andrzej, Martin Rachwalski, Łukasz Wiepszowski, and Ewa Sawicka. 2019.
  "Secondary Alveolar Bone Grafting in Cleft Lip and Palate: A Comparative Analysis of Donor Site Morbidity in Different Age Groups." *Journal of Cranio-Maxillofacial Surgery* 47 (1): 165–69. https://doi.org/10.1016/j.jcms.2018.11.006.
- CCMR MaFace, and Filière de santé maladies rares TeteCou. 2021. "Protocole National de Diagnostic et de Soins Fentes Labiales et/Ou Palatines."
- Chalien, Midia Najar, Hans Mark, and Sara Rizell. 2022. "Predictive Factors for Secondary Alveolar Bone Graft Failure in Patients with Cleft Alveolus." Orthodontics &

Craniofacial Research, http://onlinelibrary.wiley.com/doi/abs/10.1111/ocr.12573.

- Chang, Brian L., Anthony J. Wilson, Bianca C. Chin, Christopher Friedman, and Oksana A. Jackson. 2017. "Influence of Standardized Orientation on Patient Perception of Perioperative Care Following Alveolar Cleft Repair: A Survey Based Study of Patients Treated in a Large Academic Medical Center." *The Cleft Palate-Craniofacial Journal* 54 (3): 287–94. https://doi.org/10.1597/15-234.
- Chen, Pin-Ru, Yu-Ching Lin, Betty Chien-Jung Pai, Hsiao-Jung Tseng, Lun-Jou Lo, and Pang-Yun Chou. 2021. "Progressive Comparison of Density Assessment of Alveolar Bone Graft in Patients with Unilateral and Bilateral Cleft." *Journal of Clinical Medicine* 10 (21): 5143. https://doi.org/10.3390/jcm10215143.
- Chetpakdeechit, Woranuch, Poonsak Pisek, Waranuch Pitiphat, and Siwanon Rattanakanokchai. 2021. "Cleft Size and Success of Secondary Alveolar Bone Grafting—A Systematic Review." *The Cleft Palate-Craniofacial Journal*, December, 10556656211059360. https://doi.org/10.1177/10556656211059361.
- Costa, Natália C., Jessica K. Knorst, Bruna Brondani, Gabriele R. Menegazzo, Fausto M. Mendes, Diego M. Ardenghi, and Thiago M. Ardenghi. 2022. "Early Childhood Factors in the Development of Oral Health Behaviours in Adolescence: A Structural Equation Modelling Approach." Community Dentistry and Oral Epidemiology, April. http://onlinelibrary.wiley.com/doi/abs/10.1111/cdoe.12748.
- Cricchio, Giovanni, and Stefan Lundgren. 2003. "Donor Site Morbidity in Two Different Approaches to Anterior Iliac Crest Bone Harvesting." *Clinical Implant Dentistry and Related Research* 5 (3): 161–69. https://doi.org/10.1111/j.1708-8208.2003.tb00198.x.
- Dissaux, Caroline, Frédéric Bodin, Bruno Grollemund, Thomas Bridonneau, Isabelle Kauffmann, Jean-François Mattern, and Catherine Bruant-Rodier. 2016. "Evaluation of Success of Alveolar Cleft Bone Graft Performed at 5 Years versus 10 Years of Age." Journal of Cranio-Maxillofacial Surgery 44 (1): 21–26. https://doi.org/10.1016/j.jcms.2015.09.003.
- Dissemond, J, D Haberer, T Franckson, and U Hillen. 2004. "The Van Der Woude Syndrome: A Case Report and Review of the Literature." *Journal of the European Academy of Dermatology and Venereology* 18 (5): 611–13. https://doi.org/10.1111/j.1468-3083.2004.00996.x.
- Dixon, Michael J., Mary L. Marazita, Terri H. Beaty, and Jeffrey C. Murray. 2011. "Cleft Lip and Palate: Understanding Genetic and Environmental Influences." *Nature Reviews Genetics* 12 (3): 167–78. https://doi.org/10.1038/nrg2933.
- Elhaddaoui, Rajae, Loubna Bahije, Fatima Zaoui, and Wiam Rerhrhaye. 2017. "[Timing of alveolar bone graft and sequences of canine eruption in cases of cleft lip and palate: a systematic review]." *L'* Orthodontie Francaise 88 (2): 193–98. https://doi.org/10.1051/orthodfr/2017011.
- Etöz, Osman A., and Abdullah Etöz. 2009. "Isolated Lower Lip Fistulas in Van Der Woude Syndrome." Journal of Craniofacial Surgery 20 (5): 1612–14. https://doi.org/10.1097/SCS.0b013e3181b14735.

May.

- Eufinger, Harald, and Heikki Leppänen. 2000. "Iliac Crest Donor Site Morbidity Following Open and Closed Methods of Bone Harvest for Alveolar Cleft Osteoplasty." *Journal of Cranio-Maxillofacial Surgery* 28 (1): 31–38. https://doi.org/10.1054/jcms.2000.0105.
- Feichtinger, Matthias, Rudolf Mossböck, and Hans Kärcher. 2006. "Evaluation of Bone Volume Following Bone Grafting in Patients with Unilateral Clefts of Lip, Alveolus and Palate Using a CT-Guided Three-Dimensional Navigation System." Journal of Cranio-Maxillofacial Surgery 34 (3): 144–49. https://doi.org/10.1016/j.jcms.2005.11.005.
- ———. 2007. "Assessment of Bone Resorption after Secondary Alveolar Bone Grafting Using Three-Dimensional Computed Tomography: A Three-Year Study." The Cleft Palate-Craniofacial Journal 44 (2): 142–48. https://doi.org/10.1597/06-047.1.
- Feichtinger, Matthias, Wolfgang Zemann, Rudolf Mossböck, and Hans Kärcher. 2008. "Three-Dimensional Evaluation of Secondary Alveolar Bone Grafting Using a 3D- Navigation System Based on Computed Tomography: A Two-Year Follow-Up." British Journal of Oral and Maxillofacial Surgery 46 (4): 278–82. https://doi.org/10.1016/j.bjoms.2007.12.010.
- Feng, Bin, Meng Jiang, Xue Xu, and Jingtao Li. 2017. "A New Method of Volumetric Assessment of Alveolar Bone Grafting for Cleft Patients Using Cone Beam Computed Tomography." Oral Surgery, Oral Medicine, Oral Pathology and Oral Radiology 124 (2): e171–82. https://doi.org/10.1016/j.oooo.2017.04.003.
- Gjerde, Cecilie G., Siddharth Shanbhag, Evelyn Neppelberg, Kamal Mustafa, and Harald Gjengedal. 2020. "Patient Experience Following Iliac Crest-Derived Alveolar Bone Grafting and Implant Placement." *International Journal of Implant Dentistry* 6 (February): 4. https://doi.org/10.1186/s40729-019-0200-8.
- Graillon, Nicolas, Nathalie Degardin, Jean Marc Foletti, Magali Seiler, Marine Alessandrini, and Audrey Gallucci. 2018. "Bioactive Glass 45S5 Ceramic for Alveolar Cleft Reconstruction, about 58 Cases." Journal of Cranio-Maxillo-Facial Surgery: Official Publication of the European Association for Cranio-Maxillo-Facial Surgery 46 (10): 1772–76. https://doi.org/10.1016/j.jcms.2018.07.016.
- Hamada, Yoshiki, Toshirou Kondoh, Kazuhide Noguchi, Mitsuyoshi lino, Hiroaki Isono, Hiroaki Ishii, Akira Mishima, Kaoru Kobayashi, and Kanichi Seto. 2005. "Application of Limited Cone Beam Computed Tomography to Clinical Assessment of Alveolar Bone Grafting: A Preliminary Report." *The Cleft Palate-Craniofacial Journal* 42 (2): 128–37. https://doi.org/10.1597/03-035.1.
- Hayes, J. A., C. R. Forrest, W. Walsh, G. C. Pétroz, K. Adeli, and B. Bissonnette. 2011. "Continuous Bupivacaine Infusion Post-Iliac Crest Bone Graft Harvesting in Pediatric Cleft Surgery: Role and Comparison with Ketorolac." *The Cleft Palate-Craniofacial Journal: Official Publication of the American Cleft Palate-Craniofacial Association* 48 (5): 532–37. https://doi.org/10.1597/10-148.
- Hench, Larry L. 2006. "The Story of Bioglass<sup>®</sup>." Journal of Materials Science: Materials in Medicine 17 (11): 967–78. https://doi.org/10.1007/s10856-006-0432-z.
- Hernigou, Philippe, Asuka Desroches, Steffen Queinnec, Charles Henri Flouzat Lachaniette, Alexandre Poignard, Jerome Allain, Nathalie Chevallier, and Helene Rouard. 2014. "Morbidity of Graft Harvesting versus Bone Marrow Aspiration in Cell Regenerative

 Therapy."
 International
 Orthopaedics
 38
 (9):
 1855–60.

 https://doi.org/10.1007/s00264-014-2318-x.
 38
 (9):
 1855–60.

- Hynes, P. J, and M. J Earley. 2003. "Assessment of Secondary Alveolar Bone Grafting Using a Modification of the Bergland Grading System." *British Journal of Plastic Surgery* 56 (7): 630–36. https://doi.org/10.1016/S0007-1226(03)00361-8.
- Jabbari, Fatima, Valdemar Skoog, Eicka Reiser, Malin Hakelius, and Daniel Nowinski. 2015. "Optimization of Dental Status Improves Long-Term Outcome after Alveolar Bone Grafting in Unilateral Cleft Lip and Palate." *The Cleft Palate-Craniofacial Journal* 52 (2): 210–18. https://doi.org/10.1597/13-118.
- Jahanbin, Arezoo, Elaheh Kamyabnezhad, Mohammad Ali Raisolsadat, Fahimeh Farzanegan, and Erfan Bardideh. 2022. "Long-Term Stability of Alveolar Bone Graft in Cleft Lip and Palate Patients: Systematic Review and Meta-Analysis." *Journal of Craniofacial Surgery* 33 (2): e194. https://doi.org/10.1097/SCS.00000000008254.
- Janssen, Nard G., Willem L. J. Weijs, Ronald Koole, Antoine J. W. P. Rosenberg, and Gert J. Meijer. 2014. "Tissue Engineering Strategies for Alveolar Cleft Reconstruction: A Systematic Review of the Literature." *Clinical Oral Investigations* 18 (1): 219–26. https://doi.org/10.1007/s00784-013-0947-x.
- Jessop, Zita M., Sarah Al-Himdani, Marc Clement, and Iain Stuart Whitaker. 2015. "The Challenge for Reconstructive Surgeons in the Twenty-First Century: Manufacturing Tissue-Engineered Solutions." *Frontiers in Surgery* 2. https://www.frontiersin.org/articles/10.3389/fsurg.2015.00052.
- Kamperos, Georgios, Nadia Theologie-Lygidakis, Kostas Tsiklakis, and Ioannis Iatrou. 2020. "A Novel Success Scale for Evaluating Alveolar Cleft Repair Using Cone-Beam Computed Tomography." Journal of Cranio-Maxillofacial Surgery 48 (4): 391–98. https://doi.org/10.1016/j.jcms.2020.02.003.
- Karki, S., J. Horváth, M.-L. Laitala, A. Vástyán, Á Nagy, G. K. Sándor, and V. Anttonen. 2021. "Validating and Assessing the Oral Health-Related Quality of Life among Hungarian Children with Cleft Lip and Palate Using Child-OIDP Scale." European Archives of Paediatric Dentistry: Official Journal of the European Academy of Paediatric Dentistry 22 (1): 57–65. https://doi.org/10.1007/s40368-020-00525-x.
- Kumar, R., A. Heggie, J. Shand, S. Dominguez-Gonzalez, N. Kilpatrick, and J. Shah. 2017. "Secondary Bone Grafting of Alveolar Clefts: A Review of Outcome at Two Centres in Australia and the UK." *British Journal of Oral and Maxillofacial Surgery* 55 (5): 496–99. https://doi.org/10.1016/j.bjoms.2017.02.002.
- Leopoldo-Rodado, Manuel, Fatima Pantoja-Pertegal, Rodolfo Belmonte-Caro, Alberto Garcia-Perla, Eduardo Gonzalez-Cardero, and Pedro Infante-Cossio. 2021. "Quality of Life in Early Age Spanish Children Treated for Cleft Lip and/or Palate: A Case-Control Study Approach." *Clinical Oral Investigations* 25 (2): 477–85. https://doi.org/10.1007/s00784-020-03394-2.
- Liang, Fan, Hyuma Leland, Breanna Jedrzejewski, Allyn Auslander, Seija Maniskas, Jordan Swanson, Mark Urata, Jeffrey Hammoudeh, and William III Magee. 2018. "Alternatives to Autologous Bone Graft in Alveolar Cleft Reconstruction: The State of Alveolar Tissue

Engineering." *Journal of Craniofacial Surgery* 29 (3): 584–93. https://doi.org/10.1097/SCS.00000000004300.

- Liu, Bing, Shu X. Chen, Bing H. Li, Ning B. Yin, Ran Xiao, and Yong Q. Wang. 2020. "An Accurate Volumetric Analysis Method for Evaluating Outcomes of Alveolar Cleft Reconstruction." Journal of Craniofacial Surgery 31 (1): e38. https://doi.org/10.1097/SCS.00000000005864.
- Liu, Xiao-Lin, Bing Shi, Qian Zheng, and Cheng-Hao Li. 2017. "Alveolar Bone Grafting and Cleft Lip and Palate: A Review." *Plastic and Reconstructive Surgery* 140 (2): 359e–60. https://doi.org/10.1097/PRS.0000000003550.
- Lundberg, Joakim, Eva Levring Jäghagen, and Mats Sjöström. 2021. "Outcome after Secondary Alveolar Bone Grafting among Patients with Cleft Lip and Palate at 16 Years of Age: A Retrospective Study." *Oral Surgery, Oral Medicine, Oral Pathology and Oral Radiology* 132 (3): 281–87. https://doi.org/10.1016/j.oooo.2021.04.057.
- Ma, L., H. Yali, L. Guijun, and F. Dong. 2021. "Effectiveness of Corticocancellous Bone Graft in Cleft Lip and Palate Patients: A Systematic Review." *Journal of Stomatology, Oral and Maxillofacial Surgery* 122 (1): 33–38. https://doi.org/10.1016/j.jormas.2020.04.012.
- Ma, Li, Yali Hou, Guijun Liu, and Tianqi Zhang. 2021. "Effectiveness of Presurgical Orthodontics in Cleft Lip and Palate Patients with Alveolar Bone Grafting: A Systematic Review." *Journal of Stomatology, Oral and Maxillofacial Surgery* 122 (1): 13–17. https://doi.org/10.1016/j.jormas.2020.07.010.
- Martelli-Junior, Hercílio, Letícia Vieto Porto, Daniella Reis Barbosa Martelli, Paulo Rogério Ferreti Bonan, Amanda Beatriz Freitas, and Ricardo Della Coletta. 2007. "Prevalence of Nonsyndromic Oral Clefts in a Reference Hospital in the State of Minas Gerais, Brazil, between 2000-2005." *Brazilian Oral Research* 21 (December): 314–17. https://doi.org/10.1590/S1806-83242007000400006.
- Martinelli, Marcella, Annalisa Palmieri, Francesco Carinci, and Luca Scapoli. 2020. "Non-Syndromic Cleft Palate: An Overview on Human Genetic and Environmental Risk Factors." *Frontiers in Cell and Developmental Biology* 8. https://doi.org/10.3389/fcell.2020.592271.
- Matic, Damir B., and Stephanie M. Power. 2008. "Evaluating the Success of Gingivoperiosteoplasty versus Secondary Bone Grafting in Patients with Unilateral Clefts." *Plastic and Reconstructive Surgery* 121 (4): 1343–53. https://doi.org/10.1097/01.prs.0000304604.89450.ae.
- Merritt, Linda. 2005. "Part 1. Understanding the Embryology and Genetics of Cleft Lip and Palate." Advances in Neonatal Care: Official Journal of the National Association of Neonatal Nurses 5 (2): 64–71. https://doi.org/10.1016/j.adnc.2004.12.006.
- Miller, Lisa L., Daniel Kauffmann, Dane St John, Deli Wang, John H. Grant, and Peter D. Waite.
   2010. "Retrospective Review of 99 Patients with Secondary Alveolar Cleft Repair." Journal of Oral and Maxillofacial Surgery: Official Journal of the American Association of Oral and Maxillofacial Surgeons 68 (6): 1283–89. https://doi.org/10.1016/j.joms.2009.09.106.
- Mishra, Akash, K. T. Harichandrakumar, Binu Vs, Santhosh Satheesh, and N. Sreekumaran Nair. 2021. "Multivariate Approach in Analyzing Medical Data with Correlated Multiple

Outcomes: An Exploration Using ACCORD Trial Data." *Clinical Epidemiology and Global Health* 11 (July): 100785. https://doi.org/10.1016/j.cegh.2021.100785.

- Newlands, L. C. 2000. "Secondary Alveolar Bone Grafting in Cleft Lip and Palate Patients." British Journal of Oral and Maxillofacial Surgery 38 (5): 488–91. https://doi.org/10.1054/bjom.2000.0300.
- Nkenke, E., V. Weisbach, E. Winckler, P. Kessler, S. Schultze-Mosgau, J. Wiltfang, and F. W. Neukam. 2004. "Morbidity of Harvesting of Bone Grafts from the Iliac Crest for Preprosthetic Augmentation Procedures: A Prospective Study." International Journal of Oral and Maxillofacial Surgery 33 (2): 157–63. https://doi.org/10.1054/ijom.2003.0465.
- Osorio, Catalina Colorado, Lina María Escobar, María Clara González, Luis Fernamdo Gamboa, and Leandro Chambrone. 2020. "Evaluation of Density, Volume, Height and Rate of Bone Resorption of Substitutes of Autologous Bone Grafts for the Repair of Alveolar Clefts in Humans: A Systematic Review." *Heliyon* 6 (9): e04646. https://doi.org/10.1016/j.heliyon.2020.e04646.
- Ozawa, Tomomichi, Susumu Omura, Eiji Fukuyama, Yoshiro Matsui, Katuyuki Torikai, and Kiyohide Fujita. 2007. "Factors Influencing Secondary Alveolar Bone Grafting in Cleft Lip and Palate Patients: Prospective Analysis Using CT Image Analyzer." *The Cleft Palate-Craniofacial Journal* 44 (3): 286–91. https://doi.org/10.1597/06-054.
- Padwa, Bonnie L., Pauline Tio, Prakriti Garkhail, and Laura C. Nuzzi. 2022. "Cone Beam Computed Tomographic Analysis Demonstrates a 94% Radiographic Success Rate in 783 Alveolar Bone Grafts." *Journal of Oral and Maxillofacial Surgery* 80 (4): 633–40. https://doi.org/10.1016/j.joms.2021.12.004.
- Pinheiro, Fabio Henrique de Sa Leitao, Robert John Drummond, Carolina Martins Frota, Theodosia N. Bartzela, and Patricia Bittencourt dos Santos. 2020. "Comparison of Early and Conventional Autogenous Secondary Alveolar Bone Graft in Children with Cleft Lip and Palate: A Systematic Review." *Orthodontics & Craniofacial Research* 23 (4): 385– 97. https://doi.org/10.1111/ocr.12394.
- "Prevalence at Birth of Cleft Lip with or without Cleft Palate: Data from the International Perinatal Database of Typical Oral Clefts (IPDTOC)." 2011. *The Cleft Palate-Craniofacial Journal* 48 (1): 66–81. https://doi.org/10.1597/09-217.
- Rando, Gabriela Mendonça, Paula Karine Jorge, Luciana Lourenço Ribeiro Vitor, Cleide Felício Carvalho Carrara, Simone Soares, Thiago Cruvinel Silva, Daniela Rios, Maria Aparecida Andrade Moreira Machado, Maria Beatriz Gavião, and Thais Marchini Oliveira. 2018.
  "Oral Health-Related Quality of Life of Children with Oral Clefts and Their Families." Journal of Applied Oral Science: Revista FOB 26 (February): e20170106. https://doi.org/10.1590/1678-7757-2017-0106.
- Reissmann, Daniel R., Björn Dietze, Michael Vogeler, Rainer Schmelzeisen, and Guido Heydecke. 2013. "Impact of Donor Site for Bone Graft Harvesting for Dental Implants on Health-Related and Oral Health-Related Quality of Life." *Clinical Oral Implants Research* 24 (6): 698–705. https://doi.org/10.1111/j.1600-0501.2012.02464.x.

- Sanders, D. M., and L. L. Hench. 1973. "Mechanisms of Glass Corrosion." Journal of the American Ceramic Society 56 (7): 373–77. https://doi.org/10.1111/j.1151-2916.1973.tb12689.x.
- Sbitany, Hani, Peter F. Koltz, Jeremy Waldman, and John A. Girotto. 2010. "Continuous Bupivacaine Infusion in Iliac Bone Graft Donor Sites to Minimize Pain and Hospitalization." The Cleft Palate-Craniofacial Journal: Official Publication of the American Cleft Palate-Craniofacial Association 47 (3): 293–96. https://doi.org/10.1597/09-049.1.
- Schaaf, Heidrun, Stefan Lendeckel, Hans-Peter Howaldt, and Philipp Streckbein. 2010. "Donor Site Morbidity after Bone Harvesting from the Anterior Iliac Crest." Oral Surgery, Oral Medicine, Oral Pathology, Oral Radiology, and Endodontology 109 (1): 52–58. https://doi.org/10.1016/j.tripleo.2009.08.023.
- Sequera-Ramos, Luis, Jordan M. Ruby, Oksana A. Jackson, Arjunan Ganesh, Harshad Gurnaney, Francis W. Kraemer, and Wallis T. Muhly. 2019. "Continuous Transversalis Fascia Plane Catheter Infusion in a Pediatric Patient Undergoing Alveolar Cleft Repair With Iliac Crest Bone Graft: A Case Report." A&A Practice 13 (5): 162–65. https://doi.org/10.1213/XAA.00000000001013.
- Shaheen, Eman, Margaux Danneels, Kaat Doucet, Titiaan Dormaar, Anna Verdonck, Maria Cadenas de Llano-Pérula, Guy Willems, Constantinus Politis, and Reinhilde Jacobs. n.d.
  "Validation of a 3D Methodology for the Evaluation and Follow-up of Secondary Alveolar Bone Grafting in Unilateral Cleft Lip and Palate Patients." Orthodontics & Craniofacial Research n/a (n/a). Accessed July 9, 2022. https://doi.org/10.1111/ocr.12546.
- Shkoukani, Mahdi A., Michael Chen, and Angela Vong. 2013. "Cleft Lip A Comprehensive Review." *Frontiers in Pediatrics* 1. https://doi.org/10.3389/fped.2013.00053.
- Stanier, Philip, and Gudrun E. Moore. 2004. "Genetics of Cleft Lip and Palate: Syndromic Genes Contribute to the Incidence of Non-Syndromic Clefts." *Human Molecular Genetics* 13 Spec No 1 (April): R73-81. https://doi.org/10.1093/hmg/ddh052.
- Stasiak, Marcin, Anna Wojtaszek-Słomińska, and Bogna Racka-Pilszak. 2019. "Current Methods for Secondary Alveolar Bone Grafting Assessment in Cleft Lip and Palate Patients — A Systematic Review." Journal of Cranio-Maxillofacial Surgery 47 (4): 578– 85. https://doi.org/10.1016/j.jcms.2019.01.013.
- — . 2021. "A Novel Method for Alveolar Bone Grafting Assessment in Cleft Lip and Palate Patients: Cone-Beam Computed Tomography Evaluation." *Clinical Oral Investigations* 25 (4): 1967–75. https://doi.org/10.1007/s00784-020-03505-z.
- Suomalainen, A., T. Aberg, J. Rautio, and K. Hurmerinta. 2014. "Cone Beam Computed Tomography in the Assessment of Alveolar Bone Grafting in Children with Unilateral Cleft Lip and Palate." *The European Journal of Orthodontics* 36 (5): 603–11. https://doi.org/10.1093/ejo/cjt105.
- Swan, M. C., and T. E. E. Goodacre. 2006. "Morbidity at the Iliac Crest Donor Site Following Bone Grafting of the Cleft Alveolus." *British Journal of Oral and Maxillofacial Surgery* 44 (2): 129–33. https://doi.org/10.1016/j.bjoms.2005.04.015.

- Tache, A., and M. Y. Mommaerts. 2021. "Pain Management at Iliac Donor Sites after Grafting of Alveolar Clefts." *International Journal of Oral and Maxillofacial Surgery*, June. https://doi.org/10.1016/j.ijom.2021.05.004.
- Tan, Albert E.S., William F. Brogan, Harold K. Mccomb, and Patrick J. Henry. 1996. "Secondary Alveolar Bone Grafting — Five-Year Periodontal and Radiographic Evaluation in 100 Consecutive Cases." *The Cleft Palate-Craniofacial Journal* 33 (6): 513–18. https://doi.org/10.1597/1545-1569\_1996\_033\_0513\_sabgfy\_2.3.co\_2.
- Thiruvenkatachari, Badri, Syed Altaf Hussain, Puneet Batra, Charanya Vijayakumar, and Manoj Prathap. C. 2021. "Reducing the Burden of Orthodontic Care for Children with Clefts: Evaluating the Effectiveness of Pre-Alveolar Bone Graft Orthodontics in Unilateral Non-Syndromic Cleft Patients (PABO Study)— A Study Protocol for a Multicentric Randomised Controlled Trial." *Trials* 22 (1): 1–8. https://doi.org/10.1186/s13063-021-05505-0.
- Thuaksuban, N., T. Nuntanaranont, and P. Pripatnanont. 2010. "A Comparison of Autogenous Bone Graft Combined with Deproteinized Bovine Bone and Autogenous Bone Graft Alone for Treatment of Alveolar Cleft." *International Journal of Oral and Maxillofacial Surgery* 39 (12): 1175–80. https://doi.org/10.1016/j.ijom.2010.07.008.
- Ural, Alper, Fatma Bilgen, Seda Çakmakli, and Mehmet Bekerecioglu. 2019. "Van Der Woude Syndrome With a Novel Mutation in the IRF6 Gene." *Journal of Craniofacial Surgery* 30 (5): e465. https://doi.org/10.1097/SCS.00000000005552.
- Vallejos-Sánchez, Ana Alicia, Carlo Eduardo Medina-Solís, Gerardo Maupomé, Juan Fernando Casanova-Rosado, Mirna Minaya-Sánchez, Juan José Villalobos-Rodelo, and América Patricia Pontigo-Loyola. 2008. "Sociobehavioral Factors Influencing Toothbrushing Frequency Among Schoolchildren." *The Journal of the American Dental Association* 139 (6): 743–49. https://doi.org/10.14219/jada.archive.2008.0256.
- Van der Meij, A. J. W., J. A. Baart, B. Prahl-Andersen, J. Valk, P. J. Kostense, and D. B. Tuinzing.
  2001. "Bone Volume after Secondary Bone Grafting in Unilateral and Bilateral Clefts Determined by Computed Tomography Scans." Oral Surgery, Oral Medicine, Oral Pathology, Oral Radiology, and Endodontology 92 (2): 136–41. https://doi.org/10.1067/moe.2001.115274.
- Weissler, E. Hope, Kaitlyn M. Paine, Mairaj K. Ahmed, and Peter J. Taub. 2016. "Alveolar Bone Grafting and Cleft Lip and Palate: A Review." *Plastic and Reconstructive Surgery* 138 (6): 1287–95. https://doi.org/10.1097/PRS.00000000002778.
- Witherow, H., S. Cox, E. Jones, R. Carr, and N. Waterhouse. 2002. "A New Scale to Assess Radiographic Success of Secondary Alveolar Bone Grafts." *The Cleft Palate-Craniofacial Journal* 39 (3): 255–60. https://doi.org/10.1597/1545-1569\_2002\_039\_0255\_anstar\_2.0.co\_2.
- Wu, C., W. Pan, C. Feng, Z. Su, Z. Duan, Q. Zheng, C. Hua, and C. Li. 2018. "Grafting Materials for Alveolar Cleft Reconstruction: A Systematic Review and Best-Evidence Synthesis." *International Journal of Oral and Maxillofacial Surgery* 47 (3): 345–56. https://doi.org/10.1016/j.ijom.2017.08.003.

- Ysunza, Pablo Antonio, Maria Carmen Pamplona, and Gabriela Repetto. 2015. "Cleft Palate, Interdisciplinary Diagnosis, and Treatment." *BioMed Research International* 2015 (July): e701850. https://doi.org/10.1155/2015/701850.
- Zhang, Wenbin, Guofang Shen, Xudong Wang, Hongbo Yu, and Linfeng Fan. 2012. "Evaluation of Alveolar Bone Grafting Using Limited Cone Beam Computed Tomography." Oral Surgery, Oral Medicine, Oral Pathology and Oral Radiology 113 (4): 542–48. https://doi.org/10.1016/j.oooo.2011.10.001.

# Captions

Figure 1: Positioning of 2mm-thick CBCT slices in vertical and horizontal dimensions.

Figure 2: Complete multivariate analysis model and reduced model using the step-down selection technique for successful 1-year radiographic outcome of SABG.

Table 1: Distribution of scores on the six sites evaluated on CBCTs at 1 year after SABG in the vertical and horizontal dimensions at the apical, medial, and cervical thirds. Unreadable or artifactual sites were given a score of 1.

Table 2: Univariate regression analysis for successful 1-year radiographic outcome of SABG.

Score	Vertical				Horizontal			
	<b>1</b> , N = 76 <sup>1</sup>	<b>2</b> , N = 129 <sup>1</sup>	<b>3</b> , N = 101 <sup>1</sup>	p-value <sup>2</sup>	<b>1</b> , N = 84 <sup>1</sup>	<b>2</b> , N = 149 <sup>1</sup>	<b>3</b> , N = 73 <sup>1</sup>	p-value
hirds				<0.001				<0.001
	17	39	46		18	52	32	
Apical	(16.7%)	(38.2%)	(45.1%)		(17.6%)	(51.0%)	(31.4%)	
	16	47	39		16	61	25	
Medial	(15.7%)	(46.1%)	(38.2%)		(15.7%)	(59.8%)	(24.5%)	
Consider	43	43	16		50	36	16	
Cervical	(42.2%)	(42.2%)	(15.7%)		(49.0%)	(35.3%)	(15.7%)	

¹ n (%)

<sup>2</sup> Pearson's Chi-squared test

Parameters	Ν	Event N	OR1	95% Cl <sup>1</sup>	p-value
Sex	101				0.16
Female		29	_	_	
Male		52	0.45	0.12, 1.36	
Laterality of the cleft	101				0.97
Right		28	_	_	
Left		53	1.02	0.35, 2.79	
Type of cleft	101				0.56
Cleft lip		12	_	_	
Cleft lip and palate		69	0.64	0.09, 2.63	
Syndrom	101				0.086
No		78	_	_	
Yes		3	0.22	0.04, 1.26	
Surgical step	101				0.56
#1		76	_	_	
#2		5	0.59	0.12, 4.36	
Family history	101				0.68
No		68	_	_	
Yes		13	0.76	0.23, 2.99	
Number of teeth	101				0.59
Normal		35	_	_	
Lateral incisor agenesis		33	1.48	0.52, 4.46	
Supernumerary tooth or odo	ntoma	13	2.04	0.46, 14.4	
Tooth extraction	101				0.64
None		72	_	_	
Per-operative		9	0.71	0.19, 3.44	
Oral-nasal fistulas reparation	101				0.80
Pre-operative		2	_	_	
None		37	1.90	0.08, 21.9	
Per-operative		41	2.28	0.10, 26.4	
Stage of dentition	101				0.20

Mixed	33	
Adolescent	12	0.36 0.07, 1.75
Temporary	36	0.36 0.09, 1.16

<sup>1</sup> OR = Odds Ratio, CI = Confidence Interval

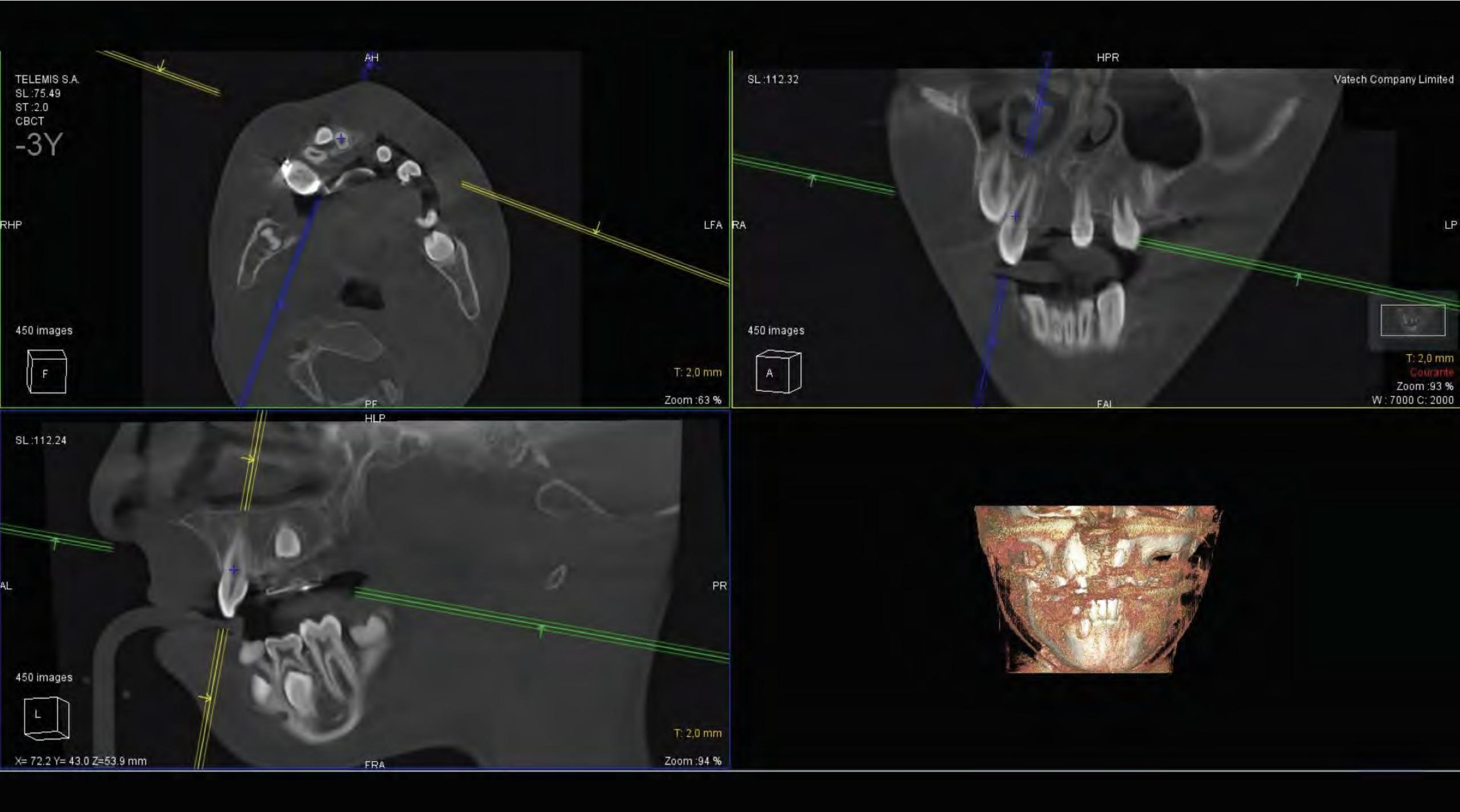

Family history	Yes	
	No	
Stage of dentition	Mixed	
	Adolescent	
	Temporary	
Tooth extraction	None	
	Per-operative	
Oro-nasal fistula	None	
reparation	Per-operative	
	Pre-operative	
Laterality of the c		O
	Right	
Number of teeth	Lateral incisor agenesis	
Supernun	nerary tooth or odontoma	
	Normal	
Sex	Male	
	Female	
Syndrom	Yes	
	Non	
Surgical step	#2	
	#1	
Type of cleft	Cleft lip and palate	
.762 01 01014	Cleft lip	
		0.01 0.1

•  $p \le 0.05$  • p > 0.05

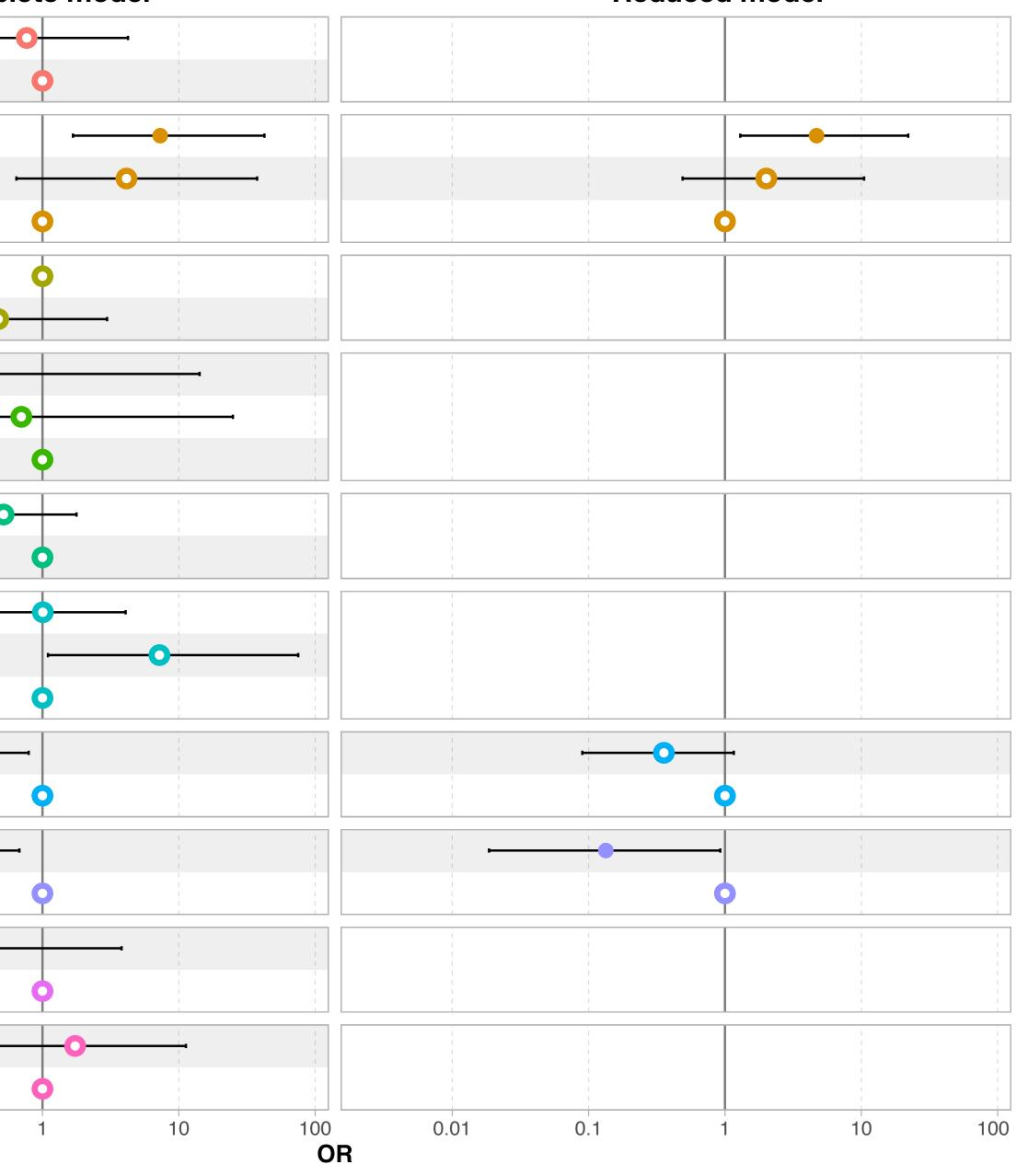

# Complete model

**Reduced model**