



High-resolution (7-T) Liver MRI for Pathologic Examination

Jérémy Dana, Aïna Venkatasamy

► To cite this version:

Jérémy Dana, Aïna Venkatasamy. High-resolution (7-T) Liver MRI for Pathologic Examination. *Radiology*, 2023, 306 (1), pp.74-75. <10.1148/radiol.220410>. <hal-04188572>

HAL Id: hal-04188572

<https://hal.science/hal-04188572v1>

Submitted on 25 Aug 2023

HAL is a multi-disciplinary open access archive for the deposit and dissemination of scientific research documents, whether they are published or not. The documents may come from teaching and research institutions in France or abroad, or from public or private research centers.

L'archive ouverte pluridisciplinaire **HAL**, est destinée au dépôt et à la diffusion de documents scientifiques de niveau recherche, publiés ou non, émanant des établissements d'enseignement et de recherche français ou étrangers, des laboratoires publics ou privés.



HAL Authorization

The logo for the journal Radiology, featuring the word "Radiology" in a blue serif font, enclosed within a thin black rectangular border.**High-resolution 7T Liver MRI for Pathological Examination**

Journal:	<i>Radiology</i>
Manuscript ID	RAD-22-0410.R2
Manuscript Type:	Images in Radiology
Manuscript Categorization Terms:	Adults < 1. SUBJECT MATTER, MR-Imaging < 2. MODALITIES/TECHNIQUES, Abdomen/GI < 4. AREAS/SYSTEMS, Liver < 5. STRUCTURES

The logo for ScholarOne Manuscripts, with "SCHOLARONE" in orange and "Manuscripts" in a darker orange, both in a sans-serif font.

High-Resolution (7T) Liver MRI for Pathological Examination

Authors

Jérémy Dana^{1,2,3} MD, Aina Venkatasamy^{2,4,5} M.D Ph.D.

Affiliations

¹ Université de Strasbourg, Inserm, U1110, Institut de Recherche sur les Maladies Virales et Hépatiques, Strasbourg, France

² Institut Hospitalo-Universitaire (IHU), Strasbourg, France

³ Department of Diagnostic Radiology, McGill University, Montreal, Canada

⁴ Streinth Lab (Stress Response and Innovative Therapies), Inserm UMR_S 1113 IRFAC, Interface Recherche Fondamentale et Appliquée à la Cancérologie, 3 avenue Moliere, Strasbourg, France

⁵ Department of Radiology Medical Physics, Medical Center-University of Freiburg, Faculty of Medicine, University of Freiburg, Killianstrasse 5a, 79106 Freiburg, Germany

Corresponding Author

Jérémy Dana, MD

Inserm U1110, Institut de Recherche sur les Maladies Virales et Hépatiques, 3 Rue Koeberlé, 67000 Strasbourg, France.

Telephone number: +33 3 68 85 37 03

jeremy.dana@etu.unistra.fr

Aina Venkatasamy, MD PhD

Institut Hospitalo-Universitaire (IHU), 1 Place de L'Hôpital, 67000 Strasbourg, France

Telephone number: +33 3 90 41 36 00

aina.venkat@ihu-strasbourg.eu

Funding

This work was supported by French state funds managed within the “Plan Investissements d’Avenir” and by the ANR (ANR-10-IAHU-02 to B.G.), by the ARC, Paris and Institut Hospitalo-Universitaire, Strasbourg (TheraHCC 2.0 and IHUARC2019 to T.F.B.), the European Union (ERC-AdG-2014-671231-HEPCIR to T.F.B., ERC-AdG-2020-667273-FIBCAN to T.F.B.), ANRS, Paris (ECTZ160436 and ECTZ103701 to T.F.B.), and the Foundation of the University of Strasbourg (HEPKIN to T.F.B.) and the Institut Universitaire de France (IUF; T.F.B.). This work has been published under the framework of the LABEX ANR-10-LABX-0028_HEPSYS and Inserm Plan Cancer.

B.G.: Benoit Gallix

T.F.B.: Thomas F. Baumert

Manuscript Type: Images in Radiology

Word Count: 148 words and 2 figures.

Data Sharing Statement

All data generated or analyzed during the study are included in the published paper

High-resolution 7T Liver MRI for Pathological Examination

1
2
3
4
5
6
7
8
9
10
11
12
13
14
15
16
17
18
19
20
21
22
23
24
25
26
27
28
29
30
31
32
33
34
35
36
37
38
39
40
41
42
43
44
45
46
47
48
49
50
51
52
53
54
55
56
57
58
59
60

Manuscript Type: Images in Radiology

Key Results: N/A

Abbreviations

Magnetic Resonance Imaging = MRI

Two different liver samples from patients who underwent surgical resection were imaged on a 7T MRI using Fat-Suppressed Turbo Spin Echo T2-weighted sequence, reaching spatial resolution of 75x75x200µm in 2 hours.

MRI clearly demonstrated the homogeneous architecture of the normal liver (Figure 1) and identified the primary liver lobule, with its centrilobular vein (1b and 1c, arrowhead) and peripheral portal tracts (1b and 1c, arrow) within the interlobular delineations (1b, star). In stage 2 fibrotic liver (Figure S1), MRI of the liver sample demonstrated correlation with pathological findings, easily identifying the same fibrous portal bridges (S1a and S1b, arrows) and enlarged fibrous portal tracts (S1a and S1b, arrowheads), thus enabling a similar grading of fibrosis. With a spatial resolution close to that of the pathology, MRI enabled an easier depiction of the liver lobule boundaries allowing early detection of fibrosis-related architectural distortion. Additionally, the specimen remained intact as no specific preparation was required for MRI and could undergo standard pathologic processing after image acquisition.

Figure 1. Radiologic-pathologic correlation of normal liver.

(a) Fat-suppressed T2-weighted MRI, with a spatial resolution of 75x75x200 μ m, showing the homogeneous architecture of normal liver. (b) MRI, magnified image, depicting the anatomy of the primary liver lobule with its centrilobular vein (arrowhead) and peripheral portal venous tracts (arrow) within the interlobular delineations (star). (c) Mirrored pathological slide, Masson's Trichrome staining magnification x 4, identifying the liver lobule with the centrilobular vein (arrowhead) and peripheral portal tracts (arrow) within the interlobular delineations (black lines). (d) Schematic representation of the primary liver lobule with the centrilobular vein (central blue dot) and peripheral portal venous tracts (arrow).

Figure S1. Radiologic-pathologic correlation of liver fibrosis (stage 2).

(a) Fat-suppressed T2-weighted MRI, with a spatial resolution of 75x75x200 μ m, showing the distorted architecture of the liver with the presence of fibrous portal bridges (arrows) and enlarged fibrous portal tracts (arrowheads). (b) Mirrored pathological slide, Masson's Trichrome staining, showing superimposable correlation of the fibrous portal bridges (arrows) and enlarged fibrous portal tracts (arrowheads).



Figure 1. Radiologic-pathologic correlation of normal liver.
(a) Fat-suppressed T2-weighted MRI, with a spatial resolution of 75x75x200μm, showing the homogeneous architecture of normal liver. (b) MRI, magnified image, depicting the anatomy of the primary liver lobule with its centrilobular vein (arrowhead) and peripheral portal venous tracts (arrow) within the interlobular delineations (star). (c) Mirrored pathological slide, Masson's Trichrome staining magnification x 4, identifying the liver lobule with the centrilobular vein (arrowhead) and peripheral portal tracts (arrow) within the interlobular delineations (black lines). (d) Schematic representation of the primary liver lobule with the centrilobular vein (central blue dot) and peripheral portal venous tracts (arrow).

443x426mm (236 x 236 DPI)

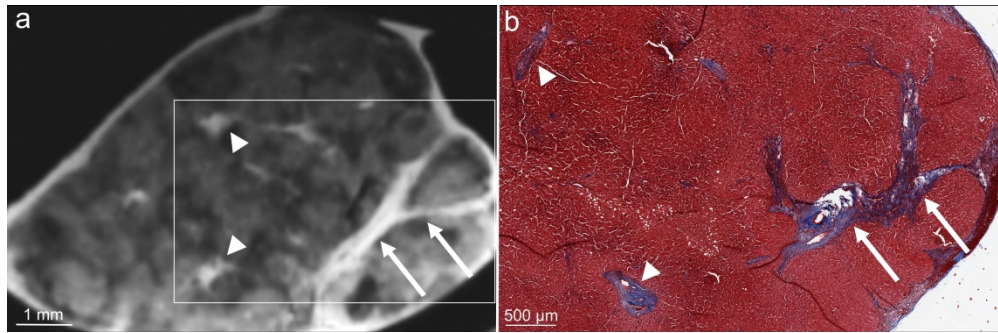

Figure S1. Radiologic-pathologic correlation of liver fibrosis (stage 2).
(a) Fat-suppressed T2-weighted MRI, with a spatial resolution of 75x75x200μm, showing the distorted architecture of the liver with the presence of fibrous portal bridges (arrows) and enlarged fibrous portal tracts (arrowheads). (b) Mirrored pathological slide, Masson's Trichrome staining, showing superimposable correlation of the fibrous portal bridges (arrows) and enlarged fibrous portal tracts (arrowheads).

753x246mm (236 x 236 DPI)

1 **Acknowledgement**

2 We thank Chrystelle Po (PhD, ICube UMR 7357, Université de Strasbourg/CNRS, Fédération de Médecine
3
4 Translationnelle de Strasbourg, France), Antonin Fattori (MD, Département de Pathologie, Hôpitaux
5
6 Universitaires de Strasbourg, France), Catherine Schuster (PhD, Université de Strasbourg, Inserm, Institut de
7
8 Recherche sur les Maladies Virales et Hépatiques UMR_S1110, Strasbourg, France), Thomas F. Baumert (MD
9
10 PhD, Université de Strasbourg, Inserm, Institut de Recherche sur les Maladies Virales et Hépatiques
11
12 UMR_S1110, Strasbourg, France), Benoit Gallix (MD PhD, Institut Hospitalo-Universitaire (IHU),
13
14 Strasbourg, France), Pr Patrick Pessaux (MD PhD, Département de Chirurgie Viscérale et Digestive, Pôle
15
16 Hépto-digestif, Nouvel Hôpital Civil, Hôpitaux Universitaires de Strasbourg (HUS), Strasbourg, France) for
17
18 their crucial contribution.
19
20
21
22
23
24
25
26
27
28
29
30
31
32
33
34
35
36
37
38
39
40
41
42
43
44
45
46
47
48
49
50
51
52
53
54
55
56
57
58
59
60