

The origin of pleasant sensations: Insight from direct electrical brain stimulation

Cécile Villard, Zoé Dary, Jacques Léonard, Samuel Medina Villalon, Romain Carron, Julia Makhalova, Stanislas Lagarde, Christophe Lopez, Fabrice Bartolomei

▶ To cite this version:

Cécile Villard, Zoé Dary, Jacques Léonard, Samuel Medina Villalon, Romain Carron, et al.. The origin of pleasant sensations: Insight from direct electrical brain stimulation. Cortex, 2023, 164, pp.1-10. 10.1016/j.cortex.2023.03.007 . hal-04088305

HAL Id: hal-04088305 https://hal.science/hal-04088305

Submitted on 4 May 2023

HAL is a multi-disciplinary open access archive for the deposit and dissemination of scientific research documents, whether they are published or not. The documents may come from teaching and research institutions in France or abroad, or from public or private research centers. L'archive ouverte pluridisciplinaire **HAL**, est destinée au dépôt et à la diffusion de documents scientifiques de niveau recherche, publiés ou non, émanant des établissements d'enseignement et de recherche français ou étrangers, des laboratoires publics ou privés.



Distributed under a Creative Commons Attribution 4.0 International License

ELSEVIER

Available online at www.sciencedirect.com

ScienceDirect



Journal homepage: www.elsevier.com/locate/cortex

Research Report

The origin of pleasant sensations: Insight from direct electrical brain stimulation



Cécile Villard ^a, Zoé Dary ^b, Jacques Léonard ^b, Samuel Medina Villalon ^{a,c}, Romain Carron ^d, Julia Makhalova ^{a,c}, Stanislas Lagarde ^{a,c}, Christophe Lopez ^b and Fabrice Bartolomei ^{a,c,*}

^a APHM, Timone Hospital, Epileptology Department, Marseille, France

^b Aix Marseille University, CNRS, LNC, FR3C, Marseille, France

^c Aix Marseille University, Inserm, INS, Inst Neurosci Syst, Marseille, France

^d APHM, Timone Hospital, Functional Neurosurgery Department, Marseille, France

ARTICLE INFO

Article history: Received 22 November 2022 Reviewed 21 February 2023 Revised 15 March 2023 Accepted 28 March 2023 Action editor Ryan Bogdan Published online 13 April 2023

Keywords: Brain stimulation Positive emotion Stereoelectroencephalography Amygdala Insula

ABSTRACT

Research into the neuroanatomical basis of emotions has resulted in a plethora of studies over the last twenty years. However, studies about positive emotions and pleasant sensations remain rare and their anatomical-functional bases are less understood than that of negative emotions. Pleasant sensations can be evoked by electrical brain stimulations (EBS) during stereotactic electroencephalography (SEEG) performed for pre-surgical exploration in patients with drug-resistant epilepsy. We conducted a retrospective analysis of 10 106 EBS performed in 329 patients implanted with SEEG in our epileptology department. We found that 13 EBS in 9 different patients evoked pleasant sensations (.60% of all responses). By contrast we collected 111 emotional responses of negative valence (i.e., 5.13% of all responses). EBS evoking pleasant sensations were applied at 50 Hz with an average intensity of $1.4 \pm .55$ mA (range .5–2 mA). Pleasant sensations were reported by nine patients of which three patients reporting pleasant sensations and a prominent role of the right cerebral hemisphere. Results show the preponderant role of the dorsal anterior insula and amygdala in the occurrence of pleasant sensations.

© 2023 The Authors. Published by Elsevier Ltd. This is an open access article under the CC BY license (http://creativecommons.org/licenses/by/4.0/).

* Corresponding author. Epileptology Department, Timone Hospital, 264 Rue Saint Pierre, 13005, Marseille.

E-mail addresses: cecile.villard18@gmail.com (C. Villard), zoe.dary@univ-amu.fr (Z. Dary), Jacques.leonard@univ-amu.fr (J. Léonard), Samuel.medina@ap-hm.fr (S. Medina Villalon), romain.carron@ap-hm.fr (R. Carron), julia.scholly@ap-hm.fr (J. Makhalova), stanislas. lagarde@ap-hm.fr (S. Lagarde), Christophe.Lopez@univ-amu.fr (C. Lopez), fabrice.bartolomei@ap-hm.fr (F. Bartolomei). https://doi.org/10.1016/j.cortex.2023.03.007

0010-9452/© 2023 The Authors. Published by Elsevier Ltd. This is an open access article under the CC BY license (http://creativecommo ns.org/licenses/by/4.0/).

Abbreviations: EBS, direct electrical brain stimulation; SEEG, stereoelectroencephalography; AI, anterior insula.

1. Introduction

Emotions are a major part of our psychic life and brain function. They can be defined by the triad of: (1) affect (conscious experience), (2) motor and behavioral adaptation and, (3) autonomic nervous system response (Hamann, 2001; Lang, 1995). Emotions with positive valence have an important impact on quality of life and well-being. They can improve cognitive and social capacities by facilitating decision making, problem solving, social interaction and creativity (Ashby et al., 1999; Carpenter et al., 2013; Fredrickson, 2004; GROSS, 2002)). The genesis and regulation of positive emotions have been mainly studied using functional MRI with different tasks evoking pleasant sensations, including sensory experiences (Koelsch & Skouras, 2014), viewing of images of loved ones (Bartels & Zeki, 2000; Nitschke et al., 2004) or other images or films (Brassen et al., 2011; Garavan et al., 2001; Kim & Hamann, 2007), recollection or imagination of pleasant situations (Matsunaga et al., 2016; Pelletier et al., 2003; Zotev et al., 2011) or social relationships (Scharnowski et al., 2020). Despite some variability depending on the paradigm used, these studies highlighted the implication of ventral, "emotional" corticosubcortical networks including the orbitofrontal cortex, the anterior cingulate cortex, the insula, the amygdala, as well as the caudate, the putamen, the globus pallidus and the brainstem.

The neural underpinnings of pleasant conscious sensations have also been studied using direct electrical brain stimulation (EBS) in the context of pre-surgical evaluation of patients with drug-resistant epilepsy using electrocorticography or stereotactic electroencephalography (SEEG). Brain explorations through EBS in awake patients offer several advantages. SEEG has better temporal resolution than functional MRI (Mercier et al., 2022) and targeted EBS allows to establish a direct causal "stimulation-clinical event" relationship. However, only few studies showed that EBS can evoke emotional sensations, reproducing usual ictal symptoms or more rarely sensations not encountered during seizures. Penfield and his collaborators were among pioneers in describing experiential and emotional phenomena in response to EBS during per-operative stimulations in patients (Penfield & Jasper, 1954). More recent studies on the effects of EBS on emotion have provided a functional brain map of the cortical regions involved (Drane et al., 2021; Gordon et al., 1996). In particular, the amygdala has repeatedly been involved in triggering emotional responses, which were mainly perceived as negative (Bujarski et al., 2022; Inman et al., 2020; Lanteaume et al., 2007). Other brain regions have been shown to produce emotional affects, such as other medial temporal regions (rhinal and temporal pole cortices) (Bartolomei et al., 2004; Meletti et al., 2006; Smith et al., 2006a) and the insula (Bartolomei et al., 2019; Mazzola et al., 2019). However, studies on positive emotions triggered by EBS remain very sparse when compared to stimulation-based studies of brain areas involved in other cognitive and emotional functions (Drane et al., 2021) and we are lacking causal evidence of brain network implications in pleasant sensations.

The aim of the present study was to identify the brain areas underlying conscious perception of pleasant sensations using direct EBS in a large, unselected cohort of patients with epilepsy. For this purpose, we retrospectively analyzed the effects of all EBS performed during SEEG in our department over the past twenty years.

2. Materials and methods

We report how we determined our sample size, all data exclusions, all inclusion/exclusion criteria, whether inclusion/ exclusion criteria were established prior to data analysis, all manipulations, and all measures in the study.

2.1. Patients

The analysis of clinical responses to EBS was performed from a database established on EBS collected from 329 consecutive patients (167 females, 162 males; mean age: 24.9 ± 13.38 years) who underwent SEEG for pre-surgical evaluation of drugresistant epilepsy between August 2000 and September 2020 in the Epileptology Unit–Clinical Neurophysiology Department of the Timone University Hospital in Marseille, France. The left cerebral hemisphere was explored in 254 patients (6.93 \pm 4.44 electrodes per patient) and the right cerebral hemisphere was explored in 269 patients (7.14 \pm 4.52 electrodes per patient).

This study was approved by the local ethics committee (the institutional review board of the Assistance Publique Hopitaux de Marseille, C3BHV2), and informed written consent was obtained from all patients. Three patients of the present series have been reported in two publications about ecstatic feelings during anterior insula stimulation (Bartolomei et al., 2019; Picard et al., 2013).

2.2. SEEG

SEEG was performed using intracerebral multi-contact electrodes (Dixi Medical or Alcis), which had 10, 15, or 18 contacts with a length of 2 mm, a diameter of .8 mm, and a spacing of 1.5 mm. Electrodes were placed stereotactically using the Talairach technique for older implantations, or with the aid of the ROSATM robotic surgical assistant for implantations performed after 2016 (Contento et al., 2021). SEEG was recorded with a 128- or 256-channel Natus system depending on the year of recording, sampled at 256, 512, or 1024 Hz, and recorded on a hard drive (16 bits/sample) without digital filters. Two computer filters were applied during data acquisition: a highpass filter (cutoff frequency = .16 Hz at 3 dB), and an antialiasing low-pass filter (cutoff frequency = 97 Hz for a 256 Hz sampling rate, 170 Hz for a 512 Hz sampling rate, 340 Hz for a 1024 Hz sampling rate). The implantation scheme of electrodes was determined in a multidisciplinary meeting in the presence of neurologists specialized in epileptology as well as neurosurgeons. Electrodes number and their implantation sites were established in relation to the suspected epileptogenic zone on the basis of clinical examination, semiology of usual seizures, morphological and functional

imaging data (cerebral MRI, PET scan), neuropsychological tests and scalp video-EEG recorded previously.

2.3. Identifying contacts of interest

The electrode contacts which stimulation induced pleasant sensations were localized on the patient's MRI using a coregistration process based on the automatic SEEG electrode localization, segmentation and reconstruction GUI GARDEL (Medina Villalon et al., 2018) (freely available at https://meg. univ-amu.fr/wiki/GARDEL:presentation). First, а coregistration of the preoperative MRI on the postimplantation CT-scan including images of the electrodes was performed. Then, the co-registered MRI was segmented in order to extract the white matter, the grey matter and the cerebrospinal fluid. Following steps comprised automated localization of each electrode and the associated contacts and their labeling as belonging to the gray matter, white matter or the cerebrospinal fluid. Finally, the reconstruction and labeling of each contact was verified visually on MRI by expert clinicians. For older SEEG, where post-implantation CT scan was not available, electrodes were manually reconstructed from MRI post-implantation followed by automatic labeling and visual verification as previously mentioned.

2.4. Electrical brain stimulation

EBS were performed while patients were lying in bed and instructed to keep their eyes open and relax. A currentregulated neurostimulator designed for diagnostic purposes delivered EBS according to routine procedures used in our department and according to French guidelines on SEEG (Isnard et al., 2018). Square current pulses were applied between two adjacent contacts at 50 Hz, with a pulse duration of 1 ms and a train duration of 3-5 s. These parameters were used to avoid tissue damage (charge density per square pulse <55 mC/cm²). The stimulus intensity was increased from .3 mA by .2 mA increments, until sensation or after-discharge was evoked, and up to a maximum of 3 mA. Due to the clinical purpose of EBS, a stimulation evoking a response was usually not repeated to assess the reproducibility of the response with the same stimulation parameters. However, for two patients the same electrode contacts where a positive sensation was evoked were stimulated twice at different intensities, showing reproducible responses (Table 1).

2.5. Data collection and assessment

Subjective reports and behavioral responses to cortical EBS in 329 epilepsy patients were recorded with video-SEEG. They were carefully analyzed and entered into an Excel database.

A total of 10 106 EBS using 50 Hz electrical stimulation (train duration: 3–5 s) were collected. After each stimulation, the patients were systematically asked to express the sensations and symptoms that may have been evoked by that stimulation. The effects on the EEG (after-discharge) as well as the clinical effects were routinely collected and systematically documented in dedicated notebooks, and the video-EEGs of positive responses were stored. For the present study, all the reported emotional responses of positive valence (feelings of

happiness, well-being, joy, pleasant sensation of any intensity) were systematically retained and verified on the video-EEG by two expert clinicians (CV and FB). The patient's baseline emotional status was estimated from the video-EEG immediately preceding each selected stimulation and the patient's status regarding psychiatric co-morbidities was verified from the medical records. No analysis code was used in this study.

No part of the study procedures or analysis plans was preregistered prior to the research being conducted.

3. Results

3.1. Frequency and phenomenology of pleasant sensations evoked by EBS

Of the 10 106 EBS performed in our department between August 2000 and September 2020 in 329 patients, 2 165 evoked one or several responses or sensations, 1 286 during stimulation of the right cerebral hemisphere and 879 during stimulation of the left hemisphere. A pleasant sensation was reported during only 13 of these stimulations (i.e., .60% of all responses) in nine patients (i.e., 2.74% of the sample), making it a very rare experiential phenomenon evoked by EBS. By contrast, 111 emotional responses of negative valence (i.e., 5.13% of all responses) were observed in the same cohort of patients in 50 patients (i.e., 15.2% of the sample).

Among the nine patients (P1 to P9) who reported pleasant sensations, three (P4, P6 and P8) showed responses to several EBS (Table 1). Regarding the experienced phenomena, a pleasant sensation was reported by six patients, well-being by six patients, positive emotion or joy was reported by two patients and bliss by one patient. These positive sensations were accompanied by sensations of floating (three patients), warmth (one patient) or shivering (one patient). Of note, patient P5 presented a change in emotional valence of his semiology during the same stimulation, starting with a pleasant floating sensation and well-being followed by an unpleasant sensation of anxiety.

The reproducibility of the responses was not systematically assessed because EBS was delivered only for clinical. However, for patient P2 two EBS of the same electrode contacts (CC2–3) successively at 1.6 and 2 mA evoked the same feeling of well-being; for patient P6, two stimulations of the same bipolar contacts (OF1–2) successively at 1.3 and 1.6 mA, evoked the same pleasant sensation (Table 1). In conclusion, in two patients where the same electrode contacts were stimulates twice, the responses were reproducible.

3.2. Patients' characteristics

We found a male predominance among the patients reporting pleasant sensations (one 1 female, eight 8 males; sex ratio: .13), although the sex ratio was close to 1 in the whole cohort (167 females, 162 males; sex ratio: 1.03). This is in contrast with the female predominance for emotional responses of negative valence in the same cohort of patients (31 females, 19 males; sex ratio: 1.63). There was a significant effect of sex on the valence of the emotional response evoked by EBS

| Patient (sex) | Age (years) | Subjective seizure semiology | MRI | Epileptogenic zone | Electrodes nb (right/left) | Stimulation site | Intensity (mA) | Induced clinical response | After- discharge |
|------------------|----------------|--|--|---|-------------------------------|------------------|-------------------|--|---------------------|
| P1 (M) | 31 | Chest tightness | Left amygdala& hippocampus hypersignal | Undetermined (no seizures recorded) | 17 (15/2) | Left AI | 2.0 | Pleasant warm sensation in the body, well-being | no |
| P2 (M) | 35 | Well-being, euphoria, floating | Right temporal FCD | Right temporal lateral | 17 (14/3) | Right ACC | 1.6 & 2.0 | Feeling of well-being | no |
| P3 (M) | 41 | Visual illusion, well-being | Normal | Right mesial temporal | 10 (10/0) | Right amygdala | .5 | Pleasant sensation | no |
| P4 (M) | 24 | Well-being, numbness of | Normal | Right temporal | 10 (10/0) | Right TP | 1.0 | Feeling of well-being | no |
| | | the left hemibody, auditory illusion | | mesio-lateral | | Right amygdala | .5 | Feeling of well-being | yes |
| P5 (M) | 18 | Well-being, reminiscence of memory, auditory illusion, déjà-vu | Left mesial temporal hypersignal | Left mesial temporal and insula | 11 (0/11) | Left AI | 2.0 | Pleasant floating, well-being followed by anxiety and lipothymia | yes |
| P6 (F) | 23 | Pleasant epigastric sensation, floating, space | Normal | Right mesial temporal and | 10 (10/0) | Right AI | 1.3 & 1.6 | Pleasant floating, well- being, pleasant shivering | no |
| | | distortion, auditory hallucination | | insula | | Right amygdala | 1.0 | Pleasant epigastric sensation | yes |
| P7 (M) | 24 | Modification of temperature perception | Left temporal Ganglioglioma | Left mesial temporal | 12 (1/11) | Left amygdala | 1.0 | Joy, pleasant sensation | yes |
| P8 (M) | 45 | Well-being, bliss, floating, | Normal | Right mesial | 16 (13/3) | Left AI | 2.0 | Bliss | yes |
| | | pleasant sensation, chest tingling | | temporal | | Right AI | 2.0 | Positive emotion, well- being | yes |
| | | - | | | | Right amygdala | 1.0 | Positive emotion, well- being | yes |
| P9 (M) | 40 | Positive emotion, bliss, tachycardia | Right fronto- opercular lesion | Right prefrontal | 12 (11/1) | Right AI | 1.6 | Pleasant sensation, floating | no |

Table 1 – Table showing the features of the patients who had pleasant sensations during electrical 50 Hz (3–5 s) brain stimulations.

($\chi 2 = 7.96$; P = .005). The mean age of these patients reporting pleasant sensations was 31.2 ± 9.5 years.

Five out of nine patients had abnormal brain MRI. The epileptogenic zone was mainly located in the right hemisphere (six patients). The epileptogenic zone defined by SEEG included the mesial temporal regions in six patients. The epileptogenic zone was limited to these regions in three cases, extended to the temporal lateral in one case, and extended to the insula in two cases. The epileptogenic zone was temporal lateral in one case, prefrontal in one and remained undetermined in another case. Of note, seven out of nine patients also reported pleasant sensations during their usual seizures. However, no one patient had a history of mood disorder or any other psychiatric comorbidity.

3.3. EBS characteristics and anatomical location

EBS evoking pleasant sensations were applied at 50 Hz with an average intensity of $1.4 \pm .55$ mA (range .5-2 mA). Among the twelve EBS that induced positive emotional responses in 9 participants, seven induced an after-discharge. Electrode contacts where a pleasant sensation could be evoked were mostly located in the anterior insula (AI, a total of six stimulation; right AI: n = 3, left AI: n = 3) and in the amygdala (five stimulation; right amygdala: n = 4, left amygdala: n = 1) (Fig. 1). One stimulation of the right anterior cingulate cortex and another of the right temporal pole also induced a feeling of well-being (Table 1). Overall, most EBS that evoked pleasant sensations were applied to the right cerebral hemisphere (n = 9), whereas only four were applied to the left hemisphere. In two patients (P4 and P8), the same sensation could be elicited from two different brain structures, i.e., a feeling of wellbeing by EBS in the right temporal pole and the amygdala (P4) and a positive emotion and well-being by EBS in the right AI and the amygdala (P8). Interestingly, patient P8 also reported bliss induced by the simulation of the left AI. All but one of the positive stimulations were performed outside the MRI-visible

lesion. In two patients, the stimulation site was located outside the epileptogenic zone (anterior cingulate and anterior insula).

4. Discussion

To our knowledge, our study is the first to focus specifically on the generation of pleasant sensations, in the broad meaning of the term, from a large collection of EBS obtained during SEEG recordings (10 106 stimulations in 329 patients). We found that pleasant sensations were exceptional events during EBS, much rarer than negative sensations, as we observed only 13 positives sensations (.55%, versus 5.13% for negative feelings). This is possibly a particularity of the mammalian brain, which is more likely to generate negative emotions for rapid adaptive reactions favoring survival of species, e.g. when facing a danger (Phan et al., 2002). Another explanation lies in the largely subcortical and brainstem location of reward networks (Liu et al., 2011; Wise, 2002) when compared to the focus of EBS on cortical structures during SEEG for presurgical evaluation of epilepsy (see limitations).

4.1. Amygdala and anterior insula: two core regions for pleasant sensations

Our results identified two brain regions more frequently involved in pleasant sensations: the anterior insula (AI) and the amygdala. The AI is the source of heterogeneous clinical manifestations when it is involved in seizure or stimulated electrically as it can evoke gustatory, olfactory, auditory, somatosensitive, vestibular, viscerosensitive, visceromotor, experiential or emotional sensations (Mazzola et al., 2006, 2014, 2017, 2019). Functional neuroimaging highlighted the role played by the insula in the integration of information from our environment and the genesis of adapted emotions, showing the notable role of the AI (Kurth et al., 2010). Our data

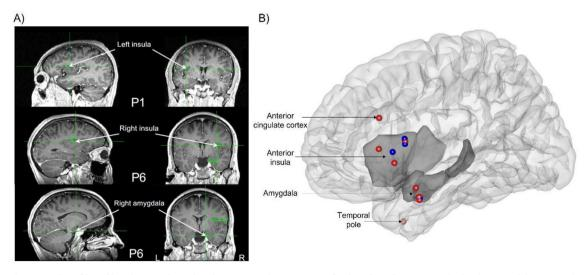

Fig. 1 – A) Example of localization and projection on patient's MRI of stimulated contacts inducing positive emotional sensations in some patients (GARDEL software. B) EBS sites are summarized by projection on the right hemisphere of the 3D mesh of the MNI normalized brain appended with meshes of amygdala and insula for better visualization. Colours indicate the lateralization these sites (blue = left side, red = right side).

are congruent with previous EBS studies showing the involvement of AI in pleasant emotions and particularly ecstatic sensations (Bartolomei et al., 2019; Nencha et al., 2022a; Ostrowsky et al., 2000). Gschwind and Picard (2016), in a meta-analysis of ecstatic aura, defined ecstatic sensations as the association of "intense positive emotion (bliss)", "improved physical well-being", "increased self-awareness or increased perception of the external world (clarity)". According to a recent neurocognitive theory, the brain would operate on a prediction model (Clark, 2013), comparing real internal and external stimuli with reference theoretical patterns. The insula would be the key structure for processing the internal states of the body through interoceptive signals. Disruption of the predictive role of AI has been proposed as an explanation of the ecstatic auras (Picard et al., 2021). Recently a feeling of time dilation with a sense of pleasant eternity has been reported during AI stimulation (Sheikh et al., 2022).

The role of amygdala in generating negative emotions, especially fear, is well known both from animal and human studies (Davis & Whalen, 2001; LeDoux, 2003). However, the amygdala has also been involved in brain circuits related to happiness and pleasant sensations (Garavan et al., 2001; Hamann & Mao, 2002; Lanteaume et al., 2007; Sabatinelli et al., 2011). Animal studies showed that amygdala neurons respond to conditioning stimuli that have been associated with either appetitive or aversive outcomes (reviewed in Fernando et al., 2013). The activation of the amygdala in response to pleasant stimuli is suggested by human fMRI studies, notably when observing a pleasant image, face, word or scene (Garavan et al., 2001; Hamann & Mao, 2002; Sabatinelli et al., 2011), or during mental imagery of pleasant situations (Costa et al., 2010). On the other hand, only few publications reported pleasant sensations during EBS in the amygdala (see (Guillory & Bujarski, 2014) for review). Lanteaume et al. (2007) reported sensations of "joy" or "happiness" during left amygdala stimulation in a minority of patients, as most EBS resulted in negative sensations. This study quantified subjective responses using a basic emotion scale (Izard scale). A more recent study found that only one out of 150 amygdala stimulation resulted in a subjective feeling of joy (Inman et al., 2020).

Our study also shows that the anterior cingulate gyrus and the temporal pole may also contribute to pleasant sensations. These observations are consistent with some data from EBS of the temporal pole. Analyzing the semiological aspects of temporal pole stimulation, Ostrowsky et al. (2000) reported a sensation of happiness in 4 out of 150 temporal pole stimulation. Meletti et al. (2006) also described a pleasant and relaxing sensation during EBS in the temporal pole. Similarly, experiments involving recollection of positive autobiographical memories and positive emotions revealed the activation of hippocampus and temporo-polar regions (Markowitsch et al., 2003; Zotev et al., 2011)Concerning the anterior cingulate gyrus, in his work on the lateralization of affect, Smith et al. (2006a) described an euphoric sensation after its stimulation. Some functional imaging studies highlighted also the role of the anterior cingulate gyrus in the emotional mechanisms of happiness. Studies reported that when participants were asked to recall and attempt to re-experience and reenact intense personal emotional episodes, there was an activation of the right insula, right somatosensory cortex,

bilateral anterior cingulate cortex and right posterior cingulate cortex (Damasio et al., 2000; Suardi, Sotgiu, Costa, Cauda, & Rusconi, 2016).

While our study highlights the predominant role in the conscious expression of positive affect of the AI and amygdala, these structures are likely embedded in a network of neural structures and probably do not act in isolation. There is evidence that direct high-frequency EBS activates a network of regions depending on the stimulation site and the effect produced (Bartolomei et al., 2019; Perrone-Bertolotti et al., 2020). As such, a recent study on a manic state induced by EBS of the right lateral prefrontal cortex demonstrated significant increase of functional coupling between the right hemispheric limbic nodes, the temporal pole and the claustrum (Scholly et al., 2022). There is evidence that the genesis of emotions requires the interaction between several brain networks, widely distributed, although none of them seems to be specific to the "emotion function" (Morawetz et al., 2020; Pessoa, 2018). Among these networks, the "salience network", which has been widely studied, would be involved in a larger scale network leading to the generation of emotions. The salience network involves, among others, connections between the anterior cingulate gyrus, the AI, the amygdala and the hypothalamus (Kober et al., 2008; Lindquist, Satpute, Wager, Weber, & Barrett, 2016; Pessoa, 2018). The relative contribution of each of these regions in positive emotion networks remains to be determined.

A network of brain areas underpinning the experience of positive emotions and pleasant sensations could explain why, in two patients, stimulating different structures evoked the same sensations, with for patient P4, stimulation of the right amygdala and temporal pole evoking a feeling of well-being and for patient P8, stimulation of the right amygdala and AI evoking a feeling of well-being and positive emotion. The dense bidirectional connections between the anterior ventral part of the insula and the amygdala (Jakab et al., 2012; Mesulam & Mufson, 1982) and between the AI and the anterior cingulate gyrus (Ghaziri et al., 2017) can account for similar sensations evoked by EBS in distant areas within the same functional network.

4.2. Effect of hemispheric laterality and sex

Our study revealed a right-sided predominance of pleasant sensations. A right-side predominance of negative emotional valence induction for right side stimulations has been reported in previous EBS studies (review in (Guillory & Bujarski, 2014)). A left lateralization of positive emotion during amygdala stimulation has been previously suggested (Lanteaume et al., 2007). This apparent contradiction could be linked to the underrepresentation in the previous studies of the anterior insula stimulation which is the prominent site in our experience for pleasant evoked sensations. Smith et al. (2006b) also reported dysphoric responses primarily during right stimulation, but no lateralization for pleasant emotional responses. No clear lateralization effect was found as a function of emotional valence in amygdala activation in a large neuroimaging meta-analysis (Baas et al., 2004).

There was a predominance of pleasant sensations in men in our study. No previous study using EBS has reported such a predominance of positive emotions, which could be related to the small number of patients in most EBS studies when compared to the large sample investigated here. However, regarding negative emotions <u>Meletti et al.</u> (2006) reported that the feeling of fear occurred significantly more in women than in men.

Data in the literature on gender differences in emotion are often inconsistent (Brody & Hall, 2000; Wester et al., 2002). There is evidence, primarily from self-report data, that women experience emotions with greater intensity than men (Whittle et al., 2011). Women have been found to be more reactive to emotional stimuli, and particularly to unpleasant, threatening, or traumatic stimuli. Research has also suggested that gender differences in self-report are greater for negative emotions such as fear and jealousy, and some neuroimaging studies support greater brain activation in women for negative stimuli (review in (Whittle et al., 2011)). There is also evidence that males may be physiologically more reactive to certain pleasurable stimuli, particularly erotic ones (Allen et al., 2007). A study reported that males exhibited greater activity than females in the frontal lobe and amygdala during exposure to photo stimuli with positive valence (Wrase et al., 2003).

Further studies are needed to better define the effects of these two factors in the genesis of pleasant sensations.

4.3. Limitations of the study

The first limitation of our study is its retrospective nature. Responses were systematically collected, but subjective reports may not have been exhaustive. Patients may have described their symptoms in a simplified way because of difficulties in expressing their feelings (Cirignotta et al., 1980). Moreover, how to perceive and express these sensations may depend on education, culture, information given to the patients, context of occurrence, the patients ability to introspection, their vocabulary and therefore vary between patients but also within the same patient (Williams, 1956). To overcome these difficulties, quantification by selfadministered questionnaires (Lanteaume et al., 2007) is interesting but was not carried out in the majority of patients in the study. Prospective studies using standardized questionnaires will be particularly useful, especially if coupled with objective measures of the autonomic response, such as the electrodermal response (Inman et al., 2020; Lanteaume et al., 2007).

The second limitation is related to the spatial sampling of SEEG as it has been estimated that about 10 000 electrode contacts would be necessary to explore the brain volume covered by functional MRI (Lachaux et al., 2003). This limitation is partially counterbalanced by the large cohort of patients included and the large number of EBS considered in our analysis (the highest in the literature to date) that allow a large spatial sampling. In addition, the included patients cover a large temporal period with variations in the number of implanted electrodes and implanted sites. Insular implantations with orthogonal and especially oblique electrodes became more common from 2010 in our center. We can also note that, for feasibility and safety reasons, some regions cannot be explored, in particular the brainstem whose role in emotional processing is important (Venkatraman et al., 2017).

Third, SEEG was performed in patients with epilepsy, and seven of them reported positive sensations belonging to the subjective symptoms of their usual seizures. Moreover, the stimulated sites were part of the epileptogenic zone in 8 out of 13 cases. Indeed, the organization of brain networks and the excitability of the brain of patients with epilepsy may be different from a non-epileptic subject. Nevertheless, direct brain stimulation in the history of neuroscience has allowed progress in the knowledge of the role of certain regions in subjective phenomena generated by the human brain, such as psychosensory or emotional phenomena (reviewed (Trébuchon & Chauvel, 2016). Moreover, these phenomena can be obtained outside the usual clinical semiology of the patients (patients P1 and P7 in the present study) (Nencha et al., 2022b).

5. Conclusions

This study is the largest to date collecting positive emotional responses evoked by EBS. This study confirms that these are rare manifestations and mainly evoked by the stimulation of the amygdala or/and the anterior insula.

CRediT author statement

Cecile Villard: Investigation (data collection and analysis), writing original draft; Zoé Dary: Investigation (data collection and analysis), reviewing and editing draft; Jacques Léonard: Investigation (data collection); Samuel Medina Villalon: Data curation, Software development, visualization/data presentation; Romain Carron: investigation, reviewing and editing draft; Julia Makhalova: investigation, reviewing and editing draft; Stanislas Lagarde: investigation, reviewing and editing draft; Christophe Lopez: Conceptualization, Methodology, reviewing and editing, funding acquisition; Fabrice Bartolomei: Conceptualization, Methodology, supervision of the study, funding acquisition.

Data availability

Coregistration process (MRI/CT scan with electrode) is based on the automatic SEEG electrode localization, segmentation and reconstruction GUI GARDEL freely available at https:// meg.univ-amu.fr/wiki/GARDEL:presentation. The participant data cannot be placed in an open archive because it is not permitted under the study's institutional review board of the Assistance Publique Hopitaux de Marseille due to the sensitive nature of patients' data. Qualified researchers wishing to access the data should contact the corresponding author (FB). Data may be shared after a data sharing agreement has been signed and approved by the institutional review board of the Assistance Publique Hopitaux de Marseille.

Acknowledgements

This work was supported by the ANR VESTISELF project, grant ANR-19-CE37-0027 of the French Agence Nationale de la Recherche to CL and FB.

REFERENCES

- Allen, M., Emmers-Sommer, T. M., D'Alessio, D., Timmerman, L., Hanzal, A., & Korus, J. (2007). The connection between the physiological and psychological reactions to sexually explicit materials: A literature summary using meta-analysis. *Communication Monographs*, 74(4), 541–560. https://doi.org/ 10.1080/03637750701578648
- Ashby, F. G., Isen, A. M., & Turken, A. U. (1999). A neuropsychological theory of positive affect and its influence on cognition. Psychological Review, 106(3), 529–550. https:// doi.org/10.1037/0033-295X.106.3.529
- Baas, D., Aleman, A., & Kahn, R. S. (2004). Lateralization of amygdala activation: A systematic review of functional neuroimaging studies. Brain Research Reviews, 45(2), 96–103. https://doi.org/10.1016/j.brainresrev.2004.02.004
- Bartels, A., & Zeki, S. (2000). The neural basis of romantic love. Neuroreport, 11(17), 3829–3834. https://doi.org/10.1097/ 00001756-200011270-00046
- Bartolomei, F., Barbeau, E., Gavaret, M., Guye, M., McGonigal, A., Regis, J., & Chauvel, P. (2004). Cortical stimulation study of the role of rhinal cortex in deja vu and reminiscence of memories. *Neurology*, 63(5), 858–864. https://doi.org/10.1212/ 01.WNL.0000137037.56916.3F
- Bartolomei, F., Lagarde, S., Scavarda, D., Carron, R., Bénar, C. G., & Picard, F. (2019). The role of the dorsal anterior insula in ecstatic sensation revealed by direct electrical brain stimulation. Brain Stimulation, 12(5), 1121–1126. https:// doi.org/10.1016/j.brs.2019.06.005
- Brassen, S., Gamer, M., & Büchel, C. (2011). Anterior cingulate activation is related to a positivity bias and emotional stability in successful aging. *Biological Psychiatry*, 70(2), 131–137. https:// doi.org/10.1016/j.biopsych.2010.10.013
- Brody, L., & Hall, J. (2000). Gender, emotion, and expression. In M.'H.-J. J. 'Lewis (Ed.), Handbook of emotions (pp. 338–349). Guilford Press.
- Bujarski, K. A., Song, Y., Xie, T., Leeds, Z., Kolankiewicz, S. I., Wozniak, G. H., Guillory, S., Aronson, J. P., Chang, L., & Jobst, B. C. (2022). Modulation of emotion perception via amygdala stimulation in humans. *The Florida Nurse*, 15. https:// doi.org/10.3389/fnins.2021.795318
- Carpenter, S. M., Peters, E., Västfjäll, D., & Isen, A. M. (2013). Positive feelings facilitate working memory and complex decision making among older adults. Cognition & Emotion, 27(1), 184–192. https://doi.org/10.1080/ 02699931.2012.698251
- Cirignotta, F., Todesco, C.v., & Lugaresi, E. (1980). Temporal lobe epilepsy with ecstatic seizures (So-Called dostoevsky epilepsy). Epilepsia, 21(6), 705–710. https://doi.org/10.1111/ j.1528-1157.1980.tb04324.x
- Clark, A. (2013). Whatever next? Predictive brains, situated agents, and the future of cognitive science. The Behavioral and Brain Sciences, 36(3), 181–204. https://doi.org/10.1017/S0140525X12000477
- Contento, M., Pizzo, F., López-Madrona, V. J., Lagarde, S., Makhalova, J., Trébuchon, A., Medina Villalon, S., Giusiano, B., Scavarda, D., Carron, R., Roehri, N., Bénar, C., & Bartolomei, F. (2021). Changes in epileptogenicity biomarkers after

stereotactic thermocoagulation. Epilepsia, 62(9), 2048–2059. https://doi.org/10.1111/epi.16989

- Costa, V. D., Lang, P. J., Sabatinelli, D., Versace, F., & Bradley, M. M. (2010). Emotional imagery: Assessing pleasure and arousal in the brain's reward circuitry. *Human Brain Mapping*, 31(9), 1446–1457. https://doi.org/10.1002/hbm.20948
- Damasio, A. R., Grabowski, T. J., Bechara, A., Damasio, H., Ponto, L. L. B., Parvizi, J., & Hichwa, R. D. (2000). Subcortical and cortical brain activity during the feeling of self-generated emotions. *Nature Neuroscience*, 3(10), 1049–1056. https://doi. org/10.1038/79871.
- Davis, M., & Whalen, P. J. (2001). The amygdala: Vigilance and emotion. Molecular Psychiatry, 6(1), 13–34. https://doi.org/ 10.1038/sj.mp.4000812
- Drane, D. L., Pedersen, N. P., Sabsevitz, D. S., Block, C., Dickey, A. S., Alwaki, A., & Kheder, A. (2021). Cognitive and emotional mapping with SEEG. The Florida Nurse, 12. https:// doi.org/10.3389/fneur.2021.627981
- Fernando, A. B. P., Murray, J. E., & Milton, A. L. (2013). The amygdala: Securing pleasure and avoiding pain. Frontiers in Behavioral Neuroscience, 7. https://doi.org/10.3389/ fnbeh.2013.00190
- Fredrickson, B. L. (2004). The broaden—and—build theory of positive emotions. Philosophical Transactions of the Royal Society of London. Series B: Biological Sciences, 359(1449), 1367–1377. https://doi.org/10.1098/rstb.2004.1512
- Garavan, H., Pendergrass, J. C., Ross, T. J., Stein, E. A., & Risinger, R. C. (2001). Amygdala response to both positively and negatively valenced stimuli. *Neuroreport*, 12(12), 2779–2783. https://doi.org/10.1097/00001756-200108280-00036
- Ghaziri, J., Tucholka, A., Girard, G., Houde, J.-C., Boucher, O.,
 Gilbert, G., Descoteaux, M., Lippé, S., Rainville, P., &
 Nguyen, D. K. (2017). The corticocortical structural
 connectivity of the human insula. *Cerebral Cortex*, 27(2),
 1216–1228. https://doi.org/10.1093/cercor/bhv308
- Gordon, B., Hart, J., Lesser, R. P., & Arroyo, S. (1996). Chapter 37 Mapping cerebral sites for emotion and emotional expression with direct cortical electrical stimulation and seizure discharges, 617–622 https://doi.org/10.1016/S0079-6123(08) 61891-9.
- Gross, J. J. (2002). Emotion regulation: Affective, cognitive, and social consequences. Psychophysiology, 39(3). https://doi.org/ 10.1017/S0048577201393198. S0048577201393198.
- Gschwind, M., & Picard, F. (2016). Ecstatic epileptic seizures: A glimpse into the multiple roles of the insula. Frontiers in Behavioral Neuroscience, 10. https://doi.org/10.3389/fnbeh.2016.00021
- Guillory, S. A., & Bujarski, K. A. (2014). Exploring emotions using invasive methods: Review of 60 years of human intracranial electrophysiology. [Social Cognitive and Affective Neuroscience Electronic Resource], 9(12), 1880–1889. https://doi.org/10.1093/ scan/nsu002
- Hamann, S. (2001). Cognitive and neural mechanisms of emotional memory. Trends in Cognitive Sciences, 5(9), 394–400. https://doi.org/10.1016/S1364-6613(00)01707-1
- Hamann, S., & Mao, H. (2002). Positive and negative emotional verbal stimuli elicit activity in the left amygdala. *Neuroreport*, 13(1), 15–19. https://doi.org/10.1097/00001756-200201210-00008
- Inman, C. S., Bijanki, K. R., Bass, D. I., Gross, R. E., Hamann, S., & Willie, J. T. (2020). Human amygdala stimulation effects on emotion physiology and emotional experience. *Neuropsychologia*, 145. https://doi.org/10.1016/ j.neuropsychologia.2018.03.019
- Isnard, J., Taussig, D., Bartolomei, F., Bourdillon, P., Catenoix, H., Chassoux, F., Chipaux, M., Clémenceau, S., Colnat-Coulbois, S., Denuelle, M., Derrey, S., Devaux, B., Dorfmüller, G., Gilard, V., Guenot, M., Job-Chapron, A. S.,

Landré, E., Lebas, A., Maillard, L., ... Sauleau, P. (2018). French guidelines on stereoelectroencephalography (SEEG). *Neurophysiologie Clinique*, 48(1), 5–13. https://doi.org/10.1016/ j.neucli.2017.11.005. Elsevier Masson SAS.

- Jakab, A., Molnár, P. P., Bogner, P., Béres, M., & Berényi, E. L. (2012). Connectivity-based parcellation reveals interhemispheric differences in the insula. Brain Topography, 25(3), 264–271. https://doi.org/10.1007/s10548-011-0205-y
- Kim, S. H., & Hamann, S. (2007). Neural correlates of positive and negative emotion regulation. *Journal of Cognitive Neuroscience*, 19(5), 776–798. https://doi.org/10.1162/jocn.2007.19.5.776
- Kober, H., Barrett, L. F., Joseph, J., Bliss-Moreau, E., Lindquist, K., & Wager, T. D. (2008). Functional grouping and cortical–subcortical interactions in emotion: A meta-analysis of neuroimaging studies. *NeuroImage*, 42(2), 998–1031. https:// doi.org/10.1016/j.neuroimage.2008.03.059.
- Koelsch, S., & Skouras, S. (2014). Functional centrality of amygdala, striatum and hypothalamus in a "small-world" network underlying joy: An fMRI study with music. *Human Brain Mapping*, 35(7), 3485–3498. https://doi.org/10.1002/ hbm.22416
- Kurth, F., Zilles, K., Fox, P. T., Laird, A. R., & Eickhoff, S. B. (2010). A link between the systems: Functional differentiation and integration within the human insula revealed by metaanalysis. Brain Structure & Function, 214(5–6), 519–534. https:// doi.org/10.1007/s00429-010-0255-z
- Lachaux, J. P., Rudrauf, D., & Kahane, P. (2003). Intracranial EEG and human brain mapping. *Journal of Physiology Paris*, 97(4–6), 613–628. https://doi.org/10.1016/j.jphysparis.2004.01.018
- Lang, P. J. (1995). The emotion probe: Studies of motivation and attention. American Psychologist, 50(5), 372–385. https://doi.org/ 10.1037/0003-066X.50.5.372
- Lanteaume, L., Khalfa, S., Régis, J., Marquis, P., Chauvel, P., & Bartolomei, F. (2007). Emotion induction after direct intracerebral stimulations of human amygdala. *Cerebral Cortex*, 17(6), 1307–1313. https://doi.org/10.1093/cercor/bhl041
- LeDoux, J. (2003). The emotional brain, fear, and the amygdala. Cellular and Molecular Neurobiology, 23(4–5), 727–738. https:// doi.org/10.1023/a:1025048802629
- Lindquist, K. A., Satpute, A. B., Wager, T. D., Weber, J., & Barrett, L. F. (2016). The Brain Basis of Positive and Negative Affect: Evidence from a Meta-Analysis of the Human Neuroimaging Literature. *Cerebral Cortex*, 26(5), 1910–1922. https://doi.org/10.1093/cercor/bhv001.
- Liu, X., Hairston, J., Schrier, M., & Fan, J. (2011). Common and distinct networks underlying reward valence and processing stages: A meta-analysis of functional neuroimaging studies. *Neuroscience and Biobehavioral Reviews*, 35(5), 1219–1236. https://doi.org/10.1016/j.neubiorev.2010.12.012
- Markowitsch, H., Vandekerckhove, M., Lanfermann, H., & Russ, M. (2003). Engagement of lateral and medial prefrontal areas in the ecphory of sad and happy autobiographical memories. Cortex, 39(4–5), 643–665. https://doi.org/10.1016/ S0010-9452(08)70858-X
- Matsunaga, M., Kawamichi, H., Koike, T., Yoshihara, K., Yoshida, Y., Takahashi, H. K., Nakagawa, E., & Sadato, N. (2016). Structural and functional associations of the rostral anterior cingulate cortex with subjective happiness. *Neuroimage*, 134, 132–141. https://doi.org/10.1016/ j.neuroimage.2016.04.020
- Mazzola, L., Isnard, J., & Mauguière, F. (2006). Somatosensory and pain responses to stimulation of the second somatosensory area (SII) in humans. A comparison with SI and insular responses (New York, N.Y. : 1991) Cerebral Cortex, 16(7), 960–968. https://doi.org/10.1093/cercor/bhj038.
- Mazzola, L., Lopez, C., Faillenot, I., Chouchou, F., Mauguière, F., & Isnard, J. (2014). Vestibular responses to direct stimulation of

the human insular cortex. Annals of Neurology, 76(4), 609–619. https://doi.org/10.1002/ana.24252

- Mazzola, L., Mauguière, F., & Isnard, J. (2019). Functional mapping of the human insula: Data from electrical stimulations. *Revue Neurologique*, 175(3), 150–156. https://doi.org/10.1016/ j.neurol.2018.12.003
- Mazzola, L., Royet, J.-P., Catenoix, H., Montavont, A., Isnard, J., & Mauguière, F. (2017). Gustatory and olfactory responses to stimulation of the human insula. *Annals of Neurology*, 82(3), 360–370. https://doi.org/10.1002/ana.25010
- Medina Villalon, S., Paz, R., Roehri, N., Lagarde, S., Pizzo, F., Colombet, B., Bartolomei, F., Carron, R., & Bénar, C. G. (2018).
 EpiTools, A software suite for presurgical brain mapping in epilepsy: Intracerebral EEG. Journal of Neuroscience Methods, 303, 7–15. https://doi.org/10.1016/j.jneumeth.2018.03.018
- Meletti, S., Tassi, L., Mai, R., Fini, N., Tassinari, C. A., & Russo, G. lo (2006). Emotions induced by intracerebral electrical stimulation of the temporal lobe. *Epilepsia*, 47(s5), 47–51. https://doi.org/10.1111/j.1528-1167.2006.00877.x
- Mercier, M. R., Dubarry, A.-S., Tadel, F., Avanzini, P., Axmacher, N., Cellier, D., Vecchio, M. D., Hamilton, L. S., Hermes, D., Kahana, M. J., Knight, R. T., Llorens, A., Megevand, P., Melloni, L., Miller, K. J., Piai, V., Puce, A., Ramsey, N. F., Schwiedrzik, C. M., ... Oostenveld, R. (2022). Advances in human intracranial electroencephalography research, guidelines and good practices. *Neuroimage*, 260, Article 119438. https://doi.org/10.1016/ j.neuroimage.2022.119438
- Mesulam, M.-M., & Mufson, E. J. (1982). Insula of the old world monkey. III: Efferent cortical output and comments on function. The Journal of Comparative Neurology, 212(1), 38–52. https://doi.org/10.1002/cne.902120104
- Morawetz, C., Riedel, M. C., Salo, T., Berboth, S., Eickhoff, S. B., Laird, A. R., & Kohn, N. (2020). Multiple large-scale neural networks underlying emotion regulation. Neuroscience and Biobehavioral Reviews, 116, 382–395. https://doi.org/10.1016/ j.neubiorev.2020.07.001
- Nencha, U., Spinelli, L., Vulliemoz, S., Seeck, M., & Picard, F. (2022a). Insular stimulation produces mental clarity and bliss. Annals of Neurology, 91(2), 289–292. https://doi.org/10.1002/ ana.26282
- Nencha, U., Spinelli, L., Vulliemoz, S., Seeck, M., & Picard, F. (2022b). Insular stimulation produces mental clarity and bliss. Annals of Neurology, 91(2), 289–292. https://doi.org/10.1002/ ana.26282
- Nitschke, J. B., Nelson, E. E., Rusch, B. D., Fox, A. S., Oakes, T. R., & Davidson, R. J. (2004). Orbitofrontal cortex tracks positive mood in mothers viewing pictures of their newborn infants. *Neuroimage*, 21(2), 583–592. https://doi.org/10.1016/ j.neuroimage.2003.10.005
- Ostrowsky, K., Isnard, J., Ryvlin, P., Guenot, M., Fischer, C., & Mauguiere, F. (2000). Functional mapping of the insular cortex: Clinical implication in temporal lobe epilepsy. *Epilepsia*, 41(6), 681–686. https://doi.org/10.1111/j.1528-1157.2000.tb00228.x
- Pelletier, M., Bouthillier, A., Lévesque, J., Carrier, S., Breault, C., Paquette, V., Mensour, B., Leroux, J.-M., Beaudoin, G., Bourgouin, P., & Beauregard, M. (2003). Separate neural circuits for primary emotions? Brain activity during self-induced sadness and happiness in professional actors. Neuroreport, 14(8), 1111–1116. https://doi.org/10.1097/00001756-200306110-00003
- Penfield, W., & Jasper, H. (1954). Epilepsy and the functional anatomy of the human brain. Brown: Little.
- Perrone-Bertolotti, M., Alexandre, S., Jobb, A., de Palma, L.,
 Baciu, M., Mairesse, M., Hoffmann, D., Minotti, L., Kahane, P.,
 & David, O. (2020). Probabilistic mapping of language networks from high frequency activity induced by direct electrical

stimulation. Human Brain Mapping, 41(14), 4113-4126. https://doi.org/10.1002/hbm.25112

- Pessoa, L. (2018). Understanding emotion with brain networks. Current Opinion in Behavioral Sciences, 19, 19–25. https://doi.org/ 10.1016/j.cobeha.2017.09.005
- Phan, K. L., Wager, T., Taylor, S. F., & Liberzon, I. (2002). Functional neuroanatomy of emotion: A metaanalysis of emotion activation studies in PET and fMRI. *Neuroimage*, 16(2), 331–348. https://doi.org/10.1006/ nimg.2002.1087
- Picard, F., Bossaerts, P., & Bartolomei, F. (2021). Epilepsy and ecstatic experiences: The role of the insula. Brain Sciences, 11(11). https://doi.org/10.3390/brainsci11111384
- Picard, F., Scavarda, D., & Bartolomei, F. (2013). Induction of a sense of bliss by electrical stimulation of the anterior insula. *Cortex*, 49(10), 2935–2937. https://doi.org/10.1016/ j.cortex.2013.08.013
- Sabatinelli, D., Fortune, E. E., Li, Q., Siddiqui, A., Krafft, C., Oliver, W. T., Beck, S., & Jeffries, J. (2011). Emotional perception: Meta-analyses of face and natural scene processing. Neuroimage, 54(3), 2524–2533. https://doi.org/ 10.1016/j.neuroimage.2010.10.011
- Scharnowski, F., Nicholson, A. A., Pichon, S., Rosa, M. J., Rey, G., Eickhoff, S. B., van de Ville, D., Vuilleumier, P., & Koush, Y. (2020). The role of the subgenual anterior cingulate cortex in dorsomedial prefrontal—amygdala neural circuitry during positive-social emotion regulation. *Human Brain Mapping*, 41(11), 3100–3118. https://doi.org/10.1002/ hbm.25001
- Scholly, J., Gras, A., Guye, M., Bilger, M., Valenti Hirsch, M. P., Hirsch, E., Timofeev, A., Vidailhet, P., Bénar, C. G., & Bartolomei, F. (2022). Connectivity alterations in emotional and cognitive networks during a manic state induced by direct electrical stimulation. Brain Topography. https://doi.org/ 10.1007/s10548-022-00913-0
- Sheikh, M., Koubeissi, M., Constable, R. T., Spencer, D. D., & Alkawadri, R. (2022). The neural networks underlying the illusion of time dilation: Case study and literature survey. Epileptic Disorders : International Epilepsy Journal with Videotape, 24(3), 589–593. https://doi.org/10.1684/epd.2022.1428

- Smith, J. R., Lee, G. P., Fountas, K., King, D. W., & Jenkins, P. D. (2006). Intracranial stimulation study of lateralization of affect. Epilepsy & Behavior, 8(3), 534–541. https://doi.org/ 10.1016/j.yebeh.2005.12.014
- Suardi, A., Sotgiu, I., Costa, T., Cauda, F., & Rusconi, M. (2016). The neural correlates of happiness: A review of PET and fMRI studies using autobiographical recall methods. Cognitive, Affective, & Behavioral Neuroscience, 16(3), 383–392. https://doi. org/10.3758/s13415-016-0414-7.
- Trébuchon, A., & Chauvel, P. (2016). Electrical stimulation for seizure induction and functional mapping in stereoelectroencephalography. Journal of Clinical Neurophysiology, 33(6), 511–521. https://doi.org/10.1097/ WNP.00000000000313
- Venkatraman, A., Edlow, B. L., & Immordino-Yang, M. H. (2017). The brainstem in emotion: A review. The Florida Nurse, 11. https://doi.org/10.3389/fnana.2017.00015
- Wester, S. R., Vogel, D. L., Pressly, P. K., & Heesacker, M. (2002). Sex differences in emotion. *The Counseling Psychologist*, 30(4), 630–652. https://doi.org/10.1177/0010002030004008
- Whittle, S., Yücel, M., Yap, M. B. H., & Allen, N. B. (2011). Sex differences in the neural correlates of emotion: Evidence from neuroimaging. Biological Psychology, 87(3), 319–333. https:// doi.org/10.1016/j.biopsycho.2011.05.003
- Williams, D. (1956). The structure of emotions reflected in epileptic experiences. Brain: a Journal of Neurology, 79(1), 29–67. https://doi.org/10.1093/brain/79.1.29
- Wise, R. A. (2002). Brain reward circuitry. Neuron, 36(2), 229-240. https://doi.org/10.1016/S0896-6273(02)00965-0
- Wrase, J., Klein, S., Gruesser, S. M., Hermann, D., Flor, H., Mann, K., Braus, D. F., & Heinz, A. (2003). Gender differences in the processing of standardized emotional visual stimuli in humans: A functional magnetic resonance imaging study. *Neuroscience Letters*, 348(1), 41–45. https://doi.org/10.1016/ S0304-3940(03)00565-2
- Zotev, V., Krueger, F., Phillips, R., Alvarez, R. P., Simmons, W. K., Bellgowan, P., Drevets, W. C., & Bodurka, J. (2011). Selfregulation of amygdala activation using real-time fMRI neurofeedback. Plos One, 6(9), Article e24522. https://doi.org/ 10.1371/journal.pone.0024522