

Reliability of B-mode ultrasound and shear wave elastography in evaluating sacral bone and soft tissue characteristics in young adults with clinical feasibility in elderly

Maher Abou Karam, Ekaterina Mukhina, Nils Daras, Isabelle Rivals, Hélène Pillet, Wafa Skalli, Nathanaël Connesson, Yohan Payan, Pierre-Yves Rohan

▶ To cite this version:

Maher Abou Karam, Ekaterina Mukhina, Nils Daras, Isabelle Rivals, Hélène Pillet, et al.. Reliability of B-mode ultrasound and shear wave elastography in evaluating sacral bone and soft tissue characteristics in young adults with clinical feasibility in elderly. Journal of Tissue Viability, 2023, 31 (2), pp.245-254. 10.1016/j.jtv.2022.02.003. hal-04018121

HAL Id: hal-04018121

https://hal.science/hal-04018121

Submitted on 9 Mar 2023

HAL is a multi-disciplinary open access archive for the deposit and dissemination of scientific research documents, whether they are published or not. The documents may come from teaching and research institutions in France or abroad, or from public or private research centers.

L'archive ouverte pluridisciplinaire **HAL**, est destinée au dépôt et à la diffusion de documents scientifiques de niveau recherche, publiés ou non, émanant des établissements d'enseignement et de recherche français ou étrangers, des laboratoires publics ou privés.



Reliability of B-mode Ultrasound and shear wave elastography in evaluating sacral bone and soft tissue characteristics in young adults with clinical feasibility in elderly

Maher Abou Karam ^a * , Ekaterina Mukhina ^b , Nils Daras ^a , Isabelle Rivals ^{c d},

Helene Pillet ^a , Wafa Skalli ^a , Nathanaël Connesson ^b , Yohan Payan ^b , Pierre-Yves

Rohan ^a

^a Institut de Biomécanique Humaine Georges Charpak, Arts et Métiers Institute of technology, 151 bd de l'Hôpital, 75013 Paris, France

^b Univ. Grenoble Alpes, CNRS, Grenoble INP, TIMC-IMAG, Grenoble, France

^c Sorbonne Université, INSERM, UMRS1158 Neurophysiologie Respiratoire Expérimentale et Clinique, Paris, France

^d Equipe de Statistique Appliquée, ESPCI Paris, PSL Research University, Paris, France

- 1 Keywords: pressure ulcer, sacrum, medial sacral crest, elderly, ultrasound, shear wave elastography, elasticity,
- 2 reliability
- 3 *List of abbreviations:*
- 4 B-mode, Brightness mode; CI, confidence interval; CT, Computed tomography; FE, Finite element; HT, Hypodermis
- 5 thickness; hSWE, hypodermis shear wave elastography; HE, Medial sacral crest height; ICC, intraclass correlation
- 6 coefficient; IT, ischial tuberosity; MRI, Magnetic resonance imaging; MSC, Medial sacral crest; mSWE, muscle shear
- 7 wave elastography; OA, Medial sacral crest opening angle; PSIS, Posterior superior iliac spine; PU, Pressure ulcer;
- 8 ROC, Medial sacral crest radius of curvature; ST, Skin thickness; SWE, Shear wave elastography; sSWE, Skin shear
- 9 wave elastography; US, ultrasound.

10

11

Abstract

- 12 Background: Physiologic aging is associated with loss of mobility, sarcopenia, skin atrophy and loss of elasticity.
- These factors contribute, in the elderly, to the occurrence of a pressure ulcer (PU). Brightness mode ultrasound (US)
- and shear wave elastography (SWE) have been proposed as a patient-specific, bedside, and predictive tool for PU.
- However, reliability and clinical feasibility in application to the sacral region have not been clearly established.
- 16 Method: The current study aimed to propose a simple bedside protocol combining US and SWE. The protocol was
- first tested on a group of 19 healthy young subjects by two operators. The measurements were repeated three times.
- 18 Eight parameters were evaluated at the medial sacral crest. Intraclass Correlation Coefficient (ICC) was used for
- 19 reliability assessment and the modified Bland Altman plot analysis for agreement assessment. The protocol was then
- evaluated for clinical feasibility on a healthy older group of 11 subjects with a mean age of 65 ± 2.4 yrs.
- 21 Findings: ICC showed poor to good reliability except for skin SWE and hypodermis thickness with an ICC (reported
- as: mean(95%CI)) of 0.78(0.50-0.91) and 0.98(0.95-0.99) respectively. No significant differences were observed
- between the young and older group except for the muscle Shear Wave Speed (SWS) (respectively 2.11 ± 0.27 m/s vs
- 24 1.70 ± 0.17 m/s).
- 25 Interpretation: This is the first protocol combining US and SWE that can be proposed on a large scale in nursing
- homes. Reliability, however, was unsatisfactory for most parameters despite efforts to standardize the protocol and
- 27 measurement definitions. Further studies are needed to improve reliability.

Introduction

29

30

31

32

33

34

35

36

37

38

39

40

41

42

43

44

45

46

47

48

49

50

51

52

53

54

55

Tissue morphology, mechanical properties, physiology, and repair properties can all change over time as a result of aging, lifestyle, chronic injury, or disease. Over a bony prominence, these changes - associated with a mechanical load - can lead to a localized injury known as a "pressure ulcer" [1]. The prevalence of this lesion ranges between 9% [2] and 15% [3] in long term care or hospitalized patients, and is most frequently observed over the sacrum or the heel. Two thirds of PU are observed in patients above 70 years of age [4]. The occurrence of PU is associated with significant increase in hospital costs, length of stay and, most importantly, an increased risk of death. [5]–[7]. While numerous and efficient therapies have been developed, prevention remains the center of interest of all healthcare professionals and thus of researchers [4]. However, current practices in PU prevention are far from satisfactory with more than 85% lack in documented repositioning care plan. This is majorly due to the lack of staff and time [2]. PU prevention protocols are based on risk assessment tools or scales (Norton scale, Braden scale...) [8]. The impact of these tools on the incidence of PU remains uncertain and fail to meet the needs of all patients in different clinical settings [7]. The process of aging is associated with physiological changes including sarcopenia, osteoporosis, progressive increase in blood glucose and skin atrophy [9]. The decrease in muscular power has a high impact on the performance of daily activities even in healthy older persons leading to increased immobility [10]. In consequence, the elderly are considered at risk of developing PU and therefore, a target group for preventive screening protocols. Several bedside technologies combined with assessment tools were investigated for early detection of PU, especially in long term care facilities. High frequency ultrasound (HFUS) was particularly studied, given its accessibility and capacity to detect preclinical superficial skin changes, mainly the presence of fluid/oedema at different levels of the skin [11]. However, a randomized controlled trial [12] failed to demonstrate that HFUS was an effective strategy for predicting the development of Category/Stage I PU s of the heel or sacrum compared with a focused physical assessment. Also, a systematic review [13] evaluated HFUS among other technologies. Despite giving meaningful and consistent results, it could not be recommended due to lack of reliability of protocols, being limited to detecting macroscopic level tissue damage, and its training requirements for image interpretation.

In terms of etiology/pathophysiology, studies based on both in vitro (cell models) and in vivo (animal models) approaches have demonstrated that at least two damage mechanisms, are involved in the development of PU: first, compression damage due to tissue ischemia/reperfusion initiated by local, moderate and persistent mechanical loads; secondly, direct deformation damage above a threshold level related to shear strain; even for a short period of time (during transfer from bed to a wheelchair for example) [14]. These results suggest the presence of a direct link between mechanical determinants and biological processes leading to tissue damaging and, in fine, necrosis. Based on the rationale that elucidating the relationship between external loads and internal local stresses and strains within loaded soft tissues has the potential of improving the management and prevention of PUs, several Finite Element (FE) models of the buttocks have been proposed in the literature. Models are mostly based on the segmentation of MRI or CT scan sequences [15]-[18]. However, the use of MRI and CT scans is limited due to cost, accessibility, and time [19]. In this perspective, brightness mode (B-mode) ultrasound (US) imaging was proposed as an alternative to MRI or CT-scan. Feasibility, reproducibility, and its use for personalized FE models were investigated mainly over the ischial tuberosity [19]–[23]. Recent studies [19], [24], [25] proposed B-mode US for the evaluation of biomechanical risk of PU in a seated position by assessing, among other parameters, tissue thickness changes in different positions. On the other hand, ultrasound elastography, a relatively new method that shows structural changes in tissues following application of physical stress can be used in the examinations of musculoskeletal system [26]. Shear wave elastography (SWE) uses focused ultrasonic beams, to remotely generate mechanical vibration sources radiating low-frequency, shear waves inside tissues [27]. It allows a bedside evaluation of the local mechanical properties of soft biological tissues by assessing shear modulus [28]-[30]. Experiments demonstrated that ultrasound elastography is a promising technique for PU detection, especially at an early stage of the pathology, when the disease is still visually undetectable [28]. Previous studies investigating the combination of B-mode US and SWE elastography in the context of PU prevention focused on potential changes of tissue stiffness during prolonged loading [31] or tissue characteristics in different body postures [32].

80

81

82

83

56

57

58

59

60

61

62

63

64

65

66

67

68

69

70

71

72

73

74

75

76

77

78

79

The current study aimed to propose and test a bedside B-mode US and SWE protocol that can be used as a risk assessment tool for sacral PU in elderly. The protocol was designed for the evaluation of bone geometry, tissue morphology and mechanical characteristics over the sacrum. Reliability and reproducibility of our protocol were tested

on a healthy young adults group. The protocol was then applied on a group of healthy older people to assess for clinical feasibility.

1.

Materials and methods

Data Collection

The current study was approved by the ethics committee (Comité de protection des Personnes CPP NX06036) and each subject gave an informed consent. For the reproducibility analysis 19 young healthy subjects participated to the experiment, 8 women and 11 men (Age: 25.7 ± 3.8 yrs, Weight: 75.2 ± 16.4 kg, BMI: 24.5 ± 4.9 kg/m²). For the

elderly group 11 healthy subjects, 7 women and 4 men were recruited (Age: 65 ± 2.4 yrs, Weight: 72.5 ± 18.6 kg,

BMI: $25.34 \pm 5 \text{ kg/m}^2$). Exclusion criteria included: the presence of chronic or acute low back pain, history of lower

spine surgery or sacral PU, and the presence of PU skin signs at the moment of the acquisition.

Ultrasound acquisition protocol

B-mode US images and shear wave elastography (SWE) videos were obtained using a commercial device (SupersonicMach30, SuperSonic Imagine, France). Two probes were used, the curvilinear (SuperCurved C6-1X) with

low frequency (1 to 6 MHz allowing increased depth visualization) and large field of view, and the linear (SuperLinear

L10-2) probe with a higher frequency (2 to 10 MHz allowing superficial layers visualization). The general mode and

penetration optimization were chosen for all acquisitions.

A standardized - tissue and musculoskeletal US/SWE over the sacral region - protocol was developed and was first

pilot tested on a sample of three healthy young volunteers, consequently, adjustments were made. The definitive

protocol is described thoroughly in Appendix 1.

Acquisitions were taken in the lying prone position. After anatomic palpation of the two posterior superior iliac spines (PSIS), the curvilinear probe was first used in B-mode to recognize the anatomic region of interest: the MSC. An image was captured to assess bone anatomy and the skin was marked with a tape. Switching to the linear probe, the second image captured the skin and hypodermis at the level of the MSC. The third part, also using the linear probe at the marked skin level, was a series of three videos (of 10 seconds each) in SWE mode with a region of interest (ROI)

including both skin and hypodermis. For the fourth and last part, three SWE videos of the gluteus maximus muscle

were taken lateral to the sacro-coccygeal region at the lower part of the sacrum. The images/videos using the linear probe were taken with minimal applied pressure, using a thick gel layer and making sure it was visible on the US image. A summary of the acquisition protocol and images are shown in figure 1.

Tissue stiffness Bone Anatomy Tissue morphology - Curvilinear probe - Linear probe - Linear probe - Thick gel layer with - Sacro-coccygeal - Thick gel layer with region recognition minimum pressure minimum pressure - Medial sacral crest and - SWE videos skin/hypodermis - One image for skin and posterior superior iliac - SWE videos gluteus hypodermis thickness spine (PSIS) recognition maximus muscle - Image and site marking

Fig. 1. US acquisition protocol of the sacral region in the transverse view. In B-mode: the medial sacral crest (arrow) at the level of the PSIS (black triangle) (a), skin (circle) and adipose tissue (white triangle) over MSC (b); in SWE mode: the skin and adipose tissue (c), gluteus maximus muscle (star) (d).

Parameter estimation

111

112

113

114

115

116

117

118

119

120

121

122

123

124

To reduce acquisition time, processing and measurements for images/videos were done separately using a custom software written in Matlab (R2019a) (MathWorks, Inc, Natick MA). In total 8 parameters were measured using the images/videos captured during each acquisition. First, the bone anatomy image (fig.1a) was used to measure the MSC radius of curvature (ROC), opening angle (OA), and height (HE). Then, the second image (fig.1b) was used to measure the skin thickness (ST) and the hypodermis thickness (HT). For the SWE videos of the third (fig.1c) and fourth (fig.1d) part of the acquisition, images were extracted and processed using a separate written code [33]. The average value of the images of each video was calculated and then, the average of the three videos determined the shear wave velocity of one acquisition for: the skin (sSWE), the hypodermis (hSWE), and gluteus maximus muscle (mSWE). Details about the definitions and recommendations for these measurements are reported in table 1.

Table 1. Description of parameter measurement post acquisition using a customized MATLAB algorithm

	Parameter name	Description	Post-processing
Bone anatomy (curvilinear probe - B-mode)	Radius of curvature (ROC)	10 points distributed equally on both sides of the tip of MSC; the circle plotted was viewed to ensure it captures the shape of the tip (19)	3.417 mm
	Opening angle (OA)	3 points: one on the middle of the MSC tip and two bilateral points	. 88. 1188°
	Height (HE)	3 points: the geometry of the MSC could be compared to a triangle, the tip is the highest point of the triangle and two points for the base of the MSC; the distance from the upper point to the base is the HE	# 8.3943 mm
Tissue morphology (linear probe - B-mode)	Skin thickness (ST)	2 points: the upper limit marked by the most superficial, homogenous, and continuous line of the epidermis; lower border marked by the transition between dermis and hypoechoic adipose tissue	3.0349mm
	Hypodermis thickness (HT)	2 points: thickest hypoechoic region under the skin; hyperechoic muscle fascia marks the lower border	6,9183mm
Tissue stiffness (linear probe – SWE mode)	SWE hypodermis (hSWE)		
	SWE skin (sSWE)	Region of interest (ROI): largest, most homogenous SWE signal	
	SWE gluteus muscle (mSWE)		

2. Method Evaluation

126

127 Sample size and Reliability assessment 128 All the data were analyzed with the IBM SPSS for Windows (Version 27.0. Armonk, NY: IBM Corp). 129 The reliability study was conducted on the young, healthy group by two operators: a physician and an engineer. Both 130 operators received extensive training consisting of two phases: first, measurements were repeated until reaching 131 adequate reproducibility compared with an expert sonographer then, deviations were assessed, and possible problems 132 were determined and corrected. 133 The operators were asked to repeat the protocol three times on each subject, i.e., captured three images for each of the 134 bone geometry parameters and tissue morphology, and nine SWE videos for each tissue stiffness parameter. 135 The reliability of our protocol was assessed by calculating the intra class correlation coefficient (ICC) for within-136 operator and between-operator for the young subjects group [34]. The minimum sample size required for this test-137 retest reliability study was estimated based on the recommendations made in Bujang et al [35]. With three observations 138 per subject, a minimum sample size of 15 is required to detect an ICC value of 0.5 with power of 90% when taking a 139 type I error risk of 5% (table 1a of [35]). 140 Given that ultrasound acquisition is highly operator dependent, and that the processing/measurement of a given 141 image/video (i.e. definitions of parameters) might also differ from one operator to another, we decided to quantify the 142 variability first at processing level, and then at both processing and acquisition level. First, the two operators processed 143 and measured one acquisition conducted by the physician on all subjects. Each operator repeated measurement of the 144 same image/video three times, allowing an intra-image analysis [36]. For this analysis, the ICC model 3 (2-way mixed) 145 was chosen for within-operator reliability, and ICC model 2 (2-way random) for between-operator reliability with 146 absolute agreement type and single measure [37]. For between operator reliability, values of one of the three 147 measurement, chosen randomly for each operator, was used. Then, each operator processed and measured their own 148 acquisitions allowing an inter-image analysis [36]. The same model and type for within-operator ICC (2-way mixed 149 and absolute agreement) were used with single measure, and for between-operator reliability also the ICC model 2 150 was used but with consistency agreement type and single measure since different images are compared. Also, for 151 between operator reliability, values of one of the three measurements, chosen randomly for each operator, was used. 152 This procedure was conducted for each parameter and the ICC with 95% confidence interval was reported. Values 153 less than 0.5, between 0.5 and 0.75, between 0.75 and 0.9, and greater than 0.90 indicated poor, moderate, good, and

excellent reliability, respectively [37].

Agreement assessment

The modified Bland Altman plot analysis for continuous measures [38] was used as a measure of the level of agreement within and between operators for both the intra-image and inter-image analysis. In the absence of a gold standard, the value of each measurement was compared to the average of all measurements for one subject (bias line equal to zero). The difference between each observer and the overall mean for a subject is estimated. The 95% level of agreement with the mean is estimated as ± 2 x Standard deviation (SD), where SD represents the square root of the variance of the differences.

Healthy young adults vs healthy elderly

The same protocol was conducted once (one acquisition and measured once) on the older group by one operator: the physician. For the young adults group data, the measurements of one of the three acquisitions collected by the physician were chosen randomly. Normality was checked with the Shapiro–Wilk test and the equality of variance was assessed with the Levene's test. If both normal distribution and equality of variance of the different groups could be assumed, data were reported per parameter and per group as mean ± 1 SD and groups (young versus old) were compared using the student t-test. In case the normality or equality of variance assumption was violated, groups were compared with the Wilcoxon test. For all the tests, the significance level was set at 0.05 *a priori*.

Results

171 Reliability assessment

Within operator and between operator ICC with the 95% confidence interval, for both the intra and inter-image analysis for all parameters, are reported in table 2. First in the intra-image analysis, all ICC confidence interval values showed good to excellent reliability for within operator, except for the ROC, and the OA of the MSC for the physician with moderate to excellent reliability. For between operator ICC the following parameters: HE, hypodermis thickness, SWE skin, SWE hypodermis, SWE muscle, showed good to excellent reliability. The ICC for the OA and the skin thickness showed moderate to excellent reliability. For the inter-image analysis, within operator ICC showed excellent reliability for the hypodermis thickness parameter for both operators. The physician (operator 1) showed good to excellent

reliability for the ROC and HE. For the SWE skin parameter he showed moderate to excellent reliability; for the opening angle parameter moderate to good reliability; for the remaining parameters poor to good reliability. The engineer (operator 2) showed moderate to excellent reliability for the ROC, SWE skin, SWE hypodermis, and SWE muscle parameters. For the opening angle parameter, the engineer showed moderate to good reliability; for the HE, skin thickness poor to good reliability. The between operator ICC also showed excellent reliability for the hypodermis thickness. The ICC for SWE skin parameter showed moderate to excellent reliability. The ICC of the remaining parameters showed poor to good reliability.

Table 2. Reliability assessment results with Intraclass correlation coefficient ICC for both intra-image and inter-image analysis for both operators: 1 the physician and 2 the engineer.

		Intra-image analysis		Inter-ima	Inter-image analysis	
Parameter	Operator	Within operator ICC (95% CI)	Between operator ICC (95% CI)	Within operator ICC (95% CI)	Between operator ICC (95% CI)	
Radius of	1	0.86(0.68-0.94)	0.84(0.64-0.94)	0.90(0.79-0.96)	0.69(0.34-0.87)	
curvature	2	0.93(0.84-0.97)	_ 0.04(0.04-0.24)	0.76(0.53-0.90)	_ 0.07(0.54 0.07)	
Opening	1	0.86(0.66-0.94)	0.81(0.57-0.92)	0.74(0.53-0.89)	0.58(0.17-0.82)	
angle	2	0.96(0.91-0.98)	_ 0.01(0.57 0.52)	0.73(0.50-0.88)	_ 0.30(0.17 0.02)	
Height	1	0.97(0.93-0.99)	0.97(0.92-0.99)	0.89(0.78-0.96)	0.74(0.43-0.89)	
g	2	0.98(0.95-0.99)	_ 0.57(0.52-0.55)	0.69(0.45-0.87)	_ (0.15 0.05)	
Skin thickness	1	0.94(0.87-0.97)	0.88(0.73-0.95)	0.71(0.49-0.87)	0.53(0.09-0.80)	
	2	0.95(0.88-0.98)	_	0.59(0.32-0.80)	(,,	
Hypodermis	1	0.99(0.99-1.00)	0.99(0.99-1.00)	0.98(0.96-0.99)	0.98(0.95-0.99)	
thickness	2	0.99(0.99-1.00)	,	0.99(0.98-1.00)	_ 0.50(0.50 0.55)	
SWE skin	1	0.99(0.99-1.00)	0.99(0.99-1.00)	0.83(0.67-0.93)	0.78(0.50-0.91)	
	2	0.99(0.99-1.00)	,	0.85(0.72-0.94)	,	
SWE	1	0.99(0.98-1.00)	0.98(0.94-0.99)	0.70(0.46-0.86)	0.65(0.27-0.85)	
hypodermis	2	0.98(0.97-0.99)	_ (0.51, 0.55)	0.80(0.63-0.91)	_ =====================================	
SWE muscle	1	0.96(0.88-0.99)	0.93(0.79-0.98)	0.71(0.41-0.90)	0.41(-0.22-0.80)	
	2	0.98(0.96-1.00)	()	0.84(0.63-0.95)	_ (

192 Agreement assessment

The modified Bland Altman agreement plots for both the intra and inter image analysis are reported in figure 2. The 95% limits of agreement with the mean varied from the intra to the inter-image analysis as follows: for the ROC from ± 0.83 mm to ± 1.1 mm; for the opening angle from ± 15.8 degrees to ± 24.8 degrees; for the HE from ± 1.4 mm to ± 6.1 mm; for the skin thickness from ± 0.43 mm to ± 1.04 mm; for the hypodermis thickness from 0.57 mm to 1.4 mm; for the SWE skin from ± 0.03 m/s to ± 0.33 m/s; for the SWE hypodermis from ± 0.06 m/s to ± 0.29 m/s; and for the SWE muscle from ± 0.08 m/s to ± 0.25 m/s.

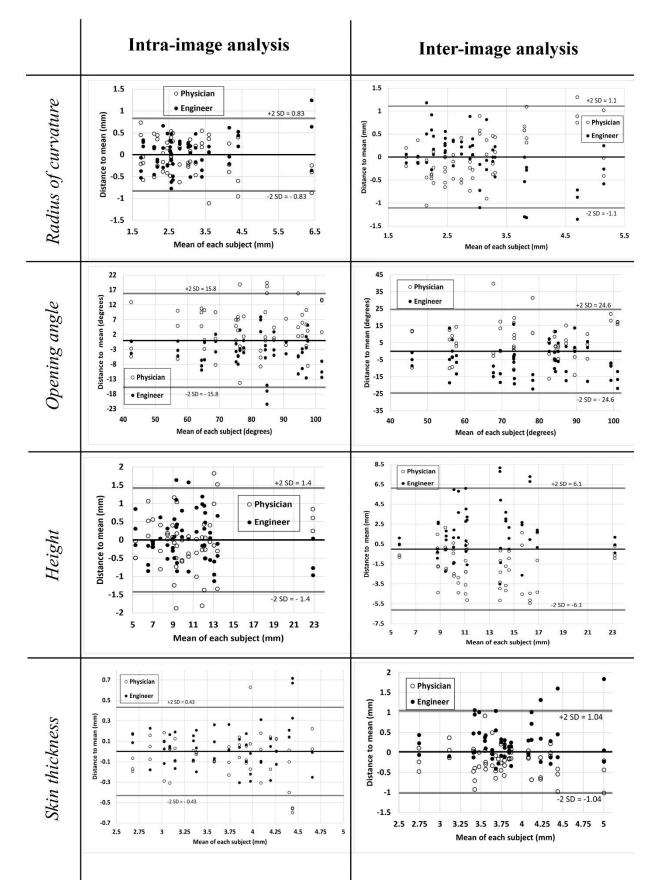

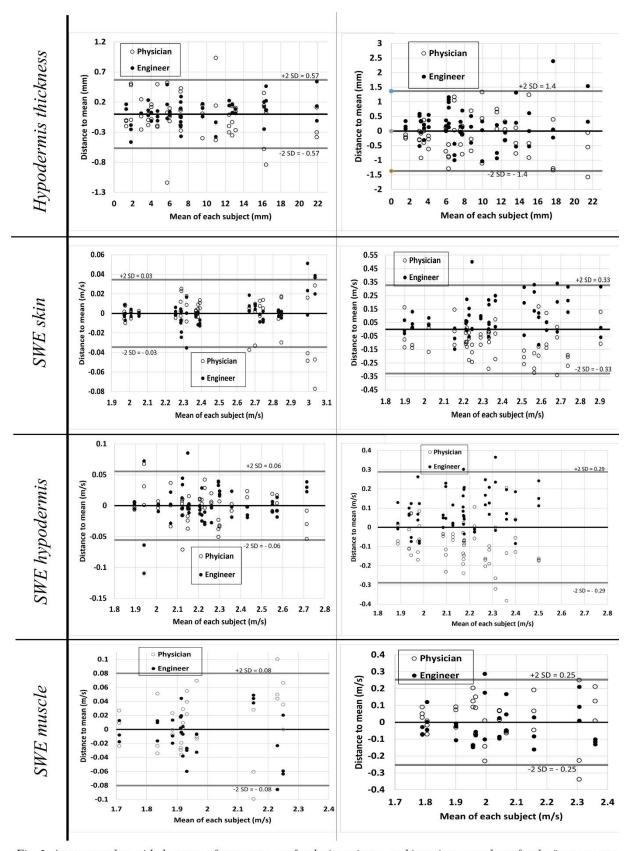

Fig. 2. Agreement plots with the mean of measurements for the intra-image and inter-image analyses for the 8 parameters

Healthy Young adults VS healthy elderly

Tissue

The results of means, normality tests and Student's t-test test are reported in table 3. There was insufficient evidence to claim that the distributions were not normal or that the variances were not equal. Based on the results of the student t-test, we concluded that there is a statistically significant difference only for the mSWE $(2.11 \pm 0.27 \text{ m/s})$ for the young adults group vs 1.70 ± 0.17 m/s for the elderly, p-value = 0.001). Because of the relatively small sample size, the sample means for each parameter were also compared using the Wilcoxon signed rank test. The conclusions were the same i.e., there is a statistically significant difference only for the mSWE. Images reported in figure 2 show observations for the older group subjects that diverged from the group. The upper and lower limits for skin and hypodermis SWE were found in a 62-year-old male subject with a BMI of 39.1 kg/m² (fig.2a) and a 67-year-old male with a BMI of 27.4 kg/m² (fig.2b), respectively. A 62-year-old female elderly with a BMI of 22.3 kg/m² (fig.2c) showed a heterogeneous distribution of hypodermis thickness over the MSC.

212 213

214

201

202

203

204

205

206

207

208

209

210

211

Table 3. Mean of each parameter for the young adults group and healthy elderly, normality using Shapiro-wilk test and comparison using Student's t-test.

Healthy elderly

Student's

Young adults

Shapiro Wilk Shapiro Wilk t-test **Parameter** Mean ± SD Mean ± SD p-value test p-value test p-value 79.54 ± 80.32 ± 21.06 OA (°) 0.628 0.509 0.920 Bone 19.19 anatomy HE (mm) 10.39 ± 4.45 0.119 8.20 ± 2.94 0.293 0.159 (MSC) ROC (mm) 2.90 ± 1.21 0.191 2.19 ± 0.17 0.550 0.088 ST (mm) 3.61 ± 0.55 0.982 3.30 ± 0.53 0.215 0.147 Tissue morphology

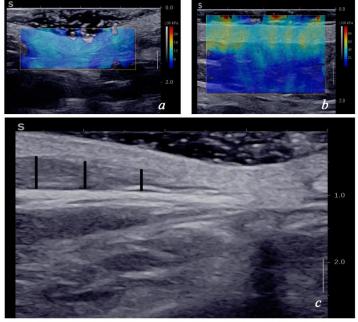

Fig. 3. Observations in the elderly group: lowest and highest skin/hypodermis SWE signal (a,b respectively), hypodermis heterogeneous thickness distribution over the MSC (black vertical lines) (c)

Discussion

This study aimed to evaluate the use of B-mode US and SWE in the assessment of bone geometry, tissue morphology and tissue stiffness in the context of sacral PU prevention in elderly. A protocol was developed to evaluate the region over the MSC. It was tested for reliability on a group of 19 healthy young subjects by two operators: a physician and an engineer. Afterwards, the protocol was tested on a group of 11 healthy older people by the physician only. The parameters evaluated by our protocol were: the radius of curvature (ROC), opening angle (OA), and height (HE) of the MSC for the bone geometry; the skin thickness (ST), and hypodermis thickness (HT) for the tissue morphology; skin shear wave velocity (sSWE), hypodermis shear wave velocity (hSWE), and muscle shear wave velocity (mSWE) for tissue stiffness.

1. Reliability study

229

230

231

232

233

234

235

236

237

238

239

240

241

242

243

244

245

246

247

248

249

250

251

252

253

254

255

256

The intra-image analysis was first conducted to assess the operators understanding and reliability of measuring each parameter. Within-operator ICC was good to excellent for all parameters for the engineer. For the physician, most parameters showed good to excellent reliability except for the ROC (CI 0.68-0.94) and OA (CI 0.66-0.94), showing moderate to excellent reliability. This might be due to an unclear definition of these two parameters. While the ROC is measured by placing points on the tip of MSC, the position of the start and ending points are not always clear. Between operator ICC, for the intra-image analysis, showed good to excellent reliability for all parameters except ROC, OA, ST with moderate to excellent reliability. These results also highlight the difficulty in choosing the points for the ROC and OA. For the ST parameter, although the skin is a continuous layer over the hypodermis, both stratum corneum: the most superficial layer of the epidermis, and the reticular layer: the lower part of the dermis, are wavy layers and thus might affect ST measurement depending on the part of the image chosen to assess ST [39]. The interimage analysis aimed to test whether operators are capable of successfully repeating an acquisition three times and reproducing the acquisition protocol. Because acquisitions measured were not the same, ICC results were expected to have lower values. The discussion will involve only the parameters that showed good to excellent reliability on the intra-image analysis. First the HE parameter, within operator reliability was good to excellent for the physician but low to good for the engineer. A possible explanation might be that the acquisitions were not taken at the same level over the MSC. Another explanation is the fact that, in terms of anatomy, the sacrum is the most variable portion of the spine. In fact, the MSC is formed by the fusion of the spinous processes of the first three to four sacral vertebrae, and therefore bone morphology might differ from a level to another [40]. In this perspective, an emphasis should be on taking the acquisition at the level of the two PSIS, since it is a fixed, palpable and US visible anatomic landmark (using the curvilinear probe). Also, the only study, that the authors found in the literature, that included US and SWE tissue evaluation of the sacral region reported neither the protocol of measurement nor the US anatomic landmark used during acquisition [31]. The authors think that this biased the results since the anatomy of the sacrum is complex and irregular [40], [41]. For the shear wave velocity: within operator and between operator ICCs showed moderate to excellent reliability for the skin; low to good reliability for hypodermis and muscle for both within and between operator ICCs. Possible reasons include signal instability and inhomogeneity associated with tissue depth and operator's experience. Another reason might be tissue anisotropy, therefore tissue SWE signal depends on the orientation of the probe relative to the layer tested. Also, this affects much more muscular fibres since they're organised with a geometric alignment compared with the less structured adipose tissue or skin [42]. This explains the larger gap observed in the CI of between operator ICC for the mSWE (table 2). The agreement plots were drawn to assess clinical significance of difference between measurements even when a parameter showed good reliability [38]. In the absence of a gold standard imaging tool in our study the level of agreement necessary for confident usage remains uncertain. However, we hypothesized that the clinical difference between different groups is significantly higher than the uncertainty of the measurements. For the bone geometry parameters, previous studies focused on ischium morphology and its impact on internal soft tissue strain thus on the occurrence of PU using mainly FE models [23], [43]. Our aim was to combine the three bone parameters: ROC, OA, and HE to differentiate a sharp tip from a flat tip [44]. For our knowledge, no research was conducted on the impact of the shape of the MSC on surrounding tissue deformation. In fact, reliability of bone morphology assessment using ultrasound is controversial: Akins et al [19] found good between operator reliability for ischial tuberosity (IT) radius of curvature but they only reported the average ICC = 0.712, while Swaine et al [20] found poor reliability for estimating inferior curvature of the IT in both its short and long axis. The methodology for our protocol combining an intra-image and-inter image analysis seemed promising but, with lack of reliability in the results and no clinical baseline for the MSC morphology, no interpretation could be given to the agreement plots reported in figure 2 for these parameters. For tissue morphology parameters, skin thickness showed low reliability and a 95% CI of agreement with the mean of ±1.04 mm for the inter-image analysis. With a maximum skin thickness reported in the literature of 4mm [39] this parameter needs further investigation before clinical use. A possible solution might be to tell operators to measure the ST directly over the MSC. In this perspective and since the linear probe is limited in depth and field of view, the first acquisition using the curvilinear probe is crucial for identifying and marking the level of the MSC, but also its exact position over the spine midline. In fact, previous studies investigating the inter-operator reliability of tissue thickness measurement over IT showed: excellent reliability for total thickness with an average ICC=0.948, also without reporting the confidence interval [19]; moderate to excellent reliability (0.60-0.95) for skin and fat thickness [20]. To our knowledge, no study investigated the reliability of measuring tissue thickness using US over the sacrum. On the other hand, hypodermis thickness parameter showed excellent reliability and a 95% CI of agreement with the mean of ±1.4mm for the inter-image analysis. Since hypodermis thickness is variable, and mainly related to body mass index

257

258

259

260

261

262

263

264

265

266

267

268

269

270

271

272

273

274

275

276

277

278

279

280

281

282

283

seems plausible. However, the interpretation depends on another factor: the homogeneity of the distribution of the hypodermis over the sacrum. This is going to be discussed in the next section.

For tissue stiffness parameters, although reliability was not satisfactory for all three parameters: skin, hypodermis, and muscle; the 95% CI level of agreement with the mean of the inter-image analysis of ±0.33 m/s; ±0.29 m/s; ±0.25 m/s respectively, was minimal. In fact, previous studies investigating changes of shear wave velocity values in specific circumstances or disease showed: with prolonged loading in elderly, shear wave velocity of superficial region (mainly skin + hypodermis) over IT varied form 2.5 m/s to 3.3 m/s [31]; contracture strips of the gluteal muscle showed a shear wave velocity of 7.23 m/s vs 1.84 m/s for a healthy muscle at the same position[47]. Because the aim of this evaluation is to point out subjects who significantly diverge from normal values, the SWE values for the three regions remain interesting to report. Nevertheless, interpretation should be taken with caution and further investigations are needed to increase reliability. Possible solutions might include operator's training, and taking SWE videos in the transverse and

vertical directions, especially for muscle stiffness, since the properties parallel to the fibers are quite different from

The following discussion will highlight observations noted when comparing parameters of the young adults group and

[45] with a value exceeding sometimes 50 mm over lumbar spine [46], the clinical significance of this agreement

2. Young adults vs healthy elderly

loading perpendicular to the fibers [48].

the healthy older people for the acquisitions conducted only by the physician. The interpretations cannot be generalized since reliability of measurements was not satisfactory.

For bone parameters, aging is associated with structural, geometric and bone volumetric density changes [49]. It is unclear how that might affect the external shape of the MSC; the similar median values in the boxplot, and the absence of statistical significance of differences between the means for the three parameters might suggest that there are no US changes observable. Therefore, the estimation of these parameters aims to evaluate the impact of bone geometry on tissue deformation independently from age difference.

For the tissue morphology parameters, the median values for both ST and HT were lower for the older group, but no

statistical difference was noted between means. In fact, studies have shown that thinning of the skin, associated with

age, is observed in subjects with more than 70 years [50] while our older age group had a mean age of 65 ± 2.4 yrs.

Nevertheless, the mean ST of the young adults group 3.61 ± 0.55 mm was close to values previously reported for the

skin over the sacrum like, for example, Yalcin et al [51] found a mean of 3.2 ± 0.5 mm. Also studies comparing tissue thickness differences between SCI patients without vs with history of PU showed total thickness average of 15.3 mm vs 9.5 mm over the apex of IT [25]. Thus, the difference is quantifiable, but the challenge remains to determine a risk threshold value at high-risk patients. On the other hand, an observation, not reported in the literature to our knowledge, was noted for the hypodermis thickness distribution over the sacrum. One subject (fig.2b) clearly showed thinning of HT from the lateral to medial spine. Possible causes might be a spinal deformation causing a shift in the hypodermis layer while the skin, loosely bonded to subjacent organs, can slide over and maintain the same thickness [39]. This highlights the importance of measuring the HT directly over the tip of the MSC instead of the thickest region as mentioned in our protocol. In fact, HT is considered as an important parameter affecting internal soft tissue response to load [23] and thus, PU risk. For the tissue stiffness parameters, median shear wave velocity for skin, hypodermis, and muscle was lower for the elderly group. Only for the muscle the difference showed statistical significance (p=0.001). In fact, physiologic aging is associated with a loss of muscle mass starting at the age of 30 [10]. This might be caused by the infiltration of fat tissue and connective tissue into skeletal muscle [52]. Previous studies suggest that this is associated with an increase in muscle stiffness [53] and, with continuous compression, a further increase in muscle stiffness leading to injury [54]. While our results seem contradictory, since we noted a decrease in shear wave velocity between the young and the elderly group, the signal was collected closer to the proximal attachment of the gluteus maximus (lateral to the sacrococcygeal region) rather than the muscle belly. Moreover, most studies, evaluating tissue stiffness and PU, focused on the variation of stiffness with loading [31], [54], [55]. The complexity and duration of the exam, especially for highrisk subjects, makes it impossible to evaluate a large number in a loading position. That is why we proposed in our study to evaluate tissue characteristics in an off-loading position and determine normal ranges within homogenous groups. While studies suggest that aging is associated with a decline in skin stiffness [9], [56] making it more susceptible to PU, there is no specific threshold value proposed for increased risk. On the other hand, sustained pressure application was associated with an increase in tissue stiffness [31], [57], [58]. The two subjects presenting maximum and minimum skin/hypodermis baseline shear wave velocity in the elderly group (fig2.a; fig2.b) were overweight (BMI > 25 kg/m²). It is known that BMI values have an impact on the biomechanical behavior of tissues [59], [60], further investigations are needed to evaluate changes in tissue elasticity associated with BMI changes. Also the mean values of sSWE and hSWE over the sacrum of the elderly group $(2.22 \pm 0.55 \text{ m/s})$ and $1.98 \pm 0.33 \text{ m/s}$

313

314

315

316

317

318

319

320

321

322

323

324

325

326

327

328

329

330

331

332

333

334

335

336

337

338

339

respectively) are close to values reported in the literature (2.5 m/s and 1.8 m/s respectively) for a similar sample of nine healthy volunteers with a mean age of 70.1 ± 4.8 years [31].

3. Limits and perspectives

The lack of reliability of measures is the main limit of our study. This is mainly related to: difficulty in repeating acquisitions on the same anatomic level, definition of parameters, lack of signal stability, and ultrasound expertise. Also, the patient's prone position might be problematic for higher risk subjects. The sample size and the number of operators is also a limitation of this study. However, the protocol we developed is clinically feasible and can be easily proposed to evaluate patients at bedside. The relatively easy palpation of the anatomic landmark (PSIS) allows the exam to be conducted by any physician or nurse. The perspectives include a review of the protocol to increase reliability and an evaluation of higher risk elderly in nursing homes. Also, this protocol can quantify all layers' characteristics including bone, muscle, hypodermis, and skin using only US and SWE. This might serve in - patient specific - finite element modeling since quantifying tissue strain and stress distribution over a bony prominence is essential in determining an injury threshold [23], [55], [61].

Conclusion

In this study, we developed a protocol using US and SWE to assess bone and tissue characteristics over the sacrum in the context of PU prevention in elderly. It is the first protocol that combines assessment of all layers over bony prominences using only one imaging technique.

The protocol's reliability was evaluated on a sample of young adults and then tested on a group of healthy older subjects. We provided a thorough description of anatomic landmarks on palpation and US visualization to ensure reproducibility and real clinical application. However, reliability was not satisfactory and further improvements of the protocol are needed. The results comparing the young to healthy older age group suggested that changes related only to age might affect tissue thickness and elasticity more than bone morphology, but this cannot be generalized or quantified before increasing reliability and sample size. On the other hand, an observation in one of the subjects of the elderly group was not found in the literature: a heterogeneous distribution of the hypodermis thickness over the

36/	sacrum. In order to evaluate the use of this tool for PU risk assessment, it is essential to test it on a high-risk sample
368	like elderly in nursing homes or long hospital stay.
369	Finally, our recommendations for the scientific community - when using US and SWE - are:
370	- anatomic palpation and US recognition using the curvilinear probe.
371	- report exact anatomic region and provide proof on the US image.
372	- when measuring thickness and SWE ensure that acquisition is taken pressure free directly over the bone
373	prominence and not in the surrounding region.
374	- results cannot be generalized before testing for reliability.
375	
376	Acknowledgement
377	This project has received funding from the European Union's Horizon 2020 research and innovation program under
378	the Marie Skłodowska-Curie grant agreement No. 811965.
379	
380	Conflict of interest
381	None
382	
383	APPENDIX 1
384	Ultrasound and SWE protocol
385	Position and anatomic landmarks
386	The volunteer is asked to lie down in the prone position with a cushion under the pubis to reduce lumbar lordosis. The
387	examiner inspects the skin to identify any redness/swelling over the sacral region. Then, he palpates the posterior
388	superior iliac spine (PSIS) and recognizes the continuation of intergluteal cleft representing the midline of the spine.
389	
390	
391	

392 Curvilinear probe

The curvilinear probe allows a large field of view and better visualization of deep layers. After applying gel on the skin or the probe, the examiner scans the sacral region between the two PSIS in B-mode transverse view. The MSC appears as a reverse V-shaped hyperechoic contour (fig.1a). Sliding the probe lateral to the midline allows the recognition of the round shaped PSIS (fig.1a). An image is captured showing the MSC and PSIS. The region is marked over the skin with a marker or medical tape.

NB: if PSIS is not visible on US the use of sagittal view of the sacrum allows to recognize the anatomic site of the MSC. The examiner can align the site in the middle of the US image and then rotate the probe 90 degrees to return to transverse view.

Linear probe

The linear probe is used to assess the superficial layers over the MSC. A thick layer of gel is applied directly on the midline of the marked level. The probe is then applied in the transverse B-mode view with minimum pressure. Artefacts from air bubbles appear as a linear hypoechoic signal perpendicular to skin layers. The examiner eliminates air bubbles using the probe or by adding and spreading the gel again. An image is captured showing the skin and adipose tissue, and the thick layer of gel over the skin (fig.1b).

The linear probe is also used in SWE mode at the same level with a thick gel layer and minimum pressure. The region of interest (ROI) covering the skin and adipose tissue is chosen, and the examiner waits for a homogeneous signal on the screen, increasing/decreasing elasticity range matching tissue stiffness. One measurement is three videos in SWE of 10 seconds each (or more if signal fluctuates). The last acquisition in SWE mode, for the gluteus maximus muscle, is taken lateral to the sacro-coccygeal region using the same procedure. The anatomic landmark is the sacral horns and sacro-coccygeal ligament described as the "frog sign". The muscle fibers are described as horizontal echoic lines under the skin and hypodermis (fig1.c).

418 References

- 419 [1] NPIAP/EPUAP/PPPIA, Prevention and Treatment of Pressure Ulcers/Injuries: Clinical practice Guideline. The
 420 International Guideline., Emily Haesler. Australia, 2019.
- Z. Moore and S. Cowman, "Pressure ulcer prevalence and prevention practices in care of the older person in the Republic of Ireland," *Journal of Clinical Nursing*, vol. 21, no. 3–4, pp. 362–371, 2012, doi: https://doi.org/10.1111/j.1365-2702.2011.03749.x.
- T. E. Børsting, C. R. Tvedt, I. J. Skogestad, T. I. Granheim, C. L. Gay, and A. Lerdal, "Prevalence of pressure ulcer and associated risk factors in middle- and older-aged medical inpatients in Norway," *Journal of Clinical Nursing*, vol. 27, no. 3–4, pp. e535–e543, Feb. 2018, doi: 10.1111/jocn.14088.
- 427 [4] K. Agrawal and N. Chauhan, "Pressure ulcers: Back to the basics," *Indian J Plast Surg*, vol. 45, no. 2, pp. 244–254, 2012, doi: 10.4103/0970-0358.101287.
- 429 [5] R. M. Allman, P. S. Goode, N. Burst, A. A. Bartolucci, and D. R. Thomas, "Pressure ulcers, hospital complications, and disease severity: impact on hospital costs and length of stay," *Adv Wound Care*, vol. 12, no. 1, pp. 22–30, Feb. 1999.
- 431 [6] M. Situm, M. Kolić, and S. Spoljar, "[QUALITY OF LIFE AND PSYCHOLOGICAL ASPECTS IN PATIENTS WITH 432 CHRONIC LEG ULCER]," *Acta Med Croatica*, vol. 70, no. 1, pp. 61–63, Mar. 2016.
- Z. E. Moore and D. Patton, "Risk assessment tools for the prevention of pressure ulcers," *Cochrane Database Syst Rev*,
 vol. 2019, no. 1, Jan. 2019, doi: 10.1002/14651858.CD006471.pub4.
- 435 [8] K. Balzer, C. Pohl, T. Dassen, and R. Halfens, "The Norton, Waterlow, Braden, and Care Dependency Scales: comparing
 436 their validity when identifying patients' pressure sore risk," *J Wound Ostomy Continence Nurs*, vol. 34, no. 4, pp. 389–
 437 398, Aug. 2007, doi: 10.1097/01.WON.0000281655.78696.00.
- 438 [9] G. R. Boss and J. E. Seegmiller, "Age-Related Physiological Changes and Their Clinical Significance," *West J Med*, vol. 135, no. 6, pp. 434–440, Dec. 1981.
- C. A. Harms, D. Cooper, and H. Tanaka, "Exercise physiology of normal development, sex differences, and aging,"
 Compr Physiol, vol. 1, no. 4, pp. 1649–1678, Oct. 2011, doi: 10.1002/cphy.c100065.
- 442 [11] A. L. Oliveira, Z. Moore, T. O Connor, and D. Patton, "Accuracy of ultrasound, thermography and subepidermal moisture in predicting pressure ulcers: a systematic review," *J Wound Care*, vol. 26, no. 5, pp. 199–215, May 2017, doi: 10.12968/jowc.2017.26.5.199.
- 445 [12] S. Grubbs *et al.*, "The Effect of High Frequency Ultrasound on the Prevention of Pressure Ulcers in Long-term Care
 446 Patients," *The Internet Journal of Academic Physician Assistants*, vol. 7, no. 1, Dec. 2008, Accessed: Jul. 14, 2021.
 447 [Online]. Available: https://ispub.com/IJAPA/7/1/11804
- K. N. Scafide, M. C. Narayan, and L. Arundel, "Bedside Technologies to Enhance the Early Detection of Pressure
 Injuries: A Systematic Review," *Journal of Wound Ostomy & Continence Nursing*, vol. 47, no. 2, pp. 128–136, Apr. 2020,
 doi: 10.1097/WON.00000000000000626.
- 451 [14] C. w. j. Oomens, M. Broek, B. Hemmes, and D. l. Bader, "How does lateral tilting affect the internal strains in the sacral region of bed ridden patients? A contribution to pressure ulcer prevention," *Clinical Biomechanics*, vol. 35, pp. 7–13, Jun. 2016, doi: 10.1016/j.clinbiomech.2016.03.009.
- 454 [15] A. Levy, K. Kopplin, and A. Gefen, "An air-cell-based cushion for pressure ulcer protection remarkably reduces tissue 455 stresses in the seated buttocks with respect to foams: Finite element studies," *Journal of Tissue Viability*, vol. 23, no. 1, pp. 456 13–23, Feb. 2014, doi: 10.1016/j.jtv.2013.12.005.

- 457 [16] R. M. A. Al-Dirini, M. P. Reed, J. Hu, and D. Thewlis, "Development and Validation of a High Anatomical Fidelity FE

 458 Model for the Buttock and Thigh of a Seated Individual," *Ann Biomed Eng*, vol. 44, no. 9, pp. 2805–2816, Sep. 2016, doi: 10.1007/s10439-016-1560-3.
- V. Luboz, M. Petrizelli, M. Bucki, B. Diot, N. Vuillerme, and Y. Payan, "Biomechanical modeling to prevent ischial pressure ulcers," *J Biomech*, vol. 47, no. 10, pp. 2231–2236, Jul. 2014, doi: 10.1016/j.jbiomech.2014.05.004.
- 462 [18] E. Linder-Ganz, N. Shabshin, Y. Itzchak, and A. Gefen, "Assessment of mechanical conditions in sub-dermal tissues during sitting: A combined experimental-MRI and finite element approach," *Journal of Biomechanics*, vol. 40, no. 7, pp. 1443–1454, Jan. 2007, doi: 10.1016/j.jbiomech.2006.06.020.
- J. S. Akins *et al.*, "Feasibility of freehand ultrasound to measure anatomical features associated with deep tissue injury risk," *Med Eng Phys*, vol. 38, no. 9, pp. 839–844, Sep. 2016, doi: 10.1016/j.medengphy.2016.04.026.
- J. M. Swaine *et al.*, "Adaptation of a MR imaging protocol into a real-time clinical biometric ultrasound protocol for persons with spinal cord injury at risk for deep tissue injury: A reliability study," *Journal of Tissue Viability*, vol. 27, no. 1, pp. 32–41, Feb. 2018, doi: 10.1016/j.jtv.2017.07.004.
- 470 [21] A. Macron, H. Pillet, J. Doridam, A. Verney, and P.-Y. Rohan, "Development and evaluation of a new methodology for 471 the fast generation of patient-specific Finite Element models of the buttock for sitting-acquired deep tissue injury 472 prevention," *Journal of Biomechanics*, vol. 79, pp. 173–180, Oct. 2018, doi: 10.1016/j.jbiomech.2018.08.001.
- J. Doridam, A. Macron, C. Vergari, A. Verney, P.-Y. Rohan, and H. Pillet, "Feasibility of sub-dermal soft tissue deformation assessment using B-mode ultrasound for pressure ulcer prevention," *J Tissue Viability*, vol. 27, no. 4, pp. 238–243, Nov. 2018, doi: 10.1016/j.jtv.2018.08.002.
- 476 [23] A. Macron *et al.*, "Is a simplified Finite Element model of the gluteus region able to capture the mechanical response of the internal soft tissues under compression?," *Clinical Biomechanics*, vol. 71, pp. 92–100, Jan. 2020, doi: 10.1016/j.clinbiomech.2019.10.005.
- S. Gabison, K. Hayes, K. E. Campbell, J. M. Swaine, and B. C. Craven, "Ultrasound imaging of tissue overlying the
 ischial tuberosity: Does patient position matter?," *Journal of Tissue Viability*, vol. 28, no. 4, pp. 179–185, Nov. 2019, doi: 10.1016/j.jtv.2019.07.001.
- 482 [25] S. E. Sonenblum, D. Seol, S. H. Sprigle, and J. M. Cathcart, "Seated buttocks anatomy and its impact on biomechanical risk," *Journal of Tissue Viability*, Jan. 2020, doi: 10.1016/j.jtv.2020.01.004.
- 484 [26] L. Paluch, E. Nawrocka-Laskus, J. Wieczorek, B. Mruk, M. Frel, and J. Walecki, "Use of Ultrasound Elastography in the Assessment of the Musculoskeletal System," *Pol J Radiol*, vol. 81, pp. 240–246, May 2016, doi: 10.12659/PJR.896099.
- J. Bercoff, M. Tanter, and M. Fink, "Supersonic shear imaging: a new technique for soft tissue elasticity mapping," *IEEE Transactions on Ultrasonics, Ferroelectrics, and Frequency Control*, vol. 51, no. 4, pp. 396–409, Apr. 2004, doi: 10.1109/TUFFC.2004.1295425.
- J.-F. Deprez, E. Brusseau, J. Fromageau, G. Cloutier, and O. Basset, "On the potential of ultrasound elastography for pressure ulcer early detection," *Medical Physics*, vol. 38, no. 4, pp. 1943–1950, 2011, doi: 10.1118/1.3560421.
- 491 [29] G. Dubois *et al.*, "Reliable protocol for shear wave elastography of lower limb muscles at rest and during passive stretching," *Ultrasound Med Biol*, vol. 41, no. 9, pp. 2284–2291, Sep. 2015, doi: 10.1016/j.ultrasmedbio.2015.04.020.
- 493 [30] R. M. S. Sigrist, J. Liau, A. E. Kaffas, M. C. Chammas, and J. K. Willmann, "Ultrasound Elastography: Review of Techniques and Clinical Applications," *Theranostics*, vol. 7, no. 5, pp. 1303–1329, 2017, doi: 10.7150/thno.18650.
- G. Schäfer, G. Dobos, L. Lünnemann, U. Blume-Peytavi, T. Fischer, and J. Kottner, "Using ultrasound elastography to monitor human soft tissue behaviour during prolonged loading: A clinical explorative study," *Journal of Tissue Viability*, vol. 24, no. 4, pp. 165–172, Nov. 2015, doi: 10.1016/j.jtv.2015.06.001.

- 498 [32] R. Mansur, L. Peko, N. Shabshin, L. Cherbinski, Z. Neeman, and A. Gefen, "Ultrasound elastography reveals the relation 499 between body posture and soft-tissue stiffness which is relevant to the etiology of sitting-acquired pressure ulcers," 500 *Physiol. Meas.*, vol. 41, no. 12, p. 124002, Jan. 2021, doi: 10.1088/1361-6579/abc66d.
- 501 [33] C. Vergari *et al.*, "Intervertebral disc characterization by shear wave elastography: An in vitro preliminary study," *Proc* 502 Inst Mech Eng H, vol. 228, no. 6, pp. 607–615, Jun. 2014, doi: 10.1177/0954411914540279.
- [34] K. Mcgraw and S. P. Wong, "Forming Inferences About Some Intraclass Correlation Coefficients," *Psychological Methods*, vol. 1, pp. 30–46, Mar. 1996, doi: 10.1037/1082-989X.1.1.30.
- 505 [35] M. A. Bujang, "A simplified guide to determination of sample size requirements for estimating the value of intraclass correlation coefficient: A review," *Archives of Orofacial Sciences*, vol. 12, pp. 1–11, Jun. 2017.
- J. J. Hebert, S. L. Koppenhaver, E. C. Parent, and J. M. Fritz, "A systematic review of the reliability of rehabilitative ultrasound imaging for the quantitative assessment of the abdominal and lumbar trunk muscles," *Spine (Phila Pa 1976)*, vol. 34, no. 23, pp. E848-856, Nov. 2009, doi: 10.1097/BRS.0b013e3181ae625c.
- 510 [37] T. K. Koo and M. Y. Li, "A Guideline of Selecting and Reporting Intraclass Correlation Coefficients for Reliability 511 Research," *J Chiropr Med*, vol. 15, no. 2, pp. 155–163, Jun. 2016, doi: 10.1016/j.jcm.2016.02.012.
- [38] M. Jones, A. Dobson, and S. O'Brian, "A graphical method for assessing agreement with the mean between multiple
 observers using continuous measures," *International Journal of Epidemiology*, vol. 40, no. 5, pp. 1308–1313, Oct. 2011,
 doi: 10.1093/ije/dyr109.
- 515 [39] "Skin. Mescher A.L.(Ed.)," in Junqueira's Basic Histology Text and Atlas, 16e, Book, Section vols., New York, NY:
 516 McGraw Hill, 2021. Accessed: May 17, 2021. [Online]. Available:
 517 accessmedicine.mhmedical.com/content.aspx?aid=1180414032
- 518 [40] J. S. Cheng and J. K. Song, "Anatomy of the sacrum," *Neurosurgical Focus*, vol. 15, no. 2, pp. 1–4, Aug. 2003, doi: 10.3171/foc.2003.15.2.3.
- [41] M.-P. Baron-Sarrabère, A. Micheau, and C. Cyteval, "Sacrum, coccyx, articulations sacro-iliaques: technique
 radiologique et aspects normaux," //www.em-premium.com/data/traites/rx/30-60680/, Sep. 2016, Accessed: Dec. 27,
 2021. [Online]. Available: https://ezproxy.usj.edu.lb:2170/article/1083162
- M. Serafin-Król and A. Maliborski, "Diagnostic errors in musculoskeletal ultrasound imaging and how to avoid them," *J Ultrason*, vol. 17, no. 70, pp. 188–196, Sep. 2017, doi: 10.15557/JoU.2017.0028.
- 525 [43] A. Gefen, "Risk factors for a pressure-related deep tissue injury: a theoretical model," *Med Bio Eng Comput*, vol. 45, no. 6, pp. 563–573, Jun. 2007, doi: 10.1007/s11517-007-0187-9.
- [44] R. S. Candadai and N. P. Reddy, "Stress distribution in a physical buttock model: Effect of simulated bone geometry,"
 Journal of Biomechanics, vol. 25, no. 12, pp. 1403–1411, Dec. 1992, doi: 10.1016/0021-9290(92)90054-5.
- M. A. Gibney, C. H. Arce, K. J. Byron, and L. J. Hirsch, "Skin and subcutaneous adipose layer thickness in adults with diabetes at sites used for insulin injections: implications for needle length recommendations," *Current Medical Research and Opinion*, vol. 26, no. 6, pp. 1519–1530, Jun. 2010, doi: 10.1185/03007995.2010.481203.
- 532 [46] J. J. Lee *et al.*, "Fat Thickness as a Risk Factor for Infection in Lumbar Spine Surgery," *Orthopedics*, vol. 39, no. 6, pp.
 533 e1124–e1128, Nov. 2016, doi: 10.3928/01477447-20160819-05.
- 534 [47] R. Guo, X. Xiang, and L. Qiu, "Shear-wave elastography assessment of gluteal muscle contracture," *Medicine* 635 (*Baltimore*), vol. 97, no. 44, Nov. 2018, doi: 10.1097/MD.00000000013071.
- Finite Element Modeling of Limbs," p. 4.

 P. Escobar, S. Wittles, S. Asfour, and L. Latta, "Mechanical Characteristics of Muscle, Skin and Fat Elastic Moduli for Finite Element Modeling of Limbs," p. 4.

- 538 [49] B. L. Riggs *et al.*, "Population-Based Study of Age and Sex Differences in Bone Volumetric Density, Size, Geometry, and Structure at Different Skeletal Sites," *Journal of Bone and Mineral Research*, vol. 19, no. 12, pp. 1945–1954, Dec. 2004, doi: 10.1359/jbmr.040916.
- 541 [50] C. Lasagni and S. Seidenari, "Echographic assessment of age-dependent variations of skin thickness," *Skin Research and Technology*, vol. 1, no. 2, pp. 81–85, 1995, doi: 10.1111/j.1600-0846.1995.tb00022.x.
- 543 [51] E. Yalcin, M. Akyuz, B. Onder, H. Unalan, and I. Degirmenci, "Skin thickness on bony prominences measured by ultrasonography in patients with spinal cord injury," *J Spinal Cord Med*, vol. 36, no. 3, pp. 225–230, May 2013, doi: 10.1179/2045772312Y.0000000088.
- 546 [52] R. McCormick and A. Vasilaki, "Age-related changes in skeletal muscle: changes to life-style as a therapy,"

 547 *Biogerontology*, vol. 19, no. 6, pp. 519–536, 2018, doi: 10.1007/s10522-018-9775-3.
- 548 [53] H. Rahemi, N. Nigam, and J. M. Wakeling, "The effect of intramuscular fat on skeletal muscle mechanics: implications for the elderly and obese," *J R Soc Interface*, vol. 12, no. 109, p. 20150365, Aug. 2015, doi: 10.1098/rsif.2015.0365.
- [54] A. Gefen, N. Gefen, E. Linder-Ganz, and S. S. Margulies, "In Vivo Muscle Stiffening Under Bone Compression Promotes
 Deep Pressure Sores," *Journal of Biomechanical Engineering*, vol. 127, no. 3, pp. 512–524, Jan. 2005, doi:
 10.1115/1.1894386.
- 553 [55] E. Linder-Ganz, N. Shabshin, Y. Itzchak, Z. Yizhar, I. Siev-Ner, and A. Gefen, "Strains and stresses in sub-dermal tissues of the buttocks are greater in paraplegics than in healthy during sitting," *Journal of Biomechanics*, vol. 41, no. 3, pp. 567–580, 2008, doi: 10.1016/j.jbiomech.2007.10.011.
- 556 [56] S. Luebberding, N. Krueger, and M. Kerscher, "Mechanical properties of human skin in vivo: a comparative evaluation in 300 men and women," *Skin Research and Technology*, vol. 20, no. 2, pp. 127–135, May 2014, doi: 10.1111/srt.12094.
- 558 [57] A. Gefen, "The biomechanics of sitting-acquired pressure ulcers in patients with spinal cord injury or lesions," 559 *International Wound Journal*, vol. 4, no. 3, pp. 222–231, 2007, doi: 10.1111/j.1742-481X.2007.00330.x.
- [58] N. Shoham and A. Gefen, "Deformations, mechanical strains and stresses across the different hierarchical scales in weight-bearing soft tissues," *Journal of Tissue Viability*, vol. 21, no. 2, pp. 39–46, May 2012, doi: 10.1016/j.jtv.2012.03.001.
- 563 [59] R. Sopher, J. Nixon, C. Gorecki, and A. Gefen, "Exposure to internal muscle tissue loads under the ischial tuberosities 564 during sitting is elevated at abnormally high or low body mass indices," *Journal of Biomechanics*, vol. 43, no. 2, pp. 280– 565 286, Jan. 2010, doi: 10.1016/j.jbiomech.2009.08.021.
- J. J. Elsner and A. Gefen, "Is obesity a risk factor for deep tissue injury in patients with spinal cord injury?," *Journal of Biomechanics*, vol. 41, no. 16, pp. 3322–3331, Dec. 2008, doi: 10.1016/j.jbiomech.2008.09.036.
- 568 [61] S. Loerakker *et al.*, "The effects of deformation, ischemia, and reperfusion on the development of muscle damage during
 569 prolonged loading," *Journal of Applied Physiology*, vol. 111, no. 4, pp. 1168–1177, Jul. 2011, doi:
 570 10.1152/japplphysiol.00389.2011.

571

572

573

574

List of figures

Figure 1	US acquisition protocol of the sacral region in the transverse view. In B-mode: the medial sacral crest (arrow) at the level of the PSIS (black triangle) (a), skin (arrow) and adipose tissue (white triangle) over MSC (b); in SWE mode: the skin and adipose tissue (c), gluteus maximus muscle (star) (d).
Figure 2	Agreement plots with the mean of measurements for the intra-image and inter-image analyses for the 8 parameters.
Figure 3	Observations in the older group: lowest and highest skin/hypodermis SWE signal (a,b respectively), hypodermis heterogeneous thickness distribution over the MSC (double arrow) (c).

List of tables

Table 1	Description of parameter measurement post acquisition using a customized MATLAB algorithm
Table 2	Reliability assessment results with Intraclass correlation coefficient ICC for both intra-image and inter-image analysis for both operators: 1 the physician and 2 the engineer.
Table 3	Mean of each parameter for the young adults group and healthy elderly, normality using Shapiro-wilk test and comparison using Student's t-test