

The use of TNF- α antagonists in tuberculosis to control severe paradoxical reaction or immune reconstitution inflammatory syndrome: a case series and literature review

Lucas Armange, Adèle Lacroix, Paul Petitgas, Cédric Arvieux, Caroline Piau-Couapel, Patrice Poubeau, Matthieu Revest, Pierre Tattevin

▶ To cite this version:

Lucas Armange, Adèle Lacroix, Paul Petitgas, Cédric Arvieux, Caroline Piau-Couapel, et al.. The use of TNF- α antagonists in tuberculosis to control severe paradoxical reaction or immune reconstitution inflammatory syndrome: a case series and literature review. European Journal of Clinical Microbiology and Infectious Diseases, 2023, 42 (4), pp.413-422. 10.1007/s10096-023-04564-2 . hal-04016411

HAL Id: hal-04016411 https://hal.science/hal-04016411

Submitted on 5 May 2023

HAL is a multi-disciplinary open access archive for the deposit and dissemination of scientific research documents, whether they are published or not. The documents may come from teaching and research institutions in France or abroad, or from public or private research centers. L'archive ouverte pluridisciplinaire **HAL**, est destinée au dépôt et à la diffusion de documents scientifiques de niveau recherche, publiés ou non, émanant des établissements d'enseignement et de recherche français ou étrangers, des laboratoires publics ou privés.

1	The use of TNF-α antagonists in tuberculosis to control severe paradoxical
2	reaction or immune reconstitution inflammatory syndrome: a case series and
3	literature review
4	Lucas Armange, ^{1,2} Adèle Lacroix, ³ Paul Petitgas, ¹ Cédric Arvieux, ¹ Caroline Piau-Couapel, ⁴
5	Patrice Poubeau, ² Matthieu Revest, ¹ Pierre Tattevin ¹
6	¹ Infectious diseases and intensive care unit, Pontchaillou University Hospital, Rennes, France
7	² Infectious diseases, Saint-Pierre Hospital, La Réunion, France
8	³ Infectious diseases, General Hospital, Avignon, France
9	⁴ Microbiology, Pontchaillou University Hospital, Rennes, France
10	
11	Running Head: TNF- α antagonists in tuberculosis to control severe paradoxical reaction
12	
13	Corresponding author:
14	Prof. Pierre Tattevin, MD, PhD
15	Infectious diseases and intensive care unit, Pontchaillou Hospital, University Rennes-1, F-
16	35033, Rennes, France.
17	e-mail : pierre.tattevin@chu-rennes.fr
18	
19	Word count: 2798
20	
21	

22 ABSTRACT

BACKGROUND: Paradoxical reaction (PR) and immune reconstitution inflammatory
syndrome (IRIS) are common complications of tuberculosis treatment. Corticosteroids are firstline treatment for severe PR or IRIS, particularly neurological.

26 METHODS: We report four cases of severe PR or IRIS during tuberculosis treatment who

27 required TNF- α antagonists, and identified 20 additional cases through literature review.

28 **RESULTS:** They were 14 women and 10 men, with a median age of 36 years [interquartile range, 28-52]. Twelve were immunocompromised before tuberculosis: untreated HIV infection 29 30 (n=6), or immunosuppressive treatment (TNF- α antagonists, n=5; tacrolimus, n=1). Tuberculosis was mostly neuromeningeal (n=15), pulmonary (n=10), lymph node (n=6), and 31 miliary (n=6), multi-susceptible in 23 cases. PR or IRIS started after a median time of 6 weeks 32 (IQR, 4-9) following anti-tuberculosis treatment start, and consisted primarily of tuberculomas 33 (n=11), cerebral vasculitis (n=8), and lymphadenitis (n=6). First-line treatment of PR or IRIS 34 was high dose corticosteroids in 23 cases. TNF-a antagonists were used as salvage treatment in 35 all cases, with infliximab (n=17), thalidomide (n=6), and adalimumab (n=3). All patients 36 improved, but 6 had neurological sequelae, and 4 had TNF- α antagonist-related severe adverse 37 38 events.

39 CONCLUSIONS: TNF-α antagonists are safe and effective as salvage or corticosteroid40 sparing therapeutic for severe PR or IRIS during tuberculosis treatment.

41

42 Keywords. TNF-α antagonists; tuberculosis; paradoxical reaction; immune reconstitution
43 inflammatory syndrome; infliximab

44

45 Introduction

Patients with tuberculosis may develop paradoxical reaction (PR) while on anti-tuberculosis 46 treatment, especially those with neuromeningeal tuberculosis. The pathway of PR is close to 47 the immune reconstitution inflammatory syndrome (IRIS), primarily reported in 48 immunocompromised HIV-infected patients when they start antiretrovirals (ARV), or in 49 patients with iatrogenic immunosuppression, when their immunosuppressive treatment is 50 interrupted: Both PR and IRIS imply an exacerbated immune response to infectious antigens. 51 Diagnostic criteria,¹ and guidelines for management have been proposed.^{2,3} In HIV-infected 52 53 patients IRIS occur in 8-45% of patients, with a median delay of two weeks after ARV start.⁴ Most experts recommend symptomatic treatment for non-severe tuberculosis-related PR and 54 IRIS (ie, not life-threatening, no neurological manifestation), and high-dose corticosteroids as 55 first-line treatment otherwise.^{5,6} 56

57 When this first-line treatment fails, or in patients who relapse during corticosteroids doses 58 tapering, TNF- α antagonists may be considered as salvage treatment, given the primary role of 59 TNF- α in the immune response to tuberculosis, despite the fear that it may jeopardize the control 60 of tuberculosis. We report four cases of TNF- α antagonists use for severe PR or IRIS and 61 performed a systematic literature review to better characterize their efficacy and tolerability in 62 this indication.

63

64 Methods

Rennes University Hospital is a 1800-bed referral centre for complex tuberculosis in western France (population catchment area, 1 million inhabitants). We extracted all cases of tuberculosis disease managed between 2010 and 2020 in adults from a computerized database. Among the 823 patients identified, three (0.4%) received TNF- α antagonists. We identified a fourth

3

69 unpublished case from La Réunion island, a French oversea territory in Indian Ocean. Data 70 were collected from medical files on a standardized questionnaire, and anonymized in line with 71 the French regulation for data collection. All patients provided informed consent. Data collected 72 included demographics, comorbidities with a special focus on immunosuppressive diseases and 73 treatments, the characteristics and the management of tuberculosis and tuberculosis-related PR 74 or IRIS, and the outcome.

75 We performed a systematic literature review, on PUBMED (NCBI databases) looking for any case of tuberculosis-related PR or IRIS treated by TNF-α antagonists. Pediatric cases (age 76 <18 years) were excluded. Patients treated with TNF- α antagonists before tuberculosis and who 77 developed IRIS following discontinuation of TNF-a antagonists were included if TNF-a 78 antagonists were reintroduced as a treatment of tuberculosis-related IRIS. The search strategy 79 "IMMUNE RECONSTITUTION **INFLAMMATORY** 80 used the following terms: SYNDROME" REACTION."; "TUBERCULOSIS" OR "PARADOXICAL 81 OR "MYCOBACTERIUM TUBERCULOSIS"; " TNF-α INHIBITORS" OR " TNF-α 82 ANTAGONIST" OR "INFLIXIMAB" OR "ADALIMUMAB" OR "ETANERCEPT" OR 83 "THALIDOMIDE". We also reviewed the citations of main articles to identify additional cases. 84 Qualitative data are reported as numbers (%), and quantitative data as medians [interquartile 85 range]. 86

87

88 **Results**

89 *Case reports*

Case 1: A 33-year-old HIV-negative woman who grew up in Cambodia presented with weight
 loss, fever, dyspnea and confusion. Chest CT scan revealed apical lung mass, and respiratory
 samples yielded multi-susceptible *Mycobacterium tuberculosis*. Brain magnetic resonance

4

imaging (MRI) studies showed thickening of the meninges. On cerebrospinal fluid (CSF) 93 analysis, white cells count was 160/mm³ (98% lymphocytes), protein 2.25 g/L, glucose 3.3 94 mmol/L (glycemia, 5.7 mmol/L), with a positive PCR for *M. tuberculosis*. Isoniazid, rifampicin, 95 and pyrazinamide were started along with prednisolone, 1 mg/kg/day during 4 weeks, and the 96 confusion resolved within the first week. On week 5, while prednisolone dose was tapered to 97 0.75 mg/kg/day, confusion relapsed. Brain MRI found a non-communicating hydrocephalus, 98 with brain vasculitis. We performed a ventriculo-peritoneal shunt (VPS) with septostomy, and 99 she received a three-day course of high-dose dexamethasone, followed by prednisolone 1 100 mg/kg/day. Her neurological status did not return to normal with cognitive disorders, and motor 101 102 deficit of the left lower limb. Control MRI at 3 months revealed cerebral and medullar tuberculomas with perilesional edema (Figure 1). We introduced thalidomide (50 mg t.i.d.) for 103 two months, with an additional three-day course of high-dose dexamethasone, again followed 104 105 by prednisolone 1 mg/kg/day, and she gradually improved. Five months later, when prednisolone dose was tapered to 0.75 mg/kg/day, the left lower limb motor deficit reappeared, 106 107 and MRI revealed worsening of brain and medullar lesions. Intravenous infliximab was started (10 mg/kg every month during 3 months), and she dramatically improved, clinically and on 108 imaging studies, which allowed to prednisolone dose tapering to 0.25 mg/kg/day. Two months 109 110 after the third perfusion of infliximab, a ptosis appeared and brain MRI revealed worsening of brain lesions with perilesional edema. Prednisolone was increased to 1 mg/kg/day and 111 infliximab monthly infusions (10 mg/kg) were restarted, for an additional 6 months. 112 113 Prednisolone was tapered to 5 mg/day. Five months after the last injection, clinical condition and MRI had dramatically improved. Prednisolone was slowly tapered and stopped 2 months 114 after. Five years later, she remained with mild neurological sequels. 115

116 *Case 2:* A 27-year-old HIV-negative man who grew up in Guinea was admitted with fever,
117 headache, confusion, and orchitis. Brain imaging revealed non-communicating hydrocephalus.

On CSF analysis, white cells count was 860/mm³ (80% lymphocytes), protein 3.76 g/L, glucose 118 0.96 mmol/L (glycemia, 5.8 mmol/L), and tests for tuberculosis on CSF, including PCR and 119 cultures, returned negative. Biopsy of the epididymis yielded pan-susceptible *M. tuberculosis*. 120 We performed ventriculo-septostomy with VPS, and started isoniazid, rifampicin, 121 pyrazinamide, and prednisolone, 1 mg/kg/day. He gradually improved, and prednisolone was 122 tapered during the second month (daily dose decreased by 25% every week), and stopped after 123 124 2 months. After 6 months, he developed left hemiparesis. MRI revealed one cerebellar and one extra-axial tuberculoma with brainstem compression (Figure 2). We started high dose 125 dexamethasone, followed by 3 monthly intravenous infusions of infliximab (10 mg/kg) along 126 127 with prednisolone, 1 mg/kg/day during one month, followed by slow tapering (10% decrease every week). The patient gradually improved, with no sequelae at a follow-up of 3 years after 128 all treatments were stopped. 129

Case 3: A 26-year-old HIV-negative woman who grew up in Serbia was admitted for asthenia, 130 night sweats, fever, and blurred vision, while she was pregnant (13 weeks). Her past medical 131 132 history was remarkable for severe Crohn disease, treated by adalimumab and prednisolone. Respiratory samples yielded pan-susceptible M. tuberculosis. Ophthalmologic examination was 133 suggestive of tuberculosis-related uveitis. We started isoniazid, rifampicin, pyrazinamide, and 134 prednisolone (1 mg/kg/day during one month, with gradual tapering by 25% each week during 135 the second month), and adalimumab was stopped. She dramatically improved and the 136 pregnancy went well, but 17 days after delivery, she presented abdominal pain, contracture, 137 fever and hypotension. She underwent emergency laparotomy which revealed granulomatous 138 peritonitis. Per-operative and respiratory samples tested negative for tuberculosis by PCR and 139 140 cultures. She spontaneously improved and was diagnosed with post-pregnancy IRIS. Six months later, she developed enlarged supraclavicular lymph nodes with a 37 mm presternal 141 mass on CT scan (Figure 3). Biopsy of the presternal mass revealed necrotizing epithelioid 142

granulomas with acid-fast bacilli after Ziehl-Neelsen stain and positive tuberculosis PCR, but 143 negative cultures. As the patient presented no complaint, and the investigations were suggestive 144 of IRIS, she received no treatment. Three years later, she developed enlargement of cervical 145 and supraclavicular lymph nodes. CT scan revealed multiple collections (cervical, thoracic, 146 pleural, peritoneal, hepatic). Test for tuberculosis on respiratory samples returned negative, and 147 lymph nodes returned to normal. Six months later (i.e., 4.5 years after the end of antituberculosis 148 treatment), cervical lymph nodes increased again, with the reappearance of the pre-sternal mass. 149 PCR test for tuberculosis was still positive on a biopsy, with no genetic resistance to isoniazid 150 and rifampicin. In line with the patient wish, we restarted isoniazid, rifampicin, pyrazinamide, 151 152 associated with three monthly infusions of infliximab (5 mg/kg). She completed a 6-month 153 course of antituberculosis treatment, but enlarged lymph nodes and the presternal mass remained stable at one year, still asymptomatic. 154

Case 4: A 61-year-old HIV-negative woman, who grew up in Mayotte, was admitted for fever, 155 weight loss, and dyspnea. Her past medical history was remarkable for meningeal bleeding 156 157 following ruptured brain aneurysm, complicated by hydrocephalus treated by a VPS. Chest radiography and CT scan on admission revealed unilateral moderate pleural effusion, with 158 lymphocytic and exudative pleural fluid (3900 white cells/mm³ with 69% lymphocytes, protein 159 45 g/L). Respiratory samples and pleural fluid tested negative for tuberculosis on microscopic 160 examination and cultures. Four months later, she complained of abdominal pain. CT scan 161 revealed a 10 cm-abdominal collection encompassing the VPS tip. The collection was 162 percutaneously drained, and microbiological tests, including tests for tuberculosis, returned 163 negative. The collection relapsed, and required surgical resection 8 months later. Histological 164 165 studies of the collection wall revealed necrotizing giganto-cellular epithelioid granuloma suggestive of tuberculosis, but microscopic examination and cultures for tuberculosis returned 166 negative. Two months later, she was readmitted for fever and status epilepticus. On CSF 167

analysis, white cells count was 1100/mm³ (91% lymphocytes), protein 6 g/L, glucose 2.9 168 169 mmol/L (glycemia, 9.6 mmol/L), but all tests for tuberculosis on CSF, including PCR and cultures, returned negative. Brain MRI showed hydrocephalus and vasculitis, VPS was replaced 170 by external ventricular catheter, followed by a ventriculoatrial shunt (VAS). Finally, PCR test 171 for tuberculosis retrospectively performed from the granulomatous abdominal collection wall 172 returned positive. She was treated with isoniazid, rifampicin, pyrazinamide, ethambutol and 173 174 moxifloxacin, associated with intravenous dexamethasone, 10 mg x 4/day, and her neurological status improved. Every attempt to decrease corticosteroids was followed by deterioration of her 175 neurological status associated with worsening of brain imaging and CSF analysis. She received 176 177 3 injections of infliximab (5 mg/kg every 2 weeks), and dramatically improved, clinically, on CSF analysis, and on imaging studies. She was transferred to a rehabilitation department. 178

179 *Literature review*

Our literature review identified 16 reports of tuberculosis-related PR or IRIS treated by TNF-a 180 181 antagonists, with a total of 20 cases reported. The characteristics of these cases, merged with the 4 reported above, are presented in Tables 1 and 2. They were 14 women (including two 182 pregnant women), and 10 men, with a median age of 36 years [28-52]. Twelve were 183 immunocompromised before tuberculosis diagnosis: Six were HIV-infected, all uncontrolled 184 (median CD4 count, 67/mm³ [30-121]), mostly because HIV infection was diagnosed as the 185 same time as tuberculosis (n=4). Six additional patients were immunocompromised due to 186 immunosuppressive treatment: Five were on TNF- α antagonists for rheumatic diseases (n=3), 187 or Crohn disease (n=2), and one on tacrolimus for sarcoidosis. 188

Tuberculosis was mostly neuromeningeal (n=15), pulmonary (n=10), lymph node (n=6), and miliary (n=6), multi-susceptible in all cases tested (23/23). Treatment included isoniazid, rifampicin, pyrazinamide, and ethambutol in all cases, in addition to moxifloxacin in 4 cases, and corticosteroids in 16 cases. Overall, PR or IRIS started after a median time of 6 weeks [4-

193 9] following anti-tuberculosis treatment start. More precisely, the median time from 194 tuberculosis treatment start to PR onset was 4 weeks [4-7] in immunocompetent patients, mostly 195 (9/12, 75%) during corticosteroids tapering. In untreated HIV-infected patients, median time 196 from ARV start to IRIS onset was 2 weeks [2-2]. For patients previously on TNF- α antagonist, 197 median time from TNF- α antagonist discontinuation to IRIS onset was 3 months [2-3].

PR or IRIS included tuberculomas (n=11), cerebral vasculitis (n=8), lymph nodes 198 enlargement (n=6), hydrocephalus (n=5), meningitis (n=3), arthritis (n=2), spondylodiscitis, 199 brain abscess, pneumonia, lung nodules, lung abscess, chylothorax, peritonitis, and kidney 200 granuloma (one patient each). First-line treatment of PR or IRIS was high-dose corticosteroids 201 202 in 23 cases: dexamethasone (n=10), methylprednisolone (n=4), prednisone (n=4), prednisolone (n=3), or not specified (n=2). TNF- α antagonists were used as second-line treatment for PR or 203 IRIS in all cases, with infliximab (n=17), thalidomide (n=6), and adalimumab (n=3), with 204 heterogenous regimens in terms of doses and intervals. All patients improved clinically, and 205 20/24 (83%) improved on follow-up imaging studies: MRI (n=16), CT (n=3), or PET scan 206 207 (n=1). One patient died, for unrelated reason. Six patients had neurological sequelae, and four 208 had TNF- α antagonist-related severe adverse events: peripheral neuropathy (thalidomide, n=3), and hypersensitivity (infliximab, n=1). 209

210

211 Discussion

The major findings of this case series and literature review on the use of TNF- α antagonists to control severe tuberculosis-related PR or IRIS are the followings: First, limited data are currently available, as we could only identify 20 cases through a systematic literature review. Although this small number is certainly an underestimate, as most cases have probably not been reported in the literature, it reflects that use of TNF- α antagonists in this indication is probably

rare, restricted to corticosteroid-resistant cases, or as corticosteroid-sparing regimen in case of 217 218 corticosteroid-dependence. Second, CNS involvement is a key factor in the pathogenesis of severe PR or IRIS. Indeed, 15/24 patients (63%) developed severe PR or IRIS while they were 219 treated for neuromeningeal tuberculosis, while the proportion of tuberculosis with CNS 220 involvement is 2-4%.7 In addition, CNS is also the primary site for severe PR or IRIS 221 manifestations, with at least one CNS complication in 16/24 (67%) of cases, primarily 222 223 tuberculomas (n=11), cerebral vasculitis (n=8), and hydrocephalus (n=5). Third, TNF- α antagonists were only prescribed as second-line treatment, after different regimens of 224 corticosteroids, mostly for PR or IRIS of early onset (median time from tuberculosis treatment 225 226 start, 6 weeks [IQR 4-9]). Fourth, infliximab was the main TNF- α antagonists in this indication (17/24, 71%), with a striking heterogeneity in terms of dose per injection (3 to 10 mg/kg), 227 intervals (2 to 4 weeks), and total duration (1 day,⁸ to 9 months). Fifth, despite TNF- α 228 229 antagonists have been used as salvage treatment in the most complicated PR or IRIS, the outcome was good in most cases, with 100% rate of improvement, and good tolerability. This 230 is particularly remarkable, given that 50% of patients (12/24) were immunocompromised prior 231 to TNF-a antagonists start, and none experienced uncontrolled tuberculosis following TNF-a 232 antagonists use for severe PR or IRIS. 233

234 TNF- α is a pro-inflammatory and immunoregulatory cytokine, playing a major role in adaptive immunity against *M. tuberculosis*: it enhances the release of pro-inflammatory 235 cytokines IL-1 and IL-6, stimulates phagocytosis by leukocytes, and recruits various immune 236 cells around the infectious foci. In latent tuberculosis infection, TNF-a is of paramount 237 importance for granulomas genesis, which allows to control M. tuberculosis replication and 238 239 dissemination. This key role is illustrated by the disproportionate incidence of tuberculosis disease following initiation of TNF-a antagonists in patients with untreated latent tuberculosis 240 infection.9 Conversely, PR and IRIS are characterized by an excess of pro-inflammatory 241

10

cytokines (TNF-α, IL-1, IL-6), not compensated by anti-inflammatory cytokines (IL-10).¹⁰ This 242 243 observation lead to the hypothesis that TNF- α antagonists would be appropriate to control corticoid-resistant PR or IRIS, with the benefit of selective action on the main cytokine 244 involved, contrarily to the broad effect of corticosteroids on the immune system. However, the 245 powerful and long-lasting effect of TNF-a antagonists may lead to the progression of 246 tuberculosis due to the loss of TNF- α activity. The literature review is quite reassuring in this 247 regard: Indeed, we did not identify a single case of uncontrolled tuberculosis associated with 248 the use of TNF- α antagonists as salvage treatment of PR or IRIS. 249

Overall, the tolerability of TNF- α antagonists was good, with the notable exception of 250 thalidomide. The incidence of severe adverse event was 5.9% (1/17) in patients treated with 251 infliximab (hypersensitivity), as compared to 50% (3/6) in those treated with thalidomide 252 (peripheral neuropathy). Of note thalidomide has been only used for the first cases, in our series 253 (case #1) as well as in the literature, with no report of thalidomide use over the last 8 years in 254 255 this indication. All recent cases received infliximab. The high risk of peripheral neuropathy, 256 combined with the difficulty to detect this severe adverse event early due to the high prevalence of neurological impairment in these patients advocate against the use of thalidomide for severe 257 PR or IRIS. We would recommend infliximab as the preferential TNF- α antagonist in this 258 indication. The fact that most cases of PR and IRIS had a favourable outcome with a large 259 heterogeneity of infliximab dose, and duration, suggests that PR and IRIS control does not 260 necessarily requires high dose, or prolonged duration of infliximab. In our opinion, first-line 261 treatment could be subcutaneous infliximab, 5 mg/kg at week 0, 2, and 6. A maintenance 262 regimen (eg, 5 mg/kg every 8 weeks), may be indicated in the most severe or refractory cases. 263

This study has limitations, primarily due to study design, and limited sample size. As the study was retrospective and observational, we may have failed to collect important data, and several biases may have occurred. The follow-up was not standardized (median 12 months [12-

12], range 6-144 months): Although we could collect data after at least 12 months of follow-up 267 268 for 16/24 patients, we may have missed late relapses, or delayed adverse events related to TNFα antagonists. Finally, publication bias is of particular concern: Indeed, case reports are more 269 likely to be submitted, and accepted for publication, when the outcome is favourable, which 270 limits the interpretation of cumulative findings extracted from single case reports. However, 271 our study - by far the largest to date – adds a brick in the wall by demonstrating that the use of 272 273 TNF- α antagonists as salvage treatment for severe cortico-resistant PR or IRIS – primarily infliximab - has been associated with good outcomes in most cases, with 100% rate of 274 improvement, good tolerability, and no emergence of uncontrolled tuberculosis disease. 275

276

277 Acknowledgements

The authors would like to thank the patients who participated in the study, and the health careworkers who took care of them.

280 The authors have no competing interests to declare that are relevant to the content of this article.

281 The authors did not receive support from any organization for the submitted work.

Table 1. Patients treated with TNF- α antagonists for severe paradoxical reaction or immune reconstitution inflammatory syndrome (case reports and literature review)

Author, year	Sex, age (years)	Immuno suppression	Tuberculosis (TB) sites	TB treatment	Time from treatment to PR or IRIS onset	PR or IRIS Manifestations	First line corticosteroid	TNF- α antagonists	Outcome	Follow-up, months
Roberts, 2003 [11]	F, 23	No	Pulmonary, CNS, lymph nodes	IREP	ND	Tuberculoma, visual pathway compression	Dexamethasone (dose not specified)	Thalidomid 50 mg bid (duration not available)	Improved, with sequelae (hemianopsia)	12
Roberts, 2003 [11]	F, 37	No	CNS	IREP	8 weeks	Tuberculoma, CNS vasculitis	Dexamethasone (dose not specified)	Thalidomid 50 mg tid (9 months)	Improved, but unrelated death (stroke)	9
Blackmore, 2008 [12]	F, 42	No	Miliary, CNS	IREP	4 weeks	Tuberculoma	Methylprednisolone 1 g/day	Infliximab 10 mg/kg/month (3 months)	Improved, no sequelae	12
Wallis, 2009 [13]	F, 29	Rheumatoid arthritis (adalimumab)	Pulmonary	IREP	2 weeks	Severe pneumonia	Methylprednisolone 2 mg/kg/day	Adalimumab (restart)	Improved, no sequelae	ND
O'Dowd, 2011 [14]	M, 28	Crohn disease (infliximab)	Lymph nodes	IREP	8 weeks	Lymph nodes, pulmonary abscess	Prednisolone 40 mg/day	Infliximab (restart)	Improved, no sequelae	12
Jorge, 2012 [15]	M, 20	Juvenile idiopathic arthritis (infliximab)	Miliary, CNS	IREP, MXF	12 weeks	Tuberculoma, CNS vasculitis, hydrocephalus	Dexamethasone (dose not specified)	Infliximab (restart)	Improved, no sequelae	12
Lee, 2012 [16]	M, 63	No	CNS	IREP	1 week	Meningitis, hydrocephalus	Dexamethasone 20 mg/day	Adalimumab 40 mg every 2 months (6 months)	Improved, with sequelae (cognitive)	12
Vandecasteele , 2012 [17]	M, 58	Rheumatic disease (infliximab)	Pulmonary, lymph nodes	IREP	12 weeks	CNS vasculitis	Dexamethasone 12 mg/day	Infliximab (restart)	Improved, no sequelae	12
Brunel, 2012 [18]	F, 19	HIV	ND	IREP	28 weeks	Lymph nodes, kidney granuloma	Prednisone 2 mg/kg/day	Thalidomid 100 mg/day (14 months)	Improved, no sequelae	12
De La Riva, 2013 [19]	F, 35	No	Pulmonary, CNS	IREP	6 weeks	Tuberculoma	Dexamethasone (dose not specified)	Thalidomid 100 mg bid (8 months)	Improved, with sequelae (ataxia)	12
Fourcade, 2014 [20]	F, 51	HIV	CNS	IREP	4 weeks	Tuberculoma, meningitis	Methylprednisolone 2 mg/kg/day	Thalidomid 100 mg/day, then 50 mg/day (5 months)	Improved, no sequelae	ND
Richaud, 2015 [21]	M, 30	HIV	Lymph nodes	IREP, MXF	6 weeks	Lymph nodes, spondylo-discitis	Corticosteroids (molecule and dose not specified)	Infliximab 5 mg/kg/month (6 months)	Improved, no sequelae	ND
Molton, 2015 [22]	F, 60	No	CNS	IREP	4 weeks	CNS vasculitis, brain abscesses	Dexamethasone (dose not specified)	Infliximab 10 mg/kg/month (3 months)	Improved, with sequelae (cognitive)	12
Molton, 2015 [22]	F, 32	No	Miliary, CNS, laryngeal	IREP	4 weeks	Tuberculoma, hydrocephalus	Prednisolone 60 mg/day	Infliximab 5 mg/kg/2 weeks (2 months)	Improved, no sequelae	12

Hsu, 2016 [8]	M, 41	HIV	Miliary, pulmonary, articular	IREP	8 weeks	Lung nodules, arthritis, chylothorax	Prednisone 80 mg/day	Infliximab 4 mg/kg one injection	Improved, no sequelae	ND
Hsu, 2016 [8]	M, 42	HIV	Pulmonary, lymph nodes	IREP	6 weeks	Lymph nodes	Prednisone 50 mg/day	Infliximab 5 mg/kg/2 weeks (6 weeks)	Improved, no sequelae	ND
Lwin, 2018 [23]	M, 51	HIV	Miliary, CNS	IREP	6 weeks	Meningitis, CNS vasculitis	Prednisolone 60 mg/day	Infliximab* then adalimumab 40 mg/2 weeks (3 months)	Improved, no sequelae	ND
Santin, 2020 [24]	F, 53	Sarcoidosis (tacrolimus)	Pulmonary, CNS	IREP	5 weeks	Tuberculoma	Dexamethasone 24 mg/day	Infliximab 300 mg/kg 3 injections (2 months)	Improved, no sequelae	12
Santin, 2020 [24]	M, 19	No	CNS	IREP, MXF	4 weeks	Tuberculoma, CNS vasculitis, hydrocephalus	Dexamethasone (dose not specified)	Infliximab 3 mg/kg/month (6 months)	Improved, with sequelae (deafness)	12
Eshag, 2020 [25]	F, 55	No	Lymph nodes	IREP	3 weeks	Arthritis, lymph nodes	Prednisone 60 mg/day	Infliximab 5mg/kg/month (9 months)	Improved, no sequel	12
Case 1 (Rennes)	F, 33	No	Pulmonary, CNS	IREP	4 weeks	CNS vasculitis, hydrocephalus tuberculoma	Methylprednisolone 3 mg/kg/day	Thalidomid** then Infliximab 10 mg/kg/month (9 months)	Improved, with sequelae (common oculomotor nerve and left lower limb paresis)	144
Case 2 (Rennes)	M, 27	No	Genital, CNS	IREP	16 weeks	Tuberculoma	Dexamethasone 10 mg/day	Infliximab 10 mg/kg/month (3 months)	Improved, no sequelae	84
Case 3 (Rennes)	F, 26	Crohn disease (adalimumab)	Miliary, pulmonary, ocular	IREP	24 weeks	Peritonitis, lymph nodes, multiple collections	-	Infliximab 5 mg/kg/month (3 months)	Stable (10 years)	120
Case 4 (Reunion Island)	F, 61	No	Pulmonary, abdominal, CNS	IREP, MXF	9 weeks	Status epilepticus, CNS vasculitis	Corticosteroids (molecule and dose not specified)	Infliximab 5 mg/kg/2 weeks (6 weeks)	Initial improvement (6 months), ongoing early rehabilitation	6

PR, paradoxical reaction; IRIS, immune reconstitution inflammatory syndrome; CNS, central nervous system; IREP, isoniazid rifampicin ethambutol pyrazinamide; MXF, moxifloxacine; IRIS, immune reconstitution inflammatory syndrome; TB, Tuberculosis

*Infliximab 300 mg/2 weeks (1 month), then adalimumab

**Thalidomide 50 mg tid during 2 months, then infliximab

	Paradoxical	Immune re			
	reaction (PR)	inflammator	Total		
	(<i>n</i> =12)	(IRIS,	<i>n</i> =12)	(<i>n</i> =24)	
		HIV-infected	Others		
		(n=6)	(n=6)		
Female sex n/N	9/12	2/6	3/6	14/24 (58%)	
Age, median (IQR)	36 (31-56)	42 (33-49)	29 (27-47)	36 (28-52)	
Tuberculosis features					
Neuromeningeal	11/12	2/6	2/6	15/24 (63%)	
Pulmonary	4/12	2/6	4/6	10/24 (42%)	
Lymph nodes	2/12	2/6	2/6	6/24 (25%)	
Miliary	2/12	2/6	2/6	6/24 (25%)	
Others [£]	3/12	2/6	1/6	6/24 (25%)	
Tuberculosis treatment					
Standard anti-tuberculosis drugs	12/12	5/5*	6/6	23/23*	
Early corticosteroids	11/12	2/6	3/6	16/24 (67%)	
Characteristics of PR or IRIS					
Single occurrence	9/12	3/6	4/6	16/24 (67%)	
Prolonged (> 1 year) or recurrent	3/12	3/6	2/6	8/24 (33%)	
Median time of onset, weeks (IQR)					
- after tuberculosis treatment start	4 (4-7) *	6 (6-8)	10 (6-12)	6 (4-9)*	
- after antiretroviral treatment start	-	2 (2-2)	-	-	
- after TNF- α antagonists stop	-	-	12 (8-12)	-	
Onset during corticosteroids tapering	9/12	2/6	2/6	13/24 (54%)	
Treatment of PR or IRIS §					
High-dose corticosteroids	12/12	6/6	5/6	23/24 (96%)	
Infliximab	8/12	4/6	5/6	17/24 (71%)	
Adalimumab	1/12	1/6	1/6	3/24 (13%)	
Thalidomide	4/12	2/6	0/6	6/24 (25%)	
Outcome					
Initial improvement	12/12	6/6	6/6	24/24	
Sequelae	6/11**	0/6	0/6	6/23* (26%)	
TNF- α antagonist severe adverse events	2/12	1/6	1/6	4/24 (17%)	

Table 2. Paradoxical reaction and immune reconstitution inflammatory syndrome

* missing data; £ Others: abdominal (n=2), ocular, genital, laryngeal, articular (one patient each); § One patient had infliximab then adalimumab; one had thalidomide then infliximab; ** cognitive disorders (n=2), paralysis of common oculomotor nerve and paresis of left lower limb (one patient), deafness, hemianopsia, ataxia (one patient each). One patient with missing data because still in early rehabilitation.

Figure 1. Case report #1: Evolution of cerebral and medullar lesions on infliximab. Sagittal and axial gadolinium-enhanced T1-weighted sequences on magnetic resonance imaging.

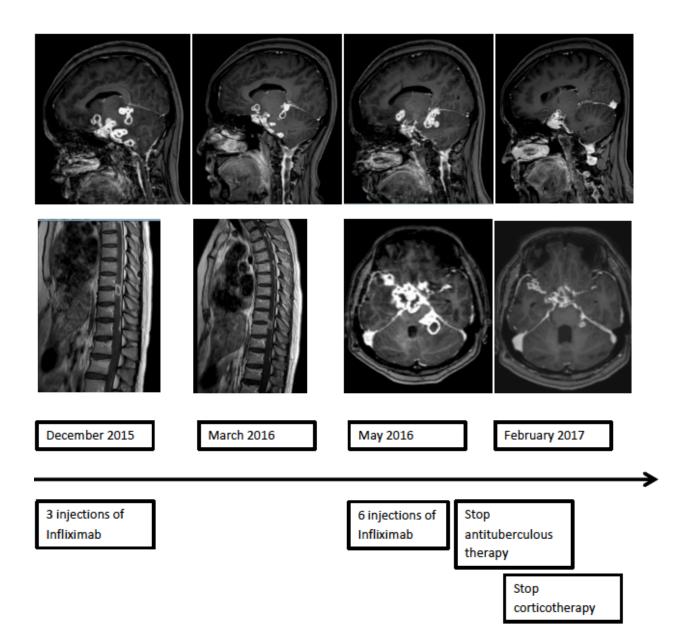

Figure 2. Case report #2: Evolution of cerebellar tuberculoma after 3 injections of infliximab. Sagittal gadolinium-enhanced T1-weighted sequences on magnetic resonance imaging.

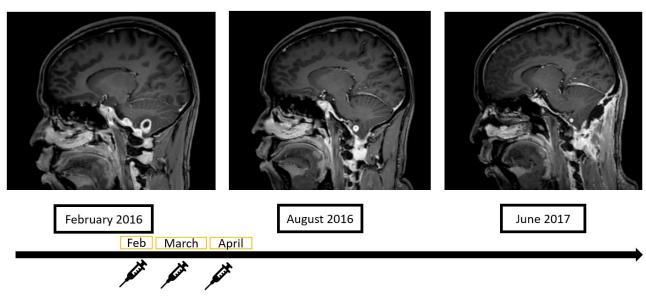

Infliximab 3 injections

Figure 3. Case report #3: Chest and abdominal contrast-enhanced, axial CT scan. A five-year follow-up of intra-abdominal and presternal collections.

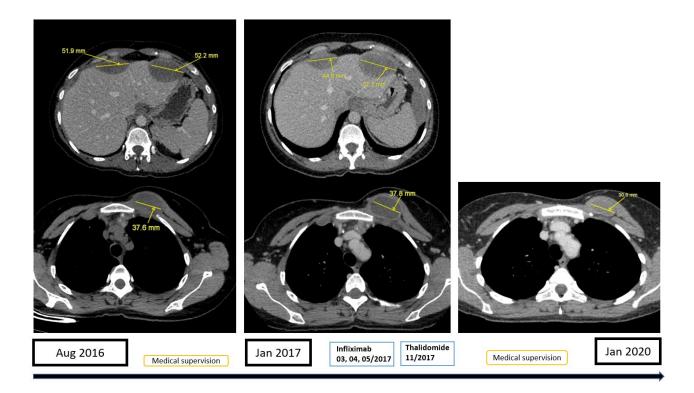

References

- Shelburne S a. I, Hamill RJ, Rodriguez-Barradas MC, Greenberg SB, Atmar RL, Musher DM, et al. Immune Reconstitution Inflammatory Syndrome: Emergence of a Unique Syndrome During Highly Active Antiretroviral Therapy. Medicine (Baltimore). 2002;81(3):213-27.
- European AIDS Clinical Society. EACS. Guidelines for the management of people living with HIV in Europe V.11. 2021. https://www.eacsociety.org/media/guidelines-11.1_final_09-10.pdf Accessed on December 2022
- Consolidated Guidelines on HIV Prevention, Testing, Treatment, Service Delivery and Monitoring: Recommendations for a Public Health Approach. World Health Organization ; 2021. https://www.who.int/publications/i/item/9789240031593 Accessed on December 2022
- Groupe des experts « Prise en charge médicale des personnes infectées par le VIH » sous l'égide du CNS (Conseil National du Sida), Rapport Morlat ; 2018. https://cns.sante.fr/wpcontent/uploads/2018/05/experts-vih infections.pdf *Accessed on December 2022*
- Breton G, Bourgarit A, Pavy S, Bonnet D, Martinez V, Duval X, et al. Treatment for tuberculosis-associated immune reconstitution inflammatory syndrome in 34 HIVinfected patients. Int J Tuberc Lung Dis. 2012;16(10):1365-70.
- Meintjes G, Wilkinson RJ, Morroni C, Pepper DJ, Rebe K, Rangaka MX, et al. Randomized placebo-controlled trial of prednisone for paradoxical tuberculosisassociated immune reconstitution inflammatory syndrome. AIDS. 2010;24(15):2381-90.
- 7. Furin J, Cox H, Pai M. Tuberculosis. Lancet. 2019;393(10181):1642-56.

- Hsu DC, Faldetta KF, Pei L, Sheikh V, Utay NS, Roby G, et al. A Paradoxical Treatment for a Paradoxical Condition: Infliximab Use in Three Cases of Mycobacterial IRIS. Clin Infect Dis. 2016;62(2):258-61.
- Zhang Z, Fan W, Yang G, Xu Z, Wang J, Cheng Q, et al. Risk of tuberculosis in patients treated with TNF-α antagonists: a systematic review and meta-analysis of randomised controlled trials. BMJ Open. 2017;7(3):e012567.
- Ravimohan S, Tamuhla N, Nfanyana K, Steenhoff AP, Letlhogile R, Frank I, et al. Robust Reconstitution of Tuberculosis-Specific Polyfunctional CD4+ T-Cell Responses and Rising Systemic Interleukin 6 in Paradoxical Tuberculosis-Associated Immune Reconstitution Inflammatory Syndrome. Clin Infect Dis. 2016;62(6):795-803.
- Roberts MTM, Mendelson M, Meyer P, Carmichael A, Lever AML. The use of thalidomide in the treatment of intracranial tuberculomas in adults: two case reports. J Infect. 2003;47(3):251-5.
- Blackmore TK, Manning L, Taylor WJ, Wallis RS. Therapeutic Use of Infliximab in Tuberculosis to Control Severe Paradoxical Reaction of the Brain and Lymph Nodes. Clin Infect Dis. 2008;47(10):e83-5.
- Wallis RS, van Vuuren C, Potgieter S. Adalimumab Treatment of Life-Threatening Tuberculosis. Clin Infect Dis. 2009;48(10):1429-32.
- O'Dowd C, Kewin P, Morris J, Cotton M. Tuberculosis complicated by immune reconstitution inflammatory syndrome in a patient on anti-TNFα therapy for Crohn's disease. BMJ Case Rep. 2011;2011:bcr0920103376.

- 15. Jorge JH, Graciela C, Pablo AP, Luis SHJ. A life-threatening central nervous systemtuberculosis inflammatory reaction nonresponsive to corticosteroids and successfully controlled by infliximab in a young patient with a variant of juvenile idiopathic arthritis. J Clin Rheumatol. 2012;18(4):189-91.
- 16. Lee HS, Lee Y, Lee SO, Choi SH, Kim YS, Woo JH, et al. Adalimumab treatment may replace or enhance the activity of steroids in steroid-refractory tuberculous meningitis. J Infect Chemother. 2012;18(4):555-7.
- 17. Vandecasteele SJ, De Vriese AS, Vanhooren GT. Reversion of cerebral artery stenoses due to tuberculomas with TNF-α antibodies. Clin Neurol Neurosurg. 2012;114(7):1016-8.
- Brunel AS, Reynes J, Tuaillon E, Rubbo PA, Lortholary O, Montes B, et al. Thalidomide for steroid-dependent immune reconstitution inflammatory syndromes during AIDS. AIDS. 2012;26(16):2110-2.
- de la Riva P, Urtasun M, Castillo-Trivino T, Camino X, Arruti M, Mondragón E, et al. Clinical response to thalidomide in the treatment of intracranial tuberculomas: case report. Clin Neuropharmacol. 2013;36(2):70-2.
- 20. Fourcade C, Mauboussin JM, Lechiche C, Lavigne JP, Sotto A. Thalidomide in the Treatment of Immune Reconstitution Inflammatory Syndrome in HIV Patients with Neurological Tuberculosis. AIDS. 2014;28(11):567-9
- 21. Richaud C, Ghosn J, Amazzough K, Poiree S, Lortholary O. Anti-tumor necrosis factor monoclonal antibody for steroid-dependent TB-IRIS in AIDS. AIDS. 2015;29(9):1117-9.
- 22. Molton J, Huggan P, Archuleta S. Infliximab therapy in two cases of severe neurotuberculosis paradoxical reaction. Med J Aust. 2015;202(3):156-7

- 23. Lwin N, Boyle M, Davis JS. Adalimumab for Corticosteroid and Infliximab-Resistant Immune Reconstitution Inflammatory Syndrome in the Setting of TB/HIV Coinfection. Open Forum Infect Dis. 2018;5(2):ofy027.
- 24. Santin M, Escrich C, Majòs C, Llaberia M, Grijota MD, Grau I. Tumor necrosis factor antagonists for paradoxical inflammatory reactions in the central nervous system tuberculosis. Medicine (Baltimore). 2020;99(43):e22626.
- 25. Eshagh D, Benali K, Dossier A, Chauveheid MP, Rouzaud D, Goulenok T, et al. Infliximab use for corticosteroid-resistant tuberculosis immune reconstitution inflammatory syndrome (TB-IRIS) in an immunocompetent patient. Infection. 2020;48(5):799-802.