



HAL
open science

A new score to stratify the risk in tricuspid regurgitation: the icing on the cake

Erwan Donal, Patrizio Lancellotti

► To cite this version:

Erwan Donal, Patrizio Lancellotti. A new score to stratify the risk in tricuspid regurgitation: the icing on the cake. *European Heart Journal Open*, 2022, 2 (6), pp.oeac068. 10.1093/ehjopen/oeac068 . hal-03886610

HAL Id: hal-03886610

<https://hal.science/hal-03886610>

Submitted on 23 Jan 2023

HAL is a multi-disciplinary open access archive for the deposit and dissemination of scientific research documents, whether they are published or not. The documents may come from teaching and research institutions in France or abroad, or from public or private research centers.

L'archive ouverte pluridisciplinaire **HAL**, est destinée au dépôt et à la diffusion de documents scientifiques de niveau recherche, publiés ou non, émanant des établissements d'enseignement et de recherche français ou étrangers, des laboratoires publics ou privés.



Distributed under a Creative Commons Attribution - NonCommercial 4.0 International License

A new score to stratify the risk in tricuspid regurgitation: the icing on the cake

Erwan Donal ^{1,*} and Patrizio Lancellotti^{2,3,4}

¹Service de Cardiologie—Hôpital Pontchaillou, Univ Rennes, CHU Rennes, Inserm, LTSI—UMR 1099, F-35033 Rennes, France; ²GIGA Cardiovascular Sciences, Department of Cardiology, University of Liege Hospital, CHU Sart Tilman, Avenue de l'Hôpital, n°1, 4000 Liege, Belgium; ³Gruppo Villa Maria Care and Research, Maria Cecilia Hospital, Via Corriera, 1, 48033 Cotignola, Ravenna, Italy; and ⁴Gruppo Villa Maria Care and Research, Maria Cecilia Hospital, Anthea Hospital, Via C. Rosalba 35/37, 70124 Bari, Italy

Handling Editor: Magnus Bäck

This editorial refers to ‘A validated score to predict 1-year and long-term mortality in patients with significant tricuspid regurgitation’, by A. Hochstadt *et al.*, <https://doi.org/10.1093/ehjopen/oeac067>.

It has long been the forgotten valve. The tricuspid valve and its regurgitation (TR) are increasingly recognized and understood.¹ Tricuspid regurgitation is primarily a secondary (functional) valvular regurgitation. It is mainly associated with right ventricular (RV) remodelling related to increased afterload and/or predominant right atrial dilatation.

Up the recent year, there was, so to speak, no well-defined and accepted treatment for TR. Surgery has not been widely used and published series have shown that in severe or overly severe patients, tricuspid valve surgery was associated with an unacceptable 30-day outcome.² Percutaneous tricuspid valve repair and replacement have become possible and prospective randomized studies are currently ongoing.³ No strong prognostic data are currently available, but the results of retrospective series and feasibility studies are promising.^{4,5}

Knowing the best indications and identifying the right procedure for the right candidate for correcting functional TR will likely be a challenge. The Tri-score derived from a surgical population showed us that the prognosis of TR patients was poor and that it could be estimated based on age ≥ 70 years, New York Heart Association Class III and IV, right-sided heart failure signs, daily dose of furosemide ≥ 125 mg, glomerular filtration rate < 30 mL/min, elevated bilirubin, left ventricular ejection fraction $< 60\%$, and moderate/severe RV dysfunction.⁶ The present work by Hochstadt *et al.*⁷ has to be highlighted as well and complements the Tri-score in a cohort of 1701 patients with significant TR treated conservatively. The mortality rate at 1 year was high and reached 31.3%.

First, the authors created a score which they then validated on an external population of 5141 patients.⁷ The risk score consisted of 11 parameters: age (0–3), body mass index ≤ 25 (0–1), history of liver disease (0–2), history of chronic lung disease (0–2), estimated glomerular filtration rate (0–5), haemoglobin (0–2), left ventricular ejection fraction (0–1), RV dysfunction (0–1), right atrial pressure (0–2), stroke volume index (0–1), and left ventricular end-diastolic diameter (0–1). In practice, the orientation of a patient towards a surgical or percutaneous option cannot be based on a simple and clear-cut decision-making process; at all costs, it involves a multidisciplinary approach.

The liver should be explored carefully, and the cardio-renal syndrome should be explored and controlled as much as possible.⁸

The stroke volume has also been underlined by Hochstadt *et al.* It has already been suggested and is probably important never to forget this independent prognostic value of this parameter which has been emphasized for the aortic valve stenosis but which should be reported and used in the decision-making process for all valvular heart disease.⁹

The right heart dysfunction is one of the main points to examine, although the how remains to be defined. Indeed, RV unloading due to TR makes it difficult to estimate RV function. In the study of Hochstadt *et al.*, RV function was assessed by tricuspid annular plane systolic excursion (TAPSE) or systolic tricuspid lateral annular velocity (RV *s'*) measured in the apical four-chamber view. However, these parameters are load-dependent and have many drawbacks. Currently, several authors have proposed the use of myocardial deformation (strain imaging), especially if corrected for the afterload (systolic pulmonary arterial pressure, sPAP) to obtain myocardial work.¹⁰ Unlike the ratio TAPSE/sPAP which has been widely used in heart failure, validation studies in TR are still needed.¹¹ This ratio testing the coupling between the pulmonary arteries and the RV seems easy to measure and very valuable. In a recent prospective multicentre study, it was shown that, in association with the right atrial size, a cut-off of 0.4 mm/mmHg predicted the risk of an event in patients with severe functional TR. More prospective and large cohorts should be explored to better understand how to ideally characterize the RV function in patients with TR and, as we do for left heart valvular disease, use these RV parameters to best select patients for intervention.

Characterizing the prognosis of patients with TR under conservative management vs. after an intervention are two different things. Hochstadt *et al.*⁷ discussed this very nicely in their manuscript. They also pointed out that their score could be combined with the Tri-score to help decide whether or not to offer an intervention to a specific patient.⁶ It is an important and difficult task and these scores or perhaps the clustering based on ‘sophisticated’ statistical approach could be extremely valuable for this TR population.

Symptoms of TR are vague and progress slowly. Patients start to complain mainly of asthenia and exercise-induced dyspnoea. In front of such unspecific symptoms and in the presence of significant TR, the cardiologist should know that a precise and complete evaluation of the 11 parameters of the score should (at least) be evaluated.¹²

The opinions expressed in this article are not necessarily those of the Editors of the *European Heart Journal Open* or of the European Society of Cardiology.

* Corresponding author. Tel: +33 299282525, Fax: +33 299282510, Email: erwan.donal@chu-rennes.fr

© The Author(s) 2022. Published by Oxford University Press on behalf of the European Society of Cardiology.

This is an Open Access article distributed under the terms of the Creative Commons Attribution-NonCommercial License (<https://creativecommons.org/licenses/by-nc/4.0/>), which permits non-commercial re-use, distribution, and reproduction in any medium, provided the original work is properly cited. For commercial re-use, please contact journals.permissions@oup.com



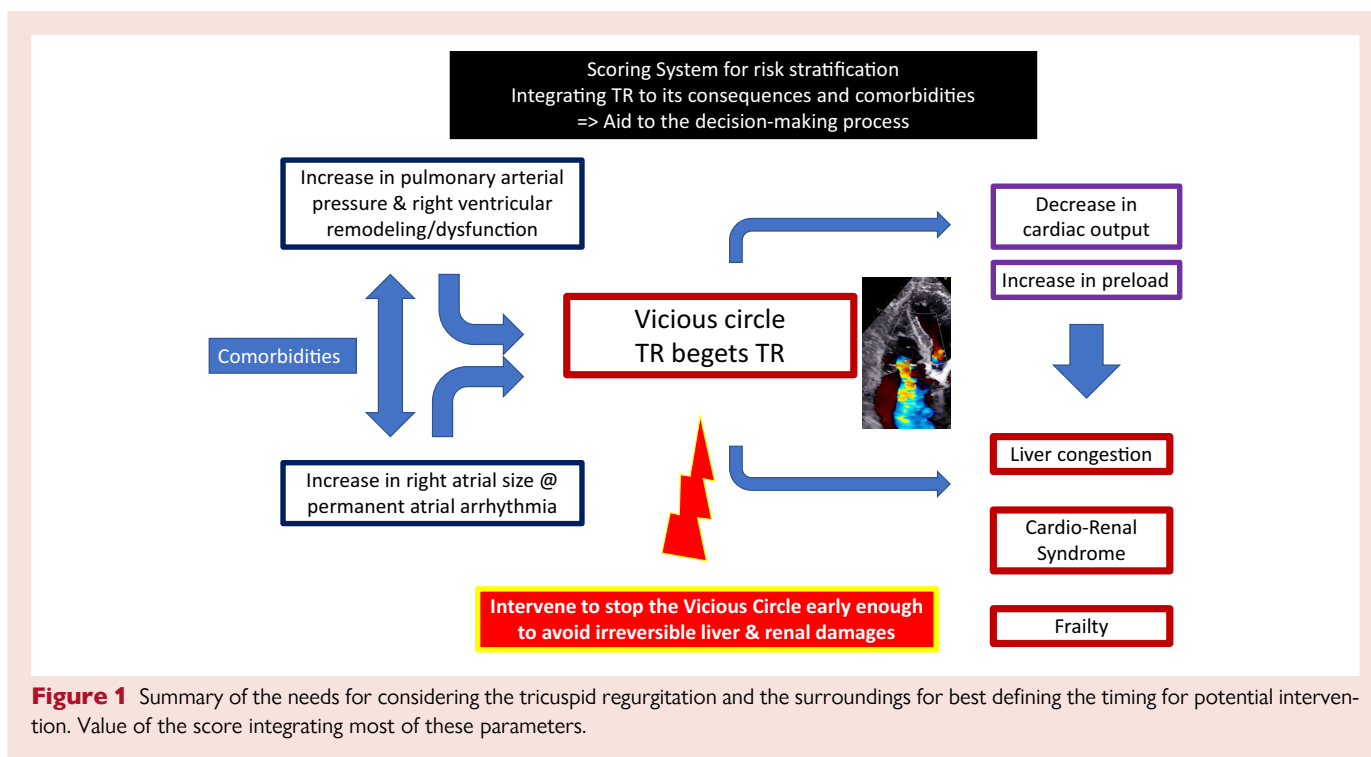

Our community should not wait for extreme symptoms and signs of right heart failure to discuss the potential need for intervention (Figure 1). There is a critical need to accurately predict individual mortality rates with conservative treatment to support individual decisions regarding the timing of surgery or transcatheter intervention.⁷ There is also a huge need to inform our medical community that the tricuspid valve should not be overlooked as it used to be the case.

Conflict of interest: General Electric Healthcare is providing research facilities to Rennes University Hospital through a contract with E.D.

References

- Guerin A, Dreyfus J, Le Tourneau T, Sportouch C, Lairez O, Eicher JC, Flécher E, Réant P, Donal E. Secondary tricuspid regurgitation: do we understand what we would like to treat? *Arch Cardiovasc Dis* 2019;**112**:642–651.
- Dreyfus J, Flagiello M, Bazire B, Eggenspieler F, Viau F, Riant E, Mbaki Y, Bohbot Y, Eyharts D, Senage T, Dubrulle H, Nicol M, Doguet F, Nguyen V, Coisne A, Le Tourneau T, Lavie-Badie Y, Tribouilloy C, Donal E, Tomasi J, Habib G, Selton-Suty C, Raffoul R, Lung B, Obadia JF, Messika-Zeitoun D. Isolated tricuspid valve surgery: impact of aetiology and clinical presentation on outcomes. *Eur Heart J* 2020;**41**:4304–4317.
- Donal E, Leurent G, Ganivet A, Lurz P, Coisne A, De Groote P, Lafitte S, Leroux L, Karam N, Biere L, Rouleau F, Sportouch C, Dreyfus J, Nejjari M, Josselin J-M, Anselmi A, Galli E, Bajoux E, Guerin P, Obadia J-F, Trochu J-N, Oger E. Multicentric randomized evaluation of a tricuspid valve percutaneous repair system (clip for the tricuspid valve) in the treatment of severe secondary tricuspid regurgitation Tri.Fr Design paper. *Eur Heart J Cardiovasc Imaging* 2021;jeab255.
- Praz F, Muraru D, Kreidel F, Lurz P, Besler C, Thiele H, Büttner P. Transcatheter treatment for tricuspid valve disease. *EuroIntervention* 2021;**17**:791–808.
- Lurz P, Stephan von Bardeleben R, Weber M, Sitges M, Sorajja P, Hausleiter J, Denti P, Trochu JN, Nabauer M, Tang GHL, Biaggi P, Ying SW, Trusty PM, Dahou A, Hahn RT, Nickenig G; TRILUMINATE Investigators. Transcatheter edge-to-edge repair for treatment of tricuspid regurgitation. *J Am Coll Cardiol* 2021;**77**:229–239.
- Dreyfus J, Audureau E, Bohbot Y, Lurz P, Besler C, Thiele H, Büttner P. TRI-SCORE: a new risk score for in-hospital mortality prediction after isolated tricuspid valve surgery. *Eur Heart J* 2022;**43**:654–662.
- Hochstadt A, Maor E, Ghantous E, Merdler I, Granot Y, Rubinshtein R, Banai S, Segev A, Kuperstein R, Topilsky Y. A validated score to predict one-year and long-term mortality in patients with significant tricuspid regurgitation. *Eur Heart J Open* 2022;2:oeac067.
- Karam N, Braun D, Mehr M, Orban M, Stocker TJ, Deseive S, Orban M, Hagl C, Nábauer M, Massberg S, Hausleiter J. Impact of transcatheter tricuspid valve repair for severe tricuspid regurgitation on kidney and liver function. *JACC Cardiovasc Interv* 2019;**12**:1413–1420.
- Chen E, L'Official G, Guerin A, Dreyfus J, Lavie-Badie Y, Sportouch C, Eicher JC, Maréchaux S, Le Tourneau T, Oger E, Donal E. Natural history of functional tricuspid regurgitation: impact of cardiac output. *Eur Heart J Cardiovasc Imaging* 2021;**22**:878–885.
- Prihadi EA, van der Bijl P, Dietz M, Abou R, Vollema EM, Marsan NA, Delgado V, Bax JJ. Prognostic implications of right ventricular free wall longitudinal strain in patients with significant functional tricuspid regurgitation. *Circ Cardiovasc Imaging* 2019;**12**:e008666.
- Karam N, Mehr M, Taramasso M, Besler C, Ruf T, Connelly KA, Weber M, Yzeiraj E, Schiavi D, Mangieri A, Vaskelyte L, Alessandrini H, Deuschl F, Brugger N, Ahmad H, Ho E, Biasco L, Orban M, Deseive S, Braun D, Gavazzoni M, Rommel KP, Pozzoli A, Frerker C, Nábauer M, Massberg S, Pedrazzini G, Tang GHL, Windecker S, Schäfer U, Kuck KH, Sievert H, Denti P, Latib A, Schofer J, Nickenig G, Fam N, von Bardeleben S, Lurz P, Maisano F, Hausleiter J. Value of echocardiographic right ventricular and pulmonary pressure assessment in predicting transcatheter tricuspid repair outcome. *JACC Cardiovasc Interv* 2020;**13**:1251–1261.
- Dietz MF, Prihadi EA, van der Bijl P, Ajmone Marsan N, Delgado V, Bax JJ. Prognostic implications of staging right heart failure in patients with significant secondary tricuspid regurgitation. *JACC Heart Fail* 2020;**8**:627–636.