

Irreversible electroporation and electrochemotherapy in oncology: State of the art

Jean-Pierre Tasu, David Tougeron, Marie-Pierre Rols

▶ To cite this version:

Jean-Pierre Tasu, David Tougeron, Marie-Pierre Rols. Irreversible electroporation and electrochemotherapy in oncology: State of the art. Diagnostic and Interventional Imaging, 2022, 103 (11), pp.499-509. 10.1016/j.diii.2022.09.009. hal-03842460

HAL Id: hal-03842460 https://hal.science/hal-03842460v1

Submitted on 10 Nov 2022

HAL is a multi-disciplinary open access archive for the deposit and dissemination of scientific research documents, whether they are published or not. The documents may come from teaching and research institutions in France or abroad, or from public or private research centers. L'archive ouverte pluridisciplinaire **HAL**, est destinée au dépôt et à la diffusion de documents scientifiques de niveau recherche, publiés ou non, émanant des établissements d'enseignement et de recherche français ou étrangers, des laboratoires publics ou privés.

Diagnostic and Interventional Imaging

Irreversible electroporation and electrochemotherapy in oncology: State of the art --Manuscript Draft--

Manuscript Number:	DIII-D-22-00339R3					
Article Type:	Review					
Keywords:	Electroporation; Electrochemotherapy; Cancer treatment; Interventional oncology					
Corresponding Author:	jean pierre Tasu, PhD, MD Universite de Poitiers Poitiers, FRANCE					
First Author:	jean pierre Tasu, PhD, MD					
Order of Authors:	jean pierre Tasu, PhD, MD					
	David Tougeron, MD, PhD					
	Marie-Pierre Rols, PhD					
Manuscript Region of Origin:	FRANCE					
Abstract:	Thermal tumor ablation techniques including radiofrequency, microwave, laser, high- intensity focused ultrasound and cryoablation are routinely used to treated liver, kidney, bone, or lung tumors. However, all these techniques are thermal and can therefore be affected by heat sink effect, which can lead to incomplete ablation, and thermal injuries of non-targeted tissues are possible. Under certain conditions, high voltage pulsed electric field can induce formation of pores in the cell membrane. This phenomenon, called electropermeabilization, is also known as "electroporation". Under certain conditions, electroporation can be irreversible, leading to cell death. Irreversible electroporation has demonstrated efficacy for the treatment of liver and prostate cancer, whereas data are scarce regarding pancreatic and renal cancers. During reversible electroporation, transient cell permeability can be used to introduce cytotoxic drugs into tumor cells (commonly bleomycin or cisplatin). Reversible electroporation used in conjunction with cytotoxic drugs shows promise in terms of oncological response, particularly for solid cutaneous and subcutaneous tumors such as melanoma. Irreversible and reversible electroporation are both not thermal ablation techniques and therefore open a new promising horizon for tumor ablation.					

Irreversible electroporation and electrochemotherapy in oncology: State of the art

Authors

Jean-Pierre Tasu ^{a,b}* David Tougeron ^c

Marie-Pierre Rols^d

Affiliations

^a Department of Diagnosis and interventional radiology, University Hospital of Poitiers,

86021 Poitiers, France

^b LaTim, UBO and INSERM 1101, University of Brest, 29000 Brest, France

^c Department of oncology and hepatogastroenterology, University Hospital of Poitiers, 86000

Poitiers, France

^d Institut de Pharmacologie et de Biologie Structurale, IPBS, Université de Toulouse, CNRS,

UPS, 31000 Toulouse, France

* Corresponding author: jean-pierre.tasu@chu-poitiers.fr

Irreversible electroporation and electrochemotherapy in oncology: State of the art

Abstract

Thermal tumor ablation techniques including radiofrequency, microwave, laser, high-intensity focused ultrasound and cryoablation are routinely used to treated liver, kidney, bone, or lung tumors. However, all these techniques are thermal and can therefore be affected by heat sink effect, which can lead to incomplete ablation, and thermal injuries of non-targeted tissues are possible. Under certain conditions, high voltage pulsed electric field can induce formation of pores in the cell membrane. This phenomenon, called electropermeabilization, is also known as "electroporation". Under certain conditions, electroporation can be irreversible, leading to cell death. Irreversible electroporation has demonstrated efficacy for the treatment of liver and prostate cancer, whereas data are scarce regarding pancreatic and renal cancers. During reversible electroporation, transient cell permeability can be used to introduce cytotoxic drugs into tumor cells (commonly bleomycin or cisplatin). Reversible electroporation used in conjunction with cytotoxic drugs shows promise in terms of oncological response, particularly for solid cutaneous and subcutaneous tumors such as melanoma. Irreversible and reversible electroporation are both not thermal ablation techniques and therefore open a new promising horizon for tumor ablation.

Key-words: Electroporation; Electrochemotherapy; Cancer treatment; Interventional oncology

Abbreviations

DNA: Deoxyribonucleic acid ECT: Electrochemotherapy FOLFIRINOX: Combination of folinic acid, fluorouracil, irinotecan hydrochloride, and oxaliplatin IL: Interleukin IRE: Irreversible electroporation IT: Intra tumoral

IV: Intravenous

1. Introduction

Thermal tumor ablation techniques include radio-frequency ablation, microwave ablation, Laser ablation, high-intensity focused ultrasound and cryoablation, which can be used for the treatment of a variety of tumors, particularly in the liver, kidney, bone, and lung [1] [2]. During thermal ablation, complete tissue necrosis is achieved by heating or cooling the targeted tissue to a cytotoxic temperature (less than -40°C or more than 60°C). However, thermal ablation of tumors adjacent to large vessels is affected by the cooling effect of the liquid flow in the lumen, called heat sink effect, which can lead to incomplete ablation. In addition, thermal injuries of non-target tissue such as nerves, vessels, bile or pancreatic ducts are possible.

Electroporation is a non-thermal technique using high-frequency electrical pulses to permeate cell membranes. Irreversible electroporation (IRE) describes the loss of semipermeable barrier properties of membrane cells explaining apoptosis by lethal disruption of the osmotic balance between the cell inside and the environment outside [3, 4]. Electroporation is reversible if disturbances of cell membrane properties are temporary. Both techniques avoid the heat sink effect for tumors near a large vessel and do not cause damage to the extracellular matrix because of lack of cell membrane structure [5].

The purpose of this review was to describe the basic concepts behind electroporation and sum-up current evidence on the applications of reversible electroporation and IRE in oncology.

2 The basics of electroporation

Cell membrane can be considered as a dielectric separating two conductive media (*i.e.*, the cytoplasm and the external medium). When subjected to an external electric field, the cell behaves as a closed capacitor. As a result, the electric field induces a size and position-dependent transmembrane potential, which superimposes to the resting potential, leading to membrane permeabilization or "poration", when the field-induced transmembrane voltage reaches a critical value [6]. Maximum effects are present at the poles of the cells facing the electrodes when the resulting transmembrane potential reaches a threshold value (close to 200 mV) [7], above which cell membrane permeabilization occurs (Figures 1 and 2). This phenomenon, called electropermeabilization, is also known under the term "electroporation" due to the simplest description of the process based on the formation of pores. At the single cell level, electroporation can be described as different steps including: i, induction step, where the field-induced membrane potential difference reaches the critical threshold value; ii, expansion

step, where membrane defects extend as long as the field is present; and *iii*), resealing step, where the membrane repairs, which is mandatory to preserve cell viability [8] [9].

With electrochemotherapy (ECT), tumor cell membrane stays permeable for seconds to minutes after the pulse. This is why ECT can be used in conjunction with the administration of chemotherapy. Chemotherapy can be applied either by intratumoral or intravenous injection during electroporation application. The transfer of drugs both during the pulse, and during the slow resealing, results in a high increase of anticancer drug intracellular concentration, which is multiplied up to 100-fold, explaining why ECT is so effective compared to conventional chemotherapy [10]. Cell death is directly due to the action of cytotoxic drugs such as bleomycin and cisplatin, which are delivered into the cells by electroporation

With IRE, cell death is mainly induced by apoptosis [11], a programmed, regulated, non-inflammatory cell death. Other cell death mechanisms can be present, such as necrosis and immunogenic cell death, including necroptosis and pyroptosis. Impacts of electric pulses depend on electric pulse parameters, cell and tissue types and treatment zones [12]. Cells close to the electrodes are exposed to the highest electric field intensities and generally die by necrosis. Cells present at the margins can undergo reversible electroporation and survive. In that case, it is possible to induce cell death by the addition of a cytotoxic drug that will be transferred into the cells (*i.e.*, by a combination of IRE and electrochemotherapy) [13].

In addition to disruption of the osmotic balance between the inside and the outside of the cell, transiently reduced blood flow to near no-flow conditions can also affect tumoral vascularization [14]. Three mechanisms leading to increased vascular resistance have been described [15]. They include: (*i*), a vasoconstriction induced by electrical stimulation of precapillary smooth muscle cells [16]; (*ii*), a cell-to-cell junction disruption due to modifications of endothelial cell shape; and (*iii*), an increased interstitial fluid pressure due to increased vessel permeability. Chromosomal DNA fragmentation has also been suggested as an explanation for late cell apoptosis [17].

3. Irreversible electroporation in human oncology

3.1 IRE procedure

To date, IRE has been used for the treatment of liver, pancreatic, renal and prostatic cancers. Patients should be referred after multidisciplinary team discussion and must be advised about treatment alternatives. IRE can be performed percutaneously under imaging guidance or during

open surgery. No specific prophylactic treatment is given before the procedure. Chemotherapy is commonly stopped at least three weeks before the procedure. IRE must be performed under general anesthesia with complete muscle paralysis, using high frequency jet ventilation that limits diaphragm muscle movement to 2 mm. Three-dimensional tumor measures, including at least a 5-mm tumor-free margin, have been used to determine the number and position of the electrodes. Electrodes are inserted with a 5-mm tumor-free margin and an interelectrode distance of 1.5–2.4 cm. An active tip length of 15–40 mm can be applied. Ten test pulses of 90 µsec and 1500 V/cm are then delivered between all electrode pairs to evaluate tissue conductivity. Voltage settings are then adjusted to achieve a target current of 20–40 A. A total of 90 pulses are finally administered between each pair of electrodes. If necessary, a pullback is performed to treat the whole tumor.

3.2 Liver cancer

After the first study by Thomson et al. that described IRE ablation of liver tumors [18], several reports have suggested IRE as a useful ablation modality for hepatic malignancies adjacent to major blood vessels and/or the biliary tree, where thermal ablation techniques are associated with risk of complications and heating effect [19] [20, 21], [22]. In a meta-analysis including nine studies and 300 patients undergoing IRE for liver tumors, major complications were reported in seven patients including four hepatic abscesses, one bile duct dilatation, one arrhythmia, and one portal vein thrombosis [23]. Yet, as in every other ablative techniques, the main limiting factor is the tumor size, with treatment efficacy declining with increasing lesion size [18], and 3 cm remains a consensual threshold [24]. In 2021, a new meta-analysis including in 776 patients with 354 liver metastases, 285 hepatocellular carcinomas, and 100 cholangiocarcinomas [19]. Pooled overall survival and progression-free survival at 6, 12, and 24 months were 93.28% and 79.72%, 81.29% and 64.19%, and 61.47% and 49.05%, respectively. The overall adverse event rate was 23.7%, with 6.9% of serious adverse events (*i.e.*, grades C-F according to the Society of Interventional Radiology classification).

Table 1 provides a summary of the main studies that reported the use of IRE for the treatment of liver cancers. Figures 3 and 4 illustrate the use of IRE for the treatment of liver tumors.

3.3 Pancreatic cancer

Taking into account its mechanism of action, IRE can be used to destroy pancreatic tumors while not affecting surrounding structures such as mesenteric and portal vessels, or biliary tract even if the tumor encases these structures. In these latter situations, the use of other ablative methods could be unsafe and are not recommended [25]. Currently, IRE is mainly used for the treatment of stage III locally advanced pancreatic adenocarcinoma [26], although researchers have reported the use of IRE for the treatment of stage IV pancreatic adenocarcinoma with liver metastases [27].

The reported rate of serious adverse events during or after IRE varies among studies, ranging from 7.2% [28] to 48% [29], but mortality due to IRE ranges between 0% and 2% [26]. A systematic review reported complication rate and mortality rate directly related to the IRE procedure of respectively 15% and 9% and 3% and 0% for open and percutaneous approaches [30]. Abdominal pain is the most commonly reported adverse event with an incidence of 70%. Frequent serious adverse events are pancreatitis, biliary tract leakage, pancreatic leakage, duodenal leakage, duodenal ulcer, pneumothorax, hematoma, and deep vein thrombosis [31]. Therefore, IRE of pancreatic tumors seems to be more frequently associated with complications by comparison with IRE of hepatic ones. However, several studies have demonstrated encouraging survival outcomes [32]. In this regard, Martin et al. reported significant improvement in overall survival from 13 to 20 months, local progressionfree survival from 6 to 14 months, and distant progression-free survival from 9 to 15 months in favor of IRE in a propensity-matched study comparing patients receiving IRE after induction chemotherapy with a retrospective cohort of patients receiving chemotherapy alone in locally advanced pancreatic adenocarcinomas [32]. However, only a small proportion of patients included in the control arm received FOLFIRINOX regimen, making it difficult to translate these results into up-to-date practice [32]. Table 2 provides a summary of the main studies that reported the use of IRE for the treatment of pancreatic cancers. Figure 5 illustrates the use of IRE for the treatment of locally advanced pancreas adenocarcinoma.

To date, IRE can be used to shrink a pancreatic tumor, in association with radiotherapy in palliative treatment or to reduce the rate of R1-R2 (microscopic-macroscopic residual tumor) resections. However, the indications of IRE remain debated [33, 34]. To date, there is a consensus for using IRE after at least three months of chemotherapy to identify patients with aggressive tumor and early metastatic progression, allowing exclusion of patients who would not benefit from IRE. In addition, it is currently admitted that a combination of systemic chemotherapy and IRE should be considered because of potential synergistic effects [35]. In this area, chemotherapy could be more effective after reversible electroporation, as stated by

 the concept of ECT. However, it should be noted that ECT alone has been infrequently evaluated in locally advanced pancreatic cancer [36, 37]. This lack of data also concerns neuroendocrine pancreatic tumor, of which only a few cases have been reported [38].

To date, IRE of pancreatic tumors seems effective and relatively safe. Further efforts are however needed to better address patient selection, as well as the place of IRE in the current therapeutic armamentarium, and patients should be treated after inclusion in prospective studies and randomized trials [26].

3.4 Renal cancer

Since the recommendations of the American Urology Association and the European Society for Medical Oncology issued in 2019 and 2017 respectively [39, 40], image-guided thermal ablation has been considered as a treatment option for small localized renal cancer (< 3 cm). However, thermal ablation with radiofrequency, microwaves or cryoablation can cause damage to nearby vital structures in such as vascular pedicles or ureter [41]. As a consequence, the use of IRE has been suggested for the treatment of renal cancer. However, it should be noted that eventhough IRE hypothetically spares the ureter, there is a possible risk of stricture, especially for treatment settings of 2000 V/cm or higher, which may cause transmural necrosis [42].

Data regarding the efficacy of renal IRE remain scarce. Pech et al. reported the first use of IRE for the treatment of renal cell carcinoma in six patients [43]. Over the last ten years, there were fewer than 10 published case series on the safety and feasibility of IRE in renal cell carcinoma. The largest study was performed by Canvasser et al. [44]. According to this study, 71% of patients were discharged one the same day of the procedure and no major (Clavien grade II or higher) complications occurred. However, because of the lack of systematic histopathological analysis of tumors (only 25 out of 42 tumors [60%] had a pretreatment biopsy), the significance of the oncological results is questionable [45]. Longer follow-up and randomized prospective studies are therefore required to validate the oncological efficacy of IRE in the treatment of renal cell carcinoma. Table 3 provides a summary of the main studies that reported the use of IRE for the treatment of renal cancers.

3.5 Prostate cancer

The first use of IRE in prostate cancer was reported in an animal model [46]. Histopathological analysis revealed that the neurovascular bundle and blood vessels remained preserved, and that there was no damage to the urethra or rectum after IRE [46, 47]. Onik et al. showed that at two weeks after IRE, the ablated area was primarily replaced by collagenous tissue in dogs [47]. The first human prostate IRE was performed in localized prostate cancer to assess safety and feasibility [48]. Neal et al. treated two patients by IRE before radical prostatectomy. Pathological analysis showed that there was no viable prostate cancer within the ablation zone, which had been replaced by tissue necrosis and inflammatory response [48]. The two most important studies in terms of population were published by Blazevski et al. and Wang et al including respectively 50 and 117 patients [49, 50]. Low and intermediate-risk prostate cancers according to the d'Amico criteria are the main indication. The technique seems safe with no Clavien–Dindo Grade III–IV adverse event observed. A risk of recurrence or residual tumor of 3% at 6 months and 2.7% at 12-months was demonstrated [49, 50]. Disease-free survival, defined as avoidance of whole gland therapy or metastasis/death related to prostate cancer was 96.75% at 3 years [49].

Because conceptually, IRE of prostate tumor should be considered as partial prostate ablation, it should be used in patients who require only focal therapy. About 10–15% of patients treated with IRE have new or other lesions outside the ablation zone on follow-up [49, 51]. Fusion of 68Ga-PSMA-positron emission tomography and multiparametric magnetic resonance imaging could be useful to detect potential multifocal tumor [52]. However, more than imaging, advances in genetic and epigenetic markers seem very promising [53]. Table 4 provides a summary of the main studies that reported the use of IRE for the treatment of prostate cancer.

Disadvantages of thermal ablation techniques for bone are the high risk of permanent nerve injury. Consequently, IRE might be an accurate alternate option for bone lesions close to neural structures. An animal study showed regeneration of initially damaged axons with complete recovery of function after IRE [54]. However, a more recent study demonstrated that even at low voltage settings, nerve root injury can occur [55]. Clinical data regarding IRE for the treatment of bone tumor are very scarce and it is therefore premature to recommend the use IRE in clinical practice [56].

Regarding malignant lung tumor, a prospective study reported poor efficacy of IRE [57]. The authors hypothesized that the IRE energy deposit is highly sensitive to air exposure [57].

For lymph node or pelvic recurrence after rectal cancer, single case reports have suggested potential utility for selected patients [58] [59] [60].

4. Electrochemotherapy

The proof of concept of ECT was conducted with bleomycin, where the cytotoxicity of this drug was enhanced 700-fold after electroporation, compared to the drug alone [61]. In addition to being effective, the method appeared to be safe. The side effects of the drug were highly limited due to direct and local delivery by electric pulses, which were applied directly to the cancerous tissue, placed between the electrodes. This method has been used for more than 10 years and in more than 150 centers and clinics throughout Europe, particularly for the treatment of melanoma. Therefore, ECT is now an alternate approach to classical chemotherapy by potentiating the effectiveness of cytotoxic drugs [62, 63].

Subsequent to the efforts of several groups with the support of the European Union (FP5 Cliniporator, FP6 Esope), the treatment was standardized in the framework of the European Standard Operating Procedure on Electrochemotherapy (ESOPE) multicenter trial, first released in 2006 [64] and recently updated [65]. The objective of ESOPE was to validate the clinical applications of electroporation of cells in cutaneous and subcutaneous tumors (electrochemotherapy and electrogenetherapy) and to establish standard operating procedures for their rapid dissemination in Europe. The protocol consists of associating cytotoxic drug injection with the application of calibrated electric field pulses delivered locally at the tumor site. The cytotoxic drugs (bleomycin or cisplatin) are injected either intravenously or directly into the tumor. A series of eight pulses of 100 μ s (frequency up to 5 kHz) is applied at a 1300 V to electrode width (cm) with plate or needle electrodes [66].

ECT has been shown to be an effective treatment in the palliative management of unresectable recurrent disease in solid cutaneous and subcutaneous tumors with overall response rates of 80-90%. ECT is also now recognized as a loco-regional therapy for disseminated cutaneous and subcutaneous tumor lesions, improving the patient's quality of life. The National Institute for Health and Care Excellence prepared an interventional procedure overview about the safety and efficacy of ECT for primary basal cell carcinoma and primary squamous cell carcinoma, which are the most common types of skin cancer, generally slow-growing but capable of causing extensive tissue destruction or spreading to other parts of the body. With the relevant technology (design of pulses generators and electrodes) it has become possible to specifically target certain tissues within the body, regardless of the molecules [67].

In 2021, Petrelli et al. published a contemporary systematic review and meta-analysis of the impact of ECT in metastatic cutaneous melanoma [68]. Based on 27 studies, more than 1000 individuals and 5000 tumors, the authors showed that ECT is associated with a 77% overall response rate, and that intravenous and intratumoral administration of bleomycin are equally effective. The International Network for Sharing Practices of ECT registry was queried for adults over 90 years old with skin cancers/cutaneous metastases of any histotype who had undergone bleomycin-ECT. Other applications, particularly for liver tumor, were tested. In a preliminary study on colorectal liver metastases, ECT was feasible and safe [69]. A subsequent phase II study for colorectal liver metastases treated by ECT demonstrated a 75% complete response rate [70]. ECT was also tested in patients with hepatocarcinoma when other curative treatment options had failed [71] [72] [73]. A feasibility study on locally advanced pancreatic cancer was recently published on five patients [74]. From a multicenter, prospective study on 102 patients, ECT should also be considered as an alternative and safe treatment for metastatic bone disease as it has appeared to be a valid tool for their treatment with effectiveness on both pain relief and local tumor control [75].

5 Ongoing developments

There is a lot of ongoing research on electroporation with 292 studies registered on the website clinicaltrial.gov

(https://clinicaltrials.gov/ct2/results?cond=&term=electroporation&cntry=&state=&city=&dis t=) at the 29th of September 2022. On the basis of the numerical study of Arena et al. demonstrating that short pulses (500 ns–2 μ s) of alternating polarity was more favorable for predictable tissue ablation in heterogeneous tissues than long monopolar pulses [76], research has been focused on what is now called high-frequency irreversible electroporation. Ability of these waveforms to generate nonthermal ablations in animals without muscle contractions has been demonstrated [77, 78, 79]. The first application of high-frequency irreversible electroporation in prostate cancer was demonstrated in 40 men without ECG synchronization [80].

Calcium electroporation is a new application of ECT. The method uses of high voltage electric pulses to introduce supraphysiological calcium concentrations into cells. This induces acute adenosine triphosphate depletion and a fall in mitochondrial membrane potential, which efficiently induces cell death [81]. European Standard Operating Procedure on Electrochemotherapy-equivalent protocols has been issued for calcium electroporation [82].

Calcium electroporation can help to overcome the drawbacks of standard ECT, particularly those due to drugs (side effects, cost, storage) and is promising in clinics [83] [84].

In an attempt to increase systemic antitumor effectiveness of ECT, gene electrotransfer with immunomodulatory effect could be used as adjuvant treatment [85]. The first electroporation-mediated gene transfer experiment was published 40 years ago by Neumann et al. [86], and since then, the translation to clinical application has benefited from increased knowledge of the mechanisms involved in the electrotransfer of nucleic acids [87, 88]. In tumors (*i.e.*, for clinical developments), the first evidence of gene electrotransfer was reported on mice by Rols et al. in 1998 [89]. In 2008, Daud et al. reported the first clinical trial utilizing *in vivo* DNA electroporation of plasmid interleukin (IL)-12 electroporated distant lesions and no other systemic therapy showed complete regression of all metastases, whereas eight additional patients (42%) showed disease stabilization or partial response [90].

Several other reports have shown that intratumoral administration of different vectors carrying the IL-12 gene generates a strong systemic therapeutic effect in a number of models including metastatic digestive tumors, venereal tumors and in cutaneous tumors [91, 92].

In IRE, evidence that the combination of partial IRE and gene electrotransfer IL-12 can also induce antitumor immunity has been reported [93]. Studies evaluating IRE's effects on the immune system are nonetheless contradictory. Some publications have reported evidence for an immune response that is stronger after IRE in comparison with the one induced by surgery in an osteosarcoma rat model [94], in immunocompetent mice, in comparison with immunodeficient mice bearing renal carcinoma tumors [95]. In contrast, another study did not give evidence for infiltration of immune cells in IRE-treated tissues [96]. A possible explanation is that the extent of the effect of IRE on immune response could be conditioned by pulse parameters [97]. Immune response following IRE or ECT could potentialize the immune response induced by immunotherapy. There is evidence that immunogenic effects of IRE outperform other ablative techniques [98] and can be enhanced by immunotherapy [99]. To underline the interest of this concept, Geboers et al. in 2020 suggested the word "electroimmunotherapy" [100] to describe the combination of IRE and immunomodulatory drugs. Substantial benefits of combining IRE with anti-PD1 were recently shown in vivo on pancreatic ductal adenocarcinoma [101]. Other clinical studies investigating a combination of IRE and allogeneic natural killer cell therapy demonstrated promising results on pancreatic cancer and hepatocellular carcinoma [99, 102, 103]. Further prospective clinical data are needed to provide robust evidence on the efficacy and safety of electroimmunotherapy as compared to today's standards of care in these different cancers.

6 Conclusion

IRE and ECT are emerging techniques associated with promising oncological results. IRE is associated with minimal morbidity for localized or locally advanced liver, kidney, pancreas and prostate cancers. ECT can be used for some tumors such as melanoma. However, it should still be considered an ongoing studied treatment performed only as part of prospective clinical studies and/or randomized trials comparing these methods versus standard of care with long-term follow-up before use in routine clinical practice.

Acknowledgements

The authors thank Mr Jeffrey Arsham for editing the manuscript.

The authors belong to the group MECI, a group involves in preclinic and clinical researches on electroporation and electrochemotherapy. The authors would like to thank the two leaders of this group Dr Clair Poignard, Team Monc, Inria, Université de Bordeaux, CNRS UMR 5251, Talence 33404, France, and Pr Olivier Seror, MD, PhD, AP-HP, Department of Radiology, Jean Verdier Hospital, 93140 Bondy, France.

Human rights

The authors declare that the work described has been performed in accordance with the Declaration of Helsinki of the World Medical Association revised in 2013 for experiments involving humans.

Informed consent and patient details

The authors declare that this report does not contain any personal information that could lead to the identification of the patients.

Disclosure of interest

The authors declare that they have no known competing financial or personal relationships that could be viewed as influencing the work reported in this paper.

Author contributions

All authors attest that they meet the current International Committee of Medical Journal Editors (ICMJE) criteria for Authorship.

Funding

The article did not receive specific funding.

References

[1] Young S, Rivard M, Kimyon R, Sanghvi T. Accuracy of liver ablation zone prediction in a single 2450MHz 100 Watt generator model microwave ablation system: An in human study. Diagn Interv Imaging 2020;101:225-33.

[2] Tomita K, Iguchi T, Matsui Y, Uka M, Umakoshi N, Mitsuhashi T, et al. Early enlarging cavitation after percutaneous radiofrequency ablation of lung tumors: incidence, risk factors and outcome. Diagn Interv Imaging 2022; doi: 10.1016/j.diii.2022.05.004.

[3] Deipolyi AR, Golberg A, Yarmush ML, Arellano RS, Oklu R. Irreversible electroporation: evolution of a laboratory technique in interventional oncology. Diagn Interv Radiol 2014;20:147-54.

[4] Kanduser M, Usaj M. Cell electrofusion: past and future perspectives for antibody production and cancer cell vaccines. Expert Opin Drug Deliv 2014;11:1885-98.

[5] Vroomen L, Petre EN, Cornelis FH, Solomon SB, Srimathveeravalli G. Irreversible electroporation and thermal ablation of tumors in the liver, lung, kidney and bone: What are the differences? Diagn Interv Imaging 2017;98:609-17.

[6] Teissie J, Rols MP. An experimental evaluation of the critical potential difference inducing cell-membrane electropermeabilization. Biophys J 1993;65:409-13.

[7] Rols MP. Electropermeabilization: a physical method for the delivery of therapeutic molecules into cells. Bba-Biomembranes 2006;1758:423-8.

[8] Teissie J, Golzio M, Rols MP. Mechanisms of cell membrane electropermeabilization:A minireview of our present (lack of ?) knowledge. Bba-Gen Subjects 2005;1724:270-80.

[9] Rols MP, Femenia P, Teissie J. Long-lived macropinocytosis takes place in electropermeabilized mammalian-cells. Biochem Bioph Res Co 1995;208:26-35.

[10] Escoffre JM, Portet T, Favard C, Teissie J, Dean DS, Rols MP. Electromediated formation of DNA complexes with cell membranes and its consequences for gene delivery. Bba-Biomembranes 2011;1808:1538-43.

[11] Kim HB, Sung CK, Baik KY, Moon KW, Kim HS, Yi JH, et al. Changes of apoptosis in tumor tissues with time after irreversible electroporation. Biochem Bioph Res Co 2013;435:651-6.

[12] Napotnik TB, Polajzer T, Miklavcic D. Cell death due to electroporation: a review. Bioelectrochemistry 2021;141.

[13] Bhutiani N, Agle S, Li Y, Li S, Martin RC, 2nd. Irreversible electroporation enhances delivery of gemcitabine to pancreatic adenocarcinoma. J Surg Oncol 2016;114:181-6.

[14] Jarm T, Cemazar M, Miklavcic D, Sersa G. Antivascular effects of electrochemotherapy: implications in treatment of bleeding metastases. Expert Rev Anticancer Ther 2010;10:729-46.

[15] Markelc B, Bellard E, Sersa G, Jesenko T, Pelofy S, Teissie J, et al. Increased permeability of blood vessels after reversible electroporation is facilitated by alterations in endothelial cell-to-cell junctions. J Control Release 2018;276:30-41.

[16] Markelc B, Sersa G, Cemazar M. Differential mechanisms associated with vascular disrupting action of electrochemotherapy: intravital microscopy on the level of single normal and tumor blood vessels. PLoS One 2013;8:e59557.

[17] Pinero J, Lopez-Baena M, Ortiz T, Cortes F. Apoptotic and necrotic cell death are both induced by electroporation in HL60 human promyeloid leukaemia cells. Apoptosis 1997;2:330-6.

[18] Thomson KR, Cheung W, Ellis SJ, Federman D, Kavnoudias H, Loader-Oliver D, et al. Investigation of the safety of irreversible electroporation in humans. J Vasc Interv Radiol 2011;22(5):611-21.

[19] Gupta P, Maralakunte M, Sagar S, Kumar MP, Bhujade H, Chaluvashetty SB, et al. Efficacy and safety of irreversible electroporation for malignant liver tumors: a systematic review and meta-analysis. Eur Radiol 2021;31:6511-21.

[20] Li T, Huang W, Wu Z, Wang Y, Wang Q, Wang Z, et al. Percutaneous ablation of hepatic tumors at the hepatocaval confluence using irreversible electroporation: a preliminary study. Curr Oncol 2022;29:3950-61.

[21] Franken LC, van Veldhuisen E, Ruarus AH, Coelen RJS, Roos E, van Delden OM, et al. Outcomes of irreversible electroporation for perihilar cholangiocarcinoma: a prospective pilot study. J Vasc Interv Radiol 2022;33(7):805-13 e1.

[22] Cornelis FH, Korenbaum C, Ben Ammar M, Tavolaro S, Nouri-Neuville M, Lotz JP. Multimodal image-guided electrochemotherapy of unresectable liver metastasis from renal cell cancer. Diagn Interv Imaging 2019;100:309-11.

[23] Tian G, Zhao Q, Chen F, Jiang T, Wang W. Ablation of hepatic malignant tumors with irreversible electroporation: a systematic review and meta-analysis of outcomes. Oncotarget 2017;8:5853-60.

[24] Tsoumakidou G, Saltiel S, Villard N, Duran R, Meuwly JY, Denys A. Image-guided marking techniques in interventional radiology: a review of current evidence. Diagn Interv Imaging 2021;102:699-707.

[25] Ansari D, Kristoffersson S, Andersson R, Bergenfeldt M. The role of irreversible electroporation (IRE) for locally advanced pancreatic cancer: a systematic review of safety and efficacy. Scand J Gastroenterol 2017;52:1165-71.

[26] Granata V, Grassi R, Fusco R, Belli A, Palaia R, Carrafiello G, et al. Local ablation of pancreatic tumors: State of the art and future perspectives. World J Gastroenterol 2021;27:3413-28.

[27] Narayanan G, Hosein PJ, Arora G, Barbery KJ, Froud T, Livingstone AS, et al. Percutaneous irreversible electroporation for downstaging and control of unresectable pancreatic adenocarcinoma. J Vasc Interv Radiol 2012;23:1613-21.

[28] Liu S, Qin Z, Xu J, Zeng J, Chen J, Niu L, et al. Irreversible electroporation combined with chemotherapy for unresectable pancreatic carcinoma: a prospective cohort study. Onco Targets Ther 2019;12:1341-50.

[29] Ruarus AH, Vroomen L, Geboers B, van Veldhuisen E, Puijk RS, Nieuwenhuizen S, et al. Percutaneous irreversible electroporation in locally advanced and recurrent pancreatic cancer (PANFIRE-2): a multicenter, prospective, single-arm, phase II study. Radiology 2020;294:212-20.

[30] Rombouts SJ, Vogel JA, van Santvoort HC, van Lienden KP, van Hillegersberg R, Busch OR, et al. Systematic review of innovative ablative therapies for the treatment of locally advanced pancreatic cancer. Br J Surg 2015;102:182-93.

[31] Granata V, Grassi R, Fusco R, Setola SV, Palaia R, Belli A, et al. Assessment of ablation therapy in pancreatic cancer: the radiologist's challenge. Front Oncol 2020;10:560952.

[32] Martin RC, 2nd, McFarland K, Ellis S, Velanovich V. Irreversible electroporation in locally advanced pancreatic cancer: potential improved overall survival. Ann Surg Oncol 2013;20 Suppl 3:S443-9.

[33] Martin RC, 2nd, Kwon D, Chalikonda S, Sellers M, Kotz E, Scoggins C, et al. Treatment of 200 locally advanced (stage III) pancreatic adenocarcinoma patients with irreversible electroporation: safety and efficacy. Ann Surg 2015;262:486-94.

[34] Marsanic P, Mellano A, Sottile A, De Simone M. Irreversible electroporation as treatment of locally advanced and as margin accentuation in borderline resectable pancreatic adenocarcinoma. Med Biol Eng Comput 2017;55:1123-7.

[35] van Veldhuisen E, Vroomen LG, Ruarus AH, Derksen TC, Busch OR, de Jong MC, et al. Value of CT-guided percutaneous irreversible electroporation added to FOLFIRINOX chemotherapy in locally advanced pancreatic cancer: a post hoc comparison. J Vasc Interv Radiol 2020;31:1600-8.

[36] Granata V, Fusco R, Piccirillo M, Palaia R, Petrillo A, Lastoria S, et al. Electrochemotherapy in locally advanced pancreatic cancer: preliminary results. Int J Surg 2015;18:230-6.

[37] Granata V, Fusco R, Palaia R, Belli A, Petrillo A, Izzo F. Comments on "Electrochemotherapy with irreversible electroporation and FOLFIRINOX improves survival in murine models of pancreatic adenocarcinoma". Ann Surg Oncol 2020;27:954-5.

[38] Fang C, Kibriya N, Heaton ND, Prachalias A, Srinivasan P, Menon K, et al. Safety and efficacy of irreversible electroporation treatment in hepatobiliary and pancreatic tumours: a single-centre experience. Clin Radiol 2021;76:599-606.

[39] Escudier B, Porta C, Schmidinger M, Rioux-Leclercq N, Bex A, Khoo V, et al. Renal cell carcinoma: ESMO Clinical Practice Guidelines for diagnosis, treatment and follow-updagger. Ann Oncol 2019;30:706-20.

[40] Campbell S, Uzzo RG, Allaf ME, Bass EB, Cadeddu JA, Chang A, et al. Renal mass and localized renal cancer: AUA guideline. J Urol 2017;198:520-9.

[41] Lum MA, Shah SB, Durack JC, Nikolovski I. Imaging of small renal masses before and after thermal ablation. Radiographics 2019;39:2134-45.

[42] Srimathveeravalli G, Cornelis F, Wimmer T, Monette S, Kimm SY, Maybody M, et al. Normal porcine ureter retains lumen wall integrity but not patency following catheter-directed irreversible electroporation: imaging and histologic assessment over 28 days. J Vasc Interv Radiol 2017;28:913-9 e1. б

[43] Pech M, Janitzky A, Wendler JJ, Strang C, Blaschke S, Dudeck O, et al. Irreversible electroporation of renal cell carcinoma: a first-in-man phase I clinical study. Cardiovasc Intervent Radiol 2011;34:132-8.

[44] Canvasser NE, Sorokin I, Lay AH, Morgan MSC, Ozayar A, Trimmer C, et al. Irreversible electroporation of small renal masses: suboptimal oncologic efficacy in an early series. World J Urol 2017;35:1549-55.

[45] Hilton A, Kourounis G, Georgiades F. Irreversible electroporation in renal tumours: a systematic review of safety and early oncological outcomes. Urologia 2022;89:329-37.

[46] Tsivian M, Polascik TJ. Bilateral focal ablation of prostate tissue using low-energy direct current (LEDC): a preclinical canine study. BJU Int 2013;112:526-30.

[47] Onik G, Mikus P, Rubinsky B. Irreversible electroporation: implications for prostate ablation. Technol Cancer Res Treat 2007;6:295-300.

[48] Neal RE, 2nd, Millar JL, Kavnoudias H, Royce P, Rosenfeldt F, Pham A, et al. In vivo characterization and numerical simulation of prostate properties for non-thermal irreversible electroporation ablation. Prostate 2014;74:458-68.

[49] Blazevski A, Scheltema MJ, Yuen B, Masand N, Nguyen TV, Delprado W, et al. Oncological and quality-of-life outcomes following focal irreversible electroporation as primary treatment for localised prostate cancer: a biopsy-monitored prospective cohort. Eur Urol Oncol 2020;3:283-90.

[50] Wang H, Xue W, Yan W, Yin L, Dong B, He B, et al. Extended focal ablation of localized prostate cancer with high-frequency irreversible electroporation: a nonrandomized controlled trial. JAMA Surg 2022;157:693-700.

[51] Blazevski A, Scheltema MJ, Amin A, Thompson JE, Lawrentschuk N, Stricker PD. Irreversible electroporation (IRE): a narrative review of the development of IRE from the laboratory to a prostate cancer treatment. BJU Int 2020;125:369-78.

[52] Kalapara AA, Verbeek JFM, Nieboer D, Fahey M, Gnanapragasam V, Van Hemelrijck M, et al. Adherence to active surveillance protocols for low-risk prostate cancer: results of the Movember Foundation's Global Action Plan Prostate Cancer Active Surveillance Initiative. Eur Urol Oncol 2020;3:80-91.

[53] van der Poel HG, van den Bergh RCN, Briers E, Cornford P, Govorov A, Henry AM, et al. Focal therapy in primary localised prostate cancer: the European Association of Urology Position in 2018. Eur Urol 2018;74:84-91.

[54] Li W, Fan Q, Ji Z, Qiu X, Li Z. The effects of irreversible electroporation (IRE) on nerves. PLoS One 2011;6:e18831.

 [55] Tam AL, Figueira TA, Gagea M, Ensor JE, Dixon K, McWatters A, et al. Irreversible electroporation in the epidural space of the porcine spine: effects on adjacent structures. Radiology 2016;281:763-71.

[56] Vailas M, Syllaios A, Hashemaki N, Sotiropoulou M, Schizas D, Papalampros A, et al. Irreversible electroporation and sarcomas: where do we stand? J BUON 2019;24:1354-9.

[57] Ricke J, Jurgens JH, Deschamps F, Tselikas L, Uhde K, Kosiek O, et al. Irreversible electroporation (IRE) fails to demonstrate efficacy in a prospective multicenter phase II trial on lung malignancies: the ALICE trial. Cardiovasc Intervent Radiol 2015;38:401-8.

[58] Garnon J, Auloge P, Dalili D, Cazzato RL, Gangi A. Percutaneous irreversible electroporation of porta hepatis lymph node metastasis. Diagn Interv Imaging 2021;102:53-4.

[59] Klein N, Zapf S, Gunther E, Stehling M. Treatment of lymph node metastases from gastric cancer with a combination of irreversible electroporation and electrochemotherapy: a case report. Clin Case Rep 2017;5:1389-94.

[60] Vroomen L, Scheffer HJ, Melenhorst M, van Grieken N, van den Tol MP, Meijerink MR. Irreversible electroporation to treat malignant tumor recurrences within the pelvic cavity: a case series. Cardiovasc Intervent Radiol 2017;40:1631-40.

[61] Orlowski S, Belehradek J, Jr., Paoletti C, Mir LM. Transient electropermeabilization of cells in culture: increase of the cytotoxicity of anticancer drugs. Biochem Pharmacol 1988;37:4727-33.

[62] Cemazar M, Miklavcic D, Scancar J, Dolzan V, Golouh R, Sersa G. Increased platinum accumulation in SA-1 tumour cells after in vivo electrochemotherapy with cisplatin. Brit J Cancer 1999;79:1386-91.

[63] Mir LM, Glass LF, Sersa G, Teissie J, Domenge C, Miklavcic D, et al. Effective treatment of cutaneous and subcutaneous malignant tumours by electrochemotherapy. Brit J Cancer 1998;77:2336-42.

[64] Gehl J, Sersa G, Garbay J, Soden D, Rudolf Z, Marty M, et al. Results of the ESOPE (European Standard Operating Procedures on Electrochemotherapy) study: efficient, highly tolerable and simple palliative treatment of cutaneous and subcutaneous metastases from cancers of any histology. J Clin Oncol 2006;24:464s-s.

[65] Gehl J, Sersa G, Matthiessen LW, Muir T, Soden D, Occhini A, et al. Updated standard operating procedures for electrochemotherapy of cutaneous tumours and skin metastases. Acta Oncol 2018;57:874-82.

[66] Gehl J, Sersa G, Matthiessen LW, Muir T, Soden D, Occhini A, et al. Updated standard operating procedures for electrochemotherapy of cutaneous tumours and skin metastases. Acta Oncol 2018;57:874-82.

[67] Hojman P. Basic principles and clinical advancements of muscle electrotransfer. Curr Gene Ther 2010;10:128-38.

[68] Petrelli F, Ghidini A, Simioni A, Campana L. Impact of electrochemotherapy in metastatic cutaneous melanoma: a contemporary systematic review and meta-analysis. Acta Oncol 2021;10:1-12.

[69] Edhemovic I, Gadzijev EM, Brecelj E, Miklavcic D, Kos B, Zupanic A, et al.Electrochemotherapy: a new technological approach in treatment of metastases in the liver.Technol Cancer Res Treat 2011;10:475-85.

[70] Edhemovic I, Brecelj E, Gasljevic G, Marolt Music M, Gorjup V, Mali B, et al.Intraoperative electrochemotherapy of colorectal liver metastases. J Surg Oncol 2014;110:320-7.

[71] Djokic M, Cemazar M, Popovic P, Kos B, Dezman R, Bosnjak M, et al. Electrochemotherapy as treatment option for hepatocellular carcinoma, a prospective pilot study. Eur J Surg Oncol 2018;44:651-7.

[72] Djokic M, Cemazar M, Bosnjak M, Dezman R, Badovinac D, Miklavcic D, et al. A prospective phase II study evaluating intraoperative electrochemotherapy of hepatocellular carcinoma. Cancers 2020;12:3778.

[73] Granata V, Fusco R, Catalano O, Piccirillo M, De Bellis M, Izzo F, et al. Percutaneous ablation therapy of hepatocellular carcinoma with irreversible electroporation: MRI findings.AJR Am J Roentgenol 2015;204:1000-7.

[74] Casadei R, Ricci C, Ingaldi C, Alberici L, Di Marco M, Guido A, et al. Intraoperative electrochemotherapy in locally advanced pancreatic cancer: indications, techniques and results-a single-center experience. Updates Surg 2020;72:1089-96.

[75] Campanacci L, Bianchi G, Cevolani L, Errani C, Ciani G, Facchini G, et al. Operating procedures for electrochemotherapy in bone metastases: results from a multicenter prospective study on 102 patients. Eur J Surg Oncol 2021;47:2609-17.

[76] Arena CB, Sano MB, Rossmeisl JH, Jr., Caldwell JL, Garcia PA, Rylander MN, et al.High-frequency irreversible electroporation (H-FIRE) for non-thermal ablation without muscle contraction. Biomed Eng Online 2011;10:102.

[77] Arena CB, Novell A, Sheeran PS, Puett C, Moyer LC, Dayton PA. Dual-frequency acoustic droplet vaporization detection for medical imaging. IEEE Trans Ultrason Ferroelectr Freq Control 2015;62:1623-33.

[78] Latouche EL, Arena CB, Ivey JW, Garcia PA, Pancotto TE, Pavlisko N, et al. High-frequency irreversible electroporation for intracranial meningioma: a feasibility study in a spontaneous canine tumor model. Technol Cancer Res Treat 2018;17:1533033818785285.

[79] Lorenzo MF, Campelo SN, Arroyo JP, Aycock KN, Hinckley J, Arena CB, et al. An investigation for large volume, focal blood-brain Barrier disruption with high-frequency pulsed electric fields. Pharmaceuticals 2021;14:1333.

[80] Dong S, Wang H, Zhao Y, Sun Y, Yao C. First human trial of high-frequency irreversible electroporation therapy for prostate cancer. Technol Cancer Res Treat 2018;17:1533033818789692.

[81] Gibot L, Montigny A, Baaziz H, Fourquaux I, Audebert M, Rols MP. Calcium delivery by electroporation induces in vitro cell death through mitochondrial dysfunction without DNA damages. Cancers 2020;12:425.

[82] Romeo S, Sannino A, Scarfi MR, Vernier PT, Cadossi R, Gehl J, et al. ESOPEequivalent pulsing protocols for calcium electroporation: an in vitro optimization study on 2 cancer cell models. Technol Cancer Res T 2018;17:1533033818788072.

[83] Frandsen SK, Gissel H, Hojman P, Tramm T, Eriksen J, Gehl J. Direct therapeutic applications of calcium electroporation to effectively induce tumor necrosis. Cancer Res 2012;72:1336-41.

[84] Agoston D, Baltas E, Ocsai H, Ratkai S, Lazar PG, Korom I, et al. Evaluation of calcium electroporation for the treatment of cutaneous metastases: a double blinded randomised controlled phase II trial. Cancers 2020;12:179.

[85] Maglietti F, Tellado M, De Robertis M, Michinski S, Fernandez J, Signori E, et al. Electroporation as the immunotherapy strategy for cancer in veterinary medicine: state of the art in Latin America. Vaccines 2020;8:537.

[86] Neumann E, Schaefer-Ridder M, Wang Y, Hofschneider PH. Gene transfer into mouse lyoma cells by electroporation in high electric fields. Embo J 1982;1:841-5.

[87] Golzio M, Teissie J, Rols MP. Direct visualization at the single-cell level of electrically mediated gene delivery. Proc Natl Acad Sci U S A. 2002;99:1292-7.

[88] Rosazza C, Meglic SH, Zumbusch A, Rols MP, Miklavcic D. Gene electrotransfer: a mechanistic perspective. Curr Gene Ther 2016;16:98-129.

[89] Rols MP, Delteil C, Golzio M, Dumond P, Cros S, Teissie J. In vivo electrically mediated protein and gene transfer in murine melanoma. Nat Biotechnol 1998;16:168-71.

[90] Daud AI, DeConti RC, Andrews S, Urbas P, Riker AI, Sondak VK, et al. Phase I trial of interleukin-12 plasmid electroporation in patients with metastatic melanoma. J Clin Oncol 2008;26:5896-903.

[91] Kishida T, Asada H, Itokawa Y, Yasutomi K, Shin-Ya M, Gojo S, et al. Electrochemo-gene therapy of cancer: intratumoral delivery of interleukin-12 gene and bleomycin synergistically induced therapeutic immunity and suppressed subcutaneous and metastatic melanomas in mice. Mol Therapy 2003;8:738-45.

[92] Heinzerling LM, Feige K, Rieder S, Akens MK, Dummer R, Stranzinger G, et al. Tumor regression induced by intratumoral injection of DNA coding for human interleukin 12 into melanoma metastases in gray horses. J Mol Med 2001;78:692-702.

[93] Pasquet L, Bellard E, Chabot S, Markelc B, Rols MP, Teissie J, et al. Pre-clinical investigation of the synergy effect of interleukin-12 gene-electro-transfer during partially irreversible electropermeabilization against melanoma. J Immunother Cancer 2019;7.

[94] Li X, Xu K, Li W, Qiu X, Ma B, Fan Q, et al. Immunologic response to tumor ablation with irreversible electroporation. PloS one 2012;7:e48749.

[95] Neal R, Rossmeisl J, D'alfonso V, Robertson J, Garcia P, Elankumaran S, et al. In vitro and numerical support for combinatorial irreversible electroporation and electrochemotherapy glioma treatment. Ann Biomed Eng 2014;42:475-87.

[96] Al-Sakere B, André F, Bernat C, Connault E, Opolon P, Davalos RV, et al. Tumor ablation with irreversible electroporation. PloS one 2007;2:e1135.

[97] Goswami I, Coutermarsh-Ott S, Morrison RG, Allen IC, Davalos RV, Verbridge SS, et al. Irreversible electroporation inhibits pro-cancer inflammatory signaling in triple negative breast cancer cells. Bioelectrochemistry 2017;113:42-50.

[98] White SB, Zhang Z, Chen J, Gogineni VR, Larson AC. Early immunologic response of irreversible electroporation versus cryoablation in a rodent model of pancreatic cancer. J Vasc Interv Radiol 2018 29:1764-9.

[99] Yang Y, Qin Z, Du D, Wu Y, Qiu S, Mu F. Safety and short-term efficacy of Irreversible electroporation and allogenic natural killer cell immunotherapy combination in the treatment of patients with unresectable primary liver cancer. Cardiovasc Intervent Radiol 2019;42:48-59. [100] Geboers B, Scheffer HJ, Graybill PM, Ruarus AH, Nieuwenhuizen S, Puijk RS, et al.
High-voltage electrical pulses in oncology: irreversible electroporation, electrochemotherapy, gene electrotransfer, electrofusion, and electroimmunotherapy. Radiology 2020;295:254-72.
[101] Zhao J, Wen X, Tian L, Li T, Xu C, Melancon MP, et al. Irreversible electroporation reverses resistance to immune checkpoint blockade in pancreatic cancer. Nature communications 2019;10:899.

[102] Lin M, Liang S, Wang X, Liang Y, Zhang M, Chen J, et al. Percutaneous irreversible electroporation combined with allogeneic natural killer cell immunotherapy for patients with unresectable (stage III/IV) pancreatic cancer: a promising treatment. J Cancer Res Clin Oncol 2017;143:2607-18.

[103] Alnaggar M, Lin M, Mesmar A, Liang S, Qaid A, Xu K, et al. Allogenic natural killer cell immunotherapy combined with irreversible electroporation for stage IV hepatocellular carcinoma: survival outcome. Cell Physiol Biochem 2018;48:1882-93.

[104] Kingham TP, Karkar AM, D'Angelica MI, Allen PJ, Dematteo RP, Getrajdman GI, et al. Ablation of perivascular hepatic malignant tumors with irreversible electroporation. J Am Coll Surg 2012;215:379-87.

[105] Cannon R, Ellis S, Hayes D, Narayanan G, Martin RC, 2nd. Safety and early efficacy of irreversible electroporation for hepatic tumors in proximity to vital structures. J Surg Oncol 2013;107:544-9.

[106] Hosein PJ, Echenique A, Loaiza-Bonilla A, Froud T, Barbery K, Rocha Lima CM, et al. Percutaneous irreversible electroporation for the treatment of colorectal cancer liver metastases with a proposal for a new response evaluation system. J Vasc Interv Radiol 2014;25:1233-9 e2.

[107] Niessen C, Igl J, Pregler B, Beyer L, Noeva E, Dollinger M, et al. Factors associated with short-term local recurrence of liver cancer after percutaneous ablation using irreversible electroporation: a prospective single-center study. J Vasc Interv Radiol 2015;26:694-702.
[108] Bhutiani N, Philips P, Scoggins CR, McMasters KM, Potts MH, Martin RC. Evaluation of tolerability and efficacy of irreversible electroporation (IRE) in treatment of Child-Pugh B (7/8) hepatocellular carcinoma (HCC). HPB 2016;18:593-9.

[109] Niessen C, Beyer LP, Pregler B, Dollinger M, Trabold B, Schlitt HJ, et al.
Percutaneous ablation of hepatic tumors using irreversible electroporation: a prospective safety and midterm efficacy study in 34 patients. J Vasc Interv Radiol 2016;27:480-6.
[110] Granata V, de Lutio di Castelguidone E, Fusco R, Catalano O, Piccirillo M, Palaia R,

et al. Irreversible electroporation of hepatocellular carcinoma: preliminary report on the

diagnostic accuracy of magnetic resonance, computer tomography, and contrast-enhanced ultrasound in evaluation of the ablated area. Radiol Med 2016;121:122-31.

[111] Distelmaier M, Barabasch A, Heil P, Kraemer NA, Isfort P, Keil S, et al. Midterm safety and efficacy of irreversible electroporation of malignant liver tumors located close to major portal or hepatic veins. Radiology 2017;285:1023-31.

[112] Langan RC, Goldman DA, D'Angelica MI, DeMatteo RP, Allen PJ, Balachandran VP, et al. Recurrence patterns following irreversible electroporation for hepatic malignancies. J Surg Oncol 2017;115:704-10.

[113] Niessen C, Thumann S, Beyer L, Pregler B, Kramer J, Lang S, et al. Percutaneous irreversible electroporation: long-term survival analysis of 71 patients with inoperable malignant hepatic tumors. Sci Rep 2017;7:43687.

[114] Fruhling P, Nilsson A, Duraj F, Haglund U, Noren A. Single-center nonrandomized clinical trial to assess the safety and efficacy of irreversible electroporation (IRE) ablation of liver tumors in humans: short to mid-term results. Eur J Surg Oncol 2017;43:751-7.

[115] Sutter O, Calvo J, N'Kontchou G, Nault JC, Ourabia R, Nahon P, et al. Safety and efficacy of irreversible electroporation for the treatment of hepatocellular carcinoma not amenable to thermal ablation techniques: a retrospective single-center case series. Radiology 2017;284:877-86.

[116] Mafeld S, Wong JJ, Kibriya N, Stenberg B, Manas D, Bassett P, et al. Percutaneous irreversible electroporation of hepatic malignancy: a bi-institutional analysis of safety and outcomes. Cardiovasc Intervent Radiol 2019;42:577-83.

[117] Martin EK, Bhutiani N, Egger ME, Philips P, Scoggins CR, McMasters KM, et al. Safety and efficacy of irreversible electroporation in the treatment of obstructive jaundice in advanced hilar cholangiocarcinoma. HPB 2018;20:1092-7.

[118] Schicho A, Niessen C, Haimerl M, Wiesinger I, Stroszczynski C, Beyer LP, et al. Long-term survival after percutaneous irreversible electroporation of inoperable colorectal liver metastases. Cancer Manag Res 2019;11:317-22.

[119] Kalra N, Gupta P, Gorsi U, Bhujade H, Chaluvashetty SB, Duseja A, et al. Irreversible electroporation for unresectable hepatocellular carcinoma: initial experience. Cardiovasc Intervent Radiol 2019;42:584-90.

[120] Yang Y, Qin Z, Du D, Wu Y, Qiu S, Mu F, et al. Safety and short-term efficacy of irreversible electroporation and allogenic natural killer cell immunotherapy combination in the treatment of unresectable primary liver cancer. Cardiovasc Intervent Radiol 2019;42:48-59.

[121] Stillstrom D, Beermann M, Engstrand J, Freedman J, Nilsson H. Initial experience with irreversible electroporation of liver tumours. Eur J Radiol Open 2019;6:62-7.

[122] Cornelis FH, Cindric H, Kos B, Fujimori M, Petre EN, Miklavcic D, et al. Peritumoral metallic implants reduce the efficacy of irreversible electroporation for the ablation of colorectal liver metastases. Cardiovasc Intervent Radiol 2020;43(1):84-93.

[123] Meijerink MR, Ruarus AH, Vroomen L, Puijk RS, Geboers B, Nieuwenhuizen S, et al. Irreversible electroporation to treat unresectable colorectal liver metastases (COLDFIRE-2): a phase II, two-center, single-arm clinical trial. Radiology 2021;299:470-80.

[124] Coletti L, Battaglia V, De Simone P, Turturici L, Bartolozzi C, Filipponi F. Safety and feasibility of electrochemotherapy in patients with unresectable colorectal liver metastases: a pilot study. Int J Surg 2017;44:26-32.

[125] Tarantino L, Busto G, Nasto A, Fristachi R, Cacace L, Talamo M, et al. Percutaneous electrochemotherapy in the treatment of portal vein tumor thrombosis at hepatic hilum in patients with hepatocellular carcinoma in cirrhosis: a feasibility study. World J Gastroenterol 2017;23:906-18.

[126] Lambert L, Horejs J, Krska Z, Hoskovec D, Petruzelka L, Krechler T, et al. Treatment of locally advanced pancreatic cancer by percutaneous and intraoperative irreversible electroporation: general hospital cancer center experience. Neoplasma 2016;63:269-73.

[127] Yan L, Chen YL, Su M, Liu T, Xu K, Liang F, et al. A single-institution experience with open irreversible electroporation for locally advanced pancreatic carcinoma. Chin Med J 2016;129:2920-5.

[128] Narayanan G, Hosein PJ, Beulaygue IC, Froud T, Scheffer HJ, Venkat SR, et al. Percutaneous image-guided irreversible electroporation for the treatment of unresectable, locally advanced pancreatic adenocarcinoma. J Vasc Interv Radiol 2017;28:342-8.

[129] Scheffer HJ, Vroomen LG, de Jong MC, Melenhorst MC, Zonderhuis BM, Daams F, et al. Ablation of locally advanced pancreatic cancer with percutaneous irreversible electroporation: results of the phase I/II PANFIRE study. Radiology 2017;282:585-97.

[130] Liu B, Clark J, Domes T, Wall C, Jana K. Percutaneous irreversible electroporation for the treatment of small renal masses: the first Canadian case series. Can Urol Assoc J 2019:E263-E7.

[131] Granata V, Fusco R, Setola SV, Piccirillo M, Leongito M, Palaia R, et al. Early radiological assessment of locally advanced pancreatic cancer treated with electrochemotherapy. World J Gastroenterol 2017;23:4767-78.

[132] Timmer FEF, Geboers B, Ruarus AH, Schouten EAC, Nieuwenhuizen S, Puijk RS, et al. Irreversible electroporation for locally advanced pancreatic cancer. Tech Vasc Interv Radiol 2020;23:100675.

[133] Dai JC, Morgan TN, Steinberg RL, Johnson BA, Garbens A, Cadeddu JA. Irreversible electroporation for the treatment of small renal masses: 5-year outcomes. J Endourol 2021;35:1586-92.

[134] Valerio M, Stricker PD, Ahmed HU, Dickinson L, Ponsky L, Shnier R, et al. Initial assessment of safety and clinical feasibility of irreversible electroporation in the focal treatment of prostate cancer. Prostate Cancer Prostatic Dis 2014;17:343-7.

[135] Ting F, Tran M, Bohm M, Siriwardana A, Van Leeuwen PJ, Haynes AM, et al. Focal irreversible electroporation for prostate cancer: functional outcomes and short-term oncological control. Prostate Cancer Prostatic Dis 2016;19:46-52.

[136] Murray KS, Ehdaie B, Musser J, Mashni J, Srimathveeravalli G, Durack JC, et al. Pilot study to assess safety and clinical outcomes of irreversible electroporation for partial gland ablation in men with prostate cancer. J Urol 2016;196:883-90.

[137] van den Bos W, Jurhill RR, de Bruin DM, Savci-Heijink CD, Postema AW, Wagstaff PG, et al. Histopathological outcomes after irreversible electroporation for prostate cancer: results of an ablate and resect Study. J Urol 2016;196:552-9.

[138] Collettini F, Enders J, Stephan C, Fischer T, Baur ADJ, Penzkofer T, et al. Imageguided irreversible electroporation of localized prostate cancer: functional and oncologic outcomes. Radiology 2019;292:250-7.

[139] Jamsek C, Sersa G, Bosnjak M, Groselj A. Long term response of electrochemotherapy with reduced dose of bleomycin in elderly patients with head and neck non-melanoma skin cancer. Radiol Oncol 2020;54:79-85.

[140] Rotunno R, Campana LG, Quaglino P, de Terlizzi F, Kunte C, Odili J, et al. Electrochemotherapy of unresectable cutaneous tumours with reduced dosages of intravenous bleomycin: analysis of 57 patients from the International Network for Sharing Practices of Electrochemotherapy registry. J Eur Acad Dermatol Venereol 2018;32:1147-54.

[141] Campana LG, Marconato R, Valpione S, Galuppo S, Alaibac M, Rossi CR, et al. Basal cell carcinoma: 10-year experience with electrochemotherapy. J Transl Med 2017;15:122.

[142] Clover AJP, de Terlizzi F, Bertino G, Curatolo P, Odili J, Campana LG, et al. Electrochemotherapy in the treatment of cutaneous malignancy: outcomes and subgroup analysis from the cumulative results from the pan-European International Network for Sharing Practice in Electrochemotherapy database for 2482 lesions in 987 patients (2008-2019). Eur J Cancer 2020;138:30-40.

[143] Heller R, Jaroszeski MJ, Reintgen DS, Puleo CA, DeConti RC, Gilbert RA, et al. Treatment of cutaneous and subcutaneous tumors with electrochemotherapy using intralesional bleomycin. Cancer 1998;83:148-57.

[144] Clover AJP, Salwa SP, Bourke MG, McKiernan J, Forde PF, O'Sullivan ST, et al. Electrochemotherapy for the treatment of primary basal cell carcinoma: a randomised control trial comparing electrochemotherapy and surgery with five-year follow-up. Eur J Surg Oncol 2020;46:847-54.

[145] Montuori M, Santurro L, Feliziani A, F DES, Ricciardi E, Gaudio D, et al.

Electrochemotherapy for basocellular and squamocellular head and neck cancer: preliminary experience in day surgery unit. G Ital Dermatol Venereol 2018;153:19-25.

[146] Peycheva E, Daskalov I. Electrochemotherapy of skin tumours: comparison of two electroporation protocols. J BUON 2004;9:47-50.

Figure legends

Figure 1. Drawing illustrates the different applications of electroporation. Depending on the electric field intensity value E, cell membrane can be permeabilized either reversibly (Erev<E<Eirrev) or irreversibly (E > Eirrev). This phenomenon led to the development of different applications such as the delivery of cytotoxic drugs (ECT) or of nucleic acids (EGT), cell fusion, and, for irreversible membrane permeabilization to direct cell death (IRE).

Figure 2. Drawing illustrates the basics of electroporation. A: Schematic representation of square wave electric pulses. B: Schematic representation of the effect of the external electric field applied on a cell. The external electric field induces a change in the resting transmembrane potential, which is uniform along the membrane (blue arrows represent its gradient). The value of the induced change depends on shape f of the cell and the conductivity of the media g(l). r is the radius of the cell, E is electric field strength, and q(M) is the angle between the direction of the field and the cell surface at the point M (red arrows have different directions, with lengths mimicking their value). C: Representative fluorescence image of propidium iodide (PI) in a cell, a dye fluorescing only inside the cell and thereby reflecting its electroporation-mediated influx into the cell. The cell was electroporated by a train of 10 pulses, with a duration T of 100 µs and electric field strength E of 1000 V/cm.

Figure 3. A 64-year-old man with hepatocellular carcinoma (HCC) treated using irreversible electroporation. The close situation of the tumor with the left portal branch led to use of electroporation more than other ablative techniques.

A, CT image in the axial plane before treatment shows HCC (arrows) adjacent to left portal branch.

B, CT image in the coronal plane shows needle positioning. Five needles are placed, including one in the center and four to surround the target.

C, Maximum intensity projection CT image in the axial plane shows needles around the HCC. D, CT image in the axial plane obtained immediately after electroporation shows destruction of the tumor (arrows). Note the permeability of the portal division (arrowheads). The lesion is considered as in complete response two years after this procedure. Neither portal thrombosis nor biliary tract lesion was observed during follow-up.

Figure 4 A 59-year-old man with liver metastasis from colon carcinoma treated using irreversible electroporation.

A, CT image in the coronal plane obtained during the portal venous phase of enhancement shows hypovascular metastasis (black arrows). The metastasis is close to the right colon (white arrows) and a previous attempt to displace the adjacent colon failed, likely due to local postoperative adhesions.

B, Maximum intensity projection CT image in the axial plane shows needle placement (only three are visible).

C, CT image in the coronal plane shows needle positioning, four needles surround the metastasis and one is in the center of the metastasis.

D, CT image in the axial plane obtained immediately after irreversible electroporation shows a ring of inflammation (white arrows) around the metastasis. Of note, no colon injury is visible.

E, CT image in the axial plane obtained six months after irreversible electroporation shows shrinking of the metastasis (arrows) and normal colon.

Figure 5. A 57-year-old woman with locally advanced pancreatic ductal adenocarcinoma treated using irreversible electroporation.

A, CT image in the axial plane shows tumor (arrows) of the pancreatic head. The biliary drain was removed before irreversible electroporation..

B, Maximum intensity projection CT image in the axial plane shows needle positioning. Four needles are placed around the pancreatic tumor. White arrow indicates magnetic positioning guidance system (Imactis).

C, CT image in the coronal plane shows needle positioning, four needles surround the tumor.

D, CT image in the axial plane obtained immediately after irreversible electroporation shows haziness of abdominal fat (arrowheads) and gas around the treatment zone (arrows). The gas is due to hydrolytic process of the water induced by the high current used.

<u>Hightlights</u>

1. Irreversible electroporation leads to cell apoptosis and can be used to treat liver, kidney, pancreatic or prostate tumors with effective tumor necrosis.

2. Reversible electroporation allows delivering cytotoxic drugs such as bleomycin and cisplatin, and inducing cell death by apoptosis, a process called electrochemotherapy.

3. Electrochemotherapy can be used to treat solid cutaneous and subcutaneous tumors, such as melanoma, basal cell carcinoma and squamous cell carcinoma.

4. Electric fields used in irreversible electroporation and electrochemotherapy respect collagenic structure of the surrounding tissue offering promising options for tumor ablation particularly those in complex anatomic localizations.

Study [Ref #]	Study design	Number of patients	HCC/ Metastasis/ Others*	Mean tumor size (cm)	Progression-free survival (follow- up duration in months)	Overall survival (follow-up duration in months)	Major complication rate	Minor complication rate
Kingham et al. 2012 [104]	R	28	2/25/1	1	94.3% (6)	N.R.	0%	7%
Cannon et al. 2013 [105]	Р	44	14/30/0	1.1	59.5% (12)	N.R.	0%	20%
Hosein et al. 2014 [106]	R	29	0/29/0	2.7	18% (24)	62% (24)	0%	7%
Niessen et al. 2015 [107]	Р	25	10/9/6	1.7	70.8% (6)	N.R.	N.R.	N.R.
Bhutiani et al. 2016 [108]	Р	30	30/0/0	3	97% (6)	11%	0%	56%
Niessen et al. 2016 [109]	Р	34	34/0/0	2.4	74.8% (6)	97% (12)	18%	23%
Granata et al. 2016 [110]	Р	20	20/0/0	2	91.7% (6)	100% (6)	0%	10%
Distelmaier et al. 2017 [111]	Р	29	5/21/3	N.R.	N.R.	N.R.	0%	28%
Langan et al. 2017 [112]	R	40	7/32/1	1.3	86.3% (24)	N.R.	0%	35%
Niessen et al. 2017 [113]	Р	71	31/36/0	1.8	68.3% (36)	50.7% (36)	7%	10%
Frühling et al. 2017 [114]	Р	30	8/22/0	2.4	65.8% (6)	56.6% (12)	1%	20%
Sutter et al. 2017 [115]	R	58	58/0/0	2.4	70% (12)	96.5% (12)	5%	14%
Mafeld et al. 2018 [116]	R	52	20/29/3	2.7	44% (12)	90% (12) 65% (24) 52% (36)	6%	11%
Martin et al. 2018 [117]	R	26	26/0/0	2.7	75% (12)	65% (12)	4%	12%
Schicho et al. 2018 [118]	R	24	0/24/0	2.2	N.R.	79.1% (12) 52.2% (24) 25% (36)	N.R.	N.R.
Kalra et al. 2019 [119]	R	21	0/21/0	2.6	71% (6)	61.9% (12)	0%	43%
Yang et al. 2019 [120]	Р	22	13/0/9	4.73	50% (12)	66.7% (12)	0%	100%
Stillsrtröm et al. 2019 [121]	R	42	20/20/2	2	63% (12)	N.R.	5%	20%
Cornelis et al. 2020 [122]	R	25	0/25/0	2.1	48.3% (12) 40.5% (24)	82.8% (12) 61.3% (24) 26.8% (36)	16%	8%
Fang et al. 2021 [38]	R	69	33/24/12	N.R.	N.R.	N.R.	4%	N.R.
Meijerink et al. 2021 [123]	Р	51	0/76/0	2.2	76% (12)	78% (31)	22% (including one death)	25%

Table 1. Main studies reporting liver tumors treated using irreversible electroporation

R indicates retrospective; P indicates prospective; HCC indicates hepatocellular carcinoma; Others indicates cholangiocarcinoma and epitheloid hemangioendothelioma; NR indicates not reported.

Only studies including at least 20 patients are reported.

Study [Ref#]	Study design	Number of patients	HCC/ Metastasis	Mean tumor size (cm)	Drug	Complete response (follow-up duration in months)	Partial response (follow-up duration in months)
Edhemovic et al. 2014 [70]	Р	16	0/29	2.3	Bleomycin IV	85% (6)	15% (N.R.)
Coletti et al. 2017 [124]	Р	5	0/9	2.0	Bleomycin IV	33% (6)	0% (6)
Tarantino et al. 2017 [125]	Р	6	6/0	3.4 (all with portal thrombos is)	Bleomycin IV	100% (6 or 9)	0% (6)
Djokic et al. [71]	Р	10	17/0	2.4	Bleomycin IV	80% (6)	20% (6)
Djokic et al. 2020 [72]	Р	24	32/0	2.5	Bleomycin IV	79.2% (6)	16.6% (6)

Table 2. Main studies reporting liver tumors treated using electrochemotherapy

IV indicates intravenous administration; R indicates retrospective; P indicates prospective; HCC indicates hepatocellular carcinoma; NR indicates not reported. Only studies including at least five patients are reported.

Study [Ref#]	Study design	Number of patients	Mean tumor size (cm)	Overall survival (months)	complication	Minor complication rate	Mortality rate
			Irreversi	ble electropora	tion		
Martin et al. 2013 [32]	Р	54	3.2	20	24%	55.5%	2%
Martin et al. 2015 [33]	R	200	2.8	24.	18.5%	50.5%	2%
Lambert et al. 2016 [126]	Р	21	3.8	10.2	23.8%	N.R.	0%
Yan et al. 2016 [127]	R	25	4.2	NR	36%	16%	0%
Narayanan et et al. 2017 [128]	R	50	3.2	27	20%	N.R.	0%
Scheffer et al. 2017. [129]	Р	25	3.6	11	40%	40%	0%
Liu et al. 2019 [130]	Р	54	4.9	16.2 20.3 if IRE+ chemotherapy	7.4%	81%	0%
Ruarus et al. 2020 [29]	Р	50	3.7	11.6 14.9 if IRE + FOLFIRINOX	42%	28%	2%
Van Veldhuisen et al. 2020 [35]	Р	30	5.3	17.0	20%	23%	0%
	1	1		ochemotherap		1	-
Granata et al. 2015 [36]	Р	13	5.1	N.R.	23%	0%	0%
Granata et al. 2017 [131]	Р	19	5.1	N.R.	N.R.	N.R.	N.R.

Table 3. Main studies reporting irreversible electroporation (IRE) and electrochemotherapy (ECT) for the treatment of pancreatic adenocarcinoma

IRE indicates irreversible electroporation; R indicates retrospective; P indicates prospective; N.R. indicates not reported. For irreversible electroporation, only studies including at least 20 patients are reported. For electrochemotherapy, only studies including at least 15 patients are reported

Study [Ref#]	Study design	Number of patients	Mean tumor size (cm)	Overall survival at 2 years	Major complication rate (>grade 3)	Technical success
Trimmer et al. 2015 [132]	Р	20	2.2	N.R.	0%	90%
Canvasser et al. 2017 [44]	Р	41	2.0	100%	0%	93%
Dai et al. 2021 [133]	R	47	2.2	90.6%	0%	N.R.

Table 4. Main studies reporting irreversible electroporation for the treatment of renal cancer

R indicates retrospective; P indicates prospective; N.R. indicates not reported. Only studies including at least 20 patients are reported.

Study [Ref#]	Study design	Number of patients	In-field recurrence (%)	Functional outcomes	Complications (n; %)
Valerio et al. 2014 [134]	R	34	16%	Continence, 100%, Preserved potency, 95%	Grade I: 12 (35%) Grade II:10 (29%) Grade III: 0 (0%)
Ting et al. 2016 [135]	Р	32	0%	Continence, 100% Preserved potency, 100%	Grade I: 5 (20%) Grade II: 0 (0%) Grade III: 1(4%)
Murray et al. 2016 [136]	R	25	16%	Continence, 91% Preserved potency, 92%	Grade I: 6 (22%) Grade II:7 (29%) Grade III: 1(7%)
Van den Bos et al. 2016 [137]	Р	63	16%	Continence, 100% Preserved potency, 77%	Grade I: 15 (24%) Grade II:7 (11%) Grade III:0 (0%)
Collettini et al. 2019 [138]	Р	30	18%	Continence, 97%, Preserved potency, 79%	Grade I: 6 (20%) Grade II: 3 (10%) Grade III: 1 (3%)
Blazeski et al. 2020 [49]	Р	123	3% (excluding initial 32 patients)	Continence, 99%, Preserved potency, 93%	Grade I: 272 (22%) Grade II: 11 (9%) Grade III: 0 (0%)
Wang et al. 2022 [50]	Р	191	6% (out of 100 patients)	Median international prostate symptom score, 4.5 (IQR: 2.0, 9.5) Median international index of erectile function score, 2.0 (IQR: 0.5, 12.5)	Grade I; 33 (30%) Grade II; 7 (6%) Grade III; 1 (1%)

Table 5. Main studies reporting irreversible electroporation for the treatment of prostate cancer	C
Tuble et main studies reporting file versione electroportation for the readment of prostate earleer	

R indicates retrospective; P indicates prospective; N.R. indicates not reported. Only studies including at least 20 patients are reported.

Study [Ref#]	Drug injection modality	Number of patients	Number of lesions	-	Partial response (%)	Rate of recurrence (%) and follow-up (months)
Jamsek et al. 2020 [139]	IV	28	42	98	2	21% (20-55)
Rotuno et al. 2018 [140]	IV	10	26	83	17	N.R.
Campana et al. 2017 [141]	IV/IT	84	185	63	36	20% (60)
Clover et al. 2020 [142]	IV/IT	298	567	85	11	N.R.
Heller et al. 1998 [143]	IT	20	54	94	6	0% (28)
Peycheva et al. 2001	IT	99	194	96		93% (36)
Clover et al. 2020 [144]	IT	45	65	92	8	7.5% (60)
Montuori et al. 2018 [145]	IT	11	15	100	0	0% for 9 patients (3–23)
Peycheva et al. 2004 [146]	IT	85	85	100	0	20% for short pulse, 0% for long pulse (12)

Table 6. Main studies reporting electrochemotherapy for the treatment of skin tumors.

Only studies including at least 10 patients are reported. IV indicates intravenous; IT indicates intra tumoral; N.R. indicates not reported.

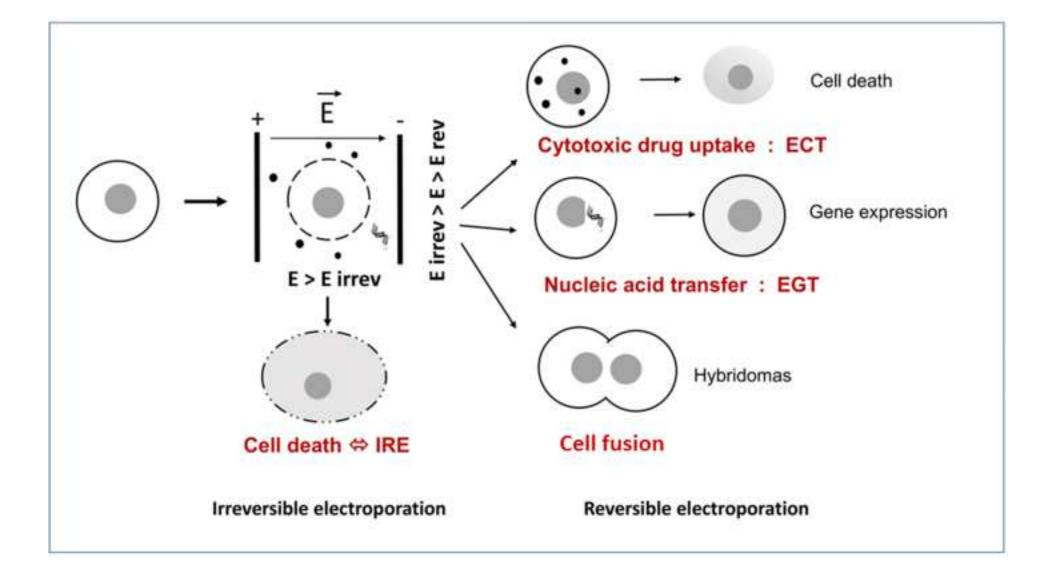



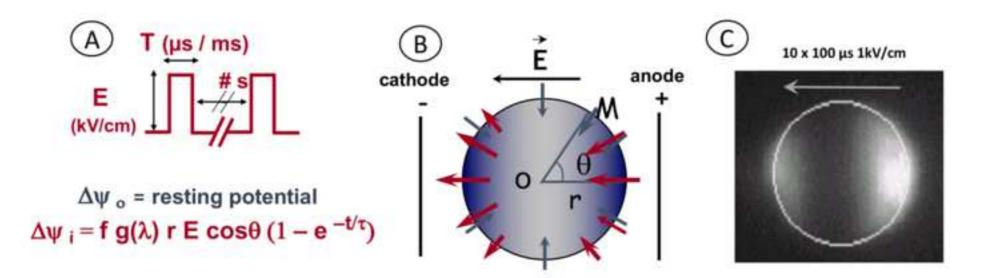

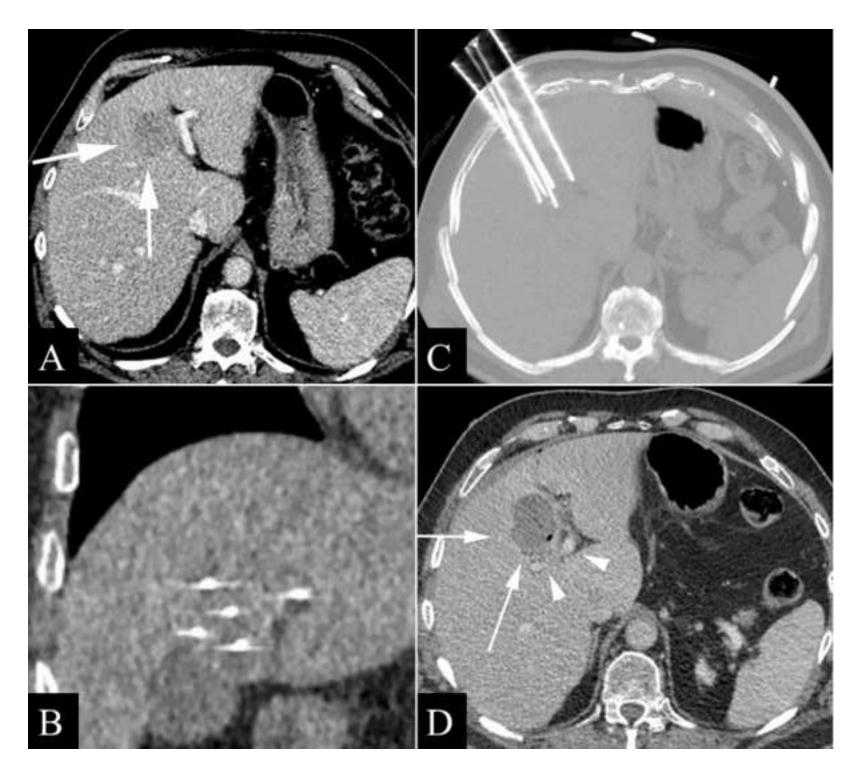

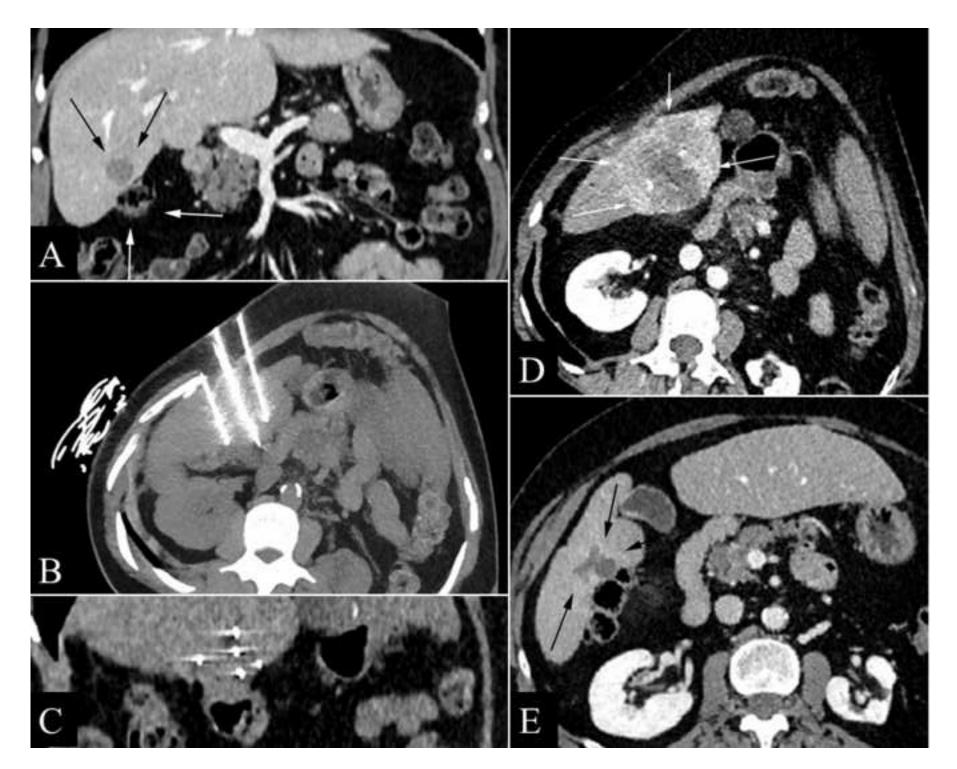

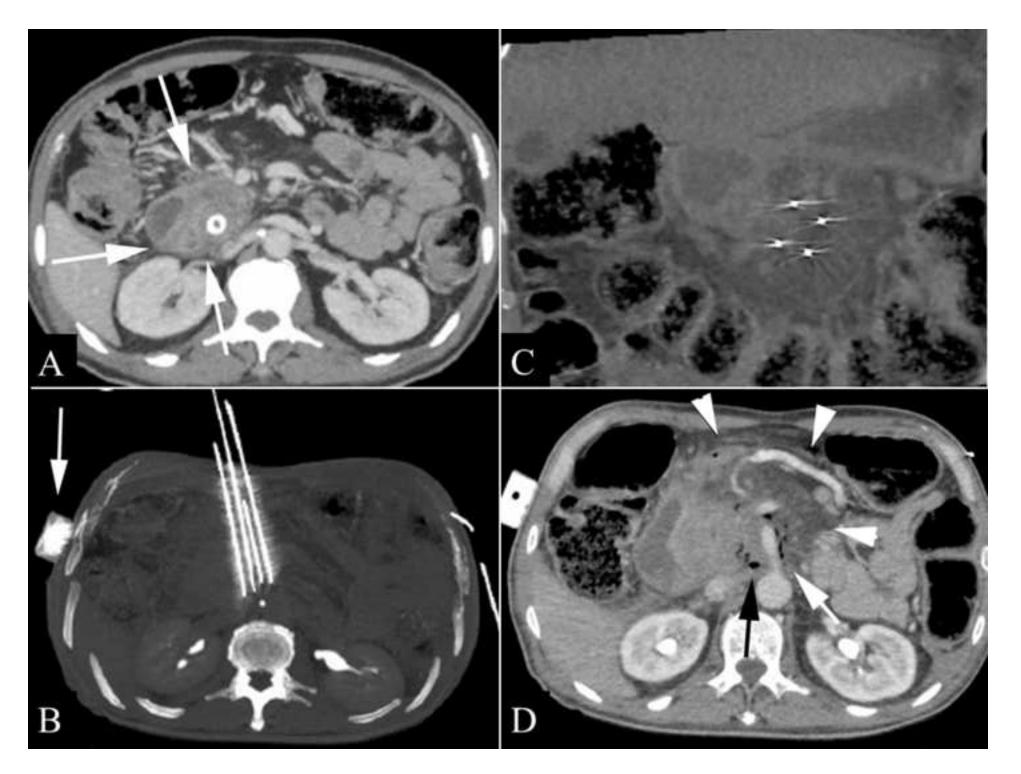

<u>Credit authors statement</u>

Conceptualization JP Tasu Methodology JP Tasu, MP Rolls Validation JP Tasu, D Tougeron, MP Rolls Formal Analysis Not applicable Investigation Not applicable Data Curation Not applicable Writing - Original Draft JP Tasu, MP Rolls Writing - Review & Editing JP Tasu, MP Rolls S, D Tougeron Visualization JP Tasu Supervision JP Tasu Funding acquisition Not applicable

Author responsibilities, integrity, ethics

Article	title :	Applications of electricity in oncology; A state of the art of irreversible ELSEVIER
Humar	The au <u>Helsin</u>	nimal rights uthors declare that the work described has been carried out in accordance with the <u>Declaration of</u> <u>ki</u> of the World Medical Association revised in 2013 for experiments involving humans as well as in dance with the EU Directive <u>2010/63/EU</u> for animal experiments.
~	Not ap	oplicable.
Inform	The a	sent and patient details uthors declare that this report does not contain any <u>personal information</u> that could lead to the fication of the patient(s).
¥	Not ap	oplicable
	includ	uthors declare that they obtained a written <u>informed consent</u> from the patients and/or volunteers ed in the article. The authors also confirm that the personal details of the patients and/or volunteers been removed.
v	Not ap	oplicable
Disclos	The a	interest uthors declare that they have no known <u>competing financial</u> or <u>personal relationships</u> that could be d as influencing the work reported in this paper.
		uthors declare the <u>following financial</u> or <u>personal relationships</u> that could be viewed as influencing the reported in this paper:
Fundin 「~	-	ork did not receive any grant from funding agencies in the public, commercial, or not-for-profit sectors.
	This w	vork has been <u>supported</u> by:

Author contributions



All authors attest that they meet the current International Committee of Medical Journal Editors (<u>ICMJE</u>) criteria for Authorship.

Acknowledgements

The authors would like to thank Mr Jeffrey Arsham for his useful English review of this document.

Reviewers' Comments:

The authors have significantly improved their manuscript. However, the paper is much too long.

In addition, there is a problem with the numbering of the sections 2. History of high voltage pulses in medicine and 2- The basics of Electroporation Corrections done all along the text

The authors should consider making an introduction that discusses the use of electroporation in the more general spectrum of percutaneous ablative treatments, addressing the current use of RFA, microwave ablation and cryotherapy and why electroporation shows promises. They should references RFA, microwave ablation and cryotherapy with, but not exhaustively, the following references

Introduction was rewritten and the first paragraph completely removed and changed for; Thermal tumor ablation techniques include radio-frequency (RF), microwave (MW), laser, high-intensity focused ultrasound (HIFU) and cryoablation which can be used in the treatment of tumors of the liver, kidney, bone, and lung [1] [2]. Complete tissue necrosis is achieved by heating or cooling the targeted tissue to a cytotoxic temperature, less than -40° C or more than 60° C. However, thermal ablation of tumors adjacent to large vessels is affected by the cooling effect of the liquid flow in the lumen, called heat sink effect, which can lead to incomplete ablation. In addition, thermal injuries of non-target tissue such as nerves, vessels, bile or pancreatic ducts are possible.

Electroporation is a non-thermal technique using high-frequency electrical pulses to permeate cell membranes. Irreversible electroporation (IRE) describes the loss of semipermeable barrier properties of wall cells explaining apoptosis by lethal disruption of the osmotic balance between the cell inside and the environment outside [3, 4]. Electroporation is reversible if disturbances of cell membrane properties are temporary. Both techniques avoid the heat sink effect for tumors near the vessels and do not cause damage to the extracellular matrix because of lack of cell membrane structure [5].

References were added as requested

Young S, Rivard M, Kimyon R, Sanghvi T. Accuracy of liver ablation zone prediction in a single 2450MHz 100 Watt generator model microwave ablation system: An in human study. Diagn Interv Imaging. 2020;101:225-233.

Tomita K, Iguchi T, Matsui Y, Uka M, Umakoshi N, Hiraki T. Pneumodissection during percutaneous renal cryoablation resulting in massive subcutaneous and mediastinal emphysema. Diagn Interv Imaging 2022;103:231-232.

They authors should consider deleting ALL historical references, which will help reduce the number of references and be more straight to the point with a section that briefly explains the concepts of reversible and irreversible electroporation Done

Section 2.1 and 2.2 should be deleted or restricted to two sentences that can be placed in the Introduction Done

In the section entilted "Liver cancers", the authors should add the following reference

Garnon J, Auloge P, Dalili D, Cazzato RL, Gangi A. Percutaneous irreversible electroporation of porta hepatis lymph node metastasis. Diagn Interv Imaging 2021;102:53-54. This reference was already present in the previous version in the paragraph "other applications". Considering that the topic of this report is not liver, we have maintained the reference in the chapter on node treatment.

Suggest adding the following references in the corresponding sections of the paper

Vroomen LGPH, Petre EN, Cornelis FH, Solomon SB, Srimathveeravalli G. Irreversible electroporation and thermal ablation of tumors in the liver, lung, kidney and bone: What are the differences? Diagn Interv Imaging 2017 ;98(9):609-617. Added Cornelis FH, Korenbaum C, Ben Ammar M, Tavolaro S, Nouri-Neuville M, Lotz JP. Multimodal imageguided electrochemotherapy of unresectable liver metastasis from renal cell cancer. Diagn Interv Imaging 2019;100:309-311. The 2 references were added in the text (introduction for the first, liver for the second)

Tables are fine

Figures should be checked because there is figure 4f but no figure 4e Numeration was corrected.

The authors would like to greatly thank the reviewer for his useful comments.