

# CDX2 in Congenital Gut Gastric-Type Heteroplasia and Intestinal-Type Meckel Diverticula

Elisabeth Martin, Marie Vanier, Manuela Tavian, Eric Guerin, Claire Domon-Dell, Isabelle Duluc, Isabelle Gross, Jonathan Rowland, Sunghoon Kim, Jean-Noël Freund

# ► To cite this version:

Elisabeth Martin, Marie Vanier, Manuela Tavian, Eric Guerin, Claire Domon-Dell, et al.. CDX2 in Congenital Gut Gastric-Type Heteroplasia and Intestinal-Type Meckel Diverticula. Pediatrics, 2010, 126 (3), pp.e723-e727. 10.1542/peds.2009-3512 . hal-03789463

# HAL Id: hal-03789463 https://hal.science/hal-03789463v1

Submitted on 7 Oct 2022

**HAL** is a multi-disciplinary open access archive for the deposit and dissemination of scientific research documents, whether they are published or not. The documents may come from teaching and research institutions in France or abroad, or from public or private research centers. L'archive ouverte pluridisciplinaire **HAL**, est destinée au dépôt et à la diffusion de documents scientifiques de niveau recherche, publiés ou non, émanant des établissements d'enseignement et de recherche français ou étrangers, des laboratoires publics ou privés.



Distributed under a Creative Commons Attribution - NonCommercial 4.0 International License

OFFICIAL JOURNAL OF THE AMERICAN ACADEMY OF PEDIATRICS

# PEDIATRICS<sup>®</sup>

# CDX2 in Congenital Gastric-Type Heteroplasia and Intestinal-Type Meckel Diverticula

Journal:	Pediatrics
Manuscript ID:	2009-3512.R1
Article Type:	Case Report
Date Submitted by the Author:	30-Apr-2010
Complete List of Authors:	Martin, Elisabeth; INSERM, U682 Vanier, Marie; INSERM, U682 Tavian, Manuela; INSERM, U682 Guérin, Eric; CHU Strasbourg-Hautepierre, Service de Biochimie et Biologie Moléculaire Domon-Dell, Claire; INSERM, U682 Duluc, Isabelle; INSERM, U682 Gross, Isabelle; INSERM, U682 Rowland, Jon; Children's Hospital and Research Center, Department of Pathology Kim, Sunghoon; Children's Hospital and Research Center, Deparetment of Pediatric Surgery Freund, Jean-Noel; INSERM, U682
Keyword/Category:	Developmental



# CDX2 in congenital Gut Gastric-Type Heteroplasia and Intestinal-Type Meckel Diverticula

Elisabeth MARTIN, BS <sup>1,2</sup>, Marie VANIER, BS <sup>1,2</sup>, Manuela TAVIAN, PhD <sup>1,2</sup>, Eric GUERIN, MD <sup>1,2</sup>, Claire DOMON-DELL, PhD <sup>1,2</sup>, Isabelle DULUC, PhD <sup>1,2</sup>, Isabelle GROSS, PhD <sup>1,2</sup>, Jonathan ROWLAND, MD <sup>3</sup>, Sunghoon KIM, MD <sup>4</sup> and Jean-Noël FREUND, PhD <sup>1,2</sup>

<sup>1</sup> INSERM, U682, Strasbourg, F-67200 France; <sup>2</sup> Université de Strasbourg, F-67070 France;
<sup>3</sup> Departments of Pathology and <sup>4</sup> Pediatric Surgery, Children's Hospital and Research Center
Oakland, Oakland, CA 94609, USA

Address for correspondence:

Dr. Jean-Noël Freund

INSERM U682, 3 Avenue Molière, 67200 Strasbourg, France Tel: (+33) 388 27 77 27; Fax (+33) 388 26 35 38

Email: jean-noel.freund@inserm.fr

Short title: Gastric heteroplasia in the ventral midline of midjejunum

Keywords: gastric heteroplasia, Meckel's diverticulum, endoderm, CDX2, homeobox gene

We declare no financial relationships relevant to this article.

### Abstract

The mechanisms determining organ identity along the digestive tract are poorly understood in humans. Here we describe a rare case of a young patient, who presented with congenital gastric-type heteroplasia in the midjejunum. The lesions, located along the antimesenteric midline of the gut, are made of histologically and functionally normal gastric epithelium without inflammation or in situ / invasive carcinoma. They resemble the anatomy of the lesions developing in the mouse gut as a result of haploinsufficiency of the *Cdx2* homeobox gene. The lesions were devoid of CDX2, yet without mutation in the coding sequence or in a cis-regulatory element required for intestine-specific expression. Combining these data with the CDX2 expression pattern established in human embryos and in cases of Meckel's diverticula, we propose a scenario for this patient's presentation, in which CDX2 was missing in the site of ventral closure during gut morphogenesis, with subsequent default differentiation into gastric instead of intestinal tissue. Altogether, these observations argue in favour of a pivotal role played by *CDX2* in determining intestinal identity during human embryonic development, as previously shown experimentally in mice.

### Introduction

Gastric metaplasia in the gut is a relatively frequent finding in adults, associated with inflammatory process and clinically linked to diarrhea, ulceration, obstruction or gastrointestinal bleeding. Unlike metaplasia in adults, congenital gastric-type heteroplasia in the small intestine or colon is extremely rare (1), except in cases of Meckel's diverticulum or intestinal duplications. In mice, intestinal heteroplasia made of gastric and esophageal tissue is the major phenotype exhibited by animals heterozygous for the gene encoding the homeotic transcription factor Cdx2, and they result from the sporadic loss of function of the second wild type allele during gut morphogenesis (2). Moreover, targeted disruption of  $Cdx^2$  in the endoderm earlier at gastrulation converts the presumptive intestinal epithelium into esophagus-like epithelium (3). Even if these experimental data point to the crucial role played by  $Cdx^2$  for intestinal fate determination in mice, evidence is still missing in human. Here we report the case of a 9-year old patient who had gastric heteroplasia along the ventral midline of the midjejunum, and we show that the lesions are devoid of CDX2 expression. We discuss a possible scenario for the development of these lesions. Analyzing CDX2 expression during human embryonic development and in remnants of the vitelline duct in Meckel's diverticulum corroborates the model.

## **Patient presentation**

The patient, a young boy, was first hospitalized at the age of 8 years for an episode of syncope. He was found to have significant anemia and diagnosed with hereditary elliptocytosis with iron deficiency anemia. There was no family history of anemia and he was on iron therapy since his diagnosis, but antenatal history was not available. By the age of 9 years, he had again significant bleeding episode requiring ICU admission. He underwent upper and lower endoscopies with biopsies which did not reveal any abnormality. Tc-99m pertechnetate scans performed at the time of hospitalization and again two weeks later were read as normal. Without performing small bowel follow through, MRI or capsule endoscopy, a decision was then made to perform intraoperative laparoscopic examination of the small intestine which revealed an elongated thickened area of nodularity on the antimesenteric side of midjejunum. The procedure was converted to an open operation and about 50 cm of jejunum containing the palpable nodularity and a normal appearing appendix were resected. The patient recovered from the operation without complications. Retrospective analysis of the pertechnetate scans showed a very faint elongated uptake in the left upper abdomen corresponding to the jejunal lesion which was missed on initial analyses. Patient has done well subsequently to the operation without gastrointestinal bleeding in the following three years.

Pathologic analysis showed a non-duplicated jejunum containing numerous foci of gastric-type heterotopias along the antimesenteric line of the intestine (Fig 1a,b). Histological examination revealed that the unremarkable jejunal mucosa merged into well developed gastric-like mucosa with numerous chief and parietal cells (Fig 1c). There was a band of atypical epithelium in the heterotopic mucosa but no in-situ or invasive carcinoma. The atypical glands showed mitotic activity with hyperchromatic nuclei situated basally, and maturation at the surface. A few foci of inflammation were noted in the heterotopic mucosa. Bland appearing glands extended below the muscularis mucosa in numerous areas. No vascular abnormalities were noted. The appendix was normal.

The gastric-type epithelium was functional, including H/K-ATPase expression in parietal cells, Muc6 in fundic glands and in bland glands underneath the muscularis mucosa,

#### **Confidential - Not for Circulation**

Muc5AC in foveolar and mucous neck cells (Fig 1d,e,f), as well as gastrin and chromogranin A in endocrine cells, and lyzozyme in fundic glands (not shown). Conversely, the atypical epithelium failed to express intestinal differentiation markers like Muc2 and Alkaline Phosphatase characterizing goblet and absorptive cells respectively (Fig 1g,i), in contrast to the normal adjacent intestinal epithelium (Fig 1h,j). Thus, the lesions are made of ectopic but cytologically normal gastric mucosa.

Since gastric-type heteroplasia in the intestine is a hallmark of  $Cdx^{2+/-mice}$  upon total loss of expression of Cdx2 (2), we examined CDX2 expression in the ectopic gastric tissue. A complete loss of expression was found in the lesions unlike the normal adjacent intestinal epithelium (Fig 2a,b). However, genomic DNA sequencing failed to reveal any mutation in the three exons and in the exon/intron boundaries of the CDX2 gene of the patient. Single nucleotide polymorphism was found at two positions in the 3'-untranslated gene region (T>G and C>T respectively 10 and 18 nucleotides downstream of the translation stop codon), and at two positions within the coding sequence. One is a C>T transition in codon 293, which changes the amino acid sequence from Ser to Pro, and corresponds to a polymorphism already reported (SNP rs1805107) without association with gut malformation. The second is a G>T transversion that changes amino acid 149 from Ala to Ser and creates a putative phosphorylation site. Thus, we constructed three expression plasmids encoding respectively wild-type CDX2, the mutated form containing Ser instead of Ala at position 149 and a mutated form containing Gln at position 149 to mimic constitutive phosphorylation. Reporter luciferase assays with a plasmid containing a typical target of the CDX2 protein, the sucraseisomaltase promoter, showed no difference in transcriptional activation by the wild-type and the two mutated CDX2 forms, suggesting that changing the amino acid 149 has no deleterious effect on protein activity. Recently, an upstream regulatory region required for intestinespecific expression of  $Cdx^2$  has been described in mice (4). Sequencing the corresponding

region in the patient (between -10186 to -9646 upstream of the translation start site) and the highly conserved proximal promoter and 5'untranslated region of the *CDX2* gene (from -1058 to -1) also failed to detect any nucleotide change, indicating no alteration of these cisregulatory elements in the patient.

Although the cause of CDX2 deficiency in the lesions remains elusive, we propose a scenario based on the fact that the lesions are distributed along the ventral antimesenteric midline of the gut. During gastrulation, cells of the definitive endoderm intercalate and displace the visceral endoderm that later forms the yolk sac endoderm; then, by lateral flexure of the embryonic disc, the definitive endoderm folds and its lateral margins meet ventrally to close the digestive tube that remains eventually connected to the yolk sac by the constricted vitelline duct. In the patient, we propose that CDX2 expression was missing from a portion of the lateral margins of the definitive endoderm, so that the site of ventral closure became devoid of CDX2 and subsequently adopted a gastric-type identity. To challenge this scenario, we analyzed CDX2 expression in 25-day human embryos, which corresponds to a gut morphogenesis stage where the tube is still largely open to the yolk sac at the midgut level but already closed in the hindgut (Fig 2c) (5). Midgut sections showed CDX2 protein in the dorsal and lateral sides of the open gut tube, with a decreasing gradient towards the yolk sac endoderm (Fig 2d). Interestingly, sections at the hindgut level revealed that CDX2 is present not only in the entire epithelial layer lining the closed gut tube, but also in the dorsal-most part of the yolk sac (Fig 2e). This indicates that the territory of CDX2 expression extends beyond the gut endoderm into the yolk sac endoderm to ensure intestinal fate when closure occurs in the ventral midline. Inversely, the scenario proposed for the patient suggests that the ventral limit of the CDX2 territory failed to reach the site of closure, leaving a ventral area devoid of CDX2 which then differentiated as gastric epithelium.

The vitelline duct connecting the yolk sac to the gut tube is resorbed after gestation week eight. However, resorption is incomplete in 2% of the human population (Fig 2f) and remnants, known as Meckel's diverticula, differentiate into several types of digestive structures. Since CDX2 expression extends into a portion of the yolk sac endoderm in embryos, we anticipated that areas of the vitelline duct remnants which exhibit an intestinaltype differentiation may express CDX2, whereas those differentiated into a gastric or pancreatic fate may be free of CDX2. This was corroborated by immunohistochemistry on a collection of Meckel's diverticula, which showed a strict correlation between the areas exhibiting an intestinal-type differentiation and those expressing CDX2 (Fig 2g).

#### Discussion

The congenital lesions of this young patient share properties with the gastric-type heteroplasia reported in mice upon loss of function of the homeobox gene  $Cdx^2$  in the developing gut endoderm. Despite the lack of inactivating mutation in the  $CDX^2$  gene, the remarkable location of the lesions along the antimesenteric midline suggests a scenario in which CDX2 was missing ventrally in the closure site of the gut. The profound morphological changes associated here with the defect of  $CDX^2$  in the gut were accompanied by an increase in Shh expression and a loss of  $\alpha$ -smooth-muscle-actin-positive myofibroblasts (not show), which correlates with the inverse effects observed in the intestine-type metaplasia that develop in transgenic mice upon ectopic expression of  $Cdx^2$  in the gastric mucosa (6-8). The CDX2 pattern shown here in the developing gut and vitelline endoderm, together with the close relationship between the presence or absence of CDX2 respectively in intestinal-type Meckel's diverticula and in congenital gastric heteroplasia strongly support the notion that CDX2 plays a primary role in determining intestinal identity during human gut development, as demonstrated experimentally in mice.

### Acknowledgements

We thank Dr Isabelle Van Seuningen (Inserm U837, Lille, France) for the anti-mucins antibodies.

# REFERENCES

- Lambert MP, Heller DS, Bethel C. Extensive gastric heterotopia of the small intestine resulting in massive gastrointestinal bleeding, bowel perforation, and death: report of a case and review of the literature. Pediatr.Dev.Pathol 2000;3:277-280.
- Beck F, Chawengsaksophak K, Waring P, Playford RJ, Furness JB. Reprogramming of intestinal differentiation and intercalary regeneration in cdx2 mutant mice. Proc Natl Acad Sci U S A 1999;96:7318-7323.
- Gao N, White P, Kaestner KH. Establishment of Intestinal Identity and Epithelial-Mesenchymal Signaling by Cdx2. Dev.Cell 2009;16:588-599.
- Benahmed F, Gross I, Gaunt SJ *et al.* Multiple regulatory regions control the complex expression pattern of the mouse Cdx2 homeobox gene. Gastroenterology 2008;135:1238-1247, 1247.
- Tavian M, Peault B. Analysis of hematopoietic development during human embryonic ontogenesis. Methods Mol.Med. 2005;105:413-424.
- Mutoh H, Hakamata Y, Sato K *et al.* Conversion of gastric mucosa to intestinal metaplasia in Cdx2-expressing transgenic mice. Biochem.Biophys.Res.Commun. 2002;294:470-479.
- 7. Mutoh H, Sakurai S, Satoh K *et al.* Pericryptal fibroblast sheath in intestinal metaplasia and gastric carcinoma. Gut 2005;54:33-39.
- Mutoh H, Hayakawa H, Sashikawa M, Sakamoto H, Sugano K. Direct repression of Sonic Hedgehog expression in the stomach by Cdx2 leads to intestinal transformation. Biochem.J. 2010;427:423-434.

## **LEGENDS OF THE FIGURES**

#### Figure 1

Morphology at low (a) and high (b) magnification, and histology (c) of the ectopic lesions located at the antimesenteric side of the midjejunum. Immunohistochemistry shows gastric markers, H/K ATPase (d), Muc6 (e) and Muc5AC (f) in the lesions, but loss of expression of intestinal markers, Muc2 (g) and Alkaline Phosphatase (i), in contrast to the Muc2 (h) and Alkaline Phosphatase expression (j) in the normal adjacent intestinal mucosa. Bar is 100 µm in c-j.

#### Figure 2

Lesions are devoid of CDX2 protein (a) in contrast to the normal adjacent intestinal epithelium (b). (c) Schematic drawing of a 25d human embryo showing the midgut (mg), hindgut (hg) and yolk sac (ys); sections at the level of the midgut and hindgut are indicated. (d) and (e), CDX2 immunostaining at the level of the midgut and hindgut, respectively. (f) Schematic representation of the abdomen showing Meckel's diverticulum corresponding to remnants (rmn) of the vitelline duct (dotted) that connects the ileum (il) to the umbilicus (umb). (g) CDX2 immunodetection in Meckel's diverticula shows restricted staining in intestinal-type area (right) and absence of CDX2 in gastric-type area (left). Bar is 100  $\mu$ m in a,b,d,e and 200  $\mu$ m in g.

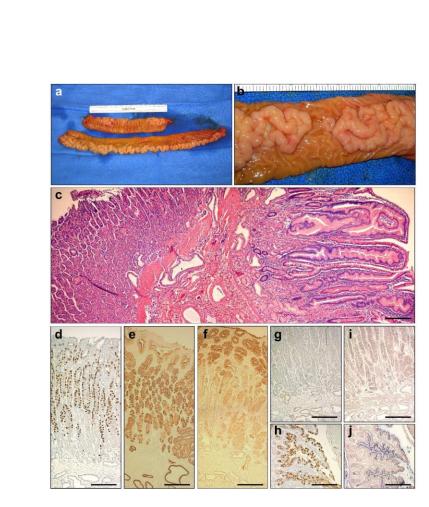

Figure 1

210x297mm (600 x 600 DPI)

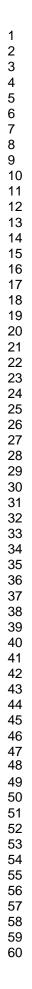



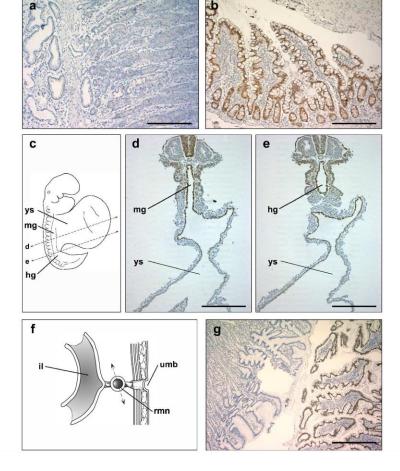

Figure 2

210x297mm (600 x 600 DPI)