

Tonate Virus and Fetal Abnormalities, French Guiana, 2019

Veronique Lambert, Antoine Enfissi, Mathilde Lefebvre, Leo Pomar, Sobhi Kedous, Fabien Guimiot, Gabriel Carles, Anne Lavergne, Dominique Rousset, Najeh Hcini

▶ To cite this version:

Veronique Lambert, Antoine Enfissi, Mathilde Lefebvre, Leo Pomar, Sobhi Kedous, et al.. Tonate Virus and Fetal Abnormalities, French Guiana, 2019. Emerging Infectious Diseases, 2022, 28 (2), pp.445-448. 10.3201/eid2802.210884 . hal-03691250

HAL Id: hal-03691250 https://hal.science/hal-03691250

Submitted on 9 Jun2022

HAL is a multi-disciplinary open access archive for the deposit and dissemination of scientific research documents, whether they are published or not. The documents may come from teaching and research institutions in France or abroad, or from public or private research centers. L'archive ouverte pluridisciplinaire **HAL**, est destinée au dépôt et à la diffusion de documents scientifiques de niveau recherche, publiés ou non, émanant des établissements d'enseignement et de recherche français ou étrangers, des laboratoires publics ou privés.



Distributed under a Creative Commons Attribution 4.0 International License

Tonate Virus and Fetal Abnormalities, French Guiana, 2019

Veronique Lambert, Antoine Enfissi, Mathilde Lefebvre, Leo Pomar, Sobhi Kedous, Fabien Guimiot, Gabriel Carles, Anne Lavergne, Dominique Rousset, Najeh Hcini

We report a case of vertical transmission of Tonate virus in a pregnant woman from French Guiana. The fetus showed severe necrotic and hemorrhagic lesions of the brain and spinal cord. Clinicians should be made aware of possible adverse fetal outcomes in pregnant women infected with Tonate virus.

(VEE) **7**enezuelan equine encephalomyelitis complex viruses consist of antigenically related arboviruses widely distributed throughout the Americas (1). Only subtype I varieties AB and C cause severe equine epizootics and human outbreaks marked by the occurrence of encephalitis and fetal damage (2). The other subtypes are endemic in small areas of South America (3). In 1973, subtype III-B, the Tonate virus (TONV), was isolated in birds from French Guiana (4). It has since been found in neighboring countries and in South Dakota and Colorado in the United States (5,6). The wild cycle of TONV is still poorly understood. Transmission by Culicidae insects has been observed during the rainy season (4). Birds and bats are the only identified vertebrate hosts (7). In humans in French Guiana, TONV seroprevalence suggests endemic transmission, particularly along the coast of the Bas Maroni region (8). However, clinical descriptions remain scarce, and no adverse pregnancy outcomes or vertical transmission have been reported (9,10). We report a case of vertical transmission of TONV from a pregnant woman to her fetus and describe ultrasonographic and fetopathological findings.

Author affiliations: West French Guiana Hospital Center, Saint-Laurent-du-Maroni, French Guiana (V. Lambert, L. Pomar, S. Kedous, G. Carles, N. Hcini); Institut Pasteur Arbovirus National Reference Center, Cayenne, French Guiana (A. Enfissi, A. Lavergne, D. Rousset); Centre Hospitalo-Universitaire Robert Debre, Paris, France (M. Lefebvre, F. Guimiot); University of French Guiana, Cayenne, French Guiana (N. Hcini)

The Study

During the 2019 rainy season, a 33-year-old woman living in the Bas Maroni region of French Guiana was referred to the prenatal diagnosis unit at West French Guiana Hospital Center (Saint-Laurent-du-Maroni, French Guiana) for fetal anomalies. This healthy G8P7 woman had no history of genetic disorders or birth defects from previous pregnancies. She was asymptomatic during the first trimester of pregnancy and tested negative for syphilis, toxoplasmosis, rubella, cytomegalovirus, chikungunya, and Zika. An ultrasound screening performed at 20 weeks of gestation showed a hydropic fetus with microcephaly. The atrophic cerebral mantle exhibited calcifications and moderate ventriculomegaly. The corpus callosum, the cerebellum, and the brain stem were dysplastic. The fetus manifested limb malformations and an absence of swallowing at the time of the serially performed sonograms (Appendix Figure, https:// wwwnc.cdc.gov/EID/article/28/2/21-0884-App1. pdf). Therefore, we performed amniocentesis for etiological investigation. Because of the poor prognosis, the mother elected to terminate the pregnancy. After approval by the multidisciplinary center for prenatal diagnosis, the pregnancy was terminated without complication. The patient gave written informed consent for the publication of her case.

Karyotype and array comparative genomic hybridization were normal. Results of screening for metabolic diseases were negative. All PCR and reverse transcription PCR (RT-PCR) for toxoplasmosis, rubella, cytomegalovirus, herpes simplex virus, and common arboviruses from the Amazon were negative. However, we reproducibly detected the presence of a VEE complex virus in the amniotic fluid with a real-time RT-PCR test yielding cycle threshold values of 30. Furthermore, although maternal serum samples collected 2 months before pregnancy were negative for TONV IgM, the test was positive at the time of pregnancy termination.

DOI: https://doi.org/10.3201/eid2802.210884

DISPATCHES

To detect serum TONV IgM, the Arbovirus National Reference Center in French Guiana used an inhouse IgM capture ELISA test that used whole virusbased antigens obtained from the brains of newborn mice and hyperimmune ascitic fluids. We calculated the ratio of the optical density obtained from the patient's serum to the TONV antigen divided by the optical density of the same serum on a TONV-negative antigen. We set a ratio of >3 to define the presence of TONV IgM. Evolution of the test ratio from 1.1 (negative) to 19 (strongly positive) between the 2 samples with a threshold of positivity defined by a ratio >3 suggested maternal seroconversion during early pregnancy. We obtained additional molecular amplifications from amniotic fluid using primers targeting different regions of the TONV genome (Appendix Table) and sequenced the amplicons, which yielded partial genome sequences of 256 bp corresponding to the 5'NC/nonstructural protein 1 genomic region, 176 bp to the nonstructural protein 1 region, and 374 bp to the E3/E2. We compared phylogenetic analysis results of the sequences against available VEE complex sequences in GenBank, which showed that the virus was very closely related to TONV (accession no. AF075254); the considered genome sequences shared 96.8%-98.9% nt sequence identity and 98.7%-100% aa sequence identity with TONV (Figure 1; Appendix). The rarity of molecular detection of TONV and its divergence from the only strain previously available at our laboratory ruled out contamination as a possible cause of these results.

Fetal autopsy identified a male fetus, small for 22 weeks of gestation, with dysmorphism and fetal akinesia deformation sequence (Figure 2, panel A). Neuropathologic examination discovered a notable meningeal hemorrhage and confirmed mild hydrocephaly (Figure 2, panel B). Histologic examination found neuronal migration disorders (overmigration and nodular heterotopia), microglial reaction, and subarachnoidal hemorrhage (Figure 2, panel D). The spinal cord was depleted of motor neurons (Figure 2, panel C). We detected multiple calcifications in the grey matter of the brain, cerebellum, upper cervical spine, and mesencephalon (Figure 2, panel B). The retina was dysplastic. In addition, the viscera revealed stigmata of ingestion of inflammatory fluid, rich in polynuclear cells. We found calcification in the liver. Because of the unavailability of a commercial probe and a positive control slide, reading the immunostaining TONV antibody test results was difficult. The high level of background suggested that the positivity of the anti-TONV signal in the cortical mantle should be interpreted with caution (Figure 2, panel E).

We report a detailed description of fetal anomalies, mainly neurological, associated with vertical transmission of TONV in the first half of an asymptomatic pregnancy. Despite a wide prevalence in the Guianese population (52.9% in the Bas Maroni region

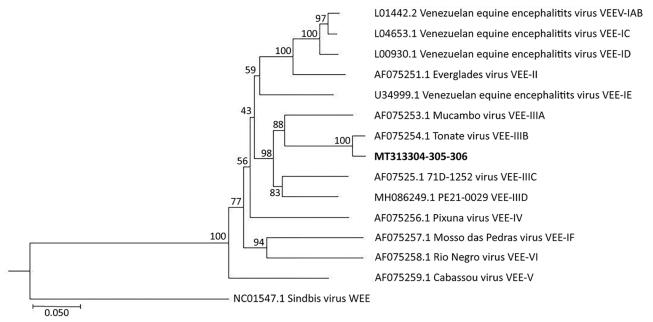

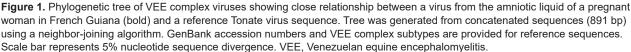

Tonate Virus and Fetal Abnormalities, French Guiana

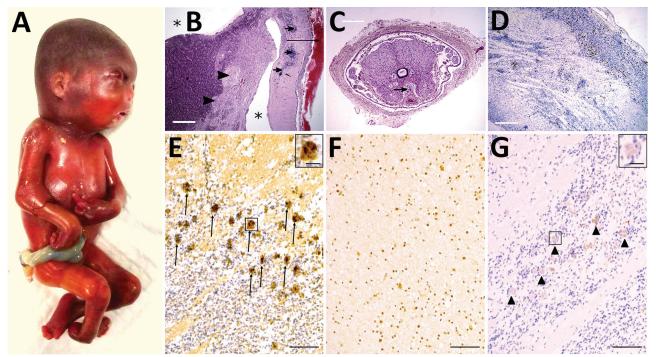

Figure 2. Pathologic findings including results of external examination, histological features of central nervous system, and immunohistochemical staining in a fetus from a woman in French Guiana who was found to be infected with Tonate virus. A) External examination of the body showing subcutaneous edema, microcephaly, craniofacial malformations (short forehead, flat midface), and severe arthrogryposis with upper and lower limb malformations with joint contractures. B) Histologic view of brain section stained in hematoxylin and eosin, displaying lateral ventricle enlargement (asterisk), meningeal hemorrhage (long arrow), diffuse calcifications (short arrows), and nodular heterotopia (arrowheads). Scale bar = 3 mm. C) Spinal cord section showing an abnormally shaped and atrophic spinal cord with the presence of siderophages (sign of premortem meningeal hemorrhage, arrow). Scale bar = 1 mm. D) CD68 immunohistochemistry demonstrating microglial activation and small clusters of microglia and macrophages in the brain (hematoxylin counterstain). Scale bar = 1 mm. E–G) Immunohistochemistry, using anti-TONV mouse serum, of patient (E), control (F), and negative control (G) brains. Note the strong staining of many positive cells in the patient (arrows and inset in panel E), compared to the control brain, where a moderately diffuse background signal is shown but without strong positive cells such as in the patient. In the negative control (without anti-TONV mouse serum antibody), there is a very slight staining (arrowheads and inset in panel G) in the same cells compared with those in the patient, indicating the background signal (color trapping) in these cells. Scale bars = 300 µm; insets in panels E and G = 20 µm.

in 2001), human infections with TONV remain poorly documented, unsurprising given the scarcity of diagnostic tools in French Guiana. TONV often involves signs and symptoms described as dengue fever-like and in rare cases, encephalitis, which attest to the neurotropism of the virus (9,10). The present diagnosis became possible only through the recent implementation of real-time RT-PCR for VEE detection at the Arbovirus National Reference Center.

The evidence of vertical transmission of TONV we present could be an exception or could be more common, its occurrence having gone undetected mainly because of a lack of testing facilities. Documenting the possibility of vertical transmission of TONV by partially sequencing the viral genome in the anniotic fluid is a substantial finding indicating that the virus should be considered for public health monitoring (11,12) even though no previous cases of fetal abnormalities related to this virus have been re-

ported. The presence of TONV in the amniotic fluid of a pregnant woman with a fetus with severe anomalies raises questions about a possible causal link that require special attention.

First, the co-occurrence of several histological features (presence of polynuclear cells in the digestive tract, intense glial reactions observed in the nervous system, and cellular calcifications) indicates a potential fetal infection with immunological reaction and cellular deaths. Viral encephalitis is a major cause of microglial activation and microglial nodules. Second, the spectrum of fetal lesions, particularly those observed in the central and peripheral nervous systems, has been observed with other neuroteratogenic viruses (11–14). Thus, microcephaly, which received broad public attention during the Zika epidemic, appears to be the common outcome of first-trimester infections with a wide range of neuroteratogens (12). In our observation, although the hypothesis of a genetic cause cannot be eliminated, the fact that the patient had a normal karyotype, plus results from an array of comparative genomic hybridization and 3-generation pedigree, suggest low risk that the condition resulted from a genetic disorder. Moreover, a study providing a historical description of 8 fetuses during a 1962 VEE virus outbreak observed a hemorrhagic component in VEE virus-related fetal brain damage (2), in line with observations of the fetus in our study, indicating stigmata of hemorrhages, both old and recent, supporting the hypothesis of an infectious origin. On the basis of findings from a series of autopsies, the VEE virus study describes a case of a first-trimester maternal infection in which the fetus manifested the same spectrum of lesions, including microcephaly, arthrogryposis, and ocular anomalies (2). However, although immunostaining did not yield any strong evidence for the presence of TONV in the brain, we believe that these anomalies associated with confirmed maternal seroconversion should be reported. As experienced during the 2015–2016 Zika epidemic, any delay in identifying teratogens can have serious consequences (13).

In conclusion, our findings illustrate the possibility of vertical transmissibility of TONV and strongly suggest its neuroteratogenic effects, even in asymptomatic women. The virus's potential ability to spread beyond current endemic areas makes it critical that diagnostic tools become widely available to strengthen epidemiological surveillance and to provide more data about the potential danger of TONV for pregnant women.

Acknowledgments

We are grateful to our patient for granting us permission to share her case. We also thank Mathieu Nacher for his writing assistance, Jean-François Carod for the logistic support of his laboratory, and XpertScientific Editing and Consulting Services for language editing and correction.

About the Author

Dr. Lambert specializes in fetal medicine at the West French Guiana Hospital Center, French Guiana, France. Her work focuses on prenatal diagnoses in tropical environments with special interest in infections during pregnancy.

References

 Forrester NL, Wertheim JO, Dugan VG, Auguste AJ, Lin D, Adams AP, et al. Evolution and spread of Venezuelan equine encephalitis complex alphavirus in the Americas. PLoS Negl Trop Dis. 2017;11:e0005693. https://doi.org/10.1371/ journal.pntd.0005693

- Wenger F. Venezuelan equine encephalitis. Teratology. 1977;16:359–62. https://doi.org/10.1002/tera.1420160317
- Aguilar PV, Estrada-Franco JG, Navarro-Lopez R, Ferro C, Haddow AD, Weaver SC. Endemic Venezuelan equine encephalitis in the Americas: hidden under the dengue umbrella. Future Virol. 2011;6:721–40. https://doi.org/10.2217/fvl.11.50
- Degallier N, Digoutte JP, Pajot FX. Epidemiology of 2 Venezuelan equine encephalitis complex arboviruses in French Guyana 1st data on virus vector relations [in French]. Serie Entomologie Medicale et Parasitologie. 1978;16:209–22.
- 5. Panday RS, Digoutte JP. Tonate and Guama-group viruses isolated from mosquitoes in both a savannah and coastal area in Surinam. Trop Geogr Med. 1979;31:275–82.
- Monath TP, Lazuick JS, Cropp CB, Rush WA, Calisher CH, Kinney RM, et al. Recovery of Tonate virus ("Bijou Bridge" strain), a member of the Venezuelan equine encephalomyelitis virus complex, from Cliff Swallow nest bugs (*Oeciacus vicarius*) and nestling birds in North America. Am J Trop Med Hyg. 1980;29:969–83. https://doi.org/10.4269/ajtmh.1980.29.969
- Fischer C, Pontier D, Filippi-Codaccioni O, Pons J-B, Postigo-Hidalgo I, Duhayer J, et al. Venezuelan equine encephalitis complex alphavirus in bats, French Guiana. Emerg Infect Dis. 2021;27:1141–5. https://doi.org/10.3201/ eid2704.202676
- Talarmin A, Trochu J, Gardon J, Laventure S, Hommel D, Lelarge J, et al. Tonate virus infection in French Guiana: clinical aspects and seroepidemiologic study. Am J Trop Med Hyg. 2001;64:274–9. https://doi.org/10.4269/ ajtmh.2001.64.274
- Hommel D, Heraud JM, Hulin A, Talarmin A. Association of Tonate virus (subtype IIIB of the Venezuelan equine encephalitis complex) with encephalitis in a human. Clin Infect Dis. 2000;30:188–90. https://doi.org/10.1086/313611
- Mutricy R, Djossou F, Matheus S, Lorenzi-Martinez E, De Laval F, Demar M, et al. Discriminating Tonate virus from dengue virus infection: a matched case-control study in French Guiana, 2003–2016. Am J Trop Med Hyg. 2020;102:195–201. https://doi.org/10.4269/ajtmh.19-0156
- Kim K, Shresta S. Neuroteratogenic viruses and lessons for Zika virus models. Trends Microbiol. 2016;24:622–36. https://doi.org/10.1016/j.tim.2016.06.002
- Mlakar J, Korva M, Tul N, Popović M, Poljšak-Prijatelj M, Mraz J, et al. Zika virus associated with microcephaly. N Engl J Med. 2016;374:951–8. https://doi.org/10.1056/ NEJMoa1600651
- 13. de Araújo TVB, Rodrigues LC, de Alencar Ximenes RA, de Barros Miranda-Filho D, Montarroyos UR, de Melo APL, et al.; investigators from the Microcephaly Epidemic Research Group; Brazilian Ministry of Health; Pan American Health Organization; Instituto de Medicina Integral Professor Fernando Figueira; State Health Department of Pernambuco. Association between Zika virus infection and microcephaly in Brazil, January to May, 2016: preliminary report of a case-control study. Lancet Infect Dis. 2016;16:1356–63. https://doi.org/10.1016/S1473-3099(16) 30318-8
- Chimelli L, Melo ASO, Avvad-Portari É, Wiley CA, Camacho AHS, Lopes VS, et al. The spectrum of neuropathological changes associated with congenital Zika virus infection. Acta Neuropathol. 2017;133:983–99. https://doi.org/10.1007/s00401-017-1699-5

Address for correspondence: Veronique Lambert, West French Guiana Hospital Center, 1465, Boulevard de la Liberte-B.P 245, 97393 Saint-Laurent du Maroni, French Guiana email: v.lambert@ch-ouestguyane.fr

Tonate Virus and Fetal Abnormalities, French Guiana, 2019

Appendix

Prenatal Ultrasound

Ultrasonography was performed at 20 weeks of pregnancy using a Voluson E10 scanning machine (General Electric Medical System, https://www.gehealthcare.com) equipped with a convex 2–9 MHz and a 3-dimensional, convex, 2–6 MHz volumetric transducer. From the resulting images, we compared 3 orthogonal sections of the affected fetus brain alongside corresponding sections of a normal brain (Appendix Figure) to search for anomalies (Appendix Video, https://wwwnc.cdc.gov/EID/article/28/2/21-0884-V1.htm).

Microbiological and Genetic Investigations

Karyotype and array comparative genomic hybridization (SNP Affymetrix, https://www.thermofisher.com; resolution 200 KB) on amniotic fluid were performed at Lab Cerba (https://www.lab-cerba.com). TORCH PCR or real-time PRC assays for *Toxoplasma gondii*, parvovirus B19, herpes virus simplex 1 and 2, cytomegalovirus, enterovirus, and rubeola viruses were performed at the same laboratory. A second sample of amniotic fluid was tested by mass spectrometry for oligosaccharides, glycosaminoglycans, acid hydrolases, glycosphingolipids, and sialic acid at the Centre de Biologie et Pathologie Est, Lyon Centre Université Center HCL (https://www.chu-lyon.fr/laboratoire-biologie). Maternal serum and a third amniotic fluid sample were tested at the Arbovirus National Reference Center (https://www.european-virus-archive.com) using an in-house reverse transcription (RT) PCR assay designed to detect various endemic Venezuelan equine encephalitis (VEE) viruses, including Tonate, Mucambo, and Cabassou. PCR tests for other common arboviruses in the Amazon region (dengue, Zika, chikungunya) were also performed at this laboratory. The detection of Tonate virus (TONV) IgM and IgG was performed with an immunocapture technique described elsewhere (*1*).

Fetopathological Examination

Immediately after macroscopic examination, the fetus was shipped in a cover impregnated with a 4% buffered formalin solution to the fetal pathology laboratory of Robert Debre University Hospital center (http://robertdebre.aphp.fr). We performed the autopsy 2-3 days later according to standard procedures, staining sections of all tissue samples with hematoxylin-eosin-saffron. We fixed brain and spinal cord samples in 4% formalin with 3g/L of ZnSO₄ solution added for a month, cut them into 6µm sections, and stained them with hematoxylin-eosin. We performed immunohistochemistry testing on brain and spinal sections using a Leica Bond Max immunostainer (Leica Microsystems, https://www.leicamicrosystems.com) with Agilent 1/1000 dilution glial fibrillary acidic protein, Agilent 1/5000 dilution Vimentin, Agilent 1/5000 dilution CD68, Agilent 1/200 dilution CD3, Agilent 1/200 dilution CD20 (https://www.agilent.com), and Sigma-Aldrich 1/400 dilution Olig2 antibodies (https://www.sigmaaldrich.com), and 1/500 dilution ascitic fluid from TONV-hyperimmune mice. Sections were revealed with chromogenic substrate according to manufacturer instructions (Leica), counterstained with Mayer's hemalum then mounted in Pertex medium (https://www.pioneerresearch.co.uk). We acquired images using a Nikon DS-Fi2 camera and DS-L3 software (https://www.nikonmetrology.com).

Detection of Subtypes III and V of VEE Complex by Quantitative RT-PCR

We extracted viral RNA from serum and amniotic liquid with a QIAGEN RNeasy Mini Kit (https://www.qiagen.com) and used an in-house real-time reverse transcription (RT) PCR assay designed to detect different endemic VEE viruses, including Tonate, Mucambo, and Cabassou viruses; the real-time PCR amplifies a fragment of 126 bp in the nonstructural protein 1 (NSP1) coding region. We used the primers VEE-NSP1F (5-

TGTCGGTGTGAGACGATAGT-3) and VEE-NSP1R (5-GCARCACAAGAATCCCTCGC-3), and labeled the probe with 6-carboxyfluorescein (FAM) and black hole quencher 1 (BHQ-1) VEE-NSP1P (5-FAM-TACAGGCCWGGACTGATAGC-BHQ1-3). We used an Invitrogen SuperScript III Platinum One-Step Quantitative RT-PCR System with ROX (ThermoFisher) according to manufacturer instructions. We performed the 45-cycle RT-PCR program by denaturing at 95°C for 15 sec followed by a 30 sec annealing and extension step at 55°C. If serum and negative controls all gave a negative result, we obtained a positive amplification from the amniotic fluid. We confirmed this result by an independent analysis of a new extraction.

Sequencing of TONV by RT-PCR and Amplicon Sequencing

We obtained partial genome sequences using 3 additional PCR assays and sequenced 3 amplicons using 256 bp to target the 5' untranslated region (5'UTR)/NSP1, 176 bp to target the NSP1, and 374 bp to target the E3/E2 envelope glycoproteins coding sequences. We obtained the different amplicons from 3 independent RNA extractions. We performed PCRs using a QIAGEN OneStep RT-PCR Kit and used the same RT-PCR program we used previously. We sent amplicons to Genewiz (https://www.genewiz.com) Sanger sequencing services to perform sequencing reactions of the PCR products using the same primers that had been used for the PCR reaction (Appendix Table). For each amplicon, we used several sequencing reads with quality scores of 40–50 (provided by Genewiz) to generate the consensus sequence. After alignment, we manually checked sequences and chromatograms.

Phylogenetic Analyses

We aligned nucleotide sequences with the TONV reference sequence available from GenBank (accession number AF075254) using QIAGEN CLC Main Workbench 6.9 Beta 4, then adjusted manually. We generated the phylogenetic tree (Figure 1) using the neighbor-joining algorithm in the same software. We labeled virus strains by accession number and strain designation, followed by VEE complex subtype. Bootstrap values were indicated at nodes. Sequences were submitted to GenBank (accession numbers: MT313304, MT313305, MT313306).

References

- Mutricy R, Djossou F, Matheus S, Lorenzi-Martinez E, De Laval F, Demar M, et al. at al. Discriminating Tonate virus from dengue virus infection: a matched case-control study in French Guiana, 2003–2016. Am J Trop Med Hyg. 2020;102:195–201. <u>PubMed</u> <u>https://doi.org/10.4269/ajtmh.19-0156</u>
- Oberste MS, Weaver SC, Watts DM, Smith JF. Identification and genetic analysis of Panama-genotype Venezuelan equine encephalitis virus subtype ID in Peru. Am J Trop Med Hyg. 1998;58:41–6.
 <u>PubMed https://doi.org/10.4269/ajtmh.1998.58.41</u>

Appendix Table. Primers targeting the 5' untranslated region (5'UTR)/NSP1, NSP1 and E3/E2 coding sequences of the Tonate virus genome

Forward Primer	Sequence $(5' \rightarrow 3')$	Reverse Primer	Sequence $(5' \rightarrow 3')$
5'UTR/NSP1 TON1F	ATGGGCGGCGTATGAGAGAA	TON1SP3	CACTTCATCGGACAGATACAATGG
NSP1region VEE-NSP1F	TGTCGGTGTGAGACGATAGT	TON1164R	CTCTGAGTGCGGCCATTCACG
E3/E2region TON-CE F*	GAGAATTGCGAGCAATGGTC	TON8786R	CGATCTTGCCATACAGATTGTACC

*Previously published: VEE130F modified (2).

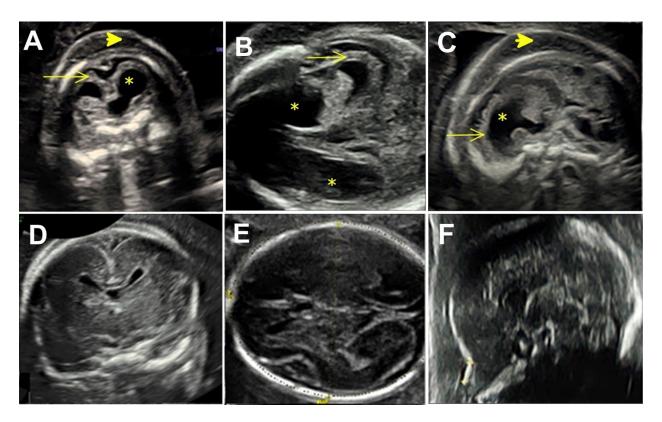

Appendix Figure. 3D fetal ultrasound images at 20 weeks of gestation using ultrasound. Affected fetal brain showed moderate ventriculomegaly (asterisk), atrophic brain mantel (arrow), subcutaneous edema (arrowhead), dysplasia of A) corpus callosum, B) brainstem, and C) cerebellum. Corresponding images of normal fetal brain development at the same stage of pregnancy in the D) corpus callosum, E) brainstem, and F) cerebellum.