



HAL
open science

The Internal Cranial Anatomy of a Female With Endocrine Disorders From a Mediaeval Population

Anna Maria Kubicka, Philippe Charlier, Antoine Balzeau

► **To cite this version:**

Anna Maria Kubicka, Philippe Charlier, Antoine Balzeau. The Internal Cranial Anatomy of a Female With Endocrine Disorders From a Mediaeval Population. *Frontiers in Endocrinology*, 2022, 13, pp.862047. 10.3389/fendo.2022.862047 . hal-03643617

HAL Id: hal-03643617

<https://hal.science/hal-03643617>

Submitted on 16 Apr 2022

HAL is a multi-disciplinary open access archive for the deposit and dissemination of scientific research documents, whether they are published or not. The documents may come from teaching and research institutions in France or abroad, or from public or private research centers.

L'archive ouverte pluridisciplinaire **HAL**, est destinée au dépôt et à la diffusion de documents scientifiques de niveau recherche, publiés ou non, émanant des établissements d'enseignement et de recherche français ou étrangers, des laboratoires publics ou privés.



The Internal Cranial Anatomy of a Female With Endocrine Disorders From a Mediaeval Population

Anna Maria Kubicka^{1,2*}, Philippe Charlier^{3,4} and Antoine Balzeau^{2,5}

¹ Department of Zoology, Poznań University of Life Sciences, Poznań, Poland, ² PaleoFED Team, Unité Mixte de Recherche (UMR) 7194, Centre National de la Recherche Scientifique (CNRS), Département Homme et Environnement, Muséum National d'Histoire Naturelle, Musée de l'Homme, Paris, France, ³ Laboratoire Anthropologie, Archéologie, Biologie (LAAB), Unité de Formation à la Recherche (UFR) des Sciences de la Santé, Université Paris-Saclay (UVSQ) & Musée du quai Branly - Jacques Chirac, Montigny-le-Bretonneux, France, ⁴ Direction, Département de la Recherche et de L'Enseignement Musée du quai Branly - Jacques Chirac, Paris, France, ⁵ Royal Museum for Central Africa, Department of African Zoology, Tervuren, Belgium

OPEN ACCESS

Edited by:

Francesco Doglietto,
Agostino Gemelli University Polyclinic
(IRCCS), Italy

Reviewed by:

Elisabeth Eppler,
University of Bern, Switzerland
Sabrina Chiloire,
Catholic University of the Sacred
Heart, Italy

*Correspondence:

Anna Maria Kubicka
amkkubicka@gmail.com

Specialty section:

This article was submitted to
Bone Research,
a section of the journal
Frontiers in Endocrinology

Received: 25 January 2022

Accepted: 17 March 2022

Published: 14 April 2022

Citation:

Kubicka AM, Charlier P and Balzeau A
(2022) The Internal Cranial Anatomy of
a Female With Endocrine Disorders
From a Mediaeval Population.
Front. Endocrinol. 13:862047.
doi: 10.3389/fendo.2022.862047

Gigantism and acromegaly have been observed in past populations; however, analyses usually focus on the morphological features of the post-cranial skeleton. The aim of this study is to characterize the internal anatomical features of the skull (brain endocast anatomy and asymmetry, frontal pneumatization, cranial thickness, sella turcica size) of an adult individual from the 11-14th centuries with these two diseases, in comparison with non-pathological individuals from the same population. The material consisted of 33 adult skulls from a mediaeval population, one of them belonging to an adult female with endocrine disorders (OL-23/77). Based on the CT scans, the internal cranial anatomy was analysed. The sella turcica of OL-23/77 is much larger than in the comparative sample. The endocast of the individual OL-23/77 shows a left frontal/left occipital petalia, while the comparative population mostly had right frontal/left occipital petalias. The asymmetry in petalia location in OL-23/77 comes within the range of variation observed in the comparative population. The individual has high values for cranial thickness. The frontal sinuses of the specimen analysed are similar in size and shape to the comparative sample only for data scaled to the skull length. Enlarged sella turcica is typical for individuals with acromegaly/gigantism. The pattern of the left frontal/left occipital petalia in the specimen OL-23/77 is quite rare. The position of the endocranial petalias has not influenced the degree of asymmetry in the specimen. Despite the large bone thickness values, skull of OL-23/77 does not show any abnormal features. The skull/endocast relationship in this individual shows some peculiarities in relation to its large size, while other internal anatomical features are within the normal range of variation of the comparative sample.

Keywords: gigantism, acromegaly, computed-tomography, endocast, skull thickness, frontal sinuses, sella turcica

1 INTRODUCTION

Gigantism and acromegaly are endocrine disorders whose differentiation has remained unclear long after its signs and symptoms were first described (1). At present, gigantism is related to excessive growth hormone secretion (GH) during childhood, while acromegaly results in excess GH in adulthood (2). Most individuals with gigantism and acromegaly exhibit physical and anthropological symptoms such as accelerated growth, elongated facial features, disproportionately large hands, arthritis, frequent headaches and excessive sweating (2, 3). According to epidemiological data, these two diseases are not common (4), and their frequency differs in present-day societies. In Spain and Belgium, the prevalence of acromegaly ranges from 34 to 40 cases per million (c.p.m.); in the UK, it is much higher at around 86 c.p.m., and in Northern Finland, in turn, it is only 0.34 c.p.m (5). Slight more frequent prevalence was reported in women (4); however, it seems that both sexes are equally affected. In turn, only about 200 reported cases of gigantism are known worldwide so far (6).

Several cases of gigantism and acromegaly have been reported in past human populations from the Third (2700 BC) (7), and Fifth Dynasties in Egypt (2494-2345 BC) (8), the Windmill culture in California (2500-850 BC) (9), Mediaeval Greece (7th century) (10), a post-Mediaeval cemetery in Turkey (11) a Jewish necropolis in Spain (7th-12th centuries) (12), a late prehistoric village in Pottery Mound (14th-16th centuries) (13), and ruins in New Mexico (14th-17th centuries) (14). These studies on osteological material focus mostly on skeletal morphology, body height and coexisting pathological conditions such as joint diseases, ossification or periostitis (7-9, 15). Less often, research investigates the aspects of mortuary treatment and social perceptions (16). The medical literature describes more recent historical cases of patients with acromegalic and gigantism living in Europe, the USA and Russia in the 16th-19th centuries (17, 18). These clinical descriptions usually focus on living patients and contain anthropometric data [e.g., body height and weight (19), information on physiological features (e.g., accelerated pulse (20), deep voice (19)], or cognitive abilities (19). In turn, autopsy reports of the historical cases describe anatomical features of the pituitary area or internal organs (21, 22). All these medical data made a valuable contribution to the first medical therapies of endocrine disorders (23).

Unfortunately, little attention is paid to craniometric analysis as well, as only a few studies have reported changes in the skull, and all have focused solely on living acromegalic patients. These cases show extensive frontal sinus pneumatization, enlarged sella turcica (24), large sphenoidal and maxillary sinuses, increased thickness of the frontal and occipital cranial vault (25), and reduced posterior fossa (26). Acromegaly starts to develop after epiphyses fusion; therefore, the cranial cavity is usually not enlarged due to the already ossified centres, with simultaneous changes in the facial bones and mandibular lengthening (27). The human skull is an integrated structure where the relationship between the facial skeleton (i.e. the zygomatic processes, nasal, lacrimal and maxillary bones), basicranium and cranial vault show a uniform pattern of integration (28). Therefore, the analysis of the internal cranial anatomy (i.e. endocast morphology, frontal pneumatization) in

individuals with endocrine disorders is interesting in the following aspects.

First of all, the endocast size of an individual with gigantism and acromegaly may provide new information in the context of the skull morphological integration, e.g. indicate whether changes in the facial bones may affect the cranial vault despite their ossified centres. Another important aspect is whether the larger endocranial volume and elongated facial features of a person with endocrine disorders result in a different pattern of cranial thickness to that in non-pathological individuals. Previous research shows increased thickness of the cranial vault, but investigated only the frontal and occipital bones (25). Other features of the internal cranial morphology, such as asymmetry is also worth investigation in order to check whether endocrine disorders are associated with an atypical pattern of endocast asymmetry. Lateralization of brain functions in humans is related to their high cognitive abilities as each hemisphere has a different specialization (29, 30). Therefore, considering that patients with acromegaly can exhibit mental disorders such as dementia, affective and mild cognitive disorders (31, 32), and gigantism can be related to poor mental development (33), we can suspect different endocast asymmetry than in healthy individuals. The last aspect concerns the frontal sinuses, which are characterized by considerable morphological variability (34, 35). There is a strong association between the brain asymmetry and the shape and extension of the frontal sinuses (35). Therefore, the analysis of the morphometric data on the frontal pneumatization may improve the understanding of the effect of excessive secretion of GH on the skull growth factor.

Excessive GH secretion may occur as a wide spectrum of heterogeneous disorders therefore, each case of this endocrinological condition, even historical, provides new information on the pathological features. Nevertheless, very few cases of gigantism and acromegaly that is a more common endocrine disorder have been described in the palaeopathological literature. That is why this study presents a rare case of an adult individual with both gigantism and acromegaly from a mediaeval population in Poland. For this purpose, we decided to focus on craniometric data that is rarely studied. The size and asymmetry of the endocast, frontal pneumatization, cranial thickness and sella turcica size of an adult female with endocrine disorders were compared with a large sample of adults without visible pathological conditions from the same mediaeval group. CT images were used with modern anthropological methods such as three-dimensional reconstructions of endocasts and frontal sinuses and a tomographic map of variation in the total bone thickness. Since the pattern of cranial features is established early in ontogeny, this case study may show whether progressive endocrine disorders result in atypical features of the internal cranial anatomy. Moreover, documenting an individual from a pre-modern industrial society with acromegaly and gigantism using medical facilities contributes to our knowledge of normal human variation.

2 MATERIAL AND METHODS

The material consists of an adult individual with gigantism and acromegaly (OL-23/77) and 32 adults (16 females and 16 males)

from a mediaeval population dated to a period from the end of 11th century to the 13-14th centuries (36, 37). The settlement is located in Ostrów Lednicki (Poland), near the eastern shore of Lake Lednica. According to archaeological and anthropological records, the subsistence economy of this population was based on agriculture, but other activities such as stockbreeding or hunting small mammals and birds were also present (38, 39).

The sex and age of 33 adult individuals from Ostrów Lednicki were assessed based on morphological changes in the skull and pelvis. The sex was assessed using the morphology of the supraorbital ridges, glabella region, orbits, mastoid processes, occipital condyles, greater sciatic notch, subpubic concavity, and ischiopubic ramus. Age at death was assessed based on the modification of the pubic symphysis and cranial suture closure (40–43). The skeleton of an individual OL-23/77 was 208 cm long *in situ* and showed characteristic morphological features of an individual with endocrine disorders. Further examination showed that this was a female aged 25 to 30 at the time of death with a body stature estimated at 215.5 cm (44). Based on osteological, radiological and CT examinations, the skeleton was diagnosed as excessively long and massive but with normal bone proportions that indicate gigantism in the early years, and with an elongated and prognathic mandible, enlarged vertebrae and thick bones that indicate acromegaly in adulthood (16, 33). Furthermore, based on the X-rays and CT-scans, the OL-23/77 skeleton shows pituitary lesion, degenerative joint disease, Schmorl's nodes [i.e. pathological condition of vertical herniation of intervertebral discs into the neighbouring vertebrae (45)] in almost all vertebrae and healed fractures of the humerus and tibia. Other pathological conditions indicating a developmental disorder of the external auditory canal and sclerotization of the left temporal bone were also found (46). The skeleton is preserved in good condition, with a few missing bones such as the 4th cervical vertebra, two metacarpal and 5 metatarsal bones (33). The comparative sample contains 32 adult individuals from Ostrów Lednicki that did not show any pathological changes (e.g. osteophytes, porosity, trauma) and were characterized by a good state of preservation of the skull. The average body stature of the comparative sample was 162.10 cm (± 7.37).

2.1 Methods

2.1.1 3D Reconstruction

The skulls of 33 adult individuals from Ostrów Lednicki were scanned using 32-slice computed tomography (Siemens SOMATOM Sensation) in the cranio-caudal position with the standard protocol [0.625 slice thickness, 60 Vox energy, Balzeau et al. (47)]. Next, for each individual, a three-dimensional (3D) reconstruction of the skull was prepared using InVesalius software (ver. 3.1.1). Based on the reconstructed skulls, 3D endocast models were then created using the *endomaker* algorithm in R software (48).

2.1.2 Measurements of the Sella Turcica

Based on the 3D skull reconstruction, each sella turcica was measured using GomInspect software (ver. 2.0.1). According to Hawkins (49), three dimensions of this bone structure were measured: length (antero-posterior diameter), width (mediolateral diameter) and height (superoinferior).

2.1.3 Endocast

The anatomy of the OL-23/77 endocast was analysed from the 3D reconstruction. In order to explore the relative position of the endocranial petalias, a tested and validated protocol was used (50). Initially, three anatomical points on each skull (i.e. glabella, inion and basion) were digitized. These in turn, were used to construct two lines, the first (L1) connecting the glabella and inion, the second (L2) starting at the basion and passing perpendicularly through L1 (**Figure 1**). Then, four points were digitized in the following locations: two points on the most anterior part of the left and right frontal lobes, and two points on the most posterior part of the left and right occipital lobes (**Figure 1**). Six dimensions between the points located on the lobes and two lines (L1 and L2) were taken to quantify the location of the most protruding points on the frontal and occipital lobes in the antero-posterior, vertical and lateral views (**Figure 1**). The maximum length of the skull was then measured.

The cranial vault thickness of OL-23/77 was computed across the whole vault using the Surface Thickness module in Avizo 7 software (FEL, Hillsboro, Oregon). A 3D tomographic map of variation in the total bone thickness was computed based on the 3D model of the exo- and endocranial skull surfaces. Next, the map was completed using a 2 to 22 mm colour scale from white to yellow, where white indicates bone thickness close to 2 mm and yellow indicates bone thickness close to 22 mm.

2.1.4 Frontal Sinuses

The 3D models of the frontal sinuses were manually reconstructed using multiple threshold values as a function of the modification of the grey values of the tissues in the area of frontal pneumatization. The segmentation was performed using Avizo 7 software (FEL, Hillsboro, Oregon). Next, the 3D models of the skulls with the reconstructed frontal sinuses were positioned in the Frankfurt plane (i.e. a plane formed with a horizontal line running from the superior edge of the external auditory canal to the inferior border of the orbit) to measure dimensions in the anterior, superior and vertical orientations (**Table 1**). As the frontal sinuses can be insufficiently preserved in the inferior extension, the variables were selected to ensure the measuring of parts that are usually well preserved. These measurements define the maximal extension of the frontal sinuses in 3D, including bilateral data for the two sinuses. The bilateral measurements (i.e. AL, AR, SL and SR) and two antero-posterior dimensions in the left lateral view (AP, AP2) were combined into three final parameters: 2A, 2S and 2AP (**Table 1**). A relative value was then calculated for each final parameter of the frontal sinuses by scaling measurements to the cube root of the volume.

2.2 Statistical Analysis

2.2.1 Sella Turcica

For each individual, the volume [mm^3] of the sella turcica was calculated using the formula: $(\text{width} \times \text{length} \times \text{height})/2$ (49). Next, descriptive statistics were calculated separately for the comparative sample and OL-23/77.

2.2.2 Asymmetry of the Endocast

In order to quantify asymmetry in petalia location, different indices were calculated in the study. Signed asymmetry (DA) is

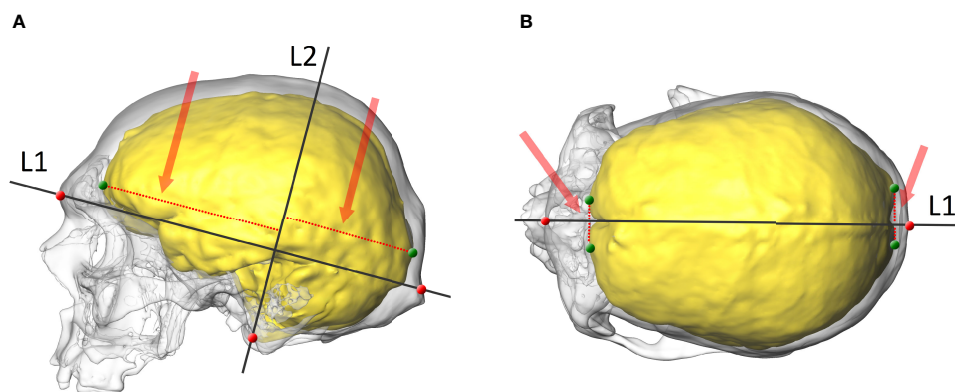

FIGURE 1 | The skull and endocranium of an adult female with endocrine disorders (OL-23/77). **(A)** lateral view with two projected lines (L1 and L2), points on the skull (red) and the endocranium (green), and the vertical dimensions of the frontal and occipital lobes (red dotted line and arrow). **(B)** superior view with a projected line (L1), points on the skull (red) and the endocranium (green), and the lateral dimensions of the frontal and occipital lobes (red dotted line and arrow).

TABLE 1 | Description of the measurements of the frontal sinuses in 3D.

Parameter	View	Description	Final parameter
W	anterior	the maximal lateral extension of the pneumatization	W
H	anterior	the maximal height of the frontal sinus	H
AL	anterior	the maximal length of the left frontal sinus	2A (combined AL and AR)
AR	anterior	the maximal length of the right frontal sinus	
SL	superior	the maximal medio-lateral extension of the left frontal sinus	2S (combined SL and SR)
SR	superior	the maximal medio-lateral extension of the right frontal sinus	
AP	left	the length from the most anteriorly protruding point of the left sinus to the most posterior point in an horizontal	2AP (combined AP and AP2)
	lateral direction		
AP2	left	the length from the most anterior point of the sinus to the maximal supero-posterior extension of the sinus	
	lateral		
RCV		cube-root of the volume of both frontal sinuses	RCV

present when the difference between the left and right sides of the endocranium is greater than zero. This is calculated using the following equation: $(R - L)$, where R is a dimension of the right petalia, and L is a dimension of the left petalia. Positive values of this index indicate asymmetry towards the right side, while negative values mean asymmetry towards the left side of the endocranium. The second index was in absolute asymmetry (AA), which indicates the degree of directional asymmetry but without the directional bias and is calculated using the equation (maximum value – minimum value). The indicator of directional asymmetry (AQ) was also calculated using the formula $(R-L)/((R+L)/2)$ (51). Indicators of DA and AA were calculated for all six dimensions to explore the relative position of the endocranial petalias, while AQ was calculated only for the two dimensions quantifying frontal and occipital petalias in the lateral position.

2.2.3 Regression Between Endocranium and Skull Length

The regression between the length of the skull and the position of the frontal and occipital poles was calculated using bivariate linear regression (RMA model) to summarize the relationship between variables. This model was calculated only with the comparative sample and is better than alternative regression models when outliers are expected (52).

2.2.4 Pneumatization of the Frontal Bone

In order to analyse the pneumatization of the frontal bone, descriptive statistics were calculated separately for OL-23/77 and the rest of the sample.

3 RESULTS

Table 2. shows the descriptive statistics of the sella turcica parameters. OL-23/77 is characterized by larger measurements (i.e. length, width, height and volume) of the sella turcica than the comparative sample.

The endocranium of OL-23/77 does not exhibit any abnormal features. There is no alteration of its global shape, no sign of pathologies on the endocranial surface or in the extension of the sinus drainage pattern of the middle meningeal system. The analysis of the endocranium anatomy shows that the superior sagittal sinus is visible nearly all along with its extension between the frontal and parietal lobes, continuing posteriorly into the right lateral sinus (**Figure 2**). The right lateral and sigmoid sinuses are larger than those visible on the left side. The middle meningeal system is well developed on both sides with a very well developed coronal segment and a well-marked posterior inferior branch (**Figure 2**). The

TABLE 2 | Descriptive statistics of the sella turcica measurements.

	Length [mm]	Width [mm]	Height [mm]	Volume [mm ³]
Giant	14.10	OL-23/77 (n=1) 21.22	8.72	1304.52
Min	7.12	Individuals from Ostrów Lednicki (n=32) 10.07	2.52	163.44
Mean-SD	8.81	11.70	3.57	218.66
Mean	10.17	13.61	5.27	361.56
Mean+SD	11.53	15.52	6.97	504.46
Max	12.90	17.75	8.61	650.62
SD	1.36	1.91	1.70	142.90

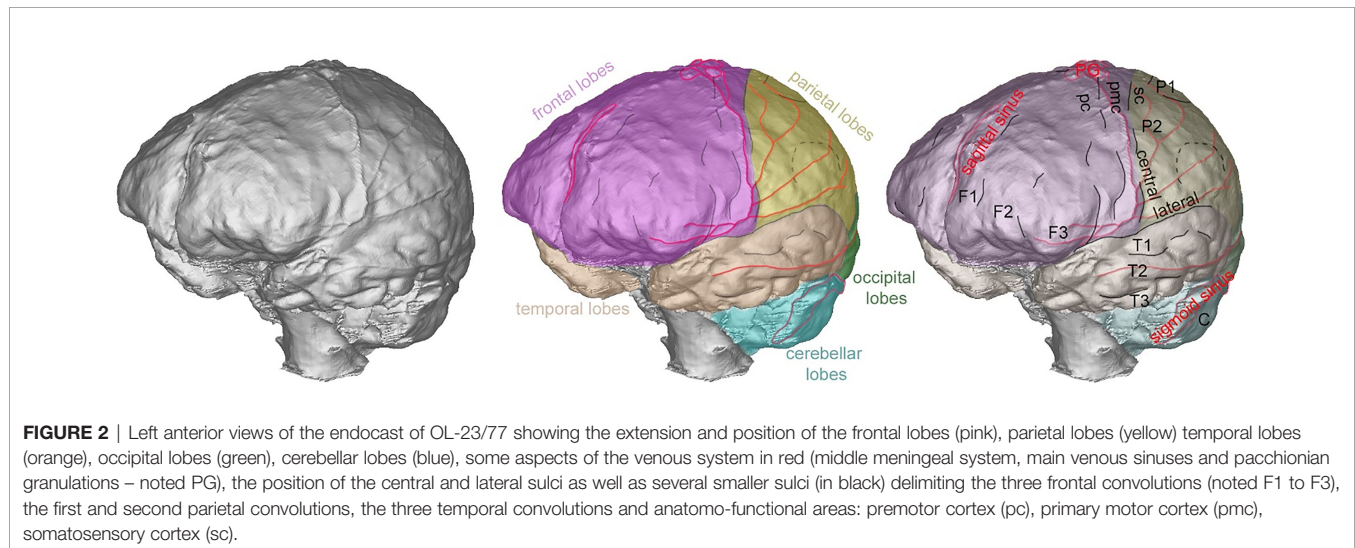

FIGURE 2 | Left anterior views of the endocranium of OL-23/77 showing the extension and position of the frontal lobes (pink), parietal lobes (yellow), temporal lobes (orange), occipital lobes (green), cerebellar lobes (blue), some aspects of the venous system in red (middle meningeal system, main venous sinuses and pacchionian granulations – noted PG), the position of the central and lateral sulci as well as several smaller sulci (in black) delimiting the three frontal convolutions (noted F1 to F3), the first and second parietal convolutions, the three temporal convolutions and anatomic-functional areas: premotor cortex (pc), primary motor cortex (pmc), somatosensory cortex (sc).

development is quite similar on both sides, including the presence of several anastomoses on the parietal lobes. We did not detect any potential alteration in the structure of the brain as identified by the position of the sulci (Figure 2). Important anatomical and functional areas such as the premotor cortex, the primary motor cortex and the somatosensory cortex exhibit normal morphology, disposition and extension. Similarly, the third frontal convolutions and the supramarginal gyrus are of normal size and shape. The glabella-inion length of OL-23/77 is 208.2 mm.

Concerning the petalias, the endocranium of OL-23/77 shows a left frontal/left occipital petalia. In the sample from Ostrów Lednicki comprising 32 individuals, the right frontal/left occipital is the most frequent, visible in 27 specimens. No left frontal/left occipital is visible in any specimen, but one specimen has a left frontal petalia. In terms of metric data (Table 3), the OL-23/77 skull values are within the range of variation observed for each parameter in the comparative sample. Values for the vertical petalia are higher than those for the antero-posterior petalia in the comparative sample, and values for the lateral petalia are even higher.

Figure 3A shows the regression (RMA) between the length of the skull (inion-glabella chord) and the position of the frontal poles. The OL-23/77 skull has higher values for both parameters and does not follow the regression observed in the comparative sample (32 adult individuals from Ostrów Lednicki). For the

position of the occipital poles, the skull of the OL-23/77 is also large but only slightly continuing the regression line calculated for the comparative sample (Figure 3B). This means that the frontal poles are in a more posterior position than expected for an individual of this size. In contrast, the occipital poles are in a slightly more posterior position than expected.

The OL-23/77 skull has quite high values for bone thickness. The frontal bones are thicker overall than the parietal bones, but with thinner areas in the region of the temporal squama, at the third frontal convolution (Figure 4). Note the strong and thick reliefs in the anterior part of the frontal bone, related to the high bone thickness values as illustrated by the presence of a yellow area. This also corresponds to the area where the frontal poles are located on the endocranial surface. The occipital poles are located around the middle of the lambda-inion chord, where bone thickness is less pronounced than in the region of the inion. We also observe that the endinion is located below the inion, but this is a frequent pattern in *Homo sapiens* (53).

Concerning pneumatization of the frontal bone, the OL-23/77 specimen exceeds the range of variation observed in the comparative sample for nearly all the variables analysed when absolute values are considered (Table 4). In the case of relative measurements (scaled to the cube root of the volume of pneumatization), the values for the specimen are comparable

TABLE 3 | Directional and absolute asymmetry of the frontal and occipital petalias.

	Frontal petalia				Occipital petalia			
	Antero-posterior	Vertical	Lateral		Antero-posterior	Vertical	Lateral	
	DA (AA)	DA (AA)	DA (AA)	AQ	DA (AA)	DA (AA)	DA (AA)	AQ
			<i>OL-23/77 (n=1)</i>					
Giant	-1.08 (1.08)	-2.53 (2.53)	7.10 (7.10)	0.57	-0.36 (0.36)	-5.55 (5.55)	13.85 (13.85)	0.25
			<i>Individuals from Ostrów Lednicki (n=32)</i>					
Min	-1.63 (0.01)	-7.86 (0.53)	-9.78 (0.03)	-1.07	-4.58 (0.06)	-8.42 (0.51)	-15.20 (0.08)	-0.43
Mean-SD	-0.53 (0.23)	-4.64 (1.23)	-4.64 (0.84)	-0.49	-3.05 (0.52)	-5.01 (0.33)	-5.02 (2.38)	-0.12
Mean	0.43 (0.80)	-0.10 (3.73)	-0.09 (3.58)	-0.04	-1.17 (1.79)	-0.51 (3.34)	3.35 (7.40)	0.06
Mean+SD	1.39 (1.47)	4.44 (6.23)	4.46 (6.31)	0.40	0.71 (3.06)	4.00 (6.34)	11.72 (12.42)	0.24
Max	3.02 (3.02)	9.85 (9.85)	8.29 (9.78)	0.81	4.47 (4.58)	13.88 (13.88)	22.55 (22.55)	0.48
SD	0.96 (0.67)	4.54 (2.50)	4.55 (2.74)	0.45	1.88 (1.27)	4.50 (3.01)	8.37 (5.02)	0.18

DA, signed asymmetry; AA, absolute (unsigned) asymmetry; AQ, indicator of directional asymmetry of the lateral petalias; Giant, an individual with gigantism and acromegaly from Ostrów Lednicki; n, number of individuals; Min, minimal observed value; Max, maximal observed value; Mean - SD, mean value minus standard deviation, Mean - mean value, Mean + SD - mean value plus standard deviation; SD, standard deviation.

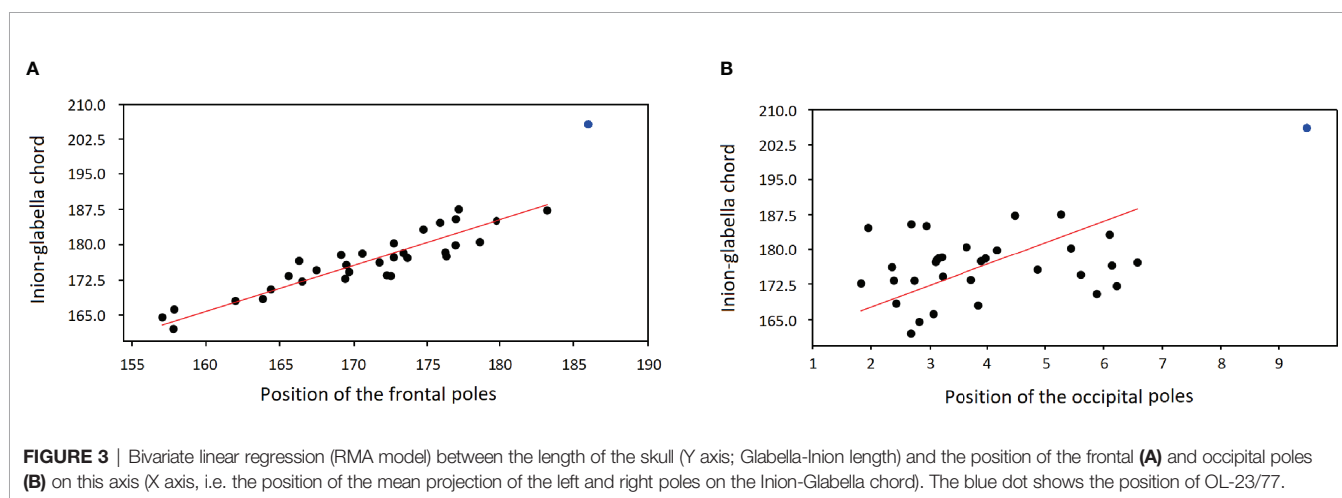

FIGURE 3 | Bivariate linear regression (RMA model) between the length of the skull (Y axis; Glabella-Inion length) and the position of the frontal (A) and occipital poles (B) on this axis (X axis, i.e. the position of the mean projection of the left and right poles on the Inion-Glabella chord). The blue dot shows the position of OL-23/77.

to the rest of the mediaeval population. This is informative because we observed that bone thickness in this area is higher than expected for an individual of this size, indicating that the frontal sinuses have not developed as much as the available space in the bone would have allowed. We also observed that the maxillary sinuses and sphenoid pneumatization in this specimen are of normal size and shape.

4 DISCUSSION

The morphological data of an adult individual with endocrine disorders (OL-23/77) were analysed in relation to non-pathological individuals from the same mediaeval group in Poland. The cranial length of OL-23/77 is similar to skull measurements reported in earlier archaeological studies and current patients with acromegaly (7–9, 11, 26). We were unable to analyse the cortical thickness of the cortex or variation in grey matter volume that is relevant for the cognitive abilities (54) as we investigated bone remains. Therefore we focus on the internal anatomy and its features, such as the size and asymmetry of the external endocast structures of the OL-23/77

sample, which are used in palaeoanthropology for the reconstruction of cognitive abilities (47, 55). The endocast anatomy of an adult female with endocrine disorders (i.e. acromegaly and gigantism) exhibits no signs of pathology. Moreover, the middle meningeal system and anatomo-functional areas (premotor, primary motor and somatosensory cortexes) of this individual (OL-23/77) show normal development and morphology, as in other non-pathological individuals from the same population that were used for comparison.

It was possible to measure and calculate the volume of the sella turcica in all collected individuals from the analysed mediaeval population. The sella turcica of OL-23/77 was enlarged (1304.52 mm³) compared to the comparative sample (mean: 361.56 mm³) and with an asymmetrically eroded floor of the bone. The large size and lytic destruction of the sella turcica in the analysed individual (i.e. OL-23/77) may result from the pressure erosion of an intrasellar tumour (49, 56). The calculated sella turcica volume of OL-23/77 falls within the range of other cases of gigantism and acromegaly (11, 49). The anatomical features of the skeleton and the large volume of the sella turcica confirm the earlier anthropological assessment, the presence of endocrine disorder in OL-23/77. The timing of GH excess

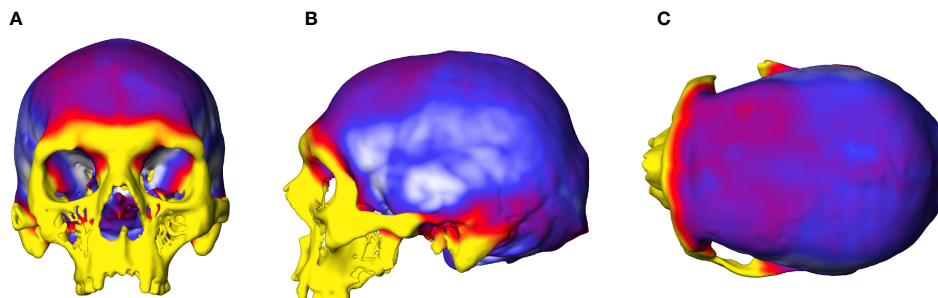

FIGURE 4 | Graphic representation of the cranial thickness of the female with gigantism and acromegaly. **(A)** anterior view of the cranium, **(B)** lateral view of the cranium, **(C)** superior view of the cranium. Colours indicate the variation in bone thickness, from white (2mm) to dark red/yellow (22 mm).

TABLE 4 | Morphometric data for the pneumatization of the frontal bone.

	W [mm]	H [mm]	2A [mm]	2S [mm]	2AP [mm]	RCV [mm]	Wr [mm]	Hr [mm]	2Ar [mm]	2Sr [mm]	2Apr [mm]
Giant	80.3	41.4	88.9	90.2	75.8	30.2	265.8	137.0	294.3	298.4	250.9
	<i>OL-23/77 (n=1)</i>										
	<i>Individuals from Ostrów Lednicki (n=32)</i>										
Min	0	0	0	0	0	0	0	0	0	0	0
Mean-SD	24.8	13.0	23.8	23.4	12.8	9.2	195.2	113.3	197.1	196.5	118.7
Mean	41.4	22.2	41.1	42.3	25.7	14.6	269.6	146.3	265.3	269.9	164.7
Mean+SD	58.0	31.4	58.4	61.2	38.6	20.0	344.0	179.3	333.5	343.3	210.7
Max	72.3	50.4	79.4	87.7	70.6	26.2	453.3	200.5	366.2	410.3	269.5
SD	16.6	9.2	17.3	18.9	12.9	5.4	74.4	33.0	68.2	73.4	46.0
V*	40.1	41.6	42.2	44.8	50.6	36.7	27.7	22.6	25.8	27.3	28.1

W, maximal lateral extension of the frontal sinuses; H, maximal height of the frontal sinuses; 2A, the combined maximal length of the left and right frontal sinuses; 2S, the combined maximal length of the left and right frontal sinuses; 2AP, the combined length of the left and right frontal sinuses from the most anterior point to the most posterior point; RCV, cube-root of the volume of the frontal sinuses; Wr, relative maximal lateral extension of the frontal sinuses scaled to the cube root of the volume; Hr, relative maximal height of the frontal sinuses scaled to the cube root of the volume; 2Ar, the combined relative maximal length of the left and right frontal sinuses in anterior view scaled to the cube root of the volume; 2Sr, the combined relative maximal length of the left and right frontal sinuses in superior view scaled to the cube root of the volume; 2Apr, the combined relative length of the left and right frontal sinuses from the most anterior point to the most posterior point scaled to the cube root of the volume; n, number of individuals; Min, minimal observed value; Max, maximal observed value; Mean - SD, mean value minus standard deviation; Mean, mean value; Mean + SD, mean value plus standard deviation; SD, standard deviation; V*, coefficient of variation corrected for small sample size.

determines the type of endocrine disorder, i.e. the occurrence of enlargement before and after the epiphyseal closure leads to gigantism or acromegaly, respectively. In turn, the onset secretion of GH in childhood and continuation into adulthood causes the coexistence of these two endocrine disorders (49, 56). The age at the time of death of the analysed female ranged from 25 and 30 years therefore gigantism is probable, as the body stature and elongated long bones suggest the excessive secretion of growth hormones early in life. Thick bones and enlarged and prognathic mandible of OL-23/77 might also indicate acromegaly. However, without genetic studies on gene mutations (e.g., AIP, PRKAR1A, GPR101, GNAS, MEN1, CDKN1B, SDHx, MAX (57)), it is difficult to assess whether OL-23/77 was affected by gigantism and acromegaly or just one of these diseases. Especially, since some anatomical features such as elongated bones and high body stature, typical of gigantism, may also occur in individuals with acromegaly (56). Therefore, we suggest treating this case as an individual with gigantism/acromegaly.

Since the relationship between features of the brain torque (frontal/occipital petalia, bending and shift), cognitive function and mental health is significant (58), the pattern of endocast asymmetry in this study was investigated. The OL-23/77 sample

shows a left frontal/left occipital petalia, a pattern that is quite rare in *Homo sapiens* but occurs more often in females (58–60). In turn, 27 out of 32 specimens from the comparative sample exhibit a right frontal/left occipital petalia, which is the most common pattern in *Homo sapiens* (61–63). Based on the lateral and vertical frontal and occipital petalias, the orientation of the asymmetries observed in OL-23/77 does not follow the classic pattern, but it is not unexpected and is certainly not related to the large size of the specimen. Both asymmetry indices (DA and AA) are high in the sample (OL-23/77); however, the values are within the range (i.e. minimum and maximum values) of the comparative samples. This confirms the previous findings that asymmetry is not the result of allometric scaling (59, 64).

The high cranial thickness values of OL-23/77 confirm the previous results indicating significantly thicker cranial vaults in acromegalic patients than in non-pathological individuals (65, 66). This could therefore be a consequence of the effects of GH on bone growth and the large size of the skull. However, the frontal bones are much thicker than the parietal bones of OL-23/77, possibly due to the timing of an endocrine disorder and the faster growth of the neurocranial bones than of the facial skeleton

(67). The topographic mapping of vault thickness we obtained shows, however, that the pattern observed in the sample (OL-23/77), where the frontal bones are thick and the temporal squama is thin, is the same as in non-pathological individuals (68, 69). Moreover, OL-23/77 shows an unusually high position of the orbits in the skull that is typical for patients with gigantism (70). Perhaps, the position and high thickness of the frontal bones limit the position of the frontal lobes. On the other hand, thick parietal bones may have a slight impact on the parietal lobes of OL-23/77 therefore the correlation between the skull length and the position of the occipital poles of the sample (OL-23/77) follows the regression line calculated for the comparative sample.

Medical studies focus on pneumatization of the skull but usually in the context of incomplete sphenoid sinuses, which can complicate transsphenoidal surgery performed on patients with acromegaly and gigantism (3, 70). In historical cases of these two endocrine disorders, the pneumatization of other bones of the skull is also analysed, but in the light of their presence and size. Pneumatization of the frontal sinuses was found to be present in two individuals with signs of gigantism and acromegaly from a Late Holocene site in Central California (9) and in historic New Mexico (13). Both of these studies emphasize the enlargement of the frontal sinuses, which is consistent with the measurements obtained in our study where the absolute values for the frontal sinuses of OL-23/77 exceed the range of variation observed in the comparative sample from Ostrów Lednicki. However, when the scaled frontal pneumatization measurements were taken into account, OL-23/77 falls within the range of variation observed in the comparative group. This may mean that the frontal sinuses follow the developmental trajectory of the skull so that their size is the result of allometric scaling. We observed that the frontal sinuses have not developed in the large areas available, which relates to the unexpected thickness of the frontal bone in these areas. This might be related to arrested propagation of pneumatization before the frontal superstructures had attained their full development. This kind of observation is of interest in view of the as yet poorly understood causes of development of the sinuses.

Our study shows that the skull of OL-23/77 has the classic features observed in *H. sapiens* during previous studies in terms of endocast asymmetry, cranial vault thickness and frontal sinuses (35, 71, 72). Therefore, the internal anatomy of the adult female (OL-23/77) is similar to individuals without endocrine disorders. We did not observe any signs of pathology or abnormality of the brain, as the main anatomical and functional areas visible on the endocast exhibit a normal size, shape and expression. There is a relationship between brain torque and cognitive abilities (58); based on our results, it is not possible to confirm the earlier assumption of cognitive impairment of the female examined (33). Although the previous research suggested the presence of cognitive dysfunctions in acromegaly patients (73, 74) possibly due to the positive correlation of GH and the severity of cognitive impairments (75), the latest results of the neuropsychological tests and brain cortical thickness do not indicate significant differences between acromegaly patients and the general population (54). That is why the assessment of the cognitive abilities of individuals with

endocrine disorders (i.e. gigantism and acromegaly) should be carried out with caution, especially when examining human remains. Nevertheless, this case study broadens our knowledge about the occurrence of gigantism and acromegaly in past populations, when the causes of these endocrine disorders were unknown, as well as provides information about variation in poorly investigated cranial traits.

DATA AVAILABILITY STATEMENT

The data supporting the conclusions of this article are available on request from the authors.

ETHICS STATEMENT

Ethical review and approval was not required for the study on human participants in accordance with the local legislation and institutional requirements. Written informed consent for participation was not required for this study in accordance with the national legislation and the institutional requirements.

AUTHOR CONTRIBUTIONS

AMK, contributions to design, acquisition of data, data analysis and interpretation, writing of the manuscript, and approval of the article. PC, paleopathological analysis and interpretation, approval of the article. AB, contributions to design, data analysis and interpretation, writing of the manuscript, and approval of the article. All authors contributed to the article and approved the submitted version.

FUNDING

Research of the first author (AMK) is financed through the Polish Ministry of Science and Higher Education (506.511.09.00) and the Polish National Agency for Academic Exchange (PPB/BEK/2018/1/00390/U/00001/02). Research of the last author (AB) on brain anatomy is financed through the PaleoBRAIN project by the ANR (Agence nationale de la recherche, grant ANR-20-CE27-0009).

ACKNOWLEDGMENTS

The authors thank Anna Wrzesińska from the Museum of the First Piasts at Lednica, for giving the possibility to use skeletal material from Ostrów Lednicki. They also thank Darek Kurkiewicz from the Clinical Hospital in Oborniki for technical support scanning the osteological material. The first author thanks the Polish National Agency for Academic Exchange (PPB/BEK/2018/1/00390/U/00001/02) for the scholarship at the Musée de l'Homme, which allowed to conduct this research. The research of AB on endocranial anatomy of hominin species is partly financed by the French Research Agency (project "Bringing the brain of *Homo erectus* and Neandertals back to life", ANR-20-CE27-0009-01).

REFERENCES

- Pendleton C, Adams H, Salvatori R, Wand G, Quiñones-Hinojosa A. On the Shoulders of Giants: Harvey Cushing's Experience With Acromegaly and Gigantism at the Johns Hopkins Hospital, 1896-1912. *Pituitary* (2011) 14:53–60. doi: 10.1007/s11102-010-0258-z
- Eugster EA, Pescovitz ORH. Gigantism. *J Clin Endocrinol Metab* (1999) 84:4379–84.
- Beckers A, Petrossians P, Hanson J, Daly AF. The Causes and Consequences of Pituitary Gigantism. *Nat Rev Endocrinol* (2018) 14:705–20. doi: 10.1038/s41574-018-0114-1
- Etxabe J, Gaztambide S, Latorre P, Vazquez JA. Acromegaly: An Epidemiological Study. *J Endocrinol Investig Off J Ital Society Endocrinol* (1993) 16:181–7. doi: 10.1007/BF03344942
- Cannavò S, Ferrau F, Ragonese M, Curtò L, Torre ML, Magistri M, et al. Increased Prevalence of Acromegaly in a Highly Polluted Area. *Eur J Endocrinol* (2010) 163:509–13. doi: 10.1530/EJE-10-0465
- Rostomyan L, Daly AF, Petrossians P, Nachev E, Lila AR, Lecoq AL, et al. Clinical and Genetic Characterization of Pituitary Gigantism: An International Collaborative Study in 208 Patients. *Endocr Relat Cancer* (2015) 22:745–57. doi: 10.1530/ERC-15-0320
- Galassi FM, Henneberg M, de Herder W, Rühl F, Habicht ME. Oldest Case of Gigantism? Assessment of the Alleged Remains of Sa-Nakht, King of Ancient Egypt. *Lancet Diabetes Endocrinol* (2017) 5:580–1. doi: 10.1016/S2213-8587(17)30171-7
- Mulhern DM. A Probable Case of Gigantism in a Fifth Dynasty Skeleton From the Western Cemetery at Giza, Egypt. *Int J Osteoarchaeol* (2005) 15:261–75. doi: 10.1002/oa.781
- Bartelink EJ, Willits NA, Chelotti KL. A Probable Case of Acromegaly From the Windmill Culture of Prehistoric Central California. *Int J Paleopathol* (2014) 4:37–46. doi: 10.1016/j.ijpp.2013.11.003
- Charlier P, Tsigonaki C. A Case of Acromegaly (Greece, 7th Century AD). *Eur J Endocrinol* (2011) 165:819–21. doi: 10.1530/EJE-11-0712
- Özdemir K, Erdal D, Erdal YS. A Case of Pituitary Gigantism and Acromegaly in Anatolia (Tasmasor, Erzurum, Turkey). *Int J Osteoarchaeol* (2017) 27:725–44. doi: 10.1002/oa.2590
- Viciano J, De Luca S, López-Lázaro S, Botella D, Diéguez-Ramírez JP. A Probable Case of Gigantism/Acromegaly in Skeletal Remains From the Jewish Necropolis of "Ronda Sur" (Lucena, Córdoba, Spain; VIII-XII Centuries CE). *Anthropol Anzeiger* (2015) 72:67–87. doi: 10.1127/anthranz/2014/0428
- Rhine S. "A Possible Case of Acromegaly From New Mexico,." In: CF Merbs and RJ Miller, editors. *Health and Disease in the Prehistoric Southwest*. Arizona State University Anthropological Research Papers (1985) p. 210–9.
- Brauer J. A Case of Acromegaly in a Prehistoric Skeleton From the San Cristobal Ruins, New Mexico. *Am J Phys Anthropol* (1991) 34:53–4.
- Hernández M, García-Moro C, Lalueza-Fox C. Brief Communication: Stature Estimation in Extinct Aonikenk and the Myth of Patagonian Gigantism. *Am J Phys Anthropol* (1998) 105:545–51. doi: 10.1002/(SICI)1096-8644(199804)105:4<545::AID-AJPA11<3.0.CO;2-0
- Maczak M, Kozłowski T. *Dealing With Difference: Using the Osteobiographies of a Woman With Leprosy and a Woman With Gigantism From Medieval Poland to Identify Practices of Care*. L Tilley and AA Schrenk, editors. Arizona State: Springer (2017). doi: 10.1007/978-3-319-39901-0_1
- de Herder WW. Acromegaly and Gigantism in the Medical Literature. Case Descriptions in the Era Before and the Early Years After the Initial Publication of Pierre Marie (1886). *Pituitary* (2009) 12:236–44. doi: 10.1007/s11102-008-0138-y
- Marie P. Sur Deux Cas D'acromégalie; Hypertrophie Singulière non Congénitale Des Extremités Supérieures, Inférieures Et Céphalique. *Rev Medicale Liège* (1886) 77:77–9.
- Gigon A. Über Zwergwuchs und Riesenwuchs Mit einem Beitrag zum Studium verwandter Entwicklungsstörungen im Organismus. *Arch Neurol Psychiat* (1921) 9:283–303.
- Zondek M. Beitrag Zur Lehre Vom Riesenwuchs. *Arch Klin Chir* (1904) 74:890–907. doi: 10.1007/S11102-008-0138-Y
- Henri H. *Des Lésions Anatomiques Et De La Nature Du Myxoedème. Notes de clinique médicale, neuvième année, 1882*. Reims: Matot-Braineneuvième année (1882) p. 112–22.
- Symmers D. Acromegalic Giantism. *Interstate Med J* (1917) 24:1013–5. doi: 10.1159/000371808
- De Herder WW. The History of Acromegaly. *Neuroendocrinology* (2016) 103:7–17. doi: 10.1159/000371808
- Piagkou M, Manolagos O, Troupis T, Lazaridis N, Laios K, Samolis A, et al. Variable Skeletal Anatomical Features of Acromegaly in the Skull and Craniocervical Junction. *Acta Med Acad* (2017) 46:162–8. doi: 10.5644/ama2006-124.201
- Rosas LMA, Vanegas CW. Hallazgos Radiológicos Craneofaciales En Acromegalia Craniofacial Radiological Findings In Acromegaly. *Rev Colomb Radiol* (2019) 30:5187–93.
- Ebner FH, Kürschner V, Dietz K, Bültmann E, Nägele T, Honegger J. Craniometric Changes in Patients With Acromegaly From a Surgical Perspective. *Neurosurg Focus* (2010) 29:1–5. doi: 10.3171/2010.7.FOCUS10152
- Aufderheide AC, Rodriguez-Martin C. *The Cambridge Encyclopedia of Human Paleopathology*. New York: Cambridge University Press (2011). doi: 10.5860/choice.36-2492
- Singh N, Harvati K, Hublin JJ, Klingenberg CP. Morphological Evolution Through Integration: A Quantitative Study of Cranial Integration in Homo, Pan, Gorilla and Pongo. *J Hum Evol* (2012) 62:155–64. doi: 10.1016/j.jhevol.2011.11.006
- Toga AW, Thompson PM. Mapping Brain Asymmetry. *Nat Rev Neurosci* (2003) 4:37–48. doi: 10.1038/nrn1009
- Neubauer S, Gunz P, Scott NA, Hublin J, Mitteroecker P. Evolution of Brain Lateralization: A Shared Hominid Pattern of Endocranial Asymmetry is Much More Variable in Humans Than in Great Apes. *Sci Adv* (2020) 6:eax9935. doi: 10.1126/sciadv.aax9935
- Sievers C, Dimopoulou C, Pfister H, Lieb R, Steffin B, Roemmler J, et al. Prevalence of Mental Disorders in Acromegaly: A Cross-Sectional Study in 81 Acromegalic Patients. *Clin Endocrinol (Oxf)* (2009) 71:691–701. doi: 10.1111/j.1365-2265.2009.03555.x
- Bobrov A, Starostina E, Dreval A, Alexandrova M. EPA-1338 – Psychopathology in Patients With Acromegaly. *Eur Psychiatry* (2014) 29:1. doi: 10.1016/s0924-9338(14)78555-4
- Gładkowska-Rzeczycka JJ, Wrzeńska A, Sokół A. Morfologiczne I Radiologiczne Badanie Szkieletu Olbrzymki Z Wczesnośredniowiecznego Cmentarzyska Na Ostrowiu Lednickim. In: *Studia Lednickie*. Lubon: Stowarzyszenie Naukowe Archeologów Polskich. (2020) p. 239–76.
- Preuschhof H, Witte H, Witzel U. Pneumatized Spaces, Sinuses and Spongy Bones in the Skulls of Primates. *Anthropol Anzeiger* (2002) 60:67–79. doi: 10.1127/anthranz/60/2002/67
- Balzeau A, Albessard-Ball L, Kubicka AM, Noûs C, Buck LT. Frontal Sinus Variation in Extant Species of the Genera Pan, Gorilla and Homo. *Bull Mem Soc Anthropol Paris* (2021) 33:27–52. doi: 10.4000/BMSAP.7840
- Ćwirko-Godycki M. Early Medieval Burial Ground on the Lednicki Promontory. *Mater i Pr Antropol* (1956) 11:1–56.
- Wrzeńska A, Wrzeński J. Czytanie Z Kości. Wystawa. *Stud Lednickie* (2005) VIII:365–8.
- Makohonienko M. Analiza Palinologiczna Zawartości Ziemi Z Misy Bąrzowej Z Wczesnośredniowiecznego Cmentarzyska W Dziekanowicach, Stanowisko 22. *Stud Lednickie* (2000) 6:207–12.
- Makowiecki D, Tomek T, Bochenki ZM. Birds in Early Medieval Greater Poland: Consumption and Hawking. *Int J Osteoarchaeol* (2014) 24:358–64. doi: 10.1002/oa.2366
- Buikstra JE, Ubelaker DH. *Standards for Data Collection From Human Skeletal Remains*. Fayetteville: Arkansas Archeological Survey Research Series (1994).
- White T, Folkens P. *The Human Bone Manual*. Oxford: Elsevier (2005).
- Phenice T. A Newly Developed Visual Method of Sexing the Os Pubis. *Am J Phys Anthropol* (1969) 30:297–302. doi: 10.1071/MU9859
- Lovejoy CO, Meindl RS, Pryzbeck TR, Mensforth RP. Chronological Metamorphosis of the Auricular Surface of the Ilium: A New Method for the Determination of Adult Skeletal Age at Death. *Am J Phys Anthropol* (1985) 68:15–28. doi: 10.1002/ajpa.1330680103
- Gładkowska-Rzeczycka JJ, Śmiszkiewicz-Skwaraska A, Sokół A. A Giant From Ostrów Lednicki (XII-XIII C), Dist. Lednógóra, Poland. *Mankind Q* (1998) 39:147–72. doi: 10.46469/mq.1998.39.2.2

45. Trzciniński D, Myszk A, Piontek J. High Stature and Body Mass Might Affect the Occurrence of Schmorl's Nodes. *Anthropol Rev* (2017) 80:301–11. doi: 10.1515/anre-2017-0020
46. Gładkowska-Rzeczycka JJ, Smoczyński M, Dubowik M, Mechlińska J. Rare Developmental Disorder of the Sound-Conducting System of the Skeleton From an Early Medieval Cemetery in Poland: Endoscopy and CT Findings. *Mankind Q* (2001) 42:4–16. doi: 10.46469/mq.2001.42.1.1
47. Balzeau A, Ball-Albessard L, Kubicka AM. Variation and Correlations in Departures From Symmetry of Brain Torque, Humeral Morphology and Handedness in an Archaeological Sample of Homo Sapiens. *Symmetry (Basel)* (2020) 12:1–15. doi: 10.3390/sym12030432
48. Profico A, Buzi C, Melchionna M, Veneziano A, Raia P. Endomaker, a New Algorithm for Fully Automatic Extraction of Cranial Endocasts and the Calculation of Their Volumes. *Am J Phys Anthropol* (2020) 172:511–5. doi: 10.1002/ajpa.24043
49. Hawkins D. The Diagnosis of Pituitary Disease From Human Skeletal Remains. *Int J Osteoarchaeol* (1992) 2:51–64. doi: 10.1002/oa.1390020108
50. Balzeau A, Gilissen E. Endocranial Shape Asymmetries in Pan Paniscus, Pan Troglodytes and Gorilla Gorilla Assessed Via Skull Based Landmark Analysis. *J Hum Evol* (2010) 59:54–69. doi: 10.1016/j.jhevol.2010.03.013
51. Kubicka AM, Nowaczewska W, Balzeau A, Piontek J. Bilateral Asymmetry of the Humerus in Neandertals, Australian Aborigines and Medieval Humans. *Am J Phys Anthropol* (2018) 167:46–60. doi: 10.1002/ajpa.23601
52. Warton DI, Wright IJ, Falster DS, Westoby M. Bivariate Line-Fitting Methods for Allometry. *Biol Rev Camb Philos Soc* (2006) 81:259–91. doi: 10.1017/S1464793106007007
53. Balzeau A, Grimaud-Hervé D, Gilissen E. Where are Inion and Endinion? Variations of the Exo- and Endocranial Morphology of the Occipital Bone During Hominin Evolution. *J Hum Evol* (2011) 61:488–502. doi: 10.1016/j.jhevol.2011.07.002
54. García-Casares N, Fernández-Andújar M, González-Molero I, Maraver-Selfa S, Gutiérrez-Bedmar M, Ramos-Rodríguez JR, et al. Cognitive Functioning and Cortical Brain Thickness in Acromegaly Patients: A Pilot Study. *Arch Clin Neuropsychol* (2021) 36:780–90. doi: 10.1093/arclin/aca106
55. Neubauer S. Endocasts: Possibilities and Limitations for the Interpretation of Human Brain Evolution. *Brain Behav Evol* (2014) 84:117–34. doi: 10.1159/000365276
56. Ortner DJ. "Endocrine Disturbances". In: DJ Ortner, editor. *Identification of Pathological Conditions in Human Skeletal Remains*. Arizona State: Academic Press. (2003) p. 419–33. doi: 10.1016/B978-012528628-2/50053-3
57. Bogusławska A, Korbonits M. Genetics of Acromegaly and Gigantism. *J Clin Med* (2021) 10:1377. doi: 10.3390/JCM10071377
58. Zhao L, Matloff W, Shi Y, Cabeen RP, Toga AW. Mapping Complex Brain Torque Components and Their Genetic Architecture and Phenomic Associations in 24,112 Individuals. *Biol Psychiatry* (2021) 91:753–68. doi: 10.1016/j.biopsych.2021.11.002
59. Xiang L, Crow T, Roberts N. Cerebral Torque is Human Specific and Unrelated to Brain Size. *Brain Struct Funct* (2019) 224:1141–50. doi: 10.1007/s00429-018-01818-0
60. Balzeau A, Gilissen E, Grimaud-Hervé D. Shared Pattern of Endocranial Shape Asymmetries Among Great Apes, Anatomically Modern Humans, and Fossil Hominins. *PLoS One* (2012) 7:1–10. doi: 10.1371/journal.pone.0029581
61. Holloway RL, de la Costelareymondie MC. Brain Endocast Asymmetry in Pongids and Hominids: Some Preliminary Findings on the Paleontology of Cerebral Dominance. *Am J Phys Anthropol* (1982) 58:101–10. doi: 10.1002/ajpa.1330580111
62. Barrick TR, Mackay CE, Prima S, Maes F, Vandermeulen D, Crow TJ, et al. Automatic Analysis of Cerebral Asymmetry: An Exploratory Study of the Relationship Between Brain Torque and Planum Temporale Asymmetry. *Neuroimage* (2005) 24:678–91. doi: 10.1016/j.neuroimage.2004.09.003
63. Hervé PY, Crivello F, Perchey G, Mazoyer B, Tzourio-Mazoyer N. Handedness and Cerebral Anatomical Asymmetries in Young Adult Males. *Neuroimage* (2006) 29:1066–79. doi: 10.1016/j.neuroimage.2005.08.031
64. Gómez-Robles A, Hopkins WD, Sherwood CC. Increased Morphological Asymmetry, Evolvability and Plasticity in Human Brain Evolution. *Proc Biol Sci* (2013) 280:20130575. doi: 10.1098/rspb.2013.0575
65. Pirinen S, Majurin A, Lenko H, Koski K. Craniofacial Features in Patients With Deficient and Excessive Growth Hormone. *J Craniofac Genet Dev Biol* (1994) 14:144–52. doi: 10.1186/s40510-017-0164-2
66. Copes L. Comparative and Experimental Investigations of Cranial Robusticity in Mid-Pleistocene Hominins. Arizona State University: PhD thesis (2012).
67. Mandarim-de-Lacerda C, Alves M. Growth of the Cranial Bones in Human Fetuses (2nd and 3rd Trimesters). *Surg Radiol Anat* (1992) 14:125–9. doi: 10.1007/BF01794887
68. Beaudet A, Carlson KJ, Clarke RJ, de Beer F, Dhaene J, Heaton JL, et al. Cranial Vault Thickness Variation and Inner Structural Organization in the StW 578 Hominin Cranium From Jacovec Cavern, South Africa. *J Hum Evol* (2018) 121:204–20. doi: 10.1016/j.jhevol.2018.04.004
69. Anzelmo M, Ventrice F, Barbeito-Andrés J, Pucciarelli HM, Sardi ML. Ontogenetic Changes in Cranial Vault Thickness in a Modern Sample of Homo Sapiens. *Am J Hum Biol* (2015) 27:475–85. doi: 10.1002/ajhb.22673
70. Poznanski AK, Stephenson JM. Radiographic Findings in Hypothalamic Acceleration of Growth Associated With Cerebral Atrophy and Mental Retardation (Cerebral Gigantism). *Radiology* (1967) 88:446–56. doi: 10.1148/88.3.446
71. Balzeau A, Grimaud-Hervé D, Déroit F, Holloway RL, Combès B, Prima S. First Description of the Cro-Magnon 1 Endocast and Study of Brain Variation and Evolution in Anatomically Modern Homo Sapiens. *Bull Mem Soc Anthropol Paris* (2013) 25:1–18. doi: 10.1007/s13219-012-0069-z
72. Balzeau A, Buck L, Albessard L, Becam G, Grimaud-Herve D, Rae T, et al. The Internal Cranial Anatomy of the Middle Pleistocene Broken Hill 1 Cranium. *Paleoanthropology* (2017), 107–38. doi: 10.4207/PA.2017.ART107
73. Szcześniak D, Jawiarczyk-Przybyłowska A, Rymaszewska J. The Quality of Life and Psychological, Social and Cognitive Functioning of Patients With Acromegaly. *Adv Clin Exp Med* (2015) 24:167–72. doi: 10.17219/acem/38156
74. Tanriverdi F, Yapıslar H, Karaca Z, Unluhizarci K, Suer C, Kelestimur F. Evaluation of Cognitive Performance by Using P300 Auditory Event Related Potentials (ERPs) in Patients With Growth Hormone (GH) Deficiency and Acromegaly. *Growth Horm IGF Res* (2009) 19:24–30. doi: 10.1016/j.jghir.2008.05.002
75. Martín-Rodríguez JF, Madrazo-Atutxa A, Venegas-Moreno E, Benito-López P, Gálvez MÁ, Cano DA, et al. Neurocognitive Function in Acromegaly After Surgical Resection of GH-Secreting Adenoma Versus Naïve Acromegaly. *PLoS One* (2013) 8:e60041. doi: 10.1371/journal.pone.0060041

Conflict of Interest: The authors declare that the research was conducted in the absence of any commercial or financial relationships that could be construed as a potential conflict of interest.

Publisher's Note: All claims expressed in this article are solely those of the authors and do not necessarily represent those of their affiliated organizations, or those of the publisher, the editors and the reviewers. Any product that may be evaluated in this article, or claim that may be made by its manufacturer, is not guaranteed or endorsed by the publisher.

Copyright © 2022 Kubicka, Charlier and Balzeau. This is an open-access article distributed under the terms of the Creative Commons Attribution License (CC BY). The use, distribution or reproduction in other forums is permitted, provided the original author(s) and the copyright owner(s) are credited and that the original publication in this journal is cited, in accordance with accepted academic practice. No use, distribution or reproduction is permitted which does not comply with these terms.