

Anatomic and functional mapping of human uterine innervation

Marion Pinsard, Nicolas Mouchet, Ludivine Dion, Thomas Bessede, Martin Bertrand, Emile Darai, Pascale Bellaud, Philippe Loget, Séverine Mazaud-Guittot, Xavier Morandi, et al.

▶ To cite this version:

Marion Pinsard, Nicolas Mouchet, Ludivine Dion, Thomas Bessede, Martin Bertrand, et al.. Anatomic and functional mapping of human uterine innervation. Fertility and Sterility, 2022, 117 (6), pp.1279-1288. 10.1016/j.fertnstert.2022.02.013 . hal-03631207

HAL Id: hal-03631207 https://hal.science/hal-03631207

Submitted on 9 May 2022

HAL is a multi-disciplinary open access archive for the deposit and dissemination of scientific research documents, whether they are published or not. The documents may come from teaching and research institutions in France or abroad, or from public or private research centers. L'archive ouverte pluridisciplinaire **HAL**, est destinée au dépôt et à la diffusion de documents scientifiques de niveau recherche, publiés ou non, émanant des établissements d'enseignement et de recherche français ou étrangers, des laboratoires publics ou privés.



Distributed under a Creative Commons Attribution - NonCommercial 4.0 International License

- 1 **Running title:** Analysis of uterine micro-innervation
- 2 Anatomical and functional mapping of uterine innervation in the human
- 3
- 4 Marion PINSARD, MD¹, Nicolas MOUCHET, PhD², Ludivine DION, MD¹, Thomas
- 5 BESSEDE, MD, PhD^{3,4}, Martin BERTRAND, MD, PhD⁵, Emile DARAI, MD, PhD⁶,
- 6 Pascale BELLAUD⁷, Philippe LOGET, MD⁸, Séverine MAZAUD-GUITTOT, MD, PhD⁹,
- 7 Xavier MORANDI, MD, PhD^{10,11}, Jean LEVEQUE, MD, PhD¹, Vincent LAVOUÉ, MD,
- 8 PhD^{1,12}, Martha DURAES, MD⁵, Krystel NYANGOH TIMOH, MD, PhD^{1,9,12,13}.
- 9

10 Affiliations:

- ¹ Department of Obstetrics and Gynecology, Hopital Universitaire de Rennes, university
- 12 Rennes 1, Rennes, France.
- ² University Rennes 1, CNRS, Inserm UMS Biosit, France BioImaging, Core Facility
- 14 H2P2 Rennes, F-35000, France
- ³ UMR 1195, University Paris Sud, INSERM, Université Paris-Saclay, 94270, Le Kremlin Bicetre, France
- ⁴ Urology Department, Hopitaux Universitaires Paris-Sud, APHP, 94270, Le Kremlin-
- 18 Bicetre, France
- 19 ⁵ Centre Hospitalier Universitaire de Nîmes, Nîmes.
- 20 ⁶Service de gynécologie obstétrique et médecine de la reproduction, Hôpital Tenon, AP-
- 21 HP, Sorbonne Université, 4 rue de la Chine, Paris 75020, France ; INSERM UMRS 938,
- 22 Centre de Recherche Saint-Antoine, 27 rue Chaligny, PARIS cedex 12 75571, France.
- ⁷Université de Rennes 1, Rennes, France ; INSERM, UMR991 Liver Metabolism and
 Cancer, Rennes, France.
- ⁸ Service d'Anatomie et Cytologie Pathologiques, CHU Rennes, Rennes, France.
- ⁹ Inserm, EHESP, Irset (Institut de Recherche en Santé, Environnement et Travail) UMR_S
 1085, University Rennes, 35000, Rennes, France
- ¹⁰ Laboratoire d'Anatomie et d'Organogenèse, Faculté de Médecine, Centre Hospitalier
- 29 Universitaire de Rennes, 2 Avenue du Professeur Léon Bernard, 35043 Rennes Cedex,
- 30 France.
- ¹¹ Department of Neurosurgery, Rennes University Hospital, Rennes, France.
- ¹² Department of Obstetrics and Gynecology, CHU Rennes Hospital, 35000, and SAFE
- 33 CIC 1414 Thematic Team, CHU Rennes, Rennes, France.
- ¹³ Department of Obstetrics and Gynecology, Rennes Hospital, France; Rennes, University
- 1, Rennes, France, INSERM, LTSI UMR 1099, France.
- 36

- 37 **Corresponding author:**
- 38 Krystel NYANGOH TIMOH, MD, PHD
- 39 Department of Obstetrics and Gynecology,
- 40 Hôpital Sud, 16, Boulevard de Bulgarie,
- 41 Rennes, 35200, France
- 42 Tel : +33 06 72 13 60 50
- 43 <u>krystel.NYANGOH.TIMOH@chu-rennes.fr</u>
- 44

45 **Capsule:**

- 46 We provide a three-dimensional reconstruction model of the autonomic sympathetic,
- 47 parasympathetic and sensitive nerves of the uterus.

49 STRUCTURED ABSTRACT

50 **Objective:** To better understand the physiology of pain in pelvic pain pathologies such as 51 endometriosis, in which alterations of uterine innervation have been highlighted, we carried 52 out an anatomical and functional mapping of the macro- and micro-innervation of the human 53 uterus. Our aim was to provide a three-dimensional reconstruction model of uterine 54 innervation.

Design: This was an experimental study. We dissected the pelvises of four human female
fetuses into serial sections, and treated them with HES before immunostaining.

57 **Setting:** Academic Research Unit

58 **Patients: None**

59 Interventions: None

60 **Main outcome measures:** Detection of nerves (S100 +) and characterization of the types of

61 nerves. The slices obtained were aligned to construct a three-dimensional model.

62 **Results**: A three-dimensional model of uterine innervation was constructed. The nerve fibers

63 appeared to have a centripetal path from the uterine serosa to the endometrium. Within the

64 myometrium, innervation was dense. Endometrial innervation was sparse but present in the

65 functional layer of the endometrium. Overall innervation was richest in the supra-vaginal

66 cervix and rarer in the body of the uterus. Innervation was rich particularly laterally to the

67 cervix next to the parametrium and the paracervix. Four types of nerve fibers were identified:

autonomic sympathetic (TH+), parasympathetic (VIP+), and sensitive (NPY+, CGRP1+ and

69 VIP+). They were found in the three portions and the three layers of the uterus.

70 **Conclusions**: We constructed a three-dimensional model of the human uterine innervation.

This model could provide a solid base for studying uterine innervation in pathologicalsituations, in the hope of finding new therapeutic approaches.

73 Key words: neuro-anatomy – uterine innervation – endometriosis - benign pelvic disease -

74 chronic pelvic pain

76 INTRODUCTION

77 Complex benign pelvic diseases -such as chronic pelvic pain, endometriosis, myomas and 78 adenomyosis— are frequent and can considerably affect a women quality of life(1). Many 79 studies suggest that they are associated with uterine and pelvic innervation abnormalities(2– 80 9). Tokushigue et al demonstrated that patients with endometriosis have an autonomic innervation of the superficial layer of the endometrium unlike control patients(7). However, 81 82 in a cohort of patients with myomas or adenomyosis, Zhang et al showed that only patients 83 with pain-had innervation of the functional layer as well as significantly higher innervation 84 of the myometrium(9). Moreover, Ellet et al demonstrated that nerve fibers were present in the endometrium of patients with and without endometriosis in a cohort of patients with pain 85 (10). Furthermore, Quinn et al described micro-neuromas within the myometrium in patients 86 with chronic pelvic pain(5). These results suggest that uterine innervation is involved in 87 complex benign pelvic diseases, and particularly in nociceptive mechanisms associated with 88 pelvic pain. 89 However, few data have been published about the organization and specificity of intra-90

91 uterine innervation in the human and its relation to uterine portions and layers. New 92 anatomical techniques such as immunohistochemistry, fluorochromes and computer-93 assisted anatomical dissection (CAAD) have been developed to study pelvic neuro-anatomy 94 in recent years, with clinical and surgical implications(11–13).

95 Our aim was to study the functional anatomy of uterine micro-innervation with a CAAD

technique and to provide a comprehensive three-dimensional (3D) reconstruction to develop

97 a clinical correlation for the practicing physician.

98 MATERIAL AND METHODS

99 Human fetuses

The fetal specimens were obtained from late miscarriages which were not secondary to 100 101 chorioamnionitis or known genetic abnormalities, and without genito-urinary malformation. All parents gave written consent for the scientific use of the cadaver. Only specimens without 102 103 maceration, or morphological or macroscopic neurological abnormalities on pathology 104 examination were used. The French Biomedicine Agency approved the study (PFS09-011). The work was compliant with the provisions of the 2013 revised version of the Declaration 105 106 of Helsinki. Four female fetuses, aged at 21, 24, 26, and 27 weeks of gestation, as determined 107 from the crown-rump length(14), were studied. The external body aspect of each fetus was 108 carefully restored after the autopsy.

109 Histological conditioning

The entire pelvis was removed en-bloc with the pelvic organ and pelvic bone, and was fixed in formalin (4% formaldehyde) for 6 days. Tissues were then cut into transverse or sagittal slices at 4-mm intervals. The tissue slices were placed in baskets, processed, and embedded in cardboard molds filled with paraffin. To avoid alteration of the visceral topographical relationship, the slices were kept warm in water at 37°C and then mounted whole on Superfrost glass slides. They were then dried at 56°C overnight. We obtained a total of 1000 to 2000 sections from each fetus, depending on the age and size of the specimen.

117 Staining and immunolabeling

The first section of each level was taken as the reference and was stained with Hematoxylin
Eosin Safran (HES) to determine the main anatomical structures (collagen tissue in yellow,
cytoplasm in pink, nuclei in purple).

121 Smooth muscles were detected with polyclonal antibodies against α -smooth muscle actin 122 (SMA)(15). Neuronal markers were detected with polyclonal antibodies against protein 123 S100 (PS100) for the labeling all nerves(16), peripheral myelin protein (PMP 22) for the somatic peripheral nerves(17), tyrosine hydroxylase (TH) for sympathetic nerves(18), 124 125 vesicular acetylcholine transferase (VAChT) for parasympathetic neurons(19), the neural isoform of nitric oxide synthase (nNOS) for the pro-erectile nerve bundles(20), vaso-126 127 intestinal peptide (VIP) for parasympathetic and sensitive nerve fibers(21), neuropeptide Y 128 (NPY) for sympathetic and sensitive nerve fibers(21), calcitonin gene-related peptide 129 (CGRP) for sensitive fibers(22), and oxytocin and relaxin-2 (RLN2) for nerves involved in contraction and relaxation of smooth muscle(23) (Table 1). 130

All immunostaining was automated (DISCOVERY Ultra system from Roche ®, Illkirch, 131 132 France). The different steps were as follows: 1) Dewaxing (72°C) and rehydration (Discovery Wash - Ref: 07311079001-Roche); 2) Antigenic unmasking (citrate pH 6 or EDTA pH 8 at 133 134 95°C); 3) Inactivation of endogenous peroxidase with hydrogen peroxide; 4) Application and incubation of the primary antibody at the right dilution (Supplemental Table 1); 5) 135 136 Incubation of the secondary antibody (OmniMap anti-MsHRP, ref 0526965001-Roche, or OmniMap anti-RbHRP, ref 05269679001-Roche), coupled with an enzyme, the horseradish 137 138 peroxidase (HRP); 6) Revelation (ChromoMap DAB, ref 05269652001-Roche) and 7) 139 Counter-staining (Hematoxylin II, ref 05277965001-Roche).

140 *Immunofluorescence*

141 Co-staining was obtained by means of a fluorescent multiplex technique using fluorophore-

conjugated tyramide. Three kinds of fluorophores were used: rhodamine (ref 07259883001-143 Roche), Cyanine 5 (ref 07551215001-Roche) and FAM (ref 07988150001-Roche), and

DAPI ((4',6-diamidino-2-phénylindole, ref 0526688001-Roche) which colors the nuclei. 144

145 Image analysis

142

146 Two-dimensional (2D) serial stained and immunolabeled sections were used for the 3D 147 reconstruction. Using high magnification ($4 \times$ to $40 \times$) analyses of the HES-stained sections, it was possible to identify the various anatomical structures (organs, bones, and fascia). 148 149 Subsequent sections, treated with an antibody against S100, were used to identify pelvic 150 nerves and communicating branches. We compared the HES-stained sections with sections stained with specific antibodies against SMA and S100 firstly, and then with the other 151 152 antibodies. In this way it was possible to study the path of the nerve fibers towards the uterus, 153 and within its different parts and layers, and to determine the specificity of these nerves.

154 The computer system comprised a personal laptop computer (Windows XP) equipped with 155 an Epson Perfection V750 digitization system, Silverfast AI digitization software (Ref 156 B11B178071), Adobe Photoshop image-processing software, and Surfdriver software for Windows (Winsurf image reconstruction software, version 4.3). All sections were digitized 157 158 at a resolution of 4800 dots per inch, and the images were then stacked and aligned. The brightness and contrast of the histological tissue images were adjusted using Adobe 159 160 Photoshop. The pelvic anatomical structures and nerve fibers were outlined manually on all 161 histological sections.

162 We also used HALO® software (version 3.0.311.255) to perform objective automated nerve 163 quantification on the immunofluorescence slices (Figure 1) in three portions of the uterus 164 (supra-vaginal cervix, intra-vaginal cervix, and uterine body), and in four uterine layers:

- peritoneal serosa, myometrium, the basal endometrial layer (deep layer adjacent to the myometrium which undergoes little menstrual change and is not expelled at the end of cycle), and the functional layer (containing the thick intermediate (spongy) layer, and the top thinner (compact) layer, undergoing significant menstrual changes and expelled at the end of cycle). The density of the nerve fibers was calculated as a percentage of the studied surface area.
- 171 Finally, a 3D analysis of the location, course, and distribution of the nerve fibers was carried
- 172 out and an animated reconstruction generated (Supplemental Figure/video 1).

173 **RESULTS**

174 Uterine innervation in the human fetal models

175 Two-dimensional observations

176 The entry point of the uterine nerve fibers is lateral to the uterine isthmus and cervix. Nerve

- 177 fibers arise directly from the inferior hypogastric plexus.
- 178 <u>Organization of uterine innervation</u>

179 Uterine innervation is centripetal and runs from the uterine serosa to the endometrium

- (Figure 1). The uterine nerves penetrate the myometrium and become less dense as theyreach the endometrium.
- 182 Myometrial innervation is dense (Figure 1) and preferentially perivascular, but also 183 sometimes peri-muscular (Figure 2). Uterine innervation formed a linear organization within
- the myometrium.
- Endometrial innervation does exist but is sparse. We observed nerves within all the layers of the endometrium with a linear organization within the functional layer of the endometrium. (Supplemental Figure 2 and Supplemental Figure 3).
- 188 Density of nerves in the uterus (Supplemental Figure 4)
- 189 Nerve density varies widely between the different portions of the uterus: denser at the cervix190 and less dense in the uterine body. Nerves penetrate the uterus at the uterine isthmus with
- 191 most of them then clustering around the cervix and others running up and down.
- 192 Nerve density also varies between the different uterine layers as previously described
- according to the centripetal disposition of uterine innervation. It is denser at the periphery
- 194 within the serosa particularly laterally to the cervix next to the parametrium and paracervix.
- 195 <u>Specificity / function of uterine innervation (Table 1)</u>
- 196 We found four types of nerve labeling in the uterus: sympathetic (TH+ and NPY+),
- 197 parasympathetic (VIP+), and sensitive nerve fibers (NPY+, CGRP1+ and VIP+). They are
- 198 found in all portions and layers of the uterus (Supplemental Figure 5, Supplemental Figure
- 199 6, Supplemental Figure 7, Supplemental Figure 8).
- 200 The dominant nerve fibers are sympathetic (TH+). The second dominant nerve fibers are
- sympathetic and sensitive (NPY+). The third dominant nerve fibers are sensitive (CGRP1+)
- and the last are parasympathetic and sensitive (VIP+).
- 203 The preferential portions for these specific nerves are the cervix (TH+ with 79% of fibers,
- NPY+ with 73% of fibers and VIP+ 13%) and the uterine body for CGRP1+fibers (63% of
- 205 nerves).

- 206 The preferential layers are the level of the serosa of the supra-vaginal cervix, i.e., in contact
- with the paracervix for TH+ fibers and the myometrium for NPY+ and CGRP+ fibers.
- 208 TH+, NPY+, CGRP+ and VIP+ nerve fibers are present in the functional layer of the
- endometrium. NPY+ and CGRP+ fibers are the most common, and VIP+ the least; NPY+
- and CGRP1+ sensitive and TH+ sympathetic nerve fibers penetrate the functional layer.
- 211 There are no parasympathetic (VAChT+), nitrergic (nNOS+), or somatic (PMP22+) nerve
- fibers, nor oxytocin+ or RLN2+ fibers.
- 213 <u>Innervation of the fetal uterine artery</u>
- 214 Innervation of the uterine artery is rich (Supplemental Figure 9). Autonomous innervation
- of the artery mainly consisted of sympathetic fibers (TH+). Parasympathetic (VAChT+),
- 216 nitrergic (nNOS+), and sensitive (NPY+, CGRP1+) nerve fibers are also observed.

217 Three-dimensional reconstruction of fetal uterine innervation

- We reconstructed a 3D uterine micro-innervation model focusing on the lower part of the uterus (Figure 3). Nerve fibers penetrate the uterus through the lateral edges of the uterine isthmus. They then follow a centripetal path from the periphery (serosa) to the center (endometrium) with ascending fibers towards the uterine body and descending fibers towards the cervix (Supplemental Figure/video 1).
- 223

224 **DISCUSSION**

We present here the first description of the distribution of specific nerves throughout the human uterus accompanied by a comprehensive 3D reconstruction of uterine innervation based on a fetal model. The principal results of this study are that 1) fetal uterine innervation is essentially composed of sympathetic and parasympathetic fibers, and sensitive nerves, 2) all the layers of the uterus are innervated with a centripetal disposition including the endometrium, and 3) nerve fibers penetrate the uterus through the lateral edges of the isthmus.

Mature human fetuses are considered valid and reliable experimental models for 232 pelvic neuroanatomic studies(24,25). Human fetal tissue has previously been used for pelvic 233 234 innervation and muscle studies as pelvic innervation is fully developed at 8 weeks of gestation. This was reported in a fetus study by Fritsch(25), and later observed by Arango-235 236 Toro(24) in an anatomical study of 15 human embryos and two fetuses ranging in size from 4 to 132 mm crown-rump length: the pelvic plexus was fully developed by Carnegie stage 237 238 23. Consequently, pelvic neuroanatomy is stable and comparable with that of the adult after 239 8 weeks of gestation with no further fundamental changes occurring during fetal growth and post-fetal development. There are several advantages to using fetal tissue. First, the small 240 size of the fetus enables en-bloc pelvis removal and processing, minimizing anatomical data 241 242 loss, surgical displacement and reconstruction biases compared to adult specimens and surgical dissection. Second, we performed continuous serial sections and were thus able to 243 follow the nerve pathways. Third, nerves are larger in fetuses than in adults proportionally. 244 245 Finally, multiple specific muscular and neuronal markers can be used in fresh material.

246 We used a technique called computer assisted anatomical dissection (CAAD) which was 247 introduced in the 90's by Benoit's team(26). This original technique provides an accurate 248 3D reconstruction of fetal anatomy with identification of the exact organization of the thin 249 nerve elements, their distribution, and their relationship to the vascular, visceral, fascial and muscular structures(27). CAAD is now used by various teams around the world (28-30). In 250 251 this study, we further improved the basic technique by the addition of co-labelling and immuno-fluorescence. This allowed us to identify several types of nerves as well as uterine 252 253 smooth muscle in the same image so as to clearly distinguish myometrial from endometrial 254 innervation. Additionally, fluorochromes provided a high discrimination of markings for 255 nerve quantification, which is more objective and compatible with the use of automated 256 nerve quantification software.

Few data exist about the micro-innervation of the human uterus as most studies to 257 258 date have been conducted on animal models(22,31,32). In the present study, we observed 259 that innervation of the myometrium is dense, and that the nerves follow blood vessels or 260 smooth muscle cells. These findings are in agreement with the literature(31). In 1959, Krantz et al employed the term "nerve plexus" to describe nerves within the human 261 262 myometrium, based on works dating from the 18 century(33). The presence of endometrial innervation is a matter of debate. In this study, we observed that uterine innervation reached 263 264 the superficial layer of the endometrium. In most mammalian species, the endometrium has 265 been described as being poorly innervated (22,31,32). In the human uterus, Coupland (34), 266 Krantz, Quinn(5,33) and other authors failed to identify nerves within the basal and 267 superficial endometrium except in pathologic conditions(6,9,10,35).

Few studies have described the specificity of the nerves within the uterus in 268 269 physiologic conditions. In our study, we observed that uterine innervation was composed 270 exclusively of autonomic nerve fibers. We chose to use specific neurotransmitters to label 271 uterine innervation function as in previous studies: TH+, NPY+ for autonomic sympathetic fibers, and VIP+, NOS+ and VACHT+ for autonomic parasympathetic fibers. Also, as 272 273 demonstrated by Tokushigue et al, CGRP1+, VIP+ and NPY+ could also be markers for 274 sensitive A delta- and C-type nerve fibers. We found a dense proportion of sympathetic 275 (TH+, NPY+) and parasympathetic (VIP+) fibers in the cervix, and a high proportion of sensitive (CGRP1+) nerves in the uterine body. These results are in concordance with the 276 study by Coupland and Di Tommaso showing that parasympathetic nerve fibers are mainly 277 278 localized in the cervix(23), (34). We also found that the functional layer of the endometrium 279 is already innervated in the female fetus with highly sympathetic (TH+, NPY+) and sensitive 280 (CGRP and NPY+) nerves. Recent studies showing nerves within the endometrium or 281 myometrium in the human uterus in pathologic conditions only identified autonomic 282 sensitive, sympathetic and parasympathetic nerves(6,9,10,35). This discrepancy with previous studies is related to our specimens of prepubescent uteri. Furthermore, one could 283 284 speculate that the superficial layer of the endometrium is denervated during puberty secondary to exposure to estrogen(36). We thus suggest that the lack of denervation of the 285 286 functional endometrium during puberty is a possible nociceptive mechanism.

The function of individual neurotransmitters is poorly understood to date. Sympathetic (TH+, NPY+) nerve fibers may be responsible for endometrial glandular secretion and vasoconstriction. Parasympathetic (VIP+, VACHT+, NOS+) and CGRP1+ are more likely involved in vasodilatation and uterine relaxation.

From a physiologic point of view, dense autonomic uterine innervation is 291 292 fundamental for uterine function. Unsurprisingly, we observed that uterine innervation was 293 composed exclusively of autonomic nerve fibers with a peri-vascular and peri-muscular 294 organization. This could explain how uterine innervation is involved in contractile activity allowing uterine cyclic peristalsis and uterine contractions during labor. The dense 295 296 innervation of the cervix that we describe here is coherent with the important role of cervical ripening during labor and menstruation(36). Dysregulation of uterine innervation could 297 affect fertility by disrupting uterine muscle peristalsis and impairing blood flow 298 299 regulation(35).

300 From a clinical point of view, gynecologic pathologic conditions are associated with 301 uterine innervation abnormalities. Endometriotic lesions infiltrate richly innervated 302 anatomic sites, contain abnormal innervation, and develop along the nerves(2,8). 303 Additionally, patients with endometriosis, myomas, or adenomyosis who suffer from pain 304 display innervation of the functional layer of endometrium and a significantly higher innervation of the myometrium than patients without $pain(7)^{,9,10}$. Atwal et al also showed 305 306 that pelvic pain was associated with abnormal reinnervation and micro-neuromas within the 307 myometrium(37). Finally, Ellet et al demonstrated that nerve fibers were present in the 308 endometrium of patients with and without endometriosis in a cohort of patients with pain 309 (10). These results suggest the involvement of endometrial innervation in pain mechanisms rather than in a specific gynecologic disease such as endometriosis. In these pathologic 310 conditions associated with greater innervation density, the role of neurotransmitters can be 311 312 altered. TH+ and NPY+ enable angiogenic and neurotrophic factors that increase blood 313 vessels and nerve density. VIP+ and CGRP1+ contribute to the inflammatory response. 314 CGRP1+, VIP+ and NPY+ present in sensitive C and A delta fibers may convey information 315 to the central nervous system about the internal environment and potential noxious stimuli 316 (Table 1).

Despite these results and the use of an original model, our study has some limitations. 317 318 First, the use of a fetal model with an immature prepubescent uterus is possibly debatable: hormonal changes during puberty could explain some of the surprising results such as the 319 320 lack of oxytocin or nNos labeling. According to Bauer et al, there is marked diminution of 321 nerve density at puberty. Additionally, cyclic variations in the levels of sex hormones 322 influence uterine innervation, especially sympathetic nerve fibers(36). Sympathetic nerve fibers express estrogen receptors which suggests that estrogen may regulate their plasticity. 323 324 In animal models, increased estrogen levels during the cycle precede the disappearance of

12

ACCEPTED MANUSCRIPT - CLEAN COPY

uterine sympathetic nerves. During pregnancy, there is also a loss of sympathetic,
parasympathetic and afferent nerves secondary to sexual hormone expression (estrogen and
progesterone), mechanical strain, hypertrophy of the myometrium and local influence of the
placenta(36).

There is thus a need for comparative studies of fetal and adult pelvic neuroanatomy. At our 329 330 center in Rennes, we plan to investigate uteruses from brain-dead donors during multiple organ procurement in the context of a study about uterus transplantation. However, this is 331 332 the first study to provide a comprehensive model of uterine innervation. Second, the small sample size cannot exclude biases. Nevertheless, the same pattern of uterine innervation was 333 334 observed in all four fetuses. Moreover, we analyzed the whole uterus avoiding the bias of 335 the variability of innervation of the endometrium. Third, functional relevance is not 336 necessarily associated with clinical relevance. However, the use of neuronal antibodies 337 contributed to the understanding of innervation pathways. Finally, the absence of a somatic 338 uterine innervation may be related to the fact that myelinization is a late event during fetal 339 development. However, using smooth muscle immunostaining, we observed that the whole 340 uterus was smooth and so exclusive autonomic innervation was coherent.

- 341
- 342

343 CONCLUSION

We provide here the first comprehensive description of the innervation of the human uterus.
This could serve as a basis for future studies on changes in uterine innervation caused by
normal physiologic or pathophysiologic conditions.

347

348 Acknowledgements:

The authors want to express their gratitude to the parents who consented to donate a fetalbody to science after late miscarriage.

The authors want also to acknowledge Jean-Eric Berton and Julien Landreau for the technical support.

354 References 355 Pynnä K, Räsänen P, Sintonen H, Roine RP, Vuorela P. The health-related quality of 356 1. life of patients with a benign gynecological condition: a 2-year follow-up. J Comp Eff 357 358 Res 2021;10:685–95. 359 2. Anaf V, Simon P, El Nakadi I, Fayt I, Simonart T, Buxant F, et al. Hyperalgesia, nerve infiltration and nerve growth factor expression in deep adenomyotic nodules, 360 peritoneal and ovarian endometriosis. Hum Reprod 2002;17:1895-900. 361 Quinn MJ. Endometriosis: the consequence of uterine denervation-reinnervation. 362 3. 363 Arch Gynecol Obstet 2011;284:1423-9. 364 4. Quinn M. Uterine innervation in fibroids: a qualitative study. J Obstet Gynaecol 2007;27:489-92. 365 5. Quinn MJ, Kirk N. Differences in uterine innervation at hysterectomy. American 366 Journal of Obstetrics and Gynecology 2002;187:1515-20. 367 368 6. Tokushige N, Markham R, Russell P, Fraser IS. Different types of small nerve fibers in eutopic endometrium and myometrium in women with endometriosis. Fertility and 369 Sterility 2007;88:795-803. 370 371 7. Tokushige N, Markham R, Russell P, Fraser IS. High density of small nerve fibres in the functional layer of the endometrium in women with endometriosis. Hum Reprod 372 2006;21:782-7. 373 Tokushige N, Markham R, Russell P, Fraser IS. Nerve fibres in peritoneal 374 8. endometriosis. Hum Reprod 2006;21:3001-7. 375 376 9. Zhang X, Lu B, Huang X, Xu H, Zhou C, Lin J. Innervation of endometrium and myometrium in women with painful adenomyosis and uterine fibroids. Fertility and 377 Sterility 2010;94:730-7. 378 379 10. Ellett L, Readman E, Newman M, McIlwaine K, Villegas R, Jagasia N, et al. Are 380 endometrial nerve fibres unique to endometriosis? A prospective case-control study of endometrial biopsy as a diagnostic test for endometriosis in women with pelvic 381 pain. 2015 Dec;30:2808-15. 382 11. Nyangoh Timoh K, Bessede T, Lebacle C, Zaitouna M, Martinovic J, Diallo D, et al. 383 384 Levator ani muscle innervation: Anatomical study in human fetus. Neurourol Urodyn 2017;36:1464-71. 385 386 12. Nyangoh Timoh K, Moszkowicz D, Zaitouna M, Lebacle C, Martinovic J, Diallo D, et al. Detailed muscular structure and neural control anatomy of the levator ani 387 muscle: a study based on female human fetuses. American Journal of Obstetrics and 388 Gynecology 2018;218:121.e1-121.e12. 389 390 13. Alsaid B, Karam I, Bessede T, Abdlsamad I, Uhl J-F, Delmas V, et al. Tridimensional computer-assisted anatomic dissection of posterolateral prostatic neurovascular 391 bundles. Eur Urol 2010;58:281-7. 392

- Hern WM. Correlation of fetal age and measurements between 10 and 26 weeks of
 gestation. Obstet Gynecol 1984;63:26–32.
- Kobayashi M, Inoue K, Warabi E, Minami T, Kodama T. A Simple Method of
 Isolating Mouse Aortic Endothelial Cells. Journal of Atherosclerosis and Thrombosis
 2005;12:138–42.
- Hollabaugh RS, Dmochowski RR, Steiner MS. Neuroanatomy of the male
 rhabdosphincter. Urology 1997;49:426–34.
- 400 17. Bremer J, Baumann F, Tiberi C, Wessig C, Fischer H, Schwarz P, et al. Axonal prion
 401 protein is required for peripheral myelin maintenance. Nature Neuroscience
 402 2010;13:310–8.
- 403 18. Butler-Manuel SA. Pelvic Nerve Plexus Trauma at Radical and Simple
 404 Hysterectomy: A Quantitative Study of Nerve Types in the Uterine Supporting
 405 Ligaments. 2002;9:47-56
- 406 19. Usdin T, Eiden L. Molecular biology of the vesicular transporter. 1995;18:218-24
- 407 20. Moszkowicz D, Alsaid B, Bessede T, Zaitouna M, Penna C, Benoit G, et al. Neural
 408 Supply to the Clitoris: Immunohistochemical Study with Three-Dimensional
 409 Reconstruction of Cavernous Nerve, Spongious Nerve, and Dorsal Clitoris Nerve in
 410 Human Fetus. The Journal of Sexual Medicine 2011;8:1112–22.
- 21. Cohen DP, Ikeda SR, Lewis DL. Neuropeptide Y and Calcitonin Gene-Related
 Peptide Modulate Voltage-Gated Ca2+ Channels in Mature Female Rat Paracervical
 Ganglion Neurons. J Soc Gynecol Investig. 1996;3:342-9.
- 414 22. Gnanamanickam GJE, Llewellyn-Smith IJ. Innervation of the rat uterus at estrus: a
 415 study in full-thickness, immunoperoxidase-stained whole-mount preparations. J
 416 Comp Neurol 2011;519:621–43.
- 23. Di Tommaso S, Cavallotti C, Malvasi A, Vergara D, Rizzello A, De Nuccio F, et al.
 A Qualitative and Quantitative Study of the Innervation of the Human Non Pregnant
 Uterus. Curr Protein Pept Sci 2017;18:140–8.
- 420 24. Arango-Toro O, Domenech-Mateu JM. Development of the pelvic plexus in human
 421 embryos and fetuses and its relationship with the pelvic viscera. Eur J Morphol
 422 1993;31:193–208.
- 423 25. Fritsch H. Topography of the pelvic autonomic nerves in human fetuses between
 424 21?29 weeks of gestation. Anatomy and Embryology 1989;180:57–64.
- 425 26. Benoit G, Quillard J, Ledroux X, Caillaux F, Bensadoun H, Jardin A. [Computer-426 assisted prostate reconstruction]. Ann Urol (Paris) 1990;24:585–7.
- 427 27. Alsaid B, Bessede T, Diallo D, Karam I, Uhl JF, Delmas V, et al. Computer-assisted
 428 anatomic dissection (CAAD): evolution, methodology and application in intra-pelvic
 429 innervation study. Surg Radiol Anat 2012;34:721–9.

- 430 28. Wallner C, Dabhoiwala NF, DeRuiter MC, Lamers WH. The anatomical components
 431 of urinary continence. Eur Urol 2009;55:932–43.
- Bardol T, Subsol G, Perez M-J, Genevieve D, Lamouroux A, Antoine B, et al. Threedimensional computer-assisted dissection of pancreatic lymphatic anatomy on human
 fetuses: a step toward automatic image alignment. Surg Radiol Anat 2018;40:587–97.
- 30. Balaya V, Guimiot F, Bruzzi M, El Batti S, Guedon A, Lhuaire M, et al. Feasibility of
 a fetal anatomy 3D atlas by computer-assisted anatomic dissection. J Gynecol Obstet
 Hum Reprod 2020;49:101880.
- 438 31. Adham N, Schenk EA. Autonomic innervation of the rat vagina, cervix, and uterus
 439 and its cyclic variation. American Journal of Obstetrics and Gynecology
 440 1969;104:508–16.
- 32. Bae S-E, Corcoran BM, Watson ED. Immunohistochemical study of the distribution
 of adrenergic and peptidergic innervation in the equine uterus and the cervix.
 2001;122:275-82
- 444 33. Krantz KE. INNERVATION OF THE HUMAN UTERUS*. Annals of the New York
 445 Academy of Sciences 1959;75:770–84.
- 446 34. Coupland RE. The distribution of cholinergic and other nerve fibres in the human 447 uterus. Postgraduate Medical Journal 1969;45:78–9.
- 35. Newman TA, Bailey JL, Stocker LJ, Woo YL, Macklon NS, Cheong YC. Expression
 of neuronal markers in the endometrium of women with and those without
 endometriosis. Human Reproduction 2013;28:2502–10.
- 451 36. Mónica Brauer M, Smith PG. Estrogen and female reproductive tract innervation:
 452 Cellular and molecular mechanisms of autonomic neuroplasticity. Autonomic
 453 Neuroscience 2015;187:1–17.
- 454 37. Atwal G, du Plessis D, Armstrong G, Slade R, Quinn M. Uterine innervation after
 455 hysterectomy for chronic pelvic pain with, and without, endometriosis. Am J Obstet
 456 Gynecol 2005;193:1650–5.

<u>Table 1:</u> Summary table describing the neuronal finding and its site, putative physiologic function, and possible pathologic conditions that could lead to patient symptoms (pain, hyperalgesia)

Neuronal findings	Uterine sites	Putative physiologic function	Pathologic conditions			
PS100: All nerves Pan neuronal	All layers: very abundant in the serosa +++ All portions: very abundant in the Cervix +++	 Uterine contractions (labour) Uterine peristalsis (fertility) Cervical ripening and opening (labor, fertility) 	Higher density of nerves in myometrium and endometrium (especially in the functional layer) Micro-neuroma formation within the myometrium, hypertrophy of nerve termination			
TH : Autonomic sympathetic	The most abundant type Present in all layers Present in all portions: especially in the cervix	 Endometrial glandular secretion regulation of uterine blood flow 	Higher density of nerves enabling angiogenesis. Angiogenic and neurotrophic factors increase blood vessels and nerve density			
NPY : Autonomic sympathetic	Very abundant Present in all layers: especially myometrium and endometrium Present in all portions: less abundant in uterine body	 Endometrial glandular secretion Regulation of uterine blood flow Vasoconstrictor (boosts the adrenergic effect) 	Higher density of nerves in the functional endometrium layer enabling angiogenic and neurotrophic factors which increase blood vessel and nerve density Markers for sensory A delta and sensory C nerve fibers			
CGRP1 : Sensory autonomic	Present in all layers: especially myometrium and endometrium Present in all portions: most abundant in uterine body	 Vasodilatator Smooth muscle cell relaxation Inhibition of uterine contractions 	Higher density of nerves contributing to the inflammatory response (vasodilation, plasma extravasation, infiltration by mast cells, neutrophils and immune cells). Markers for sensory A delta and sensory C nerve fibers			
VIP : Sensory Autonomic parasympathetic	The least abundant type Present in all layers: less abundant in the endometrium All portions: equivalent abundance in the body and the cervix	 Vasodilatator Smooth muscle cell relaxation High uterine blood flow Steroidogenesis Ovulation, Vaginal lubrification Endometrial glandular secretion 	Higher density of nerves in the functional endometrium layer contributing to the inflammatory response Markers for sensory A delta and sensory C nerve fibers			
Nos: Autonomic Parasympathetic Pro-erectile nerve bundles	In the present study, only seen surrounding uterine artery	 Could play a role in maintaining uterine quiescence during pregnancy Powerful inhibitor of platelet Contributes to maternal systemic vasodilation during pregnancy, regulates uterine and fetoplacental blood flow Degree of menstrual bleeding Might participate in the initiation and control of menstrual bleeding 	NO deficiency contributes to the hypertensive disorder of pregnancy: preeclampsia			
Vacht: Autonomic parasympathetic	In the present study, only seen surrounding uterine artery Myometrium Cervix	 Associated with myometrial and vascular smooth muscle Induces contraction of the myometrium 	Activation of sensory C nerve fibers through nicotinic receptor neurons.			

Figures Legends

458

459 <u>Figure 1</u>: Illustration of the use of immunofluorescence images to perform nerve
 460 quantification with the "HALO" software.

461 Section of the uterine body treated with triple SMA-TH-NPY labeling, with DAPI. Each 462 fluorochrome can be "switched off" or "switched on" depending on what we want to 463 visualize. This illustration shows the centripetal disposition of the innervation of the uterus.

- $464 \qquad A: SMA + TH + NPY + DAPI$
- $465 \qquad B: SMA + TH + DAPI$
- $466 \qquad C:SMA+NPY+DAPI$
- $467 \qquad D:TH+NPY+DAPI$
- 468 E: TH + NPY
- 469 F : endometrial contouring
- 470 G : myometrium contouring
- 471 H : contouring of the serosa
- 472 I : contouring of the whole uterus
- 473 474
- 475 <u>Figure 2</u>: Organization of nerve fibers within the myometrium on a cross-section at the476 uterine isthmus.
- 477 Nerve fibers are preferably perivascular (black arrowheads), or they travel between muscle478 cells parallel to the axis of the muscular fibers (black arrows).
- 479 a: arterioles; OA : ombilical artery ; U : ureter ; v: veins

480

481 Figure 3: Computer Assisted Anatomical Dissection (CAAD) of the uterine innervation
 482 shown in posterior and superior views.

We focused our reconstruction on the lower part of the uterus, from the lower part of the uterine body to the tip of the cervix. It clearly illustrates the centripetal organisation of the uterine nerve fibers, with fibers ascending to the uterine body, and descending to the

- 486 cervix.
- 487 ICO = internal cervical orifice; IHP = inferior hypogastric plexus; U = ureter ; UA =
 488 uterine artery
- 489
- 490
- 491
- 492
- 493
- 494

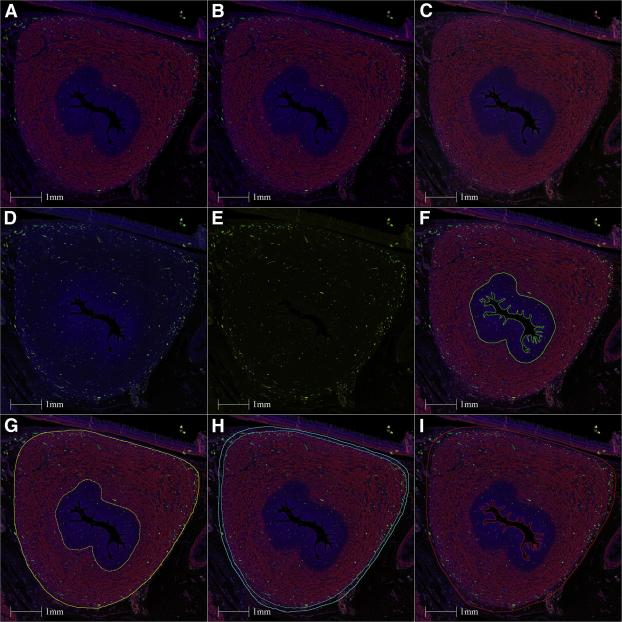

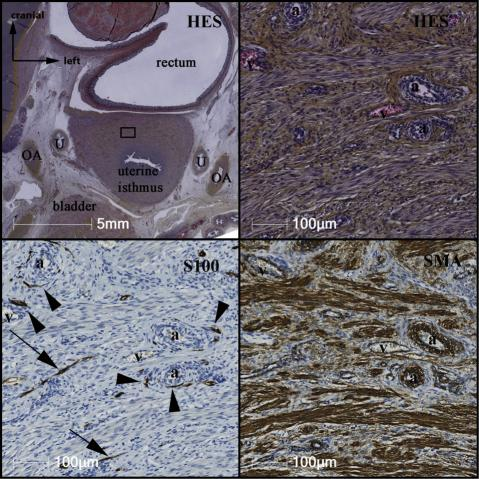

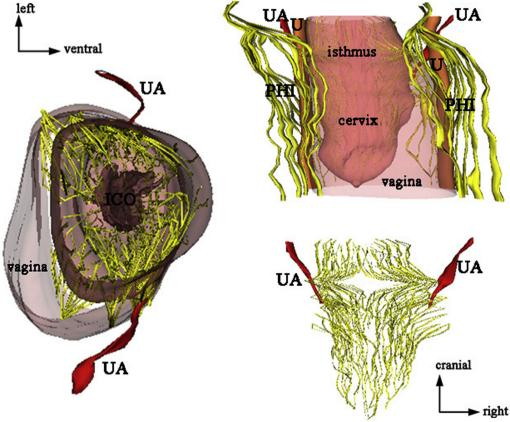

495

496 Supplemental Materials

497 Supplemental Table 1: Primary antibodies

Antibody	Lab	Source	Reference	Clone	Batch number	Isotype	Conditioning	Dilution IHC	Dilution IF	Control tissue
PS100	Biocare Medical	Ms	cm128C	15E2E2	50815	IgG2a	+4°C	1/50	1/500	Human sacral plexus
PMP22	Abcam	Rb	ab15506	Poly	GR3204713- 1	IgG	-20°C	1/200	1/1000	Human brain
NNOS	Cayman	Rb	160870	poly	05110674-1	IgG	-20°C	1/400	1/2000	Human brain
CGRP1	Novusbio	Ms	NBP1- 05164	5	M0314	IgG1- K	+4°C	1/50	1/100	Human pancreas
ТН	Abcam	Rb	ab112	Poly	GR286793- 17	IgG	-20°C	1/750	1/1000	Human brain and adrenals
SMA	Dako	Ms	M0851	1A4	59322	IgG2	+4°C	1/300	1/3000	Human colon
Oxytocin	Novusbio	Rb	NBP2- 68928	Poly	R103765	IgG	-20°C	1/50	1/50	Human endometrium and ovaries
NPY	Novusbio	Rb	NBP2- 38804	Poly	R77673	IgG	-20°C	1/50	1/100	Human brain
VIP	Novusbio	Ms	NBP1- 05163	2	L1217	IgG1- K	+4°C	1/50	1/100	Human brain
RLN2	Abcam	Rb	ab183505	EPR14205	GR1533833- 8	IgG	-20°C	1/2000	1/6000	Human brain and placenta
VACHT	invitrogen	Rb	PA5- 85782	Poly	VF3005506C	IgG	-20°c	1/1000	1/3000	Rat spinal cord

499

498 Ms = mouse ; Rb = rabbit ; poly = polyclonal ; IHC = immuno-histochemistry ; IF = immunofluorescence

Supplemental Figure/video 1: Animation of a 3D reconstruction of uterine micro-innervation 500

501 model focusing on the lower part of the fetal human uterus.

502 Nerve fibers penetrate the uterus through the lateral edges of the uterine isthmus. They then

503 follow a centripetal path from the periphery (serosa) to the center (endometrium) with

504 ascending fibers towards the uterine body and descending fibers towards the cervix.

505

506 <u>Supplemental Figure 2</u>: Structure and innervation of the endometrium.

- 507 Cross sections of the uterine body, treated with HES (A), anti-SMA (B), and anti-S100 508 (C).
- 509 The black arrowheads refer to nerve fibers in the functional layer of the endometrium.
- ICO: internal cervical orifice 510
- Supplemental Figure 3: Endometrial innervation at the uterine isthmus. 511

512 The white arrowheads indicate the characteristic markings of the presence of nerve fibers,

with a reticular organization. 513

- 514 The red ellipses indicate areas of markings characteristic of a "background noise" in515 immunofluorescence.
- 516 The anti-S100, TH, NPY, CGRP1 and VIP immunostaining is positive, and the anti-
- 517 oxytocin marking is presented as an example of negative marking with "background518 noise". The other labels not shown were all negative.
- 519
- 520 <u>Supplemental Figure 4</u>: Graph representing the nerve density in each portion and layer of
 521 the uterus (in % of the studied surface) calculated with the "HALO" software.
- 522 The density of nerve fibers is the highest in the supra-vaginal portion of the cervix, and
- 523 higher in the serosa in periphery. Nerve fibers are rare but present in the endometrium.
- 524
- 525 <u>Supplemental Figure 5</u>: Specificity of nerve fibers in the three portions of the uterus: body 526 (A), supra-vaginal cervix (B), and intra-vaginal cervix (C)
- 527 Only positive markings are presented here (white arrowheads).
- 528 Nerve fibers TH+, NPY+, CGRP1+ and VIP+ are found in all three layers of the cervix
- 529 and three portions of the uterus.
- 530 OA: ombilical artery; U: ureter; vcds: vaginal cul-de-sac
- 531 <u>Supplemental Figure 6</u>: Detailed specificity of nerve fibers in the intravaginal cervix.
- 532 Only positive markings are presented here (white arrowheads and black arrowshead).
- 533 OA: ombilical artery; U: ureter; vcds: vaginal cul-de-sac
- 534
- 535 <u>Supplemental Figure 7</u>: Detailed specificity of nerve fibers in the body of the uterus.
- 536 Only positive markings are presented here (white arrowheads and black arrowshead).
- 537 UA: uterine artery; U: ureter;
- 538
- 539 <u>Supplemental Figure 8</u>: Detailed specificity of nerve fibers in the supravaginal cervix.
- 540 Only positive markings are presented here (white arrowheads and black arrowshead).
- 541 OA: ombilical artery; U: ureter;
- 542
- 543 <u>Supplemental Figure 9</u>: Innervation of the uterine artery observed by544 immunohistochemistry.
- 545 Nerve fibers originate in the IHP and follow the course of the uterine artery in front of the546 ureter

- 547 Black arrowheads mark positive stainings. Autonomous innervation TH+, VACHT+, and
- 548 weakly nNOS+ is found, but also sensitive innervation CGRP1+ and NPY+ on direct
- 549 contact with the media.
- 550 All nerve fibres are VIP-, RLN2-, Oxytocin- and PMP22-.
- 551 IHP = inferior hypogastric plexus
- 552















