

# Plasmacytoid urothelial carcinoma (UC) are luminal tumors with similar CD8+ Tcell density and PD-L1 protein expression on immune cells as compared to conventional UC

Myriam Kossaï, Camélia Radulescu, Julien Adam, Anaïs Dziegielewski, Nicolas Signolle, Mathilde Sibony, Thierry Lebret, Yves Allory, Mathieu

Rouanne

# ▶ To cite this version:

Myriam Kossaï, Camélia Radulescu, Julien Adam, Anaïs Dziegielewski, Nicolas Signolle, et al.. Plasmacytoid urothelial carcinoma (UC) are luminal tumors with similar CD8+ Tcell density and PD-L1 protein expression on immune cells as compared to conventional UC. Urologic Oncology: Seminars and Original Investigations, 2022, 40 (1), pp.12.e1-12.e11. 10.1016/j.urolonc.2021.07.014 . hal-03554197

# HAL Id: hal-03554197 https://hal.science/hal-03554197

Submitted on 5 Jan 2024

**HAL** is a multi-disciplinary open access archive for the deposit and dissemination of scientific research documents, whether they are published or not. The documents may come from teaching and research institutions in France or abroad, or from public or private research centers.

L'archive ouverte pluridisciplinaire **HAL**, est destinée au dépôt et à la diffusion de documents scientifiques de niveau recherche, publiés ou non, émanant des établissements d'enseignement et de recherche français ou étrangers, des laboratoires publics ou privés.



Distributed under a Creative Commons Attribution - NonCommercial 4.0 International License

# 1 Original research article

- 2 Plasmacytoid Urothelial Carcinoma (UC) are Luminal Tumors with Similar CD8+ T-
- 3 cell Density and PD-L1 Protein Expression on Immune Cells as Compared to
- 4 Conventional UC
- 5 Authors: Myriam Kossai<sup>1,2,3</sup>, Camélia Radulescu<sup>1</sup>, Julien Adam<sup>4,5</sup>, Anaïs
- 6 Dziegielewski<sup>1</sup>, Nicolas Signolle<sup>6</sup>, Mathilde Sibony<sup>7</sup>, Thierry Lebret<sup>8</sup>, Yves Allory<sup>9,10</sup>,
- 7 Mathieu Rouanne<sup>8,11</sup>

# 8 Affiliations:

- 9 1. Department of Pathology, Hôpital Foch, UVSQ-Université Paris-Saclay, Suresnes, 10 France.
- Department of Pathology and Molecular Pathology, Centre Jean Perrin, Clermont Ferrand, France.
- 13 3. National Institute of Health and Medical Research (INSERM) 1240, Université 14 Clermont Auvergne, Clermont-Ferrand, France.
- Department of Pathology, Hôpital Paris Saint-Joseph, 185 rue Raymond Losserand,
   75014 Paris.
- 17 5. INSERM U1186, Gustave Roussy, Université Paris-Saclay, Villejuif, France.
- 18 6. INSERM U981, Gustave Roussy, Université Paris-Saclay, Villejuif, France.
- 19 7. Department of Pathology, Hôpital Cochin, Université Paris-Descartes, Paris, France.
- 20 8. Department of Urology, Hôpital Foch, UVSQ-Université Paris-Saclay, Suresnes,
   21 France.
- 22 9. Department of Pathology, Institut Curie, 92210 Saint-Cloud, France.
- 23 10. Centre National de la Recherche Scientifique (CNRS) UMR144, Equipe Labellisée
- Ligue Nationale Contre le Cancer, 75005 Paris, France.
- 25 11. INSERM U1015, Gustave Roussy, Université Paris-Saclay, Villejuif, France.
- 26
- 27

# 28 Authors:

- 29 Myriam Kossaï
- 30 Department of Pathology, Centre Jean Perrin,
- 31 58 rue Montalembert, 63011 Clermont-Ferrand, France
- 32 myriamkossai@gmail.com

- 33 Camélia Radulescu
- 34 Department of Pathology, Hôpital Foch, UVSQ-Université
- 35 Paris-Saclay, 40 rue Worth, 92150 Suresnes, France
- 36 cm.radulescu@hopital-foch.org
- 37 38
- 39 Julien Adam
- 40 Department of Pathology, Hôpital Paris Saint-Joseph,
- 41 185 rue Raymond Losserand, 75014 Paris, France
- 42 julien.adam@gustaveroussy.fr
- 43 44
- 45 Anaïs Dziegielewski
- 46 Department of Pathology, Hôpital Foch, UVSQ-Université
- 47 Paris-Saclay, 40 rue Worth, 92150 Suresnes, France
- 48 anaisdz123@gmail.com 49
- 50
- 51 Nicolas Signolle
- 52 INSERM U981, Gustave Roussy, Université Paris-Saclay,
- 53 114 rue Edouart Vaillant, 94800 Villejuif, France.
- 54 Nicolas.SIGNOLLE@gustaveroussy.fr
- 55 56
- 57 Mathilde Sibony
- 58 Department of Pathology, Hôpital Cochin, Université Paris-Descartes,
- 59 27 Rue du Faubourg Saint-Jacques, 75014 Paris, France
- 60 mathilde.sibony@aphp.fr
- 61 62

-

- 64 Thierry Lebret
- 65 Department of Urology, Hôpital Foch, UVSQ-Université Paris-
- 66 Saclay, 40 rue Worth, 92150 Suresnes, France
- 67 t.lebret@hopital-foch.org
- 68 69
- 70 Yves Allory
- 71 Department of Pathology, Institut Curie, 35 rue daily, 92210 Saint-
- 72 Cloud, France
- 73 yves.allory@curie.fr
- 74
- 75
- 76 Mathieu Rouanne
- 77 Department of Urology, Hôpital Foch, UVSQ-Université Paris-
- 78 Saclay, 40 rue Worth, 92150 Suresnes, France
- 79 rouanne.mathieu@gmail.com
- 80
- 81 **Correspondence:**
- 82 Dr Myriam Kossaï, MD
- 83 Department of Pathology
- 84 Centre Jean Perrin, 58 rue Montalembert, 63011 Clermont-Ferrand
- 85 Phone: +33762059966
- 86 Fax : +33473278180
- 87 Email: myriamkossai@gmail.com
- 88 Running title: Histopathological Profile of Plasmacytoid Urothelial Carcinoma
- 89 Keywords: urothelial carcinoma, plasmacytoid variant, molecular subtype, tumor-
- 90 infiltrating lymphocytes
- 91

## 92 Authors' Contributions

- 93 Study concept, design: M.K., M.R., J.A. Executed the study: M.K., C.R., J.A., A.D., N.S.
- 94 Drafting the article: M.K. Critical revision of the article and approval of the final version
- 95 for submission: M.R., J.A., M.S., T.L., Y.A.

## 96 Declarations of interest: None.

- **Funding:** This research did not receive any specific grant from funding agencies in the
- 98 public, commercial, or not-for-profit sectors.
- **Previous presentation:** Parts of these data were presented at the United States and 100 Canadian Academy of Pathology (USCAP) 2018 Annual Meeting as an abstract and a
- 101 poster presentation.

#### 112 Abstract

113 Plasmacytoid urothelial carcinoma (UC) is a rare pathological variant of UC with low 114 chemotherapeutic sensitivity and dismal outcomes. The molecular and immune profiles 115 of such tumors remain poorly investigated. Herein, we investigated the phenotypical features of a cohort of plasmacytoid UC (n=32) by comparison to a control group of 116 117 conventional high-grade UC with matched clinicopathological characteristics (n=30). 118 Histopathological analysis included the following antibodies: p63, GATA3, CK5/6, CK20 119 and HER2. In addition, the density of intra-tumor CD8<sup>+</sup> lymphocytes, and PD-L1 120 expression in tumor (TC) and immune cells (IC) were evaluated. Plasmacytoid UC 121 expressed GATA3 (97% vs 86% p=0.18), CK20 (59% vs 36% p=0.08) markers and 122 showed a significantly higher rate of HER2 overexpression (2+ and 3+ score: 25% vs 123 0%, p<0.01) compared to controls. A significantly lower expression of CK5/6 (22% vs 124 56%, p<0.05) and p63 (41% vs 80%, p<0.05) was observed in plasmacytoid UC 125 compared to controls. The density of tumor-infiltrating CD8+ cells was similar between 126 plasmacytoid and conventional UC (p=0.9). PD-L1 expression on IC was similar 127 compared to conventional UC (p=0.3). Together, our study demonstrated that 128 plasmacytoid UC belong to the luminal subtype and display a rather inflamed 129 microenvironment similar to conventional UC. These data support the inclusion of 130 plasmacytoid variant of UC in clinical trials evaluating immune checkpoint inhibitors 131 monotherapy or combination immunotherapeutic strategies.

132

#### 134 **1. Introduction**

135 Plasmacytoid urothelial carcinoma (UC) is a rare but aggressive variant of bladder 136 cancer accounting for 2% to 5% of UC in the last 2016 WHO classification [1]. 137 Plasmacytoid UC are distinguished from conventional UC by the presence of 138 discohesive cells with an abundant eosinophilic cytoplasm and eccentric nucleus, that 139 resemble plasma cells. Patients often present with an advanced-stage disease, and 140 common peritoneal carcinomatosis in late-stage disease [2]. Despite conventional 141 chemotherapy, such patients display dismal outcomes with a high rate of local tumor 142 relapse and mortality. Loss of E-cadherin expression, due to non-sense mutation of 143 CDH1 gene, appears to be common in this variant and may account for the marked 144 discohesion of these cancer cells [3]. The optimal treatment strategy for this UC variant 145 is still undefined. The emerging landscape of molecular classification hold clinical promise in UC [4]. Indeed, the identification of molecularly-defined subgroups may 146 147 provide clinically relevant prognostic data to better inform patient care and treatment planning. However, the issue of how variant morphologies fit into this paradigm has 148 149 been unexplored. The tumor immune microenvironment reflects the capabilities of the 150 tumor to respond or resist to treatment [5]. Programmed cell death ligand 1 (PD-L1) 151 expression on tumor cells and/or tumor-infiltrating immune cells can modulate 152 immunosuppression and evasion of host immune system and has been used as a biomarker to select patients for ICIs. Notably, the PD-L1/ programmed cell death 1 (PD-153 154 1) pathway is a key mediator of local immuno-suppression in the tumor 155 microenvironment (TME), but can also modulate T cell priming against tumor antigens 156 in secondary lymphoid tissues [6]. Five immune checkpoint inhibitors (ICIs) targeting

157 PD-1/ PD-L1 have been recently approved as first line therapy in cisplatine ineligible 158 patients or as second line therapy for patient with advanced and metastatic urothelial 159 cancer [7]. Importantly, the success of immune checkpoint therapy in advanced UC, as 160 well as the precedent of neoadjuvant approach toward conventional chemotherapy, has 161 led to a significant interest in exploring the potential role of neoadjuvant ICIs in muscle invasive bladder carcinoma. Recently, early-phase clinical trials have reported 162 163 promising results of neoadjuvant ICIs alone or in combination before radical cystectomy 164 in patients with resectable bladder cancer [8].

Herein, the objective of this study was to define for the first time the pathologicalimmune profile and molecular subtype of plasmacytoid UC.

#### 167 **2. Material and Methods**

#### 168 2.1. Patient cohort

169 After the institutional review board at the Hôpital FOCH approved the study, we 170 identified 32 cases of plasmacytoid UC in our pathology database from 2002 to 2016. 171 We retrieved the H&E-stained slides from our archives and two pathologists (C. R. and 172 M. K) reviewed all the slides. The following criteria were reported: type of surgery (trans-173 urethral resection of the tumor or radical cystectomy), percentage of plasmacytoid 174 variant among tumor cells, association with other histological variants, presence of 175 carcinoma in situ, lympho-vascular invasion and lymph node involvement. Clinical data 176 from the patient medical records including patient demographics, surgical and medical 177 treatments, and clinical outcomes were reported in our database. The tumors were 178 graded according to the World Health Organization/International Society of Urologic

Pathology criteria and staged according to the 2010 American Joint Committee on Cancer TNM criteria. [1] A control group with 30 patients harboring high-grade urothelial carcinoma (UC), NOS histology was selected. Control cases were matched on the following criteria: age, sex, and TNM stage. In order to avoid tissue artifacts secondary to surgical endoscopic resection of the tumor and/or systemic therapy, we carefully selected treatment-naïve tumor samples providing from the first trans-urethral resection (TUR) or radical cystectomy specimen.

#### 186 2.2. Immunohistochemistry

Immunohistochemical (IHC) stainings were realized on 4 µm-thick whole tissue sections 187 188 from tumor surgical resections. The following antibodies were used: anti-CK20 (clone 189 M7019, 1:100 dilution, Dako), anti-GATA3 (clone PM405AA, prediluted, Bio Care), anti-190 CK5/6 (clone MSK03405, 1:100 dilution Zyomed), anti-p63 (clone PM163AA, pre 191 diluted, Bio Care), anti-E-cadherin (clone 180223, 1:25 dilution, Invitrogen), anti-HER2 192 (clone 790 4493, pre diluted, Roche) and anti-CD8 (clone SP16, 1:100 dilution, Spring 193 Bioscience). For PD-L1, staining was performed using a laboratory developed-test 194 calibrated with either clone 28-8, (1:100 dilution, Abcam) or clone QR1 (1:100, Quartett, 195 Germany) and calibrated in comparison to the 22C3 PD-L1 assay. Slides were 196 deparaffinized in xylene and hydrated in graded alcohol and immunostaining were 197 performed using BenchMark® XT and BenchMark® Ultra autostainers (Ventana, 198 Tucson, AZ) and detection was performed using UltraView DAB<sup>™</sup> kits (Ventana® 199 Medical System, Tucson, USA) with amplification for some antibodies. 3,3'-200 DiAminoBenzidine (DAB) was used as a chromogen and slides were counterstained 201 with hematoxylin. P63, GATA3, CK5/6, CK20 and E-cadherin immunostainings were

202 considered as positive when at least 5% of tumor cells were stained at any intensity. 203 HER2 expression was scored as 0, 1+, 2+ and 3+ according to the ASCO/CAP 2018 204 HER2 test guideline [9]. HER2 IHC 3+ was considered to be HER2-positive, IHC 2+ 205 HER2-equivocal, and IHC 0 and 1+ HER2-negative. [9] PD-L1 was evaluated in tumor cells (TC) and immune cells (IC) on the whole infiltrative tumor area. PD-L1 expression 206 207 on TC was assessed as the percentage of TC with membranous staining at any 208 intensity. PD-L1 expression on IC was determined as the proportion of tumor area 209 occupied by PD-L1-positive IC of any intensity. Within a case with mixed variants, only 210 the expression of a given marker in the plasmacytoid component was reported in the 211 plasmacytoid cohort.

#### 212 2.3. Fluorescent In Situ Hybridization

213 HER2 amplification was examined by dual-color ZytoLight SPEC ERBB2/D17S122 214 (ZytoVision, Bremerhaven, Germany) in cases that showed an immunohistochemical 215 score of 2+ or 3+. All specimens were processed (e.g. demasked, denaturized, 216 hybridized, etc.) according to the manufacturer's instructions. Finally, the slides were 217 mounted and counterstained with 4',6-diamidino-2'-phenylindole (DAPI) Vectashield 218 (Vector Laboratories, Burlingame, CA, USA) and analyzed by fluorescence microscopy. 219 FISH results were analyzed by counting the fluorescent signals in 20 malignant cells. 220 For each case, the average copy number and the ratio of HER2 signals to chromosome 221 17 centromere (CEP17) signals were calculated. HER2 status by FISH was interpreted 222 according to the ASCO/CAP 2018 HER2 test guideline [9].

223 2.4. Image analysis

Image acquisition was performed with a Virtual Slides microscope VS120-SL 2.5 (Olympus, Tokyo, Japan), 20X air objective (0.75 NA). CD8<sup>+</sup> cells were detected using an algorithm created in Definiens Developer software. Regions of interest (ROI) were selected manually. The method combined watershed segmentation on DAB staining and color and morphological characteristics to retrieve automatically CD8<sup>+</sup> cells. It exports the number of CD8<sup>+</sup> cells and the surface of ROI in  $\mu$ m<sup>2</sup> for each tissue sample.

#### 230 2.5. Statistical analysis

231 Statistical analysis was performed using Graphpad Prism 8 Software (GraphPad 232 Software, La Jolla, CA). The overall survivals for patients with plasmacytoid UC at 233 different stages were compared using the Kaplan-Meier method. Continuous variables 234 and proportions were compared using Mann-Whitney and Fisher exact tests, 235 respectively. *P* values less than .05 were considered statistically significant.

#### 236 **3. Results**

### 237 *3.1. Clinical and demographic findings*

238 The clinicopathological features of plasmacytoid UC cohort and matched controls are 239 summarized in Table 1. The male to female ratio was 3:1. The mean age was 66 (44-91) at the time of plasmacytoid UC diagnosis. In the plasmacytoid group, 18 patients 240 241 (56%) had locally advanced pathological stage pT3 (n=11; 34%) and pT4 (n=7; 22%). 242 Tumor samples were provided from diagnostic TURs (n=21) and radical cystectomy 243 specimen (n=11). Overall, 15 patients (47%) had local-regional lymph node metastases and 3 patients (9%) had a metastatic disease. The tumors demonstrated a diffusely 244 infiltrative and solid growth pattern. Regarding the control group, tumor samples were 245

246	provided from diagnostic TURs (n=19) and radical cystectomy specimen (n=11). The
247	median follow-up was 19.6 months (range, 1-56 months) and 32 months (range, 2-134
248	months) for the plasmacytoid and the control groups, respectively. The 5-year overall
249	survival rate of patients with plasmacytoid UC was significantly lower compared to the
250	control group (HR = 2,246; 95% CI=1,069 to 4,716; p=0.02) (Figure 1).

Characteristics	Plasmacytoid UC	Conventional UC	P value
	n=32 (100%)	n=30 (100%)	
Age, years (median, range)	66 (44-91)	70 (45-85)	0.2
Gender			
Male	9 (28%)	9 (30%)	>0.99
Female	23 (72%)	21 (70%)	>0.99
Smocking status			
Non smoker	6 (19%)	5 (16%)	>0.99
Former smoker	19 (59%)	18 (60%)	
Active smoker	3 (9%)	1 (3%)	
N/A	4 (13%)	6 (20%)	
Pathological stage			
pT1	3 (9%)	3 (10%)	1
pT2	11 (34%)	11 (36%)	1
рТ3	11 (34%)	10 (33%)	>0.99
pT4	7 (22%)	6 (20%)	>0.99
N1-3	15 (47%)	12 (40%)	1
M1	3 (9%)	3 (10%)	1
Pathological features			
In situ carcinoma	17 (53%)	18 (60%)	0.8
Lympho-vascular invasion	20 (63%)	20 (66%)	1
Treatment			
Perioperative chemotherapy	17 (53%)	11 (36%)	0.21
First-line chemotherapy	12 <sup>11</sup> (37%)	15 (50%)	0.44

Table 1. Demographic and clinico-pathological characteristics of cohorts with plasmacytoid UC and conventional high grade UC.

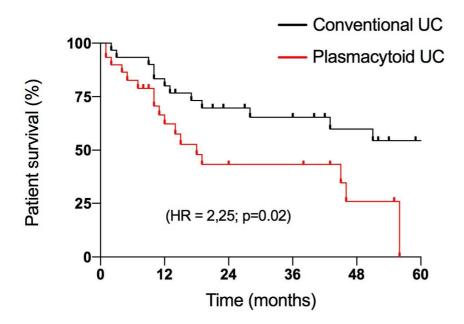

253

Fig. 1. Kaplan–Meier Plots of Overall Survival at 5 years among 32 patients with plasmacytoid UC (red bar) and 30 patients with conventional high-grade UC (black bar) (HR = 2,246; 95% CI=1,069 to 4,716; p=0.02). *color should be used for print single column fitting image* 

257

#### 258 *3.3. Morphological features*

259 The plasmacytoid component accounted for a mean of 75% (range, 5%-100%) of the 260 tumor. Plasmacytoid UC consisted in independent cells with eccentrically placed nuclei and a moderate to abundant eosinophilic cytoplasm arranged in a sheet-like pattern or 261 262 showed dyscohesive tumor cells often associated with a dense and fibrous stroma 263 (Figure 2). Plasmacytoid UC were pure in 11 (34%) cases and mixed with other UC 264 types in 21 cases (66%), including conventional high grade UC (n=11), neuroendocrine 265 (n=2), micropapillary (n=6), and squamous cell carcinoma (n=2) variants with 4 cases 266 showing both micropapillary and conventional high grade UC mixed with the plasmacytoid component. The plasmacytoid component was predominent in most 267

268 mixed cases except for 8 cases (6 cases mixed with conventional high grade UC, 1 with

a micropapillary component and 1 case with a squamous cell carcinoma component).

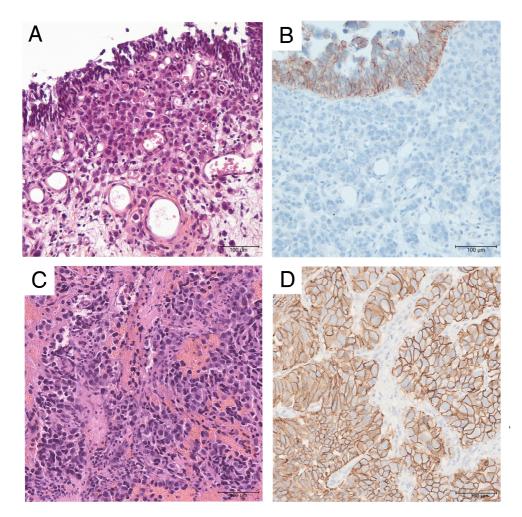

270

271 Fig. 2. Plasmacytoid urothelial carcinoma and urothelial high grade UC. Representative 272 histopathological features of plasmacytoid UC showing independent cells with eccentrically placed nuclei and a moderate to abundant eosinophilic cytoplasm (A, hematoxylin 273 274 and eosin [H&E], x200). A conventional high grade UC forming clusters of cells with severe 275 cytologic atypia (C, H&E, x200). Immunohistochemical staining with E-cadherin showing no 276 expression of E-cadherin in the plasmacytoid tumor and membranous positivity of the urothelium as an internal positive control (B, E-cadherin, x 200). Immunohistochemical staining 277 278 with E-cadherin showing membranous expression in the conventional high grade UC (D, E-279 cadherin, x 200). color should be used for print single column fitting image

280

#### 282 *3.4. Immunohistochemical profiling*

#### 283 3.4.1. E-cadherin status

Plasmacytoid UC lack E–cadherin expression in 24 cases out of 32 cases (75%). Eight cases (25%) showed a weak to moderate membranous expression whereas the majority of controls (80%) showed high E-cadherin expression (p<0.05). Figure 2 shows loss of nuclear expression of E-cadherin in plasmacytoid UC. Two cases (6%) exhibited a cytoplasmic dot expression.

#### 289 3.4.2. Basal/luminal subtype

290 Table 2 summarizes the expression of basal and luminal markers across plasmacytoid 291 tumors and controls. Plasmacytoid UC harbored GATA3 and CK20 expression in 31 292 (97%) and 19 (59%) tumors, respectively (Figure 3). In the control group, GATA3 and 293 CK20 expression was observed in 26 (86%) and 11 (36%) conventional UC, 294 respectively. No significant difference was found between both groups regarding the 295 luminal markers. CK5/6 and p63 expression was observed in 7 (22%) and 13 (40%) 296 plasmacytoid UC, respectively. In the control group, CK5/6 and p63 were expressed in 297 17 (56%) and 24 (80%), respectively (Figure 3). We found a significant difference 298 between both groups regarding the basal markers (p<0.05). Of note, a mixed 299 expression of luminal and basal markers was observed in 11 (34%) plasmacytoid UC 300 and 18 (60%) controls.

301

302

IHC Marke	ers	Plasmacytoid UC	Controls	P_value
		No. (%)	No. (%)	
Basal subtype	CK5/6	7 (22%)	17 (56%)	<0.05
	p63	13 (40%)	24 (80%)	<0.05
Luminal subtype	GATA3	31 (97%)	26 (86%)	0.18
	CK20	19 (59%)	11 (36%)	0.08
E-cadherin		8 (25%)	24 (80%)	<0.05
Table 2. Immunohisto	ochemical p	rofile of plasmacytoid UC	and conventional	high grade U

Plasmacytoid UC

# High grade conventional UC

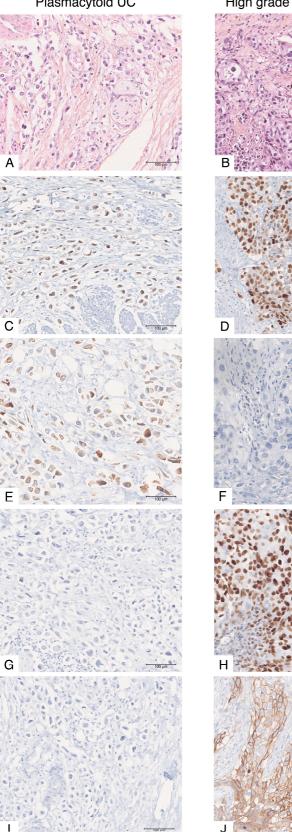

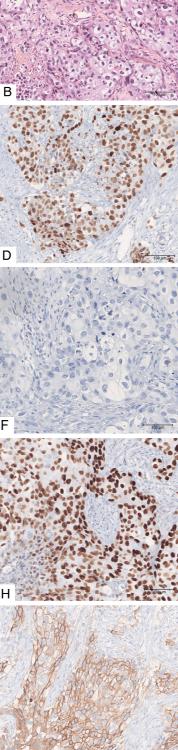

Fig. 3. Immunohistochemical findings. A plasmacytoid UC (A, H&E ×200) and a high grade conventional UC (B, H&E, x 200). A plasmacytoid UC with positive expression of GATA3 (C, x200), CK20 (E, x 200) and no expression of p63 (G, x200) and CK5/6 (I, x 200). A high grade conventional UC with positive expression of GATA3 (D, x 200), p63 (H, x 200), CK5/6 (J, x 200) and no expression of CK20 (F, x 200). *color should be used for print, 1.5-column fitting image* 

- 323
- 324 *3.4.3. HER2 expression and amplification*

325 A membranous expression of HER2 protein was present in 9 (28%) plasmacytoid UC 326 with 1 case (3%) scored 1+, 6 cases (19%) scored 2+ and 2 cases (6%) scored 3+ 327 (Table 3). The number of cases with HER2+ expression scored 2+ and 3+ was significantly higher in plasmacytoid UC than in controls (p<0.01). In the control group, 5 328 329 cases (17%) showed score 1+ HER2 expression and 25 cases (83%) did not exhibit 330 HER2 expression. HER2 amplification was analyzed by FISH on 8 out 9 cases showing an expression scored 2+ or 3+. Only 1 case showed HER2 amplification with a number 331 332 of *HER2* copies >10. Representative images of *HER2* detection are shown in Figure 4.

HER2 expression	Plasmacytoid UCs	Controls 333
	No (%)	<b>No (%)</b> 334
- score 0	23 (72%)	25 (83%)
- score 1+	1 (3%)	5 (17%) <sup>335</sup>
- score 2+	6 (19%)	0 (0%) 336
- score 3+	2 (6%)	0 (0%) 337

Table 3. HER2 expression and *HER2* amplification in plasmacytoid UC and conventional high grade UC.

- 340
- 341
- 342
- 343

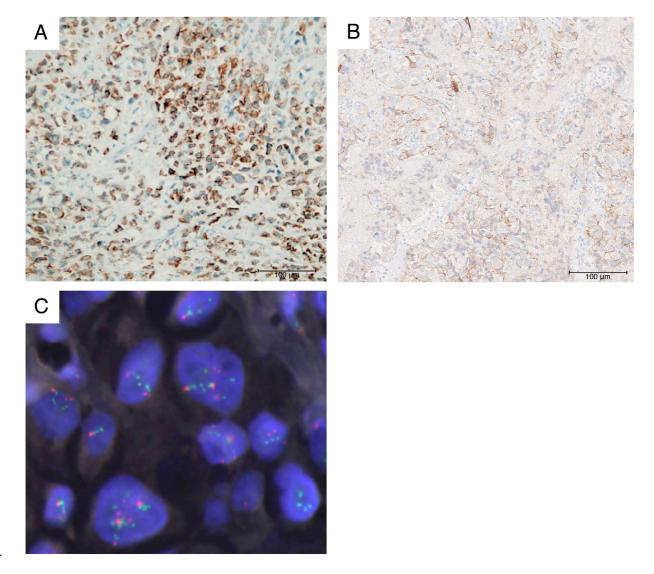

344

Fig. 4. HER2 expression and Fluorescent In Situ Hybridization findings. A plasmacytoid UC showing a diffuse score 3+ HER2 IHC positivity (A, HER2 x100) and *HER2* amplification (HER2/CEP17 ratio=3.6) by FISH (C). A conventional high grade UC showing a score 1+ HER2 positivity (B, HER2 x100). *color should be used for print, 1.5-column fitting image* 

349

# 350 3.4.4. Tumor Immune microenvironment profile

The mean density of CD8<sup>+</sup> cells infiltrating the tumor (number of CD8<sup>+</sup> TILs/mm<sup>2</sup>) was 259.1 CD8<sup>+</sup> cells/mm<sup>2</sup> (median=162.0 CD8<sup>+</sup> cells/mm<sup>2</sup>) in the plasmacytoid UC group. Similarly, we found a mean density of 261.0 CD8<sup>+</sup> cells/mm<sup>2</sup> (median 160.5 CD8<sup>+</sup> cells/mm<sup>2</sup>) in the control group (Figure 5). No significant difference was observed
between both groups (p=0.9). PD-L1 was expressed on tumor cells (TC) in 1
plasmacytoid UC (3%) and 9 controls (30%). PD-L1 expression on TC was significantly
lower in plasmacytoid UC compared to controls (p<0.05). By contrast, PD-L1 expression</li>
on immune cells (IC) was not statistically different between both cohorts (p=0.3) (Table
4). Figure 6 depicts CD8 expression in T cells and PD-L1 expression on TC and IC in
both conventional UC and plasmacytoid UC.

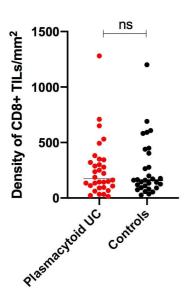

Fig 5. CD8+ TILs density in plasmacytoid UC and conventional high grade UC. Each dot represents one patient. *ns* : *non significant. color should be used for print single column fitting image* 

	Plasmacytoid UC	Controls	P value
Tumor cells			
- 0%	29	21	
- 1-≤5%	0	8	<0.05
- >5 %	1	1	
Immune cells			
- 0%	23	17	
- 1 - ≤5 %	8	10	0.3
- >5 %	1	3	

Table 4. PD-L1 expression in Tumors Cells (TC) and Immune Cells (IC) in plasmacytoid UC and conventional high grade UC.

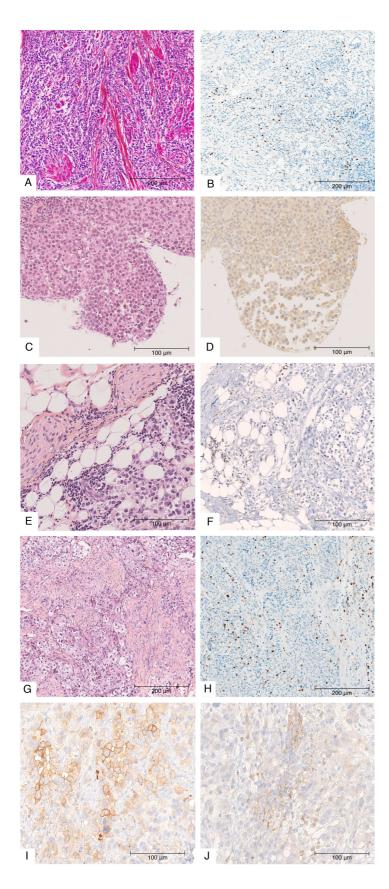

Fig. 6. CD8 and PD-L1 expression in plasmacytoid UC and conventional high grade UC. H&E images of plasmacytoid UC (A, ×100, C and E ×200) and a high grade conventional UC (E, ×200 and G, x 100). CD8 expression in T cells in a plasmacytoid UC (B, x100), and in a conventional UC (H, x 100). PD-L1 expression in TC in a plasmacytoid UC (D, x200) and in a conventional UC (I, x 200). PD-L1 expression in IC in a plasmacytoid UC (F, x200) and in a conventional UC (J, x 200). *color should be used for print, 1.5-column fitting image* 

387

#### 388 **4. Discussion**

389 In this study, we characterized the histopathological subtype and the tumor immune 390 microenvironment profile of plasmacytoid variant of UC. We compared a cohort of 391 plasmacytoid UC (n=32) and matched conventional UC cases (n=30) on the basis of 392 clinicopathological parameters. We found that plasmacytoid UC were characterized by a 393 luminal profile, and a complete loss of E-cadherin expression in 75% of the tumors. 394 Additionally, the density of tumor-infiltrating CD8<sup>+</sup> T-cells and the percentage of PD-L1 395 expression on immune cells were similar to controls with conventional UC. Our study 396 identifies new biological insights of plasmacytoid UC and suggests potential clinical 397 implications for immunotherapeutic strategies in this aggressive disease.

398 These findings are important at different levels. First, several groups have identified 399 muscle-invasive bladder cancer (MIBC) molecular subtypes based on gene expression 400 profile [10–17]. Molecular classifications of bladder cancer based on transcriptomic 401 profile have highlighted two main subtypes, which include the luminal and the basal 402 subtypes. Phenotypically, basal tumors express CK5/6 and FOXA1 and luminal tumors 403 express luminal markers such as GATA3 and cytokeratin CK20 [1,2]. The identification 404 of such markers eventually led to the development of an immunohistochemical 405 signature that segregates molecular subtypes with over 90% accuracy [21]. Based on

406 such markers, we found that plasmacytoid UC tend to belong to the luminal subgroup 407 with a high expression of luminal markers GATA3 and CK20 together with a low 408 expression of basal markers CK5/6 and p63. This finding is consistent with prior studies, 409 which showed a high expression of GATA3 and CK20 in plasmacytoid UC [22-25]. 410 Additionally, our study showed a significantly lower expression of basal markers as 411 compared to conventional UC, which reinforces the internal coherence of the luminal 412 profile of such tumors. Recent molecular studies have revealed molecular heterogeneity 413 among the luminal subtypes with potential clinical utility for predicting outcomes and 414 response to treatment [26]. Whether luminal-type bladder tumors may be more sensitive 415 or resistant to immunotherapy remain controversial [8,27,28].

416 The luminal subtype has been recently segregated into three different subgroups, which 417 include the luminal papillary, luminal non-specified, luminal unstable subtypes. Similarly 418 to our findings, bladder cancers with micropapillary and nested variant histologies have 419 been classified in the luminal subtype with aggressive clinical behavior [29-31]. Indeed, 420 bladder cancer with luminal molecular subtype and variant histologies are poor 421 responder to neoadjuvant chemotherapy [31,32]. Future research should focus on 422 discriminating aggressive variants among the luminal subtype to identify which 423 treatment is best for which subgroup [26]. We investigated HER2 protein expression 424 and *HER2* amplification in our cohort since HER2 alterations were higher in the luminal 425 groups compared to the basal groups in the TCGA cohort [33]. Micropapillary UC 426 variant which tends to belong to the luminal subtype showed a high frequency of HER2 427 alterations [34]. We showed that HER2 expression and amplification were higher in 428 plasmacytoid UC compared to controls, further supporting their affiliation to the luminal

subtype. Altogether, HER2 status could be also considered as a potential targetedtherapeutic strategy in some plasmacytoid UC cases.

431 Second, our study demonstrates that plasmacytoid UC had similar PD-L1 expression on 432 immune cells as compared to controls. Indeed, PD-L1 may co-opt checkpoint inhibitory 433 receptors to suppress effector T cell function [35]. Similarly to our findings, Reis et al. 434 reported that a proportion of plasmacytoid UC expressed PD-L1 protein, as assessed 435 by different antibodies, at different cutoff levels and methods of evaluation (tumor cells 436 and/or immune cells) [36]. Paradoxically, conventional high grade UC showed a 437 significantly higher number of PD-L1 tumor cells compared to plasmacytoid UC which 438 could be explained by the fact that distinct mechanisms regulate PD-L1 expression on 439 immune cells and tumor cells [37]. Although the role of PD-L1 as a biomarker of response to immune checkpoint blockade in UC remains controversial, this finding 440 suggests that anti-PD-1 or anti-PD-L1 monoclonal antibodies may be effective on 441 442 plasmacytoid UC. In addition, we found that the density of CD8<sup>+</sup> T-cells was similar 443 between plasmacytoid and conventional UC. A significant enrichment of stromal TILs in 444 T1 bladder tumors with variant histology (p = 0.01) has been identified in one of our 445 previous studies [38]. Overall, these data suggest that plasmacytoid UC are associated 446 with an increased adaptive immune response.

Besides these immune parameters, tumor mutation burden (TMB) has been recently proposed as a biomarker of response to immune checkpoint blockade (ICB), including plasmacytoid UC [3,36,39,40]. Together, these data suggest that plasmacytoid UC are solid tumors with similar T cell infiltration as compared to conventional UC, which suggest potential response to ICB. While the presence of a variant differentiation in

452 invasive UC is an exclusion criterion for most clinical trials testing ICB in invasive UC, 453 our results provide rationale to question the place of such therapeutic strategy in the 454 management of plasmacytoid UC. A recent study evaluated atezolizumab in locally 455 advanced/metastatic UC with renal insufficiency or UC with mixed variant histology and 456 showed a clinical benefit [41].

Third, our study revealed that a complete loss of E-cadherin expression occurred in 75% of plasmacytoid UC. Similarly, Al Ahmadie et al. identified a specific non sense mutation of *CDH1 (Cadherin 1)* gene in plasmacytoid UC, leading to E-cadherin protein expression loss, and an increased migratory capability [3]. This biological characteristic reinforces the crucial need to perform radical surgery under the strict principle of en bloc resection in order to secure negative perivesical soft tissue margin, and perivesical soft tissue surfaces to avoid local spreading of cancer cells [42,43].

This study has some limitations, which are inherent to its retrospective nature. The IHC panel used to define molecular subtype is not exhaustive and could be considered as a limiting parameter. Bladder cancer is often histologically and molecularly heterogeneous within a given patient, supporting that subtyping bladder cancer is complex and can be restricting [44]. The heterogeneity of basal and luminal marker expressions within conventional UC in our study illustrated this complexity.

#### 470 **5. Conclusion**

Overall, our data showed that plasmacytoid UC tend to belong to the luminal molecular
subgroup with aggressive clinical behavior. In our series, plasmacytoid UC harbored
similar CD8<sup>+</sup> T cells density and PD-L1 expression on immune cells as compared to

- 474 conventional UC. Together, these data suggest that patients with plasmacytoid UC may
- 475 benefit from immune checkpoint blockade similarly to conventional UC. This strategy is
- 476 currently investigated in in the ABACUS-02 trial (NCT04624399) in a neoadjuvant setting
- 477 prior to radical cystectomy.

### 478 **References**

- Humphrey PA, Moch H, Cubilla AL, Ulbright TM, Reuter VE. The 2016 WHO
   Classification of Tumours of the Urinary System and Male Genital Organs-Part B:
   Prostate and Bladder Tumours. Eur Urol. juill 2016;70(1):106-19.
- Dayyani F, Czerniak BA, Sircar K, Munsell MF, Millikan RE, Dinney CP, et al.
   Plasmacytoid Urothelial Carcinomas A Chemo-sensitive Cancer with Poor
   Prognosis, and Peritoneal Carcinomatosis. J Urol. mai 2013;189(5):1656-61.
- 485 3. Al-Ahmadie HA, Iyer G, Lee BH, Scott SN, Mehra R, Bagrodia A, et al. Frequent
  486 somatic CDH1 loss-of-function mutations in plasmacytoid variant bladder cancer.
  487 Nat Genet. avr 2016;48(4):356-8.
- 488
  488
  489
  489
  489
  489
  480
  480
  480
  480
  480
  480
  480
  480
  480
  480
  480
  480
  480
  480
  480
  480
  480
  480
  480
  480
  480
  480
  480
  480
  480
  480
  480
  480
  480
  480
  480
  480
  480
  480
  480
  480
  480
  480
  480
  480
  480
  480
  480
  480
  480
  480
  480
  480
  480
  480
  480
  480
  480
  480
  480
  480
  480
  480
  480
  480
  480
  480
  480
  480
  480
  480
  480
  480
  480
  480
  480
  480
  480
  480
  480
  480
  480
  480
  480
  480
  480
  480
  480
  480
  480
  480
  480
  480
  480
  480
  480
  480
  480
  480
  480
  480
  480
  480
  480
  480
  480
  480
  480
  480
  480
  480
  480
  480
  480
  480
  480
  480
  480
  480
  480
  480
  480
  480
  480
  480
  480
  480
  480
  480
  480
  480
  480
  480
  480
  480
  480
  480
  480
  480
  480
  480
  480
  480
  480
  480
  480
  480
  480
  480
  480
  480
  480
  480
  480
  480
  480
- 491 5. Fridman WH, Pagès F, Sautès-Fridman C, Galon J. The immune contexture in
  492 human tumours: impact on clinical outcome. Nat Rev Cancer. 15
  493 2012;12(4):298-306.
- 494 6. Topalian SL, Taube JM, Pardoll DM. Neoadjuvant checkpoint blockade for cancer
  495 immunotherapy. Science. 31 janv 2020;367(6477).
- 496 7. Witjes JA, Compérat E, Cowan NC, De Santis M, Gakis G, Lebret T, et al. EAU
  497 guidelines on muscle-invasive and metastatic bladder cancer: summary of the
  498 2013 guidelines. Eur Urol. avr 2014;65(4):778-92.
- Rouanne M, Bajorin DF, Hannan R, Galsky MD, Williams SB, Necchi A, et al.
   Rationale and Outcomes for Neoadjuvant Immunotherapy in Urothelial Carcinoma
   of the Bladder. Eur Urol Oncol. déc 2020;3(6):728-38.
- Wolff AC, Hammond MEH, Allison KH, Harvey BE, Mangu PB, Bartlett JMS, et al. Human Epidermal Growth Factor Receptor 2 Testing in Breast Cancer: American Society of Clinical Oncology/College of American Pathologists Clinical Practice Guideline Focused Update. Arch Pathol Lab Med. 2018;142(11):1364-82.

- 506 10. Choi W, Porten S, Kim S, Willis D, Plimack ER, Hoffman-Censits J, et al.
  507 Identification of distinct basal and luminal subtypes of muscle-invasive bladder
  508 cancer with different sensitivities to frontline chemotherapy. Cancer Cell. 10 févr
  509 2014;25(2):152-65.
- 510 11. Kamoun A, de Reyniès A, Allory Y, Sjödahl G, Robertson AG, Seiler R, et al. A
   511 Consensus Molecular Classification of Muscle-invasive Bladder Cancer. Eur Urol.
   512 avr 2020;77(4):420-33.
- 513 12. Sjödahl G, Lauss M, Lövgren K, Chebil G, Gudjonsson S, Veerla S, et al. A
  514 Molecular Taxonomy for Urothelial Carcinoma. Clin Cancer Res. 15 juin
  515 2012;18(12):3377-86.
- Mo Q, Nikolos F, Chen F, Tramel Z, Lee Y-C, Hayashi K, et al. Prognostic Power of a Tumor Differentiation Gene Signature for Bladder Urothelial Carcinomas. J Natl Cancer Inst. 01 2018;110(5):448-59.
- 14. Cancer 519 Genome Atlas Research Network. Comprehensive molecular 520 characterization of urothelial bladder carcinoma. Nature. 20 mars 521 2014;507(7492):315-22.
- 15. Rebouissou S, Bernard-Pierrot I, de Reyniès A, Lepage M-L, Krucker C,
  Chapeaublanc E, et al. EGFR as a potential therapeutic target for a subset of
  muscle-invasive bladder cancers presenting a basal-like phenotype. Sci Transl
  Med. 9 juill 2014;6(244):244ra91.
- Tan TZ, Rouanne M, Tan KT, Huang RY-J, Thiery J-P. Molecular Subtypes of
   Urothelial Bladder Cancer: Results from a Meta-cohort Analysis of 2411 Tumors.
   Eur Urol. 2019;75(3):423-32.
- 529 17. Hedegaard J, Lamy P, Nordentoft I, Algaba F, Høyer S, Ulhøi BP, et al.
  530 Comprehensive Transcriptional Analysis of Early-Stage Urothelial Carcinoma.
  531 Cancer Cell. 11 2016;30(1):27-42.
- 18. Wang C-C, Tsai Y-C, Jeng Y-M. Biological significance of GATA3, cytokeratin 20, cytokeratin 5/6 and p53 expression in muscle-invasive bladder cancer. PLoS ONE
  [Internet]. 30 août 2019 [cité 25 août 2020];14(8). Disponible sur: https://www.ncbi.nlm.nih.gov/pmc/articles/PMC6716637/
- 19. Warrick JI, Kaag M, Raman JD, Chan W, Tran T, Kunchala S, et al. FOXA1 and CK14 as markers of luminal and basal subtypes in histologic variants of bladder cancer and their associated conventional urothelial carcinoma. Virchows Arch Int J Pathol. sept 2017;471(3):337-45.
- 540 20. Dadhania V, Zhang M, Zhang L, Bondaruk J, Majewski T, Siefker-Radtke A, et al. 541 Meta-Analysis of the Luminal and Basal Subtypes of Bladder Cancer and the

- 542 Identification of Signature Immunohistochemical Markers for Clinical Use.
  543 EBioMedicine. 25 août 2016;12:105-17.
- 544 21. Dadhania V, Zhang M, Zhang L, Bondaruk J, Majewski T, Siefker-Radtke A, et al.
  545 Meta-Analysis of the Luminal and Basal Subtypes of Bladder Cancer and the
  546 Identification of Signature Immunohistochemical Markers for Clinical Use.
  547 EBioMedicine. oct 2016;12:105-17.
- 548 22. Perrino CM, Eble J, Kao C-S, Whaley RD, Cheng L, Idrees M, et al.
   549 Plasmacytoid/diffuse urothelial carcinoma: a single-institution immunohistochemical
   550 and molecular study of 69 patients. Hum Pathol. 2019;90:27-36.
- 551 23. Fox MD, Xiao L, Zhang M, Kamat AM, Siefker-Radtke A, Zhang L, et al.
   552 Plasmacytoid Urothelial Carcinoma of the Urinary Bladder: A Clinicopathologic and
   553 Immunohistochemical Analysis of 49 Cases. Am J Clin Pathol. 23 mars 2017;
- 24. Raspollini MR, Sardi I, Giunti L, Di Lollo S, Baroni G, Stomaci N, et al.
  Plasmacytoid urothelial carcinoma of the urinary bladder: clinicopathologic,
  immunohistochemical, ultrastructural, and molecular analysis of a case series.
  Hum Pathol. août 2011;42(8):1149-58.
- 558 25. Lopez-Beltran A, Requena MJ, Montironi R, Blanca A, Cheng L. Plasmacytoid 559 urothelial carcinoma of the bladder. Hum Pathol. juill 2009;40(7):1023-8.
- 560 26. de Jong JJ, Zwarthoff EC. Molecular and clinical heterogeneity within the luminal561 subtype. Nat Rev Urol. 2020;17(2):69-70.
- Rosenberg JE, Hoffman-Censits J, Powles T, van der Heijden MS, Balar AV,
  Necchi A, et al. Atezolizumab in patients with locally advanced and metastatic
  urothelial carcinoma who have progressed following treatment with platinum-based
  chemotherapy: a single-arm, multicentre, phase 2 trial. Lancet Lond Engl. 7 mai
  2016;387(10031):1909-20.
- Sharma P, Retz M, Siefker-Radtke A, Baron A, Necchi A, Bedke J, et al. Nivolumab
  in metastatic urothelial carcinoma after platinum therapy (CheckMate 275): a
  multicentre, single-arm, phase 2 trial. Lancet Oncol. mars 2017;18(3):312-22.
- 570 29. Guo CC, Dadhania V, Zhang L, Majewski T, Bondaruk J, Sykulski M, et al. Gene
   571 Expression Profile of the Clinically Aggressive Micropapillary Variant of Bladder
   572 Cancer. Eur Urol. 2016;70(4):611-20.
- 30. Weyerer V, Weisser R, Moskalev EA, Haller F, Stoehr R, Eckstein M, et al. Distinct
   genetic alterations and luminal molecular subtype in nested variant of urothelial
   carcinoma. Histopathology. déc 2019;75(6):865-75.

- Seiler R, Ashab HAD, Erho N, van Rhijn BWG, Winters B, Douglas J, et al. Impact
  of Molecular Subtypes in Muscle-invasive Bladder Cancer on Predicting Response
  and Survival after Neoadjuvant Chemotherapy. Eur Urol. 2017;72(4):544-54.
- 579 32. Vetterlein MW, Wankowicz SAM, Seisen T, Lander R, Löppenberg B, Chun FK-H,
  580 et al. Neoadjuvant chemotherapy prior to radical cystectomy for muscle-invasive
  581 bladder cancer with variant histology. Cancer. 15 nov 2017;123(22):4346-55.
- 582 33. Kiss B, Wyatt AW, Douglas J, Skuginna V, Mo F, Anderson S, et al. Her2
  583 alterations in muscle-invasive bladder cancer: Patient selection beyond protein
  584 expression for targeted therapy. Sci Rep. 16 févr 2017;7:42713.
- 34. Zinnall U, Weyerer V, Compérat E, Camparo P, Gaisa NT, Knuechel-Clarke R, et
   al. Micropapillary urothelial carcinoma: evaluation of HER2 status and
   immunohistochemical characterization of the molecular subtype. Hum Pathol.
   2018;80:55-64.
- Juneja VR, McGuire KA, Manguso RT, LaFleur MW, Collins N, Haining WN, et al.
   PD-L1 on tumor cells is sufficient for immune evasion in immunogenic tumors and inhibits CD8 T cell cytotoxicity. J Exp Med. 3 avr 2017;214(4):895-904.
- 36. Reis H, Serrette R, Posada J, Lu V, Chen Y, Gopalan A, et al. PD-L1 Expression in
  Urothelial Carcinoma with Predominant or Pure Variant Histology: Concordance
  Among Three Commonly Used and Commercially Available Antibodies. Am J Surg
  Pathol. juill 2019;43(7):920-7.
- Kowanetz M, Zou W, Gettinger SN, Koeppen H, Kockx M, Schmid P, et al.
  Differential regulation of PD-L1 expression by immune and tumor cells in NSCLC and the response to treatment with atezolizumab (anti-PD-L1). Proc Natl Acad Sci U S A. 23 oct 2018;115(43):E10119-26.
- 38. Rouanne M, Betari R, Radulescu C, Goubar A, Signolle N, Neuzillet Y, et al.
  Stromal lymphocyte infiltration is associated with tumour invasion depth but is not
  prognostic in high-grade T1 bladder cancer. Eur J Cancer Oxf Engl 1990. févr
  2019;108:111-9.
- 39. Balar AV, Galsky MD, Rosenberg JE, Powles T, Petrylak DP, Bellmunt J, et al.
  Atezolizumab as first-line treatment in cisplatin-ineligible patients with locally
  advanced and metastatic urothelial carcinoma: a single-arm, multicentre, phase 2
  trial. Lancet Lond Engl. 07 2017;389(10064):67-76.
- 40. Powles T, Durán I, van der Heijden MS, Loriot Y, Vogelzang NJ, De Giorgi U, et al.
  Atezolizumab versus chemotherapy in patients with platinum-treated locally
  advanced or metastatic urothelial carcinoma (IMvigor211): a multicentre, openlabel, phase 3 randomised controlled trial. Lancet Lond Engl. 24
  2018;391(10122):748-57.

- 41. Hoffman-Censits J, Pal S, Kaiser C, Ding B, Bellmunt J. Atezolizumab in patients
  with renal insufficiency and mixed variant histology: analyses from an expanded
  access program in platinum-treated locally advanced or metastatic urothelial
  carcinoma. J Immunother Cancer. juill 2020;8(2).
- 42. Kim DK, Kim JW, Ro JY, Lee HS, Park J-Y, Ahn HK, et al. Plasmacytoid Variant
  Urothelial Carcinoma of the Bladder: A Systematic Review and Meta-analysis of
  the Clinicopathological Features and Survival Outcomes. J Urol. 31 janv
  2020;101097JU0000000000794.
- 43. Ricardo-Gonzalez RR, Nguyen M, Gokden N, Sangoi AR, Presti JC Jr, McKenney
  JK. Plasmacytoid carcinoma of the bladder: a urothelial carcinoma variant with a
  predilection for intraperitoneal spread. J Urol. mars 2012;187(3):852-5.
- 44. Warrick JI, Sjödahl G, Kaag M, Raman JD, Merrill S, Shuman L, et al. Intratumoral
  Heterogeneity of Bladder Cancer by Molecular Subtypes and Histologic Variants.
  Eur Urol. janv 2019;75(1):18-22.

627