

Outcome and recanalization rate of tandem basilar artery occlusion treated by mechanical thrombectomy

Mahmoud Elhorany, Grégoire Boulouis, Wagih Ben Hassen, Sophie Crozier, Eimad Shotar, Nader-Antoine Sourour, Stephanie Lenck, Kevin Premat, Robert Fahed, Vincent Degos, et al.

▶ To cite this version:

Mahmoud Elhorany, Grégoire Boulouis, Wagih Ben Hassen, Sophie Crozier, Eimad Shotar, et al.. Outcome and recanalization rate of tandem basilar artery occlusion treated by mechanical thrombectomy. Journal de Neuroradiologie / Journal of Neuroradiology, 2020, 47, pp.404 - 409. 10.1016/j.neurad.2020.08.004. hal-03493468

HAL Id: hal-03493468 https://hal.science/hal-03493468

Submitted on 17 Oct 2022

HAL is a multi-disciplinary open access archive for the deposit and dissemination of scientific research documents, whether they are published or not. The documents may come from teaching and research institutions in France or abroad, or from public or private research centers.

L'archive ouverte pluridisciplinaire **HAL**, est destinée au dépôt et à la diffusion de documents scientifiques de niveau recherche, publiés ou non, émanant des établissements d'enseignement et de recherche français ou étrangers, des laboratoires publics ou privés.



Distributed under a Creative Commons Attribution - NonCommercial 4.0 International License

1 Original Article

2	Outcome and Recanalization Rate of Tandem Basilar Artery
3	Occlusion Treated by Mechanical Thrombectomy
4	
5	Mahmoud Elhorany ^{1,2,3,4} , Grégoire Boulouis ⁵ , Wagih Ben Hassen ⁵ , Sophie Crozier ⁶ , Eimad Shotar ³ ,
6	Nader-Antoine Sourour ³ , Stephanie Lenck ³ , Kevin Premat ^{1,3} , Robert Fahed ⁷ , Vincent Degos ^{1,2,8} ,
7	Ahmed Mohamed Elhfnawy ^{1,2,3,9} , Ossama Yassin Mansour ⁹ , El-Sayed Ali Tag El-din ⁴ , Wael Ahmed
8	Fadel ⁴ , Sonia Alamowitch ^{1,10} , Yves Samson ^{1,6} , Olivier Naggara ⁵ , Frédéric Clarençon ^{1,2,3} *
9	
10	¹ .Sorbonne University. Paris VI University. Paris. FRANCE
11	² .GRC-Biofast. Paris VI University. Paris. FRANCE
12	³ .Department of Neuroradiology. Pitié-Salpêtrière Hospital. Paris. FRANCE
13	⁴ .Department of Neurology. Faculty of Medicine. Tanta University. Egypt
14	⁵ .INSERM-U1266, Interventional Neuroradiology Department, Sainte-Anne Hospital, Paris V
15	University. Paris, FRANCE
16	⁶ .Department of Vascular Neurology. Pitié-Salpêtrière Hospital. Paris. FRANCE
17	⁷ .Department of Interventional Neuroradiology. Fondation A. de Rothschild. Paris. FRANCE
18	⁸ .Department of Anaesthesiology. Pitié-Salpêtrière Hospital. Paris. FRANCE
19	⁹ .Department of Neurology. Faculty of Medicine. Alexandria University. Egypt
20	¹⁰ .Department of Vascular Neurology. Saint-Antoine University Hospital. Paris. FRANCE
21	

22	Corresponding Author*
----	-----------------------

- 23 Full name: Frédéric Clarençon, MD, PhD,
- 24 Neuroradiology *Department*, Pitié-Salpêtrière Hospital, 47-83 Boulevard de l'Hôpital, Paris
- 25 75013, France.
- 26 *Tel:* + 33 1 42 16 35 99
- 27 Fax: + 33 1 42 16 35 44
- 28 E-mail: fredclare5@gmail.com
- 29 ORCID ID: https://orcid.org/0000-0002-6442-8239
- 30
- 31
- 32 Word Count of main text: 3900.
- 33 Word count of abstract: 247.
- 34 **Total number of tables and figures**: Tables:2, figures:2.
- 35 Total number of references: 23.
- 36
- 37 Short title
- 38 Thrombectomy in Tandem Basilar Artery Occlusion.
- 39
- 40 Key words
- 41 Basilar artery occlusion, tandem, vertebral artery occlusion, mechanical thrombectomy,
- 42 recanalization, outcome.

43 **Declarations**

44

- 45 Funding
- 46 This research received no specific grant from any funding agency in the public, commercial, or
- 47 not-for-profit sectors.

48 **Conflicts of interest/Competing interests**

- 49 Pr F. Clarençon reports conflict of interest with Medtronic, Guerbet, Balt Extrusion, Penumbra
- 50 (payment for readings), Codman Neurovascular and Microvention (core lab).
- 51 Dr N. Sourour is consultant for Medtronic, Balt Extrusion, Microvention.

52 **Ethical approval**

- 53 This study received the approval of our institutional review committee. The need for written
- 54 informed consent from patients has been removed for the retrospective analysis of data
- 55 routinely acquired by our ethics committee.

56 Availability of data and material

- 57 The data supporting the conclusion of this study are available upon appropriate request from the
- 58 corresponding author (F.C).

59 Author contributions

- 60 All the co-authors shared equally to prepare and accomplish this manuscript.
- Frederic Clarençon and Olivier Naggara supervised the work and critically reviewed themanuscript.
- 63 Acknowledgements
- 64 None

1	Original Article				
2	Outcome and Recanalization Rate of Tandem Basilar Artery				
3	Occlusion Treated by Mechanical Thrombectomy				
4					
5	Abstract				
6	Background				
7	Tandem basilar artery occlusions (tBAO) are defined as concomitant basilar artery and				
8	extracranial dominant vertebral artery occlusions. The prognosis of such tBAO treated by				
9	mechanical thrombectomy (MT) has been scantly reported.				
10					
11	The purpose of our study was to compare the safety and effectiveness of MT for patients with				
12	tBAO compared to those with non-tandem basilar artery occlusions (ntBAO).				
13					
14	Patients and Methods				
15	Retrospective analysis of a database of patients who underwent MT at two academic centres.				
16	All patients treated for BAO were retrieved. Patients with tBAO, defined as a concomitant				
17	BAO and extracranial vertebral artery (VA) occlusion or severe stenosis ≥70% (V1 or proximal				
18	V2 segment) were compared with patients with non-tandem BAO (ntBAO).				
19					
20	Results				
21	A total of 15 patients with tBAO and 74 patients with ntBAO were enrolled. Successful				

22 reperfusion (modified thrombolysis in cerebral infarction score \geq 2b) was obtained in 73.3%

versus 90.5% (OR=0.29, 95%CI: 0.07-1.15), good clinical outcome (3-months modified Rankin scale \leq 2) was reached by 26.7% versus 32.4% (OR=0.76; 95% CI: 0.24-2.63) and mortality at 3-months was 46.7% versus 31% (OR=1.94; 95%CI: 0.63-6) of patients with tBAO versus ntBAO, respectively. Two patients (13.3%) with tBAO and three (4%) with ntBAO had symptomatic intracranial haemorrhage (OR=3.64; 95% CI: 0.55-24).

28

29 **Conclusion**

30 Mechanical thrombectomy for patients with tandem basilar artery occlusion tends to be 31 associated with lower rates of successful reperfusion and good clinical outcome, and higher 32 rate of mortality. Larger multicentre studies are warranted to better precise the proper 33 selection and management of such patients.

34

35 Abbreviations and acronyms:

36

tBAO; tandem basilar artery occlusion, MT; mechanical thrombectomy, ntBAO; non-tandem
basilar artery occlusion, VA; vertebral artery, AIS; acute ischemic stroke, LVO; large vessel
occlusion, BA; basilar artery, NIHSS; National Institute of Health Stroke Scale, mRS; modified
Rankin scale, mTICI; modified thrombolysis in cerebral infarction score, BAO; basilar artery
occlusion, SICH; symptomatic intracranial haemorrhage, DSA; digital subtraction
angiography.

43

44

46 Introduction

47

48 Basilar artery occlusion (BAO) is estimated to account for 1% of all acute ischemic stroke (AIS) 49 and 5-10% of those with large intracranial vessel occlusions (LVO). BAO represents a severe subtype of AIS with high disability and mortality rate, up to 70%.[1] Since 2015, mechanical 50 51 thrombectomy (MT) has become standard of care for the management of anterior circulation 52 AIS with LVO.[2, 3] However, lesser evidence on the safety and effectiveness of MT regarding 53 acute vertebrobasilar artery occlusions exists.[4, 5] It is thought that the pathologic 54 mechanisms and outcomes of stroke in the posterior circulation could be different from those 55 in the anterior circulation due to anatomic differences between both systems.[6]

56

57 Tandem occlusions are defined as concomitant extracranial and intracranial occlusions in the 58 same vascular territory.[7, 8] Tandem BAOs (tBAOs) are hence defined as concomitant 59 vertebral artery (VA) and basilar artery (BA) occlusions.[9] The outcome of patients with 60 tBAOs has been scarcely described in the literature, mainly in short mono-centres 61 literature.[9-16]

62

We hypothesized that tBAO might harbour procedural difficulties that might carry different angiographic and clinical outcomes from those with non-tandem BAO (ntBAO). Hence, the aim of this work was to evaluate the reperfusion rate and clinical outcome of patients with tBAO treated with MT in comparison to patients who underwent MT for ntBAO.

67

68 **Patients and methods**

69

70 Study Design

Retrospective multicentre (2 centres) comparative study was conducted according to the
STROBE guidelines.[17]

- 73
- 74 Patient population

Prospectively filled databases of MT procedures for AIS due to LVO performed from 2010 to
2019 at two academic centres were retrospectively queried. The study was approved by the
institutional review board (IRB). The need for patients' informed consent for retrospective
analyses of records and imaging data was waived by our IRB.

79

80 Inclusion criteria

Among patients treated with MT for AIS with LVO, all patients treated for BAO were retrieved. Inclusion criteria were: acute neurologic symptoms attributable to BAO confirmed by vascular imaging, time interval of 24 hours or less from stroke symptoms' onset defined as the time the patient was last seen well, baseline National Institutes of Health Stroke Scale score (NIHSS) of 4 or higher, no intracranial haemorrhage detected at initial brain imaging.

86

The study patients were divided into two groups: tandem BAO (tBAO) including patients with
a concomitant BAO and extracranial vertebral artery (VA) occlusion or severe stenosis≥70%
(V1 or proximal V2 segment); and non-tandem BAO (ntBAO) including patients with isolated
BAO.

91

92 Evaluation Criteria

93 The primary end point was the rate of good clinical outcome defined as modified Rankin scale (mRS) ≤2 at 3-months. Secondary evaluation criteria included the rate of successful 94 95 reperfusion defined as modified thrombolysis in cerebral infarction score (mTICI) $\geq 2b$, 96 3-months' mortality rate and the rate of major procedure-related complications defined as follows: symptomatic intracranial haemorrhage (SICH) according to the trial of thrombolytic 97 therapy with intravenous alteplase in acute ischaemic stroke (ECASS II) study criteria 98 99 (responsible for a clinical worsening \geq 4 points on the NIHSS)[18], embolus to distal territory, 100 vascular perforation, symptomatic vessel dissection and groin puncture complication requiring blood transfusion or surgical repair. Minor procedure-related complications, 101 102 defined as asymptomatic vessel dissection during the procedure not requiring further 103 intervention and minor groin puncture complications not requiring blood transfusion or 104 surgical repair, were also assessed.

105

106 More detailed methodology in Supplemental material.

107

In patients with tandem occlusion, a retrograde approach was performed for MT that meant
 addressing firstly the intracranial occlusion followed by recanalization of the extracranial
 occlusion.[19]

111

The BA was most frequently accessed via the ipsilateral affected VA (the so-called "dirty-road" pathway). The proximal lesion was passed by the intermediate distal access catheter over the guidewire or the micro-guidewire and the microcatheter. Balloon angioplasty for the proximal lesion was performed if failure of passing the proximal lesion. Once the intracranial occlusion 116 was recanalized, the guiding catheter was pulled down under aspiration. Cervical stenting of 117 the proximal occlusion was then decided if a reduction of the intracranial flow was observed 118 on the control digital subtraction angiography (DSA). Alternatively, if access through the 119 affected VA was not possible, access via the contralateral VA (so-called "clean-road" pathway) 120 was then performed.

121

122 Statistical Analysis

123 Data analysis was performed using (IBM Corp. Released 2017. IBM SPSS Statistics for

124 Windows, Version 25.0. Armonk, NY: IBM Corp.) χ2 or Fisher's exact test was used to compare

125 frequencies, when appropriate. Comparison of means was performed using Student-t test or

126 Mann-Whitney test, depending on the data distribution and the tBAO was the reference.

127 Results were considered statistically significant when P value <0.05.

128 For outcome variables, unadjusted odds ratio (ORs) were calculated by using univariate

129 logistic regression models, including the type of BAO as independent variable.

130 **Results**

131

132 We retrieved 106 patients with posterior circulation ischemic stroke who underwent MT in 133 the two hospitals in the period 2010-2019. Basilar artery LVO was present in 89 patients, with 134 tandem BAO being detected in 15 patients (Fig. 1). 135 136 The median initial NIHSS at admission was 22 (IQR: 9-40) versus 21 (IQR: 9-37; p=0.77), the 137 mean age was 62.4±12.2 versus 64.8±17.8 years (p=0.62); and 73.3% versus 58% of patients 138 were male in the tBAO and ntBAO groups, respectively. 139 140 Atrial fibrillation was more prevalent in the ntBAO patients (p=0.03). Stroke etiology was 141 different across groups with "large artery atherosclerosis" found to be more prevalent in the 142 tBAO patients and "cardioembolism" more prevalent in the ntBAO (p< 0.01). 143 144 The median DWI-pc-ASPECTS of the tBAO patients (5 [IQR: 3-6]) tended to be lower than that 145 of the ntBAO group (6 [IQR: 4-8]; p=0.08). 146 147 There was no difference in the rate of IVT administration between the two groups (46.7% vs 148 38.8%; p=0.57 in the tBAO and ntBAO patients, respectively). Nine (60%) and 38 (51.4%) 149 patients in the tBAO and the ntBAO groups underwent the procedure under general 150 anaesthesia (p=0.58), respectively. 151

152 The median procedural time was significantly longer in the tBAO patients 102 minutes than153 in the ntBAO patients 48 minutes (p=0.04).

154 Eleven out of the 15 patients with tBAO (73.3%) were treated through the affected VA ("dirty-155 road-pathway"). Balloon angioplasty was performed in 4 patients (26.7%) to treat the 156 affected VA. Occlusion with coils of the affected VA through the contralateral VA was 157 performed in one patient (7%) after having performed the thrombectomy procedure via the 158 non-occluded VA ("clean-road-pathway"), to avoid delayed embolic showers. Furthermore, 159 one patient with tBAO (7%) underwent direct percutaneous puncture of the third segment of 160 the occluded VA due to failure of repeated ante and retrograde navigation through femoral 161 then radial punctures. The patient had final good recanalization of mTICI 3 without 162 complications at the puncture site.

163

No stent was implanted at the acute phase in the cervical VA harboring the occlusion. In one patient (6%), a stent deployment was performed to treat the VA residual stenosis six months after the MT, after stabilization of the patient's condition. Moreover, balloon angioplasty was performed in one patient to manage underlying BA stenosis, while rescue stents were deployed in other three patients.

169

170 The baseline demographic and procedural parameters are summarized in **Table 1**.

171 Angiographic and clinical outcomes are summarized in Table 2.

172

Successful reperfusion (mTICl≥2b) was obtained in 73.3% tBAO versus 90.5% ntBAO (OR=0.29;
95% CI: 0.07-1.15) cases, respectively. Good clinical outcome (mRS≤2 at 3-months) was
reached by 26.7% tBAO patients versus 32.4% ntBAO patients (OR=0.76; 95% CI: 0.24-2.63).
Mortality at 3-months was 46.7% in tBAO group versus 31% ntBAO group (OR=1.94; 95% CI: 0.63-6).

178 As major complications, SICH occurred in two patients (13.3%) with tBAO and three patients 179 (4%) with ntBAO (OR=3.64; 95% CI: 0.55-24). In ntBAO, one patient had distal embolization, 180 and another patient had vessel perforation with distal embolization. 181 As minor complications, two patients (13.3%) of the tBAO group had iatrogenic minimal 182 dissection of the extracranial segment of the vertebral artery during the procedure that did 183 not affect the blood flow and did not require further management. One of them occurred in 184 the occluded vertebral artery, during the recanalization attempt and the other occurred in 185 the patent vertebral artery during the treatment through it, as it was impossible to cross the

186

occluded one.

187 **Discussion**

188

The safety and effectiveness of MT in patients with tBAO is still poorly known.[9] Despite absence of significant difference between both groups, patients with tBAO treated with MT tend to have less favorable clinical and angiographic outcomes, with higher mortality rate than those with ntBAO.

193

The overall reperfusion rate (87.6%), favorable clinical in term of mRS ≤ 2 (31.5%) and mortality (33.7%) observed in our study were comparable to those reported by meta-analysis on MT in BAO (81%), (42%) and (30%); respectively.[4]

197

198 Endovascular management of tandem occlusions in the posterior circulation is scarcely 199 described in the literature.[9-16] There are two comparative studies that had investigated 200 tBAO [12, 13] in comparison with other underlying pathomechanisms of BAO, including 28 201 and 15 patients with tBAOs, respectively. Notably, the series with the larger number of 202 patients [12] included only Asian patients, who are more prone to develop intracranial arterial 203 stenosis.[20] Moreover, Chang et al and Siebert et al [15, 16], compared the outcome of BAO 204 with and without steno-occlusive lesions, including 13 and 12 patients with VA's V1 steno-205 occlusion, respectively, considered to be tBAO. By contrary, Xing et al.[14] classified the 206 tandem occlusive lesions to basilo-basilar type if a concomitant proximal and distal BAO was 207 present; and vertebro-basilar type in case of concomitant occlusion of BA and VA regardless 208 the affected VA segment.

209

In our study, we chose to define tBAO as occlusion of the dominant VA associated with BAO,
contrary to previous studies, [12, 13] in which non-dominant VA occlusions were also included
in the tBAO group. Indeed, we think that this definition is more meaningful since occlusion of
the non-dominant VA along with the BAO has no additional influence on the blood flow within
the vertebrobasilar system and exert no more challenges to recanalize the occluded BA.
Moreover, we considered that tandem BAO occlusion should involve the extracranial VA (V1

or proximal V2) in parallel to the definition applied to the anterior circulation.[7]

We think that repeated attempts to engage the proximal VA by the guiding catheter with multiple buckling back into the aorta is more challenging than crossing occluded or stenosed V3 or V4 segments to reach the occluded BA.

220

Interestingly, the overall successful reperfusion rate in tBAO patients of our study (73.3%) was comparable with the one reported by Poppe et al [8] and Labeyrie et al [21] studying tandem occlusions of the anterior circulation AIS (72.2% & 79%, respectively). However, the overall favorable clinical outcome in tBAO patients in our study in term of mRS ≤2 (26.7%) and mortality (46.7%) were less favorable than those shown by Poppe et al [8]: 63.3% and 9.1%; and Labeyrie et al [21]: 54% and 21%, respectively.

Less favorable clinical outcome despite comparable successful reperfusion rate with those having anterior circulation tandem occlusions might be explained by the phenomenon of futile recanalization (defined as mRS 3-6 despite complete recanalization). [16, 22] Meinel et al [23] found that futile recanalization was more frequent in BAO and might be predicted by age, stroke severity, maneuver count and intracranial stenting.

232

Baik et al [12] showed comparable reperfusion rates between the different groups, but a worse clinical outcome in patients with tBAO compared to ntBAO from embolic origin. On the contrary, Piechowiak et al [13] did not find any significant difference in terms of clinical outcome and reperfusion rates between the different subgroups.

237

However, the clinical outcome in our tandem group (26.7%) is comparable with that of
Baik et al (28%) [12] and less favorable than that showed by Piechowiak et al (53%)[13].
Moreover, our study showed higher mortality rate in patients with tBAO (46.7%) than those
of Baik et al (25%) [12] and Piechowiak et al (20%)[13].

242

To the best of our knowledge, there is no consensus regarding the better access to recanalize tBAO, through the occluded or the non-occluded VA. In line with previous series [9-11, 13, 14], we crossed the occluded VA in 73.3 % of the cases and did not report any major complications related to navigation through the occluded VA, except for minimal dissections that did not affect the blood flow and did not require further intervention in three patients.

248

By the contrary, Baik et al [12] performed 12 of out 28 MT (43%) in patients with tBAO through the contralateral "clean road". The authors hypothesized that the patent "clean road" seems to be easier and faster; however, the incidence of recurrent stroke from the non-recanalized affected VA may be increased.

253

254

255

256

257 Limitations

258 Our study has several limitations. Firstly, the study design was retrospective in fashion, which 259 favors biases. Secondly, the choice of the techniques and devices was left at the discretion of 260 the operator. This heterogeneity may bring additional biases. Moreover, patients with tBAO 261 tended to have lower DWI-pc-ASPECTS than those with ntBAO; which indeed considered 262 having a confounding effect on the clinical outcome bringing additional bias when comparing 263 both groups. Finally, our work included a limited number of patients, which may hamper the 264 statistical power of our study. This could be explained by the fact that tBAOs are rare; they indeed represented only 17% of the whole database of MT for BAO at the two institutions. 265 266

267

269 Summary and Conclusion

270 Mechanical thrombectomy for patients with tandem basilar artery occlusion tends to be 271 associated with lower rates of successful reperfusion and good clinical outcomes, and higher 272 rate of mortality. Nevertheless, further investigations with larger multi-centre series are 273 warranted to confirm our results and pose proper selective criteria for the management of 274 such patients.

275 **References**

1. Mattle HP, Arnold M, Lindsberg PJ, Schonewille WJ, Schroth G. Basilar artery occlusion. The
Lancet Neurology. 2011;10(11):1002-14. doi:10.1016/s1474-4422(11)70229-0.

278

2. Goyal M, Menon BK, van Zwam WH, Dippel DW, Mitchell PJ, Demchuk AM et al.
Endovascular thrombectomy after large-vessel ischaemic stroke: a meta-analysis of individual
patient data from five randomised trials. Lancet (London, England). 2016;387(10029):172331. doi:10.1016/s0140-6736(16)00163-x.

283

3. Barral M, Lassalle L, Dargazanli C, Mazighi M, Redjem H, Blanc R et al. Predictors of
favorable outcome after mechanical thrombectomy for anterior circulation acute ischemic
stroke in octogenarians. Journal of neuroradiology = Journal de neuroradiologie.
2018;45(4):211-6. doi:10.1016/j.neurad.2018.01.055.

288

4. Gory B, Eldesouky I, Sivan-Hoffmann R, Rabilloud M, Ong E, Riva R et al. Outcomes of stent
retriever thrombectomy in basilar artery occlusion: an observational study and systematic
review. Journal of neurology, neurosurgery, and psychiatry. 2016;87(5):520-5.
doi:10.1136/jnnp-2014-310250.

293

5. Liu X, Dai Q, Ye R, Zi W, Liu Y, Wang H et al. Endovascular treatment versus standard medical
treatment for vertebrobasilar artery occlusion (BEST): an open-label, randomised controlled
trial. The Lancet Neurology. 2020;19(2):115-22. doi:10.1016/s1474-4422(19)30395-3.

- 6. Caplan L, Chung CS, Wityk R, Glass T, Tapia J, Pazdera L et al. New England medical center
 posterior circulation stroke registry: I. Methods, data base, distribution of brain lesions, stroke
 mechanisms, and outcomes. Journal of clinical neurology. 2005;1(1):14-30.
 doi:10.3988/jcn.2005.1.1.14.
- 302

303 7. Wilson MP, Murad MH, Krings T, Pereira VM, O'Kelly C, Rempel J et al. Management of
304 tandem occlusions in acute ischemic stroke - intracranial versus extracranial first and
305 extracranial stenting versus angioplasty alone: a systematic review and meta-analysis. Journal
306 of neurointerventional surgery. 2018;10(8):721-8. doi:10.1136/neurintsurg-2017-013707.
307

8. Poppe AY, Jacquin G, Stapf C, Daneault N, Deschaintre Y, Gioia LC et al. A randomized pilot
study of patients with tandem carotid lesions undergoing thrombectomy. Journal of
neuroradiology = Journal de neuroradiologie. 2019. doi:10.1016/j.neurad.2019.08.003.

311

312 9. Cohen JE, Leker RR, Gomori JM, Eichel R, Rajz G, Moscovici S et al. Emergent 313 revascularization of acute tandem vertebrobasilar occlusions: endovascular approaches and 314 technical considerations—confirming the role of vertebral artery ostium stenosis as a cause 315 of vertebrobasilar stroke. Journal of Clinical Neuroscience. 2016;34:70-6. 316 doi:10.1016/j.jocn.2016.05.005.

317

10. Ecker RD, Tsujiura CA, Baker CB, Cushing D. Endovascular reconstruction of vertebral
artery occlusion prior to basilar thrombectomy in a series of six patients presenting with acute
symptomatic basilar thrombosis. Journal of neurointerventional surgery. 2014;6(5):379-83.
doi:10.1136/neurintsurg-2013-010719.

11. Yang H, Ma N, Zhang S, Huo X, Gao F, Sun X et al. Endovascular revascularisation of acute
tandem vertebrobasilar artery occlusion: seven case series with literature reviews. Stroke and
vascular neurology. 2018;3(1):17-21. doi:10.1136/svn-2017-000125.

325

326 12. Baik SH, Park HJ, Kim J-H, Jang CK, Kim BM, Kim DJ. Mechanical thrombectomy in subtypes
327 of basilar artery occlusion: relationship to recanalization rate and clinical outcome. Radiology.
328 2019;291(3):730-7. doi:10.1148/radiol.2019181924.

329

13. Piechowiak EI, Kaesmacher J, Zibold F, Dobrocky T, Mosimann PJ, Jung S et al.
Endovascular treatment of tandem occlusions in vertebrobasilar stroke: technical aspects and
outcome compared with isolated basilar artery occlusion. Journal of neurointerventional
surgery. 2019:neurintsurg-2019-014825. doi:10.1136/neurintsurg-2019-014825.

334

14. Xing PF, Zhang YW, Li ZF, Zhang L, Shen HJ, Zhang YX et al. The "distal-to-proximal" strategy
for the treatment of posterior circulation tandem occlusions: a single-centre experience.
Neuroradiology. 2020. doi:10.1007/s00234-020-02412-0.

338

15. Siebert E, Bohner G, Zweynert S, Maus V, Mpotsaris A, Liebig T et al. Revascularization
Techniques for Acute Basilar Artery Occlusion : Technical Considerations and Outcome in the
Setting of Severe Posterior Circulation Steno-Occlusive Disease. Clinical neuroradiology.
2019;29(3):435-43. doi:10.1007/s00062-018-0683-3.

343

16. Chang JY, Jung S, Jung C, Bae HJ, Kwon O, Han MK. Dominant vertebral artery status and
functional outcome after endovascular therapy of symptomatic basilar artery occlusion.
Journal of neuroradiology = Journal de neuroradiologie. 2017;44(2):151-7.
doi:10.1016/j.neurad.2016.12.001.

348

349 17. Vandenbroucke JP, von Elm E, Altman DG, Gotzsche PC, Mulrow CD, Pocock SJ et al.
350 Strengthening the Reporting of Observational Studies in Epidemiology (STROBE): explanation
and elaboration. International journal of surgery (London, England). 2014;12(12):1500-24.
352 doi:10.1016/j.ijsu.2014.07.014.

353

18. Hacke W, Kaste M, Fieschi C, von Kummer R, Davalos A, Meier D et al. Randomised doubleblind placebo-controlled trial of thrombolytic therapy with intravenous alteplase in acute
ischaemic stroke (ECASS II). Second European-Australasian Acute Stroke Study Investigators.
Lancet (London, England). 1998;352(9136):1245-51. doi:10.1016/s0140-6736(98)08020-9.

358

19. Maus V, Borggrefe J, Behme D, Kabbasch C, Abdullayev N, Barnikol UB et al. Order of
Treatment Matters in Ischemic Stroke: Mechanical Thrombectomy First, Then Carotid Artery
Stenting for Tandem Lesions of the Anterior Circulation. Cerebrovascular diseases (Basel,
Switzerland). 2018;46(1-2):59-65. doi:10.1159/000492158.

363

20. Kang D-H, Yoon W. Current Opinion on Endovascular Therapy for Emergent Large Vessel
Occlusion Due to Underlying Intracranial Atherosclerotic Stenosis. Korean journal of
radiology. 2019;20(5):739-48. doi:10.3348/kjr.2018.0809.

21. Labeyrie MA, Ducroux C, Civelli V, Reiner P, Cognat E, Aymard A et al. Endovascular
management of extracranial occlusions at the hyperacute phase of stroke with tandem
occlusions. Journal of neuroradiology = Journal de neuroradiologie. 2018;45(3):196-201.
doi:10.1016/j.neurad.2017.10.003.

22. Hassan AE, Chaudhry SA, Miley JT, Khatri R, Hassan SA, Suri MF et al. Microcatheter to
recanalization (procedure time) predicts outcomes in endovascular treatment in patients with
acute ischemic stroke: when do we stop? AJNR American journal of neuroradiology.
2013;34(2):354-9. doi:10.3174/ajnr.A3202.

378 23. Meinel TR, Kaesmacher J, Chaloulos-Iakovidis P, Panos L, Mordasini P, Mosimann PJ et al.
379 Mechanical thrombectomy for basilar artery occlusion: efficacy, outcomes, and futile
380 recanalization in comparison with the anterior circulation. 2019;11(12):1174-80.
381 doi:10.1136/neurintsurg-2018-014516.

400 Figure legends

Figure.1 Study flowchart

402 Figure.2 A 54-year-old female patient who presented with acute drowsiness and mental403 change.

(A) Left subclavian artery digital subtraction angiography (DSA) in postero-anterior (PA) projection showing an occlusion of the origin of the dominant left vertebral artery (VA) (short thick black arrow). (B) Left subclavian artery DSA in PA projection after two balloon angioplasties with the Gateway balloon (Boston scientific), showing a satisfactory reopening of the left VA (short thick white arrow). (C) Left VA PA angiogram obtained after the balloon angioplasty confirms the occlusion of the mid-basilar artery (BA) (long thin white arrow). (D) PA angiogram of left VA showing the final reperfusion of the BA with mTICI-2b after 4 thrombo-aspiration maneuvers (long thin black arrow).

422 Tables

423

424 Table.1 Patients' baseline demographics and procedural parameters.

Parameter	Overall Population (n=89)	tBAO Group; (n=15)	ntBAO Group; (n=74)	P Value	
Median initial NIHSS (IQR)	20(9-39)	22(9-40)	21(9-37)	0.77	
Age (±SD)	64.4 (17)	62.4 (12.2)	64.8 (17.8)	0.62	
Sex males (%)	54(60.7)	11(73.3)	43(58)	0.39	
Vascular risk factors					
HTN (%)	48(53.9)	8(53.3)	40(54)	1.00	
DM (%)	20(22.5)	2(13.3)	18(24.3)	0.5	
AF (%)	28(31.5)	1(6.7)	27(36.5)	0.03*	
IHD (%)	18(20.2)	4(26.7)	14(18.9)	0.49	
Smoker (%)	24(27)	5(33.3)	19(27.7)	0.54	
Dyslipidemia (%)	37(41.6)	6(40)	31(41.9)	1.00	
TOAST criteria					
(Large artery atherosclerosis) (%)	34(38.2)	13(86.7)	21(8.4)		
(Cardioembolism) (%)	31(34.8)	1(6.7)	30(40.5)	< 0.01*	
dissection/other (%)	5(5.6)	1(6.7)	4(5.4)		
undetermined etiology (%)	19(21.3)	0(0)	19(25.7)		
Median DWI-pc- ASPECTS(IQR)	6(4-8)	5(3-6)	6(4-8)	0.08	
Basilar artery occlud					
Proximal (%)	28(31.5)	5(33.3)	23(31)	0.4	
Mid-basilar (%)	24(27)	7(46.7)	17(23)	0.1	
Distal (%)	37(41.6)	3(20)	34(45.9)		
Posterior communic		4/26 7)	22/24)		
Absent	27(30.3)	4(26.7)	23(31)		
Unilateral presence	16(18)	1(6.7)	15(20.3)	0.34	
Bilateral presence	46(51.7)	10(66.7)	36 (48.6)		
IVT (%)	35(39.3)	7(46.7)	28(37.8)	0.57	
Patients underwent GA (%)	47(52.8)	9(60)	38(51.4)	0.58	

Median delays: min (IQR)						
Symptoms' onset		146		• -		
to imaging	179(131-265)	(55-228)	186(138-270)	0.1		
Symptoms' onset						
to arterial	278(220-382)	222	293(226-390)	0.09		
		(170-331)				
puncture						
December 11	(5/24,442)	102	40(20,402)	0.04*		
Procedural time	65(21-112)	(54-148)	48(20-103)	0.04*		
Symptoms' onset		338				
to reperfusion	360(285-450)	(270-385)	364(285-464)	0.29		

tBAO; tandem basilar artery occlusion, ntBAO; non-tandem basilar artery occlusion, SD; indicates standard deviation, IQR; indicates interquartile range; NIHSS; National Institutes of Health Stroke Score, HTN; hypertension, DM; diabetes mellitus, AF; atrial fibrillation, IHD; ischemic heart disease, **TOAST**; Trial of Org 10172 in Acute Stroke Treatment, **IVT**; intravenous thrombolysis, GA; general anaesthesia, DWI-pc-ASPECTS; Diffusion weighted imagingposterior circulation-Alberta stroke program early CT score, * indicates P<0.05.

Table 2. Angiographic and clinical outcomes.

Parameter	Overall Population (n=89)	tBAO Group; (n=15)	ntBAO Group; (n=74)	Unadjusted OR (95%Cl)
Successful reperfusion (%)	78(87.6)	11(73.3)	67(90.5)	0.29(0.07-1.15)
mRS of 0–2 at 3 months (%)	28(31.5)	4(26.7)	24(32.4)	0.76(0.24-2.63)
Mortality at 3 months (%)	30(33.7)	7(46.7)	23(31)	1.94(0.63-6)
SICH (%)	5(5.6)	2(13.3)	3(4)	3.64(0.55-24)

tBAO; non-tandem basilar artery occlusion, **ntBAO**; non-tandem basilar artery occlusion, **OR**;

442 indicates odds ratio, **95%CI**; confidence interval; **mRS**; modified Rankin Scale, **SICH**;

443 symptomatic intracranial haemorrhage, **NA**; not applicable, *When P<0.05.

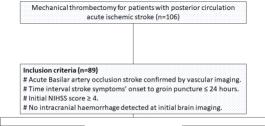

Group 1 (n=15) Tandem Basilar artery occlusion Concurrent Basilar artery and extracranial dominant vertebral artery occlusion

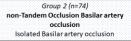

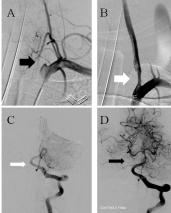

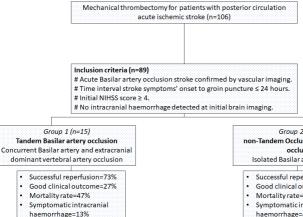

٠

.

٠

٠

Group 2 (n=74) non-Tandem Occlusion Basilar artery occlusion Isolated Basilar artery occlusion

- Successful reperfusion=91%
- Good clinical outcome=32%
- Mortality rate=31%
- Symptomatic intracranial haemorrhage=4%