



## **Focal adenomyosis of the outer myometrium and deep infiltrating endometriosis severity**

Louis Marcellin, Pietro Santulli, Mathilde Bourdon, Chloe Maignien, Laetitia Campin, Marie-Christine Lafay-Pillet, Anne-Elodie Millischer, Corinne Bordonne, Bruno Borghese, Bertrand Dousset, et al.

### **► To cite this version:**

Louis Marcellin, Pietro Santulli, Mathilde Bourdon, Chloe Maignien, Laetitia Campin, et al.. Focal adenomyosis of the outer myometrium and deep infiltrating endometriosis severity. *Fertility and Sterility*, 2020, 114, pp.818 - 827. <10.1016/j.fertnstert.2020.05.003>. <hal-03492855>

**HAL Id: hal-03492855**

**<https://hal.science/hal-03492855v1>**

Submitted on 17 Oct 2022

**HAL** is a multi-disciplinary open access archive for the deposit and dissemination of scientific research documents, whether they are published or not. The documents may come from teaching and research institutions in France or abroad, or from public or private research centers.

L'archive ouverte pluridisciplinaire **HAL**, est destinée au dépôt et à la diffusion de documents scientifiques de niveau recherche, publiés ou non, émanant des établissements d'enseignement et de recherche français ou étrangers, des laboratoires publics ou privés.



Distributed under a Creative Commons CC BY-NC 4.0 - Attribution - Non-commercial use - International License

1   **Essential Title Page Information**

2   **Running title: Focal adenomyosis and endometriosis**

3  
4   **Title: Focal adenomyosis in the outer myometrium and deep infiltrating endometriosis**  
5   **severity**

6  
7  
8   **Author names and affiliations**

9  
10   **Louis MARCELLIN M.D., Ph.D.** <sup>1a,2,3\*</sup>  
11   **Pietro SANTULLI M.D., Ph.D.** <sup>1a,2,3</sup>  
12   **Mathilde BOURDON M.D.** <sup>1a,3</sup>  
13   **Chloe MAIGNIEN M.D.** <sup>1a,3</sup>  
14   **Laetitia CAMPIN M.D.** <sup>1a</sup>  
15   **Marie-Christine LAFAY-PILLET M.D., Ph.D.** <sup>1a</sup>  
16   **Anne-Elodie MILLISCHER M.D.** <sup>4</sup>  
17   **Corinne BORDONNE M.D.** <sup>1b</sup>  
18   **Bruno BORGHESE M.D., Ph.D.** <sup>1a,2</sup>  
19   **Bertrand DOUSSET M.D., Ph.D.** <sup>5</sup>  
20   **Charles CHAPRON M.D.** <sup>1a,2,3</sup>

21  
22   <sup>1</sup> Université Paris Descartes, Sorbonne Paris Cité, Faculté de Médecine, Assistance Publique – Hôpitaux de Paris (AP-  
23   HP), Hôpital Universitaire Paris Centre (HUPC), Centre Hospitalier Universitaire (CHU) Cochin, Paris France : a  
24   Department of Gynecology Obstetrics II and Reproductive Medicine (*Professor Chapron*); b : Department of radiology  
25   (*Professor Dion*).

26  
27   <sup>2</sup> Department “Development, Reproduction and Cancer”, Institut Cochin, INSERM U1016 (*Doctor Vaiman*), Université  
28   Paris Descartes, Sorbonne Paris Cité, Paris, France.

29  
30   <sup>3</sup> Department “Development, Reproduction and Cancer”, Institut Cochin, INSERM U1016 (*Professor Batteux*), Université  
31   Paris Descartes, Sorbonne Paris Cité, Paris, France.

32  
33   <sup>4</sup> Centre de Radiologie Bachaumont, IMPC, Paris, France.

34  
35   <sup>5</sup> Université Paris Descartes, Sorbonne Paris Cité, Paris, France Service de Chirurgie Digestive Hépatobiliaire et  
36   Endocrinienne, Assistance, Publique-Hôpitaux de Paris (AP-HP), Centre Hospitalier Universitaire (CHU) Cochin,  
37   Hôpital Universitaire, Paris Centre (HUPC), Paris, France

38  
39   **Corresponding author**

40   \* Correspondence should be addressed to Doctor Louis Marcellin

41  
42   **Present/permanent address**

43   Service de Chirurgie Gynécologie Obstétrique II et Médecine de la Reproduction, Bâtiment Port  
44   Royal, CHU Cochin, 53 avenue de l’Observatoire, 75679 Paris 14, France. Tel: +33-1-58-41-36-69;  
45   Fax: +33-1-58-41-36-68; Email: louis.marcellin@aphp.fr

46  
47   Authors have nothing to disclose

48  
49

50

51    **CAPSULE**

52    The fact that focal adenomyosis is a marker for greater severity of deep infiltrating endometriosis is  
53    of prime importance because it impacts the management strategy.

54 **ABSTRACT**

55 **Objective:** To determine whether the presence of focal adenomyosis of the outer myometrium  
56 (FAOM) at preoperative magnetic resonance imaging is associated with the severity of deep  
57 infiltrating endometriosis.

58 **Design:** An observational cross-sectional study involving 255 symptomatic deep infiltrating  
59 endometriosis patients. Comparisons were performed according to the presence of FAOM.

60 **Setting:** A French university hospital

61 **Patients:** Women with a preoperative magnetic resonance imaging and complete surgical exeresis  
62 of endometriotic lesions with histologically documented deep infiltrating endometriosis.

63 **Intervention(s):** Surgical management for deep infiltrating endometriosis.

64 **Main outcomes and measures:** The presence of multiple deep infiltrating endometriosis lesions,  
65 the mean number and location of deep infiltrating endometriosis lesions, and the mean total revised  
66 American Society for Reproductive Medicine scores.

67 **Results:** The prevalence of FAOM at the preoperative magnetic resonance imaging in the 255 deep  
68 infiltrating endometriosis patients was 56.5%. The mean number of deep infiltrating endometriosis  
69 lesions was significantly higher in the FAOM (+) group compared to the FAOM (-) group ( $3.5 \pm$   
70  $2.1$  vs.  $2.2 \pm 1.5$ ,  $p < 0.01$ ). The mean total revised American Society for Reproductive Medicine  
71 score was higher in case of FOAM coexisting with deep infiltrating endometriosis. After adjusting  
72 for confounding factors, the presence of FAOM was significantly associated with multiple deep  
73 lesions (aOR = 2.5, 95% CI [1.3 to 5.0]).

74 **CONCLUSION:** FAOM was significantly associated with greater deep infiltrating endometriosis  
75 severity. This needs to be integrated into the management strategy. Furthermore, a pathogenic link  
76 between deep infiltrating endometriosis and FAOM cannot be excluded.

77  
78 **KEYWORDS:** Diffuse adenomyosis, focal adenomyosis, deep infiltrating endometriosis, magnetic  
79 resonance imaging, complete surgery

80

81

## 82 INTRODUCTION

83         Adenomyosis and endometriosis are benign gynecological conditions that typically cause pain  
84 and/or infertility (1, 2), thereby exerting a negative impact on the patients' quality of life (3).  
85 Adenomyosis is a heterogeneous disease that manifests as different forms: diffuse adenomyosis,  
86 focal adenomyosis of the outer myometrium (FAOM), and cystic adenomyoma (4, 5). However, the  
87 focal form is not necessarily and exclusively of the outer myometrium. Indeed, the pathogenesis of  
88 focal adenomyosis not associated with endometriosis and the pathogenesis of FAOM associated  
89 with endometriosis may differ. (5) Endometriosis is also a heterogeneous disease, with three  
90 phenotypes: superficial peritoneal endometriosis (SUP), ovarian endometrioma (OMA), and deep  
91 infiltrating endometriosis (DIE) (6). Various endometriosis classifications are available such as the  
92 revised American Society for Reproductive Medicine (rASRM) score and the Enzian classification  
93 (7, 8).

94 Endometriosis and adenomyosis are defined by the presence of endometrial tissue outside the  
95 uterine cavity (9) and within the myometrium (10), respectively. Although the pathogenesis of  
96 endometriosis and adenomyosis are controversial, both are the consequence of ectopic location of  
97 endometrial cells (11). Common molecular deregulated processes observed in these two pathologies  
98 could explain their association. The abundance of publications on either adenomyosis or DIE  
99 contrasts with the lack of studies of the association of these two pathologies (12). It has recently  
100 become clear that adenomyosis can either arise on its own or coexist with endometriosis, and it is  
101 now widely recognized that there is a strong clinical relationship between endometriosis and  
102 adenomyosis according to their respective phenotypes (13-15). Additionally, a close histological  
103 and biological relationship between extrinsic adenomyosis and DIE in 10 women with extrinsic  
104 adenomyosis with coexisting DIE lesions has been reported (16).

105 Major advances in imaging now allow radiological diagnosis, according to strict well-defined  
106 criteria, of adenomyosis (13, 17) and endometriosis (17). The aim of our work was to study the  
107 relationship between FAOM diagnosed at preoperative magnetic resonance imaging (MRI) and the

108 characteristics of the associated DIE in a selected population of symptomatic operated patients with  
109 histologically proven DIE.

## 110 MATERIALS AND METHODS

111

### 112 Study design

113 From January 2011 to December 2017, 255 consecutive women with FAOM and DIE were  
114 assessed for surgical treatment at our tertiary referral centre (the Cochin Hospital, Paris, France).  
115 Each woman was included only once in the data set. We performed an observational, cross-  
116 sectional study using a prospective database. Data were collected from a previously published  
117 structured questionnaire (18). The institutional review board of our institution (the Comité  
118 Consultatif de Protection des Personnes dans la Recherche Biomédicale, n°2006/04) approved the  
119 study protocol, and all of the included patients provided informed written signed consent.

120

### 121 Patients

122 The study population comprised a continuous series of nonpregnant women of less than 42 years of  
123 age who had undergone complete surgical exeresis of symptomatic endometriosis for pain  
124 refractory to medical treatment and/or infertility. The indications for surgery were (possibly more  
125 than one per patient): (i) gynaecological symptoms including severe chronic pelvic pain, defined as  
126 the presence of severe dysmenorrhoea and/or severe intermenstrual pelvic pain and/or severe  
127 dyspareunia for at least 6 months (19); (ii) gastrointestinal symptoms including painful constipation,  
128 rectal bleeding, and dyschezia, with or without menstrual exacerbation; (iii) perineal neuropathic  
129 pain or sciatica; (iv) ureteral obstruction with ureterohydronephrosis, and (v) infertility defined as at  
130 least 12 months of unprotected intercourse that failed to result in pregnancy (20). Women with  
131 infectious diseases, chronic viral infections (e.g., hepatitis or HIV) or cancer, and/or those who  
132 refused to provide their consent for participation in the study were not included in the cohort.

133

### 134 Preoperative work-up

135 All of the women had a preoperative pelvic MRI examination that allowed adenomyosis to be  
136 diagnosed according to the diffuse or focalized phenotype. All of the pelvic MRI examinations were  
137 performed preoperatively according to a standardized protocol, as previously described (13). Three  
138 criteria were assessed on T2-weighted acquisitions for diagnoses of diffuse adenomyosis: (i) the  
139 Maximal Junctional Zone ( $JZ_{\max}$ ) thickness corresponding to a low signal intensity band of  
140 myometrium lining the endometrium; (ii) the  $JZ_{\max}$  to myometrial thickness ratio ( $ratio_{\max}$ ) using  
141 the maximal thickness of the JZ and the corresponding thickness of the myometrium obtained at the  
142 same level of measurement; (iii) the presence of high-intensity spots within the myometrium (21).  
143 Diffuse adenomyosis was defined by the association of the two following criteria: (i) a  $JZ_{\max}$  of at  
144 least 12 mm and (ii) a  $ratio_{\max} > 40$  (13). By definition, focal adenomyosis was defined on T2-  
145 weighted images as a localized, ill-defined, low signal intensity mass and dishomogeneous  
146 circumscribed area in the outer shell of the myometrium, with indistinct margins, separated from  
147 the junctional zone (22) associated with preserved healthy muscular structures between the  
148 adenomyosis and the JZ, that refer exclusively to subtype II of the originally described Kishi's  
149 classification (5). This type of lesion should be considered to be FAOM (13). The radiologist was  
150 asked to thoroughly define the focal adenomyosis location within the myometrium on axial and  
151 sagittal T2 planes (anterior or posterior wall of the uterus). The experienced radiologists (AEM and  
152 CB), who are referring practitioners for image-based diagnosis of endometriosis, were informed  
153 that endometriosis and/or adenomyosis were suspected but they were blinded to the results of the  
154 clinical findings and previous imaging examinations (23).

155

## 156 **Operative technique**

157 Multidisciplinary meetings selected the women for whom complete surgery would be performed.  
158 The surgical procedure, performed mainly by laparoscopy, started with a complete exploration of  
159 the pelvis and abdominal cavity to assess the extent of endometriotic disease (i.e., stages and mean  
160 scores: total, implants, and adhesions) according to the American Society for Reproductive



161 Medicine (ASRM) classification (24). The surgery consisted of complete surgical excision of the  
162 endometriotic lesions. Perioperative care was assessed as previously described (25). All of the  
163 women underwent complete surgical excision of their endometriosis lesions during the study period  
164 at our institution.

165

### 166 **Pathological examination of the surgical specimens**

167 All of the women had histological confirmation of DIE. The endometriosis was considered to be  
168 DIE when the muscularis (regardless of the location: bladder, intestine, or intrinsic ureter) was  
169 infiltrated by endometriotic tissue after radical surgery (e.g., bowel resection, partial cystectomy, or  
170 ureteral resection) (26). For other locations (i.e., uterosacral ligament(s) (USL), the extrinsic ureter,  
171 or the vagina), DIE was arbitrarily defined as endometriotic tissue infiltrating beneath the  
172 peritoneum surface by more than 5 mm (27). The DIE sites were classified as five different  
173 locations: USL, the vagina, bladder, intestine, and ureter (26).

174

### 175 **Data and statistical analysis**

176 For each patient, the general data were recorded using a previously published structured  
177 questionnaire (28) during the face-to-face interviews conducted by the surgeon in the month  
178 preceding the surgery. The following data were collected: age (years), body mass index (BMI,  
179 calculated as the body weight (kg) divided by the square of the height ( $m^2$ )), geographical origin,  
180 any tobacco use, a history of endometriosis among first-degree relatives, the mean age at menarche  
181 (years), menorrhagia, menstrual cycle (always, often, or never regular), lifestyle habits (previous  
182 use of an intrauterine device and/or oral contraceptive pills (OCP), obstetrical history (nulligravida,  
183 nulliparity, or history of miscarriage), and history of surgery for endometriosis.

184 The clinical symptoms that were recorded included: the presence and the duration of infertility  
185 (primary or secondary), the occurrence and the duration of pelvic pain, various symptoms during  
186 adolescence (history of fainting spells, school absenteeism during menstruation). The intensity of

gynecological pelvic painful symptoms (dysmenorrhea, deep dyspareunia, non-cyclic chronic pelvic pain), gastrointestinal symptoms (29), and urinary tract symptoms (30) were assessed using a 10-cm visual analogue scale (VAS) (31). The intensity of each type of preoperative pain symptom was rated as moderate ( $VAS < 7$ ) or severe ( $VAS \geq 7$ ) (32).

The severity of the DIE was assessed based on the following parameters: (i) the mean number of DIE lesions (2); (ii) the DIE surgical classification. In cases with multiple DIE lesions, the patients were classified according to the worst finding, from least to most severe: USL, the vagina, bladder, intestine, or ureter (33); (iii) the presence of an associated OMA: (34, 35) size (cm), unilateral or bilateral nature, and side (right or left) in case of a unilateral cyst; (iv) during surgery, the extent of endometriosis (pouch of Douglas involvement), stages, and mean scores (total, implants, adhesions) were assessed according to the revised American Society for Reproductive Medicine (ASRM) classification (24).

For analysis purposes, the DIE patients were allocated into two groups according to the MRI findings: the FAOM (+) group (the study group) included patients with associated FAOM at the preoperative MRI, and the FAOM (-) group (the control group) comprised those without associated FAOM at the preoperative MRI. The continuous variables were reported as means and the standard deviation. The qualitative and quantitative variables were compared using the Student's t-test. Correlations between qualitative variables were studied using Pearson's chi-square test. A P-value  $< 0.05$  was considered statistically significant. The analysis started by comparison of the FAOM (+) and the FAOM (-) groups in terms of their general demographic characteristics and the clinical symptoms. We then tried to define whether a preoperative radiological diagnosis of FAOM could help to preoperatively predict the characteristics of DIE. To determine whether the presence of FAOM was associated with multiple DIE lesions, we performed a univariate analysis comparing the general demographic characteristics and the clinical symptoms according to the presence of unique or multiple DIE lesions, and we then created multivariate models. We conducted a multiple logistic regression analysis to predict the severity of the DIE (using a presence of DIE lesions multiple

213 (n>1) or not (=1) as the variable of interest) according to the presence of radiological FAOM  
214 adjusted on variables significantly associated to the severity of the DIE in the univariate analysis at  
215 a threshold of 0.10. The adjusted odds ratios (aOR) and their 95% confidence intervals (95% CI9)  
216 reflecting the association between our variable of interest, the presence of FAOM, and the presence  
217 of multiple DIE lesions, were assessed through a multivariate logistic regression model.  
218 Correlations between variables were tested, and if 2 variables were highly correlated, only one of  
219 them was introduced in the model. Backward stepwise selection was used to retain variables with a  
220 p-value of < 0.05 in each final model. The analysis was performed using Stata 11.0 software  
221 (StataCorp, College Station, TX, USA).

222

223

## 224 RESULTS

225 The 255 patients of the study presented a total of 729 histologically proven DIE lesions. These  
226 lesions were distributed as follows: 229 USL (31.4%) (105 unilateral - 48 right-side and 57 left-  
227 side, 62 bilateral), 116 vaginal (15.9%), 45 bladder (6.2%), 319 intestinal (43.7%), and 20 ureteral  
228 (2.7%) (16 unilateral - 4 right-side and 12 left-side, 2 bilateral). The mean number of DIE lesions  
229 per patient was  $2.9 \pm 1.9$  (range 1 to 11). The mean number of intestinal DIE lesions per patient was  
230  $1.3 \pm 1.7$  (range 0 to 10). Of these 255 DIE patients, 71 had a single DIE lesion (27.8%) whereas  
231 multiple DIE lesions were observed in 184 patients (72.2%). Of the patients with intestinal lesions  
232 ( $n = 148$ ), 69 had a single intestinal lesion (46.6%), whereas multiple intestinal lesions were  
233 observed in 79 patients (53.4%). The patient distribution according to the worst DIE classification  
234 was as follows: USL(s) 19.2% ( $n = 49$  patients), vagina 11.8% ( $n = 30$  patients), bladder 8.2% ( $n =$   
235 21 patients), intestine 53.7% ( $n = 137$  patients), and ureter 7.1% ( $n = 18$  patients). Ninety-six DIE  
236 patients ( $n = 96$ ; 37.6%) had an associated OMA. The mean OMA size was  $3.8 \pm 2.3$  cm (range 1 to  
237 12). The OMA anatomical distribution was as follows: unilateral 69.8% ( $n = 67/96$  patients; right-  
238 side  $n = 23$ , left-side  $n = 44$ ), and bilateral 30.2% ( $n = 29/96$  patients).

239 For the entire study population ( $n = 255$ ), the preoperative MRI findings were as follows: (i) the  
240 mean junctional zone thickness was  $8.4 \pm 5.4$  mm (range 1 to 36); (ii) the mean myometrium  
241 thickness was  $16.2 \pm 4.7$  mm (range 5 to 47); and (iii) the mean junctional zone/myometrium ratio  
242 was  $0.51 \pm 0.33$  (range 0.06 to 3.6). Diffuse adenomyosis was observed in 29.0% ( $n = 74$  patients).  
243 FAOM was observed in 56.5% of the patients ( $n = 144$  patients: isolated anterior ( $n = 19$ ), associated  
244 posterior and anterior ( $n = 6$ ), isolated posterior ( $n = 119$ )). The mean size of the posterior FAOM  
245 was  $15.6 \pm 5.6$  mm (range 2 to 34) and the mean size of the anterior FAOM was  $18.8 \pm 4.9$  mm  
246 (range 7 to 30).

247 The results of the comparison of the patient baseline characteristics between the FAOM (+) and the  
248 FAOM (-) groups are detailed in Table 1. The patients were comparable except in terms of previous

249 surgeries for endometriosis ( $p < 0.01$ ), and previous surgery for OMA ( $p < 0.01$ ), which were  
 250 observed more frequently in the FAOM (+) group (Table 1). The results of the comparison of  
 251 infertility and pelvic pain are detailed in Table 2. The MRI diffuse adenomyosis characteristics  
 252 according to the presence or not of FAOM are presented in supplemental table 1. Associated diffuse  
 253 adenomyosis was observed significantly more frequently in the FAOM (+) group compared to the  
 254 FAOM (-) group ( $n = 50/144$  (34.7%) vs.  $n = 24/111$  (21.6%), respectively;  $p = 0.02$ ) (Supplemental  
 255 table 1).

256 For the DIE lesions, the rate of multiple DIE lesions was significantly higher in the FAOM (+)  
 257 group compared to the FAOM (-) group ( $n = 119/144$  (82.6%) vs.  $n = 65/111$  (58.6%, respectively),  
 258  $p < 0.01$ ) and the mean total number of DIE lesions was significantly higher in the FAOM (+) group  
 259 compared to the FAOM (-) group ( $3.5 \pm 2.1$  vs.  $2.2 \pm 1.5$ , respectively;  $p < 0.01$ ). The FAOM (+)  
 260 patients exhibited significantly more associated OMAs than the FAOM (-) patients. The anatomical  
 261 distribution of the DIE lesions was more severe in the FAOM group with: (i) more frequent  
 262 intestinal involvement; (ii) a higher mean number of intestinal lesions; and (iii) more severe ASRM  
 263 classification parameters. Looking specifically at the patient surgical classification, bladder,  
 264 digestive, and ureter, DIE were observed significantly more frequently in the FAOM (+) group  
 265 compared to the FAOM (-) group (Table 34).

266 As we showed that the characteristics of DIE lesions with and without FAOM were statistically  
 267 different according to the factors previously described, we conducted a multiple logistic regression  
 268 analysis to predict the severity of DIE according to the presence of radiological FAOM, adjusted on  
 269 the following variables significantly associated to multiple DIE lesions in the univariate analysis:  
 270 tobacco use, menorrhagia, prior or current use of an intrauterine device, history of surgery for  
 271 endometriosis, infertility, painful symptoms duration  $> 5$  years, VAS dysmenorrhea  $\geq 7$ , VAS non-  
 272 cyclic chronic pelvic pain  $\geq 7$ , VAS gastrointestinal symptoms  $\geq 7$ , VAS lower urinary tract  
 273 symptoms  $\geq 7$ , and the presence of endometrioma (Supplemental table 2). The presence of FAOM

274 was significantly and independently associated with multiple DIE lesions (aOR = 2.5, 95% CI [1.3  
275 to 5.0]) (Supplemental table 3).

276

## 277 **DISCUSSION**

278

### 279 *Main Findings*

280 In this cross-sectional study of 255 women with histologically proven DIE, the rate of associated  
281 FAOM diagnosed at the preoperative MRI was 56.5%. FAOM is associated with a greater DIE  
282 severity because DIE women with FAOM are more likely to experience a longer duration of both  
283 painful symptoms and infertility, as well as higher rates of a history of surgery for endometriosis or  
284 OMA. Furthermore, coexisting FAOM and DIE was associated with more multifocal DIE locations,  
285 more severe DIE lesions (intestine and/or ureter), more associated OMA, and higher ASRM scores.

286

### 287 *Strengths and Limitations*

288 The strength of this study stems largely from its methodological design: (i) DIE was histologically  
289 proven for all of the patients; (ii) the clinical information was recorded prospectively through  
290 structured questionnaires in face-to-face interviews for each patient in the month before the surgery,  
291 and the data were compiled in a specific database managed by a clinical researcher with a low risk  
292 of error; (iii) numerous parameters regarding sociodemographic variables, preoperative symptoms,  
293 as well as medical and surgical histories were collected for each patient, allowing us to make  
294 adjustments to limit confounding factors; (iv) during the preoperative imaging workup, the two  
295 radiologists with extensive expertise in gynecological MRI (AEM and CB) were informed that  
296 endometriosis and/or adenomyosis were suspected but they were blinded to the results of the  
297 clinical findings and the previous imaging examinations; (v) stringent MRI criteria were used to  
298 define FAOM (13), corresponding to the subtype II (extrinsic) according to the Kishi classification  
299 (5); and (vi) to the best of our knowledge, this is the largest reported sample size involving  
300 investigation of the association between DIE and FAOM (n = 255).

301 The main shortcoming of our study stems from the data interpretation. This monocentric study was  
302 conducted in a tertiary referral center, and we may have recruited women with more severe forms of

303 DIE, which could well have affected the external validity of this study. Our study included women  
304 experiencing pain who had surgically diagnosed endometriosis, while women with asymptomatic  
305 endometriosis (36) were not considered in this work. Not all patients with FAOM undergo surgery.  
306 This is, however, the only way to obtain a strict diagnosis based on histological findings, and the  
307 population of interest is precisely those who are selected for surgery because of pain or infertility  
308 (13). Our study only included women operated for DIE, and it was not designed to test whether  
309 FAOM is a risk factor for DIE. However, when FAOM was present, there were multiple lesions in  
310 more than 80%, and when absent, there were multiple lesions in nearly 60% of cases. While the  
311 majority of women still had multiple lesions and required care in a center with high-level skills,  
312 women with associated FOAM can be considered to have a greater severity of DIE than women  
313 without FAOM. Another limitation relates to the lack of long-term post-operative follow-up to  
314 assess whether there was a difference between the two groups, especially in terms of pain. There  
315 was a statistically significant difference between the two groups regarding previous surgery for  
316 endometriosis: this could represent a potential bias in the interpretation of the results. Indeed, a  
317 history of surgery accelerates the development of endometriosis in mice (37), correlates with the  
318 presence and severity of DIE,(38), and could increase the risk of endometriosis (39). Hence, we  
319 cannot rule out an impact of surgery for endometriosis on a predisposition for the onset of FAOM.  
320 Finally, the rASRM classification is one of the best known and widely used classification, easy to  
321 use for clinicians, and patients can readily understand it (40). The ASRM classification nonetheless  
322 suffers from a number of shortcomings. In particular, it provides limited information about deep  
323 infiltrating endometriosis, and it correlates poorly with the extent of the endometriosis, without  
324 considering pain and infertility. The main advantage of the Enzian classification over the rASRM is  
325 the ability to provide a description of deep infiltrating endometriosis, retroperitoneal structures  
326 (including adenomyosis), and other organs (7). In addition, the locations in the Enzian classification  
327 correlate partially with the clinical symptoms, and the classification's severity grades correlate



328 substantially with the pain and dysmenorrhea (8). The fact that we did not use the Enzian  
329 classification can be considered to be a limitation of our study.

330

#### 331 Interpretation

332 In our previous study of the relationship between the presence of adenomyosis at preoperative  
333 magnetic resonance imaging and the endometriosis phenotype in 292 patients, we observed that  
334 FAOM occurred more often in endometriotic patients and it significantly correlated with the DIE  
335 endometriosis phenotype. Moreover, diffuse adenomyosis was observed in one-third of the patients,  
336 and diffuse and FAOM occurred in the same patient in 48 cases (16.4%) (5). The coexistence of  
337 diffuse and focal adenomyosis is, therefore, not a rare occurrence. It remains unclear why  
338 coexisting FAOM and DIE is associated with greater anatomical DIE severity. Refluxed ectopic  
339 endometriotic cells have the potential to penetrate the pelvic retroperitoneum and colonize the  
340 pelvic organs (27). Kishi et al. have already observed that posterior endometriosis and ovarian  
341 endometriomas were significantly more frequent in women with FAOM (type II) compared to those  
342 with subtypes I and III, which they labeled as “an extremely high coincidence” (5). We recently  
343 showed that FAOM occurs more frequently in endometriotic patients and that it is significantly  
344 correlated with the DIE endometriosis phenotype (13). This is in line with our recent report where  
345 50% of the women with bladder DIE had focal adenomyosis of the anterior wall of the uterus (14).  
346 Our present study supports the hypothesis that aggressive endometriotic lesions not only infiltrate  
347 the bowel, the posterior vaginal wall, the ureters, and the bladder, but also the outer uterine wall.  
348 The close association between FAOM and DIE could be a consequence of the same pathogenetic  
349 pathways, partially shared, between these two entities. Such common molecular dysregulations are  
350 numerous: immune system failures (41, 42), inflammation by PTGS2 (43, 44), neurogenesis by  
351 neutrophilin (45, 46), vasculogenesis by VEGF (47, 48), epithelial-mesenchymal transition of  
352 endometrial cells (49, 50), and oxidative stress pathway regulation by NrF2 (51, 52) or  
353 ADAM17/Notch (53, 54). This supports the notion that pelvic endometriosis could be the

354 progenitor of this subtype of adenomyosis. If this is the case, these results give rise to the  
355 pathophysiological question: is FAOM a DIE lesion of the myometrium? In other words, the  
356 myometrial lesions could be simply named "endometriosis of the outer myometrium". When deep  
357 endometriosis infiltrates the above pelvic organs, such as the bowel or the posterior vaginal wall,  
358 we still refer to those lesions as "bowel endometriosis", not "bowel adenomyosis", "vaginal  
359 endometriosis", or "vaginal adenomyosis". Of course, we do not speculate regarding what the  
360 endometrial cells derived from menstrual fallopian reflux in the pelvic cavity indicate, but our  
361 results are in line with Kishi et al. in the sense that posterior cul-de-sac endometriosis first creates  
362 uterorectal adhesion (i.e., posterior cul-de-sac obliteration) and then invades posteriorly into the  
363 rectum and/or anteriorly into the uterus, disrupting the uterine serosa to create subtype II  
364 adenomyosis (5).

365 These results, confirming a link between the presence of adenomyosis and DIE, could represent an  
366 important turning point in the diagnosis and treatment of these two diseases. The fact that FAOM  
367 and DIE can coexist is of prime importance in daily practice. The presence of FAOM at the imaging  
368 work-up seems to be an indication of the coexistence of extensive DIE. Imaging procedures are  
369 now a suitable way to diagnose both endometriosis and adenomyosis (17, 55, 56), and they allow  
370 exact mapping of the lesion without a need for laparoscopy (2). Surgery for severe DIE, with  
371 multiple DIE locations (bladder, digestive, and ureteral), could be difficult with incomplete  
372 procedures and entails a risk of severe complications (25, 57). Furthermore, as endometriosis can  
373 recur after its surgical management (58), iterative procedures are more likely due to previous  
374 unfinished surgeries (38, 57, 59). Hence, such patients should be informed of the expected benefits  
375 and risks of a complete surgery strategy before they provide their informed consent, (60), and they  
376 should be managed in a multidisciplinary center (38). Moreover, adenomyosis may independently  
377 cause pain,(61, 62) infertility (63, 64), and bleeding (65). For these reasons, the coexistence of  
378 adenomyosis and endometriosis must be part of the decision-making process for DIE patients, as  
379 surgery of FAOM remains uncertain with potential severe uterine complications (66, 67). The

380 association of FOAM with DIE raises the question of whether to provide medical treatment first to  
381 treat the pain and assisted reproductive technologies to treat infertility, even though surgery for DIE  
382 has in fact been shown to improve reproductive outcomes (68). This is particularly relevant since in  
383 our study the coexistence of FAOM and DIE was associated with more diffuse adenomyosis. In our  
384 opinion, in such cases, surgery should ideally be considered only when the woman no longer wishes  
385 to become pregnant, in which case surgical exeresis of all of the endometriotic lesions should be  
386 associated with a concomitant hysterectomy (2).

387

## 388 **CONCLUSION**

389 Our study demonstrates that the coexistence of FAOM at the preoperative MRI and DIE is  
390 associated with increased disease severity. Therefore, in daily practice, FAOM needs to be  
391 integrated into the diagnostic strategy and in the medical decision making for the management of  
392 DIE patients. Moreover, a pathogenic link between DIE and FAOM cannot be excluded.

393

394

395 **FIGURES LEGENDS**

396

397 **Figure 1.** Sagittal T2-weighted pelvic MRI. A) Bladder endometriosis in the posterior bladder wall  
398 (black arrow); focal adenomyosis in the anterior uterine wall (red arrow). B) Low rectal  
399 endometriosis (white arrow); focal adenomyosis in the posterior uterine wall (red arrow).

400

401

402 **TABLES**

403

404 **Table 1.** Comparison of the baseline characteristics of the 255 patients with DIE according to the  
405 presence of FAOM at the preoperative MRI.

406

407 **Table 2.** Comparison of the clinical symptoms of the 255 patients with DIE according to the  
408 presence of FAOM at the preoperative MRI.

409

410

411 **Table 3.** Comparison of the anatomical distribution of the histologically proven endometriosis  
412 lesions in the 255 patients with DIE according to the presence of FAOM at the preoperative MRI.

413

414

415 **ACKNOWLEDGMENTS**

416 The authors thank the staff members of our surgical unit for their expert assistance with the data  
417 collection. The authors also thankfully acknowledge Jeanne Colombe and all of the CIC Cochin  
418 Necker for unabatedly managing the patient database, and Sophie Domingues and Jo Ann Cahn for  
419 editing the article.

420

421 **DISCLOSURE OF INTERESTS**

422 No conflicts of interest

423

## REFERENCES

1. Vercellini P, Vigano P, Somigliana E, Fedele L. Endometriosis: pathogenesis and treatment. *Nat Rev Endocrinol* 2014;10:261-75.
2. Chapron C, Marcellin L, Borghese B, Santulli P. Rethinking mechanisms, diagnosis and management of endometriosis. *Nat Rev Endocrinol* 2019.
3. Nelsen LM, Lenderking WR, Pokrzywinski R, Balantac Z, Black L, Pokras S *et al.* Experience of Symptoms and Disease Impact in Patients with Adenomyosis. *Patient* 2018;11:319-28.
4. Bergeron C, Amant F, Ferenczy A. Pathology and physiopathology of adenomyosis. *Best Pract Res Clin Obstet Gynaecol* 2006;20:511-21.
5. Kishi Y, Suginami H, Kuramori R, Yabuta M, Suginami R, Taniguchi F. Four subtypes of adenomyosis assessed by magnetic resonance imaging and their specification. *Am J Obstet Gynecol* 2012;207:114 e1-7.
6. Nisolle M, Donnez J. Peritoneal endometriosis, ovarian endometriosis, and adenomyotic nodules of the rectovaginal septum are three different entities. *Fertil Steril* 1997;68:585-96.
7. Haas D, Chvatal R, Habelsberger A, Wurm P, Schimetta W, Oppelt P. Comparison of revised American Fertility Society and ENZIAN staging: a critical evaluation of classifications of endometriosis on the basis of our patient population. *Fertil Steril* 2011;95:1574-8.
8. Haas D, Oppelt P, Shebl O, Shamiyeh A, Schimetta W, Mayer R. Enzian classification: does it correlate with clinical symptoms and the rASRM score? *Acta Obstet Gynecol Scand* 2013;92:562-6.
9. Sampson JA. Peritoneal endometriosis due to premenstrual dissemination of endometrial tissue into the peritoneal cavity. *Am J Obstet Gynecol* 1927;14:422-69.
10. Siegler AM, Camilien L. Adenomyosis. *J Reprod Med* 1994;39:841-53.
11. Lagana AS, Vitale SG, Salmeri FM, Triolo O, Ban Frangez H, Vrtacnik-Bokal E *et al.* Unus pro omnibus, omnes pro uno: A novel, evidence-based, unifying theory for the pathogenesis of endometriosis. *Med Hypotheses* 2017;103:10-20.
12. Koninckx PR, Ussia A, Zupi E, Gomel V. Association of Endometriosis and Adenomyosis: Vast Literature but Scant Conclusive Data. *J Minim Invasive Gynecol* 2018;25:745-8.
13. Chapron C, Tosti C, Marcellin L, Bourdon M, Lafay-Pillet MC, Millischer AE *et al.* Relationship between the magnetic resonance imaging appearance of adenomyosis and endometriosis phenotypes. *Hum Reprod* 2017;32:1393-401.
14. Marcellin L, Santulli P, Bortolato S, Morin C, Millischer AE, Borghese B *et al.* Anterior Focal Adenomyosis and Bladder Deep Infiltrating Endometriosis: Is There a Link? *J Minim Invasive Gynecol* 2018;25:896-901.
15. Lagana AS, Garzon S, Gotte M, Vigano P, Franchi M, Ghezzi F *et al.* The Pathogenesis of Endometriosis: Molecular and Cell Biology Insights. *Int J Mol Sci* 2019;20.
16. Khan KN, Fujishita A, Koshiba A, Kuroboshi H, Mori T, Ogi H *et al.* Biological differences between intrinsic and extrinsic adenomyosis with coexisting deep infiltrating endometriosis. *Reprod Biomed Online* 2019;39:343-53.
17. Van den Bosch T, Van Schoubroeck D. Ultrasound diagnosis of endometriosis and adenomyosis: State of the art. *Best Pract Res Clin Obstet Gynaecol* 2018;51:16-24.
18. Dousset B, Leconte M, Borghese B, Millischer AE, Roseau G, Arkwright S *et al.* Complete surgery for low rectal endometriosis: long-term results of a 100-case prospective study. *Annals of surgery* 2010;251:887-95.
19. Roman H, Vassilief M, Tuech JJ, Huet E, Savoye G, Marpeau L *et al.* Postoperative digestive function after radical versus conservative surgical philosophy for deep endometriosis infiltrating the rectum. *Fertil Steril* 2013;99:1695-704.
20. Marcoux S, Maheux R, Berube S. Laparoscopic surgery in infertile women with minimal or mild endometriosis. Canadian Collaborative Group on Endometriosis. *N Engl J Med* 1997;337:217-22.
21. Bazot M, Cortez A, Darai E, Rouger J, Chopier J, Antoine JM *et al.* Ultrasonography compared with magnetic resonance imaging for the diagnosis of adenomyosis: correlation with histopathology. *Hum Reprod* 2001;16:2427-33.

- 475 22. Arnold LL, Ascher SM, Schrufer JJ, Simon JA. The nonsurgical diagnosis of adenomyosis. *Obstet*  
476 *Gynecol* 1995;86:461-5.
- 477 23. Piketty M, Chopin N, Dousset B, Millischer-Bellaische AE, Roseau G, Leconte M *et al.* Preoperative  
478 work-up for patients with deeply infiltrating endometriosis: transvaginal ultrasonography must definitely  
479 be the first-line imaging examination. *Hum Reprod* 2009;24:602-7.
- 480 24. ASRM. Revised American Society for Reproductive Medicine classification of endometriosis: 1996.  
481 *Fertil Steril* 1997;67:817-21.
- 482 25. Marcellin L, Leconte M, Gaujoux S, Santulli P, Borghese B, Chapron C *et al.* Associated ileocaecal  
483 location is a marker for greater severity of low rectal endometriosis. *BJOG* 2019.
- 484 26. Chapron C, Bourret A, Chopin N, Dousset B, Leconte M, Amsellem-Ouazana D *et al.* Surgery for  
485 bladder endometriosis: long-term results and concomitant management of associated posterior deep  
486 lesions. *Hum Reprod* 2010;25:884-9.
- 487 27. Koninckx PR, Martin DC. Deep endometriosis: a consequence of infiltration or retraction or possibly  
488 adenomyosis externa? *Fertil Steril* 1992;58:924-8.
- 489 28. Chapron C, Souza C, de Ziegler D, Lafay-Pillet MC, Ngo C, Bijaoui G *et al.* Smoking habits of 411  
490 women with histologically proven endometriosis and 567 unaffected women. *Fertil Steril* 2010;94:2353-5.
- 491 29. Dousset B, Leconte M, Borghese B, Millischer AE, Roseau G, Arkwright S *et al.* Complete surgery for  
492 low rectal endometriosis. Long term results of a 100-case prospective study. *Annals of surgery*  
493 2010;251:887-95.
- 494 30. Fauconnier A, Chapron C, Dubuisson JB, Vieira M, Dousset B, Breart G. Relation between pain  
495 symptoms and the anatomic location of deep infiltrating endometriosis. *Fertil Steril* 2002;78:719-26.
- 496 31. Peveler R, Edwards J, Daddow J, Thomas E. Psychosocial factors and chronic pelvic pain: a  
497 comparison of women with endometriosis and with unexplained pain. *J Psychosom Res* 1996;40:305-15.
- 498 32. Chapron C, Santulli P, de Ziegler D, Noel JC, Anaf V, Streuli I *et al.* Ovarian endometrioma: severe  
499 pelvic pain is associated with deeply infiltrating endometriosis. *Hum Reprod* 2012;27:702-11.
- 500 33. Chapron C, Chopin N, Borghese B, Foulot H, Dousset B, Vacher-Lavenu MC *et al.* Deeply infiltrating  
501 endometriosis: pathogenetic implications of the anatomical distribution. *Hum Reprod* 2006;21:1839-45.
- 502 34. Redwine DB. Ovarian endometriosis: a marker for more extensive pelvic and intestinal disease.  
503 *Fertil Steril* 1999;72:310-5.
- 504 35. Chapron C, Pietin-Vialle C, Borghese B, Davy C, Foulot H, Chopin N. Associated ovarian  
505 endometrioma is a marker for greater severity of deeply infiltrating endometriosis. *Fertil Steril*  
506 2009;92:453-7.
- 507 36. Hurd WW. Criteria that indicate endometriosis is the cause of chronic pelvic pain. *Obstet Gynecol*  
508 1998;92:1029-32.
- 509 37. Long Q, Liu X, Guo SW. Surgery accelerates the development of endometriosis in mice. *Am J Obstet*  
510 *Gynecol* 2016;215:320 e1- e15.
- 511 38. Sibiude J, Santulli P, Marcellin L, Borghese B, Dousset B, Chapron C. Association of history of surgery  
512 for endometriosis with severity of deeply infiltrating endometriosis. *Obstet Gynecol* 2014;124:709-17.
- 513 39. Liu X, Long Q, Guo SW. Surgical History and the Risk of Endometriosis: A Hospital-Based Case-  
514 Control Study. *Reprod Sci* 2016;23:1217-24.
- 515 40. Haas D, Shebl O, Shamiyeh A, Oppelt P. The rASRM score and the Enzian classification for  
516 endometriosis: their strengths and weaknesses. *Acta Obstet Gynecol Scand* 2013;92:3-7.
- 517 41. Riccio L, Santulli P, Marcellin L, Abrao MS, Batteux F, Chapron C. Immunology of endometriosis.  
518 *Best Pract Res Clin Obstet Gynaecol* 2018;50:39-49.
- 519 42. Bourdon M, Santulli P, Chouzenoux S, Maignien C, Bailly K, Andrieu M *et al.* The Disease Phenotype  
520 of Adenomyosis-Affected Women Correlates With Specific Serum Cytokine Profiles. *Reprod Sci*  
521 2018:1933719118816852.
- 522 43. Santulli P, Borghese B, Noel JC, Fayt I, Anaf V, de Ziegler D *et al.* Hormonal therapy deregulates  
523 prostaglandin-endoperoxidase synthase 2 (PTGS2) expression in endometriotic tissues. *J Clin Endocrinol*  
524 *Metab* 2014;99:881-90.
- 525 44. Li C, Chen R, Jiang C, Chen L, Cheng Z. Correlation of LOX5 and COX2 expression with inflammatory  
526 pathology and clinical features of adenomyosis. *Mol Med Rep* 2018.

45. Borghese B, Vaiman D, Mondon F, Mbaye M, Anaf V, Noel JC *et al.* [Neurotrophins and pain in endometriosis]. *Gynecol Obstet Fertil* 2010;38:442-6.
46. Carrarelli P, Yen CF, Funghi L, Arcuri F, Tosti C, Bifulco G *et al.* Expression of Inflammatory and Neurogenic Mediators in Adenomyosis. *Reprod Sci* 2017;24:369-75.
47. Laschke MW, Giebels C, Menger MD. Vasculogenesis: a new piece of the endometriosis puzzle. *Hum Reprod Update* 2011;17:628-36.
48. Orazov MR, Nosenko EN, Radzinsky VE, Khamoshina MB, Lebedeva MG, Sounov MA. Proangiogenic features in chronic pelvic pain caused by adenomyosis. *Gynecol Endocrinol* 2016;32:7-10.
49. Xiong Y, Liu Y, Xiong W, Zhang L, Liu H, Du Y *et al.* Hypoxia-inducible factor 1 $\alpha$ -induced epithelial-mesenchymal transition of endometrial epithelial cells may contribute to the development of endometriosis. *Hum Reprod* 2016;31:1327-38.
50. An M, Li D, Yuan M, Li Q, Zhang L, Wang G. Interaction of macrophages and endometrial cells induces epithelial-mesenchymal transition-like processes in adenomyosis. *Biol Reprod* 2017;96:46-57.
51. Marcellin L, Santulli P, Chouzenoux S, Cerles O, Nicco C, Dousset B *et al.* Alteration of Nrf2 and Glutamate Cysteine Ligase expression contribute to lesions growth and fibrogenesis in ectopic endometriosis. *Free Radic Biol Med* 2017;110:1-10.
52. Chen N, Du B, Zhou H, Shen F, Li J, Xie Z. Abnormal expression of Nrf2 may play an important role in the pathogenesis and development of adenomyosis. *PLoS One* 2017;12:e0182773.
53. Gonzalez-Foruria I, Santulli P, Chouzenoux S, Carmona F, Chapron C, Batteux F. Dysregulation of the ADAM17/Notch signalling pathways in endometriosis: from oxidative stress to fibrosis. *Mol Hum Reprod* 2017;23:488-99.
54. Qi S, Zhao X, Li M, Zhang X, Lu Z, Yang C *et al.* Aberrant expression of Notch1/numb/snail signaling, an epithelial mesenchymal transition related pathway, in adenomyosis. *Reprod Biol Endocrinol* 2015;13:96.
55. Nisenblat V, Bossuyt PM, Farquhar C, Johnson N, Hull ML. Imaging modalities for the non-invasive diagnosis of endometriosis. *Cochrane Database Syst Rev* 2016;2:CD009591.
56. Guerriero S, Saba L, Pascual MA, Ajossa S, Rodriguez I, Mais V *et al.* Transvaginal ultrasound vs magnetic resonance imaging for diagnosing deep infiltrating endometriosis: systematic review and meta-analysis. *Ultrasound Obstet Gynecol* 2018;51:586-95.
57. Vercellini P, Somigliana E, Vigano P, Abbiati A, Barbara G, Crosignani PG. Surgery for endometriosis-associated infertility: a pragmatic approach. *Human reproduction* 2009;24:254-69.
58. Guo SW. Recurrence of endometriosis and its control. *Hum Reprod Update* 2009;15:441-61.
59. Fedele L, Bianchi S, Zanconato G, Berlanda N, Borruto F, Frontino G. Tailoring radicality in demolitive surgery for deeply infiltrating endometriosis. *Am J Obstet Gynecol* 2005;193:114-7.
60. Vanhie A, Meuleman C, Tomassetti C, Timmerman D, D'Hoore A, Wolthuis A *et al.* Consensus on Recording Deep Endometriosis Surgery: the CORDES statement. *Hum Reprod* 2016;31:1219-23.
61. Guo SW, Mao X, Ma Q, Liu X. Dysmenorrhea and its severity are associated with increased uterine contractility and overexpression of oxytocin receptor (OTR) in women with symptomatic adenomyosis. *Fertil Steril* 2013;99:231-40.
62. Lazzeri L, Di Giovanni A, Exacoustos C, Tosti C, Pinzauti S, Malzoni M *et al.* Preoperative and Postoperative Clinical and Transvaginal Ultrasound Findings of Adenomyosis in Patients With Deep Infiltrating Endometriosis. *Reprod Sci* 2014;21:1027-33.
63. Kunz G, Beil D, Huppert P, Noe M, Kissler S, Leyendecker G. Adenomyosis in endometriosis--prevalence and impact on fertility. Evidence from magnetic resonance imaging. *Hum Reprod* 2005;20:2309-16.
64. Vercellini P, Consonni D, Dridi D, Bracco B, Frattaruolo MP, Somigliana E. Uterine adenomyosis and in vitro fertilization outcome: a systematic review and meta-analysis. *Hum Reprod* 2014;29:964-77.
65. Naftalin J, Hoo W, Pateman K, Mavrellos D, Foo X, Jurkovic D. Is adenomyosis associated with menorrhagia? *Hum Reprod* 2014;29:473-9.
66. Tan J, Moriarty S, Taskin O, Allaire C, Williams C, Yong P *et al.* Reproductive Outcomes after Fertility-Sparing Surgery for Focal and Diffuse Adenomyosis: A Systematic Review. *J Minim Invasive Gynecol* 2018;25:608-21.

- 578 67. Younes G, Tulandi T. Conservative Surgery for Adenomyosis and Results: A Systematic Review. J  
579 Minim Invasive Gynecol 2018;25:265-76.
- 580 68. Centini G, Afors K, Murtada R, Argay IM, Lazzeri L, Akladios CY *et al.* Impact of Laparoscopic Surgical  
581 Management of Deep Endometriosis on Pregnancy Rate. J Minim Invasive Gynecol 2016;23:113-9.
- 582
- 583



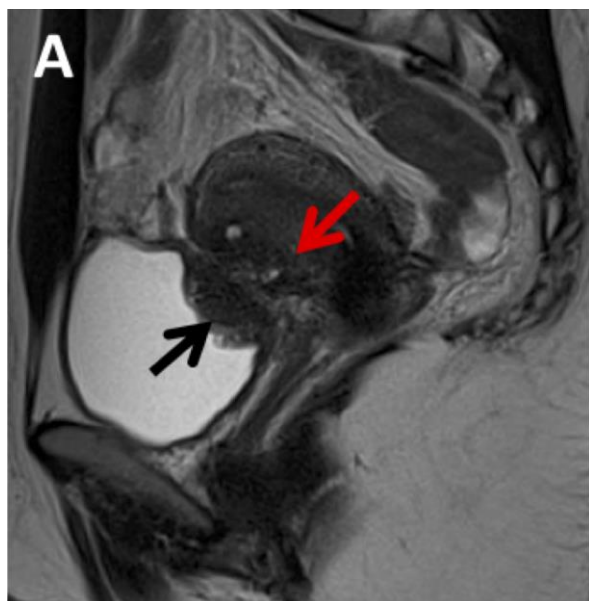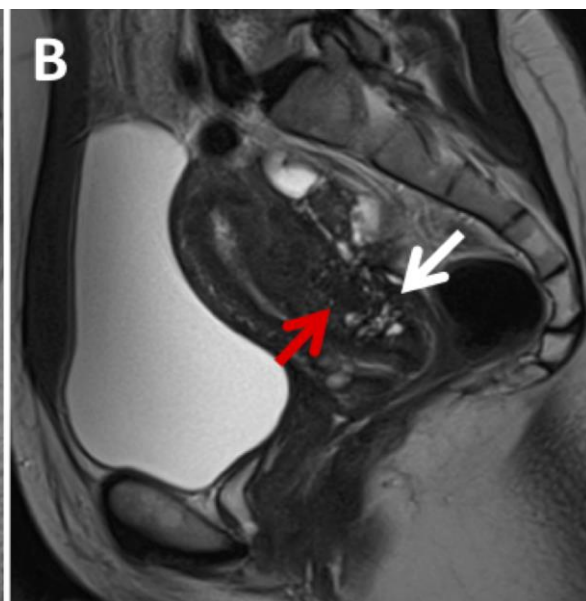

**Table 1.** Comparison of the baseline characteristics of the 255 patients with DIE according to the presence of FAOM at the preoperative MRI.

	Study group FAOM (+) (n = 144)	Control group FAOM (-) (n = 111)	p-value
Age (years) <sup>a</sup>	32.1 ± 4.5	31.3 ± 5.2	0.18
BMI (kg/m <sup>2</sup> ) <sup>a</sup>	22.6 ± 4.0	22.2 ± 3.3	0.12
Geographical origin, n (%)			
• Caucasian	110 (76.4)	96 (86.5)	0.20
• Asian	2 (1.4)	1 (0.9)	
• African	26 (18.1)	11 (9.9)	
• Other	6 (4.2)	3 (2.7)	
Prior or current tobacco use, n (%) <sup>*</sup>	56 (38.9)	45 (40.5)	0.79
History of endometriosis in a first-degree relative, n (%)	17 (11.8)	16 (14.4)	0.53
Mean age at menarche, y <sup>a</sup>	12.6 ± 1.4	12.7 ± 1.4	0.85
Regular menstrual cycle, n (%) <sup>*</sup>	107 (74.3)	92 (82.9)	0.18
Menorrhagia, n (%)	75 (52.1)	67 (60.4)	0.19
Mean length of menstruations <sup>a</sup>	5.4 ± 2.9	5.8 ± 2.5	0.18
OCPs treatment, n (%) <sup>*</sup>	107 (74.3)	92 (82.9)	0.20
• Never	7 (4.9)	2 (1.8)	
• Prior or current use	137 (95.1)	109 (97.2)	0.19
Intrauterine device, n (%)			
• Never	136 (94.4)	102 (91.9)	
• Prior or current use	8 (5.6)	9 (8.1)	0.42
Nulligravida, n (%)	102 (70.8)	71 (63.9)	0.24
Nulliparity, n (%)	119 (82.6)	82 (73.9)	0.08
History of miscarriage, n (%)	12 (8.3)	13 (11.7)	0.37
Previous surgery for endometriosis, n (%)	79 (54.8)	37 (33.3)	< 0.01
• n = 1	41/79 (51.9)	21/37 (56.8)	
• n ≥ 2	38/79 (48.1)	16/37 (43.2)	< 0.01
Previous surgery for OMA, n (%)	50 (34.7)	19 (17.1)	< 0.01
Previous uterine surgery, n (%)	17 (11.8)	8 (7.2)	0.22
• Cesarean	9/17 (52.9)	7/8 (87.5)	0.18
○ n = 1	7/9 (77.8)	5/7 (71.4)	
○ ≥ 2	2/9 (22.2)	2/7 (28.6)	
• Myomectomy	3/17 (17.6)	1/8 (12.5)	
• Hysteroscopic surgery <sup>b</sup>	5/17 (29.5)	0/8 (0)	
○ Polyps	3/5 (60%)		
○ Myoma	2/5 (40%)		

<sup>a</sup> The data are presented as means ± the standard deviation

<sup>b</sup> using a cutting loop to perform bipolar resection

<sup>\*</sup> Less than 2% missing data

DIE: deep infiltrating endometriosis, FAOM: focal adenomyosis of the outer myometrium, MRI: magnetic resonance imaging, BMI: body mass index, OCP: oral contraceptive pill, OMA: endometrioma, y: year, m: month

**Table 2.** Comparison of the clinical symptoms of the 255 patients with DIE according to the presence of FAOM at the preoperative MRI.

	Study group FAOM (+) (n = 144)	Control group FAOM (-) (n = 111)	p-value
<b>Infertility, n (%)</b>			
None	91 (63.2)	86 (77.5)	
Primary	40 (27.8)	15 (13.5)	
Secondary	13 (9.0)	10 (9.0)	0.02
Duration of infertility, m <sup>a</sup>	47.9 ± 28.1	37.6 ± 33.6	0.17
Duration of infertility > 5 years, n (%)	17 (11.8)	3 (2.7)	< 0.01
<b>Painful symptoms</b>			
Pain, n (%)	136 (94.4)	105 (94.6)	0.95
Duration of pelvic pain, m	91.2 ± 82.9	62.2 ± 63.3	< 0.01
Duration of pelvic pain > 5 years, n (%)	93 (64.6)	53 (47.8)	< 0.01
Primary dysmenorrhea, n (%)	75 (52.1)	58 (52.2)	0.89
Secondary dysmenorrhea, n (%)	66 (45.8)	49 (44.1)	0.71
OCP administration for severe dysmenorrhea	42 (29.2)	35 (31.5)	0.62
School absenteeism, n (%)	62 (43.1)	49 (44.1)	0.86
Loss of consciousness during menses, n (%)	29 (20.1)	19 (17.2)	0.54
Painful symptoms mean VAS scores <sup>a</sup>			
• Dysmenorrhea	8.1 ± 1.8	7.7 ± 1.9	0.13
• Deep dyspareunia	5.1 ± 3.2	5.5 ± 5.3	0.48
• Non-cyclic chronic pelvic pain	3.5 ± 2.9	3.7 ± 2a.9	0.49
• Gastrointestinal symptoms <sup>b</sup>	5.8 ± 3.3	5.0 ± 3.3	0.05
• Lower urinary tract symptoms <sup>c</sup>	2.2 ± 3.3	2.2 ± 3.2	0.85
Severe painful symptoms (VAS ≥ 7), n (%)			
• Dysmenorrhea	121 (84.0)	90 (81.1)	0.53
• Deep dyspareunia	48 (33.3)	45 (40.5)	0.23
• Non-cyclic chronic pelvic pain	23 (16.0)	21 (18.9)	0.53
• Gastrointestinal symptoms	73 (50.7)	45 (40.6)	0.10
• Lower urinary tract symptoms	22 (15.3)	19 (17.1)	0.70

\* Including multiple histories of surgery for endometriosis, duration of infertility ≥ 5 years, duration of pain ≥ 5 years, primary dysmenorrhea, OCP administration for severe dysmenorrhea, school absenteeism, and loss of consciousness during menses.

DIE: deep infiltrating endometriosis, VAS: visual analog scale; OCP: oral contraceptive pill

<sup>a</sup>The data are presented as means ± the standard deviation.

<sup>b</sup>Dyschezia, painful constipation, rectal bleeding

<sup>c</sup>Suprapubic pain, hematuria, urinary tract infection

**Table 4.** Comparison of the anatomical distribution of the histologically proven endometriosis lesions in the 255 patients with DIE according to the presence of FAOM at the preoperative MRI.

	Study group FAOM (+) (n = 144)	Control group FAOM (-) (n = 111)	p-value
<b>Presence of Endometrioma, n (%)</b>	69 (47.9)	27 (24.3)	< 0.01
• <i>Bilateral</i>	26/69 (37.7)	3/27 (11.1)	
• <i>Unilateral</i>	43/69 (62.3)	24/27 (88.9)	0.01
○ <i>Right</i>	14/69 (20.3)	9/27 (33.3)	
○ <i>Left</i>	29/69 (42.0)	15/27 (55.6)	0.03
• Mean OMA size	3.6 ± 2.3	4.3 ± 2.6	0.21
○ <i>Right</i>	3.4 ± 2.2	4.4 ± 3.3	0.23
○ <i>Left</i>	3.8 ± 1.8	4.3 ± 2.1	0.33
<b>Deep infiltrative endometriosis</b>			
• Mean total number of DIE lesions <sup>a</sup>	3.5 ± 2.1	2.2 ± 1.5	< 0.01
• Number of lesions, n (%)			
○ <i>n = 1</i>	25 (17.4)	46 (41.4)	
○ <i>n ≥ 2</i>	119 (82.6)	65 (58.5)	< 0.01
• Location, n (%)			
○ <i>USL</i>	85 (59.0)	82 (73.8)	0.01
▪ <i>Bilateral</i>	42/85 (49.4)	20/82 (24.4)	
▪ <i>Unilateral</i>	43/85 (50.6)	62/82 (75.6)	< 0.01
• <i>Right</i>	21/85 (24.7)	27/82 (32.9)	
• <i>Left</i>	22/85 (25.9)	35/82 (42.7)	
○ <i>Vagina</i>	73 (50.7)	43 (38.7)	0.05
○ <i>Bladder</i>	37 (25.7)	7 (6.3)	< 0.01
○ <i>Intestine DIE lesion</i>	104 (72.2)	44 (39.6)	< 0.01
▪ Mean total number of intestinal lesions <sup>a</sup>	1.9 ± 1.8	0.9 ± 1.4	< 0.01
▪ Number of lesions			
• <i>n = 1</i>	41/104 (39.4)	28/44 (63.6)	
• <i>n ≥ 2</i>	63/104 (60.6)	16/44 (36.4)	< 0.01
○ <i>Ureter</i>	12 (8.3)	6 (5.4)	0.27
▪ <i>Bilateral</i>	2/12 (16.7)	0	
▪ <i>Unilateral</i>	10/10 (83.3)	6/6 (100)	0.28
• <i>Right</i>	2/10 (20.0)	2/6 (33.3)	
• <i>Left</i>	8/12 (80.0)	4/6 (66.7)	0.55
<b>DIE surgical classification, n (%) <sup>b</sup></b>			
• <i>USL</i>	9 (6.3)	40 (36.0)	
• <i>Vagina</i>	11 (7.6)	19 (17.1)	
• <i>Bladder</i>	17 (11.8)	4 (3.6)	
• <i>Intestine</i>	95 (66.0)	42 (37.8)	
• <i>Ureter</i>	12 (8.3)	6 (5.5)	< 0.01
<b>ASRM score</b>			
• Mean total ASRM score <sup>a,c</sup>	54.6 ± 3.2	35.5 ± 26.2	< 0.01
• Mean implant ASRM score <sup>a,c</sup>	17.9 ± 15.0	9.9 ± 8.9	< 0.01
• Mean adhesions ASRM score <sup>a,c</sup>	36.7 ± 27.7	15.6 ± 20.9	< 0.01
• ASRM stage III/IV n, (%) <sup>b</sup>	112 (77.8)	45 (40.5)	< 0.01
<b>Pouch of Douglas involvement, n (%)</b>	117 (81.1)	56 (50.4)	< 0.01
• <i>Partial</i>	47/117 (40.2)	37/56 (66.1)	
• <i>Total</i>	70/117 (59.8)	19/56 (33.9)	< 0.01

<sup>a</sup> The data reported as means  $\pm$  the standard deviation.

<sup>b</sup> According to surgical classification for DIE (Chapron et al., 2006).

<sup>c</sup> Score according to the American Society for Reproductive Medicine classification (ASRM, 1997).

<sup>d</sup> Sometimes more than one for the same patient.

MRI: magnetic resonance imaging, FAOM: focal adenomyosis of the outer myometrium, OMA: endometrioma; DIE: deep infiltrating endometriosis, USL: uterosacral ligaments, ASRM: American Society for Reproductive Medicine classification.