

A case of congenital toxoplasmosis-associated miscarriage with maternal infection four months prior to conception

Loïc Simon, Cynthia Trastour, Albert Soler, Fabienne Jeannet, Marie-Fleur Durieux, Karine Passebosc-Faure, Pierre Marty, Christelle Pomares

▶ To cite this version:

Loïc Simon, Cynthia Trastour, Albert Soler, Fabienne Jeannet, Marie-Fleur Durieux, et al.. A case of congenital toxoplasmosis-associated miscarriage with maternal infection four months prior to conception. Parasitology International, 2020, 79, pp.102165 -. 10.1016/j.parint.2020.102165 . hal-03492006

HAL Id: hal-03492006 https://hal.science/hal-03492006

Submitted on 15 Jul 2022

HAL is a multi-disciplinary open access archive for the deposit and dissemination of scientific research documents, whether they are published or not. The documents may come from teaching and research institutions in France or abroad, or from public or private research centers. L'archive ouverte pluridisciplinaire **HAL**, est destinée au dépôt et à la diffusion de documents scientifiques de niveau recherche, publiés ou non, émanant des établissements d'enseignement et de recherche français ou étrangers, des laboratoires publics ou privés.



Distributed under a Creative Commons Attribution - NonCommercial 4.0 International License

Version of Record: https://www.sciencedirect.com/science/article/pii/S138357692030115X Manuscript_96f87bfdcf7f1d32fccfc38a7987fd77

- 1 A case of congenital toxoplasmosis-associated miscarriage with maternal infection four months prior to
- 2 conception.
- 3 Loïc Simon^{a,b*}, Cynthia Trastour^c, Albert Soler^d, Fabienne Jeannet^e, Marie-Fleur Durieux^{f,g}, Karine Passebosc-
- 4 Faure^f, Pierre Marty^{a,b}, Christelle Pomares^{a,b}.
- 5 a- Service de Parasitologie-Mycologie, CHU de Nice, Université Côte d'Azur, Nice, France
- 6 b- Inserm U1065, C3M, Nice, France
- 7 c- Service de Gynécologie-Obstétrique, CHU de Nice, Nice, France
- 8 d- Polyclinique Saint-Jean, Cagnes-sur-Mer, France
- 9 e- Médecine générale, Saint-Laurent-Du-Var, France
- 10 f- Centre National de Référence Toxoplasmose / Toxoplasma Biological Resource Center, CHU Limoges,
- 11 Limoges, France
- 12 g- Inserm UMR_S 1094, Neuroépidémiologie Tropicale, Laboratoire de Parasitologie-Mycologie, Faculté de
- 13 Médecine, Université de Limoges, Limoges, France
- 14
- 15 Word count: 1367 ; Figure count: 1 ; Table count: 1
- 16 <u>Short title</u>: Maternal toxoplasmosis before conception
- 17
- 18 * <u>Corresponding author</u>:
- 19 Loïc Simon (<u>email</u>: simon.1@chu-nice.fr, <u>tel</u>: +33 (0)4 92 03 62 54)
- 20 Service de Parasitologie-Mycologie, CHU de Nice Hôpital l'Archet, 151 route Saint-Antoine de Ginestière, CS
- 21 23079, 06202 Nice cedex 3, France.
- 22
- 23 <u>Disclosure</u>: The authors have no competing interests and no financial support or funding to declare.

24 <u>ABSTRACT</u>

25	Background: We report a case of fatal congenital toxoplasmosis with maternal infection dated four months
26	before pregnancy in the absence of any specific immunosuppressive condition.
27	Case: Ms. D. experienced submaxillary lymphadenitis in February 2018. The medical workup performed
28	revealed an acute T. gondii infection. She became pregnant in June 2018 while she still had adenopathy. The

second obstetrical ultrasound, performed at 16 weeks of pregnancy, revealed a fetal death. The research for *T*.

gondii by PCR was positive in the products of conception.

Conclusion: Diagnosis of toxoplasmosis should be discussed in case of miscarriage with lymphadenitis. As
lymph nodes in *T. gondii* infection could be responsible for iterative release of parasites and fetal death,
symptomatic toxoplasmosis should be treated in women of childbearing age.

35 Keywords: Toxoplasma gondii, congenital toxoplasmosis, preconception, miscarriage, fetal death.

47 CASE REPORT

48 The intracellular parasite Toxoplasma gondii is responsible for toxoplasmosis, whose primary infection is 49 asymptomatic in about 80% of cases in healthy people. Sometimes, mild symptoms may be present, including 50 asthenia, cervical lymphadenitis, fever and biological mononucleosis syndrome. Newborns are at risk of 51 congenital toxoplasmosis when the infection occurs during pregnancy. The tachyzoite form of the parasite can 52 then be transmitted to the fetus by random breaks from placental foci. The risk of transmission is considered low 53 when the maternal infection occurs at the beginning of pregnancy but it increases up to 70% at the end of 54 pregnancy [1]. Conversely, severity of congenital infection is higher at the beginning compared to the end of 55 pregnancy. Few congenital infections are described when women were infected before the date of conception. In 56 the majority of cases, these infections can be explained by reactivation of a past infection during pregnancy in 57 immunocompromised mothers [2]. Here, we report a case of fatal congenital toxoplasmosis with maternal 58 infection dated four months before pregnancy in the absence of any specific immunosuppressive condition.

59 In February 2018, Ms. D., a 28-year-old G1P1 with no medical conditions and no foreign travel, presented with 60 fatigue and enlarged cervical lymph nodes. After an evaluation by general physicians and ENT specialists, she 61 was diagnosed with submaxillary lymphadenitis, confirmed by a cervical ultrasound. The biological workup, 62 including a complete blood count with differential, was normal and did not show obvious sign of 63 immunosuppression. The cytomegalovirus, Epstein-Barr Virus, Hepatitis B and C Virus, and HIV serological 64 tests results were negative and rubella serology demonstrated immunity. As the lymphadenitis persisted, a T. 65 gondii serology was performed the 4th of April and was consistent with an acute infection dated beginning of 66 February with presence of specific IgG, IgM and IgA (Table 1). IgG avidity was low, which was not relevant in helping to assume the age of the infection, as only high-avidity anti-*Toxoplasma* IgG antibodies is informative to 67 68 exclude acute infection in the preceding 4 months. The last known negative T. gondii serology dated November 69 29, 2017: IgG = < 0.5 UI/mL; IgM index = 0.37 (ADVIA Centaur[®] Toxo Assay). An ophthalmologic exam did 70 not reveal any abnormality. No treatment was prescribed at that time.

Few months later, Ms. D. became pregnant. The first day of the last menstrual period was May 22, 2018 and the estimated date of conception was June 05, 2018. The first fetal ultrasound performed on August 17 during the first trimester demonstrated an embryo with a crown-rump length of 63.8 mm, consistent with a gestational age of 12 weeks and 4 days. All biometric measurements were between the 10th and the 90th percentiles and no morphological abnormalities were observed. On September 12, at 16 weeks and 2 days of pregnancy, a second 76 obstetrical ultrasound highlighted fetal death that probably occurred few days after the first ultrasound according 77 to the obstetrical measurements. Uterine curettage was performed the following day at the teaching hospital of 78 Nice, France. Analysis of the products of conception by the laboratory of Parasitology-Mycology revealed a 79 positive T. gondii PCR. Microsatellite genotyping performed on the PCR products by the National Reference 80 Center for Toxoplasmosis, in Limoges, found a Type II T. gondii strain (TgH 23069A). Type II strains represent 81 95% of the circulating strains in France [3–5]. Toxoplasma gondii PCR performed on the peripheral blood of Ms. 82 D. was negative. Figure 1 summarizes the timeline of the events. After questioning Ms. D., we learned that the 83 submaxillary lymphadenitis was still palpable when she became pregnant and during the pregnancy. To date, 84 Ms. D. is doing well. She became pregnant again on April 2019 and gave birth to a healthy baby on December 85 31.

86 In some countries like France, pregnant women are tested in the early weeks of gestation for the presence of 87 specific IgG and IgM against T. gondii. When the first serology is negative, a monthly prenatal screening is 88 performed. This approach allows prompt initiation of treatment of the mothers who seroconvert and of infected 89 fetuses along with being cost-effective [1,6]. In our case, T. gondii infection, proven by the association of 90 symptomatology and specific serology, occurred four months before conception. Per protocol, no further 91 treatment or evaluation was performed and there should have been no consequences on the pregnancy. 92 Toxoplasma gondii was transmitted to the fetus long after the estimated date of infection. Similar cases are rare 93 in the literature and to our knowledge, this is the first description of proven fetus infection with such a long 94 period of time between mother infection and conception [2,7-14]. The presence of enlarged cervical lymph 95 nodes seems to be the common feature in similar situations of pregnant women without immunosuppressive 96 pathology [7,10-12]. We might wonder if an iterative release of parasites from the lymph nodes may have been 97 responsible, in our case and the others, for fetus infection. Moreover, when primary infection is symptomatic, 98 there could be a prolonged parasitemia, promoting transmission to the fetus. Our patient was not treated at the 99 time of diagnostic but treatment with spiramycin before conception have been performed in other cases and 100 failed to prevent infection of the fetus [2,7,8,11]. Currently, there are no official recommendations about the 101 preconceptional toxoplasmosis care. We agree with Villena et al. [7] on advocating a pregnancy-free interval of 102 at least six months after proven toxoplasmosis infection. In addition, specific monitoring, by regular ultrasound 103 and prenatal diagnosis, in pregnant immune women with adenopathy should be recommended. Effective 104 treatment of symptomatic toxoplasmosis in women with a desire for pregnancy could be advisable too. 105 Treatment strategy with trimethoprim-sulfamethoxazole (already used for T. gondii infection in immunocompromised patients) could be a good alternative to spiramycin. A double-blind, randomized clinical trial by Alavi et al. [15] showed the benefits of a treatment by trimethoprim-sulfamethoxazole (= cotrimoxazole) at 48 mg/kg/day for 1 month on the healing of lymphadenitis and the decrease of anti-T. gondii IgM level. Moreover, it is also important to encourage practitioners to examine women with miscarriage for the presence of enlarged lymph nodes. In case of lymphadenitis, the diagnosis of toxoplasmosis should be discussed. The role of T. gondii in unexplained miscarriages has been rarely assessed and is probably underestimated. According to the review by Giakoumelou et al. [16], the link between miscarriages and congenital toxoplasmosis was poorly studied. In this review, the study populations ranged from 100 to 326 women with a history of miscarriage. The analyses performed were often limited to serological tests or T. gondii PCR in mothers' blood and these assays are not those which make it possible to diagnose a congenital toxoplasmosis. Prevalence of toxoplasmosis ranges from 20% to 70% worldwide and more powerful studies about the potential role of T. gondii in miscarriages are needed to better prevent fetus infection.

118 This case report highlights the fact that a symptomatic acute infection by *T. gondii* should be considered 119 differently than an asymptomatic one. A period of six months should be considered between the symptomatic 120 infection and the pregnancy, in order to prevent unexplained miscarriage.

131 <u>REFERENCES</u>

- [1] Wallon M, Peyron F, Cornu C, Vinault S, Abrahamowicz M, Kopp CB, Binquet C. Congenital
 Toxoplasma Infection: Monthly Prenatal Screening Decreases Transmission Rate and Improves Clinical
 Outcome at Age 3 Years. Clin Infect Dis. 2013;56(9):1223–31.
- 135 [2] Marty P, Bongain A, Rahal A, Thulliez P, Wasfi D, Lambert JC, Le Fichoux Y, Gillet JY. Prenatal
 136 diagnosis of severe fetal toxoplasmosis as a result of toxoplasmic reactivation in an HIV-1 seropositive
 137 woman. Prenat Diagn. 1994;14(5):414–5.
- 138 [3] Ajzenberg D, Collinet F, Aubert D, Villena I, Dardé M-L, French ToxoBs network group, Devillard S.
 139 The rural-urban effect on spatial genetic structure of type II *Toxoplasma gondii* strains involved in human
 140 congenital toxoplasmosis, France, 2002-2009. Infect Genet Evol. 2015;36:511–6.
- [4] Aubert D, Ajzenberg D, Richomme C, Gilot-Fromont E, Terrier ME, de Gevigney C, Game Y, Maillard
 D, Gibert P, Dardé ML, Villena I. Molecular and biological characteristics of *Toxoplasma gondii* isolates
 from wildlife in France. Veterinary Parasitology. 2010;171(3):346–9.
- Halos L, Thébault A, Aubert D, Thomas M, Perret C, Geers R, Alliot A, Escotte-Binet S, Ajzenberg D,
 Dardé M-L, Durand B, Boireau P, Villena I. An innovative survey underlining the significant level of
 contamination by *Toxoplasma gondii* of ovine meat consumed in France. International Journal for
 Parasitology. 2010;40(2):193–200.
- 148 [6] Binquet C, Lejeune C, Seror V, Peyron F, Bertaux A-C, Scemama O, Quantin C, Béjean S, Stillwaggon E,
 149 Wallon M. The cost-effectiveness of neonatal versus prenatal screening for congenital toxoplasmosis.
 150 PLoS ONE. 2019;14(9):e0221709.
- [7] Villena I, Chemla C, Quereux C, Dupouy D, Leroux B, Foudrinier F, Pinon J. Prenatal diagnosis of
 congenital toxoplasmosis transmitted by an immunocompetent woman infected before conception. Reims
 Toxoplasmosis Group. Prenatal diagnosis. 1998;18:1079–81.
- 154 [8] Dollfus H, Dureau P, Hennequin C, Uteza Y, Bron A, Dufier JL. Congenital *toxoplasma* chorioretinitis
 155 transmitted by preconceptionally immune women. Br J Ophthalmol. 1998;82(12):1444–5.

- 156 [9] Pons JC, Sigrand C, Grangeot-Keros L, Frydman R, Thulliez P. [Congenital toxoplasmosis: transmission
 157 to the fetus of a pre-pregnancy maternal infection]. Presse Med. 1995;24(3):179–82.
- 158 [10] Desmonts G, Couvreur J, Thulliez P. [Congenital toxoplasmosis. 5 cases of mother-to-child transmission
 159 of pre-pregnancy infection]. Presse Med. 1990;19(31):1445–9.
- 160 [11] Boumahni B, Randrianivo H, Flodrops H, Kauffmann E, Sauve F, Chauvet O, Renouil M, Fourmaintraux
 161 A. [Maternal toxoplasmosis before conception and chorioretinitis in twin sisters]. J Gynecol Obstet Biol
 162 Reprod (Paris). 2004;33(3):248–50.
- 163 [12] Vogel N, Kirisits M, Michael E, Bach H, Hostetter M, Boyer K, Simpson R, Holfels E, Hopkins J, Mack
 164 D, Mets MB, Swisher CN, Patel D, Roizen N, Stein L, Stein M, Withers S, Mui E, Egwuagu C,
 165 Remington J, Dorfman R, McLeod R. Congenital toxoplasmosis transmitted from an immunologically
 166 competent mother infected before conception. Clin Infect Dis. 1996;23(5):1055–60.
- 167 [13] Marty P, Le Fichoux Y, Deville A, Forest H. [Congenital toxoplasmosis and preconceptional maternal
 168 ganglionic toxoplasmosis]. Presse Med. 1991;20(8):387.
- [14] Chemla C, Villena I, Aubert D, Hornoy P, Dupouy D, Leroux B, Bory JP, Pinon JM. Preconception
 seroconversion and maternal seronegativity at delivery do not rule out the risk of congenital
 toxoplasmosis. Clin Diagn Lab Immunol. 2002;9(2):489–90.
- 172 [15] Alavi SM, Alavi L. Treatment of toxoplasmic lymphadenitis with co-trimoxazole: double-blind,
 173 randomized clinical trial. Int J Infect Dis. 2010;14 Suppl 3:e67-69.
- 174 [16] Giakoumelou S, Wheelhouse N, Cuschieri K, Entrican G, Howie SEM, Horne AW. The role of infection
 175 in miscarriage. Hum Reprod Update. 2016;22(1):116–33.

176

- 177
- 178
- 179
- 180

181 <u>TABLE</u>

Table 1. Biological results

Assay performed	11/29/2017	04/04/2018	08/18/2018	09/07/2018	09/13/2018	09/24/2018	11/14/2018
lgG (IU/mL)	< 0.5 ^a	194.9	732.3	1362.3	n/a	1350.9	1096.2
lgG avidity	n/a	5.04%	38.10%	n/a	n/a	n/a	n/a
lgM (index)	0.37 ^b	15.38	4.74	3.04	n/a	3.87	5.01
lgA (index)	n/a	4.2	3	n/a	n/a	n/a	n/a
PCR (products of conception)	n/a	n/a	n/a	n/a	Positive	n/a	n/a
PCR (patient's blood)	n/a	n/a	n/a	n/a	n/a	Negative	n/a

IgG (Architect[®], Abbott Laboratories): negative < 1.6 ; equivocal 1.6 - 2.9 ; positive \ge 3

IgG avidity (Architect[®], Abbott Laboratories): $\ge 60\% \rightarrow$ past infection > 4 months ago

IgM (Architect[®], Abbott Laboratories): negative < 0.50 ; equivocal 0.50 - 0.59 ; positive ≥ 0.60

IgA (Platelia[™], Bio-Rad): negative < 0.8 ; equivocal 0.8 - 1 ; positive ≥ 1

^{*a*} IgG (ADVIA Centaur[®], Siemens): negative < 6.4 ; equivocal 6.4 - 9.9 ; positive ≥ 10

 ${}^{\textit{b}}$ IgM (ADVIA Centaur®, Siemens): negative < 0.9 ; equivocal 0.90 - 0.99 ; positive \geq 1

n/a: not available

182

183

184

185 FIGURE

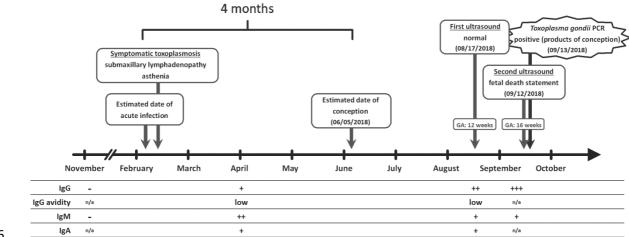





Figure 1: Timeline of the events and important serological findings

188

189 <u>LEGENDS</u>

- **190 Table 1:** Biological results
- 191 Figure 1: Timeline of the events and important serological findings (serological results are expressed
- 192 qualitatively according to the cut-offs of the tests described in Table 1; GA: Gestational age; n/a: not available)

