



Excessive ossification of the bandeau in Crouzon and Apert syndromes

Jebrane Bouaoud, Quentin Hennocq, Giovanna Paternoster, Syril James, Eric Arnaud, Roman H. Khonsari

► To cite this version:

Jebrane Bouaoud, Quentin Hennocq, Giovanna Paternoster, Syril James, Eric Arnaud, et al.. Excessive ossification of the bandeau in Crouzon and Apert syndromes. *Journal of Cranio-Maxillofacial Surgery*, 2020, 48, pp.376 - 382. <10.1016/j.jcms.2020.02.022>. <hal-03490869>

HAL Id: hal-03490869

<https://hal.science/hal-03490869v1>

Submitted on 22 Aug 2022

HAL is a multi-disciplinary open access archive for the deposit and dissemination of scientific research documents, whether they are published or not. The documents may come from teaching and research institutions in France or abroad, or from public or private research centers.

L'archive ouverte pluridisciplinaire **HAL**, est destinée au dépôt et à la diffusion de documents scientifiques de niveau recherche, publiés ou non, émanant des établissements d'enseignement et de recherche français ou étrangers, des laboratoires publics ou privés.



Distributed under a Creative Commons CC BY-NC 4.0 - Attribution - Non-commercial use - International License

“Excessive ossification of the bandeau in Crouzon and Apert syndromes”

Author List:

Jebrane **BOUAOUD**, M.D ^{a, b}; Quentin **HENNOQ**, M.D ^a; Giovanna **PATERNOSTER**, M.D ^c; Syril **JAMES**, M.D ^{c, d}; Eric **ARNAUD**, M.D Ph.D ^{c, d}; Roman H. **KHONSARI**, M.D Ph.D ^{a, c}

- a. Assistance Publique - Hôpitaux de Paris, Service de Chirurgie maxillo-faciale et Chirurgie plastique, Hôpital Universitaire Necker - Enfants Malades; Centre de Référence Maladies Rares MAFACE, Filière Maladies Rares Tête Cou; Université Paris Descartes, Université de Paris; Paris, France.
- b. Assistance Publique - Hôpitaux de Paris, Service de Chirurgie maxillo-faciale et Stomatologie, Hôpital Universitaire Pitié-Salpêtrière, Université Pierre et Marie Curie, Sorbonne Université; Paris, France
- c. Assistance Publique - Hôpitaux de Paris, Service de Neurochirurgie, Unité Fonctionnelle de Chirurgie cranio-faciale, Hôpital Universitaire Necker - Enfants Malades; Centre de Référence Maladies Rares CRANIOST, Filière Maladies Rares Tête Cou; Université Paris Descartes, Université de Paris; Paris, France.
- d. Clinique Marcel Sembat, Ramsay - Générale de Santé, Boulogne-Billancourt, France.

Corresponding author:

Jebrane **BOUAOUD**, M.D, PhD student

Adress : Service de Chirurgie maxillo-faciale et Chirurgie plastique, Hôpital Universitaire Necker - Enfants Malades, 149 rue de Sèvres, 75015 Paris, France

Email : jebrane.bouaoud@gmail.com

Phone# +33142161049

Financial Disclosure Statement: This research did not receive any specific grant from funding agencies in the public, commercial, or not-for-profit sectors.

Presented at: the XVIIIth meeting of the International Society of Craniofacial Surgery in Paris, September 16th-19th, 2019

Short Running Head: Frontal bandeau thickness increases after monobloc

Author's role and participation on the manuscript

Drs Jebrane Bouaoud, Quentin Hennocq and Roman Hossein Khonsari contributed to the conception, design, acquisition, analysis and interpretation of data and the writing of the manuscript.

Drs Giovanna Paternoster and Syril James contributed to the management of the patients.

Dr Eric Arnaud contributed to the management of the patients, to the conception, analysis and interpretation of the data and the writing of the manuscript.

All the authors contributed to the writing of the manuscript and approved the final version.

Introduction

Fronto-facial monobloc advancement (FFMBA) with internal distraction is a central procedure in the management of faciocraniosynostoses (FCS) such as Crouzon and Apert syndromes (CS and AS respectively) (Arnaud et al., 2001; Arnaud and Di Rocco, 2012; Mathijssen, 2015). FFMBA acts on most of the functional and aesthetic issues occurring in *FGFR*-related faciocraniosynostoses, such as intracranial hypertension (Arnaud et al., 2016; Morice et al., 2018), oculo-orbital disproportion (Khonsari et al., 2016; Khonsari et al., 2019; Way et al., 2019), obstructive sleep apnea syndrome (Al-Saleh et al., 2011; Doerga et al., 2016; Khonsari et al., 2016; Mannelli et al., 2019) and facial retrusion with class III occlusion (Forte et al., 2014; Patel and Fearon, 2015). FFMBA is associated with high and specific morbidity (Arnaud and Di Rocco, 2012; Gwanmesia et al., 2015). Per- and post-operative issues have been partly controlled by the use of distraction osteogenesis (Arnaud et al., 2007) but a vast array of complications can still potentially occur (Arnaud et al., 2007).

Interestingly, we have clinically observed an apparent post-operative hyper-ossification of the supra-orbital bar - also known as the 'bandeau' – in FCS (Figure 1). This excess in bone formation could result from the disease itself, but also could be the consequence of FFMBA. This study aimed at assessing the variations in thickness of the supra-orbital bar in a series of patients with CS and AS before and after FFMBA.

Patients and methods

The retrospective study was designed according to the local ethical regulation and approved by the Necker - Enfants Malades ethics committee (Comité d’Ethique de Necker – Enfants Malades, Ethical approval Number 2216445 v 0).

Patients

The diagnoses of CS and AS were suspected based on clinical examination (coronal craniosynostosis midfacial retrusion with hypertelorism) (Staal et al., 2015), and confirmed by screening for *FGFR* mutations. All patients with CS and AS who underwent FFMBA with internal distraction in our team, from 2008 to 2018, with available early post-operative (before distraction), 1 month post-operative, 3 months post-operative, 6 months post-operative and 12 months post-operative digital CT-scans of sufficient quality for thickness analysis were included in the study. The following clinical parameters were collected: age, gender, date of birth, date of the surgical procedure (FFMBA), *FGFR2* mutation status.

Patients assessed for minor craniofacial trauma with no medical history of craniofacial conditions, with a normal head CT-scan, were included as a control group. All patients with developed frontal sinuses were excluded.

Surgical technique and distraction protocol

All procedures were performed by the same surgeon following a standardized protocol as

previously described (*Morice et al., 2018*) (Figure 2).

Briefly, a forehead bony flap was elevated, allowing access to the anterior skull base. After orbital and temporal osteotomies (*Arnaud and Di Rocco, 2012*), bilateral pterygo-maxillary disjunction and mobilization of the face using Rowe maxillary disimpaction forceps was performed. The skull base defect was reconstructed using periosteal flaps (*Morice et al., 2018*). Two pairs of internal distraction devices (cranial and temporo-zygomatic *Arnaud-Marchac* distractors, KLS Martin, Tuttlingen, Germany) were then implanted (*Arnaud et al., 2007*). After a latency period of 5 days, the standard distraction protocol consisted of an advancement of 0.5 mm per day for the four distractors. Both cranial distractors were generally activated up to their maximum range (22 mm). The activation of the tempo-zygomatic distractors was stopped when an occlusal overcorrection or a class I occlusion was obtained. In case of cerebrospinal fluid (CSF) leak, distraction was delayed until resolution and decompressive lumbar punctures were performed during 3 consecutive days. At the end of the distraction period, the flexible activation rods of the devices were pulled off, and the devices themselves were removed after a 5-6 month period necessary for consolidation and the prevention of relapse.

CT measurements and evaluation of bone thickness

1. 2D measurements

2D measurements were performed on sagittal sections from CT-scans according to the Half Maximum Height (HMH) protocol (*Spoor et al., 1993*) using Mimics® Innovation Suite v.21.0 and 3-matic® v.13.0 (Materialise, Leuven, Belgium). The thickness of the frontal bone was

assessed at five locations: (1) **right/left lower supra-orbital point** (5 mm above the right/left supra-orbital ridge), (2) **right/left upper supra-orbital point** (10 mm above the right/left supra-orbital ridge) and (3) **glabella (Figure 3A)**.

2. 3D measurements

The thickness of the frontal bones was furthermore measured and plotted using the Wall Thickness Analysis module of 3-matic® v.13.0 (Materialise, Leuven, Belgium) as previously described (*Khonsari et al.*, 2013). A green-yellow-red (respectively 0-5-10 mm) continuous color map for thickness values was plotted over the surface of the 3D renderings of the supra-orbital rim and frontal bone (Figure 3B).

Statistical assessment

We used two hierarchical linear models in order to account for repeated measurements in single patients and thus non-independent data. A random effect on the intercept was introduced for each individual and for the location of the measurement (right/left/glabella and upper/lower supra-orbital thicknesses). The model coefficients were compared to 0 using Student tests. The predicted variable for linear **model №1** was the quantitative change in frontal bone thickness in non-operated patients (controls or CS or AS). Two other explanatory variables were age at CT-scan and gender. Linear **model №2** was dedicated to the quantitative change of frontal bone thickness in operated patients with CS or AS. Four other explanatory variables were time point of the CT-scan, age at FFBMA, gender and the different *FGFR2* mutations. The significance of

each parameter was defined as $p < 0.05$ (Tables 1-2). Significance meant that the parameter had an effect on the explanatory variable. Assumptions of normality and homoscedasticity of errors were tested. The distributions of sex and age in the CS, AS and Control groups were tested using a logistic model and a linear model respectively. The statistical analyses were performed on **R** 3.3.2 using the *nlme* and *ggplot2* packages.

Results

We included 210 CT-scans from 25 patients with CS (141 scans), 10 patients with AS (44 scans) and 25 control subjects (25 scans).

Of the 141 scans performed on CS children, 26 (18%) were performed before FFMBA. There were 12 boys in the Crouzon group compared to 14 in the control group. The median age at CT-scan in the control group was 32 [4-48] months. The median age at FFMBA in the CS group was 42 [3.80-152] months. The median post-operative follow-up period (corresponding to the latest included post-operative CT-scan) was 12.16 [4.67-16] months. *FGFR2* mutations were found in 20/25 Crouzon children (80%). Among them, the most frequent mutations were Cys342Trp (4/20) and Cys342Tyr (4/20), followed by Ser354Cys (3/20), Phe276Val (2/20), Tyr340His (2/20), Ser347Cys (1/20), Trp290Arg (1/20), Trp290Gly (1/20), Tyr381Asn (1/20) and Cys278Phe (1/20) (Table 3).

Before FFMBA, children with CS had a significantly thicker frontal bone (+0.772 mm +/- 0.312) than controls ($p = 0.017$) (Table 1). Age at CT-scan and sex were not statistically related to frontal bone thickness ($p = 0.943$ and $p = 0.627$). A significant ($p < 0.001$) increase in frontal

bone thickness was reported at 3 months post-operatively (+ 0.637 mm +/- 0.141), 6 months post-operatively (+ 0.910 mm +/- 0.120) and 12 months post-operatively (+ 1.099 mm +/- 0.124) in Crouzon syndrome (Table 2, Figure 4). The post-operative increase in frontal bone thickness was independent of gender but was statistically related to age at FFMBA (- 0.017 mm +/- 0.006; $p=0.031$) and to Phe276Val FGFR2 mutations (- 2.253 mm +/- 0.965; $p=0.048$).

For AS children, 15 (34%) scans were performed before FFMBA. There were 4 (40%) boys in the AS group compared to 14 (56%) in the control group. The median age at FFMBA in the AS group was 26 [15-108] months. The median post-operative follow-up was 12 [3-80] months. FGFR2 mutations were found in 7/10 AS children (70%) corresponding to Ser252Trp (4/7) and Pro253Arg (3/7) mutations (Table 4).

Before FFMBA, children with AS did not have thicker frontal bones (+ 0.141 mm +/- 0.454) than controls ($p = 0.758$) (Table 5). A significant increase in frontal bone thickness was reported at 1 month post-operatively (+ 2.069 mm +/- 0.441, $p < 0.001$), 6 months post-operatively (+ 1.247 mm +/- 0.406, $p=0.003$) and 12 months post-operatively (+ 2.360 mm +/- 0.284, $p < 0.001$) after FFMBA in AS (Table 6, Figure 4). The post-operative increase in frontal bone thickness was statistically related to the age at FFMBA (+ 0.033 mm +/- 0.008; $p=0.031$) but independent of gender and FGFR2 mutations. The Ser252Trp FGFR2 mutation nevertheless seemed to be related to thicker frontal bones after FFMBA (+ 0.916 mm +/- 0.332, $p=0.07$) but larger numbers are required to confirm these trends.

Discussion

The objectives of our study were to assess the post-operative thickness of the frontal bone following FFMBA and to identify influencing factors, based on a retrospective series of infants with CS or AS homogeneously managed by the same surgeon (EA) in a single craniofacial surgery center (Hôpital Universitaire Necker - Enfants Malades, Paris, France).

Controlled reports assessing changes in orbital morphology, orbital volumes, zygoma and maxillary shape, facial growth in patients with CS and AS (Bender et al., 2013), as well as studies assessing the impact of FFMBA on orbital shape, globe position, airway parameters, facial growth, skull and zygomatic arch ossifications are available in the literature (Oyama et al., 2009; Khonsari et al., 2016; Sicard et al., 2018). Interestingly, Oyama et al. (2009) have reported differences in the re-ossification of the skull and zygomatic arches after FFMBA (Oyama et al., 2009). In their study, re-ossification of the coronal gap was considered as satisfactory (bone linkage 75%-100%) in 40.9% of cases whereas a bilateral re-ossification of zygomatic arches was observed in only 27.3% of cases. Furthermore, Hopper et al. (2010), have shown high variability in the amount of bone formed in the pterygo-maxillary region after Le Fort III osteotomies in CS and AS (Hopper et al., 2010). Recently, Cha et al. (2018), have described the case of a nine year-old AS boy who presented a horizontal groove above the supra-orbital bar 8 years after frontal calvaria distraction osteotomy (Cha et al., 2018). Fearon et al. (2018), have studied the long term aesthetic results of the supraorbital bandeau in non-syndromic craniosynostosis repair and noted undesirable bony irregularities such as regional overgrowths producing visible bumps arising from discontinuous bony segments (Fearon et al., 2018). These previous results did not allow differentiating frontal bone re-ossification issues due to the surgical procedure itself – most probably the case in non-syndromic craniosynostoses (Fearon et al., 2018) – or functional factors such as post-operative variations in intra-cranial pressure

(Arnaud et al., 2016) from re-ossification issues due to excessive *FGFR2* activation.

Fibroblast growth factor signaling pathways are involved in the formation of craniofacial mesenchymal osteogenic condensations and have key roles in regulating osteogenesis (Ornitz and Marie, 2015). In CS and AS, early suture fusion may result from an accelerated maturation of sutural osteoblasts (Gorlin, 1997; Marie, 2015). *FGFR2* function is known to be tissue-specific (Holmes et al., 2018) and spatio-temporal variations in *FGFR2* expression patterns have been reported (Britto et al., 2001).

Our results suggest that frontal bone thickening in CS and AS, both before surgery and after FFMBA, results from the interaction of intrinsic – genetics and age – factors with functional factors, among which brain growth and intra-cranial pressure are most probably at the forefront (Luo et al., 2017).

We found that the post-operative increase in frontal bone thickness of AS children was related to the Ser252Trp mutation of *FGFR2* ($p=0.07$). This mutation, which is responsible for nearly two-thirds of AS cases, impairs osteogenesis regulation in FCS (Azoury et al., 2017). However, this is the first report of its interaction with post-operative bone formation. Regarding CS, the uncommon Phe276Val *FGFR2* mutation (Roscioli et al., 2013) was statistically related to thinner post-operative frontal bones. This result is supported by a recent study showing that specific activating *FGFR2* mutations in CS impair reossification of critical size defects in CS mouse models (Alcon et al., 2018).

Regarding age at FFMBA, with the same post-operative delay, an older age at surgery was associated with thicker frontal bones for AS patients. Age at surgery is a factor commonly assessed when evaluating management protocols for craniosynostoses and is still a matter of

controversies (Taylor and Bartlett, 2017). Our study is the first reporting the effect of age at surgery on post-operative bone formation in CS and AS and suggests that earlier procedures are associated with less frontal bone overgrowth for AS.

Thick supra-orbital bars with bony irregularities can indicate secondary surgical corrections (Fearon et al., 2018). Various technique for forehead contouring and reconstruction are available depending on the extent of the deformation, ranging from lipofilling and endoscopic re-surfacing to frontal osteotomies (Capitan et al., 2015).

Despite the inherent limitations due to our retrospective data collection, and the relatively limited number of patients analyzed, our results strongly indicate that children with CS had thicker frontal bones before surgery and that CS and AS children had a significant post-operative increase of the frontal bone thickness.

Conclusion

Craniofacial surgeons should be aware of and inform CS and AS patients that there is a potentially significant increase in frontal bone thickness after FFMBA. Interestingly, specific situations expose to thick post-operative supra-orbital bars, such as AS patients operated on late and/or with Ser252Trp *FGFR2* mutations. Our results suggest that excessive *FGFR2* activation affects the thickness of the frontal bone in FCS, and that FFMBA interacts with this parameter.

References

Al-Saleh S, Riekstins A, Forrest CR, Philips JH, Gibbons J, Narang I: Sleep-related disordered breathing in children with syndromic craniosynostosis. *J Craniomaxillofac Surg* 39:153-157, 2011.

Alcon A, Metzler P, Eswarakumar J, Wilson AT, Steinbacher DM: Osteogenesis of Crouzon-Mutated Cells in an Experimental Model. *J Craniofac Surg* 29:237-242, 2018.

Arnaud E, Di Rocco F: Faciocraniosynostosis: monobloc frontofacial osteotomy replacing the two-stage strategy? *Childs Nerv Syst* 28:1557-1564, 2012.

Arnaud E, Marchac D, Renier D: [Distraction osteogenesis with double internal devices combined with early frontal facial advancement for the correction of facial craniosynostosis. Report of clinical cases]. *Ann Chir Plast Esthet* 46:268-276, 2001.

Arnaud E, Marchac D, Renier D: Reduction of morbidity of the frontofacial monobloc advancement in children by the use of internal distraction. *Plast Reconstr Surg* 120:1009-1026, 2007.

Arnaud E, Paternoster G, James S, Morisseau-Durand MP, Couloigner V, Diner P, Tomat C, Viot-Blanc V, Fauroux B, Cormier-Daire V, Baujat G, Robert M, Picard A, Antunez S, Khonsari R, Pamphile-Tabuteau L, Legros C, Zerah M, Meyer P: [Craniofacial strategy for syndromic craniosynostosis]. *Ann Chir Plast Esthet* 61:408-419, 2016.

Azoury SC, Reddy S, Shukla V, Deng CX: Fibroblast Growth Factor Receptor 2 (FGFR2) Mutation Related Syndromic Craniosynostosis. *Int J Biol Sci* 13:1479-1488, 2017.

Bender CA, Veneman W, Veenland JF, Mathijssen IM, Hop WC, Koudstaal MJ, Wolvius EB: Orbital aspects following monobloc advancement in syndromic craniosynostosis. *J Craniomaxillofac Surg* 41:e146-153, 2013.

Britto JA, Evans RD, Hayward RD, Jones BM: From genotype to phenotype: the differential expression of FGF, FGFR, and TGFbeta genes characterizes human cranioskeletal development and reflects clinical presentation in FGFR syndromes. *Plast Reconstr Surg* 108:2026-2039; discussion 2040-2026, 2001.

Capitan L, Simon D, Kaye K, Tenorio T: Reply: Facial Feminization Surgery: The Forehead. Surgical Techniques and Analysis of Results. *Plast Reconstr Surg* 136:561e-563e, 2015.

Cha BK, Choi DS, Jang IS, Yook HT, Lee SY, Lee SS, Lee SK: Aberrant growth of the anterior cranial base relevant to severe midface hypoplasia of Apert syndrome. *Maxillofac Plast Reconstr Surg* 40:40, 2018.

Doerga PN, Spruijt B, Mathijssen IM, Wolvius EB, Joosten KF, van der Schroeff MP: Upper airway endoscopy to optimize obstructive sleep apnea treatment in Apert and Crouzon syndromes. *J Craniomaxillofac Surg* 44:191-196, 2016.

Fearon JA, Ditthakasem K, Garcia JC, Herbert M: Abandoning the Supraorbital Bandeau in Anterior Craniosynostosis Repairs, for a Single-Segment Reconstruction. *Plast Reconstr Surg* 142:334e-341e, 2018.

Forte AJ, Alonso N, Persing JA, Pfaff MJ, Brooks ED, Steinbacher DM: Analysis of midface retrusion in Crouzon and Apert syndromes. *Plast Reconstr Surg* 134:285-293, 2014.

Gorlin RJ: Fibroblast growth factors, their receptors and receptor disorders. *J Craniomaxillofac Surg* 25:69-79, 1997.

Gwanmesia I, Jeelani O, Hayward R, Dunaway D: Frontofacial advancement by distraction osteogenesis: a long-term review. *Plast Reconstr Surg* 135:553-560, 2015.

Holmes G, O'Rourke C, Motch Perrine SM, Lu N, van Bakel H, Richtsmeier JT, Jabs EW: Midface and upper airway dysgenesis in FGFR2-related craniosynostosis involves multiple tissue-specific and cell cycle effects. *Development* 145:2018.

Hopper RA, Sandercoe G, Woo A, Watts R, Kelley P, Ettinger RE, Saltzman B: Computed tomographic analysis of temporal maxillary stability and pterygomaxillary generate formation following pediatric Le Fort III distraction advancement. *Plast Reconstr Surg* 126:1665-1674, 2010.

Khonsari RH, Hennocq Q, Nysjo J, Sandy R, Haber S, James S, Britto JA, Paternoster G, Arnaud E: Defining Critical Ages for Orbital Shape Changes after Frontofacial Advancement in Crouzon Syndrome. *Plast Reconstr Surg* 144:841e-852e, 2019.

Khonsari RH, Olivier J, Vigneaux P, Sanchez S, Tafforeau P, Ahlberg PE, Di Rocco F, Bresch D, Corre P, Ohazama A, Sharpe PT, Calvez V: A mathematical model for mechanotransduction at the early steps of suture formation. *Proc Biol Sci* 280:20122670, 2013.

Khonsari RH, Way B, Nysjo J, Odri GA, Olszewski R, Evans RD, Dunaway DJ, Nystrom I, Britto JA: Fronto-facial advancement and bipartition in Crouzon-Pfeiffer and Apert syndromes: Impact of fronto-facial surgery upon orbital and airway parameters in FGFR2 syndromes. *J Craniomaxillofac Surg* 44:1567-1575, 2016.

Luo F, Xie Y, Xu W, Huang J, Zhou S, Wang Z, Luo X, Liu M, Chen L, Du X: Deformed Skull Morphology Is Caused by the Combined Effects of the Maldevelopment of Calvarias, Cranial Base and Brain in FGFR2-P253R Mice Mimicking Human Apert Syndrome. *Int J Biol Sci* 13:32-45, 2017.

Mannelli G, Arcuri F, Spacca B, Genitori L, Spinelli G: Respiratory and volumetric changes of the upper airways in craniofacial synostosis patients. *J Craniomaxillofac Surg* 47:548-555, 2019.

Marie PJ: Osteoblast dysfunctions in bone diseases: from cellular and molecular mechanisms to therapeutic strategies. *Cell Mol Life Sci* 72:1347-1361, 2015.

Mathijssen IM: Guideline for Care of Patients With the Diagnoses of Craniosynostosis: Working Group on Craniosynostosis. *J Craniofac Surg* 26:1735-1807, 2015.

Morice A, Paternoster G, Ostertag A, James S, Cohen-Solal M, Khonsari RH, Arnaud E: Anterior Skull Base and Pericranial Flap Ossification after Frontofacial Monobloc Advancement. *Plast Reconstr Surg* 141:437-445, 2018.

Ornitz DM, Marie PJ: Fibroblast growth factor signaling in skeletal development and disease. *Genes Dev* 29:1463-1486, 2015.

Oyama A, Arnaud E, Marchac D, Renier D: Reossification of cranium and zygomatic arch after monobloc frontofacial distraction advancement for syndromic craniosynostosis. *J Craniofac Surg* 20 Suppl 2:1905-1909, 2009.

Patel N, Fearon JA: Treatment of the syndromic midface: a long-term assessment at skeletal maturity. *Plast Reconstr Surg* 135:731e-742e, 2015.

Roscioli T, Elakis G, Cox TC, Moon DJ, Venselaar H, Turner AM, Le T, Hackett E, Haan E, Colley A, Mowat D, Worgan L, Kirk EP, Sachdev R, Thompson E, Gabbett M, McGaughran J, Gibson K, Gattas M, Freckmann ML, Dixon J, Hoefsloot L, Field M, Hackett A, Kamien B, Edwards M, Ades LC, Collins FA, Wilson MJ, Savarirayan R, Tan TY, Amor DJ, McGillivray G, White SM, Glass IA, David DJ, Anderson PJ, Gianoutsos M, Buckley MF: Genotype and clinical care correlations in craniosynostosis: findings from a cohort of 630 Australian and New Zealand patients. *Am J Med Genet C Semin Med Genet* 163C:259-270, 2013.

Sicard L, Hounkpevi M, Tomat C, James S, Paternoster G, Khonsari RH, Arnaud E: Dental consequences of pterygomaxillary dysjunction during fronto-facial monobloc advancement with internal distraction for Crouzon syndrome. *J Craniomaxillofac Surg* 46:1476-1479, 2018.

Spoor CF, Zonneveld FW, Macho GA: Linear measurements of cortical bone and dental enamel by computed tomography: applications and problems. *Am J Phys Anthropol* 91:469-484, 1993.

Staal FC, Ponniah AJ, Angullia F, Ruff C, Koudstaal MJ, Dunaway D: Describing Crouzon and Pfeiffer syndrome based on principal component analysis. *J Craniomaxillofac Surg* 43:528-536, 2015.

Taylor JA, Bartlett SP: What's New in Syndromic Craniosynostosis Surgery? *Plast Reconstr Surg* 140:82e-93e, 2017.

Way BLM, Khonsari RH, Karunakaran T, Nysjo J, Nystrom I, Dunaway DJ, Evans RD, Hayward RD, Britto JA: Correcting Exorbitism by Monobloc Frontofacial Advancement in Crouzon-Pfeiffer Syndrome: An Age-Specific, Time-Related, Controlled Study. *Plast Reconstr Surg* 143:121e-132e, 2019.

Figure legends

Figure 1. Post-operative increase of the supra orbital bar thickness in a 12 years-old girl with Crouzon syndrome height years after the FFMBA with internal distraction. (A) Per operative lateral right and (B) front of views showing this supra orbital bar thickness (green arrow).

Figure 2. Fronto-facial monobloc advancement (FFMBA) with internal distraction surgical technique. A. Pre-operative view on the CT-scan. B, C and D. Schematic representation of per operative steps showing the frontal, temporal, orbital and skull osteotomies with the two pairs of internal distraction devices (cranial and temporo-zygomatic Arnaud-Marchac dis-tractors, KLS Martin, Tuttlingen, Germany) implanted. E. Photography of the procedure at the end the surgery F. post-operative view on the CT-scan after activation of the internal distraction devices showing the advancement of the fronto-facial monobloc.

Figure 3. Thickness measurements performed on the frontal bone using sagittal sections of CT-scans. **A.** (1) right lower supra orbital point (5 mm above the right supra orbital ridge), (2) right upper supra orbital point (10 mm above the right supra orbital ridge), (3) glabella, (4) left lower supra orbital point (5 mm above the left supra orbital ridge) and (5) left upper supra orbital point (10 mm above the left supra orbital ridge). **B.** Green-yellow-red (respectively 0-5-10 mm) continuous color map for thickness values plotted over the 3D rendering of the supra-orbital rim and frontal bone.

Figure 4. Model №2. Evolution of the thickness of the frontal bandeau (in millimeters) in children with Crouzon (left) and Apert (right) syndrome, before surgery and at 1, 3, 6 and 12 months post-op. The values corresponded to the mean thickness according to our model with standard deviation, for the reference class (girls, operated on at 0 years of life, with Cys278Phe mutation for Crouzon syndrome or Pro253Arg for Apert syndrome). The stars correspond to a value significantly different from the pre-op.

Table legends

Table 1. Model №1. The reference class corresponded to controls; the intercept value (3.618) corresponded to the average values of frontal bone thickness values for girls without Crouzon syndrome, at age zero. Children with Crouzon syndrome before FFMBA had a significantly ($p = 0.017$) thicker frontal bone ($+ 0.772 \pm 0.312$) than controls. The standard deviations 'Individual', 'Lower/upper thickness', 'Left/right/glabella' corresponded to the random effects of our hierarchical model. See Figure 1-2 for abbreviations.

Table 2. Model №2. The intercept value (6.350) corresponded to the average values of frontal bone thickness for girls with Crouzon syndrome, immediately after FFMBA, at age zero with no *FGFR2* mutations. A significant ($p < 0.001$) increase in frontal bone thickness was reported at 3 months post-operatively, 6 months post-operatively and 12 months post-operatively. The standard deviations 'Individual', 'Lower/upper thickness', 'Left/right/glabella' corresponded to the random effects of our hierarchical model. See Figure 1-2 for abbreviations.

Table 3. Crouzon syndrome: population and clinical data. sd: standard deviation; see Figures 1-2 for other abbreviations.

Table 4. Apert syndrome: population and clinical data. sd: standard deviation; see Figures 1-2 for other abbreviations.

Table 5. Model №1. The reference class corresponded to controls; the intercept value (2.646) corresponded to the average values of frontal bone thickness for girls without Apert syndrome, at age zero. Children with Apert syndrome before FFMBA did not have a thicker frontal bone ($+0.141 \pm 0.454$) than controls ($p = 0.758$). The standard deviations 'Individual', 'Lower/upper thickness', 'Left/right/glabella' corresponded to the random effects of our hierarchical model. See Figure 1-2 for abbreviations.

Table 6. Model №2. The intercept value (2.186) corresponded to the average values of frontal bone thickness for girls with Apert syndrome, immediately after FFMBA, at age zero with no *FGFR2* mutations. A significant increase in frontal bone thickness was reported at 1 month post-operatively ($p < 0.001$), 6 months post-operatively ($p=0.003$) and 12 months post-operatively ($p < 0.001$). Age at FFMBA ($p=0.031$) was significantly related to the post-operative increase of frontal bone thickness for children with Apert syndrome. The standard deviations 'Individual', 'Lower/upper thickness', 'Left/right/glabella' corresponded to the random effects of our hierarchical model. See Figure 1-2 for abbreviations.

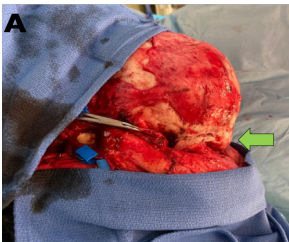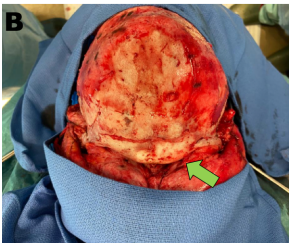

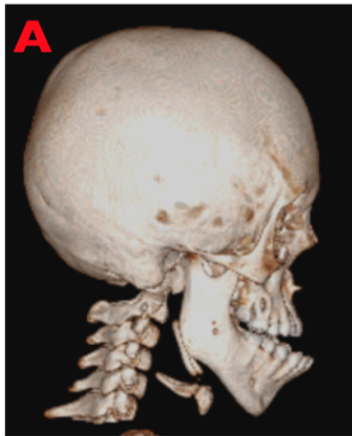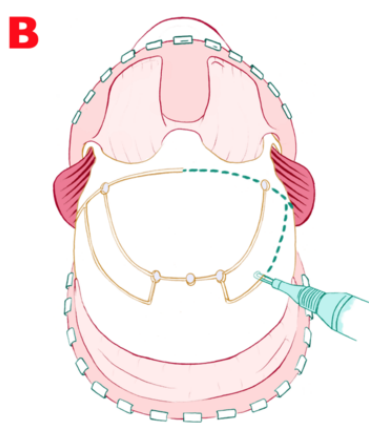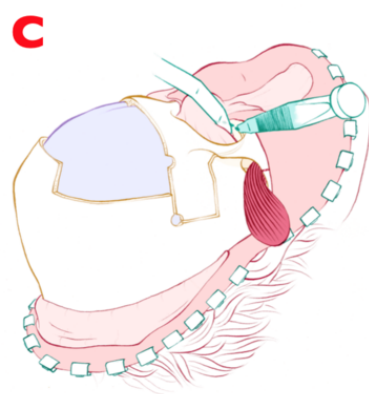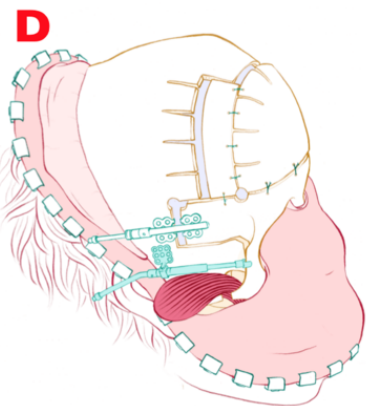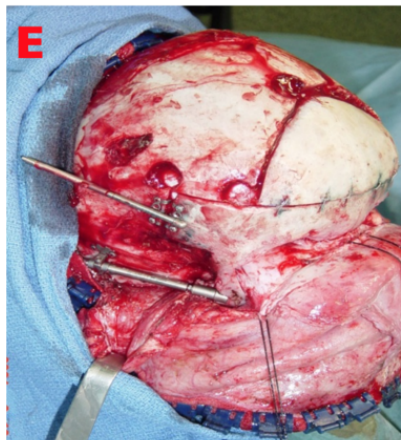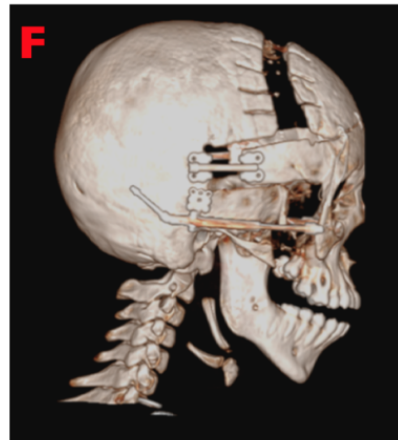

Figure 3

A

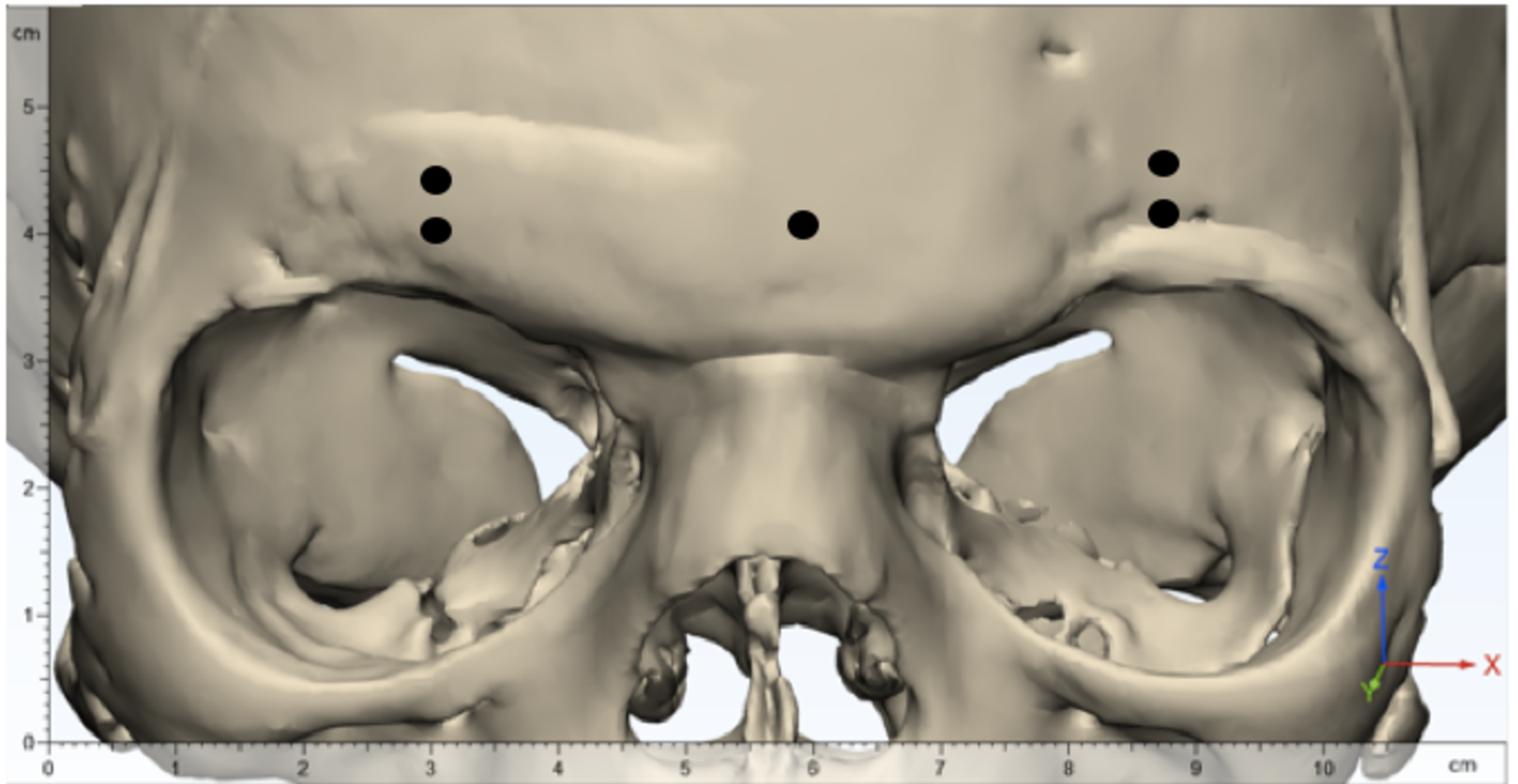

B

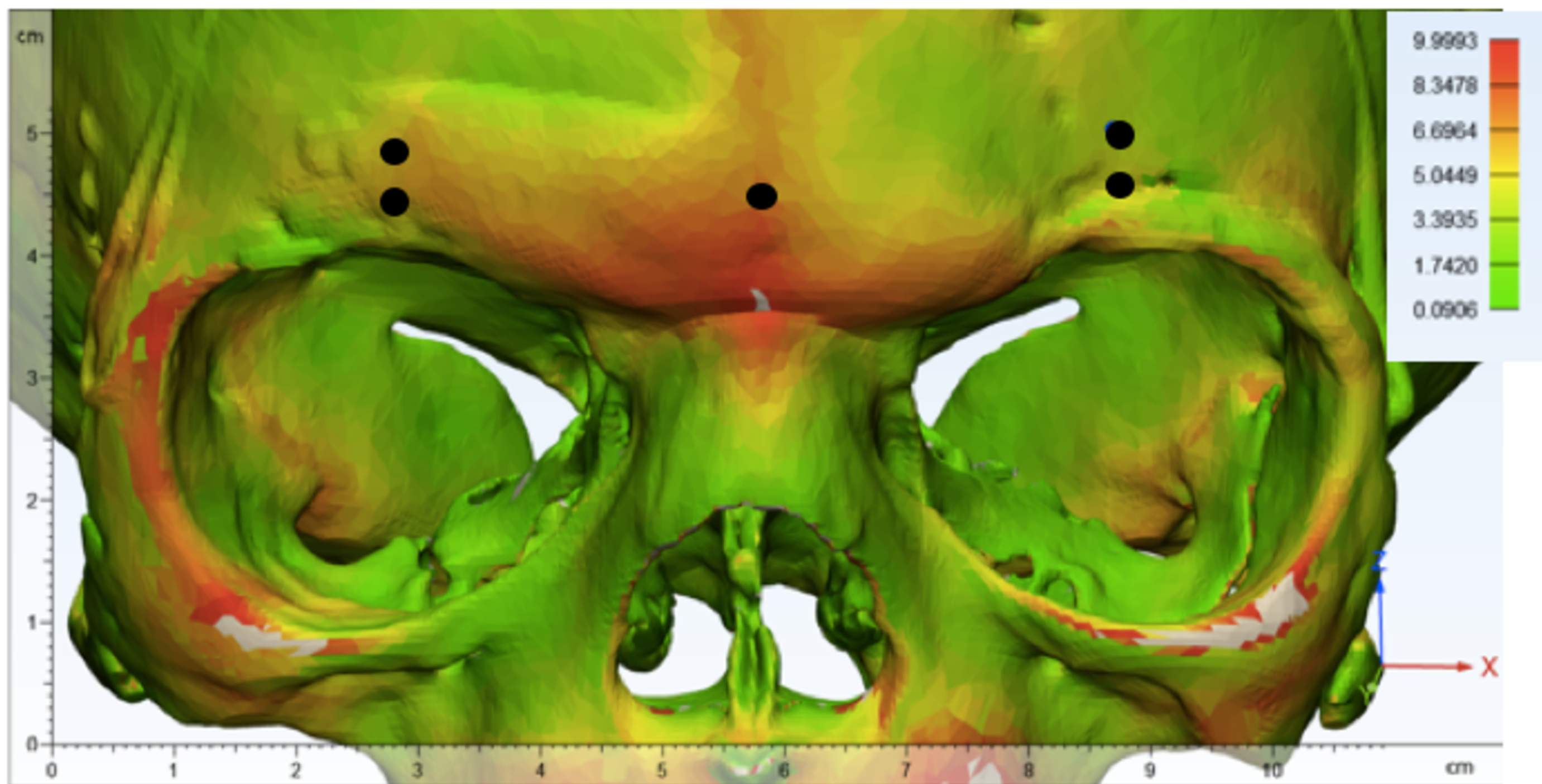

Crouzon syndrome

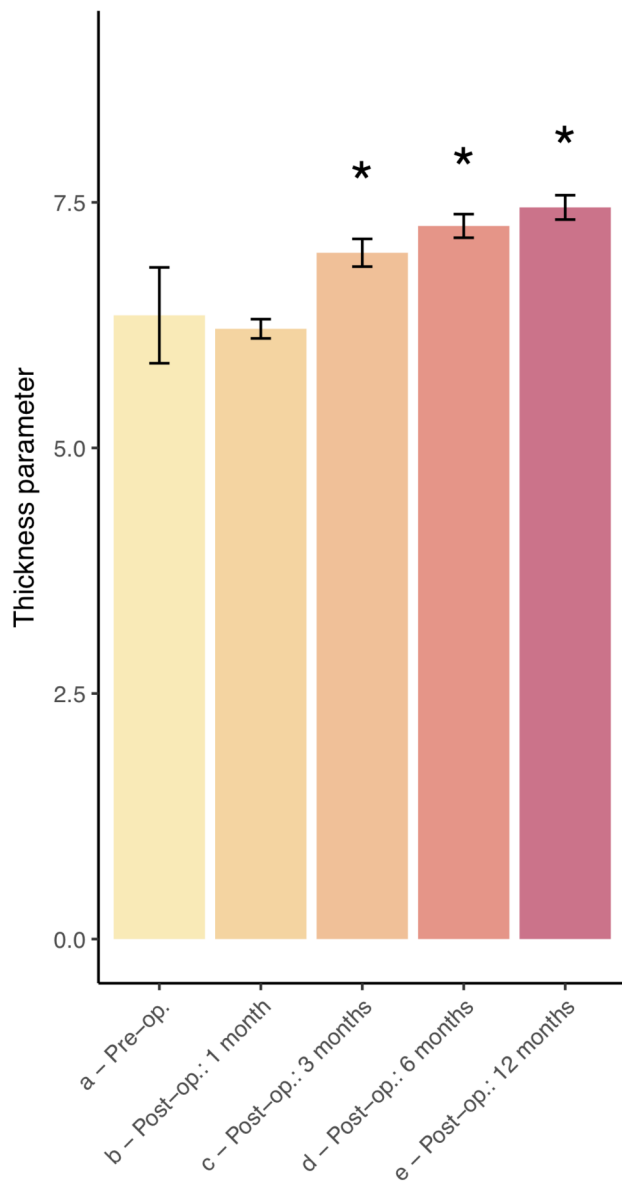

Apert syndrome

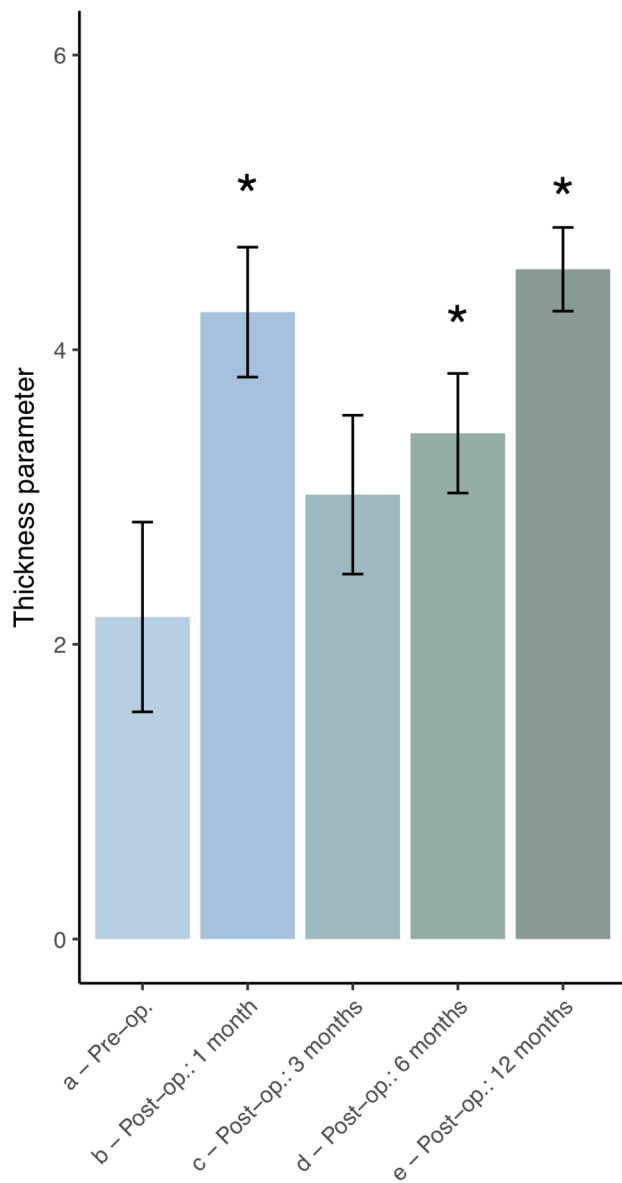

	Frontal bone thickness (mm)	Sd	p-value
Intercept	3.618	0.319	
Individual		0.813	
Lower/upper thickness		0.649	
Left/right/glabella		0.639	
Age at CT-scan	+ 0.000	0.007	0.943
Crouzon syndrome	+ 0.772	0.312	0.017
Gender: boys	- 0.143	0.292	0.627

Table 1. Model №1. The reference class corresponded to controls; the intercept value (3.618) corresponded to the average values of frontal bone thickness values for girls without Crouzon syndrome, at age zero. Children with Crouzon syndrome before FFMBA had a significantly ($p = 0.017$) thicker frontal bone (+ 0.772 +/- 0.312) than controls. The standard deviations ‘Individual’, ‘Lower/upper thickness’, ‘Left/right/glabella’ corresponded to the random effects of our hierarchical model. See Figure 1-2 for abbreviations.

	Frontal bone		
	thickness (mm)	Sd	p-value
Intercept	6.350	0.897	
Individual		0.488	
Lower/upper thickness		0.406	
Left/right/glabella		1.089	
One month post-op.	- 0.137	0.098	0.162
Three months post-op.	+ 0.637	0.141	< 0.001
Six months post-op.	+ 0.910	0.120	< 0.001
Twelve months post-op.	+ 1.099	0.124	< 0.001
Age at FFMBA (months)	- 0.017	0.006	0.031
Gender: boys	- 0.948	0.462	0.074
FGFR2: Cys342Trp	- 0.845	0.891	0.371
FGFR2: Cys342Tyr	- 0.722	0.976	0.480
FGFR2: Phe276Val	- 2.253	0.965	0.048
FGFR2: Ser347Cys	- 2.671	1.171	0.052
FGFR2: Ser354Cys	- 0.806	0.903	0.398
FGFR2: Trp290Arg	- 0.524	1.082	0.641
FGFR2: Trp290Gly	- 1.152	1.099	0.325
FGFR2: Tyr340His	- 0.620	1.089	0.585
FGFR2: Tyr381Asn	+ 0.484	1.116	0.676

Table 2. Model №2. The intercept value (6.350) corresponded to the average values of frontal bone thickness for girls with Crouzon syndrome, immediately after FFMBA, at age zero with

no *FGFR2* mutations. A significant ($p < 0.001$) increase in frontal bone thickness was reported at 3 months postop, 6 months postop and 12 months postop. The standard deviations 'Individual', 'Lower/upper thickness', 'Left/right/glabella' corresponded to the random effects of our hierarchical model. See Figure 1-2 for abbreviations.

Total population (n=50)		Crouzon syndrome	Controls
N (%)		25/50 (50 %)	25/50 (50 %)
Gender: boys		12/25 (48 %)	14/25 (56 %)
Age at FFMBA (months)	Median	42	
	Minimum	3.80	
	Maximum	152	
Number of CT-scans		141	25
	Pre-op.	26/141 (18 %)	
	Post-op. 1 month	59/141 (42 %)	
	Post-op. 3 months	14/141 (10 %)	
	Post-op. 6 months	23/141 (16%)	
	Post-op. 12 months	19/141 (13 %)	
Frontal bone thickness	Mean (sd)	4.54 (1.66)	3.58 (1.35)
	Minimum	0.82	0.75
	Maximum	10.67	6.89
<i>FGFR2</i> mutation		20/25 (80 %)	
	Cys342Trp	4/20 (20 %)	
	Cys342Tyr	4/20 (20 %)	
	Ser354Cys	3/20 (15 %)	
	Phe276Val	2/20 (10 %)	
	Tyr340His	2/20 (10 %)	
	Ser347Cys	1/20 (5 %)	
	Trp290Arg	1/20 (5 %)	

Trp290Gly	1/20 (5 %)
Tyr381Asn	1/20 (5 %)
Cys278Phe	1/20 (5 %)

Table 3. Crouzon Syndrome Population and clinical data. sd: standard deviation; see Figure 1-2 for other abbreviations.

Total population (n=35)		Apert syndrome	Controls
N (%)		10/35 (29 %)	25/35 (71 %)
Gender: boys		4/10 (40 %)	14/25 (56 %)
Age at FFMBA (months)	Median	25.95	
	Minimum	15.27	
	Maximum	108	
Number of CT-scans		44	25
	Pre-op.	15/44 (34 %)	
	Post-op. 1 month	4/44 (9%)	
	Post-op. 3 months	2/44 (5%)	
	Post-op. 6 months	4/44 (9%)	
	Post-op. 12 months	19/44 (43%)	
Frontal bone thickness	Mean (sd)	5.25 (1.83)	3.58 (1.35)
	Minimum	0.63	0.75
	Maximum	10.35	6.89
<i>FGFR2</i> mutation		7/10 (70 %)	
	Ser252Trp	4/7 (57 %)	
	Pro253Arg	3/7 (43 %)	

Table 4. Apert Syndrome population and clinical data. sd: standard deviation; see Figure 1-2 for other abbreviations.

Thickness of the frontal bone			
	(mm)	Sd	p-value
Intercept	2.646	0.376	
Individual		1.049	
Lower/upper thickness		0.528	
Left/right/glabella		1.018	
Age at CT-scan	+ 0.041	0.007	< 0.001
Apert syndrome	+ 0.141	0.454	0.758
Gender: boys	- 0.298	0.410	0.472

Table 5. Model №1. The reference class corresponded to controls; the intercept value (2.646) corresponded to the average values of frontal bone thickness for girls without Apert syndrome, at age zero. Children with Apert syndrome before FFMBA did not have a thicker frontal bone (+ 0.141 +/- 0.454) than controls (p = 0.758). The standard deviations ‘Individual’, ‘Lower/upper thickness’, ‘Left/right/glabella’ corresponded to the random effects of our hierarchical model. See Figure 1-2 for abbreviations.

	Frontal bone thickness (mm)	Sd	p-value
Intercept	2.186	0.644	
Individual		0.000	
Lower/upper thickness		0.002	
Left/right/glabella		0.479	
One month post-op.	+ 2.069	0.441	< 0.001
Three months post-op.	+ 0.830	0.539	0.127
Six months post-op.	+ 1.247	0.406	0.003
Twelve months post-op.	+ 2.360	0.284	< 0.001
Age at FFMBA (months)	+ 0.033	0.008	0.031
Gender: boys	+ 0.298	0.407	0.517
FGFR2: Ser252Trp			
(Ref = Pro2531Arg)	+ 0.916	0.332	0.070

Table 6. Model №2. The intercept value (2.186) corresponded to the average values of frontal bone thickness for girls with Apert syndrome, immediately after FFMBA, at age zero with no *FGFR2* mutations. A significant increase in frontal bone thickness was reported at 1 month postop ($p < 0.001$), 6 months postop ($p=0.003$) and 12 months postop ($p < 0.001$). Age at FFMBA ($p=0.031$) was significantly related to the post-operative increase of frontal bone thickness for children with Apert syndrome. The standard deviations ‘Individual’, ‘Lower/upper thickness’, ‘Left/right/glabella’ corresponded to the random effects of our hierarchical model. See Figure 1-2 for abbreviations.