



HAL
open science

Mutations in the Kinesin-2 Motor KIF3B Cause an Autosomal-Dominant Ciliopathy

Benjamin Cogné, Xenia Latypova, Lokuliyana Dona Samudita Senaratne, Ludovic Martin, Daniel C. Koboldt, Georgios Kellaris, Lorraine Fievet, Guylène Le Meur, Dominique Caldari, Dominique Debray, et al.

► **To cite this version:**

Benjamin Cogné, Xenia Latypova, Lokuliyana Dona Samudita Senaratne, Ludovic Martin, Daniel C. Koboldt, et al.. Mutations in the Kinesin-2 Motor KIF3B Cause an Autosomal-Dominant Ciliopathy. American Journal of Human Genetics, 2020, 106, pp.893 - 904. 10.1016/j.ajhg.2020.04.005 . hal-03490699

HAL Id: hal-03490699

<https://hal.science/hal-03490699>

Submitted on 6 Jun 2022

HAL is a multi-disciplinary open access archive for the deposit and dissemination of scientific research documents, whether they are published or not. The documents may come from teaching and research institutions in France or abroad, or from public or private research centers.

L'archive ouverte pluridisciplinaire **HAL**, est destinée au dépôt et à la diffusion de documents scientifiques de niveau recherche, publiés ou non, émanant des établissements d'enseignement et de recherche français ou étrangers, des laboratoires publics ou privés.



Distributed under a Creative Commons Attribution - NonCommercial 4.0 International License

Mutations in the Kinesin-2 motor *KIF3B* cause an autosomal dominant ciliopathy

Benjamin Cogné^{1,2,19}, Xenia Latypova^{1,2,3,19}, Lokuliyana Dona Samudita Senaratne^{4,19}, Ludovic Martin^{5,19}, Daniel C. Koboldt⁶, Georgios Kellaris³, Lorraine Fievet³, Guylène Le Meur⁷, Dominique Caldari⁸, Dominique Debray⁹, Mathilde Nizon^{1,2}, Eirik Frengen⁴, Sara J. Bowne¹⁰, 99 Lives Consortium, Elizabeth L. Cadena¹¹, Stephen P. Daiger^{10,11}, Kinga Bujakowska¹², Eric A. Pierce¹², Michael Gorin¹³, Nicholas Katsanis^{3,14,15}, Stéphane Bézieau^{1,2}, Simon M. Petersen-Jones¹⁶, Laurence M. Occelli¹⁶, Leslie A. Lyons¹⁷, Laurence Legeai-Mallet^{5,20}, Lori S. Sullivan^{10,20}, Erica E. Davis^{3,14,15,20,*}, Bertrand Isidor^{1,2, 20,*}

1 CHU Nantes, Service de Génétique Médicale, 9 quai Moncoussu, 44093 Nantes CEDEX 1, France

2 Université de Nantes, CNRS, INSERM, l'institut du thorax, F-44000 Nantes, France

3 Center for Human Disease Modeling, Duke University Medical Center, Durham, NC 27701, USA

4 Department of Medical Genetics, Oslo University Hospital and University of Oslo, 0407 Oslo, Norway

5 University of Paris, INSERM U1163, Institut Imagine, 75015 Paris, France

6 The Institute for Genomic Medicine at Nationwide Children's Hospital, Columbus, OH, 43205, USA

7 Service d'Ophthalmologie, Hôtel Dieu, CHU de Nantes, 44093 Nantes, France

8 Service de Pédiatrie, Hôpital Mère-Enfants, CHU de NANTES, 44093 Nantes, France

9 Unité d'Hépatologie pédiatrique, Centre de référence de l'atrésie des voies biliaires et des cholestases génétiques Hôpital NECKER, 75014 Paris, France

10 Human Genetics Center, School of Public Health, Univ. of TX Health Science Center at Houston, Houston, TX 77030, USA

11 Ruiz Dept. of Ophthalmology and Visual Science, Univ. of TX Health Science Center at Houston, Houston, TX 77030, USA

12 Ocular Genomics Institute, Massachusetts Eye and Ear Infirmary, Harvard Medical School, Boston, MA 02114, USA

13 Jules Stein Eye Institute and Dept. of Ophthalmology, Univ. of California Los Angeles, Los Angeles, CA 90095, USA

14 Advanced Center for Translational and Genetic Medicine (ACT-GeM), Stanley Manne Children's Research Institute, Ann & Robert H. Lurie Children's Hospital of Chicago, Chicago, IL 60611 USA

15 Department of Pediatrics, Feinberg School of Medicine, Northwestern University, Chicago, IL 60611 USA

16 Department of Small Animal Clinical Studies, College of Veterinary Medicine, Michigan State University, East Lansing, MI 48824, USA

17 Department of Veterinary Medicine and Surgery, College of Veterinary Medicine, University of Missouri, Columbia, MO 65211, USA

18 Service de Génétique, Hôpital Necker-Enfants Malades, AP-HP, 75015 Paris, France

19 These authors contributed equally to this work

20 These authors contributed equally to this work

* Correspondence:

Dr. Bertrand Isidor, Service de Génétique Médicale, Centre Hospitalier Universitaire de Nantes 1, place Alexis Ricordeau, 44093 NANTES Cedex 01, France. Tel: +33 1 40 08 35 41. Fax: +33 2 40 08 76 47. E-mail: bertrand.isidor@chu-nantes.fr

Dr. Erica E. Davis, Advanced Center for Translational and Genetic Medicine (ACT-GeM), Stanley Manne Children's Research Institute, Ann & Robert H. Lurie Children's Hospital of Chicago; 225 E Chicago Ave, Box 205, Chicago, IL 60611 USA. Tel: +1 312 503 7662. Fax +1 312 503 7343. E-mail: eridavis@luriechildrens.org

ABSTRACT

Kinesin-2 enables ciliary assembly and maintenance as an anterograde intraflagellar transport (IFT) motor. Molecular motor activity is driven by a heterotrimeric complex comprised of KIF3A and KIF3B or KIF3C, and one non-motor subunit, KIFAP3. Using exome sequencing, we identified heterozygous *KIF3B* variants in two unrelated families with hallmark ciliopathy phenotypes. In the first family, the proband presents with hepatic fibrosis, retinitis pigmentosa, and postaxial polydactyly; he harbors a *de novo* c.748G>C, p.Glu250Gln variant affecting the kinesin motor domain encoded by *KIF3B*. The second family is a six-generation pedigree affected predominantly by retinitis pigmentosa. Affected individuals carry a heterozygous c.1568T>C, p.Leu523Pro *KIF3B* variant segregating in an autosomal dominant pattern. We observed a significant increase in primary cilia length *in vitro* in the context of either of the two mutations while variant KIF3B proteins retained stability indistinguishable from wild type. Furthermore, we tested the effects of *KIF3B* mutant mRNA expression in the developing zebrafish retina. In the presence of either missense variant, rhodopsin was sequestered to the photoreceptor rod inner segment layer with a concomitant increase in photoreceptor cilia length. Notably, impaired rhodopsin trafficking is also characteristic of recessive *KIF3B* models as exemplified by an early-onset, autosomal recessive, progressive retinal degeneration in Bengal cats; we identified a c.1000G>A, p.Ala334Thr *KIF3B* variant by genome-wide association study and whole genome sequencing. Together, our genetic, cell-based, and *in vivo* modeling data delineate an autosomal dominant syndromic retinal ciliopathy in humans and suggest that multiple *KIF3B* pathomechanisms can impair kinesin-driven ciliary transport in the photoreceptor.

Key words: *KIF3B*, primary cilia, retinopathy, hepatic fibrosis, kinesin, whole exome sequencing, zebrafish, feline genetics

MAIN TEXT

Kinesin family (KIF) genes encode a superfamily of microtubule-based molecular motors that transport intracellular cargo. Pathogenic variants in KIF-encoding loci have been associated with at least 14 distinct Mendelian disorders in humans, transmitted in both dominant or recessive inheritance fashions¹. One unifying feature of autosomal dominant KIF-related disorders is the primary impact on the central nervous system as evidenced by phenotypes such as intellectual disability (*KIF1A*, MIM: 614255); cortical dysplasia (*KIF2A*, MIM: 615411); spastic paraplegia (*KIF5A*, MIM: 604187), and microcephaly (*KIF11*, MIM: 152950). KIF genes mutated in autosomal recessive disorders also impair neurological development, and have been reported in X-linked intellectual disability (*KIF4A*, MIM: 300521) or syndromic ciliopathies such as Acrocallosal syndrome (*KIF7*, MIM: 200990) and Meckel syndrome (*KIF14*, MIM: 616258).

Kinesin-2 subfamily motors, not currently associated with human disease phenotypes, have an established role in ciliogenesis. These macromolecular complexes ensure anterograde trafficking by ATP-dependent movement from the ciliary base toward the growing end of microtubules. In the context of kinesin-2 ablation, model organisms such as mouse or zebrafish display stunted or absent ciliary formation, leading to broad impairment of primary ciliary functions during vertebrate development².

Protein synthesis does not occur in the cilium; the formation and maintenance of this organelle depends on intraflagellar transport (IFT) of protein cargo along the ciliary axoneme. KIF3A-KIF3B or KIF3A-KIF3C heterodimers and the non-motor kinesin-associated protein (KAP), encoded by *KIFAP3*, operate as the main effectors of kinesin-2 driven trafficking, together with homodimeric KIF17. Ciliopathies, defined as clinical entities caused by defects in ciliary structure or function, share common phenotypic features; these include obesity, hepatic fibrosis, retinitis pigmentosa (RP), cystic kidney disease, polydactyly and intellectual disability.³ Here, we report affected individuals from a small nuclear family and an unrelated six-generation pedigree who harbor heterozygous nonsynonymous *KIF3B* variants and share partially overlapping ciliopathy clinical features.

Individual 1 (family A, II-1; Table 1) is a male born from nonconsanguineous parents of northern European ancestry. At birth, postaxial hexadactyly of both hands and the right foot were observed. At 12 months, he presented with failure to thrive and hepatosplenomegaly. An abdominal ultrasound performed at 18 months showed a dysmorphic liver with dilatation of intrahepatic biliary ducts. A liver biopsy showed micronodular cirrhosis with modification of global hepatic architecture by annular fibrosis and persistence of peripheral biliary neoductules. Cardiac ultrasound showed a bicuspid aortic valve. At 24 months of age, he had esophageal varices, and thrombocytopenia. At 4 years of age, because of suggestive clinical features of a ciliopathy, we performed an ophthalmological exam. The parents only reported their child to have difficulties moving at night. Fundus examination was normal (Figure 1Aa), but the fundus autofluorescence showed a modification of the peripheral autofluorescence and hyperautofluorescent perimacular points. Electroretinograms showed alteration

of the flicker and the scotopic responses (Figure S1). Spectral Domain Optical Coherence Tomography (SD-OCT) analysis showed a normal foveal profile (Figure 1Ac,d). At last ophthalmological examination at the age of 5 years, fundus examination showed retinal thinning with an increase in the visibility of the choroidal vascularization on the retinal periphery and on the temporal macula.

To investigate the genetic etiology of this individual's clinical presentation, we consented the parent-child trio for all subsequent research procedures in accordance with ethical guidelines of Nantes University Hospital (Figure 2A). Array comparative genomic hybridization on the family A proband sample was negative, ruling out the possibility of large copy number variants. Next, we performed exome sequencing of the proband and achieved an average mean target coverage of 86X (Supplemental Methods). We retained variants with at least 9 reads and with a variant read frequency over 20 percent impacting exonic sequences or splice sites (\pm 10bp from the junction) and with an allele frequency $<0.5\%$ in 1000 genomes, genome aggregation database (gnomAD, 123,136 exomes and 15,496 whole genome sequences; accessed on 11/10/2018) and in a local database of 952 exomes. We retained 280 rare variants (Table S1), including 13 that matched an X-linked or a recessive inheritance (homozygous, hemizygous or at least 2 rare variants in the same gene) and 267 that matched a dominant inheritance (single heterozygous variant). We did not identify deleterious variants in any disease-associated gene, and selected 88 variants of uncertain significance that were within an established human genetic disease-associated gene in either OMIM or Orphanet for further consideration (Table S1).

The constellation of clinical phenotypes observed in Individual 1 was suggestive of a ciliary disorder. We therefore overlaid the rare exome sequencing variant set with 303 ciliary genes from the SYSCILIA Gold Standard (SCGSv.1)⁴. We identified five rare heterozygous nonsynonymous variants that intersected with the SCGSv.1 dataset (Table S1). Five variants were heterozygous alleles in genes already causally implicated in recessive ciliopathies. However, one variant in *KIF3B* (GenBank ID: NM_004798.4, c.748G>C, p.Glu250Gln) was absent from gnomAD and predicted to be deleterious by SIFT⁵, PolyPhen-2⁶ and Mutation Taster⁷. Given the important role of *KIF3B* in anterograde IFT in cilia, and localization of this variant to the conserved kinesin motor domain (Figure 2B, C; Figure S2, S3), we tested familial segregation by Sanger sequencing and confirmed that the variant was *de novo*. We excluded false paternity and maternity by analysis of 11 microsatellite markers.

Through the data sharing platform, GeneMatcher⁸, we became aware of another rare *KIF3B* variant that had been identified as a possible cause of RP. This second variant (GenBank ID:NM_004798.4, c.1568T>C, p.Leu523Pro) was found in two samples from a cohort of over 200 families with autosomal dominant RP ascertained in an ongoing study at the University of Texas Health Science Center in Houston.⁹ The two females were originally thought to be unrelated but the identification of rare variants during exome sequencing led to the eventual discovery that they were cousins (family B: IV-4 and V-4; Figure 2A; Table 1; Supplementary Methods). They are part of an

extended Ashkenazi Jewish family that has RP segregating through at least six generations with over 19 affected individuals reported (Figure 2A). There is no evidence of consanguinity in either branch of the family and male-to-male transmission of the disease excludes an X-linked mode of inheritance.

Affected members of family B exhibit classic symptoms of RP, with an average age of onset in the first decade. We performed detailed clinical assessment for five individuals (IV-1, IV-3, V-4, VI-2, and VI-1 [individuals 2-6]; Table 1; Figure 1B). Two members of the family have postaxial polydactyly (IV-8 and V-7), and one individual is reported to have kidney dysfunction (V-I; Table 1). Given their symptoms evocative of a ciliopathy, targeted genetic testing had been done previously on known genes for Bardet-Biedl syndrome (MIM: 209900) and dominant forms of inherited retinal degeneration. No likely pathogenic variants were identified, leading to additional testing by exome sequencing.

Bioinformatic analysis of exome data from family B was done using MendelScan as described,¹⁰ resulting in 28 rare variants shared between both individuals (Table S2). The majority of shared variants were present in multiple individuals in gnomAD, especially Ashkenazi Jewish (n=23 variants with allele frequency >0.05%; 50,040 individuals). The *KIF3B* variant was the only segregating variant absent in gnomAD. We performed segregation analysis of the four variants with the lowest overall incidence in gnomAD (*KIF3B*, *PCNXL3*, *OR4D2* and *TOB1*) in an additional seven family members from the extended pedigree using bidirectional Sanger sequencing (six affected, one unaffected; Figure 2A). The *KIF3B* c.1568T>C, p.Leu523Pro variant was the sole change that segregated with RP in the pedigree. To confirm that the *KIF3B* variant and the disease are not likely to be co-segregating by chance, we calculated a LOD score (logarithm of the odds) for the 14 informative meioses observed across the extended family. The LOD score of 4.2 (odds ratio 16,384:1) is strong statistical evidence supporting the *KIF3B* change as the cause of disease in the family. p.Leu523Pro is located in the coiled coil domain of *KIF3B* at a position conserved throughout vertebrates (Figure 2B,C, Figure S2, S3), is predicted to be pathogenic by SIFT,⁵ PolyPhen-2⁶ and Mutation Taster⁷ and is absent from all available databases, including gnomAD.

To characterize the cellular phenotypes induced by the dominantly-inherited *KIF3B* variants identified in humans, we evaluated primary cilia length in skin fibroblasts isolated from individual 1 (family A; Supplementary Methods). We cultured fibroblasts under standard protocols of serum deprivation for 24 h to promote primary cilium elongation¹¹⁻¹³. We fixed case and age-matched control cells, and immunolabeled γ -tubulin and ARL13b as markers of the basal body and ciliary axoneme, respectively (Figure 3A; Table S3). We first noted that the proportion of ciliated cells from individual 1 was similar to those from the age-matched control (>90%; n=66/72 and n=147/153 fibroblasts/condition isolated from age-matched control and individual 1, respectively; Figure 3B). Next, we found that the primary cilia length was increased significantly in fibroblasts from individual 1 compared to age-matched control fibroblasts (36% average increase in case versus control cilia; p<0.0001; Figure 3C).

To validate the cilia length abnormalities observed in primary fibroblasts from individual 1, we evaluated the effect of *KIF3B* variants from both families in a ciliated context using hTERT-RPE1 cells, a commonly used immortalized retinal pigment epithelial cell line. We transfected C-terminally myc-tagged vectors encoding either WT or variant *KIF3B* (p.Glu250Gln; p.Leu523Pro or p.Val435Ile [negative control, rs41288638; 230/276,748 alleles in gnomAD]), fixed cells at 24 hours post-transfection, performed immunostaining with γ -tubulin and ARL13B, and measured cilia length (Supplemental Methods; Tables S3, S4). We observed no significant differences in primary cilia length between cells transfected with empty vector, *KIF3B-WT-myc* or *KIF3B-p.Val435Ile-myc* constructs (Figure 3D, E). However, we detected a significant increase in primary cilia length for both case-associated variants compared to WT *KIF3B* (9% increase in p.Glu250Gln cells vs control, $p < 0.01$; and 13% increase in p.Leu523Pro cells versus control, $p < 0.0001$; Figure 3D, E). Notably, immunoblotting of myc-tag in whole-cell protein lysates isolated from transiently transfected HEK293 cells expressing *KIF3B-myc* variant constructs showed no significant differences in *KIF3B* protein levels compared to the *KIF3B-WT-myc* transfected condition (Supplemental Methods; Figure S4; Table S3).

To investigate further the stability of *KIF3B* protein harboring p.Glu250Gln or p.Leu523Pro, we monitored protein levels in a time course study after exposure to a protein synthesis inhibitor (Supplementary Methods; Table S3). We transiently transfected HEK293 cells with control and mutant *KIF3B-myc* constructs, and treated cells with cycloheximide (50 μ m for 2 and 4 hours before protein harvest). Consistent with our initial results (Figure S4), we found no significant difference in *KIF3B-myc* protein levels across conditions exposed to cycloheximide for up to 4 hours (Figure 3F-4J). These data support the notion that *KIF3B* protein harboring p.Glu250Gln or p.Leu523Pro do not undergo rapid degradation. Together, the cilia length and protein stability data indicate that primary cilia are markedly altered in the context of both *KIF3B* p.Glu250Gln and p.Leu523Pro variants but not for the *KIF3B* p.Val435Ile variant, supporting the specificity of this organellar defect.

To establish further a functional link between altered ciliary structure and overlapping human phenotypes observed in individuals with *KIF3B* variants, we considered prior knowledge from *in vivo* models of *KIF3B* dysfunction. *Kif3b* mouse models harboring a gene-trapped locus deleting a portion of exon 1 are embryonic lethal in homozygosity¹⁴⁻¹⁶. A *Cre-loxP* conditional knockout mouse showed that loss of *Kif3b* results in a rapid photoreceptor degeneration associated with opsin mislocalization to rod inner segments, but *Kif3b*^{-/+} animals are viable and display no detectable retinal phenotypes¹⁷. Additionally, *kif3b*^{-/-} zebrafish models carrying an NM_001100145.1: c.1105C>T, p.Gln369* encoding mutation display either absent or significantly reduced cilia length in multiple tissue types¹⁸, contrary to our observations from *KIF3B* mutant primary fibroblasts with elongated cilia (Figure 3A,B).

Moreover, as part of ongoing work to identify the molecular basis of clinically relevant traits in the domestic cat, we identified a nonsynonymous *KIF3B* change,

ENSFCAT00000022266:c.1000G>A, p.Ala334Thr as the likely cause of a recessive progressive retinal atrophy in the Bengal cat¹⁹ (Supplemental Note). We performed a genome-wide association study on 98 Bengal cats to localize an associated region on cat chromosome A3 (Supplementary Methods; Figure 4A; Table S5), and overlaid these data with whole genome sequencing data from a trio of cats from the Bengal research colony (Table S6). The *KIF3B* p.Ala334Thr-encoding change was the sole variant that segregated with disease; and is predicted to impair the kinesin motor domain (Figure S5). Importantly, we observed rhodopsin mislocalization to photoreceptor inner segments in *KIF3B*^{-/-} mutant kittens as early as 8 weeks of age, consistent with structural and functional photoreceptor degeneration¹⁹ (Figure 4B; Supplementary Note; Supplementary Methods). Together, our *in vitro* data and *in vivo* observations from recessive *KIF3B* vertebrate models argue against a haploinsufficiency model for the affected humans in our study.

To pursue the possibility of a dominant pathogenic effect for the p.Glu250Gln and p.Leu523Pro changes, we introduced mutant mRNAs into the developing zebrafish (Supplementary Methods; Table S4). The zebrafish genome encodes a single *KIF3B* ortholog (GRcZ11), for which the encoded protein (NP_001093615.1) has 78% identity and 87% similarity to that of human (NP_004789.1). Importantly, ablation of each of *kif3b* and its cognate kinesin-2 effectors encoded by *kif3a* and *kif3c* have been characterized previously in the zebrafish retina and perform similar trafficking functions to mammalian counterparts¹⁸. We and others have shown that alteration of numerous genes involved in retinal degeneration can give rise to microphthalmia in zebrafish²⁰⁻²². As an initial test of the impact of either missense change on KIF3B function, we injected 100 pg WT or mutant *KIF3B* mRNA into embryos at the one-to-four cell stage and evaluated them live at 3 days post-fertilization (dpf) for external optic area in lateral bright field images using automated imaging and image analysis platforms (Supplementary Methods). We found no significant differences in eye size for clutches injected with p.Leu523Pro- or p.Val435Ile-encoding mRNA versus either WT or uninjected controls (Figure S6A,B). However, we observed marked lethality induced by p.Glu250Gln and assessed the effects of progressively decreasing amounts of mutant mRNA (50 pg, 25 pg, and 10 pg). The highest non-lethal doses resulted in a significant, dose-dependent, and reproducible reduction in eye area (19% reduction vs WT-injected at 50 pg; $p < 0.0001$; Figure S6C), an observation that persisted when normalized to larval body length to control for any possible developmental delay (Figure S6D). Co-injection of a 2:1 stoichiometric ratio of 100 pg WT with 50 pg p.Glu250Gln mRNA restored eye size to normal (not significantly different from equivalent doses of either WT or p.Glu250Gln alone; Figure S6A, B), supporting the specificity of p.Glu250Gln effect on eye morphology.

We hypothesized that the observed microphthalmia was caused by excessive cell death in the retina. In zebrafish and other vertebrates, the developing retina undergoes several waves of apoptosis which are necessary for the establishment of the retinal neuron networks. The first wave arises around 3 dpf, slows down at 5 dpf and the second wave takes place at 7dpf²³. We evaluated apoptosis in

retinal sections at 5 dpf by counting terminal deoxynucleotidyl transferase dUTP nick-end labeling (TUNEL) positive cells (Supplementary Methods). We found no significant differences between larvae injected with either WT, p.Val435Ile- or p.Leu523Pro-encoding mRNA compared to uninjected controls. However, we observed a modest but significant increase in apoptotic cells in larvae injected with p.Glu250Gln-encoding mRNA (50 pg; $p < 0.05$; Figure S7A,B) which is concordant with the microphthalmia phenotype observed in this condition (Figure S6).

In the zebrafish retina, Kif3b plays a role in photoreceptor formation and function through the connecting cilium that is specific to low light intensity (scotopic) detection facilitated by rod cells¹⁸. Further, *kif3b* mutants have documented defects in rhodopsin transport, consistent with other kinesin-2 mutants such as *kif3a*^{-/-}¹⁸. To determine whether zebrafish larvae with heterologous expression of mutant human *KIF3B* display defects in photoreceptor integrity, we evaluated rhodopsin localization in retinal sections at 5 dpf (Supplementary Methods; Table S3). We found no detectable differences between larvae injected with either WT or p.Val435Ile-encoding mRNA compared to uninjected controls (Figure 5A,B,C). However, we observed a significant increase of rhodopsin in the rod inner segment for p.Leu523Pro (100 pg; $p < 0.001$), and to a greater extent, p.Glu250Gln-encoding (50 pg; $p < 0.0001$), versus WT mRNA (repeated with similar results, investigator masked to experimental condition; Figure 5A,B,C). Consistent with the eye area studies, co-injection of 100 pg WT human *KIF3B* mRNA rescued the rhodopsin mislocalization defects of both variants such that they were indistinguishable from uninjected controls (Figure 5A,C)

We next wondered whether the observed rhodopsin mislocalization was coincident with altered cilia length in zebrafish with ectopic expression of *KIF3B* mutant mRNAs. To paint photoreceptor connecting cilia, we performed antibody staining of transverse cryosections from 5 dpf larvae with two ciliary markers, acetylated α -tubulin and IFT52, and measured length of structures with double labeling (Supplementary Methods; Figure 5D; Table S3). We found no significant differences in connecting cilium length between larvae injected with either WT or p.Val435Ile encoding mRNA compared to uninjected controls (Figure 5E,F). However, we observed a significant elongation of connecting cilia for p.Leu523Pro- (100 pg; $p < 0.0001$) and p.Glu250Gln-encoding (50 pg; $p < 0.0001$), versus WT mRNA (repeated with similar results; Figure 5E,F). We detected no differences in length measurements when acetylated α -tubulin and IFT52 signal was assessed individually, arguing against sequestration of IFT-B components as the molecular mechanism underpinning the long cilia phenotype (Figure S8). In aggregate, these data reinforce the relevance of *KIF3B* function to photoreceptor integrity and opsin trafficking in rod photoreceptors and support the pathogenicity of p.Glu250Gln and p.Leu523Pro.

The molecular motor is essential for kinesin complexes to move along microtubules in an ATP-dependent manner²⁴ and multiple dominant pathogenic amino acid substitutions in kinesin genes have been identified in this domain. The Glu250 position is an ultra-conserved residue in 41/42 human kinesin motor domain protein sequences, except KIF26B (Figure S2) and vertebrate KIF3B orthologs

(Figure 2C). This residue was substituted by a lysine in *KIF1A* (NM_001244008.1: c.757G>A, p.Glu253Lys) in two individuals with neuroanatomical phenotypes described by Lee *et al.*²⁴ Notably, individuals carrying this variant exhibited a severe phenotype, consistent with the more acute presentation of individual 1 (family A) in our study. Five cases with substitutions of the equivalent residue in *KIF5C* by a Lys or Val were also reported.²⁵ Rice *et al.* observed that when the glutamic acid was substituted by alanine (p.Glu236Ala), the ATPase activity of the kinesin was reduced at least 1,000-fold²⁶. Hence, this variant might act in a dominant manner by altering the ability of the KIF3A/B heterodimer to move along the ciliary microtubules, disorganizing ciliogenesis and thus causing the augmented primary cilia length of the fibroblasts of individual 1 (Figure 3).

Kittens homozygous for the *KIF3B* mutation showed a rapid loss of photoreceptors. KIF3B immunolabeling showed that initially the mutant protein was detectable in the region of inner and outer segments; however, with progressive degeneration of both layers and loss of photoreceptor nuclei Kif3b immunoreactivity was no longer detectable (Figure 4B). This loss of immunoreactivity was accompanied by pronounced mislocalization of rhodopsin. Abnormal trafficking of opsin to the outer segment with retention in the inner segment and cell body has been reported in a number of retinal degeneration conditions including RP in humans and animal models²⁷⁻³³. The *KIF3B* p.Ala334Thr variant in the Bengal cat might not totally ablate protein function resulting in a recessive retinal phenotype, in contrast to previously reported zebrafish and mouse recessive *KIF3B* mutants that are embryonic lethal^{14-16,34,35}. Further studies are required to investigate impact of p.Ala334Thr on cilia length and KIF3B protein stability in the feline retina.

The ciliopathies are known for exhibiting variable expressivity of endophenotypes³⁶, and this phenomenon is exemplified by the two pedigrees in our study and the Bengal cat. Inter- and intra-familial variability within this disease spectrum has been attributed to allelism at the same locus³⁷; second-site modification in *trans*³⁸; and for dominant disorders, variable expression of the wild-type allele³⁹. Two different KIF3B protein domains are impacted by each of the deleterious variants characterized by this study (kinesin motor, family A vs coiled coil domain, family B), leading us to speculate that allele effect could be sufficient to drive phenotype differences between the two families. Our *in vivo* assessment of rhodopsin trafficking in the zebrafish retina supports this posit (Figure 5). However, we cannot exclude the possibility that the family A proband has an exacerbated syndromic phenotype due to genetic interaction with additional variation in other loci that interact either directly or indirectly with *KIF3B*. We recognize that a limitation of this study is the fact that only coding regions were queried for variation; whole genome sequencing will be required to obtain a complete list of contributory sites that determine phenotype in both families.

In conclusion, our study adds to the repertoire of ciliary genes that result in human pathology and characterize at clinical and molecular levels a ciliopathy hallmarked by RP, polydactyly and liver fibrosis likely caused by an alteration of kinesin-2 driven transport. Most ciliopathies, especially those caused by IFT motor or raft proteins, are autosomal recessive disorders⁴⁰⁻⁴². However, we add another

exception to this paradigm by reporting humans who harbor dominant *de novo* or inherited heterozygous variants placing them in the class of dominant ciliopathies inclusive of conditions such as polycystic kidney disease (MIM: 173900) and orofacial digital syndrome (MIM: 311200).

ACKNOWLEDGEMENTS

We are grateful to the families who participated in this study. We thank Kevin Adams, Westley Heydeck, Julien Philippe, for technical support and advice. We thank Brian Perkins for the IFT52 antibody, and his assistance with zebrafish antibody staining protocols. We also thank Stefan Scholz and Elisabet Teixeira from UFZ as well as Tobias Kießling from "Scientific Software Solutions" (www.tks3.com) for use and assistance with FishInspector software. This work was supported by US National Institutes of Health grants HD042601 (N.K.), GM121317 (N.K.), DK072301 (N.K. and E.E.D.) and EY007142 (S.P.D), and by grants from the Foundation Fighting Blindness USA (S.P.D.) and the William Stamps Farish Fund (S.P.D.). N.K. is a Distinguished Valerie and George D. Kennedy Professor. N.K. is a paid consultant for and holds significant stock of Rescindo Therapeutics, Inc. This project was funded in part previously by the National Center for Research Resources R24 RR016094 and the Office of Research Infrastructure Programs OD R24OD010928, the Phyllis and George Miller Feline Health Fund, Center for Companion Animal Health, School of Veterinary Medicine, University of California – Davis (2007-38-FM, 2008-08-F); the Winn Feline Foundation (MT07-012, W12-022) Cat Health Network (D12FE-509) (LAL). We appreciate the dedicated assistance of Bengal cat breeders for their participation in the research. SMPJ is funded by the Myers-Dunlap Endowment at Michigan State University. This work was supported by grants from the National Eye Institute [R01EY012910 (EAP), R01EY026904 (KMB/EAP) and P30EY014104 (MEEI core support)], and the Foundation Fighting Blindness (EGI-GE-1218-0753-UCSD, KMB/EAP).

DECLARATION OF INTEREST

The authors declare no competing interests.

FIGURE LEGENDS

Figure 1. Individuals harboring nonsynonymous *KIF3B* variants display retinal phenotypes.

(A) Ophthalmological examination of individual 1 (family A) who harbors a *de novo* c.748G>C; p.Glu250Gln *KIF3B* variant.

- a. Ophthalmological fundus imaging of the right and the left eyes;
- b. Fundus autofluorescence imaging of the right and the left eyes;
- c. Spectral domain optical tomography of the right fovea. Scale: 1 mm.
- d. Spectral domain optical tomography of the left fovea. Scale: 1 mm.

Refraction was performed under cycloplegia with chlorhydrate of cyclopentolate 0.5% (Alcon, Rueil-Malmaison, France). Optical coherence tomography (OCT) analysis and the autofluorescence fundus imaging were conducted with an OCT spectral domain (Heidelberg Engineering, Spectralis HRA-OCT).

(B) Ophthalmological examination of individual VI-2 (family B) who harbors a c.1569T>C; p.Leu523Pro *KIF3B* variant. White arrows indicate retinal pigments characteristic of retinitis pigmentosa.

- a. Ophthalmological fundus imaging of the right and the left eyes;
- b. Fundus autofluorescence imaging of the right and the left eyes;
- c. Spectral domain optical tomography of the right fovea. Scale: 1 mm.
- d. Spectral domain optical tomography of the left fovea. Scale: 1 mm.

Figure 2. Heterozygous nonsynonymous variants in *KIF3B* segregate with ciliopathy phenotypes in dominant pedigrees.

(A) Pedigrees of families A and B with segregation of *KIF3B* variants. Filled circles and squares represent affected female or male individuals, respectively; unfilled circles and squares represent unaffected female or male individuals, respectively. Deceased individuals are indicated by diagonal lines. Exome sequencing was performed for individuals marked with an arrow. Individual genotypes at the *KIF3B* locus are indicated in blue. All affected individuals in family B carried the *KIF3B* c.1568T>C, p.Leu523Pro encoding variant (IV-1, IV-3, IV-4, IV-6, V-4, V-7, VI-1, VI-2) but the unaffected individual (V-3) was WT.

(B) Schematic of *KIF3B* gene organization and protein domains. Untranslated exons, white boxes; translated exons, black boxes; red arrows and arrow heads, *KIF3B* variants identified in humans; Kinesin motor, coiled coil and globular domains (UniProtKB, PROSITE annotations, GenBank: NP_004789.1) are indicated.

(C) Conservation of 40 amino acid blocks impacted by nonsynonymous changes shown with a multiple sequence alignment (Clustal W v1.81) of 25 species sorted by pairwise identity. Red boxes, variant residues; blue shading of amino acids from dark to light represents most to least conserved, respectively. UniProtKB identifiers: *Homo sapiens*, O15066; *Macaca mulatta*, F6S877; *Gorilla gorilla*, G3RAF7; *Mustela putorius furo*, M3Z2F0; *Canis lupus familiaris*, E2QUS2; *Loxodonta africana*, G3T0G8; *Callithrix jacchus*, F7IBN6; *Ailuropoda melanoleuca*, G1M429; *Felis catus*, A0A2I2UKW2; *Sus scrofa*, F1S519; *Bos taurus*, F1N020; *Mus musculus*, Q61771; *Ovis aries*, W5NZV7; *Rattus norvegicus*, D3ZI07; *Monodelphis domestica*, F6RWN1; *Sarcophilus harrisii*, G3WA27; *Cavia aperea*, ENSCAPP00000010080 (ensembl, UniProtKB identifier not available); *Gallus gallus*, Q5F423; *Xenopus tropicalis*, F6R640; *Oryctolagus cuniculus*, G1U1D0; *Danio rerio*, F1QN54; *Oryzias latipes*, H2LAE9; *Ciona intestinalis*, F7B875; *Drosophila melanogaster*, P46867; *Saccharomyces cerevisiae*, P28742.

Figure 3. *KIF3B* p.Glu250Gln and p.Leu523Pro variants increase primary cilia length.

(A) Representative confocal images of primary human fibroblasts from the family A proband. Cells were methanol-fixed and immunostained with anti-ARL13b rabbit polyclonal antibody (red) and anti- γ -tubulin mouse IgG1 monoclonal antibody (green), and mounted with DAPI-Fluoromount G (blue) as markers of the primary cilium, basal body and nuclei, respectively. Scale bars: 10 μ m (top row) and 1 μ m (bottom row). See Table S3 for details about antibodies used.

(B) Frequency of ciliated cells in primary skin fibroblasts from individual 1 (family A) and a matched control.

(C) Quantification of the primary cilia length measured on cells from a matched human control ($4.55 \pm 0.11\mu\text{m}$, $n=82$) and individual 1 (family A) primary fibroblasts ($6.20 \pm 0.08\mu\text{m}$, $n=141$). For panels B and C, six random images were assessed for each of control and affected; two independent replicates.

(D) Representative confocal images of hTERT-RPE1 cells transiently transfected with pCS2⁺-*KIF3B-myc* vectors and immunostained with anti-ARL13b (red) and anti- γ -tubulin (green) and mounted with DAPI-Fluoromount G as markers of the primary cilium, basal body and nuclei, respectively. Scale bars: 10 μm (top row) and 1 μm (bottom row).

(E) Quantification of primary cilia length of hTERT-RPE1 cells transiently transfected with pCS2⁺-empty ($3.40 \pm 0.09\mu\text{m}$, $n=166$), pCS2⁺-*KIF3B-WT-myc* ($3.43 \pm 0.06\mu\text{m}$, $n=302$), pCS2⁺-*KIF3B-p.V435I-myc* ($3.38 \pm 0.09\mu\text{m}$, $n=233$), pCS2⁺-*KIF3B-p.E250Q-myc* ($3.73 \pm 0.07\mu\text{m}$, $n=341$), pCS2⁺-*KIF3B-p.L523P-myc* vectors ($3.89 \pm 0.07\mu\text{m}$, $n=303$). Data are collected from six independent replicate experiments.

(F) Western blot analysis of myc tag (*KIF3B* protein levels) and actin in HEK293 cells transiently transfected with pCS2⁺-*KIF3B-myc* vectors and exposed 48h post transfection to 50 μM cycloheximide for 0, 2 and 4h.

(G-J) Quantitative analysis of immunoblotting results shown in panel F; myc tag (*KIF3B* protein levels) was normalized to actin in transiently transfected HEK293 cells and data are shown relative to pCS2⁺-*KIF3B-WT-myc* vector. Performed in biological triplicates.

Data in all panels represent mean \pm s.e.m. Statistical comparisons were performed with two-tailed unpaired t-test (GraphPad PRISM software). ns, not significant, ** $p < 0.01$; *** $p < 0.0001$.

Figure 4. A recessive c.1000G>A, p.Ala334Thr mutation in *KIF3B* is a likely cause for progressive retinal atrophy in Bengal cats.

(A) Manhattan plot of GWAS for cat progressive retinal atrophy. After Bonferroni correction, several SNPs on cat chromosome A3 suggest a significant association with Bengal cat progressive retinal atrophy (Table S5). Cat chromosome A3 has genes homologous to human chromosome 20.

(B) Morphological and cellular changes as analyzed by immunohistochemistry. Left panel, anti-Kif3b antibody labels the region of the photoreceptor inner segment (IS) in wild type cats. Similar labeling was detectable in sections from 8-week old *KIF3B* homozygous mutants, but not in sections from 20-week old mutant kittens. See Table S3 for details of antibodies used. Central panel, combination staining of the cone markers peanut agglutinin (PNA; cone sheath) with cone ML opsin (MLO). Cone morphology in *KIF3B* mutants at 8 weeks appears relatively normal but by 20 weeks there was distortion and stunting of outer segments with reduced ML opsin labeling. By 34 weeks of age only short residual PNA labeling material remained with reduced ML opsin labeling. The outer nuclear layer (ONL) was progressively thinned. Right panel, labeling with a rhodopsin marker (RetP1).

Rhodopsin is mislocalized in mutants to the inner segment as early as 8-weeks of age then mislocalized to the outer nuclear layer cells bodies and synaptic terminals by 20-weeks. The rod inner and outer segments (OS) also showed some degeneration with disease progression.

Figure 5. Retinal phenotypes in zebrafish larvae with heterologous mutant *KIF3B* expression.

(A) Representative images of optic sections obtained from 5 dpf larvae and immunostained with anti-rhodopsin mouse monoclonal antibody (green) and Hoechst stain (blue). Dashed boxes indicate insets (right; with and without Hoescht). Dashed curved lines in insets demarcate rod inner segment (RIS). Scale bar: 50 μ m, with equivalent scaling for each condition.

(B) Schematic of the zebrafish larval eye (left). GCL, ganglion cell layer; INL, inner nuclear layer; ONL, outer nuclear layer; ON, optic nerve. Schematic to indicate measurement of rhodopsin intensity in RIS of optic sections obtained from 5 dpf larvae (center). Area of interest is within yellow dashed lines; ROS, rod outer segment. Schematic of a rod photoreceptor (right). IS, inner segment; OS, outer segment.

(C) Quantification of rhodopsin intensity of RIS in optic sections (panels A, B) normalized to controls in 5 dpf larvae. n=10 larvae per condition, repeated twice with similar results. Error bars indicate standard deviation (s.d.) of the mean.

(D) Representative merged image of an optic section obtained from a 5 dpf uninjected larva that was immunostained with anti-acetylated α -tubulin mouse monoclonal antibody (red, ciliary axoneme), anti-IFT52 rabbit polyclonal antibody (green, anterograde IFT) and Hoechst staining (gray; nuclei). CC, connecting cilium; OPL, outer plexiform layer; IPL, inner plexiform layer. Scale bar, 10 μ m. Note that in addition to ciliary microtubules, anti-acetylated α -tubulin stains axon tracts throughout the retina.

(E) Left, Representative magnified views with enhanced contrast to enable visualization of connecting cilia (equivalent across images; see dashed white box in panel D), scale bar: 5 μ m, with equivalent scaling for each condition; right, insets show a magnified view of a representative connecting cilium (see dashed white box at left); dashed lines indicate ciliary length measurement, scale bar: 2 μ m, with equivalent scaling for each condition.

(F) Quantification of photoreceptor connecting cilia length in 5 dpf retinas. n=10-12 larvae per condition, n=174-246 cilia per retina, repeated twice with similar results. Error bars indicate standard error of the mean (s.e.m.).

Statistical comparisons were performed with a non-parametric one-way ANOVA followed by Tukey's multiple comparison (GraphPad PRISM software; version 7.0c). ****p<0.0001, ***p<0.001; ns, not significant; WT, wild type; p.Glu250Gln and p.Leu523Pro are variants identified in cases; p.Val435Ile is a negative control (rs41288638; 230/276,748 alleles in gnomAD). See Table S3 for antibodies used.

WEB RESOURCES

1000 Genomes, <http://www.1000genomes.org/>

dbSNP, <http://www.ncbi.nlm.nih.gov/projects/SNP/>

Ensembl Genome Browser, <https://www.ensembl.org/>

ExAC Browser, <http://exac.broadinstitute.org/>

Fiji, <https://fiji.sc/>

GenBank, <http://www.ncbi.nlm.nih.gov/genbank/>

GeneMatcher, <https://genematcher.org/>

gnomAD browser, <http://gnomad.broadinstitute.org/>

NHLBI Exome Sequencing Project (ESP) Exome Variant Server,

Exome Variant Server, <http://evs.gs.washington.edu/EVS/>

OMIM, <http://www.omim.org/>

Orphanet, <https://www.orpha.net/consor/cgi-bin/index.php>

PLINK, <http://pngu.mgh.harvard.edu/~purcell/plink/>

Syscilia, <http://www.syscilia.org/goldstandard.shtml>

UCSC Genome Browser, <http://genome.ucsc.edu>

UniProt, <http://www.uniprot.org/>

ClustalW, <http://www.clustal.org/>

QuickChange, <http://www.genomics.agilent.com/primerDesignProgram.jsp>

99 Lives Cat Genome Sequencing Initiative, <http://felinegenetics.missouri.edu/99lives>

UCSF Chimera software, <https://www.cgl.ucsf.edu/chimera/>

REFERENCES

1. Reilly, M.L., Stokman, M.F., Magry, V., Jeanpierre, C., Alves, M., Paydar, M., Hellings, J., Delous, M., Pouly, D., Failler, M., et al. (2018). Loss of function mutations in *KIF14* cause severe microcephaly and kidney development defects in humans and zebrafish. *Hum. Mol. Genet.*
2. Goetz, S.C., and Anderson, K.V. (2010). The primary cilium: a signalling centre during vertebrate development. *Nat. Rev. Genet.* *11*, 331–344.
3. Badano, J.L., Mitsuma, N., Beales, P.L., and Katsanis, N. (2006). The ciliopathies: an emerging class of human genetic disorders. *Annu. Rev. Genomics Hum. Genet.* *7*, 125–148.
4. van Dam, T.J., Wheway, G., Slaats, G.G., SYSCILIA Study Group, Huynen, M.A., and Giles, R.H. (2013). The SYSCILIA gold standard (SCGSv1) of known ciliary components and its applications within a systems biology consortium. *Cilia* *2*, 7.
5. Kumar, P., Henikoff, S., and Ng, P.C. (2009). Predicting the effects of coding non-synonymous variants on protein function using the SIFT algorithm. *Nat. Protoc.* *4*, 1073–1081.
6. Adzhubei, I.A., Schmidt, S., Peshkin, L., Ramensky, V.E., Gerasimova, A., Bork, P., Kondrashov, A.S., and Sunyaev, S.R. (2010). A method and server for predicting damaging missense mutations. *Nat. Methods* *7*, 248–249.
7. Schwarz, J.M., Rödelsperger, C., Schuelke, M., and Seelow, D. (2010). MutationTaster evaluates disease-causing potential of sequence alterations. *Nat. Methods* *7*, 575–576.
8. Sobreira, N., Schiettecatte, F., Valle, D., and Hamosh, A. (2015). GeneMatcher: a matching tool for connecting investigators with an interest in the same gene. *Hum. Mutat.* *36*, 928–930.
9. Sullivan, L.S., Bowne, S.J., Birch, D.G., Hughbanks-Wheaton, D., Heckenlively, J.R., Lewis, R.A., Garcia, C.A., Ruiz, R.S., Blanton, S.H., Northrup, H., et al. (2006). Prevalence of disease-causing mutations in families with autosomal dominant retinitis pigmentosa: a screen of known genes in 200 families. *Invest. Ophthalmol. Vis. Sci.* *47*, 3052–3064.
10. Koboldt, D.C., Larson, D.E., Sullivan, L.S., Bowne, S.J., Steinberg, K.M., Churchill, J.D., Buhr, A.C., Nutter, N., Pierce, E.A., Blanton, S.H., et al. (2014). Exome-based mapping and variant prioritization for inherited Mendelian disorders. *Am. J. Hum. Genet.* *94*, 373–384.
11. Pampliega, O., Orhon, I., Patel, B., Sridhar, S., Díaz-Carretero, A., Beau, I., Codogno, P., Satir, B.H., Satir, P., and Cuervo, A.M. (2013). Functional interaction between autophagy and ciliogenesis. *Nature* *502*, 194–200.
12. Stoetzel, C., Bär, S., De Craene, J.-O., Scheidecker, S., Etard, C., Chicher, J., Reck, J.R., Perrault, I., Geoffroy, V., Chennen, K., et al. (2016). A mutation in *VPS15* (*PIK3R4*) causes a ciliopathy and affects IFT20 release from the cis-Golgi. *Nat. Commun.* *7*, 13586.
13. Rozycki, M., Lodyga, M., Lam, J., Miranda, M.Z., Fátyol, K., Speight, P., and Kapus, A. (2014). The fate of the primary cilium during myofibroblast transition. *Mol. Biol. Cell* *25*, 643–657.
14. Nonaka, S., Tanaka, Y., Okada, Y., Takeda, S., Harada, A., Kanai, Y., Kido, M., and Hirokawa, N. (1998). Randomization of left-right asymmetry due to loss of nodal cilia generating leftward flow of extraembryonic fluid in mice lacking *KIF3B* motor protein. *Cell* *95*, 829–837.
15. Takeda, S., Yonekawa, Y., Tanaka, Y., Okada, Y., Nonaka, S., and Hirokawa, N. (1999). Left-right asymmetry and kinesin superfamily protein *KIF3A*: new insights in determination of laterality and mesoderm induction by *kif3A*^{-/-} mice analysis. *J. Cell Biol.* *145*, 825–836.

16. Alsabban, A.H., Morikawa, M., Tanaka, Y., Takei, Y., and Hirokawa, N. (2020). Kinesin *Kif3b* mutation reduces NMDAR subunit NR2A trafficking and causes schizophrenia-like phenotypes in mice. *EMBO J.* *39*, e101090.
17. Jimeno, D., Lillo, C., Roberts, E.A., Goldstein, L.S.B., and Williams, D.S. (2006). Kinesin-2 and photoreceptor cell death: requirement of motor subunits. *Exp. Eye Res.* *82*, 351–353.
18. Zhao, C., Omori, Y., Brodowska, K., Kovach, P., and Malicki, J. (2012). Kinesin-2 family in vertebrate ciliogenesis. *Proc. Natl. Acad. Sci. U. S. A.* *109*, 2388–2393.
19. Ofri, R., Reilly, C.M., Maggs, D.J., Fitzgerald, P.G., Shilo-Benjamini, Y., Good, K.L., Grahn, R.A., Splawski, D.D., and Lyons, L.A. (2015). Characterization of an Early-Onset, Autosomal Recessive, Progressive Retinal Degeneration in Bengal Cats. *Invest. Ophthalmol. Vis. Sci.* *56*, 5299–5308.
20. Liu, Y.P., Bosch, D.G.M., Siemiatkowska, A.M., Rendtorff, N.D., Boonstra, F.N., Möller, C., Tranebjærg, L., Katsanis, N., and Cremers, F.P.M. (2017). Putative digenic inheritance of heterozygous RP1L1 and C2orf71 null mutations in syndromic retinal dystrophy. *Ophthalmic Genet.* *38*, 127–132.
21. Li, L., Nakaya, N., Chavali, V.R.M., Ma, Z., Jiao, X., Sieving, P.A., Riazuddin, S., Tomarev, S.I., Ayyagari, R., Riazuddin, S.A., et al. (2010). A mutation in ZNF513, a putative regulator of photoreceptor development, causes autosomal-recessive retinitis pigmentosa. *Am. J. Hum. Genet.* *87*, 400–409.
22. Shu, X., Zeng, Z., Gautier, P., Lennon, A., Gakovic, M., Cheetham, M.E., Patton, E.E., and Wright, A.F. (2011). Knockdown of the zebrafish ortholog of the retinitis pigmentosa 2 (RP2) gene results in retinal degeneration. *Invest. Ophthalmol. Vis. Sci.* *52*, 2960–2966.
23. Biehlmaier, O., Neuhauss, S.C., and Kohler, K. (2001). Onset and time course of apoptosis in the developing zebrafish retina. *Cell Tissue Res.* *306*, 199–207.
24. Lee, J.-R., Srour, M., Kim, D., Hamdan, F.F., Lim, S.-H., Brunel-Guitton, C., Décarie, J.-C., Rossignol, E., Mitchell, G.A., Schreiber, A., et al. (2015). De novo mutations in the motor domain of *KIF1A* cause cognitive impairment, spastic paraparesis, axonal neuropathy, and cerebellar atrophy. *Hum. Mutat.* *36*, 69–78.
25. Michels, S., Foss, K., Park, K., Golden-Grant, K., Saneto, R., Lopez, J., and Mirzaa, G.M. (2017). Mutations of *KIF5C* cause a neurodevelopmental disorder of infantile-onset epilepsy, absent language, and distinctive malformations of cortical development. *Am. J. Med. Genet. A.* *173*, 3127–3131.
26. Rice, S., Lin, A.W., Safer, D., Hart, C.L., Naber, N., Carragher, B.O., Cain, S.M., Pechatnikova, E., Wilson-Kubalek, E.M., Whittaker, M., et al. (1999). A structural change in the kinesin motor protein that drives motility. *Nature* *402*, 778–784.
27. Adamian, M., Pawlyk, B.S., Hong, D.-H., and Berson, E.L. (2006). Rod and cone opsin mislocalization in an autopsy eye from a carrier of X-linked retinitis pigmentosa with a Gly436Asp mutation in the RPGR gene. *Am. J. Ophthalmol.* *142*, 515–518.
28. Concepcion, F., and Chen, J. (2010). Q344ter mutation causes mislocalization of rhodopsin molecules that are catalytically active: a mouse model of Q344ter-induced retinal degeneration. *PLoS One* *5*, e10904.
29. Gao, J., Cheon, K., Nusinowitz, S., Liu, Q., Bei, D., Atkins, K., Azimi, A., Daiger, S.P., Farber, D.B., Heckenlively, J.R., et al. (2002). Progressive photoreceptor degeneration, outer segment

- dysplasia, and rhodopsin mislocalization in mice with targeted disruption of the retinitis pigmentosa-1 (Rp1) gene. *Proc. Natl. Acad. Sci. U. S. A.* 99, 5698–5703.
30. Nishimura, D.Y., Fath, M., Mullins, R.F., Searby, C., Andrews, M., Davis, R., Andorf, J.L., Mykytyn, K., Swiderski, R.E., Yang, B., et al. (2004). *Bbs2*-null mice have neurosensory deficits, a defect in social dominance, and retinopathy associated with mislocalization of rhodopsin. *Proc. Natl. Acad. Sci. U. S. A.* 101, 16588–16593.
31. Mowat, F.M., Gornik, K.R., Dinculescu, A., Boye, S.L., Hauswirth, W.W., Petersen-Jones, S.M., and Bartoe, J.T. (2014). Tyrosine capsid-mutant AAV vectors for gene delivery to the canine retina from a subretinal or intravitreal approach. *Gene Ther.* 21, 96–105.
32. Beltran, W.A., Cideciyan, A.V., Lewin, A.S., Iwabe, S., Khanna, H., Sumaroka, A., Chiodo, V.A., Fajardo, D.S., Román, A.J., Deng, W.-T., et al. (2012). Gene therapy rescues photoreceptor blindness in dogs and paves the way for treating human X-linked retinitis pigmentosa. *Proc. Natl. Acad. Sci. U. S. A.* 109, 2132–2137.
33. Hollingsworth, T.J., and Gross, A.K. (2012). Defective trafficking of rhodopsin and its role in retinal degenerations. *Int. Rev. Cell Mol. Biol.* 293, 1–44.
34. Feng, D., Chen, Z., Yang, K., Miao, S., Xu, B., Kang, Y., Xie, H., and Zhao, C. (2017). The cytoplasmic tail of rhodopsin triggers rapid rod degeneration in kinesin-2 mutants. *J. Biol. Chem.* 292, 17375–17386.
35. Zhao, C., Omori, Y., Brodowska, K., Kovach, P., and Malicki, J. (2012). Kinesin-2 family in vertebrate ciliogenesis. *Proc. Natl. Acad. Sci. U. S. A.* 109, 2388–2393.
36. Davis, E.E., and Katsanis, N. (2012). The ciliopathies: a transitional model into systems biology of human genetic disease. *Curr. Opin. Genet. Dev.* 22, 290–303.
37. Braun, D.A., and Hildebrandt, F. (2017). Ciliopathies. *Cold Spring Harb. Perspect. Biol.* 9,.
38. Kousi, M., and Katsanis, N. (2015). Genetic modifiers and oligogenic inheritance. *Cold Spring Harb. Perspect. Med.* 5,.
39. Rivolta, C., McGee, T.L., Rio Frio, T., Jensen, R.V., Berson, E.L., and Dryja, T.P. (2006). Variation in retinitis pigmentosa-11 (PRPF31 or RP11) gene expression between symptomatic and asymptomatic patients with dominant RP11 mutations. *Hum. Mutat.* 27, 644–653.
40. Afzelius, B.A. (1976). A human syndrome caused by immotile cilia. *Science* 193, 317–319.
41. Huynh Cong, E., Bizet, A.A., Boyer, O., Woerner, S., Gribouval, O., Filhol, E., Arrondel, C., Thomas, S., Silbermann, F., Canaud, G., et al. (2014). A homozygous missense mutation in the ciliary gene *TTC21B* causes familial FSGS. *J. Am. Soc. Nephrol. JASN* 25, 2435–2443.
42. Bujakowska, K.M., Zhang, Q., Siemiatkowska, A.M., Liu, Q., Place, E., Falk, M.J., Consugar, M., Lancelot, M.-E., Antonio, A., Lonjou, C., et al. (2015). Mutations in *IFT172* cause isolated retinal degeneration and Bardet-Biedl syndrome. *Hum. Mol. Genet.* 24, 230–242.

Family	Family A	Family B					
Center	Nantes (France)				Houston (USA)		
Individual Identifier	1	2	3	4	5	6	
Affected Individual	II-1	IV-1	IV-3	V-4	VI-2	VI-1	
Gender	Male	Male	Male	Female	Female	Male	
Age at last examination (years)	5	50	55	52	23	21	
Eye	Retinitis pigmentosa	Retinitis pigmentosa	Retinitis pigmentosa	Retinitis pigmentosa	Retinitis pigmentosa	Retinitis pigmentosa	
Eye: Visual field area (OS;OD) [degrees diameter]	ND	10; 10	20; 22	ND	20 OU	Constricted central vision	
Eye: Age of first visual symptoms	Diagnosed at 5 years	6 years	Diagnosed at 5 years	Unknown	Unknown	Reports symptoms to be more severe than mother (V-4) or sister (VI-2)	
Liver	Hepatic fibrosis	Normal	Normal	Normal	Normal	Normal	
Skeletal malformations	Postaxial hexadactyly of both hands and right foot	Normal	Normal	Affected mother (IV-8) and affected brother (V-7) both reported to have postaxial hexadactyly	Normal	Normal	
Heart	Bicuspid aortic valve	Normal	Normal	Normal	Normal	Normal	
Kidney	Normal	Son (V-1) has kidney issues (dialysis)	Normal	Normal	Normal	Normal	

Table 1. Clinical summary of individuals harboring nonsynonymous *KIF3B* variants. Abbreviations are as follows: ND: no data; OS: oculus sinister (left eye); OD: oculus dexter (right eye), OU: oculus uterque (both eyes).



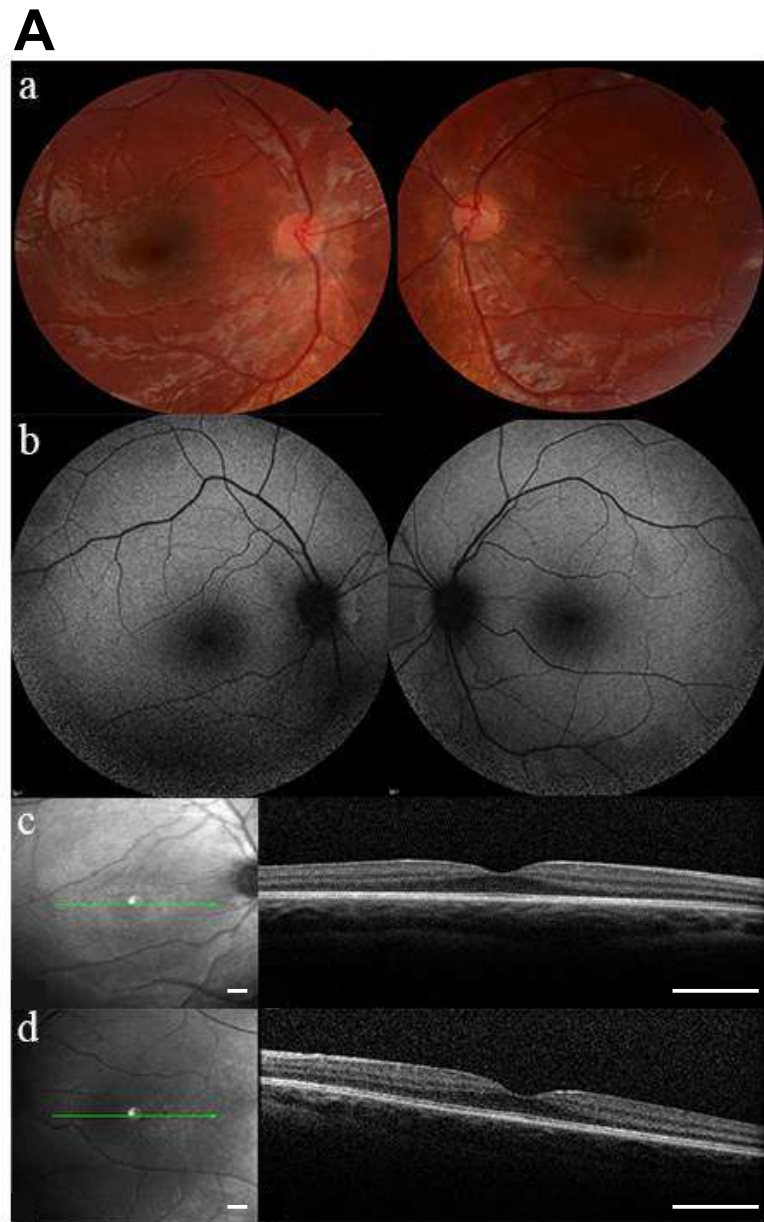

Family A
p.Glu250Gln

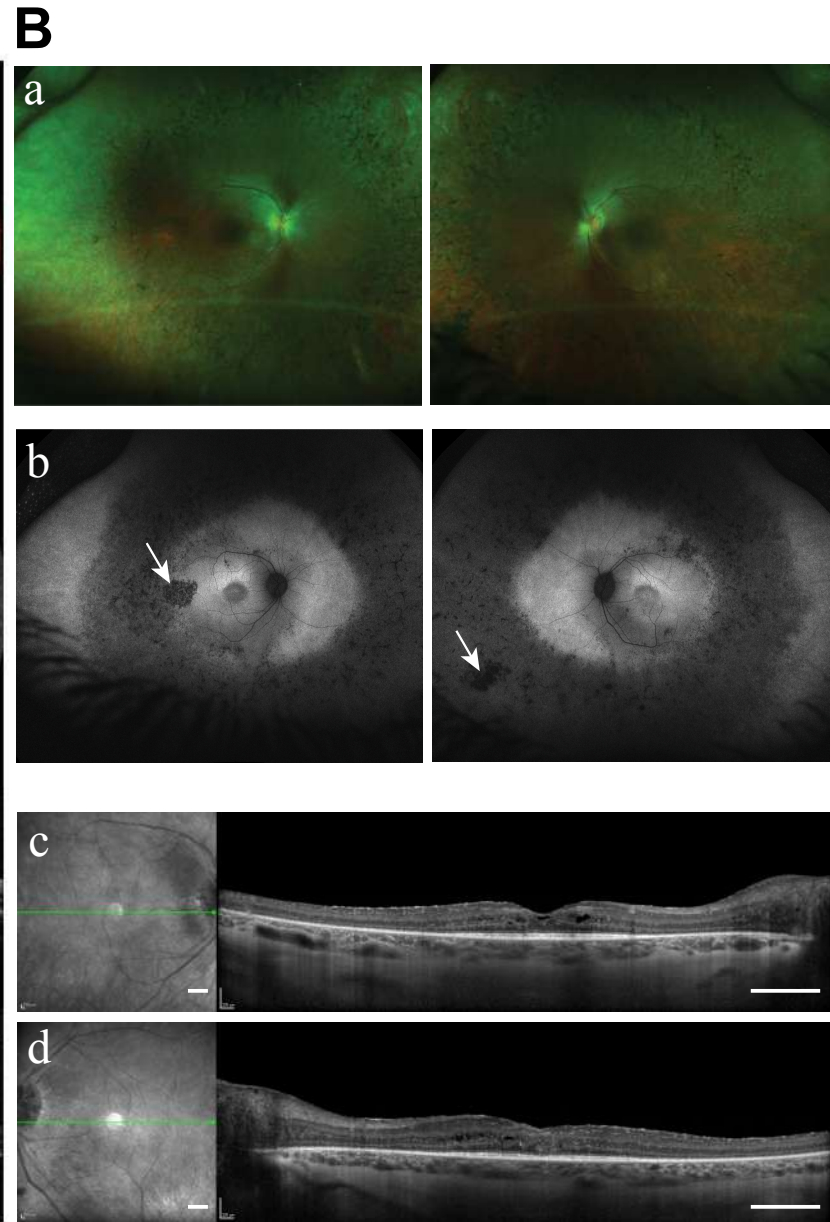

Family B
p.Leu523Pro

Figure 1

A

Family A



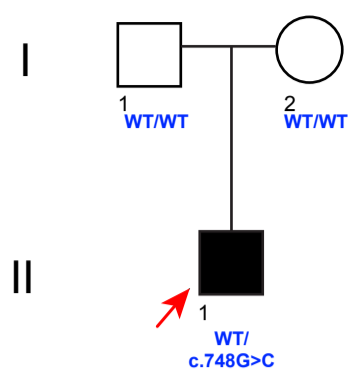

Family B



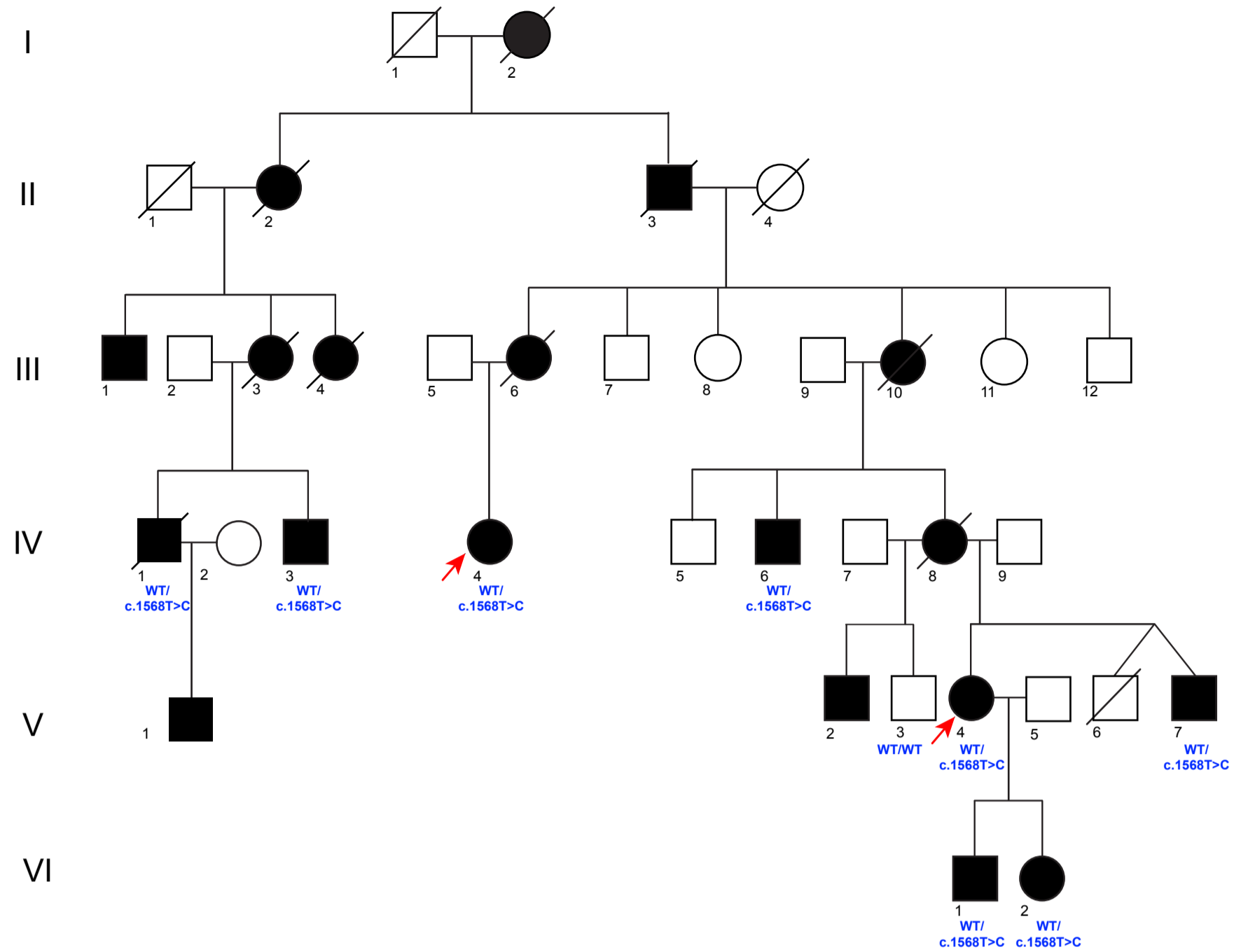

B

KIF3B

Chromosome 20:30,865,467-30,922,814 forward strand

NM_004798.4



KIF3B

NP_004789.1



C

p.Glu250Gln

p.Leu523Pro

	230L	240K	250E	260E	270L	510Q	520T	530L	540K																														
<i>Homo sapiens</i> (Human)	LDGENH	IRVGL	NLVDLAGS	ERQAKTGAQGER	LKEATK	INL	KRRERE	IQQMESRDEET	LEL	KE	ETYS	SSLQQ	EVDIK	TKK	LKK																								
<i>Macaca mulatta</i> (Macaque)	LDGENH	IRVGL	NLVDLAGS	ERQAKTGAQGER	LKEATK	INL	KRRERE	IQQMESRDEET	LEL	KE	ETYS	SSLQQ	EVDIK	TKK	LKK																								
<i>Gorilla gorilla</i> (Gorilla)	LDGENH	IRVGL	NLVDLAGS	ERQAKTGAQGER	LKEATK	INL	KRRERE	IQQMESRDEET	LEL	KE	ETYS	SSLQQ	EVDIK	TKK	LKK																								
<i>Mustela putorius furo</i> (Ferret)	LDGENH	IRVGL	NLVDLAGS	ERQAKTGAQGER	LKEATK	INL	KRRERE	IQQMESRDEET	LEL	KE	ETYS	SSLQQ	EVDIK	TKK	LKK																								
<i>Canis lupus familiaris</i> (Dog)	LDGENH	IRVGL	NLVDLAGS	ERQAKTGAQGER	LKEATK	IN	KRRERE	IQQMESRDEET	LEL	KE	ETYS	SSLQQ	EVDIK	TKK	LKK																								
<i>Loxodonta africana</i> (Elephant)	LDGENH	IRVGL	NLVDLAGS	ERQAKTGAQGER	LKEATK	INL	KRRERE	IQQMESRDEET	LEL	KE	ETYS	SSLQQ	EVDIK	TKK	LKK																								
<i>Callithrix jacchus</i> (Marmoset)	LDGENH	IRVGL	NLVDLAGS	ERQAKTGAQGER	LKEATK	INL	KRRERE	IQQMESRDEET	LEL	KE	ETYS	SSLQQ	EVDIK	TKK	LKK																								
<i>Ailuropoda melanoleuca</i> (Panda)	LDGENH	IRVGL	NLVDLAGS	ERQAKTGAQGER	LKEATK	INL	KRRERE	IQQMESRDEET	LEL	KE	ETYS	SSLQQ	EVDIK	TKK	LKK																								
<i>Felis catus</i> (Cat)	LDGENH	IRVGL	NLVDLAGS	ERQAKTGAQGER	LKEATK	INL	KRRERE	IQQMESRDEET	LEL	KE	ETYS	SSLQQ	EVDIK	TKK	LKK																								
<i>Sus scrofa</i> (Pig)	LDGENH	IRVGL	NLVDLAGS	ERQAKTGAQGER	LKEATK	INL	KRRERE	IQQMESRDEET	LEL	KE	ETYS	SSLQQ	EVDIK	TKK	LKK																								
<i>Bos taurus</i> (Bovine)	LDGENH	IRVGL	NLVDLAGS	ERQAKTGAQGER	LKEATK	INL	KRRERE	IQQMESRDEET	LEL	KE	ETYS	SSLQQ	EVDIK	TKK	LKK																								
<i>Mus musculus</i> (Mouse)	LDGENH	IRVGL	NLVDLAGS	ERQAKTGAQGER	LKEATK	INL	KRRERE	IQQMESRDEET	LEL	KE	ETYS	SSLQQ	EVDIK	TKK	LKK																								
<i>Ovis aries</i> (Sheep)	LDGENH	IRVGL	NLVDLAGS	ERQAKTGAQGER	LKEATK	INL	KRRERE	IQQMESRDEET	LEL	KE	ETYS	SSLQQ	EVDIK	TKK	LKK																								
<i>Rattus norvegicus</i> (Rat)	LDGENH	IRVGL	NLVDLAGS	ERQAKTGAQGER	LKEATK	INL	KRRERE	IQQMESRDEET	LEL	KE	ETYS	SSLQQ	EVDIK	TKK	LKK																								
<i>Monodelphis domestica</i> (Opossum)	LDGENH	IRVGL	NLVDLAGS	ERQAKTGAQGER	LKEATK	INL	KRRERE	IQQMESRDEET	LEL	KE	ETYS	SSLQQ	EVDIK	TKK	LKK																								
<i>Sarcophilus harrisii</i> (Tasmanian devil)	LDGENH	IRVGL	NLVDLAGS	ERQAKTGAQGER	LKEATK	INL	KRRERE	IQQMESRDEET	LEL	KE	ETYS	SSLQQ	EVDIK	TKK	LKK																								
<i>Cavia aperea</i> (Brazilian guinea pig)	LDGENH	IRVGL	NLVDLAGS	ERQAKTGAQGER	LKEATK	INL	KRRERE	IQQMESRDEET	LEL	KE	ETYS	SSLQQ	EVDIK	TKK	LKK																								
<i>Gallus gallus</i> (Chicken)	LDGENH	IRVGL	NLVDLAGS	ERQAKTGAQGER	LKEATK	INL	KRRERE	IQQMESRDEET	LEL	KE	ETYS	SSLQQ	EVDIK	TKK	LKK																								
<i>Xenopus tropicalis</i> (Frog)	LDGENH	IRVGL	NLVDLAGS	ERQ	T	KTGAQGER	LKEATK	INL	KCRERE	IQQMESRDEET	LEL	KE	ETYS	SSLQQ	EVDIK	TKK	LKK																						
<i>Oryctolagus cuniculus</i> (Rabbit)	LDGENH	IRVGL	NLVDLAGS	ERQAKTGAQGER	LKEATK	INL	KRRERE	IQQMESRDEET	LEL	KE	ETYS	SSLQQ	EVDIK	TKK	LKK																								
<i>Danio rerio</i> (Zebrafish)	P	DGENH	IRVGL	NLVDLAGS	ERQ	T	KTGAQGER	LKEATK	INL	KRREREM	KQEMECRDEET	LEL	KE	ETYS	SSLQQ	EVDIK	TKK	LKK																					
<i>Oryzias latipes</i> (Medaka)	V	DENH	IRVGL	NLVDLAGS	ERQ	S	KTGAQGER	LKEATK	INL	KRREREM	RQEMENRDEET	LEL	KE	ETYS	SSLQQ	EVDIK	TKK	LKK																					
<i>Ciona intestinalis</i> (Ciona)	LDGK	NH	IRVGL	NLVDLAGS	ERQAK	S	GATGER	LKEATK	INL	RRKER	SMKQL	LEAR	E	ES	AL	EAQ	E	S	Y	S	S	L	Q	E	V	D	E	K	T	K	R	L	K						
<i>Drosophila melanogaster</i> (Fruit fly)	---	T	N	T	I	K	V	G	K	N	L	I	D	L	A	G	S	E	R	Q	S	K	T	G	A	E	R	L	K	E	A	S	K	I	N	L			
<i>Saccharomyces cerevisiae</i> (Yeast)	G	Q	N	K	N	F	V	K	I	G	K	N	L	V	D	L	A	G	S	E	N	I	N	R	S	G	A	E	N	K	R	A	Q	E	A	G	L	I	N

Figure 2

A Human skin fibroblasts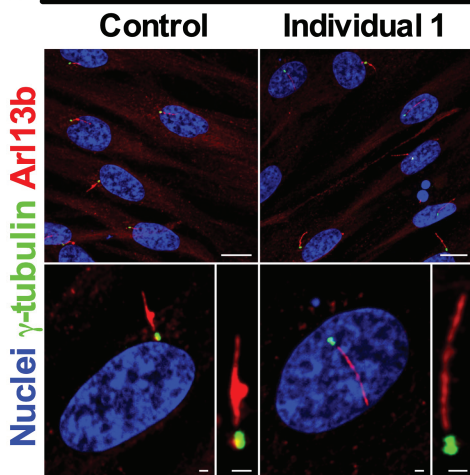 **B**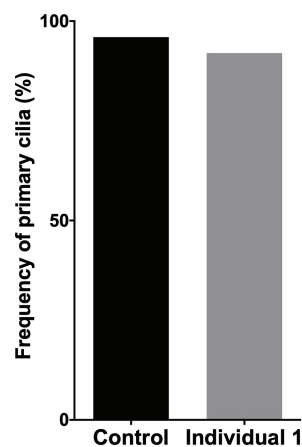 **C**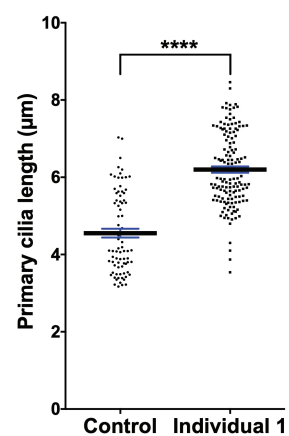 **D RPE1 cells transiently transfected with pCS2⁺ vector expressing KIF3B**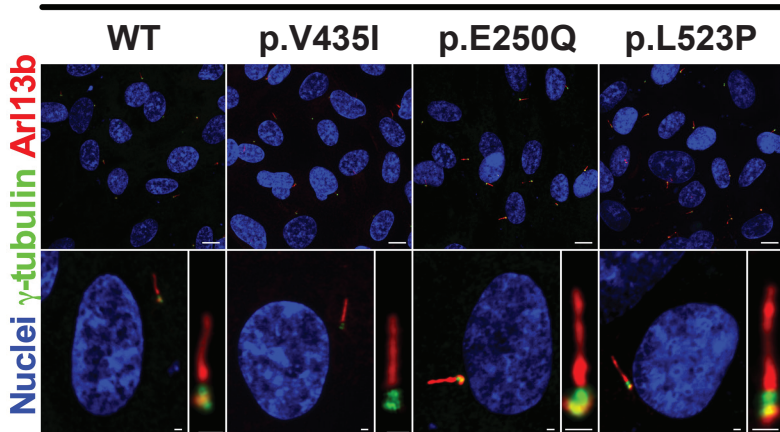 **E**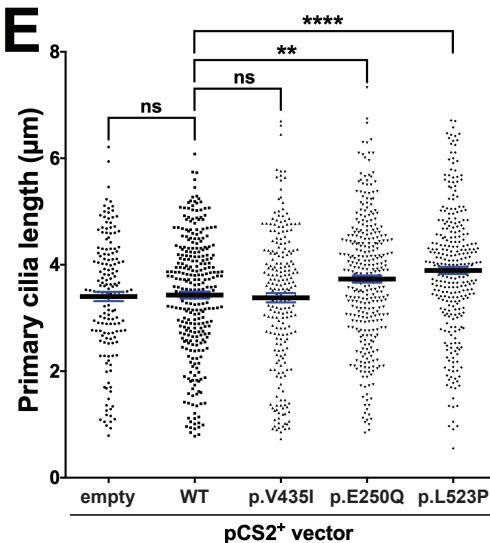 **F HEK293 cells transiently transfected with pCS2⁺ vector expressing KIF3B**

pCS2⁺-vector: empty WT
 CHX time (h): 0 2 4 0 2 4

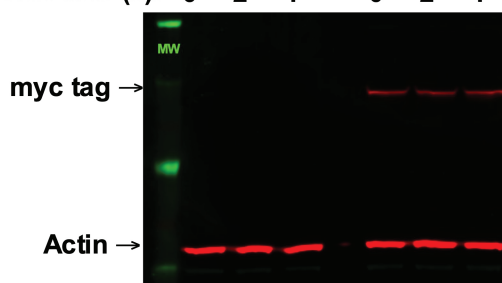

**HEK293 cells transiently transfected with pCS2⁺ vector expressing KIF3B**

p.V435I p.E250Q p.L523P
 0 2 4 0 2 4 0 2 4

**G**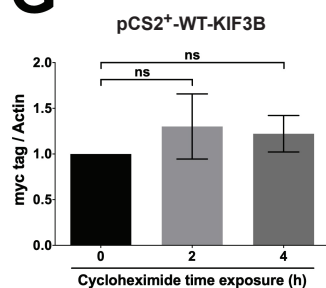 **H**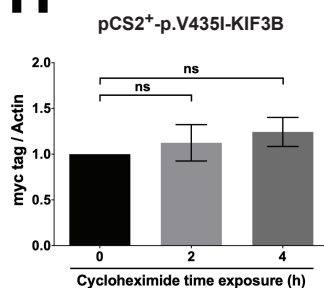 **I**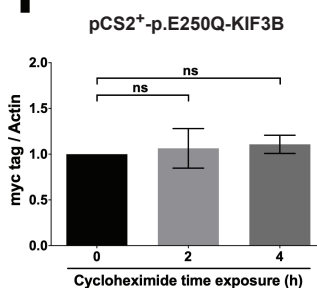 **J**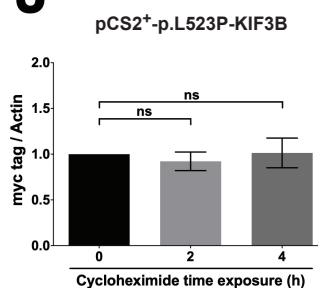 **Figure 3**

A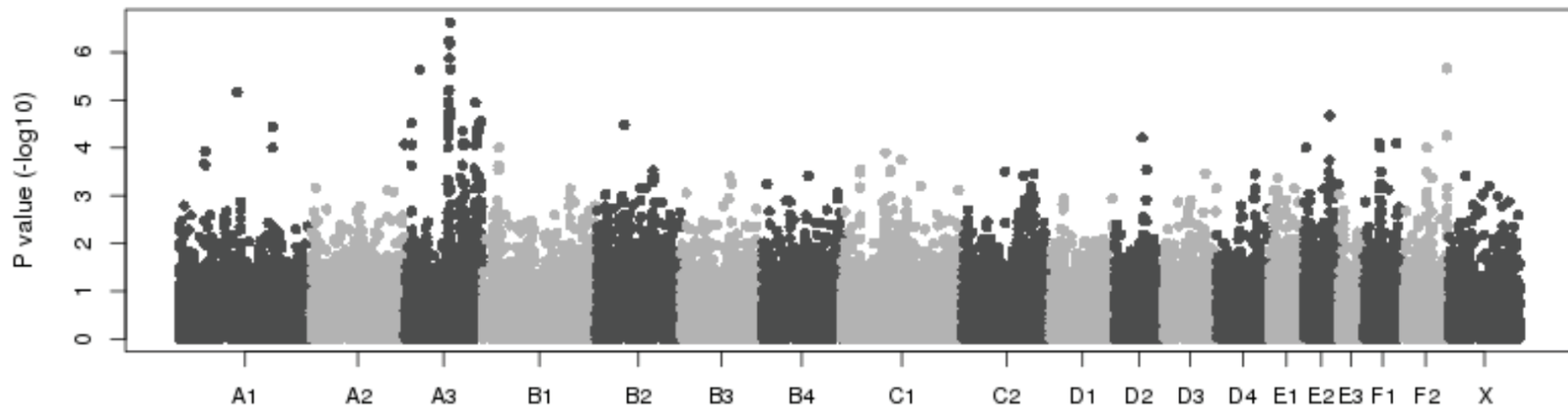 **B**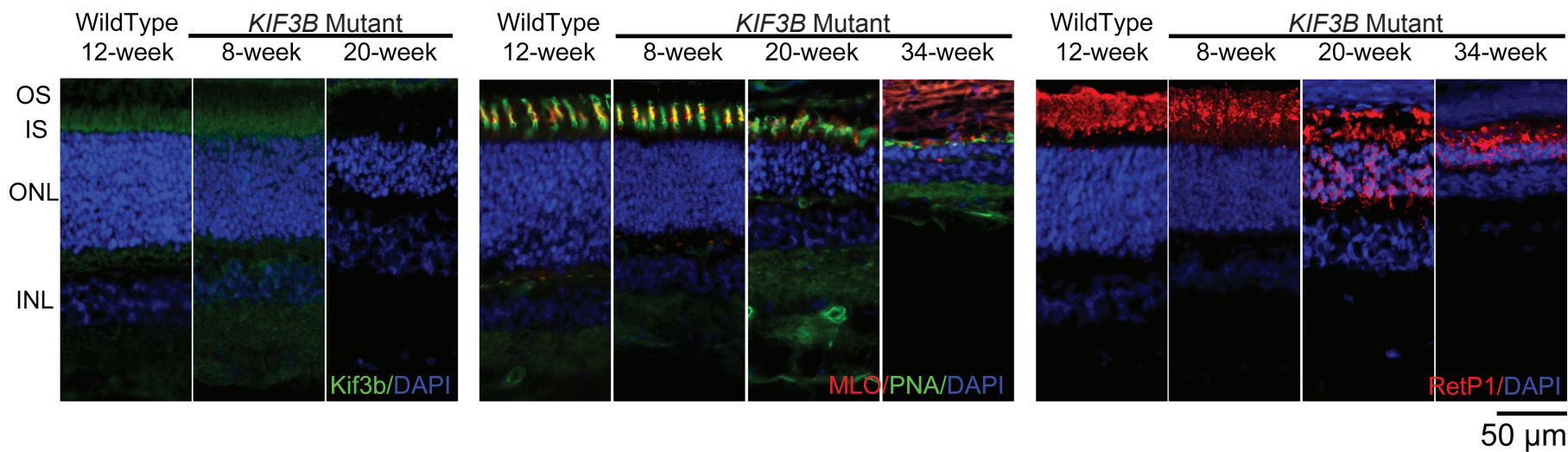 **Figure 4**

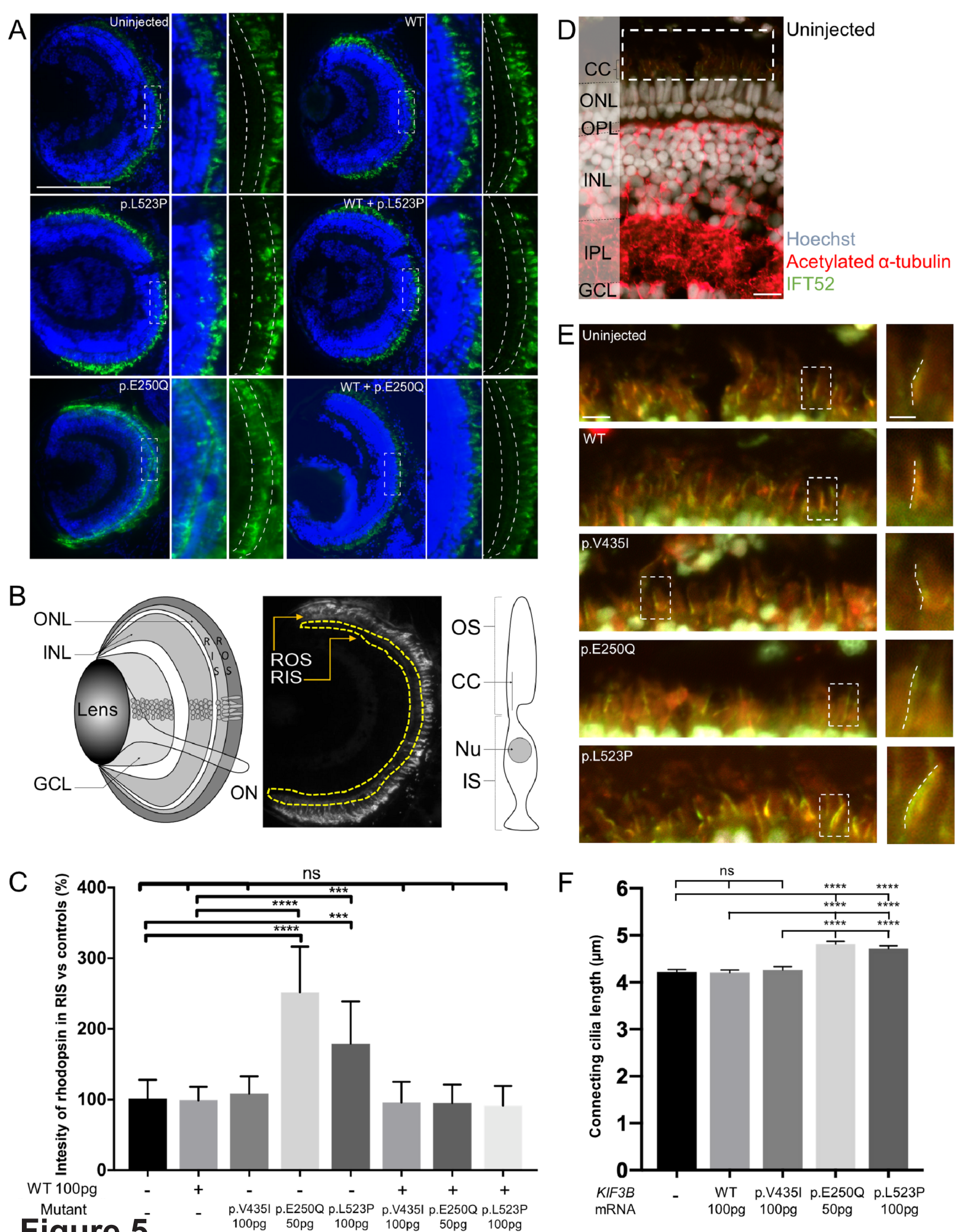

Figure 5