



## **Use of a biphasic bone substitute dispersed within a collagen matrix as a filling material in sinus floor elevations. A retrospective monocentric study**

N. Raynaud, C. Meyer, C. Brétaudeau, E. Euvrard, E. Weber, B. Chatelain, N. Sigaux, A. Louvrier

### **► To cite this version:**

N. Raynaud, C. Meyer, C. Brétaudeau, E. Euvrard, E. Weber, et al.. Use of a biphasic bone substitute dispersed within a collagen matrix as a filling material in sinus floor elevations. A retrospective monocentric study. Journal of Stomatology, Oral and Maxillofacial Surgery, 2019, 120, pp.402 - 405. <10.1016/j.jormas.2019.02.019>. <hal-03489312>

**HAL Id: hal-03489312**

**<https://hal.science/hal-03489312v1>**

Submitted on 20 Jul 2022

**HAL** is a multi-disciplinary open access archive for the deposit and dissemination of scientific research documents, whether they are published or not. The documents may come from teaching and research institutions in France or abroad, or from public or private research centers.

L'archive ouverte pluridisciplinaire **HAL**, est destinée au dépôt et à la diffusion de documents scientifiques de niveau recherche, publiés ou non, émanant des établissements d'enseignement et de recherche français ou étrangers, des laboratoires publics ou privés.



Distributed under a Creative Commons CC BY-NC 4.0 - Attribution - Non-commercial use - International License

USE OF A BIPHASIC BONE SUBSTITUTE DISPERSED WITHIN A COLLAGEN MATRIX AS A  
FILLING  
MATERIAL IN SINUS FLOOR ELEVATIONS. A RETROSPECTIVE MONOCENTRIC STUDY

Raynaud N<sup>1</sup>, Louvrier A<sup>1, 2, 3</sup>, Brétaudeau C<sup>1</sup>, Euvrard E<sup>1, 2, 4</sup>, Weber E<sup>1</sup>, Chatelain B<sup>1</sup>, Sigaux N<sup>5</sup>,  
Meyer C<sup>1, 2, 4</sup>

1: Department of oral and maxillofacial surgery, University Hospital of Besançon, boulevard Fleming, 25030 Besançon cedex, France.

2: University of Bourgogne Franche-Comté, UFR SMP, 19, rue Ambroise-Paré, 25000 Besançon, France.

3: University Bourgogne Franche-Comté, INSERM, EFS BFC, UMR1098, Interactions Hôte-Greffon-Tumeur/Ingénierie Cellulaire et Génique, F-25000 Besançon, France.

4: NanomedicineLab, Imageryand Therapeutics, EA 4662, Medica IFaculty, University of Franche-Comté, 19 rue Ambroise Paré, 25000 Besançon, France.

5 : Department of Maxillofacial Surgery and Plastic Facial Surgery, Lyon Sud Hospital, Hospices Civils de Lyon, Claude Bernard Lyon 1 University, Pierre-Bénite, France.

## INTRODUCTION

Sinus floor elevation (SFE) is a surgical procedure commonly used prior to dental implant placement in edentulous posterior maxilla when bone height is insufficient (1–3). In a systematic review, Tan *et al*, found a mean of 90,1% implant survival rate after SFE at 3 years follow-up(4). Several grafting materials can be used. Autogeneous bone has been for years the gold standard material but it harvest increases morbidity. Biomaterials allow for reduced operating time, less morbidity, and make the procedure realizable under local anesthesia even in bilateral cases (5–7).

Matri™ Bone (Biom'up, Saint-Priest, France) is an original synthetic biphasic bone graft made of hydroxyapatite (HA) and beta tri-calcium phosphate ( $\beta$  TCP) porous granules embedded in a type I or III porcine collagen matrix. It presents in adjustable and malleable blocks that can be folded during introduction into the recipient site. The great advantage of this material is its cohesivity, facilitating its handling and limiting the spreading of particules, especially in the sinus cavity when sinus membrane is accidentally perforated.

The goal of our study was to evaluate the efficiency of Matri™ Bone as a filling biomaterial in SFE.

## MATERIAL AND METHODS

We carried out a retrospective monocentric study covering the period between January 2014 and December 2017. Inclusion criteria were all patients, male or female, over 21 years of age at the time of surgery, in whom dental implants were expected in the lateral edentulous maxilla but who had a residual bone height of less than 6mm measured at the mid-point of the edentulous space, patients for whom a cone beam CT or a CT scan 6 months after the SFE was available and, when implanted, patients that could be followed at least 12 months after implant insertion. When bilateral SFE was required, both sides were included. Exclusion criteria for the procedure were patients presenting with unbalanced systemic diseases, chronic sinusitis, smokers (over 10 cigarettes per day), pregnant women during first consultation, history of head and neck radiotherapy, bisphosphonates use, maxillary tumors (benign or malignant) and severe bruxism. Exclusion criteria for the study were patients with incomplete files or lost to follow-up. All patients signed an informed consent about the procedure and the biomaterial. Evaluation criteria were gain in height and implant survival rate at the last follow-up after loading.

The biomaterial we used was made from 90% of synthetic biphasic bone substitute particles (60% HA and 40%  $\beta$ -TCP) embedded within a 10% porcine type I or III collagen matrix (Matri™ Bone, Biom'up, Saint-Priest, France). Two particle sizes were available (80-200 $\mu$  and 0.5-1mm). The biomaterial presented in the form of malleable blocks of four different sizes: 12x12x12mm, 24x12x12mm, 30x30x6mm, 35x60x6mm.

Preoperative investigation was classical: orthopantomogram and Cone Beam Computed Tomography (CBCT) centered on the maxillary (Figure 1). Local anesthesia (articaine and epinephrine) was mostly performed except for patients who expressly claimed general anesthesia. A vestibular incision was used to expose the lateral sinus wall and a rectangular window (12-15mm length over 6-8mm height) was made with a piezotome or a diamond burr over the residual alveolar ridge. The sinus membrane

was progressively lifted and the space created above the sinus floor was filled with the biomaterial (Figure 2) previously folded on itself and moistened with physiological serum or with blood ponctioned locally. Filling could be completed with additional biomaterial blocs in order to obtain a complete filling of the space until outcropping (Figure 3). Once the material in place, it gorged itself with blood allowing for a perfect fitting of the space and the possible remaining gaps. We did not use any additional membrane, neither to cover the bony window nor to plug a possible tear of the membrane. Closure was performed with non-resorbable thread. A control orthopantomogram at least was performed directly after surgery. Antibiotherapy was prescribed (amoxicilline 1g / clavulanic acid 125mg 3x/day or clindamycine 600mg 3x/day in case of allergies to  $\beta$ -lactamines for seven days. Analgesics (paracetamol and codeine or tramadol) and chlorhexidine mouth rinses for 10 days were given. Nose blowing was forbidden for three weeks. Lukewarm soft diet was recommended for one week. Sutures were removed the 15th day. A CBCT or a CT scan was realized around the 5th postoperative month to assess the gain in height and to evaluate the length of implants. Implants (Biomet 3i or Straumann – 4 in diameter and 8mm in length at least) were inserted under local anesthesia around the 6<sup>th</sup> month.

## RESULTS

Nineteen patients (21 SFE) could be included in the study. Characteristics of patients are summed up in table 1. Average bone height was 3,8mm [1.5 - 5.8] before SFE and 12.7mm [3.5 - 20.6] after SFE, representing a mean gain in height of 8,9mm [0 – 16.8]. Mean biomaterial volume used by SFE was 7,6mm<sup>3</sup> [1.7 - 12.6]. Average number of implants placed after SFE was 2.1 by side [0 - 3]. Mean Implant survival rate was of 86,4% with a mean follow-up of 19 months after functional loading and 31months [12 - 59] after insertion of implants. The implant survival rate was calculated with functional implants loaded over implants placed in SFE.

Two failures occurred. In one case, SFE failed because of infection and the patient could not be implanted. In the second case, integration of the implants into the augmented sinus could not be achieved and the implants were lost six months after insertion.

Two perforations of the sinus membrane were identified during the SFE procedure without any consequences on the success of the SFE or on implant placement.

## DISCUSSION

Matri<sup>TM</sup> Bone is a safe, efficient and easy to use filling biomaterial for SFE. It allows for reliable and predictable results. The technique is simple, repeatable and leads to a low rate of complications, even in case of peroperative sinus membrane perforation.

According to recent studies, implant survival rates after SFE with lateral approach varies from 75.57% to 100%, 3 to 7 years after functional loading, that matches our 86.4% implant survival rate. No differences in implant survival rates exist when it comes to biomaterials (4,8).

Average gain in height was 8.9mm at six months follow-up in our study, that corresponds to usual results when autogenous or xenogenous bone grafts are used (9,10).

We had two recognized per-operative sinus membrane perforations in our series. These perforations had no consequences neither on the SFE success nor on the implant success. According to studies, sinus membrane perforations occur in about 20% of the cases (4) and expose to the risk of intra-sinusal migration of graft material particles of sinusitis and thus of SFE failures (11). Matri™ Bone is in the form of cohesive blocks thanks to the collagen matrix and this drastically reduces the risk of particle migration even in case of sinus membrane perforation (12). We had 9.5% evident membrane perforations in our study and, despite no use of additional collagen or any other kind of membrane, we didn't notice any particle migration in our patients. The use of biomaterials instead of autologous bone allows for less morbidity as no donor site is needed, for a diminution of the operative time and for less resorption (13,14). Allografts or xenografts may lead to infectious disease transmission even if the risk is said to be very low and so far unknown bacterial or viruses contamination cannot be excluded (15). Allografts constitute a natural bone scaffold submitted to a high resorption rate when compared to other graft material and more likely to be used in cortico-cancellous bone blocks for alveolar bone grafting (16). Xenografts have the same limitations and present in addition a risk of immunological problems and of specific disease transmission (porcine endogenous retrovirus, bovine spongiform encephalopathy) (17,18). On the other hand, bone graft materials have a cost and there might exist some cultural or religious limitations to their use. Concerning resorption, allo- and xenografts seem to be more resorbed when compared to synthetic biomaterials even if level of confidence is low (16). Among synthetic biomaterials,  $\beta$ -TCP gave good results in some studies, but it seems to be resorbed as much as autologous bone. Its association with HA seems to lead to greater new bone formation compared to xenografts (16,19). The association with a collagen matrix allows for cohesivity, provides a better ease of use and hemostatic properties when used dry (12). Our implant success rate was comparable to the actual literature but comparative, randomized (if possible) studies dealing with a greater number of patients and showing histomorphological data must be performed in order to confirm these good results.

## BIBLIOGRAPHIE :

1. Zitzmann NU, Schärer P. Sinus elevation procedures in the resorbed posterior maxilla. Comparison of the crestal and lateral approaches. *Oral Surg Oral Med Oral Pathol Oral Radiol Endod.* janv 1998;85(1):8-17.
2. Aghaloo TL, Misch C, Lin G-H, Iacono VJ, Wang H-L. Bone Augmentation of the Edentulous Maxilla for Implant Placement: A Systematic Review. *Int J Oral Maxillofac Implants.* 2016;31 Suppl:s19-30.
3. Tatum H. Maxillary and sinus implant reconstructions. *Dent Clin North Am.* avr 1986;30(2):207-29.
4. Tan WC, Lang NP, Zwahlen M, Pjetursson BE. A systematic review of the success of sinus floor elevation and survival of implants inserted in combination with sinus floor elevation. Part II: transalveolar technique. *J Clin Periodontol.* sept 2008;35(8 Suppl):241-54.
5. Jensen OT, Shulman LB, Block MS, Iacono VJ. Report of the Sinus Consensus Conference of 1996. *Int J Oral Maxillofac Implants.* 1998;13 Suppl:11-45.
6. Galindo-Moreno P, Avila G, Fernández-Barbero JE, Aguilar M, Sánchez-Fernández E, Cutando A, et al. Evaluation of sinus floor elevation using a composite bone graft mixture. *Clin Oral Implants Res.* juin 2007;18(3):376-82.
7. Nkenke E, Stelzle F. Clinical outcomes of sinus floor augmentation for implant placement using autogenous bone or bone substitutes: a systematic review. *Clinical Oral Implants Research.* sept 2009;20:124-33.
8. Corbella S, Taschieri S, Del Fabbro M. Long-term outcomes for the treatment of atrophic posterior maxilla: a systematic review of literature. *Clin Implant Dent Relat Res.* févr 2015;17(1):120-32.
9. Lutz R, Berger-Fink S, Stockmann P, Neukam FW, Schlegel KA. Sinus floor augmentation with autogenous bone vs. a bovine-derived xenograft - a 5-year retrospective study. *Clinical Oral Implants Research.* juin 2015;26(6):644-8.
10. Tetsch J, Tetsch P, Lysek DA. Long-term results after lateral and osteotome technique sinus floor elevation: a retrospective analysis of 2190 implants over a time period of 15 years. *Clinical Oral Implants Research.* mai 2010;21(5):497-503.
11. Doud Galli SK, Lebowitz RA, Giacchi RJ, Glickman R, Jacobs JB. Chronic sinusitis complicating sinus lift surgery. *Am J Rhinol.* juin 2001;15(3):181-6.
12. Alayan J, Ivanovski S. A prospective controlled trial comparing xenograft/autogenous bone and collagenstabilized xenograft for maxillary sinus augmentation-Complications, patient-reported outcomes and volumetric analysis. *Clin Oral Implants Res.* févr 2018;29(2):248-62.
13. Wallace SS, Tarnow DP, Froum SJ, Cho S-C, Zadeh HH, Stoupel J, et al. Maxillary Sinus Elevation by Lateral Window Approach: Evolution of Technology and Technique. *Journal of Evidence Based Dental Practice.* sept 2012;12(3):161-71.
14. Boyne PJ, James RA. Grafting of the maxillary sinus floor with autogenous marrow and bone. *J Oral Surg.* août 1980;38(8):613-6.
15. Zimmermann G, Moghaddam A. Allograft bone matrix versus synthetic bone graft substitutes. *Injury.* sept 2011;42:S16-21.

16. Corbella S, Taschieri S, Weinstein R, Del Fabbro M. Histomorphometric outcomes after lateral sinus floor elevation procedure: a systematic review of the literature and meta-analysis. *Clin Oral Implants Res.* sept 2016;27(9):1106-22.
17. Campana V, Milano G, Pagano E, Barba M, Cicione C, Salonna G, et al. Bone substitutes in orthopaedic surgery: from basic science to clinical practice. *Journal of Materials Science: Materials in Medicine.* oct 2014;25(10):2445-61.
18. Fernandez de Grado G, Keller L, Idoux-Gillet Y, Wagner Q, Musset A-M, Benkirane-Jessel N, et al. Bone substitutes: a review of their characteristics, clinical use, and perspectives for large bone defects management. *Journal of Tissue Engineering.* janv 2018;9:204173141877681.
19. Meyer C, Chatelain B, Benarroch M, Garnier J-F, Ricbourg B, Camponovo T. [Massive sinus-lift procedures with beta-tricalcium phosphate: long-term results]. *Rev Stomatol Chir Maxillofac.* avr 2009;110(2):69-75.

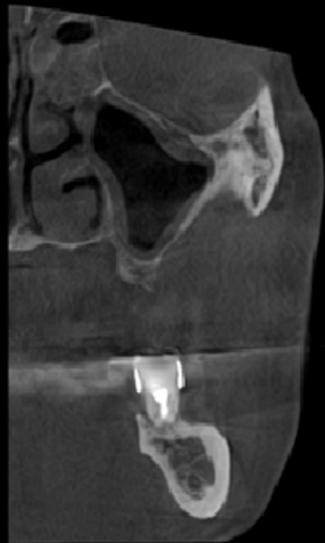

R

I

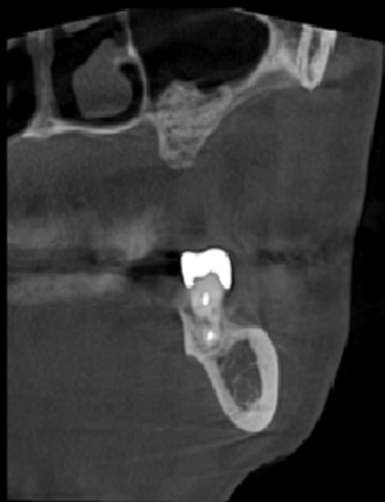

R

I



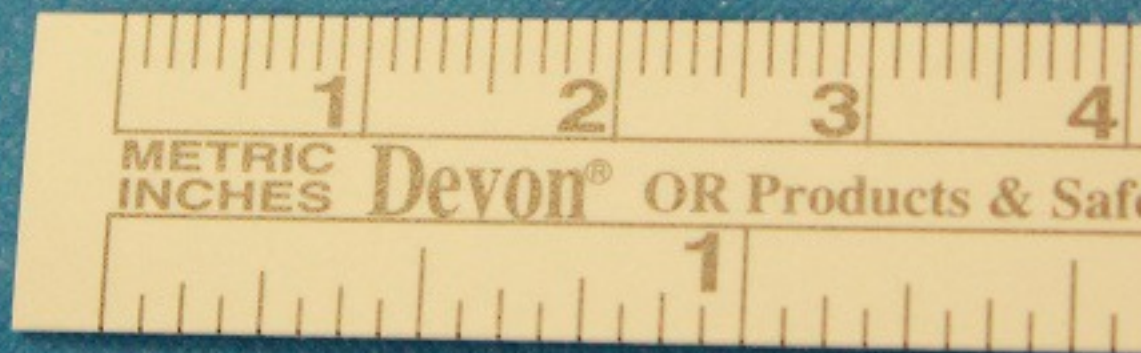

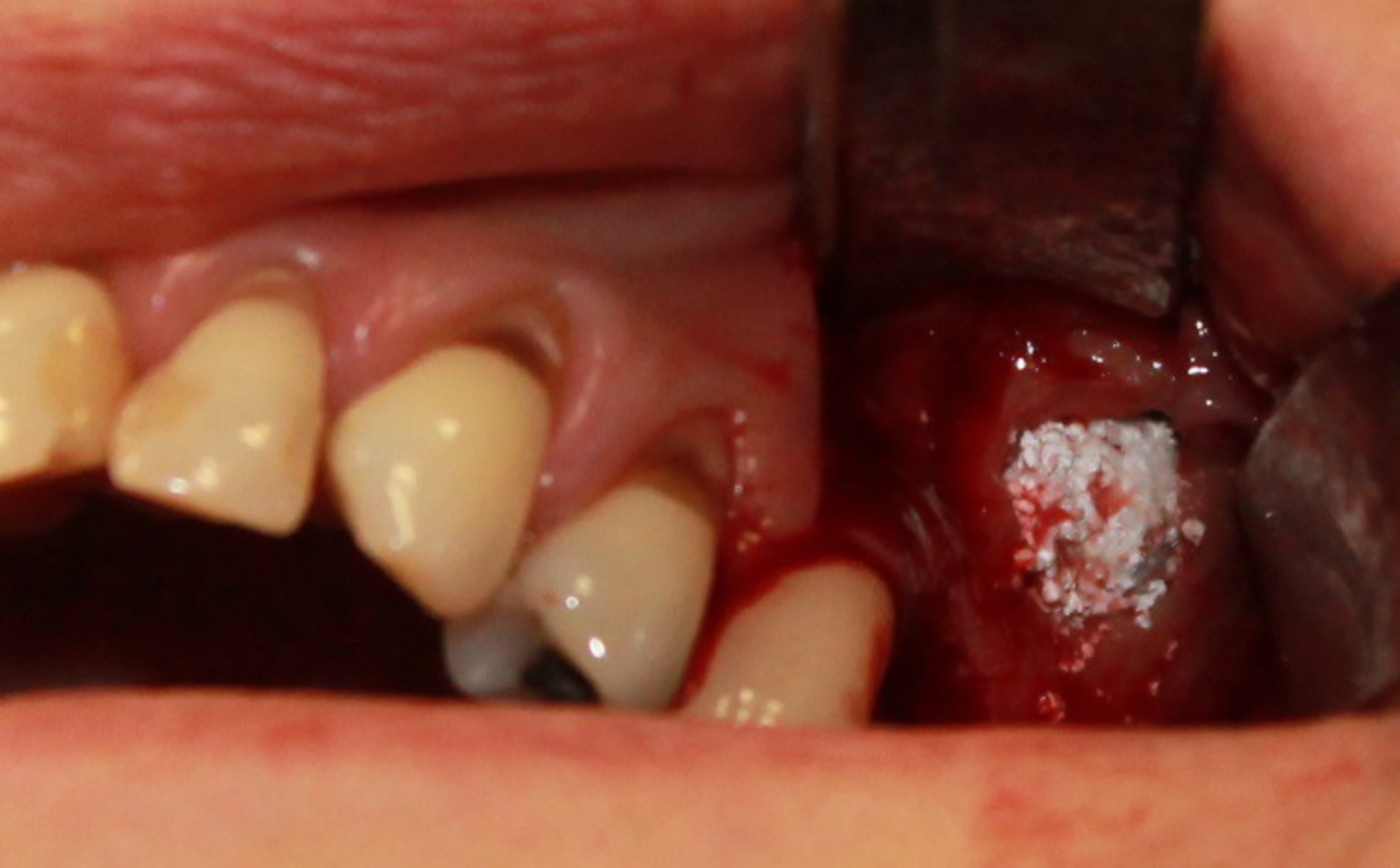

Age	Gender	Side	Bone height before SFE (in mm)	Bone height after SFE (the 6th month) (in mm)	Gain of height (in mm)	Volume of grafting material (cm³)	Membrane perforation	Number of implants placed after SFE	Follow-up after insertion of implants (months)
60	W	L	3,8	20,6	16,8	5,2	No	2	53
52	W	R	3,2	16,5	13,3	12,6	No	2	28
61	M	R	3,5	14,2	10,7	12,6	No	2	26
65	M	R	4,0	13,2	9,2	5,2	No	2	59
47	W	R	1,5	9,1	7,6	5,2	No	2	49
63	M	L	5,2	12,5	7,3	12,6	No	2	49
64	W	L	4,8	17,9	13,1	3,7	No	2	32
62	W	R L	2,6 3,5	12,5 13,3	9,9 9,8	6,5	No	3 3	28
						5,9	No		
59	W	R	2,1	14,9	12,8	6,9	No	2	30
35	M	R	4,3	9,1	4,8	12,6	Yes	1	26
62	M	R	1,6	13,0	11,4	5,2	No	3	39
69	M	L	5,8	15,2	9,4	3,5	No	3	25
66	M	L	3,3	11,7	8,4	12,6	No	1	22
63	W	L	3,5	3,5	0	12,6	No	0	32
66	W	L	5,1	10,5	5,4	1,7	No	2	24
58	W	L	4,4	11,9	7,5	5,2	Yes	2	18
64	W	R L	3,6 4,0	12,9 8,9	9,3 4,9	7,0	No	3 3	12
						5,6	No		
59	W	L	5,7	10,7	5,0	5,2	No	1	18
73	M	L	4,5	13,8	9,3	12,6	No	3	18
60,3[35;73]			3,8[1,5;5,8]	12,7[3,5;20,6]	8,9[0;16,8]	7,6[1,7 ;12,6]	9,5%	2,1[0 ;3]	31[12;59]

TABLE 1 : CHARACTERISTICS OF THE SURVEYED POPULATION (L:LEFT R: RIGHT W: WOMAN M: MAN)