



Case Report: Acquired Disseminated BCG in the Context of a Delayed Immune reconstitution After Hematological Malignancy

Vincent Gies, Yannick Dieudonné, Florence Morel, Wladimir Sougakoff, Raphaël Carapito, Aurélie Martin, Noëlle Weingertner, Léa Jacquel, Fabrice Hubele, Cornélia Kuhnert, et al.

► To cite this version:

Vincent Gies, Yannick Dieudonné, Florence Morel, Wladimir Sougakoff, Raphaël Carapito, et al.. Case Report: Acquired Disseminated BCG in the Context of a Delayed Immune reconstitution After Hematological Malignancy. *Frontiers in Immunology*, 2021, 12, <10.3389/fimmu.2021.696268>. <hal-03406526>

HAL Id: hal-03406526

<https://hal.science/hal-03406526v1>

Submitted on 27 Oct 2021

HAL is a multi-disciplinary open access archive for the deposit and dissemination of scientific research documents, whether they are published or not. The documents may come from teaching and research institutions in France or abroad, or from public or private research centers.

L'archive ouverte pluridisciplinaire **HAL**, est destinée au dépôt et à la diffusion de documents scientifiques de niveau recherche, publiés ou non, émanant des établissements d'enseignement et de recherche français ou étrangers, des laboratoires publics ou privés.



HAL Authorization



Case Report: Acquired Disseminated BCG in the Context of a Delayed Immune Reconstitution After Hematological Malignancy

Vincent Gies^{1,2,3}, Yannick Dieudonné^{1,2}, Florence Morel^{4,5}, Wladimir Sougakoff^{4,5}, Raphaël Carapito^{2,6}, Aurélie Martin⁷, Noëlle Weingertner⁸, Léa Jacquel^{1,2}, Fabrice Hubele⁹, Cornelia Kuhnert¹⁰, Sophie Jung^{2,11}, Frederic Schramm¹², Pierre Boyer¹², Yves Hansmann⁷, François Danion⁷, Anne-Sophie Korganow^{1,2} and Aurélien Guffroy^{1,2*}

¹ Department of Clinical Immunology and Internal Medicine, National Reference Center for Systemic Autoimmune Diseases (CNR RESO), Tertiary Center for Primary Immunodeficiency, Strasbourg University Hospital, Strasbourg, France, ² Université de Strasbourg, INSERM UMR-S1109, Institut thématique interdisciplinaire (ITI) de Médecine de Précision de Strasbourg, Transplantex NG, Faculté de médecine, Fédération Hospitalo-Universitaire OMICARE, Fédération de Médecine Translationnelle de Strasbourg (FMTS), Strasbourg, France, ³ Université de Strasbourg, Faculty of Pharmacy, Illkirch, France, ⁴ APHP-Sorbonne Université, Hôpital Pitié-Salpêtrière, Laboratoire de Bactériologie-Hygiène, Centre National de Référence des Mycobactéries et de la Résistance des Mycobactéries aux Antituberculeux (CNR-MyRMA), Paris, France, ⁵ Sorbonne Universités, Inserm, Centre d'Immunologie et des Maladies Infectieuses (Cimi-Paris), UMR 1135, Paris, France, ⁶ Immunology Laboratory, Strasbourg University Hospital, Strasbourg, France, ⁷ Department of Infectiology, Strasbourg University Hospital, Strasbourg, France, ⁸ Département of Pathology, Strasbourg University Hospital, Strasbourg, France, ⁹ Département of Nuclear Medicine and Molecular Imaging, ICANS, University Hospital of Strasbourg, Strasbourg, France, ¹⁰ Department of Internal Medicine, Strasbourg University Hospital, Strasbourg, France, ¹¹ Hôpitaux Universitaires de Strasbourg, Centre de Référence Maladies Rares Orales et Dentaires (O-Rares), Pôle de Médecine et de Chirurgie Bucco-Dentaires, Strasbourg, France, ¹² Laboratory of Bacteriology, Strasbourg University Hospital, Virulence bactérienne Précoce UR7290-Lyme Borreliosis Group, FMTS-CHRU Strasbourg, Institut de Bactériologie, Strasbourg, France

OPEN ACCESS

Edited by:

Sergio Rosenzweig,
National Institutes of Health (NIH),
United States

Reviewed by:

Saul Oswaldo Lugo Reyes,
National Institute of Pediatrics, Mexico
Hassan Abolhassani,
Karolinska University Hospital,
Sweden

*Correspondence:

Aurélien Guffroy
aurelien.guffroy@chru-strasbourg.fr

Specialty section:

This article was submitted to
Primary Immunodeficiencies,
a section of the journal
Frontiers in Immunology

Received: 16 April 2021

Accepted: 15 July 2021

Published: 03 August 2021

Citation:

Gies V, Dieudonné Y, Morel F, Sougakoff W, Carapito R, Martin A, Weingertner N, Jacquel L, Hubele F, Kuhnert C, Jung S, Schramm F, Boyer P, Hansmann Y, Danion F, Korganow A-S and Guffroy A (2021) Case Report: Acquired Disseminated BCG in the Context of a Delayed Immune Reconstitution After Hematological Malignancy. *Front. Immunol.* 12:696268. doi: 10.3389/fimmu.2021.696268

Context: Disseminated infections due to *Mycobacterium bovis* Bacillus Calmette-Guérin (BCG) are unusual and occur mostly in patients with inborn error of immunity (IEI) or acquired immunodeficiency. However, cases of secondary BCGosis due to intravesical BCG instillation have been described. Herein, we present a case of severe BCGosis occurring in an unusual situation.

Case Description: We report one case of severe disseminated BCG disease occurring after hematological malignancy in a 48-year-old man without BCG instillation and previously vaccinated in infancy with no complication. Laboratory investigations demonstrated that he was not affected by any known or candidate gene of IEI or intrinsic cellular defect involving IFN γ pathway. Whole genome sequencing of the BCG strain showed that it was most closely related to the *M. bovis* BCG Tice strain, suggesting an unexpected relationship between the secondary immunodeficiency of the patient and the acquired BCG infection.

Conclusion: This case highlights the fact that, in addition to the IEI, physicians, as well as microbiologists and pharmacists should be aware of possible acquired disseminated BCG disease in secondary immunocompromised patients treated in centers that administrate BCG for bladder cancers.

Keywords: BCG, BCGosis-susceptible PIDs, Immunodeficiency, hematological malignancies, contamination, case report

INTRODUCTION

Disseminated infections due to *Mycobacterium bovis* Bacillus Calmette-Guérin (BCG) are rare and occur in three types of conditions. First, it occurs in rare cases of inborn errors of immunity (IEI) involving phagocytosis, such as chronic granulomatous diseases (CGD), or interferon-gamma (IFN γ) pathways (called Mendelian susceptibility to mycobacterial diseases or MSMD) at the time of BCG vaccination. The second situation concerns cases associated with acquired immunodeficiency to IFN γ pathways that are described as a phenocopy of IEI. They lead to opportunistic infections (fungi, parasites, and bacteria), tuberculosis, and infection due to non-tuberculosis mycobacteria (1–4). Finally, reactivations are described in immunocompromised patients with human immunodeficiency virus (HIV) (5, 6), and cases of secondary disseminated BCG disease (BCGosis) are also reported under BCG therapy for bladder malignancy (7, 8). Here, we described a case of severe secondary BCGosis occurring after hematological malignancy in an adult without BCG instillation and previously vaccinated in infancy with no complication.

CASE DESCRIPTION

A 48-year-old Caucasian man was referred to our department for progressive asthenia, anorexia, and cachexia (–12 kg in 9 months).

His main medical history was a hematological malignancy (OMS 2008 grade 1–2 follicular lymphoma) diagnosed 3 years before and involving the lacrimal gland and the bowel. Biopsies (right part of the colon) revealed a monotypic lymphoid infiltrate made of CD20+, CD5–, CD10+, and Bcl6+ lymphocytes with a Ki67 index at 50%. Lungs were not involved at this time (**Supplementary Figure S1**). He was treated with combined chemotherapy (R-CHOP) and a maintenance therapy with Rituximab every 2 months, for 18 months. He had experienced neither opportunistic and severe infections nor autoimmune diseases. Timeline of his medical history is resumed in **Figure 1**.

Seven months after the last Rituximab therapy, the patient presented fever, splenomegaly (17 cm), and fine dry crackles at

pulmonary auscultation with dyspnea (New York Heart Association Classification class II–IV). An interstitial lung disease with nodular lesions was diagnosed on CT-scan with a decline of alveolar exchanges on breath tests (**Figure 2A**). Broncho-alveolar lavage (BAL) revealed an alveolar lymphocytosis (230,000 cells/ml, 67% lymphocytes, 28% macrophages) with inverted CD4/CD8 ratio and without any virus (screened by PCR), bacteria, or parasite in culture. Biology showed inflammatory syndrome, acute renal failure, pancytopenia with severe lymphopenia, mild neutropenia, thrombopenia and anemia, as well as hypogammaglobulinemia (**Supplementary Table S1**). Bone marrow aspiration revealed a poor cellularity and fat involution (reflecting likely the nutritional deficiency state) without malignant cells. Considering kidney failure, a biopsy was made and revealed an acute interstitial nephritis without glomerular lesions. 18F-FDG PET/CT-scan showed several hypermetabolic lesions (tonsil, lung nodules, and parenchyma) but no hypermetabolism of the spleen. Within a couple of days, the condition of the patient worsened with hypoxemia requiring increasing level of oxygen despite probabilistic antibiotherapy (sulfamethoxazole/trimethoprim for *Pneumocystis jirovecii* PCR+ in BAL and large-spectrum antibacterial therapy with piperacillin/tazobactam). Corticosteroids were added and transiently improved the respiratory state. A lung biopsy was performed that finally revealed invasive infection by *M. bovis* BCG, suspected by Ziehl-Neelsen coloration and confirmed by PCR and culture (**Figure 2B**). The *M. bovis* BCG strain was also found in the bone marrow and blood cultures. The strain was phenotypically susceptible to rifampicin, isoniazid, and ethambutol. *Cryptococcus neoformans* was also identified in lung biopsy but without central nervous system involvement. HIV PCR and serology were negative. Phagocytosis assays were normal, discarding the hypothesis of chronic granulomatous disease.

Despite a treatment regimen of isoniazid, rifampin, pyrazinamide, and ethambutol for BCGosis, initiated before the strain identification, and fluconazole for *Cryptococcus*, the patient state worsened with need for intensive care unit support. Corticosteroids were re-introduced, and G-CSF therapy was added two times per week. We hypothesized a primary or secondary defect in IFN γ pathway, such as an autoimmunization



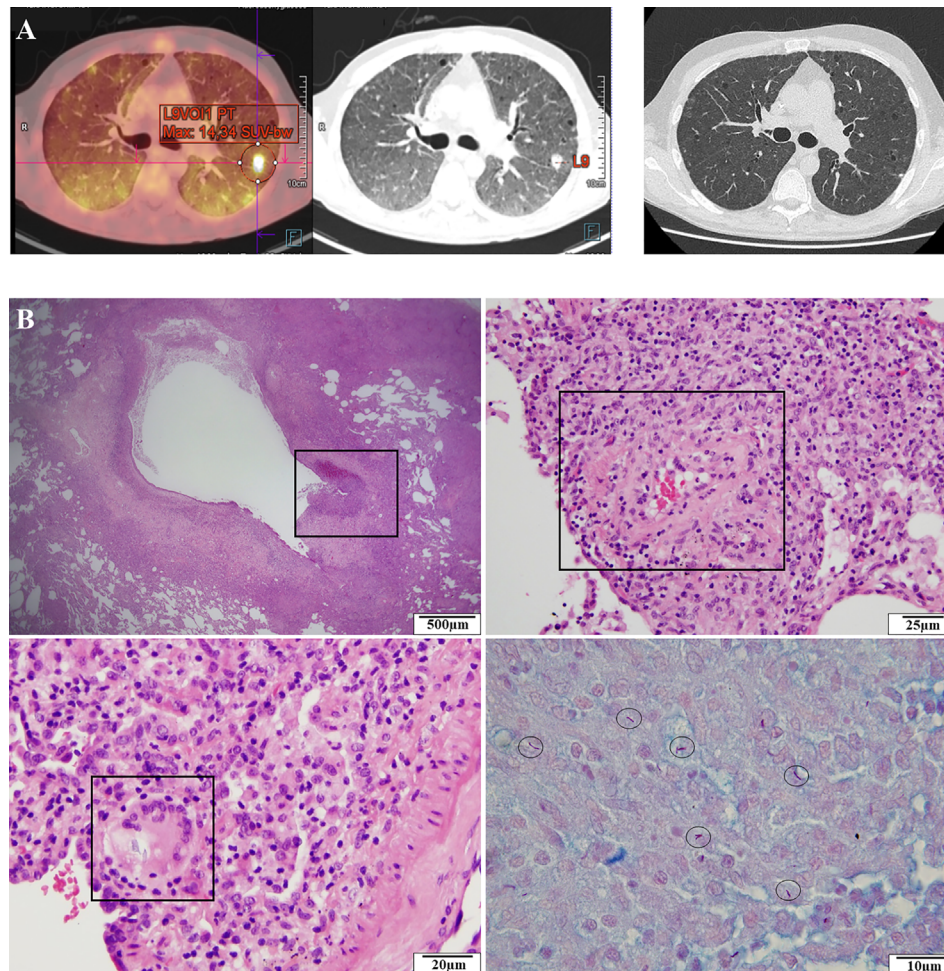

FIGURE 2 | Clinical evolution and histological analysis of the patient. **(A)** 18F-FDG-TEP-CT-scan revealing an interstitial lung disease with nodular lesions (left). CT-scan normalization after 3 months (right). **(B)** Histological analysis showing a peri-bronchial granulomatous inflammation with ulceration (upper left), a perivascular granuloma (upper right), giant multinucleated cells (lower left), and BAAR with Ziehl-Neelsen staining (lower right).

against IFN γ , and we decided to introduce Imukin[®] as an add-on therapy (50 µg S.C. three times/week and after 2 weeks at 100 µg S.C. three times/week) (**Supplementary Table S1**). This strategy finally allowed an improvement of the patient's condition with CT-scan and TEP-scan complete normalization after 3 and 6 months, respectively (**Figure 2A**). Interferon therapy was maintained during 12 months with bi-antibiotherapy (rifampicin and isoniazid) and fluconazole after the complete remission in order to avoid any relapse, and 12 months after treatment's discontinuation, the patient remained in complete remission.

Functional Analysis

The patient harbored a severe post-chemotherapy lymphopenia with delayed immune reconstitution of B-cell and T-cell compartment, i.e., very low level of CD19⁺ cells with a selective lack of IgM production, and low levels of naive CD45RA⁺ T cells. CD4/CD8 ratio was conserved in proportion (**Supplementary**

Table S1). The absolute number of monocytes was normal with 55% of classical, 18% of intermediate, and 27% non-classical monocytes.

Potential IFN pathway defects that may lead to ineffective response towards BCG were explored. IFN γ stimulation of peripheral mononuclear cells (PBMCs) from a healthy donor (HD) in the presence of 25% (v/v) allogenic HD or patient's serum (from different time points, i.e., before, during, and after IFN γ therapy) did not impair STAT1 phosphorylation. Similarly, no significant difference in STAT1 phosphorylation was observed when we mixed the IFN γ and the patient's serum before using it to stimulate PBMCs from HD. These results suggested for the absence of anti-IFN γ autoantibodies or any other autoantibodies that may directly hinder/block IFN γ signaling (**Figures 3A–C**). Absence of anti-GM-CSF autoantibodies was also confirmed (data not shown). STAT1 phosphorylation, after IFN γ stimulation of monocytes from the patient, was preserved (**Figure 3D**). CD4⁺ T cells from the

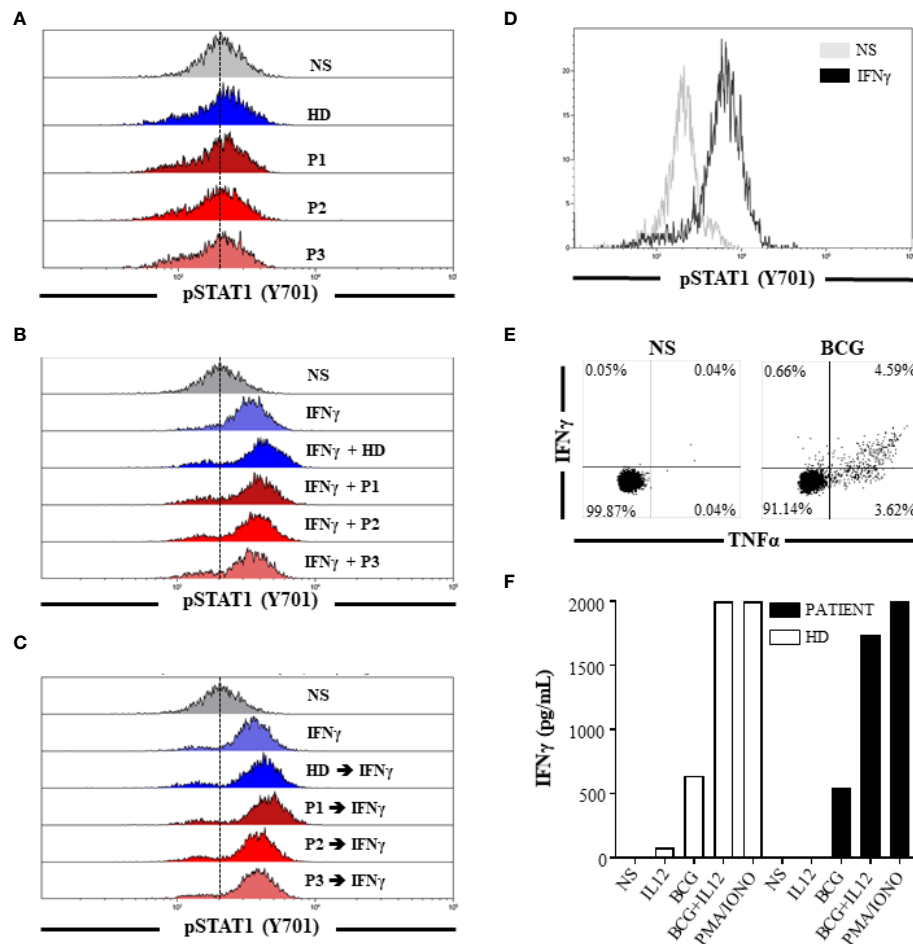

FIGURE 3 | Absence of IFN γ or other autoantibodies that may directly hinder/block IFN γ signaling and normal response to IFN γ or BCG stimulation. STAT1 phosphorylation (Y701) of HD monocytes after stimulation for 15 min **(A)** with 25% (v/v) allogenic HD or patient's serum (from different time points: P1, P2, and P3) and **(B)** with IFN γ previously mixed with 25% (v/v) allogenic HD or patient's serum (from different time points: P1, P2, and P3). **(C)** STAT1 phosphorylation (Y701) of HD monocytes after IFN γ stimulation for 15 min. Cells were preincubated 30 min at room temperature in the presence of 25% (v/v) HD or patient's serum (from different time points: P1, P2, and P3) and washed before IFN γ stimulation. **(D)** STAT1 phosphorylation (Y701) of monocytes from the patient after IFN γ stimulation for 15 min. **(E)** Frequency of IFN γ ⁺ and/or TNF α ⁺ CD4⁺ T cells from the patient after no stimulation or stimulation with heat inactivated BCG for 48 h. **(F)** IFN γ concentration in culture supernatant after no stimulation, IL12, heat-inactivated BCG, or PMA/IONO stimulation of PBMC from the patient and one HD for 48 h. BCG: bacillus Calmette-Guérin; HD, healthy donor; IFN γ , interferon gamma; NS, non-stimulated; P1, patient's serum before BCGosis diagnosis and IFN γ therapy (2018-08); P2, patient's serum at the time of BCGosis diagnosis and during IFN γ therapy (2018-11); P3, patient's serum after BCGosis diagnosis and IFN γ therapy (2019-02).

patient responded to BCG (**Figure 3E**) and showed no apparent defect of IFN γ production after BCG \pm IL12 stimulation (**Figure 3F**). Altogether, these results did not support the hypothesis of an IEI or acquired immunodeficiency related to defective host defense mechanisms against BCG.

Genomic Analysis

Whole exome sequencing (WES) was performed but did not reveal/detect any known mutations or unknown variants with high *in silico* predicted consequence (CADD > 10, MAF <

0.005%) involved in MSMD (i.e., *IL12RB1*, *IL12B*, *IL12RB2*, *IL23R*, *IFNGR1*, *IFNGR2*, *STAT1*, *CYBB*, *IRF8*, *SPPL2A*, *TYK2*, *ISG15*, *RORC*, *JAK1*, and *NEMO*) (9). Similarly, no candidate genes of IEI were found (**Supplementary Table S2**).

Whole genome sequencing (WGS) of *M. bovis* BCG strain and comparative phylogenomic analysis with the genomes of reference *M. bovis* BCG strains were performed at the National Reference Center for Mycobacteria and Resistance of Mycobacteria to Antituberculosis (CNR-MyRMA). The results showed that the patient's strain (*M. bovis* BCG_1811074784, **Figure 4**) was most closely related to the *M. bovis* BCG Tice strain.

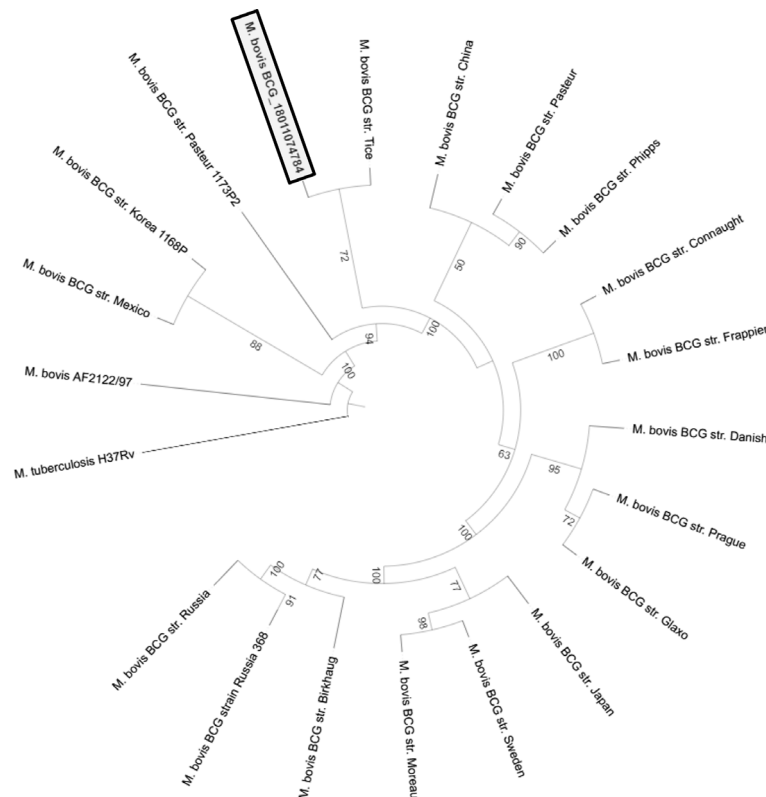

FIGURE 4 | Maximum likelihood phylogenetic tree representing the relationship between the clinical *M. bovis* BCG strain (*M. bovis* BCG_1811074784) and reference *M. bovis* BCG strains. Bootstrap values of each branch are indicated.

DISCUSSION

Because of the opportunistic features of infection (severe BCGosis, *Cryptococcus*) and considering the remission of the patient after IFN γ therapy introduction, we suspected a late-onset IEI. However, no rare monogenic causes of genetic susceptibility to tuberculosis, or genetic risk factor such as P1104A TYK2 allele (10), were found; neither did we find other known pathogenic variants involved in IEI. Although we cannot totally exclude the existence of some unknown genetic susceptibility factors not evidenced by our WES analysis, the fact that the patient was vaccinated several times (because of anergy to the intradermoreaction test) with BCG vaccine during infancy and did not develop any symptom argues against an IEI. Moreover, none of his relatives were infected by BCG or other mycobacteria, even after exposition to BCG for vaccination. Additionally, no intrinsic defect in IFN γ production or IFN γ response was detected. Anti-cytokine autoantibodies are known to be a cause of adult-onset infection susceptibility (also called “phenocopies” of IEI) (1, 11–13), but the presence of anti-IFN γ or anti-GM-CSF has been excluded.

Finally, WGS and comparative phylogenomic analysis of the isolated *M. bovis* BCG revealed that this clinical strain was more closely related to the *M. bovis* BCG Tice. *M. bovis* BCG vaccine strains were derived by the repeated *in vitro* passage of *M. bovis*

leading to its attenuation. The original BCG strain was distributed to many laboratories all around the world, which, in turn, carried out subcultures, generating daughter strains named according to their geographical origin. The BCG Tice strain is actually used as adjunctive therapy for superficial bladder cancer (OncoTICE®). Intravesical instillation of BCG for bladder cancer has been previously reported to be responsible for disseminated BCGosis in both immunocompromised and immunocompetent patients (7, 8, 14–16). The delay for BCGosis development is usually lower than 1 year, and some authors argued that the strain used in bladder installation could correlate with the frequency and severity of BCGosis (17). However, no vesical instillations were performed in our case and the results of the phylogenomic comparison might suggest the possibility of an acquired BCG infection during one of the chemotherapy sessions with an infection that remained latent during several months before becoming invasive. Interestingly, some cases of BCGosis have also been reported in patients with hematological malignancies who had never received intravesical BCG instillation (18–21), and a possible role of iatrogenic infection through central catheter was suggested (22) (**Supplementary Table S3**). Most of these cases were already linked to BCG Tice strain; the possible mechanism could be environmental contamination through aerosol generation during intra-vesical instillation or colonization of the outside of the central catheter by colonized gloves (18–21).

PERSPECTIVES

We report herein one case of severe BCGosis, possibly linked to intrahospital acquisition of the BCG Tice strain. We excluded the possibility of an underlying IEI and we showed an unexpected relationship between the secondary immunodeficiency of the patient, due to the lymphoma and its treatment, and the acquired BCG infection. Using IFN γ therapy in association with antibiotherapy, corticosteroids, and G-CSF, the patient progressively recovered with a complete remission after several months. Although only assumptions about the origin of this contamination can be made from this single case, physicians, especially hematologists and oncologists, as well as pharmacists and microbiologists should be aware of the risk of disseminated BCGosis in immunocompromised patients treated in centers that administrate BCG for bladder cancers.

DATA AVAILABILITY STATEMENT

The original contributions presented in the study are included in the article/**Supplementary Material**. Further inquiries can be directed to the corresponding author.

ETHICS STATEMENT

The patient's written consent was obtained.

REFERENCES

- Liew W-K, Thoon K-C, Chong C-Y, Tan NWH, Cheng D-T, Chan BSW, et al. Juvenile-Onset Immunodeficiency Secondary to Anti-Interferon-Gamma Autoantibodies. *J Clin Immunol* (2019) 39:512–8. doi: 10.1007/s10875-019-00652-1
- Bustamante J, Boisson-Dupuis S, Abel L, Casanova J-L. Mendelian Susceptibility to Mycobacterial Disease: Genetic, Immunological, and Clinical Features of Inborn Errors of IFN- γ Immunity. *Semin Immunol* (2014) 26:454–70. doi: 10.1016/j.smim.2014.09.008
- Al-Muhsen S, Casanova J-L. The Genetic Heterogeneity of Mendelian Susceptibility to Mycobacterial Diseases. *J Allergy Clin Immunol* (2008) 122:1043–51. doi: 10.1016/j.jaci.2008.10.037
- Fekrvand S, Yazdani R, Olbrich P, Gennery A, Rosenzweig SD, Condino-Neto A, et al. Primary Immunodeficiency Diseases and Bacillus Calmette-Guérin (Bcg)-Vaccine-Derived Complications: A Systematic Review. *J Allergy Clin Immunol Pract* (2020) 8:1371–86. doi: 10.1016/j.jaip.2020.01.038
- Saharia KK, Koup RA. T Cell Susceptibility to HIV Influences Outcome of Opportunistic Infections. *Cell* (2013) 155:505–14. doi: 10.1016/j.cell.2013.09.045
- Girardi E, Sabin CA, d'Arminio Monforte A, Hogg B, Phillips AN, Gill MJ, et al. Incidence of Tuberculosis Among HIV-Infected Patients Receiving Highly Active Antiretroviral Therapy in Europe and North America. *Clin Infect Dis* (2005) 41:1772–82. doi: 10.1086/498315
- Oladiran O, Nwosu I, Oladunjoye A, Oladunjoye O. Disseminated BCG Sepsis Following Intravesical Therapy for Bladder Carcinoma: A Case Report and Review of Literature. *J Community Hosp Intern Med Perspect* (2020) 10:168–70. doi: 10.1080/20009666.2020.1742475
- To U, Kim J, Chia D. Disseminated BCG: Complications of Intravesical Bladder Cancer Treatment. *Case Rep Med* (2014) 2014:e362845. doi: 10.1155/2014/362845
- Bousfiha A, Jeddane L, Picard C, Al-Herz W, Ailal F, Chatila T, et al. Human Inborn Errors of Immunity: 2019 Update of the IUIS Phenotypical Classification. *J Clin Immunol* (2020) 40:66–81. doi: 10.1007/s10875-020-00758-x
- Boisson-Dupuis S, Ramirez-Alejo N, Li Z, Patin E, Rao G, Kerner G, et al. Tuberculosis and Impaired IL-23-Dependent IFN- γ Immunity in Humans Homozygous for a Common TYK2 Missense Variant. *Sci Immunol* (2018) 3(30):eaau8714. doi: 10.1126/sciimmunol.aau8714
- Browne SK, Holland SM. Anticytokine Autoantibodies in Infectious Diseases: Pathogenesis and Mechanisms. *Lancet Infect Dis* (2010) 10:875–85. doi: 10.1016/S1473-3099(10)70196-1
- Uchida K, Beck DC, Yamamoto T, Berclaz P-Y, Abe S, Staudt MK, et al. Gm-Csf Autoantibodies and Neutrophil Dysfunction in Pulmonary Alveolar Proteinosis. *N Engl J Med* (2007) 356:567–79. doi: 10.1056/NEJMoa062505
- Kampmann B, Hemingway C, Stephens A, Davidson R, Goodsall A, Anderson S, et al. Acquired Predisposition to Mycobacterial Disease Due to Autoantibodies to IFN- γ . *J Clin Invest* (2005) 115:2480–8. doi: 10.1172/JCI19316
- Pérez-Jacoiste Asín MA, Fernández-Ruiz M, López-Medrano F, Lumbreras C, Tejido Á, San Juan R, et al. Bacillus Calmette-Guérin (Bcg) Infection Following Intravesical Bcg Administration as Adjunctive Therapy For Bladder Cancer. *Med (Baltimore)* (2014) 93(17):236–54. doi: 10.1097/MD.0000000000000119
- Lukacs S, Tschobotko B, Szabo NA, Symes A. Systemic BCG-Osis as a Rare Side Effect of Intravesical Bcg Treatment for Superficial Bladder Cancer. *Case Rep Urol* (2013) 2013:821526. doi: 10.1155/2013/821526
- Westhovens IM, Vanden Abeele M-E, Messiaen PE, van der Hilst JC. Systemic BCG Infection in a Patient With Pancytopenia and Fever 9 Years After Intravesical BCG Administration for Bladder Cancer. *BMJ Case Rep* (2016) 2016:bcr2016215599. doi: 10.1136/bcr-2016-215599
- Levi LI, Schlemmer F, de Castro N, Brun O, Veziris N, Argemi X, et al. Bacillus Calmette-Guérin Infection Following Intravesical Instillation: Does the Strain Matter? *Med Mal Infect* (2019) 49:350–5. doi: 10.1016/j.medmal.2018.11.014

AUTHOR CONTRIBUTIONS

VG, A-SK, and AG contributed to conception and design of the study. YD, FM, WS, AM, NW, LJ, FH, CK, SJ, FS, PB, YH, FD, A-SK, and AG contributed to the collection of the data. VG, YD, FM, WS, RC, FS, PB, and AG performed the analysis. VG and AG wrote the first draft of the manuscript. YD, FM, WS, RC, AM, NW, LJ, FH, CK, SJ, FS, PB, YH, FD, A-SK, and AG wrote sections of the manuscript. All authors contributed to the article and approved the submitted version.

ACKNOWLEDGMENTS

We thank the physicians who helped us to take care of the patient reported in the manuscript. We thank the “Hôpitaux Universitaires de Strasbourg” for their support; the ERNs (European Reference Networks for rare disease), RITA (Rare Immunodeficiency, Autoinflammatory and Autoimmune Diseases), and ReCONNET (European Reference Network on Rare and Complex Connective Tissue and Musculoskeletal Diseases); and the INTERREG V program [PERSONALIS project, co-financed by the European regional development fund (ERDF)].

SUPPLEMENTARY MATERIAL

The Supplementary Material for this article can be found online at: <https://www.frontiersin.org/articles/10.3389/fimmu.2021.696268/full#supplementary-material>

18. Coppes MJ, Olivieri NF, Howes M, Pusic M, Gold R, Richardson SE. Mycobacterial Brain Abscess Possibly Due to Bacille Calmette-Guérin in an Immunocompromised Child. *Clin Infect Dis* (1992) 14:662–5. doi: 10.1093/clinids/14.3.662
19. Stone MM, Vannier AM, Storch SK, Peterson C, Nitta AT, Zhang Y. Meningitis Due to Iatrogenic Bcg Infection in Two Immunocompromised Children. *New Engl J Med* (1995) 333:561–3. doi: 10.1056/NEJM199508313330905
20. Waecker NJ, Stefanova R, Cave MD, Davis CE, Dankner WM. Nosocomial Transmission of Mycobacterium Bovis Bacille Calmette-Guerin to Children Receiving Cancer Therapy and to Their Health Care Providers. *Clin Infect Dis* (2000) 30:356–62. doi: 10.1086/313652
21. Vos MC, de Haas PEW, Verbrugh HA, Renders NHM, Hartwig NG, de Man P, et al. Nosocomial Mycobacterium Bovis-Bacille Calmette-Guérin Infections Due to Contamination of Chemotherapeutics: Case Finding and Route of Transmission. *J Infect Dis* (2003) 188:1332–5. doi: 10.1086/379034
22. Meije Y, Martínez-Montauti J, Caylà JA, Loureiro J, Ortega L, Clemente M, et al. Healthcare-Associated Mycobacterium Bovis-Bacille Calmette-Guérin (Bcg) Infection in Cancer Patients Without Prior BCG Instillation. *Clin Infect Dis* (2017) 65:1136–43. doi: 10.1093/cid/cix496

Conflict of Interest: The authors declare that the research was conducted in the absence of any commercial or financial relationships that could be construed as a potential conflict of interest.

Publisher's Note: All claims expressed in this article are solely those of the authors and do not necessarily represent those of their affiliated organizations, or those of the publisher, the editors and the reviewers. Any product that may be evaluated in this article, or claim that may be made by its manufacturer, is not guaranteed or endorsed by the publisher.

Copyright © 2021 Gies, Dieudonné, Morel, Sougakoff, Carapito, Martin, Weingertner, Jacquel, Hubele, Kuhnert, Jung, Schramm, Boyer, Hansmann, Danion, Korganow and Guffroy. This is an open-access article distributed under the terms of the Creative Commons Attribution License (CC BY). The use, distribution or reproduction in other forums is permitted, provided the original author(s) and the copyright owner(s) are credited and that the original publication in this journal is cited, in accordance with accepted academic practice. No use, distribution or reproduction is permitted which does not comply with these terms.