

Immune Checkpoint and Anti-Angiogenic Antibodies for the Treatment of Non-Small Cell Lung Cancer in the European Union and United States

Marion Ferreira, Thomas Secher, Nathalie Heuzé-Vourc'H, Karen Reckamp

▶ To cite this version:

Marion Ferreira, Thomas Secher, Nathalie Heuzé-Vourc'H, Karen Reckamp. Immune Checkpoint and Anti-Angiogenic Antibodies for the Treatment of Non-Small Cell Lung Cancer in the European Union and United States. Pharmaceutics, 2021, 13 (6), pp.912. 10.3390/pharmaceutics13060912. hal-03382451

HAL Id: hal-03382451 https://hal.science/hal-03382451

Submitted on 3 Jun2022

HAL is a multi-disciplinary open access archive for the deposit and dissemination of scientific research documents, whether they are published or not. The documents may come from teaching and research institutions in France or abroad, or from public or private research centers. L'archive ouverte pluridisciplinaire **HAL**, est destinée au dépôt et à la diffusion de documents scientifiques de niveau recherche, publiés ou non, émanant des établissements d'enseignement et de recherche français ou étrangers, des laboratoires publics ou privés.





Review

Immune Checkpoint and Anti-Angiogenic Antibodies for the Treatment of Non-Small Cell Lung Cancer in the European **Union and United States**

Marion FERREIRA 1.2.3*, Thomas SECHER 1.2, Nathalie HEUZE-VOURC'H1.2 and Karen L. RECKAMP 4

6
7

5

	8
Citation: Ferreira, M; Secher, S;	9
Heuzé-Vourc'h, N; Reckamp K.	10
Metastatic non-small cell lung canc	e l r1
management on both sides of the	12
Atlantic: anti-angiogenic and im-	
mune checkpoint inhibitors	13
antivodies in European Union and	14
the US. Pharmaceutics 2021, 13, x.	15
https://doi.org/10.3390/xxxxx	16
	17
Academic Editor: Firstname	18
Lastname	19
	20
Received: date	21
Accepted: date	
Published: date	22

Publisher's Note: MDPI stays²³ neutral with regard to jurisdictional4 claims in published maps an23 institutional affiliations.



Copyright: © 2021 by the authors. Submitted for possible open access publication under the terms and conditions of the Creative Common 3^{0} Attribution (CC BY) license1 (https://creativecommons.org/licens22 s/by/4.0/). 33

	3	e	5
2	3	2	7
	3	8	3
	3	9	9
4	1	()

ies Respiratoires, U1100, F-37032 Tours, France
CHRU de Tours, Département de Pneumologie et Explorations
ours, France
Department of Medicine, Cedars Sinai Medical Center, Los Angeles,
Correspondence: marion-ferreira0404@gmail.com

Abstract: Several types of antibodies (Abs) are currently used in non-small cell lung cancer (NSCLC). Anti-angiogenic and immune checkpoint inhibitors (ICI) Abs are the most frequent treatments used alone or with chemotherapy in metastatic NSCLC, for the front line and beyond. Considering the many therapeutic options for locally advanced and metastatic lung cancer and differences in use according to geographic area, we present here a comprehensive review of the marketed ICI and antiangiogenic Abs approved in European Unionan Union and the US to treat locally advanced and metastatic NSCLC patients. We briefly describe the different molecules and their development in thoracic oncology and compare pharmacokinetic data, processing decision algorithm and marketing authorizations by the EMA and US Food and Drug Administration (FDA).

Keywords: lung cancer; immune checkpoint inhibitors; anti-angiogenic; antibodies; cancer treatment

1. Introduction

26

2

Lung cancer is responsible for significant morbidity and mortality worldwide; it is the leading cause of cancer death. It comprises non-small cell lung cancer (NSCLC), the most frequent subtype, and small cell lung cancer (SCLC). Despite recent therapeutic progresses, it still constitutes a major public health problem, due to a diagnosis frequently made at advanced stage with a high cost to society. A better understanding of tumor and immune signaling pathways has enabled the recent discovery of new molecular targets. Immunotherapy with immune checkpoint inhibitors (ICIs) has changed the treatment paradigm in many tumor types and improved survival in a subset of patients with advanced or metastatic cancers [1]. The choice of standard therapeutic options for patients with locally advanced, and metastatic NSCLC has been expanded by monoclonal antibodies (Abs) like ICIs, but also anti-angiogenic Abs and other targeted Abs [2].

Several types of Abs are currently used for the treatment of NSCLC, but this review will discuss ICI and anti-angiogenic Abs. In fact, some Abs are directed to the epidermal growth factor receptor (EGFR) like necitumumab, a monoclonal antibody (Ab) and blocks the interaction between EGFR and its ligands. It was approved by the FDA in 2015 for first-line treatment of metastatic squamous NSCLC in combination with chemotherapy [3] but the National Comprehensive Cancer Network (NCCN) guidelines recom-

45

46

47

48

49

50

51

52

53

54

55

56 57

58 59

60

61

62

63

64

65

66

67

68

69

70 71

72 73

74

75

76

77 78

79

80

81

82

83

84

85

86

87

88

89 90

91

92

93

94 95

96

mends against the use of this Ab, based on its toxicity, cost and limited improvement in efficacy when compared to chemotherapy.

We will discuss commonly used and marketed ICIs for patients with NSCLC including: nivolumab [4–7], pembrolizumab [8–11], cemiplimab [12], durvalumab [13], atezolizumab [14–16], and ipilimumab [6,17]. They act by targeting immune checkpoints expressed by tumor infiltrating lymphocytes (TILs) – programmed-death 1 (PD-1) or cytotoxic T-lymphocyte-associated protein 4 (CTLA-4) – or expressed by cancer and tumor infiltrating immune cells – programmed-death ligand 1 (PD-L1) [18]. Anti-angiogenic Abs used in NSCLC are bevacizumab [19–21] and ramucirumab [22,23]. The choice of ICI molecule depends on the expression of tumor PD-L1 for some molecules or associations and the choice of anti-angiogenic therapy is based on patients' contraindications and tumor histology. ICIs have proven to be better tolerated than chemotherapy [5,9] but, the response to single-agent ICI is not durable in most patients and only a minority have a durable benefit [14,24]. Even if ICI represent one of the most promising therapeutic approaches in metastatic NSCLC, combination treatments are frequently used including chemotherapy, multiple ICIs or ICI and other Abs, in order to improve their efficacy.

Considering the various therapeutic options for locally advanced and metastatic lung cancer and differences in use according to geographic area, we present a comprehensive review of the marketed ICI and antiangiogenic Abs approved in European Union and the US to treat NSCLC patients. We will focus our discussion on NSCLC without oncogenic drivers except for anti-angiogenic Abs which can be used in combination with tyrosine kinase inhibitors (TKI) in case of EGFR-mutated tumors. The European Medicines Agency (EMA) is a decentralized agency of the European Union (EU) responsible for the scientific evaluation, supervision and safety monitoring of medicines. It serves the EU and other countries: Iceland, Norway, and Liechtenstein. United Kingdom (UK) and Switzerland are therefore not affected by this review. Even before their withdrawal from the EU, UK did not use EMA recommendations for their drug approvals; Switzerland has its own marketing authorization system (Swissmedic's). Herein, we briefly describe the different molecules and their development in thoracic oncology and compare pharmacokinetic data and marketing authorizations by the EMA and US Food and Drug Administration (FDA).

2. Immune checkpoint inhibitors

Cancer growth and spread are not only dependent on tumor cell characteristics but are also affected by the interaction with the immune system [25]. To prevent any unwanted damage caused by activated T cells to surrounding tissues, the immune system has evolved a variety of mechanisms, or 'checkpoints' that are used to modulate the duration and amplitude of the immune responses [26]. This dampens the immune response and protects against damage caused by unwanted inflammation or autoimmunity. This is achieved primarily by upregulation of 'co-inhibitory' receptors (TIGIT, TIM-3...) that act to 'turn off' activated T cells. Ultimately, it is the balance between co-stimulatory and co-inhibitory signals that dictates the fate of activated T cells [18]. In cancer, T-cells primed to respond to tumor cells are exposed continuously to tumor antigens during active malignancy, which may result in upregulation of multiple inhibitory receptors, culminating decreased activity against tumor cells, phenomenon known as T-cell exhaustion [27]. These multifaceted interactions can be manipulated to drive effective anticancer immunity. For example, several agonist antibodies targeting immune co-stimulatory receptors (CD27, CD40, OX40...) have been evaluated clinically in cancer for now more than years; but none have been approved to date, nor have begun any phase III randomized trials [28]. On the other hand, T-cell exhaustion could be overcome by modulating the inhibitory pathways with antagonist Abs [27].

2.1. Anti-CTLA-4 antibodies

CTLA-4 protein is expressed on the surface of T cells and competes with CD28 for B7 binding in an inhibitory fashion, therefore acting as suppressor of T-cell activation [29]. Abs to CTLA-4 block the inhibition of CD28/B7-dependent T-cell activation and in turn prolong anti-tumor activity (Figure 1).

In lung cancer, only one anti-CTLA-4 antibody is currently used: ipilimumab; a fully human IgG1 kappa monoclonal (Table 1). The efficiency of ICIs targeting to CTLA-4 were initially demonstrated for the treatment of metastatic melanoma [30] before being expanded in metastatic lung cancer.

2.2. Anti-PD-1 and PD-L1 antibodies

One mechanism of immune suppression in NSCLC is the expression of inhibitory molecules in the tumor microenvironment. PD-L1 (B7-H1) is expressed on tumor cells in approximately half of NSCLC; its expression can contribute to poor prognosis by suppressing T-cell function and promoting tumor cell immune escape [31]. Both PD-L1 and PD-L2 (B7-DC) bind to PD-1 but PD-L1 expression is predominantly confined to the tumor microenvironment on the contrary of PD-L2 which is mainly expressed on dendritic cells and macrophages [32] (Figure 1).

PD-1 checkpoint blockade uses Abs directed against either the receptor (PD-1) or its ligand (PD-L1). Early in the development of these therapies, two anti-PD-1 Abs were investigated and are currently used in metastatic lung cancer. Nivolumab is a fully human IgG4 monoclonal antibody targeting PD-1 (Table 1) and pembrolizumab is a humanized IgG4 antibody targeting PD-1 (Table 1). Recently, another antibody has been approved in the US: cemiplimab is a highly potent, fully human, IgG4, directed against PD-1 [12].

There are currently 2 anti-PD-L1 antibodies that are used in locally advanced or metastatic lung cancer: atezolizumab, a humanized IgG1 antibody targeting PD-L1 (Table 1) and durvalumab, a fully human IgG1 kappa antibody targeting also PD-L1 (Table 1).

3. Anti-angiogenic antibodies

Angiogenesis is frequently upregulated in malignant solid tumors and is critical for tumor growth, proliferation and metastases [33]. The vascular endothelial growth factors (VEGF-A, -B, -C and -D) and their transmembrane tyrosine kinase receptors (VEGFR-1, -2 and -3) are critical proangiogenic factors in malignant tissues [34] (Figure 1). In NSCLC, increased VEGF expression is common and associated with adverse clinical outcomes.

Two Abs are used in lung cancer: bevacizumab, a recombinant humanized monoclonal IgG1 antibody that neutralizes VEGF's biologic activity through a steric inhibition of its binding to VEGF receptor. Ramucirumab is a recombinant human monoclonal IgG1 antibody with high affinity for the extracellular domain of VEGFR-2, inhibiting ligand binding (VEGF-A, -C and -D) and activation of downstream proangiogenic pathways [33] (Table 1).

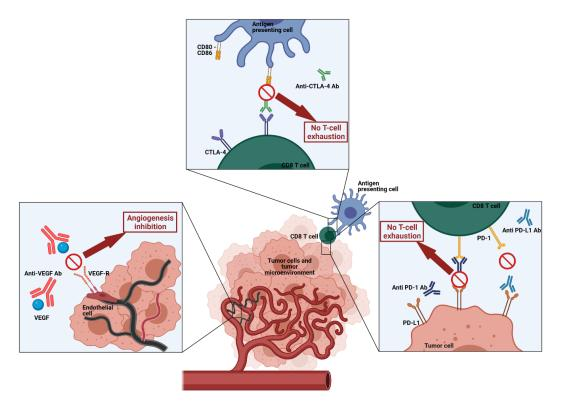

Figure 1. Characteristics of immune checkpoint inhibitors and anti-angiogenic antibodies used in NSCLC. Created with
 BioRender.com

4. Pharmacokinetics (PK) and precaution for use of antibodies

4.1. PK and precaution for use of ICI

ICI is a versatile class of immunomodulatory agents and have demonstrated clinical benefit in the treatment of several cancers, including metastatic NSCLC. In general, monoclonal Abs, including immunomodulatory Abs, have proven to be well tolerated [35]. The pharmacokinetic (PK) of the approved ICI is similar to that of endogenous immunoglobulin G (IgG). The typical volume of distribution of monoclonal Abs is comparable to the plasma volume (2 to 4 L) [36]. Drug-receptor binding affinity and association-dissociation kinetics have an important role in distribution [37]. Elimination occurs by both specific (target-mediated) and nonspecific (Fc-mediated- routes, accounting for the nonlinear and linear elimination PK [36]. Following target saturation, the linear – nonspecific – route of elimination is predominant; so, the half-life of ICI varies from 3 to 4 weeks approximately [36,38].

Ipilimumab was the first ICI to be made commercially available for the treatment of metastatic melanoma in 2011 in the US. It is administered intravenously, with a mean half-life of 15.4 days [39] (Table 1). The following factors do not represent contraindications to the use because they had no clinically important effect on the clearance of ipilimumab: age, sex, performance status (PS), renal impairment (glomerular filtration rate \geq 15 mL/min/1.73 m2), or mild hepatic impairment (total bilirubin >1 to 1.5 times the upper limit of normal or aspartate transaminase levels > upper limit of normal) (data available on Bristol Myers Squibb. YERVOY®(Ipilimumab)).

Nivolumab is given intravenously, with a mean half-life of 25 days [39] (Table 1). No dose adjustment is recommended in patients with renal failure, and mild or moderate hepatic impairment because no side effects are expected under these conditions (data available on Bristol Myers Squibb. OPDIVO[™] (Nivolumab)).

Pembrolizumab is administered intravenously, with a mean half-life of 22 days [39] (Table 1). No dose adjustment is recommended in patients with renal failure, and mild or moderate hepatic impairment (data available on Merck Sharp & Dohme Corp. KEYTRUDA®(Pembrolizumab)).

Cemiplimab is given intravenously, with a half-life of 20.3 days (Table 1). Mild or moderate renal failure (estimated glomerular filtration rate (eGFR) \geq 30 mL/min/1.73 m2) and mild to moderate liver failure (bilirubin < 3× upper limit of normal and any aspartate transaminase levels) had no clinically significant effect on the systemic exposure of cemiplimab (data available on accessdata.fda.gov with reference ID: 4750303)

Atezolizumab is given intravenously, with a half-life of 27 days [39] (Table 1). Mild or moderate renal failure (estimated glomerular filtration rate (eGFR) \geq 30 mL/min/1.73 m2) and mild to moderate liver failure (bilirubin < 3× upper limit of normal and any aspartate transaminase levels) had no clinically significant effect on the systemic exposure of atezolizumab (data available on Genentech Inc. TECENTRIQ®(Atezolizumab)).

Durvalumab is administered intravenously, with a half-life of 18 days [39] (Table 1). Mild (creatinine clearance 60 to 89 mL/min) or moderate renal impairment (creatinine clearance 30 to 59 mL/min), and mild hepatic impairment (bilirubin \leq upper limit of normal and aspartate transaminase levels > upper limit of normal or bilirubin > 1 to 1.5 x upper limit of normal and any aspartate transaminase levels) had no clinically significant effect on the pharmacokinetics of durvalumab (data available on AstraZeneca Pharmaceuticals L.P. IMFINZI®(Durvalumab)).

ICIs commonly display modest interpatient variability in PK. Some covariates could explain part of the observed variability. They varied between the approved ICIs, but sex, Eastern Cooperative Oncology Group (ECOG) PS, body weight, tumor type, tumor burden, baseline lactate dehydrogenase (LDH), estimated glomerular filtration rate, albumin, can be considered in the differences [40–42].

4.2. PK and precaution for use of anti-angiogenic Abs

Bevacizumab is given intravenously, with a half-life of 19.9 days (Table 1). No dose adjustment is recommended in patients with renal failure, and mild or moderate hepatic impairment [43].

Ramucirumab is administered intravenously, with a half-life of 14 days and with no dose adjustment in case of renal failure or mild/moderate hepatic impairment [44] (Table 1).

The use of anti-angiogenic molecules is indicated in selected patients only, because of its toxicity. Generally, in subjects with NSCLC, they are safe and well tolerated but some clinical or biological adverse events can interfere with the use of these molecules. The most common adverse events are hypertension, proteinuria, and epistaxis. Infrequent serious adverse events include neutropenia complications, thromboembolic events, and pulmonary hemorrhage. In order to reduce the incidence of severe hemorrhage, the first randomized clinical trials of bevacizumab in NSCLC excluded: 1) subjects with squamous histology; 2) subjects with significant hemoptysis (≥ 1 teaspoon); 3) subjects with tumors invading or abutting major blood vessels or with central tumor localization or with tumor cavitation, based on a radiological assessment; 4) subjects with hemorrhagic disorders or in treatment with anticoagulant therapy; 5) subjects with brain metastases; 6) subjects with ECOG>1; and 7) elderly patients (age \geq 75 years) [46]. But after several years and real-life observations, safety and efficacy of bevacizumab is not affected by patient age, PS, anticoagulation therapy, and brain metastases. The only absolute contraindications to its use are squamous histology and a history of clinically significant hemoptysis [47].





Antibody	Target	Administration	Indication in US	Indication in European	Ig	Half-life	Dose in the	Dose in	Interval between 2
				Union	class	(days)	US	European	injections
								Union	
Ipilimumab	CTLA-4	Intravenous	Front line with nivolumab alone	Front line with nivolumab + 2	IgG1	15.4	1 mg/kg (with	1 mg/kg (with	6 weeks (with
			(PD-L1 \geq 1%) or + 2 cycles	cycles platinum-based			nivolumab)	nivolumab)	nivolumab +/-
			platinum-based chemotherapy	chemotherapy					chemotherapy)
Nivolumab	PD-1	Intravenous	Front line with ipilimumab alone	Front line with ipilimumab +	IgG4	25	3 mg/kg (with	3 mg/kg (with	2 weeks
			(PD-L1 \geq 1%) or + 2 cycles	2 cycles platinum-based			ipilimumab)	ipilimumab)	
			platinum-based chemotherapy	chemotherapy					
			Second line	Second line			360 mg (with	360 mg (with	3 weeks (with
							chemotherapy	chemotherapy	chemotherapy +
							+ ipilimumab)	+ ipilimumab)	ipilimumab)
							240 or 480 mg	240 mg	2 weeks (240 mg) 4
							(monotherapy)	(monotherapy)	weeks (480 mg)
Pembrolizumab	PD-1	Intravenous	Front line alone (PD-L1 ≥50% or	Front line alone (PD-L1	IgG4	22	200 or 400 mg	200 mg	3 weeks (200 mg)
			PD-L1 ≥1%) or with platinum and	≥50%) or with platinum and			(monotherapy	(monotherapy	6 weeks (400 mg)
			pemetrexed (non-squamous	pemetrexed (non-squamous			or with	or with	
			NSCLC); with carboplatin and	NSCLC); with carboplatin			chemotherapy)	chemotherapy)	
			paclitaxel or nab-paclitaxel	and paclitaxel or				400 mg (in	
			(squamous NSCLC)	nab-paclitaxel (squamous				maintenance	
			Second line (PD-L1 ≥1%)	NSCLC)				and if well	
				Second line (PD-L1 ≥1%)				tolerated)	
Cemiplimab	PD-1	Intravenous	Front line alone (PD-L1 <u>></u> 50%)		IgG4	20	350 mg		3 weeks

			with carboplatin, paclitaxel and	paclitaxel and bevacizumab			1200mg (with		3 weeks (with
			bevacizumab (non-squamous	(non-squamous NSCLC);			chemotherapy)		chemotherapy or
			NSCLC); or with carboplatin and	Second line			or 1680 mg		1200 mg)
			nab-paclitaxel (non-squamous						4 weeks (1680 mg)
			NSCLC)						
			Second line						
Durvalumab	PD-L1	Intravenous	Consolidation following	Consolidation following	IgG1	18	10 mg/kg or	10 mg/kg	2 weeks (10 mg/kg)
			concurrent chemoradiation for	concurrent chemoradiation			1500 mg		or 4 week s (1500 mg
			unresectable stage III NSCLC	for unresectable stage III					
				NSCLC					
Bevacizumab	VEGF	Intravenous	Front line with carboplatin and	Front line with carboplatin	IgG1	19.9	15 mg/kg	7,5 or 15	3 weeks
			paclitaxel (non-squamous NSCLC)	and paclitaxel (non-squamous				mg/kg (with	
			or with atezolizumab, carboplatin	NSCLC) or with				cisplatin	
			and paclitaxel (non-squamous	atezolizumab, carboplatin				chemotherapy)	
			NSCLC)	and paclitaxel (non-squamous				15 mg/kg	
				NSCLC) or with erlotinib (if				(with	
				EGFR mutation)				carboplatin	
								chemotherapy)	
Ramucirumab	VEGFR	Intravenous	Front line with erlotinib (if EGFR	Second line with docetaxel	IgG1	14	10mg/kg	10mg/kg	2 weeks (with
			mutation)						erlotinib);
			Second line with docetaxel						3 weeks (with
									docetaxel)

223 Table 1. Characteristics of marketed antibodies in NSCLC. According to [39]



230

231

232

233

234

235

236

237

238 239

240

241

242

243

244

245 246

247

248 249

250 251

252 253

254

255

256

257 258

259

260

261

262

263

264 265

266 267

268

269

270

271

272

273

274

275

276 277

278

279

280

281



5. Treatment paradigm for NSCLC in 2021

The treatment for locally advanced or metastatic NSCLC has changed dramatically in the last 15 years. Since 2007, anti-angiogenic Abs have been used in advanced/metastatic recurrent non-squamous NSCLC [48]. In March 2015, the EMA and FDA approved the first anti-PD-1 antibody as second line option for treatment of patients with advanced squamous NSCLC [4]. Additionally, a series of inhibitors related to CTLA-4 and PD-1/PD-L1 immune checkpoints have led to the use of immunotherapy for most NSCLC patients, and significantly revised the chemotherapy treatment model. The use of therapeutic Abs (anti-angiogenic or ICI) has become the cornerstone of first line treatment, either as a single modality or with chemotherapy. These advances in lung cancer management, along with targeted agents like tyrosine kinase inhibitors for lung cancer with oncogenic drivers or lifestyle alterations such as decreasing smoking among men, resulted in a decrease in population-level mortality from NSCLC in the US [49] similar to European Union. We will review the phase II/III clinical trials that led to the marketing authorizations of anti-angiogenic and ICI Abs currently used in NSCLC is the US and in European Union and in the US only (Table 2). We will present the indications according to the expression levels of PD-L1, using the same strata as in the clinical trials (≥ 50%, 1-49% and <1%).

5.1 Front line treatment in the US and in European Union

5.1.1. PD-L1 > 50%

Patients with metastatic NSCLC and with PD-L1 > 50% have multiple immunotherapy treatment options. In both the US and European Union, monotherapy with pembrolizumab is an approach that may be used, and ICI and chemotherapy could also be given as front-line therapy to these patients.

Pembrolizumab was first used as monotherapy for second-line treatment and beyond (see section below). In the front-line setting, a randomized phase III trial, KEY-NOTE-024, recruited 305 previously-untreated patients with NSCLC having PD-L1 expression in more than 50% tumor cells and no EGFR/ALK mutations to either receive pembrolizumab or platinum-based chemotherapy [9]. Patients treated with pembrolizumab showed better progression-free survival (PFS), overall survival (OS), and overall response rate (ORR) than those treated with chemotherapy [9,50]. Based on these results, the FDA and EMA approved pembrolizumab as a single-agent first-line immunotherapy in patients with advanced NSCLC harboring high PDL1 expression (PD-L1 > 50%). The 3-year survival results of KEYNOTE-024 indicated that the pembrolizumab monotherapy significantly prolonged the median OS length (26.3 versus 14.2 months) and the 3-year OS rate (43.7 versus 24.9%) than is those treated with chemotherapy [50]. Moreover, the KEYNOTE-042 phase III trial, with the same patient groups, divided each treatment arm into three subgroups based on the level of PD-L1 expression (PD-L1 > 50%, > 20%, > 1% [51]. All groups showed significantly better OS with pembrolizumab rather than chemotherapy but the OS of patients who received pembrolizumab in the high PD-L1 expression arm (>50%) showed maximum benefit. These results supported pembrolizumab administration as a single-drug in patients with advanced NSCLC harboring PD-L1>50%.

The addition of PD-1/PD-L1 inhibition to standard chemotherapy in treatment-naïve NSCLC patients was investigated, regardless of PD-L1 expression. KEYNOTE-189 was a phase III trial that assessed first-line platinum-based chemotherapy with or without pembrolizumab in EGFR/ALK-wild type, non-squamous NSCLC patients [52]. The median OS was not reached at the time of analysis for the pembrolizumab-chemotherapy arm versus 11.3 months for placebo-chemotherapy arm, and the OS advantage was achieved in all PD-L1 subgroups. On the basis of these results, pembrolizumab in combination with pemetrexed and carboplatin as front-line treatment in metastatic

non-squamous NSCLC became a new standard, regardless of PD-L1 expression. Similar treatment was then evaluated in squamous NSCLC: the KEYNOTE-407 trial randomized patients to receive 4 cycles of carboplatin and paclitaxel or nab-paclitaxel with or without pembrolizumab [53]. In the same way, patients in the pembrolizumab-containing group showed a significantly improved OS compared with those in the chemotherapy group (15.9 versus 11.3 months). The combination with pembrolizumab and platinum-based chemotherapy is therefore used in the front line setting regardless of the level of PD-L1 expression or the tumor histology.

Another possible treatment option in the US and in European Union for patients with a PD-L1 greater than 50% is a combination of chemotherapy, atezolizumab and bevacizumab for non-squamous NSCLC. The Impower150 trial randomized patients to 3 groups: atezolizumab-bevacizumab-carboplatin-paclitaxel (ABCP), atezolizumab-carboplatin-paclitaxel (ACP) and bevacizumab-carboplatin-paclitaxel (BCP). Both the median PFS and OS were improved in the atezolizumab-containing arm (PFS: 8.3 versus 6.8 months; OS: 19.2 versus 14.7 months) compared with the patients treated with BCP [54]. Therefore, this combination is authorized in the front line setting in the US and in European Union for advanced NSCLC regardless of PD-L1 expression, in the absence of contraindication to bevacizumab. Bevacizumab is the only anti-angiogenic agent approved for the first-line treatment of NSCLC in selected patients [55].

Recently, another combination of two ICIs and chemotherapy has been approved. The CheckMate-9LA study randomized patients to receive nivolumab plus ipilimumab combined with histology-based, platinum doublet chemotherapy (for two cycles), or chemotherapy alone (for four cycles) [56]. The OS, as well as secondary endpoints of PFS and ORR, were superior for the combination nivolumab plus ipilimumab, given concomitantly with two cycles of chemotherapy, versus chemotherapy alone. This immune-chemotherapy combination is approved regardless the PD-L1 expression and the tumor histology (Table 2).

5.1.2. PD-L1 1-49 %

For patients with PD-L1 between 1-49%, treatment options shared by the US and the European Union are pembrolizumab and chemotherapy association regardless the histology type [52,53], atezolizumab-chemotherapy-bevacizumab only for non-squamous NSCLC [54] and combination of nivolumab, ipilimumab and two cycles of chemotherapy for all PD-L1 expressions [56] (Table 2).

5.1.3. PD-L1 < 1%

For patients with PD-L1 < 1%, treatment options shared by the US and the European Union are pembrolizumab and chemotherapy association regardless the histology type [52,53], or atezolizumab-chemotherapy-bevacizumab only for non-squamous NSCLC [54] (Table 2). In European Union only, the combination of nivolumab, ipilimumab with two cycles of chemotherapy for all PD-L1 expressions can be used [56].

5.2 Front line treatment in the US only

Most treatment options in the US and in European Union are similar but there are some indications currently specific for the US.

5.2.1. PD-L1 <u>></u> 50%

The FDA has granted approval to atezolizumab monotherapy as treatment for patients with metastatic NSCLC whose tumors have PD-L1 expression greater than 50%, without EGFR/ALK mutations. In fact, the Impower110 study compared atezolizumab with chemotherapy among patients with high PD-L1 expression [57]. The median OS was

336

337 338

339

340

341

342 343

344

345

346

347 348

349 350

351

352

353 354

355

356 357

358

359

360

361

362

363 364

365

366

367

368

369

370 371

372

373

374

375

376

377

378

379

380

381

382

383

384 385

386

387

388

20.1 months with atezolizumab versus 13.1 months with chemotherapy, at a median follow-up of 15.7 months.

Recently, another ICI monotherapy has been approved in the US. The EMPOW-ER-Lung 1 phase III open-label study randomized patients to receive cemiplimab of platinum-based chemotherapy. Primary endpoints were assessed in the intention-to-treat population and in a prespecified PD-L1 of at least 50% population [12]. Cemiplimab reduced the risk of death by 43% compared to chemotherapy. This was achieved with crossover rate to cemiplimab greater than 70% following disease progression on chemotherapy, as well as the largest population of patients with pre-treated and clinically stable brain metastases among advanced NSCLC pivotal trials to date. Therefore, in the US, for these patients with PD-L1 expression \geq 50%, the choice between pembrolizumab, cemiplimab and atezolizumab can be made as ICI monotherapy for front line treatment.

An ICI combination without chemotherapy is also possible in the US: ipilimumab and nivolumab (see section below) (Table 2).

5.2.2. PD-L1 1-49 %

For patients with PD-L1 expression 1-49%, 2 additional options are available in the USA compared to European Union. In 2019, FDA expanded pembrolizumab indication for first-line treatment of NSCLC with PD-L1 expression greater than 1%. This approval was based on the KEYNOTE-042 trial [51]: in the PD-L1 \geq 1% population (overall population), the median OS was 16.7 and 12.1 months for the pembrolizumab and chemotherapy arms, respectively. In the \geq 50% subgroup, the estimated median OS was 20 months and 12.2 months for those receiving pembrolizumab and chemotherapy, respectively. There were no significant differences in progression-free survival or overall response rate between arms in any population.

The second additional option compared to European Union is the ICI combination nivolumab and ipilimumab, based on the CheckMate227 study [6,58]. This trial recruited treatment-naïve patients with advanced NSCLC. They were randomized to nivolumab plus ipilimumab, nivolumab with or without chemotherapy, and histology-based chemotherapy arms [6,58]. According to PD-L1 expression, patients were enrolled into PD-L1 > 1% and <1% cohorts, and further randomized 1:1:1 to nivolumab plus ipilimumab, platinum-based chemotherapy, or nivolumab monotherapy (PD-L1 > 1% group) or nivolumab plus platinum-based chemotherapy (PD-L1 < 1% group). The study protocol was later modified to include a co-primary endpoint of PFS in patients with high tumor-mutational burden (TMB), as defined by ≥ 10 mutations per megabase. Among patients with high TMB, nivolumab plus ipilimumab arm showed a significantly prolonged PFS than chemotherapy arm (7.2 versus 5.5 months) but median OS was not significantly different among high TMB. The final analysis for Checkmate-227 was based on the PD-L1 \ge 1% cohort and demonstrated a significantly higher median OS in patients who received ipilimumab plus nivolumab arm than in patients treated with chemotherapy alone (median OS: 17.1 months vs 14.9 months) [58]. Median PFS was also improved with nivolumab plus ipilimumab over chemotherapy for all patients regardless of PD-L1 expression, but was numerically higher for patients in the PD-L1 expression < 1% cohort. The final analysis did not demonstrate improved OS based on TMB. In CheckMate568, the association of efficacy with PD-L1 expression and TMB was assessed in patients who received first-line nivolumab plus ipilimumab [59]. Higher response rates and improved PFS were observed in patients with TMB of 10 or more mutations per megabase versus TMB of fewer than 10 mutations per megabase, irrespective of PD-L1 expression. Currently, nivolumab and ipilimumab combination therapy is approved in the US based on PD-L1 expression alone, for patients with PD-L1 expression > 1% (Table 2).

5.2.3. PD-L1 < 1%

There is no difference in therapeutic strategy for patients with PD-L1 expression less than 1% (Table 2).

- 391
- 392
- 393
- 394

Sub-group	Treatment in the US	Comments	Treatment in European Union	Comments
	Pembrolizumab single agent			
	Atezolizumab single agent Pembrolizumab single agent		Pembrolizumab single agent	
	Cemiplimab single agent	Cemiplimab single agent -		
PD-L1 ≥	Pembrolizumab ² + chemotherapy ¹		Pembrolizumab ² + chemotherapy ¹	
50%	Atezolizumab ⁵ + chemotherapy ⁴	Non-squamous	Atezolizumab ⁵ + chemotherapy ⁴	Non-squamous
	+/- bevacizumab ⁶	NSCLC only	+ bevacizumab ⁶	NSCLC only
	Nivolumab + ipilimumab			
	Nivolumab + ipilimumab +		Nivolumab + ipilimumab +	
	chemotherapy ⁷		chemotherapy ⁷	
	Pembrolizumab single agent		-	
	Pembrolizumab ² + chemotherapy ¹		Pembrolizumab ² + Chemotherapy ¹	
	Atezolizumab ⁴ + chemotherapy ³	Non-squamous	Atezolizumab ⁴ + chemotherapy ³	Non-squamous
	+/- bevacizumab ⁵	NSCLC only	+ bevacizumab ⁵	NSCLC only
	Nivolumab + ipilimumab	-		
	Nivolumab + ipilimumab +		Nivolumab + ipilimumab +	
PD-L1	chemotherapy ⁷		chemotherapy ⁷	
1-49%				
	Pembrolizumab ² + chemotherapy ¹		Pembrolizumab ² + Chemotherapy ¹	
	Atezolizumab ⁴ + chemotherapy ³		Atezolizumab ⁴ + chemotherapy ³	Non-squamous
	+/- bevacizumab ⁵		+ bevacizumab ⁵	NSCLC only
PD-L1	Nivolumab + ipilimumab +		Nivolumab + ipilimumab +	Awaiting a
<1%	chemotherapy ⁷		chemotherapy ⁶	recommendation
				at the end of
				January 2021

395 Table 2. Algorithm for front line immune checkpoint inhibitors treatement of patients with NSCLC based on PD-L1 expression

³⁹⁶ ¹Chemotherapy is cisplatin or carboplatin + pemetrexed for non-squamous NSCLC. Chemotherapy is carboplatin + paclitaxel for squamous ³⁹⁷ NSCLC

³⁹⁸ ²Continuation maintenance until progression, unacceptable toxicity, with pemetrexed in non-squamous NSCLC

399 ³ *Chemotherapy is carboplatin + paclitaxel*

400 ⁴ Continuation maintenance until progression, unacceptable toxicity

401 ⁵Double continuation maintenance with bevacizumab-atezolizumab until progression or unacceptable toxicity

⁶Chemotherapy is cisplatin or carboplatin + pemetrexed for non-squamous NSCLC. Chemotherapy is carboplatin + paclitaxel for squamous
 NSCLC. 2 cycles of chemotherapy.

404

405

406 407 5.2.4. Patients who are not eligible to receive ICI

If first-line ICI cannot be used due to contraindications or active autoimmune disease, standard platinum-based doublet therapy is often given. The addition of

409

410

411

412

413

414

415 416

417

418

419

420 421

422 423

474

425

426 427

428

429 430

431

432

433

434 435

436 437

438

439

440

441 442

443

444

445

446

447

448

449

450

451

452

453 454

455

456

457

458

459

460

bevacizumab to chemotherapy can also be discussed in eligible patients. Bevacizumab was evaluated in 2006 in a phase III clinical with stage IIIB-IV non-squamous NSCLC patients [19]. Patients were treated with carboplatin-paclitaxel every three weeks for six cycles with or without bevacizumab at 15 mg/kg. Bevacizumab was then administered as maintenance therapy until evidence of disease progression or unacceptable toxicity occurred. OS was significantly higher in bevacizumab group (12.3 versus 10.3 months) and PFS was increased too. The same results were observed in the AVAiL trial with chemotherapy by cisplatin and gemcitabine, with or without bevacizumab, for the two doses tested (7.5 or 15 mg/kg) [20]. After that, the phase III POINTBREAK trial randomized patients in two arms: pemetrexed-carboplatin-bevacizumab followed by pemetrexed plus bevacizumab in maintenance or paclitaxel-carboplatin-bevacizumab followed by maintenance therapy with bevacizumab alone [60]. The primary end-point of OS did not reach statistical significance, although in the group treat with pemetrexed and bevacizumab in maintenance therapy, an increased PFS was reported. Another important phase III trial was AVAPERL study: patients were randomized, after four cycles of chemotherapy with cisplatin-pemetrexed-bevacizumab, to receive maintenance therapy with bevacizumab alone or with pemetrexed and bevacizumab [61]. The PFS was improved in the double maintenance group (10.2 versus 6.6 months) and the result for OS was the same, but it was not statistically significant.

5.2.5. VEGF/VEGFR antibody therapy in patients with EGFR mutations

TKI are standard treatment options for NSCLC with EGFR mutations. Some preclinical studies had shown that the EGFR signaling pathway can upregulate VEGF expression [62] and that VEGF/VEGFR can play a role in EGFR-TKI resistance [63]. This led to the investigation of combination treatments with EGFR-TKIs and anti-angiogenic Ab.

In European Union, bevacizumab in combination with erlotinib, has been indicated for first-line treatment of adult patients with unresectable advanced, metastatic or recurrent NSCLC with EGFR mutations since 2016. It is recommended that the treatment with bevacizumab in addition to erlotinib is continued until disease progression. The pivotal JO25567 study was a randomized phase II study conducted to assess the safety and efficacy of first-line bevacizumab in combination with erlotinib compared to erlotinib alone [64] in Japanese patients with advanced NSCLC with EGFR mutations. Seventy-seven patients were randomly assigned to receive erlotinib and bevacizumab and 77 to erlotinib alone. Median PFS was 16.0 months with erlotinib plus bevacizumab and 9.7 months with erlotinib alone. OS was not improved in patients receiving the combination. The safety analysis population comprised 75 patients in erlotinib plus bevacizumab group and 77 in erlotinib group, who received at least one dose of study drug. There was no difference in incidence of serious adverse events between the 2 groups. Nevertheless, more grade > 3 adverse events were reported with erlotinib plus bevacizumab (90.7%) than with erlotinib (53.2%). It was primarily due to grade 3 hypertension, but it was controllable with antihypertensive medications in most cases. Proteinuria and bleeding were also more frequently reported with the association treatment but were manageable and did not lead to early discontinuations [65].

More recently, in 2020, the FDA approved ramucirumab in combination with erlotinib for first-line treatment of metastatic NSCLC with EGFR mutations. Efficacy was evaluated in the RELAY trial, a multinational, randomized, double-blind, placebo-controlled, world-wild, multicenter study in patients with previously untreated metastatic NSCLC whose tumors have EGFR exon 19 deletion or exon 21 (L858R) substitution mutations [23]. A total of 449 patients were randomized (1:1) to receive either ramucirumab 10 mg/kg or placebo every 2weeks, in combination with erlotinib once daily, until disease progression or unacceptable toxicity. Median PFS was 19.4 months in the ramucirumab plus erlotinib arm compared with 12.4 months in the placebo plus erlotinib arm. ORR was 76% in the ramucirumab plus erlotinib arm and 75% in the pla-

cebo plus erlotinib arm, with median duration of response of 18.0 months and 11.1 months, respectively. The follow up was not sufficient to determine whether the combination led to an OS benefit. The most common adverse reactions observed in patients treated with ramucirumab with erlotinib at a rate of \geq 20% and \geq 2% higher than placebo with erlotinib were infections, hypertension, stomatitis, proteinuria, alopecia, epistaxis, and peripheral edema.

5.3 Second-line treatment and beyond in European Union and the US

Second line treatment for metastatic lung cancer is determined by the type of agents received in the first line setting. There are some challenges in second line-treatment: patients are pre-treated, often with reduced PS, thus tolerability becomes more important; responses rates are lower; thus, tumor control becomes important; and patients can be more symptomatic, thus symptom control and symptom improvement become important.

Most patients who can receive ICI therapy are treated with first-line immunotherapy with or without chemotherapy, and ICI re-challenge is not a standard second line treatment. Ramucirumab is an anti-angiogenic Ab that can be used in the 2nd line setting NSCLC. The REVEL study was a phase III, placebo-controlled trial which included patients with metastatic NSCLC who had progressed during or after platinum-based chemotherapy, with or without bevacizumab [22]. Patients were randomly allocated to receive docetaxel and either ramucirumab or placebo. Median OS was 9.1 months versus 10.5 months in the placebo and ramucirumab group respectively. The addition of ramucirumab to docetaxel can be considered in younger patients with good PS as a second line treatment.

Using a therapeutic strategy containing bevacizumab or ramucirumab is feasible in selected patients because of the efficacy and safety related to the administration of these Abs [66]. Ramucirumab was safe across all NSCLC histologies in the second line setting. The anti-angiogenic Ab, bevacizumab, is only used in non-squamous NSCLC because of more frequent and severe pulmonary hemorrhage in patients with squamous NSCLC, as shown in a phase II trial in 2004 [67]. In fact, squamous cell tumors are more likely centrally located and cavitated compared to adenocarcinoma; but it is not clear whether the histology, as is, is an independent risk factor or a marker of increased risk. Another problem was the presence of brain metastasis, at risk of bleeding: a factor long considered as an exclusion criterion for treatment with bevacizumab. A retrospective analysis of 17 studies on the use of bevacizumab in patients with untreated metastases for lung, breast, kidney or colorectal cancer showed that the use of bevacizumab did not increase risk of bleeding [68]. The BRAIN phase II trial enrolled patients with untreated brain metastases and the rate of central nervous system hemorrhage was comparable to that of previous bevacizumab study, in which the presence of untreated brain metastases was an exclusion criteria [69]. Without detailing all the studies supporting these results, we can say that many of the factors previously considered as exclusion criteria, such as anticoagulant treatment, central tumor location, the presence of cavitation or brain metastases, and an advanced age, are not currently valid [45,46,70,71]. In fact, the only exclusion criteria that are absolute contraindications to the use of bevacizumab are squamous histology and the presence of hemoptysis [46].

If chemotherapy alone has been prescribed in the first line, monotherapy with ICI may be considered. As a second-line therapy for stage IIIB or IV squamous NSCLC with disease recurrence after one prior platinum-containing regimen, in a phase III study, CheckMate 017, nivolumab was compared to docetaxel [4]. Nivolumab was shown to be more efficacious than chemotherapy: OS was improved in the ICI group (9,2 versus 6 months), as well as PFS (3,5 versus 2,8 months). Subsequently, the CheckMate 057 phase III study randomized patients with a metastatic non-squamous NSCLC in two groups: nivolumab versus docetaxel [7]. Nivolumab demonstrated superior OS (12,2 versus 9,4

months) despite a lower median PFS (2,3 versus 4,2 months). Following these results, nivolumab was approved by the FDA and EMA as second-line therapy for metastatic NSCLC with progression on or after standard chemotherapy. PD-L1 testing was not required for nivolumab administration. This molecule was therefore the first ICI used in thoracic oncology.

Unlike nivolumab, which received non-restricted FDA or EMA approval, pembrolizumab received accelerated approval with companion diagnostic PD-L1 assay of 1% or more for advanced NSCLC that progressed during or after front line chemotherapy. The KEYNOTE-010 study recruited patients with NSCLC in second line setting and evaluated two dosing regimens for pembrolizumab (2 and 10 mg/kg) compared to docetaxel [8]. Pembrolizumab demonstrated an improved OS benefit at both tested doses in the total population compared with chemotherapy: OS was 10,4 and 12,7 months for the 2 and 10 mg/kg pembrolizumab doses respectively, compared with 8,5 months for the docetaxel group. Differences in PFS were not statistically significant between either of the pembrolizumab doses and docetaxel. Thus, on 2016, EMA and FDA approved pembrolizumab for treatment of patients with metastatic NSCLC whose tumors express PD-L1 greater than \geq 1%) with disease progression on or after platinum-containing chemotherapy. Previous analyses indicated that the observed pembrolizumab exposures in patients with squamous cell carcinoma of the head and neck treated with pembrolizumab 200 mg every three weeks were similar to the pembrolizumab exposure data observed in patients with other solid tumors (mainly melanoma and NSCLC) receiving pembrolizumab 2 mg/kg every three weeks, supporting a fixed 200 mg every three dose for the head and neck cancer indication [72]. Based on these data, FDA and EMA recommended a fixed dose of pembrolizumab (200 mg) for the treatment of patients with metastatic NSCLC, irrespective of prior line of therapy.

The third monotherapy ICI available is atezolizumab, approved in 2016 by the FDA and EMA for the treatment of patients with NSCLC whose cancer had progressed during or after standard chemotherapy. This approval was based on two trials, phase II POPLAR [15] and phase III OAK study [14]. The randomized OAK trial compared atezolizumab to docetaxel and found a median OS of 13,8 months versus 9,6 months in the chemotherapy group.

5.4 locally advanced inoperable NSCLC (IIIA/B/C stages)

In patients with stage III NSCLC that is not resectable, ICI has been considered. According to the PACIFIC study [13], durvalumab is given for 12 months if no progression after concomitant radio-chemotherapy is seen, but only if PD-L1 > 1% in some countries. In the US and France, durvalumab is allowed in patients with a PD-L1 < 1%.

5.5 Treatment decision algorithm in European Union and in the US

For the use of ICI, contraindications to those molecules should always be kept in mind (uncontrolled autoimmune pathologies, uncontrolled HIV-HBV-HCV infections, for example) but this is to be discussed on a case-by-case basis, during multidisciplinary meeting [73].

In the front-line setting, the first selection is then made based on the expression of PD-L1 (Figure 2 and 3). In chemotherapy-immunotherapy trials, patients had a PS 0 or 1 and a median age of 65 years [52,53]. Therefore, the pembrolizumab + chemotherapy regimen is mostly reserved for patients who are not too old and in good general condition. However, we observe the same data in the 1st line immunotherapy alone studies (PS 0-1 and median age 65 [51]); in practice, immunotherapy as monotherapy seems to have better tolerance and is therefore to be favored in older patients and in less good general condition. In any case, there is no restriction of approvals and marketing authorizations in European Union and in the US based on age or PS. Finally, in case of non-squamous

NSCLC, the use of the quadruple combination ABCP must include verification that contraindications to antiangiogenic agents do not exist [47]. Regarding nivolumab-ipilimumab-chemotherapy combination, the study group included 70% non-squamous NSCLC, 40% PD-L1 negative and 20% hepatic metastases [56]; factors should be considered to reserve this combination for certain types of patients (Figure 2 and 3).

In the second line, the treatment is directly dictated in part by the treatment received in the front line. If chemotherapy as monotherapy has been used, regardless of PD-L1 expression, atezolizumab or nivolumab as monotherapy may be considered, in the absence of contraindications to ICI (Figure 2 and 3). Again, the trials included 0-1 PS patients with a median age of 65 years. The OAK study using atezolizumab [14] included nearly 50% of patients over 65 years of age and 10% of them had stable brain metastases. The Checkmate studies with nivolumab [4,7] included 41% of patients over 65 in the nivolumab arm but 93% had no brain metastases. The center-specific experience can then also be taken into account to choose between these 2 ICI. The expression of PD-L1 is not restrictive for the prescription of these 2 molecules, unlike pembrolizumab, where the tumor must express more than 1% of PD-L1 (Figure 2 and 3). The Keynote studies [8] included 15% of patients with stable brain metastases. The clinician is therefore free to choose ICI as monotherapy in 2nd line if the patient did not receive in the front line setting and does not have contraindications.

If an ICI has been used as a first-line monotherapy, it is possible to treat the patient with a chemotherapy and anti-angiogenic combination. This in the absence of contraindications to bevacizumab [47] and for non-squamous NSCLC only [66]: the regimen is then platinum-based chemotherapy, pemetrexed or paclitaxel, and bevacizumab. If platinum-based chemotherapy has been used in first line with an ICI, the second line chemotherapy association could be paclitaxel-bevacizumab. Finally, a last possible chemotherapy anti-angiogenic Ab combination is docetaxel with ramucirumab [22] for non-squamous NSCLC only (Figure 2 and 3). There are therefore more options for non-squamous than for NSCLC squamous in second line of treatment.





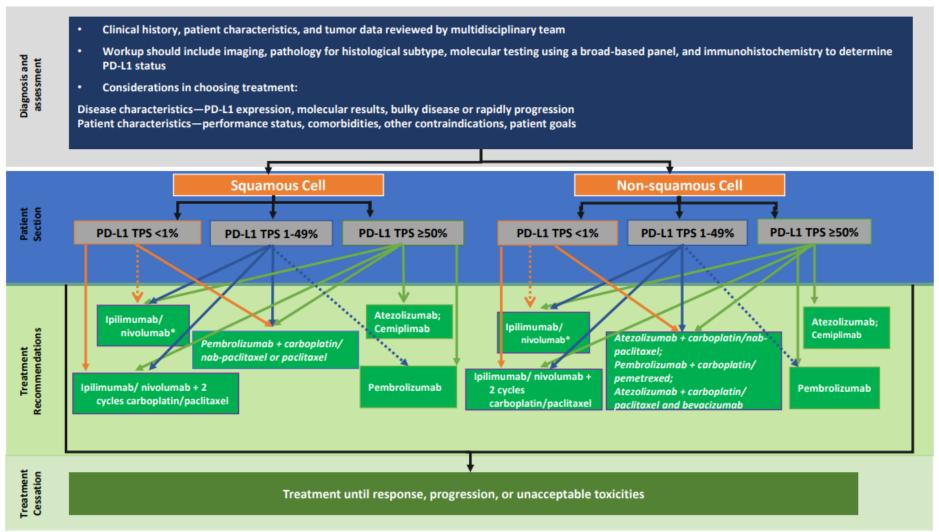

Figure 2. Potential treatment paradigm in the US for NSCLC without actionable mutations in front line. Adapted from [74,75]. *Not FDA approved for PD-L1 <1%.

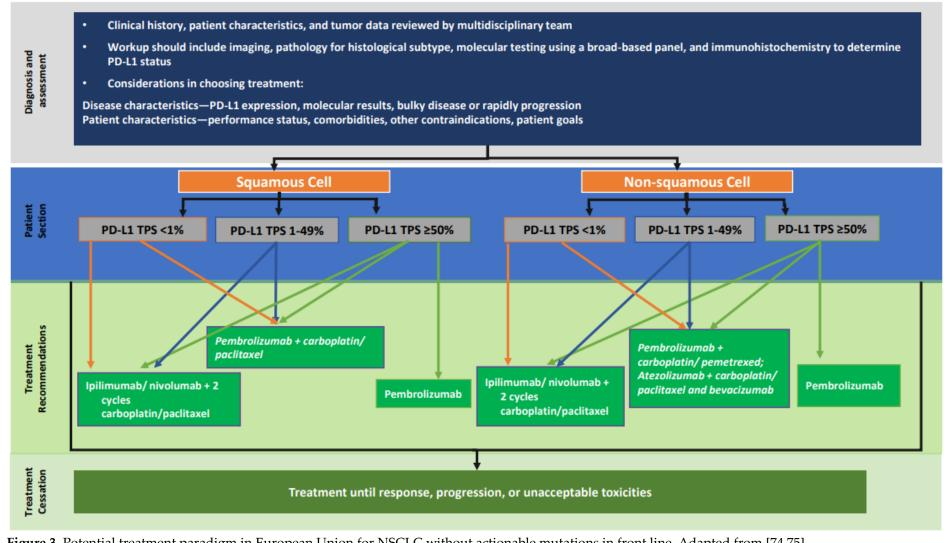

630 Figure 3. Potential treatment paradigm in European Union for NSCLC without actionable mutations in front line. Adapted from [74,75].





~	0	1	•
6.	Con	clu	sion

The field of antibodies and immunotherapy in NSCLC has demonstrated rapid development since the first US FDA and EMA approvals in 2007 and 2015 of anti-angiogenic and ICI Abs respectively. Though initially available in the 2nd line setting, ICI expanded into the first line setting and increased the therapeutic options and combinations used for metastatic NSCLC patients without driver mutations. The treatment of these patients on both sides of the Atlantic is generally similar, with some broader indications in the US, probably related to the differences in the health insurance system and reimbursement constraints. Now that most patients can benefit from treatment in the first or second line setting with ICI, the key for the years to come is the determination of predictive biomarkers of response to identify the best individual strategy for each patient.

Author Contributions: M.F-KLR. conducted the literature analysis, wrote and discussed the manuscript of this review and designed the images; TS-NHV. analyzed, and corrected the manuscript; P.D.-G. and H.F.-V. conducted the literature analysis and wrote part of the text. All authors have read and agreed to the published version of the manuscript.

Funding: This research received no external funding.

Institutional Review Board Statement: Not applicable.

Informed Consent Statement: Not applicable.

Data Availability Statement: Data sharing not applicable

Acknowledgments: Thanks to BioRender.com for figure creation

Conflicts of Interest: All authors indicated no potential conflicts of interest in publishing this manuscript

656

655

632

633

634

635

636

637 638

639 640

641

642 643

644

645

646

647

648 649

650

651

652

653 654

657 **References**

- Guo, Z.S. The 2018 Nobel Prize in Medicine Goes to Cancer Immunotherapy (Editorial for BMC Cancer). BMC Cancer 2018, 18, 1086, doi:10.1186/s12885-018-5020-3.
- 2. Pabani, A.; Butts, C.A. Current Landscape of Immunotherapy for the Treatment of Metastatic Non-Small-Cell Lung
 Cancer. Curr. Oncol. Tor. Ont 2018, 25, S94–S102, doi:10.3747/co.25.3750.
- 3. Thatcher, N.; Hirsch, F.R.; Luft, A.V.; Szczesna, A.; Ciuleanu, T.E.; Dediu, M.; Ramlau, R.; Galiulin, R.K.; Bálint, B.;
 Losonczy, G.; et al. Necitumumab plus Gemcitabine and Cisplatin versus Gemcitabine and Cisplatin Alone as First-Line
 Therapy in Patients with Stage IV Squamous Non-Small-Cell Lung Cancer (SQUIRE): An Open-Label, Randomised, Controlled
 Phase 3 Trial. Lancet Oncol. 2015, 16, 763–774, doi:10.1016/S1470-2045(15)00021-2.
- 4. Brahmer, J.; Reckamp, K.L.; Baas, P.; Crinò, L.; Eberhardt, W.E.E.; Poddubskaya, E.; Antonia, S.; Pluzanski, A.; Vokes,
 E.E.; Holgado, E.; et al. Nivolumab versus Docetaxel in Advanced Squamous-Cell Non–Small-Cell Lung Cancer. N. Engl. J.
 Med. 2015, 373, 123–135, doi:10.1056/NEJMoa1504627.
- 5. Carbone, D.P.; Reck, M.; Paz-Ares, L.; Creelan, B.; Horn, L.; Steins, M.; Felip, E.; van den Heuvel, M.M.; Ciuleanu, T.-E.;
 Badin, F.; et al. First-Line Nivolumab in Stage IV or Recurrent Non–Small-Cell Lung Cancer. N. Engl. J. Med. 2017, 376,
 2415–2426, doi:10.1056/NEJMoa1613493.
- 6. Hellmann, M.D.; Ciuleanu, T.-E.; Pluzanski, A.; Lee, J.S.; Otterson, G.A.; Audigier-Valette, C.; Minenza, E.; Linardou,
 H.; Burgers, S.; Salman, P.; et al. Nivolumab plus Ipilimumab in Lung Cancer with a High Tumor Mutational Burden. N. Engl.
 J. Med. 2018, 378, 2093–2104, doi:10.1056/NEJMoa1801946.
- 7. 7. Borghaei, H.; Paz-Ares, L.; Horn, L.; Spigel, D.R.; Steins, M.; Ready, N.E.; Chow, L.Q.; Vokes, E.E.; Felip, E.; Holgado, E.;
 et al. Nivolumab versus Docetaxel in Advanced Nonsquamous Non–Small-Cell Lung Cancer. N. Engl. J. Med. 2015, 373,
 1627–1639, doi:10.1056/NEJMoa1507643.
- 8. Herbst, R.S.; Baas, P.; Kim, D.-W.; Felip, E.; Pérez-Gracia, J.L.; Han, J.-Y.; Molina, J.; Kim, J.-H.; Arvis, C.D.; Ahn, M.-J.; et
 al. Pembrolizumab versus Docetaxel for Previously Treated, PD-L1-Positive, Advanced Non-Small-Cell Lung Cancer (KEY NOTE-010): A Randomised Controlled Trial. Lancet Lond. Engl. 2016, 387, 1540–1550, doi:10.1016/S0140-6736(15)01281-7.

- 9. Reck, M.; Rodríguez-Abreu, D.; Robinson, A.G.; Hui, R.; Csőszi, T.; Fülöp, A.; Gottfried, M.; Peled, N.; Tafreshi, A.;
 Cuffe, S.; et al. Pembrolizumab versus Chemotherapy for PD-L1-Positive Non-Small-Cell Lung Cancer. N. Engl. J. Med. 2016,
 375, 1823–1833, doi:10.1056/NEJMoa1606774.
- Langer, C.J.; Gadgeel, S.M.; Borghaei, H.; Papadimitrakopoulou, V.A.; Patnaik, A.; Powell, S.F.; Gentzler, R.D.; Martins,
 R.G.; Stevenson, J.P.; Jalal, S.I.; et al. Carboplatin and Pemetrexed with or without Pembrolizumab for Advanced,
 Non-Squamous Non-Small-Cell Lung Cancer: A Randomised, Phase 2 Cohort of the Open-Label KEYNOTE-021 Study. Lancet
 Oncol. 2016, 17, 1497–1508, doi:10.1016/S1470-2045(16)30498-3.
- 11. Garon, E.B.; Rizvi, N.A.; Hui, R.; Leighl, N.; Balmanoukian, A.S.; Eder, J.P.; Patnaik, A.; Aggarwal, C.; Gubens, M.;
 Horn, L.; et al. Pembrolizumab for the Treatment of Non–Small-Cell Lung Cancer. N. Engl. J. Med. 2015, 372, 2018–2028,
 doi:10.1056/NEJMoa1501824.
- 12. 12. Sezer, A.; Kilickap, S.; Gümüş, M.; Bondarenko, I.; Özgüroğlu, M.; Gogishvili, M.; Turk, H.M.; Cicin, I.; Bentsion, D.;
 Gladkov, O.; et al. Cemiplimab Monotherapy for First-Line Treatment of Advanced Non-Small-Cell Lung Cancer with PD-L1
 of at Least 50%: A Multicentre, Open-Label, Global, Phase 3, Randomised, Controlled Trial. The Lancet 2021, 397, 592–604,
 doi:10.1016/S0140-6736(21)00228-2.
- 13. 13. Antonia, S.J.; Villegas, A.; Daniel, D.; Vicente, D.; Murakami, S.; Hui, R.; Yokoi, T.; Chiappori, A.; Lee, K.H.; de Wit, M.;
 et al. Durvalumab after Chemoradiotherapy in Stage III Non-Small-Cell Lung Cancer. N. Engl. J. Med. 2017, 377, 1919–1929,
 doi:10.1056/NEJMoa1709937.
- 14. 14. Rittmeyer, A.; Barlesi, F.; Waterkamp, D.; Park, K.; Ciardiello, F.; von Pawel, J.; Gadgeel, S.M.; Hida, T.; Kowalski, D.M.;
 Dols, M.C.; et al. Atezolizumab versus Docetaxel in Patients with Previously Treated Non-Small-Cell Lung Cancer (OAK): A
 Phase 3, Open-Label, Multicentre Randomised Controlled Trial. Lancet Lond. Engl. 2017, 389, 255–265,
 doi:10.1016/S0140-6736(16)32517-X.
- 15. Fehrenbacher, L.; Spira, A.; Ballinger, M.; Kowanetz, M.; Vansteenkiste, J.; Mazieres, J.; Park, K.; Smith, D.; Artal-Cortes,
 A.; Lewanski, C.; et al. Atezolizumab versus Docetaxel for Patients with Previously Treated Non-Small-Cell Lung Cancer
 (POPLAR): A Multicentre, Open-Label, Phase 2 Randomised Controlled Trial. Lancet Lond. Engl. 2016, 387, 1837–1846,
 doi:10.1016/S0140-6736(16)00587-0.
- 16. Gandara, D.R.; Paul, S.M.; Kowanetz, M.; Schleifman, E.; Zou, W.; Li, Y.; Rittmeyer, A.; Fehrenbacher, L.; Otto, G.;
 Malboeuf, C.; et al. Blood-Based Tumor Mutational Burden as a Predictor of Clinical Benefit in Non-Small-Cell Lung Cancer
 Patients Treated with Atezolizumab. Nat. Med. 2018, 24, 1441–1448, doi:10.1038/s41591-018-0134-3.
- 17. Hodi, F.S.; Chiarion-Sileni, V.; Gonzalez, R.; Grob, J.-J.; Rutkowski, P.; Cowey, C.L.; Lao, C.D.; Schadendorf, D.;
 Wagstaff, J.; Dummer, R.; et al. Nivolumab plus Ipilimumab or Nivolumab Alone versus Ipilimumab Alone in Advanced
 Melanoma (CheckMate 067): 4-Year Outcomes of a Multicentre, Randomised, Phase 3 Trial. Lancet Oncol. 2018, 19, 1480–1492,
 doi:10.1016/S1470-2045(18)30700-9.
- 18. 18. Steven, A.; Fisher, S.A.; Robinson, B.W. Immunotherapy for Lung Cancer. Respirol. Carlton Vic 2016, 21, 821–833,
 doi:10.1111/resp.12789.
- 19. 19. Sandler, A.; Gray, R.; Perry, M.C.; Brahmer, J.; Schiller, J.H.; Dowlati, A.; Lilenbaum, R.; Johnson, D.H. Paclitaxel-Carboplatin Alone or with Bevacizumab for Non-Small-Cell Lung Cancer. N. Engl. J. Med. 2006, 355, 2542–2550, doi:10.1056/NEJMoa061884.
- 20. 20. Reck, M.; von Pawel, J.; Zatloukal, P.; Ramlau, R.; Gorbounova, V.; Hirsh, V.; Leighl, N.; Mezger, J.; Archer, V.; Moore,
 N.; et al. Phase III Trial of Cisplatin plus Gemcitabine with Either Placebo or Bevacizumab as First-Line Therapy for
 Nonsquamous Non-Small-Cell Lung Cancer: AVAil. J. Clin. Oncol. Off. J. Am. Soc. Clin. Oncol. 2009, 27, 1227–1234,
 doi:10.1200/JCO.2007.14.5466.
- Ferrara, R.; Imbimbo, M.; Malouf, R.; Paget-Bailly, S.; Calais, F.; Marchal, C.; Westeel, V. Single or Combined Immune 722 21. 21. 723 Checkpoint Inhibitors Compared to First-Line Platinum-Based Chemotherapy with or without Bevacizumab for People with 724 Advanced Non-Small Cell Lung Cancer. Cochrane Database Syst. Rev. 2020, 12, CD013257, doi:10.1002/14651858.CD013257.pub2. 725
- 22. Garon, E.B.; Ciuleanu, T.-E.; Arrieta, O.; Prabhash, K.; Syrigos, K.N.; Goksel, T.; Park, K.; Gorbunova, V.; Kowalyszyn,
 R.D.; Pikiel, J.; et al. Ramucirumab plus Docetaxel versus Placebo plus Docetaxel for Second-Line Treatment of Stage IV
 Non-Small-Cell Lung Cancer after Disease Progression on Platinum-Based Therapy (REVEL): A Multicentre, Double-Blind,
 Randomised Phase 3 Trial. Lancet Lond. Engl. 2014, 384, 665–673, doi:10.1016/S0140-6736(14)60845-X.
- 23. Nakagawa, K.; Garon, E.B.; Seto, T.; Nishio, M.; Aix, S.P.; Paz-Ares, L.; Chiu, C.-H.; Park, K.; Novello, S.; Nadal, E.; et al. 730 23. Ramucirumab plus Erlotinib in Patients with Untreated, EGFR-Mutated, Advanced Non-Small-Cell Lung Cancer (RELAY): A 731 Placebo-Controlled, Phase 2019, 732 Randomised, Double-Blind, 3 Trial. Lancet Oncol. 20, 1655-1669. doi:10.1016/S1470-2045(19)30634-5. 733
- 24. 24. Herbst, R.S.; Garon, E.B.; Kim, D.-W.; Cho, B.C.; Gracia, J.L.P.; Han, J.-Y.; Arvis, C.D.; Majem, M.; Forster, M.; Monnet,
 I.; et al. Long-Term Follow-up in the KEYNOTE-010 Study of Pembrolizumab (Pembro) for Advanced NSCLC, Including in
 Patients (Pts) Who Completed 2 Years of Pembro and Pts Who Received a Second Course of Pembro. Ann. Oncol. 2018, 29,
 x42–x43, doi:10.1093/annonc/mdy511.003.
- 738 25. 25. Hanahan, D.; Weinberg, R.A. Hallmarks of Cancer: The next Generation. Cell 2011, 144, 646–674,
 739 doi:10.1016/j.cell.2011.02.013.

- 26. 26. Pardoll, D.M. The Blockade of Immune Checkpoints in Cancer Immunotherapy. Nat. Rev. Cancer 2012, 12, 252–264,
 doi:10.1038/nrc3239.
- 27. 27. Wherry, E.J.; Kurachi, M. Molecular and Cellular Insights into T Cell Exhaustion. Nat. Rev. Immunol. 2015, 15, 486–499,
 doi:10.1038/nri3862.
- 28. 28. Mayes, P.A.; Hance, K.W.; Hoos, A. The Promise and Challenges of Immune Agonist Antibody Development in Can cer. Nat. Rev. Drug Discov. 2018, 17, 509–527, doi:10.1038/nrd.2018.75.
- 29. Phan, G.Q.; Yang, J.C.; Sherry, R.M.; Hwu, P.; Topalian, S.L.; Schwartzentruber, D.J.; Restifo, N.P.; Haworth, L.R.;
 Seipp, C.A.; Freezer, L.J.; et al. Cancer Regression and Autoimmunity Induced by Cytotoxic T Lymphocyte-Associated Antigen
 4 Blockade in Patients with Metastatic Melanoma. Proc. Natl. Acad. Sci. U. S. A. 2003, 100, 8372–8377,
 doi:10.1073/pnas.1533209100.
- 30. 30. Hodi, F.S.; O'Day, S.J.; McDermott, D.F.; Weber, R.W.; Sosman, J.A.; Haanen, J.B.; Gonzalez, R.; Robert, C.;
 Schadendorf, D.; Hassel, J.C.; et al. Improved Survival with Ipilimumab in Patients with Metastatic Melanoma. N. Engl. J. Med.
 2010, 363, 711–723, doi:10.1056/NEJMoa1003466.
- 31. Mu, C.-Y.; Huang, J.-A.; Chen, Y.; Chen, C.; Zhang, X.-G. High Expression of PD-L1 in Lung Cancer May Contribute to
 Poor Prognosis and Tumor Cells Immune Escape through Suppressing Tumor Infiltrating Dendritic Cells Maturation. Med.
 Oncol. Northwood Lond. Engl. 2011, 28, 682–688, doi:10.1007/s12032-010-9515-2.
- 32. 32. Brahmer, J.R.; Pardoll, D.M. Immune Checkpoint Inhibitors: Making Immunotherapy a Reality for the Treatment of
 Lung Cancer. Cancer Immunol. Res. 2013, 1, 85–91, doi:10.1158/2326-6066.CIR-13-0078.
- 33. 33. Reck, M.; Garassino, M.C.; Imbimbo, M.; Shepherd, F.A.; Socinski, M.A.; Shih, J.-Y.; Tsao, A.; Lee, P.; Winfree, K.B.;
 Sashegyi, A.; et al. Antiangiogenic Therapy for Patients with Aggressive or Refractory Advanced Non-Small Cell Lung Cancer
 in the Second-Line Setting. Lung Cancer Amst. Neth. 2018, 120, 62–69, doi:10.1016/j.lungcan.2018.03.025.
- 761 34. 34. Bergers, G.; Benjamin, L.E. Tumorigenesis and the Angiogenic Switch. Nat. Rev. Cancer 2003, 3, 401–410, doi:10.1038/nrc1093.
- 35. 35. Suntharalingam, G.; Perry, M.R.; Ward, S.; Brett, S.J.; Castello-Cortes, A.; Brunner, M.D.; Panoskaltsis, N. Cytokine
 Storm in a Phase 1 Trial of the Anti-CD28 Monoclonal Antibody TGN1412. N. Engl. J. Med. 2006, 355, 1018–1028,
 doi:10.1056/NEJMoa063842.
- 36. 36. Zhao, L.; Ren, T.; Wang, D.D. Clinical Pharmacology Considerations in Biologics Development. Acta Pharmacol. Sin.
 2012, 33, 1339–1347, doi:10.1038/aps.2012.51.
- 37. 37. Deng, R.; Jin, F.; Prabhu, S.; Iyer, S. Monoclonal Antibodies: What Are the Pharmacokinetic and Pharmacodynamic
 Considerations for Drug Development? Expert Opin. Drug Metab. Toxicol. 2012, 8, 141–160, doi:10.1517/17425255.2012.643868.
- 38. 38. Mould, D.R.; Meibohm, B. Drug Development of Therapeutic Monoclonal Antibodies. BioDrugs Clin. Immunother.
 Biopharm. Gene Ther. 2016, 30, 275–293, doi:10.1007/s40259-016-0181-6.
- 39. 39. Centanni, M.; Moes, D.J.A.R.; Trocóniz, I.F.; Ciccolini, J.; van Hasselt, J.G.C. Clinical Pharmacokinetics and Pharmaco dynamics of Immune Checkpoint Inhibitors. Clin. Pharmacokinet. 2019, 58, 835–857, doi:10.1007/s40262-019-00748-2.
- 40. 40. Feng, Y.; Masson, E.; Dai, D.; Parker, S.M.; Berman, D.; Roy, A. Model-Based Clinical Pharmacology Profiling of
 Ipilimumab in Patients with Advanced Melanoma. Br. J. Clin. Pharmacol. 2014, 78, 106–117, doi:10.1111/bcp.12323.
- 41. 41. Bajaj, G.; Wang, X.; Agrawal, S.; Gupta, M.; Roy, A.; Feng, Y. Model-Based Population Pharmacokinetic Analysis of
 Nivolumab in Patients With Solid Tumors. CPT Pharmacomet. Syst. Pharmacol. 2017, 6, 58–66, doi:10.1002/psp4.12143.
- 42. 42. Ahamadi, M.; Freshwater, T.; Prohn, M.; Li, C.H.; de Alwis, D.P.; de Greef, R.; Elassaiss-Schaap, J.; Kondic, A.; Stone,
 J.A. Model-Based Characterization of the Pharmacokinetics of Pembrolizumab: A Humanized Anti-PD-1 Monoclonal Antibody in Advanced Solid Tumors. CPT Pharmacomet. Syst. Pharmacol. 2017, 6, 49–57, doi:10.1002/psp4.12139.
- 43. 43. Lu, J.-F.; Bruno, R.; Eppler, S.; Novotny, W.; Lum, B.; Gaudreault, J. Clinical Pharmacokinetics of Bevacizumab in Pa tients with Solid Tumors. Cancer Chemother. Pharmacol. 2008, 62, 779–786, doi:10.1007/s00280-007-0664-8.
- 783 44. 44. Singh, A.D.; Parmar, S. Ramucirumab (Cyramza). Pharm. Ther. 2015, 40, 430–468.
- 45. 45. Crinò, L.; Dansin, E.; Garrido, P.; Griesinger, F.; Laskin, J.; Pavlakis, N.; Stroiakovski, D.; Thatcher, N.; Tsai, C.-M.; Wu,
 Y.; et al. Safety and Efficacy of First-Line Bevacizumab-Based Therapy in Advanced Non-Squamous Non-Small-Cell Lung
 Cancer (SAiL, MO19390): A Phase 4 Study. Lancet Oncol. 2010, 11, 733–740, doi:10.1016/S1470-2045(10)70151-0.
- 46. 46. Reck, M.; Barlesi, F.; Crinò, L.; Henschke, C.I.; Isla, D.; Stiebeler, S.; Spigel, D.R. Predicting and Managing the Risk of
 Pulmonary Haemorrhage in Patients with NSCLC Treated with Bevacizumab: A Consensus Report from a Panel of Experts.
 Ann. Oncol. Off. J. Eur. Soc. Med. Oncol. 2012, 23, 1111–1120, doi:10.1093/annonc/mdr463.
- 47. 47. Russo, A.E.; Priolo, D.; Antonelli, G.; Libra, M.; McCubrey, J.A.; Ferraù, F. Bevacizumab in the Treatment of NSCLC:
 Patient Selection and Perspectives. Lung Cancer Targets Ther. 2017, 8, 259–269, doi:10.2147/LCTT.S110306.
- 48. 48. Cohen, M.H.; Gootenberg, J.; Keegan, P.; Pazdur, R. FDA Drug Approval Summary: Bevacizumab (Avastin) plus
 Carboplatin and Paclitaxel as First-Line Treatment of Advanced/Metastatic Recurrent Nonsquamous Non-Small Cell Lung
 Cancer. The Oncologist 2007, 12, 713–718, doi:10.1634/theoncologist.12-6-713.
- 49. 49. Howlader, N.; Forjaz, G.; Mooradian, M.J.; Meza, R.; Kong, C.Y.; Cronin, K.A.; Mariotto, A.B.; Lowy, D.R.; Feuer, E.J.
 The Effect of Advances in Lung-Cancer Treatment on Population Mortality. N. Engl. J. Med. 2020, 383, 640–649, doi:10.1056/NEJMoa1916623.
- 50. 50. Reck, M.; Rodríguez-Abreu, D.; Robinson, A.G.; Hui, R.; Csőszi, T.; Fülöp, A.; Gottfried, M.; Peled, N.; Tafreshi, A.;
 Cuffe, S.; et al. Updated Analysis of KEYNOTE-024: Pembrolizumab Versus Platinum-Based Chemotherapy for Advanced

- Non-Small-Cell Lung Cancer With PD-L1 Tumor Proportion Score of 50% or Greater. J. Clin. Oncol. Off. J. Am. Soc. Clin.
 Oncol. 2019, 37, 537–546, doi:10.1200/JCO.18.00149.
- 51. Mok, T.S.K.; Wu, Y.-L.; Kudaba, I.; Kowalski, D.M.; Cho, B.C.; Turna, H.Z.; Castro, G.; Srimuninnimit, V.; Laktionov,
 K.K.; Bondarenko, I.; et al. Pembrolizumab versus Chemotherapy for Previously Untreated, PD-L1-Expressing, Locally Ad vanced or Metastatic Non-Small-Cell Lung Cancer (KEYNOTE-042): A Randomised, Open-Label, Controlled, Phase 3 Trial.
 Lancet Lond. Engl. 2019, 393, 1819–1830, doi:10.1016/S0140-6736(18)32409-7.
- 52. 52. Gandhi, L.; Rodríguez-Abreu, D.; Gadgeel, S.; Esteban, E.; Felip, E.; De Angelis, F.; Domine, M.; Clingan, P.; Hochmair,
 M.J.; Powell, S.F.; et al. Pembrolizumab plus Chemotherapy in Metastatic Non–Small-Cell Lung Cancer. N. Engl. J. Med. 2018,
 378, 2078–2092, doi:10.1056/NEJMoa1801005.
- 53. 53. Paz-Ares, L.; Luft, A.; Vicente, D.; Tafreshi, A.; Gümüş, M.; Mazières, J.; Hermes, B.; Çay Şenler, F.; Csőszi, T.; Fülöp, A.;
 et al. Pembrolizumab plus Chemotherapy for Squamous Non-Small-Cell Lung Cancer. N. Engl. J. Med. 2018, 379, 2040–2051,
 doi:10.1056/NEJMoa1810865.
- 54. 54. Socinski, M.A.; Jotte, R.M.; Cappuzzo, F.; Orlandi, F.; Stroyakovskiy, D.; Nogami, N.; Rodríguez-Abreu, D.; Moro-Sibilot, D.; Thomas, C.A.; Barlesi, F.; et al. Atezolizumab for First-Line Treatment of Metastatic Nonsquamous NSCLC. N.
 Engl. J. Med. 2018, 378, 2288–2301, doi:10.1056/NEJMoa1716948.
- 55. 55. Jenab-Wolcott, J.; Giantonio, B.J. Bevacizumab: Current Indications and Future Development for Management of Solid
 Tumors. Expert Opin. Biol. Ther. 2009, 9, 507–517, doi:10.1517/14712590902817817.
- 56. 56. Paz-Ares, L.; Ciuleanu, T.-E.; Cobo, M.; Schenker, M.; Zurawski, B.; Menezes, J.; Richardet, E.; Bennouna, J.; Felip, E.;
 Juan-Vidal, O.; et al. First-Line Nivolumab plus Ipilimumab Combined with Two Cycles of Chemotherapy in Patients with
 Non-Small-Cell Lung Cancer (CheckMate 9LA): An International, Randomised, Open-Label, Phase 3 Trial. Lancet Oncol. 2021,
 22, 198–211, doi:10.1016/S1470-2045(20)30641-0.
- 57. 57. Herbst, R.S.; Giaccone, G.; de Marinis, F.; Reinmuth, N.; Vergnenegre, A.; Barrios, C.H.; Morise, M.; Felip, E.; Andric, Z.;
 Geater, S.; et al. Atezolizumab for First-Line Treatment of PD-L1-Selected Patients with NSCLC. N. Engl. J. Med. 2020, 383,
 1328–1339, doi:10.1056/NEJMoa1917346.
- 58. Hellmann, M.D.; Paz-Ares, L.; Bernabe Caro, R.; Zurawski, B.; Kim, S.-W.; Carcereny Costa, E.; Park, K.; Alexandru, A.;
 Lupinacci, L.; de la Mora Jimenez, E.; et al. Nivolumab plus Ipilimumab in Advanced Non–Small-Cell Lung Cancer. N. Engl. J.
 Med. 2019, 381, 2020–2031, doi:10.1056/NEJMoa1910231.
- 59. S9. Ready, N.; Hellmann, M.D.; Awad, M.M.; Otterson, G.A.; Gutierrez, M.; Gainor, J.F.; Borghaei, H.; Jolivet, J.; Horn, L.;
 Mates, M.; et al. First-Line Nivolumab Plus Ipilimumab in Advanced Non-Small-Cell Lung Cancer (CheckMate 568): Outcomes
 by Programmed Death Ligand 1 and Tumor Mutational Burden as Biomarkers. J. Clin. Oncol. Off. J. Am. Soc. Clin. Oncol. 2019,
 37, 992–1000, doi:10.1200/JCO.18.01042.
- 60. 60. Patel, J.D.; Socinski, M.A.; Garon, E.B.; Reynolds, C.H.; Spigel, D.R.; Olsen, M.R.; Hermann, R.C.; Jotte, R.M.; Beck, T.;
 Richards, D.A.; et al. PointBreak: A Randomized Phase III Study of Pemetrexed plus Carboplatin and Bevacizumab Followed
 by Maintenance Pemetrexed and Bevacizumab versus Paclitaxel plus Carboplatin and Bevacizumab Followed by Maintenance
 Bevacizumab in Patients with Stage IIIB or IV Nonsquamous Non-Small-Cell Lung Cancer. J. Clin. Oncol. Off. J. Am. Soc. Clin.
 Oncol. 2013, 31, 4349–4357, doi:10.1200/JCO.2012.47.9626.
- 61. 61. Barlesi, F.; Scherpereel, A.; Gorbunova, V.; Gervais, R.; Vikström, A.; Chouaid, C.; Chella, A.; Kim, J.H.; Ahn, M.J.; Reck,
 M.; et al. Maintenance Bevacizumab-Pemetrexed after First-Line Cisplatin-Pemetrexed-Bevacizumab for Advanced
 Nonsquamous Nonsmall-Cell Lung Cancer: Updated Survival Analysis of the AVAPERL (MO22089) Randomized Phase III
 Trial. Ann. Oncol. Off. J. Eur. Soc. Med. Oncol. 2014, 25, 1044–1052, doi:10.1093/annonc/mdu098.
- 62. 62. Yen, L.; You, X.L.; Al Moustafa, A.E.; Batist, G.; Hynes, N.E.; Mader, S.; Meloche, S.; Alaoui-Jamali, M.A. Heregulin
 Selectively Upregulates Vascular Endothelial Growth Factor Secretion in Cancer Cells and Stimulates Angiogenesis. Oncogene
 2000, 19, 3460–3469, doi:10.1038/sj.onc.1203685.
- 63. 63. Naumov, G.N.; Nilsson, M.B.; Cascone, T.; Briggs, A.; Straume, O.; Akslen, L.A.; Lifshits, E.; Byers, L.A.; Xu, L.; Wu,
 H.-K.; et al. Combined Vascular Endothelial Growth Factor Receptor and Epidermal Growth Factor Receptor (EGFR) Blockade
 Inhibits Tumor Growth in Xenograft Models of EGFR Inhibitor Resistance. Clin. Cancer Res. Off. J. Am. Assoc. Cancer Res.
 2009, 15, 3484–3494, doi:10.1158/1078-0432.CCR-08-2904.
- 64. 64. Seto, T.; Kato, T.; Nishio, M.; Goto, K.; Atagi, S.; Hosomi, Y.; Yamamoto, N.; Hida, T.; Maemondo, M.; Nakagawa, K.; et
 al. Erlotinib Alone or with Bevacizumab as First-Line Therapy in Patients with Advanced Non-Squamous Non-Small-Cell
 Lung Cancer Harbouring EGFR Mutations (JO25567): An Open-Label, Randomised, Multicentre, Phase 2 Study. Lancet Oncol.
 2014, 15, 1236–1244, doi:10.1016/S1470-2045(14)70381-X.
- 65. 65. Kato, T.; Seto, T.; Nishio, M.; Goto, K.; Yamamoto, N.; Okamoto, I.; Tao, L.; Yu, W.; Khaznadar, T.; Tajima, K.; et al.
 Erlotinib Plus Bevacizumab Phase Ll Study in Patients with Advanced Non-Small-Cell Lung Cancer (JO25567): Updated Safety
 Results. Drug Saf. 2018, 41, 229–237, doi:10.1007/s40264-017-0596-0.
- 66. 66. Lima, A.B.C.; Macedo, L.T.; Sasse, A.D. Addition of Bevacizumab to Chemotherapy in Advanced Non-Small Cell Lung
 Cancer: A Systematic Review and Meta-Analysis. PloS One 2011, 6, e22681, doi:10.1371/journal.pone.0022681.
- 67. Johnson, D.H.; Fehrenbacher, L.; Novotny, W.F.; Herbst, R.S.; Nemunaitis, J.J.; Jablons, D.M.; Langer, C.J.; DeVore, R.F.;
 67. Gaudreault, J.; Damico, L.A.; et al. Randomized Phase II Trial Comparing Bevacizumab plus Carboplatin and Paclitaxel with
 6858 Carboplatin and Paclitaxel Alone in Previously Untreated Locally Advanced or Metastatic Non-Small-Cell Lung Cancer. J.
 69. Clin. Oncol. Off. J. Am. Soc. Clin. Oncol. 2004, 22, 2184–2191, doi:10.1200/JCO.2004.11.022.

- 68. 68. Besse, B.; Lasserre, S.F.; Compton, P.; Huang, J.; Augustus, S.; Rohr, U.-P. Bevacizumab Safety in Patients with Central
 Nervous System Metastases. Clin. Cancer Res. Off. J. Am. Assoc. Cancer Res. 2010, 16, 269–278,
 doi:10.1158/1078-0432.CCR-09-2439.
- 863 69. 69. Besse, B.; Le Moulec, S.; Mazières, J.; Senellart, H.; Barlesi, F.; Chouaid, C.; Dansin, E.; Bérard, H.; Falchero, L.; Gervais,
- R.; et al. Bevacizumab in Patients with Nonsquamous Non-Small Cell Lung Cancer and Asymptomatic, Untreated Brain Metastases (BRAIN): A Nonrandomized, Phase II Study. Clin. Cancer Res. Off. J. Am. Assoc. Cancer Res. 2015, 21, 1896–1903,
 doi:10.1158/1078-0432.CCR-14-2082.
- 70. 70. Marom, E.M.; Martinez, C.H.; Truong, M.T.; Lei, X.; Sabloff, B.S.; Munden, R.F.; Gladish, G.W.; Herbst, R.S.; Morice,
 R.C.; Stewart, D.J.; et al. Tumor Cavitation during Therapy with Antiangiogenesis Agents in Patients with Lung Cancer. J.
 Thorac. Oncol. Off. Publ. Int. Assoc. Study Lung Cancer 2008, 3, 351–357, doi:10.1097/JTO.0b013e318168c7e9.
- Leighl, N.B.; Zatloukal, P.; Mezger, J.; Ramlau, R.; Moore, N.; Reck, M.; Manegold, C. Efficacy and Safety of
 Bevacizumab-Based Therapy in Elderly Patients with Advanced or Recurrent Nonsquamous Non-Small Cell Lung Cancer in
 the Phase III BO17704 Study (A