

# 1-Methyluric Acid Nephropathy

Jeremy Zaworski, Elise Bouderlique, Dany Anglicheau, Jean-Paul Duong van Huyen, Viviane Gnemmi, Jean-Baptiste Gibier, Yann Neugebauer, Jean-Philippe Haymann, Dominique Bazin, Vincent Frochot, et al.

# ▶ To cite this version:

Jeremy Zaworski, Elise Bouderlique, Dany Anglicheau, Jean-Paul Duong van Huyen, Viviane Gnemmi, et al.. 1-Methyluric Acid Nephropathy. Kidney International Reports, 2020, 5 (5), pp.737-741. 10.1016/j.ekir.2020.02.1026 . hal-03337580

# HAL Id: hal-03337580 https://hal.science/hal-03337580v1

Submitted on 22 Aug 2022

**HAL** is a multi-disciplinary open access archive for the deposit and dissemination of scientific research documents, whether they are published or not. The documents may come from teaching and research institutions in France or abroad, or from public or private research centers. L'archive ouverte pluridisciplinaire **HAL**, est destinée au dépôt et à la diffusion de documents scientifiques de niveau recherche, publiés ou non, émanant des établissements d'enseignement et de recherche français ou étrangers, des laboratoires publics ou privés.



Distributed under a Creative Commons Attribution - NonCommercial 4.0 International License

Version of Record: https://www.sciencedirect.com/science/article/pii/S2468024920310998 Manuscript\_0fb220f2c4eb888a0dd47d63d25f5154

# 1-Methyluric acid nephropathy

Jeremy Zaworski,<sup>1,</sup> Elise Bouderlique,<sup>1</sup> Dany Anglicheau,<sup>2</sup> Jean-Paul Duong Van Huyen,<sup>3</sup> Viviane Gnemmi,<sup>4</sup> Jean-Baptiste Gibier,<sup>4</sup> Yann Neugebauer,<sup>5</sup> Jean-Philippe Haymann,<sup>1</sup> Dominique Bazin,<sup>6</sup> Vincent Frochot,<sup>1</sup> Michel Daudon,<sup>1</sup> Emmanuel Letavernier<sup>1</sup>

<sup>1</sup> Sorbonne Université, INSERM UMR S 1155, APHP Service des Explorations Fonctionnelles Multidisciplinaires, Hôpital Tenon, 4 rue de la Chine, 75020 Paris France

<sup>2</sup> Paris Descartes, Sorbonne Paris Cité University, INSERM U1151, Department of Nephrology and Kidney Transplantation, Necker Hospital, Assistance Publique - Hôpitaux de Paris (AP-HP), Paris, France.

<sup>3</sup> Paris Descartes, Sorbonne Paris Cité University, Department of Pathology, Necker Hospital, Assistance Publique - Hôpitaux de Paris (AP-HP), Paris, France.

<sup>4</sup> Univ. Lille, CNRS, Inserm, CHU Lille, Department of Pathology, UMR9020 – UMR-S
1277 - Canther – Cancer Heterogeneity, Plasticity and Resistance to Therapies, F-59000 Lille.
Centre de Biologie et Pathologie, CHU Lille, avenue Michel Polonovski, 59000 Lille France

<sup>5</sup> Service de néphrologie et dialyse, centre hospitalier de Douai, 59507 Douai France

<sup>6</sup> Laboratoire de Chimie Physique, CNRS, Université Paris Sud, Orsay, France.

Correspondence:

Emmanuel LETAVERNIER, Service des Explorations Fonctionnelles Multidisciplinaires,

Hôpital TENON, 4 rue de la Chine, 75020 Paris (France). Phone 33 1 56 01 67 73 ; Fax 33 1

56 01 70 03. E-mail: emmanuel.letavernier@aphp.fr

Word Count: 1250

Number of Figures: 2

Keywords: 1-methyluric acid, kidney, crystalline nephropathy, caffeine

Crystalline nephropathies may be responsible for acute kidney injury (AKI) and are probably underdiagnosed. Many drugs may induce acute kidney injury due to intratubular precipitation, especially antiretroviral drugs and antibiotics including amoxicillin, sulfadiazine, sulfamethoxazole and as recently reported vancomycin.<sup>1–3</sup> Metabolic end-products can crystallize in renal tubule, mainly calcium oxalate monohydrate in patients affected by primary or enteric hyperoxaluria or after ethylene glycol poisoning.<sup>4</sup> Purine metabolites may also precipitate in renal tubule and promote acute kidney injury: uric acid in Lesch-Nyhan syndrome, uric acid or xanthine after lysis syndrome, and 2-8 dihydroxyadenine in patients affected by adenine phosphoribosyl transferase mutation.<sup>1,5,6</sup>

1-methyluric acid is the main caffeine metabolite identified in urine.<sup>7</sup> Some rare kidney stones made of 1-methyluric acid have been reported previously. One patient with a past medical history of rheumatoid arthritis and gouty attacks, and with a nephropathy attributed to analgesic abuse, was affected by kidney stones made of 1-methyluric acid.<sup>8</sup> He was an avid coffee consumer (8 cups/day). During the past 40 years, 20 stones made at least partly of 1-methyluric acid have been analyzed in Necker and Tenon hospital laboratory.<sup>9</sup> Most of these patients underwent hemodialysis and all received aluminium hydroxide, suggesting that this compound could interfere with caffeine metabolism.

To date, 1-methyluric acid nephropathy has not been reported and we discuss herein 3 biopsyproven cases.

### Results

#### Clinical and Biological data

Case 1. A 64-years old woman received a kidney allograft in 2018, after 5 years on hemodialysis, in Necker hospital, Paris, France. End-stage renal disease was due to chronic lithium therapy and she had micropolycystic bilateral native kidneys. She did not receive aluminum salts while on hemodialysis. On admission, she was on aripiprazole for a stable bipolar disease, and received esomeprazole and classic immunosuppressive drugs: prednisone, mycophenolate mofetil and tacrolimus. The pre-implantation allograft biopsy did not show any specific lesion. On the first month following the kidney allograft, she developed a severe non-obstructive acute kidney injury (serum creatinine level: 645 µmol/l, vs nadir serum creatinine level at 160µmol/l a few days after the graft), tubular proteinuria (0.8 g/gram of creatinine) and mild aseptic leucocyturia (white blood cell count: 12/mm<sup>3</sup>). She did not report abdominal pain. Crystalluria was positive with round-shaped crystals (urine pH: 6.8), and polarized light microscopy of the urine sediment revealed a central maltese-cross pattern within crystals (figure 1A). Granular casts and phagocytosis of crystals in urine were found, evocative of intrarenal inflammation (figure 1B). A kidney biopsy was performed.

Case 2. A 36-years old man was referred in 2019 to an emergency unit for fatigue and altered general state in Douai hospital, France. He was a drug-addict (heroin) and on buprenorphine for drug substitution. Acute renal failure was diagnosed (serum creatinine level 410 µmol/l) with heavy hematuria (380/mm3) and leucocyturia (136/mm<sup>3</sup>) associated with mild tubular proteinuria (0.9/gram of creatinine). Obstructive acute kidney injury was ruled out by abdominal echography. A kidney biopsy was performed. He did not report abdominal pain.

Case 3. A kidney biopsy from a 33-yrs old male drug addict with AKI was sent to Necker hospital laboratory in 1999 and analyzed retrospectively. No biological or clinical data were available.

#### *Histopathology*

Percutaneous kidney biopsies were performed in the three cases and histopathological data were collected for cases 1 and 2. Paraffin sections were stained with Hematoxylin-Eosin and Masson trichrome, and analyzed on light microscopy, with polarization. Biopsies presented patterns of diffuse acute tubular necrosis. Important inflammatory infiltrate was present in case 1 but absent in case 2. Intratubular material was present in case 2 with greenish PAS-positive structures (Figure 1C). No sign of rejection was identified in case 1 but severe vascular lesions were present in the kidney allograft.

Under polarized light, polarizing intratubular deposits were identified in case 1, 2 and 3 (Figure 1D). Immunofluorescence was negative for immunoglobulins and complement subunits. In case 2, immunohistochemistry was performed with anti-MUC1 antibody and identified that crystals predominated in the distal tubule (figure 1E).

Case 1 biopsy was studied by scanning electron microscopy, revealing the presence of massive tubular plugs (figure 1F).

## Infrared spectroscopic analyses

Fourier transform infrared spectroscopic (FTIR) analyses were performed on frozen kidney biopsies sections on specific low-emission slides (cases 1-3). In the three cases, the polarizing deposits were made of 1-methyluric acid crystallites, with distinctive vibrations, for instance at 1027 cm<sup>-1</sup>, 1753 cm<sup>-1</sup>, 852 cm<sup>-1</sup> and three peaks between 700 and 800 cm<sup>-1</sup> (typical in purines) in reflectance FTIR (figure 1G). FTIR was also performed on the crystals collected

from case 1 urine, confirming they were made of 1-methyluric acid. Reference spectra were obtained from previously analyzed stones made of 1-methyl uric acid and uric acid (Figure 1H and 1I).

#### Treatment and outcome:

Coffee and tea were restricted in cases 1 and 2. In case 1, aripiprazole dosage was halved. Her immunosuppressive protocol was switched to abatacept due to severe vascular lesions on the graft biopsy. Serum creatinine slowly decreased to baseline (98  $\mu$ mol/l) one month after the biopsy. She had further serial kidney graft biopsy without persistent 1-methyluric acid crystals identified.

Case 2 received allopurinol and outcome was good (serum creatinine 95  $\mu$ mol/l two months after the diagnosis).

The evolution of Case 3 is unknown.

### Discussion

These three cases of 1-methyluric acid nephropathy were characterized by severe acute kidney injury and in the 2 documented cases by tubular proteinuria and aseptic leucocyturia. Of note, no patient had pyelo-ureteral dilation or reported renal colic that could be related to kidney stones.

Crystalluria was performed in one case and revealed round-shaped 1-methyluric acid crystals with a central "maltese cross" under polarized light, quite similar to those described in the urine sediment of patients affected by 2-8 dihydroxyadenine nephropathy.<sup>5</sup> Interestingly, white blood cells containing crystals were found in urine, suggesting that 1-methyluric acid crystals may induce innate immune cell response.

Kidney biopsies revealed acute tubular injury under optical light. However, the presence of intratubular cast on paraffin-embedded sections was inconstant, and more crystals were observed on frozen sections. Indeed, purine derivatives are sensitive to ethanol and formaldehyde and may sometimes dissolve. In all cases, spectrometric analysis was mandatory to identify crystalline phases.

In cases 2 and 3, patients were drug-addicts. Caffeine is transformed into 1-methyluric acid (and other metabolites) by cytochrome CYP1A2 and xanthine oxidase (Figure 2). Some studies have shown that both CYP1A2 and xanthine oxidase may be induced by morphine and derivatives.<sup>S10,S11</sup> Moreover, Ecstasy (MDMA) street tablets and cocaine are frequently cut with several other compounds, particularly caffeine.<sup>S12</sup> One may hypothesize that large caffeine intakes and potentially metabolic alteration due to morphine derivatives may promote 1-methyluric acid synthesis and acute kidney injury. By contrast, in case 1, there was no history of drug addiction reported or high caffeine consumption declared, and there is no evidence to date that aripiprazole may alter purine metabolism.

The outcome of 1-methyluric acid nephropathy seems good, after caffeine intake withdrawal (case 1 and 2) and xanthine oxidase inhibition by allopurinol (case 2). There is no evidence that xanthine oxidase inhibition by allopurinol or febuxostat may improve renal recovery but considering 1-methyluric acid metabolism, it appears as a reasonable therapeutic option (Figure 2). In addition, urine alkalinization might be an interesting option to increase crystallites solubility, as classically performed in uric acid stone formers.

In conclusion, 1-methyluric acid nephropathy should be discussed in drug addicts affected by acute renal failure or when kidney biopsy (frozen sample) reveals the presence of polarizing crystals. Crystalluria may also be of help to identify atypical crystals in urine. In all cases, infrared spectroscopic analyses are essential for diagnosis.

# Disclosure

All the authors declared no competing interests.

# Supplementary material

"Supplementary references (PDF)"

"Methods (PDF)"

"Supplementary information is available at KI Report's website."

# **References:**

1. Frochot V, Daudon M. Clinical value of crystalluria and quantitative morphoconstitutional analysis of urinary calculi. *Int. J. Surg. Lond. Engl.* 2016; **36**: 624–632.

2. de Montmollin N, Letavernier E, Fartoukh M *et al*. Acute sulfamethoxazole-induced crystal nephropathy. *Intensive Care Med*. 2018; **44**: 1575–1576.

3. Luque Y, Louis K, Jouanneau C *et al*. Vancomycin-Associated Cast Nephropathy. *J. Am. Soc. Nephrol. JASN* 2017; **28**: 1723–1728.

4. Mulay SR, Evan A, Anders H-J. Molecular mechanisms of crystal-related kidney inflammation and injury. Implications for cholesterol embolism, crystalline nephropathies and kidney stone disease. *Nephrol. Dial. Transplant. Off. Publ. Eur. Dial. Transpl. Assoc. - Eur. Ren. Assoc.* 2014; **29**: 507–514.

5. Bollée G, Cochat P, Daudon M. Recurrence of crystalline nephropathy after kidney transplantation in APRT deficiency and primary hyperoxaluria. *Can. J. Kidney Health Dis.* 2015; **2**: 31.

6. Verdesca S, Fogazzi GB, Garigali G *et al.* Crystalluria: prevalence, different types of crystals and the role of infrared spectroscopy. *Clin. Chem. Lab. Med.* 2011; **49**: 515–520.

7. Rybak ME, Sternberg MR, Pao C-I *et al.* Urine excretion of caffeine and select caffeine metabolites is common in the U.S. population and associated with caffeine intake. *J. Nutr.* 2015; **145**: 766–774.

8. Davies PM, Fairbanks LD, Safranow K *et al*. An unusual patient with kidney stones composed of 1-methyluric acid. *Urol. Res.* 2006; **34**: 58–60.

9. Daudon M, Traxer O, Jungers D. Lithiase urinaire (2e ed.). Lavoisier

## **Figure Legends**

#### Figure 1

1-methyluric acid crystals in urine and kidney biopsies. A: Crystalluria, 1-methyluric acid crystals in urine (Case 1) were round-shaped with a central "maltese cross"; scale bar: 25  $\mu$ m. B: 1-methyluric acid crystals were sometimes inside macrophagic cells in urine; scale bar: 25  $\mu$ m. C and D: PAS staining. Intratubular crystallites (Case 2) were brown/greenish and refractive in polarized light; scale bar: 25  $\mu$ m. E. MUC1 immunostaining (red) revealed that crystals were mostly observed within distal tubules and not in the proximal tubules stained in green by lectin Lotus Tetragonobolus; scale bar: 25  $\mu$ m. F. Scanning electron microscopy evidenced massive and poorly organized crystallites in renal tubules; scale bar: 25  $\mu$ m. G. Fourier transform Infrared reflectance spectrum evidencing the presence of 1-methyl uric acid in kidney biopsies. H: 1-methyl uric acid transmittance FTIR reference spectrum obtained from a 1-methyl uric acid stone. I: uric acid (dihydrate) transmittance FTIR reference spectrum.

## Figure 2

Main metabolites of caffeine found in the urines; abbreviations: XO: Xanthine Oxidase; CYP1A2: cytochrome P 450 1A2; 1,3 DMX: 1,3 Dimethylxanthine (Theophylline); 1,7 DMX: 1,7 Dimethylxanthine; 1 MX: 1 Methylxanthine; 1 MU: 1 Methyluric acid;

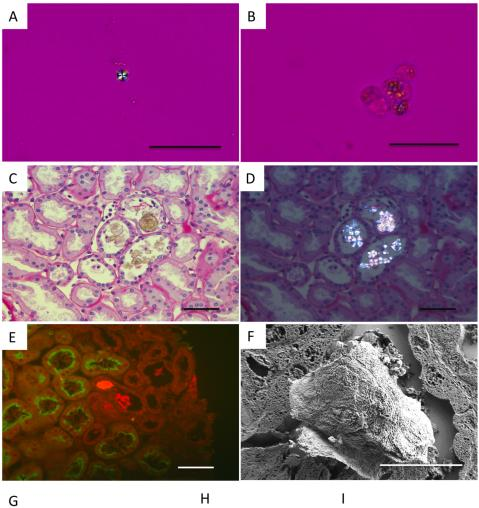



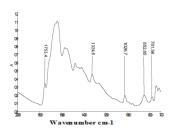

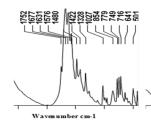

Wavenumber cm-1

