

Osteoformation potential of an allogenic partially demineralized bone matrix in critical-size defects in the rat calvarium

Ahmad Moustapha Diallo, Ahmad Moustapha Diallo, Solène Rota, Michel Boissière, Raphaël Bardonnet, Emmanuel Pauthe, Hervé Petite, Henri M Benoist, Morad Bensidhoum, Fani Anagnostou

▶ To cite this version:

Ahmad Moustapha Diallo, Ahmad Moustapha Diallo, Solène Rota, Michel Boissière, Raphaël Bardonnet, et al.. Osteoformation potential of an allogenic partially demineralized bone matrix in critical-size defects in the rat calvarium. Materials Science and Engineering: C, 2021, 127, pp.112207. 10.1016/j.msec.2021.112207. hal-03264528

HAL Id: hal-03264528 https://hal.science/hal-03264528

Submitted on 13 Jun 2023

HAL is a multi-disciplinary open access archive for the deposit and dissemination of scientific research documents, whether they are published or not. The documents may come from teaching and research institutions in France or abroad, or from public or private research centers. L'archive ouverte pluridisciplinaire **HAL**, est destinée au dépôt et à la diffusion de documents scientifiques de niveau recherche, publiés ou non, émanant des établissements d'enseignement et de recherche français ou étrangers, des laboratoires publics ou privés.



Distributed under a Creative Commons Attribution - NonCommercial 4.0 International License

1	Osteoformation potential of an allogenic partially demineralized bone matrix in critical-
2	size defects in the rat calvarium
3	
4	Running Title: Injectable allograft promotes calvarial-defects bone regeneration
5	
6	Ahmad Moustapha Diallo ^{a,b} , Solène Rota ^{c,d} , Michel Boissière ^c , Raphaël Bardonnet ^d ,
7	Emmanuel Pauthe ^c , Hervé Petite ^a , Henri M. Benoist ^b , Morad Bensidhoum ^a , Fani
8	Anagnostou ^{a,e*}
9	
10	a. CNRS UMR 7052 - INSERM U1271, Laboratory of Osteoarticular Biology,
11	Bioengineering and Bioimaging, University of Paris, 10 Avenue de Verdun, 75010
12	Paris, France.
13	b. Service of Periodontology, Institute of Odontology and Stomatology (IOS); Faculty of
14	Medecine, Pharmacy and Odonto-Stomatology; University Cheikh Anta Diop (UCAD)
15	BP 5005 Dakar-Fann, Sénégal.
16	c. ERRMECe, Research Team on Extracellular Matrix-Cellular Relationships (EA1391),
17	Biomaterials for Health Research Group, Institute of Materials I-MAT (FD4122), CY
18	Tech, CY University Cergy Paris, International House of Research (MIR), rue
19	Descartes, 95001 Neuville sur Oise cedex, France.
20	d. Biobank, 3 rue Georges Charpak 77127 Lieusaint, France,
21	e. Service of Odontology, Hôpital Pitié-Salpêtrière APHP, U.F.R. of Odontology
22	University of Paris, 47-83 Boulevard de l'Hôpital, 75013 Paris, France
23	
24	* Corresponding author: fani.anagnostou@univ-paris-diderot.fr; Tel.: +33-(0)1-57-27-

25 **85-70**

26 ABSTRACT

27 Allogenic demineralized bone matrix has been developed as a reliable alternative to the autologous bone graft. In the present study, we assessed the osteoformation potential of a 28 29 partially demineralized bone matrix (PDBM) in a paste form obtained without an added carrier. This formulation included the preparation of cancelous bone from femoral heads after 30 decellularision, delipidation, demineralization in HCl and autoclaving at 121°C. Structural 31 and biochemical characteristics of PDBM were determined using FTIR (Fourier transform 32 infrared spectroscopy), hydroxyproline, DNA content assays, and optical ellipsometry. The 33 osteoformation potential was evaluated in 8-, 6-, and 4-mm-diameter rat-calvarial bone defects 34 35 by in vivo micro-CT analysis, performed immediately after surgery on days 0, 15, 30, 45, and 60. Moreover, histological and histomorphometric analyses were done on day 60. PDBM was 36 37 compared to cancelous bone powder (BP) before its partial demineralization. The expression 38 levels of selected inflammation-, angiogenesis-, and bone-related genes were also investigated by RT-PCR, 3, 7, and 14 days after surgery. Compared to the control group, the PDBM group 39 40 exhibited a significant increase (p<0.05) in radiopacity in 8-mm- and 6-mm-diameter defects at all time points tested. On day 60, the amount of newly-formed bone was greater (16 and 1.6 41 folds; p<0.001; respectively) compared to that in control defects. No bone formation was 42 observed in defects filled with BP regardeless of the size. In 8-mm-diameter defect, PDBM 43 was effective enough to induce the upregulation of genes pertinent to inflammation (i.e., 44 TNFα, IL-6, and IL-8), angiogenesis (i.e., VEGF, VWF), and osteogenesis (ALP, RUNX2, 45 BGLAP, SP7) by day 3 after surgery. This study showed that the tested PDBM deeply 46 influences the early critical events involved in bone regeneration and exhibits efficient 47 osteoformation capacity, making it an attractive graft option for treating defects in periodontal 48 49 and maxillofacial areas.

50 Keywords: critical-size bone defect; bone regeneration; calvarial defect; demineralized bone
51 matrix; bone allograft

52 **1. INTRODUCTION**

53 Restoration of defects arising from periodontal disease, infections, trauma, and tumor exeresis remains a major challenge in craniofacial surgery. In such clinical cases, autograft is the 54 "gold-standard" treatment, however the morbidity and the limited availability of bone tissue 55 constrain their use. Allografts have been developed as alternatives to autografts [1]. Collected 56 from human donors, machined allografts are customized to precise dimensions and are 57 available in variable forms, including highly processed decellularized bone derivatives such as 58 mineralized and demineralized bone matrix (DBM), demineralized freeze-dried bone allograft 59 (DFDBA), and freeze-driedbone allograft (FDBA) [2,3]. 60

61 Decellularised bone derivatives processed from human bone are widely used as bone substitutes. Allogenic bone substitutes obtained after removing the cells, debris, and 62 extracellular matrix proteins retain their porous structure and osteoconductivity, but not 63 osteogenicity and osteoinductivity [4]. Moreover, in bone powder/ particles (BP) formed, 64 these "fully" mineralised substitutes are not easily handled as they are dispersed by irrigation 65 66 and blood flow during surgery. On the other hand, DBM contains small amounts of calciumbased solids, inorganic phosphates, some traces of cell debris, and proteinaceous components 67 issued from the bone extracellular matrix (i.e., collagen, non-collagenous proteins, and growth 68 factors including BMPs) [5,6], giving it a bone-forming potential. Allogenic DBM exhibits 69 70 minimal risk of immunogenic reactions [7] and its efficiency is well documented by several preclinical [8-10-9] and clinical studies [11-13]. However, DBM has varying bone-forming 71 72 efficiencies [14] depending on its harvesting and processing conditions, sterilization methods and storage [15,5,7], carrier use and preparation form [16,14]. DBM is available in powder, 73 particle, sheet, and putty/ paste forms. The latter form is easy to handle and therefore is the 74

most commonly used. However, conversion of DBM powder to paste by mixing it with a viscous carrier such as hyaluronic acid, carboxymethyl cellulose, poloxamer, calcium sulfate, and so on [17,5,3] has been reported to have several adverse effects, as well as compromising DBM bone-forming efficiency [14]. Therefore, there is an increasing demand for DBM products in paste form, entirely developed from natural bone.

80 Allogenic bone efficiency also varies depending on the extent of demineralization [18,19].Specifically DBM products to deliver "good" biological performance they have 81 insufficient mechanical stability and, altered ultra-micro-structural properties [19] while the 82 "fully" mineralized bone matrix lacks appropriate osteogenic potential and degradability. 83 Considering these, a partially DBM may be a promising strategy for promoting bone 84 85 regeneration. Taking these needs into consideration, an allogeneic PDBM has been developed (BioBank[®]). It is composed of human bone particles which preserve a part of the mineral in 86 the core after demineralization and are included in collagen-rich gelatin, formed by the organic 87 88 bone phase without added carriers. It is obtained from a cancelous bone of femoral head after decellularision, delipidation, demineralization in HCl and autoclaving at 121°C. It should be 89 noticed that in the paste form, it may be directly injected at the implantation site without prior 90 hydration. 91

The objective of the present study was to evaluate the osteoformation potential of the new PDBM in rat calvarial defects. It was compared with that of BP before its partial demineralization which was used as a non-demineralized and non-cohesive bone allogenic reference. It is worth noting that rat is a relevant preclinical model to evaluate bone graft substitutes for the repair of craniomaxillofacial defects [20]. Regarding the controversy surrounding the rationale on the use of critical- or subcritical-size defects [21,22], the biological performance of PDBM was evaluated in calvarial size defects. Moreover, the

99 present study sought to determine whether or not and how the PDBM impacts the early bone 100 healing process in the calvarial defects.

101

- 102 2. MATERIALS AND METHODS
- 103

2.1. Partially Demineralized Bone Matrix paste

PDBM and all the other formulations used in the present study were produced and provided by 104 BioBank[®]. These bone substitutes were derived from discarded femoral heads obtained from 105 106 healthy living donors, selected according to the clinical and serological criteria. Briefly, collected femoral heads first underwent a supercritical CO₂ patented process (EP3134138B1; 107 BioBank[®]) that leads to the production of delipidated and viro-inactivated, clinically approved 108 and commercially authorized, bone allografts. 109

Materials called BP were directly obtained from fractures of cancelous bone issued from the 110 supercrit-treated femoral head after smashing into granules and/or powder particles (0.3 to 1 111 112 mm in diameter). BP was used as a non-demineralized and non-cohesive bone allograft reference. 113

PDBM referred to the material obtained from BP after a specific two-step treatment. This 114 PDBM -the innovative material of interest in this study- was obtained following a process 115 recently patented (EP3134138B1; BIOBank[®]). 116

The first step consisted of a partial demineralization of the BP following a liquid HCl 117 treatment (4.5 mmol/g) at room temperature during 90 min. Then, the bone-treated acidic 118 119 solution was dried under hot air flux in order to generate a partially demineralized bone powder (PDBP). The second step consisted of the hydratation of the PDBP (bone/water, 120 45/55, w/w) and immediate autoclaving (121°C, 30 min) in certified ISO 13485 conditions 121

(BIO-STERIL, Saint Germain-Nuelles, 69210 France). The autoclaving step of the PDBM 122 123 mixed with water ensured both the sterilization and the transformation of the outer demineralized organic phase to gelatin. This high temperature and under-pressure treatment 124 125 led consequently to a spontaneous organization of the matter to a stable and conformable paste form and assured its sterilization. This new bone material (i.e., PDBM) was then packaged 126 under sterile conditions in a specially designed syringe for direct injection to the implantation 127 128 site. The main advantages of this formulation process are: i) the preparation method that leads, in one single step, to a sterile material formulated in an interesting paste form, and ii) the 129 clinical potential for the surgeons to use this material directly in clinic without a need for prior 130 131 (re)hydratation and/or reformulation.

BP, PDBP, and PDBM characteristics were analyzed, compared to each other, and compared
to that of totally calcinated BP (BP after heat treatment at 600°C for 8 h) and totally
demineralized BP (BP after HCl treatment at 4.5 mmol HCl/g of bone for 3 h), respectively.

135 Gelatin was provided from Sigma Aldrich (gelatin from porcine skin type A, CAS: 900-70-8).

136 **2.2.** Physical and biochemical characterization of the PDBM

137 **2.2.1.** Microscopy:

The surfaces of materials were assessed before implantation using digital microscopy
(KAYENCE[®] / VHX-2000F) and environmental scanning electron microscopy (eSEM)
(Philips eSEM FEG/XL-30). ESEM examinations were carried out at 15 kV and in a humid
atmosphere (approximately from 3 to 5 Torr).

142 **2.2.2.** Fourrier transform infrared (FTIR) spectroscopy:

FTIR spectra were obtained using a Brüker-Tensor spectrometer, which is piloted by OPUS
software equipped with an MCT (mercury cadmium) detector. The acquisitions were made in

absorbance mode on a scale of 500 to 4000 cm⁻¹ with a resolution of 2 cm⁻¹. Potassium bromide (KBr) pellets were obtained under vacuum using 1 mg of the samples to test and 200 mg of IR grade KBr (0.5%) samples.

148

2.2.3. Determination of collagen content by hydroxyproline assay:

Collagen content was obtained using a hydroxyproline assay. Lyophilized samples 149 (Msamples) were incubated in 0.1 M acetic acid at 37°C for 48 h, and hydrolyzed by 6 N 150 hydrochloric acid (VWR Chemicals) overnight at 106°C to release hydroxyproline residues. 151 After drying under vacuum, the solid residue was soaked in 1 mL of demineralized water 152 (Vsamples). A different diluted (diluted with a different Factor F) solution of hydroxyproline 153 was oxidized by chloramine T, and was stopped by 3.15 M perchloric acid (Sigma-Aldrich) 154 155 after 20 min. The addition of dimethylamino-4-benzaldehyde (DMBA) generates a complex 156 which is detected by spectrophotometry. This reaction was carried out at 60°C for 20 min, and was stopped by immersing the tubes in cool water (4°C). The optical density of the aliquots 157 was read using a spectrophotometer at a wavelength of 557 nm and compared with a standard 158 range of trans-4-hydroxy-L-proline (Sigma Aldrich) to determine the concentration of 159 hydroxyproline (Chyp). The following equation determines the collagen concentration of the 160 solutions (Ccoll): Ccoll = Chyp *7.7*Vsample*F / Msample. Where factor 7.7 represents the 161 converted percentage of hydroxyproline per collagen molecule (13%); F corresponds to 162 dilution factor. 163

164

2.2.4. Polarimetry: Optical rotation:

Data were collected using a P-1010 Jasco polarimeter, fitted with a 435 nm filter (this is the usual reference for collagen) and a 1 cm cylinder thermostat (tank-stat). Temperature control was achieved by a Julabo FS18 bath. The optical path was also controlled by Spectra Manager software. Measurements were taken at 27°C. The lyophilized PDBM was solubilized at 20 169 mg/mL (1.5 mg/mL in collagen according to hydroxyproline assay) with 18 mM acetic acid 170 maintained at 27°C for 2 h before the measurement. The device allows the direct measurement 171 of the angle of optical rotation α_{λ} expressed in degrees. The amount of helix (X) is derived 172 from the specific optical rotation. And X is derived from [23]:

173
$$X = [\alpha]_{\lambda}^{\text{Helix}} - [\alpha]_{\lambda}^{\text{Coil}} / ([\alpha]_{\lambda}^{\text{Collagen}} - [\alpha]_{\lambda}^{\text{Coil}})$$

where λ is the wavelength ($\lambda = 435$ nm); $[\alpha]_{\lambda} = \alpha_{\lambda}/lc$ is the specific optical rotation of the protein in solution; c is the concentration (g/cm³); l is the optical path (0.1 dm); $[\alpha]_{\lambda}^{\text{collagen}}$ is the specific optical rotation of native soluble collagen (X = 1), which contains only triple helices; and $[\alpha]_{\lambda}^{\text{Collagen coil}}$ is the specific optical rotation of the coils ($\chi = 0$) ($[\alpha]_{436nm}^{\text{Collagen}} = -$ 800 deg.cm³.g⁻¹.dm⁻¹ at 27 °C, $[\alpha]_{436nm}^{\text{Collagen coil}} = -274$ deg. cm³.g⁻¹.dm⁻¹ at pH = 7.4 and 40 °C).

180

2.2.5. Quantification of DNA content:

DNA isolation was done by classical phenol-chloroform from three different types of samples: 181 (i) frozen human femur head (HFH) samples which were crushed, milled, weighed, and 182 lyophilized (n=3), (ii) PDBM which was weighed and lyophilized (n=3), and (iii) bone powder 183 (BP) which was only weighed (n=3). All samples were lysed using proteinase K at 56°C 184 overnight within lysis buffer containing 0.25 M NaCl, 1% SDS, 50 mM Tris, and 5 mM 185 EDTA [24]. The concentration of each extracted DNA sample was determined using the 186 Quant-iTTM PicoGreen dsDNA assay kit (Invitrogen) following the manufacturer's 187 instructions and assessed fluorometrically. Samples of known DNA concentration (in the 188 189 range 0 to 1 ng / μ L) were used to generate the standard curve. When needed, extracted DNA was diluted to ensure that the respective absorbance was within the standard curve range. The 190 191 DNA quantity was normalized to the initial dry weight of the samples.

192 **2.3.Experimental design and animal model**

193 **2.3.1.** Animals:

Sixty male, Wistar rats (12 weeks old, 320 to 410 g with mean body weight of 365 g), 194 provided by Janvier Lab, France, were used in this study. The animals were housed at room 195 temperature (20–22°C) and humidity (55%), and were exposed to a 12-hour light/dark cycle 196 (to maintain a normal day/night biological rhythm). They were fed on an *ad libitum* basis with 197 198 standard laboratory food, and were handled according to the European Guidelines for Care and Use of Laboratory Animals (Directive 2010/63/EU, the European Convention ETS 123, and 199 ARRIVE guidelines). The present animal study was approved by the Ethics Committee 200 2015072718426555 1'2 (APAFIS#1333). 201

202

2.3.2. Experimental design:

To do the radiological and histological evaluations, thirty-six animals randomly distributed 203 (n=6 per group) underwent calvarial defect procedures. In Group I, 8-mm defects on each 204 205 calvarium were left empty; in Group II, 4- and 6-mm calvarium defects were left empty; in 206 Group III, 8-mm calvarium defects were filled with PDBM paste; in Group IV 8-mm calvarium defects were filled with BP; in Group V, 4- and 6-mm calvarium defects were filled 207 with PDBM bone paste; and in Group VI, 4- and 6-mm calvarium defects were filled with BP. 208 Other thirty-six animals randomly distributed (n=6 per group; a total of 12 per time period, 209 i.e., 3, 7, and 14 days after surgery) were assessed in terms of the expression of target genes. 210

211

2.3.3. Animal surgery

212 **2.3.3.1.** Anesthesia:

Before the surgery, each rat was first anesthetized by the inhalation of 2% isoflurane and
oxygen and then subcutaneously injected with a mixture of Ketamine (IMALGENE[®]: 40-80
mg/kg weight) and Medetomidine (DOMITOR[®]: 0.5-1 mg/kg animal weight). As pre-emptive

analgesia, each animal received an intraperitoneal injection of buprenorphine (0.05 mg/kganimal weight).

218

219 **2.3.3.2.** Surgical procedure:

In preparation for surgery, each rat was transferred onto a heating pad, maintained at 37°C on 220 the operating field. Each calvarium was shaved and disinfected using Betadine[®]. Then, an L-221 222 shaped incision was made; the skin and the periosteum consisting two successive layers were elevated and the parietal and frontal calvarium bones were exposed. Afterward, circular 223 224 bicortical defects were made using trephines (under constant irrigation with physiological saline) and taking care to avoid perforation of the dura mater. The 8-mm-diameter defect was 225 226 centered on the intersection of the sagittal and coronal sutures. The two 4-mm diameter defects were placed on each parietal bone, whilst the 6-mm defect was located on the frontal bone. 227 228 Thereafter, each defect site was rinsed with sterile saline and was either left empty or filled with 100 mg of PDBM paste using a specifically designed syringe and applying light pressure 229 or with BP rehydrated with 0.9 NaCl (0.6mL/cc) for 10 min. Finally, the periosteum and skin 230 of the animals were closed with absorbable sutures. 231

232

2.3.3.3. Post-surgical animal care:

After surgery, all animals were given the following subcutaneous injections: (i) Buprenorphine, to relieve the pain during the post-operative period; (ii) 5% Baytril[®], as prophylactic antibacterial treatment; and (iii) Antisedan[®] (5 mg/mL), to accelerate awakening. Rats were kept onto the heating pad until awakening. During the postoperative 24 hours, each rat was kept in a separate cage under observation by the animal care personnel. The animals were sacrificed at the determined time points using an overdose of pentobarbital (DOLETHAL[®]). The calvarial bone was then excised, defleshed, and prepared for analysis.

240 **2.4. In vivo micro-CT analysis**

For each animal, a longitudinal analysis of the radiopacity of the calvarial defects, either left 241 242 empty or filled with PDBM paste, or BP was performed immediately after surgery on days 0, 15, 30, 45, and 60 using a high-resolution, non-invasive, in vivo micro-scanner (micro-CT, 243 Skyscan 1176, Brucker, Aartselaar, Belgium). To do this analysis, the rats were anesthetized 244 using inhaled isoflurane. Images were acquired at the following settings: 50 kV voltage, 476 245 mA current, exposure time of 40 ms, and a rotation step of 0.7° through a 0.5-mm-thick 246 247 aluminum filter. The image acquisition time per rat was 6 min. Each three-dimensional (3D) image was reconstructed using a 35-micron average voxel size and using the manufacturer's 248 reconstruction software (NRecon Skyscan 1176, Brucker, Aartselaar, Belgium). 3D 249 250 visualization was performed with CTVox software (Skyscan 1176, Brucker, Aartselaar, Belgium). Quantitative analysis of the radiopacity volume was also done by DataViewer and 251 CTAn software packages (Skyscan 1176, Brucker, Aartselaar, Belgium). For each rat and each 252 253 defect of interest in the present study, a cylindrical region of interest (ROI) was fixed at day 0 254 of the study, corresponding to the diameter of each defect, specifically 4, 6, and 8 mm with a 255 height of 5 mm, and subsequently used as a reference for respective data obtained on days 0, 256 15, 30, 45, and 60. post-surgery. These ROI dimensions were chosen to take into account all newly formed bone tissues in all cases and time points tested during the healing process. The 257 gray levels corresponding to bone tissue and the PDBM paste and BP were similar; 258 259 consequently, for the defects that had been left empty, the measured radiopacity presented only the newly formed bone tissue/volume (BV). In the case of defects filled with the PDBM 260 paste, the measured radiopacity presented the sum of both the radiopacity of the biomaterial 261 262 and that of the newly formed bone tissue.

263

2.5. Histology and Histomorphometry

The excised calvarial specimens were prepared for non-demineralized histological analysis.Each bone specimen was fixed in 10% neutral-buffered formalin, rinsed with water,

dehydrated using a series of increasing concentrations of ethanol solutions, cleared with
xylene, and then embedded in methyl methacrylate. After polymerization, the calvarial bone
blocks were oriented to radiography to obtain cross-sections cut parallel to the sagittal plane.
Each such section was ground down to a thickness of 300 µm using the exact grinding system
(Exakt Apparatebau GmbH Norderstedt, Germany), and polished down to 100 µm. Each
section was stained with Stevenel's blue and Van Gienson's picro fuschin before visualization
using standard light microscopy.

Images of histological sections were obtained using a light microscope (Olympus Bx 4500) connected to a digital camera (Nikon Coolpix 4500) equipped with a video and image analysis system (NIS Elements BR 2.3, Nikon France S.A.S., France). The images that corresponded to the three successive cross-sections of each defect center were analyzed. To overcome the problem arising from the similarity of bone and material pixels on the digitized and calibrated images, the newly formed bone area and residual particles were delineated manually. The total area of newly formed bone was calculated by adding the areas measured and reported in mm².

280

2.6. Gene expression analyses

281 Three, 7, and 14 days after surgery, the rats were sacrificed and the calvarial specimens were harvested. The mRNA expression of selected genes was determined quantitatively using RT-282 PCR as previously described [25]. The tissue inside the 8-mm-diameter defects was retrieved, 283 homogenized, and total RNA was extracted using the TRIzol® Reagent according to the 284 manufacturer's protocol (Invitrogen, France). A NanoDrop spectrophotometer (NanoDrop 285 1000, Labtech, Palaiseau, France) was used to determine the RNA concentration and purity. 286 287 After RNA isolation, 500 ng of total RNA was reverse-transcribed into cDNA using the superscript II transcriptase kit (Invitrogen), in which random hexamers were used as primers. 288 289 Correspondingly, for each time-point of interest, 20 µL of RNA from each sample in the empty calvarium defect group was pooled and reverse transcribed into cDNA to serve as a 290

reference control. Each RT-PCR analysis was performed in triplicate using 12.5 ng cDNA
(RNA equivalent) on the CFX 96 Real-time system (BIORAD Laboratories).

Amplification of the cDNA, using TaqMan[®] gene expression assays of genes encoding for 293 IL-1 β 294 TNFα (Tumor necrosis factor). 295 GF (Vascular endothelial growth factor), ANG (Angiogenin), CDH5 (Cadherin 5), PECAM1 296 (Platelet endothelial cell adhesion molecule), VWF (Von Willebrand factor), ALP (Alkaline 297 phosphatase), RUNX2 (Runt-related transcription factor 2), COLIA1 (alpha-1 type I collagen), 298 BGLAP (Bone gamma-carboxyglutamate protein), SP7 (Sp7 transcription factor), MMP13 299 (Matrix 300 metalloproteinase 13), OPG 301 302 303 Master Mix (Applied Biosystems Inc.) was performed by an iCycler thermocycling apparatus 304 305 (MyiQTM Single-Color Real-Time PCR; Bio-RadLaboratories). All reagents were supplied 306 from Applied Biosystems Inc.: 18s (Hs 99999901_s1), TNFα (Rn 01525859_g1), IL-1β (Rn 00580432_m1), IL-6 (Rn 01410330_m1), IL-8 [cxcl1] (Rn 005578225_m1), VEGF 307 (Rn00582935 m1), ANG (Rn 02349499 g1), CDH5 (Rn 01536708 m1), PECAM1 (Rn 308 309 01467262_m1), VWF (Rn 01492158_m1), ALP (Rn 00689814_m1), RUNX2 (Rn 01512298_m1), COL1A1 (Rn 01463848_m1), BGLAP (Rn 01455285_g1), SP7 (Rn 310 01761789_m1), MMP13 (Rn 01448194_m1), OPG (Rn 00563499_m1), RANKL (Rn 311 312 00589289_m1), and SPARC (Rn 00561955_m1). For gene expression measurements, 18s RNA endogenous control (house-keeping gene with a constant expression level) was used as 313 314 an internal control. Additionally, relative gene expression was calculated using the $\Delta\Delta Ct$

315 method by normalizing the Ct value of each gene at each time-point to the Ct value of the 316 corresponding pooled sample.

317 **2.7. Statistical analyses**

Numerical values of the volume of regenerated bone within the defects, as well as the RT-PCR results of interest in the present study are reported as mean value \pm standard deviation (SD). Statistical analysis was performed using the Student's unpaired t-test. Furthermore, differences with *P*-value < 0.05 were considered statistically significant.

322 3. RESULTS

323 **3.1. PDBM characterization**

324 In digital microscopy, the partially demineralized bone matrix (PDBM) paste and the bone powder (BP) showed different forms (Figure 1A and 1D). In escanning electron microscope 325 (eSEM), the PDBM showed an amorphous structure devoid of collagen fibers (Figure 1B-C) 326 327 while BP exhibited small particles consisting collagen bundles with different orientations (Figure 1E and 1F). The efficiency of the decellularization was evaluated by the quantification 328 329 of residual DNA in human femoral heads (HFH), BP, and PDBM. DNA level was 330 significantly (p< 0.05) reduced in PDBM (2.22 ± 0.33 ng/mg) and in BP (0.55 ± 0.03 ng/mg) compared to the pertinent results obtained from HFH (296.9 \pm 74.33 ng/mg) (Figure 1G). The 331 DNA level was considerably (p < 0.05) lower than the 50 ng/mg threshold [26] in both PDBM 332 and BP. 333

PDBM paste was further analyzed with Fourier transform infrared (FTIR) and compared with that of the BP, fully calcinated or totally demineralized. The absorption bands located at 1655 and 1565 cm⁻¹ corresponded to the amide I and amide II, respectively. The peak around 1450 cm⁻¹ was attributed to the carbonate. While the peak at 1000 and the double peaks at 657 and 577 cm⁻¹ were attributed to the phosphate contents v₁ and v₄, respectively (Figure 1H). As expected, in the calcinated BP, amide I and amide II bands were totally eliminated. In the

340 completely demineralized form of the BP, the two organic bands were the unique compounds 341 preserved. In contrast with both bands in the BP, as in the PDBM paste, the two organic and the four inorganic components were present. However, it is worth to note that in the PDBM 342 343 paste, the bands present in the spectrum were similar though the intensity was different. The proportion of amide peaks to inorganic compounds was more attenuated in the PDBM paste 344 compared to the BP. This result confirms the loss of part of the inorganic phase and 345 346 subsequently the increase of the relative contribution of the organic phase in the PDBM paste in comparison with the BP. 347

The organic phase of PDBM was analyzed by hydroxyproline content, and collagen type I was 348 further characterized by optical ellipsometry. The quantity of "collagenic phase" extractible 349 from the BP and the PDBP (the partially demineralized form of BP) was 0.005 mg/mg product 350 and 0.009 mg/mg product, respectively. In the PDBM paste, the relative quantity of accessible 351 352 collagenic phase was still weak (0.073 mg/mg product) though significantly higher (Figure 353 11). It was compatible to compare these experimentally observed values with the collagen 354 amount expected from theoretical calculations; 0.3 mg/mg, 0.23 mg/mg, and 0.46 mg/mg for 355 BP, PDBP, and the PDBM paste, respectively. Interestingly, the percentage of accessible collagenic fraction on BP and PDBP was less than 2% (0.005/0.3 = 1.66%; 0.009/0.46 = 356 1.96% for BP and PDBP, respectively), whereas this amount reached more than 30% in the 357 358 PDBM paste (0.073/0.23 = 31.7%). This result demonstrated that the organic phase accessible from the PDBM matrix was 15 times higher than that in the powder form of the material. In 359 conclusion, the biochemical analysis suggested that the thermic process increased the 360 "accessibility" of the organic phase. The organic phase extracted from PDBM was 361 characterized in polarimetry via measuring the optical rotation. The values of the optical 362 rotation measured by polarimetry at 435 nm compared to native collagen in the same 363 conditions allowed to estimate the amount of helix alpha in the biochemical structure of 364

PDBM paste (Table 1). The quantity found (only 13%) suggested that the organic phase of PDBM was mainly constituted by collagen fragments like gelatin. Moreover, ellipsometry measurements in various temperature conditions showed that the rotary power of PDBM (reflecting the presence of helix alpha within collagen) was similar to that observed in gelatin, suggesting that the organic phase of PDBM was mainly constituted by collagen fragments.

370 3.2. Clinical observation

All animals regained their ambulatory capabilities within 2-3 hours after surgery. All surgical
wounds healed uneventfully. Moreover, there were no changes in the animal body weight,
behavior, and in the overall animal health during the 8-weeks post-surgery period.

374

3.3. Bone repair kinetics

To study the bone healing as a function of the size of calvarial defect, critical 8-mm-diameter 375 and subcritical, specifically, 6-, 4-mm-diameter defects on the same rat in a multi-defect 376 377 calvarial model was used. In vivo micro-CT scans of the defects either filled or not filled with BP or PDBM paste was immediately made after surgery at day 0 (D0) and during the 2nd, 4th, 378 6th, and 8th weeks post-surgery. In the empty 8-mm-diameter defects, only small areas of 379 380 radiopacity were observed mainly along the borders during the entire healing period (Figure 2A1). In the BP-filled defects, radiopacity area decreased from D0 to D15 (Figure 2A2). while 381 in the PDBM-filled defects, radiopacity areas were present as early as the 2nd week after 382 surgery (Figure 2A3). In the PDBM-filled defects, compared to D0, the radiopacity volume 383 (evidence for the residual implanted material and the new formed bone volume) was 384 significantly (p<0.05) increased by 2 folds at the 2nd week and reached a plateau at the 4th 385 week post-surgery (Figure 2B). Compared to the empty defects and the BP-filled defects, the 386 radiopacity in the PDBM paste-filled defects was significantly (p<0.05) increased, for 387 exemple by 3.5 folds (16.64 \pm 6.9 mm³ and 22.2 \pm 6.4 mm³ vs. 4.87 \pm 3.72 mm³, and 6.27 \pm 388 5.09 mm³ for the PDBM paste-filled and empty defects, respectively, at the 4th and 8th weeks 389

post-surgery) (Figure 2B). These results provided evidence that PDBM notably promoted newbone formation.

The radiopacity areas increased along with the healing time in 6-mm-diameter defects left 392 393 empty and in PDBM paste-filled defects; while in the BP-filled defects, the radiopacity decreased from D0 to D15 (Figure 3A). New bone formation, especially in the frontal area of 394 the empty defects, was present at the 2nd post-surgery week, which improved thereafter and 395 attained a plateau at the 4th week (Figure 3A1). The animal group which had received the 396 PDBM paste exhibited significant improvement (p < 0.05) in every defect at all time-points 397 tested (6.23 mm³ \pm 1.17 vs 22.15 mm³ \pm 3.45 at D0 and D60, respectively; Figure 3B). At 398 399 D60, compared to the empty- and BP-filled defects, the defects filled with PDBM paste exhibited a significant increase (p<0.05) in radiopacity volume (almost 3-folds; Figure 3B). In 400 vivo micro-CT scans, monitoring the subcritical-size defects, revealed that the 6-mm- and 4-401 402 mm-diameter empty calvarial defects exhibited a different time course of the bone healing 403 process (Figure 3A). In the case of 4-mm diameter defects, the radiopacity volume also 404 increased over the time course of healing process in both animal groups tested (Figure 3A). Two 4-mm-diameter calvarial defects were created bilaterally in both animal groups tested 405 (specifically the controls and those filled with BP or PDBM paste). Comparison of the results 406 from the two empty defects located in the same rat revealed differences related to the incision 407 location and the flap: in defects away from the flap incision, increased bone formation was 408 systematically observed over the time period of the present study in all defects in contrast to 409 the defects close to the lateral flap incision (Figure 3A). The radiopacity volume increased in 410 411 the empty defects of the rats in the control group over time and was similar to that observed for the defects filled with BP or PDBM paste in the treated rat group (Figure 3C). 412

413 **3.4.** New bone formation

After 8 weeks of implantation, in the empty and BP-filled 8-mm-diameter defects, newly 414 415 formed bone was observed mainly at the edge of the defects (Figure 4A and 4B). On the contrary, new bone formation in the defects filled with the PDBM paste was localized both at 416 417 the edges and in the center of the defects around remnants of PDBM paste (identified as varying-size particles of bone with cell-free lacunas) (Figure 4C and 4D). Quantitative 418 analysis confirmed radiological findings in that a considerable amount of bone was formed. In 419 other words, bone area was significantly increased (p<0.05) specifically by 16.34 times and 420 2.16 times, compared to that observed in the defects that had remained empty or filled with BP 421 (specifically, $1.02 \pm 0.32 \text{ mm}^2 \text{ vs } 0.06 \pm 0.05 \text{ mm}^2 \text{ and } 0.47 \pm 0.5 \text{ mm}^2 \text{ respectively}$) (Figure 422 423 4E). In the case of the 6mm-diameter-PDBM-filled defects, a newlyformed bone was observed throughout the filled defects. The newly formed bone was either surrounding or bridging the 424 particles from the edge to the central area of the defect, while it was mainly located at the 425 426 periphery of the empty and the BP-filled defects (Figure 5A, 5B and 5C). Lacuna containing osteocytelike and some lining cells, as well as blood vessels and bone marrow were observed 427 428 in the newly formed bone (Figure 5D). The area of the newly formed bone was significantly (p<0.05) greater (by about 1.6 times and 2.58 times) in the defects filled with the PDBM paste 429 than those in the defects left empty or filled with BP (specifically, $1.96 \pm 0.81 \text{ mm}^2 \text{ vs } 1.24 \pm$ 430 0.75 mm^2 and $0.76 \pm 0.52 \text{ mm}^2$ respectively) (Figure 5E). In the case of the 4-mm-diameter 431 defects, the new bone formed in the empty defects (located away from the flap incision) had 432 almost filled entirely these defects (Figure 6A, 6B and. 6C). Quantitative analysis showed that 433 the amount of newly formed bone was similar in the empty, BP and PDBM-paste-filled 434 435 defects (Figure 6D). None of the defects exhibited inflammation or foreign body reaction.

436 **3.5.** Expression of selected inflammation-, angiogenesis- and bone-related genes

To determine whether and how PDBM affects the early stages of intramembranous boneregeneration, the expression of selected genes in 8-mm-diameter-PDBM-filled defects was

439 compared to those expressed in empty same-diameter ones at 3, 7, and 14 days after440 implantation.

441 Gene expression of inflammatory markers: The time course of TNF α , IL-1 β , IL-6, and IL-8 442 mRNA expression in both empty- and PDBM-filled defects increased from D3 to D7 exhibited a peak at D7 and decreased thereafter (for up to 14 days) (Figure 7A, B). Compared to the 443 respective results obtained from the empty defects, the PDBM-filled ones exhibited significant 444 445 upregulated expression (by 2.5 and 6.8 folds; p=0.003 and p=0.01, respectively) of the TNFa gene at D3 and D7 (Figure 7A). IL-6 and IL-8 genes were also upregulated (by 4.7 and 4 446 folds; p= 0.046 and 0.036, respectively) only at D3 post-surgery (Figure 7B). On the contrary, 447 448 IL-6 expression was significantly down-regulated at D7 (p= 0.02; Figure 7B). Non-significant 449 difference was observed in the expression level of IL-1 β gene in both groups tested; that is, the 450 expression was similar at all time-points checked (Figure 7A).

451 Gene expression of angiogenesis markers: Expression of angiogenesis markers showed a similar temporal trend to that of inflammatory markers in both empty and PDBM-filled defects 452 453 (Figure 7C, D). Expression of VEGF, ANG, CDH5, PECAM1, and VWF genes exhibited a 454 peak level at D7 post-surgery. Moreover, the expression of all aforementioned genes was 455 increased from D3 to D7 and decreased thereafter. Compared to the empty defects, the expression levels of VEGF and VWF in the PDBM-filled defects were significantly increased 456 at D3 (p=0.019 and p=0.014, respectively; Figure 7D). Expression of the ANG gene increased 457 at D7 (p=0.036), while that of CDH5 was downregulated at D14 (p= 0.007; Figure7C). 458 459 Moreover, the expression levels of all angiogenesis markers selected for the empty and PDBM-filled defects were similar for all other time-points tested. 460

461 Expression of genes pertinent to bone formation and remodeling: RUNX2, MMP13,
462 RANKL, and SPARC genes were upregulated in the empty defects, from D3 to D7 post463 surgery (Figure 8B, C). The presence of PDBM affected these outcomes. Compared to the

results obtained from the empty defects, expression of the ALP, BGLAP, SP7, and RUNX2 464 465 genes in the PDBM-filled defects was significantly higher at D3 (p= 0.004, 0.02, 0.015, and 0.008, respectively; Figure 8A and B). From D3 to D7, only the expression of ALP, BGLAP, 466 467 SP7, RUNX2, COL1A1, and RANKL genes was decreased (Figure 8A, B, and C); while the expression of other genes tested was similar during those days. From D7 to D14, only the 468 expression of RANKL gene was significantly increased (p= 0.001; Figure 8C). The presence 469 470 of PDBM in the defects differently affected the expression of aforementioned genes over time. Specifically, the expression of the genes ALP (D3), RUNX2 (D3), BGLAP (D3), SP7 (D3), 471 and RANKL (D14) was significantly up-regulated (p= 0.004, 0.02, 0.015, and 0.016, 472 473 respectively) by the presence of PDBM in the calvarium defects tested. In contrast, the expression of ALP (D7 and D14), BGLAP (D14), SP7 (D14), COL1A1(D7), OPG (D7), and 474 SPARC (D7) was significantly down-regulated (p= 0.04, 0.03, 0.012, 0.016, 0.013, 0.011 and 475 476 0.001, respectively; Figure 8A, B, and C).

477 **4. DISCUSSION**

Allogenic demineralized bone matrix (DBM) is regarded as a viable alternative option for 478 autografts ([5,3]. Its use is increasing and different formulations are constantly 479 emerging; however, at the present time, conditions under which DBM exhibits optimal 480 osteoforming activity remain elusive. The present study investigated for the first to our 481 knowledge the *in vivo* response of a new formulation of allogenic partially DBM (PDBM). It 482 483 was prepared from cancelous bone of femoral heads after decellularision, delipidation, and demineralizion in HCl, as well as autoclaving at 121°C. It consisted of partially demineralized 484 485 bone particles (PDBP), in a collagen-rich gelatin, formed by the organic bone phase without 486 added carriers. The biological performance of PDBM paste was studied in healing the bone defect in the rat calvarium model, in critical- and subcritical-size calvarial defects, in 487 488 comparison to that of the BP before its partial demineralization, which was used as a non-

demineralized and non-cohesive bone allograft reference. Results obtained showed that the new PDBM paste had an enchanced clinical use (ready-to-use, easy-to-handle, moldable, and cohesive), influenced the early critical events involved in bone regeneration, and exhibited efficient bone forming capacity in critical-size calvarial defects.

493

In contrast to BP, PDBM paste promoted bone healing in 6- and 8- mm-diameter calvarial 494 495 bone defects, both considered critical-sized [21,22]. As expected, the extent of new bone formation was decreased by increasing the size of the defect. However, PDBM paste presence 496 showed to be crucial for the repair of the 8-mm defects, as the amount of newly formed bone 497 498 in defects filled with PDBM was increased by about 16.5 folds compared to that of defects left empty at 8 weeks post-implantation. Bone healing was accelerated in 6-mm defects left empty, 499 500 and after PDBM addition the new bone formation augmented only 1.6 folds. While, in the 4-501 mm defects, the closure was observed regardless of the PDBM presence, showing that the use 502 of PDBM was not clinically effective in regenerating small defects. It is interesting to note that 503 no new bone formation in contact to or around the BP was observed regardeless of the size of 504 the bone defect. Moreover, in the critical-size PDBM-filled defects, the bone formation was enhanced as the radiopacity volume was significantly increased (p<0.05) already at the 2nd 505 week post-surgery, suggesting that PDBM may be also clinically effective in shortening the 506 time required for bone healing after surgery. Some studies have investigated the potential of 507 allogenic DBM in the same animal model and reported contradictory results. For instance, in 508 the 8-mm-diameter defects, DBM showed significant bone-forming capacity [18,8,10] while 509 510 others showed limited capability [27-29]. Direct comparison between the results of this study and the aforementioned published reports is thus not possible due to differences in the DBM 511 512 formulations, as well as the outcome measures.

The bone-forming potential of PDBM paste may be attributed to several factors including 513 514 enhanced clinical use. It displays improved surgical handling properties, adaptation to the uneven walls of the bone defects and cohesive between the particles properties without 515 516 drawbacks of added carriers. Paste form was obtained entirely from bone and showed a significant bone-forming advantage over human BP. Carriers (e.g., hyaluronic acid, 517 carboxymethylcellulose, glycerol, calcium sulfate, gelatin, etc.) used to turn DBM powder to 518 519 paste or putty forms [30,3] have been reported to compromise DBM clinical performance by decreasing the amount of the active DBM components [16,14] and/or by adverse effects such 520 as inflammation [31,32]. 521

In histology, the PDBM paste showed typical osteoconductive phenomena, including newly-522 523 formed bone at the defect edges and around the PDBM remnants (Figure 5C), probably due to both the partially demineralized bone particles and the collagen-rich gelatin.. DBM 524 osteoconductivity has been reported as the primary mechanism for supporting the DBM-525 526 associated bone formation [5,10], and gelatin derived from the collagen hydrolysis has been shown to be highly biocompatible and biodegradable [33] and plays a role in promoting cell 527 adhesion. Moreover, PDBM has been displayed better applicability than un-demineralized or 528 full DBM [19], and in contrast to full DBM, PDBM particles could act in a more bone-like 529 530 manner, providing immediate structural support to unstable osseous defects.

Bone forming capacity of DBM is also attributed to its osteoinductivity [5,34]. In the present study, the bone formation in the center of the PDBM-filled critical-sized defects could suggest a slight osteoinductive potential though further confirmatory evaluation with heterotopic implantation is required. Moreover, in the PDBM-filled defects, the expression of RUNX2, ALP, SP7, and BGLAP genes was upregulated 3 days after surgery. These genes are closely related to osteogenesis [35,36] and their upregulated expression under the effect of PDBM in the bone defect could signify the recruitment and/or enhanced differentiation of

osteoprogenitor cells. However, osteoinduction implication in the cellular behavior is unlikely
as PDBM paste was obtained with autoclaving the PDBP, a process that denaturates growth
factors, including BMPs, which are released during demineralization and therefore abolishes
their "osteoinduction" properties.

Indeed, autoclaving is a key and puzzling point for the mechanisms underlying the 542 osteoformation capacity of the PDBM paste observed in the present study. Autoclaved 543 autografts or allografts have been used to reconstruct bone with interesting results [37,38] 544 545 while it has been reported that in addition to the denaturation of bone organic matrix, autoclaving also alters its mechanical and structural properties [39,40]. Consequently, in the 546 present study autoclaving the PDBP, in addition to transforming the outer demineralized 547 organic phase in a collagen-rich gelatin probably modifies the structural and biomechanical 548 properties of the mineral part preserved in the core, thereby influencing the cell behavior in a 549 multifacet manner. For instance, it has been reported that pepsin-digested and solubilized 550 551 DBM hydrogel allows osteoprogenitors proliferation [41] and denaturated collagen promotes fibroblast survival [42] while partially demineralized displays better osteoprogenitor adhesion 552 and proliferation than those completely demineralized [19]. It is logical therefore to consider 553 554 that in the osteoformation capacity of the PDBM is involved an overall effect of the material, 555 paste structure, mechanical properties, and constitutive molecules. Further comparison of the potential of PDBM paste with those of the PDBP before autoclaving and fully DBP in vivo 556 557 and the comparison of the osteoprogenitor behavior towards such subsitutes is necessary to decipher umechanisms involved in the osteoconduction/ osteoinduction process. 558

559 Besides the osteogenesis -related genes, another main finding of the present study that pointed 560 out the PDBM influence in the early critical events involved in bone regeneration was that 561 PDBM differently modulated the expression of genes pertinent to inflammation and 562 angiogenesis at days 3 and 7 post-surgery. Proinflammatory cytokines such as TNFα, IL-1, IL-

6, and IL-8, which mainly contribute to the initiation of the healing process by recruiting 563 564 macrophages and osteoprogenitor cells from their local niches [43-45], were highly expressed in empty-left defects, reflecting inflammation during the early wound healing [46]. In the 565 566 PDBM-filled defects, the overall increase of the aforementioned gene expression levels clearly indicated that the PDBM promoted immuno-inflammatory mechanisms at least at gene level 567 568 and might be involved in the early recruitment of mesenchymal stem cells and osteoprogenitor 569 cells. Moreover, we observed that the angiogenesis-related genes exhibited a temporal trend similar to that of inflammation, that is, a trend towards higher expression at D7 and a 570 reduction at D14, which corresponds with the gradual process of maturation from the 571 572 granulation tissue to woven bone formation taking place between days 7 and 14 [46]. PDBM significantly upregulated the expression level of VEGF and VWF at D3 and that of ANG at 573 D7. Above all, VEGF is a signaling protein that is induced during the inflammation phase 574 575 within the surrounding bone cells or recruited inflammatory cells [47,48], initiates macrophage-related angiogenic responses [49], and is a crucial factor in angiogenesis-576 577 osteogenesis coupling during intramembranous ossification-mediated bone healing [50].

The present study showed for the first time the PDBM–associated modifications of the transcriptional profile pertinent to bone repair ; however, it suffers some limitations. Firstly, the gene expression profile has to be associated with histology and immunohistochemistry to further understand the PDBM impact on the early healing. Secondly, the harvested tissue comprised various cell types, making difficult to localize the source of the gene expression within the defects. Lastly, the identification of genes in later time points should also be analyzed.

585 **5. CONCLUSION**

Results of the present study indicated the characterization and the biological performance of a
new PDBM paste. PDBM consists of PDBP in a collagen-rich gelatin, formed by the organic

bone phase without added carriers. This formulation included the preparation of the cancelous 588 589 bone from femoral head after decellularision, delipidation, and demineralization in HCl, as well as autoclaving at 121°C, a process that ensures both the sterilization and transformation 590 of the outer organic phase of the PDBP to gelatin. It exhibits many advantages for the 591 clinicians, that is providing a ready-to-use, easy-to-handle, moldable, and cohesive paste, 592 which can be packed into bone defects and resists against irrigation and bleeding during 593 594 surgery. Implanted in critical-size calvarial defects, it also exhibits a bone-forming capacity in contrast to BP which before demineralization failed to show any new bone formation capacity 595 in both critical- and subcritical-size calvarial defects. The comparison of the transcriptional 596 597 profile of genes in 8-mm-diameter-PDBM-filled defects to that of genes in empty defects showed that PDBM deeply influences the early critical events involved in bone regeneration. 598 The PDBM efficient bone formation capacity makes it an attractive graft option for treating 599 600 the defects in periodontal and maxillofacial areas.

601

602

603 Acknowledgments

We gratefully acknowledge the help of Prof. Rena Bizios for critically review of the paper. We also thank Nathanael Larochette and Hanane El-Hafci for their technical support.

606 Formatting of funding sources

This study was supported by Campus France, and "Fondation des Gueules Cassées" [N° 53,
2018].

Author contributions: AMD : design, data research, analysis, and interpretation and
manuscript writing; MB and HP : data research, analysis and interpretation and critically read
the manuscript; SR, BM and EP: data research, analysis, and interpretation regarding material

612	characterization; RB: provided bone substitutes used; HMB: critically read the manuscript;					
613	FA: conception, design, data analysis and interpretation and manuscript writing/ editing.					
614	Confli	ct of interest:				
615	AMD, HP, HMB, FA declare that they have no conflicts of interest					
616	SR wo	R work at c and d				
617						
618						
619						
620	REFE	RENCES				
621	[1]	V. Campana, G. Milano, E. Pagano, M. Barba, C. Cicione, G. Salonna, W. Lattanzi, G.				
622		Logroscino, Bone substitutes in orthopaedic surgery: from basic science to clinical				
623		practice, Journal of Materials Science: Materials in Medicine 25 (2014) 2445-61. doi:				
624		10.1007/s10856-014-5240-2.				
625	[2]	W. Wang, K.W.K. Yeung, Bone grafts and biomaterials substitutes for bone defect				
626		repair: A review, Bioactive Materials 2 (2017) 224-247. doi:				
627		10.1016/j.bioactmat.2017.05.007.				
628	[3]	H. Zhang, L. Yang, X.G. Yang, F. Wang, J.T. Feng, K.C. Hua, Q. Li, Y.C. Hu,				
629		Demineralized Bone Matrix Carriers and their Clinical Applications: An Overview,				
630		Orthopaedic Surgery 11 (2019) 725-737. doi: 10.1111/os.12509.				
631	[4]	P. Baldwin, L.J Deborah, D.A Auston, M.S. Hassan, R.S. Yoon, K.J. Kenneth.				
632		Autograft, Allograft, and Bone Graft Substitutes: Clinical Evidence and Indications for				
633		Use in the Setting of Orthopaedic Trauma Surgery, Journal of Orthopaedic Trauma 4				
634		(2019) 203-213. doi: 10.1097/BOT.00000000001420.				

- E. Gruskin, B.A. Doll, F.W. Futrell, J.P. Schmitz, J.O. Hollinger, Demineralized bone
 matrix in bone repair: history and use, Advanced Drug Delivery Reviews 64 (2012)
 1063-77. doi: 10.1016/j.addr.2012.06.008.
- [6] M.G. Gonzaga, B.G. Dos Santos Kotake, F.A.T. de Figueiredo, S. Feldman, E.
 Ervolino, M.C.G. Dos Santos, J.P.M. Issa, Effectiveness of rhBMP-2 association to
 autogenous, allogeneic, and heterologous bone grafts, Microscopy Research and
 Technique 82 (2019) 689-695. doi: 10.1002/jemt.23215.
- [7] N. Bhamb, L.E.A. Kanim, S. Drapeau, S. Mohan, E. Vasquez, D. Shimko, W.
 McKAY, H.W. Bae, Comparative Efficacy of Commonly Available Human Bone
 Graft Substitutes as Tested for Posterolateral Fusion in an Athymic Rat Model,
 International Journal of Spine Surgery 13 (2019) 437-458. doi: 10.14444/6059.
- [8] N. Mokbel, C. Bou Serhal, G. Matni, N. Naaman, Healing patterns of critical size bony
 defects in rat following bone graft, Journal of Oral and Maxillofacial Surgery, 12
 (2008) 73-8. doi: 10.1007/s10006-008-0107-7.
- [9] C.I.A. Van Houdt, DA. Cardoso, B.A.J.A. van Oirschot, D.J.O. Ulrich, J.A. Jansen,
 S.C.G. Leeuwenburgh, J.J.J.P. van den Beucken, Porous titanium scaffolds with
 injectable hyaluronic acid-DBM gel for bone substitution in a rat critical-sized
 calvarial defect model, Journal of Tissue Engineering and Regenerative Medicine 11
 (2017) 2537-2548. doi: 10.1002/term.2151.
- [10] A. Sindel, Ö. Dereci, H.S. Toru, S. Tozoğlu, Histomorphometric Comparison of Bone
 Regeneration in Critical-Sized Bone Defects Using Demineralized Bone Matrix,
 Platelet-Rich Fibrin, and Hyaluronic Acid as Bone Substitutes, The Journal of
 craniofacial surgery 28 (2017) 1865-1868. doi: 10.1097/SCS.00000000003588.
- [11] C.A. Serrano Méndez, N.P. Lang, M. Caneva, G. Ramírez Lemus, G. Mora Solano, D.
 Botticelli, Comparison of allografts and xenografts used for alveolar ridge

- preservation. A clinical and histomorphometric RCT in humans, Clinical Implant
 Dentistry and Related Research 19 (2017) 608-615. doi: 10.1111/cid.12490.
- [12] Ö. Solakoglu, W. Götz, G. Heydecke, H. Schwarzenbach, Histological and
 immunohistochemical comparison of two different allogeneic bone grafting materials
 for alveolar ridge reconstruction: A prospective randomized trial in humans, Clinical
 Implant Dentistry and Related Research 21 (2019) 1002-1016. doi: 10.1111/cid.12824.
- [13] A. Patel, H. Greenwell, M. Hill, B. Shumway, A. Radmall, Ridge Augmentation
 Comparing an Allograft Plus Autogenous Bone Chips to an Osteoinductive
 Demineralized Bone Matrix: A Clinical and Histologic Study in Humans, Implant
 Dentistry 28 (2019) 613-620. doi: 10.1097/ID.0000000000025.
- [14] N. Russell, W.R. Walsh, V. Lovric, P. Kim, J.H. Chen, M.J. Larson, F. Vizesi, In-vivo
 Performance of Seven Commercially Available Demineralized Bone Matrix Fiber and
 Putty Products in a Rat Posterolateral Fusion Model, Frontiers in Surgery (2020) 7:10.
 doi: 10.3389/fsurg.2020.00010.
- [15] S.D. Ferreira, W.S. Dernell, B.E. Powers, R.A. Schochet, C.A. Kuntz, S.J. Withrow,
 R.M. Wilkins, Effect of gas-plasma sterilization on the osteoinductive capacity of
 demineralized bone matrix, Clinical Orthopaedics and Related Research 388 (2001)
 233-9. doi: 10.1097/00003086-200107000-00032.
- [16] K.J. Lee, J.G. Roper, J.C. Wang, Demineralized bone matrix and spinal arthrodesis,
 The Spine Journal: official journal of the North American Spine Society 5 (2005)
 217S-223S. doi: 10.1016/j.spinee.2005.02.006.
- [17] S.T. Moore, J.M. Katz, R.M. Zhukauskas, R.M. Hernandez, C.S. Lewis, P.R.
 Supronowicz, E. Gill, S.M. Grover, N.S. Long, R.R. Cobb, Osteoconductivity and
 osteoinductivity of Puros (R) DBM putty, Journal of Biomaterials Applications 26
 (2011) 151-71. doi: 10.1177/0885328210366061.

- [18] J.W. Turonis, J.C. 3rd. McPherson, M.F. Cuenin, S.D. Hokett, M.E. Peacock, M.
 Sharawy, The effect of residual calcium in decalcified freeze-dried bone allograft in a
 critical-sized defect in the Rattus norvegicus calvarium, The Journal of oral
 implantology 32 (2006) 55-62. doi: 10.1563/780.1.
- [19] S. Liu, Y. Wang, J. Wang, P. Qiu, S. Wang, Y. Shi, M. Li, P. Chen, X. Lin, X. Fang, A
 cancellous bone matrix system with specific mineralisation degrees for mesenchymal
 stem cell differentiation and bone regeneration, Biomaterials Science 6 (2019) 24522467. doi: 10.1039/c8bm01657g.
- [20] P.P. Spicer, J.D. Kretlow, S. Young, J.A. Jansen, F.K. Kasper, A.G. Mikos, Evaluation
 of bone regeneration using the rat critical size calvarial defect, Nature Protocols 7
 (2012) 1918-29. doi: 10.1038/nprot.2012.113.
- [21] A. Vajgel, N. Mardas, B.C. Farias, A. Petrie, R. Cimões, N. Donos, A systematic
 review on the critical size defect model, Clinical Oral Implants Research 25 (2014)
 879-93. doi: 10.1111/clr.12194.
- [22] P.S. Gomes, M.H. Fernandes, Rodent models in bone-related research: the relevance of
 calvarial defects in the assessment of bone regeneration strategies, Laboratory Animals
 45 (2011) 14-24. doi: 10.1258/la.2010.010085.
- [23] S. Giraudier, D. Hellio, M. Djabourov, V. Larreta-Garde, Influence of weak and
 covalent bonds on formation and hydrolysis of gelatin networks, Biomacromolecules,
 5 (2004) 1662-6. doi: 10.1021/bm049670d.
- M. Bensidhoum, A. Chapel, S. Francois, C. Demarquay, C. Mazurier, L. Fouillard, S.
 Bouchet, J.M. Bertho, P. Gourmelon, J. Aigueperse, P. Charbord, N.C. Gorin, D.
 Thierry, M. Lopez, Homing of in vitro expanded Stro-1- or Stro-1+ human
 mesenchymal stem cells into the NOD/SCID mouse and their role in supporting human
 CD34 cell engraftment, Blood 103 (2004) 3313-9. doi: 10.1182/blood-2003-04-1121.

- [25] K. Vandamme, X. Holy, M. Bensidhoum, M. Deschepper, D. Logeart-Avramoglou, I.
 Naert, J. Duyck, H. Petite, Impaired osteoblastogenesis potential of progenitor cells in
 skeletal unloading is associated with alterations in angiogenic and energy metabolism
 profile, Bio-medical Materials and Engineering 22 (2012) 219-26. doi: 10.3233/BME2012-0711.
- [26] P.M. Crapo, T.W. Gilbert, SF. Badylak, An overview of tissue and whole organ
 decellularization processes, Biomaterials 32 (2011) 3233-43. doi:
 10.1016/j.biomaterials.2011.01.057.
- [27] B.W. Stancoven, J. Lee, D.R. Dixon, J.C. 3rd. McPherson, F.C. Bisch, U.M. Wikesjö,
 C. Susin, Effect of bone morphogenetic protein-2, demineralized bone matrix and
 systemic parathyroid hormone (1-34) on local bone formation in a rat calvaria criticalsize defect model, Journal of Periodontal Research 48 (2013) 243-51. doi:
 10.1111/jre.12001.
- [28] H.P. Kim, Y.H. Ji, S.C. Rhee, E.S. Dhong, S.H. Park, E.S. Yoon, Enhancement of
 bone regeneration using osteogenic-induced adipose-derived stem cells combined with
 demineralized bone matrix in a rat critically-sized calvarial defect model, Current Stem
 Cell Research & Therapy 7 (2012) 165-72. doi: 10.2174/157488812799859847.
- [29] G. Intini, S. Andreana, R.J. Buhite, L.A. Bobek, A comparative analysis of bone
 formation induced by human demineralized freeze-dried bone and enamel matrix
 derivative in rat calvaria critical-size bone defects, Journal of Periodontology 79
 (2008) 1217-24. doi: 10.1902/jop.2008.070435.
- [30] J.A. Shehadi, S.M. Elzein, Review of commercially available demineralized bone
 matrix products for spinal fusions: A selection paradigm, Surgical Neurology
 International 8 (2017) 203. doi: 10.4103/sni.sni_155_17.

- [31] M.P. Bostrom, X. Yang, M. Kennan, H. Sandhu, E. Dicarlo, J.M. Lane, An unexpected
 outcome during testing of commercially available demineralized bone graft materials:
 how safe are the nonallograft components? Spine (Phila Pa 1976) 26 (2001) 1425-8.
 doi: 10.1097/00007632-200107010-00007.
- [32] D.C. Markel, S.T. Guthrie, B. Wu, Z. Song, P.H. Wooley, Characterization of the
 inflammatory response to four commercial bone graft substitutes using a murine
 biocompatibility model, Journal of Inflammation Research 5 (2012) 13-8. doi:
 10.2147/JIR.S21411.
- [33] M. Santoro, A.M. Tatara, A.G. Mikos, Gelatin carriers for drug and cell delivery in
 tissue engineering, Journal of Controlled Release 190 (2014) 210-8. doi:
 10.1016/j.jconrel.2014.04.014.
- T. Al Kayal, D. Panetta, B. Canciani, P. Losi, M. Tripodi, S. Burchielli, P. Ottoni, P.A.
 Salvadori, G. Soldani, Evaluation of the effect of a gamma irradiated DBM-pluronic
 F127 composite on bone regeneration in Wistar rat, PLOS One 10 (2015) e0125110.
 doi: 10.1371/journal.pone.0125110.
- [35] L. Wang, Z.Y. Li, Y.P. Wang, Z.H. Wu, B. Yu, Dynamic Expression Profiles of
 Marker Genes in Osteogenic Differentiation of Human Bone Marrow-derived
 Mesenchymal Stem Cells, Chinese Medical Sciences Journal 30 (2015) 108-13. doi:
 10.1016/s1001-9294(15)30021-3.
- [36] J. Freitas, S.G. Santos, R.M. Gonçalves, J.H. Teixeira, M.A. Barbosa, M.I. Almeida,
 Genetically Engineered-MSC Therapies for Non-unions, Delayed Unions and Criticalsize Bone Defects, International Journal of Molecular Sciences 20 (2019) 3430. doi:
 10.3390/ijms20143430.

- 757 [37] T. Inokuchi, H. Ninomiya, R. Hironaka, S. Yoshida, M. Araki, K. Sano, Studies on
 758 heat treatment for immediate reimplantation of resected bone, Journal of Cranio759 Maxillo-Facial Surgery 19 (1991) 31–39. doi: 10.1016/s1010-5182(05)80269-0.
- [38] S. Menon, K. Banu, R. Veena, V. Srihari, M.E. Sham, M. Vinay, The Recycling of
 Autoclaved Autografts in Mandibular Reconstruction: Case Report and Review of
 Literature, Journal of Maxillofacial and Oral Surgery 14 (2015) 308-312. doi:
 10.1007/s12663-013-0508-5.
- [39] K.K. Hallfeldt, H. Stützle, M. Puhlmann, S. Kessler, L. Schweiberer, Sterilization of
 partially demineralized bone matrix: the effects of different sterilization techniques on
 osteogenetic properties, The Journal of Surgical Research 5 (1995) 614-620. doi:
 10.1006/jsre.1995.1213.
- [40] G.F. Draenert, M. Delius, The mechanically stable steam sterilization of bone grafts,
 Biomaterials 8 (2007) 1531-8. doi:10.1016/j.biomaterials.2006.11.029.
- [41] M.J. Sawkins, W. Bowen, P. Dhadda, H. Markides, L.E. Sidney, A.J. Taylor, F.R.
 Rose, S.F. Badylak, K.M. Shakesheff, L.J. White, Hydrogels derived from
 demineralized and decellularized bone extracellular matrix, Acta Biomaterialia 8
 (2013) 7865–7873. doi: 10.1016/j.actbio.2013.04.029
- Y. Su, M. Li, X. Wang, Z. Wang, L. Yi, Denatured Collagen Could Increase the
 Autophagy Level and Inhibit Apoptosis of Fibroblasts to Help Cell Survival and
 Influence Wound Healing, the International Journal of Lower Extremity Wounds 10
 (2020). doi: 10.1177/1534734620925942.
- [43] D. Medhat, C.I. Rodríguez, A. Infante, Immunomodulatory Effects of MSCs in Bone
 Healing, International Journal of Molecular Sciences 20 (2019) 5467. doi:
 10.3390/ijms20215467.

- [44] A. Dorronsoro, I. Ferrin, J.M. Salcedo, E. Jakobsson, J. Fernández-Rueda, V. Lang, P.
 Sepulveda, K. Fechter, D. Pennington, C. Trigueros, Human mesenchymal stromal
 cells modulate T-cell responses through TNF-α-mediated activation of NF-κB,
 European Journal of Immunology 44 (2014) 480-8. doi: 10.1002/eji.201343668.
- [45] L.C. Gerstenfeld, T.J. Cho, T. Kon, T. Aizawa, J. Cruceta, B.D. Graves, T.A. Einhorn,
 Impaired intramembranous bone formation during bone repair in the absence of tumor
 necrosis factor-alpha signaling, Cells Tissues Organs 169 (2001) 285-94. doi:
 10.1159/000047893.
- [46] S. Ivanovski, S. Hamlet, M. Retzepi, I. Wall, N. Donos, Transcriptional profiling of
 "guided bone regeneration" in a critical-size calvarial defect, Clinical Oral Implants
 Research 22 (2011) 382-389. doi: 10.1111/j.1600-0501.2010.02104.x.
- [47] W. Zhang, C. Zhu, Y. Wu, D. Ye, S. Wang, D. Zou, X. Zhang, D.L. Kaplan, X. Jiang,
 VEGF and BMP-2 promote bone regeneration by facilitating bone marrow stem cell
 homing and differentiation, European Cells & Materials 27 (2014) 1-11, discussion
 11-2. doi: 10.22203/ecm.v027a01.
- [48] Y.B. Shaik-Dasthagirisaheb, G. Varvara, G. Murmura, A. Saggini, G. Potalivo, A.
 Caraffa, P. Antinolfi, S. Tete, D. Tripodi, F. Conti, E. Cianchetti, E. Toniato, M.
 Rosati, P. Conti, L. Speranza, A. Pantalone, R. Saggini, T.C. Theoharides, F. Pandolfi,
 Vascular endothelial growth factor (VEGF), mast cells and inflammation, International
 Journal of Immunopathology and Pharmacology 26 (2013) 327-35. doi:
 10.1177/039463201302600206.
- [49] E. Dohle, I. Bischoff, T. Böse, A. Marsano, A. Banfi, R.E. Unger, C.J. Kirkpatrick,
 Macrophage-mediated angiogenic activation of outgrowth endothelial cells in co
 culture with primary osteoblasts, European Cells & Materials 27 (2014) 149-64,
 discussion 164-5. doi: 10.22203/ecm.v027a12.

K. Hu, B.R. Olsen, The roles of vascular endothelial growth factor in bone repair and
regeneration, Bone 91 (2016) 30-8. doi: 10.1016/j.bone.2016.06.013.

TABLE

- **Table 1:** Specific optical rotation value of collagenic fraction extracted from PDBM compared
- 811 to previous values obtained from collagen coil and collagen helix

	Collagen coil at 40°C	Collagen Helix at 27°C	PDBM at 27°C (1.5mg/mL of collagen-
	(2mg/mL)	(2mg/mL)	like)
Specific optical rotation Deg.cm ³ .g ⁻¹ .dm ⁻¹	-274 ° +/- 1°	-800 ° +/- 4°	-340° +/- 2°

816 FIGURE LEGENDS

817 Figure 1: Material characterization

Representative light micrographs of the morphology of the PDBM (A) and the BP (D). Representative environmental scanning electron microscopy (eSEM) of the morphology of the PDBM (B-C) and the BP (E-F). Amount of residual DNA (G) in HFH, BP, and PDBM; significant differences are indicated by* (p<0.05) (compared to HFH) and # (p<0.05) (compared to PDBM). Fourier transform infrared spectrometry (FTIR) (H): absorption spectra of the mineral and the organic phases of BP and PDBM used in the present study. (I) Quantified "collagenic phase" extractible from BP, PDBP, and PDBM.

825

Figure 2. Micro-CT images of the bone healing process within 8-mm-diameter rat 826 calvarium defects during the 8 weeks post-surgery. The calvarium defects tested were 827 828 either left empty or filled with BP or PDBM paste and were scanned using micro-CT 829 immediately (D0) and 15, 30, 45, and 60 days post-surgery. (A) Representative 2D images 830 illustrating a significant increase (evidenced as radiopacity) in the PDBM paste-filled defects (A3) compared to the BP-filled defects (A2) and the defects left empty (A1). (B) Significant 831 (p < 0.01) greater radiopacity volume was present in the PDBM-filled defects compared to the 832 respective results obtained from the BP-filled defects and the defects left empty. Numerical 833 data are shown as means \pm SD of 6 samples per animal group. Significant differences are 834 indicated by * p < 0.05, and ** p < 0.01. 835

836

Figure 3. Micro-CT follow-up of bone healing within the 4-mm- and 6-mm-diameter rat calvarium defects during the 8 weeks post-surgery. The calvarium defects were either left empty or filled with BP or PDBM paste and were scanned immediately (D0) and 15, 30, 45, and 60 days post-surgery. (A) Representative 2D images illustrating new bone formation in both the 6-mm- and 4-mm-diameter defects left empty (A1) or filled with BP (A2) or PDBM paste (A3). (B) Radiopacity volume (evidenced as radiopacity) was significantly (p< 0.01) greater in the 6-mm PDBM paste-filled defects compared to pertinent results obtained from the BP-filled defects and the defects left empty. (C) Radiopacity volume was similar in the 4mm-diameter defects that were left empty or filled with the BP and the PDBM paste. Numerical data are shown as means \pm SD of 6 samples per animal group. Significant differences are indicated by * p< 0.05, and ** p< 0.01.

848

Figure 4. Histology and histomorphometric analyses of new bone formation in the 8-mm-849 diameter rat calvarium defects at the 8th week post-surgery. (A) and (B) New bone 850 formation (*) in the defects left empty and the BP-filled defects was located at the periphery of 851 the defect. (C) In the PDBM- filled defects, it was present between and around the PDBM 852 853 particles (p) and in the center of the defect. (D) Magnified light micrograph of the framed 854 section in Figure 4C illustrates new bone formation (*) in contact with PDBM particles (p), 855 osteoblasts (white arrow), and osteocyte lacunas (blue arrow). (E) The area of the new bone 856 formation in the defects filled with the PDBM paste was significantly higher (p < 0.001) than those obtained from the BP-filled defects and the defects left empty. Stains: Stevenel's blue 857 and Van Gieson picro fuschin were used for the visualization of cell nuclei and bone tissue, 858 859 respectively. Significant difference (p < 0.01) is indicated by **.

860

Figure 5. Histology and histomorphometric analyses of new bone formation in 6-mmdiameter rat calvarium defects at the 8th week post-surgery. (A) and (B) New bone formation (*) in the 6-mm-diameter defects left empty or filled with the BP was located at the edge and inside the defects. (C) Bone formation (*) in the defects filled with the PDBM paste was present between and around the PDBM paste particles (p) and in the center of the defects. 866 (D) Magnified light micrograph of the framed section in Figure 5C illustrates histology details 867 such as woven bone in contact with the residual PDBM particles. Osteocyte-like and some 868 lining cells, as well as blood vessels were observed in the bone marrow spaces. * = newly-869 formed bone; P = PDBM paste; MO = bone marrow; Dotted line = edge of the defect; Arrow 870 points to an osteocyte lacuna; Ob = osteoblast.(E) Quantitative analysis showed significantly a 871 wider area of new bone formation in the defects filled with PDBM compared to those that had 872 been left empty or filled with the BP. Significant difference (p< 0.05) is indicated by *.

873

Figure 6. Histology and histomorphometric analyses of new bone formation in 4-mmdiameter rat calvarium defects at the 8th week post-surgery. An important new bone formation (*) was observed in the 4-mm-diameter defects which had been left empty (A) or filled with BP (B). In the defects filled with PDBM paste (C), bone formation (*) was observed between and around the PDBM particles (p) and in the center of the defect. (D) The new bone formation was similar in the empty defects and in the BP- or PDBM paste-filled defects.

881

Figure 7. Time course of selected inflammation- and angiogenesis-related genes' 882 expression levels in the 8-mm-diameter bone defects on days 3, 7, and 14 post-surgery. 883 The defects had been left empty (white columns) or filled with PDBM (black columns). The 884 basis of comparison for the observed significant differences (p < 0.05) are the following lower 885 case letters: a = significant difference from pertinent results obtained for empty defect group; b 886 = significant difference compared to the results obtained from PDBM group; c = significant 887 difference compared to the results obtained for the same gene in the same group on D3; d =888 889 significant difference compared to the results obtained for the same gene in the same group on D14. TNF α = Tumor necrosis factor; IL-1 β = Interleukin 1 β ; IL-6 = Interleukin 6; IL-8 = 890

Interleukin 8; VEGF = Vascular endothelial growth factor; ANG = Angiogenin; CDH5 =
Cadherin 5; PECAM1 = Platelet endothelial cell adhesion molecule; VWF= Von Willebrand
factor.

Figure 8: Time course of expression of selected genes related to bone formation and 894 remodeling in the 8-mm-diameter bone defects on days 3, 7, and 14 post-surgery. The 895 defects had been either left empty (white columns) or filled with PDBM (black columns). 896 Statistically significant differences (p < 0.05) are indicated by the following lower case letters: 897 a = significant difference from pertinent results obtained for empty defect group; b =898 significant difference compared to the results obtained from PDBM group; c = significant 899 900 difference compared to the results obtained for the same gene in the same group on D3; d =significant difference compared to the results obtained for the same gene in the same group on 901 D14. ALP = Alkaline phosphatase; RUNX2 = Runt-related transcription factor 2; COL1A1 = 902 903 alpha-1 type I Collagen; BGLAP (Osteocalcin) = Bone gamma-carboxyglutamate protein; SP7 904 = Transcription factor Sp7 or Osterix (Osx); MMP13 = Matrix metalloproteinase 13; OPG = 905 Osteoprotegerin; RANKL = Receptor activator of nuclear factor kappa-B ligand; SPARC 906 (Osteonectin) = Secreted protein acidic and rich in cysteine.

907

Table 1: specific optical rotation value of collagenic fraction extracted from PDBM compared to previously values observed from collagen coil and collagen helix

	Collagen coil at 40°C	Collagen Helix at 27°C	PDBM at 27°C
	(2mg/ml)	(2mg/ml)	(1,5mg/ml of collagen-like)
Specific optical rotation Deg.cm ³ .g ⁻¹ .dm ⁻¹	-274° +/- 1°	-800° +/- 4°	-340° +/- 2°

Figure 1. Material characterization

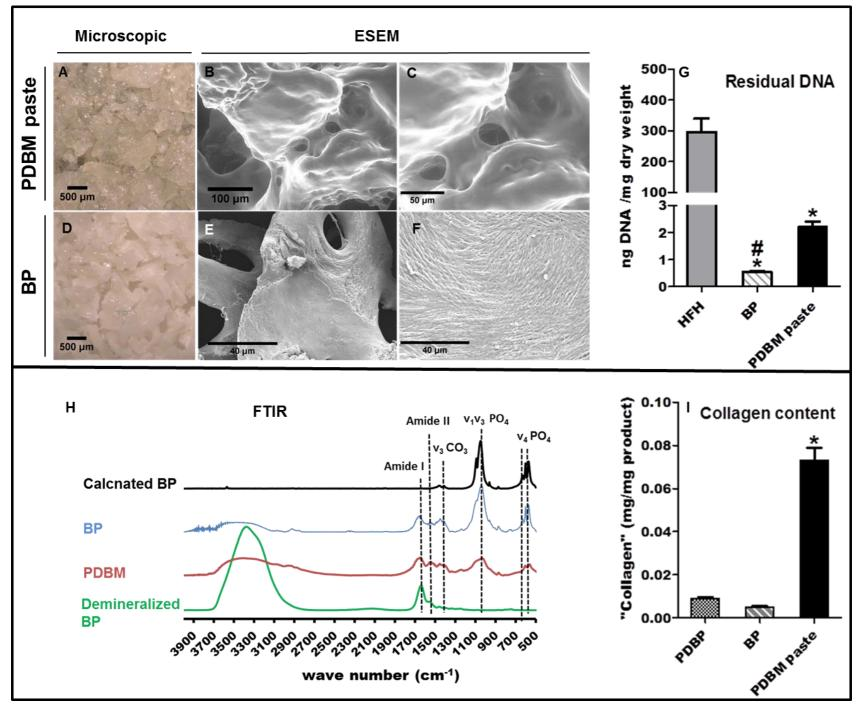

Figure 2. Micro-CT images of the bone repair process within 8-mm-diameter rat calvarium defects during 8 weeks post-surgery.

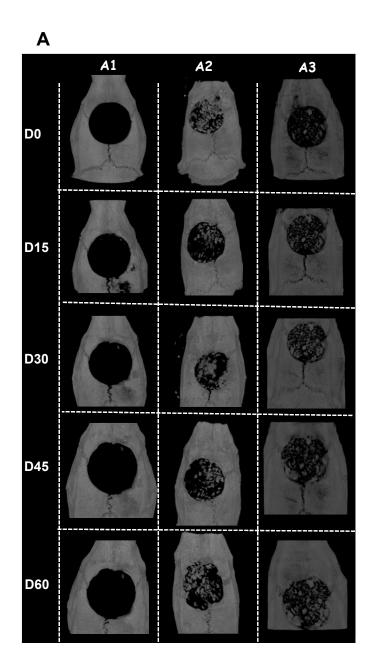

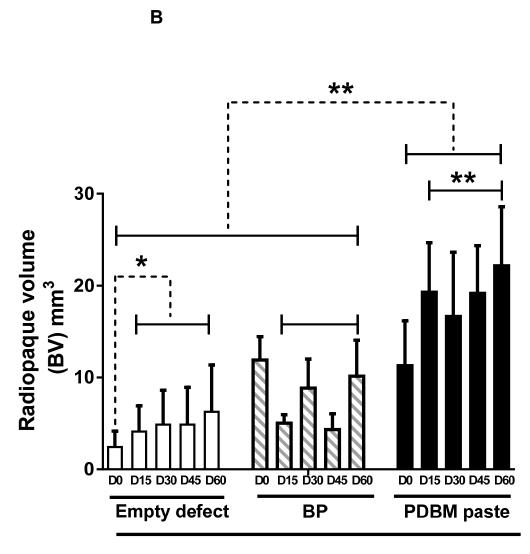

8 mm diameter defect

Figure 3. Micro-CT follow-up of bone repair within the 4-mm- and 6-mm-diameter rat calvarium defects during 8 weeks post surgery.

Α

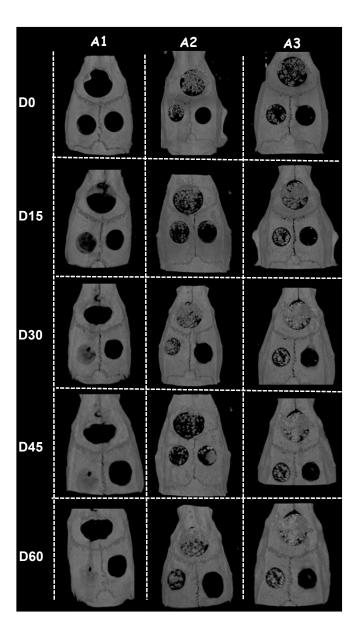

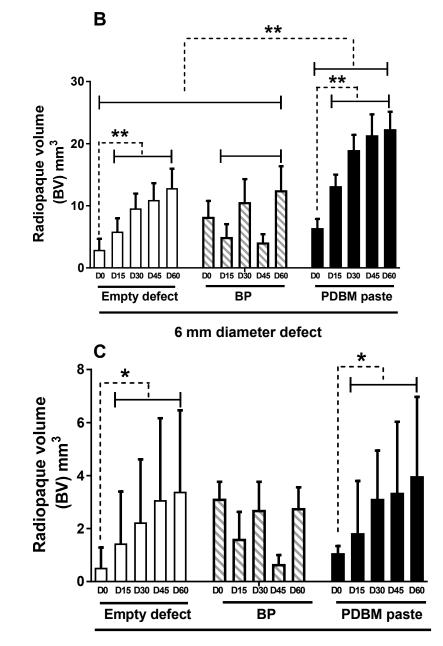

4 mm diameter defect

Figure 4. Histology and histomorphometrical analysis of new-bone formation in the 8-mm-diameter rat calvarium defects at the 8th weeks post-surgery.

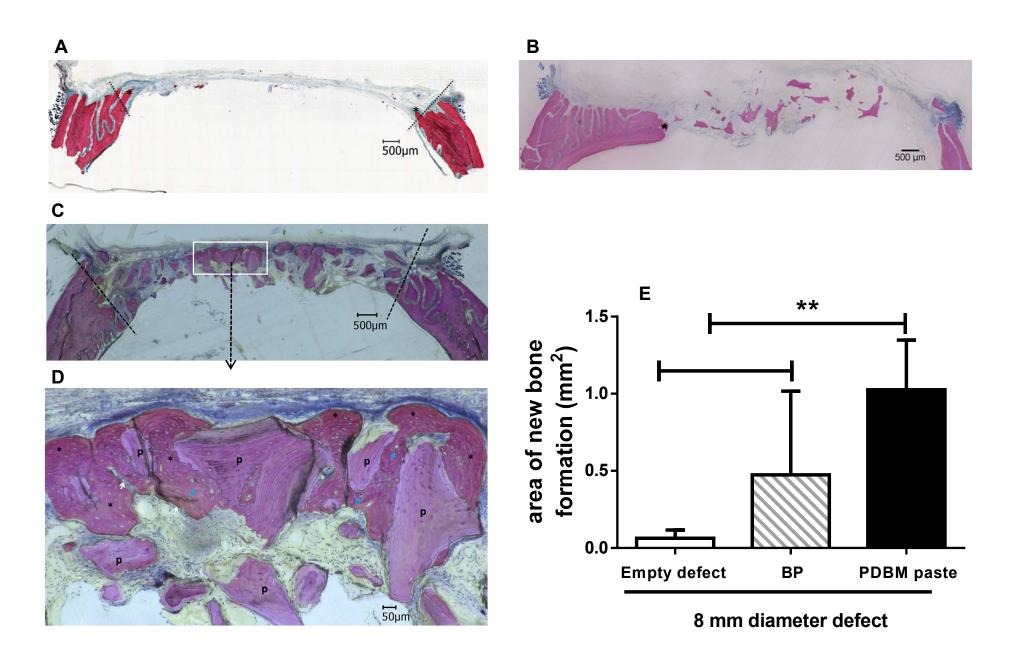

Figure 5. Histology and histomorphometrical analyses of new-bone formation in 6-mm-diameter rat calvarium defects at the 8th week post-surgery.

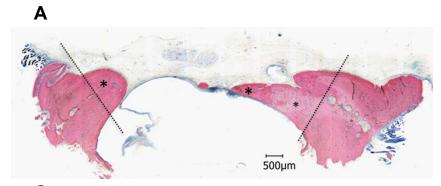



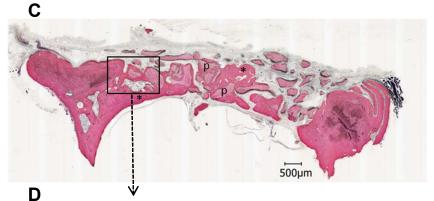

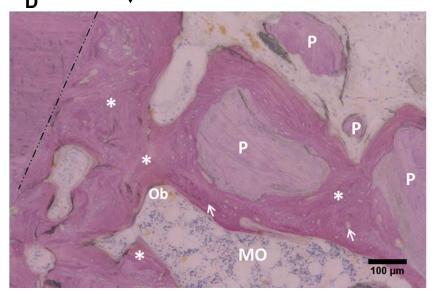

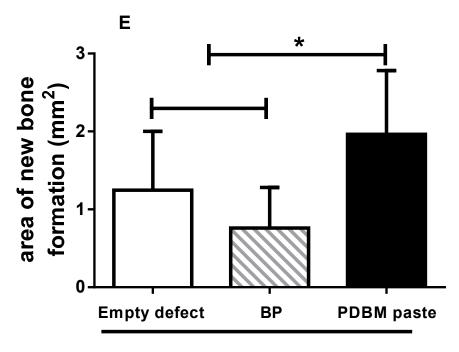

6 mm diameter defect

Figure 6. Histology and histomorphometrical analyses of new bone formation in 4-mm-diameter rat calvarium defects at the 8th week post-surgery.

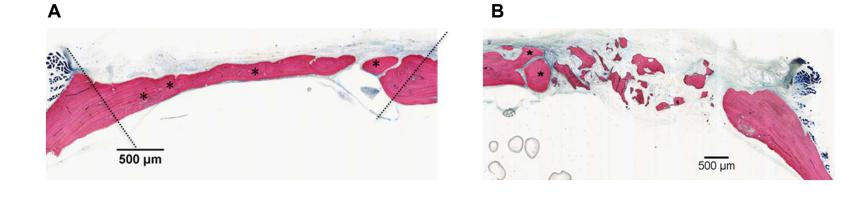

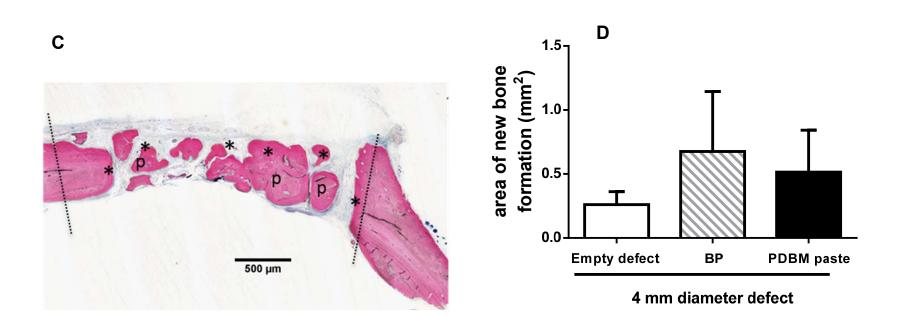

Figure 7: Gene expression analysis of pro-inflammatory and angiogenesis markers in the 8-mm diameter bone defects after 3, 7 and 14 days of healing.

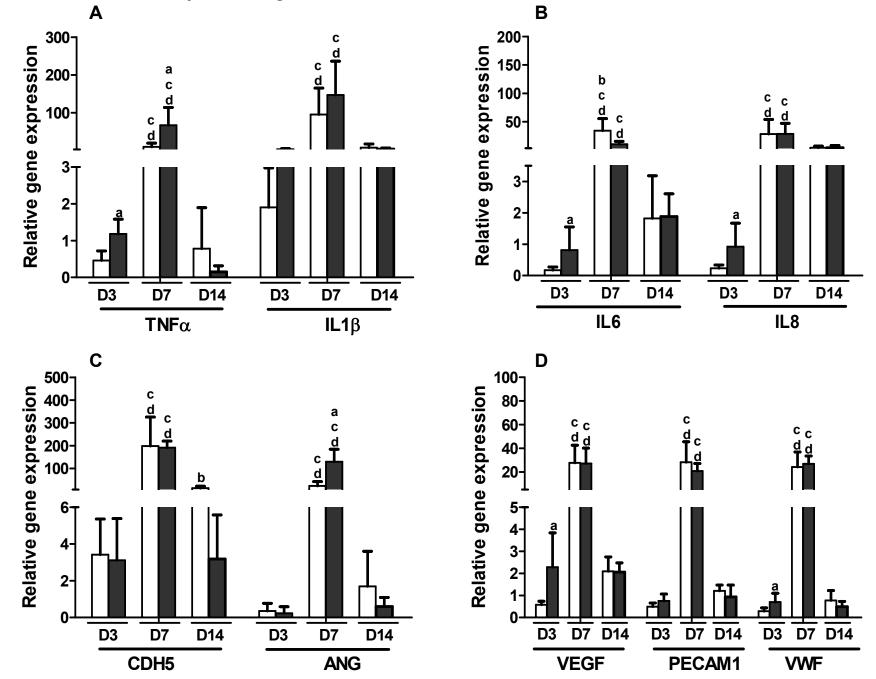

Figure 8: Gene expression analysis of bone formation and bone resorption markers, in the 8-mm diameter bone defects after 3, 7 and 14 days of healing.

