

Vascularized lymph node transfer with submental free flap

Paul Mazerolle, Thomas Meresse, Dimitri Gangloff, Karim Kolsi, Agnès Dupret Bories

▶ To cite this version:

Paul Mazerolle, Thomas Meresse, Dimitri Gangloff, Karim Kolsi, Agnès Dupret Bories. Vascularized lymph node transfer with submental free flap. European Annals of Otorhinolaryngology, Head and Neck Diseases, 2020, 137 (1), pp.73-77. 10.1016/j.anorl.2019.11.004. hal-03206224

HAL Id: hal-03206224

https://hal.science/hal-03206224

Submitted on 23 Apr 2021

HAL is a multi-disciplinary open access archive for the deposit and dissemination of scientific research documents, whether they are published or not. The documents may come from teaching and research institutions in France or abroad, or from public or private research centers.

L'archive ouverte pluridisciplinaire **HAL**, est destinée au dépôt et à la diffusion de documents scientifiques de niveau recherche, publiés ou non, émanant des établissements d'enseignement et de recherche français ou étrangers, des laboratoires publics ou privés.



Open Archive Toulouse Archive Ouverte (OATAO)

OATAO is an open access repository that collects the work of Toulouse researchers and makes it freely available over the web where possible

This is an author's version published in: http://oatao.univ-toulouse.fr/27619

Official URL: https://doi.org/10.1016/j.anorl.2019.11.004

To cite this version:

Mazerolle, Paul and Meresse, Thomas and Gangloff, Dimitri and Kolsi, Karim and Dupret Bories, Agnès Vascularized lymph node transfer with submental free flap. (2020) European Annals of Otorhinolaryngology, Head and Neck Diseases, 137 (1). 73-77. ISSN 1879-7296

Any correspondence concerning this service should be sent to the repository administrator: tech-oatao@listes-diff.inp-toulouse.fr

Vascularized lymph node transfer with submental free

flap P. Mazerolle a,*, T. Meresse b, D. Gangloff b, K. Kolsi b, A. Dupret-Bories c

ARTICLE INFO

Keywords: Lymphoedema Vascularized lymph node transfer Submental flap

ABSTRACT

Limb lymphoedema is common in patients who have undergone inguinal or axillary lymph node dissection. Lymphoedema seriously impacts the patient's quality of life by inducing adipogenesis, fibrosis and repeated episodes of lymphangitis and cellulitis. Following failure of compression therapies, several curative or symptomatic surgical options have been proposed over recent decades, such as liposuction or lymphovenous anastomosis.

Vascularized lymph node transfer techniques have recently been described, with promising results. Vascularized lymph node transfer with submental free flap appears to be the most reliable of these technique, associated with the lowest morbidity. The flap harvesting technique presents several specific differences compared to conventional submental free flap. A good knowledge of neck anatomy is essential and multimodal and multidisciplinary management is often required.

In the light of a case report, we describe the basic submental free flap technique for vascularized lymph node transfer for the treatment of lower limb lymphoedema. This technique may be used by head and neck surgeons performing flap harvest, as well as plastic surgeon surgeons or gynaecologists ensuring long-term management of these patients.

1. Introduction

Lower limb lymphoedema is common after inguinal lymph node dissection, especially in patients who have received adjuvant radiotherapy, as interruption of the main lymphatic drainage pathways leads to interstitial accumulation of protein-rich lymph in the lower limbs. This mechanism leads to chronic inflammation with adipogenesis and fibrosis, or even repeated infections (lymphangitis or cellulitis) with a major impact on the patient's quality of life [1].

The only treatments currently proposed for lower limb lymphoedema are purely symptomatic, designed to reduce the patient's symptoms of swelling and discomfort by means of lymphatic drainage massages or compression therapy. Following failure of these treatments, several surgical options have been proposed, such as liposuction or lymphovenous anastomoses [2].

Vascularized lymph node transfer techniques have recently become more popular. In particular, lymph node transfer to the ankle by means of a submental free flap has provided

* Corresponding author.

E-mail address: Dupret-bories.agnes@iuct-oncopole.fr (P. Mazerolle).

encouraging results [3,4]. The transferred lymph nodes capture interstitial lymph, which then enters the venous circulation via the flap pedicle [5].

However, dissection of this flap requires a good knowledge of the anatomy of the submental and submandibular region to ensure reliable flap harvesting, while avoiding damage to adjacent nerves and vessels or cosmetic sequelae.

2. Technique

2.1. Descriptive anatomy

The submental artery is a constant branch of the facial artery, arising between 5 and 6.5 centimetres from the origin of this artery, deep in the submandibular gland (Fig. 1). It travels deeply underneath the basilar edge of the mandible, above the mylohyoid muscle, then above or through the anterior belly of the digastric muscle. It terminates in the submental region, where it anastomoses with the contralateral submental artery. During its course, it gives rise to several septocutaneous perforating branches also supplying the adipose tissue containing submental (la) and submandibular (lb) lymph nodes. Retrograde dissection of the facial

^a Chirurgie ORL et Cervico-Faciale, Institut Universitaire du Cancer de Toulouse Oncopole, CHU Larrey, 24, chemin de Pouvourville, 31059 Toulouse, France

^b Chirurgie Plastique et Réparatrice, Institut Universitaire du Cancer de Toulouse Oncopole, Institut Claudius Regaud, 1, avenue Irène Joliot-Curie, 31059 Toulouse, France

^c Chirurgie ORL et Cervico-Faciale, Institut Universitaire du Cancer de Toulouse Oncopole, Institut Claudius Regaud, 1, avenue Irène Joliot-Curie, 31059 Toulouse, France

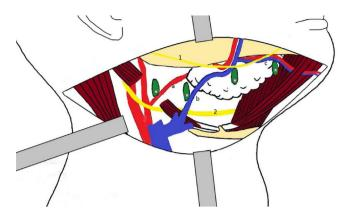

Fig. 1. Surgical anatomy of the submandibular gland. a: facial artery; b: facial vein; c: submental pedicle; 1: marginal mandibular branch of the facial nerve (VII); 2: hypoglossal nerve (XII); asterisks: lymph nodes.

artery reveals a loop situated posterior to or in the body of the submandibular gland and continuing as far as the external carotid artery, where it arises deeply underneath the posterior belly of the digastric muscle.

Venous return is ensured by the submental vein, draining into the facial vein, according to a satellite course of the artery. The facial vein drains inconstantly into the thyrolinguofacial venous trunk and then into the internal jugular vein, via a more superficial course than that of the facial artery, generally above the posterior belly of the digastric muscle.

During dissection, particular attention must be paid to the marginal mandibular branch of the facial nerve, which forms a loop by crossing over the facial artery in the superficial submandibular region [6]. The hypoglossal nerve, situated in the deep submandibular region, underneath the posterior belly of the digastric muscle, adjacent to the origin of the facial artery, must also be carefully identified.

2.2. Flap landmarks and design

It is recommended to perform preoperative neck ultrasound to identify the side with the greatest number and the largest lymph nodes in areas Ia-Ib, in contact with the facial pedicle.

The patient is placed in a conventional head and neck surgery position: head in hyperextension, slightly turned towards the contralateral side. Passage of the facial artery over the mandibular margin can be identified by palpation or Doppler ultrasound, and indicates the superior limit of dissection. Cutaneous perforators derived from the submental artery can be identified by Doppler ultrasound, particularly when a large skin paddle is required. A horizontal elliptical or spindle-shaped skin paddle centred on the submental region is raised, with a maximum transverse long axis of 15 cm and a vertical axis of 10 cm, ensuring sufficient laxity to allow one-stage closure of the flap harvest site. The superior limit of the flap must be situated flush with the basilar edge of the mandible in order to limit cosmetic sequelae. The incision is extended laterally in a skin fold as far as the mandibular angle.

Facial nerve monitoring using an electrode placed over the mentalis muscle is recommended in order to prevent any risk of injury to the marginal mandibular branch of the facial nerve.

2.3. Flap harvest

The incision extends as far as the platysma, starting in the lateral part of the skin paddle (Fig. 2). Careful dissection flush with the deep surface of the platysma muscle must be performed from above downwards in order to widely expose the submandibular region.

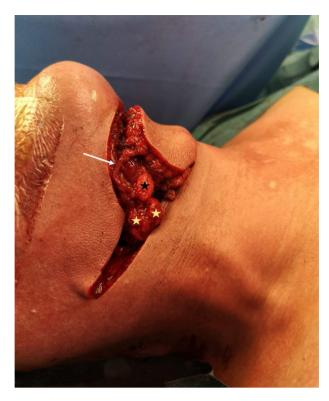

Fig. 2. Appearance of the flap after dissection. Asterisks: lymph nodes larger than 1 cm in areas Ib (black asterisk) and IIa (yellow asterisk). White arrow: submental pedicle.

Identification of the marginal mandibular branch of the facial nerve underneath the plane of the superficial cervical fascia may be difficult and time-consuming. However, this step is essential, as this small nerve branch must be carefully dissected so that it can be retracted to allow safe access to the submandibular region.

The anterior border of the sternocleidomastoid muscle must be released in order to identify the jugular vein and carotid artery. The posterior belly of the digastric muscle, indicating the posterior limit of the flap must then be dissected, taking care to preserve a maximum of adipose tissue within the flap (areas IIA and posterior Ib)

The facial artery and vein are then dissected over the inferior edge of the mandible. The submental pedicle arises about 1 cm underneath the basilar edge of the mandible. After identifying the submental artery, the facial pedicle can then be ligated distally to the origin of this pedicle. The submental artery is then dissected distally starting at its origin, by continuing the skin incision of the superior part of the flap. The anterior belly of the digastric muscle can be included to ensure a stronger flap. Meticulous haemostasis of the deep muscle perforating branches must be performed at this stage. All of the adipose tissue as far as the basilar edge of the mandible must be included to ensure a maximum of lymph nodes in the flap and to avoid injuring the septocutaneous perforating vessels. The inferior incision of the skin paddle of the flap is then completed as far as the suprahyoid muscle plane, completely releasing the medial extremity of the flap.

Finally, the facial artery and facial vein are dissected via a retrograde approach, in contact with the submandibular gland, allowing the inclusion of all adipose tissue of the submandibular (Ib) and subdigastric (Ila) areas. This dissection is continued as far as the internal jugular vein and external carotid artery, where the facial pedicle can be ligated flush with these vessels. Particular care must be taken when dissecting the subdigastric course of the facial artery, as the hypoglossal nerve crosses the facial artery in this region.

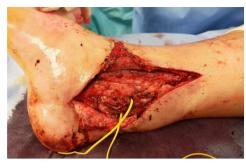

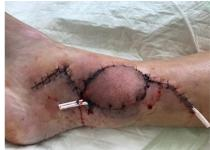

Fig. 3. Medial retromalleolar recipient site before (left) and after (right) submental flap placement. Note the slightly congested appearance of the flap after placement despite tension-free skin closure.

The submental flap therefore comprises lymph node areas Ia (underneath the skin paddle), Ib (without the submandibular gland) and IIa. The submandibular gland is consequently almost totally released and only remains adherent by its inferior edge and partially by its deep surface. The donor site is then closed by sutures after placing a suction drain.

2.4. Preparation of the flap recipient site and flap placement

The preferred flap recipient site is a medial retromalleolar site with anastomoses onto the posterior tibial artery (Fig. 3). An S-shaped incision is made and large subcutaneous dissection is performed to create a compartment for insertion of the flap. The recipient vascular pedicle is readily identified in the medial retromalleolar region. End-to-end anastomoses are performed after release of the posterior tibial vessels from their sheath. Tension-free closure is essential to avoid compromising venous drainage of the flap. A non-suction drainage system is placed at the flap recipient site. When necessary, a large calibre venous anastomosis with the long saphenous vein at the anterior part of the incision can be performed.

2.5. Postoperative care

Close clinical surveillance must be ensured for the first 48 hours according to local protocols. The main risk is that of impaired venous drainage due to excess tension in the recipient zone. In the presence of a congested or "venous" appearance of the flap, tension must be immediately decreased by releasing sutures or even revising anastomoses in the operating room. Elevation of the limb helps to promote venous return. Drainage systems are removed starting on the second postoperative day depending on the volume drained. Weight bearing can be resumed on the day after the operation. Prophylactic anticoagulation is continued for two to three weeks, until the patient has regained satisfactory mobilization. The use of a compression stocking on the operated side depends on the quality of venous return of the flap and may need to be continued until normal venous return has been restored.

2.6. Case report

To illustrate this procedure, we present the case of a 49-year-old man managed by vascularized lymph node transfer with submental free flap for secondary lymphoedema of the right lower limb, one year after resection of a right inguinal melanoma associated with inguinal and pelvic lymph node dissection followed by adjuvant radiotherapy (48 Gy) with good cancer control, as he was considered to be in remission following this therapeutic sequence.

He progressively developed lymphoedema of the lower limb, first observed at the third postoperative month, which became progressively worse despite compression therapy and lifestyle changes. After presentation and discussion of the various treatment options with the patient, it was decided to perform vascularized lymph node transfer with submental free flap, according to the technique described above.

The postoperative course was uneventful despite a congested appearance of the flap immediately after the operation, although the flap maintained good capillary refill and skin trophicity. Reduction of lymphoedema was observed and experienced by the patient by the second postoperative day, with 30% reduction of lymphoedema one week after the operation, possibly enhanced by perioperative bedrest. The patient was discharged on the tenth postoperative day with unrestricted mobilization. At 5 months, the patient presented a marked reduction of limb circumference, essentially in the distal part of the lower limb, decreasing from 45 cm to 37 cm 20 cm below the knee and from 61.5 cm to 60.8 cm 20 cm above the knee (Fig. 4 A and B). The patient also reported a marked reduction of his symptoms. Lymphoscintigraphy performed 5 months postoperatively demonstrated lymphatic drainage on the medial aspect of the right ankle via the transferred lymph nodes (Fig. 4 C and D).

3. Discussion

Although the submental free flap has been described for a long time, harvesting of this flap with the inclusion lymph nodes must comply with a number of rules to ensure functional success of the procedure on lymphoedema, as reduction of lymphoedema is directly dependent on the number of lymph nodes present in the flap [7]. Harvesting of the submental free flap remains difficult and anatomically demanding, particular in order to preserve adjacent nerves, and must be performed by a surgeon experienced in neck surgery, regardless of his or her primary specialty.

Creation of a submental skin paddle presents a number of advantages. In addition to allowing surveillance of flap vitality, this skin paddle is often necessary to allow tension-free skin closure of the recipient site, a zone with limited elasticity often associated with marked fibrosis of the cutaneous and subcutaneous tissues as a result of chronic lymphoedema. Skin is also known to be richly endowed in lymphatic capillaries and may consequently contribute to better results in terms of drainage of the lymphoedema via the dermis and the lymph nodes of the flap. This skin paddle is generally removed at a second operation for cosmetic purposes, after resolution of the lymphoedema. In the future, flap harvest techniques without a skin paddle could be useful to minimize the cosmetic sequelae of flap donor and recipient sites.

According to two recent reviews of the literature of the various reported lymph node transfer free flaps, the advantage of the submental flap is the length of its pedicle (about 5 cm), with a large diameter artery (about 3 mm), constant lymph nodes with a mean

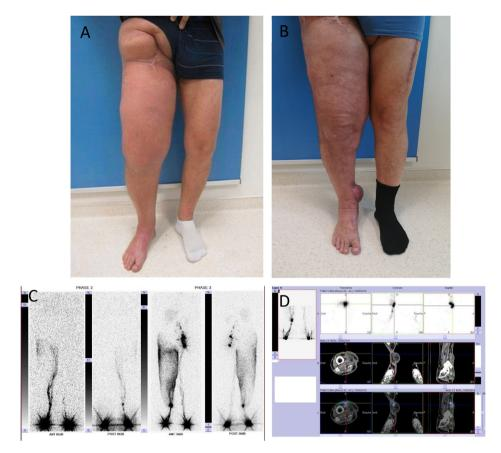

Fig. 4. Appearance of the lower limb preoperatively (A) and 5 months postoperatively (B). Lymphoscintigraphy performed 5 months postoperatively showing lymphatic drainage of the right lower limb on the medial aspect of the right ankle via the transferred lymph nodes (C, D).

of 3 lymph nodes included in the flap, i.e. an equivalent number of lymph nodes to that provided by an inguinal flap, the flap most commonly used at the present time in this indication. The submental flap also avoids the risk of secondary lymphoedema of the donor site, the main iatrogenic risk associated with inguinal or axillary flaps. However, harvesting of a submental free flap is associated with a risk of injury of the marginal mandibular branch of the facial nerve and cosmetic sequelae related to the visible neck scar [8,9].

Only limited data are available in the literature concerning the intermediate and long-term results of the submental flap in this indication. According to two recent studies, the estimated success rate, defined by improvement of lymphoedema, is between 70 and 100% [8,9]. No consensus has been reached concerning patient selection or the choice of donor and recipient sites for lymph node transfer techniques, due to the low level of proof currently available (retrospective studies based on small series) and the poorly elucidated mechanisms of action of transferred lymph nodes. Lymph node transfer in the head using a supraclavicular flap has also been described, but the results of the procedure are more uncertain due to the inconstant presence of lymph nodes in this zone (area Vb) [10]. No comparative study has been conducted between vascularized lymph node transfer and lymphovenous anastomoses, the main alternative technique for the treatment of lymphoedema.

Although this technique primarily concerns head and neck surgeons, the indication for vascularized lymph node transfer must be discussed with practitioners specialised in the management of lymphoedema, which remains multimodal in the context of a global treatment strategy [11]. Two-team surgery in this clinical setting also allows a gain of time by operating on the two sites concomitantly, in addition to the combined expertise of the head and neck and plastic surgeons.

4. Conclusion

Vascularized lymph node transfer is an increasingly popular technique, which raises great hopes for the treatment of lymphoedema. The submental free flap is now one of the preferred techniques in this setting, but it requires a good knowledge of head and neck surgery in order to ensure safe and reliable flap harvesting. It therefore constitutes a multidisciplinary procedure, in which the patient's preference and motivation play a predominant role.

Disclosure of interest

The authors declare that they have no competing interest.

Acknowledgements

Fanny Cros, Pauline Jeanneton.

References

- [1] Beesley V, Janda M, Eakin E, Obermair A, Battistutta D. Lymphedema after gynecological cancer treatment: prevalence, correlates, and supportive care needs. Cancer 2007;109(12):2607–14.
- [2] Allen RJ, Cheng M-H. Lymphedema surgery: patient selection and an overview of surgical techniques. J Surg Oncol 2016;113(8):923–31.
- [3] Tourani SS, Taylor GI, Ashton MW. Vascularized lymph node transfer: a review of the current evidence. Plastic and Reconstructive Surgery 2016;137(3):985–93.
- [4] Patel KM, Lin C-Y, Cheng M-H. A prospective evaluation of lymphedemaspecific quality-of-life outcomes following vascularized lymph node transfer. Ann Surg Oncol 2015;22(7):2424–30.
- [5] Cheng M-H, Huang J-J, Wu C-W, Yang C-Y, Lin C-Y, Henry SL, et al. The mechanism of vascularized lymph node transfer for lymphedema: natural lymphaticovenous drainage. Plast Reconstruct Surg 2014;133(2):192e–8e.

- [6] Righini CA, Petrossi J, Reyt E, Atallah I. An original submandibular approach technique sparing the cervical branch of the facial nerve. Eur Ann Otorhinolaryngol Head Neck Dis 2014;131(2):143–6.
- [7] Gustafsson J, Chu S-Y, Chan W-H, Cheng M-H. Correlation between quantity of transferred lymph nodes and outcome in vascularized submental lymph node flap transfer for lower limb lymphedema. Plast Reconstruct Surg 2018;142(4):1056–63.
- [8] Pappalardo M, Patel K, Cheng M-H. Vascularized lymph node transfer for treatment of extremity lymphedema: an overview of current controversies regarding donor sites, recipient sites and outcomes. J Surg Oncol 2018;117(7):1420–31.
- [9] Scaglioni MF, Arvanitakis M, Chen Y-C, Giovanoli P, Chia-Shen Yang J, Chang El. Comprehensive review of vascularized lymph node transfers for lymphedema: outcomes and complications. Microsurgery 2018;38(2):222–9.
- [10] Steinbacher J, Tinhofer IE, Meng S, Reissig LF, Placheta É, Roka-Palkovits J, et al. The surgical anatomy of the supraclavicular lymph node flap: a basis for the free vascularized lymph node transfer. J Surg Oncol 2017;115(1):60–2.
- [11] Kung TA, Champaneria MC, Maki JH, Neligan PC. Current concepts in the surgical management of lymphedema. Plast Reconstruct Surg 2017;139(4):1003e–13e.