

Long-term Outcomes of Full Pulpotomy in Permanent Molars for Patients Treated in a Single, Short Session under Special Conditions

Natacha Linas, Nicolas Decerle, Marie-Laure Munoz-Sanchez, Denise Faulks, Valérie Collado, Emmanuel Nicolas, Martine Hennequin, Pierre-Yves Cousson

▶ To cite this version:

Natacha Linas, Nicolas Decerle, Marie-Laure Munoz-Sanchez, Denise Faulks, Valérie Collado, et al.. Long-term Outcomes of Full Pulpotomy in Permanent Molars for Patients Treated in a Single, Short Session under Special Conditions. Journal of Endodontics, 2020, 10.1016/j.joen.2020.08.003 . hal-02955221

HAL Id: hal-02955221 https://hal.science/hal-02955221

Submitted on 24 Oct 2022

HAL is a multi-disciplinary open access archive for the deposit and dissemination of scientific research documents, whether they are published or not. The documents may come from teaching and research institutions in France or abroad, or from public or private research centers. L'archive ouverte pluridisciplinaire **HAL**, est destinée au dépôt et à la diffusion de documents scientifiques de niveau recherche, publiés ou non, émanant des établissements d'enseignement et de recherche français ou étrangers, des laboratoires publics ou privés.



Distributed under a Creative Commons Attribution - NonCommercial 4.0 International License

1	LONG TERM OUTCOMES OF FULL PULPOTOMY IN PERMANENT MOLARS
2	FOR PATIENTS REQUIRING ENDODONTIC TREATMENT TREATED IN A
3	SINGLE, SHORT SESSION : A RETROSPECTIVE STUDY <mark>UNDER</mark> SPECIAL
4	CONDITIONS
5	Natacha Linas ^{a,b,c} , Nicolas Decerle ^{a,b,c} , Marie-Laure Munoz-Sanchez ^{a,b,c} , Denise Faulks ^{a,b,c} ,
6	Valérie Collado ^{b,c} , Emmanuel Nicolas ^{a,b} , Martine Hennequin ^{a,b,c} Pierre-Yves Cousson ^{a,b,c}
7	^a Université Clermont Auvergne, CROC, F-63000 Clermont-Ferrand.
8	^b CHU Clermont-Ferrand, Service d'Odontologie, unité de soins spécifiques, F-63003
9	Clermont-Ferrand.
10	^c CH Guy Thomas, Service de Chirurgie Ambulatoire, F-63200 Riom
11	Corresponding author:
12	Prof Martine Hennequin
13	Université Clermont Auvergne
14	UFR Odontologie, EA4847 CROC,
15	2 Rue de Braga, F-63100 Clermont-Ferrand, France
16	Email: martine.hennequin@uca.fr
17	Tel: 00 33 4 73 17 73 81
18	
19	
20	
21	
22	DECLARATIONS OF INTEREST: The authors deny any conflicts of interest related to this

23 study.

1 ABSTRACT

OBJECTIVES: Endodontic procedures for patients requiring treatment in a single, short session need to be validated. This study aimed at evaluating the long-term outcome of full pulpotomy in permanent molars performed with reinforced zinc oxide-eugenol cement (Intermediate Restorative Material (IRM®)), immediately restored using stainless steel crowns under general anaesthesia (GA).

MATERIALS AND METHODS: The absence of clinical signs and symptoms and the evolution of the Peri-Apical Index between the treatment date (T0) and the longest follow-up time (T1) were used to grade pulpotomy outcome as "effective", "uncertain" or "ineffective".
Impact of different criteria on pulpotomy outcome was tested (aetiology of lesion, tooth maturity, endodontic difficulty related to coronal shape and root canal shape, and endodontic difficulty related to radiographic root canal appearance).

RESULTS: Among the 608 teeth (338 patients), treated in a single session with IRM® full pulpotomy and stainless steel preformed crowns, 263 (143 patients) were evaluated after a median follow-up period of 24 months. Overall, 89% of pulpotomies were effective, 7.6% were of uncertain outcome and 3.4% were ineffective. No tested criteria influenced the rate of effectiveness.

18 **CONCLUSIONS:** Long-term outcomes of IRM® pulpotomy are similar to those of calcium 19 silicate based-cement pulpotomy observed in the literature. This procedure should not be 20 restricted to patients treated under GA however, as it is relevant for all special conditions that 21 impose the provision of endodontic treatment in a single, short session, such as dental care 22 emergencies during humanitarian crises or pandemic periods.

23 **KEYWORDS**

- 24 Full pulpotomy; Permanent molar; General anaesthesia; Preformed crowns; Follow-up study;
- 25 Single session

26 INTRODUCTION

27 For the purposes of this article, 'special conditions' is a term characterizing a medical, social 28 or environmental context that imposes restrictions on the provision of conventional dental 29 treatment. These restrictions may include limited intervention time, need for rehabilitation in 30 a single, short session, particular ergonomic conditions, difficulty in reaching a precise 31 diagnosis, availability of low cost materials only, and need for easily handled materials. Such 32 special conditions are encountered during pandemic periods due to the need to limit high-risk 33 contamination by saliva, blood, mucosal secretions and physical contact; during dental care 34 under general anaesthesia (GA); and during humanitarian dental interventions. Reversible and 35 irreversible pulpitis due to deep carious lesions or injury are the most common complaint 36 reported in these situations (1). In order to avoid extractions, endodontic procedures should be 37 adapted to the context of the special conditions, whilst aiming to obtain the same outcome as 38 conventional academic procedures, i.e. maintenance of an asymptomatic and functional tooth 39 in the mouth (2).

40 In past years, convergent results from the literature suggest that permanent vital teeth with 41 pulpitis (3) may be treated using full pulpotomy. A recent systematic review reported a 42 clinical success rate of pulpotomy performed on permanent teeth with irreversible pulpitis of 43 93.97%, and a radiological success rate of 88.39% after 36 months follow-up (3). Several 44 studies have shown similar success rates for full pulpotomy compared to root canal treatment 45 (RCT) (3,4). It might be expected that full pulpotomy will become the endodontic treatment 46 of choice for affected teeth with a vital pulp, instead of RCT. This may be particularly true for 47 difficult endodontic cases (5) and when treatment is undertaken in special conditions limiting 48 the operatory time and subsequent intervention. Patients consulting dental services during 49 pandemic periods, those treated under GA, and those treated during humanitarian crises share 50 the same special conditions for treating vital teeth with deep carious lesions.

51 Performing endodontic under special conditions is a challenge as RCT is time-consuming and 52 requires advanced technology (6). These conditions are neglected in the international 53 guidelines. Local protocols established in these contexts indicate extraction, abstinence and/or 54 prescription instead of endodontic treatment. Consequently, being treated under special 55 conditions implies degraded treatment outcomes with extractions being preferred to 56 minimally invasive endodontics. Ethical issues impose however that patients receive equitable 57 quality of care, and equitable treatment outcomes, whether treated conventionally or under 58 certain constraints (7). In this context, it is legitimate to investigate whether full pulpotomy can be indicated instead of RCT. Answering this question implies reviewing the literature to 59 60 define which procedures and materials could be used for full pulpotomy and coronal 61 restoration in a single session, and then verifying the outcomes of these adapted procedures by 62 clinical trial. Data from dental treatment under GA might be considered as a reference for full 63 pulpotomy under special conditions, potentially offering an opportunity to evaluate this 64 conservative solution for treating patients during pandemic periods or humanitarian crises.

65 Literature reviews on materials for full pulpotomy report radicular pulp capping with Calcium 66 Hydroxide (CaOH₂), CaOH₂ covered with Zinc Oxide Eugenol cement (ZOE) or reinforced 67 zinc oxide-eugenol cement IRM® (Intermediate Restorative Material), ZOE, Calcium-68 Enriched Mixture (CEM), Mineral Trioxide Aggregate (MTA) or BiodentineTM (8,9). It has 69 previously been suggested that the removal of the most inflamed part of the pulp followed by 70 cavity sealing to avoid reinfection, is a reliable means to obtain pulp sedation (10). Overall, 71 there is agreement that calcium silicate cements, such as MTA, CEM and Biodentine[™], are 72 pulpal regenerative materials that can result in both pulp healing and clinical success. 73 However, positive clinical results have also been reported with $CaOH_2$ (11) or $CaOH_2$ 74 covered with ZOE (12) or IRM® (13), despite the lack of regular tertiary dentinogenesis 75 induction. Thus procedural arguments, instead of biological ones, may be considered when 76 proposing materials for radicular pulp capping under special conditions. The chosen pulp 77 capping material should be easy to handle, have a fast setting time and be compatible with 78 immediate coronal restoration. The setting time of MTA is long, over two hours, leading to a 79 delay in the permanent restoration and increasing the risk of immediate post-operative 80 contamination. Of the these materials reported for pulpotomy in permanent teeth, only 81 Biodentine[™] and IRM[®] allow the tooth to be restored immediately. The setting times of 82 Biodentine[®], MTA Angelus[®] or MM-MTA[®] are much longer than that of IRM[®] and their 83 costs are much higher. All these considerations tend to indicate IRM® as an appropriate pulp 84 capping material for full pulpotomy performed under special conditions. However, IRM® is 85 not currently considered to be a pulp capping material except for deciduous teeth (14) and 86 there is a need to assess the long-term outcome of pulpotomies undertaken using this material.

87 The decision to use stainless steel crowns for the coronal restoration of teeth with deep 88 carious lesions following pulpotomy under GA was also based on previous studies. Survival 89 rates of teeth with carious cavities on more than three surfaces have been shown to be higher 90 when restored with full or partial crowns rather than with composite restorations (15). Teeth 91 being restored with composite (16,17) had worse fracture resistance and marginal integrity, 92 increased cervical marginal micro-leakage, more surface roughness, postoperative sensitivity 93 and soft-tissue irritation than those restored with indirect full or partial crowns. Indirect 94 restoration is not feasible under special conditions, direct bonded restorations are time 95 consuming and incompatible with IRM, amalgam restorations are generally to be avoided for 96 ecological reasons. The use of pulpotomy with IRM® followed by the immediate placement 97 of a stainless steel crown could thus be a conceivable alternative procedure for the treatment 98 of vital teeth under special conditions (18,19).

99 This study aims to assess the long-term outcome of pulpotomies performed with IRM® on 100 permanent molars and immediately restored using stainless steel crowns under GA. 101

102 MATERIALS AND METHODS

103 Type of study

This retrospective study was approved by the local ethical committee (CE-CIC-GREN-504411/17) and was performed in accordance with the ethical standards as laid down in the 1964
Declaration of Helsinki and its later amendments.

107 **Data collection**

108 The study population consisted of all patients from the special care unit of the Dental 109 University Hospital of Clermont-Ferrand, treated under GA between November 2008 and July 110 2017. Local protocols impose a conservative full-mouth rehabilitation approach with as few 111 extractions as possible. Indications included patients presenting anxiety disorders and high 112 levels of carious disease, medically-compromised patients, patients with disability (physical, 113 cognitive or mental) and patients presenting with a severe gag reflex. For all patients, a full 114 record is kept of the dental status and diagnoses at the start of the intervention, and of the 115 treatment provided during that session. Patients were excluded if the treatment did not include 116 at least one permanent molar treated by full pulpotomy and stainless steel crown placement. 117 The beginning of the follow-up period (T0) was defined as the date at which the pulpotomy 118 was performed under GA. The immediate post-operative radiograph was collected.

After GA, patients are routinely scheduled for a one-month post-operative appointment. They are then free to come back to the hospital for regular annual check-ups if they wish. Clinical and radiographic evaluations were undertaken at each check-up appointment. Regular checkups were undertaken in the dental surgery with or without conscious sedation, or under subsequent GA depending on the level of patient cooperation. No systematic recall of patients was carried out, except for the one-month post-operative appointment. For each patient, the radiological and clinical data recorded at the longest follow-up period (T1) were retained toassess pulpotomy outcome.

127 Pulpal status

128 Performing all diagnostic tests pre-operatively was not systematically possible due to medical, 129 physical, cognitive or mental conditions of the patients. Pulpal status was evaluated during the 130 intervention under GA, and the tooth was categorized as either vital or non-vital according to 131 clinical and radiological criteria. During the clinical examination, the absence of a sinus tract 132 or swelling were verified. Radiographically, peri-apical health was determined on retro-133 alveolar radiography using the Peri-Apical Index (PAI), described by Orstavik et al. in 1986 134 (20). Pulpotomies were performed on teeth with a PAI of 1, 2 or 3. Pulp vitality was 135 confirmed per-operatively by presence of bleeding in the pulp chamber and from the canal 136 orifices. Conventional root canal treatment was performed for non-vital teeth and these were 137 not included in the study.

138 Procedure for pulpotomy

139 After rubber dam placement, carious tissue was removed under irrigation with a round 140 tungsten carbide bur in a slow-speed hand-piece. Once the pulp chamber was opened, 141 constant irrigation with 2.5% hypochloride solution was used for each further step. Shaping of 142 the access cavity was undertaken with a Zekrya bur in a high-speed hand-piece. Preparation of 143 the canal orifices was undertaken with a no. 3 or 4-sized Gates Glidden bur in a slow-speed 144 hand-piece. Bleeding had to stop within 6 minutes. After final hypochloride irrigation and 145 drying, pulp capping was performed by placing zinc oxide-eugenol cement (IRM®) into the 146 access cavity and all canal orifices. The definitive restoration was undertaken immediately 147 after the pulpotomy procedure, using stainless steel preformed crowns sealed with glass 148 ionomer cement (GIC).

149 **Outcome evaluation criteria**

Outcome evaluation included a combination of clinical and radiographic examination (Table 1) (21). Radiographically, the evolution of PAI (20) was assessed between T0 (post-operative radiograph taken immediately following treatment) and T1 (radiograph taken during the latest check-up appointment). For a tooth with multiple root canals, the root with the highest PAI is taken into account. For immature teeth, further physiological root growth was verified between T0 and T1.

156 Clinical assessment was undertaken by the patient's usual practitioner at a regular check-up 157 appointment. Data regarding presence of pain, sinus tract, or swelling were recorded in the 158 patient's medical file. Due to the ethical frame of this observational study, it was not possible 159 to blind the assessors to the collection of clinical data. However, blind assessment was 160 respected for radiological assessments. PAI scores at T0 and T1 were assessed using the 161 immediate postoperative and long-term follow-up radiographs. The calibrated investigators 162 scored the PAI for each tooth independently. Preoperative radiographs were not considered 163 for outcome assessment in order to blind assessors between T0 and T1 images.

164 For the evaluation of radiological criteria, all radiographs collected at T0 and T1 were 165 proposed in a random order to be interpreted by two calibrated investigators. If there was a 166 disagreement, a consensual decision was made between both readers and a third calibrated 167 investigator. For calibration, both investigators were trained to interpret PAI scores with a test 168 and retest 15 days apart on 100 X-rays illustrating the five score categories. The intra-class 169 correlation coefficient (ICC) for inter-rater assessment was 0.95 (p<0.001) for the test phase 170 and 0.93 (p<0.001) for the retest at 15 days. Intra-rater validity was 0.87 (p<0.001) for the 171 first expert and 0.90 (p<0.001) for the second expert. The first examiner's reliability was 0.87 172 (p<0.001) relative to the expert panel on the test and 0.89 (p<0.001) on the retest at 15 days and for the second examiner, the reliability relative to the expert panel was 0.86 (p<0.001) on the test and 0.88 (p<0.001) on the retest.

175

176 **Factors potentially affecting treatment outcomes**

177 Aetiology

178 The dental pathology or indication for endodontic treatment were grouped into four 179 categories: carious disease, molar-incisor hypomineralisation, bruxism, and endodontic 180 treatment in preparation of prosthetic rehabilitation.

181Tooth maturity

182 Teeth were dichotomized into two categories with regards apical growth (mature/immature183 teeth) (22).

184 Potential difficulty of endodontic treatment

Evaluation of the potential difficulty of RCT was performed using the American Association of Endodontists form (23,24). Only three criteria were applicable for pulpotomies: coronal shape, root canal shape, and root canal radiographic appearance.

188

189 Statistical analysis

190 Descriptive analysis was performed using Excel and the statistics were undertaken using IBM

191 SPSS Statistics version 25 (Statistical Package for the Social Sciences). Student's t-tests were

192 used to compare the whole group to the follow-up group with respect to age, average duration

193 of the intervention under GA, and average number of teeth treated under GA. Pearson chi-

squared tests were used to compare the whole group to the follow-up group with regards sex,

195 patient typology, data on the type of treated teeth and also to analyse the impact of aetiology,

196 tooth maturity and endodontic difficulty criteria on pulpotomy outcomes.

197

198 **RESULTS**

199 **Participants**

The distribution of included teeth (patients) is presented in Figure 1. The whole study group consisted of 338 patients (age range: 7-93 years old; of which 96 were <16 years-old) presenting 608 permanent molars treated with full IRM® pulpotomy and immediately restored with stainless steel crowns.

The follow-up group consisted of 143 patients (age range: 9-64 years old; of which 21 were
 <16 years-old), presenting 263 treated teeth, who attended a follow-up check-up during which

a complete clinical and radiological examination could be performed. The patient follow-up

rate was 42.3%. The average follow-up time was 29.9 ± 26.6 months (min = 1, max = 88).

The median follow-up time was 24 months. Comparisons between whole and follow-up

groups are reported in Table 2 in terms of patients and in Table 3 in terms of teeth.

210 **Follow-up evaluation**

Of the 263 evaluated treatments, 234 (89%) were effective, 20 (7.6%) were of-uncertain outcome and 9 (3.4%) were ineffective. The rate of effectiveness was 91.7% within 24 months and 86.2% after a follow up period of over 24 months. The distribution of the treatments' outcome is presented in Table 4. Of the factors tested, no criteria statistically influenced the outcome (Pearson Chi square test, NS).

216

217 **DISCUSSION**

Treating vital teeth using IRM® full pulpotomy and stainless steel crown placement in a single session is effective in the long term. This study was conducted in patients treated under 220 GA, but its findings concern other special conditions in which patients require treatment in a 221 single, short session. In such special conditions, This procedure allows vital teeth to be 222 managed with a long-term goal, avoiding both extraction and the need for a second 223 appointment. Time constraints and one-off service access are special conditions that often 224 exclude conventional endodontic procedures, particularly if several teeth need to be treated. 225 Pulpotomy and immediate stainless steel crown placement in vital permanent teeth are 226 adapted procedures that should be considered as validated alternatives to conventional 227 "academic" procedures in such conditions. This study demonstrated that these alternative 228 procedures attain the outcomes of academic treatments i.e. maintenance of an asymptomatic 229 and functional tooth in the mouth. Moreover, the opportunity remains to replace stainless steel 230 crowns with conventional crowns at a later stage, when the causes determining the special 231 conditions relent. In terms of public health, this implies that there is no loss of equity in 232 treatment outcomes as patients retain all the benefits of preserving their teeth.

233 Beside the public health implications, it is of interest to discuss the results of this study in 234 light of previous studies on full pulpotomy. Based on clinical and radiological criteria, this 235 study reports unexpectedly positive results from full pulpotomy with IRM®. A previous study 236 reported strong evidence for the use of MTA, CEM or Biodentine[™] for pulp capping (21). 237 Differences between criteria used to evaluate the success of pulpotomy could explain this 238 situation. Some authors focus on the biological effect of the pulpotomy material on the pulp 239 and evaluate the development of a dentinal bridge as a criterion of success (25–27). However, 240 the radiological evaluation of the development of a dentinal bridge is not reliable and even if 241 it is detected, neither the quality of the bridge nor the pulpal status under the bridge can be 242 tested (21). Moreover, a dentinal bridge is not always created under calcium silicate based-243 cements, such as MTA and Biodentine[™] (28). Such criteria assess the biological impact of 244 the material on pulpal tissues, considered as a sign for biocompatibility of material, rather

245 than the effectiveness of the pulpotomy. Other authors consider preservation of a functional 246 tooth as a successful outcome (21). In this case, as for conventional RCT, evaluation criteria 247 combine both a clinical and a radiological examination. The state of the radicular pulp cannot 248 be objectively assessed. Indeed, vitality tests do not faithfully reflect the histological state of 249 pulpal tissues (29-31). Moreover, pulp vitality tests are not reliable once a material has been 250 placed over the pulp canal orifices and it may be difficult to evaluate pulp vitality (21). In the 251 absence of bacterial contamination, asymptomatic irreversible pulpitis and necrobiosis would 252 not evolve toward further disease (32). The efficiency of pulpotomy is thus assessed clinically 253 and radiographically with the evaluation of the absence of signs of failure. Clinically, failure 254 is expressed by signs and symptoms of acute disease (spontaneous pain, pain on percussion, 255 pain on apical palpation, swelling) or chronic disease (sinus tract). Radiologically, failure is 256 expressed by the development of a periapical lesion, or with an increase in size of a pre-257 existing periapical lesion. In this study, no apical disease was recorded for 89% of cases and 258 radiological uncertainty was recorded for 7.6%. The absence of evolution of a pre-existing 259 periapical lesion suggests that the treatment outcome is uncertain and needs further follow-up 260 (24) (21).

261 The composition of the pulp capping material is not the main factor for the successful 262 outcome of pulpotomy. The key concept for effective pulpotomy is the prevention of bacterial 263 infection (21). During the current study, initial vital pulp status was verified by the absence of 264 clinical and radiological signs of infection and by the presence of bleeding in the pulp 265 chamber and all canal orifices. Aseptic conditions were maintained during all pulpotomy 266 procedures as rubber dam was systematically placed before removal of carious tissue and 267 disinfection was ensured using sodium hypochlorite irrigation. Placement of IRM® as a pulp capping material allowed immediate seal of the radicular pulp segments. Finally, an 268 269 immediate hermetic coronal restoration was guaranteed by the placement of stainless steel

270 crowns, providing long-term sealing of the pulpotomy. The combination of all these elements, 271 and particularly the immediate hermetic coronal restoration (8,27,28,33–35), are probably the 272 factors that best explain the high level of effectiveness for pulpotomy reported here. The 273 peripheral seal achieved with glass ionomer cement (GIC) and stainless steel crowns is 274 efficient enough to avoid postoperative contamination, GIC dissolution being limited under 275 the crown. It has been reported that the survival of posterior permanent teeth restored with 276 stainless steel crowns is 79.2% after 10 years and this therefore represents a viable treatment 277 choice for severely carious or fractured posterior permanent teeth (18). However, serious 278 concerns are raised regarding the ability of preformed stainless steel crowns to satisfy the same specifications as those required from a conventional crown. The quality of the cervical 279 280 margin of the coronal restoration could affect the long-term outcome of pulpal therapy. 281 Indeed, high adaptation of the cervical limits might induce coronal contamination and 282 radicular contamination is a risk if the margin is too low. Additional studies are needed to 283 determine the tooth survival rate and the degree of periodontal morbidity induced by 284 preformed crowns.

285 CONCLUSION

The treatment of vital teeth under special conditions should be cause for reflection in endodontic communities. Full pulpotomy with IRM® followed by immediate placement of a stainless steel crown cemented with GIC is a validated alternative procedure to conventional RCT and offers a satisfactory treatment outcome when performed under GA. This procedure should not be restricted to patients treated under GA however, as it is relevant for all special conditions that impose the provision of endodontic treatment in a single, short session, such as dental care emergencies during humanitarian crises or pandemic periods.

294 ACKNOWLEDGMENTS

This study did not receive any specific grant or other financial support. The authors deny any conflicts of interest related to this study.

297 **REFERENCES**

- Yu J, Zhang T, Zhao D, Haapasalo M, Shen Y. Characteristics of Endodontic
 Emergencies during COVID-19 Outbreak in Wuhan. J Endod. 2020;46(6).
- 300 2 American Association of Endodontists. Guide to Clinical Endodontics Sixth Edition
 301 2013.
- 302 3 Cushley S, Duncan HF, Lappin MJ, et al. Pulpotomy for mature carious teeth with
 303 symptoms of irreversible pulpitis: A systematic review. J Dent. 2019;88:103158. Doi:
 304 10.1016/j.jdent.2019.06.005.
- Asgary S, Eghbal MJ, Ghoddusi J. Two-year results of vital pulp therapy in permanent
 molars with irreversible pulpitis: an ongoing multicenter randomized clinical trial. Clin
 Oral Investig. 2014;18(2):635–41. Doi: 10.1007/s00784-013-1003-6.
- 308 5 Azim AA, Griggs JA, Huang GTJ. The Tennessee study: factors affecting treatment
 309 outcome and healing time following nonsurgical root canal treatment. Int Endod J.
 310 2016;49(1):6–16. Doi: 10.1111/iej.12429.
- Alsaleh I, Cousson PY, Nicolas E, Hennequin M. Is endodontic treatment performed
 under general anaesthesia technically acceptable? Clin Oral Investig. 2012;16(6):1599–
- 313 606. Doi: 10.1007/s00784-011-0663-3.
- 314 7 Boeckxstaens P, Smedt D, Maeseneer J, Annemans L, Willems S. The equity dimension
- in evaluations of the quality and outcomes framework: a systematic review. BMC Health
 Serv Res. 2011;11:209. Doi: 10.1186/1472-6963-11-209.

- 317 8 Zanini M, Hennequin M, Cousson PY. Which procedures and materials could be applied
 318 for full pulpotomy in permanent mature teeth? A systematic review. Acta Odontol Scand.
 319 2019;77(7):541–51. Doi: 10.1080/00016357.2019.1614217.
- Alqaderi H, Lee CT, Borzangy S, Pagonis T. Coronal pulpotomy for cariously exposed
 permanent posterior teeth with closed apices: A systematic review and meta-analysis. J
- 322 Dent. 2016;44:1–7. Doi: 10.1016/j.jdent.2015.12.005.
- Hasselgren G., Reit C. Emergency pulpotomy: pain relieving effect with and without the
 use of sedative dressings. J Endod. 1989;15(6):254–6. Doi: 10.1016/S00992399(89)80219-5.
- Kumar V, Juneja R, Duhan J, Sangwan P, Tewari S. Comparative evaluation of plateletrich fibrin, mineral trioxide aggregate, and calcium hydroxide as pulpotomy agents in
 permanent molars with irreversible pulpitis: A randomized controlled trial. Contemp Clin
 Dent. 2016;7(4):512–8. Doi: 10.4103/0976-237X.194107.
- Cousson PY, Nicolas E, Hennequin M. A follow-up study of pulpotomies and root canal
 treatments performed under general anaesthesia. Clin Oral Investig. 2014;18:1155–63.
 Doi: 10.1007/s00784-013-1090-4.
- 333 13 McDougal RA, Delano EO, Caplan D, Sigurdsson A, Trope M. Success of an alternative
- for interim management of irreversible pulpitis. J Am Dent Assoc. 2004;135(12):1707–
 12.
- Hui-Derksen EK, Chen CF, Majewski R, Tootla RGH, Boynton JR. Retrospective record
 review: reinforced zinc oxide-eugenol pulpotomy: a retrospective study. Pediatr Dent.
 2013;35(1):43–6.
- 15 Dammaschke T, Nykiel K, Sagheri D, Schäfer E. Influence of coronal restorations on the
 fracture resistance of root canal-treated premolar and molar teeth: a retrospective study.
- 341 Aust Endod J. 2013;39(2):48–56. Doi: 10.1111/aej.12002.

- 342 16 Desai PD, Das UK. Comparison of fracture resistance of teeth restored with ceramic inlay
 343 and resin composite: an in vitro study. Indian J Dent Res. 2011;22(6):877. Doi:
 344 10.4103/0970-9290.94663.
- 345 17 Ozakar-Ilday N, Zorba YO, Yildiz M, Erdem V, Seven N, Demirbuga S. Three-year
 346 clinical performance of two indirect composite inlays compared to direct composite
 347 restorations. Med Oral Patol Oral Cirugia Bucal. 2013;18(3):e521-528. Doi:
 348 10.4317/medoral.18491.
- 349 18 Sigal AV, Sigal MJ, Titley KC, Andrews PB. Stainless steel crowns as a restoration for
 350 permanent posterior teeth in people with special needs: A retrospective study. J Am Dent
 351 Assoc. 2020;151(2):136–44. Doi: 10.1016/j.adaj.2019.10.002.
- Linas N, Faulks D, Hennequin M, Cousson PY. Conservative and endodontic treatment
 performed under general anesthesia: A discussion of protocols and outcomes. Spec Care
 Dentist. 2019;39(5):453–63. Doi: 10.1111/scd.12410.
- Orstavik D, Kerekes K, Eriksen HM. The periapical index: a scoring system for
 radiographic assessment of apical periodontitis. Endod Dent Traumatol. 1986;2(1):20–34.
- 357 21 Zanini M, Hennequin M, Cousson PY. A Review of Criteria for the Evaluation of
- 358 Pulpotomy Outcomes in Mature Permanent Teeth. J Endod. 2016;42(8):1167–74. Doi:
- 359 10.1016/j.joen.2016.05.008.
- 360 22 Nolla CM. The development of permanent teeth. J Dent Child 1960:254–66.
- 361 23 American Association of Endodontists. Endodontic Case Difficulty Assessment Form
 362 and Guidelines 2006.
- 363 24 Simon DS. Endodontic case difficulty assessment: the team approach. Gen Dent.
 364 1999;47(4):340-4.

- 365 25 Taha NA, Ahmad MB, Ghanim A. Assessment of Mineral Trioxide Aggregate
 366 pulpotomy in mature permanent teeth with carious exposures. Int Endod J.
 367 2017;50(2):117–25. Doi: 10.1111/iej.12605.
- 368 26 Nosrat A, Peimani A, Asgary S. A preliminary report on histological outcome of
 369 pulpotomy with endodontic biomaterials vs calcium hydroxide. Restor Dent Endod.
 370 2013;38(4):227. Doi: 10.5395/rde.2013.38.4.227.
- 371 27 Kunert GG, Kunert IR, da Costa Filho LC, de Figueiredo JA. Permanent teeth pulpotomy
 372 survival analysis: retrospective follow-up. J Dent. 2015;43(9):1125–31. Doi:
 373 10.1016/j.jdent.2015.06.010.
- Taha NA, Abdulkhader SZ. Full Pulpotomy with Biodentine in Symptomatic Young
 Permanent Teeth with Carious Exposure. J Endod. 2018;44(6):932–7. Doi:
 10.1016/j.joen.2018.03.003.
- 377 29 Ricucci D, Loghin S, Siqueira JF. Correlation between clinical and histologic pulp
 378 diagnoses. J Endod. 2014;40(12):1932–9. Doi: 10.1016/j.joen.2014.08.010.
- 379 30 Mejàre IA, Axelsson S, Davidson T, et al. Diagnosis of the condition of the dental pulp: a
 380 systematic review. Int Endod J. 2012;45(7):597–613. Doi: 10.1111/j.1365381 2591.2012.02016.x.
- 382 31 Dummer P. M., Hicks R., Huws D. Clinical signs and symptoms in pulp disease. Int
 383 Endod J. 1980;13(1):27–35.
- 384 32 Kakehashi S, Stanley HR, Fitzgerald RJ. The effects of surgical exposures of dental pulps
 in germ-free and conventional laboratory rats. Oral Surg Oral Med Oral Pathol.
 1965;20:340–9.
- 387 33 Solomon RV, Faizuddin U, Karunakar P, Deepthi Sarvani G, Sree Soumya S. Coronal
 388 Pulpotomy Technique Analysis as an Alternative to Pulpectomy for Preserving the Tooth
 389 Vitality, in the Context of Tissue Regeneration: A Correlated Clinical Study across 4

- 390 Adult Permanent Molars. Case Rep Dent. 2015;2015:916060. Doi:
 391 10.1155/2015/916060.
- 34 Simon S, Perard M, Zanini M, et al. Should pulp chamber pulpotomy be seen as a
 permanent treatment? Some preliminary thoughts. Int Endod J. 2013;46(1):79–87. Doi:
 10.1111/j.1365-2591.2012.02113.x.
- 395 35 Alqaderi H, Al-Mutawa SA, Qudeimat MA. MTA pulpotomy as an alternative to root
 396 canal treatment in children's permanent teeth in a dental public health setting. J Dent.
 397 2014;42(11):1390–5. Doi: 10.1016/j.jdent.2014.06.007.

398

399

401 FIGURE CAPTIONS

402 Figure 1: Distribution of included teeth (patients) over the duration of follow-up for the

403 whole cohort.

404

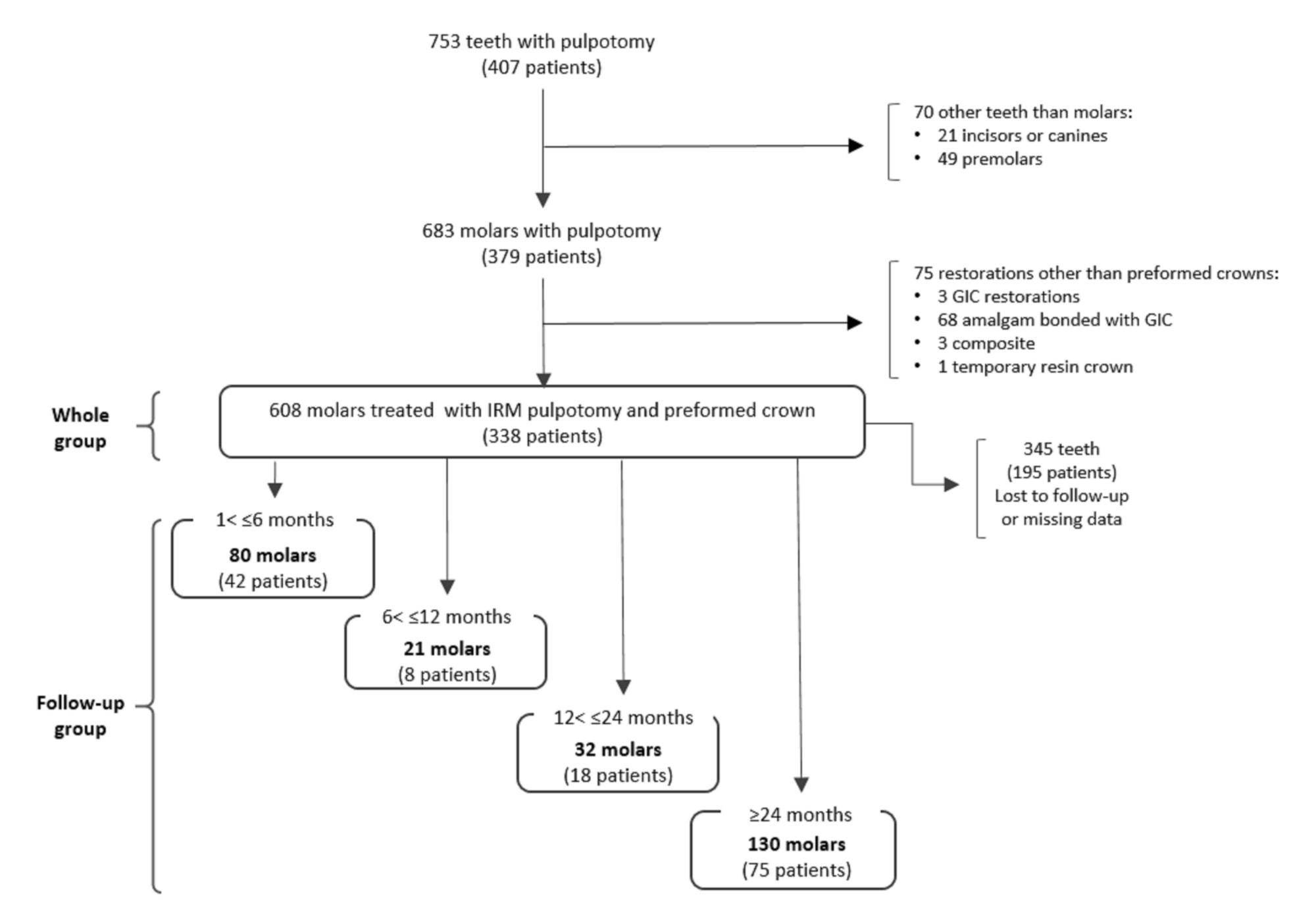

- 1 Table 1: Clinical and radiological criteria used to assess pulpotomy outcome (21). (The condition for
- 2 ineffective pulpotomy with PAI (T0) \geq 3 and PAI (T1) > 3 could be checked only for teeth with PAI

3 (T0) =3, as PAI (T0) >3 were not included in the cohort).

	Clinical examination	Radiographic evolution
Effective pulpotomy	Absence of signs and symptoms after pulpotomy	- PAI (T0) and PAI (T1) = 1 - or PAI (T0) = 2 and PAI (T1) ≤ 2 - or PAI (T0) ≥ 3 and PAI (T1) ≤ 2 - and lack of radicular lacunae - for immature teeth: further physiological root growth
Uncertain pulpotomy	Absence of signs and symptoms after pulpotomy	 PAI (T0) = 1 and PAI (T1) = 2 or PAI (T0) and PAI (T1) = 3 and lack of radicular lacunae
Ineffective pulpotomy	Presence of signs and symptoms after pulpotomy	 PAI (T0) = 1 or 2 and PAI (T1) ≥ 3 or PAI (T0) ≥ 3 and PAI (T1) > 3 and/or presence of radicular lacunae for immature teeth: no further physiological root growth

	Whole group	Follow-up group		
	of patients	of patients		
	(n=338)	(n=143)		
Sex (% (n))			Pearson Chi Square	
			Test	
Men	52.7% (178)	53.1% (76)	ns	
Women	47.3% (160)	46.9% (67)		
Age (years)			Student's t-test,	
mean ±SD	27.1 ± 14.5	29.9 ± 12.7	p<0.05	
Patient typology (% (n))			Pearson Chi Square	
			Test, ns	
Anxiety disorder / multiple caries	55% (186)	58.7% (84)	ns	
Medically compromised	21.6% (73)	21.0% (30)	ns	
Disability	20.1% (68)	19.6% (28)	ns	
Gag reflex	1.2% (4)	0	ns	
Missing data	2.1% (7)	0,7% (1)		
Duration of GA intervention			Student's t-test,	
mean \pm ET (minutes)	109.7 ± 33.1	121.0 ± 31.3	p<0.05	
Missing data (n)	10	4		
Number of teeth treated			Student's t-test	
mean ± SD	12.9 ± 4.8	13.4 ± 4.8	ns	

Table 2: Comparison between the whole group and the follow-up group in term of patient data.

SD: standard deviation; ns: non significant

Table 3: Comparison of the teeth of the whole group and the follow-up group in terms of criteria for the
 difficulty of endodontic treatment (American Association of Endodontists, 2006) (21).

Pearson Whole group Follow-up group Chi Square No. of teeth No. of teeth Test (n=608)(n=263) % (n) % (n) Aetiology ns Carious lesion 92.8% (564) 91.6% (241) Molar-Incisor Hypomineralisation 0.7% (4) 0 Bruxism 0.7% (4) 0.8% (2) Preparation for prosthetic rehabilitation 0.1% (1) 0 5.7% (35) 7.6% (20) Missing data Tooth maturity ns Mature teeth 90.5% (238) 88% (535) Immature teeth 12% (73) 9.5% (25) 0 Missing data 0 Difficulty related to coronal shape ns Minimal 10.3% (27) 8.6% (52) Moderate 68.3% (415) 84% (221) High 0 0 Missing data 5.7% (15) 23.1% (141) Difficulty related to root canal shape ns Minimal 31.6% (192) 45.2% (119) Moderate 39.2% (103) 33% (201) High 11.7% (71) 9.9% (26) 23.7% (144) 5.7% (15) Missing data Difficulty related to radiological appearance ns of root canal Minimal 37.3% (98) 36% (219) Moderate 30.3% (184) 38.8% (102) 10.7% (65) 18.6% (49) High Missing data 23% (140) 5.3% (14)

ns: non significant

3

Table 4: Outcome of pulpotomy performed on permanent molars immediately restored with stainless

	Follow up evaluation ($t = time in months$)					
	t ≤ 6	6 < t ≤12	12 < t ≤24	24 < t	Total	
	% (n)					
Effective pulpotomy	32% (75)	7.7% (18)	12.4% (29)	47.9% (112)	89% (234)	
Uncertain pulpotomy	25% (5)	5% (1)	10% (2)	60% (12)	7.6% (20)	
Ineffective pulpotomy	0	22.2% (2)	11.1% (1)	66.7% (6)	3.4% (9)	
Total per follow-up period	30.4% (80)	8% (21)	12.2% (32)	49.4% (130)	100% (263)	

2 steel crowns according to the follow up period in months (n = 263).