



HAL
open science

Recurrent Linear Dermatoses in a 9-Year-Old Boy

Antoine Finon, Guillaume Desoubeaux, Annabel Maruani

► **To cite this version:**

Antoine Finon, Guillaume Desoubeaux, Annabel Maruani. Recurrent Linear Dermatoses in a 9-Year-Old Boy. *The Journal of Pediatrics*, 2017, 185, pp.246. 10.1016/j.jpeds.2017.02.070 . hal-02439515

HAL Id: hal-02439515

<https://hal.science/hal-02439515v1>

Submitted on 14 Jan 2020

HAL is a multi-disciplinary open access archive for the deposit and dissemination of scientific research documents, whether they are published or not. The documents may come from teaching and research institutions in France or abroad, or from public or private research centers.

L'archive ouverte pluridisciplinaire **HAL**, est destinée au dépôt et à la diffusion de documents scientifiques de niveau recherche, publiés ou non, émanant des établissements d'enseignement et de recherche français ou étrangers, des laboratoires publics ou privés.

Recurrent Linear Dermatitis in a 9-Year-Old Boy

Guillaume Desoubieux

► **To cite this version:**

Guillaume Desoubieux. Recurrent Linear Dermatitis in a 9-Year-Old Boy. *Journal of Pediatrics*, Elsevier, 2017, 185, pp.246. 10.1016/j.jpeds.2017.02.070 . hal-02439515

HAL Id: hal-02439515

<https://hal.archives-ouvertes.fr/hal-02439515>

Submitted on 14 Jan 2020

HAL is a multi-disciplinary open access archive for the deposit and dissemination of scientific research documents, whether they are published or not. The documents may come from teaching and research institutions in France or abroad, or from public or private research centers.

L'archive ouverte pluridisciplinaire **HAL**, est destinée au dépôt et à la diffusion de documents scientifiques de niveau recherche, publiés ou non, émanant des établissements d'enseignement et de recherche français ou étrangers, des laboratoires publics ou privés.

Recurrent Linear Dermatitis in a 9-Year-Old Boy

A 9-year-old boy, a native of Haiti, was referred to our department for a skin rash that recurred since age 6 years. Each outbreak had a stereotypical presentation and lasted about 7 days but recurred every 3 months. Findings of the physical examination revealed linear papular skin lesions, slightly pruriginous, on the trunk (Figure), that migrated a few centimeters per hour. General examination was unremarkable. Biological investigations showed hypereosinophilia $1.2 \times 10^9/L$. Stool examination, performed 4 times, was negative; the fifth examination revealed *Strongyloides stercoralis* larvae. The child received ivermectin, 200 µg/kg, on days 1, 2, 14, and 15. The disease was in complete remission at 6 months.

Larva currens is “racing larva” and is thought to be an allergic reaction to migrating filariform larvae. Skin features might be chronic urticaria or recurrent linear dermatitis. Stool examinations must be repeated when larva currens is suspected.¹ Because there is ongoing autoinfection (the autoinfective larvae in the patient’s stool can penetrate the perianal or buttock skin) with *Strongyloides*, manifestations can occur years after initial infection. The usual treatment is ivermectin, 200 µg/kg, but it may be necessary to repeat the treatment with high parasite loads.² ■

Antoine Finon, MD

Department of Dermatology
Unit of Pediatric Dermatology

Guillaume Desoubreaux, MD

Department of Parasitology
Division of Mycology and Tropical Medicine
CHRU Tours, France

Annabel Maruani, MD, PhD

Department of Dermatology
Unit of Pediatric Dermatology
University François Rabelais Tours
CHRU Tours, France



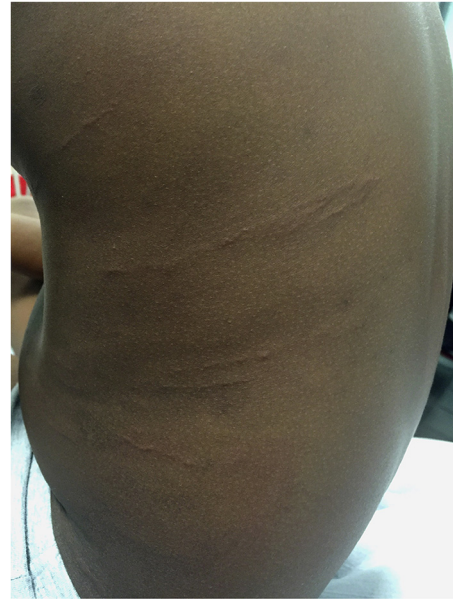

Figure. Linear and migratory papules on the left flank.

References

1. Dreyer G, Fernandes-Silva E, Alves S, Rocha A, Albuquerque R, Addiss D. Patterns of detection of *Strongyloides stercoralis* in stool specimens: implications for diagnosis and clinical trials. *J Clin Microbiol* 1996;34:2569-71.
2. Henriquez-Camacho C, Gotuzzo E, Echevarria J, White AC Jr, Terashima A, Samalvides F, et al. Ivermectin versus albendazole or thiabendazole for *Strongyloides stercoralis* infection. *Cochrane Database Syst Rev* 2016;(1):CD007745.