

Quantitative Ultrasound in Ex Vivo Fibrotic Rabbit Livers

Emilie Franceschini, Jean-Michel Escoffre, Anthony Novell, Laurent Auboire, Vanda Mendes, Yanis Bénane, Ayache Bouakaz, Olivier Basset

▶ To cite this version:

Emilie Franceschini, Jean-Michel Escoffre, Anthony Novell, Laurent Auboire, Vanda Mendes, et al.. Quantitative Ultrasound in Ex Vivo Fibrotic Rabbit Livers. Ultrasound in Medicine & Biology, 2019, 45 (7), pp.1777-1786. 10.1016/j.ultrasmedbio.2019.02.013 . hal-02200101

HAL Id: hal-02200101

https://hal.science/hal-02200101

Submitted on 31 Jul 2019

HAL is a multi-disciplinary open access archive for the deposit and dissemination of scientific research documents, whether they are published or not. The documents may come from teaching and research institutions in France or abroad, or from public or private research centers.

L'archive ouverte pluridisciplinaire **HAL**, est destinée au dépôt et à la diffusion de documents scientifiques de niveau recherche, publiés ou non, émanant des établissements d'enseignement et de recherche français ou étrangers, des laboratoires publics ou privés.

Emilie Franceschini^{a,*}, Jean-Michel Escoffre^b, Anthony Novell^b, Laurent Auboire^b, Vanda Mendes^b, Yanis M. Benane^c, Ayache Bouakaz^b, Olivier Basset^c

^aAix-Marseille Université, CNRS, Centrale Marseille, LMA, Marseille, France ^bUMR 1253, iBrain, Université de Tours, Inserm, Tours, France ^cUniv Lyon, INSA-Lyon, Université Claude Bernard Lyon 1, UJM-Saint Etienne, CNRS, Inserm, CREATIS UMR 5220, U1206, F-69621, Lyon, France

Abstract

Liver fibrosis is the common result of chronic liver disease. Diagnosis and grading liver fibrosis for patient management is mainly based on blood tests and hepatic puncture-biopsy, which is particularly invasive. Quantitative UltraSound (QUS) techniques provide insight into tissue microstructure and are based on the frequency-based analysis of the signals from biological tissues. This study aims to quantify how spectral-based QUS parameters change with fibrosis grade. The changes in QUS parameters of healthy and fibrotic rabbit liver samples were investigated and were compared to the changes in liver stiffness using shear wave elastography. Overall, the acoustic concentration (EAC) was found to decrease with increasing fibrosis grade while the effective scatterer size (ESD) was found to be higher in fibrotic livers when compared to normal liver. The result of this study indicates that the combination of three QUS parameters (stiffness, ESD and EAC) provides the best classifi-

^{*}Corresponding Author: Dr. Franceschini Emilie, Aix-Marseille Université, CNRS, Centrale Marseille, LMA, Marseille, France ; Email, franceschini@lma.cnrs-mrs.fr; Tel: +33~(0)4~84~52~42~86

cation performance, especially for classifying healthy and fibrotic livers. Keywords: Quantitative ultrasound, Backscatter coefficient, Stiffness, Fibrotic liver

1 INTRODUCTION

Liver fibrosis results from the chronic damage to the liver tissue in association with the excessive accumulation of extracellular matrix (ECM) proteins, which is a hallmark feature of a wide variety of chronic liver diseases (Bataller & Brenner 2005). In the Western lifestyle countries, the most common causes of hepatic fibrosis are chronic Hepatitis C Virus infection, nonalcoholic steatohepatitis and alcohol abuse (Pellicoro et al. 2014). The accumulation of ECM proteins, specifically the collagen, alters the architecture of hepatic tissue by forming fibrous wounds. The subsequent development of nodules of regenerating hepatocytes outlines the cirrhosis (Lee et al. 2014). This last one leads to increased intrahepatic resistance to blood flow and hepatocellular dysfunction, which induce a portal hypertension and hepatic insufficiency, respectively. 13 Hepatic puncture-biopsy is the gold standard method to stage liver fi-14 brosis, a biomarker of advanced liver disease (Lee et al. 2018). However, liver biopsy is an invasive and potentially painful technique. In addition, the heterogeneity of pathological liver tissue may lead to a selection bias of the biopsy (Fernandez-Salazar et al. 2011). In this context, several ultrasound elastography methods (such as transient elastography, acoustic radiation force impulse or shear wave elastography (SWE)) have been developed for the noninvasive assessment of liver stiffness, as a Quantitative Ultra-Sound (QUS) imaging biomarker for detection, staging, and monitoring of liver fibrosis (Tang et al. 2015). Indeed, the collagen deposition and other microstructural changes associated with hepatic fibrosis induce parenchymal

rigidity. This liver stiffness increases with higher fibrosis stages. Nowadays,

the liver stiffness is used to evaluate the gravity of liver disease, to manage treatment decision and to assess response to treatment (Bhat et al. 2017, Chen et al. 2018, Ippolito et al. 2018). Using current histological techniques with hematoxylin/eosin and picrosirius red staining, pathologists classify the different fibrosis stage using ordinal scores (i.e., from stage 0 to stage 6 with Ishak grading) while ultrasound imaging data provide a dichotomized categorization of fibrosis stages including the significant (stage≥2) and advanced (stage≥4) liver fibrosis stages (Tang, et al. 2015). This different classification observed between histological and imaging techniques might be explained by the sensitivity of both techniques. Indeed, pathologists perform a semi-quantitative analysis of the location and amount of excess collagen but also microstructural changes in the liver tissue architecture (Hui et al. 2004, Kleiner et al. 2005, Theise 2007). Such histological analysis demonstrated that there is no linear correlation between the fibrosis stage and the total amount of collagen, thus suggesting that fibrosis stage is not stated exclusively by the total collagen content (Calvaruso et al. 2009, Xu et al. 2014). Indeed, the total amount of collagen remains almost stable from the stage 0 to higher stages, until an advanced fibrosis stage is reached, subsequently the total collagen content exponentially increases. These studies clearly reported that the intra-hepatic location of collagen and the liver tissue remodeling contribute to the fibrosis stage. Consequently, the exponential relationship described between the liver stiffness and the fibrosis stage strongly suggests that ultrasound elastography is more a direct biomarker of total amount of collagen than fibrosis stage.

50

To overcome these limitations, combinations of non-invasive QUS tech-

niques can be used to improve accuracy and to provide a comprehensive assessment of different stages of liver fibrosis. Spectral-based QUS techniques using the parameterization of the backscatter coefficient (BSC) have demonstrated success in many preclinical and clinical applications for tissue characterization (Oelze & Mamou 2016). Specifically, a scattering model is fit to the measured BSC and the fit parameters can provide a meaningful description of the tissue microstructure (i.e., scatterer size, shape, scattering strength and spatial organization). One of the most popular scattering models is the spherical Gaussian model (SGM) developed by Lizzi (Lizzi et al. 1986). This model describes tissue as a random medium composed of spherical structures having continuous spherical impedance fluctuation following a spherical Gaussian curve, and yields two QUS parameters: the average effective scatterer size (ESD) and the acoustic concentration (EAC) (i.e., the product of the scatterer number density and the square of the relative impedance difference between scatterers and the surrounding medium). Some spectral-based QUS studies have been performed to characterize liver fibrosis. In clinical trials, the BSCs at the center frequency of 3 MHz were found to be higher in patients with liver cirrhosis, when compared to a healthy patient group (O'Donnell & Reilly 1985, Lu et al. 1999). In ex vivo experiments, the attenuation coefficient, sound speed and integrated backscatter coefficient with a 20 MHz pulse-echo system allowed a reasonable segregation of patient groups suffering from different fibrosis grades (Meziri et al. 2005). This study aims to quantify how spectral-based QUS parameters change with fibrosis grade. Liver fibrosis was induced by repeated subcutaneous injections of carbon tetrachloride (CCl4) in the neck of rabbits. Attenuation

and backscatter coefficients were estimated over a wide frequency range (up to 40 MHz) from fresh rabbit liver samples using the spectral difference method and the reference phantom method, respectively. The two QUS parameters (ESD and EAC) were estimated by fitting the measured BSC to an estimated BSC calculated with the SGM theoretical model. The changes in QUS parameters of healthy and fibrotic livers were investigated and were compared to the changes in liver stiffness using SWE. Finally, we evaluated whether correctly classifying fibrotic livers was possible based on these QUS estimates.

85 MATERIAL AND METHODS

86 Rabbit liver fibrosis model

All procedures were performed in accordance with French and International ethical guidelines and were approved by the National Committee for Animal Care and Ethics in Animal Experiments (No. 2016020116011353-3872). Eighteen New Zealand white male rabbits (Charles Rivers, Bois des Oncins, France) were housed in a temperature-controlled room (23°C) with 12:12-h light-dark cycle in isolation cages. Food and water were presents ad libitum.

During the injection protocol and B-mode imaging, the rabbits were anesthetized by 3% isoflurane (Isoflo, Coveto, Limoges, France) and oxygen via a facial oxygen mask in place throughout the procedure. This anesthesia was limited to 20 min, and a thermostatically controlled pad was used to maintain body temperature at about 37°C plate. The rabbits were 9 weeks old at the beginning of the experiment, weighing in average 2.5±0.2 kg. To

induce liver fibrosis, a dose of 0.2 mL/kg CCl4 (Sigma-Aldrich, St. Louis, MO) as a 50% (v/v) solution in olive oil was subcutaneously administered 101 twice a week during several successive weeks (from 3 up to 12 weeks) because 102 the grade of liver fibrosis is related to the duration of CCl4 injection (Li et 103 al. 2018). Experimentation used 18 animals divided in 5 groups. The first 4 104 groups corresponded to injection protocols of 3 weeks (n=4 rabbits), 6 weeks 105 (n=4 rabbits), 9 weeks (n=3 rabbits) and 12 weeks (n=3 rabbits), and the 106 fifth group (n=4 rabbits) were left untreated to generate control data. The 107 progression of liver fibrosis was monitored twice a week using an Acuson Se-108 quoia ultrasound system (Siemens Healthcare GmbH, Erlangen, Germany) 109 with an Acuson 15L8 ultrasound probe. An expert medical doctor (L.A.) 110 reviewed the ultrasound B-scans of healthy and fibrotic livers. 111

After liver fibrosis induction, the rabbits were euthanized under anesthesia by i.v. injection of 1 mL/kg Doléthal (Vétoquinol S.A., Magny-Vernois, France). For each rabbit, the liver was excised and immersed in degassed saline solution to be ultrasonically imaged for QUS analysis as described below. (Ex vivo study was conducted to allow high frequency measurements up to 40 MHz and to explore liver microstructure properties, as discussed later in the section "Results and Discussion".)

Shear wave elastography (SWE)

Real-time SWE was performed using an Aixplorer UltraFastTM system
(SuperSonic Imagine, Aix-en-Provence, France), equipped with a linear array
probe (SL15-4) with a center frequency of 8.5 MHz in order to determine the
liver stiffness *ex vivo*. Elasticity estimates were color-coded creating a 2D
quantitative SWE image of liver stiffness, which was shown in box form over

a conventional B-mode image. For each animal, liver stiffness measurements were acquired on all three liver lobes. For each lobe, three round regions of interest (ROIs) were placed in the box on the gray-scale ultrasound image. Liver stiffness was expressed as the mean \pm standard deviation of elastic modulus (kPa) of three liver lobes.

Spectral-based quantitative ultrasound method

High-frequency ultrasound imaging was performed using the Vevo 2100 imaging system (FUJIFILM - VisualSonics Inc, Toronto, Canada). Two linear array probes, MS250 of center frequency 20 MHz and MS550 of center frequency 40 MHz, were used in B-mode in order to estimate tissue microstructures on the three liver lobes of each rabbit. For each liver lobe, ten consecutive frames were acquired on three different locations. One frame is formed from 512 scan lines. The orientation and the position of the probe were chosen to prevent the presence of specular echoes originating from the veins or arteries in the scan plane.

For the two linear array probes, reference scans were acquired from a well-characterized reference phantom after conducting the experiments on rabbit livers with the same imaging system settings (Yao et al. 1990). The reference phantom was provided by the University of Wisconsin (WI, USA) and consisted of 6g/L of glass beads with radii ranging from 0.4 to 6 μ m in a gel-surrounding medium. The reference phantom has been characterized to measure its backscatter coefficient BSC_{ref} on the 10-40 MHz frequency bandwidth using a planar reflector and focused transducers having different center frequencies 10, 20 and 35 MHz (Chen et al. 1997). The measured BSC_{ref} magnitude was comparable with backscatter coefficient magnitudes

from rabbit liver tissues (for example, BSC_{ref}=0.0018 cm⁻¹.sr⁻¹ at 10 MHz and BSC_{ref}=0.0166 cm⁻¹.sr⁻¹ at 20 MHz). The sound speed and acoustic attenuation were quantified by the manufacturer using a standard narrow-band through-transmission substitution technique (Madsen et al. 1982). The sound speed was equal to 1535 m/s and the measured attenuation was fitted with the following function: $\alpha_{\rm ref}$ =0.055 $f^{1.544}$ dB/cm, where f is the frequency in MHz. This fitting curve is valid in the frequency range from 10 to 40 MHz.

Signal analysis for attenuation and BSC computation is performed in selected ROIs placed on the ultrasound B-mode images of liver lobe. The ROIs are drawn as large as possible with at least 200 scan lines. QUS images based on BSC analysis depict tissue properties in a system-independent manner. The reference phantom technique was employed for local attenuation and BSC estimation to account for the electromechanical system response and the depth-dependent diffraction and focusing effects of the ultrasound beam (Labyed & Bigelow 2011, Yao et al. 1990). The local attenuation α_s was first estimated using the spectral log difference method with the 40-MHz probe (Labyed & Bigelow 2011). The measured BSC_{meas} was then computed using the reference phantom technique with both 20-MHz and 40-MHz probes (Yao et al. 1990). The BSC_{meas} of the liver sample was computed as follows:

$$BSC_{meas}(f) = BSC_{ref}(f) \frac{\overline{P_{meas}}(f)}{\overline{P_{ref}}(f)} e^{4z(\alpha_{s}(f) - \alpha_{ref}(f))}$$
(1)

where f is the frequency, BSC_{ref} is the BSC of the reference phantom measured by using a planar reflector and focused transducers (as described previously); $\overline{P_{\text{meas}}}$ and $\overline{P_{\text{ref}}}$ are the power spectra for the liver sample and reference phantom at equivalent depth z. The last term (i.e., the exponential function) compensates for attenuation effects. This procedure yielded a BSC_{meas} for each probe: in the 10-30 MHz bandwidth with the MS250 probe and in the 20-40 MHz bandwidth with the MS550 probe. The resultant two BSC_{meas} could be combined to yield a single BSC_{meas} over the combined bandwidth of the two transducers (i.e., 10 - 40 MHz). More specifically, there is at least one intersection point (at frequency f_I) between the two BSC_{meas} curves within the 20-30 MHz frequency bandwidth, such that the two BSC_{meas} curves are combined by using the BSC_{meas} measured with the MS250 probe in the [10 MHz - f_I] bandwidth and the BSC_{meas} measured with the MS550 probe in the [f_I -40 MHz] bandwidth.

For each ROI, two QUS parameters, namely the ESD and EAC, were obtained by fitting the measured BSC_{meas} with the spherical Gaussian model (Insana et al. 1990). The spherical Gaussian model is based on several approximations (Born, far-field, incident plane wave, isotropic medium) for soft tissue scattering. Based on these approximations, the BSC is modeled using a spatial autocorrelation function describing the size, shape, acoustic properties and distribution of the scatterers in the medium; and is expressed as follows (Insana et al. 1990):

$$BSC_{SGM}(k) = \frac{k^4 V_s^2 n_z}{4\pi^2} e^{-2k^2 d^2} = \frac{k^4 V_s^2 n_z}{4\pi^2} e^{-0.827k^2 a^2},$$
 (2)

where k is the wavenumber, n_z is the acoustic concentration (i.e., EAC= n_z), d is the correlation distance that characterized the continuous isotropic medium and $V_s = (2\pi d^2)^{3/2}$. The effective scatterer radius a is related to the correlation distance d by setting values of V_s for a continuum model equal to the volume of an effective sphere of radius a: $V_s = (2\pi d^2)^{3/2} = (4/3)\pi a^3$ (Insana et al. 1990). The ESD has been related to the size of dominant scatterers in liver tissues (i.e., ESD=2a). The reported ESD and EAC parameters are averaged over the three measurements performed on each lobe.

179 Histopathology

Livers were fixed in the 4% formol solution (Labo-moderne, Paris, France). 180 Then, histological samples were embedded in paraffin, cut at approximately 181 5 μ m, and prepared using conventional hematoxylin/eosin and picrosirius 182 red protocols (Novaxia, Saint-Laurent Nouan, France). These tissue sections were examined by light microscopy on a Leica Diaplan microscope. Histolog-184 ical slides were reviewed by an expert hepatopathologist (Le Net Pathologist 185 Consulting, Amboise, France). The liver fibrosis was graded according to the 186 Ishak grading (Ishak et al. 1995), a grading with a 7-tier scale offering high discriminant descriptive power suitable for research purposes (Almpanis et al. 2016). 189

RESULTS AND DISCUSSION

191 Effects of CCl4 on rabbit behavior and on liver anatomy

Upon visual inspection of the rabbits, all CCl4 treated animals were generally less groomed and less active compared to untreated control group. In addition, 3 CCl4 treated animals were dead before the study ended and a significant loss of body weight (i.e., > 10% of initial body weight) was also observed in 7 out of 15 surviving animals in the first three weeks of CCl4 injection (Table 1).

In the present study, B-mode ultrasound imaging was chosen to monitor the effects of CCl4 administration on liver anatomy. During the two first weeks of CCl4 injection, neither liver failure nor behavioral anomalies (*i.e.*,

loss of appetite, dehydration, loss of body weight, breathing difficulties) was observed in all studied rabbits. However, after 3 weeks of CCl4 injection, 202 abdominal ultrasound imaging revealed an increase in the liver echogenicity 203 in all CCl4 treated animals. Figures 1(a) and 1(b) show representative Bmode images of healthy and fibrotic (grade 5) liver with 12-weeks of CCl4 205 injection. The fibrotic liver shown in Fig. 1(b) presents an accumulation 206 of fluids in the abdominal cavity, also called ascites, that suggests a hepatic 207 failure. The qualitative analysis of abdominal images from all the studied 208 rabbits should suggest that the amount of fluid in the abdominal cavity increased with the number of CCl4 injections. At the study end, the necropsy 210 confirmed the presence of ascites in the abdominal cavity of all CCl4 injected 211 animals. In addition, these rabbits had a strong discoloration of the liver 212 tissues in comparison with the control group, as it can be observed in Figs. 1(c) and 1(d).

$_{5}$ $Histopathological\ analysis$

To confirm the induction of liver fibrosis, histopathological analyzis was performed on liver tissues. As shown in Figure 2, the picrosirius red staining clearly indicates an excessive accumulation of collagen around the lobule structures confirming that the repetitive administrations of CCl4 induced liver fibrosis. Despite intra- and inter-individual variations in the liver response to CCl4 administration were observed, the amount of fibrosis was homogeneous among three liver lobes for each rabbit. In addition, minimal haemosiderosis (*i.e.*, indicator of previous hemorrhage) was present in all treated animals. Table 2 gives the relationship between the fibrosis grades and the weeks of CCl4 injection. The amount of fibrosis increases with the

duration of CCl4 injection protocol, as expected. Based on Ishak grading, the rabbit livers were classified within different grades (denoted G in the following): G0 with no fibrosis (4 rabbits), G1 (2 rabbits), G2 (2 rabbits), G3 (2 rabbits), G4 (3 rabbits) and G5 (2 rabbits). No liver cirrhosis (G6) was detected.

231 QUS parameter estimates

Typical examples of shear wave elastography images are shown in Fig. 3, and the average Young's modulus of all grades are summarized in Table 3. Young's modulus values were on the order of several thousands of Pascals and noticeably increased with the fibrosis grade, as expected. The statistical analysis using the Pearson correlation method reveals that the liver fibrosis score was positively correlated with the Young's modulus (p<0.0001), as expected.

The attenuation was found to depend linearly on frequency, within the 20-40 MHz frequency bandwidth. The mean values and standard deviation of attenuation coefficients were equal to 0.58 ± 0.13 , 0.85 ± 0.07 , 0.87 ± 0.09 , 0.83 ± 0.08 , 0.89 ± 0.07 and 0.91 ± 0.09 dB/cm/MHz for G0 (normal), G1, G2, G3, G4 and G5, respectively. Averaged attenuation coefficient was thus found to be higher in fibrotic livers. This trend correlates well with previous experimental results conducted at 20 MHz by (Meziri et al. 2005): attenuation coefficients were found to be equal to 0.76 dB/cm/MHz and 1.06 dB/cm/MHz for normal and cirrhotic livers, respectively.

Typical examples of measured BSC_{meas} are shown in Fig. 4. The BSC_{meas} magnitudes from fibrotic livers were greater than those from normal liver in the 10-22 MHz frequency bandwidth, as observed previously in the literature

(O'Donnell & Reilly 1985, Lu et al. 1999). Table 3 also displays the average and standard deviations of the spectral-QUS estimates for the fibrotic grade livers. Overall, the EAC decreased with increasing fibrosis grade and the ESD was found to be higher in fibrotic livers when compared to normal liver for both 10-20 MHz and 10-40 MHz frequency bandwidths.

The abilities of QUS parameters to differentiate among grades of fibrosis 256 were assessed using 1-way ANOVA. Statistically significant differences were 257 quantified using p values < 0.05. The p values are shown in Table 3. For 258 example, p-values for G0 versus (vs) G1 refers to the significance of QUS parameters estimated from animals with no fibrosis with G0 and fibrosis with 260 G1; and p-values for [G1-2] vs [G3-5] refers to the significance of QUS parame-261 ters estimated from animals with moderate fibrosis with G1 and G2 (denoted 262 G1-2) and with severe fibrosis \geq G3 (denoted G3-5). The Young's modulus, ESD and EAC parameters (p value < 0.05) can be used to differentiate be-264 tween G0 and G1, and to differentiate between normal and fibrotic livers. 265 The Young's modulus and EAC parameters (p value<0.05) can be used to differentiate between moderate (G1-2) and severe (G3-5) fibrosis (but not 267 the ESD). None of the parameters enables the graduation of the fibrosis in 6 grades (from G0 to G5). Only the ESD and EAC parameters estimated at high frequencies using the 10-40 MHz could differentiate G2 and G3. 270

271 Usefulness of high frequency measurements

To our knowledge, it is the first time that high frequency measurements up to 40-MHz center frequency probe are reported in *ex vivo* livers. High frequency measurements cannot be used in real clinical condition, but are useful to obtain a more robust estimation of the scatterer size and to progress fur-

ther in the understanding of backscattering from fibrotic livers. It is very interesting to observe the frequency-dependent of the BSC_{meas} in the case of 277 normal liver that shows a peak of magnitude around 30 MHz (see black curve 278 in Fig. 4). The ESD estimated with the SGM was found to be equal to 19.5 μ m in the 10-40 MHz frequency bandwidth. However, it is known that the 280 SGM may not bring a meaningful description of the tissue microstructure in 281 the case of complex media, such as dense and/or polydisperse scattering me-282 dia (Franceschini et al. 2016). In order to better interpret this peak around 283 30 MHz, the BSC_{meas} was fitted with the polydisperse structure factor model, 284 allowing the simultaneous estimation of the scatterer diameter distribution, 285 the volume fraction and the relative impedance contrast (Franceschini et al. 286 2016). As shown in Fig. 4, the polydisperse structure factor model suggests 287 that this peak is representative of ESD \approx 28 μ m, which is quite close from the hepatocyte diameter $d \approx 26 \ \mu m$ (as deduced from the area surface of hepa-289 tocytes observed in histological slices). However, even with high frequency 290 measurements and advanced scattering models (such as the structure factor 291 model), we were not able to establish a relationship between QUS scatterer 292 property estimates and actual fibrotic liver structures. Note that the QUS parameters obtained from the structure factor model with fibrotic livers were not shown in the present study because the SGM was found to be more effi-295 cient than the structure factor model for grading the fibrotic liver (data not 296 shown). 297

Figure 5 shows typical examples of B-mode images obtained from *ex vivo* healthy and fibrotic livers using the 40-MHz center frequency probe. The B-mode images of healthy liver display hyper-echogenic structures with hexag-

onal shapes corresponding to liver lobule structures, whereas fibrotic livers show more homogeneous speckle. So the connective tissue of lobular boundaries plays also an important contribution in the scattering process, in addition to the contribution of the cellular/hepatocyte scattering. Future studies should be focused on the understanding of scattering contribution from connective tissue of lobular boundaries, collagen fibers and cellular/hepatocyte microstructure in normal and fibrotic livers, using for example acoustic models of tissue microstructure, termed impedance maps (Mamou et al. 2005, Luchies & Oelze 2005, Tamura et al. 2017)

310 Fibrosis classification based on QUS estimates

The ability of Young's modulus and spectral-QUS parameters for clas-311 sifying liver grades was studied using the Gaussian Mixture Model (GMM) 312 (McLachlan & Peel 2000). For this study, we use only the ESD and EAC 313 estimated within the 10-20 MHz bandwidth, which corresponds to a more 314 accessible frequency bandwidth in usual ultrasound devices. The classification was performed by fitting a Gaussian mixture distribution model to the N classes of the QUS data. The classification was tested for three classes (N=3): no fibrosis with G0 (4 animals), moderate fibrosis with G1 and G2 (4 318 animals) and severe fibrosis with G3, G4 and G5 (7 animals). When consider-319 ing the stiffness parameter or the tissue microstructure parameters (ESD and EAC), the classification was first performed by using all the 135 data (corresponding to 15 animals \times 3 lobes/animal \times 3 measurements/lobe). The data 322 were separated in two groups: half of the 135 data were assigned randomly to a training group, and the other half was assigned to a validation group to test the classification on the model obtained with the training group. Figures (6a-

b) represent the confusion matrices that summarize the classification results when considering the Young's modulus alone and the spectral-QUS param-327 eters alone. When combining the three QUS parameters (Young's modulus, ESD and EAC), the classification was performed by using the QUS parameters averaged over the three measurements for each studied lobe (i.e., 45 330 measurements corresponding to 15 animals \times 3 lobes/animals), because the 331 stiffness and tissue microstructure measurements were not performed on the 332 same ROI. In that case, the separation in training and validation groups was 333 not performed because of the low number of data but a classification using the leave-one-out cross-validation was used. For comparison purpose, the 335 GMM associated with the leave-one-out cross-validation was used by pro-336 cessing the same 45 averaged measurements when considering the stiffness 337 parameter alone and the spectral-QUS parameters alone. The confusion matrices obtained from leave-one-out cross-validation are given in Figs. (6c-e), 339 when using the Young's modulus alone, the spectral-QUS parameters alone, 340 and the combination of spectral-QUS parameters with Young's modulus, re-341 spectively. 342

Overall, the separation in training and validation groups allows us to better classifying the lobes when compared to the leave-one-out cross-validation (see Figs. 6a-d). It can be observed that the class G0 is always better classified ($P_c \ge 83\%$ of correctly classified lobes) when the spectral-QUS parameters (ESD and EAC) are considered, whatever the classification methods used (see Fig. 6b for the separation in training and validation groups, and see Figs. 6(d-e) for the leave-one-out cross-validation). The fibrotic livers (classes G1-2 and G3-5) are also better classified using the combination of the three QUS parameters (Young's modulus, ESD and EAC), when compared to the classifications obtained with the spectral-QUS parameters or with the Young's modulus alone (Figs. 6(c-e)).

The results obtained in the present study suggest that the combination of 354 spectral-QUS parameters with Young's modulus resulted in improved clas-355 sification compared to Young's modulus alone. Further study should be 356 conducted on in vivo livers to confirm the added value of the spectra-QUS 357 parameters for fibrosis classification. Indeed, the present study is limited to ex vivo liver samples, such that the BSC data were simply compensated for 359 liver attenuation. Challenges for in vivo application are to correctly account 360 for attenuation effects and transmission losses. Even if previous studies have 361 demonstrated the ability to accurately estimate the BSC and attenuation using the reference phantoms on clinical systems (Wirtzfeld et al. 2010, Han et al. 2017), the QUS parameter variance from in vivo application may be higher when compared to those obtained in the present ex vivo study and this could affect the classification efficiency.

Conclusion

In summary, the EAC was found to decrease with increasing fibrosis grade
and the ESD was found to be higher in fibrotic livers when compared to normal liver. The EAC parameter was shown to be more sensitive to changes
in fibrotic tissues when compared to ESD parameter, especially for differentiating between moderate (G1-2) and severe (G3-5) fibrosis. The results
reported here also suggest that ESD and EAC bring complementary information to standard stiffness measurements for fibrosis classification, since

the combination of the three QUS parameters (Young's modulus, ESD and EAC) provides the best classification performance. Further study should be performed to demonstrate the superiority of the QUS approach combining tissue microstructure and stiffness in human clinical study for classifying liver fibrosis.

380 Acknowledgements

The authors acknowledge Mrs V. Schubnel (PST Animalerie, Universit de Tours, France) for the animal experience. We are grateful for the technical support from Visualsonics. This work was supported by the French National Research Agency under grant ANR TecSan 11-008-01 (OB), and ANR-11-IDEX-0001-02 (EF) and Inserm grant (JME, AB).

- Almpanis Z, Demonakou M, Tiniakos D. Evaluation of liver fibrosis:
- "Something old, something new...". Annals of gastroenterology 2016;
- 388 29:445-53
- Bataller R, Brenner DA. Liver fibrosis. J. Clin. Invest. 2005; 115:1100-00
- Bhat M, Tazari M, Sebastiani G. Performance of transient elastogra-
- phy and serum fibrosis biomarkers for non-invasive evaluation of recur-
- rent fibrosis after liver transplantation: A meta-analysis. PLoS One 2017;
- 12:e0185192
- Calvaruso V, Burroughs AK, Standish R, Manousou P, Grillo F, Leandro
- G, Maimone S, Pleguezuelo M, Xirouchakis I, Guerrini GP, Patch D, Yu
- D, O'Beirne J, Dhillon AP. Computer-assisted image analysis of liver col-
- lagen: relationship to Ishak scoring and hepatic venous pressure gradient.
- ³⁹⁸ Hepatology 2009; 49:1236-44
- Chen SH, Lai HC, Chiang IP, Su WP, Lin CH, Kao JT, Chuang PH,
- Hsu WF, Wang HW, Chen HY, Huang GT, Peng CY. Changes in liver
- stiffness measurement using acoustic radiation force impulse elastography
- after antiviral therapy in patients with chronic hepatitis C. PLoS One 2018;
- 403 13:e0190455
- 404 Chen X, Phillips D, Schwarz KQ, Mottley JG, Parker KJ. The measure-
- ment of backscatter coefficient from a broadband pulse-echo system: a new
- formulation. IEEE Trans Ultras Ferroelectr Freq Control 1997; 44:515-25
- Fernandez-Salazar L, Velayos B, Aller R, Lozano F, Garrote JA, Gon-
- zalez JM. Percutaneous liver biopsy: patients' point of view. Scand. J.
- 409 Gastroenterol. 2011; 46:727-31.
- Franceschini E, de Monchy R, Mamou J. Quantitative characterization of

- tissue microstructure in concentrated cell pellet biophantoms based on the
- structure factor model. IEEE Trans Ultras Ferroelectr Freq Control 2016;
- 63:1321-1334.
- Han A, Andre MP, Erdman JW, Loomba R, Sirlin CB, O'Brien WD. Re-
- peatability and reproducibility of a clinically based QUS phantom study
- and methodologies. IEEE Trans Ultras Ferroelectr Freq Control 2017;
- 417 64:218-231
- Hui AY, Liew CT, Go MY, Chim AM, Chan HL, Leung NW, Sung JJ.
- Quantitative assessment of fibrosis in liver biopsies from patients with
- chronic hepatitis B. Liver Int 2004; 24:611-8
- Insana MF, Wagner RF, Brown DG, Hall TJ. Describing small-scale struc-
- ture in random media using pulse-echo ultrasound. The Journal of the
- Acoustical Society of America 1990; 87:179-92
- Ippolito D, Schiavone V, Talei Franzesi CR, Casiraghi AS, Drago SG,
- Riva L, Sironi S. Real-time elastography: Noninvasive diagnostic tool in
- the evaluation of liver stiffness in patients with chronic viral hepatitis, cor-
- relation with histological examination. Dig Dis 2018:1-9
- Ishak K, Baptista A, Bianchi L, Callea F, De Groote J, Gudat F, Denk
- H, Desmet V, Korb G, MacSween RN, Philips J, Portmann BG, Poulsen
- 430 H, Scheuer PJ, Schmid M, Thaler H. Histological grading and staging of
- chronic hepatitis. Journal of hepatology 1995; 22:696-9
- Kleiner DE, Brunt EM, Van Natta M, Behling C, Contos MJ, Cummings
- OW, Ferrell LD, Liu YC, Torbenson MS, Unalp-Arida A, Yeh M, Mc-
- Cullough AJ, Sanyal AJ, Nonalcoholic Steatohepatitis Clinical Research
- N. Design and validation of a histological scoring system for nonalcoholic

- fatty liver disease. Hepatology 2005; 41:1313-21
- Labyed Y, Bigelow TA. A theoretical comparison of attenuation measure-
- ment techniques from backscattered ultrasound echoes. J Acoust Soc Am
- 2011; 129:2316-24
- Lee S-J, Kim K-H, Park K-K. Mechanisms of fibrogenesis in liver cirrho-
- sis: The molecular aspects of epithelial-mesenchymal transition. World J
- Hepatol 2014; 6:207-16
- Li RK, Ren XP, Yan FH, Qiang JW, Lin HM, Tao W, Zhao HF, Chen
- WB. Liver fibrosis detection and staging: a comparative study of T1rho
- MR imaging and 2D real-time shear-wave elastography. Abdominal radi-
- ology 2018; 43:1713-1722
- Lizzi FL, Ostromogilsky M, Feleppa EJ, Rorke MC, Yaremko MM. Rela-
- tionship of ultrasonic spectral parameters to features of tissue microstruc-
- ture. IEEE Trans Ultrason Ferroelect Freq Contr. 1986; 33:319-329
- Lu ZF, Zagzebski JA, Lee FT. Ultrasound backscatter and attenuation in
- human liver with diffuse disease. Ultrasound Med. Biol. 1999; 25:1047-1054
- Luchies A, Oelze ML, Using two-dimensional impedance maps to study
- weak scattering in sparse random media, J Acoust Soc Am 2016; 139:1557-
- 454 1564.
- McLachlan G, Peel D. Finite Mixture Models. Hoboken, NJ: John Wiley
- 456 & Sons, Inc., 2000.
- Madsen EL, Zagzebski JA, Insana MF, Burke TM, Frank G. Ultrasonically
- tissue-mimicking liver including the frequency dependence of backscatter.
- 459 Med Phys 1982; 9:703-10
- Mamou J, Oelze ML, O'Brien WD, Zachary JF. Identifying ultrasonic

- scattering sites from three-dimensional impedance maps. J. Acoust. Soc.
- 462 Am. 2005; 117: 413-423.
- Meziri M, Pereira WCA, Abdelwahab A, Degott C, Laugier P. In vitro
- chronic hepatic disease characterization with a multiparametric ultrasonic
- approach, Ultrasonics 2005: 43:305-313
- Oelze M, Mamou J. Review of quantitative ultrasound: envelope statistics
- and backscatter coefficient imaging and contributions to diagnostic ultra-
- sound, IEEE Trans Ultrason Ferroelect Freq Contr. 2016; 63:336-351
- O'Donnell M, Reilly HF. Clinical evaluation of the B scan. IEEE Trans.
- 470 Sonics and Ultrasonics 1985; SU-32:450-457
- Pellicoro A, Ramachandran P, Iredale JP, Fallowfield JA. Liver fibrosis
- and repair: immune regulation of wound healing in a solid organ. Nat.
- Rev. Immunol. 2014; 14:181-94
- Tang A, Cloutier G, Szeverenyi NM, Sirlin CB. Ultrasound Elastography
- and MR Elastography for Assessing Liver Fibrosis: Part 1, Principles and
- Techniques. AJR Am J Roentgenol 2015; 205:22-32
- Tang A, Cloutier G, Szeverenyi NM, Sirlin CB. Ultrasound Elastogra-
- phy and MR Elastography for Assessing Liver Fibrosis: Part 2, Diagnostic
- Performance, Confounders, and Future Directions. AJR Am J Roentgenol
- 2015; 205:33-40
- Tamura K, Franceschini E, Mamou J, Yamaguchi T. Structure factor
- model-based approach for analyzing two-dimensional impedance map and
- studying scattering from polydisperse dense media, IEEE International Ul-
- trasonics Symposium 2017, 10.1109/ULTSYM.2017.8092125
- Theise ND. Liver biopsy assessment in chronic viral hepatitis: a personal,

- practical approach. Mod Pathol 2007; 20 Suppl 1:S3-14
- Wirtzfeld LA, Cross-imaging platform comparison of ultrasonic backscat-
- ter coefficient measurements of live rat tumors. J Ultrasound Med 2010;
- 489 29:11171123.
- Xu S, Wang Y, Tai DCS, Wang S, Cheng CL, Peng Q, Yan J, Chen Y,
- Sun J, Liang X, Zhu Y, Rajapakse JC, Welsch RE, So PTC, Wee A, Hou
- J, Yu H. qFibrosis: a fully-quantitative innovative method incorporating
- histological features to facilitate accurate fibrosis scoring in animal model
- and chronic hepatitis B patients. Journal of hepatology 2014; 61:260-69
- Yao LX, Zagzebski JA, Madsen EL. Backscatter coefficient measurements
- using a reference phantom to extract depth-dependent instrumentation
- factors. Ultrasonic imaging 1990; 12:58-70.

498 Tables

500

⁴⁹⁹ Table 1: Effect of CCl4 on survival and loss of body weight.

Loss of body weight

	(>10% i		
Weeks of CCl4	≤ 3 weeks	Study	
injection	of CCl4	end	Survival
0	0/4	0/4	4/4
3	$1/2^a$	$0/2^a$	2/4
6	$0/3^{b}$	$0/3^b$	3/4
9	3/3	0/3	3/3
12	3/3	0/3	3/3

 $[^]a\mathrm{Two}$ or $^b\mathrm{one}$ rabbits are dead before the third week of CCl4 injection.

Table 2: Grade of fibrosis in the liver according to the Ishak grading.

5	0	2

Weeks of CCl4 injection	0	3	6	9	12
Number of rabbits	4	2	3	3	3
Grade 0 (control)	4	-	-	-	-
Grade 1	-	2	-	-	-
Grade 2	-	-	2	-	-
Grade 3	-	-	1	1	-
Grade 4	-	-	-	1	2
${\rm Grade}\ 5$	-	-	-	1	1
Grade 6 (cirrhosis)	-	-	-	-	-

Table 3: Mean and standard deviation of QUS parameters (Young's modulus, ESD and EAC) estimated for different fibrosis grades and their statistical significance.

507

Fibrosis	Young's	QUS param	eters 10-20 MHz	QUS parameters 10-40 MHz		
grade	modulus	ESD	EAC	ESD	EAC	
	(kPa)	$(\mu \mathrm{m})$	$(\mathrm{dB/cm^3})$	$(\mu \mathrm{m})$	$(\mathrm{dB/cm^3})$	
Grade 0	5.89 ± 1.34	22.6 ± 1.9	49.0 ± 2.3	19.5 ± 1.2	52.3 ± 1.3	
Grade 1	7.93 ± 1.62	34.9 ± 2.4	45.9 ± 1.5	26.7 ± 0.7	50.6 ± 1.0	
Grade 2	9.25 ± 1.76	31.8 ± 2.4	45.7 ± 1.8	25.0 ± 1.2	50.4 ± 0.5	
Grade 3	10.07 ± 1.83	31.0 ± 1.6	44.7 ± 0.8	26.1 ± 0.9	47.5 ± 0.9	
Grade 4	11.46 ± 1.94	33.6 ± 3.0	44.6 ± 1.1	26.1 ± 2.0	48.9 ± 1.0	
Grade 5	12.99 ± 2.07	33.4 ± 3.1	43.9 ± 1.3	25.9 ± 1.3	48.3 ± 0.7	
p-values						
G0 vs G1	0.0026	0.0001	0.0320	0.0001	0.0135	
G0 vs [G1-2]	0.0000	0.0000	0.0068	0.0000	0.0001	
G0 vs [G3-5]	0.0000	0.0000	0.0000	0.0000	0.0000	
[G1-2] vs [G3-5]	0.0000	0.5926	0.0484	0.9559	0.0000	
G2 vs G3	0.3939	0.6991	0.3939	0.0931	0.0022	

8 Figure Captions

- Figure 1: In vivo and ex vivo observations of healthy and fibrotic livers.

 Representative anatomical ultrasound images of healthy (a) and fibrotic

 (grade 5) liver (b). Representative macroscopic images of healthy (c)

 and fibrotic (grade 5) liver (d).
- Figure 2: Examples of histological images of healthy and fibrotic livers
 stained using hematoxylin/eosin and picrosirius red.
- Figure 3: Representative shear wave elastography images of *ex vivo* healthy and fibrotic livers.
- Figure 4: Typical examples of measured BSCs from $ex\ vivo$ healthy and fibrotic livers using the two probes of center frequencies 20-MHz and 40-MHz. Also represented are the fitted curves with the SGM (dotted line) and with the polydisperse Structure Factor Model SFM (dashed line) for the healthy liver. The SGM estimates the ESD and EAC, whereas the polydisperse SFM estimates the scatterer size distribution, the volume fraction ϕ and the relative impedance difference γ_z .
- Figure 5: Representative B-mode images obtained from *ex vivo* healthy and fibrotic livers using the probe of center frequency 40-MHz.
- Figure 6: (a) and (b) Confusion matrices obtained from the separation in training and validation groups when considering the Young's modulus E alone and the spectral-QUS parameters alone. (c), (d) and (e) Confusion matrices obtained from the leave-one-out cross-validation when considering the Young's modulus E alone, the spectral-QUS parameters

alone and the combination of spectral-QUS parameters with Young's modulus. Also given are the percentages of correctly classified lobes, denoted P_c .

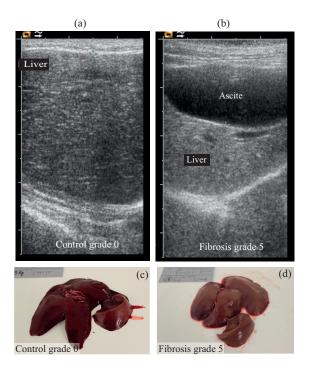

Figure 1: In vivo and ex vivo observations of healthy and fibrotic (grade 5) livers. Representative anatomical ultrasound images of healthy (a) and fibrotic liver (b). Representative macroscopic images of healthy (c) and fibrotic liver (d).

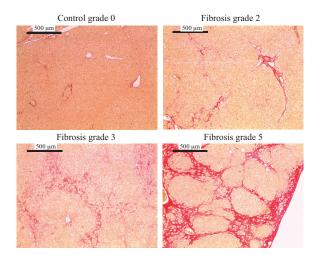

Figure 2: Examples of histological images of healthy and fibrotic livers stained using hematoxylin/eosin and picrosirius red.

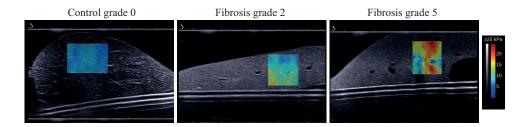

Figure 3: Representative shear wave elastography images of $ex\ vivo$ healthy and fibrotic livers.

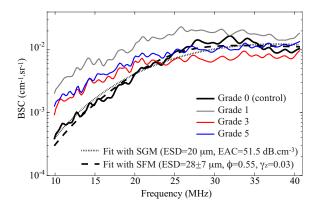

Figure 4: Typical examples of measured BSCs from $ex\ vivo$ healthy and fibrotic livers using the two probes of center frequencies 20-MHz and 40-MHz. Also represented are the fitted curves with the SGM (dotted line) and with the polydisperse Structure Factor Model SFM (dashed line) for the healthy liver. The SGM estimates the ESD and EAC, whereas the polydisperse SFM estimates the scatterer size distribution, the volume fraction ϕ and the relative impedance difference γ_z .

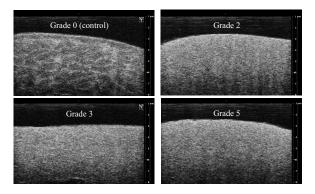

Figure 5: Representative B-mode images obtained from $ex\ vivo$ healthy and fibrotic livers using the probe of center frequency 40-MHz.

a) Young's modulus ${\cal E}$									b) ESD and EAC (10-20 MHz)					
Assigned			_	_		Assigned								
		G0	G1	-2	G3-5	P_c				G0	G1-2	G3-5	P_c	
<u></u>	G0	14	4	ļ	0	77.8%] [Actua	G0	18	0	0	100%	
Actual	G1-2	0	1:	5	3	83.3%			G1-2	0	12	6	66.7%	
A	G3-5	0	4	-	27	87.1%	1		G3-5	0	7	24	77.4%	
c) Young's modulus E d) ESD and EAC (10-20 MHz)												MHz)		
		Α	Assi	gne	ed	D				Assigned				
		G0	G1	-2	G3-5	P_c				G0	G1-2	G3-5	P_c	
<u>_</u>	G0	8	4	ļ	0	66.7%] [<u></u>	G0	10	0	2	83.3%	
Actual	G1-2	0	1	1	1	91.7%		Actual	G1-2	0	7	5	58.3%	
A	G3-5	0	7	7	14	66.7%	A	⋖	G3-5	0	8	13	61.9%	
e) Young's modulus E, ESD and EAC (10-20 MHz)														
	A						Assi	gn	ed					
						G1	-2	G3-5	P_c					
				a	G0	12	(0	0	100%	5			
				Actual	G1-2	0	1	1	1	91.7%	ó			
G3-5 0				-	7	14	66.7%	ó						

Figure 6: (a) and (b) Confusion matrices obtained from the separation in training and validation groups when considering the Young's modulus E alone and the spectral-QUS parameters alone. (c), (d) and (e) Confusion matrices obtained from the leave-one-out cross-validation when considering the Young's modulus E alone, the spectral-QUS parameters alone and the combination of spectral-QUS parameters with Young's modulus. Also given are the percentages of correctly classified lobes, denoted P_c .