

## Case 264

Noëlle Cartayrade, Franck Lapègue, Zoé Cambon, Nicolas Sans, Marie Faruch

### ▶ To cite this version:

Noëlle Cartayrade, Franck Lapègue, Zoé Cambon, Nicolas Sans, Marie Faruch. Case 264. Radiology, 2018, 289 (3), pp.873-875. 10.1148/radiol.2018162093 . hal-02135122

HAL Id: hal-02135122

https://hal.science/hal-02135122

Submitted on 21 May 2019

**HAL** is a multi-disciplinary open access archive for the deposit and dissemination of scientific research documents, whether they are published or not. The documents may come from teaching and research institutions in France or abroad, or from public or private research centers. L'archive ouverte pluridisciplinaire **HAL**, est destinée au dépôt et à la diffusion de documents scientifiques de niveau recherche, publiés ou non, émanant des établissements d'enseignement et de recherche français ou étrangers, des laboratoires publics ou privés.



# Open Archive Toulouse Archive Ouverte (OATAO)

OATAO is an open access repository that collects the work of some Toulouse researchers and makes it freely available over the web where possible.

This is an author's version published in: https://oatao.univ-toulouse.fr/23085

Official URL: https://doi.org/10.1148/radiol.2018162093

### To cite this version:

Cartayrade, Noëlle and Lapègue, Franck and Cambon, Zoé and Sans, Nicolas and Faruch, Marie *Case 264*. (2018) Radiology, 289 (3). 873-875. ISSN 0033-8419

Any correspondence concerning this service should be sent to the repository administrator:  $\underline{\text{tech-oatao@listes-diff.inp-toulouse.fr}}$ 

## **Case 264**

Noëlle Cartayrade, MD • Franck Lapègue, MD • Zoé Cambon, MD • Nicolas Sans, MD, PhD • Marie Faruch, MD

From the Department of Radiology, CHU Toulouse-Purpan, Place du docteur Baylac, 31059 Toulouse Cedex 9, France.

Address correspondence to N.C. (e-mail: noelle.cartayrade@gmail.com).

Conflicts of interest are listed at the end of this article.

**History** A 28-year-old woman presented to the emergency department with painful swelling of the third finger on her right hand, which developed quickly. She had no relevant medical or surgical history. Her pain was worse at night, with stiffness decreasing during the morning. Clinical examination revealed generalized swelling of the third finger, cyanotic skin, and fingernail splitting on the second finger of the left hand (Fig 1). Laboratory test results were normal, with no evidence of inflammatory disease. Radiographs of both hands were obtained (Fig 2). CT scanning (Fig 3) and MRI (Fig 4) were also performed.

## 2018 Diagnosis Please Learning Objectives

In submitting a diagnosis for this case, participants demonstrate the ability to

- Recognize normal and abnormal findings as presented in the diagnostic images
- Identify pathologic conditions indicated in the diagnostic images
- Use clinical reasoning skills to generate a list of differential diagnoses

#### Accreditation and Designation Statement

The RSNA is accredited by the Accreditation Council for Continuing Medical Education (ACCME) to provide continuing medical education for physicians. The RSNA designates this journal-based CME activity for a maximum of 1.0 AMA PRA Category 1 Credit. Physicians should claim only the credit commensurate with the extent of their participation in the activity.

#### Disclosure Statement

The ACCME requires that the RSNA, as an accredited provider of CME, obtain signed disclosure statements from authors, editors, and reviewers for this case. For this educational activity the authors, editors, and reviewers have indicated that they have no relevant relationships to disclose.

### Submit Diagnosis

Submit the most likely diagnosis to http://rsna.org/dxplease (use only for submission of diagnosis). Select the case from the Active Case List for which you are submitting a diagnosis. Only one case, one name, and one diagnosis per e-mail submission. Multiple diagnoses and multiple submissions will not be considered. Deadline: Midnight U.S. Central Time, February 10, 2019. Answer will appear in the April 2019 issue. Authors wishing to submit cases for Diagnosis Please should first write to the Editor to obtain approval for the case and further information.

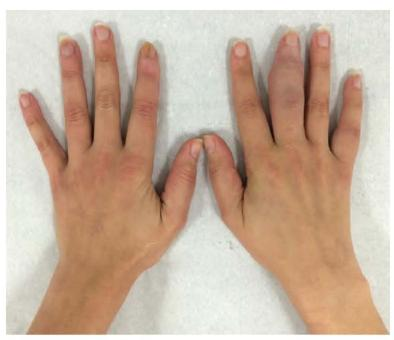

Figure 1: Photograph shows both of the patient's hands.

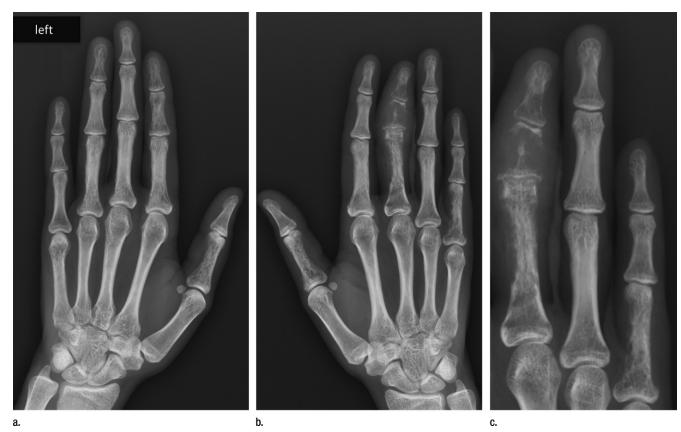

Figure 2: (a, b) Anteroposterior radiographs of the left (a) and right (b) hands. (c) Close-up view of the last three fingers of the right hand.

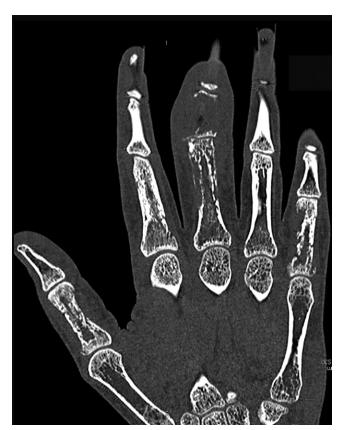

**Figure 3:** Coronal reconstructed CT image of the right hand obtained with the bone window setting.

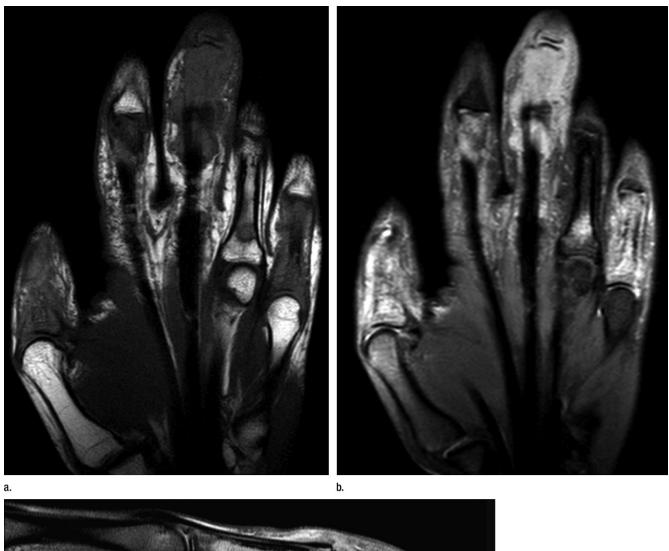

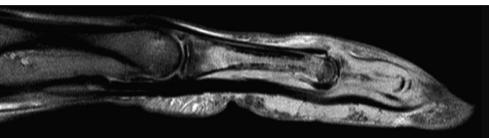

c.

**Figure 4:** (a) Coronal T1-weighted (repetition time msec/echo time msec, 508/20) MR image of the right hand. (b) Coronal proton-density fat-suppressed (2357/30) MR image of the right hand. (c) Sagittal gadolinium-enhanced fat-suppressed T1-weighted (658/20) MR image of the third finger on the right hand.

**Disclosures of Conflicts of Interest:** N.C. disclosed no relevant relationships. **F.L.** disclosed no relevant relationships. **Z.C.** disclosed no relevant relationships. **N.S.** disclosed no relevant relationships.