Figure 2 : Cross evolution of mediolateral episiotomy annual and OASI annual rates in case of operative delivery from 2005 to 2015



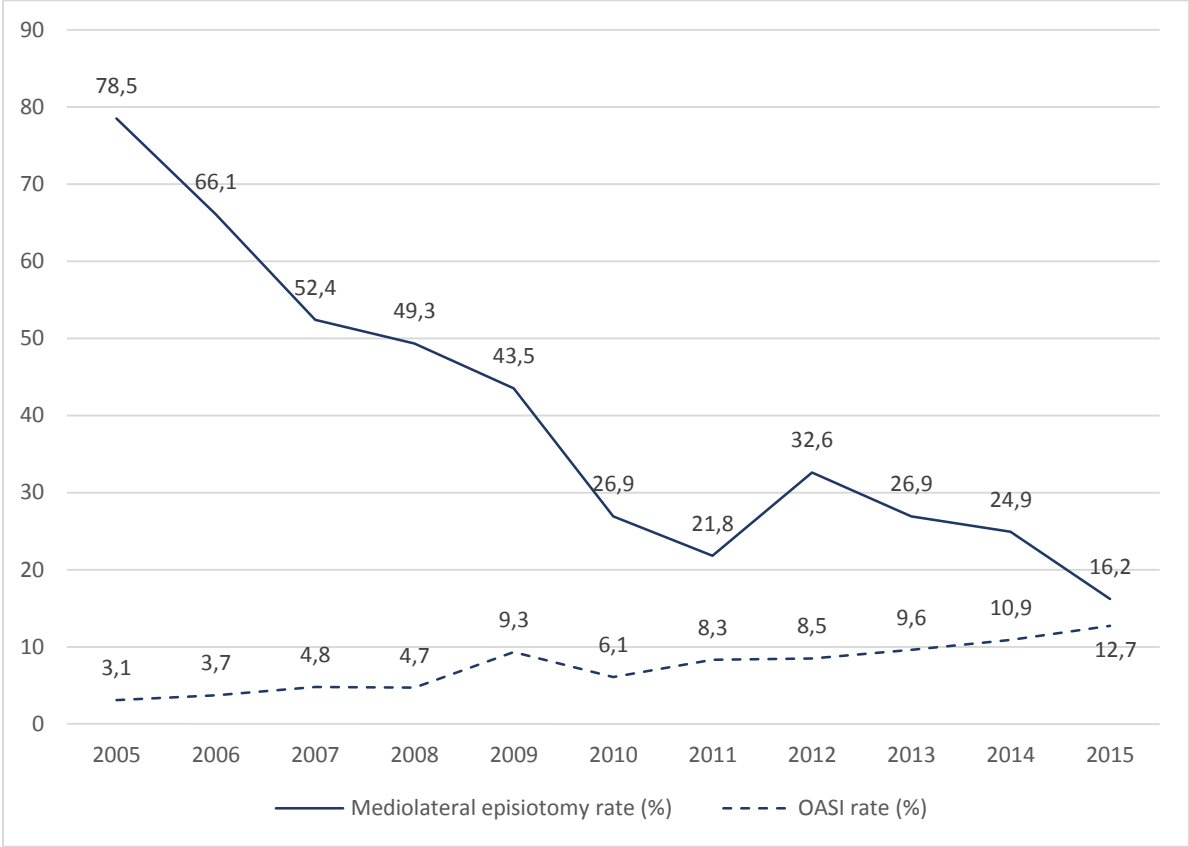

OASI : Obstetric Anal Sphincter Injury