



A 3-year follow-up study of enhancing and non-enhancing multiple sclerosis (MS) lesions in MS patients demonstrating clinically isolated syndrome (CIS) using a multi-compartment T2 relaxometry (MCT2) model

Sudhanya Chatterjee, Olivier Commowick, Onur Afacan, Benoît Combès, Anne Kerbrat, Simon K Warfield, Christian Barillot

► To cite this version:

Sudhanya Chatterjee, Olivier Commowick, Onur Afacan, Benoît Combès, Anne Kerbrat, et al.. A 3-year follow-up study of enhancing and non-enhancing multiple sclerosis (MS) lesions in MS patients demonstrating clinically isolated syndrome (CIS) using a multi-compartment T2 relaxometry (MCT2) model. ISMRM Annual Meeting 2018, Jun 2018, Paris, France. pp.1-5. hal-01821694

HAL Id: hal-01821694

<https://hal.science/hal-01821694>

Submitted on 22 Jun 2018

HAL is a multi-disciplinary open access archive for the deposit and dissemination of scientific research documents, whether they are published or not. The documents may come from teaching and research institutions in France or abroad, or from public or private research centers.

L'archive ouverte pluridisciplinaire **HAL**, est destinée au dépôt et à la diffusion de documents scientifiques de niveau recherche, publiés ou non, émanant des établissements d'enseignement et de recherche français ou étrangers, des laboratoires publics ou privés.

A 3-year follow-up study of enhancing and non-enhancing multiple sclerosis (MS) lesions in MS patients demonstrating clinically isolated syndrome (CIS) using a multi-compartment T2 relaxometry (MCT2) model

Sudhanya Chatterjee¹, Olivier Commowick¹, Onur Afacan³, Benoit Combès¹, Anne Kerbrat^{1,2},

Simon K. Warfield³, Christian Barillot¹

¹University of Rennes, INRIA, CNRS, INSERM, IRISA UMR 6074, VISAGES ERL U-1228, F-35000 Rennes, France

²Department of Neurology, Rennes University Hospital, Rennes, France

³CRL, Boston Children's Hospital, Department of Radiology, 300 Longwood Avenue, WB215, Boston, MA 02115, USA

Synopsis:

Obtaining information on condition of tissue microstructures (such as myelin, intra/extra cellular cells, free water) can provide important insights into MS lesion. However, MRI voxels are heterogeneous in terms of tissue microstructure due to the limited imaging resolution owing to existing physical limitations of MRI scanners. Here we evaluated a multi-compartment T2 relaxometry model and then use it to study the evolution of enhancing (USPIO and gadolinium positive) and non-enhancing lesions in 6 MS patients with CIS characteristics over a period 3 years with 7 follow-up scans post baseline.

Introduction:

Demyelination occurs at the onset of MS accompanied by macrophage intervention^{1,2}. This is followed by axonal damage. Continuous tissue injuries cause inflammation in lesion affected regions of the brain. Advanced MRI techniques such as T2 multi-echo MRI sequences and diffusion imaging can help obtain brain tissue microstructure information.

Myelin, intra/extra-cellular fluids, and free water can be distinguished on the basis of their T2 relaxation times³. Myelin has a very short-T2³ and its presence in WM is quantified by a variety of approaches³⁻⁷. The most popular approach is to obtain the water fraction (WF) corresponding to myelin (myelin water fraction (MWF)) in a tissue³⁻⁷ from a multi-echo spin echo (SE) T2 MRI. However, since MWF is a relative measure, a decrease or increase in it only conveys a part of the information. In this work we use a multi-compartment T2 relaxometry (MCT2) model⁸ to obtain WF corresponding to tissues with short-, medium- and high-T2 relaxation times. We perform test-retest experiments on 4 healthy controls (HC) to demonstrate the reproducibility of the WF estimates obtained from this model. A 3-year follow-up study is performed on 6 MS patients demonstrating clinically isolated syndrome (CIS). We study evolution of WFs in enhancing and non-enhancing MS lesions in white matter (WM).

Method and materials:

MCT2 model:

In the MCT2 model⁸, the T2 space is modeled as a weighted mixture of three continuous Gaussian probability density functions representing the three T2 relaxometry compartments with short, medium and high decaying components with respect to their T2 relaxation times. The short-T2 WF (WF_S) provides information on myelin³ and highly myelinated axons¹⁰ in WM. The medium-T2 WF (WF_M) correspond to the intra/extra-cellular matters^{3,10}. The high-T2 WF (WF_H) correspond to cerebrospinal fluids and inflammation in WM due to lesions.

Reproducibility study:

Test-retest scans were performed for 4 HC. Average values in 8 WM ROIs were computed. A Bland-Altman plot was observed for assessing the reproducibility of the WF estimates. Similar to a previous study¹³ we used this approach to obtain the reproducibility threshold value of WF estimates.

Data: 3T MRI scanner, first echo time (TE)=9ms, echo spacing (Δ TE)=9ms repetition time (TR)=2030ms, number of echoes (n_{echoes})=32, voxel dimensions (v_d)=1.64x1.64x4mm³. All images were registered^{11,12} to a common T2-weighted image.

MS lesion study:

Six MS patients demonstrating CIS condition were scanned at the baseline, and follow-up scans at month-{3,6,9,12,18,24,36}. The median age of patients included in this study was 28.5 years (at baseline) and there were equal number of male and female subjects. T2 relaxometry data: 3T MRI scanner, first TE=13.8ms, Δ TE=13.8ms, TR=4530ms, n_{echoes} =7, v_d =1.3x1.3x3mm³, acquisition time=7minutes. For months-{0,3,6,9}: transverse SE T1-weighted images (1x1x3mm³) were acquired before and after USPIO infusion (SHU-555C;40 μ mol Fe/kg body weight over 30minutes) for obtaining USPIO enhanced lesions. A scan was done 24 hours later to obtain post-USPIO enhancement images. Transverse SE T1-weighted images (1x1x3mm³) post gadolinium contrast agent infusion (0.1mmol/kg gadopentetate dimeglumine) were acquired to find gadolinium enhanced lesions.

Following lesion types¹⁴ were studied:

- (U+): Appear on post-contrast USPIO and Gadolinium scans.
- (Gd+): Appears on post-contrast Gadolinium scan, but not in (U+).
- (L-): MS lesion ROI not in (Gd+) and (U+).
- (E+): These are enhancing lesions and appear on (Gd+) or (U+)

All images are registered to 3D-FLAIR image (1x1x1mm³) acquired at the baseline. We analyzed 111(L-), 23(Gd+) and 6(U+) lesions.

We studied percentage of lesions in each type that underwent changes above the reproducibility threshold between an acquisition and its follow-up, and the evolution of MCT2 WF estimated over a period of 36 months.

The protocols were approved by the institutional review board of Rennes University Hospital, and all participants gave their written consent.

Results and discussion:

Figure-1 shows WF maps of a healthy control.

The reproducibility results (refer Figure-2) show that the 95% limits of agreement (LoA) for both WF_s and WF_M are 0.013.

The percentage of lesions (PoL) undergoing change in WF_s above LoA (refer Figure-3(a)) are relatively smaller for (L-) than (E+) lesions. The percentage of lesions undergoing change in WF_s (refer Figure-3(a) and 3(c)) above LoA reduce after 6 months. In general, (L-) have lesser PoL undergoing change above AoL as compared to (Gd+) and (U+).

The evolution of WFs in each lesion type is shown in Figure-4.

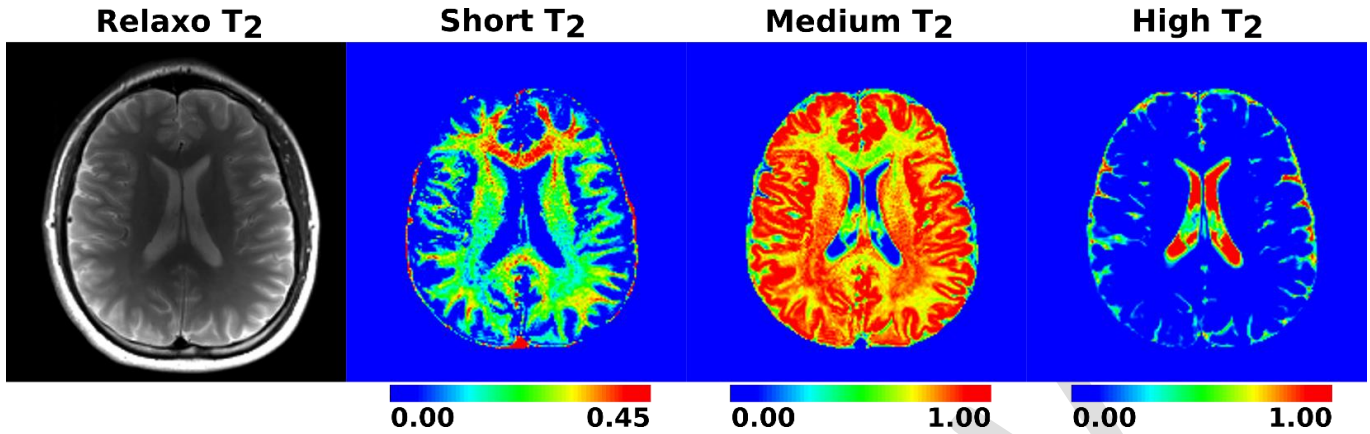

Figure 1: Water fractions estimated for a healthy volunteer. Water fraction maps estimated appear normal for a healthy subject, such as the genu has higher short-T2 water fraction values than the frontal white matter.

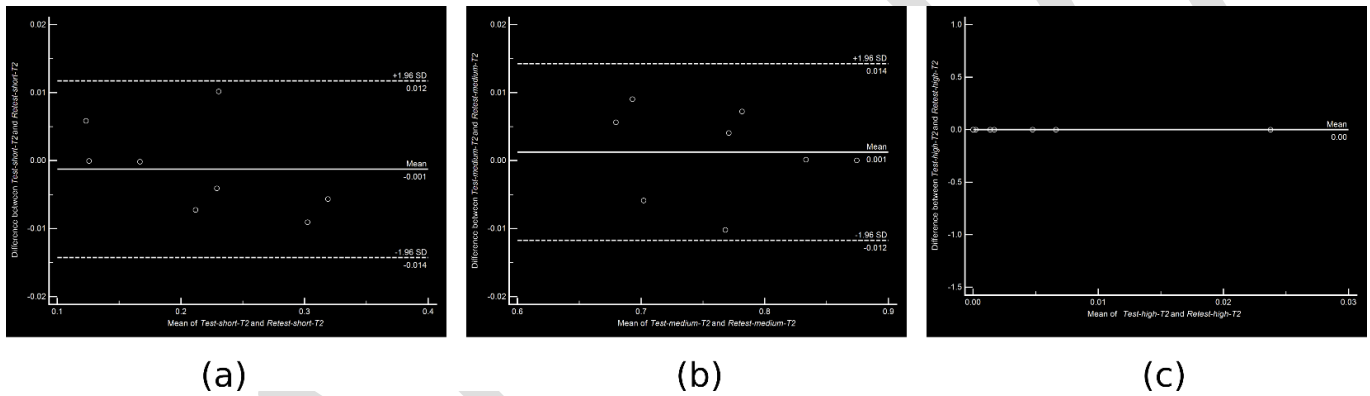

Figure 2: Bland-Altman plots for test-retest experiments for (a) short-T2, (b) medium-T2 and (c) high-T2 water fraction estimations for 8 white matter ROIs in 4 healthy controls. Results shows a high agreement between the test-retest experiments with limits of agreement (LoA) being 0.013 for short-T2 and medium-T2 WF test-retest estimations. The high-T2 water fraction estimation are in perfect agreement.

Conclusion:

(U+) lesions showed higher variation in initial months as compared to (Gd+) and (L-). The MCT2⁸ estimates are reproducible and provided insights into the lesion that corroborate with pathological studies² of MS lesions. In future we intend to perform more rigorous statistical analysis to evaluate if the MCT2 estimates can significantly differentiate among lesion groups studied in this abstract.

Acknowledgements:

MRI data acquisition was supported by the Neurinfo MRI research facility from the University of Rennes I. Neurinfo is granted by the the European Union (FEDER), the French State, the Brittany Council, Rennes Metropole, Inria, Inserm and the University Hospital of Rennes. This research was also supported in part by the grants NIH R01 EB019483 and NIH R01 NS079788.

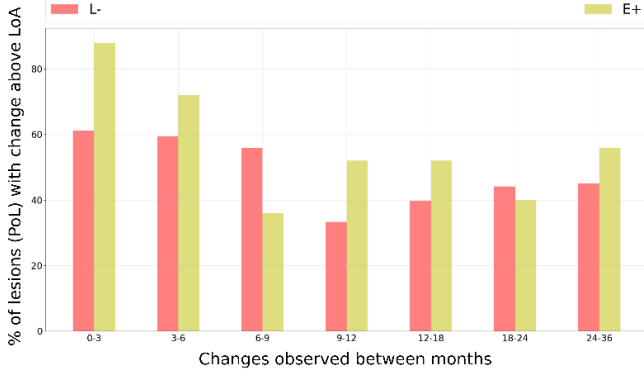

(a)

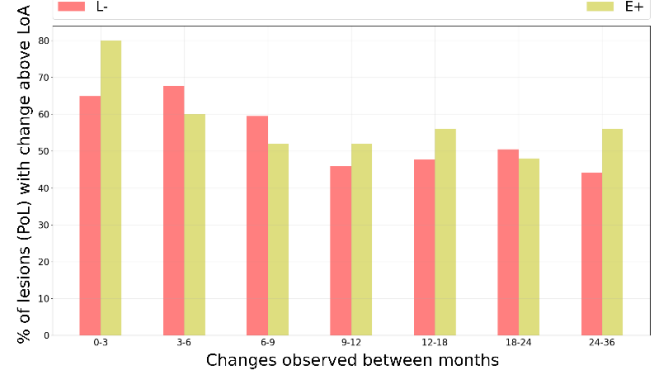

(b)

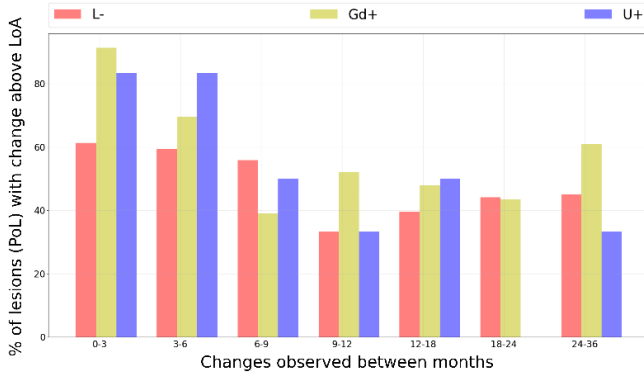

(c)

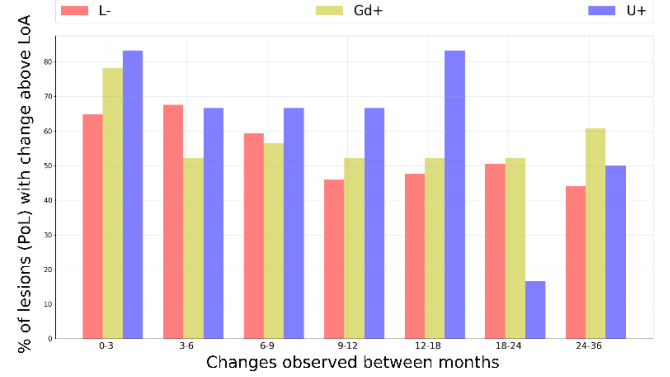

(d)

Figure 3: Percentage of Lesions (PoL) undergoing change in water fraction (WF) more than the limit of agreement (LoA) found from the Bland-Altman plots in Figure-2 are shown here. The x-axis shows the duration (in months) between which the changes were computed. Comparison in PoL change above LoA for (a) Short-T2 WF and (b) medium-T2 WF for (L-) and (E+) lesions. Comparison in PoL change above LoA for (c) Short-T2 WF and (d) medium-T2 WF for (L-), (U+) and (Gd+) lesions. Higher PoL in (E+) having WF_M above LoA might be an indication of increased extra-cellular matter (as macrophage) interventions in early lesions.

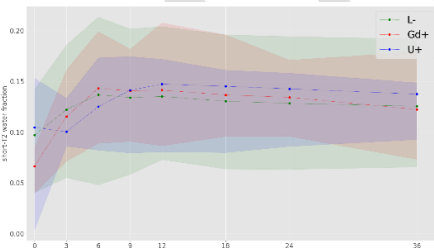

(a)

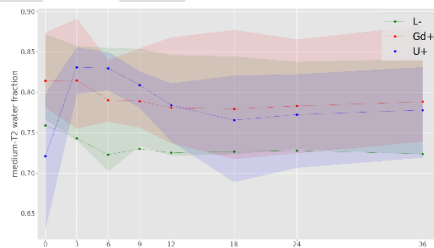

(b)

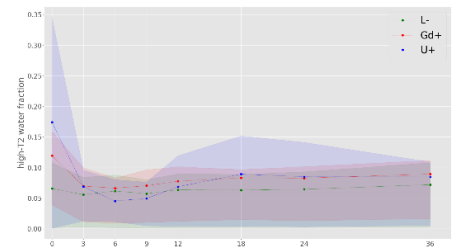

(c)

Figure 4: Evolution of (a) short-T2 (WF_S), (b) medium-T2 (WF_M) and (c) high-T2 (WF_H) water fraction in (L-), (Gd+) and (U+) lesion over a period of 36 months. The WF_S values of (U+) lesions increase after month-6 compared to (Gd+) and (L-) lesions, indicating a delayed remyelination. This might be explained as (U+) lesions are in an earlier stage compared to (Gd+) and (L-) and hence have a delayed recovery. The high WF_M values in (U+) might be attributed to the known increased extra-cellular matter presence in early lesions. By the end of month-36, (L-), (U+) and (Gd+) attain similar WF_S and WF_H values.

REFERENCES:

- [1] Barillot, Christian, Gilles Edan, and Olivier Commowick. "Imaging biomarkers in Multiple Sclerosis: from image analysis to population imaging." (2016): 134-139.
- [2] Lassmann, Hans, Wolfgang Brück, and Claudia Lucchinetti. "Heterogeneity of multiple sclerosis pathogenesis: implications for diagnosis and therapy." *Trends in molecular medicine* 7, no. 3 (2001): 115-121.
- [3] MacKay, Alex, Cornelia Laule, Irene Vavasour, Thorarin Bjarnason, Shannon Kolind, and Burkhard Mädler. "Insights into brain microstructure from the T 2 distribution." *Magnetic resonance imaging* 24, no. 4 (2006): 515-525.
- [4] Whittall, Kenneth P., Alex L. Mackay, Douglas A. Graeb, Robert A. Nugent, David KB Li, and Donald W. Paty. "In vivo measurement of T2 distributions and water contents in normal human brain." *Magnetic resonance in medicine* 37, no. 1 (1997): 34-43.
- [5] Laule, C., E. Leung, D. KB Li, A. L. Traboulsee, D. W. Paty, A. L. MacKay, and G. RW Moore. "Myelin water imaging in multiple sclerosis: quantitative correlations with histopathology." *Multiple Sclerosis Journal* 12, no. 6 (2006): 747-753.
- [6] MacKay, Alex L., and Cornelia Laule. "Magnetic Resonance of Myelin Water: An in vivo Marker for Myelin." *Brain Plasticity* 2, no. 1 (2016): 71-91.
- [7] Akhondi-Asl, Alireza, Onur Afacan, Mukund Balasubramanian, Robert V. Mulkern, and Simon K. Warfield. "Fast myelin water fraction estimation using 2D multislice CPMG." *Magnetic resonance in medicine* 76, no. 4 (2016): 1301-1313.
- [8] Chatterjee, Sudhanya, Olivier Commowick, Simon Warfield, and Christian Barillot. "Gaining Insights Into Multiple Sclerosis Lesion Characteristics from Brain Tissue Microstructure Information: A Multi-Compartment T2 Relaxometry Approach." In *ISMRM 25TH ANNUAL MEETING & EXHIBITION*. 2017.
- [9] Prasloski, Thomas, Burkhard Mädler, Qing-San Xiang, Alex MacKay, and Craig Jones. "Applications of stimulated echo correction to multicomponent T2 analysis." *Magnetic resonance in medicine* 67, no. 6 (2012): 1803-1814.
- [10] Lancaster, Jack L., Trevor Andrews, L. Jean Hardies, Stephen Dodd, and Peter T. Fox. "Three-pool model of white matter." *Journal of Magnetic Resonance Imaging* 17, no. 1 (2003): 1-10.
- [11] Commowick, Olivier, Nicolas Wiest-Daesslé, and Sylvain Prima. "Block-matching strategies for rigid registration of multimodal medical images." In *Biomedical Imaging (ISBI), 2012 9th IEEE International Symposium on*, pp. 700-703. IEEE, 2012.
- [12] Ourselin, Sébastien, Alexis Roche, Sylvain Prima, and Nicholas Ayache. "Block matching: A general framework to improve robustness of rigid registration of medical images." In *MICCAI*, vol. 1935, pp. 557-566. 2000.
- [13] Vargas, Wendy S., Elizabeth Monohan, Sneha Pandya, Ashish Raj, Timothy Vartanian, Thanh D. Nguyen, Sandra M. Hurtado Rúa, and Susan A. Gauthier. "Measuring longitudinal myelin water fraction in new multiple sclerosis lesions." *NeuroImage: Clinical* 9 (2015): 369-375.
- [14] Kerbrat, Anne, Benoit Combès, Olivier Commowick, Adil Maarouf, Elise Bannier, Jean Christophe Ferré, Ayman Tourbah, Jean-Philippe Ranjeva, Christian Barillot, and Gilles Edan. "USPIO-positive MS lesions are associated with greater tissue damage than gadolinium-positive-only lesions during 3-year follow-up." *Multiple Sclerosis Journal* (2017): 1352458517736148.