



HAL
open science

Tc-99m-HMPAO-Labeled Leukocyte SPECT/CT in Pediatrics: Detecting Candida albicans Tricuspid Endocarditis

Jérémie Calais, Agathe Edet-Sanson, Stephane Gaucher, Pierre Vera, Joseph Le Cloirec

► **To cite this version:**

Jérémie Calais, Agathe Edet-Sanson, Stephane Gaucher, Pierre Vera, Joseph Le Cloirec. Tc-99m-HMPAO-Labeled Leukocyte SPECT/CT in Pediatrics: Detecting Candida albicans Tricuspid Endocarditis. The quarterly journal of nuclear medicine and molecular imaging, 2015, pp.1-8. 10.1007/s13139-015-0333-5 . hal-01145000

HAL Id: hal-01145000

<https://hal.science/hal-01145000v1>

Submitted on 4 Sep 2024

HAL is a multi-disciplinary open access archive for the deposit and dissemination of scientific research documents, whether they are published or not. The documents may come from teaching and research institutions in France or abroad, or from public or private research centers.

L'archive ouverte pluridisciplinaire **HAL**, est destinée au dépôt et à la diffusion de documents scientifiques de niveau recherche, publiés ou non, émanant des établissements d'enseignement et de recherche français ou étrangers, des laboratoires publics ou privés.

Tc-99m-HMPAO-Labeled Leukocyte SPECT/CT in Pediatrics: Detecting *Candida albicans* Tricuspid Endocarditis

Jérémie Calais¹ · Agathe Edet-Sanson^{1,2} · Stephane Gaucher^{1,2} · Pierre Vera^{1,2} · Joseph Le Cloirec^{1,2}

Received: 8 December 2014 / Revised: 4 February 2015 / Accepted: 10 March 2015 / Published online: 15 April 2015
© Korean Society of Nuclear Medicine 2015

An immunocompromised 12-year-old girl with a third episode of recurrent severe sepsis and endocarditis suspicion was referred to our center to undergo ^{99m}Tc-HMPAO radiolabeled autologous granulocyte scintigraphy (WBC scan).

The patient was treated for cortico-resistant ulcerative colitis with immunosuppressive drugs (infliximab and aziathropine) for 3 months. For 1 month, she received a large probabilistic multiple antibiotic therapy for the two first episodes of severe sepsis. The first one was due to a gram-negative bacillus and yeast, with a right jugular catheter infection. The right jugular catheter was removed, and a second catheter in the left jugular vein was then placed. The second severe sepsis was due to enterobacter and *Pseudomonas aeruginosa*.

No deep infection center was found: abdominal US, renal US, abdomino-pelvic injected CT (deep abscess suspicion), bone scan, cervical MRI (spondylodiscitis suspicion), jugular vein Doppler US (left jugular catheter thrombosis infection suspicion) and transthoracic echocardiography all remained negative. Transesophageal echocardiography (TEE) was avoided because of the young age [1]. The blood count showed leukocytosis (14 g/l) with neutrophilia (8.3 g/l).

Planar images obtained 4 h (a, b) and 24 h (c, d) after injection of 360 MBq of ^{99m}Tc-HMPAO radiolabeled autologous granulocytes, according to the guidelines from the European Association of Nuclear Medicine [2], showed no focal pathological uptake (Fig. 1).

Thoracic SPECT-CT performed 24 h after injection showed focal uptake in the projection of the tricuspid valve (e, f, g, h). Multiple bilateral and peripheral pulmonary micronodules were seen on SPECT-CT with the lung window setting (i, j), without significant associated activity. Multiple bilateral peripheral subpleural distribution and lower zone predilection, feeding vessel sign, pleural effusions, poor margination and variation in size of the micronodules, which is a reflection of repeated episodes of embolic shower, were CT signs suggesting septic emboli [3]. The absence of activity in the micronodules can be explained by the low spatial resolution of SPECT. Indeed, the lung CT anomalies are more traducing distal small infarcts caused by septic emboli than infectious lung destruction [3].

These results led to performing TEE, which showed tricuspid vegetation. Blood cultures were then positive to *Candida albicans*. Control blood cultures and TEE performed 6 weeks later after adapted antifungal therapy remained negative.

Pediatric fungal tricuspid endocarditis is a rare and severe pathology that can provide negative blood cultures, false-negative echocardiography and also false negative WBC scans [4, 5]. In the study of Erba et al. [4], the false-negative findings for *Candida* or *Enterococcus* species, which may be explained by the ability of these microorganisms (and others such as *Staphylococcus epidermidis*) to form a biofilm resulting in resistance to antimicrobial treatment, altered neutrophil recruitment and escape from the host defense mechanisms.

However, in this child with several identified risk factors such as a vascular line, multiantibiotic use and

✉ Jérémie Calais
jeremie.calais@gmail.com

¹ Nuclear Medicine Department, Henri Becquerel Cancer Center and Rouen University Hospital, Rouen, France

² QuantIF-LITIS (EA[Equipe d'Accueil] 4108), Faculty of Medicine, University of Rouen, Rouen, France

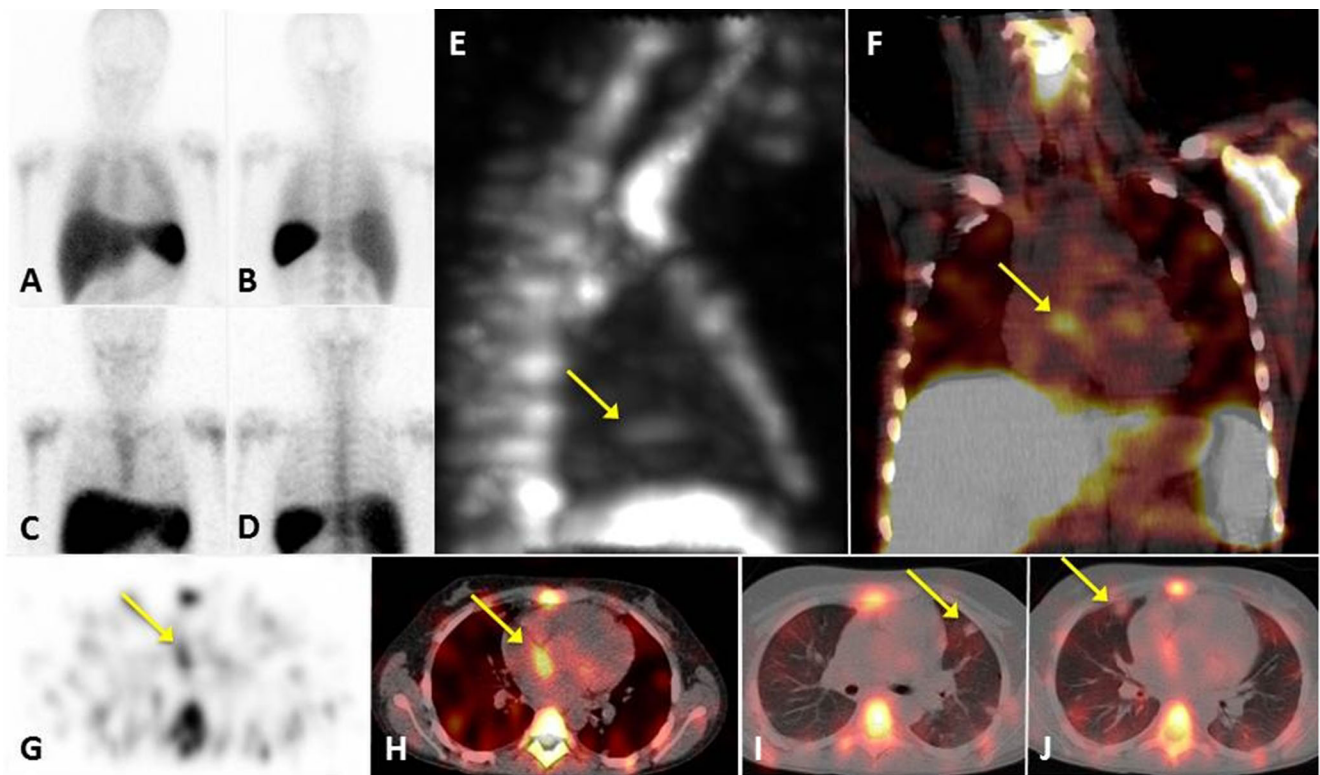

Fig. 1 The ^{99m}Tc -HMPAO radiolabeled autologous granulocyte scintigraphy. (a, b) 4 h planar images. (c, d) 24 h planar images. (e, f, g, h) 24 h SPECT-CT images showing focal uptake (arrows) in the

tricuspid valve. (i, j) SPECT-CT images with lung window setting showing multiple pulmonary nodules (arrows)

immunodeficiency [6], the WBC scan allowed establishing an indication of pediatric TEE and thus modified the therapy strategy.

In accordance with the results of Erba and al. [4], this case illustrates the usefulness of late (+24 h) thoracic SPECT-CT acquisition of a WBC scan in a patient with high clinical suspicion of endocarditis and identified risk factors but inconclusive echocardiographic findings.

This case also shows that a WBC scan can be positive for *Candida* infection even though the WBC scan sensitivity is reduced for this microorganism.

Conflict of Interest Jérémie Calais, Agathe Edet-Sanson, Stéphane Gaucher, Pierre Vera and Joseph Le Cloirec declare that they have no conflict of interest and no disclosure of funding to declare.

Informed Consent All procedures followed were in accordance with the ethical standards of the responsible committee on human experimentation and the Helsinki Declaration of 1975, as revised in 2000.

References

1. Kamra K, Russell I, Miller-Hance WC. Role of transesophageal echocardiography in the management of pediatric patients with congenital heart disease. *Paediatr Anaesth*. 2011;21(5):479–93.
2. de Vries EF, Roca M, Jamar F, Israel O, Signore A. Guidelines for the labeling of leucocytes with ^{99m}Tc -HMPAO: inflammation/infection taskgroup of the European Association of Nuclear Medicine. *Eur J Nucl Med Mol Imaging*. 2010;37:842–8.
3. Iwasaki Y, Nagata K, Nakanishi M, Natuhara A, Harada H, Kubota Y, et al. Spiral CT findings in septic pulmonary emboli. *Eur J Radiol*. 2001;37:190–4.
4. Erba PA, Conti U, Lazzeri E, Sollini M, Doria R, De Tommasi SM, et al. Added value of ^{99m}Tc -HMPAO-labeled leukocyte SPECT/CT in the characterization and management of patients with infectious endocarditis. *J Nucl Med*. 2012;53(8):1235–43.
5. Falcone M, Barzaghi N, Carosi G, Grossi P, Minoli L, Ravasio V, et al. *Candida* infective endocarditis: report of 15 cases from a prospective multicenter study. *Medicine (Baltimore)*. 2009;88(3):160–8.
6. Baddley JW, Benjamin Jr DK, Patel M, Miró J, Athan E, Barsic B, et al. International Collaboration on Endocarditis-Prospective Cohort Study Group (ICE-PCS). *Candida* infective endocarditis. *Eur J Clin Microbiol Infect Dis*. 2008;27(7):519–29.