

Brain Stripping Magnetic Resonance Angiographic Images of Tumor-Bearing Mice

Paul Morel, Mark van Horn, Francois Budin, Terry van Dyke, Weili Lin,

Elizabeth Bullitt

► To cite this version:

Paul Morel, Mark van Horn, Francois Budin, Terry van Dyke, Weili Lin, et al.. Brain Stripping Magnetic Resonance Angiographic Images of Tumor-Bearing Mice. Radiology - BRIC Symposium 2009, 2009, Chapel Hill, NC, United States. 2009. hal-00797836

HAL Id: hal-00797836 https://hal.science/hal-00797836

Submitted on 7 Mar 2013

HAL is a multi-disciplinary open access archive for the deposit and dissemination of scientific research documents, whether they are published or not. The documents may come from teaching and research institutions in France or abroad, or from public or private research centers.

L'archive ouverte pluridisciplinaire **HAL**, est destinée au dépôt et à la diffusion de documents scientifiques de niveau recherche, publiés ou non, émanant des établissements d'enseignement et de recherche français ou étrangers, des laboratoires publics ou privés.

Brain Stripping Magnetic Resonance Angiographic Images of Tumor-Bearing Mice

Paul Morel, Mark Van Horn, Francois Budin, Terry Van Dyke, Weili Lin, Elizabeth Bullitt CASILab, University of North Carolina, Chapel Hill, NC 27599, USA



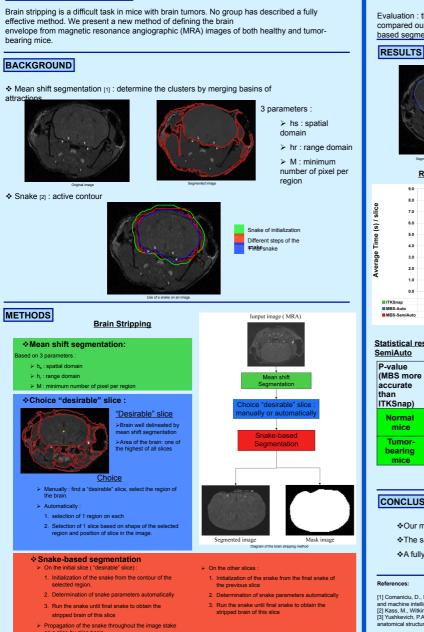

ABSTRACT

Results Evaluation

Evaluation : the gold standard a manual segmentation of the brain from each MRA image.We compared our results for both speed and accuracy to the semi-automated mode and the snakebased segmentation provided by ITK-Snap.

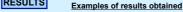

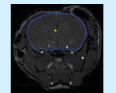

Results : speed

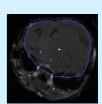

Results : accuracy

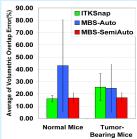



Statistical results : ITKSnap [3] vs MBS-

3.2 1.8 2.0

P-value (MBS more accurate than ITKSnap)	Speed	Error overlap	Volume difference
Normal mice	1.10 -⁵	Not significant	Not significant
Tumor- bearing mice	9.10 ⁻¹¹	1.10 ⁻³	1.10 ⁻³

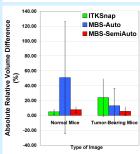

CONCLUSIONS

*Our method gives good results for brain stripping of MRA images of tumor-bearing mice The same approach could be employed for T1 or T2 images

*A fully automated approach is under development

Comaniciu, D., Meer, P.: Mean Shift : A Robust Approach Toward Feature Space Analysis. In: IEEE Transactions on pattern analysis and machine intelligence, Vol 24, No. 5, pp. 603-619 (2002).
Yakss, M., Wittin, A., Terzopoulos, D.: Snakes-Active Contour Models. In: International Journal of Computer Vision, pp. 321-331 (1998).
Yushkevich, P.A, Piven, J., Hazlett, H. C., Smith R. G., Ho, S., Gee, J. C., Gerg, G.: User-guided 3D active contour segmentation of anatomical structures: Significantly improved efficiency and reliability. *Neuroimage* 2006 Jul 131(3):116-28, <u>www.ifskrag.org</u>

Radiology – BRIC Symposium 2009; Supported by R01 CA124608 NIH-NCI