

Bowel perforations in a patient affected by Churg-Strauss syndrome under high-dose steroid treatment: will alternative drugs reduce risk of surgery?

Dario Venditti, Balassone Valerio, Benedetto Ielpo, Oreste Buonomo,

Giuseppe Petrella

► To cite this version:

Dario Venditti, Balassone Valerio, Benedetto Ielpo, Oreste Buonomo, Giuseppe Petrella. Bowel perforations in a patient affected by Churg-Strauss syndrome under high-dose steroid treatment: will alternative drugs reduce risk of surgery?. Rheumatology International, 2009, 31 (9), pp.1239-1241. 10.1007/s00296-009-1289-5. hal-00618199

HAL Id: hal-00618199 https://hal.science/hal-00618199

Submitted on 1 Sep 2011

HAL is a multi-disciplinary open access archive for the deposit and dissemination of scientific research documents, whether they are published or not. The documents may come from teaching and research institutions in France or abroad, or from public or private research centers. L'archive ouverte pluridisciplinaire **HAL**, est destinée au dépôt et à la diffusion de documents scientifiques de niveau recherche, publiés ou non, émanant des établissements d'enseignement et de recherche français ou étrangers, des laboratoires publics ou privés.

Title page

BOWEL PERFORATIONS IN A PATIENT AFFECTED BY CHURG-STRAUSS SYNDROME UNDER HIGH DOSE STEROID TREATMENT: MAY ALTERNATIVE DRUGS REDUCE RISK OF SURGERY?

Venditti Dario, Balassone Valerio, Ielpo Benedetto, Buonomo Oreste, Petrella Giuseppe.

<u>Authors Institution</u>: Department of Emergency Surgery; Policlinico Tor Vergata; Viale Oxford 81; 00133 – Rome.

<u>Correspondent author:</u> Ielpo Benedetto, viale Oxford 81; 00133 Rome. Department of Emergency Surgery, "Tor Vergata" University Hospital. <u>benny078@libero.it</u>. Fax: 0039 06 97251367

Word count (excluding abstract and references): 559

<u>Cover letter</u>: this essay wants to add to literature one more case of large bowel ischemia and perforation in a patient affected by Churg-Strauss Syndrome. I reviewed the previous reports of intestinal perforation in patients affected by this disease. Up to now there are no reports about the effect of steroids on this complication and the use of alternative drugs in order to reduce it. We underline the carefully use of steroids in gastro intestinal involvement of acute Churg-Strauss Syndrome and the possible advantages of alternative drugs.

ABSTRACT

Churg Strauss Syndrome is a relapsing-remitting vasculites that frequently involves digestive system. Ischemic perforation of the large bowel is relatively rare and potentially life threatening. We report a case treated with high dose of steroids for a relapsing of Churg-Strauss vasculopathy that underwent emergency surgery for multiple large bowel's perforations. Massive use of steroids is common to control relapsing of this disease but it increase the risk of intestinal perforation. A promptly switching to alternative drugs when intestinal tract is involved should be considered in order to prevent surgery.

KEYWORDS: Churg-Strauss System, Allergic Granulomatous Angiitis, Intestinal perforation, Steroids.

CASE REPORT

A 69 year old man with a 5 year history of severe Churg Strauss Syndrome (CSS) was admitted to emergency department because of abdominal pain, respiratory and cardiac insufficiency and a new worsening of oral aphtae. He referred a 5 day history of continuous diarrhea and an episode of rectal bleeding 2 days before. It was considered as a relapse of CSS. Abdominal x-ray was normal and a steroid pulse was given (900 mg of methyl-prednisolone). 2 days after the admittance, the patient complained of an acute diffuse abdominal pain and TC scan showed free-air in sub-diaphragmatic region (Fig. 2). We performed an emergency laparotomy finding multiples colonic perforations localized in the right and transverse colon. Resection of right and transverse colon with an end type ileostomy was performed. Multiple ulcers, extravasal granulomas and mucosal pseudo-polyps were found in the specimen (fig. 2). Bowel function through ileostomy took place on the second post-operatory day and oral feeding was started on the fifth day. Laparotomy wound infection occurred on the fourth post operatory day. It was successfully treated with antibiotics and Vacuum Assisted Closure (V.A.C.) therapy. One month later the patient was discharged in good general conditions and with normal ileostomy function.

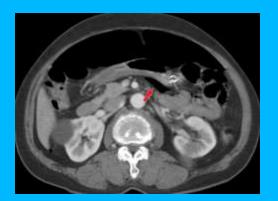

Fig. 1: Transverse CT images showing free air in abdomen

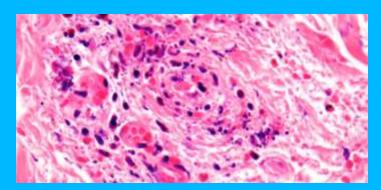

Fig. 2: Extravasal granuloma founded in the specimen

DISCUSSION

CSS is a rare vasculitis that affects small to medium sized vessels associated with asthma and eosiniphilia [1]. In 1990 the American College of Rheumatology proposed six criteria for classifying CSS with four being necessary to be diagnosed with a sensitivity of 85% and a specificity of 99.7% [2]. These criteria are asthma, eosinophilia greater than 10% on differential white blood cell count, mononeuropathy (including multiplex) or polyneuropathy, migratory or transient pulmonary infiltrates detected radiographically, paranasal sinus abnormality and biopsy containing a blood vessel with extravascular eosinophils [1].

Gastrointestinal system is involved in almost 31% of patients and it is one of the poor-prognostic factors best known [3]. Small bowel appears to be more frequently involved (Table 1) [4-6]. Clinical manifestations of bowel localization usually consist on abdominal pain and gastrointestinal disorders [7]. Ulcerations are often found in endoscopy and they are considered as precursors of perforation. Review of previous publications and distribution of gastrointestinal tract involvement are reported in table 1. Up to now 18 cases of large bowel involvement are reported, most of them by Japanese authors [5]. Corticosteroids are the cornerstone of initial treatment of CSS [7]. Massive steroid therapy is often used to control disease relapsing, as reported in table 1, but corticosteroids itself enhances fibrotic changes of the intimal tissue, which could consequently cause intestinal perforation due to vascular obstruction [..]. So it can create an environment predisposition to the perforation and mask its initial symptoms. A resection of necrotic intestinal tract is necessary when perforation is confirmed. Recently alternative immunosuppressive therapies are used to treat patients with poor prognostic factors, or predisposed to relapsing [3, 7]. These drugs and their indications are reported in table 2. Switching to immunosuppressors should be promptly considered when critical gastrointestinal involvement is showed by symptoms or endoscopy in order to reduce the evolution to perforation, and consequently the number of surgical resection. Moreover during CSS relapsing or when a poor-prognostic factor is already assessed like in our case. Further studies, recruiting a bigger number of patients with

poor-prognostic factors, are needed to confirm the effective possibility of the therapeutic switch to avoid emergency surgery.

Total of Cases reported (n)	61	Large Bowel involvement	In 29,11 % of cases
Gastrointestinal	32,6 % of all CSS	Small Bowel	In 53,5 % of cases
Involvement	affected	involvement	
Mortality	11,9 %	Gastro-duodenal involvement	In 16,6 % of cases
Most frequent	Bloody Diarrhea +	Pancreatitis and	In 6,3 % of cases
symptoms:	Abdominal distension	Cholecystitis	

Table 1 Review of literature of CSS and bowel involvement

Table 2 Review of recently purposed immuno-modulatory therapy

Drugs	Indications	Duration	Results	Poor- prognostic factor	
intravenous prednisone pulse followed by oral Prednisone	First line therapy	One year	Remission in 93% of patients		
Oral Azathioprine	Relapsing in first year	At least 6 months	Good chronic control	none	
6 Cyclophosphamide pulse every 2 week, then monthly		1+3 months	Best with lower cumulative dosage		
intravenous prednisone pulse plus oral Prednisone plus Cyclophosphamide every 2 weeks then monthly			Remission in 80% of patients	Almost on gastrointe nerv	
6 Cyclophosphamide pulse every 2 weeks then monthly (2 months) followed by Azathioprine	Relapse control	One year	Good control with less toxic effects	Almost one beetween: elevated creatinine levels, proteinuria, gastrointestinal/cardiomyopathy/central nervous system involvement.	
Cyclosporine then Azathioprine or ASA	Steroid resistant	3 months	Reduces colectomy rates in the short term.	evated cı ıuria, ıyopathy/ ıolvemer	
Omalizumab	inadequate control persistent allergic asthma	6 months	steroid-sparing agent	reatinine /central 1t.	

REFERENCES:

- 1 Abril A, Calamia KT, Cohen MD (2003). The Churg Strauss syndrome (allergic granulomatous angiitis): review and update. Semin Arthritis Rheum;33:106–14
- 2 Masi AT, Hunder GG, Lie JT. (1990) The American College of Rheumatology criteria for the classification of Churg-Strauss syndrome (allergic granulomatosis and angiitis). Arthritis Rheum. 33(8):1094-100
- 3 Guillevin L, Lhote F, Gauraud M, Cohen P, Jarrousse B, Lortholary O, et al. (1996) Prognositic factors in polyarteritis nodosa and Churg-Strauss syndrome. Medicine. 75:17–28.
- 4 Kim YB, Choi SW, Park IS, Han JY, Hur YS, Chu YC. (2000) Churg-Strauss syndrome with perforating ulcers of the colon. J Korean Med Sci. 15(5):585-8.
- 5 Saburo Murakami et al. (2004) Churg-Strauss Syndrome Manifesting as Perforation of the Small Intestine: Report of a Case. Surg Today 34:788–792
- 6 Mémain N, De Bandt M, Guillevin L, Wechsler B, Meyer O. (2002) Delayed Relapse of Churg-Strauss Syndrome Manifesting as Colon Ulcers with Mucosal Granulomas: 3 Cases. The Journal of Rheumatology; 29(2): 388-391
- 7 Sinico RA, Bottero P. (2009) Churg–Strauss angiitis. Best Practice & Research Clinical Rheumatology 23; 355–366
- 8 Pepper RJ, Fabre MA, Pavesio C, et al. (2008). Rituximab is effective in the treatment of refractory Churg-Strauss syndrome and is associated with diminished T-cell interleukin-5 production. Rheumatology; 47:1104–5