

HER2 status in gastroesophageal adenocarcinomas assessed by two rabbit monoclonal antibodies (SP3 and 4B5) and two in situ hybridisation methods (FISH and SISH)

James Evan Boers, Harriette Meeuwissen, Natalie Methorst

▶ To cite this version:

James Evan Boers, Harriette Meeuwissen, Natalie Methorst. HER2 status in gastroesophageal adenocarcinomas assessed by two rabbit monoclonal antibodies (SP3 and 4B5) and two in situ hybridisation methods (FISH and SISH). Histopathology, 2011, 58 (3), pp.383. 10.1111/j.1365-2559.2011.03760.x . hal-00614750

HAL Id: hal-00614750 https://hal.science/hal-00614750

Submitted on 16 Aug 2011 $\,$

HAL is a multi-disciplinary open access archive for the deposit and dissemination of scientific research documents, whether they are published or not. The documents may come from teaching and research institutions in France or abroad, or from public or private research centers. L'archive ouverte pluridisciplinaire **HAL**, est destinée au dépôt et à la diffusion de documents scientifiques de niveau recherche, publiés ou non, émanant des établissements d'enseignement et de recherche français ou étrangers, des laboratoires publics ou privés.





HER2 status in gastroesophageal adenocarcinomas assessed by two rabbit monoclonal antibodies (SP3 and 4B5) and two in situ hybridisation methods (FISH and SISH)

Journal:	Histopathology
Manuscript ID:	HISTOP-12-09-0666.R1
Manuscript Type:	Original Article
Date Submitted by the Author:	26-Mar-2010
Complete List of Authors:	Boers, James; Isala klinieken, pathology Meeuwissen, Harriette; Isala klinieken, Pathology Methorst, Natalie; Isala klinieken, Pathology
Keywords:	esophageal adenocarcinoma, gastric adenocarcinoma, HER2, immunohistochemistry, in situ hybridisation



James Boers - HER2 in gastroesophageal adenocarcinomas p.1

title

HER2 status in gastroesophageal adenocarcinomas assessed by two rabbit monoclonal

antibodies (SP3 and 4B5) and two in situ hybridisation methods (FISH and SISH)

Revised manuscript March 26, 2010.

Authors

James E Boers, Harriëtte Meeuwissen, Natalie Methorst

Affiliation

Pathology, Isala klinieken, Zwolle, The Netherlands

Short running title

HER2 in gastroesophageal adenocarcinomas

Sources of support

Unrestricted scientific grant from Roche b.v., Woerden, The Netherlands

Corresponding author

James E Boers, MD PhD LLM, pathologist

Dpt. of Pathology

Isala klinieken

Stilobadstraat 3

8021 AB Zwolle

The Netherlands

T +31384244414

F+31384243118

31. Email: please 2 addresses (spamfiltering at the hospital!): i.e.boers@isala.nl AND

i.e.boers@me.com

Deleted: e

James Boers - HER2 in gastroesophageal adenocarcinomas p.2

SUMMARY

Introduction

HER2 gene amplification has been detected in 10% - 20% in gastric adenocarcinomas. In view of the recently demonstrated clinical benefit of the anti-HER2 drug trastuzumab in the treatment of advanced gastric cancer, reliable HER2 testing is of key importance.

Aim

To examine HER2 status in gastro-esophageal <u>adeno</u>carcinomas comparing SP3 and 4B5 immunohistochemistry (IHC) with dual probe HER2 (FISH and SISH).

Methods and results

IHC and SISH was carried out on biopsies of 146 patients with adenocarcinomas of the esophagus and stomach. All SP3-IHC-positive cases, and 91% of 4B5-IHC-positive cases were amplified. Sensitivity of SP3-IHC-positivity and 4B5-IHC-positivity for amplification was 77% and 96%, respectively. Results of FISH performed in 42 cases were identical to SISH. Amplification was heterogeneous in 73% of the adenocarcinomas. 24% of the esophagogastric carcinomas and 7% of distal stomach tumours were amplified.

Conclusions

HER2-positivity is present in a significant proportion of esophago-gastric adenocarcinomas (24%) but at a lower rate in the distal stomach (7%). Sensitivity for amplification is higher with 4B5 IHC than with SP3. FISH and SISH yield identical results, but assessment is much easier with SISH. Our findings provide important guidance for HER2-testing in gastroesophageal adenocarcinomas for patients where anti-HER2 treatment is considered.

James Boers - HER2 in gastroesophageal adenocarcinomas p.3

Abbrevations

ASCO	American Society of Clinical Operatory
CAP	American Society of Clinical Oncology College of American Pathologists
Chr17	Chromosome 17
CISH	Chromogen in situ hybridisation
EGJ	Esophagogastric junction
EGR	Esophagogastric region
FDA	Federal Drug Agency
FISH	Fluorescence in situ hybridisation
HE	Haematoxylin Eosin
HER1	Human epidermal growth factor receptor 1
HER2	Human epidermal growth factor receptor 2
H-score	Histoscore
IHC	Immunohistochemistry
ISH	In situ hybridisation
NA	Numerical Aperture
NPV	Negative predictive value
PPV	Positive predictive value
SISH	Silver in situ hybridisation
TMA	Tissue micro array
Key words	
Anti-HER2 therapy	
Esophageal adeno	carcinoma
Gastric adenocarci	noma
HER2	
Immunohistochemi	stry
In situ hybridisatior	

Key words

James Boers - HER2 in gastroesophageal adenocarcinomas p.4

INTRODUCTION

Therapies directed against tumors overexpressing the transmembranous HER2 receptor as a result of HER2-amplification has become widely available in the last decade for breast carcinomas. HER2positivity is reported in other carcinomas, most notably gastric and esophageal adenocarcinomas ¹⁻¹⁹. A large phase III trial employing trastuzumab, directed against the HER2 protein, has been conducted for advanced gastric carcinomas showing clinical benefit (ToGA trial ²⁰) Adenocarcinomas of the distal esophagus, esophago-gastric junction (EGJ) and gastric cardia carcinomas share many risk factors and the incidence of these tumors has risen dramatically in the developed world ^{21, 22}. On the other hand, gastric carcinomas situated in the body or antrum are epidemiologically and biologically distinct from adenocarcinomas situated at or near the EGJ. While the incidence of distal gastric carcinomas is decreasing in industrialized countries, they still constitute a major global health problem. A significant proportion of patients with distal esophageal or gastric carcinomas presents in an advanced disease stage resulting in poor overall survival ^{23, 24}. A first trial with anti-HER2 therapy in advanced gastric adenocarcinoma showed clinical benefit and with other ongoing trials in advanced gastric and esophageal adenocarcinomas, reliable HER2 status assessment in both esophageal and gastric adenocarcinomas is likely to become as important as in breast cancer.

HER2 status is usually determined by immunohistochemistry (IHC) and/or *in situ* hybridisation (ISH). With IHC the original 4-tiered scoring system originally described for the FDA-approved HercepTest[™] (Dako, Glostrup, Denmark) is widely used irrespective of the IHC-method employed. Samples scored as 0 and 1+ are negative, 2+ as equivocal and 3+ as positive. In the original algorithm for breast cancer, only cases with 2+ score had to be retested with ISH. However CAP/ASCO guidelines²⁵ require in house validation of 1+ and 3+ samples with ISH before a certified laboratory can confine ISH retesting to 2+ samples.

Recently, a modification of the HercepTest[™] scoring system for gastric carcinomas was proposed ³. The original system required circular staining for a 2+ / 3+ score, and staining of > 10% tumor cells in breast cancer. As noncircular basolateral IHC staining was frequently observed in gastric carcinomas, as well as strong (3+) staining of < 10% tumor cells in biopsies, these elements were added to the original HercepTest[™] system.

James Boers - HER2 in gastroesophageal adenocarcinomas p.5

Novel rabbit monoclonal HER2 antibodies have been recently introduced claiming higher avidity and lower background staining. The 4B5 antibody (Ventana Medical Systems, Tucson, AZ) is directed against the extracellular domain of the HER2-receptor and is FDA-approved. Another antibody is SP3 (Labvision, Thermo Fisher Scientific, Fremont, CA) directed against the intracellular domain providing clearer staining but possibly lower sensitivity ²⁶. Both antibodies claim an excellent correlation with ISH ^{27, 28}

The PathVysion® fluorescence FDA-approved ISH (FISH, Abbott, Abbott Park, IL) is the classic *in situ* hybridisation test using probes for HER2 and chromosome 17 concomitantly on one slide, allowing for the calculation of a HER2:Chr17 ratio. Dako PharmDx[™] FISH used for HER2 testing in the ToGA trial^{2, 3, 20} uses a similar approach. FISH requires a fluorescence microscope and assessment in biopsies with heterogenous staining patterns can be very laborious. ISH methods allowing traditional transmitted light microscopy were recently introduced. The dual probe Silver *in situ* hybridisation (SISH INFORM®, Ventana) uses 2 separate slides for the HER2 and Chromosome 17 probes which allows for a computed HER2:Chr17 ratio. Excellent FISH / SISH correlation is claimed ²⁹.

No results have been previously published using SP3 and/or 4B5 IHC or SISH in gastric or esophageal adenocarcinomas. We conducted a single institution study in 146 patients using the 2 antibodies with SISH. In addition, all cases showing 1+ immunoscore or higher were retested with Dako FISH. The objective was to determine the predictive value of both antibodies for and the incidence of HER2-amplification.

Deleted:

James Boers - HER2 in gastroesophageal adenocarcinomas p.6

PATIENTS AND METHODS

The study includes biopsies of 178 consecutive patients with the diagnosis of adenocarcinoma of the stomach or distal esophagus (study period 1999 – 2007). Sufficient material for immunohistochemistry (IHC) and in situ hybridisation (ISH) studies was available in 146 cases with formalin-fixed, paraffinembedded primary tumour biopsies. The average number of biopsies per case was 5.8 (range, 2 – 14, S.D. 2.4). Location of the tumor was noted (distal esophagus, gastric cardia, body, or antrum). Esophago-gastric Region (EGR) was defined as the distal esophagus, the esophago-gastric junction or gastric cardia. Distal stomach was defined as gastric body or antrum. On the newly cut slides stained with haematoxylin-eosin (HE), the tumor was typed as 'intestinal', 'diffuse', 'mucinous' or 'mixed' using the Laurén classification.

HER2 IHC studies were carried out on the NeXes stainer (Ventana) using 3 µm slides after antigen retrieval (10 mM citrate, pH=7,3, boiling time 25 min.). On all slides, 3 breast cancer tumor samples with an immunoscore of 0, 1+ and 3+ were used as controls. The rabbit monoclonal antibody SP3 was used in a dilution of 1:20 with a 32 min incubation time at 37°C. Subsequently, iView DAB (Ventana) was carried out for visualisation. In our practise, 300 cases of breast cancer specimens were compared with this SP3 protocol in comparison with DAKO FISH (protocol: see below) yielding excellent concordance. Similarly, 4B5 was applied in prediluted form as provided by the manufacturer. For scoring of HER2 immunoreactivity the modified Herceptest[™] 4-tiered scoring system developed for gastric adenocarcinoma by Hofmann³ was used. Score: '0 (negative)': no staining or membrane staining in < 10% of cells; '1+ (negative)': faint/barely perceptible membrane reactivity in >10% of cells; cells are only stained in part of their membrane; '2+ (equivocal)': weak to moderate complete or basolateral reactivity in > 10% of tumour cells; '3+ (positive)': moderate to strong complete or basolateral reactivity of > 10% of tumour cells. Cohesive IHC 3+ clones irrespective of the proportion of staining cells, i.e. < 10% are also considered positive as only biopsy material was examined. The number of biopsies, the number of positive biopsies, and HER2-Immunoreactivity expressed as a percentage of total tumor present was noted. A Histoscore (H-score) was calculated: HER2 H-score= [percentage immunoreactive tumor cells (0-100%)] * [Immunoscore (0,1,2 or 3)]. Background staining was noted in 4B5 immunostaining; 'strong' background was specified as both nuclear and diffuse cytoplasmic staining, and 'light' background as diffuse cytoplasmic immunoreactivity only.

James Boers - HER2 in gastroesophageal adenocarcinomas p.7

Silver in situ hybridisation (SISH) was studied in all cases using the INFORM HER2 DNA (Ventana) kit with HER2 and chromosome 17 probes on separate serial sectioned 4 µm slides with 8' and 12' pepsin pretreatment, respectively. SISH was carried out using the Benchmark XT stainer (Ventana) with an otherwise standarised protocol supplied by the manufacturer. FISH was carried out with the HER2 FISH PharmDx™ kit (Dako) in 40 cases with SP3 and/or 4B5 HER2-immunoreactivity of 1+ and higher; 2 cases with only strong background staining in 4B5 immunohistochemistry were added. 3 µm slides were deparaffinized, placed during 10 min in pretreatment solution at 95°C, and after 15 min cooling at room temperature (RT) put in wash buffer 2 times for 3 min. Then, pepsine was applied for 6 min at RT and the washing step was repeated. After dehydration in graded ethanol, slides left to dry at RT for 6 min, and after addition of 10 μl HER2/Chr17 probe mix a coverslip with sealant was applied and slides were placed in the ThermoBrite Hybridizer (StatSpin, Norwood, MA, USA). Denaturation step was 5 min at 82°C followed by overnight hybrydisation at 45°C. Then, slides were retrieved from the Hybridizer, coverslips were removed, and stringent wash at 65°C was carried out followed by wash buffer treatment. Finally, mounting medium was applied with a new coverslip. Slides were stored at -20°C until assessment. Assessment of in situ hybridisation was performed on a Zeiss Axioscope 40 fluorescence microscope with 40x/N.A.1.3 and 100x/N.A.1.3 (oil) objectives. SISH slides were counted using same objectives but with bright field light. Before ISH assessment the serial slides stained with HE, SP3 and 4B5 immunostains were re-evaluated. In the ISH slides, all tumour areas were assessed. Areas containing the highest HER2 counts were preferentially assessed by counting HER2 and Chromosome 17 (Chr17) signals in at least 20 nuclei. HER2:Chr17 ratios were calculated. When counts exceeded 300 per 20 nuclei, '>300' was noted, and a HER2:Chr17 ratio of > 6 was assumed. Positive ISH was defined as a HER2:Chr17 ratio of ≥ 2.2. Polysomy was defined as an average of ≥ 3 chromosomes 17 per nucleus. Of all slides with dual (SISH and FISH) assessments, photomicrographs were taken and stored in Research Assistant 5 (RVC, Baarn, The Netherlands).

Deleted: the kit in Deleted: automatic

James Boers - HER2 in gastroesophageal adenocarcinomas p.8

RESULTS

Tumor characteristics (table 1)

HER2 immunostains (table 2)

SP3 immunoreactivity (figure 1) was completely absent in 125 (86%) cases. An immunoscore of 1+ was seen in 4, 2+ in 6 and 3+ in 11 cases. Membranous 4B5 immunoreactivity (figure 2) was absent in 106 (72%) cases; immunoscores of 1+ were present in 17 cases, 2+ in 6 and 3+ in 17, All cases with immunoscores of 1+ and higher showed immunoreactivity in at least 10% of tumor cells. U-shaped basolateral staining was quite often noted. Background staining was enterily absent with the SP3- antibody. The 4B5 stains showed invariably extensive cytoplasmatic background staining of the gastric foveolar layer (figure 5A); intestinal metasplasia when present also showed this staining pattern but less substantial. In addition, cytoplasmatic background staining of tumor was noted in 40 (27%) cases of which 7 (5%) strong with nuclear immunoreactivity. In additional 2 cases, only strong background staining was noted without notable membranous staining (figure 5B).

HER2 SISH / FISH versus Immunoscore (tables 3A, and 3B)

SISH was performed in all 146 cases (table 3A; figure 3). In some cases of SISH some nuclear haze was present, possibly as a result of fixation time of approximately 6h (figure 5C). All 17 cases with SP3 immunoscores 2+/3+ were amplified as were 5 out of 129 (4%) cases with negative SP3 immunohistochemistry (immunoscores 0/1+). Only 1 case out of 123, with 4B5 immunoscores 0/1+ was amplified, and 21 out of 23 (91%) cases with immunoscores 2+/3+. The 2 amplified cases with SP3-immunoscore 0 were scored 2+ in the 4B5 immunohistochemistry. The 3 amplified cases with

Deleted:	(86%)
Deleted:	(8%)
Deleted:	(4%)
Deleted:	(73%)
Deleted:	histologically
Deleted:	(12%)
Deleted:	(12%)
Deleted:	(3%)
	Deleted: Deleted: Deleted: Deleted: Deleted: Deleted:

Deleted:	(2%)
Deleted:	(4%)
Deleted:	(8%)
Deleted:	5
Deleted:	2
Deleted:	(12%)
Deleted:	7
Deleted:	(5%)
Deleted:	(12%)
immunorea	In both immunostains ctivity when present at least 10% o
Deleted:	f tumor area
Deleted:	

Deleted:	,	
Deleted:	and 4	

,-1	Deleted:	5
	Deleted:	(1%)
1	Deleted:	2+/3+

James Boers - HER2 in gastroesophageal adenocarcinomas p.9

SP3-immunoscore 1+ were 2+ in the 4B5 in 2 cases, and 1+ in one case. Two cases with strong 4B5 background staining of nuclei (but no membranous staining) were not amplified. Sensitivity for amplification was 77.3% for SP3 and 95.5% 4B5 ' IHC positive' cases as defined by immunoscores 2+/3+. Specificity was 100% for SP3-positive IHC and 98.4% for 4B5-positive IHC, respectively The positive predictive value (PPV) of SP3-positivity was 100% and the negative predictive value (NPV) 96.1%. For 4B5 the PPV was 91.3% and the NPV 99.2%. Of 42 performed FISH procedures (figure 4) the results were identical to SISH. 22 cases were amplified (table <u>3B</u>). Granular red background staining was seen in a minority of cases in both tumor and normal epithelial cells (figure 5D).

Heterogeneity of HER2 positivity (table <u>4</u>)

Heterogeneity of HER2-immunoreactivity was the dominant pattern, and areas of HER2 amplification closely matched positive HER2-immunoreactivity. Percentage of tumor staining for an antibody without regard of immunoscore, the number of positive biopsies and/or calculated H-score did not predict amplification status. The only generalisation that could be made was that most amplified cases had a _ _ 2+/3+ immunoscore in SP3, and 3+ (any percentage) or 2+ (> 50% tumor area) in 4B5 IHC.

Polysomy

Polysomy defined as \geq 3 chromosome 17 copies per cell was present <u>in</u> 28 cases (19.2%). <u>Polysomy</u> was noted in 7 out of 22 (32%) amplified cases showing invariably \geq 5 HER2 signals per nucleus. In <u>contrast</u>, polysomy present in 21 out of 104 cases had < 5 HER2 signals per nucleus. Therefore, assessment of polysomy – quite often a striking finding in tumours in our study- did not contribute to the prediction of amplification.

HER2 amplification and anatomical location/histological type (table5)_

Of the total of 117 adenocarcinomas of the intestinal type, 20 (17%) showed HER2-amplification; 17 cases were located in the EGR and 2 in the distal stomach. Two out of 15 cases (13%) with mixed type type histology were also amplified located in the distal stomach. None of the 14 cases with diffuse or mucinous types showed amplification.

Deleted: (table 4).

Deleted: 4 Deleted: in FISH

Deleted: 5

Deleted: As presented is table 5, the single case of nonamplified SP3-immunoscore 1+ was 80% positive; the amplified cases 30%, 40% and 90% 1+ immunoreactivity, respectively. The amplified SP3 2+ cases contained 50 - 90% HER2-positive tumor area; SP3 3+ cases were in 7 cases 80-100% positive and in 4 cases 20-30% positive. The sole amplified 4B5 1+ case contained 30% immunoreactive tumor area: the 16 nonamplified cases had 10%-100% 1+ immunoreactive areas. In 2 cases of nonamplified 4B5 2+ cases, 20% resp. 50% was immunoreactive while the 4 amplified cases contained 10%-90% positive tumor areas.

Deleted: :
Deleted: in
Deleted: and 2
Deleted: (17%) in non- amplified
Deleted: . In these cases, HER2 copy number > 5/nucleus in amplified cases but ≤ 5/nucleus when amplification was not present.
Deleted: A
Deleted: S
Deleted: 6 and 7
Deleted: (27%)
Deleted: (4%)

Page 10 of 28

James Boers - HER2 in gastroesophageal adenocarcinomas p.10

1	Of the tumors situated in the EGR, 17 (24%) were HER2 amplified: 12 put of 44 distal esophageal	Deleted:	(27%)
	adenocarcinomas and 5 of 28 cardia carcinomas. In the distal stomach, 5 (7%) showed HER2	Deleted:	(18%)
		Deleted:	(8%)
	amplification: 2, of 24 body and 3 of antrum carcinomas.	Deleted:	(6%)

James Boers - HER2 in gastroesophageal adenocarcinomas p.11

DISCUSSION

In a study of 146 cases with biopsies of primary esophagus and gastric adenocarcinomas, frequent HER2-immunoreactivity using 2 novel rabbit monoclonal antibodies was identified. Both SP3 and 4B5 immunostaining had a high positive predictive value for HER2-amplification. 4B5 had a much higher negative predictive value than SP3. SISH – when compared with FISH in selected cases - yielded identical results compared with FISH. HER2-amplification was most often present in biopsies of esophagus and gastric cardia adenocarcinomas (27% and 18%, respectively); amplification was less frequent in adenocarcinomas of the body and antrum region (7%).

Many studies have been published on the concordance of HER2 immunohistochemistry and *in situ* hybridisation in breast cancer²⁵, usually focusing on the rabbit polyclonal antibody A408 (used in HercepTest[™]) or the mouse monoclonal CB11 (used in the previous generation of Ventana Pathway®), both FDA-approved kits. In daily practice the application of these antibodies results in a relatively high percentage of equivocal 2+-immunoscores. In order to achieve a<u>n</u> unequivocal 3+- immunoscore pattern in cases with high amplification a high background in normal tissue has to be accepted precluding easy and reproducible assessment of immunohistochemistry. The new generation of more avid rabbit monoclonal antibodies has been developed in order to produce better signal-to-background patterns. In the field of Estrogen Receptor-immunohistochemistry, the new SP1-antibody has become an acclaimed test. SP3 and 4B5 are new rabbit monoclonal antibodies directed against the intracellular and extracellular of the HER2-receptor, respectively.

In our study, both the SP3 and 4B5 yielded good correlations with both *in situ* hybridisation methods. SP3 IHC produced clear immunostains facilitating rapid and easy assessment. However, 5 out of the 22 amplified cases were SP3-IHC negative, 2 (out of 21) cases with a complete negative staining Deleted: (sold by Labvision, Ventana and DAKO) Deleted: the

Deleted:

Deleted: were claimed to allow for an easier assessment of tissue slides in comparison with CB11 stained slides

Deleted: the

James Boers - HER2 in gastroesophageal adenocarcinomas p.12

pattern and 3 (out of 4) cases with 1+ pattern. The 4B5 antibody exhibited different staining characteristics: only 1 (out of 19) negative in IHC (1+ score) case was amplified, as were 20 (out of 22) cases with positive IHC (score 2+/3+). The 4B5 was considerably more sensitive than the SP3 with a better correlation with *in situ* hybridisation. However, some drawbacks in the 4B5 IHC were apparent: distinct cytoplasmic background staining was present almost invariably in the foveolar layer of the stomach; in addition, strong cytoplasmatic and even nuclear background could be seen in some tumor areas. No amplification was present in the foveolar or tumor cells exhibiting the background staining but assessment of IHC was occasionally hindered by these phenomena which are not seen in breast pathology.

Reported frequencies of positive HER2-immunoreactivity in gastro-esophageal cancer vary extensively. Table 6 lists the studies with full-paper reports in which *in situ* hybridisation was carried out in more than 50 cases. A comprehensive review by Hofmann et al.³ described 3,264 cases of gastric adenocarcinoma showing a positivity rate of 17.6% defined by IHC. In our selection of ISH-confirmed HER2 status in table 6, this percentage is lowered to 12%. Even after detailed review of the full-paper reports it remains unclear if adenocarcinomas of the gastric cardia are included in the studies listed in table 6, let alone the relative contribution of these tumors to overall findings. Thus, our finding of a 7% HER2-positivity rate in adenocarcinomas of the distal stomach is no outlier; if cardia carcinomas are included, a 11% positivity rate is reached in the present study. Bang et al. claims a 22.1% HER2-positivity in 3,280 cases of advanced, recurrent and/or metastatic gastric

adenocarcinomas <u>as defined by either 3+ immunoscore</u> using HercepTest[™] <u>or amplification with Dako</u> FISH in an abstracted ToGA-trial report². Adenocarcinoma of the stomach and the gastro-esophageal Deleted: and

Deleted: (used in the 1st Pathway® version). Also, better concordance with FISH was present (90% instead of 81%).

Deleted: , reported amplification in 23 cases. Immunoscore 3+ detected at least 90% of amplified cases with CB11 Ventana Pathway®, automated HercepTest[™] and 4B5 Ventana Pathway® IHC. With immunoscore 2+, 25 cases were present with CB11 and 31 with HercepTest[™] with an amplification rate of about 25%; in contrast, 50% of 6 cases with 2+ score were seen with 4B5. However, only with Herceptest with all cases IHC-scores 0 / 1+ were nonamplified: 3 cases with CB11 and 4 cases with 4B5 with similar IHC-scores did show amplification. Thus, i Deleted: relatively insensitive

underscoring Formatted: Font: Italic

Deleted: required

Deleted: and

James Boers - HER2 in gastroesophageal adenocarcinomas p.13

junction had a HER2-positivity of 20.9% and 33.2%, respectively. This is substantially higher than most reports including the present study. In contrast to the present study, they found 4.9% FISH positive cases in which IHC was completely negative, and a 15% amplification rate when immunoscore was 1+. <u>Subsequent analysis failed to show clinical benefit of trastuzumab in the FISHpositive but immunonegative subgroups</u>. Another possible explanation might be that patients with advanced disease only were accrued for the ToGA trial while HER2-amplification could be to be a late event in oncogenesis. The average HER2-positivity rates of the patients included in the ToGA at the time of the report of Bang et al. did not vary according the geographical region (Europe or Asia) but was a function of histological type in concordance with our study.

The few larger studies with *in situ* hybridisation confirmed HER2 status in esophageal adenocarcinoma report a HER2-positivity rate of at least 15%. Our 27% HER2 amplification rate is in line with substantial higher HER2-positivity in esophageal carcinoma rather than (distal) gastric adenocarcinoma. Unfortunately, questions concerning definitions, segmentation of oncological entities, division of treatment groups and different research interests hinder a comprehensive view of HER2-positivity rates of the anatomical region comprising the distal esophagus and the entire stomach.

An important difference in HER2 immunoreactivity and amplification between breast cancer and gastro-esophageal adenocarcinomas is the striking heterogeneity of HER2-positivity in the latter. The 2007 ASCO/CAP HER2 Guidelines²⁵ in breast cancer demands HER2-immunoreactivity/amplification in at least 30% of breast cancer tumor areas in order to render a HER2-positivity as a conclusion. Hofmann et al³ propose to allow even less than the original HercepTest™ 10% 3+ pattern of immunoreactivity in biopsies of gastric carcinomas; in resection specimens the 10% threshold is retained. The considerable heterogeneity of HER2-positivity – 73% of all HER2-amplified cases in our study – suggests that HER2 amplification is a late event in gastro-esophageal adenocarcinomas. Nevertheless, a recent report of a large phase III trial using trastuzumab (ToGA trial ²⁰) showed clinical benefit, especially in the group with both FISH positivity and an immunoscore of at least 2+ using Herceptest. The magnitude of clinical benefit is similar to metastatic breast carcinomas in contrast to breast cancer, in which more than 95% of HER2-positive cases are homogeneously HER2-amplified. Recently, Marx et al. ¹ reported highly homogeneous HER2 amplification in multiple sections obtained

Deleted: However, HER2positivity was defined in this study as IHC immunoscore 3+ and/or FISH positive.

Deleted: At least one other phase III trial (www.clinicaltrials.gov; NCT00680901) is in progress using the drug lapatinib (directed against both HER1 and HER2).

James Boers - HER2 in gastroesophageal adenocarcinomas p.14

from 8 highly amplified cancers. Possibly, this is a selection, as they studied 166 surgically resected gastric cancers cases, 27 of which showed unequivocal amplification.

In conclusion, HER2 amplification is present in a significant proportion of esophago-gastric region adenocarcinomas (24%) but at a much lower rate in the distal stomach (7%). Both rabbit monoclonal antibodies SP3 and 4B5 can be used for initial screening for possible amplification though the 4B5 antibody has the highest negative predictive value. FISH and SISH yields identical results. The SISH assay offers relatively easy and fast assessment. Our findings provide important guidance for HER2-testing in gastroesophageal adenocarcinomas for patients where anti-HER2 treatment is considered.

D D D

Deleted: A significant difference is that SISH is carried out on the Ventana automated stainers instead of a lengthy manual procedure. Also, a chromosome 17 probe is a standard feature, performed on a separate slide besides the HER2 probe (though recently, an update of this technique came available allowing both probes to be visualised in one slide); although CISH offers a chromosome 17 probe as well usually only a HER2 in situ hybridisation is carried out.

Deleted: In situ hybridisation remains a relatively costly technique (approx. € 300) and is laborious when performed manually. Even with SISH, assessment times are considerably longer than with IHC.

James Boers - HER2 in gastroesophageal adenocarcinomas p.15

DISCLOSURE / CONFLICT OF INTEREST

This study has been supported with an unrestricted scientific grant by Roche b.v., Woerden, The

Netherlands.

ACKNOWLEDGEMENTS

The authors wish to thank prof. Marc van de Vijver for providing comments on an earlier version on the

manuscript.

REFERENCES

1. Marx AH, Tharun L, Muth J *et al.* HER-2 amplification is highly homogenous in gastric cancer. *Hum Pathol* 2009;**40**;769-777.

2. Bang YJ, Chung HC, Sawaki S *et al.* HER2-positivity rates in advanced gastric cancer: results from a large international Phase III trial. *J Clin Oncol* 2008;**26**;219s.

3. Hofmann M, Stoss O, Shi D *et al.* Assessment of a HER2 scoring system for gastric cancer: results from a validation study. *Histopathology* 2008;**52**;797-805.

4. Reichelt U, Duesedau P, Tsourlakis M *et al.* Frequent homogeneous HER-2 amplification in primary and metastatic adenocarcinoma of the esophagus. *Mod Pathol* 2007;**20**;120-129.

5. Ross JS, McKenna BJ. The HER-2/neu oncogene in tumors of the gastrointestinal tract. *Cancer Invest* 2001;**19**;554-568.

6. Tapia C, Glatz K, Novotny H *et al.* Close association between HER-2 amplification and overexpression in human tumors of non-breast origin. *Mod Pathol* 2007;**20**;192-198.

7. Kanta SY, Yamane T, Dobashi Y, Mitsui F, Kono K, Ooi A. Topoisomerase Ilalpha gene amplification in gastric carcinomas: correlation with the HER2 gene. An immunohistochemical, immunoblotting, and multicolor fluorescence in situ hybridization study. *Hum Pathol* 2006;**37**;1333-1343.

8. Kim MA, Jung EJ, Lee HS *et al.* Evaluation of HER-2 gene status in gastric carcinoma using immunohistochemistry, fluorescence in situ hybridization, and real-time quantitative polymerase chain reaction. *Hum Pathol* 2007;**38**;1386-1393.

9. Park DI, Yun JW, Park JH *et al.* HER-2/neu amplification is an independent prognostic factor in gastric cancer. *Dig Dis Sci* 2006;**51**;1371-1379.

10. Miller CT, Moy JR, Lin L *et al.* Gene amplification in esophageal adenocarcinomas and Barrett's with high-grade dysplasia. *Clin Cancer Res* 2003;**9**;4819-4825.

11. Tanner M, Hollmen M, Junttila TT *et al.* Amplification of HER-2 in gastric carcinoma: association with Topoisomerase Ilalpha gene amplification, intestinal type, poor prognosis and sensitivity to trastuzumab. *Ann Oncol* 2005;**16**;273-278.

12. Flejou JF, Paraf F, Muzeau F *et al.* Expression of c-erbB-2 oncogene product in Barrett's adenocarcinoma: pathological and prognostic correlations. *J Clin Pathol* 1994;**47**;23-26.

13. Tsugawa K, Fushida S, Yonemura Y. Amplification of the c-erbB-2 gene in gastric carcinoma: correlation with survival. *Oncology* 1993;**50**;418-425.

14. Takehana T, Kunitomo K, Kono K *et al.* Status of c-erbB-2 in gastric adenocarcinoma: a comparative study of immunohistochemistry, fluorescence in situ hybridization and enzyme-linked immuno-sorbent assay. *Int J Cancer* 2002;**98**;833-837.

15. Motojima K, Furui J, Kohara N, Izawa K, Kanematsu T, Shiku H. erbB-2 expression in welldifferentiated adenocarcinoma of the stomach predicts shorter survival after curative resection. *Surgery* 1994;**115**;349-354.

16. Brien TP, Odze RD, Sheehan CE, McKenna BJ, Ross JS. HER-2/neu gene amplification by FISH predicts poor survival in Barrett's esophagus-associated adenocarcinoma. *Hum Pathol* 2000;**31**;35-39.

17. Jaehne J, Urmacher C, Thaler HT, Friedlander-Klar H, Cordon-Cardo C, Meyer HJ. Expression of Her2/neu oncogene product p185 in correlation to clinicopathological and prognostic factors of gastric carcinoma. *J Cancer Res Clin Oncol* 1992;**118**;474-479.

18. Risio M, De Rosa G, Sarotto I *et al.* HER2 testing in gastric cancer: molecular morphology and storage time-related changes in archival samples. *Int J Oncol* 2003;**23**;1381-1387.

19. Barros-Silva JD, Leitao D, Afonso L *et al.* Association of ERBB2 gene status with histopathological parameters and disease-specific survival in gastric carcinoma patients. *Br J Cancer* 2009;**100**;487-493.

20. Van Cutsem E, Kang Y, Chung JK *et al.* Efficacy results from the ToGA trial: A phase III study of trastuzumab added to standard chemotherapy in first-line human epidermal growth factor 2 (HER2)-positive advanced gastric cancer. *J Clin Oncol* 2009;**27**.

21. Tew WP, Kelsen DP, Ilson DH. Targeted therapies for esophageal cancer. *Oncologist* 2005;**10**;590-601.

22. Hamilton SR, Aaltonen LA. *Pathology and genetics of tumours of the digestive system*. Lyon: IARC Press, 2000;314.

23. Enzinger PC, Mayer RJ. Esophageal cancer. N Engl J Med 2003;349;2241-2252.

24. Dicken BJ, Bigam DL, Cass C, Mackey JR, Joy AA, Hamilton SM. Gastric adenocarcinoma: review and considerations for future directions. *Ann Surg* 2005;**241**;27-39.

25. Wolff AC, Hammond ME, Schwartz JN *et al.* American Society of Clinical Oncology/College of American Pathologists Guideline Recommendations for Human Epidermal Growth Factor Receptor 2 Testing in Breast Cancer. *Arch Pathol Lab Med* 2007;**131**;18.

26. Milanezi F, Carvalho S, Schmitt FC. EGFR/HER2 in breast cancer: a biological approach for molecular diagnosis and therapy. *Expert Rev Mol Diagn* 2008;**8**;417-434.

27. Sheppard B. Results of the College of American Pathologists HER2 proficiency exam. *BioPerspectives - The Ventana newsletter*. Ventana, 2007;3.

28. Ricardo SA, Milanezi F, Carvalho ST, Leitao DR, Schmitt FC. HER2 evaluation using the novel rabbit monoclonal antibody SP3 and CISH in tissue microarrays of invasive breast carcinomas. *J Clin Pathol* 2007;**60**;1001-1005.

29. Dietel M, Ellis IO, Hofler H *et al.* Comparison of automated silver enhanced in situ hybridisation (SISH) and fluorescence ISH (FISH) for the validation of HER2 gene status in breast carcinoma according to the guidelines of the American Society of Clinical Oncology and the College of American Pathologists. *Virchows Arch* 2007;**451**;19-25.

31. Nunes CB, Rocha RM, Reis-Filho JS *et al.* Comparative analysis of six different antibodies against Her2 including the novel rabbit monoclonal antibody (SP3) and chromogenic in situ hybridisation in breast carcinomas. *J Clin Pathol* 2008;**61**;934-938.

32. Walker RA, Bartlett JM, Dowsett M *et al.* HER2 testing in the UK: further update to recommendations. *J Clin Pathol* 2008;**61**:818-824.

33. Nordiqc. Assesment Run B6 2008. In http://www.nordiqc.org/Run-24-

B6/Assessment/assessment-HER-2.htm ed., 2008.

34. Powell WC, Hicks DG, Prescott N *et al.* A new rabbit monoclonal antibody (4B5) for the immunohistochemical (IHC) determination of the HER2 status in breast cancer: comparison with CB11, fluorescence in situ hybridization (FISH), and interlaboratory reproducibility. *Appl Immunohistochem Mol Morphol* 2007;**15**;94-102.

35. Egervari K, Szollosi Z, Nemes Z. Immunohistochemical antibodies in breast cancer HER2 diagnostics. A comparative immunohistochemical and fluorescence in situ hybridization study. *Tumour Biol* 2008;**29**;18-27.

36. Capizzi E, Gruppioni E, Grigioni AD *et al.* Real Time RT-PCR Approach for the Evaluation of ERBB2 Overexpression in Breast Cancer Archival Samples: A Comparative Study With FISH, SISH, and Immunohistochemistry. *Diagn Mol Pathol* 2008.

37. Lievre A, Bachet JB, Boige V *et al.* KRAS mutations as an independent prognostic factor in patients with advanced colorectal cancer treated with cetuximab. *J Clin Oncol* 2008;**26**;374-379.

38. Ishikawa T, Kobayashi M, Mai M, Suzuki T, Ooi A. Amplification of the c-erbB-2 (HER-2/neu) gene in gastric cancer cells. Detection by fluorescence in situ hybridization. *Am J Pathol* 1997;**151**;761-768.

39. Varis A, Zaika A, Puolakkainen P *et al.* Coamplified and overexpressed genes at ERBB2 locus in gastric cancer. *Int J Cancer* 2004;**109**;548-553.

40. Yano T, Doi T, Ohtsu A *et al.* Comparison of HER2 gene amplification assessed by fluorescence in situ hybridization and HER2 protein expression assessed by immunohistochemistry in gastric cancer. *Oncol Rep* 2006;**15**;65-71.

James Boers - HER2 in gastroesophageal adenocarcinomas p.17

TABLES AND FIGURES

Table 1. Histologic ³⁷ classification and anatomical position of the adenocarcinomas.

			Anator	nic position	1	
			Total			Total
Laurén classification	esophagus	cardia	EGR	body	antrum	distal stomach
intestinal	40 <u>(91%)</u>	23 <u>(82%)</u>	63 <u>(88%)</u>	15 <u>(62%)</u>	39 <u>(78%)</u>	54 <u>(73%)</u>
mixed	3 <u>(7%)</u>	3 <u>(11%)</u>	6 <u>(8%)</u>	6 <u>(25%)</u>	3 <u>(6%)</u>	9 <u>(12%)</u>
diffuse	1 <u>(2%)</u>	2 <u>(7%)</u>	3 <u>(4%)</u>	3 <u>(13%)</u>	6 <u>(12%)</u>	9 <u>(12%)</u>
mucinous	0 <u>(0%)</u>	0 <u>(0%)</u>	0 <u>(0%)</u>	0 <u>(0%)</u>	2 <u>(4%)</u>	2 <u>(3%)</u>
total	44 <u>(100%)</u>	28 <u>(100%)</u>	72 <u>(100%)</u>	24 <u>(100%)</u>	50 <u>(100%)</u>	74 <u>(100%)</u>

EGR: esophagogastric region

ι, <u>1963</u> 72<u>(11</u>

James Boers - HER2 in gastroesophageal adenocarcinomas p.18

Table 2. SP3 versus 4B5 HER2 immunoscores.

i					
			4	35	
SP3	0	1+	2+	3+	total
0	105	15	5	0	125 <u>(86%)</u>
1+	<u>1</u> ,	2	1	0	4 <u>(3%)</u>
1+	<u></u>		«!		<u>4 (3 /a)</u>
2+	0	0	0	6	6 <u>(4%)</u>
3+	0	<u>0</u>	0	11	11 <u>(7%)</u>
51	5				
	10 <u>6,</u> _	17	<u>6</u>	17	
total	(72%)	(12%)	(4%)	(12%)	146 (100%)

Table 3A. HER2 SP3 and 4B5 immunoscores versus Silver in situ hybridisation (SISH)

	ISH					
SP3	neg	pos	total			
0	123 (98%)	2 (2%)	125			
1+	1 (25%)	3 (75%)	4			
2+	0 (0%)	6 (100%)	6			
3+	0 (0%)	11 (100%)	11			
total	124	22	146			

		ISH	
4B5	neg	pos	total
0	106 (100%)	0 (0%)	106
1+	16 (94%)	1 (6%)	17
2+	2 (33%)	4 (66%)	6
3+	0 (0%)	17 (100%)	17
total	124	22	146

101

Table 3B. HER2 SP3 and 4B5 immunoscores versus FISH

		ISH			
SP3	neg	pos	total	4B5	I
0	19 (90%)	2 (10%)	21	0	2 (
1+	1 (25%)	3 (75%)	4	1+	16
2+	0 (0%)	6 (100%)	6	2+	2
3+	0 (0%)	11 (100%)	11	3+	0
total	20	22	42	total	

		ISH			
total	4B5	neg	pos	total	
21	0	2 (100%)	0 (0%)	2	
4	1+	16 (94%)	1 (6%)	17	
6	2+	2 (33%)	4 (66%)	6	
11	3+	0 (0%)	17 (100%)	17	
42	total	20	22	42	

PO. O

Page 20 of 28

[1]

James Boers - HER2 in gastroesophageal adenocarcinomas p.20

Table 4, SP3 and 4B5 immunoscores versus percentage IHC positive cells in amplified/nonamplified

Γ

4B5 in relation to amplificati

Deleted: Table 4. SP3 and

tumors

		% pc				
		1-	11-	51-	76-	Sub-
SP3	0	10	50	75	100	total
0	0	1	1	0	0	2
1+	0	0	2	0	1	3
2+	0	0	2	0	4	6
3+	0	0	4	0	7	11
		1-	11-	51-	76-	sub-
4B5	0	10	50	75	100	total
0	0	0	0	0	0	0
1+	0	0	1	0	0	1
2+	0	1	2	0	1	4
3+	0	0	6	0	11	17

ISH positive



James Boers - HER2 in gastroesophageal adenocarcinomas p.21

Table 5, Number (and percentage of biopsies) of HER2 amplified cases versus Laurén classification

and anatomical location.

Anatomical position Total Total Laurén EGR distal stomach esophagus cardia body antrum intestinal 12<u>(30%)</u> 5<u>(22%)</u> 17<u>(27%)</u> 1<u>(7%)</u> 2<u>(5%)</u> 3(6%) mixed 0 (0%) 0 (0%) 0<u>(0%)</u> 1 (17%) 1 (33%) 2<u>(22%)</u> diffuse 0<u>(0%)</u> 0<u>(0%)</u> 0<u>(0%)</u> 0<u>(0%)</u> 0<u>(0%)</u> 0<u>(0%)</u> 0_(0%) 0<u>(0%)</u> 0_(0%) 0<u>(0%)</u> mucinous 0 (0%) 0 (0%) 2<u>(8%)</u> total 12<u>(27%)</u> 5<u>(18%)</u> 17<u>(24%)</u> 3<u>(6%)</u> 5<u>(7%)</u>

Published on behalf of the British Division of the International Academy of Pathology

Deleted: 6

Formatted Table

James Boers - HER2 in gastroesophageal adenocarcinomas p.22

Table <u>6, HER</u>	2 status in studies	with ISH on ade	enocarcinom	as			Deleted: Table 7. Percent
	Reference	method	n (total)	n (pos)	% (pos)	*	HER2-positivity ¶
Stomach	lshikawa ³⁸	FISH	105	19	18%		rofmatted fable
	Takehana ¹⁴	FISH	352	29	8%		
	Risio ¹⁸	FISH	72	11	15%		
	Varis ³⁹	CISH	52	9	17%		
	Tanner ¹¹	CISH	131	16	12%		
	Park ⁹	FISH/CISH	182	7	4%		
	Yano ⁴⁰	FISH	200	54	27%		
	Kim ⁸	FISH	248	19	8%		
	"Barros-Silva ¹⁹	FISH	463	38_	8%_	/	<pre>{ Formatted: Font: (Default) Arial</pre>
	Marx ¹	FISH	166	27	16%_	/	(Default) Arial
		total	1.981	229	mean 12%		
Esophagus	Brien ¹⁶	FISH	63	12	19%		
	Tanner ¹¹	CISH	100	24	24%		

Reichelt ⁴ FISH 110 16 15%
Tanner ¹¹ CISH 100 24 24%

FISH: fluorescence in situ hybridisation; CISH: chromogenic in situ hybridisation

James Boers - HER2 in gastroesophageal adenocarcinomas p.23

FIGURE LEGENDS

Figures 1 / **2.** Figures 1 (SP3 IHC) and 2 (4B5 IHC) show identical cases. 1A: basolateral staining in SP3 (Score 1+) but in 2A a 3+ staining pattern in 4B5; 1B and 2B: 1+ staining in both SP3 and 4B5; 1C and 2C (low magnification): heterogeneous staining with 3+ pattern in the right half of the tumor and a 1+ staining in the left side, identical in SP3 and 4B5; 1D and 2D: detail of the 1+ / 3+ transition zone.

Figure 3 / **4**. Figure 3 (SISH) and 4 (FISH) with identical cases. 3A and 4A: high amplification; 3B and 4B: low amplification; 3C and 4C: (lower magnification) area with (white arrow) and without (yellow arrow) magnification; 3D: Chromosome 17 SISH: polysomy with > 3 copies chromosome 17 per nucleus; 4D: polysomy. FISH: red dots = HER2; green dots = Chromosome 17.

Figure 5. A: 4B5 IHC: background staining in foveolar layer of gastric epithelium; B: 4B5 IHC: strong nuclear and cytoplasmic background staining in a diffuse type adenocarcinoma; C: HER2 SISH: nuclear haze; D: FISH: red granular background staining of some nuclei (encircled) among nuclei showing high amplification.

James Boers - HER2 in gastroesophageal adenocarcinomas p.24

FIGURES

3 files in EPS:

Figures 1 and 2 (one page)

Figures 3 and 4 (one page)

Figure 5 (half page)

END OF MANUSCRIPT

Page 20: [1] DeletedJames Evan BoersTable 4. SP3 and 4B5 in relation to amplification

3/20/2010 10:43:00 AM

	SP3	4B5
concordance	96,6%	97,9%
discordance	3,4%	2,1%
positive predictive		
value	100,0%	91,3%
negative predictive		
value	96,1%	99,2%
sensitivity	77,3%	95,5%
specificity	100,0%	98,4%

-----Page Break------Page Break------

Page 22: [2] DeletedJames Evan Boers3/20/2010 10:43:00 AMTable 7. Percentage HER2-positivity

	A weter with the estition							
	Anatomical position							
						Total		
			Total			distal		
Laurén	esophagus	cardia	EGR	body	antrum	stomach		
				-				
intestinal	30%	22%	27%	7%	5%	6%		
		/•						
mixed	0%	0%	0%	17%	33%	22%		
IIIXCu	070	070	0 /0	17 /0	0070			
diffuse	0%	0%	0%	0%	0%	0%		
anuse	0%	0%	U 70	0%	0%	0%		
			0.01	0.01		001		
mucinous	0%	0%	0%	0%	0%	0%		
total	27%	18%	24%	8%	6%	7%		

-----Page Break-----

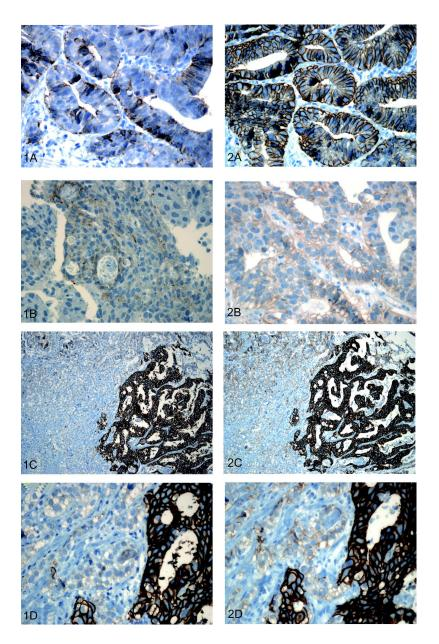

Figures 1 / 2. Figures 1 (SP3 IHC) and 2 (4B5 IHC) show identical cases. 1A: basolateral staining in SP3 (Score 1+) but in 2A a 3+ staining pattern in 4B5; 1B and 2B: 1+ staining in both SP3 and 4B5; 1C and 2C (low magnification): heterogeneous staining with 3+ pattern in the right half of the tumor and a 1+ staining in the left side, identical in SP3 and 4B5; 1D and 2D: detail of the 1+ / 3+ transition zone. 144x219mm (600 x 600 DPI)

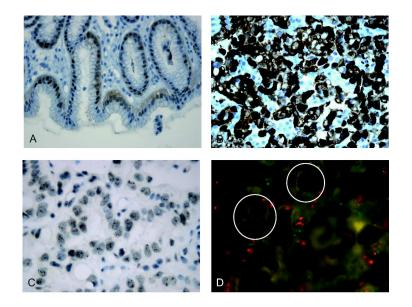

Figure 5. A: 4B5 IHC: background staining in foveolar layer of gastric epithelium; B: 4B5 IHC: strong nuclear and cytoplasmic background staining in a diffuse type adenocarcinoma; C: HER2 SISH: nuclear haze; D: FISH: red granular background staining of some nuclei (encircled) among nuclei showing high amplification. 144x236mm (600 x 600 DPI)

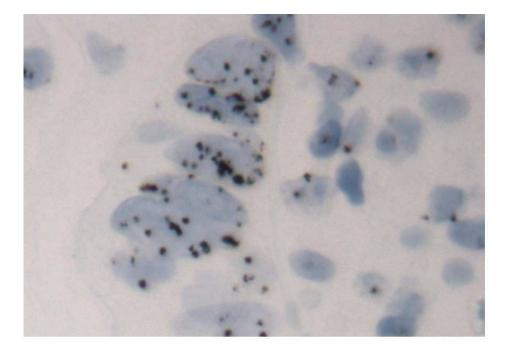

NOTE: we discarded original panel 3&4, which is and was in .eps format as required. However, the new panel 3&4 can now not be uploaded for .eps file format was not accepted. We would like to know how we can upload the new panel 3&4. As for now, we have a low resolution net figure 3D as a example to show to the reviewer.

240x199mm (100 x 100 DPI)