

CORONARY STENTING AFTER FAILURE OF CONSERVATIVE TREATMENT FOR SPONTANEOUS CORONARY DISSECTION. USEFULNESS OF THE INTRAVASCULAR ULTRASOUND

Vicens Marti, Joan Garcia-Picart, Jordi Balcells

▶ To cite this version:

Vicens Marti, Joan Garcia-Picart, Jordi Balcells. CORONARY STENTING AFTER FAILURE OF CONSERVATIVE TREATMENT FOR SPONTANEOUS CORONARY DISSECTION. USE-FULNESS OF THE INTRAVASCULAR ULTRASOUND. Journal of Clinical Ultrasound, 2011, 10.1002/jcu.20796. hal-00614640

HAL Id: hal-00614640 https://hal.science/hal-00614640

Submitted on 14 Aug 2011 $\,$

HAL is a multi-disciplinary open access archive for the deposit and dissemination of scientific research documents, whether they are published or not. The documents may come from teaching and research institutions in France or abroad, or from public or private research centers. L'archive ouverte pluridisciplinaire **HAL**, est destinée au dépôt et à la diffusion de documents scientifiques de niveau recherche, publiés ou non, émanant des établissements d'enseignement et de recherche français ou étrangers, des laboratoires publics ou privés.



Journal of Clinical Ultrasound

CORONARY STENTING AFTER FAILURE OF CONSERVATIVE TREATMENT FOR SPONTANEOUS CORONARY DISSECTION. USEFULNESS OF THE INTRAVASCULAR ULTRASOUND

Journal:	Journal of Clinical Ultrasound
Manuscript ID:	JCU-09-319.R1
Wiley - Manuscript type:	Case Report
Keywords:	intravascular ultrasound, coronary stenting, coronary dissection



1 2 3 4 5 6 7	CORONARY STENTING AFTER FAILURE OF CONSERVATIVE TREATMENT FOR SPONTANEOUS CORONARY DISSECTION. USEFULNESS OF THE INTRAVASCULAR ULTRASOUND
8 9 10 11 12 13 14	
15 16 17 18 19 20 21	
22 23 24 25 26 27 28	
29 30 31 32 33 34 35	
36 37 38 39 40 41 42	
43 44 45 46 47 48 49	
50 51 52 53 54 55 56	
57 58 59 60	

ABSTRACT

Spontaneous coronary dissection of a coronary artery is a rare cause of acute coronary syndrome. Optimal treatment has not yet been established. We describe a woman with spontaneous dissection of the left anterior descending artery who presented transitory angina and electrocardiographic ST segment elevation in precordial leads. Conservative treatment was carried out. The angina and electrocardiographic changes recurred three days later. An intravascular vascular untrasound was performed and the patient was stabilized following stenting. Stress testing was negative at six-month follow up and she remained asymptomatic at 18 months. We discuss the usefulness of study . an intravascular ultrasound study to establish the therapeutic strategy.

INTRODUCTION

Spontaneous coronary artery dissection is a rare cause of acute coronary syndrome and sudden death. Prevalence is highest in the peripartum or postpartum period in young women with no cardiovascular risk. It has occasionally been related to intensive physical exercise, cocaine abuse, collagen vascular diseases and antiphospholipidic syndrome. Spontaneous coronary artery dissection most commonly affects the left main coronary artery, the left anterior descending coronary artery (LDA), or both. Prognosis is related to early diagnosis^{1,2}. We describe a woman who had spontaneous coronary artery dissection of the LAD artery in whom angina recurred after initial conservative treatment. She was successfully treated with stent implantation. We emphasise the usefulness of the intravascular ultrasound study (IVUS) before stent implantation.

CASE REPORT

A 52-year-old woman was referred to our coronary care unit with intensive chest pain during moderate effort, associated with autonomic symptoms of 20 minutes' duration, and an ECG showing ST segment elevation of 2 mm in v_2 to v_4 precordial leads. She had a history of smoking, mild obesity, and arterial hypertension treated with bisoprolol. She had recently lost 5 kg in about two weeks as the result of a rigorous hyperproteic diet. When the patient arrived at our center she was asymptomatic and the electrocardiogram was normal. The coronary angiogram showed a diffuse luminal narrowing of the LAD artery from below the origin of the first diagonal to the apical segment (Figure 1, A). Diffuse coronary dissection was diagnosed in the LAD artery. The right coronary and circumflex arteries were normal. Creatine phosphokinase was 142 U/L and troponin was T 0.118 µg/L. Conservative treatment (atenolol, nitroglycerine, clopidogrel, acetyl-salicylic acid, atorvastatin and intermediate doses of enoxaparin) was adopted because the patient was stable. Three days later, she presented a recurrent episode of angina with ST elevation of 2 mm, extending to leads v_5-v_6 . A second coronary angiogram showed persistence of the diffuse narrowing of the

distal LAD artery and occlusion at the apical segment (Figure 2). Before performing an IVUS, we administered bivalirudin at doses of 0.75 mg/kg/weight followed by a perfusion of 1.5 mg/kg during the procedure. After placing an angioplasty catheter and passing a 0.014" guide-wire to the LAD artery, an IVUS using an Atlantis SR Pro 40 MHz coronary imaging catheter (Boston Scientific, Freemont, Ca) was performed to establish correct positioning of the guide-wire in the true lumen and to assess the extension of dissection. No hematoma was seen in the left main or in the proximal or medium segments of the LAD artery (Figure 2, slice 1). A large hypodense image observed about 3 mm below the origin of the diagonal artery was suggestive of an intramural hematoma likely due to recent bleeding (Figure 2, slice 2). A dense extraluminal image suggested an organized hematoma extending through the distal segment with internal hypodense areas (Figure 2, slice 3-4). Since the patient had angina and ST elevation we decided to stent the LAD artery. Stenting was started distally, progressing upwards. Six overlapping conventional stents were implanted: Vision 2,25x18 mm (Abbot Vascular, Santa Clara, Ca); Vision 2,75x12 mm; Driver 2,75x18 mm (Medtronic Inc, Minneapolis, MN), Driver 3.0x24 mm, Driver 3x18 mm, Driver 3.25x30 mm. Balloons were inflated to 15-20 atm, including the overlapping stent segments and flow was reestablished (Figure 1,B). The chest pain disappeared and the ECG normalized. Creatine phosphokinase was 807 U/L and T troponin was 1.8 µg/L. Echography showed mild hypokinesis with a global left ventricular ejection fraction of 60%. Laboratory tests were performed to rule out associated connective tissue disorders and vasculitis. No etiologic cause of the dissection was found. At discharge, in addition to oral nitroglycerin and atenolol, we prescribed clopidogrel 75 mg/day for one year and acetyl-salicylic acid 100 mg/day indefinitely. At 6-month follow-up the myocardial perfusion study using a photon emission computed tomography (SPECT) showed a focal apical necrosis without signs of ischemia in the remaining segments. At 18-month follow up the patient was free of ischemic symptoms and a conventional stress test was negative.

DISCUSSION

The pathogenesis of spontaneous coronary artery dissection is related to a coronary artery disruption that causes a false lumen with an intramural hemorrhage. It progressively compresses the true lumen, leading to myocardial ischemia. Diagnosis is usually made by coronary angiography in the setting of an acute coronary syndrome. Due to the rarity of this event, there is no consensus and optimal treatment remains a challenge. Treatment should be individualised, taking into account the clinical situation, dissection extension, degree of luminal compression, myocardium at risk, multivessel or left main artery involvement and underlying atherosclerotic disease. Conservative treatment with beta-blockers, antiplatelet aggregation and anticoagulation may resolve the hematoma and prevent thrombosis¹. This approach would be indicated in stable patients.

Optional therapies include coronary artery bypass and stenting. Patients with underlying atherosclerotic disease, multiple vessel dissection or involvement of the left main artery could benefit from an aortocoronary bypass³⁻⁵. Coronary stenting is an increasingly used approach as it rapidly provides lumen permeability^{4,5}. It is a valid option in unstable patients with ST elevation with angina and in stable patients with a focal dissection. Stenting has also been successful in patients with left main artery involvement⁶ and multi-vessel disease⁷. The inconvenience of stenting is that hematoma may spread, increasing the need for further stenting⁸. To avoid this complication in the present patient we implanted the stents in an upward direction, from the distal to the proximal segment as far as the healthy arterial segment. Stenting may also cause occlusion of the lateral branch due to the adventitial distribution of the hematoma in the arterial wall. Late complications of stenting are restenosis and lack of stent apposition once the hematoma has been reabsorbed, especially when small diameter stents have been implanted. Use of bare-metal and drug-eluting stents has been reported^{5,9} but the restenosis rate is unknown. Since our patient was asymptomatic and spontaneous reabsorption of the hematoma was likely, conservative

treatment was decided to avoid the need for cardiac surgery or multiple stenting. However, three days later the ST segment again became elevated and stent implantation was required. We decided to implant bare-metal stents instead of drugeluting stents in view of the positive results reported in the literature and because of the risk of later thrombosis with drug-eluting stents^{5,9,10}. IVUS was useful to plan the therapeutic strategy. It differentiated luminal narrowing due to intramural hematoma from a spasm or a diffuse atherosclerotic lesion. It allowed us to assess the extension of the dissection and helped to clarify whether the left main and the proximal LDA artery were also involved, thereby limiting stent implantation. Since coronary angiography provides only a luminal image, stent size calculation is difficult, especially in long dissections. IVUS in this setting allows accurate calculation of vessel size. In coronary dissection there is a risk of inadvertently wiring the false lumen. IVUS assures that the guide-wire is placed in the true lumen, yielding safe stent implantation. In the present case, IVUS helped us to localize the entrance towards the false lumen and to understand the mechanism of recurrence of angina. Distal LAD artery occlusion was seen at the apical level in the second coronary angiogram. IVUS suggested that the entrance was a few millimeters beyond the origin of the first diagonal artery and that occlusion of the distal LAD may have been responsible for the sudden re-bleeding into the false lumen on the third day, causing downwards expansion of the hematoma. This possibility indicates that close surveillance is needed in patients receiving conservative treatment.

In summary, the present case describes the failure of conservative therapy in a woman with spontaneous coronary dissection, highlighting the relevance of IVUS in diagnosis, and illustrating the good results with stent implantation.

REFERENCES

1. DeMaio SJ, Kinsella SH, Silverman ME. Clinical course and long term prognosis of spontaneous coronary artery dissection. Am J Cardiol 1989; 64: 471-74.

 Basso C, Morgagni GL, Thiene G. Spontaneous coronary artery dissection: a neglected cause of acute myocardial ischaemia and sudden death. Heart 1996; 75: 451-4.

3. Tsimikas S, Giordano FJ, Tarazi RY, Beyer RW. Spontaneous coronary artery dissection in a patient with renal transplantation. J Invasive Cardiol 1999; 11: 316-21.

4. Hong MK, Satler LF, Mintz GS, Wong SC, Kent KM, Pichard AD, Popma JJ, Leon MB. Treatment of spontaneous coronary artery dissection with intracoronary stenting. Am Heart J 1996 ;132. 200-2.

 Vale PR, Baron DW. Coronary artery stenting for spontaneous coronary artery dissection: a case report and review of the literature. Cathet Cardiovasc Diagn 1998; 45: 280-6

6. Le MQ, Ling FS. Spontaneous dissection of the left main coronary artery treated with percutaneous coronary stenting. J Invasive Cardiol. 2007;19: E218-21.

7. Azzarelli S, Fiscella D, Amico F, Giacoppo M, Argentino V, Fiscella A. Multivessel spontaneous coronary artery dissection in a postpartum woman treated with multiple drug-eluting stents. J Cardiovasc Med (Hagerstown) 2009;10: 340-3.

8. Chue CD, Routledge HC, Townsend JN. Spontaneous coronary artery dissection and the role for percutaneous coronary intervention: to treat or not to treat? J Invasive Cardiol 2009; 21: E44-7.

9. Porto I, Banning AP. Intravascular ultrasound imaging in the diagnosis and treatment of spontaneous coronary dissection with drug-eluting stents. J Invasive Cardiol 2004;
16: 78-80.

10. Joner M, Finn AV, Farb A, Mont EK, Kolodgie FD, Ladich E, Kutys R, Skorija K, Gold HK, Virmani R. Pathology of drug-eluting stents in humans: delayed healing and late thrombotic risk. J Am Coll Cardiol 2006; 40: 193-202.



LEGENDS

Figure 1. A: The coronary angiogram showed a diffuse luminal narrowing of the anterior descending coronary artery from close to the first diagonal to the apical segment due to spontaneous coronary dissection (arrows). **B:** Coronary angiogram after stenting.

Figure 2. Above: Angiogram showing occlusion of the apical segment of the anterior descending coronary artery. Numbered cross-sectional intravascular ultrasound images and the corresponding transversal segment in the coronary angiogram of the anterior left descending coronary artery are shown. **Below**: Four ultrasound images are shown. Slice 1 shows an ultrasound image with a small atherosclerotic plaque in the arterial wall and the origin of the first diagonal branch. No image of dissection is seen. Slice 2. Note the hypodense images suggestive of recent bleeding. Slice 3. Image of an organized hematoma encircling almost the entire circumference of the vessel. Slice 4. Image of an organized hematoma with internal hyperdense areas of unclotted blood.

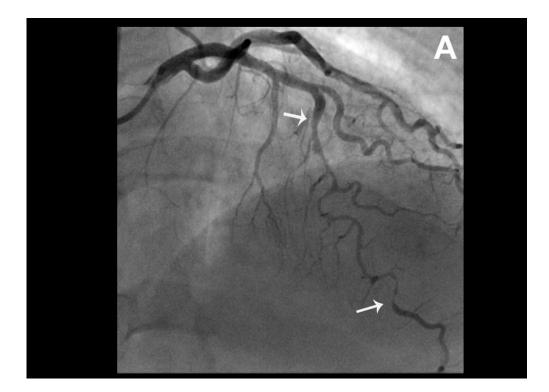

Figure 1. A: The coronary angiogram showed a diffuse luminal narrowing of the anterior descending coronary artery from close to the first diagonal to the apical segment due to spontaneous coronary dissection (arrows).

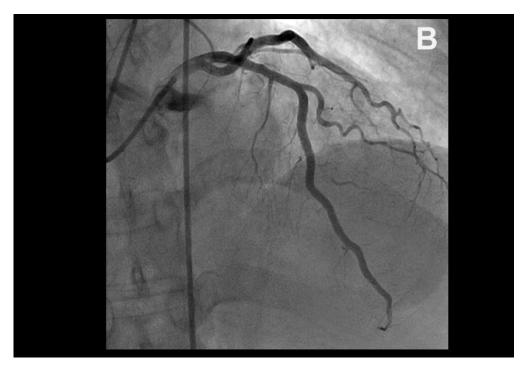

B: Coronary angiogram after stenting.

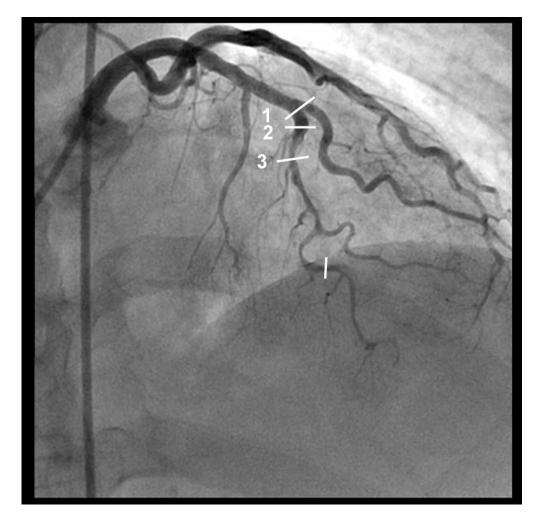

Figure 2. Above: Angiogram showing occlusion of the apical segment of the anterior descending coronary artery. Numbered cross-sectional intravascular ultrasound images and the corresponding transversal segment in the coronary angiogram of the anterior left descending coronary artery are shown. 35x34mm (600 x 600 DPI)

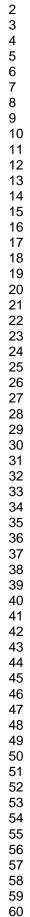

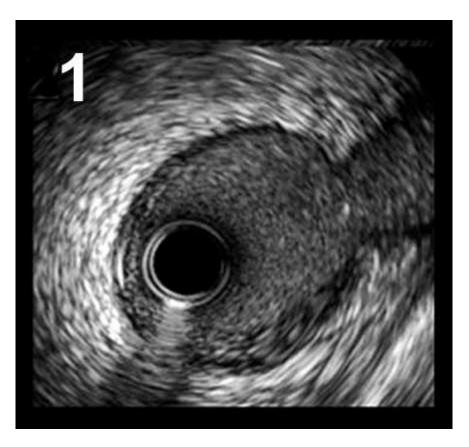

Below: Four ultrasound images are shown. Slice 1 shows an ultrasound image with a small atherosclerotic plaque in the arterial wall and the origin of the first diagonal branch. No image of dissection is seen.



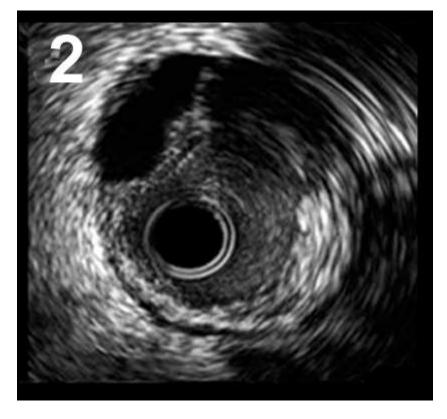



3 4

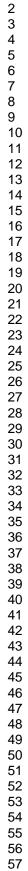



60

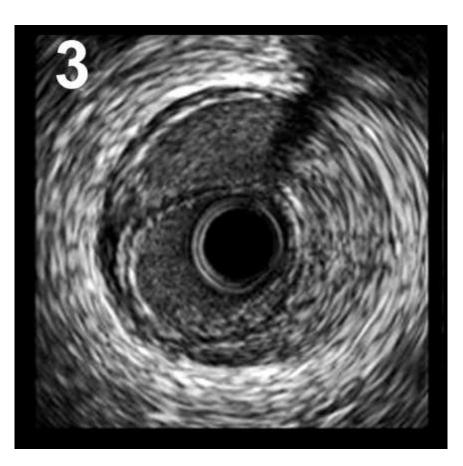

Slice 3. Image of an organized hematoma encircling almost the entire circumference of the vessel.



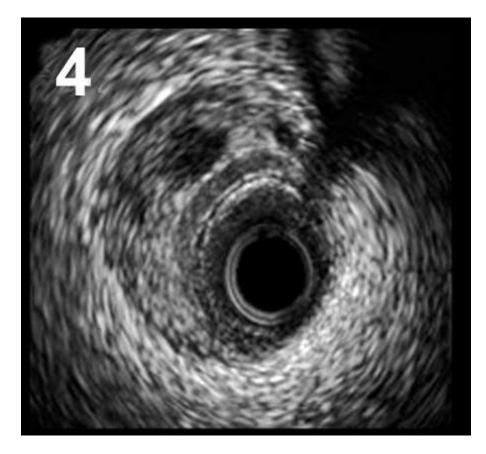

Slice 4. Image of an organized hematoma with internal hyperdense areas of unclotted blood.



1	
2	CORONARY STENTING AFTER FAILURE OF CONSERVATIVE TREATMENT
3	FOR SPONTANEOUS CORONARY DISSECTION.
4	USEFULNESS OF THE INTRAVASCULAR ULTRASOUND ECHOCARDIOGRAPHY
5	STUDY
6	
7	
8	
9	
10	
11	
12	
13	
14	
15	
16	
17	
18	
19	
20	
21	
22	
23	
24	
25	
26	
27	
28	
29	
30	
31	
32	
33	
34	
35	
36	
37	
38	
39	
40	
41 42	
42	
43	
44	
45	
46 47	
47	
48	
49	
50	
51	
52	
53 54	
54	
55	
56	
57	
58	
59	
60	

ABSTRACT

Spontaneous coronary dissection of a coronary artery is a rare cause of acute coronary syndrome. Optimal treatment has not yet been established. We describe a woman with spontaneous dissection of the left anterior descending artery who presented transitory angina and electrocardiographic ST segment elevation in precordial leads. Conservative treatment was carried out. The angina and electrocardiographic changes recurred three days later. An intravascular vascular untrasound was performed and the nting. racound study to esta. patient was stabilized following stenting. Stress testing was negative at six-month follow up and she remained asymptomatic at 10 18 months. We discuss the usefulness of an intravascular ultrasound study to establish the therapeutic strategy.

John Wiley & Sons

INTRODUCTION

Spontaneous coronary artery dissection is a rare cause of acute coronary syndrome and sudden death. Prevalence is highest in the peripartum or postpartum period in young women with no cardiovascular risk. It has occasionally been related to intensive physical exercise, cocaine abuse, collagen vascular diseases and antiphospholipidic syndrome. Spontaneous coronary artery dissection most commonly affects the left main coronary artery, the left anterior descending coronary artery (LDA), or both. Prognosis is related to early diagnosis^{1,2}. We describe a woman who had spontaneous coronary artery dissection of the LAD artery in whom angina recurred after initial conservative treatment. She was successfully treated with stent implantation. We emphasise the usefulness of the intravascular ultrasound study (IVUS) before stent implantation.

CASE REPORT

A 52-year-old female was referred to our coronary care unit with intensive chest pain during moderate effort, associated with <u>autonomic symptoms vegetation</u> of 20 minutes' duration, and an ECG showing ST segment elevation of 2 mm in v_2 to v_4 precordial leads. She had a history of smoking, mild obesity, and arterial hypertension treated with bisoprolol. She had recently lost 5 kg in about two weeks as the result of a rigorous hyperproteic diet. When the patient arrived at our center she was asymptomatic and the electrocardiogram was normal. The coronary angiogram showed a diffuse luminal narrowing of the LAD artery from below the origin of the first diagonal to the apical segment (Figure 1, A). Diffuse coronary dissection was diagnosed in the LAD artery. The right coronary and circumflex arteries were normal. <u>Creatine phosphokinase was 142 U/L and troponin was T 0.118 µg/L</u>. Conservative treatment (atenolol, nitroglycerine, clopidogrel, acetyl-salicylic acid, clexane and atorvastatine and intermediate doses of enoxaparin) was adopted because the patient was stable. Three days later, she presented a recurrent episode of angina with ST elevation of 2 mm, extending to leads v_5 - v_6 . High doces of morphine were needed to alleviate the

Journal of Clinical Ultrasound

pain. A second coronary angiogram showed persistence of the diffuse narrowing of the distal LAD artery and occlusion at the apical segment (Figure 2). Before performing an IVUS, we administered bivalirudin at doses of 0.75 mg/kg/weight followed by a perfusion of 1.5 mg/kg during the procedure. After placing an angioplasty catheter and passing a 0.014" guide-wire to the LAD artery, an IVUS using an Atlantis SR Pro 40 MHz coronary imaging catheter (Boston Scientific, Freemont, Ca) was performed to establish correct positioning of the guide-wire in the true lumen and to assess the extension of dissection. No hematoma was seen in the left main or in the proximal or medium segments of the LAD artery (Figure 2, slice 1). A large hypodense image observed about 3 mm below the origin of the diagonal artery was suggestive of an intramural hematoma likely due to recent bleeding (Figure 2, slice 2). A dense extraluminal image suggested an organized hematoma extending through the distal segment with internal hypodense areas (Figure 2, slice 3-4). Since the patient had angina and ST elevation we decided it was decided to stent the LAD artery. Stenting was started distally, progressing upwards. Six overlapping conventional stents were implanted: Vision 2,25x18 mm (Abbot Vascular, Santa Clara, Ca); Vision 2,75x12 mm; Driver 2,75x18 mm (Medtronic Inc, Minneapolis, MN), Driver 3.0x24 mm, Driver 3x18 mm, Driver 3.25x30 mm. Balloons were inflated to 15-20 atm, including the overlapping stent segments and flow was reestablished (Figure 1,B). The chest pain disappeared and the ECG normalized. Creatine phosphokinase was 807 U/L and T troponin was 1.8 µg/L. Echography showed mild hypokinesis with a global left ventricular ejection fraction of 60%. Laboratory tests were performed to rule out associated connective tissue disorders and vasculitis. No etiologic cause of the dissection was found. At discharge, in addition to oral nitroglycerine and atenolol, we prescribed clopidogrel 75 mg/day for one year and acetyl-salicylic acid 100 mg/day indefinitely. A mild apical hypokinesia was observed by echocardiography with a global left ejection fraction of 60%.—At 6-month follow-up the myocardial perfusion study using a photon emission computed tomography (SPECT) showed a focal apical necrosis without signs of

ischemia in the remaining segments. At 10-<u>18-</u>month follow up the patient was free of ischemic symptoms and a conventional stress test was negative.

DISCUSSION

The pathogenesis of spontaneous coronary artery dissection is related to a coronary artery disruption that causes a false lumen with an intramural hemorrhage. It progressively compresses the true lumen, leading to myocardial ischemia. Etiology is uncortain, but mechanisms such as disruption of the vasa vasorum, eosinophilic periadventitial inflammation, focal vasculitis, cystic medial necrosis and plaque rupture disruption in patient with atherosclerosis disease have been proposed. Diagnosis is usually made by coronary angiography in the setting of an acute coronary syndrome. Due to the rarity of this event, there is no consensus and optimal treatment remains a challenge. Treatment should be individualised, taking into account the clinical situation, (e.g. persistent angina, ST elevation), angiographic dissection extension, degree of luminal compression caused by the hematoma, myocardium at risk, multivessel or left main artery involvement and underlying atherosclerotic disease. Successful C Conservative treatment with beta-blockers, antiplatelet aggregation and anticoagulation may promote resolution resolve the hematoma and prevent thrombosis¹. This approach would be indicated in stable patients.

Coronary artery bypass or stenting are two optional therapies. Optional therapies include coronary artery bypass and stenting³⁻⁵. Patients with underlying atherosclerotic disease, multiple vessel dissection or involvement of the left main <u>artery</u> could benefit from an aortocoronary bypass. However, anastomosis of the graft on a dissected coronary artery is sometimes technically difficult³. Coronary stenting is an increasingly used approach as it rapidly provides lumen permeability^{4,5}. It is a <u>valid</u> option as a primary election treatment in unstable patients with ST elevation with angina and in stable patients with a focal dissection. Stenting has also been <u>successful</u> used <u>successfully</u> in patients with left main artery involvement⁶ and multi-vessel disease⁷. The inconvenience of stenting is that hematoma may spread, increasing the need for

Journal of Clinical Ultrasound

further stenting⁸. To avoid this complication in the present patient we implanted the stents in an upward direction, from the distal segment to the proximal segment as far as the healthy arterial segment. Stenting may also cause occlusion of the lateral branch due to the adventitial distribution of the hematoma in the arterial wall. Late complications of stenting are restenosis and lack of stent apposition once the hematoma has been reabsorbed, especially when small diameter stents have been implanted. Use of bare-metal and drug-eluting stents has been reported^{5,9} but the restenosis rate in this setting is unknown. Since our patient was asymptomatic and spontaneous reabsorption of the hematoma was likely, conservative treatment was decided so as to avoid the need for cardiac surgery or multiple stenting. However, three days later the ST segment again became elevated and stent implantation was required. We decided to implant bare-metal stents instead of drug-eluting stents in view of the positive results reported in the literature and because of the risk of later thrombosis with drug-eluting stents^{5,9,10}. IVUS was useful to plan the therapeutic strategy. It differentiated luminal narrowing due to intramural hematoma from a spasm or a diffuse atherosclerotic lesion. It allowed us to assess the extension of the dissection and helped to clarify whether the left main and the proximal LDA artery were also involved, thereby limiting us helping to limit stent implantation. Since coronary angiography provides only a luminal image, stent size calculation is difficult, especially in long dissections. IVUS in this setting allows accurate calculation of vessel size. In coronary dissection there is a risk of inadvertently wiring the false lumen. IVUS assures that the guide-wire is placed in the true lumen, yielding safe stent implantation. In the present case, IVUS helped us to localize the door entrance towards the false lumen and to understand the mechanism of recurrence of angina. Distal LAD artery occlusion was seen at the apical level in the second coronary angiogram. IVUS suggested that the door entrance was a few millimeters beyond the origin of the first diagonal artery and that occlusion of the distal LAD may have been responsible for the was ascribed to sudden re-bleeding into the false lumen on the third day, causing downwards

expansion of the hematoma. This possibility indicates that close surveillance is needed in patients receiving conservative treatment. A multidetector CT angiography or coronary angiogram is recommended to evaluate the healing or progression of the dissection at follow-up.

In summary, the present case describes the failure of conservative therapy in a woman with spontaneous coronary dissection, highlighting the relevance of IVUS in diagnosis, and illustrating the good results with stent implantation.

<text>

REFERENCES

1. DeMaio SJ, Kinsella SH, Silverman ME. Clinical course and long term prognosis of spontaneous coronary artery dissection. Am J Cardiol 1989; 64: 471-74.

2. Basso C, Morgagni GL, Thiene G. Spontaneous coronary artery dissection: a neglected cause of acute myocardial ischaemia and sudden death. Heart 1996; 75: 451-4.

3. Tsimikas S, Giordano FJ, Tarazi RY, Beyer RW. Spontaneous coronary artery dissection in a patient with renal transplantation. J Invasive Cardiol 1999; 11: 316-21.

4. Hong MK, Satler LF, Mintz GS, Wong SC, Kent KM, Pichard AD, Popma JJ, Leon MB. Treatment of spontaneous coronary artery dissection with intracoronary stenting. Am Heart J 1996 ;132. 200-2.

5. Vale PR, Baron DW. Coronary artery stenting for spontaneous coronary artery dissection: a case report and review of the literature. Cathet Cardiovasc Diagn 1998; 45: 280-6

6. Le MQ, Ling FS. Spontaneous dissection of the left main coronary artery treated with percutaneous coronary stenting. J Invasive Cardiol. 2007;19: E218-21.

7. Azzarelli S, Fiscella D, Amico F, Giacoppo M, Argentino V, Fiscella A. Multivessel spontaneous coronary artery dissection in a postpartum woman treated with multiple drug-eluting stents. J Cardiovasc Med (Hagerstown) 2009;10: 340-3.

Journal of Clinical Ultrasound

8. Chue CD, Routledge HC, Townend JN. Spontaneous coronary artery dissection and ______ Formatter the role for percutaneous coronary intervention: to treat or not to treat?, J Invasive ______ Cardiol 2009; 21: E44-7.

9. Porto I, Banning AP. Intravascular ultrasound imaging in the diagnosis and treatment of spontaneous coronary dissection with drug-eluting stents. <u>الم Invasive Cardiol 2004</u>;
16: 78-80.

10. Joner M, Finn AV, Farb A, Mont EK, Kolodgie FD, Ladich E, Kutys R, Skorija K, Gold HK, Virmani R. Pathology of drug-eluting stents in humans: delayed healing and late thrombotic risk. J Am Coll Cardiol 2006; 40: 193-202,

Formatted: Underline, Font color: Red, Complex Script Font: 11 pt, English U.K.

Formatted: Complex Script Font: 11

John Wiley & Sons

Formatted: English U.K.

pt, English U.K.

Formatted: English U.K.

LEGENDS

Figure 1. A: The coronary angiogram showed a diffuse luminal narrowing of the anterior descending coronary artery from close to the first diagonal to the apical segment due to spontaneous coronary dissection (arrows). B: Coronary angiogram after stenting.

Figure 2. Above: Angiogram showing occlusion of the apical segment of the anterior descending coronary artery. Numbered cross-sectional intravascular ultrasound images and the corresponding transversal segment in the coronary angiogram of the anterior left descending coronary artery are shown. **Below**: Four ultrasound images are shown. Slice 1 shows <u>an ultrasound image with</u> a small atherosclerotic plaque in the arterial wall and the origin of the first diagonal branch. <u>No image of dissection is seen.</u> <u>Slice 2.</u> Note the hypodense images in the slice 2 suggestive of recent bleeding. <u>Slice 3.</u> Image of an organized hematoma encircling almost the <u>entire</u> circumference of the vessel. <u>Slice 4. Image of an organized hematoma with internal hyperdense areas of unclotted blood</u>. <u>are seen in the slices 3 and 4.</u>