

Peripheral primitive neuroectodermal tumor of the orbit. Review

Ricardo Romero, Ananda Castano, Jose Abelairas, Jesus Peralta, Miguel A Garcia-Cabezas, Margarita Sanchez-Orgaz, Alvaro Arbizu, Jose Vallejo-Garcia

▶ To cite this version:

Ricardo Romero, Ananda Castano, Jose Abelairas, Jesus Peralta, Miguel A Garcia-Cabezas, et al.. Peripheral primitive neuroectodermal tumor of the orbit. Review. British Journal of Ophthalmology, 2010, 95 (7), pp.915. 10.1136/bjo.2010.186833 . hal-00602297

HAL Id: hal-00602297 https://hal.science/hal-00602297

Submitted on 22 Jun 2011

HAL is a multi-disciplinary open access archive for the deposit and dissemination of scientific research documents, whether they are published or not. The documents may come from teaching and research institutions in France or abroad, or from public or private research centers. L'archive ouverte pluridisciplinaire **HAL**, est destinée au dépôt et à la diffusion de documents scientifiques de niveau recherche, publiés ou non, émanant des établissements d'enseignement et de recherche français ou étrangers, des laboratoires publics ou privés.

TITLE PAGE

<u>1. TITLE</u>: Peripheral primitive neuroectodermal tumor of the orbit. Review.

2. CORRESPONDING AUTHOR:

NAME: Ricardo Romero.

ADDRESS: Ricardo Romero,

Urbanizacion Quinta del Sol 32,

Las Rozas 28231, Madrid,

Spain.

E-MAIL: romeromartinricardo@hotmail.com

PHONE: + 34 616726182

+ 34 916375275.

FAX: + 34 915625266.

3. AUTHORS: Ricardo Romero¹, MD; Ananda Castano², MD; Jose Abelairas¹, MD,

PhD; Jesus Peralta¹, MD, PhD; Miguel A Garcia-Cabezas³, MD, PhD; Margarita

Sanchez-Orgaz¹, MD, PhD; Alvaro Arbizu¹, MD; Jose Vallejo-Garcia¹, MD.

¹ Department of Paediatric Ophthalmology of University Hospital La Paz, Madrid, Spain.

² Department of Paediatric Ophthalmology of University Hospital Puerto de Hierro, Madrid, Spain.

³ Department of Pathology of University Hospital La Paz, Madrid, Spain.

<u>**4. LICENCE FOR PUBLICATION</u></u>: The Corresponding Author has the right to grant on behalf of all authors and does grant on behalf of all authors, an exclusive licence on a worldwide basis to the BMJ Publishing Group Ltd to permite this article (if accepted) to be published in BJO and any other BMJPGL products and sublicences such use and exploit all subsidiary rights, as set out in our licence</u>**

(http://group.bmj.com/products/journals/instructions-for-authors/licence-forms).

<u>5. COMPETING INTEREST</u>: None declared.

<u>6. KEYWORDS</u>: Peripheral primitive neuroectodermal tumor of the orbit, orbital primitive neuroectodermal tumor, orbital pPNET.

7. WORD COUNT: 2532 words.

SUMMARY

Peripheral primitive neuroectodermal tumors (pPNETs) are a group of soft tissue tumors of neuroepithelial origin, that arise outside the central and sympathetic nervous system. Orbital location is infrequent, to the best of our knowledge only sixteen cases have been reported in the literature. With this article we would like to report the demographics and clinical characteristics, diagnostic features, differential diagnosis, prognosis and therapeutic options of primary orbital peripheral primitive neuroectodermal tumor, based on our patients and on the cases reported in the literature up to now. Differential diagnosis should be made with other small round cells tumors, immunohistochemical and ultrastructural techniques are essential for this purpose. Although bone invasion and extraorbital extension are possible, systemic metastases are uncommon in the cases of orbital pPNETs. Surgery has been the initial treatment in most cases; chemotherapy +/- radiotherapy is considered the best additional treatment. The orbital variety seems to be less aggressive than other forms of pPNETs since most of the patients reported were alive after the follow up period (at least 6 months).

MAIN TEXT INTRODUCTION

Peripheral primitive neuroectodermal tumors (pPNETs) are a group of malignant soft tissue tumors of neuroepithelial origin that arise outside the central and sympathetic nervous system, and occur predominantly in children and young adults.

Histopathologically, pPNET consists of small round cells with hyperchromatic nuclei, high nuclear-cytoplasmic ratio and varying degrees of neural differentiation detected by immunohistochemical and/or ultrastructural techniques.

The first case of pPNET was reported by Stout in 1918 located in the ulnar nerve¹. In 1973, Hart and Earle introduced the term primitive neuroectodermal tumor (PNET) to describe embryonal neoplasms of the central nervous system that did not fulfil the diagnostic criteria for other entities², and it was not until the late 1970s that pPNET was admitted as an own entity.

Orbital location is unusual, to the best of our knowledge only 16 cases have been reported in the literature up to April'10^{3,4,5,6,7,8,9,10,11,12,13,14,15,16,17}. We describe one case of primary orbital pPNET and discuss its clinical, histopathologic, radiologic, and therapeutic features based on our patients and on the cases reported in the literature.

MATERIALS AND METHODS

We reviewed the clinical record of one patient diagnosed with orbital pPNET in the Department of Paediatric Ophthalmology of University Hospital La Paz, Madrid, a tertiary referral centre in Spain. Recorded data included the following characteristics: demographic (age, gender), clinical (signs and symptoms, orbital location, recurrences, metastases, follow up), histopathologic, radiologic, and therapeutic.

An intensive online literature search was made in order to find all the orbital pPNET cases reported up-to-date. The sources used for the literature search included PubMed (<u>http://www.pubmed.com</u>) and The Cochrane Library (<u>http://cochranelibrary.com</u>) and the terms utilized for the search were: "Orbital peripheral primitive neuroectodermal tumor", "Orbit peripheral primitive neuroectodermal tumor", "Orbit primitive neuroectodermic tumor", "Orbital peripheral primitive neuroectodermic tumor", "Orbital peripheral tumour", "Orbit peripheral tumour", "Orbit peripheral tumour", "Orbit peripheral tumour", "Orbit peripheral primitive neuroectodermic tumor", "Orbital primitive neuroectodermic tumour", "Orbit primitive neuroectodermic tumour

CASE REPORT

A previously healthy 22-month old boy with proptosis of the right eye for the last week was referred to our hospital in February 2006.

External ocular examination showed mild eyelid inflammation and proptosis with diminished retropulsion of the right eye. The mentioned eye was displaced laterally and inferiorly with restriction of ocular movements superiorly. Apparently there was no pain. Visual acuity could not be measured because of lack of collaboration. Biomicroscopy found a 2 milimetres (mm), round, superficial, inferior ulcer in the right eye. Funduscopy of both eyes was unremarkable and intraocular pressures were normal. A computed tomography (CT) scan of the right orbit found a poorly-defined, extraconal orbital mass, superomedially located, with lateral and inferior displacement of the globe. The mass enhanced after contrast administration and measured 15x18x18 mm. There was no evidence of extraorbital extension or bone erosion (Figures 1A, 1B). A non-homogeneous lesion with some cystic spaces was described in the B-scan orbital ultrasonography performed.

A few days after the first examination, the patient was seen in the emergency department of our hospital because of acute worsening of proptosis and periorbital hematoma. An excisional biopsy of the mass, via transconjunctival orbitotomy, was then performed removing most of the tumor. The tissue was formalin fixed, processed for paraffin embedding and subsequently stained with hematoxylin-eosin and periodic acid-Schiff (PAS). Microscopically the tumor had several hemorrhagic and necrotic areas and was composed of small round blue cells with scant clear cytoplasm, inconspicuous nucleoli and high mitotic activity (Figure 1C). No rosettes or pseudorosettes were found. The PAS reaction was positive (Figure 1D). Sections were studied immunohistochemically using the following antibodies: neuron-specific enolase (code no. IR612, Dako), synaptophysin (code no. IR776, Dako), CD99 (MIC2 gene) (code no. IR057, Dako), glial fibrillary acid protein (code no. IR524, Dako), neurofilaments (code no. IR607, Dako), chromogranin (code no. IR502, Dako), S100 protein (code no. IR504, Dako), vimentin (code no. IR630, Dako), CD57 (LEU-7/HNK-1) (code no. IR647, Dako), common actin (clone HHF35, Dako), desmin (code no. IR606, Dako), CD45 (code no. IR751, Dako) and low molecular weight cytokeratin (NCL-L-CK8-TS1, Novocastra). The antibodies were applied synchronously with appropriate positive control slides. The tumor cells were positive for synaptophysin, neurofilaments (Figure 1E), CD99 (Figure 1F), chromogranin, S100 protein, vimentin and CD57. No cells were stained with antibodies against neuron-specific enolase, glial fibrillary acidic protein, desmin, common actin, CD45 and low molecular weight cytokeratin. After these histopathological and immunohistochemical findings the diagnosis of primitive neuroectodermal tumor was made.

The extensive systemic evaluation (bone marrow biopsy, cranial magnetic resonance imaging (MRI), and CT scans of thorax, abdomen, pelvis and extremities) was negative and the diagnosis of orbital pPNET was established.

The patient was successfully treated with additional radiotherapy and chemotherapy (vincristine, ifosfamide, doxorubicin, etoposide, cyclophosphamide, actinomicine), according to the Spanish Society of Paediatric Oncology (SEOP) 2001 recommendations for Ewing's sarcoma¹⁸, and he is in remission up to February'10. Consecutive orbital imaging techniques performed over these years have not detected tumoral pathology (Figures 2A, 2B).

Although very infrequent, another case of orbital pPNET was diagnosed in our department a few years ago⁷. While reviewing this case, the tumor samples were recovered and new and more complete histopathological studies, including inmunohistochemical stains, were performed obtaining new results. Paraffin sections of the tumor were stained with hematoxylin-eosin and PAS. Histopathologic examination demonstrated a proliferation of small, round blue cells with scant clear cytoplasm and without nucleoli. There were some foci of necrosis and frequent mitotic figures. No rosettes or pseudorosettes were identified. The PAS stain was negative. Sections were studied by immunohistochemistry for the list of antibodies mentioned in the previous case. These antibodies were applied synchronously with appropriate positive control slides. Immunohistochemically the tumor cells expressed synaptophysin, neurofilaments, CD99 and vimentin. All other stains (neuron-specific enolase, gilal fibrillary acid protein, chromogranin, S-100 protein, CD57, common actin, desmin, CD45, low molecular weight cytokeratin) were negative.

RESULTS

PPNETs located in the orbit are extremely rare, only sixteen cases were found after an intensive online literature search. The most important data of these sixteen cases are summarized in table 1.

	Age/	Inicial	Orbital	Bone	Rosette	Inmuno	Electron	Metastases/	Treatment	Status/
	Gender	signs/	location	invasión/		histo	microscopy	Recurrence		Follow
		symptoms		Extraorbital		chemistry				Up
				extension						
CASE 1	2 years/	Proptosis	Infero	No	+	NSE	N/A	No/ No	CHT	Alive/
Kim et al ³	male	right eye	medial			CD99			RT	30
										months
CASE 2	8 years/	Proptosis	Supero	No	+	CD99	N/A	No/ No	Surgery	Alive/ 6
Das et al⁴	female	left eye	lateral		(pseudo				0,	months
					rosette)					
CASE 3	10	Proptosis	Infero	No	+	CD99	N/A	No/ No	Surgery	Alive/
Romero et	months/	right eye	medial			S100			CHT	17
al ⁵	female					Vimentin			RT	months
CASE 4	10	Proptosis,	Infero	No	-	NSE	Cytoplasmic	No/ No	Surgery	Alive/ 8
Tamer et al⁵	years/	deviation	lateral			S100	filaments		RT	months
	male	right eye					Neurosecretory			
		Diplopia					granules			
CASE 5	6 years/	Proptosis	Medial	No	-	CD 99	N/A	Yes (Lungs)/	Surgery	Dead/
Romero et	male	right eye				Vimentin		Yes	СНТ	8 years
al ⁷						NF			RT	

						SYTPH				
CASE 6	13	Proptosis	Retro	Intracraneal	-	CD99	N/A	No/Yes	CHT	Alive/
Lezrek et al ⁸	years/	right eye	bulbar	and sinusal		S100			RT	11
	male			extension						years
CASE 7	13	Mass in	Inferior	Extension to	-	NSE	Cytoplasmic	No/ No	CHT	Dead/
Sen et al ⁹	years/	left lower		the lower lid		CD99	filaments			3
	female	lid		and left		SYTPH	Neurosecretory			months
				maxilla			granules			
CASE 8	34	Pain,	Retro	No	+	NSE	Cytoplasmic	Yes (Liver)/	Surgery	Alive/
Hyun et al ¹⁰	years/	blurred	bulbar		(pseudo	S100	filaments	Yes	CHT	35
	female	vision right			rosette)	CD57	Cytoplasmic		RT	months
		eye					microtubules			
							Neurosecretory			
							granules			
							Synaptic-like			
							junctions			
CASE 9	5 years/	Proptosis,	Retro	No	+	CD99	Neurosecrtory	No/ No	Surgery	Alive/
Alyahya et	female	pain,	bulbar		(pseudo	SYTPH	granules		CHT	34
a l ¹¹		swelling			rosette)				RT	months
		right eye								
CASE 10	28	Visual loss	Lateral	No	+	NSE	N/A	No/ No	Surgery	Alive/
Kiratli et al ¹²	years/	right eye				Vimentin				15
	male									months

CASE 11	10	Painful	Supero	Bone invasion	-	NSE	Cytoplasmic	No/ No	CHT	Alive/9
Singh et al ¹³	years/	lump in	lateral				filaments		RT	months
	female	right					Neurosecretory			
		eyebrow					granules			
CASE 12	13	Proptosis	Lateral	Νο	-	-	Neurosecretory	N/A/N/A	Surgery	N/A/
Arora et al ¹⁴	years/	left eye					granules			N/A
	female									
CASE 13	4 years/	Proptosis	Lateral	Νο	-	-	Neurosecretory	N/A/N/A	Surgery	N/A/
Arora et al ¹⁴	male	left eye					granules			N/A
CASE 14	7 years/	Proptosis	Supero	Intracraneal	+	NSE	Cytoplasmic	No/ No	Surgery	Alive/
Wilson et	female	left eye	medial	extension			microtubules		CHT	45
al ¹⁵							Neurosecretory		RT	months
							granules			
CASE 15	52	Proptosis	Lateral	No	+	GFAP	N/A	No/ No	Surgery	Alive/ 6
Shuangshoti		right eye							RT	months
et al ¹⁶	male	0,								
CASE 16	8	Swelling	Inferior	Bone invasion	+	N/A	N/A	Yes (Lymph	Surgery	Dead/
Howard et	months/	right lower						node)/ Yes	RT	14
al ¹⁷	male	lid								months

Present	22	Proptosis	Supero	No	-	CD 99	N/A	No/ No	Surgery	Alive/4
case	months/	right eye	medial			S100			CHT	years
	male					Vimentin			RT	
						NF				
						SYTPH				
						CD57				
						Chromogranin				

+: present. -: absent. N/A: non available.

NSE: neuron-specific enolase. S100: S100 protein. NF: neurofilaments. SYTPH: Synaptophysin. GFAP: glial fibrillary acid protein.

CHT: chemotherapy. RT: radiotherapy.

Orbital pPNETS mainly affect patients in paediatric ages, thirteen of the sixteen reviewed cases were younger than sixteen years of age. No sex predilection was detected.

Proptosis was the initial sign reported in the majority of cases. The most frequent orbital locations were the lateral wall (seven cases) and the inferior wall (four cases). In more than two thirds of the patients the tumor appeared in the right orbit.

Immunohistochemical techniques are the histopathologic diagnostic tool more often used to establish the diagnosis of pPNET. Neuron-specific enolase and CD99 are the immunohistochemical markers more commonly detected in the published cases, followed by S100 protein, synaptophysin, and vimentin. Ultrastructural techniques were used in eight patients, in two cases to make the histopathologic diagnosis and in the rest to confirm the results obtained by immunohistochemistry.

Bone invasion +/- extraorbital extension was detected in five cases but only three patients developed metastases (liver, lungs and lymph node). Just one of these three

patients, the one with lymph node involvement, showed bone invasion or extraorbital extension.

Multi-discipline treatment, including different combinations of surgery, chemotherapy and radiotherapy, has been used to treat most of the orbital pPNETs reported. Four patients were managed only with surgery without additional radiotherapy or chemotherapy.

Survival time was longer than thirty months in seven of the seventeen patients. Five of these seven patients with longer survival time were treated with surgery, chemotherapy and radiotherapy, the remaining two patients received chemotherapy and radiotherapy without surgery.

DISCUSSION

PNETs are a group of heterogeneous malignant neuroepithelial tumors that presumably origin from the neural crest⁹. According to the third edition of International Classification of Childhood Cancer¹⁹ and to the 2007 World Health Organization²⁰, PNETs are embryonal neoplasms that occur predominantly in children and young adults.

The majority of PNETs arise in the central nervous system and in the sympathetic nervous system. When they occur outside these locations they are called pPNETs being the thoracopulmonary region the most common primary site of pPNET, followed by the head and neck^{21,22,23}.

There is considerable controversy concerning the histogenesis of pPNET. Different hypotheses have been postulated to explain the presence of PNET out of the central nervous system and the sympathetic nervous system: spread out of undifferentiated

neuroepithelial cells to the peripheral tissues from the neural tube; migration of neuroepithelial cells in association with peripheral nerves^{16,17}.

PPNET represents 4-17% of all paediatric soft tissue tumors and appears more often in adolescents and young adults with no sex predilection^{25,51}.

Primary orbital pPNET is very infrequent, only 16 cases have been reported in the literature. There is an additional article published as an orbital pPNET²⁴ but this case corresponds to a melanotic neuroectodermal tumor with distinct clinical and histopathological features.

Orbital pPNET tend to occur in younger patients in comparison with other pPNET, only 3 of the 16 published cases had more than 13 years of age at the diagnosis. Histopathologically pPNETs are composed of small, round, hyperchromatic cells with varying degrees of neural differentiation. Differential diagnosis should be made with other small round cell tumors as: Ewing's sarcoma, neuroblastoma, rhabdomyosarcoma, lymphoma, osteogenic sarcoma and mesenchymal chondrosarcoma. In the past, pPNETs have been included within Ewing's sarcomas because they share microscopic, molecular and genetic abnormalities. Many authors consider that pPNET and extraosseous Ewing's sarcoma represent opposite ends of the same spectrum of malignancy²⁵. Both tumors present the same genetic aberrations, that is, translocation $(11;22)(q24;q12)^{26,27,28}$ and less common, translocation $(21;22)(q22;q12)^{29,30}$. Translocation (11;22)(q24;q12) results in the fusion of EWSR1 gene (Ewing's sarcoma gene) with the FL1 gene while in translocation (21;22)(q22;q12) the fusion occurs between EWSR1 gene and ERG gene. Other chromosomal rearrangements: translocation $(7;22)(p22;q12)^{31}$, translocation $(2;22)(q33;q12)^{31}$, translocation $(17;22)(q12;q12)^{29}$, and translocation $(4;19)(q35;q13)^{32}$ are rare. PPNET can be distinguished from Ewing's sarcoma and other small round cell tumors by establishing

neural differentiation. Immunohistochemical and/or ultrastructural techniques are essential for this purpose. Ewing's sarcoma has a better prognosis than pPNET, making necessary the distinction between these two entities. Schmidt et al reported a disease-free survival rate in Ewing's sarcoma patients at 7.5 years follow-up of 60% compared with 45% in pPNET patients³³.

As mentioned above, histopathologically, pPNET demonstrates varying grades of neural differentiation. Microscopically we can see Homer-Wright rosette formation; identification of Homer-Wright rosettes is associated with these tumors but it is not diagnostic of pPNET. Immnunohistochemical studies can be positive for one or several neural markers: neuron-specific enolase, synaptophysin, CD99 (MIC2 gene), glial fibrillary acid protein, neurofilaments, chromogranin, S100 protein, CD57 (LEU-7/HNK-1), and vimentin. Positive staining for the cited neural markers is very suggestive of pPNET, but it is important to consider the lack of specificity of most neural markers and the variable immunohistochemical features of pPNET. Ultrastructural studies by electron microscopy show the presence of neurosecretory granules, cytoplasmic filaments, cytoplasmic microtubules and synaptic-like junctions. Electron microscopy is a very useful technique but it is not available in many centers. Although in the case we present, no rosettes were identified on light microscopy, neural differentiation was established immunohistochemically. Unluckily we could not access to studies with electron microscopy in order to confirm ultrastructurally the diagnosis. With the improvement of the diagnostic techniques, probably more cases of pPNET will be reported in the future and it is possible that some so-called extraosseous Ewing's sarcoma, today would have been diagnosed as pPNET.

PPNET are aggressive tumors. Bone invasion and extraorbital extension have been described in the published cases of orbital pPNET^{8,9,13,15,17}, but only two cases showed

systemic metastases^{7,10}, and regional lymph node involvement was found in another case¹⁷. None of the two cases with systemic metastases showed local bone invasion or extraorbital extension. Common locations for metastases from pPNETs include bone marrow, bone, brain, and lungs. The lungs⁷ and the liver¹⁰ are the sites of the metastases reported in the two cases of orbital pPNET. The lack of metastases in the orbital form of pPNET could be explained by the poor lymphatic system of the orbit.

There is no general consensus for the best therapeutic strategy for pPNET and a therapeutic approach similar to that utilized for Ewing's sarcoma has been used because of similarities between the two tumors^{18,34,35,36}. Surgery has been the initial treatment for orbital pPNET in most cases and has been the initial therapeutic approach used in our patients, althoug some of the published cases have been treated with chemoteraphy and radiotherapy without surgery, with fairly good results^{3,8,13}. When performed, surgery should remove the tumor completely but this might be technically difficult. Chemotherapy +/- radiotherapy is considered by many authors as the best additional treatment^{3,5,8,10,11,13,15,37}. Recent studies suggest that multi-discipline treatment including systemic chemotherapy and surgery could prolong survival in patients with Ewing's sarcoma family tumors³⁸. The mentioned study reports that CAV/IE (Cyclophosphamide, Adriamycin, Vincristine/ Ifosfamide, Etoposide) scheme might be better than other chemotherapy schemes. This chemotherapy modality has been used with good results in some of the latest cases of orbital pPNET published^{3,5}, and it is very similar to the chemotherapy protocol used in our patient following the Spanish Society of Paediatric Oncology (SEOP) 2001 recommendations for Ewing's sarcoma¹⁸. Other authors defend the role of radiotherapy in the treatment of these tumors. Laskar et al suggest that radiation remains an important component in the multimodality

management of Ewing's sarcoma family tumors, recommending the use of post-

operative radiotherapy when gross or microscopic positive margins are reported and when there are clear margins but there is a poor histopahtological response to chemotherapy³⁹; according to the Cooperative Ewing Sarcoma Study (CESS) and to the European Intergroup Cooperative Ewing Sarcoma Study (EICESS) a poor histopathological response is considered when necrosis is less than 90%⁴⁰ however other authors show better results when the necrosis threshold is 95% or even 99%^{35,41}. The timing of post-operative radiation is an issue to be solved, some authors recommend the radiation after surgery within 6-10 weeks of surgery^{39,42}, while others report no significant difference with further delay⁴³.

The best survival results in the orbital pPNET patients, have been obtained in those treated with surgery, chemotherapy and radiotherapy. Five of the published patients, and the present case, have been treated with such therapeutic combination and the survival time has been longer than thirty months for all of them^{7,10,11,15}, except for one patient that was seventeen months⁵.

New therapeutic approaches based on Ewing's sarcoma biology, such as anti-vascular endothelial growth factors^{44,45}, anti-insluin-like growth factors^{46,47} retinoic acid derivatives^{48,49}, and agents that interfere with the mTOR (mammalian target of rapamycin)⁵⁰ are on study and represent promising future therapeutic options. PPNETs have rapid progression and bad prognosis, metastases and local extension are often found during initial diagnosis. The overall survival rate of pPNET is poor, Kushner et al documented a progression-free survival of localized tumors greater then 5 centimetres of 25% at 24 months⁵¹. Orbital variety seems to be less aggressive than other forms of pPNET since most of the patients reported were alive after the follow up period (at least 6 months), and since seven of the seventeen patients (41'2%) have been

alive for at least 30 months. Longer follow-up of the patients is needed to evaluate the long-term prognosis of orbital pPNET.

In conclusion, management of these tumors must be aggressive using multi-discipline treatment and a regular follow-up is mandatory to rule out recurrences and metastases. Further studies are necessary to determinate the best therapeutic guideline.

REFERENCES

- 1. Stout AP. A tumor of the ulnar nerve. Proc N Y Pathol Soc. 1918;12:2-12.
- Hart MN, Earle KM. Primitive neuroectodermal tumors of the brain in children. Cancer 1973;32:890-7.
- Kim UR, Arora V, Devanand J, Khazei HM. Multimodality treatment approach in management of primary peripheral primitive neuroectodermal tumor of the orbit. Indian J Ophthalmol 2009;57:395-8.
- Das D, Kuri GC, Deka P, Bhattacharjee K, Bhattacharjee H, Deka AC. Primary primitive neuroectodermal tumor of the orbit. Indian J Ophthalmol 2009;57:391-3.
- Romero IL, Pereira LS, Campos FA, Vital Filho J, Bison SH. Primary peripheral primitive neuroectodermal tumour of the orbit: case report. Arq Bras Oftalmol 2008;71:871-3.
- Tamer C, Oksuz H, Hakverdi S, Karazincir S, Balci A, Yaldiz M. Primary peripheral primitive neuroectodermal tumour of the orbit. Can J Ophthalmol 2007;42:138-40.
- Romero R, Abelairas J, Sanz J, Sendagorta E. Recurrence of peripheral primitive neuroectodermal tumor of the orbit with systemic metastases. Arch Soc Esp Oftalmol 2006;81:599-602.
- Lezrek M, Skiker H, Tachfouti S, Karim A, Karmane A, Bencherif Z, Cherkaoui W, Mohcine Z. Orbital primitive neuroectodermal tumor with intracranial extension. A case report. J Fr Ophtalmol 2005;28:982.
- 9. Sen S, Kashyap S, Thanikachalam S, Betharia SM. Primitive neuroectodermal tumor of the orbit. J Pediatr Ophtalmol Strabismus 2002;39:242-4.

- Hyun CB, Lee YR, Bemiller TA. Metastatic peripheral primitive neuroectodermal tumor (PNET) masquerading as liver abscess: a case report of liver metastasis in orbital PNET. J Clin Gastroenterol 2002;35:93-7.
- Alyahya GA, Heegaard S, Fledelius HC, Rechnitzer C, Prause JU. Primitive neuroectodermal tumor of the orbit in a 5-year old girl with microphthalmia. Graefes Arch Clin Exp Ophtalmol 2000;238:801-6.
- 12. Kiratli H, Bilgiĉ S, Gedikoğlu G, Ruacan S, Ozmert E. Primitive neuroectodermal tumor of the orbit in an adult. A case report and literature review. Ophthalmology 1999;106:98-102.
- 13. Singh AD, Husson M, Shields CL, De Potter P, Shields JA. Primitive neuroectodermal tumor of the orbit. Arch Ophtalmol 1994;112:217-21.
- Arora R, Sarkar C, Betharia SM. Primary orbital primitive neuroectodermal tumour with immunohistochemical and electron microscopic confirmation. Orbit 1993;12:7-11.
- 15. Wilson WB, Roloff J, Wilson JL. Primary peripheral neuroepithelioma of the orbit with intracranial extension. Cancer 1988;62:2595-601.
- 16. Shuangshoti S, Menakanit W, Changwaivit W, Suwanwela N. Primary intraorbital extraocular primitive neuroectodermal (neuroepithelial) tumour. Br J Ophthalmol. 1986;70:543-8.
- 17. Howard GM. Neuroepithelioma of the orbit. Am J Ophthalmol 1965;59:934-7.
- Segura Huerta A, Pérez-Hidalgo JA, Aparicio Urtasun J, Lopez-Tendero P, Guerrero Zotano A, Montalar Salcedo J. High Risk Ewing's sarcomas. Effectiveness and toxicity of a regimen designed for children and used in adults. Rev Oncol 2004;6:165-9.

- Steliarova-Foucher E, Stiller C, Lacour B, Kaatsch P. International Classification of Childhood. Cancer, Third Edition. Cancer 2005;105:1457-67.
- Rousseau A, Mokhtari K, Duyckaerts C. The 2007 WHO classification of tumors of the central nervous system – what has changed?. Curr Opin Neurol 2008;21:720-7.
- 21. Miller JA, Tomkovich K, Romberg C. Primitive neuroectodermal tumour of the chest wall (Askin tumour): CT and roentgenographic findings in a 51-year-old male. Respir Med 1995;89:705-8.
- 22. Jones JE, McGill T. Peripheral primitive neuroectodermal tumors of the head and neck. Arch Otolaryngol Head Neck Surg 1995:121;1392-5.
- 23. Jurgens H, Bier V, Harms D, Beck J, Brandeis W, Etspuler G, Gadner HY, Schmidt D, Treuner J, Winkler K, Gobel U. Malignant peripheral neuroectodermal tumors. A retrospective analysis of 42 patients. Cancer 1988;61:349-57.
- 24. Bansal RK, Gupta A. Primitive neuroectodermal tumour of the orbit: a case report. Ind J Ophthalmol 1995;43:29-31.
- 25. Dehner LP. Primitive neuroectodermal tumor and Ewing's sarcoma. Am J Surg Pathol 1993;17:1-13.
- 26. Lewis TB, Coffin CM, Bernard PS. Differentiating Ewing's sarcoma from other round blue cell tumors using a RT-PCR translocation panel on formalin-fixed paraffin-embedded tissues. Mod Pathol 2007;20:397-404.
- 27. Delattre O, Zucman J, Melot T, Garau XS, Zucker JM, Lenoir GM, Ambros PF, Sheer D, Turc-Carel C, Triche TJ et al. The Ewing family of tumors : a subgroup of small-round-cell tumors defined by specific chimeric transcripts. N Engl J Med 1994;331:294-9.

- 28. Silverman JF, Dabbs DJ, Ganick DJ, Holbrook CT, Geisinger KR. Fine Needle Aspiration Cytology of Neuroblastoma, Including Peripheral Neuroectodermal Tumor, with Immunocytochemical and Ultraestructural Confirmation. Acta Cytologyca 1988;32:367-75.
- Arvand A, Denny CT. Biology of EWS/ETS fusions in Ewing's family tumors. Oncogene 2001;20: 5747-54.
- 30. Denny CT. Gene rearrangement in Ewing's sarcoma. Cancer Invest 1996;14:83-8.
- Burchill SA. Molecular abnormalities in Ewing's sarcoma. Expert Rev Anticancer Ther 2008;8:1675-87.
- 32. Kawamura-Saito M, Yamazaki Y, Kaneko K, Kawaguchi N, Kanda H, Mukai H. Fushion between CIC and DUX4 up-regulates PEA3 family genes in Ewing-like sarcomas with t(4;19)(q35;q13) translocation. Hum Mol Genet 2006;15:2125-37.
- 33. Schmidt D, Herrmann C, Jurgens H, Harms D. Malignant peripheral neuroectodermal tumor and its necessary distinction from Ewing's sarcoma. A report from the Kiel Pediatric Tumor Registry. Cancer 1991;68:2251-9.
- 34. Thacker MM, Temple HT, Scully SP. Current treatment for Ewing's sarcoma.Expert Rev Anticancer Ther 2005;5:319-31.
- 35. Elomaa I, Blomqvist CP, Saeter G, Akerman M, Stenwig E, Wiebe T, Bjork O, Alvegard TA. Five-year results in Ewing's sarcoma. The Scandinavian Sarcoma Group experience with the SSG IX protocol. Eur J Cancer 2000;36:875-80.
- IwamotoY. Diagnosis and treatment of Ewing's sarcoma. Jpn J Clin Oncol 2007;37:79-89.

- 37. Kushner BH, Meyers PA, Gerald WL, Healey JH, La Quaglia MP, Boland P, Wollner N, Casper ES, Aledo A, Heller G et al. Very-high-dose short-term chemotherapy for poor-risk peripheral primitive neuroectodemal tumors, including Ewing's sarcoma, in children and young adults. J Clin Oncol 1995;13:2796-804.
- 38. Peng RJ, Sun XF, Xiang XJ, Zhen ZJ, Ling JY, Tong GL, Xia Y, Xu GC, Jiang WQ. Efficacy and survival of 92 cases of Ewing's sarcoma family of tumor initially treated with multidisciplinary therapy. Ai Zheng 2009;28:1304-9.
- Laskar S, Mallick I, Gupta T, Muckaden MA. Post-operative radiotherapy for Ewing sarcoma: when, how and how much?. Pediatr Blood Cancer 2008;51:575-80.
- 40. Schuck A, Ahrens S, Paulussen M, Kuhlen M, Konemann S, Rube C,
 Winkelmann W, Kotz R, Dunst J, Willich N, Jurgens. Local therapy in localizad
 Ewing tumors: Results of 1058 patients treated in the CESS 81, CESS 86, and
 EICESS 92 trials. Int J Radiat Oncol Biol Phys 2003;55:168-77.
- 41. Oberlin O, Deley MC, Bui BN, Gentet JC, Philip T, Terrier P, Carrie C, Mechinaud F, Schmitt C, Babin-Boillettot A, Michon J. Prognostic factors in localized Ewing's tumours and peripheral neuroectodermal tumours: the third study of the French Society of Paediatric Oncology (EW88 study). Br J Cancer 2001;85:1646-54.
- 42. Dunst J, Sauer R, Burgers JM, Hawliczek R, Kurten R, Winkelmann W, Salzer-Kuntschik M, Muschenich M, Jurgens H.. Radiation therapy as local treatment in Ewing's sarcoma. Results of the Cooperative Ewing's Sarcoma Studies CESS 81 and CESS 86. Cancer 1991;67:2818-25.

- 43. Schuck A, Rube C, Konemann S, Rube CE, Ahrens S, Paulussen M, Dunst J, Jurgens H, Willich N. Postoperative radiotherapy in the treatment of Ewing tumors: Influence of the interval between surgery and radiotherapy. Strahlenther Onkol 2002;178:25-31.
- 44. D'Adamo DR, Anderson SE, Albritton K, Yamada J, Riedel E, Scheu K, Schwartz GK, Chen H, Maki RG. Phase II study of doxorubicin and bevacizumab for patients with metastatic soft-tissue sarcomas. J Clin Oncol 2005;23:7135-42.
- 45. Dalal S, Berry AM, Cullinane CJ, Mangham DC, Grimer R, Lewis IJ, Johnston C, Laurence V, Burchill SA. Vascular endothelial growth factor: a therapeutic target for tumors of the Ewing's sarcorma family. Clin Cancer Res 2005;11:2364-78.
- 46. Benini S, Manara MC, Baldini N, Cerisano V, Massimo Serra, Mercuri M, Lollini PL, Nanni P, Picci P, Scotlandi K. Inhibition of insulin-like growth factor I receptor increases the antitumor activity of doxorubicin and vincristine against Ewing's sarcoma cells. Clin Cancer Res 2001;7:1790-7.
- 47. Benini S, Zuntini M, Manara MC, Cohen P, Nicoletti G, Nanni P, Oh Y, Picci P, Scotlandi K. Insulin-like growth factor binding protein 3 as an anticancer molecule in Ewing's sarcoma. Int J Cancer 2006;119:1039-46.
- 48. Myatt S, Burchill S. The sensitivity of the Ewing's sarcoma family of tumours to fenretinide-induced cell death is increased by EWS-Fli-dependent modulation of p38(MAPK) activity. Oncogene 2008;27:985-96.
- 49. Myatt S, Redfern C, Burchill S. p38MAPK-Dependent sensitivity of Ewing's sarcoma family of tumours to fenretinide-induced cell death. Clin Cancer Res 2005;11:3136-48.

- 50. Mateo-Lonzano S, Tirado O, Notario V. Rapamycin induces the fusion-type independent downregulation of the EWS/FLI-1 proteins and inhibits Ewing's sarcoma cell proliferation. Oncogene 2003;22:9282-87.
- 51. Kushner BH, Hajdu SJ, Gulati SC, Erlandson RA, Exelby PR, Lieberman PH. Extracranial primitive neuroectodermal tumors: the Memorial Sloan Kettering Cancer Center experience. Cancer 1991;67:1825-9.

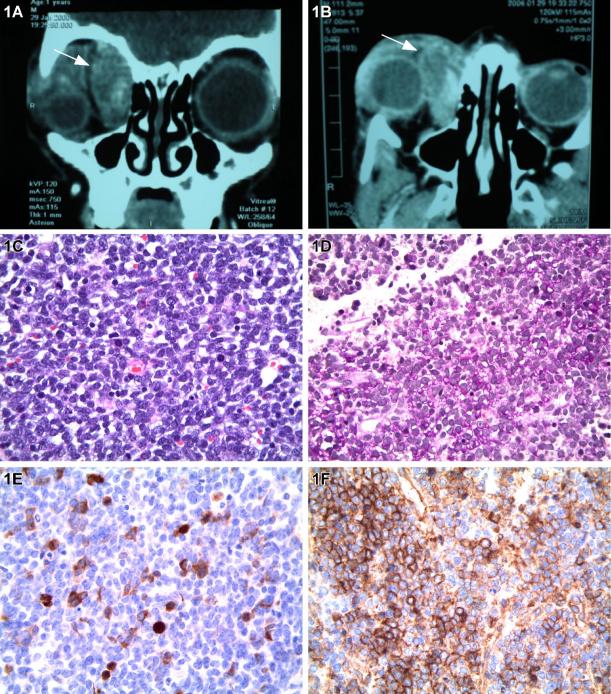

No.: 2A 00.020 SE FRIERE 15.6kHz SHR FOV RAIN 4.00 0.0sp/C 12/03:02 256X224/2 St:SI/VB 24/2 HEX P

