

The anatomic relationship between the internal jugular vein and the carotid artery in children after laryngeal mask insertion. An ultrasonographic study.

Ravi Gopal Nagaraja, Morven Wilson, Graham Wilson, Bruno Marciniak,

Thomas Engelhardt

▶ To cite this version:

Ravi Gopal Nagaraja, Morven Wilson, Graham Wilson, Bruno Marciniak, Thomas Engelhardt. The anatomic relationship between the internal jugular vein and the carotid artery in children after laryngeal mask insertion. An ultrasonographic study.. Pediatric Anesthesia, 2010, 21 (1), pp.62. 10.1111/j.1460-9592.2010.03459.x. hal-00600133

HAL Id: hal-00600133 https://hal.science/hal-00600133

Submitted on 14 Jun 2011

HAL is a multi-disciplinary open access archive for the deposit and dissemination of scientific research documents, whether they are published or not. The documents may come from teaching and research institutions in France or abroad, or from public or private research centers. L'archive ouverte pluridisciplinaire **HAL**, est destinée au dépôt et à la diffusion de documents scientifiques de niveau recherche, publiés ou non, émanant des établissements d'enseignement et de recherche français ou étrangers, des laboratoires publics ou privés.



The anatomic relationship between the internal jugular vein and the carotid artery in children after laryngeal mask insertion. An ultrasonographic study.

Journal:	Pediatric Anesthesia
Manuscript ID:	PAN-2010-0392.R1
Manuscript Type:	Original Paper
Date Submitted by the Author:	12-Oct-2010
Complete List of Authors:	Nagaraja, Ravi; Royal Aberdeen Childrens Hospital, Anaesthesia and Intensive care Wilson, Morven; Royal Aberdeen Childrens Hospital, Anaesthesia and Intensive care Wilson, Graham; Royal Aberdeen Childrens Hospital, Anaesthesia Marciniak, Bruno; Hopital Jeanne de Flandre, Pole d'Anesthesia Reanimation Engelhardt, Thomas; Royal Aberdeen Childrens Hospital, Department of Anaesthesia and Intensive Care
Key Words:	Ultrasound, Laryngeal Mask Airway, Internal Jugular vein



The anatomic relationship between the internal jugular vein and the carotid artery in children after laryngeal mask insertion. An ultrasonographic study.

Ravi Gopal Nagaraja MBBS¹; Morven Wilson MBChB¹; Graham Wilson MBChB¹; Bruno Marciniak MD²; Thomas EngelhardtMD,PhD¹

¹Royal Aberdeen Children's Hospital, Foresterhill, Aberdeen, United Kingdom

²Pôle d'Anesthésie Réanimation. Hôpital Jeanne de Flandre. CHRU Lille, France e

Author for correspondence:

Dr Ravi Gopal Nagaraja

Department of Anaesthesia,

Aberdeen Royal Infirmary,

Foresterhill Road, Aberdeen

AB25 2ZA

Email: ravinagaraja@ nhs.net

Abstract:

Background: Central venous cannulation although challenging in children and prone to complications is frequently required for total parentral nutrition and infusion of drugs.

Aim: The aim of this study was to determine the anatomic relationship between the internal jugular vein (IJV) and carotid artery (CA) before, and after, insertion of laryngeal mask airway (LMA) in children using ultrasound.

Methods: Patients aged 2-16 yrs were recruited into this prospective study and divided into 3 groups of 20 patients each: group 1: LMA size 2, group 2:LMA size 2³/₄ and group 3: LMA size 3. Prior to, and following, LMA insertion, the position, depth and time to location of the vessels was recorded. All measurements were made at the level of the cricoid cartilage in a neutral head position in the spontaneously breathing patient during expiration. The IJV position in relation to the CA was noticed as anterior (A), anterolateral (AL), lateral (L) or medial (M).

Results: The position of the IJV was found to be in the anterolateral (AL) or anterior (A) position to the CA in the majority of cases. The anatomic relationship changed in 10/120 (8.3%) following insertion of the LMA. The mean depth was 0.80 (\pm 0.15) cm for the right IJV before LMA insertion and 0.84 (\pm 0.17) cm after insertion. Similar measurements were made on the left side (0.81 (\pm 0.14) cm and 0.83 (\pm 0.18) cm). The diameter as well as the depth of the IJV increased with the age and weight of the patient.

Conclusions: This study demonstrates that the IJV is anterior or anterolateral to the artery in the majority of cases and the anatomic relationship may change following the insertion of the LMA. It supports the need of using ultrasound-guided techniques for IJV cannulation following LMA insertion in spontaneously breathing children.

Keywords: Laryngeal mask airway, Internal jugular vein, ultrasound.

, y, internal jugi

Introduction

Central venous cannulation although challenging in children and prone to complications (1,2) is often required for total parentral nutrition and infusion of drugs. Ultrasound guided central venous cannulation results in higher success rate and lower complications compared to landmark technique (3-6). The position of the internal jugular vein (IJV) in relation to the carotid artery (CA) has been studied in adults (7-9). Few studies have been reported in children, with one study demonstrating a variable position of the IJV in relation to the CA following tracheal intubation (10). This study describes the anatomic relationship between the IJV and CA before and after laryngeal mask (LMA) insertion.

Methods

Following local ethics committee approval and parental consent, a total of 60 healthy patients aged 2-16 years were recruited into this prospective study. The children were divided into different groups depending on their weight, Group1 (LMA size 2), Group 2 (LMA size 2½) and Group 3 (LMA size 3). Exclusion criteria included emergency surgery, patients requiring rapid sequence induction, parental refusal, patients with previous IJV cannulation and patients with known or suspected anatomical abnormality.

Following inhalational or intravenous induction of anaesthesia, the child was placed supine with the head in a neutral position. Ultrasound measurements of the neck were performed by a single investigator using a Sonosite (Micromaxx^R ultrasound system, Transducer SLA 13-6 MHz, 25 mm broadband linear array). The ultrasound probe was placed perpendicular to the skin and the images were obtained from the right and left side of the neck at the level of the cricoid cartilage in the spontaneously breathing patient during expiration. The positions

Pediatric Anesthesia

of the right and left IJV in relation to the CA, the depth and diameter of the vein, as well as the time taken to locate the vessel were determined. Any distortion of the vein in relation to the CA, depth and diameter were noted.

The IJV position in relation to the CA was noted as anterior (A), anterolateral (AL), lateral (L) or medial (M). All measurements were repeated following insertion of the LMA. Data are expressed as mean ± SD.

Results

Sixty patients were recruited into this study. Mean (±1 SD) age and weight were 3.45 (±6) years, 8 (±2) years, 12.3 (±1.4) years and 16.32 (±3.8) kg, 26.6 (±2.9) kg, 50.5 (±7.9) kg for groups 1, 2 and 3 respectively.

The mean depth overall was 0.80 (\pm 0.15) cm for the right IJV before and 0.84 (\pm 0.17) cm after LMA insertion and 0.81 (\pm 0.14) cm and 0.83 (\pm 0.18) cm on the left side. (Table 1) The position of the IJV was found to be in the anterolateral (AL) or anterior (A) position in relation to the CA in the majority of cases and the anatomic relationship changed in 10/120 (8.3%) following insertion of the LMA. (Figure 1) The diameter as well as the depth of the IJV increased with the age and weight of the patient.

Mean duration for localization of the vessels was 4.3 (\pm 0.9) s and 4.2 (\pm 1.0) s for the right and left IJV, respectively. The LMA was easily identified using ultrasound.

Discussion

The use of ultrasound for central venous access is associated with a lower technical failure rate; reduction in complications and faster access. The success of IJV cannulation in infants and children has been reported in different studies to vary from 77% to 97.2% (1,11). The use of ultrasound results in an 86% relative risk reduction of failure and 57% reduction in complications compared to landmark techniques (4). Verghese et al have demonstrated a 100% success rate without arterial puncture versus 77% with 25% carotid puncture in children below 12 months using ultrasound (3). Internal jugular vein cannulation by landmark methods is often difficult and carries a high incidence of CA puncture due to the close proximity and the small calibre of the vessels (11). In addition, there are anatomic variations in the relative positions of IJV and CA (7,8,10).

The LMA is useful airway device in children for a variety of surgical procedures. It is easy and atraumatic to insert, eliciting minimal autonomic response. Mason et al have demonstrated LMA is a safe device in children and in only 2.5% of cases had to use an alternate airway (12). A survey by Lopez-Gil et al in the use of LMA in children concluded that LMA provides a safe and effective form of airway management in experienced trainees (13). In children with difficult airway and intubation, LMA obtained a good airway in 73% of patients and an adequate airway in 27% of patients (14). LMA is a vital component of the difficult intubation trolley (15).

This current study determined the relationship between IJV and CA before and after laryngeal mask airway insertion at the level of cricoid cartilage in spontaneously breathing patients. Ultrasound location of the neck vessels was easy and did not delay the procedure. The IJV was anterolateral or anterior to the CA in the majority of patients with the head

1
2
3
1
4
5
6
7
8
9
10
10
11
12
13
14
15
16
17
10
18
19
20
21
22
$^{-}2$ 3 4 5 6 7 8 9 10 11 21 31 41 51 61 71 81 92 21 22 32 42 52 62 72 82 93 31 32 33 43 53 63 73 83 91 $^{-}2$ 21 22 23 24 25 26 72 82 93 31 32 33 43 53 63 73 83 91 $^{-}2$ 22 23 24 25 26 72 82 93 31 32 33 43 53 63 73 83 91 $^{-}2$ 22 23 24 25 26 72 82 93 73 73 83 91 $^{-}2$ 22 23 24 25 73 83 91 $^{-}2$ 23 24 25 73 81 $^{-}2$ 23 24 25 73 81 $^{-}2$ 23 24 25 73 81 $^{-}2$ 23 24 25 73 81 $^{-}2$ 23 24 25 73 81 $^{-}2$ 23 24 25 73 81 $^{-}2$ 23 24 25 73 81 $^{-}2$ 23 24 25 73 81 $^{-}2$ 23 24 25 73 81 $^{-}2$ 23 24 25 73 81 $^{-}2$ 23 24 25 73 81 $^{-}2$ 23 24 25 73 81 $^{-}2$ 23 24 25 73 81 $^{-}2$ 23 24 25 73 81 $^{-}2$ 23 24 25 73 81 $^{-}2$ 23 24 25 73 81 $^{-}2$ 23 24 25 73 81 $^{-}2$ 23 24 25 73 81 $^{-}$
20
24
25
26
27
28
29
20
30
31
32
33
34
35
36
27
31
38
39
40
41
42
43
44
45
46
47
48
49
49 50
51
52
53
54
55
56
50
57
58
59

placed in the neutral position and the diameter as well as the depth of the IJV increased with the age and weight of the patient and is consistent with previous reports (10).

LMA insertion did alter the anatomical relationship between the CA and IJV in approximately 8% of the spontaneously breathing patients. This may be of relevance when attempting IJV cannulation using a landmark technique following initial ultrasound location of the IJV. This study, therefore, provides further evidence for the use of ultrasound for IJV cannulation following LMA insertion in spontaneously breathing children.

References

1. Hayashi Y, Uchida O, Takaki O et al. Internal jugular vein catheterization in infants undergoing cardiovascular surgery; An analysis of the factors influencing successful catheterization. *Anesth Analg* 1992; **74**: 688-93.

2. Kua JS, Tan IK. Airway obstruction following internal jugular vein cannulation. *Anesthesia* 1997; **52**: 776-80.

3. Verghese ST, McGill WA, Patel RI et al. Ultrasound-guided internal jugular venous cannulation in infants. *Anesthesiology* 1999; **91**: 71-7.

4. Hind D, Calvert N, McWilliams R et al. Ultrasonic locating devices for central venous cannulation: meta-analysis. *BMJ* 2003; 327: 361.

5. Slama M, Novara A, Safavian A et al. Improvement of internal jugular vein cannulation using an ultrasound-guided technique. *Intensiv Care Med* 1997; **23**: 916-9.

6. Verghese ST, McGill WA, Patel RI et al. Comparison of three techniques for internal jugular vein cannulation in infants. *Pediatr Anesth* 2000; **10**: 505-11.

7. Denys BG, Uretsky BF. Anatomical variation of the internal jugular vein location: impact on central venous access. *Crit Care Med* 1991; **19**: 1516–9.

8. Troianos CA, Kuwik RJ, Pasqual JR et al. Internal jugular vein and carotid artery anatomic Relation as determined by ultrasonography. *Anesthesiology* 1996; **85**: 43–8.

9. Riopelle JM, Ruiz DP, Hunt JP et al. Circumferential adjustment of ultrasound probe position to determine the optimal approach to the internal jugular vein: a non-invasive geometric study in adults. *Anesth Analg* 2005; **100**: 512–9.

10.Roth B, Marciniak B, Engelhardt T et al. Anatomic relationship between the internal jugular vein and the carotid artery in pre-school children – an ultrasonographic study. *Pediatr Anesth* 2008; **18**: 752-6.

11. Prince SR, Sullivan RL, Hackel A. Percutaneous catheterisation of the internal jugular vein in infants and children. 1976; **44**: 170-4.

12. Mason DG, Bingham RM. The laryngeal mask airway in children. *Anaesthesia* 1990; **45**: 760-3.

13.Lopez-Gil M, Brimacombe J, Alvarez M. Safety and efficacy of the laryngeal mask airway: A prospective survey of 1400 children. *Anaesthesia* 1996; **51**: 969-72.

 14. Walker RWM. The laryngeal mask airway in the difficult paediatric airway: an assessment

of positioning and use in fibreoptic intubation. *Pediatr Anesth* 2000; **10**: 53-8.

15. Difficult airway society guidelines.

http://www.das.uk.com/guidelines/guidelineshome.html (accessed 18 August 2010).

h

Table 1

Depths and diameters of the internal jugular vein before and after LMA insertion in spontaneously breathing patients. Results are mean (±SD) in mm.

SIZE 2	(n=20)	DEPTH		DIAMETER		
		RIGHT	LEFT	RIGHT	LEFT	
	BEFORE LMA	0.70±0.19	0.71±0.2	1.18±0.26	1.11±0.28	
	AFTER LMA	0.71±0.19	0.71±0.18	1.28±0.3	1.15±0.29	

RIGHT LEFT RIGHT LEFT BEFORE LMA 0.73±0.16 0.76±0.14 1.21±0.32 1.19±0.32 AFTER LMA 0.78±0.16 0.75±0.13 1.26±0.35 1.18±0.32	SIZE 2.5	(n=20)	DEPTH		DIAN	IETER	
			RIGHT	LEFT	RIGHT	LEFT	
AFTER LMA 0.78±0.16 0.75±0.13 1.26±0.35 1.18±0.32		BEFORE LMA	0.73±0.16	0.76±0.14	1.21±0.32	1.19±0.32	
		AFTER LMA	0.78±0.16	0.75±0.13	1.26±0.35	1.18±0.32	

SIZE 3	(n=20)	DEPTH		DIAMETER	
		RIGHT	LEFT	RIGHT	LEFT
	BEFORE LMA	0.98±0.28	0.97±0.22	1.36±0.31	1.01±0.33
	AFTER LMA	1.03±0.29	1.04±0.23	1.34±0.33	1.06±0.32

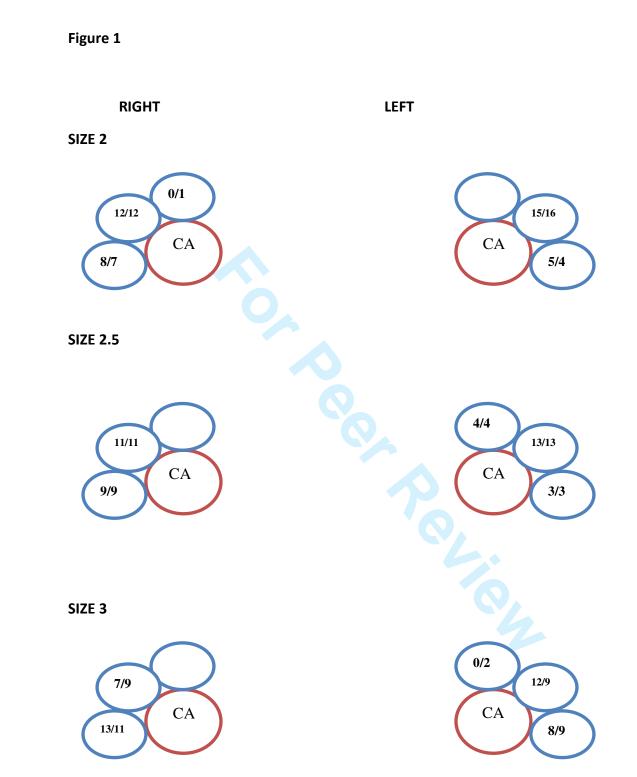

Relationship between internal jugular vein and carotid artery. The figures represent the total number of cases before/ after LMA insertion in each group.