

A rare association between mitral valve fibroelastoma and myxomatous disease with severe mitral regurgitation

Roxana C Sisu, Guido Lanzillo, Diana C Benea, Gheorghe Cerin, Dragos Vinereanu

▶ To cite this version:

Roxana C Sisu, Guido Lanzillo, Diana C Benea, Gheorghe Cerin, Dragos Vinereanu. A rare association between mitral valve fibroelastoma and myxomatous disease with severe mitral regurgitation. Journal of Clinical Ultrasound, 2010, 39 (3), pp.179. 10.1002/jcu.20758. hal-00599770

HAL Id: hal-00599770

https://hal.science/hal-00599770

Submitted on 11 Jun 2011

HAL is a multi-disciplinary open access archive for the deposit and dissemination of scientific research documents, whether they are published or not. The documents may come from teaching and research institutions in France or abroad, or from public or private research centers.

L'archive ouverte pluridisciplinaire **HAL**, est destinée au dépôt et à la diffusion de documents scientifiques de niveau recherche, publiés ou non, émanant des établissements d'enseignement et de recherche français ou étrangers, des laboratoires publics ou privés.



A rare association between mitral valve fibroelastoma and myxomatous disease with severe mitral regurgitation

Journal:	Journal of Clinical Ultrasound
Manuscript ID:	JCU-10-004.R1
Wiley - Manuscript type:	Case Report
Keywords:	papillary fibroelastoma, myxomatous disease, echocardiography, transesophageal, two avi videos

SCHOLARONE™ Manuscripts

Abstract

We report a very rare case of association between mitral valve fibroelastoma and myxomatous disease, in a patient with long history of asymptomatic myxomatous disease, and progressive severe mitral regurgitation. The tumour was an intraoperative echocardiographic transesophageal finding, and was confirmed during surgical evaluation. The most important differential diagnosis of echocardiographic image was infective endocarditis. This information is critical to the surgeon in planning the operative procedure and the preoperative management.

Introduction

Primary cardiac tumours are extremely rare, with an incidence of 0.28% in the necropsy series. Papillary fibroelastomas (PFEs) are the third most frequent benign tumours of the heart (8-10%), after myxoma and lipoma ¹. There are small tumours, with range in diameter from 0.2 to 7 cm ^{2, 3}. A comprehensive analysis of 725 cases showed that valvular endocardium was the predominant location of tumour ³. The most commonly involved valve is the aortic valve (30%), followed by the mitral valve (20-25%) ^{3, 4, 5}. Highest prevalence is in the 8th decade of life. Males comprise 55% of patients ³.

No clear risk factor for development of PFE has been reported. Some PFEs are congenital, but most lesions are probably acquired ⁶.

Most often diagnosed incidentally, PFEs may embolize, mainly to the cerebral circulation. Clinically, PFEs were associated with transient ischemic attack, stroke, myocardial infarction, sudden death, peripheral embolism and blindness, syncope, pulmonary embolism, and heart failure ^{3, 6, 7}. Because of their infrequent occurrence, an appropriate management strategy has been difficult to define.

Case Report

A 45-year old man was admitted to the cardio-surgery department for assessment of the opportunity for surgical correction of a previously known mitral regurgitation due to myxomatous disease. Patient was known to have a 10 years history of asymptomatic myxomatous mitral valve disease, with progressive mitral regurgitation. He was followed annually by transthoracic echocardiography (TTE) in order to establish the correct timing for surgical correction. On admission, he presented with class 2 NYHA symptoms. On examination, he had a grade IV/VI pansystolic apical murmur, without signs of congestion. There were no other pathological findings. Laboratory examination was unremarkable. The electrocardiogram displayed normal sinus rhythm. Lung fields and heart size were normal on chest Xray examination. Repeated TTE examination found severe eccentric mitral regurgitation (regurgitant volume of 100 ml), in a myxomatous valve with prolapse of both leaflets, flail of the P2-P3 scallops, and mitral annular dilation. Left ventricle was dilated (EDD of 60 mm, ESD of 41 mm, EDV of 190 ml, and ESV of 90 ml), with normal ejection fraction (of 55%), without signs of elevated filling pressure (E/E'= 10, E/Vp =1.5). There was no pulmonary hypertension, and good right ventricular systolic function (TAPSE of 27 mm, systolic velocity of the tricuspid annulus of 12 cm/s). He was therefore scheduled for mitral valvuloplasty.

An intraoperative transesophageal echocardiography (TEE), done just before the cardiopulmonary bypass, confirmed the presence, severity, and the mechanism of mitral regurgitation described by TTE (Video1), but also revealed a small, round shape, "phantomathic" image (7x7 mm), with an echo lucent centre, that appeared only in diastole, involving the atrial side of the anterior mitral valve leaflet (A1) (Video2). This image was considered to be either a bulge of the myxomatous anterior

leaflet, or a tumoral tissue (Figure 1). We could not exclude completely a vegetant mass suggestive for endocarditis. A commercially available system was used (Vingmed Vivid 7, and Vivid i, General Electric). Data were obtained using a 3,5-Mhz transducer, and a multiplane transesophageal probe 6T-RS (2.2-8 Mhz).

Left atriotomy and visual exploration of the mitral valve revealed a small translucide tumoral mass on the atrial side of A1 scallop (Figure 2). Surgical procedure consisted of complete resection of the tumoral mass and partial resection of A1 scallop, associated with mitral annuloplasty with complete ring, and three Gore-Tex chordae on the P1, P2, and P3 scallops and both mitral commissures. Intra operative TEE after cardiopulmonary bypass showed a competent valve repair, with minimal residual regurgitation of the level of A1 scallop. Histopatological exam of the tumour revealed benign papillary fibroelastoma. Patient had an uneventful postoperative recovery and was discharged on the 8th postoperative day. Warfarin was recommended for 3 months.

Discussion

We reported a rare case of myxomatous mitral valve disease with severe regurgitation, associated with fibroelastoma. PFEs are rare, benign tumours. The incidence is not clear because most patients are asymptomatic. They usually occur in elderly patients (>65 years), and are seen rarely in children ^{5,8}. PFEs have a valvular predilection, and the mitral valve is the second common location. When the mitral valve is involved, the tumour is most often on the atrial mid portion side of the valve, away from the free edge or the annulus ⁵. Particularly, in our patient, we found an uncommon location, on the A1 scallop of the anterior mitral leaflet, closely related to the antero-lateral commissure.

PFEs are mostly associated with rheumatic and atherosclerotic lesions, such as fibrosis and calcifications ⁸. They also have been described in association with congenital diseases, and hypertrophic obstructive cardiomyopathy. A possible role of radiotherapy or cytomegalic virus infection was described ^{6, 9}.

The chronic trauma of the endocardium appears the most important mechanism in the pathogenesis of PFE⁴. In our case, we speculate that long-standing mitral disease, with turbulent blood flow and mechanical trauma, might be the mechanism for tumour development.

There are no cases reported in which PFEs was considered responsible for valvular dysfunction ⁴. Similarly, in our patient, mitral regurgitation was produced by mitral valve prolaps, tumour having no implication.

For their diagnosis TEE has an important role. This is the most reliable and less invasive method of establishing the presence of the tumours. Even so, the TEE may fail to diagnose, because the tumours might be masked by an associated lesion, and have no significant characteristics in order to be differentiated from the degenerative valves or vegetant lesions. In our case, we were unaware of the existence of the tumour until intraoperative TEE was performed.

The echocardiographic image was suggestive for tumoral tissue rather then vegetation. Our patient also did not have any signs of infective endocarditis. This information is critical to the surgeon in planning the operative procedure and the preoperative management.

PFEs are soft and friable, often with adherent thrombus, which explains their propensity to embolize. Tumoral resection should proceed on an emergency basis, because of the potential to embolizate ¹⁰. An aggressive manipulation may result in fragmentation and further embolism ^{4, 5, 10}. There are no cases reported of local

recurrence after the complete resection. Long term postoperative prognosis is excellent ³.

After operation, it is common practice to put patients on warfarin. However, there are no evidence-based recommendations regarding efficacy and duration of anticoagulation therapy for patients with PFE resection ^{4, 5}.

In conclusion, we have reported a very rare association of PFE and myxomatous mitral valve disease with severe mitral regurgitation. To the best of our knowledge there are no other similar cases reported about this association. We speculate that long-standing mitral disease with turbulent blood flow and mechanical trauma might be the main mechanism for tumour development. We suggest that a preoperative transesophageal echocardiography should be done in order to exclude any associated lesions that might change preoperative management, timing and type of surgical procedure. After the tumoral excision, a 3-month warfarin therapy should be recommended.

References

- [1] Fumero A, Villalba L, Kemeny JL, et al. Coexisting chordal papillary fibroelastoma and leaflet Lambl's tumour of the mitral valve. Interact Cardiovasc Thorac Surg 2003;2:382-84.
- [2] Darvishian F, Farmer P. Papillary fibroelastoma of the heart: report of two cases and a review of the literature. Ann Clin Lab Sci 2001;31:291-96.
- [3] Gowda RM, Khan IA, Nair CK, et al. Cardiac papillary fibroelastoma. A comprehensive analysis of 725 cases. Am Heart J 2003;146:404-10.
- [4] Sun JP, Asher CR, Yang XS, et al. Clinical and echocardiographic characteristics of papillary fibroelastomas. A retrospective and prospective study in 162 patients. Circulation 2001;103:2687-93.
- [5] Howard RA, Aldea GS, Shapira OM, et al. Papillary fibroelasoma: increasing recognition of a surgical disease. Ann Thorac Surg 1999;68:1881-85.
- [6] Shahian DM, Labib SB, Chang G. Cardiac papillary fibroelastoma. Ann Thorac Surg 1995:59:538-41.
- [7] Mohammadi S, Martineau A, Voisine P, et al. Left atrial papillary fibroelastoma: a rare cause of multiple cerebral emboli. Ann Thorac Surg 2007;84:1396-97.
- [8] Pacini D, Farneti PA, Leone O, et al. Cardiac papillary fibroelastoma of the mitral valve chordae. Eur J Cardiothorac Surg 1998;13:322-34.
- [9] Ngaage DL, Mullany CJ, Daly RC, et al. Surgical treatment of cardiac papillary fibroelastoma: a single center experience with eighty-eight patients. Ann Thorac Surg 2005;80:1712-18.
- [10] Di Mattia DG, Assaghi A, Mangini A, et al. Mitral valve repair for anterior leaflet papillary fibroelastoma: two case descriptions and a literature review. Eur J Cardiothorac Surg 1999;15:103-107.

Figure 1 legend

TEE showed a round (7x7 mm), mobile tumour attached to the atrial side of the anterior mitral leaflet (A1 scallop). Image is visible only in diastole, as a camber of the anterior leaflet (arrow).

Figure 2 legend

Intraoperatory exploration of the mitral valve showed a 10x10 mm translucide yellow tumoral mass on the atrial side of the A1 scallop (arrow), with a large base of implantation.

Video 1 legend

The lower esophageal window at 0° showed severe mitral regurgitation. Color flow Doppler demonstrated two separate jets: a central jet resulting from annular dilation and an anterior directed mitral regurgitant jet generated from posterior mitral valve.

Video 2 legend

The lower esophageal window at 0° revealed bileaflet thickening and prolaps of mitral valve. A round shape image attached to the atrial side of the A1 scallop of mitral valve appeared only in diastole.

Abstract

We report a very rare case of association between mitral valve fibroelastoma and myxomatous disease, in a patient with long history of asymptomatic myxomatous disease, and progressive severe mitral regurgitation. The tumour was an intraoperative echocardiographic transesophageal finding, and was confirmed during surgical evaluation. The most important differential diagnosis of echocardiographic image was infective endocarditis. This information is critical to the surgeon in planning the operative procedure and the preoperative management.

Introduction

Primary cardiac tumours are extremely rare, with an incidence of 0.28% in the necropsy series. Papillary fibroelastomas (PFEs) are the third most frequent benign tumours of the heart (8-10%), after myxoma and lipoma ¹. There are small tumours, with range in diameter from 0.2 to 7 cm ^{2, 3}. A comprehensive analysis of 725 cases showed that valvular endocardium was the predominant location of tumour ³. The most commonly involved valve is the aortic valve (30%), followed by the mitral valve (20-25%) ^{3, 4, 5}. Highest prevalence is in the 8th decade of life. Males comprise 55% of patients ³.

No clear risk factor for development of PFE has been reported. Some PFEs are congenital, but most lesions are probably acquired ⁶.

Most often diagnosed incidentally, PFEs may embolize, mainly to the cerebral circulation. Clinically, PFEs were associated with transient ischemic attack, stroke, myocardial infarction, sudden death, peripheral embolism and blindness, syncope, pulmonary embolism, and heart failure ^{3, 6, 7}. Because of their infrequent occurrence, an appropriate management strategy has been difficult to define.

Case Report

A 45-year old man was admitted to the cardio-surgery department for assessment of the opportunity for surgical correction of a previously known mitral regurgitation due to myxomatous disease. Patient was known to have a 10 years history of asymptomatic myxomatous mitral valve disease, with progressive mitral regurgitation. He was followed annually by transthoracic echocardiography (TTE) in order to establish the correct timing for surgical correction. On admission, he presented with class 2 NYHA symptoms. On examination, he had a grade IV/VI pansystolic apical murmur, without signs of congestion. There were no other pathological findings. Laboratory examination was unremarkable. The electrocardiogram displayed normal sinus rhythm. Lung fields and heart size were normal on chest Xray examination. Repeated TTE examination found severe eccentric mitral regurgitation (regurgitant volume of 100 ml), in a myxomatous valve with prolapse of both leaflets, flail of the P2-P3 scallops, and mitral annular dilation. Left ventricle was dilated (EDD of 60 mm, ESD of 41 mm, EDV of 190 ml, and ESV of 90 ml), with normal ejection fraction (of 55%), without signs of elevated filling pressure (E/E' = 10, E/Vp =1.5). There was no pulmonary hypertension, and good right ventricular systolic function (TAPSE of 27 mm, systolic velocity of the tricuspid annulus of 12 cm/s). He was therefore scheduled for mitral valvuloplasty.

An intraoperative transesophageal echocardiography (TEE), done just before the cardiopulmonary bypass, confirmed the presence, severity, and the mechanism of mitral regurgitation described by TTE (Video1), but also revealed a small, round shape, "phantomathic" image (7x7 mm), with an echo lucent centre, that appeared only in diastole, involving the atrial side of the anterior mitral valve leaflet (A1)

(Video2). This image was considered to be either a bulge of the myxomatous anterior leaflet, or a tumoral tissue (Figure 1). We could not exclude completely a vegetant mass suggestive for endocarditis. A commercially available system was used (Vingmed Vivid 7, and Vivid i, General Electric). Data were obtained using a 3,5-Mhz transducer, and a multiplane transesophageal probe 6T-RS (2.2-8 Mhz)

Left atriotomy and visual exploration of the mitral valve revealed a small translucide tumoral mass on the atrial side of A1 scallop (Figure 2). Surgical procedure consisted of complete resection of the tumoral mass and partial resection of A1 scallop, associated with mitral annuloplasty with complete ring, and three Gore-Tex chordae on the P1, P2, and P3 scallops and both mitral commissures. Intra operative TEE after cardiopulmonary bypass showed a competent valve repair, with minimal residual regurgitation of the level of A1 scallop. Histopatological exam of the tumour revealed benign papillary fibroelastoma. Patient had an uneventful postoperative recovery and was discharged on the 8th postoperative day. Warfarin was recommended for 3 months.

Discussion

We reported a rare case of myxomatous mitral valve disease with severe regurgitation, associated with fibroelastoma. PFEs are rare, benign tumours. The incidence is not clear because most patients are asymptomatic. They usually occur in elderly patients (>65 years), and are seen rarely in children ^{5, 8}. PFEs have a valvular predilection, and the mitral valve is the second common location. When the mitral valve is involved, the tumour is most often on the atrial mid portion side of the valve, away from the free edge or the annulus ⁵. Particularly, in our patient, we found an uncommon location, on the A1 scallop of the anterior mitral leaflet, closely related to the antero-lateral commissure.

PFEs are mostly associated with rheumatic and atherosclerotic lesions, such as fibrosis and calcifications ⁸. They also have been described in association with congenital diseases, and hypertrophic obstructive cardiomyopathy. A possible role of radiotherapy or cytomegalic virus infection was described ^{6, 9}.

The chronic trauma of the endocardium appears the most important mechanism in the pathogenesis of PFE⁴. In our case, we speculate that long-standing mitral disease, with turbulent blood flow and mechanical trauma, might be the mechanism for tumour development.

There are no cases reported in which PFEs was considered responsible for valvular dysfunction ⁴. Similarly, in our patient, mitral regurgitation was produced by mitral valve prolaps, tumour having no implication.

For their diagnosis TEE has an important role. This is the most reliable and less invasive method of establishing the presence of the tumours. Even so, the TEE may fail to diagnose, because the tumours might be masked by an associated lesion, and have no significant characteristics in order to be differentiated from the degenerative

 The echocardiographic image was suggestive for tumoral tissue rather then vegetation. Our patient also did not have any signs of infective endocarditis. This information is critical to the surgeon in planning the operative procedure and the preoperative management.

PFEs are soft and friable, often with adherent thrombus, which explains their propensity to embolize. Tumoral resection should proceed on an emergency basis, because of the potential to embolizate ¹⁰. An aggressive manipulation may result in fragmentation and further embolism ^{4, 5, 10}. There are no cases reported of local recurrence after the complete resection. Long term postoperative prognosis is excellent ³.

After operation, it is common practice to put patients on warfarin. However, there are no evidence-based recommendations regarding efficacy and duration of anticoagulation therapy for patients with PFE resection ^{4, 5}.

In conclusion, we have reported a very rare association of PFE and myxomatous mitral valve disease with severe mitral regurgitation. To the best of our knowledge there are no other similar cases reported about this association. We speculate that long-standing mitral disease with turbulent blood flow and mechanical trauma might be the main mechanism for tumour development. We suggest that a preoperative transesophageal echocardiography should be done in order to exclude any associated lesions that might change preoperative management, timing and type of surgical procedure. After the tumoral excision, a 3-month warfarin therapy should be recommended.

2003;2:382-84.

- [1] Fumero A, Villalba L, Kemeny JL, et al. Coexisting chordal papillary fibroelastoma and leaflet Lambl's tumour of the mitral valve. Interact Cardiovasc Thorac Surg
- [2] Darvishian F, Farmer P. Papillary fibroelastoma of the heart: report of two cases and a review of the literature. Ann Clin Lab Sci 2001;31:291-96.
- [3] Gowda RM, Khan IA, Nair CK, et al. Cardiac papillary fibroelastoma. A comprehensive analysis of 725 cases. Am Heart J 2003;146:404-10.
- [4] Sun JP, Asher CR, Yang XS, et al. Clinical and echocardiographic characteristics of papillary fibroelastomas. A retrospective and prospective study in 162 patients. Circulation 2001;103:2687-93.
- [5] Howard RA, Aldea GS, Shapira OM, et al. Papillary fibroelasoma: increasing recognition of a surgical disease. Ann Thorac Surg 1999;68:1881-85.
- [6] Shahian DM, Labib SB, Chang G. Cardiac papillary fibroelastoma. Ann Thorac Surg 1995:59:538-41.
- [7] Mohammadi S, Martineau A, Voisine P, et al. Left atrial papillary fibroelastoma: a rare cause of multiple cerebral emboli. Ann Thorac Surg 2007;84:1396-97.
- [8] Pacini D, Farneti PA, Leone O, et al. Cardiac papillary fibroelastoma of the mitral valve chordae. Eur J Cardiothorac Surg 1998;13:322-34.
- [9] Ngaage DL, Mullany CJ, Daly RC, et al. Surgical treatment of cardiac papillary fibroelastoma: a single center experience with eighty-eight patients. Ann Thorac Surg 2005;80:1712-18.
- [10] Di Mattia DG, Assaghi A, Mangini A, et al. Mitral valve repair for anterior leaflet papillary fibroelastoma: two case descriptions and a literature review. Eur J Cardiothorac Surg 1999;15:103-107.

Figure 1 legend

TEE showed a round (7x7 mm), mobile tumour attached to the atrial side of the anterior mitral leaflet (A1 scallop). Image is visible only in diastole, as a camber of the anterior leaflet (arrow).

Figure 2 legend

Intraoperatory exploration of the mitral valve showed a 10x10 mm translucide yellow tumoral mass on the atrial side of the A1 scallop (arrow), with a large base of implantation.

Video 1 legend

The lower esophageal window at 0° showed severe mitral regurgitation. Color flow Doppler demonstrated two separate jets: a central jet resulting from annular dilation and an anterior directed mitral regurgitant jet generated from posterior mitral valve.

Video 2 legend

The lower esophageal window at 0° revealed bileaflet thickening and prolaps of mitral valve. A round shape image attached to the atrial side of the A1 scallop of mitral valve appeared only in diastole.

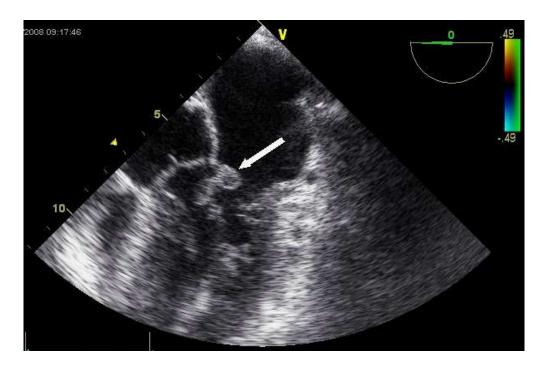

Figure 1 TEE showed a round (7x7 mm), mobile tumour attached to the atrial side of the anterior mitral leaflet (A1 scallop). Image is visible only in diastole, as a camber of the anterior leaflet (arrow). 160x106mm~(96~x~96~DPI)

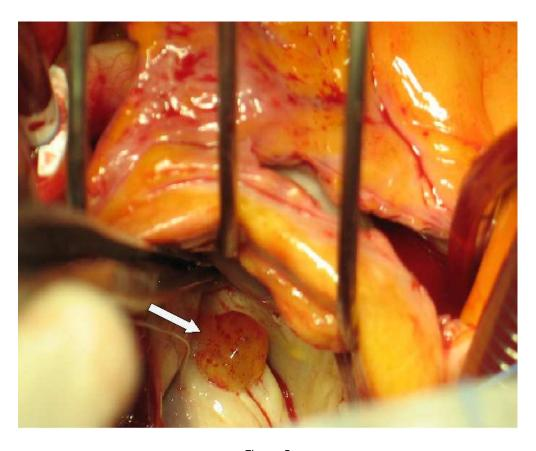

Figure 2 Intraoperatory exploration of the mitral valve showed a 10x10 mm translucide yellow tumoral mass on the atrial side of the A1 scallop (arrow), with a large base of implantation. $183x149\text{mm} \ (96 \times 96 \ \text{DPI})$