

Plastinated nasal model: a new concept of anatomically realistic cast.

Marc Durand, Jérémie Pourchez, Bruno Louis, Jean-François Pouget, Daniel Isabey, André Coste, Jean-Michel Prades, Philippe Rusch, Michèle Cottier

▶ To cite this version:

Marc Durand, Jérémie Pourchez, Bruno Louis, Jean-François Pouget, Daniel Isabey, et al.. Plastinated nasal model: a new concept of anatomically realistic cast.. Rhinology, 2011, 49 (1), pp.30-6. 10.4193/Rhino09.187 . hal-00583950

HAL Id: hal-00583950 https://hal.science/hal-00583950

Submitted on 7 Apr 2011

HAL is a multi-disciplinary open access archive for the deposit and dissemination of scientific research documents, whether they are published or not. The documents may come from teaching and research institutions in France or abroad, or from public or private research centers. L'archive ouverte pluridisciplinaire **HAL**, est destinée au dépôt et à la diffusion de documents scientifiques de niveau recherche, publiés ou non, émanant des établissements d'enseignement et de recherche français ou étrangers, des laboratoires publics ou privés.

Plastinated nasal model: a new concept of anatomically realistic cast

Marc DURAND^{1,2,3,4}, *Jérémie POURCHEZ*^{3,5}*, *Bruno LOUIS*⁶, *Jean-François POUGET*⁷, *Daniel ISABEY*⁶, *André COSTE*⁶, *Jean-Michel PRADES*^{2,3,4,8}, *Philippe RUSCH*^{2,3,4,8}, *Michèle COTTIER*^{2,3,4,8}

¹ Centre Hospitalier Emile Roux, ENT center, Le Puy en Velay, France

² Université Jean Monnet, Faculté de Médecine, IFR Inserm 143, F-42023, Saint-Etienne, France

³ LINA, F-42023, Saint-Etienne, France

⁴ Université de Lyon, F-42023, Saint-Etienne, France

⁵ Ecole Nationale Supérieure des Mines de Saint-Étienne, Centre Ingénierie et Santé, IFR Inserm 143, Saint-Etienne, France

⁶ INSERM U955, Institut Mondor de Recherche Biomédicale, Biomécanique Cellulaire et Respiratoire, PRES Paris-Est, Université Paris 12, Faculté de Médecine, Créteil, France

⁷ Clinique Mutualiste, Saint-Etienne, France

⁸ CHU de Saint-Etienne, F-42055, Saint-Etienne, France,

* <u>Corresponding author</u>: Tel: (+33) 4 77 42 01 80; Fax: (+33) 4 77 49 96 94; E-mail address: pourchez@emse.fr

1 SUMMARY.

Background: For many years, several researchers have been interested in investigating
airflow and aerosol deposition in the nasal cavities. Nasal airways appear to be a complex
geometrical system. Thus, *in vitro* experimental studies are frequently conducted with more or
less biomimetic nasal replica.

Aim: This study is devoted to the development of anatomically realistic nose model with
bilateral nasal cavities, *i.e.* nasal anatomy, airway geometry and aerodynamic properties as
close as possible to *in vivo* behaviour.

9 Methods: A specific plastination technique of cephalic extremities was developed by the 10 Anatomy Laboratory at the Saint-Etienne University since the last 10 years. The plastinated 11 models obtained were anatomically, geometrically and aerodynamically validated using 12 several techniques (endoscopy, CT scans, acoustic rhinometry and rhinomanometry).

Main results: Our plastination model exhibited a high level of anatomic quality, *e.g.* a very good mucosa preservation. Aerodynamical and geometrical investigations highlighted a global behaviour of plastinated models perfectly in accordance with a nasal decongested healthy subject.

Conclusions: The present plastination model provides a realistic cast of nasal airways, and
may be a useful tool for nasal flow, drug delivery and aerosol deposition studies.

19

20 Keywords: anatomic model, nasal airway cast, plastination, maxillary sinuses.

21 Introduction

22 Nowadays, nebulization is the preferred route for drug delivery in asthma and chronic obstructive pulmonary disease. As therapeutic agents can be delivered directly to the 23 respiratory tract, the inhaled route offers smaller doses to be used and a more rapid onset of 24 action compared to systemic therapy. In this context, the practice of nasal drug delivery by 25 nebulization is also widely used in otorhinolaryngology, even if there is a lack of reliable data 26 concerning the evaluation of its efficacy [1]. To more accurately define the relevance of nasal 27 drug delivery, a better understanding of the deposition of nebulized drugs in the human nasal 28 cavity is required. Aerosol deposition may be evaluated using different nasal replica. 29

In broad outline, three main families of human nasal casts can be distinguished: "pipe models" [2-4], plastic replicas [5-6] and models obtained from cadavers [7]. Unfortunately, these usual experimental casts show specific restrictions: "pipe models" may not adequately mimic the anatomy of the human cavity, plastic replicas can suffer from a lack of thin anatomical details (such as the sinus ostium morphology), and models from cadavers induce issues of time stability and biosecurity.

Thus, we propose to create a new concept of functional human plastinated nasal cast. 36 Plastination permits the preservation of anatomical specimens in a physical state approaching 37 38 that of the living condition. This technique was introduced by Dr. Gunther von Hagens in the end of 1970s [8]. This process consists in replacing water and lipids in biological tissue by 39 curable polymers. Then, polymers are hardened resulting in dry, odorless and durable 40 41 anatomic specimen. Nevertheless, plastination is usually restricted to descriptive and topographic studies of anatomy. That is why, the development of a specific plastination 42 protocol is needed in order to create for the first time a plastinated human model devoted to 43 functional studies (e.g. airflow and aerosol deposition experiments). To assess the relevance 44 of our new concept of plastinated nasal models, some preliminary in vitro studies were 45 performed. A first study highlights scintigraphic images of plastinated casts using a 46

technetium (99mTc)-labelled solution to investigate the penetration of aerosols inside
maxillary sinuses [9]. A second one allows to validate the ability of a Computational Fluid
Dynamic (CFD) software describing pressure drop and flow [10].

The technical specifications of the plastinated nasal model to develop are: anatomical features 50 as close as possible to in vivo human airways, time-stability to perform experimental 51 campaign during several years, water-washable to clean the specimen between tests, 52 accessibility of the maxillary sinuses to assess the aerosol deposition, easy handling daily, dry 53 odourless, biologically safe and transportable without restricted constraints. This study 54 presents an original plastination protocol as well as clinical, geometric and aerodynamic 55 characterisation of plastinated nasal airways models using several techniques (endoscopy, CT 56 scans, acoustic rhinometry and rhinomanometry). 57

58 Materials and methods

59 Nasal specimens

Three nasal specimens were successively plastinated. We used adult heads, one female (specimen 1) and two males (specimens 2 and 3). On specimens 2 and 3, we carefully cut away the lateral wall of the maxillary sinuses leading to access inside. Different steps successively occurred (Table 1) during the plastination process: anatomical sampling, section, fixation, dissection, dehydration and degreasing, polymer forced impregnation in a vacuum, and then curing and polymerization.

66

67 Fixation and anatomical dissection

The first step of plastination consisted in anatomical sampling from a cadaver donated to the 68 Anatomy Laboratory of Saint-Etienne University. The cadavers were obtained from deceased 69 men or women whose last will and testament documented his wish to leave his body to the 70 Anatomy Laboratory. The cadavers were clinically checked by a qualified ENT specialist 71 72 prior to begin the anatomical sampling. After freezing the specimen at -80°C, a lateralparamedian section of the cephalic extremity may be carried out. This section allows to access 73 of the maxillary sinuses which nevertheless keep a normal volume and aerodynamic 74 behaviour. Besides, working only with this section offers also a significant time gain during 75 the plastination procedure because of a fast penetration of solvents into the anatomical 76 specimen. During the fixation step, the specimen was embalmed by immersion in a 10 % vol. 77 78 formaldehyde solution so as to halt decomposition. Long fixation duration, around 3 months, was generally necessary to avoid tissue retraction phenomena during the polymer forced 79 impregnation stage. The temperature was maintained at 5°C during this fixation process. 80

- 81
- 82
- 83

84 Dehydration and delipidation

Removal of fat and water from tissues of fixed specimen was the stage in which the 85 specimens were immersed, under freezing conditions at -25°C, in several successive baths of 86 pure acetone. The acetone was used as a degreasing and dehydration agent because this 87 solvent was able to draw out all fats and water and replace them inside the cells. The 88 specimens were passed through several baths of acetone until water and lipids content of the 89 last acetone solution was less than 1%. Therefore, at least 4 baths of pure acetone were 90 required to fully delipidate a cephalic extremity beforehand sectioned. Duration of each 91 acetone bath varied between one and four weeks depending to the volume and tissue content 92 93 of the specimen to be plastinated as well as the bath number. Between one and two months 94 were generally necessary to satisfactorily dehydrate and degrease a specimen.

95

96 Silicon forced impregnation

Polymer forced impregnation under vacuum conditions was the key principle of plastination. 97 The temperature was always maintained at -25°C. We immersed the specimen in a silicon 98 solution bath (S10 Biodur[®]) placed in a vacuum chamber. We gradually reduced the pressure 99 until acetone boils. At this moment, acetone is vaporized and suctioned out of the tissue, and 100 101 continuously extracted from the specimen. The resulting negative pressure causes the silicon solution to gradually permeate the tissue. A precise control of the depression applied versus 102 time was therefore absolutely essential and necessitated specific know-how. The duration of 103 104 the polymer forced impregnation was between 10 and 20 days.

105

106 Silicon Curing

After this impregnation, a gas curing takes place to polymerize silicon and thus to keep the polymer inside the specimen tissue. The gas curing was carried out at room temperature in a closed chamber. The hardening product (S6 Biodur[®]) was a liquid containing silicate with a high saturated vapor pressure. It evaporates and builds up a gaseous atmosphere inside the chamber. This active vapor reacts with the silicon at the specimen surface, and then the polymer begins side to side-linkage. Rapidly, the outer surface of the specimen was cured because of silicon polymerization. Over a period of time, the curing gas diffuses into the specimen and polymerization proceeds deeper. After a one month period in contact with the curing gas in a close environment, a final curing step begins. This final curing aimed at totally hardening the center of the specimen.

117

118 Anatomical and aerodynamic characterisation of plastinated nasal models

119 The overall objective of the anatomic and aerodynamic characterisation consisted in:

Checking by nasofiberoscopy the preservation of nasal airway anatomy during the
 plastination protocol.

Performing CT-scans observations of the final plastinated models to evaluate and improve
 the quality of the plastination procedure.

Evaluating the reliability of nasal cavity geometry (determined by acoustic rhinometry) and
 airflow resistance (measured by rhinomanometry) of the final plastinated models compared to
 in vivo data known from the literature.

127 The clinical anatomy study by nasofiberoscopic examinations (flexible Machida fiberscope, Japan) were performed in the three specimens during all the plastination process: from the 128 anatomical sampling stage on the cadavers to the final curing step. This monitoring allows to 129 130 early detect any problem on the specimen during the 6 months duration of the plastination procedure. Plastinated nasal models were also characterized using tomodensitometry (General 131 132 Electric Prospeed Advantage Scanner with Sun Sparc Solaris console) in the three specimens. These techniques were performed on plastinated models in order to evaluate the preservation 133 of mucosa in the cast as well as to precisely define the geometrical characteristics of ostia and 134 maxillary sinus cavities. 135

The geometry of nasal cavities was also characterized using acoustic rhinometry in specimens 136 2 and 3 [10,11]. Briefly, the device consisted of two microphones (piezoresistive pressure 137 transducers 8510-B; Endevco France, Le Pré Saint-Gervais, France) and a horn driver 138 mounted on a wave tube (inner diameter: 1.2 cm and overall length: 22 cm) connected at one 139 end to a nostril of the model with a nosepiece, allowing tight closure of the nasal entrance. 140 The horn driver generated an acoustic wave, and the two microphones recorded the resulting 141 pressure. These digitized data were analyzed to obtain the cross-sectional areas of the nasal 142 airway as a function of the distance along the longitudinal axis, with a spatial step increment 143 144 of $\Delta L \approx 0.41$ cm. Each nasal fossa of plastinated specimens was separately examined leading to the longitudinal area profiles from the tip of the nostril to the middle meatus region. 145

Finally, rhinomanometry was used to provide an objective quantification of nasal airway 146 resistance in specimens 2 and 3. Steady flow was measured with a Fleisch pneumotachograph 147 (Lausanne, Switzerland) coupled to a differential pressure transducer (Validyne DP45, 148 149 Northridge, CA) by short tubes allowing to estimate the pressure drop. Inspiratory flows for the three different gases were generated by a negative pressure generator made of a turbine 150 rotating at a constant adjustable speed which was connected to the nasopharyngeal extremity 151 152 of the plastinated airway model. Each nasal cavity was investigated individually. The pressure difference and transnasal airflow were simultaneously measured. The aerodynamic resistance 153 was defined as the ratio of pressure drop across the nose over the volume rate of nasal airflow, 154 when the transnasal pressure reached 1 cmH₂O. To measure the airflow resistance of the right 155 nasal cavity, maxillary sinus cavity were in "closed" position and the left nostril was 156 157 occluded.

158 **Results**

159 *Overall observations*

In this paper we focused on 3 specimens allowing to exhibit the improvement of the 160 plastination protocol with time (Fig. 1). Moreover, we obviously examined an improvement 161 of subcutaneous and mucosa preservation between specimens 1 and 3. As a matter of fact, the 162 specimen 1 perfectly showed a high tissue retraction because of bad polymer forced 163 impregnation during first tests. On the contrary, the specimen 3 highlighted a very low tissue 164 retraction and an astonishing preservation, certainly the closest possible to living tissue. Thus, 165 these observations appeared as a sign of a significant improvement of the plastination 166 167 procedure with time.

168

169 Nasofiberoscopy

The clinical anatomy study showed that the plastinated nasal specimens 2 and 3 were very similar to living anatomical conditions daily observed by ENT physicians. As a matter of fact, the coloration was clearly checked and all anatomical details were well-preserved. As an example, we clearly put in evidence in the specimen 2 a *concha bullosa* referring to the pneumatization of the middle turbinates of the right nasal cavity (Fig 2). Endoscopic observations also lead to confirm that the final plastination protocol, corresponding to the elaboration of specimen 3, guarantees an excellent preservation of nasal airways anatomy.

177

178 *Tomodensitometry*

179 CT scans confirmed the high preservation of nasal airway anatomy of specimen 3. On the one 180 hand, 3D reconstruction and virtual endoscopy from imaging data exhibited high quality of 181 anatomy closed to living conditions (Fig 3). On the other hand, we emphasized a significant 182 increase of the mucosa thickness on the turbinates of the specimen 3 (Fig 3 and 4). Thus, the 183 mucosa preservation of the turbinates was higher in the case of specimen 3 thanks to the plastination procedure improvement. Finally, specimen 3 also exhibited very dissimilar maxillary sinus ostium morphologies (Fig 4). Indeed, while the right maxillary sinus ostium appeared as anatomically usual, the left maxillary sinus ostium was doubtless abnormally short and broad. In particular, the diameter of the left maxillary sinus ostium was three times higher compared to the right maxillary sinus ostium.

189

190 Acoustic rhinometry

The acoustic rhinometry was found to reasonably resolve the airways geometry of the 191 plastinated casts. Concerning the specimen 2, characterized by pneumatised middle turbinate 192 193 (*i.e.* a concha bullosa) in the right nasal cavity, the comparison of areas obtained by acoustic reflexion and by 3D reconstruction and then image analysis were previously described in [12]. 194 Both methods provided a relatively good agreement mainly in the anterior part of the nose 195 196 because of the acoustic method lead to overestimate the area lying beyond the ostium. The specimen 3 was also investigated thanks to this technique (Fig 5). Whatever the plastinated 197 specimen examined, we always found a minimal cross-sectional area around 0.5 cm² and a 198 cross-sectional area higher than 1.5 cm^2 from the middle meatus region. 199

200

201 Rhinomanometry

First of all, we measured the resistance of each nasal cavity separately while the opposite nostril was occluded. From the pressure vs flow curves, the unilateral airflow resistances found on specimen 3, for left and right nasal cavities, were perfectly similar at 0.18 Pa.s.cm⁻³ (*i.e.* 1.8 cmH₂O.s.L⁻¹). The bilateral airflow resistance was logically measured at a lower value compared to unilateral resistances, around 0.13 Pa.s.cm⁻³. A similar investigation of airflow resistance was also performed on specimen 2 (Table 2). We found a rise of airflow resistance for the right nostril (0.21 versus 0.16 Pa.s.cm⁻³ for the left nasal cavity).

209 Discussion

210 Plastinated nasal casts versus living noses

To validate this new concept of anatomical realistic cast, the reliability of plastinated nasal 211 model should be harshly examined by comparison with usual living anatomy as well as in 212 vivo geometric and aerodynamic data of healthy subject. A plastinated model devoted to 213 functional studies needs a specific plastination protocol. In fact, a main challenge consists in a 214 215 plastination technique enables to ensure a very low degree of tissue retraction. Therefore, high nasal mucosa preservation remains a key point in order to provide conserved specimen with 216 an appearance remaining close to live anatomy. Endoscopic and CT scans observations lead 217 218 to show a significant improvement of the plastination procedure between the specimen 1 and 219 3. We also proved that our final plastination protocol, *i.e.* the elaboration of specimen 3, leads to an excellent conservation of nasal airways anatomy with a high mucosa preservation. We 220 221 support the conclusion that the improvement of our plastination protocol with time allows to obtain plastinated specimen not too far from live anatomy. 222

Acoustic rhinometry is frequently used to determine in vivo the nasal cross-sectional areas 223 through acoustic reflexion [11]. It is a reliable and non invasive mean in order to assess the 224 first six centimetres of the nasal fossa anatomy [13]. Although this method has been used in 225 226 clinical practice, some authors underline its potential limitations in the case of sudden large area changes in the space [14], or about the cross-sectional areas posterior to a significant 227 constriction [12]. The acoustic rhinometry, performed on specimen 3, emphasized a perfect 228 229 symmetry of right and left nasal cavities from the nostril to the ostium of maxillary sinus (Fig 5). Moreover, if we compare the acoustic rhinometry results on plastinated models with data 230 performed *in vivo*, the closest correlations have been noted between the plastinated nasal casts 231 and the geometrical information obtained in healthy subjects after the application of a nasal 232 decongestant. In particular, a good correlation was observed between the cross-sectional areas 233

234 generated with the plastinated specimens 2 and 3 (Fig. 5) and postdecongested acoustic 235 rhinometry data in healthy subjects described in [15].

Rhinomanometry is a well-established and reliable technique that measures nasal patency in 236 terms of nasal airflow and resistance to airflow [16,17]. The unilateral airflow resistances 237 measured on specimen 3, for left and right nasal cavities, were similar. This tendency was 238 consistent with the geometry of nasal cavity investigated by acoustic rhinometry showing 239 identical longitudinal area profile for both left and right nasal cavities (Fig 5). We also 240 emphasized a significant rise of airflow resistance for the right nostril of specimen 2. This 241 asymmetry can easily be explained by the presence of a concha bullosa in the right nasal 242 243 cavity of specimen 2. Besides, the measured pressure-flow relationship reflects the functional status of the nasal airway. Thus, this technique was usually carried out to measure the nasal 244 resistance before and after surgery for nasal resistance. From the literature a consensus seems 245 to be reached since an unilateral resistance greater than 0.35 Pa.s.cm⁻³ suggests clinically 246 significant nasal obstruction. As a general rule, the nasal resistance can be categorized into 247 four grades [18]. From the clinical standpoint, the nasal resistance below 0.19 Pa.s.cm⁻³ 248 corresponding to grade 1, indicates a subject free from nasal obstruction. Besides, above 4 249 Pa.s.cm⁻³ corresponding to grade 4 the airflow resistance indicates a subject suffering from 250 251 the very severe or complete nasal obstruction. Regarding to this nasal resistance scale, as the unilateral airflow resistances obtained in the specimen 3 was around 0.18 Pa.s.cm⁻³, the 252 plastinated replica presents an airflow resistance similar to that of a decongested healthy 253 254 subject.

255 Plastinated nasal casts versus other nasal replicas

According to the specific advantages and drawbacks of experimental nasal models found in the literature, we must examine if a human plastinated nasal model leads to a significant scientific breakthrough. To simulate nasal airways, experimental casts with increasing complexity can be used. The "pipe model" [2-4] is usually a two compartment model where

pipes represent nasal and sinus cavities. Following this overall strategy, Moller et al. 260 elaborated a polyoxymethylene replica where sinuses were modelled by cylindrical glass vials 261 [2]. Cakmak et al. developed a model consisting of a brass pipe with a short neck that 262 branched off and opened into an enclosed cavity [3]. Maniscalco et al. built a model 263 composed of a syringe (representing the sinus) connected horizontally to a plastic cylinder 264 (representing the nasal cavity) [4]. Although "pipe models" [2-4] are very useful to collect 265 data in a first approach, it remains unclear how relevant the data are to study in vivo drug 266 delivery. Obviously, "pipe models" may not adequately mimic the complex anatomy of the 267 human nasal cavities in vivo. Especially, these casts may underestimate the difficulty of 268 269 getting nasally administrated drug beyond the nasal valve and front surfaces of the turbinate because of a lack of anatomical features. As a result, the plastinated nasal cast seems to be 270 very useful to study aerosol depositions and is without doubt preferable to any "pipe model". 271

To improve biomimetic geometry of the experimental replicas, plastic/silicon models [5,6] 272 can also be reconstructed from medical imaging data. As example, Schreck et al. used 273 magnetic resonance images (4 mm apart) to make a threefold-enlarged plastic cast of a left 274 nasal cavity [5]. Computed tomography scans coupled with rapid prototyping technique allow 275 to elaborate models such as the silicon right nasal cavity developed by Kelly et al. [6]. 276 277 Moreover, the plastic/silicon models [5,6] reconstructed from imaging data significantly improve the biomimetic geometry of replicas. Some replica was created from a living person 278 (i.e. from CT scans of the nasal cavities of an adult volunteer) and presents both nasal cavities 279 280 for numerical simulations [19]. Nevertheless these plastic/silicon models point out specific restrictions. Besides, the spatial resolution of imaging techniques (around some millimeters) 281 as well as the smoothing procedure imposed by the reconstruction process, could considerably 282 compromise the reliability of the very local anatomical details. Indeed, a three-dimensional 283 reconstruction made from CT scans images too spaced may prevent the capturing of thin 284 anatomical features, such as the maxillary sinus ostium whose internal diameter does not 285

exceed 2-5 mm. Thus, this lack of very thin anatomical details observed in plastic models can strongly affect the replica behaviour especially in term of sinus ventilation or aerosol deposition in sinus cavities.

Finally, it certainly makes more sense to compare plastinated nasal casts with other models 289 which are obtained from cadavers. As a matter of fact, these latter emphasize a high level of 290 anatomical features. Nevertheless, they also induce specific issues of time stability (*i.e.* a 291 relative short-term use to avoid tissue degradation) and biosecurity (i.e. with reference to 292 handling, transportation, formaldehyde vapours ...) [7]. All things considered, to carry out 293 dozens of experimental tests on a relatively long period (e.g. many months or years to develop 294 295 new prototypes of nebulizers and to assess their aerosol deposition in specific nasal regions of 296 a same human nose), the plastinated nasal cast is a very helpful tool. In other words the plastinated cast appears as an interesting compromise between on the one hand the anatomical 297 quality of models from cadavers, and on the other hand biosecurity, stability and easy-to-use 298 of plastic nasal replicas. 299

But the plastinated nasal replica exhibits some constraints. It is obvious that the vasoactive 300 role of the mucosa present in living tissue can never be reproduced by plastination technique. 301 302 Besides, by contrast with plastic replica, nothing can be temporarily removed from such a 303 plastinated cast (e.g. the inferior turbinate or the uncinate process) to study the effects on flow and cross-sectional. Only addition can be made, for instance to enhance the thickness of the 304 mucosa. However, to assess the impact of some anatomical parameters, "pathologic" nasal 305 306 specimens (with cartilaginous deviation, functional surgery designed to enlarge the nasal fossa) can be plastinated and thus results are compared to data obtained on "normal" 307 plastinated nasal casts. We must underline that the main drawbacks of plastinated replicas are 308 the high-duration to elaborate one cast (around six months) as well as the specific plastination 309 know-how needing many years of operational experience. Considering this limitation, even if 310 approximately 150 laboratories in the world frequently use the plastination technique, the 311

plastinated nasal cast is not a tool which can be applied easily and quickly without previous 312 313 experiences on plastination procedures. Nevertheless, the authors build relationships with a wide range of stakeholders and research groups to encourage and promote know-how transfer 314 and experience sharing. We hope that this knowledge dissemination activities dealing with 315 this specific plastination technique will allow the plastinated nasal casts to become more and 316 more accessible. However, even if plastination appears as a tedious and complex technique, 317 we support the conclusion that plastinated human nose casts allow to a significant scientific 318 breakthrough compared to existing experimental nasal replicas. 319

320 Conclusion

A novel anatomically realistic nasal cast with bilateral nasal cavities, based on plastination 321 technique, was found suitable. We demonstrate that the nasal plastinated model allow to avoid 322 tissue retraction as well as to well preserve anatomical details. The comparison of the 323 geometric and aerodynamic characteristics of the specimen 3 with in vivo data clearly 324 indicates that the plastinated cast acceptably match a decongestant healthy subject. All things 325 considered, we succeed to develop a cast with similar advantages of models from cadavers 326 (e.g. high anatomical quality, biomimetic airways geometry and airflow resistance) but 327 without theirs specific drawbacks (e.g. low time-stability, biosecurity issues). 328

By way of conclusion, the development of anatomically realistic plastinated nose models with bilateral nasal cavities is certainly a valuable tool to bring a sound-knowledge of the accurate role of anatomical parameters (ostium morphology, functional endoscopic sinus surgery) to differential deposition of aerosols in the maxillary sinus by particle size, or to validate CFD software which will be used to predict the functional effect of a treatment (*e.g.* functional surgery designed to enlarge the nasal fossa ...).

Bonfils P. L'aérosolthérapie par nebulisation en oto rhino laryngologie. *Ann. Otolaryngol. Chir Cervicofac* 1997; 114:147-156.

338

2. Möller W, Schuschnig U, Meyer G, Mentzel H, Keller M. Ventilation and drug delivery to
the paranasal sinuses: studies in a nasal cast using pulsating airflow. *Rhinology* 2008; 46:213220.

342

343 3. Cakmak O, Celik H, Cankurtaran M, Buyuklu F, Ozgirgin N, Ozluoglu LN. Effects of
paranasal sinus ostia and volume on acoustic rhinometry measurements: a model study. J
345 Appl Physiol 2003; 94:1527-1535.

346

4. Maniscalco M, Sofia M, Weitzberg E, Lundberg JO. Sounding airflow enhances aerosol
delivery into paranasal sinuses. *Eur J Clin Invest* 2006; 36:509-513.

349

5. Schreck S, Sullivan KJ, Ho CM, Chang HK. Correlation between flow resistance and
geometry in a model of the human nose. *J Appl Physiol* 1993; 75:1767-1775.

352

6. Kelly JT, Prasad AK, Wexler AS. Detailed flow patterns in the nasal cavity. *J. Appl. Physiol.* 2000; 51:5-19.

355

7. Hilton C, Wiedmann T, St Martin M, Humphrey B, Schleiffarth R, Rimel F. Differential
deposition of aerosols in the maxillary sinus of human cadavers by particle size. *Am J Rhinol*2008; 22:395-398.

360	8. von Hagens	G. Impregnation	of soft	biological	specimens	with	thermosetting	resins	and
361	elastomer. Anat	Rec 1979; 194 :2	47-255.						

363	9. Durand M, Rusch P, Granjon D, Chantrel G, Prades JM, Dubois F, Esteves D, Pouget JF,
364	Martin C. Preliminary study of the deposition of aerosol in the maxillary sinuses using a
365	plastinated model. J Aerosol Med 2001; 14:83-93.
366	
367	
368	
369	10. Croce C, Fodil R, Durand M, Sbirlea-apiou G, Caillibotte G, Papon JF, Blondeau JR,
370	Coste A, Isabey D, Louis B. In vitro experiments and numerical simulations of airflow in
371	realistic nasal airway geometry. Ann Biomed Eng 2006; 34:997-1007.
372	
373	11. Louis B, Glass G, Kresen B, Fredberg. Airway area by acoustic reflexion: the two-
374	microphone method. J Biomech Eng 1993; 115:278-285.
375	
376	12. Cankurtaran M, Celik H, Cakmak O, Ozluoglu LN. Effects of the nasal valve on acoustic
377	rhinometry measurements: a model study. J Appl Physiol 2003; 94:2166-2172.
378	
379	13. Cole P. Acoustic rhinometry and rhinomanometry. Rhinology 2000; 16: 29-34
380	
381	14. Tomkinson A, Eccles R, acoustic rhinometry: an explanation of some common artefacts
382	associated with nasal decongestion. Clin Otolaryngol Allied Sci 1998; 23:20-26.
383	

384	15. Corey JP, Gungor A, Nelson R, Fredberg J, Lai V, A comparison of the nasal cross-
385	sectional areas and volumes obtained with acoustic rhinometry and magnetic resonance
386	imaging, Otolaryngol. Head Neck Surg 1997; 117:349-354.

16. Cole P. Rhinomanometry 1988 – practice and trends. *Laryngoscope*, 1989; 99:311-315.

17. Coste A, Lofaso F, d'Ortho MP, Louis B, Dahan E, Peynegre R, Harf A. Protruding the
tongue improves posterior rhinomanometry in obstructive sleep apnoea syndrome. *Eur Respir J* 1999; 14:1278-1282.

393

18. Soga T, Nakata S, Yasuma F, Noda A, Sugiura T, Yatsuya H, Koike Y, Ozaki N,
Nakashima T. Upper airways morphology in patients with obstructive sleep apnea syndrome:
effects of lateral positioning, *Auris Nasus Larynx*, 2009; 36:305-309.

397

19. Pless et al. Numerical simulation is a method displaying a real environment within a
computional model. *Am J Rhino* 2004; 18: 357

Table	1
-------	---

Main stages of the plastination process	S Revnoints of each stade	
Anatomical sampling	Post-mortem deadline within 24 hours	~ 3 hours
Lateral section of specimens	Freezing at -80°C	~ 3 days
Fixation and dissection	Embalming by immersion at 5°C in a 10 % formaldehyde solution	~ 3 months
Dehydration and degreasing	At least 4 successive baths of pure acetone at -25°C	\sim 1-2 months
Polymer vacuum- forced impregnation	Immersion of the specimen in a silicon bath at -25°C, well-controlled depression applied	~ 10-20 days
Polymer hardening	Two step curing process and frequently manicured of the specimen when polymer oozing	\sim 2-3 months

Table 1: Overall description of the plastination procedure developed.

Figure 1

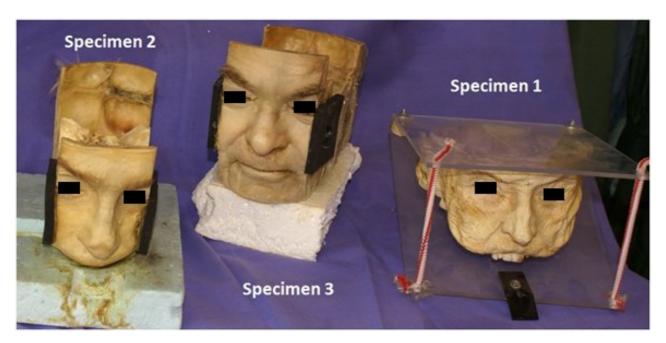

406	Figure 1: Example of three plastinated nasal models elaborated thanks to our specific
407	plastination procedure.
408	

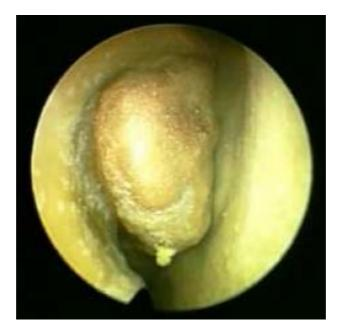

- 411 Figure 2: Nasofiberoscopy examination of the plastinated specimen 2. Observation of a
- *concha bullosa* of the middle turbinates on the right nasal cavity

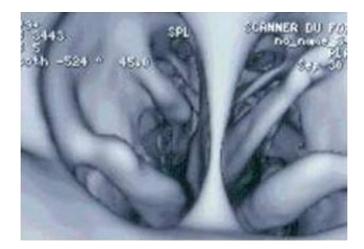

- 415 Figure 3: Virtual endoscopy from CT scans of the plastinated specimen 2: Posterior view of
- 416 choanae, visualization of nasal wall as well as the middle and inferior turbinates.



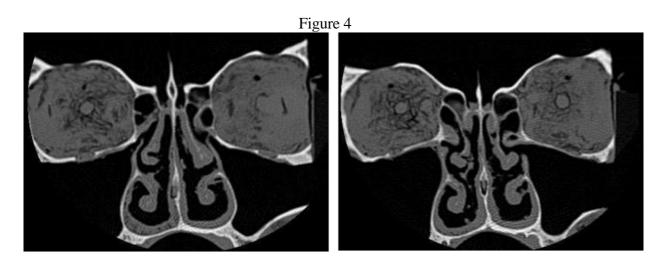

- 419 Figure 4: CT scans performed on the specimen 3. Observation of the high preservation of the
- 420 mucosa and of the different morphology of the maxillary ostia on both side.

Figure 5

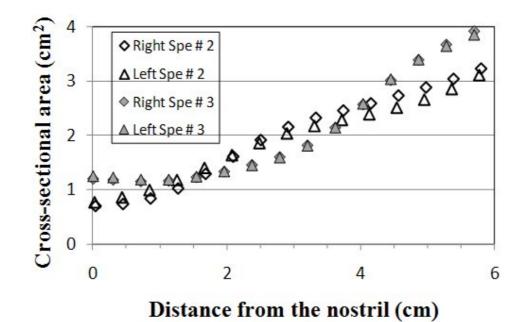

423 Figure 5: Comparison of acoustic rhinometry results obtained on specimens 2 and 3.

Tabl	e 2
------	-----

	Specimen 2	Specimen 3
Bilateral	0.115 Pa.s.cm ⁻³	0.13 Pa.s.cm ⁻³
Right	0.21 Pa.s.cm ⁻³	0.18 Pa.s.cm ⁻³
left	0.16 Pa.s.cm ⁻³	0.18 Pa.s.cm ⁻³

426	Table 2: Comparison of airflow resistance investigated by rhinomanometry obtained on
427	specimens 2 and 3.
428 429	