

# Cannot ventilate-cannot intubate an infant: Surgical tracheotomy or transtracheal cannula?

Karina Johansen, Rolf Jens Holm-Knudsen, Birgitte Charabi, Michael Seltz

Kristensen, Lars Simon Rasmussen

# ▶ To cite this version:

Karina Johansen, Rolf Jens Holm-Knudsen, Birgitte Charabi, Michael Seltz Kristensen, Lars Simon Rasmussen. Cannot ventilate-cannot intubate an infant: Surgical tracheotomy or transtracheal cannula?. Pediatric Anesthesia, 2010, 20 (11), pp.987. 10.1111/j.1460-9592.2010.03417.x hal-00580705

# HAL Id: hal-00580705 https://hal.science/hal-00580705

Submitted on 29 Mar 2011

**HAL** is a multi-disciplinary open access archive for the deposit and dissemination of scientific research documents, whether they are published or not. The documents may come from teaching and research institutions in France or abroad, or from public or private research centers. L'archive ouverte pluridisciplinaire **HAL**, est destinée au dépôt et à la diffusion de documents scientifiques de niveau recherche, publiés ou non, émanant des établissements d'enseignement et de recherche français ou étrangers, des laboratoires publics ou privés.



#### **Cannot ventilate-cannot intubate an infant: Surgical tracheotomy or transtracheal cannula?**

Journal:	Pediatric Anesthesia
Manuscript ID:	PAN-2010-0263.R1
Manuscript Type:	Original Paper
Date Submitted by the Author:	05-Jul-2010
Complete List of Authors:	Johansen, Karina; Rigshospitalet, Anaesthesia, 4231 Holm-Knudsen, Rolf; Rigshospitalet, Anaesthesia, 4231 Charabi, Birgitte; Rigshospitalet, Head and Neck Surgery Kristensen, Michael; Rigshospitalet, Anaesthesia, 4231 Rasmussen, Lars; Rigshospitalet, Anaesthesia, 4231
Key Words:	difficult airway, animal model, airway algorithm, emergency tracheotomy, children, transtracheal cannula
	·



# Cannot ventilate-cannot intubate an infant: Surgical tracheotomy or transtracheal cannula?

Karina Johansen<sup>1</sup>, Rolf J. Holm-Knudsen<sup>1</sup>, Birgitte Charabi<sup>2</sup>, Michael Seltz Kristensen<sup>1</sup>, Lars Simon Rasmussen<sup>1</sup>.

<sup>1</sup> Department of Anaesthesia, Centre of Head and Orthopaedics, Rigshospitalet, Copenhagen University Hospital, Copenhagen, Denmark.

<sup>2</sup> Department of ORL, Head and Neck Surgery, Centre of Head and Orthopedics, Rigshospitalet, Copenhagen University Hospital, Copenhagen, Denmark.

Running head: Surgical tracheotomy or transtracheal cannula in infants?

<u>Correspondance:</u> Karina Johansen, Department of Anaesthesia 4231, Rigshospitalet, Blegdamsvej 9, DK 2100 Copenhagen, Denmark Email: karinakjohansen@hotmail.com

# Summary

*Background*: An unanticipated difficult airway is very uncommon in infants. The recommendations for managing the can't ventilate-can't intubate ('CVCI') situation in infants and small children are based on difficult airway algorithms for adults. These algorithms usually recommend placement of a transtracheal cannula or performing a surgical tracheotomy as a last resort. In this study we compared the success rate and time used for inserting a transtracheal cannula versus performing a modified surgical tracheotomy in a piglet model.

*Methods*: We used 10 three-weeks-old euthanized piglets, weighing eight kilograms each. Thirty physicians had a timed attempt of inserting a transtracheal cannula for jet ventilation. A maximum time of 120 sec was allowed. Ten physicians had a timed attempt of performing a modified surgical tracheotomy after a short introduction by an ENT surgeon. The allowed time for this procedure was 240 sec.

*Results:* Placement of the transtracheal cannula was successful for eight of 30 physicians. Median time for successful insertion was 68 sec. Surgical tracheotomy was successful for eight of 10 physicians. Median time for successful tracheotomy was 89 sec. There was a significantly higher success rate for surgical tracheotomy (P=0.007).

*Conclusions:* We found placement of a transtracheal cannula to be significantly less successful than the modified surgical tracheotomy in a piglet

model. We question if placement of a transtracheal cannula should be recommended in infants in a can't ventilate-can't intubate situation.

*Keywords:* difficult airway; animal model; airway algorithm; emergency tracheotomy; children; transtracheal cannula.

#### Introduction

In healthy infants an unanticipated difficult airway is very uncommon. The horrifying situation in which ventilation, oxygenation, and intubation are impossible, is fortunately extremely rare and most anaesthetists will rarely - if ever - encounter this scenario. In this situation when all other means have failed, an invasive technique to ensure oxygenation must be considered. In adult airway algorithms, it is usually recommended to do a needle or surgical cricothyroidotomy, but in infants or small children the recommendations are less clear (1, 2). Only one national recommendation exists for children and the last step in the 'can't ventilate-can't intubate' situation ('CVCI') is "a rapid tracheal access or transtracheal jet ventilation" (3). The technique to achieve this is not specified.

As the situation is extremely rare, no comparative studies exist and probably very few anaesthetists have any experience in invasive techniques that allow emergency airway access in small children thus a suitable training model of this situation is **both necessary and** difficult to make. Practicing on a manikin may help in decision-making and team work, but it is far from reality to palpate and place a needle on a silicone manikin. An animal model will be more realistic, but only one infant model using kittens has been presented in the literature (4).

The aim of this study was to compare the success rate and time used for placing a transtracheal cannula versus performing a modified surgical tracheotomy in a piglet model.

# Materials and methods

Piglets were chosen for the model as the authors have a broad experience in using pig necks as an adult model for practicing emergency airway access. The airway of eight kilogram piglets have dimensions comparable to small children. When the piglets are placed on their backs, the trachea and larynx are identified as soft structures as in children.

Ten three-weeks-old piglets, weighing eight kilograms were euthanized by a veterinarian.

Thirty physicians who attended a difficult airway workshop, agreed to participate after being informed about the study.

The participants had prior to the workshop attended lectures on transtracheal jet ventilation and paediatric emergency tracheotomy. During the workshop an ENT surgeon introduced the participants to the tracheotomy technique and the equipment to be used.

For the transtracheal cannula placement the technique recommended by The European Resuscitation Council guidelines was used (5). A water filled 10 ml syringe with a standard 16 or 18 GA intravenous cannula (Venflon<sup>™</sup> Pro) attached was used to puncture the trachea just inferior to the cricoid cartilage percutaneously at an angle of 45<sup>0</sup> caudally (Figure 1). After verification of correct position by air aspiration, the needle was removed and the cannula was connected via a three-way stopcock to a high-pressure oxygen source. Inspiration or "jetting" was performed by occluding the free limb of the

stopcock by a finger causing oxygen to be insufflated via the cannula for one second followed by four sec for "expiration" (Figure 2).

The participants were timed from the start of palpation on the piglets' neck. Jet ventilation was started when the participant was convinced that the cannula was placed in the trachea. Verification of cannula placement was performed clinically by watching movement of the thorax. If in doubt, the airflow was increased and/or the escape of air prevented via the upper airway. An attempt was considered a failure if a functioning cannula was not in place within 120 sec from start, or if "jetting" was attempted with a non-functioning cannula. The time limit was set to make it more "realistic": If the trachea is not cannulated within two minutes of starting the procedure the hypoxia will be life-threatening. In addition, injury to several adjacent structures would likely have occurred, why it would be meaningless to pursue the same strategy.

For the modified surgical tracheotomy we selected tools readily available in theatre. A scalpel, a pair of scissors with a sharp tip and three towel forceps (Figure 3). The larynx and proximal trachea were identified by palpation, and a vertical incision was performed through the skin and subcutaneous tissue from the upper part of the larynx to the sternal notch. The strap muscles were grasped with two towel forceps and separated in the midline giving access to palpate and identify the trachea. Bleeding makes visual identification of the trachea more difficult and the participants were encouraged not to look for but to palpate the tracheal rings in order to indentify the trachea. The trachea was

#### **Pediatric Anesthesia**

stabilised by grasping it from side to side with a towel forceps, and while the sharp tip of the scissors was inserted between two tracheal rings one to two cm distal to the larynx, the trachea was lifted anteriorly in order not to damage the posterior wall or resect the cartilage (Figure 4). With the scissors a vertical cut in the midline of the trachea in the distal direction was made, and the endotracheal tube was inserted. Placement was verified by successful ventilation of the lungs or by fibroscopy.

A tracheotomy attempt was considered a failure if no endotracheal tube was placed within 240 sec **since this procedure would result in a definitive airway.** If more than four minutes are used for the emergency tracheotomy a good outcome will be less likely. First all the participants, three per piglet, had a timed attempt of placing a transtracheal cannula for jet ventilation. **Ten randomly selected** participants subsequently had a timed attempt of doing a modified surgical tracheotomy and inserting a cuffed endotracheal tube size 3.5 mm ID.

The participants were told about the maximum time allowed prior to the study.

Before starting the procedure, in half of the piglets the tip of an Olympus Lf-2 flexible fiberscope, connected to an Olympus CLE cold light source was placed at the level of the vocal cords by means of direct laryngoscopy. In this way the subglottic space and the trachea were observed during the entire procedure. The observations obtained via the fiberscope were not available to the person performing the transtracheal procedure nor to the person doing the timing and clinical confirmation of the cannula placement.

After the workshop the trachea of the piglets were transected just below the cricoid cartilage and the tracheal diameter was measured.

#### Statistics

Continuous data are reported with median and range, and proportions are reported with 95% confidence intervals.

The primary end point was the time for obtaining access to the airway, either by insertion of the transtracheal cannula or by performing surgical tracheotomy. This was compared using the Mann-Whitney test as we considered the attempts to be independent. The secondary end point was the success rate for the procedure. This was compared with Fisher's Exact test, based on the assumption that the two procedures were independent. We illustrated the time and success using Kaplan-Meier statistics. A p-value less than 0.05 was considered significant.

#### Results

Introduction of the flexible scope allowed adequate visualization of the subglottic space and the trachea during the entire procedure in the five piglets, in which this was attempted.

Placement of a transtracheal cannula was successful in eight of 30 (27%) attempts within 120 sec. **The median time of the eight successful insertions was 68 sec (35-95 sec) until jet ventilation was established.** Visualization using the fiberscope was carried out in 14 of these 30 attempts. The examination revealed a discrepancy between the clinical verification of the cannula placement and the actual placement in four of the 14 (29%)

#### **Pediatric Anesthesia**

attempts. This included attempted jet ventilation despite paratracheal placement, a kinked catheter, and also a correctly placed cannula, but no jet ventilation because of uncertainty of the cannula placement.

A modified surgical tracheotomy was performed successfully in eight of 10 (80%) participants within 240 sec. The median time for successful insertion of the endotracheal tube with this procedure was 89 sec (71-200 sec). The ten participants performing a tracheotomy had a similar success rate of transtracheal cannula placement as the other participants (two out of 10).

The successful placement of a transtracheal cannula tended to be faster (P=0.08) (Table 1, Figure 5), but the success rate for surgical tracheotomy was significantly higher (P=0.007).

The fiberoptic examination was performed in five of the 10 attempts of surgical tracheotomy and confirmed correct placement of the endotracheal tube in all five cases. The tracheal diameter was eight mm (6-9mm)

### Discussion

We found that anaesthetists had significantly less success in placing a transtracheal cannula within 120 sec than in performing a modified surgical tracheotomy within 240 sec.

In infants and small children the dimensions of the cricothyroid membrane are small and the cricoid cartilage is narrow, which makes it difficult or impossible to pass an endotracheal tube through the membrane without risk of fracturing the cartilages of the larynx (6). This combined with the difficulty in identifying the membrane in infants because of the short neck, the cephalad position of larynx, the softness of the cartilages, and the prominent hyoid bone, which is easily mistaken for the thyroid cartilage, makes it unattractive to perform cricothyroidotomy in small children (7).

The alternatives left in a 'CVCI' situation are to perform an emergency tracheotomy or insert a transtracheal cannula. The tracheotomy is a definitive airway, which can be used for ventilation, whereas the transtracheal cannula only is a temporary measure, which makes it possible to oxygenate the child with modified jet ventilation until surgical expertise arrives to perform a tracheotomy. Despite this, since anaesthetists are very familiar with cannula techniques and not surgically trained, the transtracheal cannula insertion will be the most appealing choice to the majority of anaesthetists.

In our study surprisingly many of the participants had difficulty inserting a transtracheal cannula in the piglet model, despite the relative ease of palpating the larynx and upper part of the trachea. Only 27% succeeded within the time limit of 120 sec. In the 14 attempts assessed via the endoscope we also noticed that the anaesthetist had difficulty determining whether the cannula was in the tracheal lumen or not. In one case the cannula was correctly placed but kinked and could not be used. **This could probably have been avoided by using a more kink resistant device as for instance the "Ravussin catheter".** The success rate of transtracheal cannula was low and there is a risk of serious complications such as air embolism, extensive cervical emphysema, pneumothorax and

#### **Pediatric Anesthesia**

pneumomediastinum, and damage to the oesophagus if jet ventilation is attempted using a misplaced cannula.

We found that a short introduction to a modified surgical tracheotomy proved to be sufficient to make eight of 10 participants able to perform successfully on the model within the predefined time limit. The median time for successful tracheotomy was 89 sec. Although this is 21 sec more than for the successful insertion of a transtracheal cannula, the success rate was three times higher. In addition, the tracheotomy is a secure airway, whereas the transtracheal cannula is **only a temporary airway, which easily displaces and must be substituted urgently with another one.** 

The tools available were chosen to be as simple and few as possible to simulate a realistic scenario. A scalpel is always readily available in theatre and a pair of scissors and the towel forceps are standard equipment in our anaesthetic trolley. We chose to make the tracheal incision with the scissors instead of using the scalpel, to make it easier for a surgically untrained person to control the size of the tracheal incision.

This piglet model of course has limitations. It is not possible to create the same extreme level of stress that a severely hypoxic child will cause. But the stress will probably be equally disadvantageous in both procedures. As the piglets were dead, there was no bleeding during the procedure. Bleeding must be expected in a real situation and will add to the stress and make the procedures more difficult. In order to compensate for this we encouraged the participant not to depend on vision during identification of the trachea and

instead palpate to find the tracheal rings. The strengths of this model are that the palpation for the landmarks and the sensations during cannulation and surgery are very realistic and much better than when using manikins. **The piglets size corresponds to an infant of 6 months to 3 years.** 

In adults a transtracheal cannula is a well-established way of keeping an acceptable oxygenation during a 'CVCI' situation until a more secure airway is established (8,9). This is probably the explanation for recommending this procedure as a last resort in the emergency airway management in infants and small children as well (6, 7) (10, 11).

The evidence for this recommendation does nevertheless not exist. Only a few papers, including one case report and one small series of elective percutaneous transtracheal jet ventilation, **using the specially designed** "**Ravussin catheter**", in children have been published (13, 14). The transtracheal cannulas were placed during controlled circumstances under direct endoscopic visual guidance in a well-oxygenated child. Despite this, serious complications occurred, including bilateral pneumothorax. This situation is very different form the chaotic situation that rules at the time point, when the anaesthetist finally as the last resort decides to attempt placing a transtracheal cannula in a severely hypoxic child.

In the literature we have not found any studies documenting success or risks associated with needle cricothyroidotomy or transtracheal needle access in a 'CVCI' situation in infants. Only one case with a successful placement of a

#### **Pediatric Anesthesia**

transtracheal cannula in a six year old, 20 kg Treacher Collins girl was found. In this case the cannula was placed via a pre-existing tracheal fistula (15).

Currently the recommendations are based on expert's opinion and reviews of articles focused on adult airway management (8) (10). Weiss et al (16) recently proposed an algorithm for the management of the unexpected difficult paediatric airway based on the Difficult Airway Society's (DAS) recommendations for adults (1). As their rescue technique in the 'CVCI' situation they reserve cannula cricothyroidotomy for children older than eight, but they recommend surgical cricothyroidotomy in patients of all ages.

The 'CVCI' situation in a small child without anticipated difficult airway is extremely rare. As with other rare situations, ie malignant hyperthermia, it is important to be prepared and practice the situation on models or in simulators to improve the chance of survival of the patient. Not only the technical skills but also decision making should be trained.

Thorough preoperative assessment, clinical education, simulator training, and implementation of national society recommendations are all important in order to reduce the occurrence of a failed airway (16). We think this should be combined with further development of an animal model for training and practicing surgical emergency airway access in infants and children. The setup described by Heard et al. (8) seems ideal, but the use of live animals is very demanding and costly and therefore probably not an option in most departments.

We cannot draw any firm conclusions from this small study, but it may stimulate to some thoughts and more studies, involving animal models, on emergency airways in small children. We found the placement of a transtracheal needle to be more difficult and less successful than the modified surgical tracheotomy in a piglet model. We question if placement of a transtracheal cannula should be recommended in infants in a can't ventilatecan't intubate situation.

, a shou. .tion.

# References

1 Henderson JJ, MT Popat, Latto IP et al. Difficult Airway Society guidelines for management of the unanticipated difficult intubation. *Anaesthesia* 2004; **59**: 675-694.

2 Practice Guidelines for Management of the Difficult Airway. An Updated report by the American Society of Anesthesiologists Task Force on Management of the Difficult Airway. *Anesthesiology* 2003; **98**: 1269-1277.

3 Frova G, Guarino A, Petrini F et al. Recommendations for airway control and difficult airway management in paediatric patients. *Minerva Anestesiol* 2006; **72**: 723-748.

4 McLaughlin J, Iserson KV. Emergency pediatric tracheostomy: a usable technique and model for instruction. *Ann Emerg Med* 1986; **15**: 463-465.

5 European Resuscitation Council. Airway and ventilation. In: *European Paediatric Life Support, Course Manual*, 3rd edition, Antwerp: European Resuscitation Council Secretariat VZW, 2006: 41-42.

6 Navsa N, Tossel G, Boon JM. Dimensions of the neonatal cricothyroid membrane - how feasible is a surgical cricothyroidotomy? *Pediatr Anesth* 2005; **15**: 402-406.

7 Cote CJ, Hartnick CJ. Pediatric transtracheal and cricothyrotomy airway devices for emergency use: which are appropriate for *infants* and children? *Pediatr Anesth* 2009; **19**: 66-76.

8 Heard AM, Green RJ, Eakins P. The formulation and introduction of a 'can't intubate, can't ventilate' algorithm into clinical practice. *Anaesthesia* 2009; **64**: 601-608.

9 Benumof JL, Scheller MS. The importance of transtracheal jet ventilation in the management of the difficult airway. *Anesthesiology* 1989; **71**: 769-778.

10 Walker RW, Ellwood J. The management of difficult intubation in children. *Pediatr Anesth* 2009; **19**: 77-87.

11 Mace SE, Khan N. Needle cricothyrotomy. *Emerg Med Clin North Am* 2008; **26**: 1085-1101, xi.

12 Peak DA, Roy S. Needle cricothyroidotomy revisited. *Pediatr Emerg Care* 1999; **15**: 224-226.

13 Ravussin P, Bayer-Berger M, Monnier P. Percutaneous transtracheal ventilation for laser endoscopic procedures in infants and small children with laryngeal obstruction: report of two cases. *Can J Anaesth* 1987; **34**: 83-86.

14 Depierraz B, Ravussin P, Brossard E et al. Percutaneous transtracheal jet ventilation for paediatric endoscopic laser treatment of laryngeal and subglottic lesions. *Can J Anaesth* 1994; **41**: 1200-1207.

15 Smith RB, Myers EN, Sherman H. Transtracheal ventilation in *paediatric* patients. Case reports. *Br J Anaesth* 1974; **46**: 313-314.

16 Weiss M, Engelhardt T. Proposal for the management of the unexpected difficult pediatric airway. *Pediatr Anesth* 2010; **20**; 454-464.

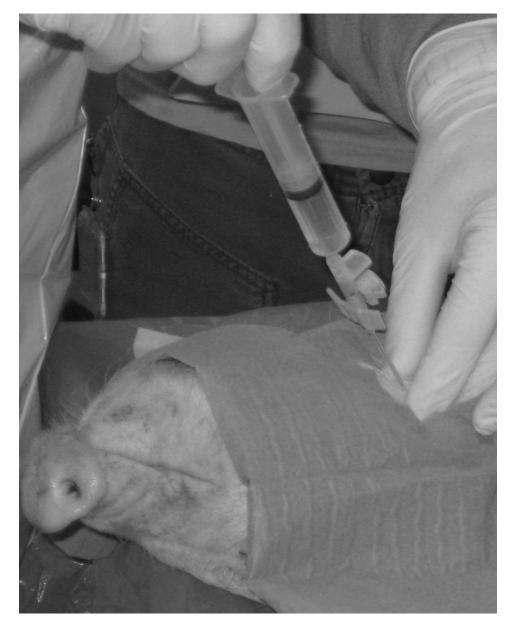

Transtracheal cannula placement. 215x269mm (180 x 180 DPI)

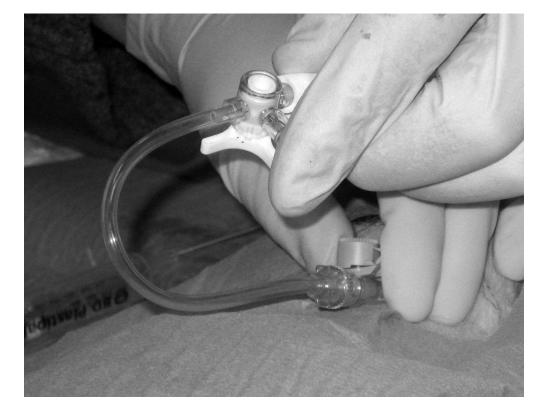

Three-way stopcock used for jet ventilation. 320x245mm (180 x 180 DPI)

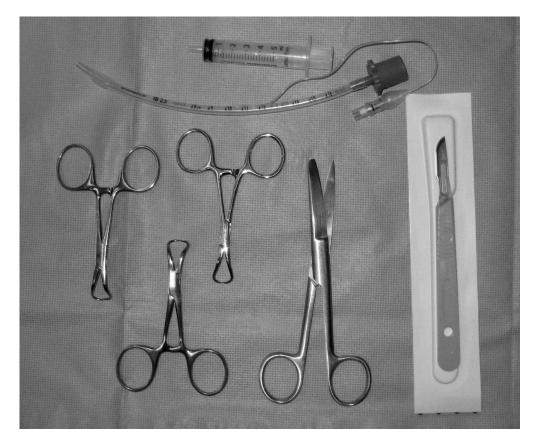

Tools for emergency tracheotomy. Scalpel, nurses scissors, 3 towel forceps. 285x235mm (180 x 180 DPI)

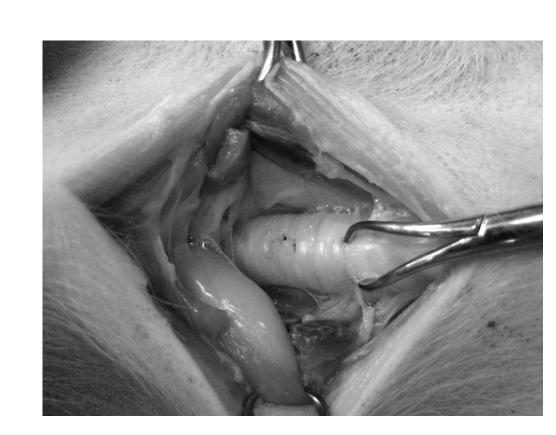

Trachea is presented and stabilised and the strap muscles held aside with three towel forceps. A hole has been cut with in two tracheal rings with the scissors. 433x325mm (180 x 180 DPI)

	Transtracheal cannula	Surgical tracheotomy	Р
	N=30	N=10	
Success	8	8	0.007
	(27%, 14-45%)	(80%, 48-95%)	
Time for successful	68 (35-95)	89 (71-200)	0.08
attempt, sec			

-4. (35-95)

Figure 5. Kaplan-Meier analysis of time and success for performing transtracheal cannula ( $\blacktriangle$ ) and tracheotomy ( $\blacksquare$ ).

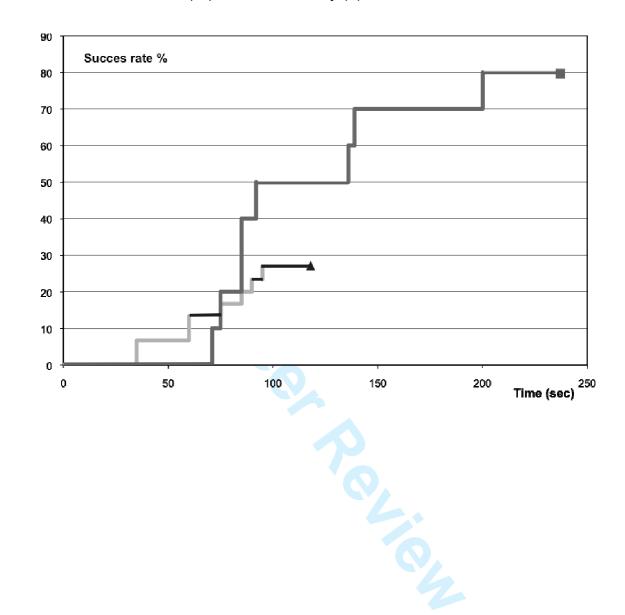

Fig 1		
Transtracheal cannula placement.		
Fig 2		
Three-way stopcock used for jet ventilation.		
Fig 3		
Tools for emergency tracheotomy. Scalpel, nurses		
scissors, 3 towel forceps.		
Fig 4		
Trachea is presented and stabilised and the strap		
muscles held aside with three towel forceps. A		
hole has been cut with in two tracheal rings with		
the scissors.		

Table 1. Time and success rate for obtaining access to the piglet airway, either by insertion of the transtracheal cannula or by performing surgical tracheotomy.