

Acute aortic intramural hematoma associated with severe bilateral renal artery stenosis

Heather L Gornik, Paul Schoenhagen, John H Chiu, Amjad Almahameed, Arman T Askari, Patrick L Whitlow

▶ To cite this version:

Heather L Gornik, Paul Schoenhagen, John H Chiu, Amjad Almahameed, Arman T Askari, et al.. Acute aortic intramural hematoma associated with severe bilateral renal artery stenosis. Vascular Medicine, 2006, 11 (4), pp.268-270. 10.1177/1358863x06075183. hal-00571397

HAL Id: hal-00571397

https://hal.science/hal-00571397

Submitted on 1 Mar 2011

HAL is a multi-disciplinary open access archive for the deposit and dissemination of scientific research documents, whether they are published or not. The documents may come from teaching and research institutions in France or abroad, or from public or private research centers.

L'archive ouverte pluridisciplinaire **HAL**, est destinée au dépôt et à la diffusion de documents scientifiques de niveau recherche, publiés ou non, émanant des établissements d'enseignement et de recherche français ou étrangers, des laboratoires publics ou privés.

Images in vascular medicine

Acute aortic intramural hematoma associated with severe bilateral renal artery stenosis

Heather L Gornik^a, Paul Schoenhagen^{a,b}, John H Chiu^a, Amjad AlMahameed^a, Arman T Askari^a and Patrick L Whitlow^a

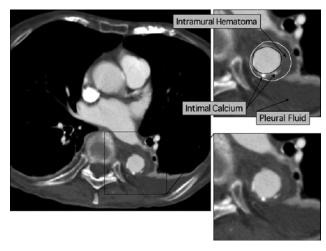

Panel A

A 77-year-old woman presented with the acute onset of severe intrascapular back pain. Her blood pressure was 220/90 mmHg. A computed tomogram of the chest with intravenous contrast revealed extensive atherosclerosis and an acute Type B intramural hematoma of the descending thoracic aorta (Panel A). The patient had known coronary artery disease, with previous percutaneous coronary intervention, and a long-standing history of hypertension. Abdominal duplex ultrasound demonstrated markedly elevated peak systolic velocities (PSV) in both the right (Panel B) and the left (Panel C) renal arteries, consistent with bilateral 60–99% stenoses. Bilateral post-stenotic turbulence was noted on color Doppler (white arrows). The end-diastolic velocity in the right renal artery of 478 cm/s was suggestive of greater than 80% stenosis. Velocity in the abdominal aorta was normal. Angiography confirmed the presence of severe bilateral renal artery stenosis (Panel D, top). The left renal artery was heavily calcified (black arrow). The patient underwent bilateral renal artery stenting with an excellent angiographic result (Panel D, bottom).

Departments of ^aCardiovascular Medicine and ^bDiagnostic Radiology, The Cleveland Clinic Foundation, Cleveland, OH, USA

Address for correspondence: Heather L Gornik, Associate Staff Physician, Department of Cardiovascular Medicine, The Cleveland Clinic Foundation, 9500 Euclid Avenue – Desk S60, Cleveland, OH 44195, USA. Tel: +1 216 445 3689; Fax: +1 216 444 7370; E-mail: gornikh@ccf.org

Mark A Creager, MD, was the editor for this paper.

© 2006 SAGE Publications 10.1177/1358863x06075183

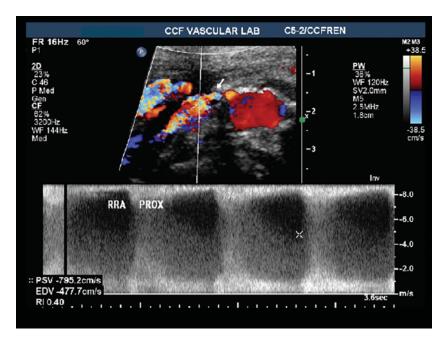

Panel B

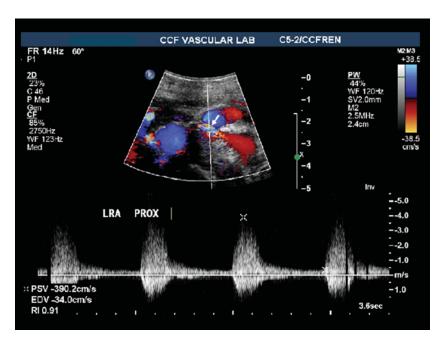

Panel C

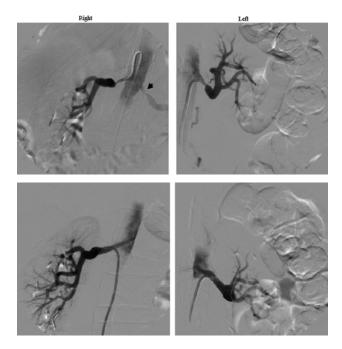

Panel D

At follow-up, after hospital discharge, the patient's blood pressure was easily controlled on two agents. Hypertension is the most common predisposing factor among patients with acute aortic intramural hematoma. The possibility of a secondary cause of hypertension should be considered among patients with an acute aortic syndrome and severe hypertension, particularly among those patients with clinical clues suggestive of a specific diagnosis.

Reference

Evangelista A, Mukherjee D, Mehta RH et al. Acute intramural hematoma of the aorta: a mystery in evolution. *Circulation* 2005; 111: 1063–70.

'Images in vascular medicine' is a regular feature of *Vascular Medicine*. Readers may submit original, unpublished images related to clinical vascular medicine to: Mark A Creager, Editor in Chief, *Vascular Medicine*, Brigham and Women's Hospital, 75 Francis Street, Boston, MA 02115, USA.