



## **Efficacy of voriconazole in a murine model of invasive paecilomycosis**

M. Mar Rodríguez, F. Javier Pastor, Carolina Serena, Josep Guarro

### **► To cite this version:**

M. Mar Rodríguez, F. Javier Pastor, Carolina Serena, Josep Guarro. Efficacy of voriconazole in a murine model of invasive paecilomycosis. *International Journal of Antimicrobial Agents*, 2010, 35 (4), pp.362. <10.1016/j.ijantimicag.2009.11.018>. <hal-00567279>

**HAL Id: hal-00567279**

**<https://hal.science/hal-00567279v1>**

Submitted on 20 Feb 2011

**HAL** is a multi-disciplinary open access archive for the deposit and dissemination of scientific research documents, whether they are published or not. The documents may come from teaching and research institutions in France or abroad, or from public or private research centers.

L'archive ouverte pluridisciplinaire **HAL**, est destinée au dépôt et à la diffusion de documents scientifiques de niveau recherche, publiés ou non, émanant des établissements d'enseignement et de recherche français ou étrangers, des laboratoires publics ou privés.



HAL Authorization

## Accepted Manuscript

Title: Efficacy of voriconazole in a murine model of invasive paecilomycosis

Authors: M. Mar Rodríguez, F. Javier Pastor, Carolina Serena, Josep Guarro



PII: S0924-8579(09)00560-3  
DOI: doi:10.1016/j.ijantimicag.2009.11.018  
Reference: ANTAGE 3196

To appear in: *International Journal of Antimicrobial Agents*

Received date: 1-6-2009  
Revised date: 5-11-2009  
Accepted date: 11-11-2009

Please cite this article as: Rodríguez MM, Pastor FJ, Serena C, Guarro J, Efficacy of voriconazole in a murine model of invasive paecilomycosis, *International Journal of Antimicrobial Agents* (2008), doi:10.1016/j.ijantimicag.2009.11.018

This is a PDF file of an unedited manuscript that has been accepted for publication. As a service to our customers we are providing this early version of the manuscript. The manuscript will undergo copyediting, typesetting, and review of the resulting proof before it is published in its final form. Please note that during the production process errors may be discovered which could affect the content, and all legal disclaimers that apply to the journal pertain.

# **Efficacy of voriconazole in a murine model of invasive paecilomycosis**

M. Mar Rodríguez, F. Javier Pastor \*, Carolina Serena, Josep Guarro

*Unitat de Microbiologia, IISPV, Facultat de Medicina i Ciències de la Salut,  
Universitat Rovira i Virgili, Carrer Sant Llorenç, 21.43201 Reus, Spain*

## **ARTICLE INFO**

### *Article history:*

Received 1 June 2009

Accepted 11 November 2009

### *Keywords:*

*Paecilomyces lilacinus*

Mice

Voriconazole

Amphotericin B

\* Corresponding author. Tel.: +34 977 759 359; fax: +34 977 759 322.

*E-mail address:* josep.guarro@urv.cat (F.J. Pastor).

## ABSTRACT

We studied the efficacy of voriconazole (VRC) and amphotericin B (AMB) in an immunosuppressed murine model of disseminated infection by two strains of *Paecilomyces lilacinus*. Mice were treated with VRC 60 mg/kg/day orally or AMB 3 mg/kg/day intraperitoneally, beginning 1 day after infection and continuing for 9 days. To avoid rapid clearance of VRC, animals receiving VRC and the control group were given grapefruit juice instead of water. VRC significantly prolonged survival with respect to the group treated with AMB and the control group for both strains ( $P = 0.005$  and  $P < 0.0001$ , respectively, for strain FMR 5522; and  $P = 0.0002$  and  $P < 0.0001$ , respectively, for strain FMR 8252). VRC reduced the fungal load in the spleen, kidneys and liver of infected mice for both strains tested. Survival of mice challenged with strain FMR 8252 treated with AMB did not differ from that of the control group ( $P = 0.223$ ), being worse than that of the mice treated with VRC ( $P = 0.0002$ ). AMB was not able to reduce the tissue burden in any organ with respect to the control group for both strains studied.

## 1. Introduction

*Paecilomyces lilacinus* is an opportunistic filamentous fungus causing severe infections both in immunocompetent and immunocompromised patients [1–4]. The most frequent clinical manifestations are oculomycosis and cutaneous and subcutaneous infections [5–19]. Less frequently, however, this fungus can also disseminate, probably due to this ability to sporulate in tissue, producing numerous conidia that spread haematogenously [1,20].

In ophthalmic and skin infections caused by this fungus, several drugs have been used, generally topically, but the optimal treatment for *P. lilacinus* infection has not yet been established. Amphotericin B (AMB) is probably the most commonly used drug for treating this infection, with most of the results being negative or unknown [6,8,10,15,21–26], in agreement with the poor in vitro response of *P. lilacinus* to this antifungal drug [1,27,28]. There is little data on the activity of the newer triazoles either in vitro [28,29] or in animal models [1,30], but the available data are promising. Although there is limited clinical experience in the use of voriconazole (VRC), this drug appears to be effective in the treatment of this fungal infection [1,31]. The aim of this study was to evaluate the efficacy of VRC in a disseminated *P. lilacinus* infection in neutropenic mice.

## 2. Materials and methods

Isolates FMR 5522 and FMR 8252, from knee joint fluid and of environmental origin, respectively, were used in this study. Isolates were identified following

morphological criteria [32] and by sequencing several genes. Their in vitro susceptibility to AMB and VRC was tested using the broth microdilution method following Clinical and Laboratory Standards Institute guidelines for filamentous fungi [33]. Isolates were stored at  $-80^{\circ}\text{C}$  and prior to testing they were subcultured on potato dextrose agar (PDA) at  $30^{\circ}\text{C}$ . On the day of infection, cultures on PDA were suspended in sterile saline and filtered through sterile gauze to remove clumps of spores or hyphae. The resulting suspensions were adjusted to the desired inoculum based on haemocytometer counts and by serial plating on PDA to confirm viability.

Male OF1 mice (Charles River, Criffa S.A., Barcelona, Spain) with a mean weight of 30 g were used. Animals were housed in standard boxes with corncob bedding and free access to food and water. Two markers of efficacy were used, namely prolongation of survival and reduction in tissue burden. The former was evaluated through a lethal infection attained by using severe immunosuppression, and the latter through a sublethal infection attained by using moderate immunosuppression. Both regimens had been selected in a previous study [30]. For the survival study, mice were challenged with  $1.2 \times 10^8$  colony-forming units (CFU)/mouse for strain FMR 5522 or  $0.6 \times 10^8$  CFU/mouse for strain FMR 8252 [30]. Severe immunosuppression was reached with a dose of cyclophosphamide 200 mg/kg body weight administered intraperitoneally (i.p.) on the day of infection and two doses of 5-fluorouracil, one of 150 mg/kg body weight intravenously (i.v) on the day of infection and another one of 75 mg/kg on Day 5 post infection. For the tissue burden study, mice received cyclophosphamide 200 mg/kg body weight administered i.p. plus 5-fluorouracil 150 mg/kg body weight administered i.v. 1 day

prior to the infection to achieve moderate immunosuppression. For this study, animals were challenged with  $1.2 \times 10^7$  CFU/mouse of strain FMR 5522 or  $0.6 \times 10^7$  CFU/mouse of strain FMR 8252 [30]. Ten mice were used for survival studies and ten for tissue burden studies, the latter group being identified before the study started.

AMB (Fungizona®; Squibb Industria Farmacéutica S.A., Barcelona, Spain) was administered i.p. at a dose of 3 mg/kg body weight/dose once daily [8]. VRC (Vfend®; Pfizer Inc., Madrid, Spain) was administered orally at a dose of 60 mg/kg body weight/dose once daily. From 3 days prior to infection, mice receiving VRC and the control group were given grapefruit juice (Hero España, Murcia, Spain) instead of water to block VRC metabolism and to increase its serum concentration in mice to suitable levels for performing treatment studies [34,35]. The selected dose of VRC has been shown previously to deliver adequate plasma levels in mice when co-administered with grapefruit juice [36]. Preliminary experiments with strain FMR 5522 (data not shown) demonstrated that VRC 60 mg/kg/day significantly prolonged the survival of mice in comparison with VRC 40 mg/kg and the control group; survival of mice treated with VRC 40 mg/kg was not different from that of the untreated control group. Therefore, only the higher dose was tested in this study. All mice received ceftazidime (5 mg/day subcutaneously) from Days 1 to 10 after infection to prevent bacterial infection. All treatments began 24 h after challenge and the therapies lasted for 10 days. Control animals received no treatment. Survival of mice was evaluated daily for 20 days. For tissue burden studies, mice were sacrificed on Day 11 post infection. Livers, spleens and kidneys were removed

aseptically and were homogenised in 1 mL of sterile saline. Serial 10-fold dilutions of the homogenates were plated on PDA and incubated for 24–72 h at 30 °C. Mean survival time was estimated by the Kaplan–Meier method and compared among groups using the log-rank test. Colony counts in tissue burden studies were analysed using the Mann–Whitney *U*-test. Calculations were made using SPSS 15.0 (SPSS Inc., Chicago, IL) and GraphPad 4.0 for Windows (GraphPad Software Inc., La Jolla, CA).

### 3. Results

Minimal inhibitory concentrations were 32 µg/mL for AMB and 0.5 µg/mL for VRC for both strains. Fig. 1 shows the results of the survival studies. VRC 60 mg/kg/day significantly prolonged survival with respect to the group treated with AMB and the control group for both strains. Fig. 2 shows that with both strains the fungal load was at least two log units higher in the spleen and liver than in the kidneys. For strain FMR 8252, VRC 60 mg/kg/day was able to reduce significantly the fungal load with respect to the control group and the group receiving AMB in all three organs (Fig. 2d–f). For strain FMR 5522, VRC 60 mg/kg/day was able to reduce significantly the fungal load with respect to the control group and the group receiving AMB in the spleen and kidneys only (Fig. 2a–c).

### 4. Discussion

In this study, we investigated the effect of VRC against a *P. lilacinus* infection using the same murine model where previously posaconazole showed efficacy



[30]. The low virulence of *P. lilacinus* previously described in an experimental murine model of disseminated infection was also corroborated [37]. In the survival study, severe immunosuppression was used to provoke an acute infection, with all of the control animals dying within 10 days post infection.

Some data exist on the efficacy of triazoles in human paecilomycosis, especially VRC [26,31,38,39]. Our results agree with these favourable data, since VRC was able to reduce the fungal burden in the three organs studied for one strain and in two organs for the other strain. Our results suggest that VRC may have a clinical role in the treatment of disseminated paecilomycosis.

### **Funding**

This work was supported by a grant from Fondo de Investigaciones Sanitarias from the Ministerio de Sanidad y Consumo, Spain (PI 050031).

### **Competing interests**

None declared.

### **Ethical approval**

All animal care procedures were supervised and approved by the Universitat Rovira i Virgili Animal Welfare Committee (Reus, Spain).

## References

- [1] Pastor FJ, Guarro J. Clinical manifestations, treatment and outcome of *Paecilomyces lilacinus* infections. Clin Microbiol Infect 2006;12:948–60.
- [2] Carey J, D'Amico R, Sutton DA, Rinaldi MG. *Paecilomyces lilacinus* vaginitis in an immuno-competent patient. Emerg Infect Dis 2003;9:1155–8.
- [3] Castro LGM, Salebian A, Sotto MN. Hyalohyphomycosis by *Paecilomyces lilacinus* in a renal transplant recipient and a review of human *Paecilomyces* species infections. J Med Vet Mycol 1990;28:15–26.
- [4] Itin PH, Frei R, Lautenschlager S, Buechner SA, Surber C, Gratwohl A, et al. Cutaneous manifestations of *Paecilomyces lilacinus* infection induced by a contaminated skin lotion in patients who are severely immunosuppressed. J Am Acad Dermatol 1998;39:401–9.
- [5] Gutierrez-Rodero F, Morganon M, Ortiz de la Tabla V, Mayoll MJ, Martin C. Cutaneous hyalohyphomycosis caused by *Paecilomyces lilacinus* in an immunocompetent host successfully treated with itraconazole: case report and review. Eur J Clin Microbiol Infect Dis 1999;18:814–8.
- [6] Orth B, Frei R, Itin PH, Rinaldi MG, Speck B, Gratwohl A, et al. Outbreak of invasive mycoses caused by *Paecilomyces lilacinus* from a contaminated skin lotion. Ann Intern Med 1996;125:799–806.
- [7] Minogue MJ, Playfair TJ, Gregory-Roberts JC, Robinson LP. Cure of *Paecilomyces* endophthalmitis with multiple intravitreal injections of amphotericin B. Case report. Arch Ophthalmol 1989;107:1281.
- [8] D'Mellow G, Hirst LW, Whitby M, Nimmo G, Stallard K. Intralenticular infections. Ophthalmology 1991;98:1376–8.

- [9] Hirst LW, Sebban A, Whitby M, Nimmo G, Stallard K. Non-traumatic mycotic keratitis. *Eye (Lond)* 1992;6:391–5.
- [10] Domniz Y, Lawless M, Sutton GL, Rogers CM, Meagher LJ. Successful treatment of *Paecilomyces lilacinus* endophthalmitis after foreign body trauma to the cornea. *Cornea* 2001;20:109–11.
- [11] O'Sullivan MVN, Withby M, Hirst LW, Apel AJG, Ellis D. Outcome of *Paecilomyces* species ophthalmic infections treated with systemic voriconazole. In: Program and Abstracts of the 43rd Interscience Conference on Antimicrobial Agents and Chemotherapy (ICAAC); 14–17 September 2003; Chicago, IL. Washington, DC: ASM Press; 2003. p. 448 [Abstract M-972].
- [12] Anderson KL, Mitra S, Salouti R, Pham TA, Taylor HR. Fungal keratitis caused by *Paecilomyces lilacinus* associated with a retained intracorneal hair. *Cornea* 2004;23:516–21.
- [13] Okhravi N, Dart JK, Towler HM, Lightman S. *Paecilomyces lilacinus* endophthalmitis with secondary keratitis. *Arch Ophthalmol* 1997;115:1320–4.
- [14] Pintor E, Martin M, Garcia P, Gonzalez M. Endophthalmitis due to *Paecilomyces lilacinus* after non-surgical penetrating trauma [in Spanish]. *Enferm Infecc Microbiol Clin* 2001;19:374–8.
- [15] Hecker MS, Weinberg JM, Bagheri B, Tangoren IA, Rudikoff D, Bottone E, et al. Cutaneous *Paecilomyces lilacinus* infection: report of two novel cases. *J Am Acad Dermatol* 1997;37:270–7.

- [16] Gottlieb T, Atkins BL. Case report. Successful treatment of cutaneous *Paecilomyces lilacinus* infection with oral itraconazole in an immune competent host. *Mycoses* 2001;44:513–5.
- [17] Hall VC, Goyal S, Davis MDP, Walsh JS. Cutaneous hyalohyphomycosis caused by *Paecilomyces lilacinus*: report of three cases and review of the literature. *Int J Dermatol* 2004;43:648–53.
- [18] Itin PH, Frei R, Lautenschlager S, Buechner SA, Surber C, Gratwohl A, et al. Cutaneous manifestations of *Paecilomyces lilacinus* infection induced by a contaminated skin lotion in patients who are severely immunosuppressed. *J Am Acad Dermatol* 1998;39:401–9.
- [19] Yuan X, Wilhelmus KR, Matoba AY, Alexandrakis G, Miller D, Huang AJ. Pathogenesis and outcome of *Paecilomyces* keratitis. *Am J Ophtalmol* 2009;147:691–6.
- [20] Liu K, Howell DN, Perfect JR, Schell WA. Morphologic criteria for the preliminary identification of *Fusarium*, *Paecilomyces*, and *Acremonium* species by histopathology. *Am J Clin Pathol* 1998;109:45–54.
- [21] Clark NM. *Paecilomyces lilacinus* infection in a heart transplant recipient and successful treatment with terbinafine. *Clin Infect Dis* 1999;28:1169–70.
- [22] Jade KB, Lyons MF, Gnann JW. *Paecilomyces lilacinus* cellulitis in an immunocompromised patient. *Arch Dermatol* 1986;122:1169–70.
- [23] Murciano A, Domer J, Cohen I. *Paecilomyces lilacinus* infection in an immunocompromised patient. *J La State Med Soc* 1990;142:35–7.
- [24] Legeais JM, Blanc V, Basset D, D'Hermies F, Harrabi S, Frau E, et al. Severe keratomycosis. Diagnosis and treatment [in French]. *J Fr Ophtalmol* 1994;17:568–73.

- [25] Scott IU, Flynn HW, Miller D, Speights JW, Snip RC, Brod RD. Exogenous endophthalmitis caused by amphotericin B-resistant *Paecilomyces lilacinus*: treatment options and visual outcomes. Arch Ophthalmol 2001;119:916–9.
- [26] Martin CA, Roberts S, Greenberg RN. Voriconazole treatment of disseminated *Paecilomyces* infection in a patient with acquired immunodeficiency syndrome. Clin Infect Dis 2002;35:78–81.
- [27] Aguilar C, Pujol I, Sala J, Guarro J. Antifungal susceptibilities of *Paecilomyces* species. Antimicrob Agents Chemother 1998;42:1601–4.
- [28] Espinel-Ingroff A. In vitro fungicidal activities of voriconazole, itraconazole, and amphotericin B against opportunistic moniliaceous and dematiaceous fungi. J Clin Microbiol 2001;39:954–8.
- [29] Espinel-Ingroff A, Chaturvedi V, Fothergill A, Rinaldi MG. Optimal testing conditions for determining MICs and minimum fungicidal concentrations of new and established antifungal agents for uncommon molds: NCCLS collaborative study. J Clin Microbiol 2002;40:3776–81.
- [30] Rodríguez MM, Pastor FJ, Serena C, Guarro J. Posaconazole efficacy in a murine disseminated infection caused by *Paecilomyces lilacinus*. J Antimicrob Chemother 2009;63:361–4.
- [31] Van Schooneveld T, Freifeld A, Lesiak B, Kalil A, Sutton DA, Iwen PC. *Paecilomyces lilacinus* infection in a liver transplant patient: case report and review of the literature. Transpl Infect Dis 2007;10:117–22.
- [32] de Hoog GS, Guarro J, Gené J, Figueras MJ. *Atlas of clinical fungi*. 2nd. ed. Utrecht, The Netherlands: Centraalbureau voor Schimmelcultures; and Reus, Spain: Universitat Rovira i Virgili; 2000.

- [33] National Committee for Clinical Laboratory Standards. *Reference method for broth dilution antifungal susceptibility testing of filamentous fungi: approved standard*. 2nd ed. Document M38-A2. Wayne, PA: NCCLS; 2008.
- [34] Sugar AM, Liu X. Efficacy of voriconazole in treatment of murine pulmonary blastomycosis. *Antimicrob Agents Chemother* 2001;45:601–4.
- [35] Graybill JR, Najvar LK, Gonzalez GM, Hernández S, Bocanegra R. Improving the mouse model for studying the efficacy of voriconazole. *J Antimicrob Chemother* 2003;51:1373–6.
- [36] Rodríguez MM, Calvo E, Serena C, Mariné M, Pastor FJ, Guarro J. Effects of double and triple combinations of antifungal drugs in a murine model of disseminated infection by *Scedosporium prolificans*. *Antimicrob Agents Chemother* 2009;53:2153–5.
- [37] Pujol I, Aguilar C, Ortoneda M, Pastor J, Mayayo E, Guarro J. Experimental pathogenicity of three opportunistic *Paecilomyces* species in a murine model. *J Mycol Med* 2002;12:1286–9.
- [38] Anderson KL, Mitra S, Salouti R, Pham TA, Taylor HR. Fungal keratitis caused by *Paecilomyces lilacinus* associated with a retained intracorneal hair. *Cornea* 2004;23:516–21.
- [39] Garbino J, Ondrusova A, Baligvo E, Lew D, Bouchuiguir-Wafa K, Rohner P. Successful treatment of *Paecilomyces lilacinus* endophthalmitis with voriconazole. *Scand J Infect Dis* 2002;34:701–3.

**Fig. 1.** Cumulative mortality of severely immunosuppressed mice infected with (a)  $1.2 \times 10^8$  colony-forming units (CFU)/mouse of *Paecilomyces lilacinus* FMR 5522 or (b)  $0.6 \times 10^8$  CFU/mouse of *P. lilacinus* FMR 8252 and treated with amphotericin B (AMB) 3 mg/kg/day or voriconazole (VRC) 60 mg/kg/day, or untreated (control). <sup>a</sup>  $P < 0.05$  versus the control; <sup>b</sup>  $P < 0.05$  versus AMB.

**Fig. 2.** Effect of antifungal treatment with voriconazole 60 mg/kg/day or amphotericin B (AMB) 3 mg/kg/day on colony counts of *Paecilomyces lilacinus* (a–c) strain FMR 5522 and (d–f) strain FMR 8252 in the spleen (a,d), liver (b,e) and kidneys (c,f) of mice. <sup>a</sup>  $P < 0.05$  versus the control and AMB. Horizontal lines indicate mean values.

(a)

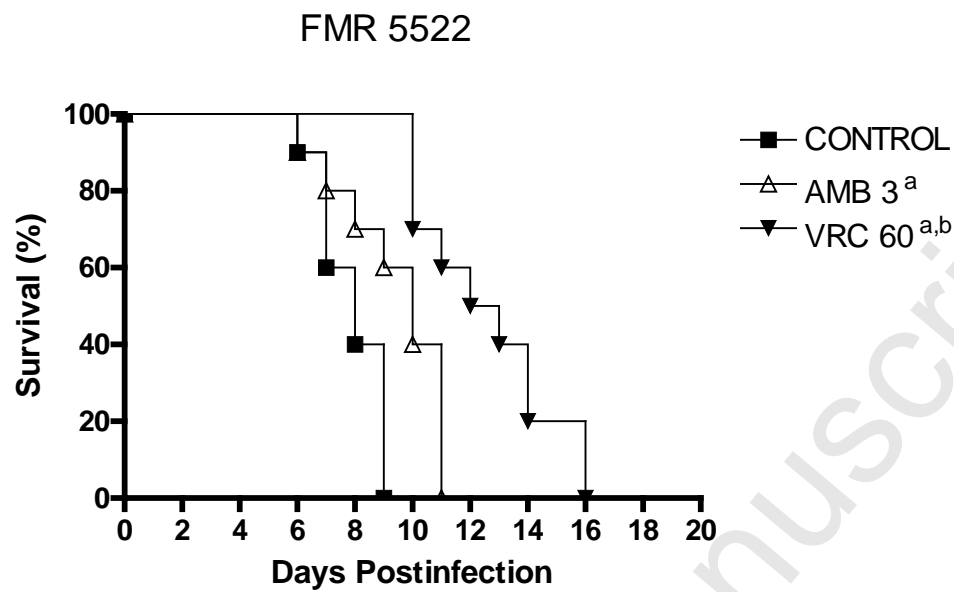

(b)





