

Skin diseases in Guiana dolphins () from the Paraná estuary, Brazil: A possible indicator of a compromised marine environment

M-F. van Bressem, Marcos César de Oliveira Santos, Júlia Emi de Faria

Oshima

▶ To cite this version:

M-F. van Bressem, Marcos César de Oliveira Santos, Júlia Emi de Faria Oshima. Skin diseases in Guiana dolphins () from the Paraná estuary, Brazil: A possible indicator of a compromised marine environment. Marine Environmental Research, 2009, 67 (2), pp.63. 10.1016/j.marenvres.2008.11.002 . hal-00563063

HAL Id: hal-00563063 https://hal.science/hal-00563063

Submitted on 4 Feb 2011

HAL is a multi-disciplinary open access archive for the deposit and dissemination of scientific research documents, whether they are published or not. The documents may come from teaching and research institutions in France or abroad, or from public or private research centers. L'archive ouverte pluridisciplinaire **HAL**, est destinée au dépôt et à la diffusion de documents scientifiques de niveau recherche, publiés ou non, émanant des établissements d'enseignement et de recherche français ou étrangers, des laboratoires publics ou privés.

Accepted Manuscript

Skin diseases in Guiana dolphins (*Sotalia guianensis*) from the Paraná estuary, Brazil: A possible indicator of a compromised marine environment

M-F. Van Bressem, Marcos César de Oliveira Santos, Júlia Emi de Faria Oshima

PII:	S0141-1136(08)00235-3
DOI:	10.1016/j.marenvres.2008.11.002
Reference:	MERE 3299
To appear in:	Marine Environmental Research
Received Date:	26 March 2008
Revised Date:	30 October 2008
Accepted Date:	1 November 2008



Please cite this article as: Van Bressem, M-F., de Oliveira Santos, M.C., Emi de Faria Oshima, J., Skin diseases in Guiana dolphins (*Sotalia guianensis*) from the Paraná estuary, Brazil: A possible indicator of a compromised marine environment, *Marine Environmental Research* (2008), doi: 10.1016/j.marenvres.2008.11.002

This is a PDF file of an unedited manuscript that has been accepted for publication. As a service to our customers we are providing this early version of the manuscript. The manuscript will undergo copyediting, typesetting, and review of the resulting proof before it is published in its final form. Please note that during the production process errors may be discovered which could affect the content, and all legal disclaimers that apply to the journal pertain.

1	Skin diseases in Guiana dolphins (Sotalia guianensis) from the Paraná estuary,
2	Brazil: a possible indicator of a compromised marine environment
3	
4	
5	
6	
7	M-F Van Bressem ^{1,*} , Marcos César de Oliveira Santos ² , Júlia Emi de Faria Oshima ²
8	
9	
10	
11	
12	
13	¹ Cetacean Conservation Medicine Group (CMED/CEPEC), Museo de Delfines, Pucusana, Peru;
14	
15	² Projeto Atlantis, Laboratório de Biologia da Conservação de Cetáceos, Departamento de Zoologia,
16	Instituto de Biociências, Universidade Estadual Paulista "Júlio de Mesquita Filho" (UNESP),
17	Campus Rio Claro. Av 24-A, 1515, Bela Vista, Rio Claro, SP, Brasil, 13506-900.
18	\mathcal{O}^{V}
19	\mathcal{O}
20	* corresponding author:
21	Cetacean Conservation Medicine Group (CMED/CEPEC),
22	Carrera 74, calle 139 # 33, Bogota, Columbia
23	Tel: 57-1-647.68.78; e-mail: <u>mfb.cmed@gmail.com</u>

24 ABSTRACT

25 We report on the presence of lobomycosis-like disease (LLD) and nodular skin disease (NSD) in a 26 community of Guiana dolphins (Sotalia guianensis) inhabiting the biologically and chemically 27 contaminated Paraná estuary (Brazil) and on their absence in the community living in the cleaner 28 Cananéia estuary. Prevalence rates of LLD and NSD were 3.9% and 12.6%, respectively, in 103 29 photo-identified (PI) dolphins from the Paraná estuary in the period 2006-2007. Adults and calves 30 were affected. Lobomycosis-like lesions may be extensive and form large plaques. Skin nodules 31 were sometimes ulcerated and associated with cutaneous traumas suggesting that traumatic injuries 32 may play a role in the pathogenesis of this condition. In two adult dolphins, NSD evoked the 33 beginning of LLD. In 1996-2007 none of the 200 PI Cananéia S. guianensis had LLD or NSD, a 34 highly significant difference. Interestingly, these dolphins were reported to harbour relatively low 35 concentrations of organochlorines. LLD and NSD are possibly indicators of environmental changes.

36

37

Keywords: diseases, lobomycosis-like disease, nodules, skin, pollution, *Sotalia guianensis*, Lagamar
 estuary, coastal waters, Brazil.

40

COL

41 **1. INTRODUCTION**

42 Caused by the fungal pathogen known as *Lacazia loboi* (Taborda et al., 1999) (syn. *Loboa loboi*; 43 Caldwell et al., 1975), lobomycosis (or lacaziosis) naturally affects humans, bottlenose dolphins 44 (Tursiops truncatus) and Guiana dolphins (Sotalia guianensis) (de Vries and Laarman, 1973; 45 Caldwell et al., 1975; Simões-Lopes et al., 1993; Reif et al., 2006; Van Bressem et al., 2007). The 46 natural reservoir of L. loboi is unknown but soil and vegetation seem to be likely sources of infection 47 for humans (Honda et al., 2007). Lobomycosis in dolphins is characterized by gravish, whitish to 48 slightly pink, vertucous lesions, often in pronounced relief that may ulcerate (Migaki et al., 1971). T. 49 truncatus from the Indian River Lagoon (IRL), Florida, affected by cutaneous lobomycosis, were 50 found to have significant impairment in adaptative immunity possibly related to chronic exposure to 51 environmental stressors (Reif et al., 2008). Variation in salinity and water temperature may also play 52 a role in the infection (Reif et al., 2006). Lobomycosis and lobomycosis-like disease (LLD), a 53 disease very similar to lobomycosis but for which a histological diagnostic is missing, have been 54 reported in inshore dolphins from several South American countries with the first case reported in a 55 S. guianensis caught in the estuary of the Surinam River in 1971 (de Vries and Laarman, 1973; 56 Simões-Lopes et al., 1993; Van Bressem et al., 2007). Photo-identification was shown to be a useful 57 tool to detect and monitor these diseases (Van Bressem et al., 2007; Murdoch et al., 2008).

58

Two communities of *S. guianensis* inhabit the Lagamar estuary (Figure 1), Brazil. One dwells in the coastal waters surrounding the island of Cananéia (25°03'S; 47°55'W) and the other lives along the northern coast of the Paraná state (25°22'S; 48°25'W). The first one has been studied since 1996 (*e.g.* Santos and Rosso, 2007; 2008; Santos et al., 2000; 2001; 2002; 2003) while photo-identification surveys of the second one started in April 2006. In the Cananéia and Paraná areas 200 and 103 dolphins were photo-identified, respectively. Approximately 180 km long, the Lagamar estuary is

65 located between the states of São Paulo and Paraná and is in close contact with the Southwest 66 Atlantic Ocean. It is surrounded by large mangrove forests and was designated a National Protected 67 Area in 1984 (Schaeffer-Novelli et al., 1990). It is, however, severely impacted by anthropogenic 68 factors. A channel dug at the end of the 1880s to connect its northern limit to the Ribeira do Iguape 69 River has caused dramatic changes in its fauna composition and structure (Tommasi, 1985). Though 70 prohibited by law in Brazil since 1985, chlorinated hydrocarbons were vastly used till the end of the 71 1990s and still contaminate the estuary (Ferreira et al., 1980; Mattos, 2002). In the southern portion 72 of the estuary, Paranaguá harbour, Brazil's second most important port, was built in 1935. Oil spills 73 are common in this area as well as shipwrecks inside and outside local estuarine waters (Wiczorek, 74 2006). As top predators, small cetaceans are exposed to, and affected by, persistent organic 75 pollutants (POP) including polychlorinated biphenyls (PCBs), dibenzo-p-dioxins (PCDDs), 76 dibenzofurans (PCDFs) and related compounds (Ross et al., 1996; Ross 2002).

77

Here we report on the presence of LLD and possibly related nodular skin disease (NSD) in *S. guianensis* from the Paraná estuary and on their absence in the community inhabiting the Cananéia
area.

81

82 2. MATERIAL AND METHODS

83 2. 1. Image and data collection

Photo-identification boat-based (15 and 30hp motorized vessels) surveys were conducted from May 1996 to August 2007 in the Cananéia estuary and from April 2006 to September 2007 in the northern portion of the Paraná state. The survey path followed a zig-zag pattern to maximize chances of encountering dolphins. Surveys were conducted in good sea conditions (Beaufort Scale = 0-2). A 35mm reflex camera using printed films and with a 300mm zoom lens was used till May 2004 and

- subsequently replaced by digital cameras with 300 and 400mm lenses. Photographs were taken at
 distances ranging from two to 10 m with shutter speeds ranging between 1/500s to 1/2000s.
- 91

92 **2.2. Dolphins**

All dolphins were individually identified from natural marks present on the dorsal fin and body (Würsig and Würsig, 1977; Würsig and Jefferson, 1990). About 100,000 and 26,000 pictures of dorsal fins were examined for the Cananéia and Paraná dolphins, respectively. On most occasions, all individuals from a group including calves were photographed. Females were identified on the basis of an accompanying calf. Calves are defined as individuals whose body length is one-third or less than that of other dolphins in the area and that usually remain close to their mothers in the infant position (Mann and Smuts, 1999; Mann et al., 2000). Adults are large, robust dolphins.

100

101 2.3. Nodular skin disease and lobomycosis-like disease

102 Nodular skin disease is characterized by circumscribed, raised, grey, orange or reddish, sometimes 103 ulcerated, skin lumps. Lobomycosis-like disease consists in raised, gray-white to slightly pink, 104 verrucous, at times ulcerated, proliferating lesions that may form large plaques, and grossly most 105 closely resemble those caused by *L. loboi* in *T. truncatus*.

106

The lesions were counted and their broadest size estimated on the basis of a mean dorsal fin base length of 23 cm in adults (Santos et al., unpublished data). They were further classified as small (\leq 109 10 mm), medium (>10 mm and < 30 mm) and large (\geq 30 mm). Severity of the disease was scored as follows: 1= one small to medium-sized lesion, 2= two to seven, small to medium-sized, localized nodules, 3= five or more, small to large lesions affecting more than one body areas, 4= more than 10 lesions, aggregating, affecting several body areas and covering approximately 10% or more of the

113 visible body surface.

114

115 **3. RESULTS**

116 In the Paraná estuary we observed LLD and NSD in 18 (17.4%) of the 103 dolphins photo-identified 117 in 2006-2007. Four (3.9%) dolphins including a calf, an adult female and two adults of unknown sex 118 had LLD with severity scores ranging from 2 to 4 (Table 1). In two adults, including the female, the 119 lesions were extensive and proliferating and affected the back, flanks and tailstock (Figure 2a). 120 Individual lesions ranged from an approximate 5 to 50 mm in their broadest dimension (Table 1). When congregating the sores formed large plaques in adult female 'J' (approximately 355 x 25 mm, 121 122 283 x 16 mm and 119 x 08 mm) and in adult 'L' of unknown sex (about 180 x 80 mm-the sizes of 123 the two other visible plaques could not be measured). In the calf the disease was apparently restricted to the back and dorsal fin (Figure 2b). The elevated white lumps measured around 8 till 20 mm in 124 125 their broadest dimension. All dolphins were seen in Guaraqueçaba bay (25S 16' 14.2", 48W 21' 126 06.1", Figure 1) and surrounding areas in February-August 2007. On the only picture available, the 127 calf's mother had a small white and round mark on her right side that was not considered to be LLD 128 or NSD but may represent a very early stage of these diseases (Figure 2b).

129

NSD was seen in 14 (12.6%) dolphins including 13 adults and a large calf with severity scores ranging from 1 to 3 (Table 1). The nodules were seen on the flanks, back and tailstock. They ranged from an estimated 5 to 45 mm in their broadest dimension, were occasionally ulcerated (Figure 3a, Table 1) and were sometimes associated with skin traumas (Figure 3b) suggesting that wounds may play a role in the pathogenesis of this disease. In two adult dolphins of unknown sex, the lumps evoked the beginning of LLD: though still circumscribed they were grouped on a small area behind the dorsal fin and had a tendency to form plaques (Figure 4). However, these lesions were only

137 sighted once and their evolution is unknown. Nine of the 13 adults with lumps were seen in 138 Guaraqueçaba bay and surroundings. The mother of the calf with the reddish lump did not have 139 visible skin lesions but only one picture was available. None of the 200 Cananéia dolphins had LLD 140 or NSD in the period 1996-2007, a highly significant (χ^2 = 37.32, df= 1, P= 1⁻⁰⁹) difference.

141

142 **4. DISCUSSION**

143 This photo-identification study reports for the first time on the presence of LLD and NSD in a 144 community of S. guianensis inhabiting the Paraná estuary, Brazil. It is also the first time that LLD is observed in a calf. The epidemiological status of LLD and NSD in S. guianensis from the Lagamar 145 146 estuary is unknown. The presence of extensive lobomycosis-like lesions in two adults, and minor 147 lesions in a third, suggests that the disease has been present for at least some months in this community. Prevalence of LLD was 3.9% in 103 dolphins photo-identified in 2006-2007. In inshore 148 T. truncatus from South America, prevalence levels of this syndrome varied from 1.6% (Gulf of 149 150 Guayaquil, Ecuador) to 20% (Tramandaí estuary, Brazil) in the period 1990-2007 (Van Bressem et 151 al., 2007). The role of L. loboi as the aetiological agent of LLD was confirmed by histology in a dead 152 T. truncatus from the Tramandaí estuary, Brazil, visually diagnosed as positive when still alive (Van 153 Bressem et al., 2007; Moreno et al., 2008). Further studies will examine whether this fungus is also 154 the causal agent of LLD in S. guianensis from the Paraná estuary.

155

Though the 'nodular skin disease' observed in the Paraná dolphins suggests an early form of LLD, it may represent another disorder. Besides, *L. loboi* at least four other pathogens are known to cause skin nodules in small cetaceans. *Streptococcus iniae*, primarily a bacteria of fishes, triggered 'golf ball disease', a condition characterised by multiple subcutaneous abscesses in botos (*Inia geoffrensis*) kept in captivity in the US (Bonar and Wagner, 2003). Lumps resembling golf ball

161 disease were seen in *I. geoffrensis* from the Mamirauá Sustainable Development Reserve, Brazil, but 162 the aetiological agent of these lesions is unknown (da Silva et al., 2008). There is no other report of 163 this syndrome in free-ranging river dolphins, and the organism has not been reported in fishes from 164 Brazil (Agnew and Barnes, 2007). An uncharacterised papillomavirus (PV) caused cutaneous warts 165 in a harbour porpoise (*Phocoena phocoena*) stranded in Germany in December 1993 (Van Bressem 166 et al., 1999). Nevertheless, the warts had a different aspect from the lumps observed during this 167 study, the PV disease did not seem to be very contagious and has not been reported in South 168 American cetaceans. Fusarium spp. hyphae caused raised, firm, erythematous, 2 to 5 mm cutaneous 169 nodules that were most prominent on the head, trunk, and the caudal portion of an Atlantic white-170 sided dolphin (Lagenorhynchus acutus) and a pygmy sperm whale (Kogia breviceps) stranded along 171 the northeast coast of the USA in 1991 (Frasca et al., 1996). Fusarium spp. are widespread in South 172 America causing diseases in plants and animals (Ortoneda et al., 2004; Guilhermetti et al., 2007). A 173 fungus identified as Trichophyton spp. was seen in conical, ulcerated, 16-36mm nodules on the trunk 174 of an Atlantic T. truncatus kept in captivity in Japan (Hoshina and Sugiura 1956). The role of these 175 pathogens in the aetiology of the cutaneous nodules in S. guianensis should be further explored. If 176 NSD represents indeed an early form of LLD, prevalence of this syndrome would reach 17.4% in S. 177 guianensis from the Paraná estuary.

178

Although more than 100,000 photographs of *S. guianensis* inhabiting the Cananéia estuary were analysed over a period of 10 years, LLD and NSD were never seen in this community. Interestingly, these dolphins were reported to harbour relatively low concentrations of organochlorines (Yogui et al., 2003). On the other hand, prevalence of LLD and possibly related NSD was relatively high (17.4%) in the individuals from the Paraná estuary. A large port, small villages with up to 2,000 inhabitants and an illegal shrimp farm that operated for a short time in 2006-2007 (Santos, pers.

185 observations) likely biologically and chemically contaminated this area. Aquaculture, especially 186 shrimp and salmon farms, in South America is known to heavily use prophylactic antibiotics that 187 may alter the normal skin fauna and create an appropriate environment for fungal invasion (Frasca et 188 al., 1996; Cabello, 2004, 2006). Water ballast from the numerous ships transporting grain could 189 bring alien micro-organisms (Ruiz et al., 2000; Drake et al., 2007) including L. loboi into the Paraná 190 estuary. Interestingly all inshore T. truncatus populations from South America affected by LLD 191 inhabited heavily polluted waters surrounding large ports and cities and, in the case of Guayaquil, 192 also harbouring intense shrimp farming activities (Van Bressem et al., 2007). Environmental changes 193 may favour the dissemination of the L. loboi and promote its introduction in naïve populations and 194 communities.

195

196 **5. CONCLUSIONS**

197 The high prevalence of LLD and NSD in the *S. guiannensis* from the Paraná estuary and their 198 absence in the well-studied community of the Cananéia estuary is striking. These diseases may be 199 indicators of environmental changes. Their aetiology, pathogenesis, epidemiology, evolution and 200 impact on survival of coastal dolphins should be further explored.

N

201

202 6. ACKNOWLEDGEMENTS

Long-term photo-identification studies in the Lagamar estuary have been sponsored by the Cetacean Society International (CSI), the Whale & Dolphin Conservation Society (WDCS), The Humane Society of the United States (HSUS), The Society for Marine Mammalogy (SMM), the Earthwatch Institute (EWI), and the Fundação de Amparo à Pesquisa do Estado de São Paulo (FAPESP, process numbers 01/05128-8, 05/59439-5, 05/54149-9). M. Santos received a fellowship from FAPESP and J. de Faria obtained a fellowship from Agência Nacional do Petróleo (ANP), Financiadora de

Estudos e Projetos (FINEP), Ministério da Ciência e Tecnologia (MCT), Programa de Recursos Humanos da ANP para o setor de petróleo e gás – PRH-ANP/MCT. Logistical support was provided by the Instituto Oceanográfico da Universidade de São Paulo (Cananéia research station) and the Núcleo Pró-Ação de Guaraqueçaba da Pontifícia Universidade Católica do Paraná. Ednilson da Silva and Eduardo Pacífico helped in fieldwork surveys. The work of M-F Van Bressem was funded by the WDCS and CSI. We kindly thank two anonymous reviewers for their constructing comments on the manuscript.

216

217 **7. REFERENCES**

- Agnew, W., Barnes, A.C., 2007 *Streptococcus iniae*: an aquatic pathogen of global veterinary
 significance and a challenging candidate for reliable vaccination. Veterinary Microbiology, 122,
 1-15.
- Bonar, C.J., Wagner, R.A., 2003. A third report of "golf ball disease" in an Amazon River dolphin
 (*Inia geoffrensis*) associated with *Streptococcus iniae*. Journal of Zoo and Wildlife Medicine, 34,
 223 296-301.
- Cabello, F.C., 2004. Antibioticos y acuicultura en Chile: consecuencias para la salud humana y
 animal. Revista de Medicina de Chile, 132, 1001-1006.
- Cabello, F.C., 2006. Heavy use of prophylactic antibiotics in aquaculture: a growing problem for
 human and animal health and for the environment. Environmental Microbiology, 8, 1137-1144.
- Caldwell, D.K., Caldwell, M.C., Woodard, J.C., Ajello, L., Kaplan, W., McLure, H.M., 1975.
 Lobomycosis as a disease of the Atlantic bottle-nosed dolphin (*Tursiops truncatus* Montagu, 1821). American Journal of Tropical Medicine 24, 105-114.
- da Silva, V.M.F., Martin, A.R. and Mikesh, E. 2008. Skin disease and lesions of the boto Inia
- *geoffrensis* in the Central Amazon. Paper SC/60/DW11 presented to the IWC Scientific
 Committee, May 2008 (unpublished).
- De Vries, G.A., Laarman, J.J., 1973. A case of lobo's diseases in the dolphin *Sotalia guianensis*.
 Aquatic Mammals 1, 26-33.
- Drake, L., Doblin, M.A, Dobbs, F.C., 2007, Potential microbial bioinvasions via ships' ballast
 water, sediment, and biofilm. Marine Pollution Bulletin, 55, 333–341
- 238 Ferreira, J.R., Prado Filho, L.G., Castro, L.A.B., 1980. Alguns dados sobre a poluição por pesticidas
- clorados na região lagunar estuarina de Cananéia. Boletim do Instituto de Pesca, 7, 103-109.

- 240 Frasca, S. Jr., Dunn, J.L., Cooke J.C., Buck J.D., 1996. Mycotic dermatitis in an Atlantic white-sided
- 241 dolphin, a pygmy sperm whale, and two harbor seals. Journal of the American Veterinary
 242 Medicine Association, 208,727-729.
- Guilhermetti, E., Takahachi, G., Shinobu, C.S., Svidzinski, T.I., 2007. *Fusarium* spp. as agents of
 onychomycosis in immunocompetent hosts. International Journal of Dermatology, 46, 822-6.
- 245 Honda, K., Horner, K., Raugi, G.J., 2007. Lobomycosis. In: Fivenson, D.P., Butler, D.F., Callen, J.P.,
- Quirk, C., Elston, D.M. (Eds) e-Medicine World Medical Library online:
 http://www.emedicine.com/derm/topic832.htm
- Hoshina, T., Sigiura, Y., 1956. On a skin disease and nematode parasite of a dolphin *Tursiops truncatus* (Montagu, 1821). Scientific Whale Research Institute (Tokyo) 11, 133-137.
- Mann, J., Smuts, B.B., 1999. Behavioral development of wild bottlenose dolphin newborns.
 Behaviour, 136, 529-566.
- Mann, J., Connor, R.C., Barre, L.M., Heithaus, M.R., 2000. Female reproductive success in
 bottlenose dolphins (*Tursiops* sp.): life history, habitat, provisioning, and group-size effects.
 Behavioral Ecology, 11, 210-219
- 255 Mattos, M.A.C., 2002. Resíduos de pesticidas organoclorados e bifenilos policlorados em sedimentos
- e algas de Santos e Cananéia, SP, Brasil. Ph. D. Thesis. Instituto Oceanográfico da Universidade
 de São Paulo, São Paulo, Brazil. 201pp.
- Migaki, G., Valerio, M.G., Irvine, B.A., Graner, F.M., 1971. Lobo's disease in an Atlantic bottle nosed dolphin. Journal of the American Veterinary Medicine Association, 159, 578-582.
- 260 Moreno, I.G., Ott, P.H., Tavares, M., Oliveira, L.R., Borba, M.R., Driemeier, D., Nakashima, S.B.,
- 261 Heinzelmann, L.S., Siciliano, S. and Van Bressem, M-F. 2008. Mycotic dermatitis in common
- bottlenose dolphins (Tursiops truncatus) from southern Brazil, with a confirmed record of

- lobomycosis disease. Paper SC/60/DW1 presented to the IWC Scientific Committee, May 2008
 (unpublished).
- Murdoch, M.E., Reif, J.S., Mazzoil, M., McCulloch, S.D., Fair, P.A., Bossart, G.D., 2008.
 Lobomycosis in Bottlenose Dolphins (*Tursiops truncatus*) from the Indian River Lagoon,
 Florida: Estimation of Prevalence, Temporal Trends, and Spatial Distribution. EcoHealth DOI: 10.1007/s10393-008-0187-8.
- Ortoneda, M., Guarro, J., Madrid, M.P., Caracuel, Z., Roncero, I.G., Mayayo, E., Di Pietro, A., 2004.
 Fusarium oxysporum as a multihost model for the genetic dissection of fungal virulence in plants
 and mammals. Infection and Immunity, 72, 1760–1766.

272

Lobomycosis in Atlantic bottlenose dolphins from the Indian River Lagoon, Florida. Journal of
the American Veterinary Medicine Association, 228, 104-108.

Reif, J.S., Mazzoil, M.S., McCullogh, S.D., Varela, R., Goldstein, J.D., Fair, P., Bossart, G.D., 2006.

- Reif, J.S., Peden-Adams, M. M., Romano, T.A., Rice, C.D., Fair, P.A., Bossart, G.D., 2008. Immune
 dysfunction in Atlantic bottlenose dolphins (*Tursiops truncatus*) with lobomycosis. Medical
 Mycology, DOI: 10.1080/13693780802178493
- Ross, P.S., 2002. The role of immunotoxic environmental contaminants in facilitating the emergence
 of infectious diseases in marine mammals. Human and Ecological Risk Assessment, 8, 277280 292.
- Ross, P.S., De Swart, R.L., Van Loveren, H., Osterhaus, A.D.M.E., Vos, J.G., 1996. The
 immunotoxicity of environmental contaminants to marine wildlife: a review. Annual Review
 of Fish Diseases, 6, 151-165.
- Ruiz, G.M., Rawlings, T.K., Dobbs, F.C., Drake, L.A., Mullady, T., Huq, A., Colwell, R.R., 2000.
 Global spread of microorganisms by ships. Nature, 408, 49–50.

286	Santos, M.C. de O., Rosso, S., 2007. Ecological aspects of marine tucuxi dolphins (Sotalia
287	guianensis) based on group size and composition in the Cananéia estuary, southeastern Brazil.
288	The Latin American Journal of Aquatic Mammals, 6(1), 71-82.

- Santos, M.C. de O. and Rosso, S. 2008 Social organization of marine tucuxi dolphins, *Sotalia guianensis*, in the Cananéia estuary, southeastern Brazil. Journal of Mammalogy, 88(2), 347-355.
- 291 Santos, M.C. de O., Rosso, S., Siciliano, S., Zerbini, A., Zampirolli, E., Vicente, A.F., Alvarenga,
- F., 2000. Behavioral observations of the marine tucuxi dolphin (*Sotalia fluviatilis*) in São Paulo
 estuarine waters, Southeastern Brazil. Aquatic Mammals, 26, 260-267.
- 294 Santos, M.C. de O., Acuña, L.B., Rosso, S., 2001. Insights on site fidelity and calving intervals of the
- 295 marine tucuxi dolphin (*Sotalia fluviatilis*) in southeastern Brazil. Journal of the Marine
 296 Biological Association, U.K (London), 81,1049-1052.
- Santos, M.C. de O., Rosso, S., Santos, R.A., Lucato, S.H.B., Bassoi, M., 2002. Insights on small
 cetacean feeding habits in southeastern Brazil. Aquatic Mammals, 24, 35-48.
- Santos, M.C. de O., Rosso, S., Ramos, R.M.A., 2003. Age estimation of marine tucuxi dolphins
 (*Sotalia fluviatilis*) in south-eastern Brazil. Journal of the Marine Biological Association, UK
 (London), 83, 233-236.
- Schaeffer-Novelli, Y., Mesquita, H.S.L., Cintrón-Molero, G., 1990. The Cananéia lagoon estuarine
 system, São Paulo, Brazil. Estuaries, 13, 193-203.
- Simões-Lopes, P.C., Paula, G.S., Xavier, F.M., Scaramelo, A.C., 1993. First case of lobomycosis in
 a bottlenose dolphin on Southern Brazil. Marine Mammal Science, 9, 329 331.
- Taborda, P.R., Taborda, V.A., McGinnins, M.R., 1999. *Lacazia loboi* gen. Nov., comb., the etiologic
 agent of Lobomycosis. Journal of Clinical Microbiology, 37, 2031-2033.
- 308 Tommasi, L.R., 1985 Projeto Valo Grande. Boletim do Instituto Oceanográfico, S. Paulo 3: 27-31.

- 309 Van Bressem, M.-F., Kastelein, R.A., Flamant, P., Orth, G., 1999. Cutaneous papillomavirus
 310 infection in a harbour porpoise (*Phocoena phocoena*) from the North Sea. Veterinary Record,
 311 144, 592-593.
- 312 Van Bressem, M.-F., Van Waerebeek, K., Reyes, J.C., Félix, F., Echegaray, M., Siciliano, S., Di
- Beneditto, A.P., Flach, L., Viddi, F., Avila, I.C., Herrera, J.C., Tobón, I.C., Bolaños, J., Moreno,
- I.B., Ott, P.H., Sanino, G.P., Castineira, E., Montes, D., Crespo, E., Flores, PAC, Haase, B.,
- 315 Mendonça de Souza, S.M.F., Laeta, M. and Fragoso, A.B., 2007. A preliminary overview of skin
- 316 and skeletal diseases and traumata in small cetaceans from South American waters. Latin Journal
- of Aquatic Mammals 6, 7-42.
- 318 Wiczorek, A., 2006. Mapeamento de sensibilidade a derramamentos de petróleo do Parque Estadual
- da Ilha do Cardoso- PEIC e áreas do entorno. Dissertação M. Sc, Dissertation. Universidade
 Estadual Paulista. Rio Claro. 157p.
- Würsig, B., Würsig, M., 1977. The photographic determination of group size, composition, and
 stability of coastal porpoises (*Tursiops truncatus*). Science 198, 755-756.
- Würsig, B., Jefferson, R.A, 1990. Methods of photo-identification for small cetaceans. Report of the
 International Whaling Commission (Special Issue 12), 42–43.
- Yogui, G.T., Santos, M.C. de O., Montone, R.C., 2003. Chlorinated pesticides and polychlorinated
 biphenyls in marine tucuxi dolphins (*Sotalia fluviatilis*) from the Cananéia estuary, southeastern
 Brazil. Science of the Total Environment, 312, 67-78.
- 328

329 8. FIGURE CAPTIONS

- 330 Figure 1. Map of the Lagamar estuary, Brazil, including the Cananéia and Paraná estuaries
- 331 Figure 2a. Extensive lobomycosis-like disease in adult female *S guianensis* 'J'
- 332 Figure 2b. Localised lobomycosis-like disease in calf S. guianensis 'G'.

333 Figure 3a. Ulcerated nodules on the back of adult S. guianensis 'C'.

 \langle

Coli

334 Figure 3b. Reddish nodule on tailstock and lesions associated with cutaneous traumas on the back of

90

/

MANU

- 335 adult S. guianensis 'M'.
- 336 Figure 4. Nodules evoking the beginning of LLD on the back of adult S. guianensis 'O'.
- 337
- **9. TABLE 1** 338
- 339
- 340
- 341 **10. FIGURES**
- 342
- 343

Table 1. Details of Guiana dophins (Sotalia guianensis) from Guaraqueçaba and adjacent areas affected by lobomycosis-like disease (LLD) and nodular skin disease (NSD)

Dolphin	Sex	Age class	Date	NSD	LLD	Nber	Severit	y Description
J	female	adult	8 Aug 07	No	Yes	several	4	dark gray and brownish, at times ulcerated, small to large nodules forming plaques on flanks and back.
L	indet	adult	8 Feb 07	No	Yes	several	4	extensive, small to large, nodular lesions forming plaques on dorsal fin, back and tailstock.
G	indet	calf	8 Jul 06	No	Yes	3	2	two whitish, small to medium, verrucous lesions on back behind dorsal and one on dorsal fin.
V	indet	adult	2 Aug 07	No	Yes	2	2	small to medium lesions on the back, apparently associated with a skin trauma.
А	indet	adult	30 Jul 06	Yes	No	5	3	in relief small to large lesions on dorsal fin and left flank.
В	female	adult	30 Jul 06	Yes	No	2	2	small to medium nodules on back and left flank.
С	indet	adult	8 Jul 06	Yes	No	3	2	ulcerated, medium-sized nodules on the back below dorsal.
D	indet	adult	8 Jul 06	Yes	No	3	2	small to large, grouped nodules on left flank.
Е	indet	adult	8 Jul 06	Yes	No	2	2	a small nodule on the back and a medium on tailstock.
F	female	adult	8 Jul 06	Yes	No	1	1	medium-size, ulcerated nodule on left flank.
Н	indet	calf	8 Aug 07	Yes	No	1	1	heart shaped, medium, reddish nodule on the back before dorsal fin.
М	indet	adult	8 Feb 07	Yes	No	1-3	2	one medium-size reddish nodule on tail stock, two in relief lesions associated with skin traumas on left flank.
Ν	indet	adult	8 Jan 07	Yes	No	~ 7	2	small to medium nodules associated with scars and evoking the beginning of LLD on the back behind dorsal fin
0	indet	adult	31 Jul 06	Yes	No	5	2	medium, whitish nodules evoking the beginning of LLD on the back behind dorsal fin.
Р	indet	adult	8 Aug 07	Yes	No	1	1	reddish, medium-size nodule on right flank.
Q	indet	adult	8 Aug 07	Yes	No	5	2	medium-size, whitish nodules on the left flank and back behind dorsal fin.
R	female	adult	8 Aug 07	Yes	No	1	1	medium-size nodule on the back behind head.
S	indet	adult	2 Aug 07	Yes	No	1	1	small nodule on the back behind dorsal.

Specimens are ordered by disease and code. Abbreviations are: indet= indeterminate, nber= number.

Figure 1

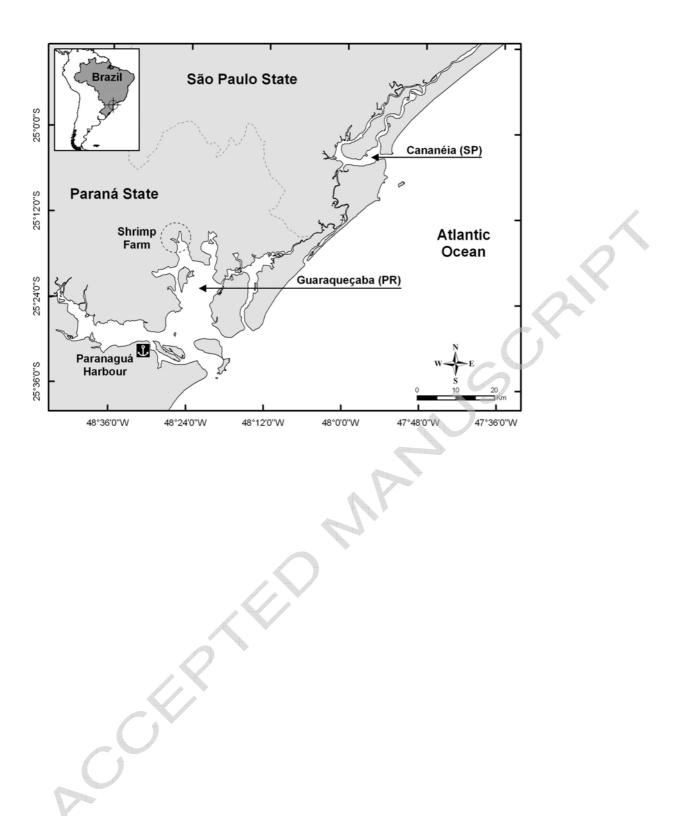



ACCEPTER MANUSCHIP



According to the second



Acceleration





Accepting