

Acquired haemophilia in a patient with discoid lupus

Iris Appelmann, Christoph Biermann, Inken Hartig, Wolfgang E. Berdel, Rolf Mesters

▶ To cite this version:

Iris Appelmann, Christoph Biermann, Inken Hartig, Wolfgang E. Berdel, Rolf Mesters. Acquired haemophilia in a patient with discoid lupus. Annals of Hematology, 2010, 90 (1), pp.119-120. 10.1007/s00277-010-0972-7. hal-00554987

HAL Id: hal-00554987

https://hal.science/hal-00554987

Submitted on 12 Jan 2011

HAL is a multi-disciplinary open access archive for the deposit and dissemination of scientific research documents, whether they are published or not. The documents may come from teaching and research institutions in France or abroad, or from public or private research centers.

L'archive ouverte pluridisciplinaire **HAL**, est destinée au dépôt et à la diffusion de documents scientifiques de niveau recherche, publiés ou non, émanant des établissements d'enseignement et de recherche français ou étrangers, des laboratoires publics ou privés.

Editorial Manager(tm) for Annals of Hematology Manuscript Draft

Manuscript Number: AOHE-D-09-00519R1

Title: Acquired Haemophilia in a patient with discoid lupus

Article Type: Letter to the Editor

Keywords: acquired hemophilia, discoid lupus, FVIII inhibitor

Corresponding Author: Dr. Iris Appelmann, M.D.

Corresponding Author's Institution: Medizinische Klinik A

First Author: Iris Appelmann, MD

Order of Authors: Iris Appelmann, MD; Christoph Biermann, MD; Inken Hartig, MD; Wolfgang E Berdel,

MD; Rolf Mesters, MD

Abstract: Acquired haemophilia A is a severe bleeding disorder caused by formation of autoantibodies against coagulation factor (F) VIII leading to important morbidity and mortality if not diagnosed early in the course of the disease. In a proportion of patients this condition is associated with underlying diseases such as malignancy or autoimmune disorders. Here, we report a 45-year old male patient with non-systemic chronic discoid lupus erythematodes who presented with spontaneous severe soft tissue haemorrhage in his leftl ower limb (compartment syndrome) due to autoantibody formation against factor VIII. The patient underwent emergency surgery after recombinant FVIIa administration followed by an immunosuppressive regimen consisting of prednisolone, cyclophosphamide and immunoadsorption. By these measures the bleeding was stopped, the FVIII activity gradually increased and the patient could be discharged from the hospital without signs of recurrent haemorrhage and no neurologic sequelae. One year after the diagnosis the patient is still in complete remission.

Response to Reviewers: Dear reviewers,

Thank you very much for your helpful comments.

According to your suggestion the introduction was shortened (1). The case description now contains more detailed information, especially concerning laboratory values and an illustration of aPTT and factor VIII activity is now included (2). Furthermore, the applied therapy is now described in more detail with cumulative dose (5). Immunoadsorption is more thoroughly described as well as the local outcome and the possible side effects of immunosuppressive therapy (6,7,8). Page numbers have been included (3). The importance of immediate hemostatic therapy rather than surgery is delineated as well as the association of lupus and aquired haemophilia (9, 10).

Acquired Haemophilia in a patient with discoid lupus

Appelmann I*, Biermann C, Hartig I, Berdel W, Mesters R

University Hospital of Muenster Department of Medicine Haematology and Oncology Albert-Schweitzer-Strasse 33 48129 Muenster Germany

Tel: +49-251-8347587 Fax: +49-251-8347588

*Corresponding author: Iris.Appelmann@ukmuenster.de

Keywords: acquired haemophilia, discoid lupus, factor VIII inhibitor

Abstract: Acquired haemophilia A is a severe bleeding disorder caused by formation of autoantibodies against coagulation factor (F) VIII leading to important morbidity and mortality if not diagnosed early in the course of the disease. In a proportion of patients this condition is associated with underlying diseases such as malignancy or autoimmune disorders. Here, we report a 45-year old male patient with non-systemic chronic discoid lupus erythematodes who presented with spontaneous severe soft tissue haemorrhage in his left lower limb (compartment syndrome) due to autoantibody formation against factor VIII. The patient underwent emergency surgery after recombinant FVIIa administration followed by an consisting immunosuppressive regimen of prednisolone, cyclophosphamide immunoadsorption. By these measures the bleeding was stopped, the FVIII activity gradually increased and the patient could be discharged from the hospital without signs of recurrent haemorrhage and no neurologic sequelae. Two years after the diagnosis the patient is still in complete remission.

Acquired Haemophilia in a patient with discoid lupus

Summary

Acquired haemophilia A is a severe bleeding disorder caused by formation of autoantibodies against coagulation factor (F) VIII leading to important morbidity and mortality if not diagnosed early in the course of the disease. In a proportion of patients this condition is associated with underlying diseases such as malignancy or autoimmune disorders. Here, we report a 45-year old male patient with non-systemic chronic discoid lupus erythematodes who presented with spontaneous severe soft tissue haemorrhage in his left lower limb (compartment syndrome) due to autoantibody formation against factor VIII. The patient underwent emergency surgery after recombinant FVIIa administration followed by an immunosuppressive regimen consisting of prednisolone, cyclophosphamide immunoadsorption. By these measures the bleeding was stopped, the FVIII activity gradually increased and the patient could be discharged from the hospital without signs of recurrent haemorrhage and no neurologic sequelae. Two years after the diagnosis the patient is still in complete remission.

Introduction

Acquired haemophilia A is a rare but potentially life-threatening bleeding disorder caused by autoantibodies against the coagulation factor (F) VIII (FVIII inhibitor) which is in some cases associated with autoimmune diseases, solid tumors, haemotologic malignancies or can occur in the post-partum period. For further information concerning the pathophysiology of acquired haemophilia please refer to [1].

Mortality is rather high in newly diagnosed acquired haemophilia ranging from 8 to 22 % in different studies [2-5]. A major cause of significant mortality and morbidity is the frequent confusion with other life-threatening conditions such as disseminated intravascular coagulation (DIC), thus often leading to uncontrolled bleeding prior to correct diagnosis of the disease.

Effective treatment involves not only the initial treatment of acute haemorrhage with factor VIII concentrates, a factor-VIII-bypassing-agent such as recombinant FVIIa or activated prothrombin complex concentrate but also the eradication of the inhibitor by

immunosuppression, plasmapheresis or immunoadsorption or a combination of these modalities [1, 5, 6].

Case Report

A 45-year old man with known and untreated chronic discoid lupus erythematodes presented to a district hospital with rapidly worsening pain in his left lower limb without any traumatic event. A soft tissue haemorrhage (compartment syndrome) was diagnosed by clinical examination and ultrasound. Neither the patient's history nor his family history gave evidence for bleeding disorders. Laboratory findings revealed an isolated prolonged activated partial thromboplastin time (aPTT) with a normal prothrombin time (PT), a normal platelet count and a reduced haemoglobin level. After repeated, unsuccessful surgical treatment and recurrence of the severe tissue haematoma the patient was referred to the University Hospital of Muenster. The coagulation work-up revealed a tremendously reduced level of FVIII activity (<1%), which did not normalize in mixing assay. The FVIII inhibitor titer was 6 Bethesda Units per mL (BU/mL) initially. All other levels of coagulation factors were within the normal range. Computed tomography of thorax and abdomen did not give any evidence for an underlying malignancy. Furthermore, a systemic autoimmune disease could be excluded by further laboratory tests such as anti-ds-DNA, ANA and ANCA.

Immediate administration of high-dose rFVIIa (Novoseven®, 130 µg per kilogram bodyweight, 960 kIE abs.) was followed by emergency surgery and subsequent immunoadsorption with a protein A column in order to rapidly reduce the inhibitor level. Besides immunoadsorption the immunosuppressive regimen consisted of prednisolone (100 mg daily) and cyclophosphamide (100 mg daily). The anticoalugant regime during immunoadsorption consisted of heparin (2000 I.E. per hour) and ACDA. The repeated infusion of rFVIIa (Novoseven®, 50 µg per kilogram bodyweight, [360 kIE]) initially six times per day for three days, then three times per day for four days) controlled bleeding. The cumulative dose of rFVIIa given was 16600 kIE or 2,3 mg per kg bodyweight. Immunoadsorption was performed daily for a total of five days and rVIIa was given for seven days with gradually prolonging the time interval. Under this regimen the FVIII inhibitor titer declined to 1,5 BU so that haemostatic treatment was switched from rFVIIa to rFVIII (Advate®, 1000 IE three times daily) thus achieving sufficient factor VIII plasma levels (FVIII activity 1 hour after administration). The course of aPTT and FVIII are shown in Figure 1.

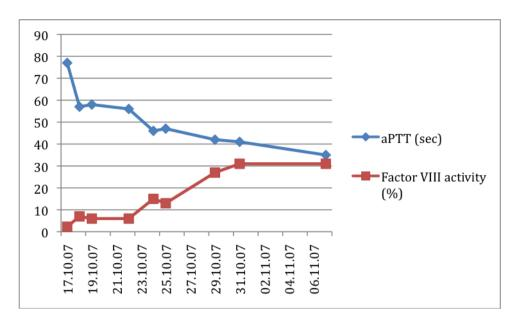

Figure 1: FVIII activity and aPTT after referral to the University Hospital of Muenster

After three weeks the patient was discharged from the University Hospital without signs of recurrent haemorrhage or neurologic sequelae and with a stable haemoglobin value and was followed up in our outpatient facility. The immunosuppression was continuously tapered within a period of three months and the spontaneous FVIII residual activity rose to 57 % three weeks after initiation of treatment. Two years after this episode the patient is still in complete remission (FVIII residual activity 119 %).

Discussion:

Early diagnosis and treatment of acquired haemophilia is essential for the reduction of morbidity and mortality. Although acquired haemophilia is a very rare condition, it should be suspected if an adult patient presents with severe spontaneous haemorrhage combined with an isolated prolonged aPTT that does not normalize in mixing studies. Subsequently, acquired haemophilia is confirmed by severely reduced or even undetectable levels of FVIII clotting activity with normal activity of the other coagulation factors of the intrinsic pathway (FIX, XI and XII). Mixing studies and measurements of the inhibitor titer are required for appropriate therapeutic management. Therefore it is mandatory to refer such patients to specialized centres with the laboratory and clinical expertise in haemostasis. In the case described above, however, referral to a specialized centre took place as late as thirteen days after admission without adequate diagnosis and treatment. This fact demonstrates the importance of continuous medical education on the cardinal symptoms of this serious disease in order to increase the level of suspicion.

 Since various studies have described solid or haematologic malignancy or autoimmune disease as underlying condition in up to 60% of the cases, these concomitant diseases should be looked for [7-10]. In our case, malignancy was excluded with sufficient probability. It is unclear whether the known and untreated chronic discoid lupus erythematodes is a predisposing factor for the development of acquired haemophilia A. Since rare cases of underlying non-systemic cutaneous diseases have been described in the literature [1, 2], we assume that the discoid lupus in our patient might well be a predisposing disease.

By administration of high doses of rFVIIa rapid haemostasis was achieved. Because of the severe bleeding complications threatening his limb function we decided on a multimodal immunosuppression regimen consisting of steroids, cyclophosphamide and immunoadsorption in order to decrease the inhibitor titer rapidly. This combined aggressive strategy turned out to be successful in terms of reducing the inhibitor titer. This even allowed us very early in the post-surgical period to switch from a FVIII bypassing agent such as rFVIIa to FVIII replacement therapy. After tapering the dose of steroids and continuing cyclophosphamide the patient's FVIII levels finally rose to 57 % three weeks after initiating treatment. Thus, this combined treatment approach is suggested when rapid decrease in inhibitor titers is desired.

- 1. Ma, A.D. and D. Carrizosa, *Acquired factor VIII inhibitors: pathophysiology and treatment.* Hematology Am Soc Hematol Educ Program, 2006: p. 432-7.
- 2. Collins, P.W., et al., Acquired hemophilia A in the United Kingdom: a 2-year national surveillance study by the United Kingdom Haemophilia Centre Doctors' Organisation. Blood, 2007. **109**(5): p. 1870-7.
- 3. Franchini, M., et al., *Acquired hemophilia A: a concise review*. Am J Hematol, 2005. **80**(1): p. 55-63.
- 4. Green, D. and K. Lechner, *A survey of 215 non-hemophilic patients with inhibitors to Factor VIII.* Thromb Haemost, 1981. **45**(3): p. 200-3.
- 5. Hay, C.R., et al., *The diagnosis and management of factor VIII and IX inhibitors: a guideline from the United Kingdom Haemophilia Centre Doctors Organisation.* Br J Haematol, 2006. **133**(6): p. 591-605.
- 6. Collins, P.W., *Treatment of acquired hemophilia A.* J Thromb Haemost, 2007. **5**(5): p. 893-900.
- 7. Hultin, M.B., *Acquired inhibitors in malignant and nonmalignant disease states.* Am J Med, 1991. **91**(5A): p. 9S-13S.
- 8. Kreuter, M., et al., *Acquired haemophilia in a patient with gram-negative urosepsis and bladder cancer.* Haemophilia, 2005. **11**(2): p. 181-5.
- 9. Sallah, S. and J.Y. Wan, *Inhibitors against factor VIII in patients with cancer. Analysis of 41 patients.* Cancer, 2001. **91**(6): p. 1067-74.
- 10. Sohngen, D., et al., *Acquired factor VIII inhibitors in nonhemophilic patients*. Ann Hematol, 1997. **74**(2): p. 89-93.

*Conflict of interest

Click here to download Conflict of interest: Conflict_of_interest_disclosure.doc