

A novel Sarcocystis-associated encephalitis and myositis in racing pigeons (Columba livia f. dom.)

Philipp Olias, Achim D. Gruber, Alfred Heydorn, Andrea Kohls, Heinz

Mehlhorn, Hafez Mohamed Hafez, Michael Lierz

▶ To cite this version:

Philipp Olias, Achim D. Gruber, Alfred Heydorn, Andrea Kohls, Heinz Mehlhorn, et al.. A novel Sarcocystis-associated encephalitis and myositis in racing pigeons (Columba livia f. dom.). Avian Pathology, 2009, 38 (02), pp.121-128. 10.1080/03079450902737847. hal-00540149

HAL Id: hal-00540149 https://hal.science/hal-00540149

Submitted on 26 Nov 2010

HAL is a multi-disciplinary open access archive for the deposit and dissemination of scientific research documents, whether they are published or not. The documents may come from teaching and research institutions in France or abroad, or from public or private research centers.

L'archive ouverte pluridisciplinaire **HAL**, est destinée au dépôt et à la diffusion de documents scientifiques de niveau recherche, publiés ou non, émanant des établissements d'enseignement et de recherche français ou étrangers, des laboratoires publics ou privés.



A novel Sarcocystis-associated encephalitis and myositis in racing pigeons (Columba livia f. dom.)

Journal:	Avian Pathology
Manuscript ID:	CAVP-2008-0148.R1
Manuscript Type:	Original Research Paper
Date Submitted by the Author:	09-Dec-2008
Complete List of Authors:	Olias, Philipp; Free University of Berlin, Department of Veterinary Pathology Gruber, Achim; Free University of Berlin, Department of Veterinary Pathology Heydorn, Alfred; Free University of Berlin, Department of Veterinary Parasitology Kohls, Andrea; Free University of Berlin, Institute for Poultry Diseases Mehlhorn, Heinz; University of Duesseldorf, Department of Zoomorphology Hafez, Hafez; Institute of Poultry Diseases, Free University of Berlin, Koserstr. 21, 14195 Berlin; Germany., Poultry Diseases Lierz, Michael; Free University of Berlin, Institute for Poultry Diseases
Keywords:	protozoa, 28S rRNA, molecular biology, ITS-1

SCHOLARONE[™] Manuscripts

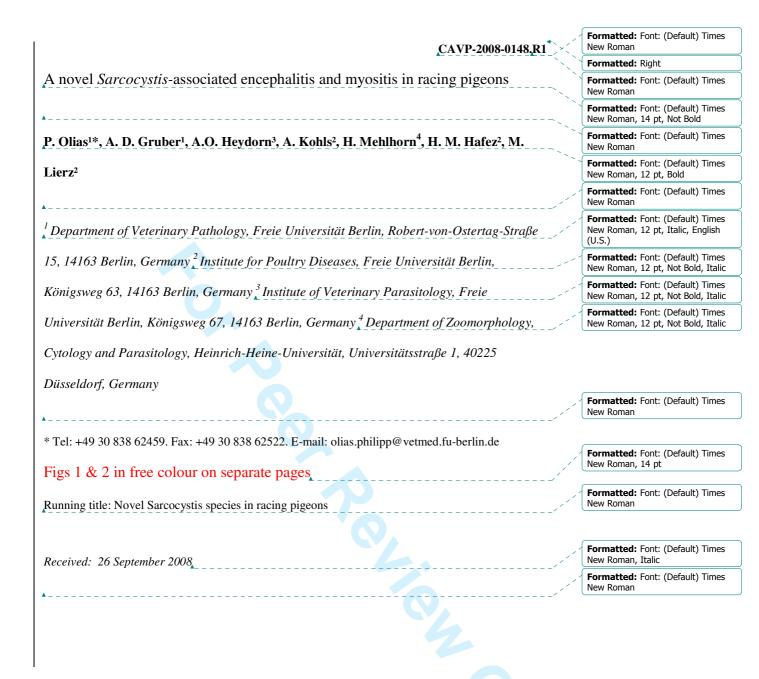

Abstract

Formatted: Font: (Default) Times New Roman

Sarcosporidian cysts in the skeletal muscle of domestic pigeons (Columba livia f. domestica) have previously been attributed to infection with Sarcocystis falcatula, which is shed in the faeces of the opossum (Didelphis virginiana). Here, we describe fatal spontaneous encephalitis and myositis associated with Sarcocystis infections in three flocks of racing pigeons with 47 of 244 animals affected. The clinical course was characterized by depression, mild diarrhoea, torticollis, opisthotonus, paralysis and trembling. Histopathological examination of 13 pigeons revealed generalized severe granulomatous and necrotizing meningoencephalitis and myositis with sarcosporidian cysts. Light and transmission electron microscopy identified cysts in heart and skeletal muscle of 1 to 2 mm in length and 20 to 50 µm in width. These were subdivided into small chambers by fine septae and filled with lancet-shaped cystozoites $(7.5 \times 1.5 \,\mu\text{m})$ and dividing metrocytes, which is characteristic for Sarcocystis. The cysts had smooth walls and were devoid of protrusions typical of Sarcocystis falcatula. PCR-amplification and sequencing of the internal transcribed spacer region (ITS-1) and the complete 28S rRNA identified a novel Sarcocystis species with only 49% ITS-1 nucleotide sequence similarity with Sarcocystis falcatula. A phylogenetic comparison of the 28S rRNA revealed close sequence homologies with Frenkelia microti, Frenkelia glareoli and Sarcocystis neurona. The clinical, histopathological, electron microscopical and genetic data are unlike any previously described protozoan infections in pigeons, suggesting a novel, severe disease due to an as yet undescribed Sarcocystis species.

Introduction

Formatted: Font: (Default) Times New Roman

Sarcocystis organisms are apicomplexan parasites with a two-host life cycle between herbivores or omnivorous as intermediate hosts and carnivores as definitive hosts. Intermediate hosts (prey) become infected through the ingestion of sporocysts released in the faeces of definitive hosts (predators). After schizogony in various organs in the intermediate host, the final stage consists of mature cysts containing cystozoites, mostly located in striated muscle. Definitive hosts become infected through ingestion of tissue cysts, whereby cystozoites enter directly into gamogony in the intestinal wall, where they develop into sporulated oocysts of the *Isospora* type (Mehlhorn & Heydorn, 1978). Although to date more than 189 species of Sarcocystis have been identified, little is known of the incidence and life cycle of Sarcocystis parasites in birds (Odening, 1998). Among the few species that have been characterized is Sarcocystis horvathi, which cycles between chicken (Gallus gallus) as intermediate host and the dog (Canis lupus) as definitive host (Wenzel et al., 1982). Sarcocystis wenzeli uses the same hosts, but with cats (Felis catis) as alternative definitive host (Wenzel et al., 1982). The Sarcocystis rileyi life cycle includes ducks (Anatidae) and skunks (Mephitis mephitis; Riley, 1931; Cawthorn et al., 1981). Sarcocystis falcatula uses miscellaneous avian species as intermediate hosts and the North American opossum (Didelphis virginiana) as definitive host (Box & Duszynski, 1978; Box et al., 1984). The brown headed cowbird (Moluthrus ater) has recently been identified as intermediate host of Sarcocystis neurona (Mansfield et al., 2008), the definitive host of which is the opossum (Didelphis virginiana and D. albiventris) [Dubey et al., 2001a].

Few cases of sarcocystosis have been reported in pigeons since their first mention in the literature (Dylko, 1962). Barrows & Hayes (1977) detected sarcosporidian cysts in the striated muscle of 32 and in the cardiac muscle of 6 out of 255 mourning doves (*Zenaida macroura;*) [12.5 % and 2.3 %, respectively] with no evidence of clinical or pathological consequences. A second epidemiological study found asymptomatic *Sarcocystis* infections in the pectoral muscle of mourning doves (*Zenaida macroura;* prevalence of 8.9 %) and white-winged doves (*Zenaida asiatica;* prevalence of 10.4 %) in Florida (Conti & Forrester, 1981). Kaiser & Markus (1983) detected sarcosporidian cysts in 3 out of

70 laughing doves (*Streptopelia senegalensis*) in South Africa. In Victoria crowned pigeons (*Goura victoria*) three cases of spontaneous acute fatal pneumonia due to a *Sarcocystis falcatula*-like protozoan species have been described (Suedmeyer *et al.* 2001). In experimental infection studies reported so far, domestic pigeons (*Columba livia f. domestica*) developed *Sarcocystis falcatula* cysts only in the skeletal muscle without evidence of clinically relevant muscle damage or brain lesions (Box & Smith, 1982, Box *et al.*, 1984; Smith *et al.*, 1990). Clinical signs have not been reported in any of these studies.

In the present investigation, we describe the clinical, histopathological, electron microscopic and genetic findings of 13 domestic pigeons from three different flocks of racing pigeons infected with an as yet undescribed *Sarcocystis* species.

Formatted: Font: (Default) Times New Roman

Materials and Methods

Case history. Between 2006 and 2008, 47 racing pigeons from three different flocks with a total of 244 pigeons in Berlin, Germany, showed clinical signs of apathy, weakness, depression, mild diarrhoea, torticollis, opisthotonus, muscle tremor, paralysis and trembling. All 47 pigeons were humanely killed. The severity of the clinical signs varied between individuals (Table 1). The pigeons from the different flocks had no known contact with Each other.

Pathological and histological examination. A complete necropsy was performed on 13 racing pigeons with neurological signs. Tissue samples from lung, heart, liver, spleen, kidneys, intestine, brain and skeletal muscle (pectoral, gastrocnemius, neck muscles) were fixed in 4% phosphatebuffered formalin or 3% glutaraldehyde. Unfixed tissue samples were immediately snap frozen at -80°C. Formalin-fixed tissues were routinely embedded in paraffin and sections 4 μm thick were stained with Haematoxylin and Eosin (H&E). In addition samples from the pectoral muscle of 15

healthy pigeons from 5 neighbouring, unaffected flocks were similarly processed for histological examination.

Bacterial examination. Samples of heart blood, lung and liver were cultured on Columbia agar with 5% bovine blood and Water-blue metachrome-yellow lactose agar (Gassner Agar). Plates were incubated at 37°C for 24 to 48h under aerobic conditions. For *Salmonella* diagnosis, standard microbiological enrichment techniques were used. For pre-enrichment, samples from liver and intestine were incubated in peptone water at 37°C for 24h. For enrichment, sample material was transferred to *Salmonella*-selective Rappaport-Vassiliadis-medium and incubated for 48h at 41°C. After enrichment, the samples were streaked on Rambach Agar plates and incubated at 37°C for 24h.

Virus isolation. Pooled organ samples from lung, brain, kidney, spleen and intestine were inoculated into the allantoic cavity of 11-day-old embryonating SPF chicken eggs. The eggs were incubated at 37°C for 6 days with subsequent testing of the allantoic fluid for haemagglutinating activity. Allantoic fluids with negative results were re-inoculated into another batch of eggs. Samples were considered negative if the second egg passage also revealed no haemagglutinating activity.

Electron microscopy. The tissue samples were collected from different organs of the affected pigeons and fixed with 5% glutaraldehyde in 0.1M sodium cacodylate buffer (pH 7.2) at 4°C, then further processed, embedded, and prepared for light and electron microscopy using standard laboratory methods described elsewhere (Mielewczik *et al.*, 2008). For light microscopy, semi-thin sections were stained with methylene blue and studied with an Olympus photomicroscope, while the electron micrographs were taken using Zeiss electron microscopes (EM-9-S, EM 902 A).

Sequence analysis. To confirm the presence of protozoal DNA in the tissues of affected pigeons, six overlapping fragments of the 28S rRNA of *Sarcocystis* species were selected for PCR amplification (Table 2; Mugridge *et al.*, 1999). Sequences from the ITS-region were amplified using primers ITS-5

and ITS-2 as described previously (White et al., 1990). Briefly, 25 mg of pectoral muscle of each animal was minced into small pieces and total DNA was extracted using overnight proteinase K digestion at 56°C and affinity column separation following the instructions of the supplier (QIamp®DNA Mini Kit, Quiagen, Hilden, Germany). PCR reactions were carried out using GoTaq® Flexi DNA Polymerase (Promega, Madison, USA) according to the manufacturers instructions. The PCR reactions were carried out using the following PCR protocol: initial incubation at 95°C for 5 min, followed by 40 cycles at 94°C for 1 min, 52°C for 2 min, 72°C for 2 min; and final extension at 72°C for 7 min. Amplification products were purified using the NucleoSpin® Extract II system (Macherey-Nagel) and sequenced by a commercial DNA sequencing service (Seqlab GmbH, Goettingen, Germany) using the same forward and reverse primers. Sequences were compared to all sequences listed in the GenBank database using the BLAST program (http://www.ncbi.nlm.nih.gov/BLAST/; Altschul et al., 1990). Multiple sequence alignments of full-length ITS-1 region and 28S rRNA were constructed using the ClustalW program (http://www.ebi.ac.uk/clustalw/index.html; Higgins et al., 1996). Proportional nucleotide distance values of the ITS-1 region were calculated based on pairwise analysis using the MEGA4 program which was also used to obtain the phylogenetic relationships (Tamura et al., 2007) with different tree building methods (neighbor-joining and minimum evolution using Kimura 2-parameter and maximum parsimony with close-neighbor-interchange search).

GenBank accession numbers. The obtained ITS-1 and 28S rRNA sequences were deposited in the GenBank database with accession numbers FJ232948 and FJ232949, respectively.

Formatted: Font: (Default) Times New Roman

Results

Necropsy results. Post mortem examination of 13 pigeons with neurological signs revealed no gross lesions in any organs examined. The nutritional status was considered normal in all animals.

Histological findings. All 13 pigeons had varying degrees of multifocal to coalescing granulomatous and necrotizing encephalitis involving all compartments of the brain, with prominent perivascular lymphocytic cuffing and glia cell proliferations (Figure 1, Table 2). Encephalomalacia was primarily observed in the brain stem and the cerebellum. A few protozoan schizonts were observed in the neuropil of the cerebrum of one bird only. Two animals from flock 1 also had severe multifocal lymphohistiocytic meningitis. The skeletal muscles examined (pectoral, gastrocnemius and neck muscles) of all birds were severely infested with slender cysts up to 2 mm in length and 20 to 50 µm in width (Figure 2). Cysts were subdivided into small chamber-like hollows, separated by fine septae which were only visible in wet preparations (Figure 2 E). The chambers were filled with lancet-shaped cystozoites of 7.5 x 1.5 μ m in size and dividing metrocytes. In addition to areas of the musculature without inflammatory reactions next to cysts, severe lymphohistiocytic, granulomatous and occasionally eosinophillic myositis was present in all animals with marked Zenker's degeneration and loss of affected fibres (Figure 2 C). In the myocardium only a few cysts were detected (Figure 2 F) with no or only mild multifocal lymphohistiocytic and granulomatous myocarditis. In the kidneys of 7 birds from flocks 1 and 2, moderate multifocal lymphohistiocytic interstitial nephritis and multifocal eosinophilic and lymphohistiocytic glomerulonephritis was observed. The spleens of five birds from flocks 1 and 2 had chronic follicular hyperplasia.

Histological examination of the pectoral muscles of 15 healthy pigeons from five unrelated, unaffected neighbouring flocks without clinical signs revealed no cysts or other lesions. Bacterial culturing. No bacteria were cultured from any samples examined.

Virus detection. No haemagglutinating agents were detected in any samples examined.

Transmission electron microscopy. The section through infested tissues of pigeons revealed that the tissue cysts possessed the typical fine structures of tissue cysts of *Sarcocystis* species (Figure 3). In cross section the cysts appeared round, while in longitudinal sections they often showed spindle-like structures. They were delineated by a typical primary cyst wall (PW), which did not form protrusions,

but had a smooth and wavy surface with some slight invaginations (PW, IM, Figure 3). An electron dense ground substance was present subjacent to the primary cyst wall. This ground substance extended to the interior of the cyst and formed thin septae (SE) that subdivided the cysts in chambers. While in young tissue cysts all chambers were filled with ovoid metrocytes (mother cells) which each produced by an endodyogeny process the two finally infectious cyst merozoites (CM, bradyzoites), older cysts contained mainly such infectious stages and only a few metrocytes at the periphery (MC, Figure 3). The cyst merozoites (CM) were about 8µm in length and showed the typical *Sarcocystis* aspects with a conoid, numerous closely packed micronemes, dense bodies, rhoptries, one nucleus, a long tubular mitochondrion, a single golgi apparatus and a large apicoplast anterior to the nucleus. A comprehensive systematic electron microscopical investigation will be published elsewhere.

Sequence analysis. Comparison of the highly variable first internal transcribed spacer region (ITS-1) with known sequences of *Sarcocystis* species and other protozoans failed to identify highly homologous sequences. Instead, varying degrees of sequence homologies were found with *Sarcocystis falcatula, Sarcocystis neurona, Sarcocystis dasypi, Sarcocystis felis* and *Sarcocystis canis* with nucleotide substitutions ranging from 0.170 to 0.529 (Table 4). Comparison of the 28S rRNA sequences with publicly accessible sequences (GenBank database) again failed to identify matching sequences. The closest sequence homologies were detected with *Frenkelia microti, Frenkelia glareoli* and *Sarcocystis neurona* within the familiy *Sarcocystidae* (Figure 4).

Formatted: Font: (Default) Times New Roman

Formatted: Font: (Default) Times

New Roman

Discussion

The clinical signs initially observed in the diseased domestic pigeons of the three flocks of racing pigeons suggested that *Paramyxovirus* infection or salmonellosis may have been the cause (Faddoul & Fellows, 1964; Rupiper, 1998; Marlier & Vindevogel, 2006). However, *Paramyxovirus* could not be isolated from any of the pigeons examined and bacterial culturing was negative for bacterial pathogens

including *Salmonella*. Instead, the marked encephalitis and myositis were clearly associated with a massive infection with sarcocysts in muscle tissues. Complete pathological examinations failed to identify any other possible cause. Moreover, 15 healthy pigeons randomly chosen from 5 neighbouring unaffected flocks had no evidence of such infection in their pectoral muscles. Thus, it is assumed that the encephalitis and myositis that probably caused the clinical problems were induced by the *Sarcocystis* infection. Ultimate proof of a direct and exclusive causal role of this parasite will have await fulfillment of Koch's postulates.

Neurological signs associated with sarcocystosis have previously been described in several avian species (Jacobsen et al. 1984; Aguilar et al., 1991; Dubey et al., 1991, 1998, 2001b; Hillyer et al., 1991; Mutalib et al., 1995; Teglas et al., 1998; Spalding et al., 2002; Olson et al., 2007; Villar et al., 2008). However, encephalitis due to Sarcoystis infection has not so far been reported in pigeons (Smith et al., 1990; Suedmeyer et al., 2001). Since only one pigeon showed schizonts in the brain tissue, future immunohistochemical and experimental investigations must determine whether the parasite itself or metabolism products are accountable for the severe neurological lesions. Also, the histologicalal and electron microscopical characteristics of the parasites described here are different from previously described cysts in pigeons, especially S. falcatula which is thought to be the principal Sarcocystis species in domestic pigeons. The typical electron microscopical features of S. falcatula include protrusions of the cyst wall of 1-5µm, microtubules originating in ground substance and running to the tip of protrusions, as well as numerous invaginations of the cyst wall into the osmophilic layer (Box et al., 1984). Importantly, the cyst walls were smooth and devoid of protrusions that are typically seen with S. falcatula. Moreover, the genetic characterization of the ITS-1 and 28S rRNA sequences of the sarcocysts discovered here identified as yet unknown sequences within the Apicomplexa. Highly variable loci of rRNA are generally necessary for identification of a new species (Elsheikha & Mansfield, 2007). Consequently, we used the complete first internal transcribed spacer region 1 (ITS-1) of the rRNA (Marsh et al., 1999) and computed the proportional nucleotide distance values. Small genetic variations were found among 6 different isolates of Sarcocystis falcatula (0.009 to 0.042). The same was true for Sarcocystis falcatula and Sarcocystis neurona, as well as Sarcocystis

dasypi (0.003 to 0.041). In contrast, the average genetic distance between *Sarcocystis* species (*Columba livia f. domestica*) found in this study compared to *Sarcocystis falcatula* and *Sarcocystis neurona was* 0.488 and 0.499, respectively. Additionally, the full-length 28S rRNA was compared to 20 different apicomplexan sequences. Together with *Frenkelia microti*, *Frenkelia glareoli* and *Sarcocystis neurona* the pigeon *Sarcocystis* formed a well supported group with high bootstrap values and clearly distinct branching. Members of this group use birds as definitive or intermediate hosts (Odening 1998, Mansfield *et al.*, 2008). Some authors consider the taxons Frenkelia spp. to be a synonym of Sarcocystis spp. (Volypka *et al.*, 1998; Mudridge *et al.*, 1999). In summary, these data strongly suggest that the sarcocysts described here represent a novel species. The pigeon probably plays an important role in the prey spectrum of the definitive host. We plan to name this species once its life cycle and other host species have been identified.

Remarkably, despite massive infection of skeletal muscles and cell destruction, we found only limited number of cysts in the heart. This is consistent with previous reports of *Sarcocystis* infections in doves (Barrows & Hayes 1977). The infection of pigeons with the *Sarcoystis* sp. described in this study may best be detected by histological examination of skeletal muscle tissue. Cysts of this species measured only 20 to 50µm in width and 1 to 2 mm in length and therefore were macroscopically invisible. Because routine histological examination of birds does not necessarily include skeletal muscle tissue, infections with *Sarcocystis* species may have been overlooked previously, particularly when other causes (e.g. *Paramyxovirus, Salmonella*) were present or suspected. Although racing pigeons have been monitored continuously in Berlin and throughout Germany, no such sarcocyst parasites have been observed before. Further studies, in particular retrospective studies of conserved pigeon material from the area, are need to determine if the parasite was recently introduced or has been overlooked.

Acknowledgements

Formatted: Font: (Default) Times New Roman

The authors would like to thank Anja Sterner-Kock for initial support. We also thank Katharina Seidl for technical assistance.

References

- Aguilar, R.F., Shaw, D.P., Dubey, J.P. & Redig, P. (1991). *Sarcocystis*-associated encephalitis in an immature northern goshawk. *Journal of Zoo and Wildlife Medicine*, 22, 466-469.
- Altschul, S.F., Gish, W., Miller, W., Myers, E.W. & Lipman, D.J. (1990). Basic logic alignment search tool. *Journal of Molecular Biology*, *215*, 403-410.
- Barrows, P.J. & Hayes, F.A. (1977). Studies on endoparasites of the mourning dove (Zenaida macroura) in the Southeast United States. Journal of Wildlife Diseases, 13, 24-28.
- Box, E. D. & Duszynski D. W. (1978). Experimental transmission of *Sarcocystis* from icterid birds to sparrows and canaries by sporocysts from the opossum. *Journal of Parasitology*, 64, 682-688.
- Box, E.D. & Smith, J.H. (1982). The intermediate host spectrum in a *Sarcocystis* species of birds. *Journal of Parasitology*, 68, 668-673.
- Box, E.D., Meier J.L.& Smith, J.E. (1984). Description of *Sarcocystis falcatula* Stiles, 1893, a parasite of birds and opossums. *Journal of Protozoology*, *31*, 521-524.
- Cawthorn, R.J., Rainnie, D. & Wobeser, G. (1981). Experimental transmission of *Sarcocystis* sp. (Protozoa: Sarcocystidae) between the shoveler duck (*Anas clypeata*) and the striped skunk (*Mephitits mephitis*). *Journal of Wildlife Diseases*, *17*, 389-394.
- Conti, J.A. & Forrester, D.J. (1981). Interrelationships of parasites of white-winged doves and mourning doves in Florida. *Journal of Wildlife Diseases*, *17*, 529-536.
- Dubey, J.P., Porter, S.L., Hattel, A.L., Kradel, D.C., Topper, M.J. & Johnson, L. (1991). Sarcocystisassociated clinical encephalitis in a golden eagle (*Aquila chrysaetos*). Journal of Zoo and Wildlife Medicine, 22, 233-236.
- Dubey, J.P., Rudbäck, E. & Topper, M.J. (1998). Sarcocystosis in capercaillie (*Tetrao urogallus*) in Finland: Description of the parasite and lesions. *The Journal of Parasitology*, 84, 104-108.

- Dubey, J.P., Lindsay, D.S., Saville, W.J.A., Reed, S.M., Granstrom, D.E.& Speer, C.A. (2001a). A review of *Sarcocystis neurona* and equine protozoal myeloencephalitis (EPM). *Veterinary Parasitology*, 95, 89-131.
- Dubey, J.P., Johnson, G.C., Bermudez, A., Suedmeyer, K.W.& Fritz, D.L. (2001b). Neural sarcocystosis in a straw-necked ibis (*Carphibis spinicollis*) associated with a *Sarcocystis neurona*-like organism and description of muscular sarcocysts of an unidentified *Sarcocystis* species. *Journal of Parasitology*, 87, 1317-1322.
- Dylko, N.I. (1962). The occurrence of *Sarcocystis* spp. in Belarus. *Doklady Akad Nauk BSSR*, 6, 399-400.
- Elsheikha H.M. & Mansfield, L.S. (2007). Molecular typing of *Sarcocystis neurona*: Current status and future trends. *Veterinary Parasitology*, *149*, 43-55.
- Faddoul, G.P. & Fellows, G.W. (1964). Clinical manifestations of paratyphoid infection in pigeons. Avian Diseases, 9, 377-381.
- Higgins, D.G., Thompson, J.D. & Gibson, T.J. (1996). Using CLUSTAL for multiple sequence alignments. *Methods of Enzymology*, 266, 383-402.
- Hillyer, E.V., Anderson, M.P., Greiner, E.C., Atkinson, C.T. & Frenkel, J.K. (1991). An outbreak of Sarcocystis in a collection of psittacines. Journal of Zoo and Wildlife Medicine, 22, 434-445.
- Jacobson, E.R., Gardiner, C.H., Nicholson, A. & Page, C.D. (1984). *Sarcocystis* encephalitis in a cockatiel. *Journal of the American Veterinary Medical Association*, 185, 904-906.
- Kaiser, I.A. & Markus, M.B. (1983). *Sarcocystis* infection in wild Southern African birds. *South African Journal of Science*, 79, 470-471.
- Mansfield, L.S., Mehler, S., Nelson, K., Elsheikha, H.M., Murphy, A.J., Knust, B., Tanhauser, S.M., Gearhart, P.M., Rossano, M.G., Bowman, D.D., Schott, H.C. & Patterson, J.S. (2008). Brownheaded cowbirds (*Molothrus ater*) harbour *Sarcocystis neurona* and act as intermediate hosts. *Veterinary Parasitology*, 153, 24-43.
- Marlier, D. & Vindevogel, H. (2006). Review: Viral infections in pigeons. *The Veterinary Journal*, *172*, 40-51.

Formatted: Font: (Default) Times New Roman, French (France) Formatted: Font: (Default) Times New Roman

- Marsh, A.E., Barr, C., Tell, L., Bowmann, D.D., Conrad, P.A., Ketcherside, C. & Green, T. (1999). Comparison of the internal Spacer, ITS-1, from *Sarcocystis falcatula* isolates and *Sarcocystis neurona*. *The Journal of Parasitology*, 85, 750-757.
- Mehlhorn, H. & Heydorn, A.O. (1978). The Sarcosporidia (Protozoa, Sporozoa): life cycle and fine structure. Advances in Parasitology, 16, 43-91.
- Mielewczik, M., Mehlhorn, H., Al-Quaraishy, S., Grabensteiner, E. & Hess, M. (2008). Transmission electron microscopic studies of stages of *Histomonas meleagridis* from clonal cultures. *Parasitology Research*, 103, 745-750.
- Mugridge, N.B., Morrison, D.A., Johnson, A.M., Luton, K., Dubey, J.P., Votypka, J. & Tenter, A.M. (1999). Phylogenetic relationships of the genus *Frenkelia*: a review of its history and new knowledge gained from comparison of large subunit ribosomal ribonucleic acid gene sequences. *International Journal of Parasitology*, 29, 957-972.
- Mutalib, A., Keirs, R., Maslin, W., Topper, M. & Dubey, J.P. (1995). *Sarcocystis*-associated encephalitis in chicken. *Avian Diseases*, *39*, 436-440.
- Odening, K. (1998). The present state of species-systematics in *Sarcocystis* Lankester, 1982 (Protista, Sporozoa, Coccidia). *Systematic Parasitology*, *41*, 209-233.
- Olson, E.J., Wünschmann, A. & Dubey, J.P. (2007). *Sarcocystis* sp.-associated meningoencephalitis in a bald eagle (*Haliaeetus leucocephalus*). *Journal of Veterinary Diagnostic Investigations*, 19, 564-568.
- Riley, W.A. (1931). Sarcosporidiosis in ducks. Parasitology, 23, 282-285.
- Rupiper, D.J. (1998) Diseases that affect race performance of homing pigeons. Part II: Bacterial, fungal, and parasitic. *Journal of Avian Medicine and Surgery*, *12*, 138-148.
- Smith, J.H., Neill, P.J.G., Dillard III, E.A. & Box, E.D. (1990). Pathology of experimental Sarcocystis falcatula infections of canaries (Serinus canaries) and pigeons (Columba livia). Journal of Parasitology, 76, 59-68.

- Spalding, M.G., Yowell, C.A., Lindsay, D.S., Greiner, E.C. & Dame, J.B. (2002). Sarcocystis meningoencephalitis in a northern gannet (*Morus bassanus*). Journal of Wildlife Diseases, 38, 432-437.
- Suedmeyer, W.K., Bermudez, A.J., Barr, B.C. & Marsh, A.E. (2001). Acute pulmonary Sarcocystisfalcatula-like infection in three victoria crowned pigeons (Goura victoria) housed indoors. Journal of Zoo and Wildlife Medicine, 32, 252-256.
- Tamura, K., Dudley, J., Nei, M. & Kumar, S. (2007). MEGA4: Molecular Evolutionary Genetics Analysis (MEGA) software version 4.0. *Molecular Biology and Evolution*, 34, 1596-1599.
- Teglas, M.B., Little, S.E., Latimer, K.S. & Dubey, J.P. (1998). *Sarcocystis*-associated encephalitis and myocarditis in a wild turkey (*Meleagridis gallopavo*). *The Journal of Parasitology*, 84, 661-663.
- Villar, D., Kramer, M., Howard, L., Hammond, E., Cray, C. & Latimer K. (2008). Clinical presentation and pathology of sarcocystosis in psittaciform birds: 11 cases. *Avian Diseases*, 52, 187-194.
- Votypka, J., Hypsa, V., Jirku, M., Fledgr, J., Vavra, J. & Lukes, J. (1998). Molecular phylogenetic relatedness of *Frenkelia* spp. (Protozoa, Apicomplexa) to *Sarcocystis falcatula* Stiles 1893: Is the genus *Sarcocystis* paraphyletic? *Journal of Eukaryotic Microbiology*, 45, 137-141.
- Wenzel, R., Erber, M., Boch, J. & Schellner, H.P. (1982). Sarkosporidien-Infektion bei Haushuhn, Fasan und Blesshuhn. *Berliner und Münchner Tierärztliche Wochenschrift*, 95,188-193.
- White, T., Burns, T., Lee, S. & Taylor, J. (1990). Amplification and direct sequencing of fungal ribosomal RNA genes for phylogenetics. In: Innis, M.A., Gelfand, D.H., Sninsky, J.J., White, T.J. (Ed.). (1990). *PCR protocols. A guide to methods and applications* (pp. 315-322). San Diego: Academic Press, Inc.



Avian Pathology

coalescing lymphohistiocytic and granulomatous encephalitis with glial cell proliferation was present

in multiple brain compartments, including the cerebellum and brain stem (A), internal capsule (B),

medulla oblongata (C) and cerebral cortex (D). Demyelination in the white matter, associated with

stem (B) and cortex (D). Lymphocytic meningitis (E). Schizont in the neuropil (F). H & E stain.

Bars = $500 \,\mu m$ (A), $200 \,\mu m$ (B), $100 \,\mu m$ (C), $50 \,\mu m$ (D, E), and $10 \,\mu m$ (F).

perivascular lymphocytic infiltrations (C). Glial cell proliferation was primarily observed in the brain

Figure legends	
<u>۸</u>	Formatted: Font: (Default) Times New Roman
Figure 1. Photomicrographs of the brain of pigeons with neurological signs. Severe multifocal to	Formatted: Font: (Default) Times

Formatted: Font: (Default) Times New Roman, Italic

New Roman, Italic Figure 2. Sarcocysts present in the pectoral muscles, centrally located in muscle fibres (A, longitudinal section; B, cross section). Lancet-shaped cystozoites 7.5 x 1.5µm in size and dividing metrocytes. Muscle tissue without inflammatory reactions (A, B). Severe lymphohistiocytic myositis with degeneration and rhabdomyolysis (C). Sarcocystic cyst in the myocardium (D). Light microscopy of fresh preparations of sarcocysts from muscle tissue with visible subdivisions of the cysts by fine

septae (E). A-D: H & E stain, E: Unstained wet preparation.

Bars = 50 μ m (A-C), 20 μ m (D) and 10 μ m (E).

Figure 3. Transmission electron micrograph of a cross section through an older cyst found in the muscle tissues of pigeons. Note that the host cell (HC) based cysts are limited by a smooth, protrusionless primary cyst wall (PW). In the interior mainly cyst merozoites (CM) occur in chambers formed by small septae (SE) of the ground substance (GS). At the periphery of the cyst a few metrocytes (MC) occur. N = nucleus, IM = invagination of the primary cyst wall.

 $Bar = 10 \ \mu m.$

Figure 4. Phylogram based on alignment of full-length 28S rRNA sequences of Apicomplexa with neighbor-joining analysis, rooted on Eimeria tenella, The branch lengths are proportional to the degree of inferred evolutionary change and the numbers indicate bootstrapping values (in

Formatted: Font: (Default) Times New Roman Formatted: Font: (Default) Times

Formatted: Font: (Default) Times New Roman Formatted: Font: (Default) Times New Roman, Italic

- 1	Formatted: Font: (Default) Times New Roman
- 1	Formatted: Font: (Default) Times New Roman, Italic
- 1	Formatted: Font: (Default) Times New Roman
1	Formatted: Font: (Default) Times New Roman, Italic

Formatted: Font: (Default) Times

Formatted: Font: (Default) Times

Formatted: Font: (Default) Times

Formatted: Font: (Default) Times

New Roman

New Roman

New Roman

New Roman, Italic

percentage). Based on the sequence comparison, the putatively new Sarcocystis species described here (boxed) is a member of the subfamily Sarcocystinae and is closely related to parasites also infecting avian hosts.

Table 1. Case history of three different flocks of racing pigeons

Flock No.	Year	Number of pigeons in the flock	Number with mild signs ^a	Number with signs of encephalitis ^b	Number necropsied
1	2006	120	16	30	4
2	2007	83	10	12	8
3	2008	41	8	5	1
) torticollis	s, opisthoton	us, paratysis, mu	scle tremor, trembling		16

 Table 2. Histological findings of 13 pigeons with central nervous lesions

Formatted: Font: (Default) Times New Roman

Lesions	Number of pigeons affected
Lymphohistiocytic and granulomatous encephalitis with glia cell proliferation	13
Demyelination of white matter	6
Lymphocytic meningitis	2
Schizonts in neuropil	1
Sarcocystic cysts in skeletal muscle cells	13
Lymphohistiocytic myositis with degeneration and rhabdomyolysis	9
Embolism of fragmented striated muscle in large pulmonary veins	1
Heart muscle cells with sarcocysts	13
Lymphohistiocytic interstitial nephritis and eosinophilic and lymphocytic glomerulonephritis in the kidneys	7
Follicular hyperplasia in the spleen	5

 phile and

Formatted: Font: (Default) Times

New Roman

Table 3. Primers used for amplification and sequencing of ITS-1 and 28S rRNA

Primer					
i iiiilei	Sequences $(5' \rightarrow 3')$	Amplicon sizes in base pairs	Location within the published sequence	Source	
ITS 5- for ITS 2-rev	GGAAGTAAAAGTCGTAACAAGG GCTGCGTTCTTCATCGATGC	838		White <i>et al.</i> (1990) White <i>et al.</i> (1990)	Formatted: Font: (Default) Times New Roman, French (France)
KL1-for	GCTGCGTTCTTCATCGATGC	714	1-714	Mugridge et al. (1999)	
WE1-rev KL1-for	TTCAGCCAGCATCACAGAAC GCTGCGTTCTTCATCGATGC	1517	1-1517	Present study Mugridge <i>et al.</i> (1999)	Formatted: Font: (Default) Times New Roman
KL3-rev KL4-for	CCACCAAGATCTGCACTAG AGCAGGACGGTGGTCATG	753	1334-2086	Mugridge <i>et al.</i> (1999) Mugridge <i>et al.</i> (1999)	Formatted: Font: (Default) Times
L6b-rev L6a-for	CCCTCAGAGCCAATCC GGATTGGCTCTGAGGG	514	2971-2584	Mugridge <i>et al.</i> (1999) Mugridge <i>et al.</i> (1999)	New Roman, French (France)
L5b-rev L5a-for	GTCAAGCTCAACAGGGTC GACCCTGTTGAGCTTGAC	723	2567-3289	Mugridge <i>et al.</i> (1999) Mugridge <i>et al.</i> (1999)	
L2-rev	ACTTAGAGGCGTTCAGTC			Mugridge et al. (1999)	
KL6a-for KL2-rev	GGATTGGCTCTGAGGG ACTTAGAGGCGTTCAGTC	1219	2071-3289	Mugridge <i>et al.</i> (1999) Mugridge <i>et al.</i> (1999)	Formatted: Font: (Default) Times New Roman

	ic 4. 110p0	roportional distances of Sarcocystis spp. based on the aligned internal spacer region 1									Formatted: Font: (Default New Roman			
		1	2	3	4	5	6	7	8	9	10	11	12	-
1	new S.species. (Columba livia f. d.)													
	S. canis DQ176645	0.170												
	S. felis AY190082	0.195	0.213											
	<i>S. falcatula</i> clone 1255 AY082638	0.490	0.520	0.508										
	<i>S. falcatula</i> clone 1256 AY082639	0.495	0.524	0.511	0.012									
	<i>S. falcatula</i> UCD 1 AF098245	0.485	0.514	0.504	0.042	0.047								
,	<i>S. falcatula</i> Florida 1 AF098244	0.488	0.515	0.502	0.021	0.027	0.025							
3	<i>S. falcatula</i> Cornell 2 AF098243	0.487	0.517	0.504	0.031	0.037	0.016	0.018						
)	<i>S. falcatula</i> Cornell 1 AF098242	0.485	0.514	0.502	0.009	0.014	0.031	0.013	0.021					
10	S. neurona UCD 1 AY082644	0.499	0.529	0.521	0.035	0.041	0.029	0.026	0.026	0.028				
11	S. neurona AY082648	0.499	0.529	0.521	0.033	0.039	0.027	0.026	0.024	0.026	0.004			
2	<i>S. dasypi</i> clone 217 AY082631	0.498	0.528	0.520	0.034	0.040	0.028	0.025	0.025	0.027	0.001	0.003		

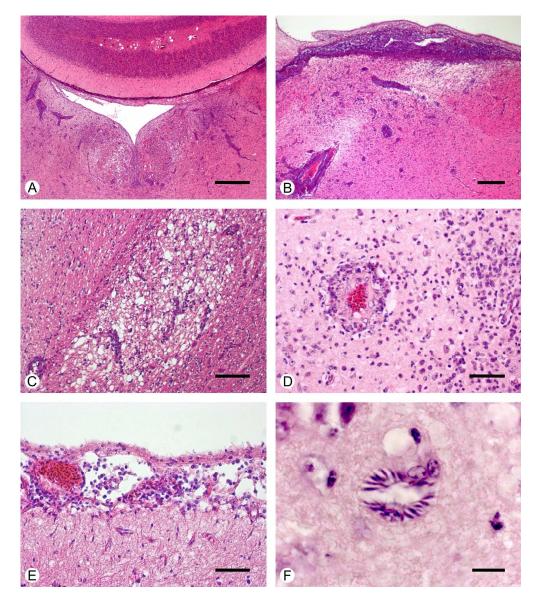

Photomicrographs of the brain of pigeons with neurologic signs. Severe multifocal to coalescing lymphohistiocytic and granulomatous encephalitis with glial cell proliferations was present in multiple brain compartments including the cerebellum and brain stem (A), internal capsule (B), medulla oblongata (C) and cerebral cortex (D). Demyelination in the white matter, associated with perivascular lymphocytic infiltrations (C). Glial cell proliferation was primarily observed in the brain stem (B) and cortex (D). Lymphocytic meningitis (E). Schizont in the neuropil (F). H & E stain. Bars = 500 μm (A), 200 μm (B), 100 μm (C), 50 μm (D, E), and 10 μm (F). 163x186mm (299 x 299 DPI)

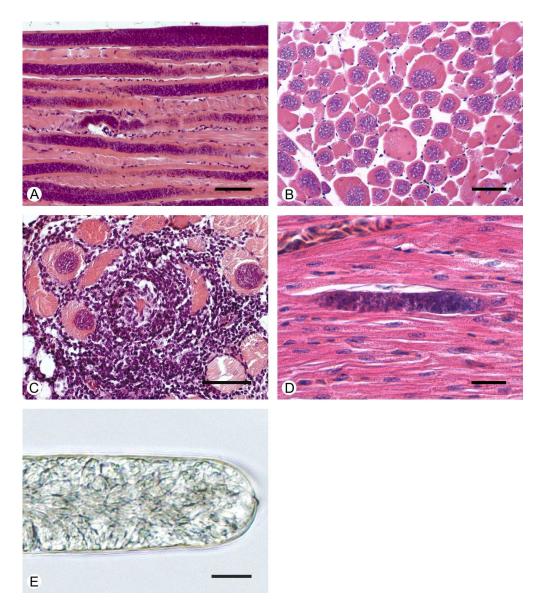

Sarcocysts present in the pectoral muscles, centrally located in muscle fibers (A, longitudinal section; B, cross section). Lancet-shaped cystozoites of 7.5 x 1.5 μ m in size and dividing metrocytes. Muscle tissue without inflammatory reactions (A, B). Severe lymphohistiocytic myositis with degeneration and rhabdomyolysis (C). D, Sarcocystic cyst in the myocardium. E, Light microscopy of fresh preparations of sarcocysts from muscle tissue with visible subdivisions of the cysts by fine septae.. A-D: H & E stain, E: Unstained wet preparation. Bars = 50 μ m (A-C), 20 μ m (D) and 10 μ m (E). 163x186mm (299 x 299 DPI)

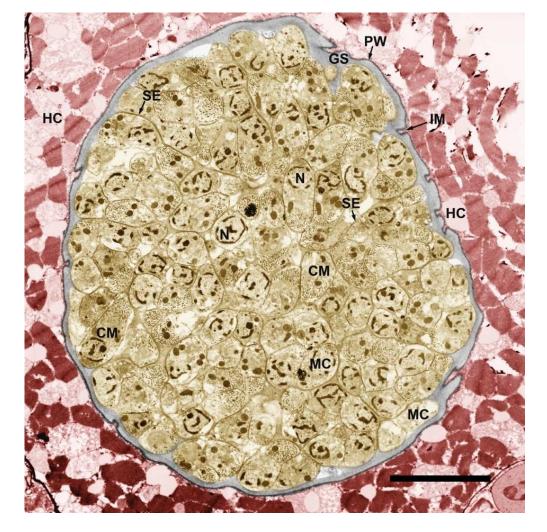

Transmission electron micrograph of a cross section through an older cyst found in the muscle tissues of pigeons. Note that the host cell (HC) based cysts are limited by a smooth, protrusion-less primary cyst wall (PW). In the interior mainly cyst merozoites (CM) occur in chambers formed by small septae (SE) of the ground substance (GS). At the periphery of the cyst a few metrocytes (MC) occur. N = nucleus, IM = invagination of the primary cyst wall. Bar = 10 μ m. 80x80mm (299 x 299 DPI)

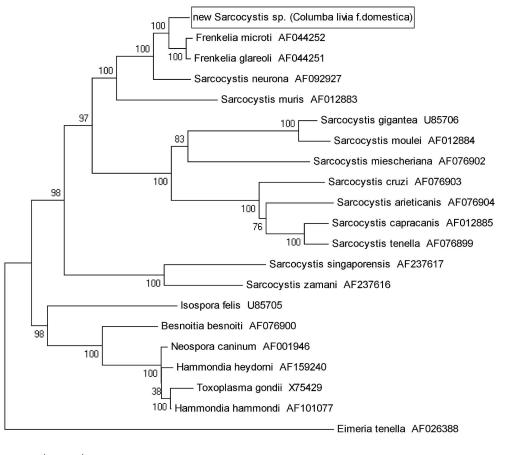

0.01

Phylogram based on alignment of full-length 28S rRNA sequences of Apicomplexa with neighborjoining analysis, rooted on Eimeria tenella. The branch lengths are proportional to the degree of inferred evolutionary change and the numbers indicate bootstrapping values (in percentage). Based on the sequence comparison, the putatively new Sarcocystis species described here (boxed) is a member of the subfamily Sarcocystinae and is closely related to parasites also infecting avian hosts. 163x154mm (299 x 299 DPI)

