

Congenital cataract in 1-day-old French Mulard ducklings

Sara Belluco, Sabine Chahory, Vanore Maria, Bérengère Wyrzykowski, Renaud Fleurance, Hervé Morin, Alicia Torriglia, Monique Wyers, Marie-Anne Colle

▶ To cite this version:

Sara Belluco, Sabine Chahory, Vanore Maria, Bérengère Wyrzykowski, Renaud Fleurance, et al.. Congenital cataract in 1-day-old French Mulard ducklings: Congenital cataracts in ducklings. Avian Pathology, 2009, 38 (01), pp.9-11. 10.1080/03079450802593332 . hal-00540139

HAL Id: hal-00540139 https://hal.science/hal-00540139

Submitted on 26 Nov 2010

HAL is a multi-disciplinary open access archive for the deposit and dissemination of scientific research documents, whether they are published or not. The documents may come from teaching and research institutions in France or abroad, or from public or private research centers. L'archive ouverte pluridisciplinaire **HAL**, est destinée au dépôt et à la diffusion de documents scientifiques de niveau recherche, publiés ou non, émanant des établissements d'enseignement et de recherche français ou étrangers, des laboratoires publics ou privés.



Congenital cataract in 1-day-old French Mulard ducklings

Journal:	Avian Pathology
Manuscript ID:	CAVP-2008-0079.R1
Manuscript Type:	Short Communication
Date Submitted by the Author:	29-Sep-2008
Complete List of Authors:	Belluco, Sara; Ecole Nationale Vétérinaire de Nantes, Unité d'Anatomie Pathologique, UMR 703 INRA Chahory, Sabine; Ecole Nationale Vétérinaire d'Alfort, Unité d'Ophtalmologie Maria, Vanore; Ecole Nationale Vétérinaire d'Alfort, Unité d'Ophtalmologie Wyrzykowski, Bérengère; Ecole Nationale Vétérinaire de Nantes, Unité d'Anatomie Pathologique, UMR 703 INRA Fleurance, Renaud; Ecole Nationale Vétérinaire de Nantes, Unité d'Anatomie Pathologique, UMR 703 INRA Fleurance, Renaud; Ecole Nationale Vétérinaire de Nantes, Unité d'Anatomie Pathologique, UMR 703 INRA Morin, Hervé; GRIMAUD FRERE Torriglia, Alicia; Centre de Recherches des Cordeliers, INSERM, Unité 872, Equipe 17 Wyers, Monique; Ecole Nationale Vétérinaire de Nantes, Unité d'Anatomie Pathologique, UMR 703 INRA Colle, Marie-Anne; Ecole Nationale Vétérinaire de Nantes, Unité d'Anatomie Pathologique, UMR 703 INRA
Keywords:	cataract, congenital, duck, sex-linked disease
	·

SCHOLARONE[™] Manuscripts

E-mail: cavanagh@metronet.co.uk URL: http://mc.manuscriptcentral.com/cavp

Congenital cataract in 1-day-old French Mulard ducklings

Sara Belluco¹, Sabine Chahory^{2,4}, Maria Vanore², Bérengère Wyrzykovsky¹, Renaud Fleurance¹, Hervé Morin³, Alicia Torriglia⁴, Monique Wyers¹ and Marie-Anne Colle^{1*}.

¹ Unité d'Anatomie Pathologique, UMR 703 INRA, Ecole Nationale Vétérinaire, Nantes, France ² Unité d'Ophtalmologie, Ecole Nationale Vétérinaire d'Alfort, France

³ <u>GRIMAUD FRERES, Roussay, France</u>⁴ INSERM, Unité 872, Equipe 17, Centre de Recherches des Cordeliers, Paris, France.

Short Title : Congenital cataracts in ducklings

Note: Figure 2 should appear in colour (authors willing to pay if necessary,

All images and parts thereof should be printed at 8 cm across.

* Corresponding author:

M.A. COLLE

Unité d'Anatomie Pathologique, UMR 703 INRA, Ecole Nationale Vétérinaire de Nantes

BP 40706 Nantes cedex 03 - France

Tel: + 33 (0)2 40 68 78 07

Fax: + 33 (0)2 40 18 00 02

E-mail: colle@vet-nantes.fr

Received: 20 May 2008

Abstract

Ocular opacity, associated with reluctance to move and inability to feed properly, was observed in approximately 1% of all newly hatched females from several related flocks of Mulard ducks. A 5-week follow-up study of ten 1-day-old affected females was performed, and they were compared with 10 control animals. Clinical, ocular and ultrasonographic examinations, and a complete necropsy of 2 animals per group with histological examination of the eye, were performed weekly. A bilateral immature cortical anterior cataract was diagnosed at ocular examination and confirmed by ultrasonography in affected ducks. Dyscoria was occasionally observed in affected animals. Severe cataract, with Morgagnian globules, severe anterior fibre liquefaction and disorganisation were observed by photonic microscopy. No retinal or choroidal lesions were observed. No progression or repair of ultrasonographical and microscopical lesions could be detected during the five weeks of examination. The female predisposition for the ocular lesions suggests a congenital sex-linked recessive cataract.

Introduction

Cataract, an opacification of the ocular lens, occurs most commonly as senile alteration in non-domesticated aged birds, including those in the order Galliformes (Keymer, 1977). In domesticated birds, cataracts may develop as a secondary ocular lesion in infectious disease (Ferguson *et al.*, 1956; Smith *et al.*, 1974; Silva *et al.*, 1980). In ducks, ocular lesions are rarely reported and concern only acquired disease (Gilger *et al.*, 1995; Gordus *et al.*, 2002). This is the first report describing ocular and histological observations of Mulard ducks affected by a congenital cataract during a 5-week study.

Material and methods

Animals. In the facility, 42 breeders flocks were in lay. All the animals received the same vaccination programme (against Goose parvovirus, Duck hepatitis virus, and *Pasteurella multocida*) and the same commercial feed. No abnormalities were observed among the breeders. In multiple flocks of newly hatched animals, each composed of 9350 animals hatched on the same day, abnormal behaviour was detected in 1-day-old females of Mulard duck, with an incidence in the first 8 affected flocks ranging from 0.24 to 1.64%.

Affected flocks came from the mating of two different female lines with one male line. The animals were reluctant to move and were unable to feed properly. A reduced rate of weight gain was observed among the affected animals, causing them to be culled early. Complete necropsy and histological examination of thirty 1-day-old animals did not reveal any lesion except in the eyes. **Experimental design.** A 5-week follow-up of ten 1-day-old affected females was performed and these were compared to 10 control female ducks, derived from the same breeder flock and from the same hatch of the affected animals. Clinical, ocular and ultrasonographical examinations and a complete necropsy of 2 animals per group were performed weekly.

Clinical and ocular examination. Ocular examinations included observation under dim light, assessment of dazzle and pupillary light reflexes with a Finoff transilluminator and Slit-lamp biomicroscopy (Kowa SL-14, Luneau, Chartres, France) without induced pupil dilation. B-mode ultrasonography (ATL HDI 3500, Société Polygone, Paris, France) using a 10MHz linear probe was performed under general anaesthesia with Medetomidine (Domitor®, Pfizer Santé Animale, Paris, France; 200 μ g/kg) and Ketamine (Kétamine 500®, Virbac France, Carros, France; 10 mg/kg IM). These procedures were approved by the Institutional Animal Care and Use Committee of the National Veterinary School of Alfort and were performed by authorized investigators.

Pathology. At necropsy, right eyes were collected, fixed in 4% paraformaldehyde, and routinely processed to paraffin. Four μ m sections were stained with haematoxylin-eosin-saffron (HES) and periodic acid Schiff (PAS). Samples of the left lens were fixed in 2% glutaraldehyde, post fixed in 1% osmium tetroxide, dehydrated and embedded in Epon. Semi-thin sections of 0.5 μ m were stained with toluidine blue.

Results

Avian Pathology

Clinical and ocular examination. All the affected animals were females. Weekly, at ocular examination, dazzle and pupillary reflexes were normal in all animals. Unilateral or bilateral dyscoria was occasionally seen in affected animals with the pupil being pear-shaped in all cases. All the affected animals presented a bilateral immature cataract involving the anterior cortex. Examination of the lens was limited due to the lack of induced pupil dilation. However, the location and the degree of the opacification were similar in all affected animals. An ophthalmoscopic examination of the posterior compartment could not be performed because of lens opacity. At ultrasonographical examination, affected animals had microphakia with a flattened shape of the lens, compared to controls. Hyperechogenicity was observed in the anterior cortex, as well as in the nucleus. No major difference in the severity of the lens opacity was noted at the ultrasonographical examination. The ultrasonographical appearance of the posterior compartment was similar in control animals and in affected animals (Figure 1).

Pathology. At necropsy, bilateral cataract was confirmed. No other macroscopical findings were observed. Microscopically, ocular lesions were restricted to the lens in all affected animals, and the appearance of the lesions remained unchanged during the five weeks of study. In HES stained sections, lens fibres were haphazardly arranged. Multifocally, they were replaced by an amorphous eosinophilic material (fibre liquefaction), which occasionally involved the anterior cortex and the nucleus (Figure 2). At the periphery of the liquefied fibres, globules of degenerating protein (Morgagnian globules) were evident. Ingrowing epithelium, derived from the annular pad, and the most peripheral anterior epithelium exhibited cytoplasmic vacuolation and ballooning degeneration (bladder cells) (Figure 3). The lens capsule was intact and there was no difference in its thickness as seen on PAS stained slides when compared to control animals. The lesions were consistent with a cortical anterior

cataract. The degenerative changes were not associated with any inflammatory process. No evidence of progression or more advanced lens and ocular changes were observed in 5-week-old birds.

Discussion

In poultry, cataract generally occurs as a secondary ocular lesion, following uveitis. It has been described in association with Marek's disease (Smith *et al.*, 1974), avian encephalomyelitis or *Salmonella arizonae* infection (Silva *et al.*, 1980). Cataracts have been also associated with vitamin E deficiency in turkeys (Ferguson *et al.*, 1956) or as a result of light-induced oxidative stress (Lauber & McGinnis, 1966). In wild ducks, a report of salt toxicosis, characterised by cataract, has been described (Gordus *et al.*, 2002). In that case, ocular lesions consisted of cellular swelling and fibre liquefaction of the cortical pad, without involvement of the capsule, changes resembling those observed in our case. Nevertheless, those ducks were all adults and had other pathological changes, such as conspicuous cutaneous salt encrustations.

In the ducks of the present study, lesions were confined to the lens. The absence of uveitis and of gross findings in other organs at necropsy, let us to exclude an infectious origin of the outbreak, as also supported by the flock's vaccinal status and the lack of lesions in other animals of the facility. No nutritional disease or toxicosis were suspected, since the animals in the flocks were bred in the same conditions and had the same commercial feed, which hadn't been changed recently.

Cataract was present at hatching, and only in females. These findings together with the exclusion of infectious or nutritional causes, suggests a primary hereditary defect. In the literature, primary cataract in avian species has been rarely described. A case was reported in

Avian Pathology

Brahma chickens (Chmielewski *et al.*, 1993). Ocular lesions appeared by four months of age, followed by the development of crooked toes. In white Leghorn chickens, an inherited ocular disease, present at hatching, has been described (Salter *et al.*, 1997). It was characterised by several ocular malformations, including cataract, related to an autosomal recessive mutation associated with the pigmentary epithelium. In turkey poults, a form of congenital cataract associated with an optic nerve hypoplasia has been reported (Barr *et al.*, 1988). In the present case, cataract was present at hatch and was not associated with other malformations. The fact that affected animals were females suggests a recessive mutation carried on the Z chromosome. In contrast to mammals, female birds are the heterogametic sex, carrying one copy each of the Z and W sex chromosomes, while males are homogametic (ZZ). A recessive gene present on the chromosome Z would be expressed in the females of the first generation and in none of the males. Since all the animals in the progeny flocks were slaughtered for meat, and as they are infertile, no further studies on following generations could be performed. The incidence of approximately 1% of all females leads us to speculate that the mutation is sex-linked and transmitted by males.

Acknowledgements

We would like to thank Jérôme Amiaud for his technical assistance and Marie-Thérèse Masson for her expertise in electron microscopy and the department of medical imaging, Ecole Nationale Vétérinaire d'Alfort, for the ultrasonographic images.

7

References

- Barr, B. C., Murphy, C. J., Ghazikhanian, G. Y. and Bellhorn, R. W. (1988). Cataracts and optic nerve hypoplasia in turkey poults. *Avian Disease*, *32*, 469-477.
- Chmielewski, N. T., Render, J. A., Schwartz, L. D., Keller, W. F. and Perry, R. F. (1993). Cataracts and crooked toes in Brahma chickens. *Avian Disease*, *37*, 1151-1157.
- Ferguson, T. M., Rigdon, R. H. and Couch, J. R. (1956). Cataracts in vitamin E deficiency; an experimental study in the turkey embryo. AMA Archives of Ophthalmology, 55, 346-355.
- Gilger, B.C., McLaughlin, S.A., Smith, P. (1995). Uveal malignant melanoma in a duck. Journal of the American Veterinary Medical Association, 206(10), 1580-1582.
- Gordus, A. G., Shivaprasad, H. L. and Swift, P. K. (2002). Salt toxicosis in ruddy ducks that winter on an agricultural evaporation basin in California. *Journal of Wildlife Disease*, 38, 124-131.
- Keymer, I.F. (1977). Cataracts in birds. Avian Pathology, 6, 335-341
- Lauber, J.K., McGinnis, J. (1966). Eye lesions in domestic fowl reared under continuous light. *Vision Research*, *6*, 619-626.
- Salter, D. W., Payne, W. S., Ramsey, D. T., Blair, M. and Render, J. A. (1997). A new inherited ocular anomaly in pigmented white Leghorn chickens. *Journal of Veterinary Diagnostic Investigation*, *9*, 407-409.
- Silva, E. N., Hipolito, O. and Grecchi, R. (1980). Natural and experimental Salmonella arizonae 18:z4,z32 (Ar. 7:1,7,8) infection in broilers. Bacteriological and histopathological survey of eye and brain lesions. *Avian Disease*, *24*, 631-636.
- Smith, T. W., Albert, D. M., Robinson, N., Calnek, B. W. and Schwabe, O. (1974). Ocular manifestations of Marek's disease. *Investigative Ophthalmology*, 13, 586-592.

8

Figure Legends

Figure 1. Ultrasonographic photography of the eye of a 3 week-old affected animal (B) and its control (A) : in the affected animal, an abnormal hyperechogenicity in the lens cortex and a microphakia are detectable when compared to the control (left image). C: cornea; Le: lens, V: vitreous, Continous arrow headed at both ends: antero-posterior axis of the lens; Discontinous arrow headed at both ends: antero-posterior axis of the vitreous; Arrow head with P: Pecten. Thin arrow: Probe-related artefact; M: medial; L: lateral.B-scan / 10 MHz.

Figure 2. Section of the eye from 1-day old duck. A (low magnification) and B (high magnification): The anterior cortex and the nucleus of the lens (Le) were replaced by an amorphous eosinophilic material (fibre liquefaction) forming a cavity (*). Lenticular epithelial cells showed cytoplasm vacuolation and ballooning degeneration. C: cornea; Ci: ciliary bodies; Ir: iris; V: vitreous. HES staining.

Figure 3. Pre-equatorial semi-thin section of the lens from 4-week old duck. Vacuolated cells lined a cavity (*) in the anterior part of the lens containing liquefactive material. Lens fibres were irregular in diameter and dishomogeneous. A degenerated cell (d) is present within the cavity; toluidine blue

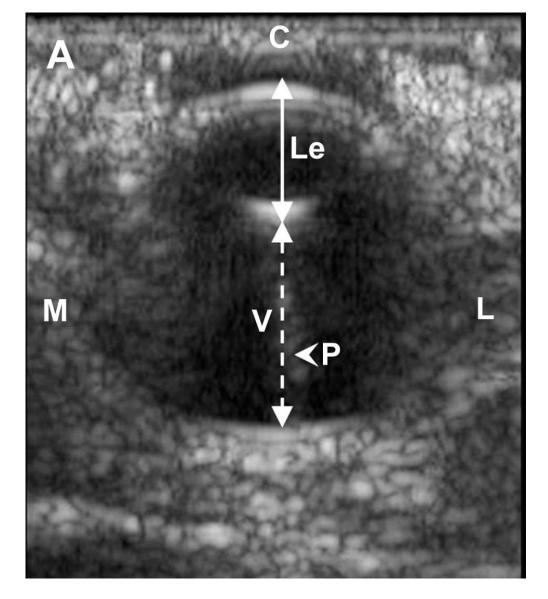

Fig. 1: Ultrasonographic photography of the eye of a 3 week-old affected animal (B) and its control (A) : in the affected animal, an abnormal hyperechogenicity in the lens cortex and a microphakia are detectable when compared to the control (left image). C: cornea; Le: lens, V: vitreous, Continous arrow headed at both ends: antero-posterior axis of the lens; Discontinous arrow headed at both ends: antero-posterior axis of the lens; Discontinous arrow headed at both ends: antero-posterior axis of the vitreous; Arrow head with P: Pecten. Thin arrow: Proberelated artefact; M: medial; L: lateral.B-scan / 10 MHz. 79x90mm (303 x 303 DPI)

E-mail: cavanagh@metronet.co.uk URL: http://mc.manuscriptcentral.com/cavp

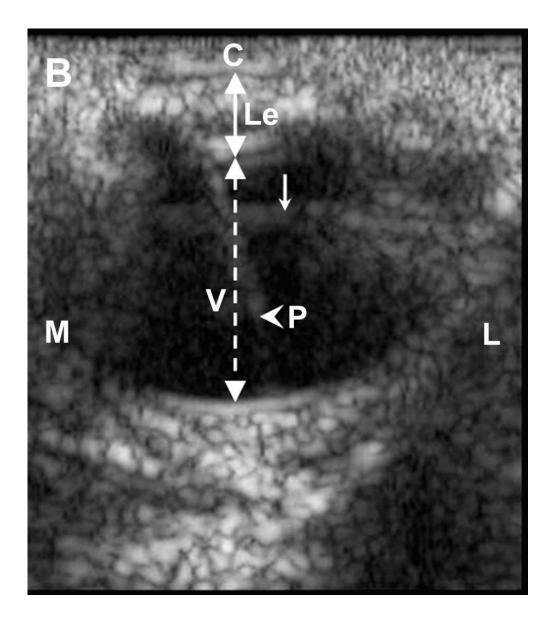

79x90mm (303 x 303 DPI)

 $\label{eq:comparison} E-mail: cavanagh@metronet.co.uk ~~ URL: http://mc.manuscriptcentral.com/cavp$

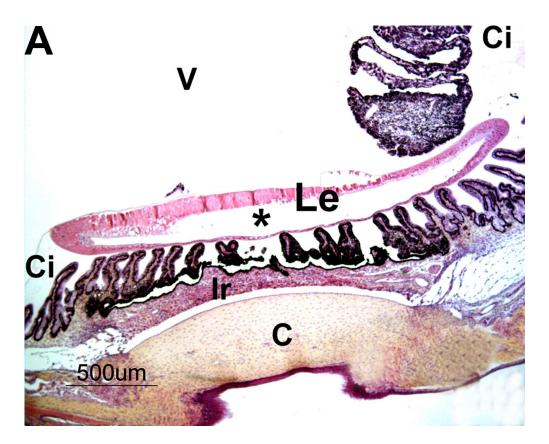

Fig. 2: Section of the anterior segment of the eye from 1-day old duck. A (low magnification) and B (high magnification): The anterior cortex and the nucleus of the lens (Le) were replaced by an amorphous eosinophilic material (fibre liquefaction) forming a cavity (*). Lenticular epithelial cells showed cytoplasm vacuolation and ballooning degeneration. C: cornea; Ci: ciliary bodies; Ir: iris; V: vitreous. HES staining.

80x64mm (600 x 600 DPI)

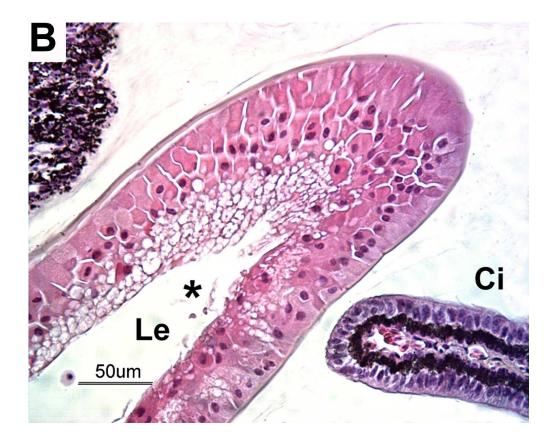

63x51mm (600 x 600 DPI)

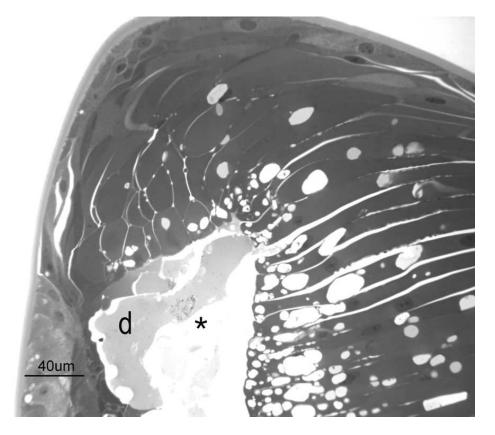

Fig. 3: Pre-equatorial semi-thin section of the lens from 4-week old duck. Vacuolated cells lined a cavity (*) in the anterior part of the lens containing liquefactive material. Lens fibres were irregular in diameter and dishomogeneous. A degenerated cell (d) is present within the cavity; toluidine blue. 80x64mm (300 x 300 DPI)

