

Capecitabine-induced stomatitis: a likely pathogenetic mechanism of oral lichenoid mucositis

Michele D. Mignogna, Giulio Fortuna, Jessica Falleti, Stefania Leuci

▶ To cite this version:

Michele D. Mignogna, Giulio Fortuna, Jessica Falleti, Stefania Leuci. Capecitabine-induced stomatitis: a likely pathogenetic mechanism of oral lichenoid mucositis. European Journal of Clinical Pharmacology, 2009, 65 (10), pp.1057-1059. 10.1007/s00228-009-0674-z . hal-00534969

HAL Id: hal-00534969 https://hal.science/hal-00534969

Submitted on 11 Nov 2010

HAL is a multi-disciplinary open access archive for the deposit and dissemination of scientific research documents, whether they are published or not. The documents may come from teaching and research institutions in France or abroad, or from public or private research centers. L'archive ouverte pluridisciplinaire **HAL**, est destinée au dépôt et à la diffusion de documents scientifiques de niveau recherche, publiés ou non, émanant des établissements d'enseignement et de recherche français ou étrangers, des laboratoires publics ou privés. LETTER TO THE EDITORS

Capecitabine-induced stomatitis: a likely pathogenetic mechanism of oral lichenoid mucositis

Michele D. Mignogna · Giulio Fortuna · Jessica Falleti · Stefania Leuci

Received: 10 February 2009 / Accepted: 25 May 2009 / Published online: 12 June 2009 © Springer-Verlag 2009

Sirs:

Capecitabine is an oral prodrug that is converted to only one active metabolite, fluorouracil (5-FU), which is used to treat numerous types of neoplasms, such as those of the breast, esophagus, and larynx cancer, as well as metastatic breast cancer as either a single agent or in combination with docetaxel after the failure of prior anthracycline-based chemotherapy [1]. The Federal Drug Administration has recently approved the combination of capecitabine and lapatinib for the treatment of advanced or metastatic breast cancer overexpressing human epidermal growth factor receptor-2 [2].

We treated a 61-year-old female patient with breast cancer who, following a right mastectomy, homolateral axillary lymphoadenectomy, and radiotherapy, entered into remission. After 7 years of remission, metastatic progression of the disease was determined, and the patient received radiotherapy and anthracycline-based chemotherapy, which were only partially successful. A drug regimen of lapatinib

The authors declare that the contents of this manuscript have not been previously published and are not currently submitted elsewhere.

M. D. Mignogna (🖂) · G. Fortuna · S. Leuci

Oral Medicine Unit, Department of Odontostomatological and Maxillo-facial Science of the School of Medicine and Surgery, Federico II University of Naples, Via Pansini 5, 80131 Naples, Italy e-mail: mignogna@unina.it

J. Falleti

[1250 mg daily oral dose (PO qd)] continuously plus capecitabine (2000 mg/m² PO qd) for a 14-day cycle with 7 days off [3] and, concurrently, zolendronic acid (4 mg intravenous monthly) and lansoprazole (15 mg PO qd) was subsequently administered.

During the third cycle she developed a mild palmarplantar rash that disappeared spontaneously within 24 h. During the fourth cycle she developed a persistent and painful lichenoid mucositis with bullous areas localized on the anterior third of the tongue (Fig. 1a), which that showed a positive Nikolsky's sign, as well as erythematous areas on the checks bilaterally (Fig. 1b), accompanied by a severe hand-foot syndrome (HFS). Due to this last grade 3 side effect, the patient was placed on dechallenge and rechallenge for a fifth cycle at a dosage of capecitabine adjusted to 50% [4]. The oral lesions disappeared, while the HFS presented with a milder clinical aspect (grade 1). The patient was not considered to be definitively dechallenge because the discomfort of the skin lesions did not interfere with her normal daily activities and quality of life.

Oral biopsy revealed hyperparakeratosis, focal hypogranulosis, intraepithelial necrotic keratinocytes, and some angiectasic vessels in the lamina propria with focal lymphomonocytic infiltrate (Fig 1c, d). In order to establish a proper diagnosis and exclude a paraneoplastic and/or drug-induced disease, we performed direct immunofluorescence, indirect immunofluorescence, immunoblotting and enzyme-linked immunosorbent assay (ELISA) tests for desmogleins 1 and 3 and for BP230 and BP180. The results for all tests were negative.

We obtained a score of 6 on the Naranjo adverse drug reaction (ADR) probability scale [5], indicating that capecitabine was the "probable" cause of the HFS and

Department of Biomorphological and Functional Sciences, Pathology Section of the School of Medicine and Surgery, Federico II University of Naples, Naples, Italy

Fig. 1 a Lichenoid lesions with bullous areas localized at the anterior third of the tongue, b an ervthematous lesion of the right cheek. c Histology from oral mucosa revealed hyperparakeratosis, focal hypogranulosis, intraepithelial necrotic keratinocytes, and some angiectatic vessels in the lamina propria with focal lymphomonocytic infiltrate (hematoxylin and eosin; original magnification $\times 10$). **d** Higher magnification better highlights some intraepithelial necrotic keratinocytes (hematoxylin and eosin; original magnification ×20)

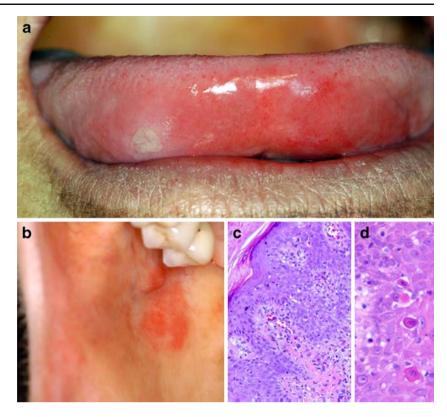

oral mucositis. No other side effect or hematological abnormalities, except for a mild anemia and neutropenia, were detected. Given this score as well as the fact that the dosage of lapatinib was maintained constant, while the dosage of capecitabine was reduced, we diagnosed capecitabine-induced lichenoid stomatitis.

To the best of our knowledge, this is the first reported case in which the oral clinical aspects of capecitabinesuspected oral mucositis toxicity, characterized by lichenoid lesions with bullous and erythematous areas, are described. Due to the mild form of this side effect, our patient did not receive any systemic treatment; however, she was given topical corticosteroids, i.e., betamethasone (2 mg dissolved in 75 cc of water to be used as mouthwash) and a solution of chlorhexidine 0.12% as mouthwash twice a day for 7 days.

Although the frequency of grade 3/4 toxicities occurring with capecitabine alone or in combination with lapatinib has been reported to be very low (0–1%), the oral adverse event described as stomatitis and/or mucositis [6, 7] occurs at a frequency of 11–15% (all grades) [2, 3].

The pathogenetic mechanism underlying stomatitis is still largely unknown. As in the case of HFS [8], it is likely that it may be due to a toxic effect on the basal keratinocytes and upper corion microvassels. Indeed, as in the skin condition [9], the enzyme thymidine phosphorylase (TP) may be present in the oral keratinocytes where it converts 5-FU into a false nucleotide (fluorouridine triphosphate) instead of thymidine, thus inhibiting DNA synthesis and causing a subsequent apoptosis [1]. The expression of TP may be upregulated and, therefore, the elevated rate of TP in the oral keratinocytes may foster an accumulation of metabolite, resulting in cytotoxicity [4, 10]. Conversely, other studies have shown conflicting results about the role of the enzyme dihydropyrimidine dehydrogenase (DPD), with some showing that a high expression of DPD may enhance the production of 5-FU catabolites, with a subsequent increase of cell toxicity [10], and others showing that DPD activity has a negligible cytotoxic effect on human keratinocytes [11]. In addition, the damage to the upper corion vessels may be fostered indirectly through the inhibition of angiogenesis via the induction of thrombospondin-1 [12].

Lastly, 5-FU influences salivary excretion by decreasing the salivary flow rate—not only due to simple passive diffusion but also by an active process—thus fostering the development of oral mucositis [13]. Nevertheless, further evidence is required to support these hypotheses.

Conflict of interest The authors have no conflict of interest to declare

References

- 1. Walko CM, Lindley C (2005) Capecitabine: a review. Clin Ther 27:23-44
- Ryan Q, Ibrahim A, Cohen MH, Johnson J et al (2008) FDA drug approval summary: lapatinib in combination with capecitabine for previously treated metastatic breast cancer that overexpresses HER-2. Oncologist 13:1114–9
- Geyer CE, Forster J, Lindquist D et al (2006) Lapatinib plus capecitabine for HER2-positive advanced breast cancer. N Engl J Med 355:2733–43
- Lassere Y, Hoff P (2004) Management of hand-foot syndrome in patients treated with capecitabine (Xeloda). Eur J Oncol Nurs 8 (Suppl 1):S31–40
- Naranjo CA, Busto U, Sellers EM et al (1981) A method for estimating the probability of adverse drug reactions. Clin Pharmacol Ther 30:239–45
- Ernst T, Merx K, Gnad-Vogt U et al (2007) Capecitabine in combination with docetaxel and mitomycin C in patients with pre-treated tumours: results of an extended phase-I trial. Br J Cancer 97:1475–9
- Burge ME, Smith D, Topham C et al (2006) A phase I and II study of 2-weekly irinotecan with capecitabine in advanced gastroesophageal adenocarcinoma. Br J Cancer 94(9):1281–6

- 8. Janusch M, Fischer M, WCh M, Holzhausen HJ, Kegel T, Helmbold P (2006) The hand-foot syndrome—a frequent second-
- ary manifestation in antineoplastic chemotherapy. Eur J Dermatol 16:494–9
 9. Schwartz PM, Reuveni H, Milstone LM (1988) Local and systemic implications of thymidine catabolism by human kerati
- systemic implications of thymidine catabolism by human keratinocytes. Ann N Y Acad Sci 548:115–2410. Milano G, Etienne-Grimaldi MC, Mari M et al (2008) Candidate
- mechanisms for capecitabine-related hand-foot syndrome. Br J Clin Pharmacol 66:88–95
- Fischel JL, Formento P, Ciccolini J, Etienne-Grimaldi MC, Milano G (2004) Lack of contribution of dihydrofluorouracil and alpha-fluoro-beta-alanine to the cytotoxicity of 5'-deoxy-5-fluorouridine on human keratinocytes. Anticancer Drugs 15:969–74
- Ooyama A, Oka T, Zhao HY, Yamamoto M, Akiyama S, Fukushima M (2008) Anti-angiogenic effect of 5-fluorouracilbased drugs against human colon cancer xenografts. Cancer Lett 267:26–36
- Joulia JM, Pinguet F, Ychou M et al (1999) Plasma and salivary pharmacokinetics of 5-fluorouracil (5-FU) in patients with metastatic colorectal cancer receiving 5-FU bolus plus continuous infusion with high-dose folinic acid. Eur J Cancer 35: 296–301